



DIAGNOSIS  
OF

CONGENITAL  
HEART  
DISEASE

SVEN R. KJELLBERG  
EDGAR MANNHEIMER  
ULF RUDHE  
BENGT JONSSON

# DIAGNOSIS

*A Clinical and Technical Study by*

# OF CONGENITAL HEART DISEASE

*the Cardilogic Team of the Pediatric Clinic*

*Karolinska Sjukhuset, Stockholm*

SECOND EDITION

*Published by*

THE YEAR BOOK PUBLISHERS, INC.  
CHICAGO

S.M.  
LAWSON

GE,  
J. ALPUB



**COPYRIGHT 1955 AND 1959 BY THE YEAR BOOK PUBLISHERS, INC.**

***Second edition, 1959***

**Library of Congress Catalog Card Number 59-5952**

**PRINTED IN U S A**

# Preface to Second Edition

THIS SECOND EDITION is based on clinical and roentgenologic studies of 742 cases of congenital heart disease investigated between October 1951 and July 1957. Since publication of the first edition, the case material has been almost doubled, and new types of congenital heart disease have been observed. By application of new methods of examination and modification of the earlier ones, it has been possible to make further differentiations in certain types of heart disease, which have led to some corrections in the descriptions given in the first edition. This applies in particular to atrial septal defects and anomalous drainage of pulmonary veins. Four completely new chapters have been added.

In addition, an account is given of the effect of exercise on the hemodynamics in a small number of adults with congenital heart disease. These patients are not otherwise included in the case material. The investigations were made at the Department of Clinical Physiology (Director: Professor Torgny Sjöstrand), Karolinska Sjukhuset.

During the past few years, great ad-

vances have been made in cardiology; these have been reflected in an exceedingly ex-

fully aware that some important works may be lacking in our list of references. This lack is to be ascribed to the fact that this book is intended as an account of our own observations and not as a comprehensive survey of the literature.

We wish to express our sincere gratitude to all those who have helped us in preparing this second edition. Our particular thanks are due to Drs. Danae Iklos, Bengt Strindberg, Mats Barr, Carl Ove Överfors, and Erik Carlsson, as well as to Mrs. Margaretha Ibring, Miss Gun Persson, Mr. Börje Nilsson, who prepared the photographs, and Mrs. Erica Odelberg, who translated the manuscript from the Swedish.

—THE AUTHORS

Stockholm  
April, 1958

# Preface to First Edition

THIS BOOK is based on clinical and roentgenologic studies of 396 cases of congenital heart disease investigated at the Pediatric Clinic of Karolinska Sjukhuset, Stockholm, between October 1951 and June 1954. They were carried out by a team consisting of two cardiologists and two roentgenologists, part of whose work at the clinic is the investigation of patients with symptoms and signs of cardiovascular disease.

An account is given of the results obtained with the diagnostic methods used, with particular emphasis on the special technical aids which make possible a detailed functional and anatomic diagnosis. Evaluation of the findings at the customary clinical examinations has been greatly facilitated by these means. The reason underlying the high incidence of extensive special investigations was to promote one of the main objects of this book, namely, to appraise the value of the respective methods.

The results of the physical examinations, including phonocardiography, have been analyzed by Edgar Mannheimer and Bengt Jonsson, and those of the other clinical investigations and of cardiac catheterization by Bengt Jonsson. Sven Roland Kjellberg and Ulf Rudhe are responsible for the interpretation of the roentgenologic and angiocardiographic findings, and Ulf Rudhe

for the observations at electrokymography.

Space does not permit us to thank all those who have helped in the preparation of this book. We nevertheless wish to express our particular gratitude to the following:

To Arvid Wallgren, for his encouragement during the course of our work.

To Leo G. Rigler, Jack Friedman and Fred Jenner Hodges, who have shown great interest in our project.

To Clarence Crafoord, Gunnar Ekström, Viking Olof Björk and Åke Senning, for many stimulating discussions.

To Lennart Rahm, for valuable theoretical views on hemodynamics.

To Johan Bonnier, who with unfailing generosity has given us considerable financial assistance.

To Åke Wilton and Gunnar Ekström, who kindly placed autopsy specimens at our disposal.

To Erica Odelberg, who translated the book, as well as to the Year Book Publishers for their helpful co-operation.

— THE AUTHORS.

Stockholm  
December, 1954

# Table of Contents

1. EMBRYOLOGIC SURVEY . . . . .	1
A Development of the Great Veins . . . . .	1
1. The Systemic Veins . . . . .	1
2. The Sinus Region . . . . .	12
3. The Pulmonary Veins . . . . .	14
B Development of the Heart . . . . .	16
1. The Atria and the Atrioventricular Canal . . . . .	19
2. The Ventricular Septum . . . . .	31
3. Development of the Conus Septum and Truncus Arteriosus . . . . .	38
4. Closure of the Interventricular Foramen . . . . .	41
C. Development of the Large Arteries . . . . .	62
2. ROENTGENOLOGIC ANATOMY AND PHYSIOLOGY OF THE HEART	64
3. TECHNIQUE . . . . .	101
Calibrated Phonocardiography . . . . .	101
The Phonocardiogram of Healthy Children . . . . .	103
Electrocardiography . . . . .	104
Physical Working Capacity . . . . .	105
Roentgenologic Examination . . . . .	106
Plain Film Roentgenography . . . . .	106
Criteria . . . . .	107
Electrokymography . . . . .	108
Normal Electrokymograms . . . . .	110
Cardiac Catheterization . . . . .	115
Apparatus for Pressure Recording . . . . .	115
Blood-Gas Analyses . . . . .	116
Calculations of Blood Flow and Shunts . . . . .	116
Insertion of the Catheter . . . . .	118

# Preface to First Edition

THIS BOOK is based on clinical and roentgenologic studies of 396 cases of congenital heart disease investigated at the Pediatric Clinic of Karolinska Sjukhuset, Stockholm, between October 1951 and June 1954. They were carried out by a team consisting of two cardiologists and two roentgenologists, part of whose work at the clinic is the investigation of patients with symptoms and signs of cardiovascular disease.

An account is given of the results obtained with the diagnostic methods used, with particular emphasis on the special technical aids which make possible a detailed functional and anatomic diagnosis. Evaluation of the findings at the customary clinical examinations has been greatly facilitated by these means. The reason underlying the high incidence of extensive special investigations was to promote one of the main objects of this book, namely, to appraise the value of the respective methods.

The results of the physical examinations, including phonocardiography, have been analyzed by Edgar Mannheimer and Bengt Jonsson, and those of the other clinical investigations and of cardiac catheterization by Bengt Jonsson. Sven Roland Kjellberg and Ulf Rudhe are responsible for the interpretation of the roentgenologic and angiocardiographic findings, and Ulf Rudhe

for the observations at electrokymography.

Space does not permit us to thank all those who have helped in the preparation of this book. We nevertheless wish to express our particular gratitude to the following:

To Arvid Wallgren, for his encouragement during the course of our work.

To Leo G. Rigler, Jack Friedman and Fred Jenner Hodges, who have shown great interest in our project.

To Clarence Crafoord, Gunnar Ekström, Viking Olof Björk and Åke Senning, for many stimulating discussions.

To Lennart Rahm, for valuable theoretical views on hemodynamics.

To Johan Bonnier, who with unfailing generosity has given us considerable financial assistance.

To Åke Wilton and Gunnar Ekström, who kindly placed autopsy specimens at our disposal.

To Erica Odelberg, who translated the book, as well as to the Year Book Publishers for their helpful co-operation

— THE AUTHORS

Stockholm  
December, 1954

# TABLE OF CONTENTS

xi

10. PERSISTENT TRUNCUS ARTERIOSUS . . . . .	330
Roentgenologic Examination . . . . .	331
Electrokymography . . . . .	332
Angiocardiography . . . . .	337
11. VENTRICULAR SEPTAL DEFECT . . . . .	338
Clinical Features . . . . .	345
Physical Working Capacity . . . . .	346
Physical Signs . . . . .	346
Electrocardiography . . . . .	350
Roentgenologic Examination . . . . .	351
Electrokymography . . . . .	361
Cardiac Catheterization . . . . .	367
Hemodynamics During Exercise . . . . .	373
Angiocardiography . . . . .	374
Ventricular Septal Defect with Tricuspid Incompetence . . . . .	400
Defect Involving the Entire Ventricular Septum (Single Ventricle) . . . . .	401
12. ATRIAL SEPTAL DEFECT . . . . .	409
Anatomy . . . . .	409
Clinical Features . . . . .	417
Physical Working Capacity . . . . .	417
Physical Signs . . . . .	419
Electrocardiography . . . . .	421
Roentgenologic Examination . . . . .	425
Electrokymography . . . . .	431
Cardiac Catheterization . . . . .	437
Hemodynamics During Exercise . . . . .	449
Angiocardiography . . . . .	450
13. PERSISTENT OSTIUM ATRIOVENTRICULARE COMMUNE . . . . .	472
Clinical Features . . . . .	472
Roentgenologic Examination . . . . .	474
Cardiac Catheterization . . . . .	478
Angiocardiography . . . . .	479
14. COMMUNICATION BETWEEN LEFT ATRIUM AND CORONARY SINUS . . . . .	485
Roentgenologic Examination . . . . .	486
Cardiac Catheterization . . . . .	486
Angiocardiography . . . . .	486
15. ANOMALOUS DRAINAGE OF PULMONARY VEINS . . . . .	490
A Complete Anomalous Drainage . . . . .	490
Clinical Features . . . . .	490

x	DIAGNOSIS OF CONGENITAL HEART DISEASE	
	Normal Values . . . . .	119
	Angiocardiography . . . . .	124
	Anesthesia in Cardiac Catheterization and Angiocardiography . . .	130
4.	COMPLICATIONS IN CATHETERIZATION AND ANGIOCARDIOGRAPHY . . . . .	132
5.	CASE MATERIAL . . . . .	134
	Embryopathy . . . . .	135
	Heredity . . . . .	135
6.	PULMONARY STENOSIS WITH NORMAL AORTIC ROOT . . . . .	136
	Clinical Features . . . . .	139
	Physical Working Capacity . . . . .	144
	Physical Signs . . . . .	145
	Electrocardiography . . . . .	150
	Roentgenologic Examination . . . . .	153
	Valvular Stenosis . . . . .	153
	Supravalvular Stenosis . . . . .	162
	Infundibular Stenosis . . . . .	162
	Electrokymography . . . . .	168
	Valvular Stenosis . . . . .	168
	Supravalvular Stenosis . . . . .	176
	Infundibular Stenosis . . . . .	176
	Cardiac Catheterization . . . . .	180
	Hemodynamics During Exercise . . . . .	190
	Angiocardiography . . . . .	191
	Valvular Stenosis . . . . .	191
	Supravalvular Stenosis . . . . .	222
	Infundibular Stenosis . . . . .	222
7.	PULMONARY ATRESIA WITH INTACT VENTRICULAR SEPTUM . . . . .	236
8.	STENOSIS OR ATRESIA OF PULMONARY ARTERY BRANCHES . . . . .	244
9.	PULMONARY STENOSIS WITH VENTRICULAR SEPTAL DEFECT AND RIGHT TO LEFT SHUNT (TETRALOGY OF FALLOT) . . . . .	248
	Clinical Features . . . . .	249
	Physical Signs . . . . .	252
	Electrocardiography . . . . .	255
	Roentgenologic Examination . . . . .	255
	Electrokymography . . . . .	273
	Cardiac Catheterization . . . . .	278
	Hemodynamics During Exercise . . . . .	280
	Angiocardiography . . . . .	282

20. VALVULAR AND SUBVALVULAR AORTIC STENOSIS . . . . .	617
Clinical Features . . . . .	618
Physical Working Capacity . . . . .	618
Physical Signs . . . . .	648
Electrocardiography . . . . .	653
Roentgenologic Examination . . . . .	653
Electrokymography . . . . .	661
Cardiac Catheterization . . . . .	661
Angiocardiography . . . . .	671
21. PULMONARY INCOMPETENCE . . . . .	676
22. EBSTEIN'S MALFORMATION OF THE TRICUSPID VALVE . . . . .	678
Clinical Features . . . . .	680
Physical Signs . . . . .	680
Electrocardiography . . . . .	681
Roentgenologic Examination . . . . .	681
Electrokymography . . . . .	687
Cardiac Catheterization . . . . .	690
Angiocardiography . . . . .	692
23. TRICUSPID ATRESIA . . . . .	697
Clinical Features . . . . .	697
Electrocardiography . . . . .	700
Roentgenologic Examination . . . . .	700
Cardiac Catheterization . . . . .	706
Angiocardiography . . . . .	709
24. TRICUSPID STENOSIS . . . . .	727
Clinical Features . . . . .	728
Electrocardiography . . . . .	728
Roentgenologic Examination . . . . .	728
Cardiac Catheterization . . . . .	731
Angiocardiography . . . . .	733
Underdeveloped Right Ventricle without Tricuspid Atresia or Stenosis . . . . .	731
25. MITRAL ATRESIA . . . . .	738
Clinical Features . . . . .	738
Electrocardiography . . . . .	739
Roentgenologic Examination . . . . .	740
Cardiac Catheterization . . . . .	742
Angiocardiography . . . . .	743
26. MITRAL STENOSIS . . . . .	752



Roentgenologic Examination . . . . .	492
Electrokymography . . . . .	495
Cardiac Catheterization . . . . .	495
Hemodynamics During Exercise . . . . .	506
Angiocardiography . . . . .	506
B. Partial Anomalous Drainage . . . . .	507
Clinical Features . . . . .	511
Roentgenologic Examination . . . . .	511
Electrokymography . . . . .	515
Cardiac Catheterization . . . . .	515
Angiocardiography . . . . .	522
Anomalous Systemic Veins without a Right to Left Shunt . . . . .	527
16. PATENT DUCTUS ARTERIOSUS . . . . .	530
Clinical Features . . . . .	532
Physical Signs . . . . .	534
Electrocardiography . . . . .	539
Roentgenologic Examination . . . . .	539
Electrokymography . . . . .	551
Cardiac Catheterization . . . . .	554
Hemodynamics During Exercise . . . . .	562
Angiocardiography . . . . .	564
17. AORTIC SINUS ANEURYSM WITH COMMUNICATION TO THE RIGHT VENTRICLE . . . . .	576
Roentgenologic Examination . . . . .	578
Cardiac Catheterization . . . . .	579
Angiocardiography . . . . .	581
18. COARCTATION OF THE AORTA . . . . .	582
A Coarctation of the Aorta . . . . .	583
Clinical Features . . . . .	584
Physical Working Capacity . . . . .	586
Physical Signs . . . . .	587
Electrocardiography . . . . .	589
Roentgenologic Examination . . . . .	590
Electrokymography . . . . .	600
Cardiac Catheterization . . . . .	608
Angiocardiography . . . . .	615
B Coarctation of the Aorta with Fetal Type of Circulation through the Patent Ductus . . . . .	631

# TABLE OF CONTENTS

xiii

20. VALVULAR AND SUBVALVULAR AORTIC STENOSIS . . . . .	617
Clinical Features . . . . .	618
Physical Working Capacity . . . . .	618
Physical Signs . . . . .	618
Electrocardiography . . . . .	653
Roentgenologic Examination . . . . .	653
Electrokymography . . . . .	661
Cardiac Catheterization . . . . .	661
Angiocardiography . . . . .	671
21. PULMONARY INCOMPETENCE . . . . .	676
22. EBSTEIN'S MALFORMATION OF THE TRICUSPID VALVE . . . . .	678
Clinical Features . . . . .	680
Physical Signs . . . . .	680
Electrocardiography . . . . .	681
Roentgenologic Examination . . . . .	681
Electrokymography . . . . .	687
Cardiac Catheterization . . . . .	690
Angiocardiography . . . . .	692
23. TRICUSPID ATRESIA . . . . .	697
Clinical Features . . . . .	697
Electrocardiography . . . . .	700
Roentgenologic Examination . . . . .	700
Cardiac Catheterization . . . . .	706
Angiocardiography . . . . .	709
24. TRICUSPID STENOSIS . . . . .	727
Clinical Features . . . . .	728
Electrocardiography . . . . .	728
Roentgenologic Examination . . . . .	728
Cardiac Catheterization . . . . .	731
Angiocardiography . . . . .	733
Underdeveloped Right Ventricle without Tricuspid Atresia or Stenosis . . . . .	734
25. MITRAL ATRESIA . . . . .	738
Clinical Features . . . . .	738
Electrocardiography . . . . .	739
Roentgenologic Examination . . . . .	740
Cardiac Catheterization . . . . .	742
Angiocardiography . . . . .	743
26. MITRAL STENOSIS . . . . .	752

<b>27. MITRAL INCOMPETENCE</b>	760
Clinical Features	760
Cardiac Findings	760
Electrocardiography	760
Roentgenologic Examination	761
Electrokymography	769
Cardiac Catheterization	769
Angiocardiography	770
<b>28. TRANSPOSITION OF THE GREAT VESSELS</b>	772
A. Complete Transposition	772
Clinical Features	774
Physical Signs	774
Electrocardiography	776
Roentgenologic Examination	776
Cardiac Catheterization	785
Angiocardiography	787
B. Incomplete Transposition (Taussig-Bing Complex)	791
Roentgenologic Examination	799
Cardiac Catheterization	799
Angiocardiography	801
<b>29. CORRECTED TRANSPOSITION OF THE GREAT VESSELS</b>	803
Clinical Features	807
Physical Signs	807
Electrocardiography	807
Roentgenologic Examination	810
Cardiac Catheterization	814
Angiocardiography	820
<b>30. PRIMARY PULMONARY HYPERTENSION</b>	821
Clinical Features	821
Physical Signs	822
Electrocardiography	822
Roentgenologic Examination	823
Electrokymography	825
Cardiac Catheterization	826
Angiocardiography	830
<b>31. "IDIOPATHIC" DILATATION OF THE PULMONARY ARTERY</b>	831
Roentgenologic Examination	833
Angiocardiography	833
<b>BIBLIOGRAPHY; REFERENCES</b>	834
<b>INDEX</b>	859

THIS CHAPTER has no pretensions to being a complete account of the whole course of development of the circulatory system. Its object is merely to elucidate, from the embryologic viewpoint, the malformations of the heart and great vessels that comprise the clinical material in our book. The data are based mainly on current conceptions of the process of development (18, 101, 102, 125, 181, 217, 261, 526, 527, 567, 576, 646, 647) (See also the anatomic background in the relevant chapters)

## A. DEVELOPMENT OF THE GREAT VEINS

### 1. THE SYSTEMIC VEINS

The circulatory system is laid down at a very early stage of fetal development. According to Eternod (243), a closed blood circuit already exists in a human fetus about 1 mm long, at the end of the second embryonic week. This circuit consists of the heart, two aortae, which pass caudally into the umbilical arteries, and two umbilical veins. The task of these veins is to carry the blood from the capillaries of the chorion directly to the heart. Further development takes place rapidly, and in a subsequent stage branches grow out from the umbilical veins and unite with the newly formed vessels in the yolk sac (526, 527). These venous branches increase rapidly in size and form the so-called *ompha-*

*lomesenteric veins*, which open into the umbilical veins slightly caudal to the heart. Because of the increased blood flow through the parts of the umbilical veins lying cranially to the site of entry of the omphalomesenteric veins, they become widened into a *sinus venosus* (Fig 1).

The blood which circulates within the embryo is, on the contrary, collected by the so-called cardinal veins. These are laid down in the third embryonic week (244) as two paired venous trunks. One pair, the *anterior cardinal veins*, arises from the cranial part of the body; the other pair, the *posterior cardinal veins*, arises from the caudal part. These cardinal veins unite on either side of the heart into a short main trunk, the *common cardinal veins* or *ducts of Cuvier*. Then in the

is because these veins drain not only the segmental veins of the thoracic, abdominal and pelvic regions, but also the veins from both the lower and the upper extremities. As the heart descends caudally, the orifices of the subclavian veins are, however, displaced cranially, so that they will gradually open into the anterior cardinal veins.

After this occurrence, a wide anastomosis forms between the anterior cardinal veins. the *left innominate vein* (Fig 2, D-F). The part of the right cardinal vein which lies caudal to the site of anastomosis

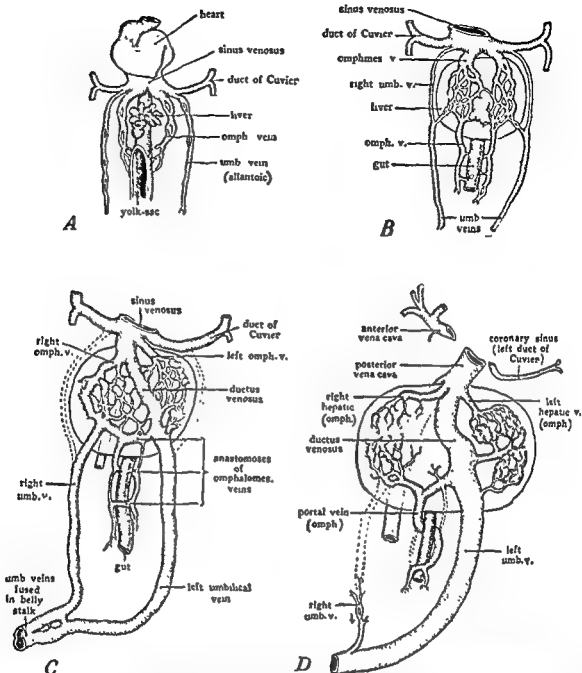

Fig. 1.—Diagrams showing development of hepatic portal circulation from omphalomesenteric veins, and changes by which blood returning from placenta by way of umbilical veins is rerouted through the liver. A, based on conditions in pig embryos of 3–4 mm, applicable to human embryos of fourth week; B, based on pig embryos of about 6 mm, applicable to human embryos of fourth week; C, based on pig embryos of about 8 mm, applicable to human embryos of fifth week; D, based on pig embryos of about 10 mm, applicable to human embryos of sixth week.



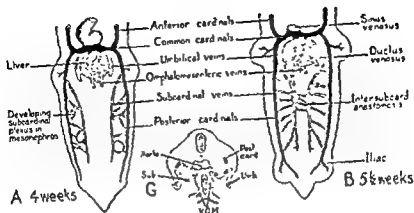

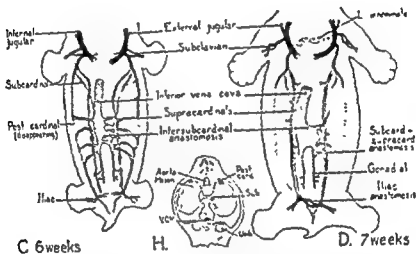

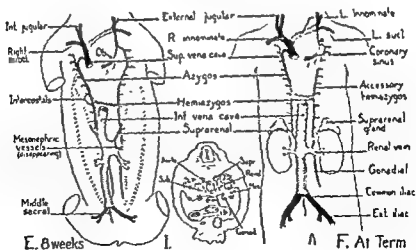

forms, together with the common cardinal vein, the primordium of the *superior vena cava*. The part lying between the site of anastomosis and the right subclavian vein becomes the *right innominate vein*. At this stage, a *left superior vena cava* also exists. It is formed by the left cardinal vein, below the origin of the left innominate vein, and

(664). The blood from the left upper part of the body then continues to flow downward through a *persisting left superior vena cava*, as shown in Figure 476 (p. 527). Even when an anastomosis is present, there may be *double venae cavae* (Fig. 5).

The fate of the *posterior cardinal veins* is so intimately associated with the develop-

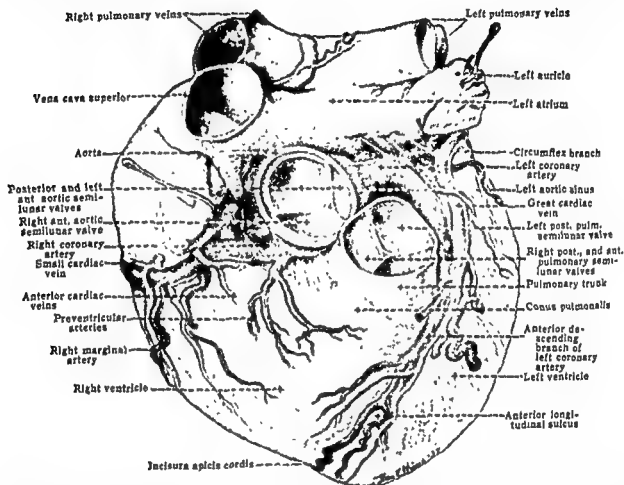

Fig. 3a.—Cephalic view of the heart with the epicardium removed to expose the injected coronary vessels. (From Morris' *Human Anatomy* [10th ed., New York: Blakiston Company, 1942] ) (Continued.)

the left common cardinal vein. The greater part of this caval vein soon atrophies (268). Only the caudal part persists, in the form of the *oblique vein of the left atrium* (Fig. 3), as well as the cranial part, in the form of the *first intercostal vein* (Fig. 4). We shall return to this matter on page 12.

Considerable deviations frequently occur. Sometimes no anastomosis takes place between the two anterior cardinal veins

ment of the *hepatic veins* and the *inferior vena cava* that a short account of this process is necessary.

The two *omphalomesenteric veins* run through the mesenchymal septum transversum, which separates the caudal part of the pericardial cavity from the pleural and abdominal cavities (102, 460). In connection with the development of the medial lobe of the liver, two vascular networks are

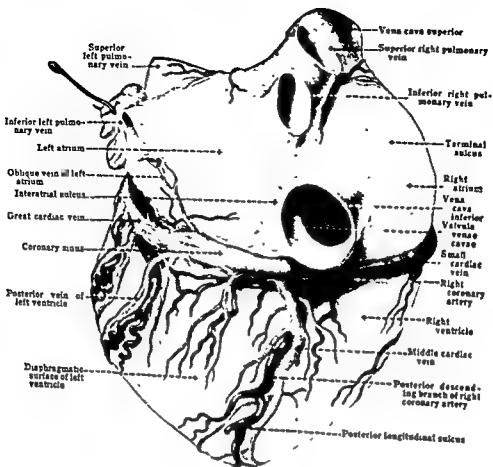

Fig. 3a (cont.) —Dorsocaudal view of the heart.



forms, together with the common cardinal vein, the primordium of the *superior vena cava*. The part lying between the site of anastomosis and the right subclavian vein becomes the *right innominate vein*. At this stage, a *left superior vena cava* also exists. It is formed by the left cardinal vein, below the origin of the left innominate vein, and

(664). The blood from the left upper part of the body then continues to flow downward through a *persisting left superior vena cava*, as shown in Figure 476 (p. 527). Even when an anastomosis is present, there may be *double venae cavae* (Fig. 5).

The fate of the *posterior cardinal veins* is so intimately associated with the develop-

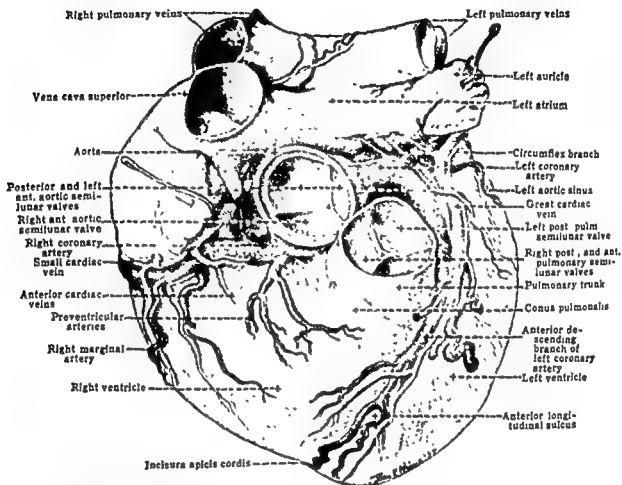

Fig. 3a.—Cephalic view of the heart with the epicardium removed to expose the injected coronary vessels (From Morris' *Human Anatomy* [10th ed., New York: Blakiston Company, 1942].) (Continued.)

the left common cardinal vein. The greater part of this caval vein soon atrophies (268). Only the caudal part persists, in the form of the *oblique vein of the left atrium* (Fig. 3), as well as the cranial part, in the form of the *first intercostal vein* (Fig. 4). We shall return to this matter on page 12.

Considerable deviations frequently occur. Sometimes no anastomosis takes place between the two anterior cardinal veins

and the *hepatic veins* and the *inferior vena cava* that a short account of this process is necessary.

The two *omphalomesenteric veins* run through the *mesenchymal septum transversum*, which separates the caudal part of the pericardial cavity from the pleural and abdominal cavities (102, 460). In connection with the development of the medial lobe of the liver, two vascular networks are



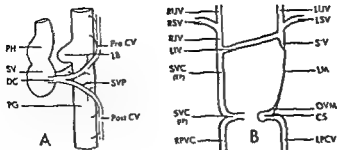

ular veins, RIV and  
postcardinal veins, RSV  
IVC (EP) and SVC (IP),  
and Oram, Brit Heart J. 15:303, 1953.)

Fig 5 —Left (SVCs) and right (SVC) superior vena cava. The left innominate vein (LIV) is narrow (Courtesy of Dr F Ulfspärre, Stockholm.)



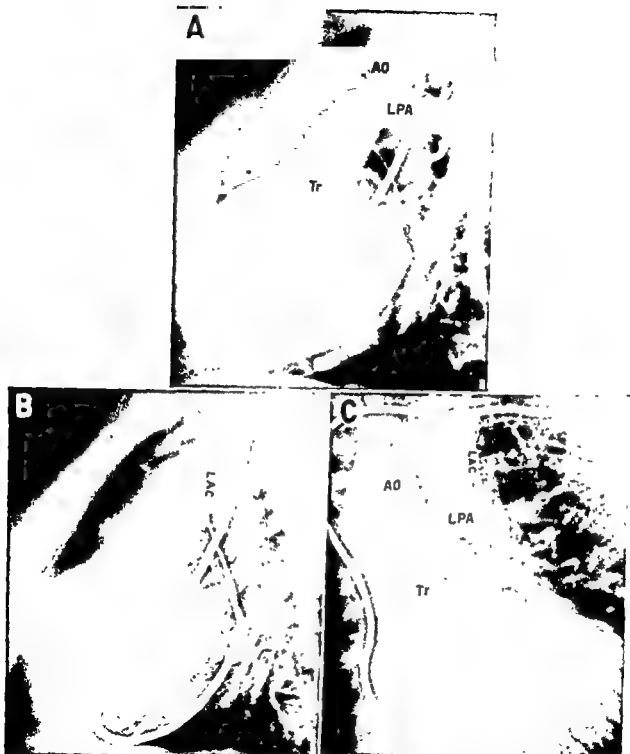

**Fig. 3b** —Persistent truncus arteriosus Girl, aged 17 (S A 361223) At the end of the injection, the catheter slips out into the right atrium and the coronary sinus As seen also in Figure 308 (p 334), the left superior vena cava is not entirely obliterated, a small lumen persists, extending almost up to the left innominate vein AO, aorta, LAC, left anterior cardinal vein, LPA, left branch of pulmonary artery, Tr, truncus

## EMBRYOLOGY—GREAT VEINS

hens than through the left. According to Broman (101, 102), this accounts for the left *vena revehens* becoming successively narrower and finally disappearing altogether at the beginning of the fourth embryonic week. If this were the case, it could be expected that, in a rotation anomaly of the heart in which the right atrium lies to the left of the midline, the left *vena revehens* would persist and the right would

tal vein. When this communication is established, the part of the left umbilical vein above the anastomosis atrophies, and blood then flows entirely through the portal system of veins into the sinus venosus. Because of the successively increasing blood flow through the rapidly growing placenta and the wide, persisting left umbilical vein, a continuous dilatation of the intrahepatic vessels takes place. This a



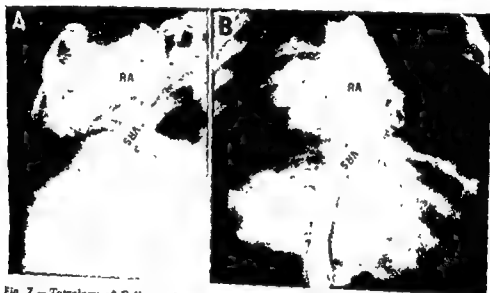

Fig. 7.—Tetralogy of Fallot (PK 491010) for female infant, 1 year of age, with a persistent left *vena revehens*.

atrophy. This may possibly apply in the case illustrated in Figure 7.

Owing to the increased blood flow through the right *vena revehens*, this vein

undergoes atrophies, changes occur in the umbilical veins running close to the liver. At the end of the third embryonic week, these veins still run as two equally thick vessels up to the sinus venosus (Fig. 1). However, the right umbilical vein soon starts to atrophy, and the left joins the most cranial transverse anastomosis of the por-

phies in particular to those offering the shortest route between the umbilical vein and the common *vena revehens*. In this way, the *ductus venosus arantii* arises (Fig. 6).

During the initial developmental stages of the fetus, the posterior cardinal veins and the subcardinal veins (Fig. 2). As their growth progresses, they collect an increasing amount of blood from the mesonephric region and partly take over the function of the cardinal veins. When these subcardinal veins first appear, they

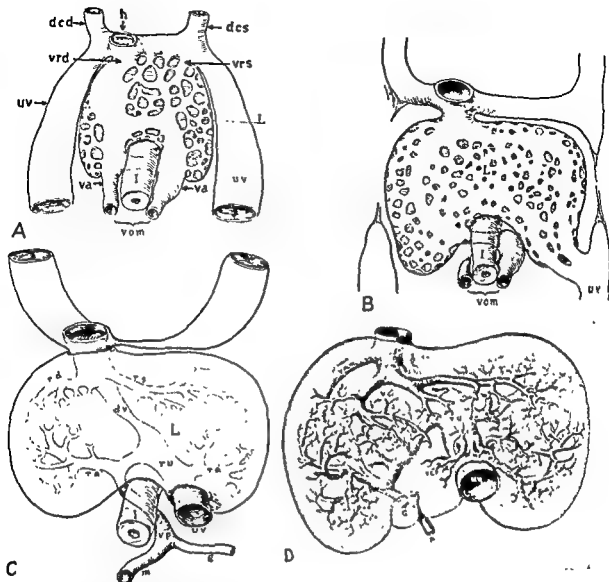

Fig. 6.—Semidiagrammatic reconstruction of veins of the liver of a human embryo. A, 4.5 mm embryo, B, 4 mm, C, 9 mm, D, 11 mm, *dcd* and *des*, right and left ducts of Cuvier, *dv*, ductus venosus arantii, *g*, gastric vein, *h*, opening of sinus venosus into heart, *I*, intestine, *L*, liver, *m*, mesenteric vein, *ra*, ramus arcuatus, *rd*, ramus dextra, *rs*, ramus sinistra, *uv*, umbilical vein, *va*, venae adhehentes, *vom*, omphalomesenteric vein, *vrd* and *vrs*, right and left venae revehentes (From Mall, *Am. J. Anat.* 5:227, 1906.)

formed from the parts of the omphalomesenteric veins running in the septum transversum. These two networks nevertheless soon fuse, through the development of anastomoses, into one vascular network with two afferent vessels, the *venae adhehentes*, and two efferent vessels, the *venae revehentes hepatis*. Through the occurrence of three powerful anastomoses, as well as atrophy of certain parts of the *venae adhehentes* and *revehentes* (Figs. 1

and 6), a single *vena adhehens hepatis* is formed. It surrounds the gut in a spiral and opens into the right half of the liver (339). This vein then joins the *mesenteric vein* and the *splenic vein* to form the *portal vein* (340)

As early as the third embryonic week, the opening of the sinus venosus into the heart begins to be shifted to the right of the midline. As a result, the blood probably flows more easily through the right *vena reve-*

hens than through the left. According to Broman (101, 102), this accounts for the left vena revehens becoming successively narrower and finally disappearing altogether at the beginning of the fourth embryonic week. If this were the case, it could be expected that, in a rotation anomaly of the heart in which the right atrium lies to the left of the midline, the left vena revehens would persist and the right would

blood then flows entirely through the portal system of veins into the sinus venosus. Because of the successively increasing blood flow through the rapidly growing placenta and the wide, persisting left umbilical vein, a continuous dilatation of the intrahepatic vessels takes place. This ap-

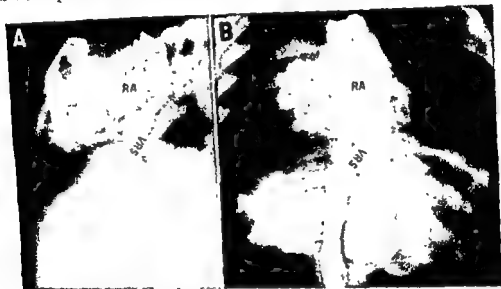

Fig 7.—Tetralogy of Fallot with infundibular stenosis and rotation of heart. Boy, aged 4 (P.K. 491010), see Figure 253 (p. 272). Abdominal viscera are not transposed, despite appearance in B. The right atrium (RA) lies to the left. The inferior vena cava, to the right in the abdomen, deviates to the left and crosses the spine before opening into the right atrium. VRS, inferior vena cava (+ left vena revehens).

atrophy. This may possibly apply in the case illustrated in Figure 7.

Owing to the increased blood flow through the right vena revehens, this vessel becomes increasingly dilated and, after complete atrophy of the left vena revehens, becomes known as the common vena revehens. At about the same time that the left vena revehens atrophies, changes occur in the umbilical veins running close to the liver. At the end of the third embryonic week, these veins still run as two equally thick vessels up to the sinus venosus (Fig 1). However, the right umbilical vein soon starts to atrophy, and the left joins the most cranial transverse anastomosis of the por-

phes in particular to those offering the shortest route between the umbilical vein and the common vena revehens. In this way, the ductus venosus arantii arises (Fig. 6).

During the initial developmental stages of the fetus, the posterior cardinal veins are the only veins draining the caudal part of the body. In the sixth fetal week, a group of new vessels starts to appear in the mesonephric region: the subcardinal veins (Fig 2). As their growth progresses, they collect an increasing amount of blood from the mesonephric region and partly take over the function of the cardinal veins. When these subcardinal veins first appear, the

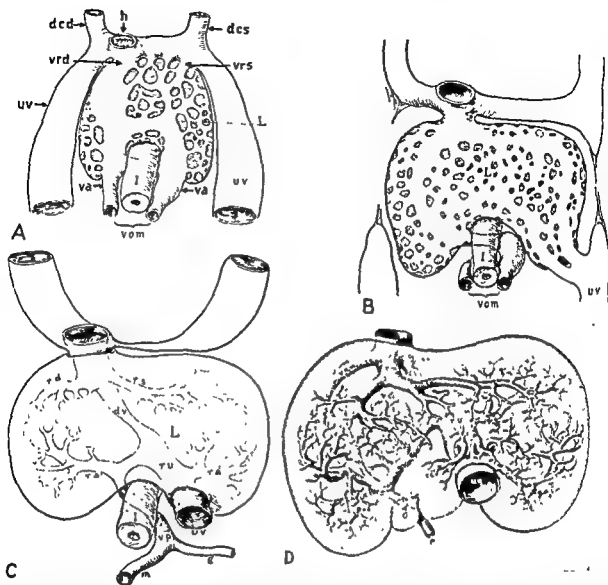

Fig. 6.—Semidiagrammatic reconstruction of veins of the liver of a human embryo A, 4.5 mm embryo, B, 4 mm, C, 8 mm, D, 11 mm, dcd and dcs, right and left ducts of Cuvier, dv, ductus venosus arantii, g, gastric vein, h, opening of sinus venosus into heart, I, intestine, L, liver, m, mesenteric vein, ra, ramus arcuatus, rd, ramus dextra, rs, ramus sinistra, uv, umbilical vein, va, venae advehentes, vom, omphalomesenteric vein, vrd and vrs, right and left venae revehentes. (From Mall, *Am. J. Anat.* 227, 1906)

formed from the parts of the omphalomesenteric veins running in the septum transversum. These two networks nevertheless soon fuse, through the development of anastomoses, into one vascular network with two afferent vessels, the *venae advehentes*, and two efferent vessels, the *venae revehentes hepatis*. Through the occurrence of three powerful anastomoses, as well as atrophy of certain parts of the *venae advehentes* and *revehentes* (Figs. 1

and 6), a single *vena advehens hepatis* is formed. It surrounds the gut in a spiral and opens into the right half of the liver (339). This vein then joins the *mesenteric vein* and the *splenic vein* to form the *portal vein* (340)

As early as the third embryonic week, the opening of the sinus venosus into the heart begins to be shifted to the right of the midline. As a result, the blood probably flows more easily through the right *vena reve-*

form an irregular plexus which empties directly into the posterior cardinals. Longitudinal channels are, however, formed in the ventromedial border of the mesonephric ridge and gradually dilate into the main subcardinal veins. They run almost parallel to the posterior cardinal veins and empty into their cranial portion (Fig 2, C).

With the growth of the mesonephric ridge, the rapidly growing subcardinal veins become shifted increasingly close to

out in the caudal direction from the right vena cava as early as the fourth embryonic week. According to McClure *et al.* (449, 450) and Reagan (549), it is, instead, the capillaries which branch into the mesentery, between the liver and the mesonephric ridge, that convey this blood flow. However this may be, these vessel paths become widened and take over an increasing amount of the function from the posterior cardinal veins. This newly formed

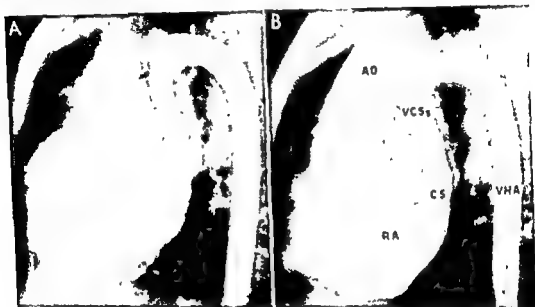

Fig 9.—Absence of superior part of the inferior vena cava. Boy, aged 9 (A M. 450921). The lower part of the body is drained chiefly through the hemiazygos vein (VHA), which empties into the left superior vena cava (VCS). AO, aorta, CS, coronary sinus, RA, right atrium.

each other. Small anastomoses are gradually established between them, they soon become dilated and finally form a wide intersubcardinal anastomosis (Fig 2, C and D). The subcardinal venous sinus then formed probably offers considerably less resistance to the blood than do the cardinal veins. According to Butler (124), this is presumably the reason why the blood follows this path, and the cardinal veins in the mid-mesonephric region atrophy.

channel is known as the *primitive inferior vena cava* (Fig 2, C-F).

The result of this rerouting of the blood flow is that the cardinal veins atrophy, with the exception of the most cranial portion, above the site of entry of the subcardinal veins. In addition, the subcardinal veins are reduced to two narrow, longitudinal vessels, the right corresponds to the azygos vein and the left to the hemiazygos vein (Fig 2, E-F). At the same time, an anastomosis is established between these veins, in the cranial part of their course. Probably on the grounds of the blood then being shunted, via this anastomosis, from the left to the right subcardinal vein, the portion of

ver  
cat  
the heart. In  
the opinion of Broman (102), a small vein,  
which meets the subcardinal veins, grows



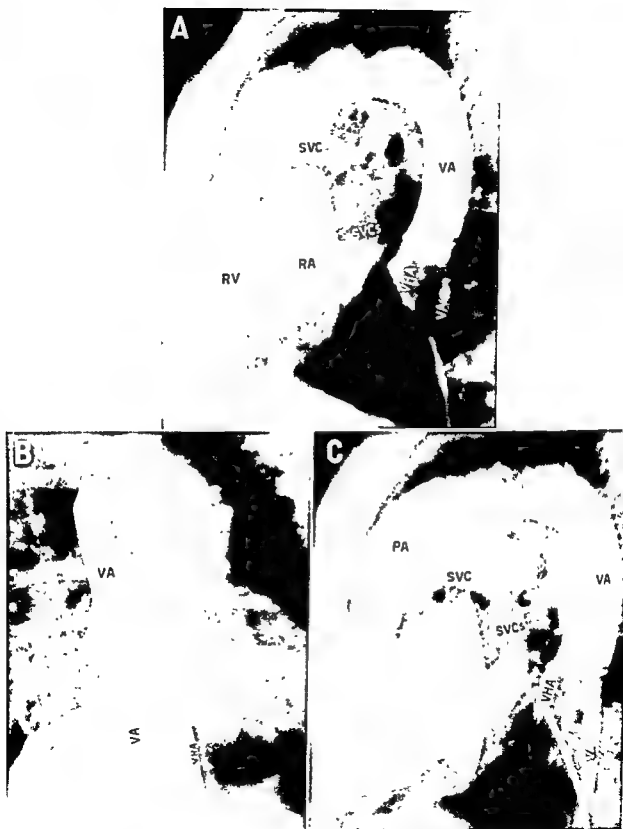

FIG. 8 — Absence of superior part of the inferior vena cava. Girl, aged 17 (E K 370729). The pulmonary

form an irregular plexus which empties directly into the posterior cardinals. Longitudinal channels are, however, formed in the ventromedial border of the mesonephric ridge and gradually dilate into the *main subcardinal veins*. They run almost parallel to the posterior cardinal veins and empty into their cranial portion (Fig. 2, C).

With the growth of the mesonephric ridge, the rapidly growing subcardinal veins become shifted increasingly close to

out in the caudal direction from the right vena cava as early as the fourth embryonic week. According to McClure *et al.* (449, 450) and Reagan (519), it is, instead, the capillaries which branch into the mesentery, between the liver and the mesonephric ridge, that convey this blood flow. However this may be, these vessel paths become widened and take over an increasing amount of the function from the posterior cardinal veins. This newly formed

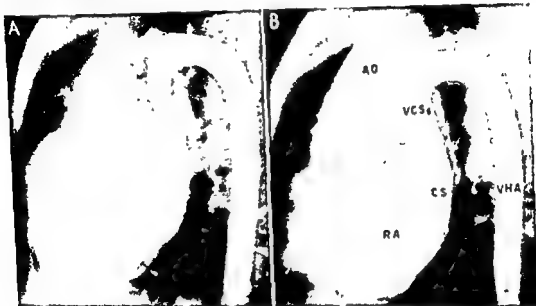

Fig. 9.—Absence of superior part of the inferior vena cava. Boy, aged 9 (A.M. 450921). The lower part of the body is drained chiefly through the hemiazygos vein (VIIA), which empties into the left superior vena cava (VCS). AO, aorta; CS, coronary sinus; RA, right atrium.

each other. Small anastomoses are gradually established between them, they soon become dilated and finally form a wide intersubcardinal anastomosis (Fig. 2, C and D). The subcardinal venous sinus then formed probably offers considerably less resistance to the blood than the

channel is known as the *primitive inferior vena cava* (Fig. 2, C-F).

The result of this rerouting of the blood flow is that the cardinal veins atrophy, with the exception of the most cranial portion, above the site of entry of the subcardinal veins. In addition, the subcardinal veins are reduced to two narrow, longitudinal vessels, the right corresponds to the *azygos vein* and the left to the *hemiazygos vein* (Fig. 2, E-F). At the same time, an anastomosis is established between these veins, in the cranial part of their course. Probably on the grounds of the blood then being shunted, via this anastomosis, from the left to the right subcardinal vein, the portion of

the posterior, and the cardinal veins in the mid-mesonephric region atrophy.

With the development of the subcardinal venous sinus, a new more direct communication arises between it and the heart. In the opinion of Broman (102), a small vein, which meets the subcardinal veins, grows

the left subcardinal vein cranial to the anastomosis atrophies wholly or partly. It sometimes persists as a narrow vessel, the accessory hemiazygos (Fig. 2, F). If anastomosis does not take place, or it is incomplete, the hemiazygos vein subsequently empties all or part of its blood into the persisting superior segment of the left cardinal vein. Figure 478 (p. 529) shows such a case, in which the hemiazygos vein empties into the left innominate vein via the left anterior cardinal. It may be inferred from this figure that the azygos vein cannot be identified roentgenologically and that at any rate its superior segment is probably lacking.

This complicated interplay between new formation and atrophy would seem to give ample scope for various kinds of malformations. Notwithstanding, vascular anomalies of any major importance in this region were relatively uncommon in our series. In addition to the case just mentioned, we observed a malformation of this kind in three other cases (e.g., Fig. 475, p. 526). It is seen that the azygos vein is greatly dilated, because it drains almost all of the lower part of the body. Presumably, the new formation of vessels between the subcardinal venous sinus and the liver had never taken place, and the prerequisite for the formation of the superior segment of the inferior vena cava was therefore lacking (410, 625). Consequently, the blood from the subcardinal venous sinus must continue to flow through the subcardinal and cardinal veins (the azygos, Figure 8, and hemiazygos, Figure 9). As may be inferred from Figure 8, the junction of the azygos and the hemiazygos is at a considerably more caudal level than normally (normally, it is at the level of the sixth to seventh thoracic vertebrae). Moreover, the inferior vena cava is lacking, and the blood from the lower part of the body is therefore drained chiefly into the superior vena cava via the azygos vein.

## 2. THE SINUS REGION

The *sinus venosus* originally denotes the junction of the great veins which return

the blood to the heart. It nevertheless undergoes such radical changes in shape and position during the course of development of the heart that its original appearance is entirely lost. In a 4 to 5 week embryo, a partial condensation has already taken place, by fusion of the cephalic parts of the omphalomesenteric veins (Fig. 10). The sinus venosus then forms a partly transverse vessel, which continues on either side into a limb directed backward and upward, the so called *horn of the sinus venosus* (526). The common cardinal vein of the corresponding side opens in the tip of this horn (Fig. 10). Owing to the expansion of the atrium, the rotation of the heart and the shift of the opening of the sinus to the right in the atrium, the sinus venosus forms, together with the cardinal veins, a figure reminiscent of a U.

The increasing growth of the inferior vena cava, as well as the transformation of the right anterior and common cardinal veins into the superior vena cava, result in rapid changes in the conditions in the sinus region. The blood from the left anterior cardinal vein is shunted through the left innominate vein to an increasing extent to the right side. This, in addition to the disappearance of the left vena revehens and the proximal part of the left umbilical vein, causes a decrease in the blood flow through the left anterior cardinal, the left common cardinal vein and the left horn of the sinus, and a reduction in their width (Fig. 10, E). From this stage onward, the rate of the aforementioned vessels differs. The left anterior cardinal vein atrophies almost entirely caudal to the origin of the left innominate vein, but may persist as a narrow, hollow strand of varying length (Fig. 3). The remains of the cardinal vein, which crosses the dorsal wall of the left atrium, is usually known as the *oblique vein of the left atrium* or the *vein of Marshall* (Figs. 3 and 10, F). In about the seventh to eighth embryonic week, small vessel branches are formed from both the heart and the left common cardinal vein, they assemble the blood from the heart itself (Fig. 10, E). Thereafter, the left common cardinal vein

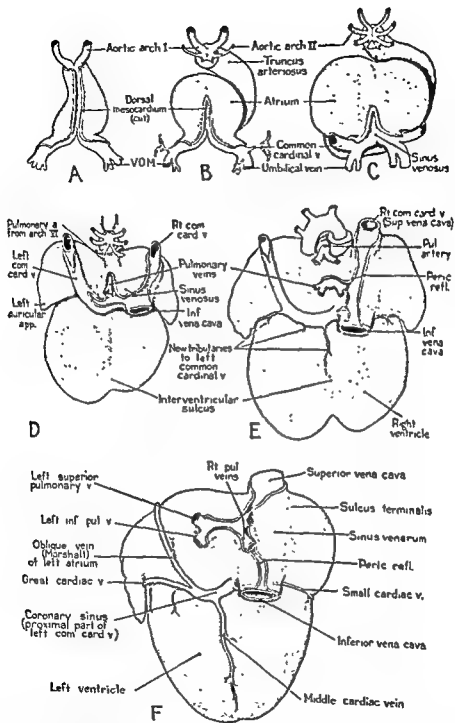

Fig 10 — Six stages in development of the heart, drawn in dorsal aspect to show changing relations of sinus venosus and great veins entering heart. A, embryo at  $2\frac{1}{2}$  weeks (8–10 somites). B, 3 weeks (12–14 somites). C,  $3\frac{1}{2}$  weeks (17–19 somites). D, 5 weeks (6–8 mm C-R); E, 8 weeks (embryos about 25 mm). F, 11 weeks (embryos about 60 mm). (From Patten, B. M., *Human Embryology* [New York: Blakiston Company, 1946])

and the left horn of the sinus venosus partake in the formation of the *coronary sinus* (Fig. 10, F). This may (90, 452, 483, 549) in rare cases open into both the right and the left atrium (Fig. 446, p. 488) or into the left atrium alone (44, 358, 483, 520) or communicate only with the left superior vena cava (419, 647).

In contrast to the left horn of the sinus venosus, the *right horn* increases successively in size, owing to the continuous in-

communication is, however, formed between this venous plexus and the left atrium. A new vessel, the *common pulmonary vein*, collecting blood by a tributary vein from each lung, is laid down in the midline (cf. Fig. 10, E and F). His (338) demonstrates the pulmonary vein as opening into the left part of the sinus venosus in an early stage in the human embryo. The opening is situated to the left of the common opening of the anterior and pos-

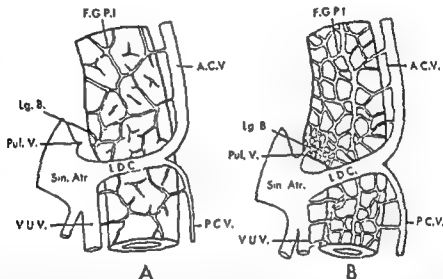

Fig. 11.—Diagrams illustrating formation and routes of drainage of the foregut plexus in the rat. A, 3 mm rat embryo, stage 1. The foregut plexus is not yet complete and is draining into the cardinal and vitelloumbilical veins. The cardiac part of the pulmonary vein is seen as an endothelial outgrowth from the dorsal part of the sinoatrial chamber and has not yet "tapped" the fore-

crease in the blood flow through the superior and inferior venae cavae. In the adult heart, this horn forms the *sinus venarum*.

### 3. THE PULMONARY VEINS

Concurrently with the growth, during the third to fourth embryonic weeks, of the pulmonary primordium, a *primary venous plexus* is developed, which drains the area for the lung buds (Fig. 11). It empties through a group of wider channels into the anterior cardinal veins (268). During subsequent embryonic development, a direct

terior cardinals (249, 580) and to the left of the valve of the sinus (106, 182, 338). The shift in position of the opening to its definitive site results from progression of this valve to the left to join the atrial septum. As early as the first half of the second embryonic month, this new venous trunk starts to undergo changes. The proximal part becomes widened into a funnel shape and is incorporated with the atrial wall. The dilatation continues successively far peripherally, until the entire vein has become fused with the atrial wall. The two tributary veins, the *pulmonary veins*, there-

by open directly into the left atrium. These veins undergo the same funnel-shaped dilatation as far as the first main bifurcation on both sides. They thus take part in the formation of the dorsal wall of the atrium (106, 182). According to Keith (378), it is highly probable that parts of the sinus venosus also contribute to formation of this wall (cf. p. 54, ontogenesis). When the process is complete, all four pulmonary veins open directly into the left atrium.

The course of development just described throws light on most of the developmental anomalies found in this vascular region. If

aforementioned pulmonary vein, the drainage takes place, in the majority of cases, through the left anterior cardinal vein (see also Chapter 15). An explanation is provided by the embryologic process. This cardinal vein empties either via the left innominate vein into the right anterior cardinal vein—superior vena cava—(Figs. 457 and 459, pp. 508 and 510) or the coronary sinus (Fig. 453, p. 500; Fig. 460, p. 511). In those cases in which communications have been found to the right pulmonary lobes only, or to single lobes on the left side, these veins have opened into

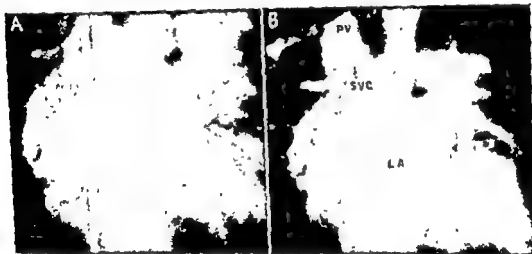

Fig. 12.—Incomplete anomalous venous return. Girl, aged 15 (E.I. 410918). The superior pulmonary vein on the right side (PV) opens into the superior vena cava (SVC). The volume of the left atrium (LA) is therefore reduced, and its upper right part is lacking.

the aforementioned common pulmonary vein does not develop at all, or develops abnormally, the blood from those parts of the venous plexus that are then not drained by this vein continues to empty into the cardinal veins, usually the anterior cardinals. Because of the increased blood flow arising in this way, there is dilatation of the cardinal vein or veins involved. If such a communication with the left anterior cardinal vein persists, the normally occurring atrophy of this vein does not appear to take place. Our material indicates that if no communication arises between the total plexus or its superior part—probably corresponding to the upper lobes—and the

the right anterior cardinal vein (Fig. 472, p. 523), the left subclavian artery (508, 547, 687), the vena porta (517), or the right atrium. Exceptions are, however, found (116, 222, 224, 529.)

It has not yet been elucidated whether the opening of one or several pulmonary veins directly into the right atrium is due to an abnormal position of the atrial septum or to anomalous formation of the pulmonary veins. Our observations indicate that these abnormal veins generally open into the sinus venarum or its vicinity. In our opinion, this gives reason to suspect that these pulmonary veins may be remains of the channels which drain the primary

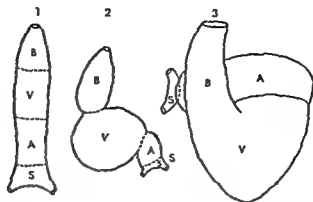

Fig. 13.—Early stages of development of the heart. A, atrium; B, bulbus cordis (conus); S, sinus venosus; V, ventricle. (From Pichon, *Nouveau traité de méd.* 10:2,601, 1933.)

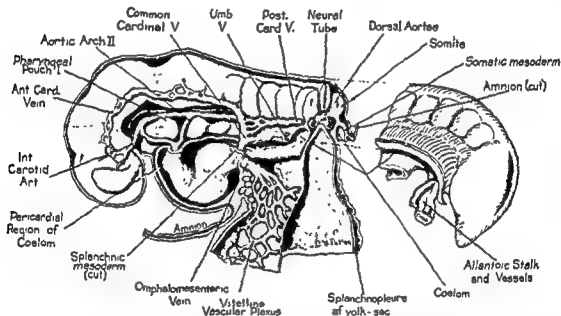

Fig. 14.—Schematized lateral dissection of human embryo of about 3 weeks to show continuity of pericardial portion of coelom with paired coelomic chambers of midbody region. (From Patten, B. M.: *Human Embryology* [New York: Blakiston Company, 1946] )

venous plexus and that they have been drawn into the right atrium in connection with the incorporation of the sinus venosus with the atrium.

The dorsal wall of the left atrium is formed for the greater part by the incorporated pulmonary veins. The volume of the atrium decreases if one or several of these veins does not achieve communication with the atrium, but empties elsewhere (Fig. 12 and Fig. 80, p. 78). In the former of these cases, the right superior pulmonary vein empties into the right anterior cardinal

vein. In the latter case, all the lobes of the lung are drained through the left anterior cardinal vein. Similar observations have been made by Edwards *et al.* (224), Didion (191), Stoeber (630), and others.

## B. DEVELOPMENT OF THE HEART

From two small groups of mesoblasts in the caudal part of the head-fold which at the end of the second embryonic week fuse in the midline into an elongated unpaired tube, a four-chambered organ, provided

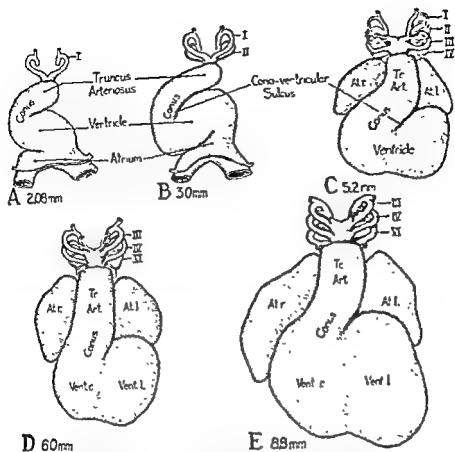

Fig 15.—Ventral views of human embryonic hearts to show bending of cardiac tube and establishing of regional divisions (From Kramer, *Am. J. Anat.* 71.313, 1942)

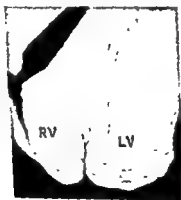

Fig. 16.—Notch at apex between left and right ventricles.



with valves, is developed in a relatively short space of time. It is capable of maintaining the circulation through two separate systems (101, 102, 181, 337, 526, 646).

The *truncus arteriosus* is given off from the cranial part of the aforementioned tube, and the great veins empty into its caudal part (Fig. 13). A factor which greatly contributes to the transformation of this tube

atrium and the sinus venosus (Fig. 13). During the formation of the cardiac loop, these grooves become deeper, and at the same time a new groove appears in the medial segment of the apical part of the ventricular loop (Fig. 15). This groove, which can sometimes be seen distinctly in the fully developed heart (Fig. 16), indicates the first division of the heart into a left and a right side. There is a concurrent marked

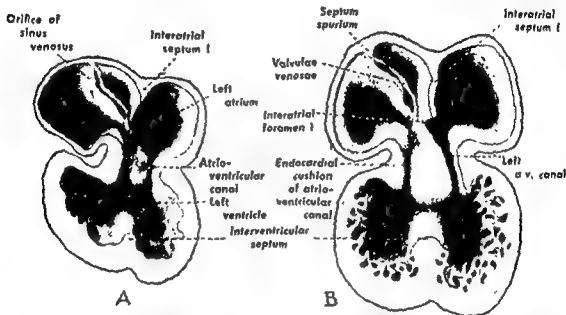

Fig. 17.—Semischematic drawings of inferior aspect of heart to show initial steps in its parti-

is its rapid increase in length. Owing to lack of space, it is at first bent sideways, but subsequently curves in a pronounced loop (Figs. 14 and 15). Since the cephalic part of the heart is stabilized by the truncus arteriosus and the caudal part by the great veins, the middle part undergoes the greatest changes in position.

Even at an early stage, small grooves appear on the external aspect of the heart tube, marking its four different sections: the *conus* (*bulbus cordis*), the *ventricle*, the

increase in the size of both the atrium and the ventricle. The atrium enlarges to such an extent that it bulges on either side of the truncus arteriosus and the conus. Development then proceeds rapidly, and at the end of the first embryonic month it is so far advanced that the final division of the heart into four chambers is discernible. From this stage onward, it is no longer possible to follow the development of the heart as a unit, but each of its parts must thereafter be dealt with separately.

# 1. THE ATRIA AND THE ATRIOVENTRICULAR CANAL

The actual division of the common atrium into two chambers takes place during the second fetal month. Complete separation does not, however, occur until after birth, when the placental circuit has been cut off and the pulmonary circulation has become stabilized. The internal separation

canal also starts to be divided into a right and a left portion (402). A local thickening of the embryonic connective tissue, the *endocardial cushions* (Figs. 17 and 18), is seen on both the dorsal and the ventral wall of the as yet common canal. These cushions increase rapidly in size and come in contact with each other about the seventh week. When they become fused, the atrioventricular canal is divided into two

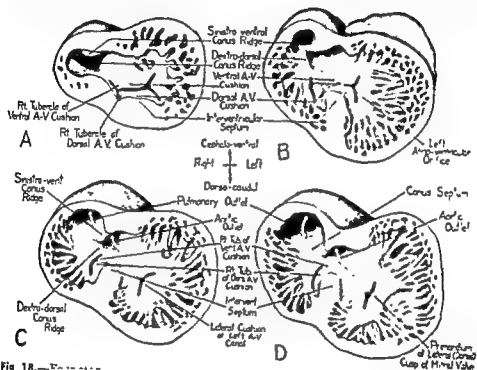

Fig 18.—

been cut off a  
A-V canal cus  
Kramer, Am.

of the two atria is effected by the growth of two septa, in view of the time of their appearance, they are known as the *septum primum* and the *septum secundum*. As early as the third to fourth embryonic week, the primordium of the septum primum is laid down as a crescentic ridge on the dorsocephalic part of the atrial wall (Fig. 17). The septum then grows downward, toward the atrioventricular canal

At about the same time as the septum primum is laid down, the atrioventricular

entirely separate halves. By the time this fusion is completed, the septum primum has grown to such an extent that it completely separates the two atria, except in a limited area immediately above the cushions, the *interatrial foramen primum* or *ostium primum* (Fig. 19). This foramen decreases successively in size and gradually disappears altogether. Before this occurs, an opening appears in the cephalic part of the septum primum—the *interatrial foramen secundum* (Fig. 19). It arises on

with valves, is developed in a relatively short space of time. It is capable of maintaining the circulation through two separate systems (101, 102, 181, 337, 526, 646).

The *truncus arteriosus* is given off from the cranial part of the aforementioned tube, and the great veins empty into its caudal part (Fig. 13). A factor which greatly contributes to the transformation of this tube

atrium and the *sinus venosus* (Fig. 13). During the formation of the cardiac loop, these grooves become deeper, and at the same time a new groove appears in the medial segment of the apical part of the ventricular loop (Fig. 15). This groove, which can sometimes be seen distinctly in the fully developed heart (Fig. 16), indicates the first division of the heart into a left and a right side. There is a concurrent marked

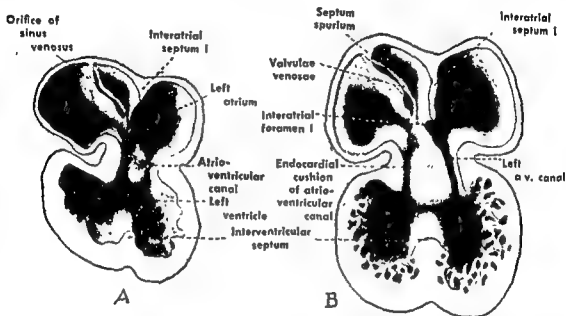

Fig. 17.—Semischematic drawings of inferior aspect of heart to show initial steps in its partitioning. A, cardiac septa represented at stage reached in human embryos early in fifth week. Note especially the primary relations of interatrial septum primum. Based on original reconstructions of the heart of a 3.7 mm pig embryo, and on Tandler's reconstructions of corresponding stages of the human heart. B, cardiac septa as they appear in human embryos in the sixth week. Note re-

is its rapid increase in length. Owing to lack of space, it is at first bent sideways, but subsequently curves in a pronounced loop (Figs. 14 and 15). Since the cephalic part of the heart is stabilized by the *truncus arteriosus* and the caudal part by the great veins, the middle part undergoes the greatest changes in position.

Even at an early stage, small grooves appear on the external aspect of the heart tube, marking its four different sections. the *conus* (*bulbus cordis*), the *ventricle*, the

increase in the size of both the atrium and the ventricle. The atrium enlarges to such an extent that it bulges on either side of the *truncus arteriosus* and the *conus*. Development then proceeds rapidly, and at the end of the first embryonic month it is so far advanced that the final division of the heart into four chambers is discernible. From this stage onward, it is no longer possible to follow the development of the heart as a unit, but each of its parts must thereafter be dealt with separately.

# 1. THE ATRIA AND THE ATRIOVENTRICULAR CANAL

The actual division of the common atrium into two chambers takes place during the second fetal month. Complete separation does not, however, occur until after birth, when the placental circuit has been cut off and the pulmonary circulation has become stabilized. The internal separation

canal also starts to be divided into a right and a left portion (402). A local thickening of the embryonic connective tissue, the *endocardial cushions* (Figs. 17 and 18), is seen on both the dorsal and the ventral wall of the as yet common canal. These cushions increase rapidly in size and come in contact with each other about the seventh week. When they become fused, the atrioventricular canal is divided into two

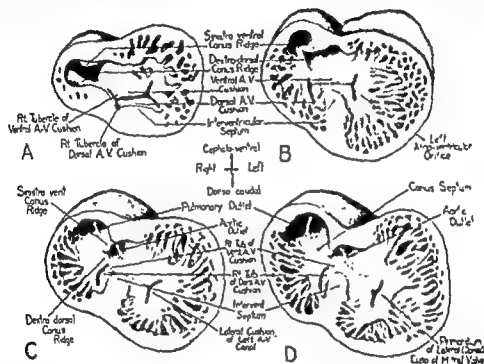

Fig 18 —Four stages in partitioning of atrioventricular canal. The A-V canal has been cut off. Kramer, Am

of the two atria is effected by the growth of two septa, in view of the time of their appearance, they are known as the *septum primum* and the *septum secundum*. As early as the third to fourth embryonic week, the primordium of the *septum primum* is laid down as a crescentic ridge on the dorsocephalic part of the atrial wall (Fig. 17). The septum then grows downward, toward the atrioventricular canal

At about the same time as the *septum primum* is laid down, the atrioventricular

entirely separate halves. By the time this fusion is completed, the *septum primum* has grown to such an extent that it completely separates the two atria, except in a limited area immediately above the cushions, the *interatrial foramen primum* or *ostium primum* (Fig. 19). This foramen decreases successively in size and gradually disappears altogether. Before this occurs, an opening appears in the cephalic part of the *septum primum*—the *interatrial foramen secundum* (Fig. 19). It arises on

with valves, is developed in a relatively short space of time. It is capable of maintaining the circulation through two separate systems (101, 102, 181, 337, 526, 646).

The *truncus arteriosus* is given off from the cranial part of the aforementioned tube, and the great veins empty into its caudal part (Fig. 13). A factor which greatly contributes to the transformation of this tube

atrium and the *sinus venosus* (Fig. 13). During the formation of the cardiac loop, these *grooves* become deeper, and at the same time a new groove appears in the medial segment of the *apical part* of the ventricular loop (Fig. 15). This groove, which can sometimes be seen distinctly in the fully developed heart (Fig. 16), indicates the first division of the heart into a left and a right side. There is a concurrent marked

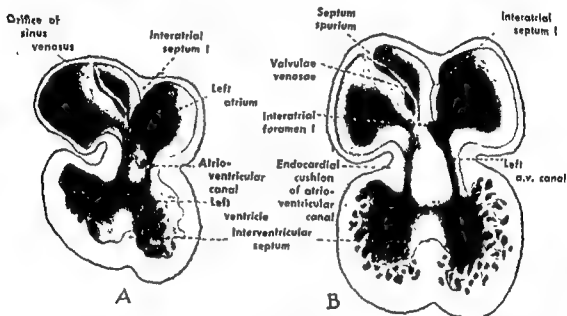

Fig. 17.—Semischematic drawings of inferior aspect of heart to show initial steps in its partitioning. A, cardiac septa represented at stage reached in human embryos early in fifth week. Note especially the primary relations of interatrial septum primum. Based on original reconstructions of the heart of a 3.7 mm pig embryo, and on Tandler's reconstructions of corresponding stages of the human heart. B, cardiac septa as they appear in human embryos in the sixth week. Note restriction of interatrial foramen primum by growth of interatrial septum primum. Based on original reconstructions of the heart of 6 mm pig embryo, on Born's reconstructions of rabbit heart and on Tandler's reconstructions of corresponding stages of the human heart (From Patten, B. M. *Human Embryology* [New York: Blakiston Company, 1946]).

is its rapid increase in length. Owing to lack of space, it is at first bent sideways, but subsequently curves in a pronounced loop (Figs 14 and 15). Since the cephalic part of the heart is stabilized by the *truncus arteriosus* and the caudal part by the great veins, the middle part undergoes the greatest changes in position.

Even at an early stage, small grooves appear on the external aspect of the heart tube, marking its four different sections: the *conus* (*bulbus cordis*), the *ventricle*, the

*increase in the size of both the atrium and the ventricle*. The atrium enlarges to such an extent that it bulges on either side of the *truncus arteriosus* and the *conus*. Development then proceeds rapidly, and at the end of the first embryonic month it is so far advanced that the final division of the heart into four chambers is discernible. From this stage onward, it is no longer possible to follow the development of the heart as a unit, but each of its parts must thereafter be dealt with separately.

grounds of resorption of a limited area of the septum. This opening enlarges and, owing to the concomitant growth of the septum primum, is displaced somewhat laterally and caudally (102). It forms the so-called *primitive foramen ovale*. Such an

being incorporated with the foramen secundum (521) (Figs. 20 and 378, p. 410). If these openings lie directly opposite the foramen ovale in the septum secundum, they create the possibility of an interatrial shunt postnatally.

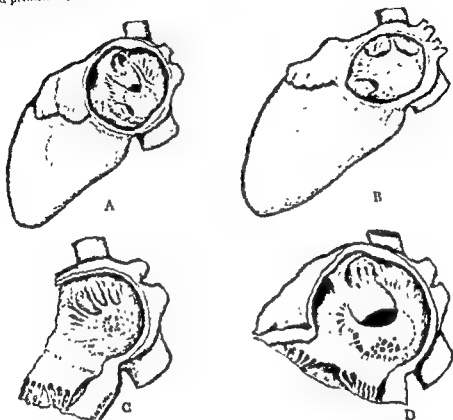

Fig. 20.—Various types of defects in valvular mechanism of foramen ovale which prevent its closure. A, defect due to over-resorption of septum primum (stillborn, autopsy 176,204). B, defect due to congenital absence of septum secundum. C, defect due to congenital absence of septum primum. D, defect due to congenital absence of septum secundum.

atrial communication is necessary as long as the fetal circulation exists. The resorption of the septum primum usually starts in the form of small perforations, which gradually become confluent to form a single large opening, cephalo-laterally in the septum. Similar small perforations may occasionally appear at other points in the septum and persist without

About simultaneously with the development of the interatrial foramen secundum, a new septum, the *septum secundum*, starts to be formed beside and directly to the right of the septum primum (Fig. 19). Like the septum primum, it is crescentic and sweeps downward and parallel to it like a curtain, toward the opening of the inferior vena cava (434). As the septum



grounds of resorption of a limited area of the septum. This opening enlarges and, owing to the concomitant growth of the septum primum, is displaced somewhat laterally and caudally (102). It forms the so-called primitive *foramen ovale*. Such an

being incorporated with the foramen secundum (524) (Figs. 20 and 378, p. 410). If these openings lie directly opposite the foramen ovale in the septum secundum, they create the possibility of an interatrial shunt postnately.

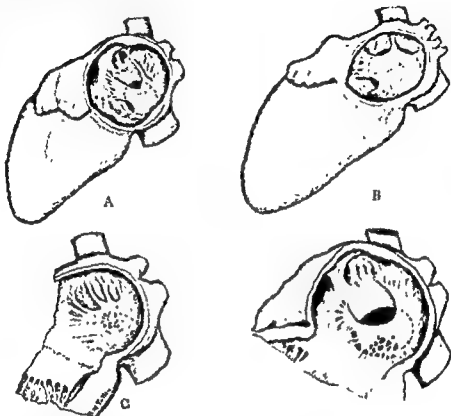

Fig. 20.—Various types of defects in valvular closure. A, defect due to over-resorption of septum (Inst., Vienna). B, defect due to underdevelopment of large foramen ovale (female, lived 16 hours, autopsy). C, resorption in abnormal locations (male, Inst., Vienna). D, extensive valvular defect involving the annular factors (specimen 4093, Rokitsky Museum, died about 5 months) (From Patten, *Am. J. Path.* 14, 135).

interatrial communication is necessary as long as the fetal circulation exists.

The resorption of the septum primum usually starts in the form of small perforations, which gradually become confluent and form a single large opening, cephalocaudally in the septum. Similar small perforations may occasionally appear at other places in the septum and persist without

consequence.

As the fetal circulation starts, the interatrial communication is like a shunt, and like a



with valves, is developed in a relatively short space of time. It is capable of maintaining the circulation through two separate systems (101, 102, 181, 337, 526, 646).

The *truncus arteriosus* is given off from the cranial part of the aforementioned tube, and the great veins empty into its caudal part (Fig. 13). A factor which greatly contributes to the transformation of this tube

atrium and the *sinus venosus* (Fig. 13). During the formation of the cardiac loop, these *grooves* become deeper, and at the same time a new groove appears in the medial segment of the *apical part* of the ventricular loop (Fig. 15). This groove, which can sometimes be seen distinctly in the fully developed heart (Fig. 16), indicates the first division of the heart into a left and a right side. There is a concurrent marked

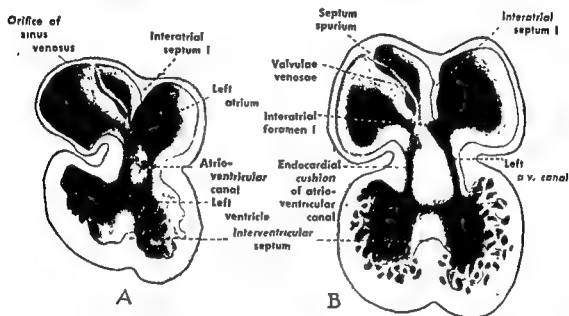

Fig. 17.—Semischematic drawings of inferior aspect of heart to show initial steps in its partitioning. A. cardiac septa represented at stage reached in human embryos early in fifth week. Note

is its rapid increase in length. Owing to lack of space, it is at first bent sideways, but subsequently curves in a pronounced loop (Figs 14 and 15). Since the cephalic part of the heart is stabilized by the *truncus arteriosus* and the caudal part by the great veins, the middle part undergoes the greatest changes in position.

Even at an early stage, small grooves appear on the external aspect of the heart tube, marking its four different sections. the *conus* (*bulbus cordis*), the *ventricle*, the

increase in the size of both the atrium and the ventricle. The atrium enlarges to such an extent that it bulges on either side of the *truncus arteriosus* and the *conus*. Development then proceeds rapidly, and at the end of the first embryonic month it is so far advanced that the final division of the heart into four chambers is discernible. From this stage onward, it is no longer possible to follow the development of the heart as a unit, but each of its parts must thereafter be dealt with separately.

# 1. THE ATRIA AND THE ATRIOVENTRICULAR CANAL

The actual division of the common atrioventricular canal into two chambers takes place during the second fetal month. Complete separation does not, however, occur until after birth, when the placental circuit has been cut off and the pulmonary circulation has become stabilized. The internal separation

canal also starts to be divided into a right and a left portion (402). A local thickening of the embryonic connective tissue, the endocardial cushions (Figs. 17 and 18), is seen on both the dorsal and the ventral wall of the as yet common canal. These cushions increase rapidly in size and come in contact with each other about the seventh week. When they become fused, the atrioventricular canal is divided into two

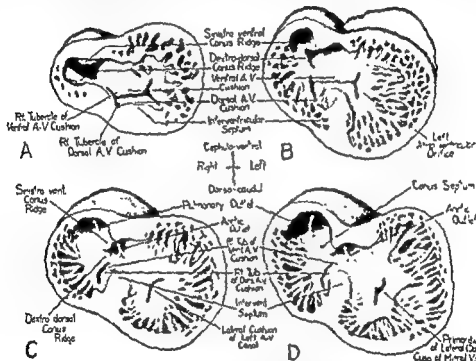

Fig. 18.—Four stages in partitioning of atrioventricular canal. The apex of the ventricle has been cut off and the heart is viewed from below. In this aspect, the relations of conus ridges to A-V canal cushions and to upper part of interventricular septum are especially instructive. (From Kramer, *Am J Anat.* 71: 343, 1942.)

of the two atria is effected by the growth of two septa, in view of the time of their appearance, they are known as the *septum primum* and the *septum secundum*. As early as the third to fourth embryonic week, the primordium of the septum primum is laid down as a crescentic ridge on the dorsocephalic part of the atrial wall (Fig. 17). The septum then grows downward, toward the atrioventricular canal.

At about the same time as the septum primum is laid down, the atrioventricular

entirely separate halves. By the time this fusion is completed, the septum primum has grown to such an extent that it completely separates the two atria, except in a limited area immediately above the cushions, the interatrial foramen primum or ostium primum (Fig. 19). This foramen decreases successively in size and gradually disappears altogether. Before this occurs, an opening appears in the cephalic part of the septum primum—the interatrial foramen secundum (Fig. 19). It arises on

with valves, is developed in a relatively short space of time. It is capable of maintaining the circulation through two separate systems (101, 102, 181, 337, 526, 646).

The *truncus arteriosus* is given off from the cranial part of the aforementioned tube, and the great veins empty into its caudal part (Fig. 13). A factor which greatly contributes to the transformation of this tube

atrium and the *sinus venosus* (Fig. 13). During the formation of the cardiac loop, these grooves become deeper, and at the same time a new groove appears in the medial segment of the apical part of the ventricular loop (Fig. 15). This groove, which can sometimes be seen distinctly in the fully developed heart (Fig. 16), indicates the first division of the heart into a left and a right side. There is a concurrent marked



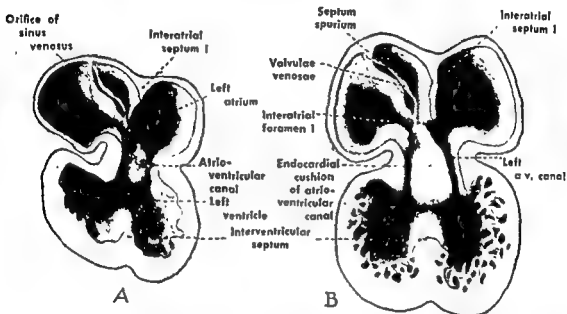

of the heart of a 3.7 mm pig embryo, and on the human heart. B, cardiac septa as they ap-

is its rapid increase in length. Owing to lack of space, it is at first bent sideways, but subsequently curves in a pronounced loop (Figs 14 and 15). Since the cephalic part of the heart is stabilized by the truncus arteriosus and the caudal part by the great veins, the middle part undergoes the greatest changes in position.

Even at an early stage, small grooves appear on the external aspect of the heart tube, marking its four different sections the *conus* (*bulbus cordis*), the *ventricle*, the

increase in the size of both the atrium and the ventricle. The atrium enlarges to such an extent that it bulges on either side of the truncus arteriosus and the conus. Development then proceeds rapidly, and at the end of the first embryonic month it is so far advanced that the final division of the heart into four chambers is discernible. From this stage onward, it is no longer possible to follow the development of the heart as a unit, but each of its parts must thereafter be dealt with separately.

### 1. THE ATRIA AND THE ATRIOVENTRICULAR CANAL

The actual division of the common atrium into two chambers takes place during the second fetal month. Complete separation does not, however, occur until after birth, when the placental circuit has been cut off and the pulmonary circulation has become stabilized. The internal separation

canal also starts to be divided into a right and a left portion (402). A local thickening of the embryonic connective tissue, the *endocardial cushions* (Figs. 17 and 18), is seen on both the dorsal and the ventral wall of the as yet *common canal*. These cushions increase rapidly in size and come in contact with each other about the seventh week. When they become fused, the atrioventricular canal is divided into two

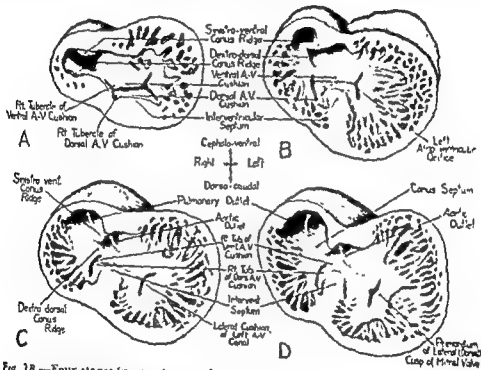

Fig. 18—Four stages in partitioning of atrioventricular canal. The heart has been cut off and the heart is viewed from the front. The diagram shows the development of the A-V canal cushions and to upper part of the heart. (Kramer, *Am. J. Anat.* 71: 343, 1942.)

of the two atria is effected by the growth of two septa; in view of the time of their appearance, they are known as the *septum primum* and the *septum secundum*. As early as the third to fourth embryonic week, the primordium of the *septum primum* is laid down as a crescentic ridge on the dorsocephalic part of the atrial wall. This ridge is the

At about the same time as the *septum primum* is laid down, the *atrioventricular*

entirely separate halves. By the time this fusion is completed, the *septum primum* has grown to such an extent that it completely separates the two atria, except in a limited area immediately above the cushions, the *interatrial foramen primum* or *ostium primum* (Fig. 19). This foramen decreases successively in size and gradually disappears altogether. Before this occurs, an opening appears in the cephalic part of the *septum primum*—the *interatrial foramen secundum* (Fig. 19). It arises on

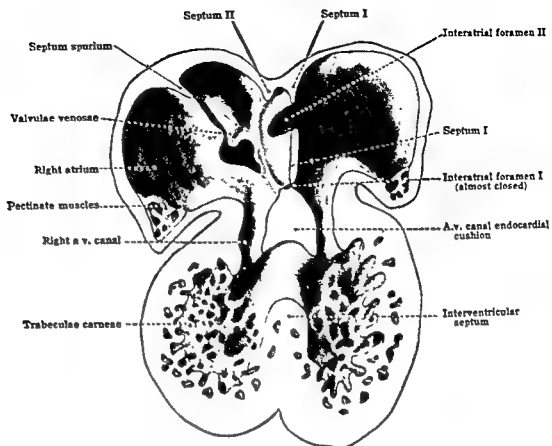

Fig. 19.—Semischematic drawing of interior of heart to show start of interatrial septum.

(Blakiston Company, 1946).)

the grounds of resorption of a limited area of the septum. This opening enlarges and, owing to the concomitant growth of the septum primum, is displaced somewhat ventrally and caudally (102). It forms the so-called *primitive foramen ovale*. Such an

being incorporated with the foramen secundum (521) (Figs. 20 and 378, p. 410). If these openings lie directly opposite the foramen ovale in the septum secundum, they create the possibility of an interatrial shunt postnatally.

Fig. 20.—Various types of defects in valvular mechanism of foramen ovale which prevent

interatrial communication is necessary as long as the fetal circulation exists.

The resorption of the septum primum usually starts in the form of small perforations, which gradually become confluent and form a single large opening, cephalodorsally in the septum. Similar small perforations may occasionally appear at other sites in the septum and persist without

About simultaneously with the development of the interatrial foramen secundum a new septum, the *septum secundum* starts to be formed beside and directly to the right of the septum primum (Fig. 19). Like the septum primum, it is crescentic and sweeps downward and parallel to the right atrium, toward the opening of the inferior vena cava (434). As the septum

secundum, which is considerably thicker than the septum primum, approaches the entry of the inferior vena cava, its growth decreases and ceases entirely before reaching this opening. Here it leaves a characteristic oval gap, the *foramen ovale*, which has a thickened superior border, the *limbus fossae ovalis* (Fig. 21). The direction of the foramen ovale is such that the greater part of the blood flow from the inferior vena cava is routed directly into the left atrium. The position of the foramen ovale does not correspond to the position of the afore-

atrial septum (Figs. 23 and 24). There is a wide range of variation in the time for final closure of the foramen ovale (577). Closure before 3 months of age is unusual, and, according to Patten (523), it commonly occurs in the last third of the first postnatal year. In 20 to 25 per cent of all individuals (312, 391 (in 33 per cent), the fibrous fusion is never complete (Fig. 25).

Like the septum primum, the septum secundum grows downward and fuses with the cushions of the atrioventricular canal. Patten (527) has stated that if the cush-

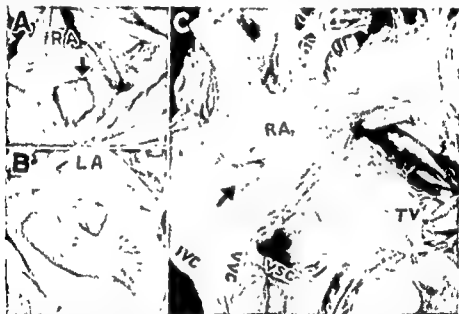

Fig. 21.—Closed foramen ovale A, from right atrium (the limbus fossae ovalis is prominent); B, from left atrium, C, very conspicuous limbus. IVC, inferior vena cava, LA and RA, left and right atria; TV, tricuspid valve; VSC, valvula sinus coronarii, VVC, valvula venae cavae, arrow in A points to limbus fossae ovalis, arrow in C points to foramen ovale

mentioned foramen secundum, it lies caudally and dorsally to it. It is therefore entirely covered by the thin septum primum (528) (Fig. 22)

Since no fusion takes place between the septa in the limbus region, the septum secundum acts as a one-way valve (Fig. 22). When the fetal circulation ceases, the function of the valve ends and the process of closure of the foramen ovale can start. The connective tissue of the valve then begins to proliferate, and when this process is optimal, an adhesion of the valve takes place, so that it becomes an integral part of the

ions fail to fuse, both the septum primum and septum secundum tend to be underdeveloped in this region. An opening at the site at which they should fuse with the cushions then persists (Fig. 26) and is commonly called a *persistent interatrial foramen primum*.

According to Pfennig (536) and Faber (246), among others, the septum primum or secundum may be laid down at an abnormal site in the atrium. The two septa then run entirely or partly separate from each other, and a *third atrium* is delimited between them. A *third atrium* may also



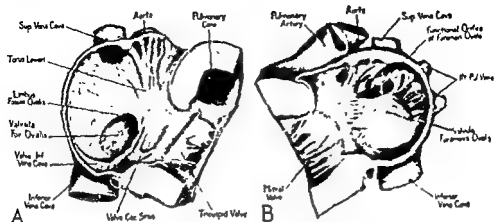

the functional orifice is considerably smaller than the oval opening in the septum secundum  
 (From Patten, Sommerfield and Paff, Anat. Rec. 44:165, 1929 )



secundum, which is considerably thicker than the septum primum, approaches the entry of the inferior vena cava, its growth decreases and ceases entirely before reaching this opening. Here it leaves a characteristic oval gap, the *foramen ovale*, which has a thickened superior border, the *limbus fossae ovalis* (Fig. 21). The direction of the foramen ovale is such that the greater part of the blood flow from the inferior vena cava is routed directly into the left atrium. The position of the foramen ovale does not correspond to the position of the afore-

atrial septum (Figs. 23 and 24). There is a wide range of variation in the time for final closure of the foramen ovale (577). Closure before 3 months of age is unusual, and, according to Patten (523), it commonly occurs in the last third of the first postnatal year. In 20 to 25 per cent of all individuals (312, 391 (in 33 per cent), the fibrous fusion is never complete (Fig. 25).

Like the septum primum, the septum secundum grows downward and fuses with the cushions of the atrioventricular canal. Patten (527) has stated that if the cush-

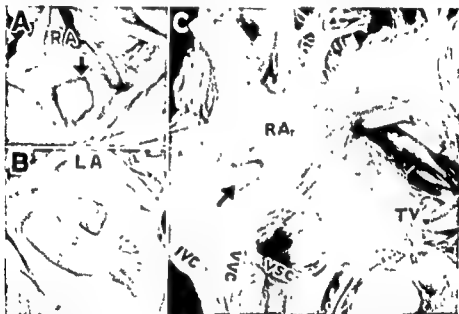

Fig. 21.—Closed foramen ovale. A, from right atrium (the limbus fossae ovalis is prominent); B, from left atrium, C, very conspicuous limbus IVC, inferior vena cava, LA and RA, left and right atria, TV, tricuspid valve; VSC, valvula sinus coronari, VVC, valvula venae cavae, arrow in A points to limbus fossae ovalis, arrow in C points to foramen ovale

mentioned foramen secundum; it lies caudally and dorsally to it. It is therefore entirely covered by the thin septum primum (528) (Fig. 22).

Since no fusion takes place between the septa in the limbus region, the septum secundum acts as a one-way valve (Fig. 22). When the fetal circulation ceases, the function of the valve ends and the process of closure of the foramen ovale can start. The connective tissue of the valve then begins to proliferate, and when this process is optimal, an adhesion of the valve takes place, so that it becomes an integral part of the

ions fail to fuse, both the septum primum and septum secundum tend to be underdeveloped in this region. An opening at the site at which they should fuse with the cushions then persists (Fig. 26) and is commonly called a *persistent interatrial foramen primum*.

According to Pfenning (536) and Faber (246), among others, the septum primum or secundum may be laid down at an abnormal site in the atrium. The two septa then run entirely or partly separate from each other, and a *third atrium* is delimited between them. A third atrium may also



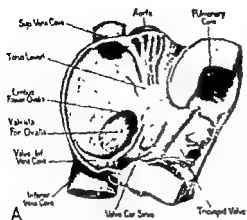

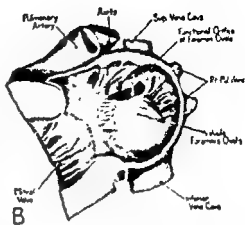

A

B

Diagram A shows the anterior view of the heart, and Diagram B shows the posterior view. The labels indicate the major vessels and valves of the heart, including the Sup Vena Cava, Aorta, Pulmonary Cava, Torus Lunari, Embryonic Foramen Ovale, Valvula For Ovale, Valve Inf Vena Cava, Inferior Vena Cava, Valve Cor Trius, Tricuspid Valve, Pulmonary Artery, Functional Ovale at Foramen Ovale, Rt. P. J. done, Embryonic Foramen Ovale, Inferior Vena Cava, and Mitral Valve.

secundum, which is considerably thicker than the septum primum, approaches the entry of the inferior vena cava, its growth decreases and ceases entirely before reaching this opening. Here it leaves a characteristic oval gap, the *foramen ovale*, which has a thickened superior border, the *limbus fossae ovalis* (Fig. 21). The direction of the foramen ovale is such that the greater part of the blood flow from the inferior vena cava is routed directly into the left atrium. The position of the foramen ovale does not correspond to the position of the afore-

atrial septum (Figs. 23 and 24). There is a wide range of variation in the time for final closure of the foramen ovale (577). Closure before 3 months of age is unusual, and, according to Patten (523), it commonly occurs in the last third of the first postnatal year. In 20 to 25 per cent of all individuals (312, 391 (in 33 per cent), the *fibrous fusion is never complete* (Fig. 25).

Like the septum primum, the septum secundum grows downward and fuses with the cushions of the atrioventricular canal. Patten (527) has stated that if the cush-

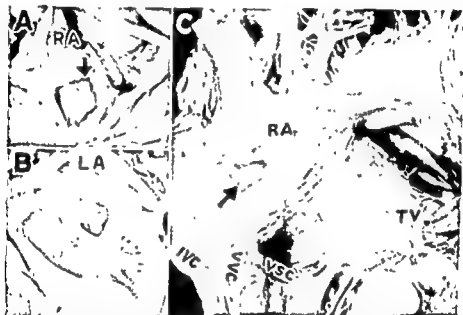

Fig. 21.—Closed foramen ovale A, from right atrium (the limbus fossae ovalis is prominent); B, from left atrium, C, very conspicuous limbus. IVC, inferior vena cava, LA and RA, left and right atria, TV, tricuspid valve, VSC, valvula sinus coronarii; VVC, valvula venae cavae; arrow in A points to limbus fossae ovalis, arrow in C points to foramen ovale.

mentioned foramen secundum, it lies caudally and dorsally to it. It is therefore entirely covered by the thin septum primum (528) (Fig. 22).

Since no fusion takes place between the septa in the limbus region, the septum secundum acts as a one-way valve (Fig. 22). When the fetal circulation ceases, the function of the valve ends and the process of closure of the foramen ovale can start. The connective tissue of the valve then begins to proliferate, and when this process is optimal, an adhesion of the valve takes place, so that it becomes an integral part of the

ions fail to fuse, both the septum primum and septum secundum tend to be underdeveloped in this region. An opening at the site at which they should fuse with the cushions then persists (Fig. 26) and is commonly called a *persistent interatrial foramen primum*.

According to Pfenning (536) and Faber (246), among others, the septum primum or secundum may be laid down at an abnormal site in the atrium. The two septa then run entirely or partly separate from each other, and a *third atrium* is delimited between them. A third atrium may also

Fig. 24.—Residual state after the proliferative process in closure of the foramen ovale. LA, left atrium.





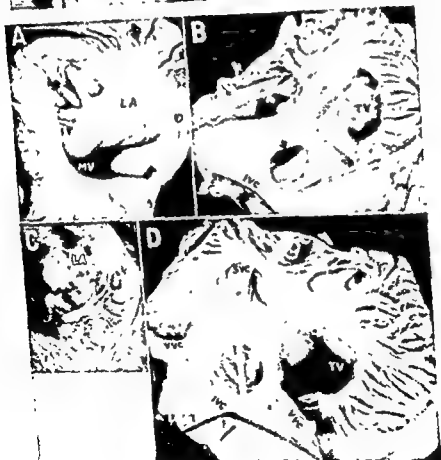

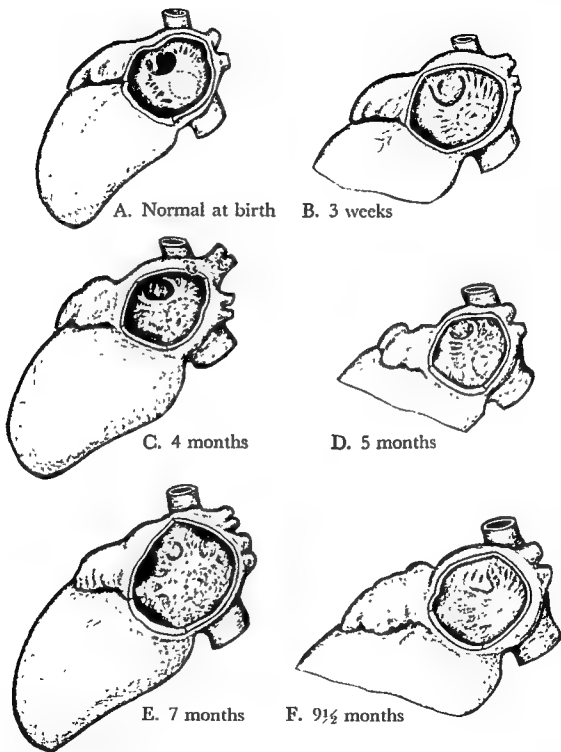

**Fig. 23.**—Drawings of hearts with left atrium opened to show gross changes in valvula during period of closure of foramen ovale (From Patten, *Am J Anat* 48 19, 1931 )

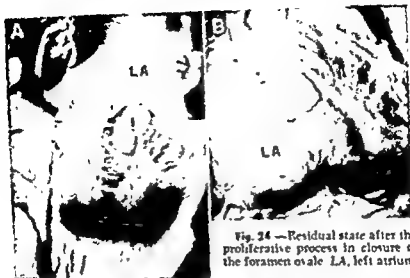

Fig. 24 —Residual state after the proliferative process in closure of the foramen ovale LA, left atrium

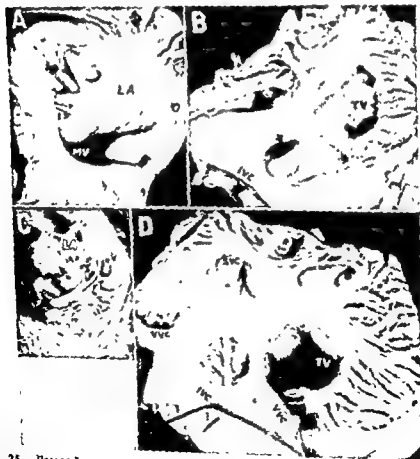

Fig. 25.—Patent foramen ovale. A and C, left atrium. probe in the foramen ovale. B and D, right atrium. In B, the probe is in the foramen ovale.



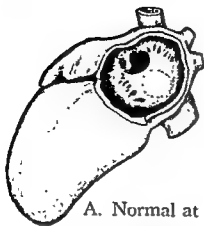

A. Normal at birth



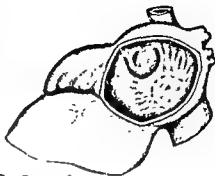

B. 3 weeks



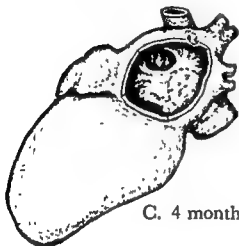

C. 4 months



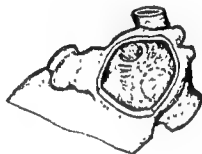

D. 5 months

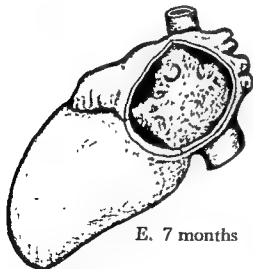

E. 7 months



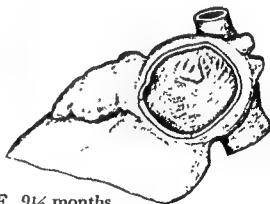

F. 9½ months

Fig. 23.—Drawings of hearts with left atrium opened to show gross changes in valvula during period of closure of foramen ovale (From Patten, *Am J Anat.* 48 19, 1931 )



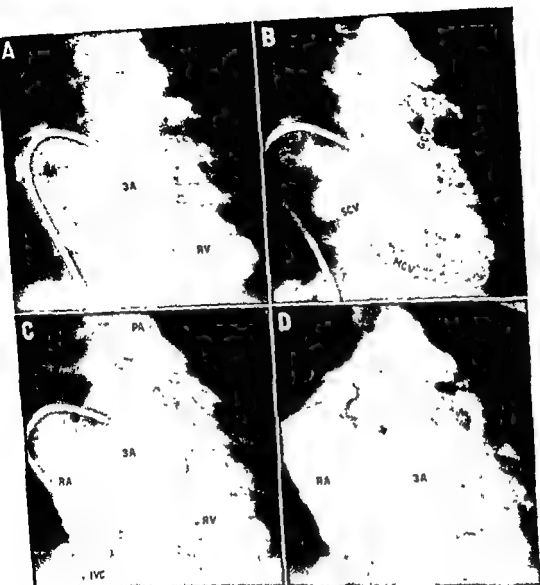

IVC, inferior vena cava, MCV, middle cardiac vein, PA, pulmonary artery, RA, right atrium, RV, right ventricle (*continued*)



arise as a result of other anomalous septal formations. Opinions differ greatly with regard to their pathogenesis. Depending on the position of the abnormal septum, different groups of veins open into the third atrium (211, 257, 522, 531, 606). The most common variant is a division of the left

differs appreciably from the normal course.

A pouchlike dilatation of the proximal parts of one or several pulmonary veins (Fig. 28), reminiscent of a third atrium, is sometimes seen. This dilatation usually arises on the basis of constriction of the orifice (224).

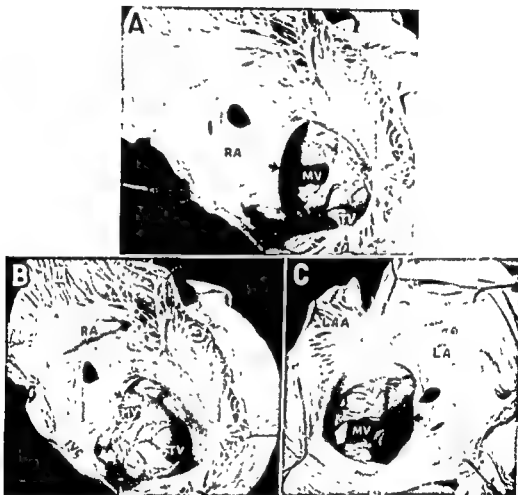

Fig. 26.—Persistent interatrial foramen primum, underdevelopment of septum secundum, with patent foramen ovale and resorption at an abnormal site in the septum primum. IVC, inferior vena cava; LA and RA, left and right atria, MV, mitral valve, TV, tricuspid valve, arrow points to foramen primum, LAA, left auricular appendage.

atrium into two parts, *double left atrium* (222, 430, 535, 630, 672), with a varying number of pulmonary veins emptying into the respective halves. A similar division of the right atrium is occasionally found (Fig 27). Here, a third atrium—into which an abnormally situated coronary sinus opens—is seen between the right and the left atrium. It may be inferred from Figure 27 that the course of the cardiac veins also

Concurrently with the beginning development of the septum primum and the endocardial cushions of the atrioventricular canal, the *sinus venosus* is shifted from the midline, so that it opens entirely into the future right atrium, to the right of the newly formed atrial septum (Fig 19). The orifice of the sinus venosus is guarded by two well developed valves, the *right and left venous valves* (Figs. 29 and 30). At



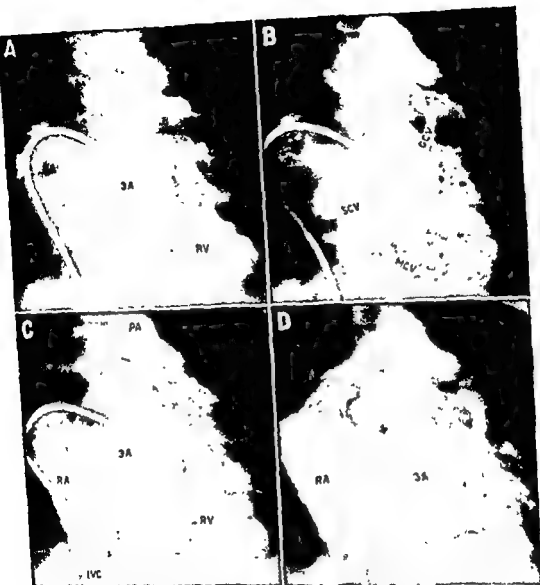

Fig 27.—Infundibular pulmonary stenosis. Boy, aged 6 (KD 470602). During injection, the tip of the catheter recoils from right ventricle into the right atrium. The jet of contrast medium is then directed to the left, and filling is obtained of a fairly sharply delimited cavity lying between

right ventricle (continued)

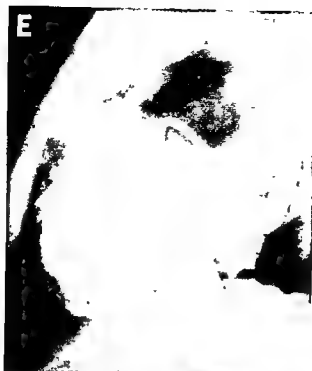

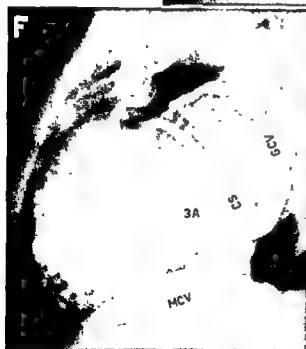

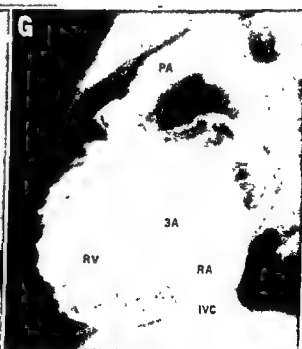

Fig 27 (cont.)



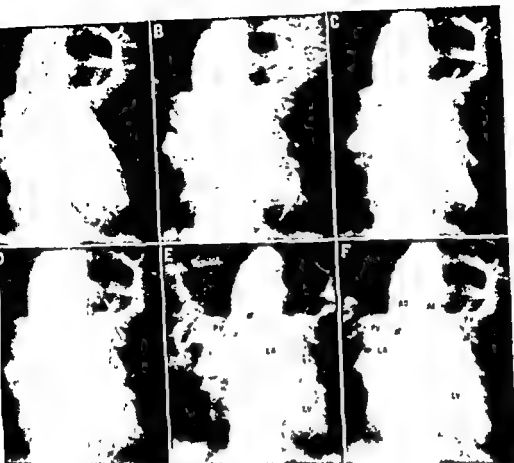

Fig. 28 —Abnormal venous return. Boy, aged 8 (A R. 470325). Septum seen (arrow in E) bulging into the lumen at the level of the opening of the right superior pulmonary vein (arrows in F). AO and Ad, ascending and descending aortae, LA, left atrium, LV, left ventricle, PV, pulmonary vein.



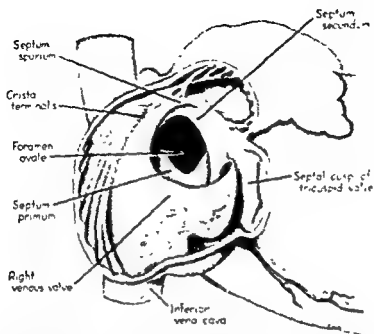

Fig 30a.—Dextral view of heart of a 31.5 mm embryo, with the right atrium opened. The lower part of the right venous valve shows local areas of resorption. (From Licata, *Am. J. Anat.* 73, 1954 )



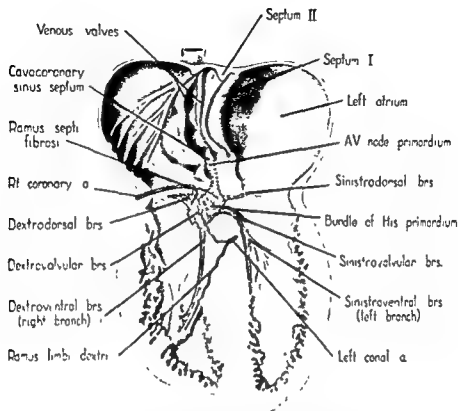

**Fig. 29.**—Semischematic diagram to show the branches of the coronary arteries supplying the bundle of His and its main branches. The positional relation of the venous valves to the atrial septum is clearly evident. The illustration was drawn as if the composite mass of endocardial tissue which occludes the interventricular foramen had been completely removed to expose the bundle of His (From Licata, *Am. J. Anat.* 94:73, 1954)

the cephalic end they are continuous with a powerful, ridgelike fold, the *septum spurium* (Fig. 19), which takes its origin from the cephalic wall of the atrium (434, 510). According to Schmidt (580), the right valve attains a considerable size in the third fetal month. Because of its position, in front of the orifices of the superior and inferior venae cavae, it helps to direct the blood from these vessels into the proper chamber of the heart. The *septum spurium*,

and leave a network of bands, Chiari's net (Fig. 31), attached to the *crista terminalis* and the margins of the *eustachian* and *thebesian* valves.

A defect which, cephalad, lacks a complete margin (see p. 34) is sometimes found high up in the atrial septum, just below the superior vena cava. The embryologic development of this defect is not yet fully elucidated. According to Hoss (568) there is good evidence from a consideration



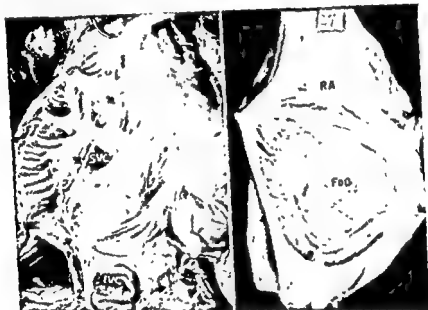

Fig 31 (left) — Chiari's net, which extends from the region above the superior vena cava (SVC) to the inferior vena cava (IVC)

Fig 32 (right) — Beside the margin of the closed foramen ovale are narrow strands and bands, presumably remnants of the left valve of the sinus venosus. FoO, fossa ovalis, RA, right atrium.

as well as the right and left venous valves, gradually undergo considerable resorption, but the two first-mentioned are not entirely resorbed. In the adult, the persistent part of the *septum spurium* is represented by the *crista terminalis* (Figs 65 and 66, pp. 65 and 66). The remains of the right venous valve from the *eustachian* valve of the inferior vena cava and the *thebesian* valve of the coronary sinus (Figs 73 and 74, p. 73). Occasionally (312) in 3.2 per cent of all cases, the *septum spurium* and venous valves are resorbed to a lesser degree

of the embryology that it results from a developmental defect of the sinus venosus. Hudson (350) explains the defect as a persistence of the vestibule of the sinus venosus. In the ordinary course of events, this sinus is absorbed into the posterior wall of the right atrium. According to Keith (378), in the fetal stage an extension is found laterally behind the left atrium, as the vestibule of the sinus venosus, into which the pulmonary veins empty.

In man, this extension toward the left side of the common atrium normally be-





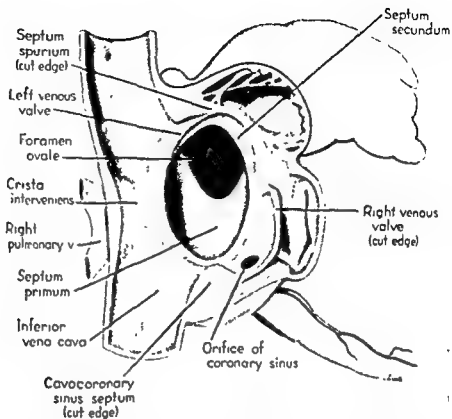

**Fig. 30b.**—Dextral view of heart of 31.5 mm embryo, with the right atrium opened and right venous valve removed. (From Licata, *Am. J. Anat.* 94.73, 1954.)

the cephalic end they are continuous with a powerful, ridgelike fold, the *septum spurium* (Fig. 19), which takes its origin from the cephalic wall of the atrium (434, 510). According to Schmidt (580), the right valve attains a considerable size in the third fetal month. Because of its position, in front of the orifices of the superior and inferior venae cavae, it helps to direct the blood from these vessels into the proper chamber of the heart. The *septum spurium*,

and leave a network of bands, Chiari's net (Fig. 31), attached to the *crista terminalis* and the margins of the *eustachian* and *thebesian* valves.

A defect which, cephalad, lacks a complete margin (see p. 34) is sometimes found high up in the atrial septum, just below the superior vena cava. The embryologic development of this defect is not yet fully elucidated. According to Ross (568) there is good evidence from a consideration



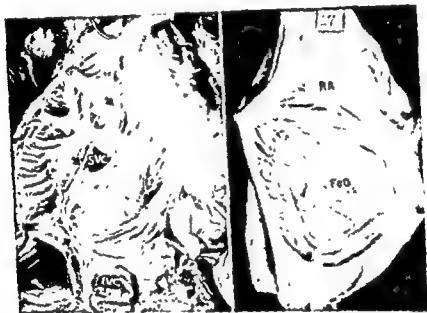

Fig. 31 (left) —Chiari's net, which extends from the region above the superior vena cava (SVC) to the inferior vena cava (IVC)

Fig. 32 (right) —Beside the margin of the closed foramen ovale are narrow strands and bands, presumably remnants of the left valve of the sinus venosus. FoO, fossa ovalis, RA, right atrium.

as well as the right and left venous valves, gradually undergo considerable resorption, but the two first-mentioned are not entirely resorbed. In the adult, the persistent part of the *septum spurium* is represented by the *crista terminalis* (Figs. 65 and 66, pp. 65 and 66). The remains of the right venous valve from the *eustachian* valve of the inferior vena cava and the *thebesian* valve of the coronary sinus (Figs. 73 and 74, p. 73). Occasionally (312) in 32 per cent of all cases, the *septum spurium* and venous valves are resorbed to a lesser degree

of the embryology that it results from a developmental defect of the sinus venosus. Hudson (350) explains the defect as a persistence of the vestibule of the sinus venosus. In the ordinary course of events, this sinus is absorbed into the posterior wall of the right atrium. According to Keith (378), in the fetal stage an extension is found laterally behind the left atrium, as the vestibule of the sinus venosus, into which the pulmonary veins empty.

In man, this extension toward the left side of the common atrium normally be-

comes cut off from the main sinus venosus by the interatrial septum, so that the pulmonary veins come to open into the left atrium. In those cases in which absorption of the sinus venosus into the atrium is incomplete, a persistent communication with the vestibule arises, adjacent to the mouths of the superior vena cava and pulmonary veins. Licata (434) states that the regression of the *left venous valve* becomes increasingly closely related to the septum secundum. In the beginning of the ninth week, a cleft-like recess is present between the superior part of the left venous valve and the interatrial septum secundum (Figs.

valve partakes as an *integrating part* in formation of the atrial septum and division of the atrium. Consequently, excessive regression of this valve should then result in a persisting communication between the atria.

The *left valve of the sinus venosus* usually disappears entirely, but small remnants of its superior part may exceptionally persist in the form of small strands adherent to the septum secundum, usually close to the foramen ovale (Fig. 32). In rare cases, *strands* may also be found in the *left atrium*; they generally issue from the foramen ovale region and represent rudimen-

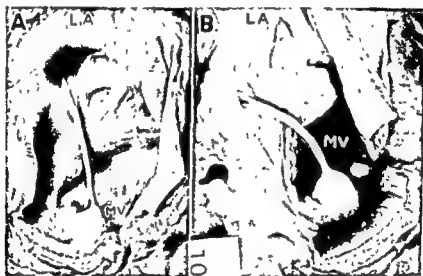

Fig. 33.—Rudimentary septum formations in the left atrium (LA) MV, mitral valve

29 and 30). This recess is a remnant of an originally wider atrial pocket. In earlier stages, the cephalic limit of the left venous valve could be clearly identified as the point at which it met the right venous valve to form the septum spurium. By nine weeks, however, regression of the most cephalic portion of the septum spurium is well advanced. What remains of it has, for the most part, become merged with the septum secundum, so that considerable obliteration of the space has occurred. The upper part of the left venous valve as well is involved in the fusion. As a consequence, it has become directly adherent to the developing septum secundum in this region. Thus it is conceivable that the left venous

tary equivalents of the septum formations which contribute to division of the atrium (Fig. 33)

## 2. THE VENTRICULAR SEPTUM

At about the same time as the first atrial septum is laid down, the initial signs appear of division of the ventricle into a right and a left half. During its initial stage, the *ventricular septum* is indicated by a small ridge with a reticular appearance. According to Streeter (634), it is formed from the *trabeculae carneae* present along the ventricular wall (Fig. 34). As development progresses, the *trabeculae* fuse into a relatively solid mass. This fusion may

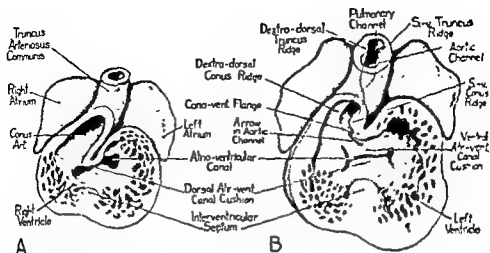

Fig. 34.—Semischematic dissections of developing heart viewed from frontal aspect to show relations of importance in establishing aortic and pulmonary outlets. (From Kramer, Am. J. Anat 71 343, 1942.)

sometimes be incomplete, and small *inter-ventricular defects* persist. They are invariably situated in the muscular part of the septum (Fig. 35).

According to current conceptions, true growth of the septum takes place in the direction of the cushions of the atrioven-

The closure of the interventricular foramen is an exceedingly complex procedure and affords the possibility of several malformations. It takes place by means of closely interdependent processes in various endocardial cushion tissue masses. They are derived from the conus ridges and the

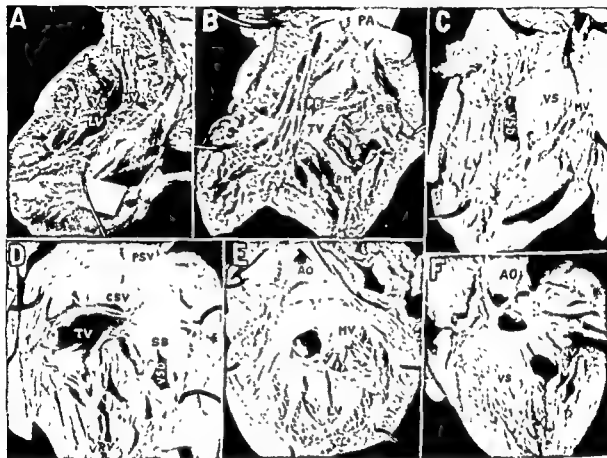

Fig. 35.—Defects in muscular part of the ventricular septum. A, left ventricle. B, right ventricle, with probe in the defect. C, left ventricle. D, right ventricle. E, defect high in the muscular part of the septum. F, defects in both membranous and muscular parts of the septum. AO, aorta. CSV, crista supraventricularis. I, infundibulum. LV and RV, left and right ventricles. MV, mitral valve. PA, pulmonary artery. PB, parietal band. PM, papillary muscle. PSV, pulmonary semilunar valve. SB, septal band. TV, tricuspid valve. VS, ventricular septum. VSD, ventricular septal defect.

tricular canal. Patten (527) has nevertheless stated that the actual course of events is that, with the growth of the ventricles on either side of the septum, the septum bulges to a relatively increasing extent into the wide ventricles. Consequently, the *interventricular foramen* appears to become relatively smaller but actually is almost unchanged

crest of the ventricular septum, as well as from the tubercles which develop from the endocardial cushions of the atrioventricular canal (261, 402, 511) (Fig 36). The muscular part of the septum does not, however, take part in this process of closure, which is usually completed by the end of the second embryonic month. Here development of the conus ridge is significant.

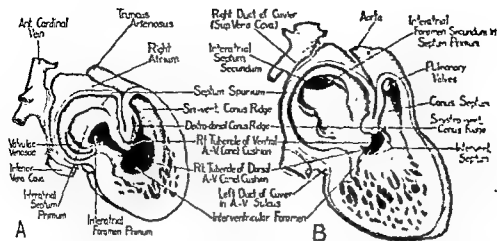

Fig 36.—Schematic lateral dissections to show relations of various septa in the developing heart (From Patten, B. M., *Human Embryology* [New York: Blakiston Company, 1916] )

### 3. DEVELOPMENT OF THE CONUS SEPTUM AND TRUNCUS ARTERIOSUS

In the early stage of fetal development, the *conus* denotes the common outflow region of both future ventricles. It is separated from the left ventricle by a deep groove, the *conoventricular sulcus* (Fig. 34, A), to which a large *flange* corresponds on the inner surface of the heart. This

ance of two longitudinal ridges of connective tissue, placed on either side of the inner wall (Fig. 37). They pursue a clockwise spiral course—a fact that is probably dependent on the twisting of the aorta and the pulmonary artery around each other—from the origin of the sixth aortic arches, through the truncus and conus toward the ventricular septum. According to Kramer (402), these ridges do not develop uni-



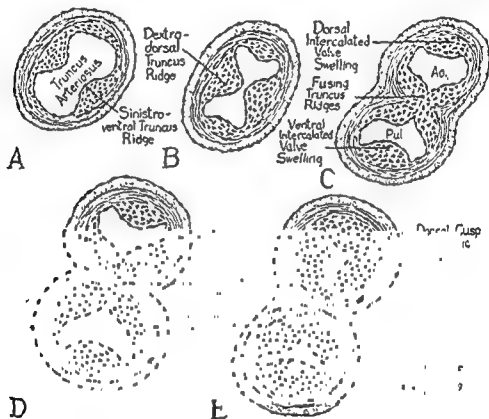

flange contributes to the passage of blood from the left ventricle wholly or partly through the right ventricle before it passes into the conus and the truncus arteriosus. Concurrently with the beginning division of the conus and truncus arteriosus and the continued expansion of the ventricles, this flange begins to diminish in size and gradually disappears almost entirely (Fig. 34, B).

The first sign of separation of the *conus* and the *truncus arteriosus* is the appear-

ance of two longitudinal ridges of connective tissue, placed on either side of the inner wall. This applies in particular at the site of origin of the sixth aortic arches and at the future site of the semilunar valves. These ridges gradually meet in the midline and fuse. They then delimit an *aortic channel*, which joins the left ventricle with the fourth pair of aortic arches, and a *pulmonary channel*, which forms the communication between the right ventricle and the sixth pair of aortic arches. If the formation of these ridges in the truncus

arteriosus does not take place, no division of this vessel occurs, and a true persistent truncus arteriosus arises (Fig. 38).

If development is incomplete, a communication between the aorta and the pulmonary artery persists, in the form of a round

truncus arteriosus and the conus (Fig. 37, C-E). During their growth, these cushions are modified into the cusps of the semilunar valves. Maldevelopment can result in the cusps being absent (441) or two in number (Fig. 41), four (Fig. 42) (483), or, in rare cases, more. In this event, there are not infrequently associated malformations.

In this connection, Shaner's interesting embryologic investigations (598, 599) should be mentioned. Although they are perhaps not directly applicable in man, they throw some light on the way in which an early malformation of the endocardial cushions of the atrioventricular canal can



Fig. 38.—Persistent truncus arteriosus. The pulmonary artery arises from the posterior aspect of the truncus, about 4 cm above the valvular plane. The opening to the right of the pulmonary artery is the opening to the left. PA, le truncus.

or oval hole, slightly above the valves, in the anterior wall of the aorta. If one vessel is smaller than the other, this can be explained hypothetically on the grounds of unequal division of the truncus. The difference between the caliber of the vessels can, however, be entirely a result of the flow, as has been pointed out by Shaner (598), among others (Fig. 39). If either of these ridges is not laid down in the conus region, or if they develop incompletely or at an anomalous site, a defect between the arterial and the venous part of the conus develops, as shown in Figure 48. Small remains persisting after fusion of the ridges can sometimes be observed at autopsy. This applies particularly when fusion has been incomplete (Fig. 40).

Slightly before fusion of the ridges, small cushions of connective tissue are visible on the inner surface of both the aorta and the pulmonary artery, at the junction of the



Fig. 39.—Truncus arteriosus.

give rise to deformations of the truncus region.

In examination of 15,000 pig embryos, Shaner observed a definitely abnormal heart in 35 cases. In 16 of them, there was



### 3. DEVELOPMENT OF THE CONUS SEPTEM AND TRUNCUS ARTERIOSUS

In the early stage of fetal development, the *conus* forms the common outflow region of both future ventricles. It is separated from the left ventricle by a deep groove, the *interventricular sulcus* (Fig. 34, A), to which a large *furrow* corresponds on the inner surface of the heart. This

consists of two longitudinal ridges of connective tissue, placed on either side of the inner wall (Fig. 37). They pursue a clockwise spiral course—a fact that is probably dependent on the twisting of the aorta and the pulmonary artery around each other—from the origin of the sixth aortic arches through the truncus and conus toward the ventricular septum. According to Leamer (1922), these ridges do not develop uni-

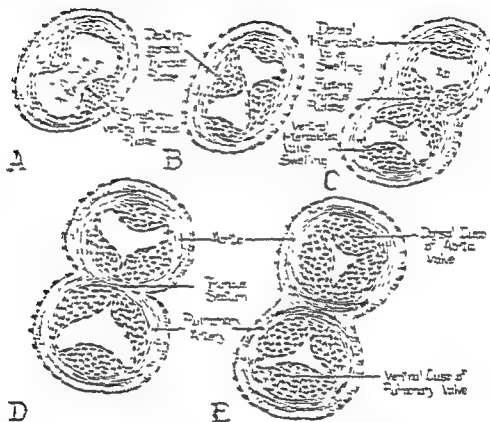

Fig. 37.—Schematic cross-sectional diagrams to explain partitioning of truncus arteriosus. Relations are depicted as they would appear at the level of the developing semilunar valves. (From Leamer, *Am. J. Anat.* 71: 843-844, 1922.)

flange contributes to the passage of blood from the left ventricle wholly or partly through the right ventricle before it passes into the conus and the truncus arteriosus. Concurrently with the beginning division of the conus and truncus arteriosus and the continued expansion of the ventricles, this flange begins to diminish in size and gradually disappears almost entirely (Fig. 34, B).

The first sign of separation of the *conus* and the *truncus arteriosus* is the appear-

ance of two longitudinal ridges of connective tissue, placed on either side of the inner wall (Fig. 37). They pursue a clockwise spiral course—a fact that is probably dependent on the twisting of the aorta and the pulmonary artery around each other—from the origin of the sixth aortic arches through the truncus and conus toward the ventricular septum. According to Leamer (1922), these ridges do not develop uni-

arteriosus does not take place, no division of this vessel occurs, and a true persistent truncus arteriosus arises (Fig. 38).

If development is incomplete, a communication between the aorta and the pulmonary artery persists, in the form of a round

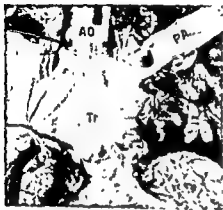

Fig. 38.—Persistent truncus arteriosus. The pulmonary artery arises from the posterior aspect of the truncus, about 4 cm above the valvular plane. The opening to the right branch of the pulmonary artery is visible immediately beside its origin from the truncus. AO, aorta, PA, left branch of pulmonary artery, Tr, truncus

or oval hole, slightly above the valves, in the anterior wall of the aorta. If one vessel is smaller than the other, this can be explained by the fact that the flow, as

however, be entirely a result of the flow, as has been pointed out by Shaner (598), among others (Fig. 39). If either of these ridges is not laid down in the conus region, or if they develop incompletely or at an anomalous site, a defect between the arterial and the venous part of the conus develops, as shown in Figure 48. Small remains persisting after fusion of the ridges can sometimes be observed at autopsy. This applies particularly when fusion has been incomplete (Fig. 40).

Slightly before fusion of the ridges, small cushions of connective tissue are visible on the inner surface of both the aorta and the pulmonary artery, at the junction of the

truncus arteriosus and the conus (Fig. 37, C-E). During their growth, these cushions are modified into the cusps of the semilunar valves. Maldevelopment can result in the cusps being absent (141) or two in number (Fig. 41), four (Fig. 42) (483), or, in rare cases, more. In this event, there are not infrequently associated malformations.

In this connection, Shaner's interesting embryologic investigations (598, 599) should be mentioned. Although they are perhaps not directly applicable in man, they throw some light on the way in which an early malformation of the endocardial cushions of the atrioventricular canal can



Fig. 39.—Tricuspid atresia, patent foramen ovale, rudimentary right ventricle with closed ventricular septum, pulmonary atresia and patent ductus arteriosus. Girl, aged 14 days (Y.W. 540101). Lungs are small. PDA, patent ductus arteriosus; AO, aorta; RPA, left and right pulmonary arteries.

give rise to deformations of the truncus region.

In examination of 15,000 pig embryos, Shaner observed a definitely abnormal heart in 35 cases. In 16 of them, there was

### 3. DEVELOPMENT OF THE CONUS SEPTUM AND TRUNCUS ARTERIOSUS

In the early stage of fetal development, the *conus* denotes the common outflow region of both future ventricles. It is separated from the left ventricle by a deep groove, the *conoventricular sulcus* (Fig. 34, A), to which a large *flange* corresponds on the inner surface of the heart. This

ance of two *longitudinal ridges* of connective tissue, placed on either side of the inner wall (Fig. 37). They pursue a clockwise spiral course—a fact that is probably dependent on the twisting of the aorta and the pulmonary artery around each other—from the origin of the sixth aortic arches, through the truncus and conus toward the ventricular septum. According to Kramer (402), these ridges do not develop uni-

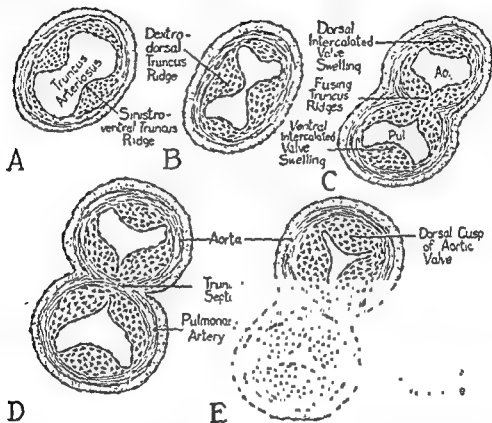

Fig. 37.—Schematic cross-sectional diagrams to explain partitioning of truncus arteriosus. Relations are depicted as they would appear at the level of the developing semilunar valves (From Kramer, *Am. J. Anat.* 71:343, 1942)

flange contributes to the passage of blood from the left ventricle wholly or partly through the right ventricle before it passes into the conus and the truncus arteriosus. Concurrently with the beginning division of the conus and truncus arteriosus and the continued expansion of the ventricles, this flange begins to diminish in size and gradually disappears almost entirely (Fig. 34, B).

The first sign of separation of the *conus* and the *truncus arteriosus* is the appear-

formly, but some parts grow more rapidly than others. This applies in particular at the site of origin of the sixth aortic arches and at the future site of the semilunar valves. These ridges gradually meet in the midline and fuse. They then delimit an *aortic channel*, which joins the left ventricle with the fourth pair of aortic arches, and a *pulmonary channel*, which forms the communication between the right ventricle and the sixth pair of aortic arches. If the formation of these ridges in the truncus

malformation of the conus and great vessels, combined with defective fusion of the atrioventricular canal cushions. Moreover, the aorta was over-riding or opened entirely into the right ventricle, and the aorticopulmonary septum was defective or the whole of its proximal part was lacking.

According to Shaner, the conus and truncus arteriosus in a 6 mm pig embryo consist of a simple tube, taking its origin entirely from the right ventricle (Fig. 43, 1). Between the two ventricles is a powerful conoventricular ridge. In a later stage, the truncus arteriosus becomes divided into the aorta and pulmonary artery. The vessel orifices migrate to the left, so that the

transposed. Should the aorta nevertheless continue to migrate, it is pushed forward between the abnormal, ventral atrioventricular cushion and the ventricular wall. Retracted migration of the aortic orifice results in an abnormal position of the aorticopulmonary septum, which, in turn, prevents closure of the ventricular septum. Doerr (198) now supports this conception in man.

In three of Shaner's nine cases described, the aorta and the pulmonary artery were of the same caliber, whereas aortic stenosis was present in three cases and pulmonary stenosis in three. Shaner has stated that if the blood supply to the aorta and pul-



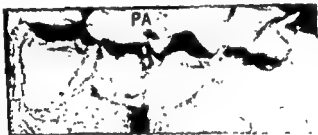

Fig. 42.—Pulmonary valve with four cusps PA, pulmonary artery

pulmonary orifice lies directly beside the ventricular septum, and the aortic orifice, just medial to the aortic cusp of the mitral valve (Fig. 43, 5). To permit this migration it is, however, necessary for the following events to take place: (1) The conoventricular ridge must disappear almost completely (Fig. 43, 2); (2) the ventral cushion must, when the dorsal and ventral atrioventricular canal cushions have become fused (Fig. 43, 2), become so greatly excavated in the center that practically only its two tubercles remain (Fig. 43, 3). This is because the aortic channel must pass over the right tubercles of the atrioventricular cushions to reach the left ventricle. If the ventral cushions fail to fuse in the normal way with the dorsal cushions and do not become sufficiently deeply excavated, the migration of the aorta is completely arrested or it assumes an abnormal position. In the former case, the position of the aortic orifice becomes over-riding or

monary artery is nevertheless adequate, their caliber will be normal. If, on the contrary, the blood volume is decreased, the vessel will be narrower, and vice versa.

#### 4. CLOSURE OF THE INTERVENTRICULAR FORAMEN

As stated previously, closure of the interventricular foramen takes place by the growth of endocardial cushions. These endocardial tissue masses emanate from the conus ridges and the crest of the ventricular septum, and also from the tubercles developed from the endocardial cushions of the atrioventricular canal (Figs. 36 and 44). Although the contribution of the tubercles of the atrioventricular canal cushions is by no means negligible, the two conus ridges are mainly responsible for the closure.

During their growth, the ridges are not confined to the conus region, dividing it



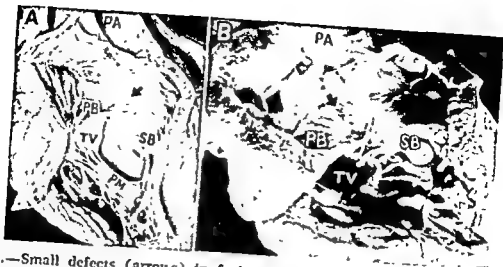

Fig. 40.—Small defects (arrows) in fusion of the conus ridges. When specimen B was stretched, a small rupture occurred (slightly below arrow). PA, pulmonary artery, PB, parietal band, PM, papillary muscle; SB, septal band, TV, tricuspid valve.

Fig. 41.—Bicuspid valves. A, aorta, and B, pulmonary valve from same patient AO, aorta; MV, mitral valve, PA, pulmonary artery C and D, bicuspid aortic valve, left cusp is incompletely separated Both coronary arteries arise from the left cusp, one from each corner, that CA, coronary artery

malformation of the conus and great vessels, combined with defective fusion of the atrioventricular canal cushions. Moreover, the aorta was over-riding or opened entirely into the right ventricle, and the aorticopulmonary septum was defective or the whole of its proximal part was lacking.

According to Shaner, the conus and truncus arteriosus in a 6 mm pig embryo consist of a single tube, taking its origin entirely from the right ventricle (Fig. 43, 1). Between the two ventricles is a powerful conoventricular ridge. In a later stage, the truncus arteriosus becomes divided into the aorta and pulmonary artery. The vessel orifices migrate to the left, so that the

transposed. Should the aorta nevertheless continue to migrate, it is pushed forward between the abnormal, ventral atrioventricular cushion and the ventricular wall. Retracted migration of the aortic orifice results in an abnormal position of the aorticopulmonary septum, which, in turn, prevents closure of the ventricular septum. Doerr (198) now supports this conception in man.

In three of Shaner's nine cases described, the aorta and the pulmonary artery were of the same caliber, whereas aortic stenosis was present in three cases and pulmonary stenosis in three. Shaner has stated that if the blood supply to the aorta and pul-



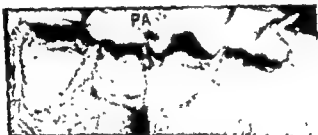

Fig. 42.—Pulmonary valve with four cusps. PA, pulmonary artery.

pulmonary orifice lies directly beside the ventricular septum, and the aortic orifice, just medial to the aortic cusp of the mitral valve (Fig. 43, 5). To permit this migration it is, however, necessary for the following events to take place: (1) The conoventricular ridge must disappear almost completely (Fig. 43, 2). (2) The ventral cushion must, when the dorsal and ventral atrioventricular canal cushions have become fused (Fig. 43, 2), become so greatly excavated in the center that practically only its two tubercles remain (Fig. 43, 3). This is because the aortic channel must pass over the right tubercles of the atrioventricular cushions to reach the left ventricle. If the ventral cushions fail to fuse in the normal way with the dorsal cushions and do not become sufficiently deeply excavated, the migration of the aorta is completely arrested or it assumes an abnormal position. In the former case, the position of the aortic orifice becomes over-riding or

monary artery is nevertheless adequate, their caliber will be normal. If, on the contrary, the blood volume is decreased, the vessel will be narrower, and vice versa.

#### 4. CLOSURE OF THE INTERVENTRICULAR FORAMEN

As stated previously, closure of the interventricular foramen takes place by the growth of endocardial cushions. These endocardial tissue masses emanate from the conus ridges and the crest of the ventricular septum, and also from the tubercles developed from the endocardial cushions of the atrioventricular canal (Figs. 36 and 44). Although the contribution of the tubercles of the atrioventricular canal cushions is by no means negligible, the two conus ridges are mainly responsible for the closure.

During their growth, the ridges are not confined to the conus region, distal-



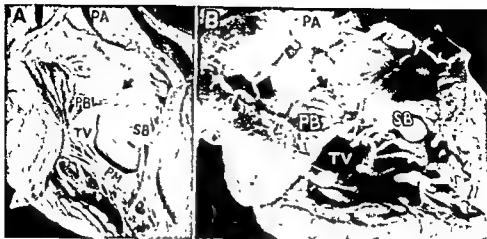

**Fig. 40.**—Small defects (arrows) in fusion of the conus ridges. When specimen B was stretched, a small rupture occurred (slightly below arrow). PA, pulmonary artery, PB, parietal band; PM, papillary muscle, SB, septal band, TV, tricuspid valve.



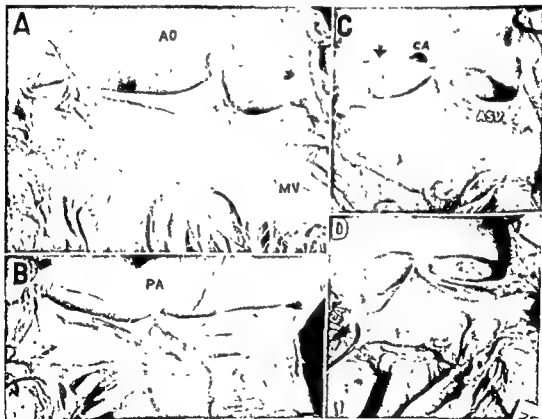

**Fig. 41.**—Bicuspid valves. A, aorta, and B, pulmonary valve from same patient AO, aorta, MV, mitral valve, PA, pulmonary artery C and D, bicuspid aortic valve, left cusp is incompletely separated Both coronary arteries arise from the left cusp, one from each corner, that farthest to the left originates in the actual margin of the section ASV, aortic semilunar valve, CA, coronary artery.

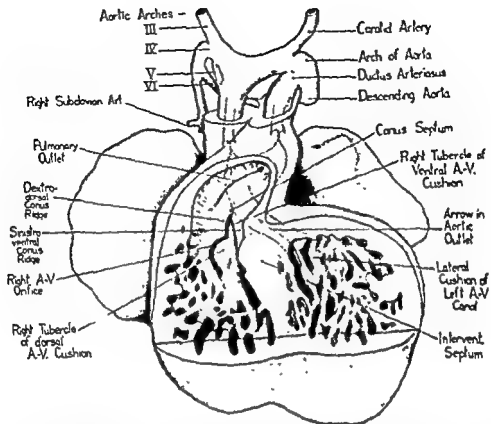

Fig. 44.—Reconstruction of heart of a 13 mm embryo, opened to show relations of conus septa to interventricular septum and the atrioventricular canal cushions. (From Kramer, *Am. J. Anat.* 71 343, 1942.)





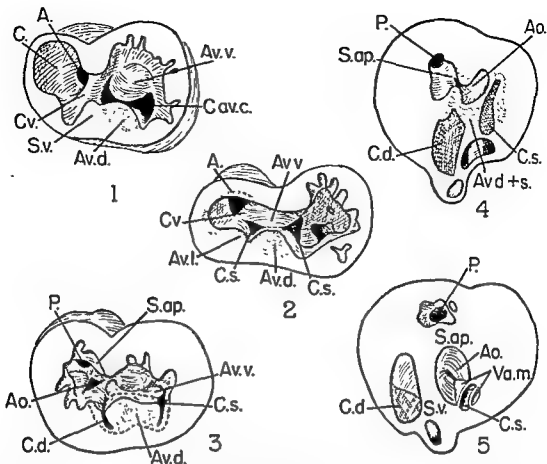

**Fig. 43.**—Interior views of reconstructions of hearts from normal pig embryos to show normal development of the dorsal and ventral atrioventricular cushions, the resorption of the conoventricular ridge, and the migration of the aortic inlet. The apical part of each model has been removed. The reader looks into the base of the ventricles and into the conus 1, from a 6 mm embryo, 2, from a 7 mm embryo, 3, from a 10 mm embryo, 4, from a 14.5 mm embryo, 5, from a 27 mm embryo. *A*, truncus arteriosus, *Ao.*, aorta; *Av d., v., l.*, dorsal, ventral, and lateral atrioventricular endocardial cushions, *C*, conus, *Cav.c.*, common atrioventricular canal, *C.d., s.*, right and left atrioventricular canal, *Cv*, conoventricular ridge, *P.*, pulmonary artery; *S.ap.*, aorticopulmonary septum, *S.v.*, interventricular septum, *Va m.*, mitral valve. (From Shaner, *Am. J. Anat.* 84.431, 1949 )

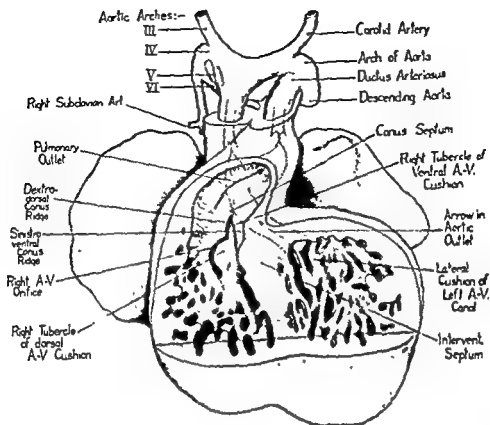

Fig 44.—Reconstruction of heart of a 13 mm embryo, opened to show relations of conus septa to interventricular septum and the atrioventricular canal cushions. (From Kramer, *Am J Anat.* 71 343, 1942.)

into two halves, but they extend toward the common ventricle, at first in the direction of the ventricular septum. The subsequent growth of the two ridges nevertheless takes place in widely different directions. The *sinistroventral conus ridge* grows downward, forming the *septal band of the crista*

the anterior ventricular wall, where it joins the trabeculae of this wall. Another part grows around the right atrioventricular canal and merges with the tubercles of the atrioventricular canal cushions. Once fusion has taken place between the *dextrodorsal conus ridge* and the right tubercle

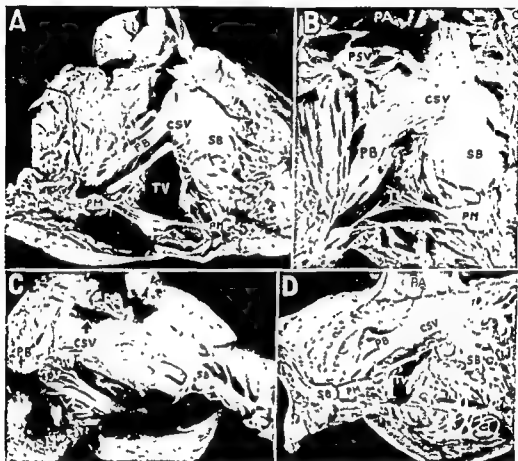

Fig. 45.—Course of the crista supraventricularis and its bands in the right ventricle A, normal case, B, patent ductus arteriosus, C, sinus of Valsalva aneurysm, D, atrial septal defect. Structure and extent are the same in all. With a left to right shunt with no rise in pressure, there is hypertrophy of the trabeculae (B and D), with a concurrent rise in pressure, there is hypertrophy of the actual wall muscles as well (C). CSV, crista supraventricularis, I, infundibulum; PA, pulmonary artery, PB, parietal band, PM, papillary muscle, PSV, pulmonary semilunar valve, TV, tricuspid valve, SB, septal band.

*supraventricularis*, along the right side of the ventricular septum, toward the left caudal segment of the anterior ventricular wall, where it merges with its trabeculae (Figs. 36 and 45). The *dextrodorsal conus ridge* curves toward the orifice of the right atrioventricular canal. Part of it, the *parietal band of the crista supraventricularis*, continues toward the right caudal part of

of the ventral atrioventricular canal cushion, the communication between the right atrium and the common ventricle is closed. The site of this earlier communication can be traced in the fully developed heart in the cephalic portion of the conus region of the left ventricle and just above the attachment of the septal cusp of the tricuspid valve in the right ventricle, it is known as the *atrio-*

ventricular portion of the membranous part of the ventricular septum.

At the same time as the conus ridges sweep down toward the ventricular septum, the right tubercles of the atrioventricular canal cushions increase rapidly in size. Their enlargement is principally in the direction of the somewhat increased endocardial tissue masses of the crest of the ventricular septum. As early as the end of the second embryonic month, the endocardial tissue masses involved have grown

tions. If, as shown in Figures 48 and 49, the dextrodorsal conus ridge is absent or underdeveloped, a lengthy communication arises between the ventricles, and the right segment of the crista supraventricularis, as well as its parietal band, are wholly or partly lacking. If, on the other hand, this ridge is laid down at an anomalous site, or its growth in the normal direction is prevented for some reason, the result is the following. The interventricular foramen is not bridged, since the right segment of the

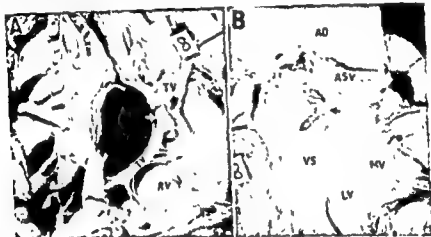

Fig 46 —  
ventricle Arr-  
and right ven

to such an extent that they entirely bridge over the interventricular foramen. With the subsequent fusion, closure becomes complete. The end result is a fibroelastic connective tissue sheet, the *membranous part of the septum*. In the fully developed heart, it lies in the left ventricle in the conus region, slightly below the right and posterior semilunar valves (Fig 46, and Fig 81, p. 79). In the right ventricle, it lies immediately below the crista supraventricularis, behind the medial cusp of the tricuspid valve (Fig 76, p. 74). It may sometimes herniate into the right ventricle (524) (Figs 46 and 47).

If for some reason the conus ridges are laid down at an anomalous site, or have an abnormal course in the right ventricle, this chamber undergoes considerable modifica-

crista supraventricularis grows in the anterior direction or even to the left, or backward to the left. The parietal band, which is not infrequently greatly foreshortened, therefore grows in the direction of the left segment of the anterior wall (Fig. 50) or toward the dorsal wall and the ventricular septum, then partly or wholly covering the septal band (Fig 51). As a result, there is a considerable constriction of the outflow tract of the ventricle and a change in its mode of contraction. A concurrent developmental anomaly of the sinistral ventral conus ridge is sometimes seen. This conus ridge may, however, be the only maldeveloped part, and then it usually grows in an abnormal direction. The left segment of the crista supraventricularis will then run in a more ventral direction, and the septal

into two halves, but they extend toward the common ventricle, at first in the direction of the ventricular septum. The subsequent growth of the two ridges nevertheless takes place in widely different directions. The *sinistroventral conus ridge* grows downward, forming the *septal band of the crista*

the anterior ventricular wall, where it joins the trabeculae of this wall. Another part grows around the right atrioventricular canal and merges with the tubercles of the atrioventricular canal cushions. Once fusion has taken place between the dextrodorsal conus ridge and the right tubercle



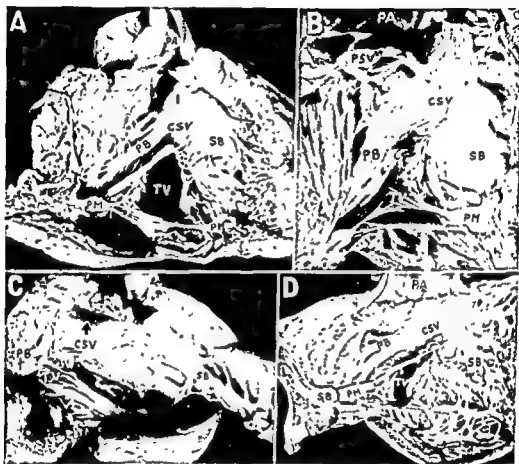

Fig. 45.—Course of the crista supraventricularis and its bands in the right ventricle. A, normal case, B, patent ductus arteriosus, C, sinus of Valsalva aneurysm, D, atrial septal defect. Structure and extent are the same in all. With a left to right shunt with no rise in pressure, there is hypertrophy of the trabeculae (B and D), with a concurrent rise in pressure, there is hypertrophy of the trabeculae as well as the infundibulum (C). CSV, crista supraventricularis, I, infundibulum, muscle, PSV, pulmonary semilunar valve,

*supraventricularis*, along the right side of the ventricular septum, toward the left caudal segment of the anterior ventricular wall, where it merges with its trabeculae (Figs. 36 and 45). The *dextrodorsal conus ridge* curves toward the orifice of the right atrioventricular canal. Part of it, the *parietal band of the crista supraventricularis*, continues toward the right caudal part of

of the ventral atrioventricular canal cushion, the communication between the right atrium and the common ventricle is closed. The site of this earlier communication can be traced in the fully developed heart in the cephalic portion of the conus region of the left ventricle and just above the attachment of the septal cusp of the tricuspid valve in the right ventricle, it is known as the *atrio-*



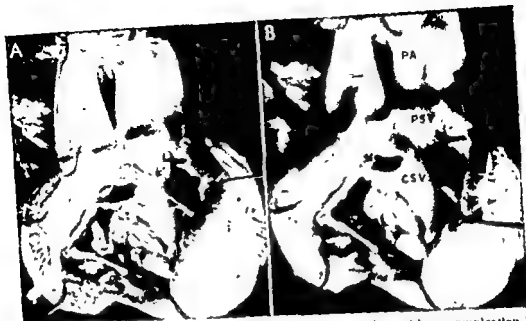

ridge, with communication between (J E. 560108). The right anterior part of the septum. CSV, cristalline valve.

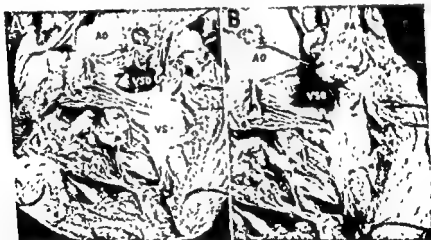

Fig 50.—Tetralogy of Fallot A, the parietal band of the crista supraventricularis grows forward and to the left, it is greatly foreshortened, causing marked stenosis of the ostium infundibuli B, anterior wall of the third ventricle lifted up AO, aorta, PA, pulmonary artery, P, parietal band, TV, tricuspid valve, VS, ventricular septum, VSD, ventricular septal defect



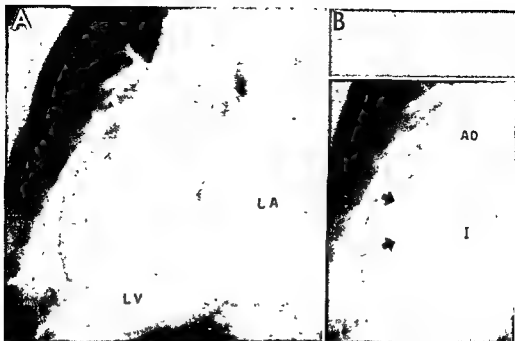

Fig. 47.—Herniation of the membranous part of the ventricular septum. Girl, aged 8 (E.S. 461008). Directly below the right anterior cusp of the aortic valve, the contrast medium is expelled into a fairly large pouch formation (arrows in B), which bulges into the right ventricle. AO, aorta, I, infundibulum, LA, left atrium, LV, left ventricle.

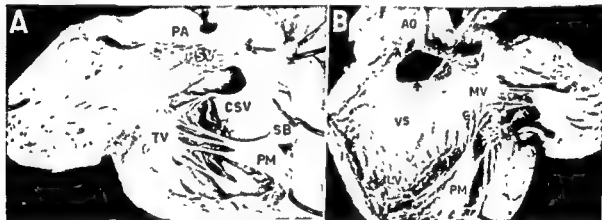

Fig. 48.—Absence of the dextrodorsal conus ridge, with wide communication between the conus region of the right and left ventricles. The longitudinal course of the trabecular network along the diaphragmatic wall of the right ventricle can also be seen, running from the tricuspid orifice to the right corner of the ventricle. AO, aorta, CSV, crista supraventricularis, LV, left ventricle, MV, mitral valve, PA, pulmonary artery, PM, papillary muscle, PSV, pulmonary semilunar valve, SB, septal band, TV, tricuspid valve, VS, ventricular septum.



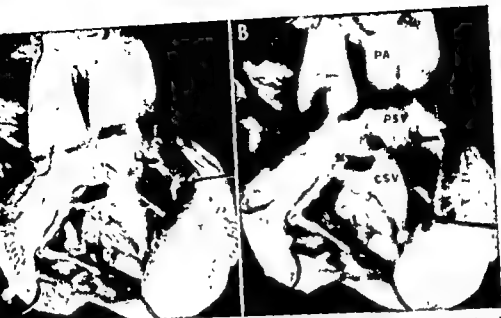

... ridge, with communication be-  
(J E. 560108). The right ante-  
rior of the septum CSV, crista  
supraventricularis



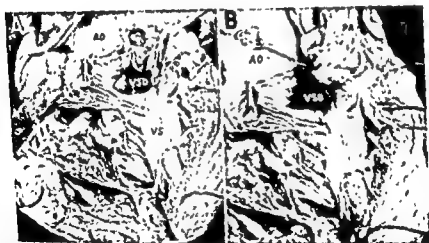

**Fig. 50.**—Tetralogy of Fallot A, the parietal band of the crista supraventricularis grows forward and to the left, it is greatly foreshortened, causing marked stenosis of the ostium infundibuli. B, anterior wall of the third ventricle lifted up AO, aorta, PA, pulmonary artery, PB, parietal band, TV, tricuspid valve, VS, ventricular septum, VSD, ventricular septal defect



band is foreshortened and is fused with the anterior wall considerably more cephalad and farther to the right than normally (Fig. 52). This brings about a constriction of the outflow tract, particularly of the ostium infundibuli.

Ontogenetically, this constriction might

the definitive stage in the lower groups of vertebrates. A comparison between the embryologic and ontogenetic development has been attempted in Figure 54. It is based on Streeter's division into horizons (632, 633, 634), each horizon corresponding to a period of about 48 hours.



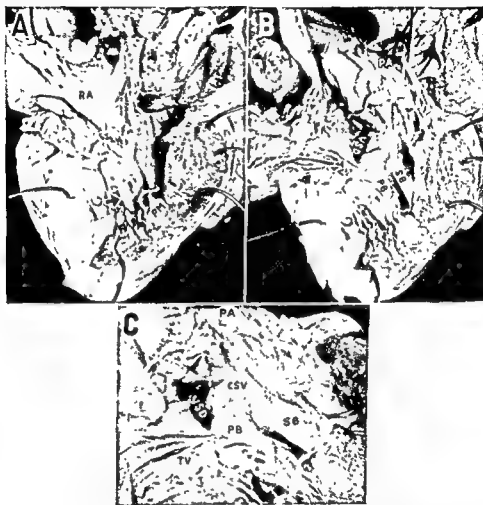

Fig. 51.—Tetralogy of Fallot. The parietal band is displaced dorsally and to the left, it lies at the base of the anterior cusp of the tricuspid valve. A) A, cusps of the tricuspid valve in place, the septal band. The anterior cusp of the papillary muscles are small. CSV, crista ventralis, PM, papillary muscle, RA, right tricuspid septal defect

be the result of deficient resorption of the so-called muscle ridge, which is found best developed in the reptilian heart (Fig 60, p. 59). Many features of the ontogenetic development of the heart are, in fact, reflected in the embryologic process in man. Thus many of the developmental anomalies observed in the human heart are seen as

A definitive heart, derived from ventral vessel trunks, is found for the first time in animal series in Tunicata (647). However, as in Cyclostomata (suctorial fishes) and fishes, this heart pumps only venous blood. It can be inferred from Figure 53 that in Elasmobranchii (cartilaginous fishes), for instance, the heart consists of sinus ve-

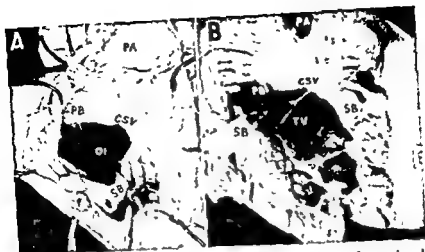

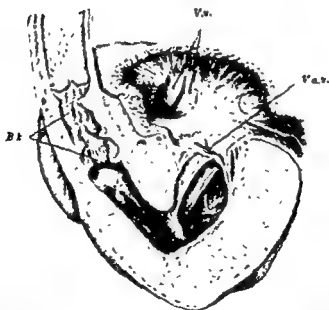

Fig 53.—Heart of *Alopecias vulpes*, opened from in front. *B.t.*, valves of bulbus; *V.a.v.*, valvulae atrioventriculares, *V.v.*, sinus valves (From Tandler, J: *Anatomie des Herzens* [Jena Gustav Fischer, 1913] )

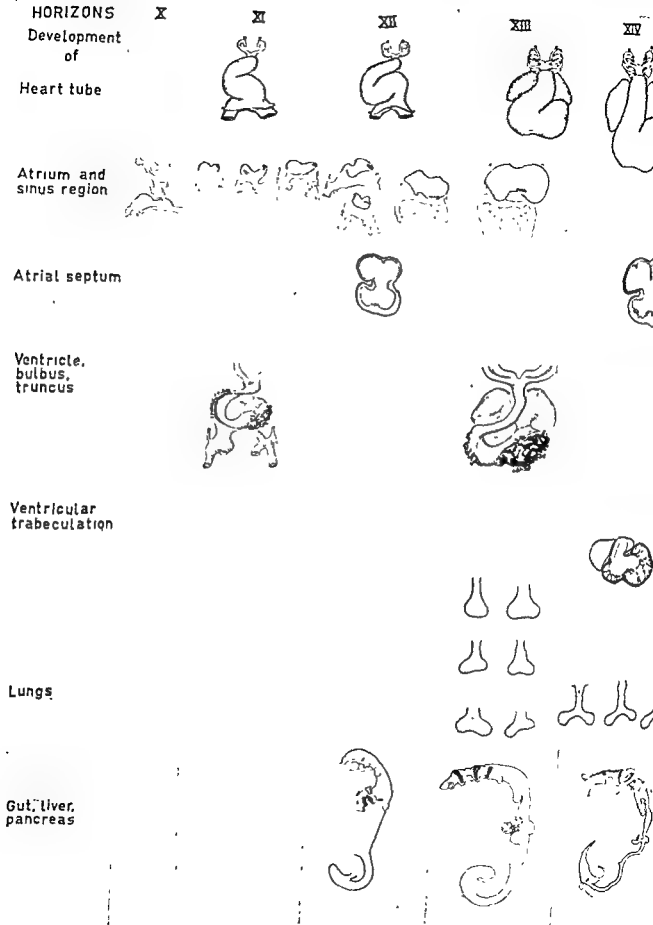

Fig. 54.—Comparison between embryologic and ontogenetic development of some organs (Assembled from Streeter, G. L., *Carnegie Contrib. Embryol.* 1949, 1945, 1948, 1951; Teadler, R. L., *Contrib. Embryol.* 1951).



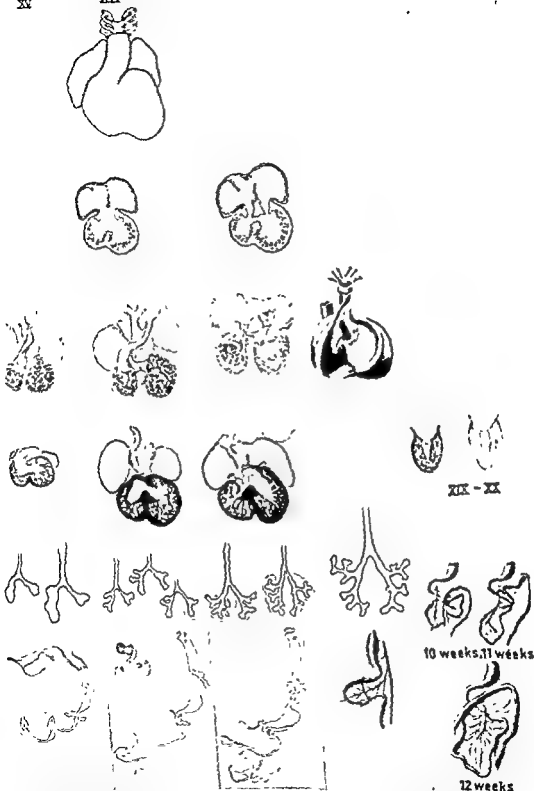

leben Handbuch der Anatomie des Menschen [Jena Gustav Fischer, 1913]; Arcey, L. B. Developmental Anatomy (Philadelphia W B Saunders Company, 1954)]. (Continued )

HORIZONS	X	XI	XII	XIII	XIV
Liver					
Liver and pancreas					
Stomach					
Kidneys					
		Cyclostomata	Fishes		Amphibia
Heart					
Lungs					



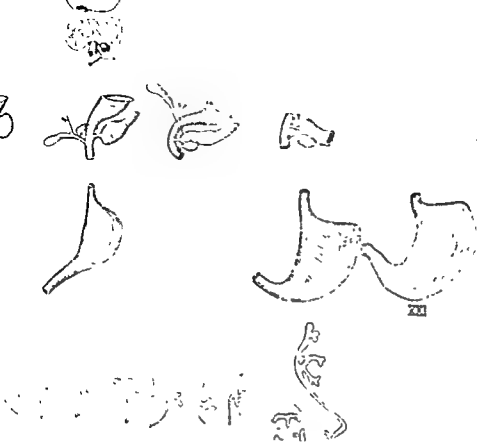

### Reptiles



### Crocodiles



Fig 54 (cont )

nosus, atrium, ventricle, and bulbus cordis. The sinus venosus is a transverse, thin-walled sac, into which open the two ducts of Cuvier and the hepatic veins. The sinus venosus communicates with the symmetrical atrium through a transverse opening provided with two sinus valves (495). The atrium empties into the ventricle via a round or oval opening, the ostium atrio-ventriculare, in the left part of the ventricle. This opening has two valves.

From the right part of the ventricle is given off the bulbus cordis, which, accord-

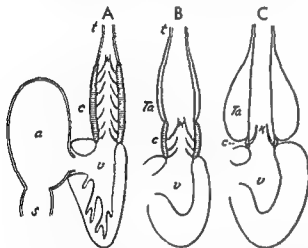

Fig. 55.—Schematic longitudinal section through the heart of different fishes A, *Salachii*, B, *Amia*, C, *Teleostei*: a, atrium, c, conus arteriosus (= bulbus cordis), k, valves, s, sinus venosus, Ta, truncus arteriosus, enlarged in C to bulbus arteriosus, v, ventricle (after Boas). (From Benninghoff, in Bolz, Goppert, Kallius, and Lubosch *Handbuch der vergleichenden Anatomie der Wirbeltiere* [Vienna. Urban & Schwarzenberg, 1953])

ing to Tandler (647), is that part of the outflow channel which has on its inner aspect the bulbar thickenings and their derivatives, the semilunar valves, and is covered externally by myocardium. The bulbus cordis passes directly into the ventral aorta, its inner surface having rows of valves which prevent the blood from flowing back into the ventricle. This bulb is laid down in the embryo of all vertebrates, but regresses to a varying degree in ontogenesis (Fig. 55). It can be distinctly delimited only in *Selachii* (sharks), *Ganoidei*, *Dipnoi*

(lungfish), and amphibians. Regression takes place partly by incorporation of the bulbus region with the ventricle and partly by some of its distal part being replaced by the truncus. In the shark species *Galeus*, *Mustelus*, and *Schyllidea*, in *Acipenser* (sturgeon) and many other animals, the bulb has a form of valves, "Zungenklappen," which have been interpreted by Stohr (631) as "Taschenklappen" in a state of regression. They are situated below the true "Taschenklappen" (semilunar valves), have a broad attachment to the wall of the bulb, and protrude into the lumen like a lip with a rounded edge. Anatomically, the sub-aortic stenosis occurring in man (Figs 593, p. 655 and 597, p. 658) is reminiscent to some extent of these "Zungenklappen" (Fig. 56). Therefore it is conceivable that subaortic stenosis in man can be regarded as a developmental arrest, caused by failure of these valves to regress.

In the highest fishes, *Dipnoi*, in which the swim bladder serves as a kind of lung, a suggested division of the heart into an arterial and a venous part is found for the first time in the animal kingdom. Thus, the vein given off from the swim bladder empties directly into the atrium, its orifice being separated from the site of entry of the sinus venosus by a fold. In other fishes, the analogue of the pulmonary vein—the vein of the swim bladder—opens directly or indirectly into the sinus venosus. According to Keith (378), this is a condition which may reappear as an abnormality in the human subject. Although in *Dipnoi* there is still intimate contact between the pulmonary vein and the sinus venosus—the former lying directly against the wall of the latter—the vein has a separate opening into the future left atrium, near the base of the left venous valve, in a manner almost identical with that shown in some human hearts with anomalous drainage of the pulmonary veins.

In the amphibians, separation of the different chambers of the heart is still more advanced. The atrium is divided into a right and a left chamber by a septum, which grows from the posterosuperior wall of the

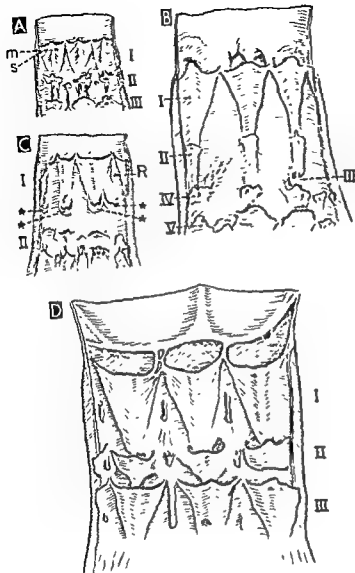

Fig. 56 — A, conus of *Musculus vulg.* The thickened middle part (*m*) and the thin lateral



atrium (Fig. 57). The sinus venosus opens into the former chamber, and the pulmonary vein into the latter. The atrial septum has, however, a free, sickle-shaped margin, just above the ostium atrioventriculare common to the two atria. The features are somewhat similar to those of the developmental anomaly in man known as persistent ostium atrioventriculare commune. In amphibians, on the contrary, the ventricle and the bulbus cordis, as well as

ment of the ventricular musculature is found at a certain developmental stage (cf Figs. 57 and 58). In the human fetus, the endothelial heart tube is initially widely separated from the thick outer coat, the epimyocardium, which is still undifferentiated (19). The intervening space is filled with a fluid jelly, which serves the early pumping heart in a valvular capacity. The space is reduced as the jelly becomes transformed into the connective tissue of the en-

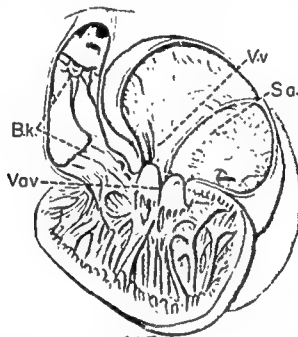

Fig. 57.—Heart of *Cryptobranchus japonicus*. Atrium, ventricle, and bulbus opened from in front. *B.k.*, bulbus valves, *S.a.*, septum atriorum, which ends in a free margin just above the ostium atrioventriculare, *V.a.v.*, valvulae atrioventriculares, *V.v.*, sinus valve, to the right of it, a probe in the atrial orifice of the sinus venosus. In the left atrium, the probe shows the opening of the pulmonary vein. (From Tandler, J. *Anatomie des Herzens* [Jena: Gustav Fischer, 1913])

the truncus arteriosus, are not separated and lack any actual dividing walls. Structures are, however, present in the ventricle whose task is to prevent excessive mixing of the two blood flows entering it from the atria. They consist of a plentifully branched trabecular network, with the meshes arranged in such a way that those on the left mainly take up the blood from the left atrium, and those on the right, the blood from the right atrium.

If the development of the human heart is recalled, a somewhat similar arrange-

ment of the ventricular musculature is found at a certain developmental stage (cf Figs. 57 and 58). In the human fetus, the endothelial heart tube is initially widely separated from the thick outer coat, the epimyocardium, which is still undifferentiated (19). The intervening space is filled with a fluid jelly, which serves the early pumping heart in a valvular capacity. The space is reduced as the jelly becomes transformed into the connective tissue of the en-

compact. The trabeculae nearer to the lumen, on the contrary, retain an open arrangement for a long time (Fig. 58, D). It is this condition that is considered to be permanent in the lower vertebrates (19). The network in the left ventricle illustrated in Figure 59 may possibly represent incompletely resorbed muscular trabeculae. In mammals, the entire cardiac wall finally becomes compact. The irregular muscle bundles that persist beside the ventricular cavities make up the trabeculae carneae.

From the earliest stages, the primitive atrioventricular valve cusps are connected

mainstems of the cusp may be present. According to Benninghoff (55), it lies apically to the borderline between atrial and ventricular septum, thus in the ventricle. A short portion of the ventricular septum therefore extends into the atrium. This is described by Benninghoff as follows (p. 521): "Die Klappenreste sitzen etwas apikalwärts von der Naht zwischen Vorhof- und Kammerseptum, so dass ein kurzes Stück des letzteren in den rechten Vorhof ragt. Es wäre das ein muskulos Septum atrioventriculare." The description is highly reminiscent of that generally given of the

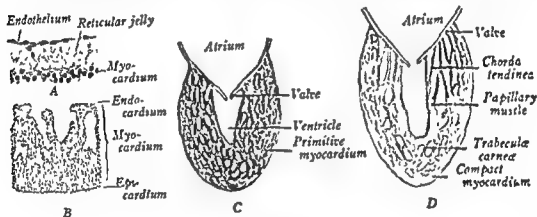

Fig. 58.—Differentiation of the human ventricular wall and the atrioventricular valves. A and B, histological sections, respectively. C and D, diagrams. (From Arey, L. B.: *Developmental Anatomy*)

with the network of muscular trabeculae which traverse what is to become the cavity of the ventricles (Fig. 58, C). According to Odgers (512), in a certain stage the valve cusps consist almost exclusively of muscular tissue. This regresses, however, and is replaced by collagen tissue, the cusps then assuming their definitive appearance of a thin valve. This regression may fail to take place or may be deficient. This applies in the crocodile, *Sarcophamphus* (a species of vulture), *Ocydromus* (Maori hen), *Corvus mandula* (a species of crow), and the turkey. In these animals, the medial (septal) cusp of the right atrioventricular orifice is wholly or partly converted into an endocardial ridge, on which a small, free re-

malformation of the tricuspid valve in man known as Ebstein's disease. This may possibly confirm the assumption of Baker *et al* (36) and Odgers (512) that this anomaly arises during early embryonic development.

Cardiac malformations in combination with asplenia have sometimes been observed in man (356, 448, 515). It is known from the investigations of Arey (18), Broman (102), and Ivarmark (356), among others, that the human splenic primordium can be definitely traced as early as in the XIVth to XVIIth horizon (Broman, XIIIth horizon). In severe developmental disturbance of the spleen (asplenia), damage to the splenic primordium is considered to

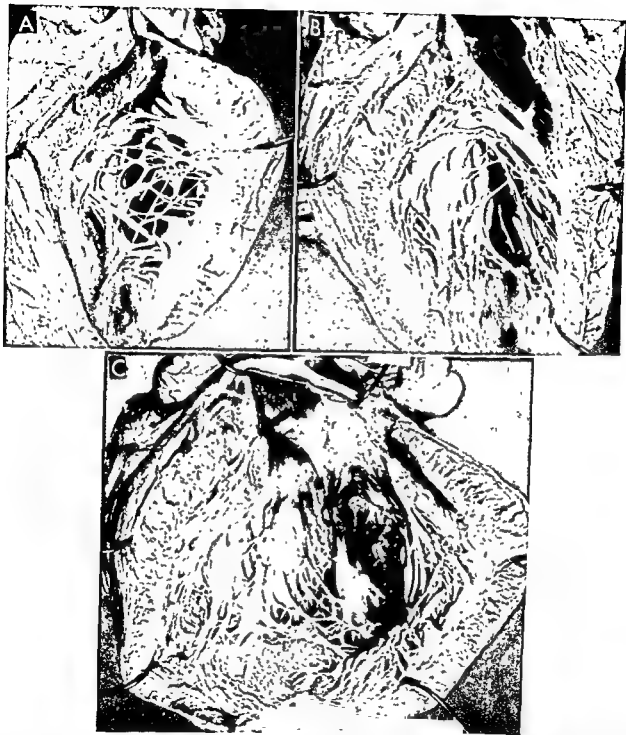

Fig. 59.—Left ventricle crisscrossed by a network of trabeculae, reminiscent of those in Figures 57 and 58. Boy, aged 5 months (S G-V 530830). An atrial septal defect and infundibular stenosis are also present (see Fig. 399). In B, the network has been partly cut through, and in C, completely cut through, to display the interior of the ventricle.

have occurred at the aforementioned early stage. In coincident asplenia and cardiac malformation, there is good reason to assume that the damage has involved the primordia of both organs and that this has occurred at about the same time in the two cases, at a stage corresponding to the XIVth

to be considered typical of this developmental syndrome (448). Thus, on broad lines, the picture is in agreement with the description of the human embryonic heart in the XIVth to XVIIth horizon. From the ontogenetic point of view, it might be said that the development of the human heart

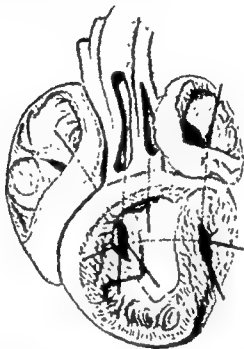

Fig. 60 —Heart of *Varranus niloticus*. Both atria, both ventricles, the pulmonary artery, and right aorta are opened from in front. The probe introduced through the left atrium emerges, after passing through the left atrium, in the left ventricle, in the left segment of the posterior ven-

tricle, behind the muscular ridge into the stroke canal. The probe, passing horizontally goes from the anteriorly incompletely divided posterior ventricle. J.: *Anatomie des Herzens* [Jena, 1891].

to XVIIth horizon. At this stage of development, division of the heart into four separate chambers is not complete, the atrio-ventricular cushions have not yet fused, and the conotruncus is incompletely divided. The cardiac malformations observed in man with coincident asplenia are generally multiple and are characterized by faulty connection of the organs.

has been wholly or partially arrested at the amphibian to reptile stage.

In this connection, it should perhaps be mentioned that the cardiac anomalies in man found in combination with less-advanced splenic malformation (multiple spleen) are of an entirely different nature and of less serious character. This is compatible with the assumption that damage has occurred at a later, less sensitive stage in development of the heart and spleen.

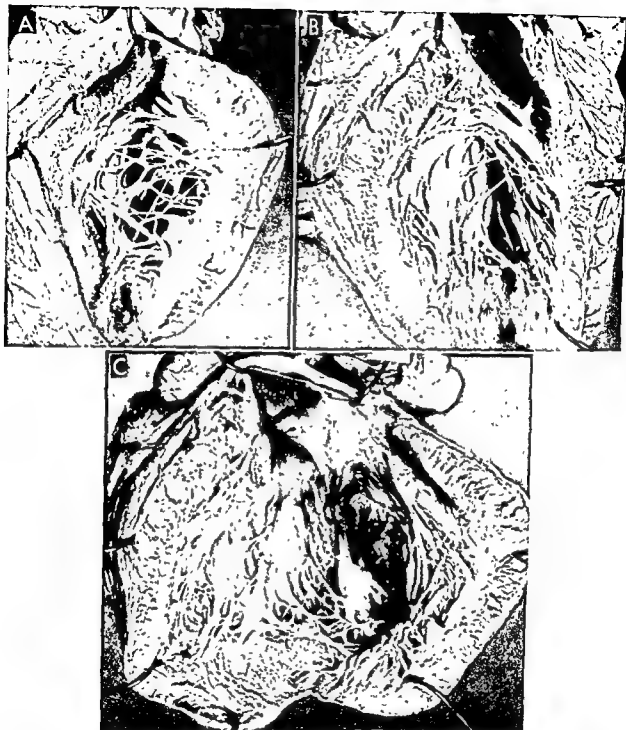

Fig. 39.—Left ventricle crisscrossed by a network of trabeculae, reminiscent of those in Figures 57 and 58. Boy, aged 5 months (S.G-V. 530830). An atrial septal defect and infundibular stenosis are also present (see Fig. 399). In B, the network has been partly cut through, and in C, completely cut through, to display the interior of the ventricle.

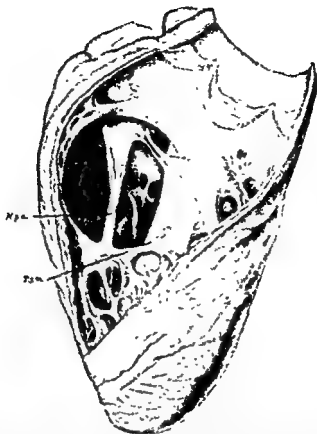

Fig. 61.—Human right ventricle, opened from in front. The infundibulum is separated from the ostium venosum by the crista supra-ventricularis. There is distinct trabecula septomarginalis (T s m), which is intimately joined to the anterior papillary muscle (M p a.). (From Tandler, *J. Anatomie des Herzens* [Jena: Gustav Fischer, 1913].)



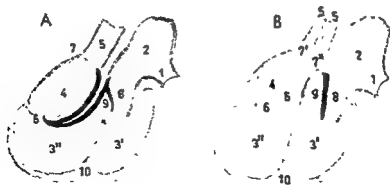

A, diagram of the human right ventricle, opened from the front. B, diagram of the human right ventricle, opened from the front. 1, 2, 3, 4, 5, 6, 7, 8, 9, 10, base of interventricular septum (Redrawn from Keith, A. *Human Embryology and Morphology* [London: Edward Arnold & Co., 1948].)

In reptiles, the separation of the heart into different chambers has proceeded further (Fig. 60). The atrial septum has grown down into the opening between atrium and ventricle, and the truncus arteriosus has become divided into three trunks: the pulmonary artery and the right and left aorta. As a result, the atria—which are completely separated from each other—empty into the ventricle through their own atrioventricular orifices. Division of the ventricle has also started to take place. Development is, however, advanced to a varying degree in the different species, it is least advanced in the lizard and tortoise and most advanced in the crocodile. In the first-mentioned, the ventricle is incompletely divided by a septum—the muscle ridge (Fig. 60)—into a smaller ventral chamber lying to the right, *cavum ventrale*, which passes anteriorly into the pulmonary artery, and a larger dorsal chamber, lying to the left, *cavum dorsale*. Both atrioventricular ostia open into the latter, and both aortae are given off from it. The muscle ridge takes its origin from the apex and left part of the anterior ventricular wall and runs obliquely backward to the right. It has a free margin, concave upward, which is not attached to the heart wall. A communication between *cavum dorsale* and *ventrale* therefore persists (Fig. 60). The dorsal chamber has a suggested division into two lateral halves, the right and left *cavum ventriculi dorsale*, by a sagittally placed elevation on the posterior wall of the ventricle, the trabecular ridge. This ridge bulges forward in the direction of the ventral part of the muscle ridge. The blood from the atria empties through the respective orifices into the two aforementioned parts of the *cavum dorsale*. The arterial blood flows into the left part, and the venous blood into the right, whence it passes over the free margin of the muscle ridge into the anterior right ventricle and is then pumped into the pulmonary circulation. The arterial blood flowing into the left part is, however, mixed to some extent with the venous blood before it is pumped into the aortae.

In the crocodile, division of the ventricle into two separate halves is more advanced. The sagittal trabecular ridge is more strongly developed; it is continuous both with the ventral part of the muscle ridge and with an endocardial septum growing out from the wall dividing the aortic orifices. In this animal, the part of the muscle ridge to the right of the site of insertion of the trabecular ridge has markedly regressed, so that the right *cavum dorsale* and the *cavum ventrale* have become a single chamber.

According to Tandler (647), the right *cavum dorsale* lying behind the muscle ridge corresponds to the inflow tract of the right ventricle in mammals, and the *cavum ventrale* lying in front of the muscle ridge, to its outflow tract. The rudimentary right part of the muscle ridge in the crocodile has its analogue in mammals in the trabecula septomarginalis (Fig. 61), described by King (387) and Retzer (555) as the moderator band.

When resorption of the right part of the muscle ridge fails to occur or is defective, the prerequisite exists for development of a constriction of the channel joining the inflow and outflow tract of the right ventricle. This is probably the factor responsible for the infundibular stenosis illustrated in Figures 216 and 399b. Such an assumption seems plausible, even against the background of Keith's (378) view that the fourth chamber of the human heart—the bulbus cordis (4 in Fig. 62, A)—becomes submerged in the ventricles, principally in the right ventricle (Fig. 62, B), just as the sinus venosus becomes included in the atria. For, by atrophy of the muscle wall (represented by a heavy black line in Fig. 62, A) between the bulbus cordis and the right ventricle in the second fetal month, the cavity of the bulbus is thrown into that of the ventricle, and the atrioventricular and aortic orifices are brought side by side.

In the crocodile, the events related above produce a complete ventricular septum for the first time in the vertebrate series. Directly below the aortic orifices this septum

branchial region takes place, and a common dorsal aorta is formed

Here, as at other sites in the body, the degenerative processes follow close on the new formations. Even before the last pair of aortic arches has developed, the first two

and the fourth aortic arch on the left side, and between the third aortic arch and the common aorta on the right side.

Of the then remaining branchial arches, the left third arch becomes the *definitive aortic arch*, whereas the ventral part of the

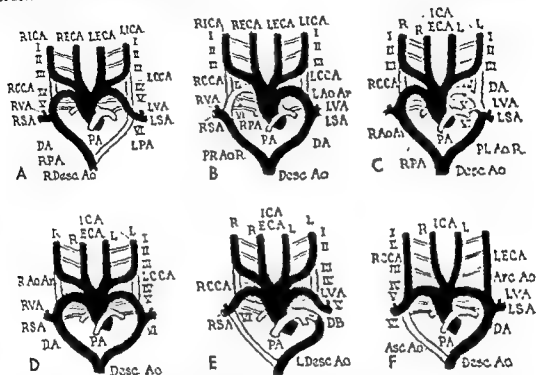

Fig. 88.—Some of the commonest vascular anomalies of the aorta and brachiocephalic arteries. A, right aortic arch with right descending aorta, B, left aortic arch with anomalous right subclavian artery, C, right aortic arch with descending aorta and aortic diverticulum with anomalous left subclavian artery, D, double aortic arch, E, coarctation of the aorta, fetal type, F, absence of both common carotid arteries 1-VI, first to sixth branchial arch arteries, AscAo,

have disappeared entirely. In a 4-week-old fetus, only the first four pairs of aortic arches are developed, as may be inferred from Figure 63. Two weeks later, when the sixth pair is fully developed, the first two pairs have already degenerated. Simultaneously, there is disappearance of the parts of the dorsal aortae lying between the third

sixth forms the pulmonary arteries, and its dorsal part the *ductus arteriosus* (Fig. G3). Vascular anomalies in this region are extremely common. Many of them are of no practical consequence, but from a differential diagnostic viewpoint it is important to be familiar with them. The commonest malformations are shown in Figure G4.



is, however, perforated by a small hole, the foramen of Panizza. Consequently, the two circuits must be regarded as incompletely separated from each other. Separation only becomes complete in birds and mammals.

this way, the aortae grow headward, but curve dorsally at the level of the pharynx and then follow the whole primitive spine caudally as the *dorsal aortae*. The communications present between the ventral

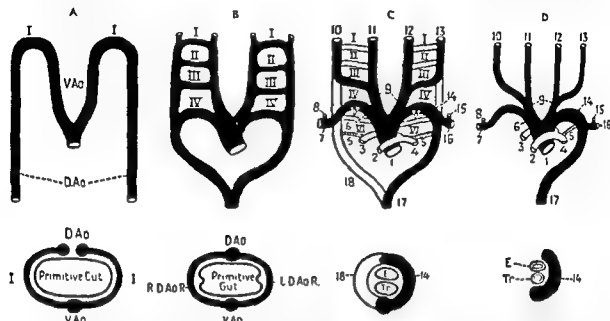

Fig. 63.—Outline of fetal development of the arterial trunk and brachiocephalic arteries (adapted from several sources) Upper row, frontal view of the primitive vascular bed. Lower row, view from above (from Eek, in Mannheimer, E.: *Morbus Caeruleus* [Basel S Karger, 1949]). A, 2–3 weeks. I, first branchial arch artery, DAo and VAo, dorsal and ventral aortae. B, 4 weeks. I–IV, first to fourth branchial arch arteries, DAo and VAo, dorsal and ventral aortae. L DAoR and R DAoR, left and right dorsal aortic roots. C, 6 weeks, and D, at birth. I–VI, first to sixth branchial arch arteries, 1, ascending aorta, 2, pulmonary artery, 3, right subclavian artery, 4, left subclavian artery, 5, left external carotid artery, 6, right external carotid artery, 7, vertebral artery, 8, left external carotid artery, 9, right external carotid artery, 10, left vertebral artery, 11, right vertebral artery, 12, left subclavian artery, 13, right subclavian artery, 14, left external carotid artery, 15, right external carotid artery, 16, left subclavian artery, 17, left descending aorta, 18, right dorsal aortic root, E, esophagus, Tr, trachea

### C. DEVELOPMENT OF THE LARGE ARTERIES

The development of the arteries takes place, on broad lines, parallel to that of the heart. Already in the second embryonic week, small cellular strands of mesodermal origin can be observed cephalad to the primordium of the heart. They become hollowed out and give rise to the *ventral aortae* (91). Where main blood vessels are about to be laid down, a meshwork of these small channels is found. Gradually, some of these primitive channels are enlarged and straightened to form the main blood vessels, and their walls become thickened in

and dorsal aortae, which are at the level of the mandibular arch, are known as the *first aortic (branchial) arches* (Fig. 63). During the subsequent period, five additional pairs of aortic arches are developed between the ventral and the dorsal aortae, although the fifth pair is usually rudimentary in mammals. Each of these arches runs in the corresponding visceral arch in a direction caudal to the mandible.

Concurrently with the fusion of the two cardiac primordia into a single tube, the proximal parts of the ventral aortae become fused to form the ascending aorta. In the fourth embryonic week, a similar fusion of the *dorsal aortae* caudal to the

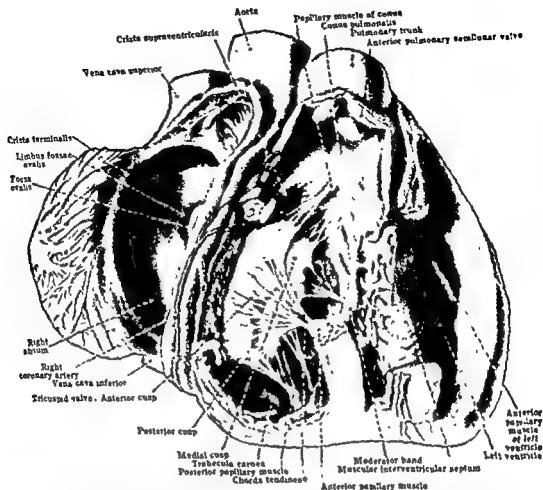

Fig. 65.—Ventral view of the heart with walls of the right atrium and ventricle opened to show their internal configuration. The dissection was planned to show the relations of an unusually well developed moderator band. Position of the foramen ovale is somewhat more cephalic than usual. (From Morris: *Human Anatomy* [10th ed., New York: Blakiston Company, 1912].)

## 2

## Roentgenologic Anatomy and Physiology of the Heart

THE OBJECT of the present chapter is to give an account of such anatomic details and physiologic features as we consider to be of particular importance for the angiocardigraphic interpretation

The *right atrium* consists for the greater part of the atrium of the embryonic heart. Only a small part is formed from the incorporated *sinus venosus*. The borderline between them is marked by a powerful muscular ridge, the *crista terminalis* (Figs. 65 and 66). A muscular network (Fig. 67), extending from the crista to the *annulus fibrosus*, is mainly responsible for the thickness of the wall. In the grooves between the muscular ridges, the wall is, on the contrary, extremely thin. The structure of the network gives reason to suppose that the movement of the plane of the tricuspid valve toward the posterior atrial wall during atrial systole is brought about chiefly by its coarser muscle fibres, which run fairly parallel from the crista terminalis toward the annulus fibrosus. The superior and the inferior parts of the atrium are then brought closer together, whereas the position of the posterior wall is practically unchanged. This is presumably due to the fact that it is anchored by the two venae cavae (Figs. 68 and 69).

A similar muscular network spreads from the crista terminalis around the whole inner wall of the *auricular appendage*, as far as its apex (Fig. 65). It may be inferred

from Figure 69 that the appendage extends far medially, usually as far as the aortic root and the conus region of the right ventricle. Consequently, at angiocardigraphy performed intravenously or by injection directly into the right atrium (Fig. 70), the evaluation of the conus and the pulmonary orifice is hampered by the fact that they are partially overlapped by the contrast-filled auricular appendage. During atrial systole, the appendage moves to the right and becomes contracted at the same time. This concentric contraction of the appendage starts in its apex and continues as a squeezing movement toward the base (Fig. 69).

With increased diastolic filling of the atrium, the aforementioned muscular network hypertrophies, whereas the rest of the wall does not become thickened, or only inappreciably (Fig. 67, E).

As shown in Figures 65, 66, and 68, the inner surface of the sinus venosus is completely smooth. The *superior vena cava* and the *inferior vena cava* open into its superior and inferior part, respectively. It may also be inferred from Figure 69, G-J, that these two veins form a slight angle, which becomes somewhat widened during atrial systole. At angiocardigraphy, the valve of the *inferior vena cava* can sometimes be identified at the mouth of this vein (Figs. 69, I-J, and 73-75). The coronary sinus opens at about this level and slightly to the left (Figs. 73, 74, and 76). On the posterior

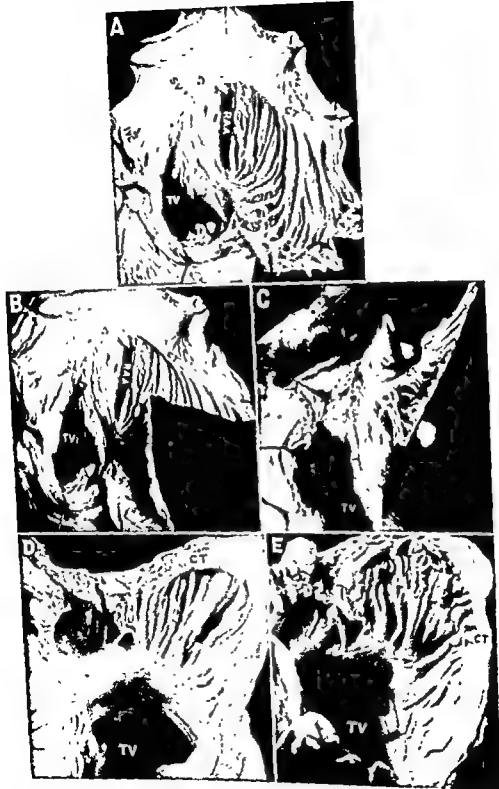

Fig 67 (legend on facing page)



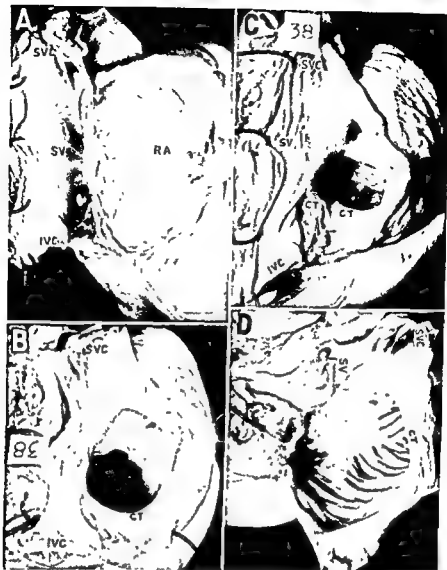

**Fig. 66.**—Right atrium *A*, sinus venosus cut and laid open, *B–D*, crista terminalis (arrow in *A*)—from in front (*B*), severed at the inferior vena cava (*C*) and laid open to show the anterior atrial wall (*D*). *CT*, crista terminalis, *IVC*, inferior vena cava, *RA*, right atrium; *SV*, sinus venosus, *SVC*, superior vena cava



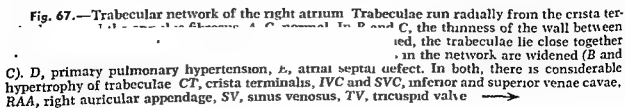

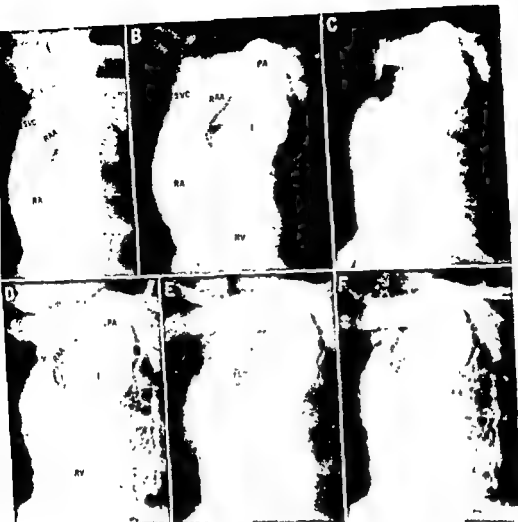

Figure 1. Axial CT scans of the chest at the level of the main bronchi. The images show the right and left main bronchi, the pulmonary arteries, and the aorta. The right main bronchus is labeled 'R' and the left main bronchus is labeled 'L'. The pulmonary arteries are labeled 'PA' and the aorta is labeled 'A'.

Figure 1. Axial CT scans of the chest at the level of the main bronchi. The images show the right and left main bronchi, the pulmonary arteries, and the aorta. The right main bronchus is labeled 'R' and the left main bronchus is labeled 'L'. The pulmonary arteries are labeled 'PA' and the aorta is labeled 'A'.

Vena cava (continued)

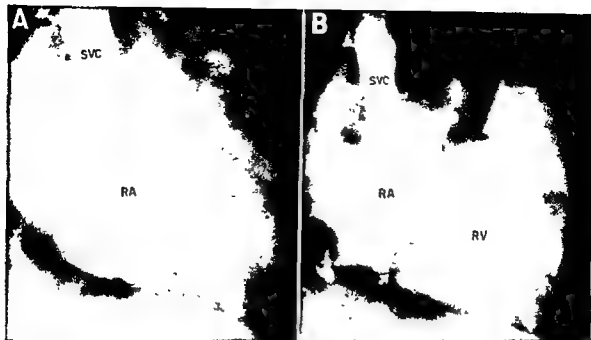

Fig. 68.—Right atrium, patent ductus arteriosus (M.N. 420410). *A*, late diastole, *B*, late systole. During both phases, position of the dorsal wall of the atrium is practically unchanged, whereas the atrioventricular border moves far dorsally. In *B*, arrow points to the annulus fibrosus. *RA*, right atrium; *RV*, right ventricle, *SVC*, superior vena cava.



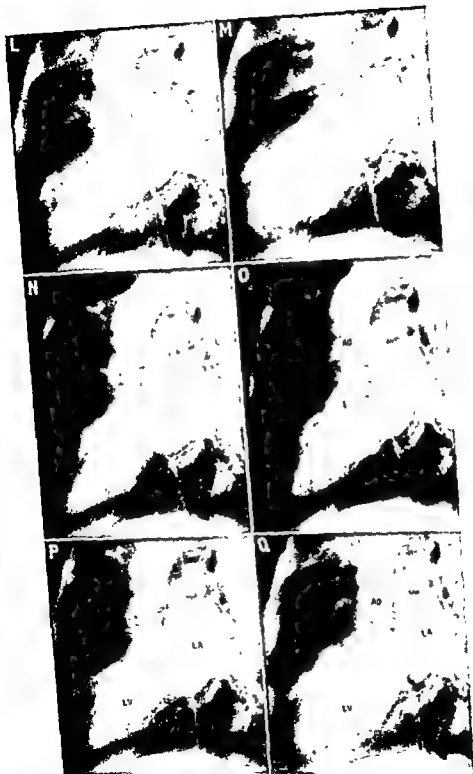

Fig. 69 (cont) —L-Q, conditions during filling and contraction in left atrium and ventricle. Arrow in N points to atrioventricular plane



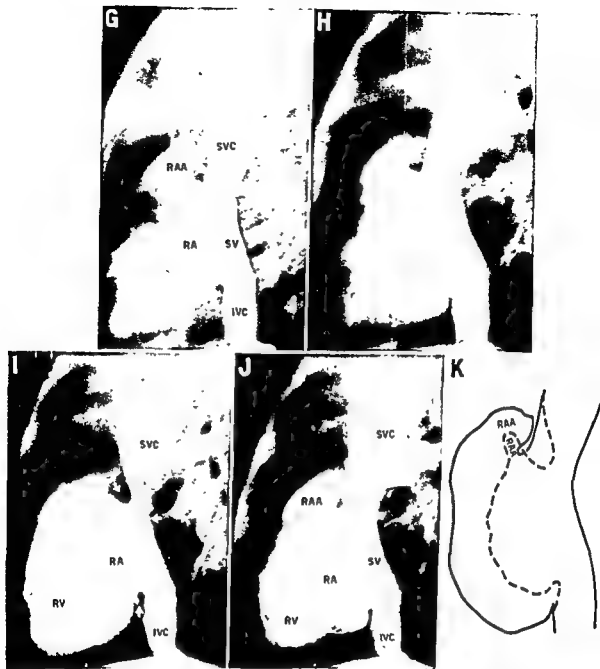

Fig. 69 (cont) —G-J, during atrial systole, the atrioventricular border is shifted dorsally, while the dorsal wall of the atrium remains in the same position. The crista terminalis presses into the lumen like a membrane (I, lower arrow). Sphincter mechanism of the venae cavae is clearly visible. K, collective picture of appearance of atrium in late diastole (solid line) and late systole (broken line) (Continued)



Fig 73.—Right atrium A, valves of the vena cava and the coronary sinus (the latter perforated), B, large valve of the vena cava, extending toward the superior vena cava FO, foramen ovale, IVC, inferior vena cava, TV, tricuspid valve: VCS, valve of coronary sinus, VVC, valve of vena cava.

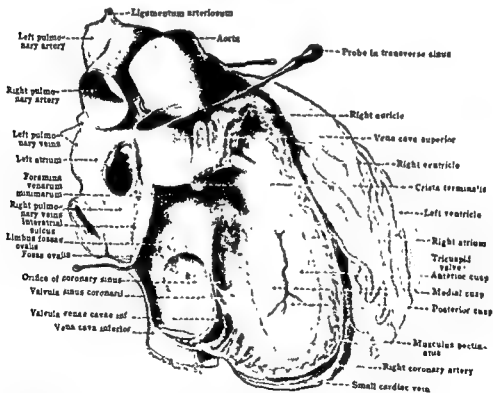

Fig 74 — Probe in transverse sinus  
its internal cc  
pany, 1942] )



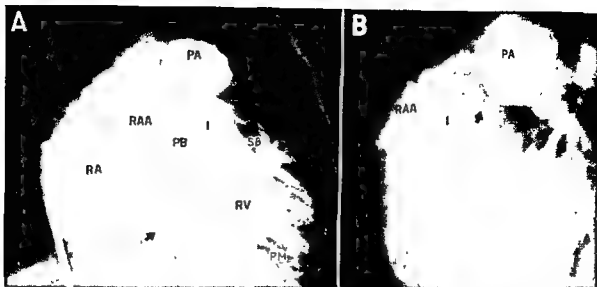

**Fig. 70.**—Valvular pulmonary stenosis. Girl, aged 2 (M.S. 510423). The right atrium is large and the appendage extends as far as the infundibulum. In lateral projection (B) it overlaps the infundibulum and valvular region, increasing the difficulty in evaluating this area. Arrow in A points to the atrioventricular border, arrow in B, to the fused cusps. I, infundibulum, PB, parietal band, PM, papillary muscle, RA, right atrium; RAA, right auricular appendage; RV, right ventricle. SB, septal band, PA, pulmonary artery.



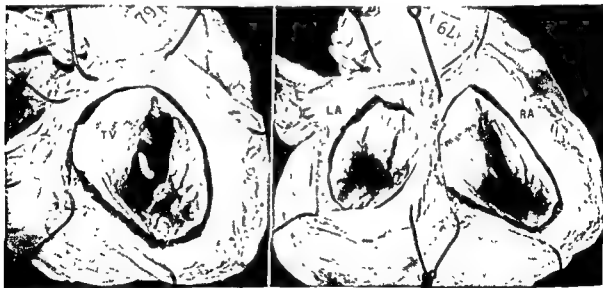

**Fig. 71 (left)**—Tricuspid orifice seen from above. The medical cusp (TV) bulges into the orifice.

**Fig. 72 (right)**—Tricuspid and mitral orifices seen from above. Atrial wall is cut away as far as the atrioventricular border. The annuli fibrosi (solid black line) are obliquely placed, their highest point is at the level of the aortic root and their lowest, posteriorly to the right and to the left, respectively. LA and RA, left and right atria.

wall of the atrium is seen a slight impression (Fig. 69, G-H), caused partly by the right inferior pulmonary vein (Figs. 77 and 78) and sometimes by a local thickening of the wall as well.

In both animals and man, the muscles of the atrial wall extend onto the extremities of the superior and inferior venae cavae

tion of the right side, and that the central ray be directed 20-30° cranially. The anterior cusp of the tricuspid valve is usually smaller than the others. Since the ventricular septum bulges toward the right ventricle, the medial cusp of this valve deviates to the right. The channel formed by the cusps is therefore directed toward the left

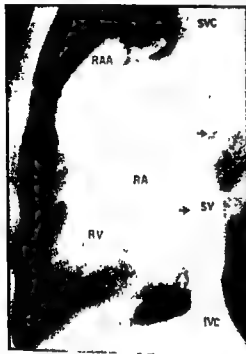

Fig. 77 (left) Decker et al.

ca  
cl

(548, 562) This musculature, which continues farther onto the superior than onto the inferior vena cava, surrounds the vessels like a cuff. The muscular rings contract strongly during atrial systole (120, 325, 395) and probably act as sphincters (Figs. 69 and 79).

Optimal visualization of the tricuspid orifice requires that the patient be in the oblique position, with a 45° anterior rota-

caudal corner of the right ventricle (Fig. 71)

The left atrium differs considerably from the right, with respect both to its structure and to its mode of contraction. The wall is thicker and consists of muscles with a circular arrangement, only the appendage is trabeculated. The parts of the veins incorporated with the atrium occupy a consider-

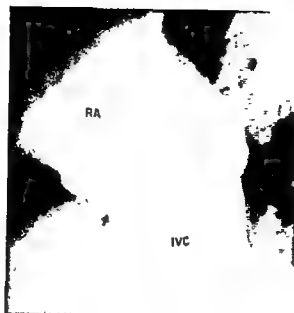

Fig. 75.—Valve of the vena cava. IVC, inferior vena cava, RA, right atrium

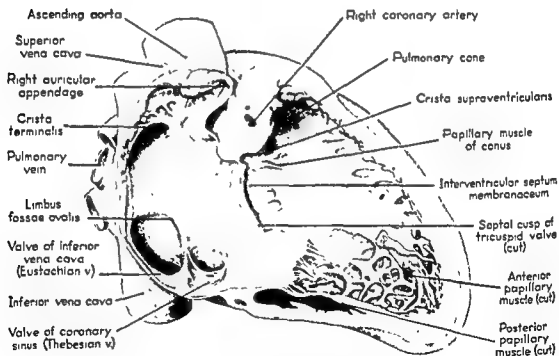

Fig. 76.—Right side of heart opened in a plane approximately parallel to the septa to show the tricuspid valve and the inter-ventricular septum. Charles C.

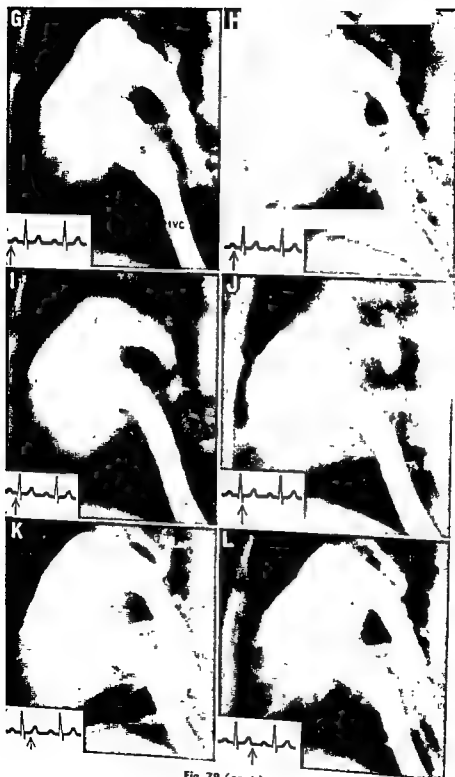

Fig 79 (cont.)

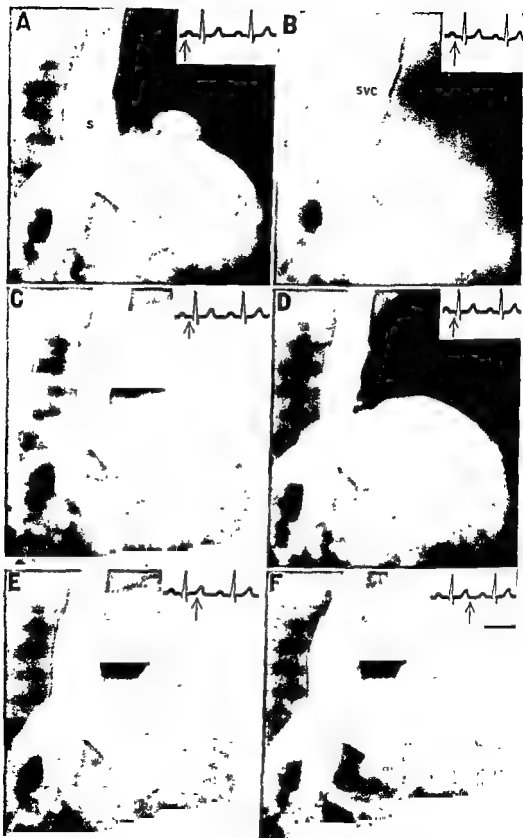

FIG 79 —Variations in the lumen in the extremities of the superior (A–F) and inferior (G–L)

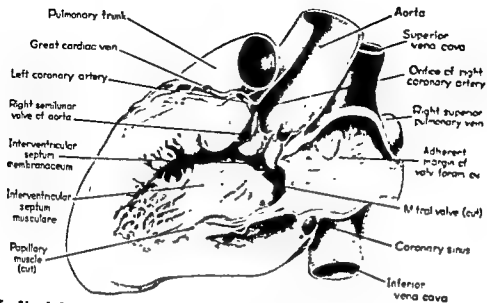

Fig 81.—Left side of heart opened in plane approximately parallel to the plane of the mitral valve.

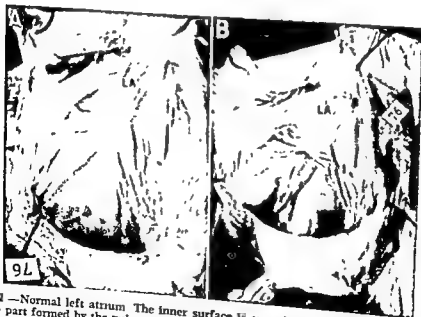

Fig 82.—Normal left atrium. The inner surface is smooth, with no distinct transition between the part formed by the pulmonary veins and the rest of the atrium. The wall is considerably thicker than that of the right atrium (cf Fig 67, p 67). LA, left atrium.



ably larger area than they do in the right atrium. This is apparent from Figure 80, in which no pulmonary veins have taken part in formation of the atrial wall. All these veins drain through the left superior vena cava. The rest of the atrium consists mainly of an appendage of fairly normal size. This is in good agreement with Keith's (378) view that, to all intents and purposes, the primitive left atrium forms the appendage only.

Under normal conditions, the part formed by the veins passes without any marked transition into the remainder of

The annulus fibrosus is demonstrated in Figures 71 and 72. In order for the valvular plane to be depicted with the least possible distortion, the patient must be rotated 45° and the central rays directed 20–30° cranially. The anterior cusp of the mitral valve is generally larger than the posterior and, as a rule, is also somewhat thicker. The posterior cusp is sometimes partly divided into two portions, which are separated by a group of chordae tendineae.

Probably because of the special arrangement of the muscles, the whole atrium contracts concentrically (688), as may be



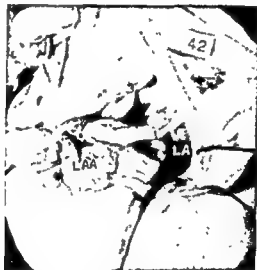

Fig. 80.—Small left atrium in complete anomalous venous return to the left superior vena cava (R J 520127) LA, left atrium, LAA, left auricular appendage

the atrium (Figs 81 and 82). According to Keith (378), this venous segment is demarcated from the rest of the atrium by a prominent muscular fasciculus—the *taenia terminalis sinister*. The superior pulmonary veins usually open laterally and anteriorly to the inferior pulmonary veins (Fig. 3a, p. 4). The two groups are generally separated by the main bronchus, so that the superior vein passes in front of it and the inferior behind it (Fig. 83). On the right side, the superior pulmonary vein runs in approximately the same plane as the main branch of the pulmonary artery or slightly anterior to it. On the left side, the superior pulmonary vein runs partly in front of this artery.

inferred from Figures 69, L–Q, and 84. During atrial systole, the atrioventricular border is drawn toward the veins, whereas the posterior wall is fairly firmly anchored by the pulmonary veins. According to Arvidsson and Odman (23), the atrium is almost completely emptied in atrial systole, this could be confirmed in our series.

The left auricular appendage extends toward the conus region of the right ventricle, between the pulmonary artery and the left ventricle. Its mode of contraction is strongly reminiscent of that of the right (Fig. 85).

As on the right side, the wall muscles continue onto the veins and encircle them. These muscular rings contract during atrial

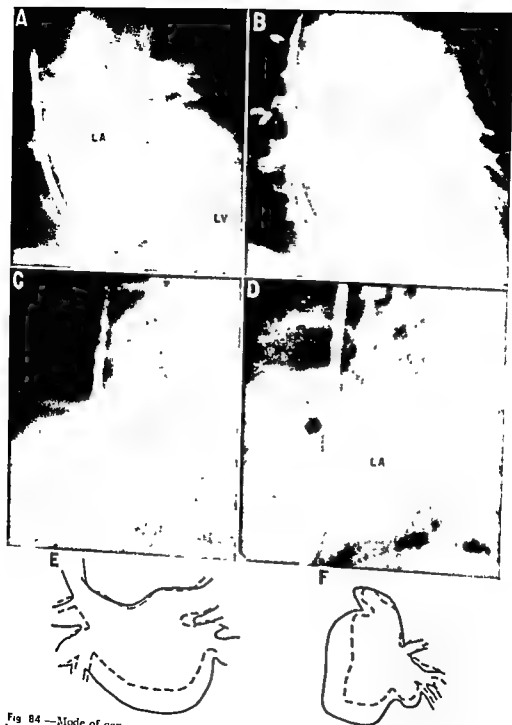

Fig 84 —Mode of ...  
with the atria ...



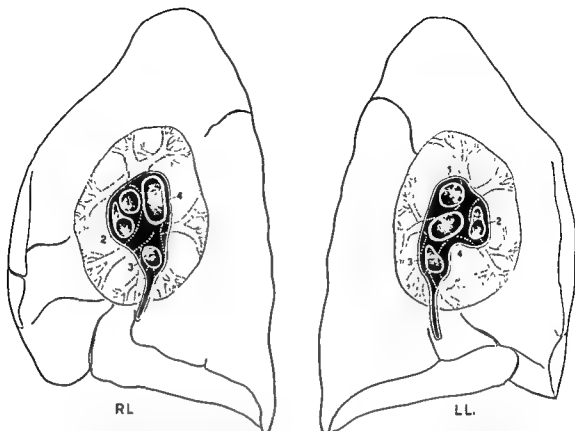

**Fig. 83.**—Position of the pulmonary veins in relation to the bronchi and pulmonary artery in the hilar region. 1, pulmonary artery, 2 and 3, superior and inferior pulmonary veins, 4, main bronchus, *RL* and *LL*, right and left lungs.

systole. They probably act as sphincters (548) (Fig. 86).

**THE VENTRICLES.**—The right ventricle differs in many respects from the left; this applies to both its structure and its function. As seen in Figures 65 and 69, A-F, it may be compared to a pyramid, with the apex at the base, the base at the top, and the base at the front. The left ventricle is

seldom be identified. During ventricular diastole, only the orifice can as a rule be visualized (Fig. 88, B), and the annulus surrounding it appears as a filling defect in the end-diastolic phase (Fig. 68, B). The contrast medium assembled in the pocket between the valvular cusps and the ventricular wall is occasionally seen as a ring surrounding the cusps (Fig. 89).

The part of the right ventricle at the level

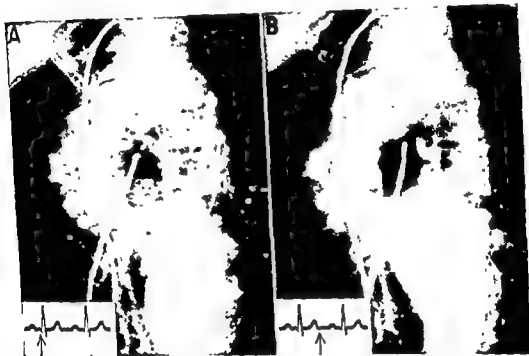

Fig. 86 — Changes in lumen in the proximal part of the pulmonary veins (arrow). A, strong circular contraction in atrial systole, B, relaxation during ventricular systole.

tricularis into two parts differing both in appearance and in function (42, 525, 559, 648). The sinus or inflow tract caudal to the crista supraventricularis is strongly trabeculated (Figs 65 and 87), and papillary muscles arise from its walls. At angiocardiology, the anterior papillary muscle can usually be visualized, and sometimes the posterior as well. A definite change in their shape occurs during the cardiac cycle (Fig 437, p 470).

A bulging valvular plane may be observed during systole (Fig 88, C), but the individual cusps of the tricuspid valve can

of the crista and above it, the infundibulum, conus arteriosus or outflow tract, has, in contrast, a practically smooth wall and no trabeculae in its posterior part. The infundibular opening, the ostium infundibuli, is sometimes slightly narrowed in the anteroposterior direction, owing to bulging of the crista supraventricularis from behind (Figs 88 and 90). The bands issuing from the crista, the parietal on the right side and the septal on the left, run like two ribbons caudally and forward and merge with the trabeculae of the inflow tract (Fig. 90). They are seen on the roentgenogram



*Fig. 85.*—Mode of contraction of the left auricular appendage. Contraction starts in the apex and continues toward the base. A and B, early, and C, late atrial systole. LAA, left auricular appendage.

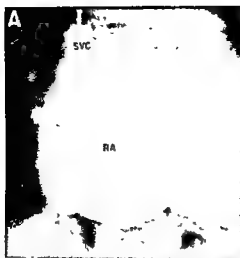

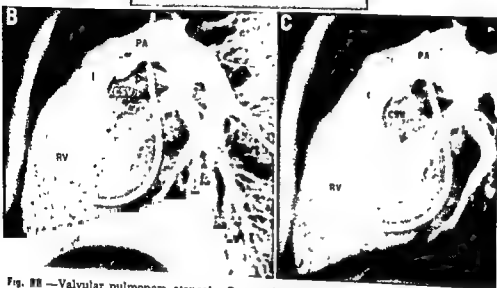

Fig. 88 —Valvular pulmonary stenosis Cusps of the pulmonary valve



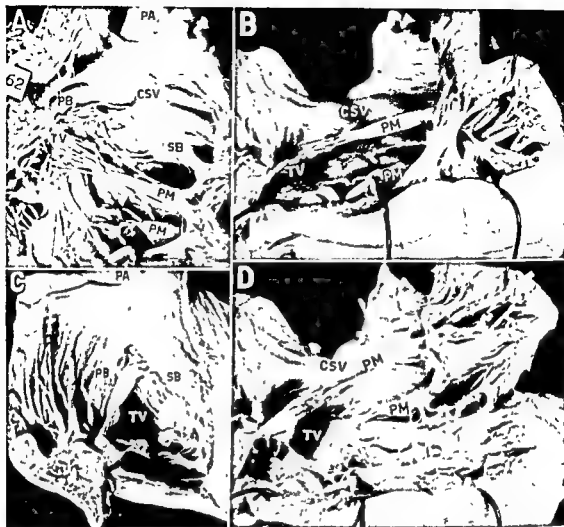

Fig. 87.—Right ventricle. A, ventral wall reflected; B, from the diaphragmatic surface, C, corner reflected to show course of the interventricularis, PA, pulmonary artery, TV, tricuspid valve.



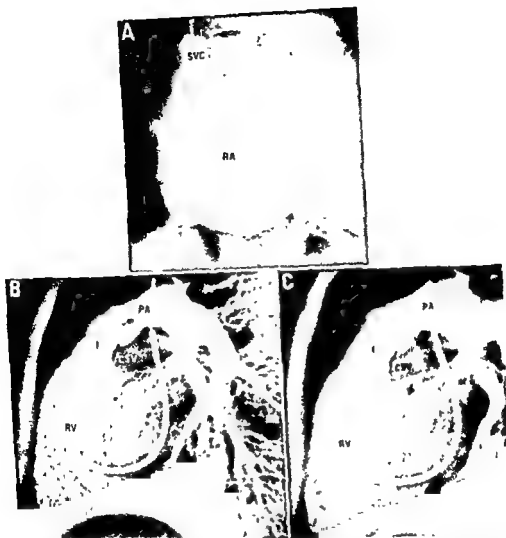

Fig 88.—Valvular pulmonary stenosis. Cusps of the tricuspid valve. Individual cusps are usually difficult to identify. The valvular plane can, however, often be visualized; its appearance varies with the cardiac phase. A, filling of the right atrium during late ventricular systole (arrow points to the valvular plane), B and C, injection into the right ventricle, B in late diastole, C in early systole. CSV, crista supraventricularis, I, infundibulum, PA, pulmonary artery, RA, right atrium, RV, right ventricle, SVC, superior vena cava.





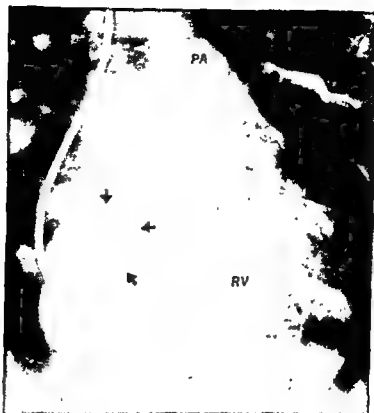

Fig. 89.—During diastole, contrast medium collects between cusps of the tricuspid valve and ventricular wall. The cusps may then appear as a ring-shaped filling defect (arrows) PA, pulmonary artery, RV, right ventricle

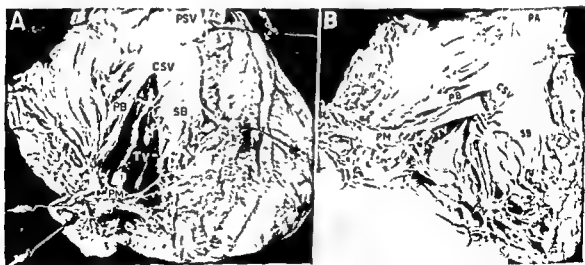

Fig. 90.—Normal case The right ventricle is cut open along the septal border. The septal band, which is thicker and more compact, runs along the septum toward the apex and joins the trabecular network. The parietal band, which is thinner and segmented, runs along the right ventricular wall and is incorporated with the trabeculae. PSV, pulmonary semivalvular valve, SB, septal band, TV, tricuspid valve, PB, parietal band, PM, papillary muscles, CSV, coronary sinus valve.

as two powerful ridges of variable thickness (Fig 201, p. 210). The parietal band gives off a fasciculus which partly surrounds the *ostium venosum*. On the inner aspect of the anterior and right wall is found a longitudinal trabecular network which extends from the region of the semilunar valves toward the base of the ventricle (Figs. 87 and 90). A similar trabecular system runs from the tricuspid area toward the left caudal corner of the ventricle (Fig. 87).

trabeculae, which hypertrophy. Hypertrophy of the actual ventricular wall takes place when the ventricle is forced to work under an increase of pressure (Fig. 93).

The difference between the thickness of the walls of the two ventricles is considerably less in the newborn infant than later in life. This is shown, for example, by our study of nine full-term fetuses without cardiac malformations. Even at this time, however, the wall of the left ventricle is thicker than that of the right. It is true that the wall of the latter is apparently thick, but this must be ascribed more to a strongly

segment of the ventricle (Fig 87). A thick

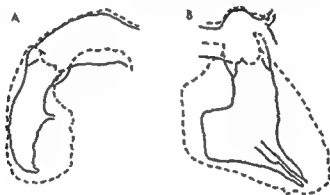

Fig 91.—Mode of contraction of the right ventricle. Broken line, late diastole, unbroken line, midlate systole

muscular trabecula, the *moderator band* (42, 657), sometimes issues from the septal wall, it is attached to the base of the anterior papillary muscle (Fig 65).

During ventricular systole, the *crista supraventricularis* and its two bands are seen to draw the floor of the ventricle like a piston toward the outflow tract, while the ventricular wall is contracted and the base of the ventricle is drawn toward the apex and the conus (Fig 91). Since the heart is fixed to the surface of the diaphragm, the former movement nevertheless causes greater displacement of the conus region than of the diaphragmatic part.

The muscles of the right ventricle consist chiefly of trabeculae, the rest of the wall being fairly thin (Fig 92). When there is increased diastolic filling of the ventricle, it is mainly the *crista supraventricularis* and its two bands, as well as the

developed trabecular system than to thickening of the actual wall muscles (Fig 94). The trabeculation of the left ventricle is also powerful. According to Edwards (219) the adult disproportion between the thickness of the two ventricles is usually established by both anatomic and electrocardiographic evidence by the end of the third

... to occur in the form of a squeezing movement, which starts at the apex and spreads toward the conus.

At the end of diastole, the conus has the appearance of a funnel, with its tip directed toward the *semilunar valves* (Fig. 437, B, p 470). It is wide in the frontal plane in particular and, with the possible exception of the semilunar valve region, its width always exceeds that of the pulmonary artery. In the contracted state, on the

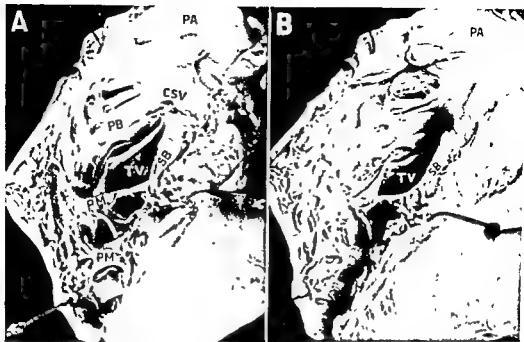

**Fig. 92.**—Right ventricle, normal case. Specimen has been mounted so that its details appear

PB, parietal band, PM, papillary muscles, SB, septal band; TV, tricuspid valve



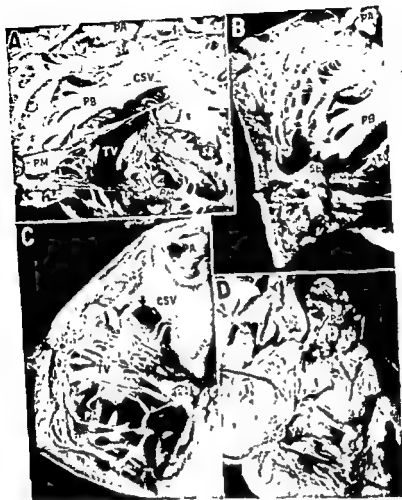

the cut surface D, severe pulmonary stenosis and endocardial vegetations, raised pressure in the right ventricle but no shunt, enormous hypertrophy of the wall muscles CSV, crista supraventricularis, I, infundibulum, PA, pulmonary artery, PB, parietal band, PM, papillary muscles, SB, septal band, TV, tricuspid valve



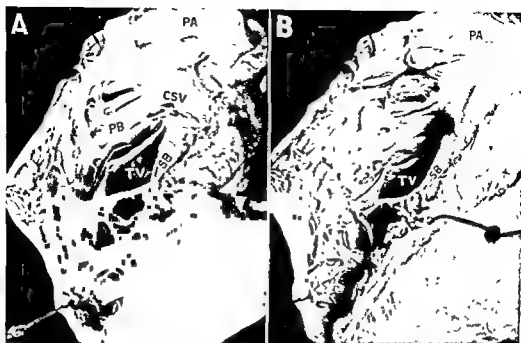

**Fig. 92** —Right ventricle, normal case. Specimen has been mounted so that its details appear in essentially the same arrangement as on the lateral angiocardigram of the right ventricle. The crista supraventricularis bulges slightly into the lumen, as do the septal and parietal bands. Position and direction of the large papillary muscles are seen in A, which is slightly rotated in relation to B, in order to show these details. CSV, crista supraventricularis; PA, pulmonary artery; PB, parietal band; PM, papillary muscles; SB, septal band; TV, tricuspid valve.

contrary, it is tubular, and at the end of systole its width is less than that of the pulmonary artery (Fig. 437, A).

The membranous part of the ventricular septum lies farthest to the rear of the right corner, behind the medial cusp of the tricuspid valve and directly below the crista supraventricularis and its parietal band (Figs. 65 and 76). It is at this site that the majority of ventricular septal defects are found (Fig. 93, C).

In the proximal part of the pulmonary artery is a bulb-shaped dilatation, the *bulb*

quently, in the lateral projection, the right branch is generally projected more caudally than the left and slightly in front of it (Fig. 544, p. 600). The right main branch overrides the left atrium (Fig. 514).

As shown in Figure 95, the pericardial reflection lies high up on the main trunk of the pulmonary artery, slightly before the bifurcation. When the pulmonary artery becomes dilated, the pericardium at its reflection does not become distended to a corresponding degree, but causes an indentation in the lumen (Fig. 185, p. 193).



Fig 95 —The pericardial reflection, which lies high up on the main trunk of the pulmonary artery, slightly anterior to the bifurcation. AO, aorta, PA, pulmonary artery, Per, pericardium

of the pulmonary artery (Fig 509, p 565, Fig 425, p. 460). The *semilunar valves* are never opened so completely that they come into contact with the vessel wall. The blood between the valves and the wall prevents their adherence to it. In normal cases, it is difficult to visualize the whole of the semilunar valves at angiocardiology, particularly during systole. The valvular plane is usually easy to identify, owing to the "waist" which appears in the outline between the bulb and the infundibulum.

The right main branch of the pulmonary artery runs obliquely downward to the right, whereas the left main branch runs backward and somewhat to the left. Conse-

During ventricular systole, the valvular plane, together with the main trunk of the pulmonary artery, moves caudally, and there is concurrent dilatation of the artery, owing to the increased blood volume (Fig. 91). During diastole, the valvular plane returns successively to its original position.

Two of the cusps of the pulmonary valve border on the aorta, whereas the third lies anteriorly to the left. The designation of the cusps varies in the literature. In view of the embryologic development and of the often abnormal position of the great vessels in congenital heart disease, we have considered it most suitable to denote them as the *right posterior, left posterior* (both of these



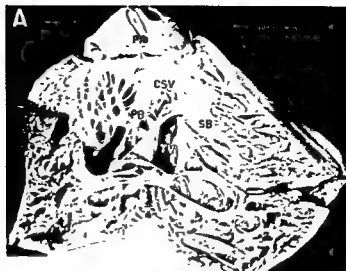

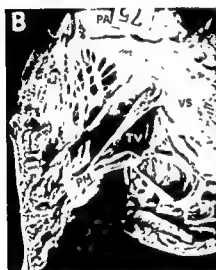

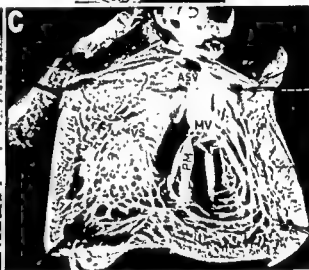

left  
ter  
lue  
ral  
tri-

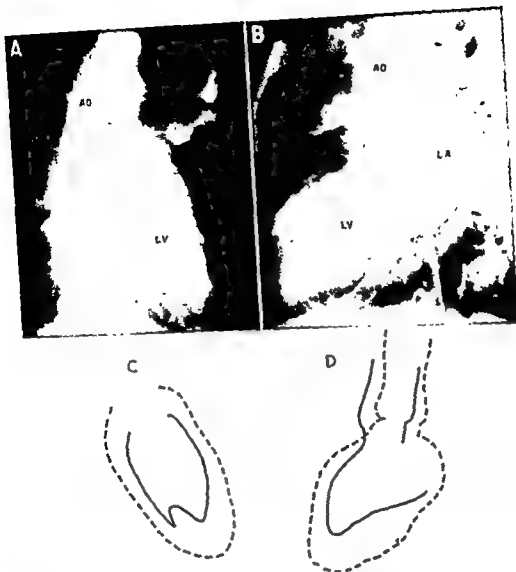

Fig 97 — Left ventricle, normal case. A and B, in diastole, its shape more rounded than that of the right ventricle, C and D, mode of contraction, diastole (broken line), systole (solid line). The ventricle contracts fairly concentrically AO, ascending aorta, LA, left atrium, LV, left ventricle



bordering on the aorta) and the *anterior* cusp (Fig. 96).

As may be inferred from Figures 69, L-Q, and 97, the *left ventricle* has a more rounded form than the right. The band formation which is so typical of the right ventricle is lacking (Fig. 98). The trabeculation is mainly present in the apex region and along the left wall, i.e., within the inflow tract. Both large *papillary muscles* (Fig. 98) arise from the anterior and posterior walls of the apex region. The septal surface, on the contrary, is largely smooth, and only a few thin muscular bands run

to be mainly the trabeculae that become hypertrophied (Fig. 100). If, on the other hand, it has to work under raised pressure, e.g., in aortic stenosis, hypertrophy is more or less confined to the actual musculature of the wall (Fig. 100).

The *conus* is short and has no distinct borderline in the caudal direction (Fig. 69). It is delimited medially by the septum, laterally and posteriorly by the anterior cusp of the mitral valve and anteriorly by the anterior wall of the ventricle. The membranous part of the septum lies inferior to the commissure between the right anterior

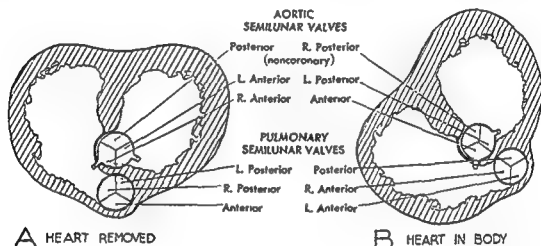

Fig. 96.—Diagrams showing bases for the two common systems of naming the semilunar valves. (IN A Thomas, Publisher, 1953).)

along it from the conus region toward the apex. The ventricular walls are thick and consist of a muscular mass with a largely circular course. This is presumably the reason why the left ventricle contracts more concentrically than the right (Fig. 97). The contraction starts at the apex and spreads toward the conus (Fig. 99). During systole, a retraction of the wall in the posterior left part of the apex region is seen in many cases. It is probably due to contraction of the coarse trabeculae which run from the region of the mitral ring toward the apex.

When the left ventricle is obliged to deal with a greater blood volume than normally, e.g., in patent ductus arteriosus, it seems

and the posterior aortic cusps (Figs. 46 and 81). During systole, the conus and the semilunar valves move caudally to a lesser degree than on the right side. The movements of the apex region toward the conus are, on the contrary, more marked than on the right side. In the beginning of diastole, when filling of the ventricle is rapid, the anterior cusp of the mitral valve is displaced forward and to the right. This causes narrowing of the infundibulum, as can be inferred from Figures 69, 99, and 101. As the blood flow to the ventricle ebbs, a gradual dilatation of the infundibulum takes place, and becomes maximal in the first part of systole (Fig. 101).



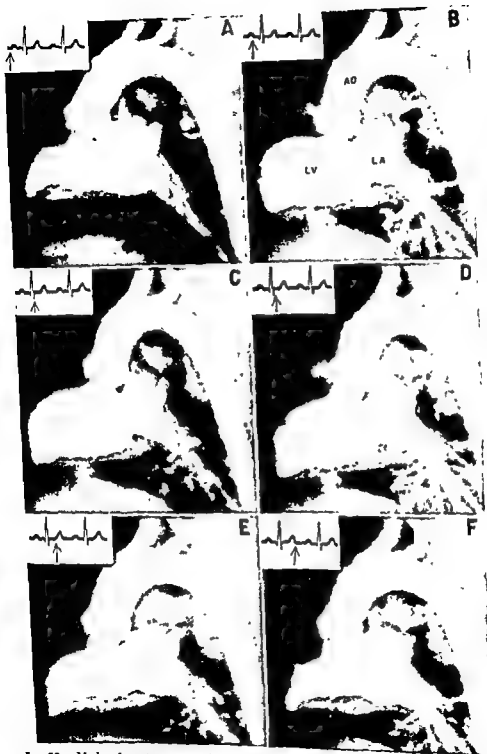

Fig 99 —Mode of contraction of left ventricle in the dog, conditions are similar to those in man. At the S wave, a change in shape is seen, particularly in the apex region (C) AO, aorta, LA, left atrium, LV, left ventricle

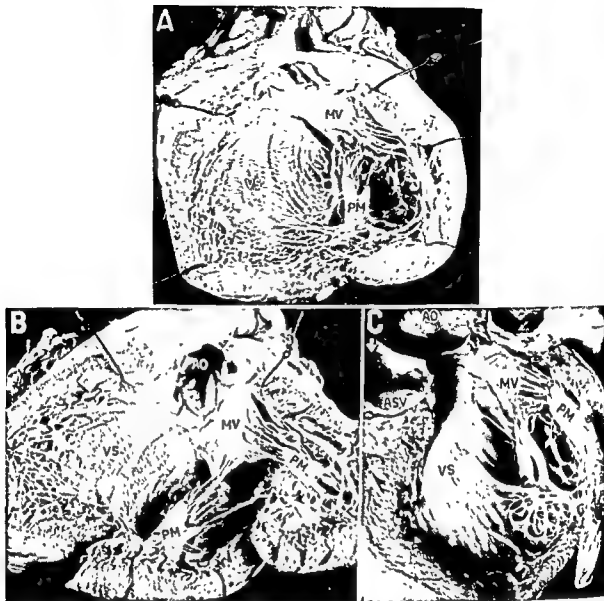

Fig. 98.—Left ventricle A and B, normal case. The septal wall is almost smooth. Only the strands of trabeculae run from the cusps of the aortic valve toward the apex. Trabeculation in the sinus of Ventricle of Ventricle through the mitral valve, MV, mitral valve, PM, papillary muscles, VS, ventricular septum

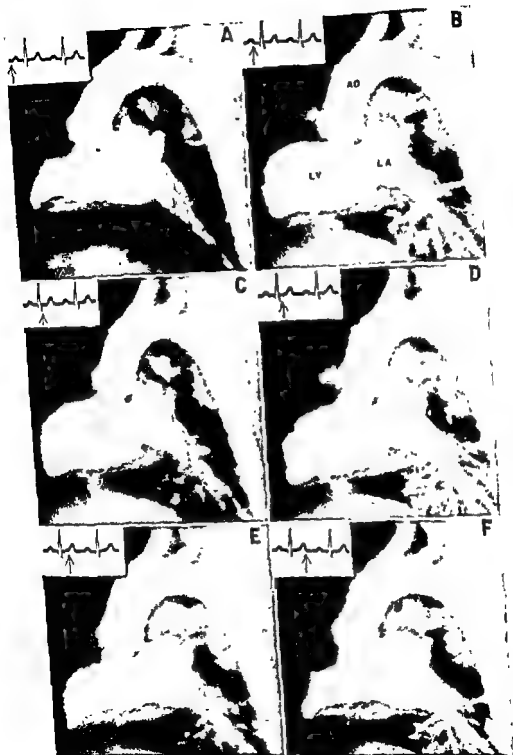

Fig 99 —Mode of contraction of left ventricle in the dog, conditions are similar to those in man. At the E wave, a change in shape is seen, particularly in the apex region (C). AO, aorta, LA, left atrium, LV, left ventricle

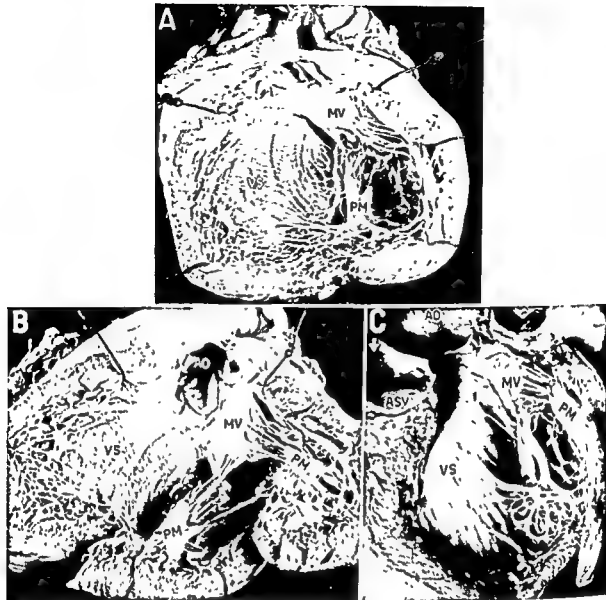

Fig. 98.—Left ventricle A and B, normal case The septal wall is almost smooth Only thin

left ventricle has not yet left any marked traces AO, aorta, ASV, aortic semilunar valve; MV, mitral valve, PM, papillary muscles, VS, ventricular septum





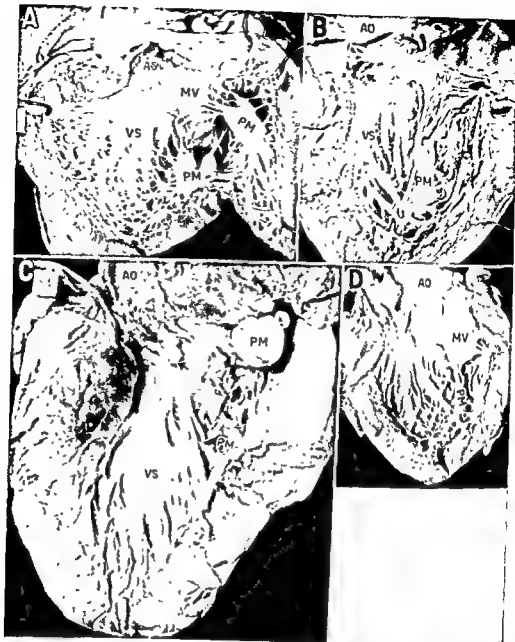

**Fig 100.**—Appearance of left ventricle A, atrial septal defect, normal trabeculation and thickness of the wall B, ventricular septal defect (arrow) with left to right shunt, distinct hypertrophy of trabeculae, left normal left ventricle size, normal thickness of the wall muscles C, subaortic stenosis (arrow), enormous hypertrophy of the wall muscles, hypertrophy of the trabeculae is marked D, postductus arteriosus with a pulmonary artery aneurysm, appearance is the same as in B, PM, papillary muscles, VS, ventricular septum.



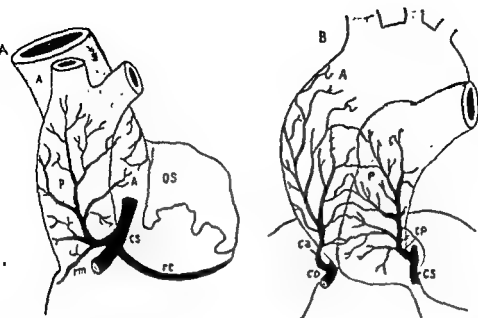

**Fig 102** —The vasa vasorum of the aorta and pulmonary artery. *Left*, cardiopulmonary artery, *right*, cardio-aortal and cardiopulmonary artery and the numerous anastomoses between these two vessels *A*, aorta, *ca*, cardio-aortal artery. *CD*, right coronary artery; *CP*, cardiopulmonary artery, *CS*, left coronary artery, *OS*, left atrium, *P*, pulmonary artery, *rc*, circumflex branch, *rm*, myocardial branch (Redrawn from Muratori, G, Arch. sc med 82.24, 1916 )



The proximal part of the *aorta*—like that of the pulmonary artery—presents a bulb-shaped dilatation, the *bulb of the aorta* (Fig. 574, p. 629). Under normal conditions, the aortic root lies dorsally to the conus region of the right ventricle. Consequently, in the frontal view at angiocardiology, it is entirely or partially overlapped by this region. At the end of ventricular systole, or when the right segment of the crista supraventricularis is displaced forward, the right segment of the aortic root is visualized in the angle formed by the infundibulum and the sinus region of the right ventricle (Fig. 269, p. 286). Two of the *cusps of the aortic valve* border on the pulmonary artery, and one lies posteriorly to the right (Fig. 96). For the same reasons as those brought forward earlier, we denote them as the *right anterior*, *left anterior* (both bordering on the pulmonary artery), and the *posterior* or *noncoronary* cusp.

**THE CORONARY ARTERIES.**—The *left coronary artery* arises in the wall of the left anterior sinus of Valsalva and runs laterally and ventrally between the root of the pulmonary trunk and the left atrium (43, 548). After a short distance, it divides into two branches: the *anterior descending branch*, which runs caudally in the anterior longitudinal sulcus as far as the apex of the heart, and the *circumflex branch*, which swerves round the base of the left atrium and runs in the coronary sulcus as far as the diaphragmatic surface of the heart (Fig. 3a). From these main branches are given off a number of small branches to the myocardium, the ventricular septum, the left atrium, and the aortic root. Anastomoses are also present, particularly between the circumflex branch and the right coronary artery (Fig. 3a, B).

The *right coronary artery* takes its origin from the right anterior sinus of Valsalva and runs laterally in the groove between the pulmonary conus and the right atrium (Fig. 3a). It then follows the base of the right atrium along the coronary sulcus and reaches the posterior longitudinal sulcus. Here, it divides into two branches: a large

one, the *posterior descending branch*, which follows the posterior longitudinal sulcus, and a smaller one, which anastomoses with the circumflex branch of the left coronary artery. Several large branches are given off from the right coronary artery to the myocardium of the right ventricle, the ventricular septum, the right atrium, and the aortic root.

Like all the arteries of the human body, the coronary arteries may exhibit more or less marked anatomic deviations from the normal; they have been studied in detail by Guglielmo and Guttadauro (193, 194, 195), among others.

In hypertrophy of the ventricular musculature on one or the other side, dilatation of the corresponding coronary artery is generally observed, as a result of the increased blood flow. Conversely, in underdevelopment of one ventricle, a decrease in width of the corresponding coronary artery is seen.

The coronary arteries communicate with the rest of the systemic circulation through a system of anastomoses (195), via the nutrient arteries of the aorta and pulmonary artery, i.e., the cardio-aortal and cardiopulmonary arteries (499) (see Fig 102).

**THE CORONARY VEINS.**—The coronary veins run parallel to the branches of the coronary arteries. They return blood to the right atrium via the coronary sinus.

The *great cardiac vein* originates in the epicardium of the anterior longitudinal sulcus (Fig. 3a). When it reaches the coronary sulcus, it swerves dorsally and follows the base of the left atrium. It empties into the distal end of the coronary sinus.

The *middle cardiac vein* has its course in the posterior longitudinal sulcus. It receives blood chiefly from the ventricular septum and the adjacent parts of the ventricular walls. It empties into the coronary sinus slightly before the opening of the latter into the right atrium.

The *small cardiac vein* lies in the coronary sulcus, at the base of the right atrium. This vein also empties into the coronary sinus, close to its opening in the right atrium.

## CALIBRATED PHONOCARDIOGRAPHY

PHONOCARDIOGRAPHY involves the recording of the vibrations of the chest wall caused by the sound phenomena of the heart. The wider clinical use of the method has been delayed by the technical difficulties, which are greater than those associated with electrocardiography. A prerequisite is for the method to be reproducible, in order to permit comparisons between tracings from the individual patient on different occasions and between the tracings from different patients. The errors of the method are still far from negligible and are due to many factors, such as the variation in thickness of the thoracic wall and the difficulty in placing the microphone over the exact area of the maximal vibrations. An international standardization of phonocardiography has been discussed on several occasions, but has not yet been effected.

A more detailed technical description of earlier methods, as well as a presentation of the fundamental acoustic principles, has been given in previous papers. They also include references to earlier works in this field (461, 463).

The apparatus used for recording the phonocardiograms in this book is constructed according to the principles reported in 1940 by Mannheim (461). The filters are not, however, of the sharp cut-off type band-pass filters described there. The

method has been simplified by excluding the low-pass filters, so that our apparatus now contains only high-pass filters. This is because the decrease in amplitude of the heart sound phenomena with increasing frequency makes low-pass filters superfluous. Five different filters are used, we have designated them according to the frequency which actually appears with the highest amplitude in the records. These "standard frequencies" are 25, 50, 100, 200 and 400 cycles per second (cps). Thus, each standard frequency is situated 1 octave from its neighbor. The frequency ranges actually recorded with the respective bands are: 12-50, 25-100, 50-200, 100-400 and 200-800 cps.

In addition to these five filters, the apparatus is equipped with a filter having the same frequency response as the human ear. With this filter, a record is obtained which reproduces the different frequencies as they are heard on auscultation of the chest wall, i.e. the "ear-like" tracing. The attenuation curves of the filters (1-6) are shown in Figure 104. Figure 105 indicates, on a linear scale, how different frequencies actually appear in the five bands, if the decrease in amplitude of the vibrations with rising frequency is taken into account. The curves in Figures 104 and 105 represent the frequency response of the whole apparatus from microphone to record.

The microphone is of the type

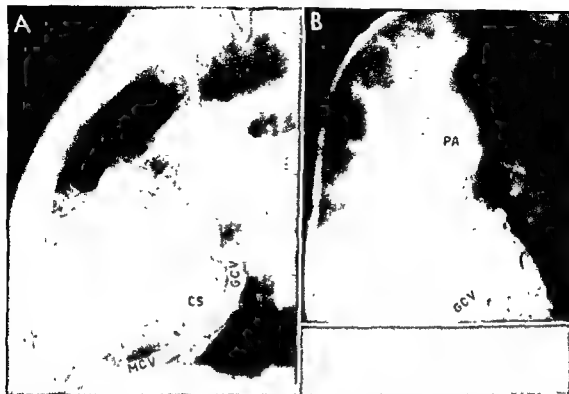

Fig. 103.—Venous anastomoses between coronary and systemic veins. Boy, aged 9 (K 451030). A richly branched venous network spreads around the large vessels, it forms a communication between the coronary veins and the large venous trunks CS, coronary sinus, GCV and MCV, great and middle cardiac veins, PA, pulmonary artery.

There are also a number of small veins, such as the posterior vein of the left ventricle and the anterior cardiac veins, which empty either into the coronary sinus or its branches or else directly into the right atrium.

According to Ovenfors (521), a network of small veins spreads from the heart veins along the large venous trunks, they are in direct communication with the large venous trunks in the upper part of the mediastinum (see Fig. 103)

## CALIBRATED PHONOCARDIOGRAPHY

PHONOCARDIOGRAPHY involves the recording of the vibrations of the chest wall used by the sound phenomena of the heart. The wider clinical use of the method has been delayed by the technical difficulties, which are greater than those associated with electrocardiography. A prerequisite is for the method to be reproducible, in order to permit comparisons between tracings from the individual patient on different occasions and between the tracings from different patients. The errors of the method are still far from negligible and are due to many factors, such as the variation in thickness of the thoracic wall and the difficulty in placing the microphone over the exact area of the maximal vibrations. An international standardization of phonocardiography has been discussed on several occasions, but has not yet been effected.

A more detailed technical description of earlier methods, as well as a presentation of the fundamental acoustic principles, have been given in previous papers. They also include references to earlier works in this field (461-463).

The apparatus used for recording the phonocardiograms in this book is constructed according to the principles reported in 1940 by Mannheim (461). The filters are not, however, of the sharp cut-off type band pass filters described there. The

method has been simplified by excluding the low-pass filters, so that our apparatus now contains only high-pass filters. This is because the decrease in amplitude of the heart sound phenomena with increasing frequency makes low-pass filters superfluous. Five different filters are used; we have designated them according to the frequency which actually appears with the highest amplitude in the records. These "standard frequencies" are 25, 50, 100, 200 and 400 cycles per second (cps). Thus, each standard frequency is situated 1 octave from its neighbor. The frequency ranges actually recorded with the respective bands are: 12-50, 25-100, 50-200, 100-400 and 200-800 cps.

In addition to these five filters, the apparatus is equipped with a filter having the same frequency response as the human ear. With this filter, a record is obtained which reproduces the different frequencies as they are heard on auscultation of the chest wall, i.e., the "ear-like" tracing. The attenuation curves of the filters (1-6) are shown in Figure 104. Figure 105 indicates, on a linear scale, how different frequencies actually appear in the five bands, if the decrease in amplitude of the vibrations with rising frequency is taken into account. The curves in Figures 104 and 105 represent the frequency response of the whole apparatus from microphone to record.

The microphone is of the dynamic type,

which is more sensitive than the crystal microphone used earlier.

The phonocardiographic tracings reproduced in this volume were recorded with apparatus manufactured by the Elema Co, Stockholm. Two types were used. The larger

tained with these two types of apparatus

A built-in device insures that the sensitivity of the apparatus remains constant. The figure for the degree of amplification gives the amplification in relation to the maximal amplification. In Figure 386, A

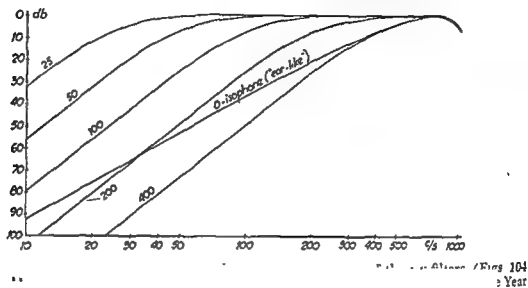

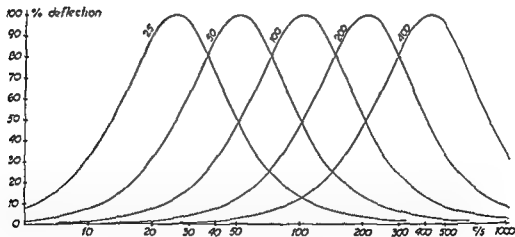

Fig. 105.—Calibrated phonocardiography. The standard frequencies of the five frequency bands

of them permits simultaneous recording of three channels and is connected to a six-channel electrocardiograph for photographic recording. The smaller apparatus has one phonocardiographic channel and is combined with an Elmqvist direct-writing jet-recorder electrocardiograph with two galvanometers. Identical tracings are ob-

(p. 420), for example, the figure given is 1, 20 and in Figure 386, C, it is 1/100. Equally high amplitudes in both figures thus designate sound phenomena that are five times as weak in the former case as in the latter. This method is known as calibrated phonocardiography.

RECORDING TECHNIQUE.—All the chil-

dren were examined in the supine position and, if possible, when holding the breath. No sedatives were given.

In the case of infants and small children, a special chest piece was attached to the microphone. The microphone was supported by hand and light pressure exerted on the skin. A prerequisite for reproducible tracings is that the microphone be kept air-tight against the skin. On the other hand, excessive pressure will diminish the amplitudes (461). We have obtained better results with manual support of the microphone than with the application of rubber straps.

During the recording of pathologic sound phenomena, the microphone was consistently placed over the maximal point of audibility.

During the past few years, a more comprehensive phonocardiograph examination has been performed routinely. Recordings have been made over the following areas:

- the apex,
- the second left interspace  
(2nd L I.S.)
- the second right interspace  
(2nd R I.S.).

and, if required, the third or fourth left interspace, or other areas over which significant auscultatory findings have been reported.

Great patience is required in the examination of small children. In some cases, satisfactory tracings can be made only when the patient is asleep.

#### THE PHONOCARDIOGRAM OF HEALTHY CHILDREN

In most phonocardiograms of healthy children, four heart sounds and a faint systolic murmur can be recorded.

The first heart sound is caused by several factors, e.g., the closure of the atrioventricular valves (461). Its average duration is 0.10 sec, and it is rarely split. The early systolic click found in cases both of pulmonary dilatation and of aortic disease is not

caused by the first heart sound, but originates from vibrations in the pulmonary artery and the aorta (417).

The second heart sound is of well established origin. It occurs on closure of the semilunar valves and marks the end of systole.

From the practical viewpoint, splitting of the second sound, i.e., its differentiation into one aortic and one pulmonary component, is of paramount importance. Leatham (416) showed, by means of simultaneous phonocardiographic recordings in the mitral and pulmonary areas, that in normal persons—most conspicuously in children—the second sound is always split over the pulmonary orifice. He found the first component to be due to closure of the aortic valve, and the second, to closure of the pulmonary valve. The splitting was most prominent at the end of inspiration. In left bundle-branch block, the aortic component occurs after the pulmonary one, but in nearly all other conditions—in both normal and pathologic cases—closure of the pulmonary valve invariably ends systole. If the pulmonary component is small and delayed, valvular pulmonary stenosis can be suspected. If its amplitude is increased, pulmonary hypertension is suspected.

ent.

mark

ally seen on the ECG

The third heart sound is low pitched and therefore is not, as a rule, heard on auscultation. It can be recorded in about 80 percent of normal children. It occurs in early diastole, about 0.13 sec after the beginning of the second sound and is due to muscular vibrations of the ventricular walls during the phase of rapid filling. It coincides with the descending limb of the r wave on the plethogram. The third sound is best auscultated and recorded over the apex, with the patient in the left recumbent position.

The auricular sound is recorded about 0.12 sec after the beginning of the P wave on the ECG and is caused by atrial contraction. Under normal conditions it is recorded only below 100 cps, but in pathologic cases it may be higher pitched and of longer

plitude. It is not heard on auscultation in normal cases.

The *physiologic systolic murmur* is, according to Levine (426), always of grade 1 or 2, i.e., "very slight" or "slight." It is best heard or recorded over the pulmonary orifice or lower down at the left sternal border, but sometimes it is distinctly audible over the apex or the whole precordium.

It is remarkable that, on the grounds of technical difficulties, most phonocardiographic studies give little information regarding the physiologic systolic murmur

(see Fig. 388, A, p. 422). It is due to the high velocity of flow through the pulmonary valve. The stroke volume is approximately the same during exercise and at rest (345), whereas the ejection time of the ventricles is shortened during exercise, on heavy work it is only half that at rest (see Fig 117, p 121). This implies that the velocity of flow is doubled, thus producing a murmur of the same nature as that in atrial septal defect with a pulmonary flow twice the size of the systemic flow. In this form of heart disease, the ejection time of the right ven-

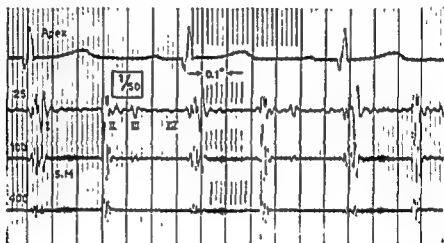

Fig. 106.—Phonocardiogram in a healthy child. Boy, aged 5 (SE 471219) I, 1st sound, II, 2nd sound, III, 3rd sound, IV, auricular sound, SM, systolic murmur. Boxed figure denotes degree of amplification, other figures denote standard frequencies of the filters.

(454, 461). Improvements in the technique have now made it possible to obtain a true record of a faint systolic murmur in all children examined. The murmur is low pitched and has small amplitudes and does not, as a rule, reach the highest frequency range.

Mannheimer and Paulin (530) made the following observations in a series of 24 normal children. At rest and after the administration of dihydroergotamine, the shape of the murmur was that just described. After exercise or the inhalation of amyl nitrite, the cardiac output increased, and the systolic murmur became stronger and protosystolic in time. Its nature was similar to that found in atrial septal defect and in anomalous drainage of pulmonary veins

tricle is normal, but, with a stroke volume that is twice as large as normal, the velocity of flow will be doubled.

The normal phonocardiogram is illustrated in Figures 106 and 387 (p. 421).

#### ELECTROCARDIOGRAPHY

The ECG was recorded with a six-channel photographic electrocardiograph, or sometimes with a direct-writing ECG apparatus with jet recorders (Mingograf). Both apparatuses are manufactured by the Elema Co., Stockholm, according to Elmqvist's design.

The standard leads, unipolar extremity leads and chest leads from  $V_1$  to  $V_6$  were recorded routinely. Additional chest leads were sometimes used.

## PHYSICAL WORKING CAPACITY

In evaluating the physical working capacity of patients with heart disease, it is highly important not to rely on statements in the history but to make objective tolerance tests. It is not uncommon for cardiac symptoms to appear after "heart disease" has been diagnosed by a physician, despite the presence of only a physiologic murmur. In children, it is especially difficult to obtain a correct idea of the degree of severity of the symptoms from the parents' statements alone. As a rule the symptoms are exaggerated, but sometimes the reverse applies.

Various kinds of exercise tolerance tests have been used (112, 113, 509). We have used that of Sjostrand and Wahlund (607, 679). Several investigations have shown the merits of this method in the evaluation of both acquired (346, 679) and congenital heart disease (366), as well as in postinfectious myocarditis (55).

With this method, the physical working capacity is defined as the work, in  $\text{kgm}$  per minute, that can be performed by the patient sitting on a bicycle ergometer, with a pulse rate of 170 per minute, and in a relatively steady state. The load is increased stepwise every six minutes, and the pulse rate is counted at rest and after two, four and six minutes' work at each load. A steady state is considered to exist when the pulse rate does not increase more than 10 beats per minute during the last four minutes of each working period. The load should be increased until the pulse rate reaches 150 to 170 per minute. The initial load should be chosen so that the patient can carry out work at two or three different loads. For healthy adult men in ordinary training, it is usual to choose 300, 600, and 900  $\text{kgm}$  per minute, and for women, 200, 400, and 600  $\text{kgm}$  per minute. Since a linear relation exists between pulse rate and work load, the patient's physical working capacity can be obtained by interpolation or extrapolation (see Fig. 107). If a steady state is not reached, the working capacity is calculated

as a somewhat lower value than the greatest load carried out by the patient, provided that the pulse rate has reached 160 to 170 beats per minute.

The respiration rate is determined at rest and after three minutes' work at each load. For recording of the electrocardiogram, the chest leads are used, with the reference electrode placed on the forehead (609). Recordings are made after five minutes' work at each load, as well as before the test. Immediately after it is ended, and four minutes later. An orthostatic test is also made.

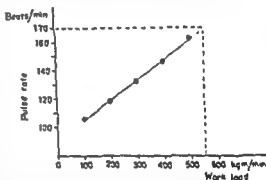

Fig. 107.—Exercise tolerance test in a healthy boy, aged 10. The rise in pulse rate is in linear relation to the increase in work load. The physical capacity, defined as the work in  $\text{kgm/min}$  performed at a pulse rate of 170/min, is obtained by extrapolation. In this case, the working capacity was 550  $\text{kgm/min}$ .

the ECG and pulse rate being recorded after eight minutes in the erect position.

The exercise tolerance test is discontinued if subjective discomforts are felt or if electrocardiographic changes appear. In aortic stenosis, the test is not continued to a higher pulse rate than 130 to 150 per minute. In cases with a large left to right shunt, it is often impossible to continue the test beyond a pulse rate of 150 per minute, since the fall in arterial oxygen saturation is too great.

... the maximum tolerance is not reached at a pulse rate of 170 per minute. At this pulse rate, the oxygen intake in a young healthy man in good training is about



plitude. It is not heard on auscultation in normal cases.

The *physiologic systolic murmur* is, according to Levine (426), always of grade 1 or 2, i.e., "very slight" or "slight." It is best heard or recorded over the pulmonary orifice or lower down at the left sternal border, but sometimes it is distinctly audible over the apex or the whole precordium.

It is remarkable that, on the grounds of technical difficulties, most phonocardiographic studies give little information regarding the physiologic systolic murmur

(see Fig. 388, A, p. 422). It is due to the high velocity of flow through the pulmonary valve. The stroke volume is approximately the same during exercise and at rest (345), whereas the ejection time of the ventricles is shortened during exercise; on heavy work it is only half that at rest (see Fig. 117, p. 121). This implies that the velocity of flow is doubled, thus producing a murmur of the same nature as that in atrial septal defect with a pulmonary flow twice the size of the systemic flow. In this form of heart disease, the ejection time of the right ven-

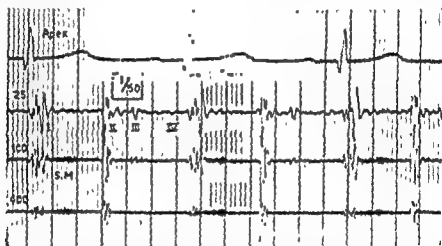

Fig. 106.—Phonocardiogram in a healthy child. Boy, aged 5 (S.E. 471219) I, 1st sound; II, 2nd sound, III, 3rd sound, IV, auralicular sound, SM, systolic murmur. Boxed figure denotes degree of amplification, other figures denote standard frequencies of the filters.

(454, 461). Improvements in the technique have now made it possible to obtain a true record of a faint systolic murmur in all children examined. The murmur is low pitched and has small amplitudes and does not, as a rule, reach the highest frequency range.

Mannheimer and Paulin (530) made the following observations in a series of 24 normal children. At rest and after the administration of dihydroergotamine, the shape of the murmur was that just described. After exercise or the inhalation of amyl nitrite, the cardiac output increased, and the systolic murmur became stronger and protosystolic in time. Its nature was similar to that found in atrial septal defect and in anomalous drainage of pulmonary veins

tricle is normal, but, with a stroke volume that is twice as large as normal, the velocity of flow will be doubled.

The normal phonocardiogram is illustrated in Figures 106 and 387 (p. 421).

#### ELECTROCARDIOGRAPHY

The ECG was recorded with a six-channel photographic electrocardiograph, or sometimes with a direct-writing ECG apparatus with jet recorders (Mingograf). Both apparatus are manufactured by the Elna Co. Stockholm, according to Elmquist's design.

The standard leads, unipolar extremity leads and chest leads from  $V_{4R}$  to  $V_T$  were recorded routinely. Additional chest leads were sometimes used.

sels and one harder for a study of such details as the retrocardial area, the left atrium, the aorta, and abnormal vessels. In addition, two exposures were made in oblique projections (one in each direction), as well as one in the lateral projection. Barium sulfate was given by mouth to all the patients, including those examined in the recumbent position, to permit visualization of the esophagus.

### CRITERIA

The roentgenologic diagnosis of congenital heart disease is based to a great extent on the evaluation of the size and position of the individual chambers of the heart. This may, however, be subject to considerable difficulties, since their borderlines may be hard to identify. Enlargement of one chamber may be compensated for by underdevelopment of another and may therefore escape attention. Enlargement is nevertheless usually associated with a change in the configuration, which can be used as indirect evidence. A decrease in volume of one of the chambers is almost invariably difficult to establish directly. Anomalies of position may also hamper the assessment.

Fluoroscopic examination plays an important role in the investigation of congenital heart disease. It aids in the evaluation of the size and relative position of the individual cardiac chambers. Moreover, certain conclusions—even if they are limited—can be drawn regarding the hemodynamics by means of observation of the pulsations of the heart and great vessels. In our opinion, a study of the pulsations of the atria and of the great vessels is of particular diagnostic value.

The normal right atrium occupies the right segment of the heart and, in the frontal view, forms its right border. Its superior portion does not, as a rule, extend to the level of the carina. Normally, there is no sharp borderline between the right auricular appendage and the rest of the atrium. In atrial enlargement, the lateral and anterior surfaces exhibit increased curvature, so that the atrial border is dis-

placed laterally and the superior part of the appendage is shifted cephalad, not infrequently far above the carina (Fig. 633, p. 701). A distinct borderline is often seen between the appendage and the rest of the

the fact that another chamber is underdeveloped and the atrium partly occupies its site, enlargement can still be suspected on the grounds of the change in shape. We have the impression that enlargement must be considerable before it can be definitely established.

Because of its purely frontal position, the right ventricle is best judged in the lateral projection. Normally, only part of its surface is contiguous to the anterior thoracic wall. In the presence of dilatation, this contiguity is increased, and may be considerable, partly as an effect of dilatation of the infundibulum (Fig. 392, p. 423). The dilatation may, however, be overestimated in this projection if an enlarged right auricular appendage is added to the cephalic segment of the ventricle (Fig. 146, p. 159). It must also be borne in mind that in children with a flat thorax, the heart lies more vertically, and this results in a greater contiguity to the anterior thoracic wall. In the youngest children, the evaluation is not infrequently hampered by the large thymus, which fills the retrosternal space above the heart.

In the frontal projection as well, dilatation can be demonstrated if it is marked and includes the infundibulum, which then bulges in the superior part of the left border (Fig. 520, p. 574). The border therefore has an angulated appearance.

In right ventricular hypertrophy, there is increased curvature of the anterior surface of the heart. With a considerable rise in pressure in the ventricle, it may be very conspicuous (Fig. 151, p. 164). When hypertrophy chiefly involves the sinus region, the diaphragmatic surface of the heart presents an increased curvature; this results in upturning of the apex (Fig. 235, p. 258). In this event, the right ventricle often forms

80 per cent of the maximal oxygen intake (29).

The adult patients were investigated at the Department of Clinical Physiology, where an electrically braked bicycle ergometer (347) was used. This ergometer has a constant load at various pedaling rates. The children underwent the tests at our laboratory, where a friction ergometer was used.

In healthy individuals, there is a good correlation between the physical working capacity, the total amount of hemoglobin of the body, and the heart volume in the recumbent position. The correlation between body surface area or body weight and working capacity and heart volume, respectively, is poorer (345, 398), especially in adults. In order to evaluate the physical working capacity more accurately, both the heart volume and the total amount of hemoglobin or blood volume (144, 608) should be determined, and the predicted value of the physical working capacity can then be obtained from the regression equation in healthy individuals of varying age and sex (345). These determinations were made in all adult patients for whom the working capacity is given, but not in the children. In the latter, the physical working capacity is expressed in relation to the body weight and compared with the normal values given by Bengtsson (54).

During exercise in a steady state, when large groups of muscles are involved, the working capacity is limited by the oxygen-transporting ability of the circulatory system provided that respiration and neuromuscular function are normal. This can be expressed as the oxygen intake per heart beat (oxygen pulse) at the maximal pulse rate which can be maintained in equilibrium. The working capacity is then determined by the stroke volume and the average utilization of the oxygen of the blood in the systemic circulation during exercise. The physical working capacity, determined by the method described, therefore shows good correlation with the stroke volume, both in healthy subjects and in those with heart disease (346).

## ROENTGENOLOGIC EXAMINATION

### PLAIN FILM ROENTGENOGRAPHY

All children who were unable to stand were examined in the recumbent position with the arms stretched above the head, which results in an artificial state of inspiration. On the grounds both of the rapid heart rate and of the fine caliber of the pulmonary vessels, a very short exposure time was used (0.003 sec), as well as a high current intensity (600 ma). The target-to-film distance was 1.25 meters (50 in.) and the voltage 55 to 75 kv (three-phase apparatus). Attempts were also made to examine these children in both the hanging and the sitting position. The roentgenograms taken in the recumbent position were, however, generally more satisfactory.

A slightly different technique was used for those patients who could stand and were examined in the erect position with the arms stretched above the head. For the youngest children, the exposure time was still 0.003 sec, but for older children it was increased to 0.01 sec and for adults to 0.028 sec. The current intensity was, on the contrary, decreased to 350 ma and the voltage raised to 150 to 200 kv. Target-to-film distance was 1.5 meters (62 in.) and the filter used 6 to 8 mm aluminum.

A secondary grid was not used, since it hampers the evaluation of the size and course of the small pulmonary vessels. Instead, use was made of an air layer of 10 cm between the patient and the film, of unfool 0.1 mm thick, or of a steel plate 0.8 mm thick. The last usually gave the best results. This was because the distance from the film to the patient was shorter, and harder radiation could be used.

In order to obtain the optimal detail, only finely-grained intensifying screens (Siemens Diamant) were used in all examinations of the heart and lungs.

The roentgen apparatus and tubes were of the same manufacture and type as stated on page 124.

Two frontal pictures were taken routinely, one softer for evaluation of the ves-

sels and one harder for a study of such details as the retrocardial area, the left atrium, the aorta, and abnormal vessels. In addition, two exposures were made in oblique projections (one in each direction), as well as one in the lateral projection. Barium sulfate was given by mouth to all the patients, including those examined in the recumbent position, to permit visualization of the esophagus.

### CRITERIA

The roentgenologic diagnosis of congenital heart disease is based to a great extent on the evaluation of the size and position of the individual chambers of the heart. This may, however, be subject to considerable difficulties, since their borderlines may be hard to identify. Enlargement of one chamber may be compensated for by underdevelopment of another and may therefore escape attention. Enlargement is nevertheless usually associated with a change in the configuration, which can be used as indirect evidence. A decrease in volume of one of the chambers is almost invariably difficult to establish directly. Anomalies of position may also hamper the assessment.

Fluoroscopic examination plays an important role in the investigation of congenital heart disease. It aids in the evaluation of the size and relative position of the individual cardiac chambers. Moreover, certain conclusions—even if they are limited—can be drawn regarding the hemodynamics by means of observation of the pulsations of the heart and great vessels. In our opinion, a study of the pulsations of the atria and of the great vessels is of particular diagnostic value.

The normal right atrium occupies the right segment of the heart and, in the frontal view, forms its right border. Its superior portion does not, as a rule, extend to the level of the carina. Normally, there is no sharp borderline between the right auricular appendage and the rest of the atrium. In atrial enlargement, the lateral and anterior surfaces exhibit increased curvature, so that the atrial border is dis-

placed laterally and the superior part of the appendage is shifted cephalad, not infrequently far above the carina (Fig. 633, p. 701). A distinct borderline is often seen between the appendage and the rest of the

the fact that another chamber is underdeveloped and the atrium partly occupies its site, enlargement can still be suspected

established.

Because of its purely frontal position, the right ventricle is best judged in the lateral projection. Normally, only part of its surface is contiguous to the anterior thoracic wall. In the presence of dilatation, this contiguity is increased, and may be considerable, partly as an effect of dilatation of the infundibulum (Fig. 392, p. 425). The dilatation may, however, be overestimated in this projection if an enlarged right auricular appendage is added to the cephalic segment of the ventricle (Fig. 146, p. 159). It must also be borne in mind that in children with a flat thorax, the heart lies more vertically and this results in a greater contiguity to the anterior thoracic wall. In the youngest children, the evaluation is not infrequently hampered by the large thymus, which fills the retrosternal space above the heart.

In the frontal projection as well, dilatation can be demonstrated if it is marked and includes the infundibulum, which then bulges in the superior part of the left border (Fig. 520, p. 574). The border therefore has an angulated appearance.

In right ventricular hypertrophy, there is increased curvature of the anterior surface of the heart. With a considerable rise in pressure in the ventricle, it may be very conspicuous (Fig. 151, p. 164). When hypertrophy chiefly involves the sinus region, the diaphragmatic surface of the heart presents an increased curvature, this results in upturning of the apex (Fig. 235, p. 258). In this event, the right ventricle often forms

the actual apex and gives it a fairly charac-

of the two ventricles, a notch in the border appears at the level of the ventricular septum (Fig. 235, p. 258). This is most distinct when the left ventricle is small.

The *left atrium* is, as a rule, the chamber of the heart that is easiest to evaluate. In view of the purely dorsal position of the atrium, it is visualized best in the frontal and lateral projections. Normally, except during the first days of life, it has a straight or only inappreciably bulging dorsal border. Estimation of its shape is facilitated by filling of the esophagus. It must, however, be recalled that in enlargement of the atrium, the esophagus is also displaced laterally. The part of the atrium lying most dorsally is then often seen behind the esophagus; consequently, the degree of dorsal displacement of the latter is not representative of the maximal expansion of the atrium. In enlargement of the right ventricle, the heart is sometimes tilted backward, so that the course of the esophagus is curved and simulates slight atrial enlargement.

The left auricular appendage extends forward and medially and lies beside the pulmonary artery, usually forming a short segment of the border between the main trunk of the pulmonary artery and the left ventricle. This is the only part of the normal atrium that can be identified in the frontal projection. In dilatation, the shape of the atrium is more rounded, it is often depicted as a distinct shadow projected within the heart, and its right border in particular is conspicuous. If atrial dilatation is marked, the right border of the heart is formed partly by the left atrium, and the angle of tracheal bifurcation is increased owing to lifting of the bronchi.

Of all the chambers of the heart, the *left ventricle* is the most difficult to judge. This is because its borderlines are to a great extent hard to identify. In oblique projections, we have never been able to identify the interventricular groove with certainty. According to Taussig (650), the size of the

left ventricle is best evaluated in the left oblique projection, by determination of the position of the ventricle in relation to the spine. Great difficulties are, however, involved in standardizing the projection, owing to the influence of the body build on the position of the heart. Moreover, when there is right ventricular enlargement, the left ventricle is displaced dorsally and is then erroneously regarded as enlarged. In the frontal projection, the interventricular groove can not infrequently be visualized in certain types of heart disease associated with right ventricular hypertrophy, in the form of an indentation at the apex (Fig. 235, p. 258; Fig. 396, p. 428). The position of this indentation does not, however, allow any definite conclusions regarding the size of the left ventricle.

The shape of the ventricle provides certain information about its size. In hypertrophy, when the increase in volume is not as a rule marked, the left border of the heart presents increased curvature and the apex is broad (Fig. 543, p. 599). In dilatation, especially when it is severe, the left border forms—on the contrary—a long, gradual slope and the apex cannot be visualized without superimposition of the diaphragmatic dome (Fig. 599, p. 660).

The *heart volume* was calculated according to the formula of Rohrer and Kahlstorf and correlated to the body surface area. The normal values for the respective age groups were taken from Carlgren and Eek (143), Kjellberg *et al.* (394) and Lind (436).

## ELECTROKYMOGRAPHY

The *electrokymograph* registers the changes of roentgen ray absorption of the chest due to heart action and breathing. The principle of the apparatus is the transfer by a fluorescent screen of the roentgen rays to light in a photomultiplier tube. The output current from the tube is filtered, amplified, and fed to a recorder. This modern type of electrokymograph was introduced by Henny and Boone (331) in 1945. For clinical purposes, it is used almost exclusively to record the pulsations of the

heart and great vessels. These are complex, and changes both in volume and in position are reflected on the electrokymogram.

We used two electrokymographs; one, manufactured by the Swedish Phillips Co., was described in detail in 1949 (239); the other was made by AB Elema-Jarh, Stockholm. In order to counteract variations in the main voltage, balanced phototubes are

time-constant influence on the electrokymogram.

As a reference tracing, we consistently used the electrocardiogram, lead II, and sometimes the phonocardiogram as well; occasionally, the apex cardiogram was also used.

The phonocardiogram was obtained with a piezoelectro-microphone and a three-link

Fig 108.—Filter response curve of the electrokymograph amplifier.

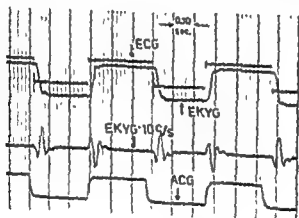

Fig 109.—Frequency channel marking O 10

used in the latter apparatus. The frequency response of the amplifier of this electrokymograph is as satisfactory as theoretically possible, i.e. the filter cuts frequencies above half the carrier frequency, which for full-wave roentgen ray apparatus is 100 cps. Figure 108 shows the actual frequency response of the electrokymograph amplifier. Frequencies around 10, 15, and 20 cps, which are hidden in the electrokymogram, are filtered out by four-link C R high-pass filters, three in number. (This matter will not be entered into here.) It is evident from Figure 109 that the electrokymograph is d-c-connected which implies that there is no

C R filter, giving a frequency response corresponding to the human ear

$$(CR = \frac{1}{2-400} \text{ sec}).$$

The microphone is partly translucent to roentgen rays, which facilitates its use.

The apex cardiogram was obtained with a receptor of condenser type that gave with the input grid leak a time constant of 1.5 sec.

The electrokymograph filter introduces a time lag of 0.01 sec between the electrocardiogram and the electrokymogram (Fig. 109). No lag exists between the electrocar-

diagram, phonocardiogram, and apex cardiogram.

As a rule, the border electrokymograms were recorded; sometimes the density curves were also used. When the former are recorded, the slit of the photocell should be adjusted so that the border pulsates in its center. The segment to be studied should, as far as possible, be visualized without superimposition of other structures. Interference tracings recorded in the borderline areas between different chambers of the heart or the vessels are also difficult to interpret. Only central rays should be used for the recordings, a small diaphragm is therefore desirable. It is suitable to use a relatively high current intensity (if necessary, up to 5 to 6 ma) and low voltage, about 70 kv. For adjustment of the photocell, 2 ma usually suffices.

Routinely, the electrokymograms were recorded with the patient sitting. In simultaneous recording of the pressure curves and the electrokymograms, the patient was in the recumbent position. Children under 5 years are seldom suitable subjects for electrokymographic examination.

Surveys of electrokymographic findings under normal and pathologic conditions have been reported by, among others, Boone *et al.* (80), Luisada and Fleischner (444), Willis *et al.* (704), Dussaillant *et al.* (213), and Dack and Paley (173, 174). The method seems seldom to have been applied in the investigation of congenital heart disease.

In our series, the tracings of greatest diagnostic value were those from the pulmonary artery and the aorta, followed by those from the right atrium, whereas those from the ventricles and the left atrium were seldom helpful. It was endeavored to base their interpretation on the direction, slope, and duration of certain components of the curves and to refrain from referring to the amplitude other than in comparison with other segments of the electrokymogram. The time data in relation to the reference tracings are corrected for the time lag in the filter of the electrokymograph.

## NORMAL ELECTROKYMGRAMS

Descriptions of normal electrokymograms are found in the aforementioned works, among others. In the following account, only their general appearance is discussed, with particular reference to the relation to the phonocardiogram. A detailed study of this matter has been made by Reinhold and Rudhe (552). Current circulatory physiologic terms are used. All the tracings shown, except those in Figure 111, A-C, are from the same individual, a 16-year-old boy (B.K. 380201).

The electrokymograms of the great vessels have essentially the same shape as volume curves and intra-arterial pressure curves.

In the *pulmonary artery electrokymogram* (Figs. 110 and 111), the average onset of the rise is 0.10 to 0.14 sec after the Q wave. The slope is steep, with an average duration of 0.12 sec, before the gradient changes and the curve definitely deviates toward the summit. This is reached after the middle of systole, but never at its end, and a distinct vertex is generally seen. At the end of the phase of reduced ejection, an inflection marks the transit into the protodiastolic phase. This has a duration of 0.03 to 0.05 sec and is ended by an incisura and dicrotic wave. These lie in a variable segment of the descending limb, but normally never occur in the immediate vicinity of the peak. The incisura occurs 0.01 to 0.02 sec after the pulmonary component of the second sound. Postdicrotic waves are common. Variations in the appearance of the curves are seen in recordings over different segments of the pulmonary artery (Fig. 110). Good agreement is found between the electrokymogram and the intra-arterial pressure curves registered simultaneously (Fig. 111). The relation to the apex cardiogram may also be inferred from Figure 111. In tracings from the hilar vessels, the upstroke takes place later than over the main trunk, and the incisura and dicrotic wave are usually less distinct.

The *aortic electrokymogram* differs somewhat in appearance when it is re-

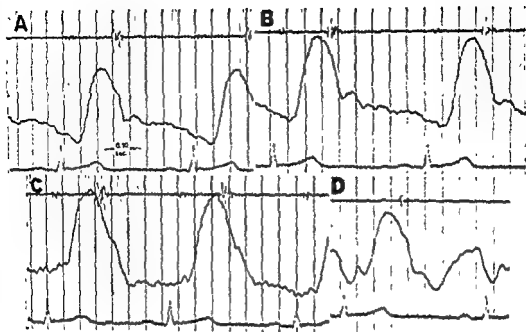

Fig. 110. Normal.

sec III the pulmonary component of the QRS complex is absent. Incisura occurs within 0.07

sec  
Pos  
sec  
occ  
arc  
pha

0.01-0.03 sec.





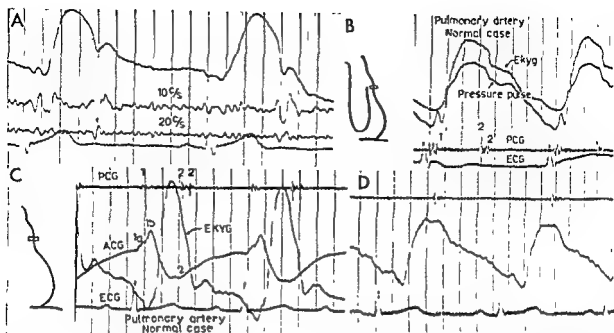

**Fig. 111.**—Normal pulmonary artery electrokymograms. **A**, lower part of "pulmonary arc." Middle curves are frequency channels around 10 and 20 cps filtered out of the electrokymogram and amplified. **B**, electrokymogram (EKYG) recorded simultaneously with pressure pulse, phonocardiogram (PCG) and electrocardiogram (ECG). PCG over pulmonary area 2 and 2', aortic and

monary component of the 2nd sound. Time lag in pressure recording, 0.01 sec. **C**, electrokymogram (EKYG) recorded simultaneously with the apex cardiogram (ACG), PCG and ECG. Onset of rise, 0.01 sec after 1a in ACG, which marks closure of atrioventricular valves. 1b, opening, and 2, closure of aortic valve. Small extra wave at onset of rise. Duration of protodiastolic phase, 0.03 sec. Incisura occurs 0.02 sec after the pulmonary component of 2nd sound. Distinct diastolic wave. **D**, electrokymogram of left hilum. PCG over pulmonary area. Onset of rise 0.16 sec after Q wave. Duration of rise, 0.13–0.14 sec. Incisura 0.05 sec after 2nd sound.

recorded over the ascending aorta and the aortic arch, respectively.

In the *ascending aorta* (Fig. 112) the onset of upstroke is 0.09 to 0.14 sec after the Q wave. The upstroke has a steep slope and ends in a peak or a distinct inflection. The average duration of this segment of the systolic limb is 0.11 sec. The incisura can almost consistently be demonstrated and recorded 0.01 to 0.02 sec after the second

passes in a "saddle shape" into the crest of the curve. The protodiastolic phase and Incisura are generally distinct and occur at a varying interval after the second aortic sound. The diastolic wave is less conspicuous than in tracings from the ascending aorta. It overlaps the uppermost part of the descending limb.

Minor waves in presystole and after QRS occur in the electrokymogram of both the

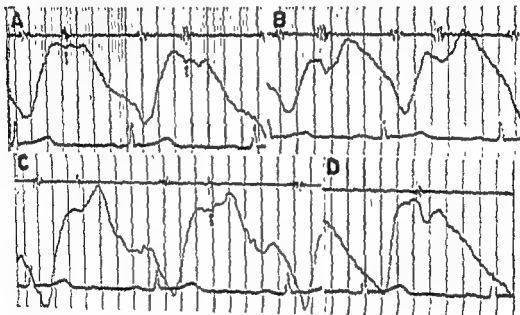

Fig. 112—Normal electrokymogram

est  
loc

aortic sound. The "diastolic" wave is composed of a smaller initial wave followed by a larger one

In the *aortic arch* tracing (Fig. 112), the onset of rise is 0.01 to 0.02 sec later than in the electrokymogram of the ascending aorta, but the delay may amount to 0.04 sec. The upstroke seldom lasts for more than 0.11 sec and, after an inflection,

pulmonary artery and the aorta; they are caused by atrial contraction and the isometric contraction of the ventricles.

The *atrial electrokymogram* (Fig. 113) is composed of three positive main waves, one presystolic, one systolic and one systodiastolic, and of a varying number of smaller, superimposed waves. In the presystolic part of the wave, the negative deflection repre-

sents atrial contraction. It starts 0.12 to 0.14 sec after the beginning of the P wave and has a duration of 0.04 to 0.08 sec. Under normal conditions, it seldom amounts to 0.09 sec and practically never to 0.10 sec. The course of the deflection nevertheless varies; it may be directed horizontally or upward and cannot invariably be exactly delimited. In the systolic wave, the ascending limb is related to the bulging of the valve during the ventricular phase of isometric contraction, and

ing. Normally, they are recorded at approximately the same level. In unpaired emptying, the presystolic end-point is distinctly lower than the other.

The *ventricular electrokymograms* bear considerable resemblances to the volume curves recorded cardiometrically. They are, however, far from directly comparable, and the electrokymograms seldom allow reliable conclusions to be drawn with respect to emptying and filling conditions of the ventricles. The curves vary in appearance when

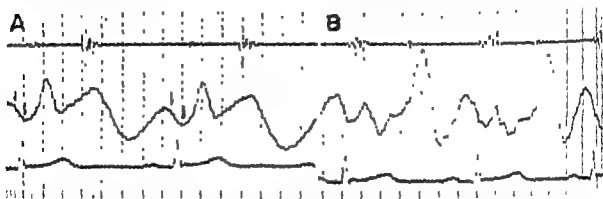

Fig. 113.—Normal atrial electrokymograms A, right atrium. Phonocardiogram over the pulmonary area. Atrial contraction (between arrows) starts 0.14 sec after beginning of P wave. Duration of atrial contraction, 0.07 sec, the corresponding deflection passes the peak of the R wave. A semi-horizontal segment follows, broken by an inflection at the main vibrations of the 1st sound, corresponding to closure of the A-V valve. Ascending limb of the following wave is synchronous with the phase of isometric contraction of the right ventricle, and its descending limb with the first part of the ejection phase of the ventricle. In the subsequent wave, expansion of the atrium ensues first, then emptying, which continues until the point marking onset of the next wave B, left atrium. PCG over apex. Tracing of essentially the same appearance as in A

the descending limb to the movement of the atrioventricular plane during the phase of ejection. The latter limb has a minimum duration of 0.05 sec. The systodiastolic wave is to be ascribed mainly to filling and emptying of the atria.

There are only small differences between the tracings from the two atria. The most important of them is that ventricular influence during systole is more apparent on the right side.

Two features are essential for evaluation of an impediment to emptying of the atria. One is the duration of atrial contraction, which then amounts to 0.10 sec or more. The other is the position of the lower points of inflection in the atrial phases of empty-

ing. They are recorded over different segments of the ventricles (239)

In principle, they are composed of a negative, systolic deflection and a positive deflection during diastole (Fig. 114). The onset of the ejection phase seldom coincides with the uppermost notch recorded after the QRS complex, but with an incisura below it. The protodiastolic phase and isometric relaxation can often, but far from invariably, be identified

In tracings from the infundibular region of the right ventricle, the systolic deflection is steep. The isometric phase of relaxation is marked by a peak, its size varying in recordings over different segments of the infundibulum.

## CARDIAC CATHETERIZATION

Since Cournand and Ranges (166) in 1941 introduced cardiac catheterization as a clinical method, it has been used routinely in the diagnosis of congenital heart disease as well. Detailed descriptions of the technique have been given by other writers (45, 61, 163, 188, 202, 463, 620, 711, 712). Consequently, the following will be con-

Laboratorium, Copenhagen). Thereafter we used a strain gauge manometer in combination with a carrier-frequency amplifier (manufactured by the Elema Co., Stockholm). The manometer is very stable and has a negligible zero drift. By means of a switch, it is possible to alter the sensitivity range without recalibration. The manometer is matched to the catheter by a capillary damping. The frequency response of

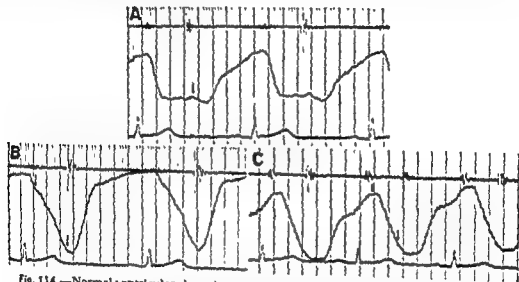

Fig. 114 — Normal ventricular electrokymograms A, infundulum of right ventricle. Phonocardiogram over the pulmonary area. Inward movement during later part of isometric phase of contraction and rapid ejection phase. Suggested outward movement during the relaxation phase.

lined to a description of our apparatus and a discussion of certain aspects of particular importance in the catheterization of children.

## APPARATUS FOR PRESSURE RECORDING

During the first years of our work, we used a condenser manometer according to Hansen (316) (manufactured by Kaiser's

the Elema manometer has been studied by Holmgren (344). He also tested our manometer, the results when using a no. 8 Lehman catheter are shown in Fig. 115.

The tracings were recorded with a six-channel photographic electrocardiograph of Elmquist's design (manufactured by the Elema Co., Stockholm). The following recordings can be made: two pressure tracings, electrocardiogram, phonocardiogram, electrokymogram, apex cardiogram, venous

sents atrial contraction. It starts 0.12 to 0.14 sec after the beginning of the P wave and has a duration of 0.04 to 0.08 sec. Under normal conditions, it seldom amounts to 0.09 sec and practically never to 0.10 sec. The course of the deflection nevertheless varies; it may be directed horizontally or upward and cannot invariably be exactly delimited. In the systolic wave, the ascending limb is related to the bulging of the valve during the ventricular phase of isometric contraction, and

ing. Normally, they are recorded at approximately the same level. In impaired emptying, the presystolic end-point is distinctly lower than the other.

The ventricular electrokymograms bear considerable resemblances to the volume curves recorded cardiometrically. They are, however, far from directly comparable, and the electrokymograms seldom allow reliable conclusions to be drawn with respect to emptying and filling conditions of the ventricles. The curves vary in appearance when

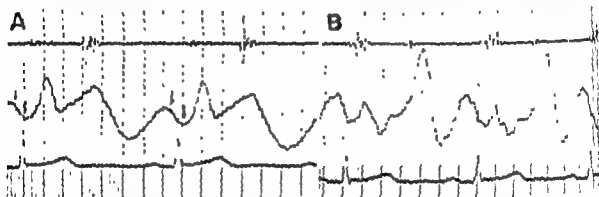

Fig. 113.—Normal atrial electrokymograms. A, right atrium Phonocardiogram over the pulmonary area. Atrial contraction (between arrows) starts 0.14 sec after beginning of P wave. Duration of atrial contraction 0.07 sec. A semihorizontal sound, corresponding to the phase of isometric contraction of the right ventricle, and its descending limb to the movement of the atrioventricular plane during the phase of ejection. The latter limb has a minimum duration of 0.05 sec. The systodiastolic wave is to be ascribed mainly to filling and emptying of the atria.

the descending limb to the movement of the atrioventricular plane during the phase of ejection. The latter limb has a minimum duration of 0.05 sec. The systodiastolic wave is to be ascribed mainly to filling and emptying of the atria.

There are only small differences between the tracings from the two atria. The most important of them is that ventricular influence during systole is more apparent on the right side.

Two features are essential for evaluation of an impediment to emptying of the atria. One is the duration of atrial contraction, which then amounts to 0.10 sec or more. The other is the position of the lower points of inflection in the atrial phases of empty-

they are recorded over different segments of the ventricles (239).

In principle, they are composed of a negative, systolic deflection and a positive deflection during diastole (Fig. 114). The onset of the ejection phase seldom coincides with the uppermost notch recorded after the QRS complex, but with an incisura below it. The protodiastolic phase and isometric relaxation can often, but far from invariably, be identified.

In tracings from the infundibular region of the right ventricle, the systolic deflection is steep. The isometric phase of relaxation is marked by a peak, its size varying in recordings over different segments of the infundibulum.

venous blood, particularly in the presence of atrial septal defect or anomalous drainage of pulmonary veins. In patent ductus arteriosus, the blood in the pulmonary artery is not completely mixed. Moreover, considerable variations are often found in the oxygen saturation of blood from the same chamber of the heart from one moment to the next. This applies in particular to infants and in certain severe cardiac malformations. In transposition of the great vessels, the variations associated with respiration may be appreciable (see p. 787).

In cases with a large right to left shunt and a low blood flow through the pulmonary artery, numerous collaterals may have developed between systemic arteries and the peripheral branches of the pulmonary artery. The oxygen content of the pulmonary artery cannot then be used for calculation of the pulmonary blood flow (62).

In order to calculate the blood flows with some degree of accuracy in cases with shunts, it must be possible to take samples from systemic arteries, as well as distally and proximally to the shunt, simultaneously and during the greater part of the period in which the expiratory air is collected for calculation of the oxygen intake. This requires introduction of an arterial catheter and of at least two heart catheters. Such investigations were made in only a few older children and adults, and chiefly to study the effect of exercise. They were performed at the Department of Clinical Physiology, the technique has been described earlier (366).

When the level of the shunt has been determined by the photometric blood-gas analysis method, the catheters are placed so that mixed venous blood can be obtained concurrently with samples from the pulmonary artery and systemic arteries. Sampling of the blood is done slowly, during determination of the oxygen intake and recording of the pulse rate. The expired air is collected in Douglas bags for 10 minutes at rest and four to five minutes during exercise, the oxygen and carbon dioxide being analyzed with the Haldane-Liljestrand apparatus. The gas volume is measured in a

gasometer and the oxygen intake calculated.

After determination of the pressure and cardiac output at rest, an exercise test is performed in the same way as the usual exercise tolerance test, but in the recumbent position. The work load is increased stepwise and the cardiac output determined after four minutes' work at each load, when a relatively steady state has been reached. If the patient carries out three stepwise increased loads, the work lasts for a total 30 minutes. During this time, the pressure is measured continuously and simultaneously in the pulmonary artery, right ventricle, and brachial artery and sometimes in the right atrium as well.

The blood flows are calculated by the Fick method. If the arterial oxygen saturation is normal, the pulmonary flow ( $Q_p$ ) is calculated as follows.

$$Q_p \text{ (l/min)} = \frac{V_{O_2}}{C_{O_2} \text{ (brach art.)} - C_{O_2} \text{ (pulm art.)}} \quad (1)$$

$V_{O_2}$  is the oxygen consumption in ml per minute, and  $C_{O_2}$  the oxygen content in ml per liter of the blood from the cavity given in parentheses.

If the arterial oxygen saturation is decreased, the oxygen content of the pulmonary venous blood is used in equation (1) instead of the systemic arterial blood. If pulmonary venous blood cannot be obtained, the oxygen content is calculated from a predicted saturation of 97 per cent. If it can be assumed that the oxygen saturation of the pulmonary venous blood is decreased, the oxygen tension of the arterial blood should be calculated during breathing of air and of 100 per cent oxygen. If the decreased arterial oxygen saturation is due to impaired diffusion of oxygen in the lungs, complete oxygen saturation is obtained on breathing 100 per cent oxygen, and the oxygen tension rises to a practically normal level. In the presence of a large right to left shunt, there is decreased oxygen saturation of the arterial blood even on breathing 100

pulse and piezoelectric arterial pulse curve. Six tracings can be recorded simultaneously. It is also coupled to a direct-writing electrocardiograph with jet recorders (Mingograf). The ECG, phonocardiogram, or pressure curves can be followed continuously on a cathode-ray oscilloscope.

Testing of the time lag between the different recordings showed that the pressure impulse occurred 0.01 sec later than the ECG and the phonocardiogram. This applied in pressure recordings with no. 6 to 10 catheters.

### BLOOD-GAS ANALYSES

The analyses were earlier made exclusively with Van Slyke's apparatus (668). In recent years we have also used a photo-

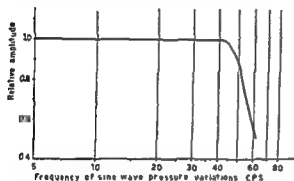

Fig. 115.—Frequency response curve of the strain gauge manometer (Elema) attached to a no. 8 Lehman catheter. Damping varied from 0.7 to 0.8

electric method with reflected light, the hemoreflexor designed by Brinkman (manufactured by Kipp & Zonen, Delft, Holland). The reliability of the method has been studied by Zijlstra (727) and Rodrigo (560). Only small quantities of blood are required (about 1 ml), and each determination, including taking the sample, can be performed in a couple of minutes. This has considerable advantages in the investigation of congenital heart disease. In the presence of a shunt, there is incomplete mixing of the blood in the heart, particularly in the atria. Consequently, it is essential to take many samples from the same chamber. A method requiring large quan-

ties of blood cannot therefore be used in small children. The loss of blood is too great and the oxygen capacity undergoes changes. This also applies to infants when a large number of blood samples are analyzed with the photoelectric method, and a small blood transfusion must then be given.

It is of paramount importance that the determinations of oxygen saturation be ready before catheterization is finished, so that the results can be evaluated immediately. One reason for this is that, on the basis of these findings, one can decide whether an angiocardigraphic examination should be performed and, if it is to be done, into what chamber or vessel the contrast medium is to be injected. Angiocardiography is carried out immediately after catheterization.

At each catheterization, one sample was always taken for analysis according to Van Slyke, for determination of the oxygen capacity of the blood. Double determinations of oxygen saturation were also made on each sample with the photoelectric method. The standard error of the method was calculated on 100 double determinations taken at random. The standard error of a single determination was found to be  $\pm 1.25$  per cent, and the standard error of the mean of two determinations to be  $\pm 0.89$  per cent saturation.

In those cases in which the cardiac output and stroke volume are given, all blood-gas analyses were performed with the manometer. The partial pressure of oxygen in the blood sample, and vice versa, corrections were made for physically dissolved oxygen. Since the oxygen capacity usually increases during exercise, the capacity was determined at each work load.

### CALCULATIONS OF BLOOD FLOW AND SHUNTS

In heart disease associated with a shunt, calculation of the blood flow by the direct Fick method is subject to large sources of error. It is often difficult to obtain mixed

venous blood, particularly in the presence of atrial septal defect or anomalous drainage of pulmonary veins. In patent ductus arteriosus, the blood in the pulmonary artery is not completely mixed. Moreover, considerable variations are often found in the oxygen saturation of blood from the same chamber of the heart from one moment to the next. This applies in particular to infants and in certain severe cardiac malformations. In transposition of the great vessels, the variations associated with respiration may be appreciable (see p. 787).

In cases with a large right to left shunt and a low blood flow through the pulmonary artery, numerous collaterals may have developed between systemic arteries and the peripheral branches of the pulmonary artery. The oxygen content of the pulmonary artery cannot then be used for calculation of the pulmonary blood flow (62).

In order to calculate the blood flows with some degree of accuracy in cases with shunts, it must be possible to take samples from systemic arteries as well as distally and proximally to the shunt, simultaneously and during the greater part of the period in which the expiratory air is collected for calculation of the oxygen intake. This requires introduction of an arterial catheter and of at least two heart catheters. Such investigations were made in only a few older children and adults, and chiefly to study the effect of exercise. They were performed at the Department of Clinical Physiology, the technique has been described earlier (366).

When the level of the shunt has been determined by the photometric blood-gas analysis method, the catheters are placed so that mixed venous blood can be obtained concurrently with samples from the pulmonary artery and systemic arteries. Sampling of the blood is done slowly, during determination of the oxygen intake and recording of the pulse rate. The expired air is collected in Douglas bags for 10 minutes at rest and four to five minutes during exercise, the oxygen and carbon dioxide being analyzed with the Haldane-Liljestrand apparatus. The gas volume is measured in a

gasometer and the oxygen intake calculated.

After determination of the pressure and cardiac output at rest, an exercise test is performed in the same way as the usual exercise tolerance test, but in the recumbent position. The work load is increased stepwise and the cardiac output determined after four minutes' work at each load, when a relatively steady state has been reached. If the patient carries out three stepwise increased loads, the work lasts for a total 30 minutes. During this time, the pressure is measured continuously and simultaneously in the pulmonary artery, right ventricle, and brachial artery and sometimes in the right atrium as well.

The blood flows are calculated by the Fick method. If the arterial oxygen saturation is normal, the pulmonary flow ( $Q_p$ ) is calculated as follows:

$$Q_p \text{ (l/min)} = \frac{\dot{V}_{O_2}}{C_{O_2} \text{ (brach. art.)} - C_{O_2} \text{ (pulm. art.)}} \quad (1)$$

$\dot{V}_{O_2}$  is the oxygen consumption in ml per minute, and  $C_{O_2}$  the oxygen content in ml per liter of the blood from the cavity given in parentheses.

If the arterial oxygen saturation is decreased, the oxygen content of the pulmonary venous blood is used in equation (1) instead of the systemic arterial blood. If pulmonary venous blood cannot be obtained, the oxygen content is calculated from a predicted saturation of 97 per cent. If it can be assumed that the oxygen saturation of the pulmonary venous blood is decreased, the oxygen tension of the arterial

blood oxygen saturation is due to impaired diffusion of oxygen in the lungs, complete oxygen saturation is obtained on breathing 100 per cent oxygen and the

increased oxygen saturation of the arterial blood even on breathing 100



pulse and piezoelectric arterial pulse curve. Six tracings can be recorded simultaneously. It is also coupled to a direct-writing electrocardiograph with jet recorders (Mingograf). The ECG, phonocardiogram, or pressure curves can be followed continuously on a cathode-ray oscilloscope.

Testing of the time lag between the different recordings showed that the pressure impulse occurred 0.01 sec later than the ECG and the phonocardiogram. This applied in pressure recordings with no. 6 to 10 catheters.

### BLOOD-GAS ANALYSES

The analyses were earlier made exclusively with Van Slyke's apparatus (668). In recent years we have also used a photo-

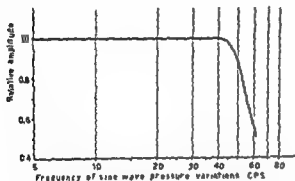

Fig. 115.—Frequency response curve of the strain gauge manometer (Elema) attached to a no. 11 Lehman catheter. Damping varied from 0.7 to 0.8.

electric method with reflected light, the hemoreflexor designed by Brinkman (manufactured by Kipp & Zonen, Delft, Holland). The reliability of the method has been studied by Zijlstra (727) and Rodrigo (560). Only small quantities of blood are required (about 1 ml), and each determination, including taking the sample, can be performed in a couple of minutes. This has considerable advantages in the investigation of congenital heart disease. In the presence of a shunt, there is incomplete mixing of the blood in the heart, particularly in the atria. Consequently, it is essential to take many samples from the same chamber. A method requiring large quan-

ties of blood cannot therefore be used in small children. The loss of blood is too great and the oxygen capacity undergoes changes. This also applies to infants when a large number of blood samples are analyzed with the photoelectric method, and a small blood transfusion must then be given.

It is of paramount importance that the determinations of oxygen saturation be ready before catheterization is finished, so that the results can be evaluated immediately. One reason for this is that, on the basis of these findings, one can decide whether an angiocardigraphic examination should be performed and, if it is to be done, into what chamber or vessel the contrast medium is to be injected. Angiocardiology is carried out immediately after catheterization.

At each catheterization, one sample was always taken for analysis according to Van Slyke, for determination of the oxygen capacity of the blood. Double determinations of oxygen saturation were also made on each sample with the photoelectric method. The standard error of the method was calculated on 100 double determinations taken at random. The standard error of a single determination was found to be  $\pm 1.25$  per cent, and the standard error of the mean of two determinations to be  $\pm 0.89$  per cent saturation.

In those cases in which the cardiac output and stroke volume are given, all blood-gas analyses were performed with the manometric Van Slyke apparatus. In calculating the oxygen saturation from the oxygen capacity of hemoglobin and the oxygen content of the blood sample, and vice versa, corrections were made for physically dissolved oxygen. Since the oxygen capacity usually increases during exercise, the capacity was determined at each work load.

### CALCULATIONS OF BLOOD FLOW AND SHUNTS

In heart disease associated with a shunt, calculation of the blood flow by the direct Fick method is subject to large sources of error. It is often difficult to obtain mixed

through the leg vein and another through the arm vein.

In thoracic aortography, the catheter was inserted through the radial artery of the right arm. The incision in the artery was made about 2 cm distal to its origin from the brachial artery. It is important that the intima should not be rolled up when the catheter is inserted. On the advice of Dr. H. E. Hanson, two Decanet sutures were

inserted. In others, mass miniature roentgenologic examination had shown a wide "pulmonary arc." In all these cases, we regarded the murmur as physiologic, and the width of the main trunk of the pulmonary artery as within the normal range of variations. Five of the cases with an unusually wide pulmonary artery were not included among the normal cases. They have been reported under the heading of idiopathic

TABLE 1—NORMAL CASES. PRESSURE, mm Hg, DETERMINED AT RIGHT CARDIAC CATHETERIZATION\*

	RA			RV		PA			PCV		
	a	r	Mean	Syst	End-diast	Syst	Diast	Mean	a	r	Mean
n	30	30	30	30	30	30	29	30	15	15	22
Mean	5 ± 0.4	4 ± 0.4	3 ± 0.4	23 ± 0.7	4 ± 0.5	19 ± 0.5	8 ± 0.4	17 ± 0.5	8 ± 0.5	11 ± 0.4	7 ± 0.1
SD	2.2	2.1	1.9	3.6	2.9	2.9	2.2	2.6	1.9	3.0	2.5
Range	0-8	0-8	0-6	14-32	0-10	14-27	2-12	8-19	5-11	6-18	2-31

\*The following abbreviations are used in the table: RA, brachial artery; Fem A, femoral artery; IVC, inferior vena cava; LA, left atrium; LV, left ventricle; PA, pulmonary artery; PCV, pulmonary capillary venous pressure (171, 217); PV, pulmonary vein; RA, right atrium; RV, right ventricle; SVC, superior vena cava.

made in the margin of the incision to avoid this occurrence. The opening in the vessel is widened by this means, and the intima is also secured by the sutures. After catheterization, the vessel was sutured, even though the risk of circulatory impairment after ligation of the radial artery is generally inappreciable.

### NORMAL VALUES

The findings at cardiac catheterization in healthy subjects have been reported by several authors (42, 190, 199, 202, 260, 263, 345, 558, 610, 669). These series have, as a rule, been composed only of adults. We have therefore considered it of interest to report, in the following, our findings in a series of children investigated with the same technique as that used for studying the hemodynamics in our series of congenital heart disease.

We had the opportunity of performing cardiac catheterization in 30 individuals whom we regarded as healthy. Their ages ranged from 2½ to 19 years. They were sent to our department because heart disease was suspected. All of them were asymptomatic. In some cases a systolic murmur had been heard at a routine exam-

ination. In others, mass miniature roentgenologic examination had shown a wide "pulmonary arc." In all these cases, we regarded the murmur as physiologic, and the width of the main trunk of the pulmonary artery as within the normal range of variations. Five of the cases with an unusually wide pulmonary artery were not included among the normal cases. They have been reported under the heading of idiopathic

dilatation of the pulmonary artery, even though—in our opinion—it was only a question of extreme normal variants in completely healthy individuals.

Nothing abnormal was found in the lungs of any of these children, and they were otherwise in good health.

Table 1 shows the results of the pressure

measured in relation to the body size, i.e., the anterior axillary line, which is easy to determine. In the normal cases, no correlation was present between the pulmonary artery pressure and age, but infants are lacking in this series. Systolic pressure in the right ventricle ranged from 14 to 32 mm Hg.

The pressure gradient never exceeded 8 mm Hg. The mean pressure in the pulmonary artery ranged from 8 to 19 mm Hg (mean 13 mm).

In pressure measurements in the pulmonary artery, the catheter lies in the direction of the blood flow. Owing to the pressure loss of velocity, the pressure recorded is lower than the actual pressure. If the width of the

per cent oxygen. If the shunt is small the saturation can, it is true, rise to 100 per cent, but the oxygen tension does not reach a normal value. In order to distinguish between an intracardiac and an intrapulmonary shunt, the pulmonary venous blood must be analyzed.

The systemic flow ( $Q_s$ ) is calculated as follows.

$$Q_s \text{ (l/min)} = \frac{\dot{V}_{O_2}}{C_{O_2} \text{ (brach. art.)} - C_{O_2} \text{ (mixed venous blood)}} \quad (2)$$

Mixed venous blood is sampled from the pulmonary artery. If a left to right shunt is present, the mixed venous blood is sampled from the cavity directly proximal to the shunt, i.e., in atrial septal defect the blood is taken from the caval veins, in ventricular septal defect from the right atrium, and in patent ductus arteriosus from the right ventricle

$$\text{The right to left shunt} = Q_s - Q_p \quad (3)$$

$$\text{The left to right shunt} = Q_p - Q_s \quad (4)$$

If a mixed shunt is present, the right to left shunt is calculated as

$$R \rightarrow L \text{ shunt} = Q_s \cdot \frac{C_{O_2} \text{ (pulm. vein)} - C_{O_2} \text{ (brach. art.)}}{C_{O_2} \text{ (pulm. vein)} - C_{O_2} \text{ (mixed venous blood)}} \quad (5)$$

and the left to right shunt as.

$$L \rightarrow R \text{ shunt} = Q_p \cdot \frac{C_{O_2} \text{ (pulm. art.)} - C_{O_2} \text{ (mixed venous blood)}}{C_{O_2} \text{ (pulm. vein)} - C_{O_2} \text{ (mixed venous blood)}} \quad (6)$$

The *vascular resistance* is most simply expressed as the ratio between the pressure gradient over the vascular bed and the blood flow. This ratio is sometimes converted into absolute units, dyn sec cm<sup>-5</sup> (289), but this does not imply any advantage. On the other hand, it is essential to put the cardiac output in relation to a body parameter. It can be related to the body surface, the blood flow being expressed as the cardiac index (l/min/sq m of body surface area). A better body parameter is, however, the predicted basal oxygen uptake (346).

#### INSERTION OF THE CATHETER

The customary technique has been used. The median basilic vein of the left arm is

the site of choice. In small children it is, however, often necessary to use the saphenous vein in the groin.

In adults a double-lumen catheter is routinely used, and sometimes another catheter is introduced into the right atrium, the percutaneous technique described by Seldinger (588) being used. With the same technique, a polyethylene tube is inserted into a

systemic artery. A thin nylon cord was substituted for the spiral metal guide, permitting the use of considerably finer puncture needles. The technique could then be used even in infants. In many children, however, arterial puncture was unsuccessful.

For angiocardiology, a very wide catheter must be inserted. We now use catheters with a large lumen and a thin wall (Lehman), with several holes in the sides of the catheter, at most 1 cm from the tip

This type of catheter does not recoil during rapid injection. It cannot, however, be used for pressure measurements in the wedge position. Therefore, we nowadays use different catheters for catheterization and for angiocardiology.

When the catheter is introduced into the leg, it passes easily into the left side of the heart if there is an atrial septal defect and strikingly often when the foramen ovale is patent. On the other hand, it is more difficult to advance the catheter into the pulmonary artery. It is often necessary to place it in a loop in the right atrium. Great care is required to avoid the formation of knots. If the catheter is inserted into the arm, it is more difficult to pass through an atrial septal defect. When this malformation was suspected, we introduced one catheter

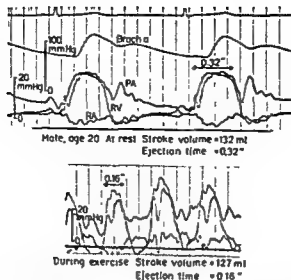

Fig 117.—Effect of loss of velocity on the pressure recorded in the pulmonary artery and pulmonary artery. At rest, there is no pressure and pulmonary artery. The stroke volume is as large during time is shortened by half, indicating that the velocity of flow appears and is most marked during the phase of rapid ejection.

pulmonary orifice is normal and the flow is not increased, the rate of flow is so low that the pressure loss of velocity need not be taken into account. This does not apply in pulmonary stenosis (p. 181) in the pres-

sure in the left atrium was higher than that in the right, and the *v* wave was higher than the *a* wave. This is also apparent from the pulmonary capillary venous pressure. This matter will be discussed further in connec-

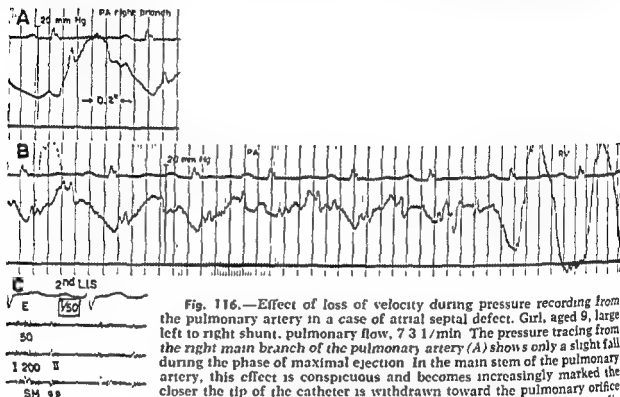

Fig. 116.—Effect of loss of velocity during pressure recording from the pulmonary artery in a case of atrial septal defect. Girl, aged 9, large left to right shunt, pulmonary flow, 7.3 l/min. The pressure tracing from the right main branch of the pulmonary artery (A) shows only a slight fall during the phase of maximal ejection. In the main stem of the pulmonary artery, this effect is conspicuous and becomes increasingly marked the closer the tip of the catheter is withdrawn toward the pulmonary orifice (B). The fall in pressure coincides with the maximum of the systolic

murmur (C). Dotted line denotes the shape of the tracing in the state of normal flow. Assuming the diameter of the pulmonary orifice to be 1.5 cm and emptying of the greater part of the right ventricle to take place within 0.15 sec, the calculated value of pressure loss of velocity will be 18 mm Hg. Since values for width of the orifice and ejection time of the ventricle are most uncertain, only an approximate value will be obtained for pressure loss of velocity. This value was, however, of the same order of magnitude as the pressure gradient between the right ventricle and pulmonary artery. Systolic pressure in right ventricle, 25 mm Hg; in pulmonary artery valve region, 13 mm Hg. Boxed figure denotes degree of amplification. Other figures denote standard frequency of the filters: I, 1st sound; II, 2nd sound; SM, systolic murmur; a and p, aortic and pulmonary components of the 2nd sound; LIS, left interspace. ECG in A-B = lead II, in C = lead I.

ence of a large flow due to a left to right shunt (Fig. 116) or during exercise (364) (see Fig. 117).

The end-diastolic pressure in the right ventricle was in fairly good correlation with the right atrial systolic pressure. The latter mean pressure ranged from 0 to 6 mm Hg (mean 3 mm). A characteristic feature of the pressure curve from the right atrium is that the *a* wave is generally higher than the *v* wave. In one case, it was possible to pass through a patent foramen ovale, the pres-

sure in the left atrium was higher than that in the right, and the *v* wave was higher than the *a* wave. This is also apparent from the pulmonary capillary venous pressure. This matter will be discussed further in connec-

tion with the hemodynamics in atrial septal defect (p. 437). During the pressure recording, the catheter must lie freely in the relevant chamber of the heart or in the vessel. Examples of the effect of some artefacts are shown in Figure 118. If the catheter lies in the auricular appendage, high atrial pressure and an abnormally shaped curve are obtained. This also applies if the tip is in contact with one of the atrioventricular valves or if the catheter moves between the pulmonary artery

(in systole) and the right ventricle (in diastole). When the catheter is introduced

valve. It is easier to place the catheter freely in the left atrium if it is introduced through a leg vein. If the catheter lies in a coronary vein, a tracing is obtained which often resembles a ventricular tracing. If its position cannot be established at fluoroscopy, it can easily be ascertained by means of a blood determination, since the oxygen saturation is low in the coronary sinus.

In order to establish the presence of a shunt, the normal difference between the oxygen saturation of the different vessels

cava, the catheter being rotated before taking the second sample. This series comprised 31 cases of various congenital cardiac defects. The standard deviation of the difference between the two samples is 5.9 per cent saturation (at a mean saturation of 68 per cent). Presumably, the variations are somewhat greater in these pathologic cases than in a normal series.

The oxygen saturation of the blood in the right atrium should be lower than that of the mixed caval blood, since the former also receives blood with a very low oxygen saturation from the coronary sinus. In our series the difference is, however, only probably significant. The blood in the right ventricle was somewhat less saturated than

TABLE 2.—THIRTY NORMAL CASES: DIFFERENCE BETWEEN PERCENTAGE OXYGEN SATURATION OF BLOOD SAMPLES FROM DIFFERENT CHAMBERS OF THE HEART AND VESSELS\*

	IVC—SVC	$\frac{IVC + SVC}{2} - RA$	$\frac{IVC - SVC}{2} - PA$	RA—PA	RV—PA	SVC—PA
mean	+5.6 ± 0.81	+0.9 ± 0.43	+2.5 ± 0.34	+1.4 ± 0.37	0.0 ± 0.36	-0.2 ± 0.56
s	4.59	2.37	1.88	2.03	1.97	3.08
P	< 0.001	0.05-0.02	< 0.001	< 0.001	> 0.9	0.7-0.6

\*Oxygen capacity varied between 34.5 and 20.4 vol. %; mean, 37.11.  
†For abbreviations see Table 1, p. 119.

and chambers of the heart must be known. These values are assembled in Table 2.

Normally, small variations are present between the oxygen saturation of the right side of the heart, the venae cavae, and the pulmonary artery. The difference between the inferior and the superior vena cava is highly significant. The higher oxygen saturation of the inferior vena cava is to be ascribed to the low arteriovenous oxygen difference in the renal circulation. Owing to the laminary flow, the blood is incompletely mixed in the veins. This is particularly apparent in the inferior vena cava, since some of its blood comes from the kidneys and has a high oxygen saturation, and some from the liver with a low oxygen saturation. This may explain the high standard error of the difference in oxygen saturation of the blood from the superior and inferior vena cava. In order to demonstrate the deficient mixing, two samples were taken in immediate sequence from the inferior vena

cava, the catheter being rotated before taking the second sample. This is to be ascribed to the fact that part of the blood from the coronary sinus is not mixed with that in the atrium, but flows directly into the ventricle. We also found a highly significant difference between the mixed caval blood and the blood from the pulmonary artery, in which mixing was effective. No significant difference was present between samples from the right ventricle and the pulmonary artery, thus indicating effective mixing already in the ventricle. This does not apply in the presence of a large left to right shunt.

Nor was there any significant difference between the samples from the superior vena cava and those from the pulmonary artery. The higher oxygen content of the blood from the inferior vena cava seems to be reduced by mixing with the blood of a lower oxygen content from the coronary sinus. The blood from the superior vena cava is thus representative of mixed venous blood



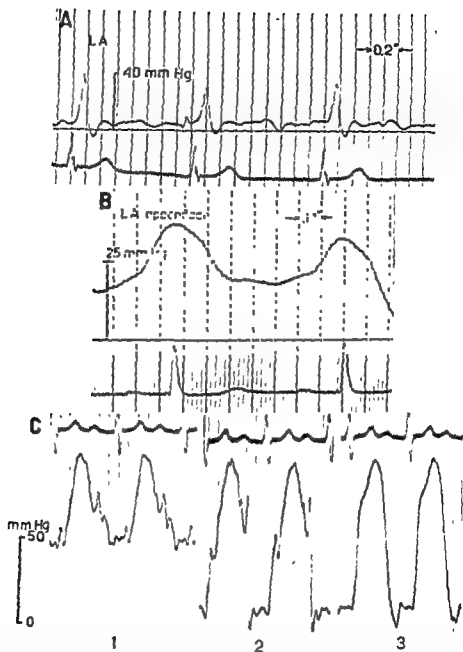

**Fig. 118.**—Artifacts in pressure recording *A*, when catheter tip in left atrium is in contact with mitral valve, rapid rise in pressure is obtained during isometric phase of ventricular contraction. Amplitude varies. *B*, if catheter tip lies in auricular appendage, an atypical atrial curve is obtained. Opening of catheter lies in contact with atrial wall. Similar curves can be obtained under these conditions from right atrium. *C*, catheter tip (1) in main trunk of pulmonary artery and (3) in right ventricle. The deviating type of curve in (2) was caused by the catheter's having moved between the pulmonary artery (in systole) and the right ventricle (in diastole), owing to the ventricular contractions. This occurs not uncommonly in mild valvular pulmonary stenosis, and the withdrawal curve can then be confused with that obtained in infundibular stenosis (cf. Fig. 178, p 183)

trast medium is so weak that it is deflected by the intracardiac blood flows in its path. We have hitherto seen no endocardial damage that could be ascribed to the jet or to the impact of the catheter.

In order to visualize an atrial septal defect with a left to right shunt, it has been found necessary to inject the contrast medium into the left atrium. The injection

constructed table with a movable top (Fig. 119). After the position of the catheter tip has been carefully checked and the catheter secured, the top is slid forward over the apparatus for angiocardiography (Figs. 120 and 121).

Injection of contrast medium into the right ventricle is unquestionably the most common procedure. It is then of paramount

Fig. 119.—View of the heart laboratory and equipment used for cardiac catheterization and angiocardiography

must take place very rapidly, i.e., within  $\frac{1}{2}$  to 1 sec. Consequently, only large-bore catheters can be used. Owing to the thickness of the catheter, it can as a rule be inserted only through the saphenous vein. However, this route invariably affords the best possibility of passing through an atrial septal defect or a patent foramen ovale.

Angiocardiography is generally performed immediately after cardiac catheterization. The patient lies on a specially

importance to avoid injection into a coronary vein. It may sometimes be difficult at fluoroscopy to determine whether the catheter tip lies in the infundibulum of the right ventricle or in a coronary vein. In order to ascertain the position of the catheter with absolute certainty, we have used the following technique. The catheter is advanced into the pulmonary artery or possibly into the aorta. The patient's arms are stretched above his head. The catheter is then with-



This nevertheless applies only in normal subjects at rest. During exercise, the conditions undergo a considerable change. It is also likely that it does not invariably apply at rest in the presence of heart disease. This is because a change in renal blood flow alters the difference between the oxygen saturation of blood from the two caval veins. Consequently, it seems most correct, in cases with a left to right shunt, to use the mean values for the superior and inferior vena cava for determinations of mixed venous blood (343). It might, on first thoughts, seem incorrect to use the mean value, since the flow through the latter is greater than that through the former. However, in small children, the blood flow through the upper part of the body is relatively greater than in adults. Consequently, the calculated value for the mixed caval blood probably differs only inappreciably from the true value.

With our technique, the normal arterial oxygen saturation was found to be 97 per cent (range 94 to 98 per cent).

### ANGIOCARDIOGRAPHY

The great value of angiocardiology in the diagnosis of congenital heart disease can no longer be doubted. Nevertheless, in view of the risks still associated with it, angiocardiology should not be regarded as a routine method to be used indiscriminately. It should be reserved for specific problems and for the anatomic localization of the affected parts of the heart or blood vessels.

Angiocardiology often provides the final considerations needed by the surgeon to assess the operability and the appropriate surgical technique. The examination should therefore be planned with a view to giving the surgeon an exact and complete answer to all the questions of consequence for the operation. These cover such matters as the site and extent of stenosis, the size and localization of a septal defect, the degree of over-riding of the aorta and the appearance of the systemic arteries and pulmonary vessels. In order to reach this

goal, we have found it expedient to adopt two procedures. One is to inject the contrast medium as closely as possible into the area involved, i.e., selective angiocardiology. The other is to use a technique permitting an extremely rapid series of exposures. The importance of the latter factor has been strongly emphasized by Wegelius and Lind (689).

**SELECTIVE ANGIOCARDIOGRAPHY.**—This procedure, introduced by Chavez *et al* (153) and elaborated by Jönsson *et al* (367, 369) and usually performed by injection of the contrast medium through a catheter, was used in 628 of our cases. Venous angiocardiology was performed in 13 cases only.

The catheters first used were of the Courmand type (manufactured by the U.S. Catheter & Instrument Co., Glens Falls, N.Y.). The manufacturers subsequently modified the construction by placing a joint of softer and less resistant material between the metal cone-lug and the actual catheter. This made them less suitable for our technique. In order to introduce the necessary quantity of contrast medium per unit time, the injection must be made, in the majority of cases, under high pressure. As a result, the soft joint of the catheters in question is apt to burst. In order to reduce the pressure of injection, but to retain or possibly increase the quantity injected per unit time, we have tested a new type of catheter, the Lehman catheter (manufactured by the same firm). Its lumen is considerably increased at the cost of the thickness of the wall, whereas the outer diameter is unchanged. This type of catheter has proved to be superior in many respects and we now use it almost exclusively. To avoid recoil of the catheter tip, and to achieve better mixing of the blood and contrast medium, we have for about the past two years used, almost without exception, such catheters with holes bored in the side walls, the hole in the tip being sealed. The catheter manufactured by Rusch in Germany has also been tested, but has proved to be unsuitable for our examinations.

Even in rapid injection, the jet of con-

trast medium is so weak that it is deflected by the intracardiac blood flows in its path. We have hitherto seen no endocardial damage that could be ascribed to the jet or to the impact of the catheter.

In order to visualize an atrial septal defect with a left to right shunt, it has been found necessary to inject the contrast medium into the left atrium. The injection

constructed table with a movable top (Fig. 119). After the position of the catheter tip has been carefully checked and the catheter secured, the top is slid forward over the apparatus for angiocardiology (Figs. 120 and 121).

Injection of contrast medium into the right ventricle is unquestionably the most common procedure. It is then of paramount

Fig. 119.—View of the heart laboratory and equipment used for cardiac catheterization and angiocardiology

must take place very rapidly, i.e., within  $\frac{1}{2}$  to 1 sec. Consequently, only large-bore catheters can be used. Owing to the thickness of the catheter, it can as a rule be inserted only through the saphenous vein. However, this route invariably affords the best possibility of passing through an atrial septal defect or a patent foramen ovale.

Angiocardiography is generally performed immediately after cardiac catheterization. The patient lies on a specially

importance to avoid injection into a coronary vein. It may sometimes be difficult at fluoroscopy to determine whether the catheter tip lies in the infundibulum of the right ventricle or in a coronary vein. In order to ascertain the position of the catheter with absolute certainty, we have used the following technique. The catheter is advanced into the pulmonary artery or possibly into the aorta. The patient's arms are stretched above his head. The catheter is then with-

This nevertheless applies only in normal subjects at rest. During exercise, the conditions undergo a considerable change. It is also likely that it does not invariably apply at rest in the presence of heart disease. This is because a change in renal blood flow alters the difference between the oxygen saturation of blood from the two caval veins. Consequently, it seems most correct, in cases with a left to right shunt, to use the mean values for the superior and inferior vena cava for determinations of mixed venous blood (343). It might, on first thoughts, seem incorrect to use the mean value, since the flow through the latter is greater than that through the former. However, in small children, the blood flow through the upper part of the body is relatively greater than in adults. Consequently, the calculated value for the mixed caval blood probably differs only inappreciably from the true value.

With our technique, the normal arterial oxygen saturation was found to be 97 per cent (range 94 to 98 per cent).

### ANGIOCARDIOGRAPHY

The great value of angiocardiology in the diagnosis of congenital heart disease can no longer be doubted. Nevertheless, in view of the risks still associated with it, angiocardiology should not be regarded as a routine method to be used indiscriminately. It should be reserved for specific problems and for the anatomic localization of the affected parts of the heart or blood vessels.

Angiocardiology often provides the final considerations needed by the surgeon to assess the operability and the appropriate surgical technique. The examination should therefore be planned with a view to giving the surgeon an exact and complete answer to all the questions of consequence for the operation. These cover such matters as the site and extent of stenosis, the size and localization of a septal defect, the degree of over-riding of the aorta and the appearance of the systemic arteries and pulmonary vessels. In order to reach this

goal, we have found it expedient to adopt two procedures. One is to inject the contrast medium as closely as possible into the area involved, i.e., selective angiocardiology. The other is to use a technique permitting an extremely rapid series of exposures. The importance of the latter factor has been strongly emphasized by Wegelius and Lind (689).

**SELECTIVE ANGIOCARDIOGRAPHY.**—This procedure, introduced by Chavez *et al.* (153) and elaborated by Jonsson *et al.* (367, 369) and usually performed by injection of the contrast medium through a catheter, was used in 628 of our cases. Venous angiocardiology was performed in 13 cases only.

The catheters first used were of the Courmand type (manufactured by the U.S. Catheter & Instrument Co., Glens Falls, N.Y.). The manufacturers subsequently modified the construction by placing a joint of softer and less resistant material between the metal cone-lug and the actual catheter. This made them less suitable for our technique. In order to introduce the necessary quantity of contrast medium per unit time, the injection must be made, in the majority of cases, under high pressure. As a result, the soft joint of the catheters in question is apt to burst. In order to reduce the pressure of injection, but to retain or possibly increase the quantity injected per unit time, we have tested a new type of catheter, the Lehman catheter (manufactured by the same firm). Its lumen is considerably increased at the cost of the thickness of the wall, whereas the outer diameter is unchanged. This type of catheter has proved to be superior in many respects and we now use it almost exclusively. To avoid recoil of the catheter tip, and to achieve better mixing of the blood and contrast medium, we have for about the past two years used, almost without exception, such catheters with holes bored in the side walls, the hole in the tip being sealed. The catheter manufactured by Rusch in Germany has also been tested, but has proved to be unsuitable for our examinations.

Even in rapid injection, the jet of con-

trast medium is so weak that it is deflected by the intracardiac blood flows in its path. We have hitherto seen no endocardial damage that could be ascribed to the jet or to the impact of the catheter.

In order to visualize an atrial septal defect with a left to right shunt, it has been found necessary to inject the contrast medium into the left atrium. The injection

constructed table with a movable top (Fig. 119). After the position of the catheter tip has been carefully checked and the catheter secured, the top is slid forward over the apparatus for angiocardiology (Figs 120 and 121).

*Injection of contrast medium into the right ventricle* is unquestionably the most common procedure. It is then of paramount

Fig 119 —View of the heart laboratory and equipment used for cardiac catheterization and angiocardiology

must take place very rapidly, i.e., within  $\frac{1}{2}$  to 1 sec. Consequently, only large-bore catheters can be used. Owing to the thickness of the catheter, it can as a rule be inserted only through the saphenous vein. However, this route invariably affords the best possibility of passing through an atrial septal defect or a patent foramen ovale.

Angiocardiology is generally performed immediately after cardiac catheterization. The patient lies on a specially

importance to avoid injection into a coronary vein. It may sometimes be difficult at fluoroscopy to determine whether the catheter tip lies in the infundibulum of the right ventricle or in a coronary vein. In order to ascertain the position of the catheter with absolute certainty, we have used the following technique. The catheter is advanced into the pulmonary artery or possibly into the aorta. The patient's arms are stretched above his head. The catheter is then with

Fig. 120 (*above*) —Serial film changer, table top in position for catheterization

Fig. 121 (*below*).—Table top over the serial film changer and in position for angiocardio-  
graphy.

drawn into the right ventricle under fluoroscopic control and eventually continuous pressure recording. If the catheter cannot be advanced into the pulmonary artery or the aorta, its position can be ascertained by

visualization. If, on the contrary, the tip of the catheter is in the ventricle, the contrast medium spreads diffusely and disappears rapidly.

When the tip has entered the ventricle, it

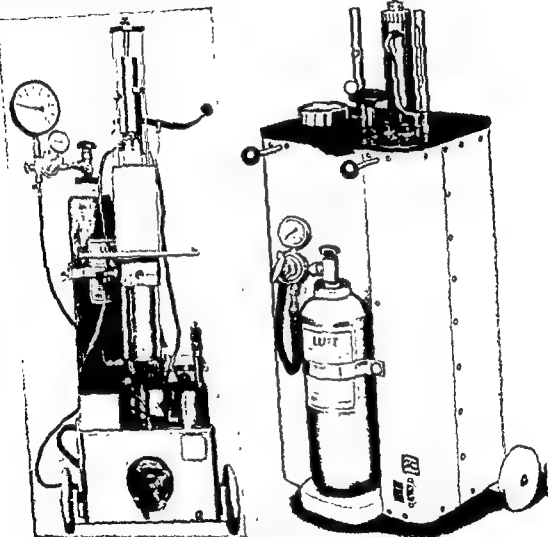

Fig 122.—Automatic syringe used for angiocardiology Left, prototype, right, modern style

pressure recording, determination of the oxygen saturation, and the manual injection of a small quantity of contrast medium under fluoroscopic control. If the catheter lies in a coronary vein, a damped ventricular curve is obtained, oxygen saturation is extremely low, and the coronary vein is

is important for the catheter to be placed in a wide loop, supported lightly by the atrial wall. This decreases the risk of the tip's being repelled into the atrium by the pressure of injection. The tip of the catheter should be in the inflow tract, if possible in the apex, and not in the infundibulum.

**SELECTIVE ANGIOCARDIOGRAPHY OF THE LEFT SIDE OF THE HEART.**—With the advances in modern heart surgery, increasingly great demands have been made on preoperative special diagnosis of mitral and aortic disease. Of the techniques used for this purpose, angiocardiology has proved to be of particular value, since it permits exact anatomic localization of the patho-

technique of Jönsson *et al.* (370), with exposure of the radial artery on the right side and insertion of the catheter into it. In others, Seldinger's method (588) was used, with percutaneous insertion of a polyethylene catheter through the brachial artery. However, the latter method cannot as a rule be used in children under 4 to 5 years old, but it has considerable advantages in several respects.

The contrast medium is injected with an automatic syringe on Gidlund's principle (Fig. 122). It is provided with two barrels, one for the contrast medium and one for compressed air. The latter is used to push the piston down into the barrel containing contrast medium. The construction of the syringe is such that the risk of air embolism is entirely eliminated. The contrast medium is warmed to blood heat. The pressure barrel is connected to a cylinder containing compressed air. The desired pressure is obtained by means of a reducing valve. The syringe is linked to the film changer and starts it at the required time.

In order to obtain satisfactory visualization, the contrast medium must be injected rapidly, into the right or the left ventricle or the pulmonary artery within 2 to 3 sec, and into the aorta within 2 sec. These figures apply with a pulse rate of 60 per minute (Figs. 123 and 124). With a rising pulse rate, the pressure of injection is correspondingly increased, as shown in Figure 125. Injection into the left atrium, for a study of atrial septal defect, must be made still more rapidly. It must not take more than  $\frac{1}{2}$  to 1 sec, and a frequent change of exposures must be made during this time.

We have made repeated tests with injection of the contrast medium with a manually operated syringe. The results have been poor in the majority of cases. In our opinion, the automatic syringe is invaluable in the examination of children.

As contrast medium, we have used a 70 per cent solution of the perabrodil-Diodrast group or of Urokon. Urokon was found to be superior to the other media, with regard both to density and to the absence of side-effects. The quantity was 1.2 cc per kilo-

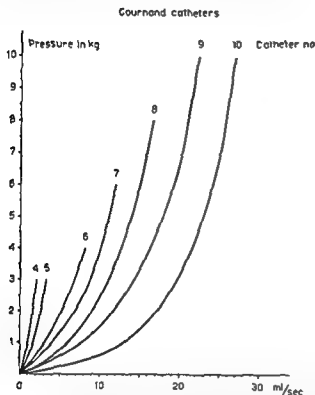

Fig. 123 —Chart showing quantity of contrast medium per unit time for Cournand catheters at various pressures. Chart refers only to curves produced by injector shown in Figure 122 (left).

logic changes. An acceptable picture of the nature and extent of the process has, however, been obtained only by injection of the contrast medium directly into the left side of the heart. In mitral disease, this has been done by transthoracic puncture of the left atrium, in aortic disease and as a complementary examination in some cases of mitral disease, transthoracic puncture of the left ventricle is used (168, 421, 540).

**THORACIC AORTOGRAPHY.**—This was carried out in two different ways. In some cases it was performed according to the

# Lehman catheters

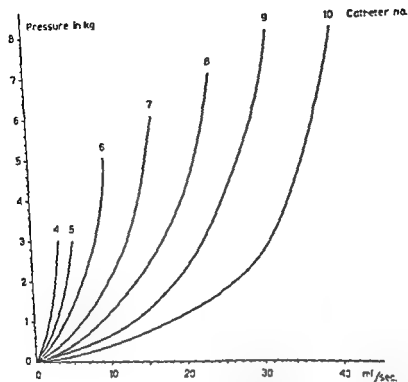

Fig. 124 —Chart showing quantity of contrast medium per unit time for Lehman catheters at various pressures. Chart refers only to curves produced by injector shown in Figure 122 (left).

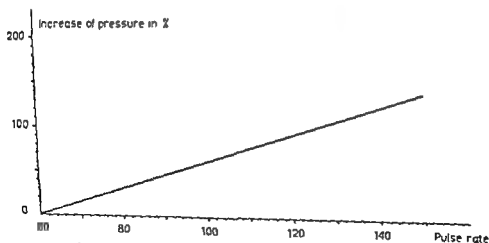

Fig. 125.—Pressure corrections required for different pulse rates



gram of body weight, except in left-sided angiocardiology and thoracic angiocardiology, when it was decreased to 0.8-1 cc per kilogram, and in cases of a large left to right shunt, when it was sometimes increased to 1.4 cc per kilogram. We found in animal experiments that a further increase in the amount of contrast medium was associated with considerably greater risks. In the dog, injection of a dose of 70 per cent perabrodil-Diodrast in excess of 2 cc per kilogram of body weight resulted in death during the investigation. Recently we have used Urografin, which is even less toxic.

We always perform angiocardiology under general anesthesia, with administration of oxygen.

After thorough study, we have come to the conclusion that the information required by the surgeon is usually best provided by *frontal* and *lateral projections*. An exception must be made for atrial septal defect and mitral and aortic valvular disease, when *oblique projections* are used.

In order to obtain the right quality, it has been found advantageous to use the same *current intensity* for both the frontal and the lateral projection. We have consistently used a current of 350 ma for each tube, i.e., a total of 700 ma, and kilovoltage ranging from 70 to 130. All exposures have been taken with a three-phase apparatus, equipped with a contactor with thyatron tubes.

Our *roentgen apparatus*, manufactured by the Elema-Schonander Co., Stockholm, has a capacity of 1,000 ma at 125 kv or of 700 ma at 150 kv. Cross-grids (constructed by the Elema-Schonander Co., Stockholm) are used in order to decrease the appreciable scattered radiation which arises on simultaneous exposure with two tubes.

The *angiocardigraphic apparatus* is a roll-film serial changer taking films in two planes at right angles to each other (Figs 120 and 121). The serial changer is constructed by Elema-Schonander Co., Stockholm, according to Gidlund's design. The maximum size of each picture is 30 × 30 cm (12 × 12 in.), and each roll of film is 25 meters (83 ft) long. The exposed strip of film is cut off and removed for develop-

ing with a simple manual maneuver. The unexposed film is left in the serial changer for subsequent investigations. By means of a program selector, the rate of exposure can be varied from 12 exposures per second to 1 every 10 sec. In addition, it is possible to vary the rate of exposure in the course of the investigation.

*Siemens' roentgen tubes*, which in series of at least 100 frames tolerate 150 kv at 350 ma, are used. The exposures are made simultaneously with both tubes. We have used an *exposure time* of 0.003 sec for children under 3 to 4 years old, 0.01 to 0.02 sec for older children, and 0.03 to 0.045 sec for adults.

The *electrocardiogram* is usually recorded during the angiocardigraphic examination. An *exposure marking* on the ECG is then obtained simultaneously. By this means it is possible not only to determine the exact position of each exposure in the cardiac cycle, but also to keep a check on the heart rhythm during the actual injection of contrast medium and to control the function of the apparatus. Ventricular extrasystoles usually appear during the actual injection, especially when made in the right ventricle, but cease once it is ended.

#### ANESTHESIA IN CARDIAC CATHETERIZATION AND ANGIOCARDIOGRAPHY

By OLOF NORLANDER, M.D.\*

During cardiac catheterization, the patient should be calm, relaxed, and completely at rest. In older children, a light sedative usually suffices to produce this state. In children under 4 to 5 years old, it is generally necessary to resort to basal anesthesia. It is true that every form of narcosis alters the hemodynamic conditions, but it is of still greater consequence for the interpretation of the results for the patient to be in the same state throughout the investigation.

During angiocardigraphic examination, surgical anesthesia is required, owing to

\*Head of the Department of Anesthesiology, Thoracic Clinics, Karolinska Sjukhuset

the pain and reflexes elicited by the contrast medium.

During recent years, we have used the following procedure.

**ADULTS AND CHILDREN OVER 4 TO 5 YEARS OLD**—The patients are prepared as for any form of planned anesthesia; i.e., no food or drink is given for the preceding 12 hours. One to 2 hours before the examination is started, a suitable barbiturate is given by mouth or injected subcutaneously as a sedative. One to 1½ hours before angiocardiology, additional premeditation is given in the form of morphine-scopolamine or Phenergan, according to age.

**CHILDREN UNDER 4 TO 5 YEARS OLD**—These patients are usually given rectal basal anesthesia with tribromoethanol (Avertin). The rectal catheter remains in situ during the investigation, so that an additional dose may be administered if required. In order to hasten resorption, the anesthetic is dissolved in a small quantity of surface-tension-decreasing medium (benzalkonium chloride). The dosage is calculated on the basis of the body weight, the dose being kept on the low side.

**PROCEDURE IN ANGIOCARDIOGRAPHY.**—The object of anesthesia is to secure freedom from pain for the patient, optimal oxygen saturation of the tissues, and the best possible working conditions for the roentgenologist. In our opinion, these conditions are best fulfilled in children by means of adequate basal anesthesia, combined with a sufficient dose of succinylcholine to produce complete muscular paralysis. In adults, as well as in cases in which basal anesthesia is inadequate, a small dose of barbiturate is injected, preferably into a peripheral vein. If this is not feasible, a dilute (0.5-0.75 per cent) solution of the barbiturate is injected into the heart catheter. The injection is made extremely slowly with a few pauses. When the patient is well asleep, but not too deeply, succinylcholine is given in a quantity of about 1 mg per kilogram of body weight. As soon as mus-

cular paralysis is produced, artificial respiration is started with a balloon and a well-fitting face mask in a semiclosed to-and-fro system without soda lime canister, 100 per cent oxygen or a mixture of maximally 50 per cent nitrous oxide in oxygen at high flow rates is used.

Angiocardiography is performed with the patient in apnea and the lungs inflated to an intrapulmonary pressure of +5 to +20 cm of water. In this way, it is possible to obtain good filling of the right side of the heart and generally of the left side as well. This is because there is less dilution of the contrast medium in the pulmonary circulation because of the partial decrease in blood flow through the lungs at increased intrapulmonary pressures. The period of increased intrapulmonary pressure should be of short duration, since a serious drop in systemic blood pressure may otherwise occur.

**SELECTIVE ANGIOCARDIOGRAPHY OF THE LEFT SIDE OF THE HEART.**—This procedure involves direct puncture of the left atrium or the left ventricle in patients with mitral or aortic valvular disease, who are poor anesthetic risks. Consequently, special precautions are taken; e.g., in most cases we use an intratracheal tube connected to a semiclosed circle-circuit anesthesia apparatus. Before and during injection of contrast medium through the heart needle, the patient is kept in light plane anesthesia with a combination of barbiturate and oxygen or a mixture of 50 per cent nitrous oxide in oxygen. Muscular paralysis is produced by succinylcholine before the skin is punctured with the heart needle. The intratracheal tube is not removed until the patient is completely awake and there are no signs of complications, as, for instance, pneumothorax. During the whole procedure, the ECG and systemic blood pressure are recorded continuously and observed on the

as complications may occur.

gram of body weight, except in left-sided angiocardiography and thoracic angiocardiography, when it was decreased to 0.8-1 cc per kilogram, and in cases of a large left to right shunt, when it was sometimes increased to 1.4 cc per kilogram. We found in animal experiments that a further increase in the amount of contrast medium was associated with considerably greater risks. In the dog, injection of a dose of 70 per cent perabrodil-Diodrast in excess of 2 cc per kilogram of body weight resulted in death during the investigation. Recently we have used Urografin, which is even less toxic.

We always perform angiocardiography under general anesthesia, with administration of oxygen.

After thorough study, we have come to the conclusion that the information required by the surgeon is usually best provided by frontal and lateral projections. An exception must be made for atrial septal defect and mitral and aortic valvular disease, when oblique projections are used.

In order to obtain the right quality, it has been found advantageous to use the same current intensity for both the frontal and the lateral projection. We have consistently used a current of 350 ma for each tube, i.e., a total of 700 ma, and kilovoltage ranging from 70 to 130. All exposures have been taken with a three-phase apparatus, equipped with a contactor with thyatron tubes.

Our roentgen apparatus, manufactured by the Elema-Schönander Co., Stockholm, has a capacity of 1,000 ma at 125 kv or of 700 ma at 150 kv. Cross-grids (constructed by the Elema-Schönander Co., Stockholm) are used in order to decrease the appreciable scattered radiation which arises on simultaneous exposure with two tubes.

The angiocardiographic apparatus is a roll-film serial changer taking films in two planes at right angles to each other (Figs. 120 and 121). The serial changer is constructed by Elema-Schönander Co., Stockholm, according to Gidlund's design. The maximum size of each picture is 30 × 30 cm (12 × 12 in.), and each roll of film is 25 meters (83 ft) long. The exposed strip of film is cut off and removed for develop-

ing with a simple manual maneuver. The unexposed film is left in the serial changer for subsequent investigations. By means of a program selector, the rate of exposure can be varied from 12 exposures per second to 1 every 10 sec. In addition, it is possible to vary the rate of exposure in the course of the investigation.

Siemens' roentgen tubes, which in series of at least 100 frames tolerate 150 kv at 350 ma, are used. The exposures are made simultaneously with both tubes. We have used an exposure time of 0.003 sec for children under 3 to 4 years old, 0.01 to 0.02 sec for older children, and 0.03 to 0.045 sec for adults.

The electrocardiogram is usually recorded during the angiocardiographic examination. An exposure marking on the ECG is then obtained simultaneously. By this means it is possible not only to determine the exact position of each exposure in the cardiac cycle, but also to keep a check on the heart rhythm during the actual injection of contrast medium and to control the function of the apparatus. Ventricular extrasystoles usually appear during the actual injection, especially when made in the right ventricle, but cease once it is ended.

## ANESTHESIA IN CARDIAC CATHETERIZATION AND ANGIOCARDIOGRAPHY

By OLOF NORLANDER, M.D.\*

During cardiac catheterization, the patient should be calm, relaxed, and completely at rest. In older children, a light sedative usually suffices to produce this state. In children under 4 to 5 years old, it is generally necessary to resort to basal anesthesia. It is true that every form of narcosis alters the hemodynamic conditions, but it is of still greater consequence for the interpretation of the results for the patient to be in the same state throughout the investigation.

During angiocardiographic examination surgical anesthesia is required, owing to

\*Head of the Department of Anesthesiology, Thoracic Clinics, Karolinska Sjukhuset

connection with a repeated injection of contrast medium. At the first injection, the angiocardigraphic apparatus had been wrongly connected. Deaths had been reported previously in association with repeated injections at close intervals (652).

2. A 7-year-old girl (large ventricular septal defect with a mixed shunt) died 10 minutes after the injection of contrast medium. This was one of our first angiocardigraphic examinations, and the syringe then used was so constructed that a small air bubble in the connecting tube could not be ruled out with certainty. No air embolism was found at autopsy, but neither could any other damage be demonstrated.

3. A 3-year-old girl (persistent ostium atrioventriculare commune) died 10 minutes after the injection of contrast medium. Before the examination she was in extremely poor general condition and cardiac failure was present.

4. A 3-year-old girl (ventricular septal defect and ECG changes suggestive of endocardial fibroelastosis), examined under general anesthesia, did not wake from the anesthesia. High fever appeared, and she died one and one-half days after examination. Autopsy was not performed, and the cause of death was uncertain. The case has been classified under uncertain diagnosis.

5. A woman with primary pulmonary hypertension (not included in our series), cardiac arrest occurred five minutes after the injection of contrast medium.

In addition, one infant (tetralogy of Fallot and pulmonary atresia) died soon after the induction of anesthesia, before the contrast medium had been injected.

Three of the deaths occurred in the beginning of the series. On their account, the technique was changed. We now use a syringe which cannot give rise to air embolisms. We do not perform angiocardigraphic examination without the assistance of an anesthetist. Repeated injections are never made in direct sequence.

In two cases of tetralogy of Fallot, spastic hemiparesis appeared in direct association with catheterization. In one case it lasted only for an hour, but in the other complete

restitution did not occur until several months later.

Occasional extrasystoles occurred in almost every case when the catheter passed through the infundibulum of the right ventricle. Other arrhythmias which appeared were a bundle-branch block in six cases, complete atrioventricular block in five, supraventricular tachycardia in four, auricular flutter in two, and ventricular tachycardia in five cases. All were of brief duration, except in one case of ventricular tachycardia in which death ensued (mentioned earlier) and one of A-V block, in which the arrhythmia persisted for a few days.

A brief febrile reaction was observed in 22 cases. In two, the catheter became tied in a knot in the right atrium. Both patients were infants. A soft catheter (no. 5) was inserted through the saphenous vein, and in order to pass it into the right ventricle, it had to be pulled in at a certain point.

and removed by laparotomy. Both patients survived, and one was successfully operated on later for the cardiac malformation.

Venospasm was very seldom troublesome. To avoid it, it is essential that the patient is calm and that the catheter is not too thick in relation to the vein. Only in one case (a 1-year-old patient) were we unsuccessful in introducing the catheter into the heart, two years later a further attempt was made and catheterization could be completed. In one case severe arteriospasm occurred on passage of the catheter through the brachial artery, with the object of performing thoracic aortography. After the examination, a severe circulatory disturbance was present in the arm, but complete restitution took place some months later.

Before angiocardiology, a small test dose of the contrast medium is injected. One patient showed hypersensitivity to it, and the examination was therefore not carried out.

## 4

## Complications in Catheterization and Angiocardiography

A SURVEY of the risks and complications in these investigations has been published by the Committee on Cardiac Catheterization and Angiocardiography of the American Heart Association (164), as well as one from all Swedish laboratories (31).

Cardiac arrhythmias are very common in cardiac catheterization. Ventricular extrasystoles almost invariably appear on passage of the catheter through the infundibulum of the right ventricle. All types of arrhythmia have been described (406), but severe forms are rare. Other complications are uncommon. Isolated cases have been reported of endocardial damage, knotting of the catheter, rupture of a coronary vein, and venous thrombosis. In pulmonary stenosis, the pulmonary flow may be entirely stopped on passage of the catheter through the orifice. Even small air emboli may have serious consequences in patients with a right to left shunt, when the air bubbles may pass directly from the right side of the heart into the systemic circulation and enter the cerebral vessels. Consequently, the technique must be such that the occurrence of air embolisms can be ruled out with certainty. In the presence of a right to left shunt it is also particularly important to observe strict asepsis, in view of the risk of cerebral abscess. Chills and fever of brief duration may occur during the first 24 hours after catheterization, due to pyrogenic substances in the catheter or the in-

fusion apparatus. Furthermore, the possibility of brain damage in connection with angiocardiography must always be borne in mind, although the risk is fairly slight. This problem has been studied especially by Melin (485) and Kirstein *et al* (392).

The incidence of serious complications and deaths in association with cardiac catheterization and angiocardiography is dependent on how severely ill patients are examined. If the patient is in good general condition, these investigations involve only an inappreciable risk. In patients with severe malformations and those in cardiac failure, the risk is greater. It is, however, difficult to determine whether the examination has been the cause of death. Two of our patients, for example, died on the day on which catheterization had been planned to take place.

In 837 cardiac catheterizations we had one death. The patient, an 8-year-old girl with tetralogy of Fallot, had severe pulmonary stenosis and was in very poor general condition. Ventricular tachycardia appeared during catheterization. At that time, our laboratory was not equipped with an oscilloscope, and the arrhythmia was not observed immediately. The tachycardia could not be arrested, and the patient died 24 hours later.

In 728 angiocardiographic examinations, the following deaths occurred

1. An infant (mitral atresia) died in

	No of Cases
Vascular ring .....	3
Valvular and subvalvular aortic stenosis .....	23 (+ 2)
Pulmonary incompetence ..	2
Ebstein's malformation of the tricuspid valve .....	6 (+ 1)
Tricuspid atresia .....	14
Tricuspid stenosis .....	4
Underdeveloped right ventricle without tricuspid atresia or stenosis .....	1
Mitral atresia .....	7
Mitral stenosis .....	2
Mitral incompetence .....	3
Transposition of the great vessels .....	20
Corrected transposition of the great vessels .....	3
Primary pulmonary hypertension ..	3
"Idiopathic" dilatation of the pulmo- nary artery ..	5
Uncertain diagnosis .....	4
Total ..	668 (+ 74)

## EMBRYOPATHY

In 10 of our 668 cases, the mother had contracted a virus infection during the first

months of pregnancy: in nine, the infection had been rubeola, and in one, mumps.

## HEREDITY

A certain familial predisposition to congenital heart disease was demonstrated by McKeown *et al.* (455) but could not be shown in the series studied by Richards *et al.* (577). In our series, we had two pairs of twins with patent ductus arteriosus, as well as one patient whose sister had earlier been operated on for this malformation. In one case of coarctation of the aorta, another member of the family had the same cardiac anomaly. The series also includes two siblings with tetralogy of Fallot. An additional four patients each had a sibling with congenital heart disease, but of a type different from that of the patient in question.

## 5

## Case Material

OUR case material consists mainly of children. Most of them have been referred to us from other pediatric clinics in various parts of Sweden. Only a minor proportion come from Stockholm and a few from other countries. Operable cases of heart disease are over-represented among those sent to us from other hospitals. Severe malformations which are incompatible with survival for more than a few months are definitely under-represented, since such cases come only from the districts of the City and County of Stockholm, from which admissions are made. Consequently, it is impossible on the basis of our series to make any closer analysis of the actual incidence of various types of congenital heart disease in Sweden.

A few patients were sent to us only for roentgenologic examination, especially angiocardiology. They were adult patients from medical clinics, where a complete investigation, including cardiac catheterization, had been made. These cases will be discussed only with respect to the roentgenologic features.

In addition, a few adult patients, investigated at the Department of Clinical Physiology (director, Prof. T. Sjöstrand), are described, particularly with reference to the hemodynamics during exercise. These patients are not included in our case material.

It is not possible to make a consistent classification of congenital heart disease on

the basis of the presence of shunts and their direction. We have instead classified our cases according to the anatomy of the malformations. Combined anomalies were often present; these cases have been accounted for under the malformation that we have considered to be the most important from the functional viewpoint. This will be discussed in more detail in the relevant chapters.

Our series is classified into the following groups. (The number of cases in which only a roentgenologic examination was made is given in brackets.)

	No. of Cases
Pulmonary stenosis with normal aortic root	70 (+ 14)
Pulmonary atresia with intact ventricular septum . . . . .	2
Stenosis or atresia of pulmonary artery branches	2
Pulmonary stenosis with ventricular septal defect and right to left shunt (tetralogy of Fallot) . . . . .	63 (+ 1)
Persistent truncus arteriosus . . . . .	1 (+ 1)
Ventricular septal defect . . . . .	117 (+ 5)
Ventricular septal defect with tricuspid incompetence	1
Defect involving the entire ventricular septum (single ventricle) . . . . .	2
Atrial septal defect . . . . .	77 (+ 7)
Persistent ostium atrioventriculare commune . . . . .	7
Communication between left atrium and coronary sinus . . . . .	2
Anomalous drainage of pulmonary veins . . . . .	16 (+ 5)
Patent ductus arteriosus . . . . .	138 (+ 4)
Aortic sinus aneurysm with communication to the right ventricle . . . . .	2
Coarctation of the aorta . . . . .	68 (+ 34)

	No of Cases
Vascular ring . . . . .	3
Valvular and subvalvular aortic stenosis . . . . .	23 (+ 2)
Pulmonary incompetence . . . . .	2
Ebstein's malformation of the tricuspid valve . . . . .	6 (+ 1)
Tricuspid atresia . . . . .	14
Tricuspid stenosis . . . . .	4
Underdeveloped right ventricle without tricuspid atresia or stenosis . . . . .	1
Mitral atresia . . . . .	7
Mitral stenosis . . . . .	2
Mitral incompetence . . . . .	3
Transposition of the great vessels . . . . .	20
Corrected transposition of the great vessels . . . . .	3
Primary pulmonary hypertension . . . . .	3
"Idiopathic" dilatation of the pulmonary artery . . . . .	5
Uncertain diagnosis . . . . .	4
Total . . . . .	668 (+ 74)

## EMBRYOPATHY

In 10 of our 668 cases, the mother had contracted a virus infection during the first

months of pregnancy: in nine, the infection had been rubella, and in one, mumps.

## HEREDITY

A certain familial predisposition to congenital heart disease was demonstrated by McKeown *et al.* (455) but could not be shown in the series studied by Richards *et al.* (577). In our series, we had two pairs of twins with patent ductus arteriosus, as well as one patient whose sister had earlier been operated on for this malformation. In one case of coarctation of the aorta, another member of the family had the same cardiac anomaly. The series also includes two siblings with tetralogy of Fallot. An additional four patients each had a sibling with congenital heart disease, but of a type different from that of the patient in question.



## Pulmonary Stenosis with Normal Aortic Root

NORMALLY, systolic pressure is the same in the pulmonary artery and in the right ventricle. If systolic pressure is lower in the former than in the latter, pulmonary stenosis is present. Recording of the pressure in the pulmonary artery and in the right ventricle by means of cardiac catheterization is therefore the most reliable means of diagnosing a stenosis. Consequently, it is understandable that pulmonary stenosis with normal aortic root became recognized as a clinical entity and more generally diagnosed only after the introduction of cardiac catheterization.

It is true that single, typical cases had been described earlier (107, 413, 496, 650, 170). In fact, as early as 1817, Meckel (483) gave an account of the pathologic anatomy of this malformation. It was not, however, until 1948-1950 and later that more detailed accounts of the clinical features of the disease were issued from different quarters (2, 8, 132, 206, 299, 408, 472, 539, 592).

The term pulmonary stenosis with normal aortic root is that of Wood (713). Many other terms have been used, among them are pure (299), isolated (472), without over-riding aorta (408), simple (132), uncomplicated (206, 496) and with intact ventricular septum (8, 132).

All degrees of pulmonary stenosis are found. The pressure gradient between the pulmonary artery and the right ventricle

may be only around 10 mm Hg, whereas in other cases, a pressure of up to 300 mm Hg has been recorded in the right ventricle, with a normal or slightly decreased pressure in the pulmonary artery. As a rule, the lowest pressure gradient indicative of a stenosis has been considered to be 10 mm Hg, but some authors have given 15 mm Hg as the borderline figure (295). In 29 healthy children and eight adults, we found that the pressure gradient did not as a rule exceed 5 mm Hg at rest. Only in five individuals did it amount to 6 to 9 mm Hg. During exercise, on the contrary, the pressure gradient was larger; in one case it increased from 5 to 21 mm Hg. This can be explained by a shortening of the ejection time of the ventricle, which produces such a large increase in the velocity of flow through the orifice that the pressure of velocity comes into effect, and the pressure recorded in the pulmonary artery is therefore too low (364). Provided that the flow through the pulmonary orifice is of ordinary size, a pressure gradient in excess of 10 mm Hg at rest implies that a narrowing must be present at some site between the cavity of the right ventricle and the main trunk of the pulmonary artery. The stenosis may then be in the infundibular part of the ventricle or in the pulmonary orifice. A schematic representation of the different types of pulmonary stenosis is shown in Figure 126.

[In valvular stenosis, the cusps are fused

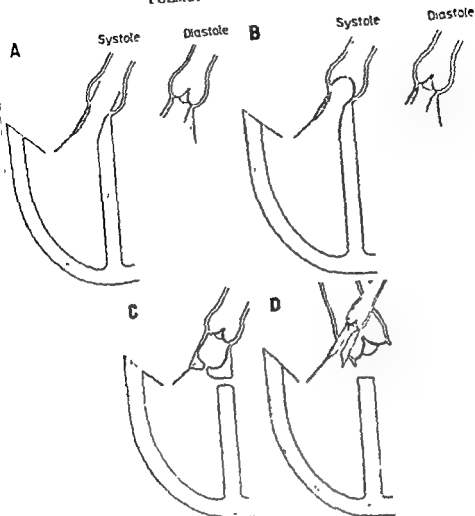

Fig 126 —Schematic representation of different types of pulmonary stenosis A, normal

septal defect

into a membrane with a hole, which is not infrequently eccentrically placed. During systole, the membrane protrudes into the main trunk of the pulmonary artery like a dome, but during diastole it is thrust back toward the ventricle, and the dome becomes flattened or inverted. In some cases, the membrane is thin and is considerably displaced during both systole and diastole. In other cases it is thick and almost immovable. Infundibular stenosis is circumscribed

and is situated on the borderline between the main part of the right ventricle and the infundibulum. The latter forms a cavity, the so-called third ventricle. It is only in combination with an over-riding aorta that the whole infundibulum may be stenosed and form a narrow channel which extends as far up as the valve. A more detailed anatomic description is given on page 191, in connection with the angiocardigraphic findings.

~Pulmonary stenosis with normal aortic root is frequently associated with other cardiac malformations. The combination with an atrial or ventricular septal defect is particularly common and important.<sup>7</sup> With a large left to right shunt, there is often a pressure gradient between the right ventricle and the pulmonary artery, although there is no malformation of the infundibulum or the valve. The largest pressure gradient we observed was 19 mm Hg. in a case with a very large atrial septal defect. If the gradient had been more than 20 mm Hg, an anatomic stenosis could have been demonstrated by angiocardiology. The great velocity of flow affects the pressure recorded through a catheter with an opening in its tip (364). Higher pressure is recorded in the branches of the pulmonary artery than in its main trunk (see Fig. 116, p. 120). This is because the velocity of flow is greatest just distal to the pulmonary orifice and is greater in the center of the vessel than beside its wall, which explains the fact that different pressures can be measured in various parts of the main trunk. Consequently, no pressure gradient is found in many cases with a large left to right shunt. A relative stenosis can be conceived to arise by the main trunk of the pulmonary artery being dilated, whereas the valvular ring retains its ordinary width.

†A ventricular septal defect is not uncommonly combined with stenosis of the infundibulum. The stenosis sometimes is so slight that a left to right shunt is still present through the defect. In severe stenosis, on the contrary, a right to left shunt occurs, and the condition is then difficult to distinguish from tetralogy of Fallot (292). The only distinguishing feature is the over-riding of the aorta. The clinical and hemodynamic conditions may be identical. In many cases, the shunt is so small at rest that the defect cannot be demonstrated by means of blood-gas analysis, but it is usually possible to establish by means of angiocardiology with injection into the right ventricle, owing to the artificial rise in pressure during diastole that is caused by the injection.)

[In the presence of an atrial septal defect, the direction of the shunt is determined partly by the resistance of the ventricle during diastole. With an uncomplicated defect of this nature, the resistance is lower in the right ventricle than in the left, and the shunt is therefore from left to right (see further, p. 442). With hypertrophy or right ventricular failure, there is increased resistance in the right ventricle and the shunt may then be reversed. An atrial septal defect combined with slight pulmonary stenosis may exhibit a left to right shunt, but when stenosis is pronounced, a right to left shunt occurs. In patent foramen ovale with complete functional closure by the septum, the shunt can take place in one direction only, i.e., from right to left. The shunt may be sufficiently large to cause severe cyanosis. In the French literature, this condition is known as the trilogy of Fallot (326, 620).

Pulmonary stenosis with normal aortic root may be divided into the following types.

1. With intact ventricular and atrial septa
2. With ventricular septal defect and intact atrial septum
  - a) With left to right shunt
  - b) With right to left shunt
3. With patent foramen ovale and intact ventricular septum
  - a) Without shunt
  - b) With right to left shunt
4. With atrial septal defect and intact ventricular septum
  - a) With left to right shunt
  - b) With right to left shunt
5. Combination of ventricular septal defect and atrial septal defect or patent foramen ovale, respectively

In ventricular or atrial septal defect with a left to right shunt combined with pulmonary stenosis (groups 2a and 4a), there is an increase in the pulmonary blood flow. Clinically, these cases belong to the septal defects. In cases of this nature, it is suitable to distinguish between septal defect with pulmonary stenosis, and pulmonary stenosis with septal defect. Obviously, it is difficult to draw a line between these two groups. The decisive factor is which of the two features is of greater importance: the stenosis or the shunt. We have classified

group 2b with a large right to left shunt and cyanosis at rest under tetralogy of Fallot, even when the aortic root is in the normal position. Cases with a small right to left shunt, without cyanosis at rest and with arterial oxygen saturation over 85 per cent, have been classified as pulmonary stenosis with ventricular septal defect. This may appear to be an arbitrary classification. Cyanosis often appears only when the patient becomes older, a fact which further illustrates the difficulty of classifying certain cases. We are entirely in agreement with Nadas (502) that the term tetralogy of Fallot is unsuitable, but—irrespective of the name given to a pathologic condition—the difficulty of classifying borderline cases remains. The congenital anomalies are so heterogeneous—with respect both to anat-

omy may result in a sufficient rise in pressure in the right atrium to cause a right to left shunt. With right ventricular failure, the shunt increases in size. As a rule, cardiac decompensation develops only when the patient reaches adult age, but in extremely severe stenosis it may occasionally appear as early as the first year of life (278, 502, 606). More marked cyanosis usually is a late symptom in pulmonary stenosis with atrial septal defect.

In our series, 70 cases could be referred to the pulmonary stenosis group according to the criteria listed. The anatomic diagnosis is recorded in Table 3. In 61 of these cases, the diagnosis was confirmed by angiocardiology with injection into the right ventricle. The age distribution and the physical development are shown in Figure 128. The patients consisted of 37 boys and 33 girls.

appropriate category. In our opinion, the foregoing classification is the most feasible from the clinical viewpoint. Examples of the different types of pulmonary stenosis are shown in Figure 127.

*Hemodynamically*, pulmonary stenosis is characterized by increased resistance to emptying of the right ventricle, which therefore becomes hypertrophied. The diastolic filling of a hypertrophied right ventricle requires increased pressure. Consequently, a rise in pressure occurs in the right atrium as well, particularly during auricular systole. The atrium becomes hypertrophied. When stenosis is only moderate, the stroke volume may remain normal both at rest and on exertion, owing to the ability of the heart to increase the ejection pressure of the right ventricle. In severe stenosis, on the contrary, the stroke volume is small even at rest and decreases still more on exertion. The low cardiac output and the high arteriovenous oxygen difference explain the slight peripheral cyanosis that can be observed in these cases. In septal defect with a right to left shunt, the pulmonary blood flow is still further decreased and there is arterial oxygen unsaturation. Severe right ventricular hyper-

## CLINICAL FEATURES

Abrahams and Wood (2) have given a detailed description of the signs and symptoms. They criticized earlier publications on this subject (206, 462) and stated that "an accurate clinical diagnosis is nearly always possible at the bedside." It is, in fact, due largely to the contributions of the British cardiologists (Wood (713), Leatham (414), and others) that it is now possible to express complete agreement with

the discovery of the anomaly. In Sweden, where the majority of children are under continuous health control from birth onward, such cases are detected very early. In our series, the heart disease was diagnosed during the first year of life in two-thirds of the cases and before the age of 7 in the remainder. In practically every instance, the condition was discovered in the course of a routine medical examination.

The children were usually normally developed with respect to weight and height (Fig 128). Clinical symptoms were present in 31 patients, but only four of them were

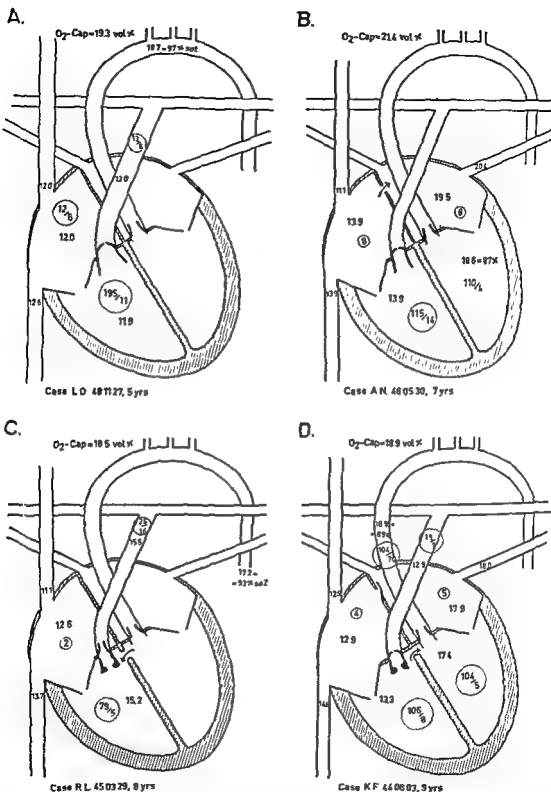

Fig. 127.—Examples of hemodynamics in different types of pulmonary stenosis. The anatomic picture of the stenosis and the ventricular septum was established by selective angiocardiology. A, valvular stenosis with no shunt. B, valvular stenosis with right to left interatrial shunt. C, mild, infundibular stenosis with a third ventricle, combined with ventricular septal defect. D, combined valvular stenosis with right to left shunt through a ventricular septal defect. (continued).

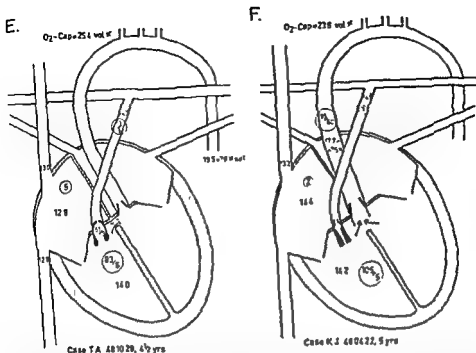

Fig. 127 (cont) —E, coincident severe valvular and mild infundibular stenosis with large right to left shunt through a ventricular septal defect. Clinically, the picture was that of a tetralogy of Fallot, so the case was classified under this diagnosis, although angiocardiography showed a normal aortic root F, for comparison, a case of tetralogy of Fallot, in which overriding aorta was demonstrated at angiocardiography

TABLE 3 —ANATOMIC DIAGNOSIS IN 70 CASES\* OF PULMONARY STENOSIS WITH NORMAL AORTIC ROOT

ANATOMY OF SEPTA	ANATOMY OF STENOSIS			Total
	Valvular Stenosis	Infundibular Stenosis	Valvular + Infundibular Stenosis	
Intact septa	39†	4	2	45
Ventricular septal defect	0	5‡	4	9
Atrial septal defect (or patent foramen ovale)	10	1	1	12
Ventricular and atrial septal defect (or patent foramen ovale)	0	2	2	4
Total	49	12	9	70

\*An additional 14 adult patients from other clinics were studied with selective angiocardiography only. 11 had valvular stenosis and three infundibular stenosis.

†An additional seven patients had atrial septal defect.

‡One case with stenosis of the left main branch of the pulmonary artery.

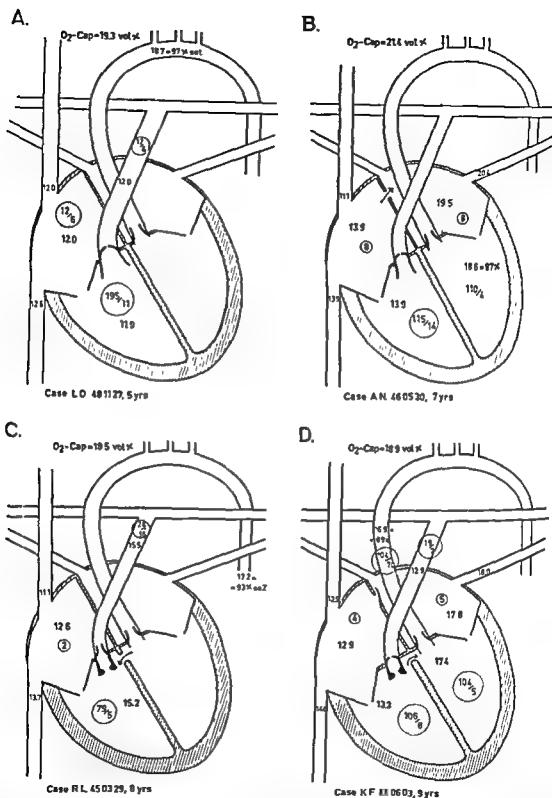

Fig. 127.—Examples of hemodynamics in different types of pulmonary stenosis. The anatomic picture of the stenosis and the ventricular septum was established by selective angiography. A, valvular stenosis with no shunt. B, valvular stenosis with right to left interatrial shunt. C, mild, infundibular stenosis with a third ventricle, combined with ventricular septal defect and left to right shunt, classified as ventricular septal defect. D, combined valvular and infundibular stenosis of more severe degree, with right to left shunt through a ventricular septal defect—normal position of the aortic root (continued)

## PULMONARY STENOSIS

severely incapacitated. The most common symptoms were increased fatigability (23 cases), dyspnea (20 cases), and slight cyanosis on exertion (18 cases). Two of the patients with an interatrial shunt were squatters, both had decreased arterial oxy-

had pulmonary stenosis and intact septa. Since 8 months of age she had increasing hepatomegaly and edema, as well as dyspnea even at rest.

GIRL, AGED 9 YEARS (B H 470514) — She had valvular stenosis, atrial septal defect, and a large right to left shunt. She presented the

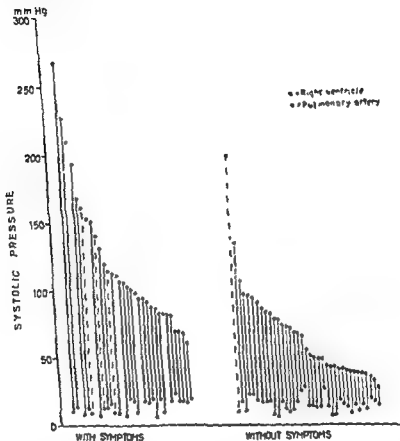

Fig. 129.—Pressure gradient between right ventricle and pulmonary artery. Systolic pressure in ventricle and artery are connected by line. Broken line denotes that pulmonary artery pressure was not measured, PCA pressure was recorded instead. Comparison is made between patients with clinical symptoms and those without symptoms. Age distribution was same in the two categories.

gen saturation, but only one was deeply cyanotic. The incidence of cyanosis is higher in adult patients (2, 8, 132). In a series of 10 adults, we observed marked cyanosis in three cases.)

The salient features in the four severely incapacitated patients were as follows:

GIRL, AGED 18 MONTHS (M P 550510) — She

a typical squatter. The arterial oxygen saturation at rest was 64 per cent.

GIRL, AGED 2 YEARS (S R 531225) — There were valvular pulmonary stenosis and intact septa. Dyspnea and peripheral cyanosis had



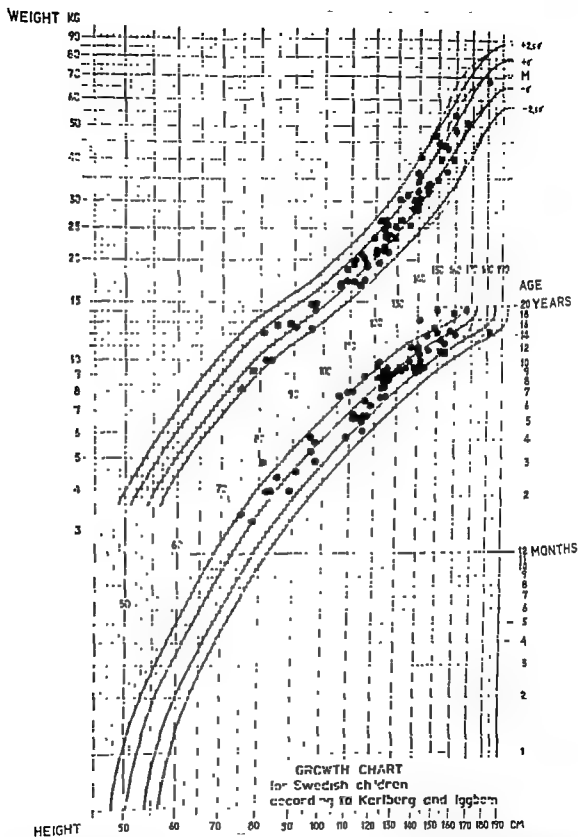

Fig 128.—Correlation of age, height, and weight in pulmonary stenosis. Physical development lies within normal limits of variation for Swedish children (Relevant growth chart was placed at our disposal by courtesy of Drs P Karlberg and S Iggbom [374, 375] )

## PULMONARY STENOSIS

severely incapacitated. The most common symptoms were increased fatigability (23 cases), dyspnea (20 cases), and slight cyanosis on exertion (18 cases). Two of the patients with an interatrial shunt were squatters, both had decreased arterial oxy-

had pulmonary stenosis and intact septa. Since 8 months of age she had increasing hepatomegaly and edema, as well as dyspnea even at rest.

**GIRL, AGED 9 YEARS (D.I. 470514).**—She had valvular stenosis, atrial septal defect, and a large right to left shunt. She presented the

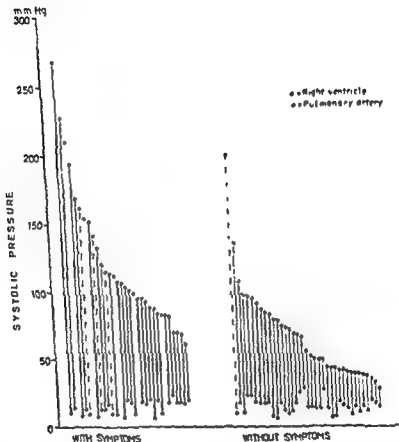

Fig 129.—Pressure gradient between right ventricle and pulmonary artery. Systolic pressure in ventricle and artery are connected by line. Broken line denotes that pulmonary artery pressure was not measured, PCA pressure was recorded instead. Comparison is made between patients with clinical symptoms and those without symptoms. Age distribution was same in the two categories.

gen saturation, but only one was deeply cyanotic. The incidence of cyanosis is higher in adult patients (2, 8, 132). In a series of 10 adults, we observed marked cyanosis in three cases.

The salient features in the four severely incapacitated patients were as follows.

**GIRL, AGED 18 MONTHS (M.E. 550510).**—She

same clinical picture as that in severe tetralogy of Fallot. Cyanosis, which had appeared during her first year of life, was extremely deep at the present examination. She had marked hour-glass nails and clubbing of the fingers and was a typical squatter. The arterial oxygen saturation at rest was 64 per cent.

**GIRL, AGED 2 YEARS (S.R. 531225).**—There were valvular pulmonary stenosis and intact septa. Dyspnea and peripheral cyanosis had

been present since the age of 14 months. At examination, she was found to have dyspnea at rest and enlargement of the liver, but no edema. She spent most of the day in bed.

BOY, AGED  $3\frac{1}{2}$  YEARS (O.J. 511509).—The patient had valvular stenosis and a patent foramen ovale with a small right to left shunt,

### PHYSICAL WORKING CAPACITY

Obviously, it is difficult to make an exact evaluation of the symptoms, especially in children. The knowledge of an existing heart disease may induce symptoms, and

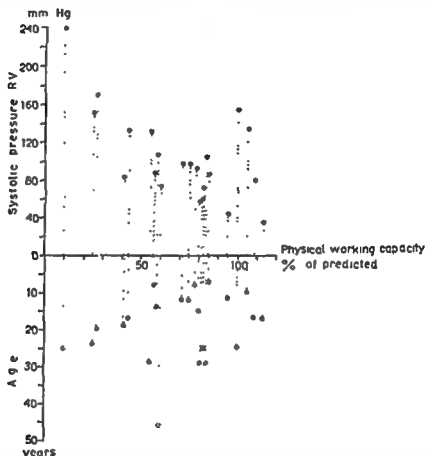

Fig. 130.—Pulmonary stenosis Physical working capacity, per cent of predicted (see p 106), in relation to systolic pressure in right ventricle and age of patient The higher the pressure in the right ventricle, the lower is the working capacity There is also a tendency to decreasing working capacity with rising age The individual variations are, however, large, and patients with severe stenosis may have a normal physical working capacity even at 25 years of age.

had slight peripheral cyanosis and liver enlargement, but no edema He could manage only two flights of stairs

The relation between the degree of stenosis and the clinical symptoms is apparent from Figure 129 With a systolic pressure below 70 mm Hg, all patients except one were asymptomatic, and with a pressure above 100 mm Hg, all except three had symptoms. Of those with a systolic pressure between 100 and 70 mm Hg, there were as many with symptoms as without them.

more or less normal fatigue may be ascribed to the cardiac condition On the other hand, the symptoms may be underestimated Consequently, it is desirable to determine the physical working capacity with objective methods (see p 105), but this is feasible only in older children and adults Figure 130 shows the results of such tests in 12 children, as well as in 11 adults who are not otherwise included in our series A positive correlation exists between the degree

of stenosis\* and the decrease in physical working capacity, although this may be good even in severe stenosis. The ability of the right ventricle to maintain a normal stroke volume despite the increased resistance in the outflow tract varies appreciably from case to case. Thus, with stenosis of the same degree of severity, one patient may become seriously incapacitated in childhood whereas another...

stenosis with intact septa. In such cases, the low stroke volume results in a small pulse amplitude, and a pathologic venous pulse may be observed.

**PALPATION OF THE PRECORDIUM.**—The right ventricular hypertrophy which is the most prominent sign of the disease can easily be diagnosed by palpation. The apex beat is displaced backward and is not palpable, or only faintly, whereas the hypertrophied right ventricle strikes, at each heart beat, against the thoracic wall and causes

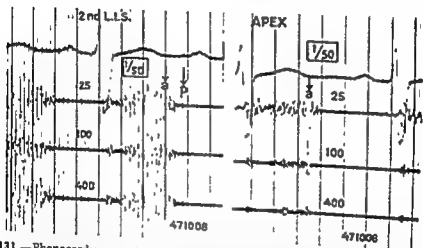

Fig 131.—Phonocardiogram in severe valvular pulmonary stenosis. Boy, aged 6 (T.J. 471008). Right ventricular pressure 270/8 mm Hg, pulmonary artery pressure 13/8. The murmur is late systolic, diamond shaped and continues with small amplitude. The murmur component of the second... note stands out, L.I.S.

(615), but cases have been described in which there was relative freedom from symptoms even at 60 years of age despite a systolic pressure in the right ventricle of between 70 and 100 mm Hg (702).

### PHYSICAL SIGNS

The blood pressure and peripheral arterial pulse were normal except in very severe

\*The degree of severity of stenosis cannot be expressed only by means of the pressure gradient, but is also determined by the stroke volume and ejection time. In cardiac incompetence, the stroke volume decreases and the ejection time is prolonged. Consequently, in patients with very low physical working capacity, the stenosis is more marked than can be inferred from the pressure in the right ventricle.

a characteristic parasternal or substernal lift (2). This important sign is present in all except the mildest cases.

**Precordial bulge** was visible in 11 cases, but in only one of them was it prominent. This is in good agreement with the roentgenologic observations, which usually disclosed a heart of normal size or only slightly enlarged.

**SOUNDS AND MURMURS**—Nothing noteworthy was found in the first heart sound. In three cases, an early systolic sound was heard over the second left interspace (275, 417, 433); on the phonocardiogram it occurred 0.05 sec after the first heart sound.

pulmonary stenosis, with a pressure gradient between the right ventricle and the pulmonary artery amounting in the respective cases of 12, 26, and 33 mm Hg (see Fig. 132, D). The sound was synchronous with the start of upstroke in the pulmonary electrokymogram (p. 168). Like Leatham and Vogelpoel (417), we were unable to detect any early systolic sound in any of the cases of severe pulmonary stenosis, although the poststenotic dilatation was marked. Nor was the pathologic accentuation of the first sound described by Reinhold and Nadas (554) audible or recorded in our cases. In

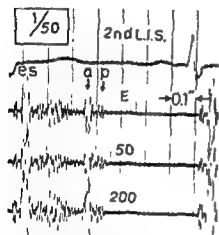

Fig. 132.—Phonocardiogram in mild valvular pulmonary stenosis. Girl, aged 9 (C.N. 450828). Right ventricular pressure, 42/8 mm Hg, pulmonary artery pressure, 16/8. The murmur is low-frequency, and the greatest intensity is in the first half of systole. Note the early systolic sound (es). The interval between the aortic and pulmonic components (a and p) of the second sound is rather short. Boxed figure denotes degree of amplification, other figures denote standard frequency of the filters. L.I.S., left interspace.

severe stenosis, an atrial sound may be heard (2, 275, 413, 418, 624, 675), but this applied in only one of our patients.

The pulmonary component of the second heart sound exhibited a decreased amplitude in severe cases of both valvular and infundibular pulmonary stenosis.

In the most severe cases of valvular stenosis, the second heart sound over the pulmonary area cannot be detected with the stethoscope. This is because the aortic com-

ponent is masked by the systolic murmur and the pulmonary component is so faint that it cannot be recognized. In most cases, both components can be recorded on the phonocardiogram.

Figure 131 is a phonocardiogram in a case of valvular pulmonary stenosis; it was recorded with the microphone over the second left interspace. The position of the aortic component was determined by phonocardiograms over the apex and the aortic area; it occurred before the end of the systolic murmur, which was then characterized by maximum amplitudes. In all our cases, the pulmonary component was delayed and appeared 0.06–0.10 sec after the beginning of the aortic component. In cases with a moderate or marked pressure gradient, its amplitude was only one-fourth to one-fifth of that of the aortic component. In the mild cases with a right ventricular pressure below 70 mm Hg, both components of the second heart sound can be heard and seen without difficulty in the phonocardiogram. The interval between the components is shorter and their amplitude is approximately the same (Fig. 132).

In infundibular stenosis, the degree of splitting of the second sound is the same as in valvular stenosis. Since in these cases the systolic murmur ends with the aortic component, the splitting is often easier to hear (see following paragraphs). On auscultation at the left sternal border over the third or fourth interspace, the pulmonary component is audible as a faint extra sound after the end of the murmur. Figure 133 shows three cases of infundibular stenosis in which both the aortic and the pulmonary components of the second sound were recorded.

The systolic murmur is one of the most important clinical signs of the disease. In all cases of valvular stenosis, it has a definite maximum over the second left interspace, it is protracted, harsh and of high frequency and intensity, grade 4–6.

Phonocardiographically, the systolic murmur in valvular stenosis has the following characteristics (Figs. 131 and 132). With

ere stenosis, the murmur is diamond-shaped (416) with the maximal intensity in systole. In 27 of our 31 cases with a right ventricular systolic pressure of 70–230 mm Hg, the highest amplitude of the systolic murmur was recorded in the latter half of the interval between the first heart sound and the pulmonary component of the second sound.

In mild stenosis, the intensity of the murmur is greatest in the first half of

the intensity of the murmur. The decisive factors are the velocity and size of the flow through the pulmonary orifice and the distance between the blood jet and the thoracic wall. In three of the severest cases the murmur was very faint, grade 2–3. Two of these patients (M.P. 550510 and S.R. 531225) had right ventricular failure. In this condition, the stroke volume is decreased and the duration of systole prolonged, with a resulting decrease in the velocity of flow through

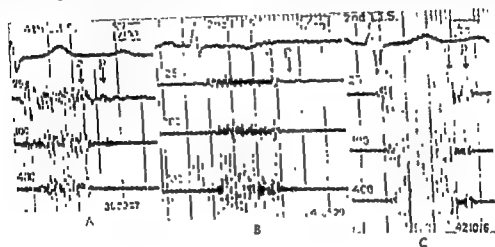

Fig. 133 —Phonocardiogram in three cases of infundibular stenosis. A, boy, aged 15 (I.B. 470514), in the first case, 20 mm Hg, and in the second case, 20 mm Hg.

components of the 2nd sound, L.I.S., left interspace

systole (Fig 132). This applied in 17 of our 19 cases with a systolic pressure in the right ventricle below 70 mm Hg. Except in the mildest cases, the murmur continued beyond the aortic component of the second sound. This is often masked by the murmur, and can therefore be observed only on the phonocardiogram recorded over the apex region.

The more severe the stenosis, the louder the murmur. But it is not the degree of severity of stenosis alone which determines

the stenosis. In the third case (B.II. 470514), there was an extremely large right to left shunt at the atrial level and, consequently, a very small pulmonary flow. In addition, the thoracic wall was deformed, and the blood jet through the pulmonary orifice was directed backward. Plentiful lung tissue lay between the pulmonary artery and the anterior thoracic wall (Fig 134, B). The murmur was only grade 3, despite systolic pressure of 210 mm Hg in the right ventricle. In such cases the condi-

pulmonary stenosis, with a pressure gradient between the right ventricle and the pulmonary artery amounting in the respective cases of 12, 26, and 33 mm Hg (see Fig. 132, D). The sound was synchronous with the start of upstroke in the pulmonary electrokymogram (p. 168). Like Leatham and Vogelpoel (417), we were unable to detect any early systolic sound in any of the cases of severe pulmonary stenosis, although the poststenotic dilatation was marked. Nor was the pathologic accentuation of the first sound described by Reinhold and Nadas (554) audible or recorded in our cases. In

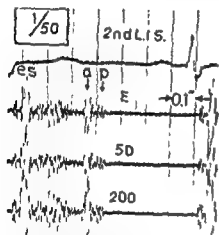

Fig. 132.—Phonocardiogram in mild valvular pulmonary stenosis (Girl, aged 9 (C.N. 450828) Right ventricular pressure, 42/8 mm Hg, pulmonary artery pressure, 16/8. The murmur is low-frequency, and the greatest intensity is in the first half of systole. Note the early systolic sound (es). The interval between the aortic and pulmonic components (a and p) of the second sound is rather short. Boxed figure denotes degree of amplification, other figures denote standard frequency of the filters, L.I.S., left interspace.

severe stenosis, an atrial sound may be heard (2, 275, 413, 418, 624, 675), but this applied in only one of our patients.

The pulmonary component of the second heart sound exhibited a decreased amplitude in severe cases of both valvular and infundibular pulmonary stenosis.

In the most severe cases of valvular stenosis, the second heart sound over the pulmonary area cannot be detected with the stethoscope. This is because the aortic com-

ponent is masked by the systolic murmur and the pulmonary component is so faint that it cannot be recognized. In most cases, both components can be recorded on the phonocardiogram.

Figure 131 is a phonocardiogram in a case of valvular pulmonary stenosis, it was recorded with the microphone over the second left interspace. The position of the aortic component was determined by phonocardiograms over the apex and the aortic area; it occurred before the end of the systolic murmur, which was then characterized by maximum amplitudes. In all our cases, the pulmonary component was delayed and appeared 0.06–0.10 sec after the beginning of the aortic component. In cases with a moderate or marked pressure gradient, its amplitude was only one-fourth to one-fifth of that of the aortic component. In the mild cases with a right ventricular pressure below 70 mm Hg, both components of the second heart sound can be heard and seen without difficulty in the phonocardiogram. The interval between the components is shorter and their amplitude is approximately the same (Fig. 132).

In infundibular stenosis, the degree of splitting of the second sound is the same as in valvular stenosis. Since in these cases the systolic murmur ends with the aortic component, the splitting is often easier to hear (see following paragraphs). On auscultation at the left sternal border over the third or fourth interspace, the pulmonary component is audible as a faint extra sound after the end of the murmur. Figure 133 shows three cases of infundibular stenosis in which both the aortic and the pulmonary components of the second sound were recorded.

The systolic murmur is one of the most important clinical signs of the disease. In all cases of valvular stenosis, it has a definite maximum over the second left interspace, it is protracted, harsh and of high frequency and intensity, grade 4–6.

Phonocardiographically, the systolic murmur in valvular stenosis has the following characteristics (Figs 131 and 132). With

infundibular stenosis showed that the systolic murmur started immediately after the first heart sound and, in most cases, ended abruptly with the aortic component of the second sound' (Fig. 133). This was succeeded by a pause varying from 0.05 to 0.10 sec—i.e., of the same duration as in valvular stenosis—followed by the faint pulmonary component of the second heart sound. In patients with a ventricular septal defect—particularly with a large left to right shunt, these cases being classified as ventricular septal defects associated with pulmonary artery stenosis—the systolic murmur was often extremely loud. In a few such cases (Fig. 133, C) the systolic murmur was among the loudest that can be heard. In these cases, very slight variations were found in the interval between the two components of the second heart sound.

It can be shown, by simultaneous phonocardiography and recording of the intracardiac pressure curves, that the weak, delayed pulmonary component is caused, in both valvular and infundibular stenosis, by closure of the pulmonary valve. It coincides in time with the notch in the pulmonary artery curve. These observations will be discussed in more detail on page 185 (Fig. 179).

We have seen one case of supraventricular pulmonary stenosis due to a membrane about 1.5 cm above the valve. Figure 135 shows the phonocardiogram in this case. An extra sound which, in view of the appearance of the pressure curve occurred too late to be the pulmonary component of the second heart sound, was recorded consistently 0.09 sec after the second sound. This extra sound may have been caused by the membrane in question (see Fig. 213, p. 221).

In 1954, Mannheim and Jonsson (471) put forward the following explanation of the observations made

• The pulmonary valvular stenosis causes a prolongation of right ventricular systole (Fig. 180), due to the great resistance to ejection of the stroke volume. This explains the wide splitting of the second sound and the long systolic murmur which continues

after the aortic component. The maximal intensity of the murmur is in late systole. Only in very mild stenosis is the murmur early systolic and ends before the aortic component. The stenosed valve is like a membrane, inverted toward the infundibulum during diastole. In the beginning of systole, it protrudes into the pulmonary artery like a dome. This movement involves the displacement of a fairly large quantity of blood without the passage of any blood through the stenosis. This flow and, conse-

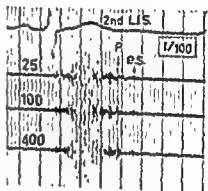

Fig. 135.—Phonocardiogram in pulmonary stenosis due to a supraventricular membrane. Boy, aged 9 (L.W. 440827) Royal Free Hos.

quently, the systolic murmur must be somewhat delayed.

The amplitude of the second pulmonary component is due partly to the pulmonary artery pressure and partly to the anatomy of the valves and their distance from the thoracic wall. Since the valvular membrane is usually only moderately thickened and has a wide range of movement, it is not surprising that a distinct pulmonary component can be observed on the phonocardiogram even in severe stenosis.

It is generally accepted that the infundibulum of the right ventricle is the last part of the heart to be excited and contracted. In normal individuals, both



tion cannot be distinguished from tetralogy of Fallot on the basis of the physical signs (128).

By way of contrast, Figure 134, A shows a case of mild pulmonary stenosis (systolic

was of low frequency, whereas in the former case it was of high frequency. It is possible that a more definite conception of the degree of stenosis would be provided by an improved frequency analysis (456)

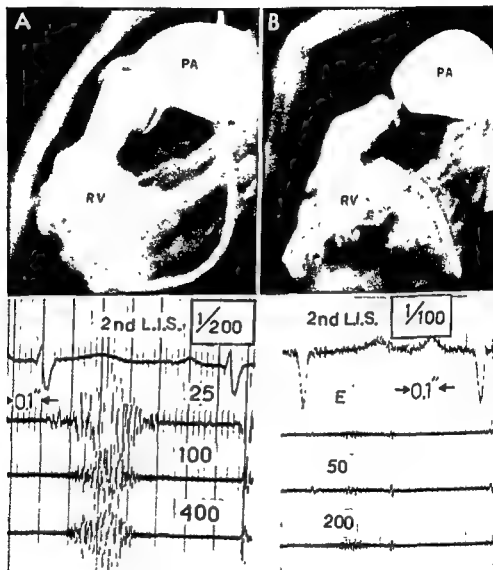

pressure in right ventricle 52 mm Hg) with a grade 6 systolic murmur. The jet was directed forward, and little or no lung tissue lay between the pulmonary artery and the thin thoracic wall. In this case, the murmur

✓In infundibular stenosis, the systolic murmur is heard lower down at the sternal border, most distinctly in the third and fourth left interspaces

✓Phonocardiograms in the cases of infun-

d 10 (B H 470514), with extremely low left interatrial shunt. The decreased flow to the anterior thoracic wall may explain



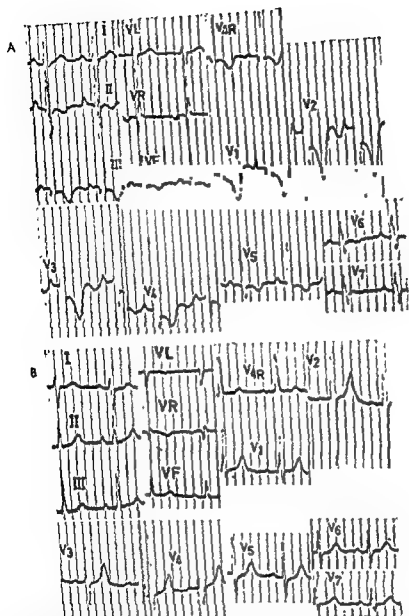

**Fig. 136**—Electrocardiogram in: **A**, severe pulmonary stenosis with systolic pressure in right ventricle 270 mm Hg. **B**, moderate infundibular stenosis with systolic pressure in right ventricle 85 mm Hg

ventricles are emptied of blood almost simultaneously. In infundibular stenosis, on the contrary, the infundibulum—which is converted into a third ventricle—terminates its systole still later than the left ventricle. The murmur occurs in early systole, when blood passes from the lower part of the right ventricle through the stenosis into the third ventricle. When this third ventricle empties its blood through the normal pulmonary valves, no murmur is audible.

It is often possible by simple auscultation to distinguish between valvular and infundibular pulmonary stenosis. By means of phonocardiography, we are now able to make this differentiation with greater certainty.

### ELECTROCARDIOGRAPHY

In few other heart diseases are such marked changes indicative of right ventricular hypertrophy found in the ECG as in severe pulmonary stenosis. Figure 136 shows the ECG in severe and in moderate stenosis. On the other hand, the ECG may be normal in the mildest cases. This applied in 12 of our cases with a systolic pressure in the right ventricle of 35–88 mm Hg. The normal values for the various age groups were determined according to Ziegler (724). The most characteristic change is a tall R wave in  $V_1$  (519). Figure 137 shows, however, that the correlation between the pressure in the right ventricle and the amplitude of the R wave in  $V_1$  is not particularly strong.

A negative T wave in  $V_1$ – $V_4$  has been regarded as highly characteristic of severe pulmonary stenosis and often decisive as an indication for operation (132, 326, 478, 527). The correlation between the negative T wave in different precordial leads and the pressure in the right ventricle may be inferred from Figure 137. In children, this correlation is not so evident, since a negative T wave may occur normally in  $V_4$  up to 5 years of age and in  $V_3$  up to 10 years. Even if the age factor is taken into account, a negative T wave in the precordial leads is

not a reliable indication of the degree of severity of the stenosis. In earlier investigations (132, 361), it has chiefly been patients with severe cyanosis who have exhibited these pathologic T waves.

The hypertrophy and dilatation of the right atrium which occur in severe pulmonary stenosis are reflected electrocardiographically in a tall P wave over the right precordium. It is, however, apparent from Figure 137 that the P wave may be normal even in severe stenosis, whereas peaked P waves may be present in moderate stenosis.

Complete right bundle-branch block was observed in one patient, and incomplete right bundle-branch block in eight. The coincidence of incomplete right bundle-branch block and patent foramen ovale in pulmonary stenosis has been pointed out by Selzer *et al.* (592). In only one of our eight cases of incomplete right bundle-branch block could a patent foramen ovale be demonstrated. The low incidence of right bundle-branch block in pulmonary stenosis is in contrast to its frequent occurrence in atrial septal defect with a left to right shunt and dilatation of the right ventricle.

Campbell (132) found a prolongation of the P-R interval as a late symptom in severe stenosis. Only one of our patients in heart failure had a P-R interval at the normal upper limit.

Thus, in pulmonary stenosis the electrocardiographic changes vary to some extent with the degree of severity of stenosis. The individual variations are, however, so large that it is not possible in a particular case to draw any definite conclusions regarding the degree of severity from the electrocardiogram (418). We have observed cases of pulmonary stenosis and intact ventricular septum in which the electrocardiogram was normal despite a right ventricular pressure of 88 mm Hg. In another case, in which there was a right ventricular pressure of 142 mm Hg, there were only inconspicuous electrocardiographic changes, with R in  $V_1$  equaling 1.6 millivolt, P in  $V_1$  equaling 1 millivolt, a normal T wave and S-T interval, and an R/S quotient in  $V_1$  equaling 1.3.



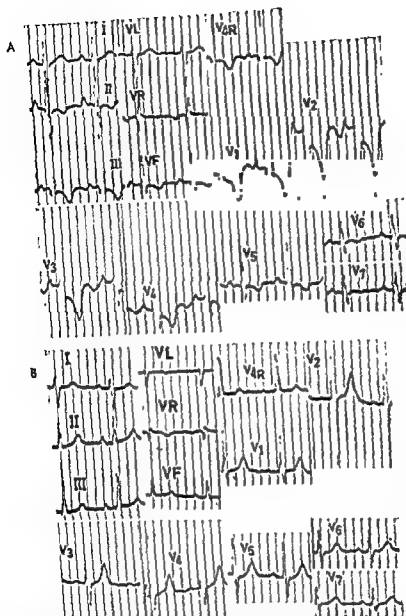

**Fig 136.**—Electrocardiogram in *A*, severe pulmonary stenosis with systolic pressure in right ventricle 270 mm Hg. *B*, moderate infundibular stenosis with systolic pressure in right ventricle 85 mm Hg

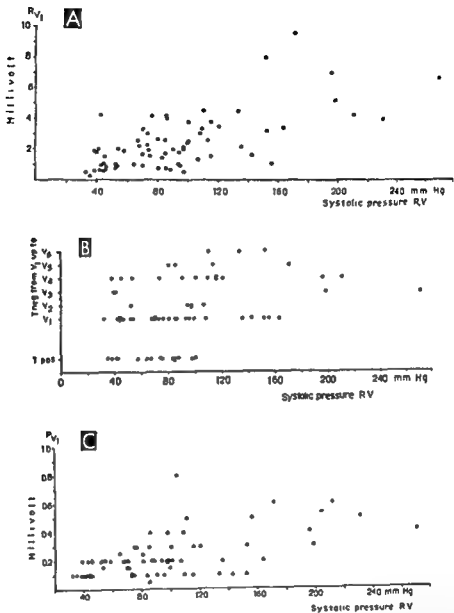

Fig. 137.—A, correlation of R wave in  $V_1$  with systolic pressure in right ventricle. B, T wave in  $V_1$  up to  $V_6$ . C, P wave in  $V_1$ . In all three plots, filled circles denote cases with associated ventricular septal defect, and open circles, cases with intact ventricular septum.

cases with intact ventricular septum, and open circles, cases with associated ventricular septal defect.

## ROENTGENOLOGIC EXAMINATION

## VALVULAR STENOSIS

Detailed knowledge of the roentgenologic findings in valvular pulmonary stenosis with intact ventricular septum is based on experience which dates from slightly less than 20 years ago. The roentgenologic appearance has been described by Loubry et al (411), Dow et al. (206), Greene et al. (299), Healey et al (321), Blount et al. (75), and Saltzman (575), among others.

The poststenotic dilatation of the main trunk of the pulmonary artery is a classic finding (Fig. 138); it was lacking in only two of our patients over 4 years of age (Fig. 140). In infants and small children, such dilatation is probably uncommon. Only two of our 10 patients in these categories had any marked dilatation of the main trunk. Deficient dilatation of this vessel occurred in various degrees of stenosis and could be confirmed by angiocardiography in six cases examined. Judging by the dilatation of the central vessels in the hilum or by



Fig. 138.—Valvular pulmonary stenosis. Boy, aged 6 (L. O. 481127); see Figure 197 (p. 203). Poststenotic dilatation of main trunk of pulmonary artery, enlargement of right ventricle, and lengthy contiguity of surface to anterior wall of thorax, but no bulge, slight reduction in peripheral vasculature.

Our findings, which are based on 62 cases, are in all essentials in agreement with these earlier observations. We found the following features to be characteristic, although none of them is present consistently.

The main trunk of the pulmonary artery is dilated.

The peripheral vessels of the lungs are narrow.

The shape of the right ventricle is hypertrophic and it may be enlarged.

In many cases, there are also enlargement of the right atrium and a prominent auricular appendage

the prominence of the left main branch against the lung parenchyma (Fig. 141), the main branches of the artery were also dilated in 13 cases. In one of them there was dilatation of the main branches, but not of the main trunk. Angiocardiography showed, in addition to valvular stenosis, a definite constriction at the origin of the branches (Fig. 139). In all the remaining cases, the central vessels were of normal width or narrow. In our opinion, the pulsations of the main trunk of the pulmonary artery are as a rule considerably larger than those seen in normal cases. This is most evident in the superior and anterior seg-



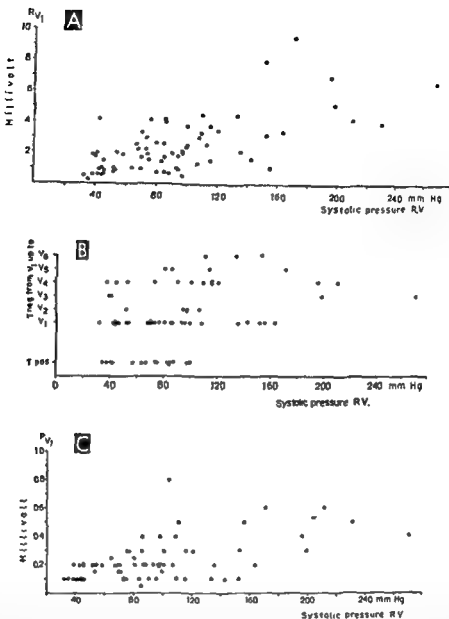

**Fig. 137.**—A, correlation of R wave in V<sub>1</sub> with systolic pressure in right ventricle B, T wave in precordial leads in varying degrees of pulmonary stenosis. Pathologic T wave is not invariably present in severe pulmonary stenosis. All patients were children, and none exhibited marked cyanosis C, height of the P wave in varying degrees of pulmonary stenosis. Filled circles denote cases with intact ventricular septum, and open circles, cases with associated ventricular septal defect.



Fig. 140.—Valvular pulmonary stenosis. Boy, aged 8 (L H 450919), see Figure 189 (p 197). No poststenotic dilatation of pulmonary artery, enlargement of right ventricle; right atrium normal, reduction in peripheral vascularity

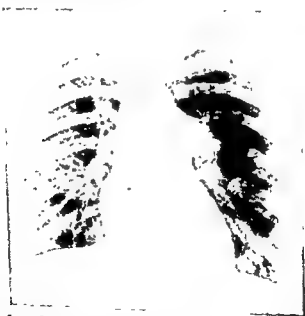

Fig. 141.—Valvular pulmonary stenosis. Woman, aged 43 (A F. 100112). Definite dilatation of main trunk and left main branch of pulmonary artery, reduction of vascularity in lungs, slight enlargement of right atrium





**Fig 139.**—Valvular pulmonary stenosis. Girl, aged 16 (M E. 380224). Fairly large orifice. The jet of contrast medium flows centrally, producing a recess-like bulge (R) in the main trunk, directly in front of the pericardial reflection (arrow in C). Also considerable stenosis at origin of both main branches (arrows in B), with poststenotic dilatation on either side. No increase in width of main trunk.

nary artery can be demonstrated only by angiocardiology.

Peripheral to the hilum, the vascular markings were as a rule less conspicuous than usual. In some cases the vessels were extremely narrow (Fig 142). In one case of severe valvular stenosis, the exceedingly narrow peripheral vessels had an almost reticular arrangement, reminiscent of that seen in collateral circulation (Fig 144). In others, there was only an indeterminate re-

wall of the thorax (Figs. 140, 148, 151). The increased curvature of the anterior border of the heart, which is often characteristic in other types of congenital defects with right ventricular hypertrophy, is seldom so distinct in valvular pulmonary stenosis. It may be lacking even in severe stenosis with extremely high ventricular pressure (Fig. 138). Identification of the anterior border of the ventricle may also be made more difficult by the fact that, in the

Fig 143.—Severe valvular pulmonary stenosis. Girl aged 1 year and 2 months. Enlargement of the right ventricle verified at operation.

sis verified at operation demonstration of t

duction in the caliber of the vessels, and, particularly in mild stenosis the vascular

malings and of their normally wide range of variation, a definite statement is not always permissible in such mild cases (e.g. Fig 145)

In our experience, the hypertrophy of the right ventricle is best judged in the true lateral projection, it can then be identified by an increased, sometimes bulging continuity of the heart surface to the anterior

superior part, the right auricular appendage occupies the space between the thoracic wall and the ventricle (Fig. 146).

A distinctly upturned apex is not common in this disease and was observed in only eight of our cases. In 10 other cases there was a suggested curvature of the apex (Fig 147). In the remainder (43 patients) the findings with respect to the shape of the apex were indecisive.

In mild cases of stenosis, the right atrium and its appendage were of ordinary shape and size (Figs 140 and 145). In many of the moderately severe stenoses, and par-

ments of the vessel. The degree of stenosis does not, however, have any marked effect on the size of the pulsations. In electrokymographic tracings, typical changes appear in the shape of the pulsations and are help-

branches in the hilum, the pulsations were increased.

The size of the main trunk of the pulmonary artery, judged by the fluoroscopic appearance and the roentgenograms taken in

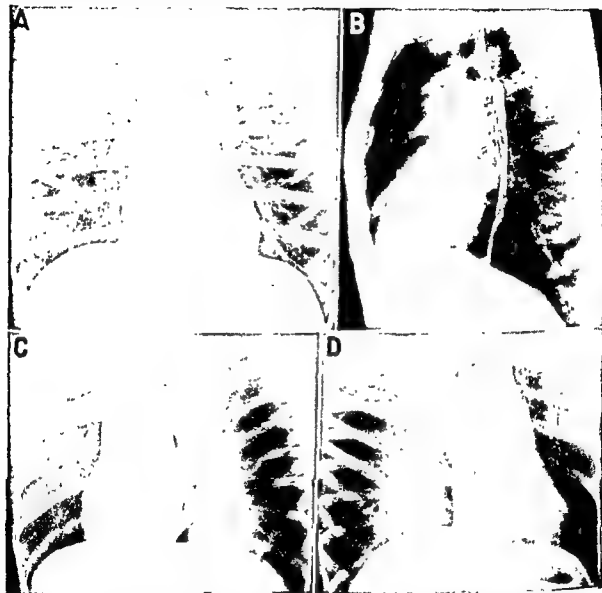

Fig. 142.—Valvular pulmonary stenosis. Girl, aged 10 (E.I. 440429). Marked poststenotic dilatation of main trunk of pulmonary artery, bulging right ventricle, but no increase in contiguity of surface to anterior thoracic wall, very slight dilatation of central vessels and marked decrease in peripheral vascularity, no enlargement of right atrium.

ful for the diagnosis (p. 168). The pulsations in the vessels at the hilum were small or could not be detected on fluoroscopy. Associated movements due to the influence of the main artery were, however, sometimes observed to be present in the left hilar region. In a few cases with dilatation of the

different planes, was in good correlation to the angiographic findings. Our series had only a few cases with such great dilatation of the right ventricle that the greater part of the pulmonary artery was overlapped in standard projections (Fig. 143). Under such conditions, dilatation of the pulmo-



Fig. 145 —Valvular pulmonary stenosis. Woman, aged 20 (T.Z. 340405). Shape of right ventricle hypertrophic, with curved anterior surface, considerable poststenotic dilatation of main trunk of pulmonary artery, no atrial enlargement, vascularity normal



Fig. 146 —Valvular pulmonary stenosis. Girl, aged 2 (M.S. 510493). Considerable poststenotic dilatation of main trunk of pulmonary artery, no atrial enlargement, vascularity normal



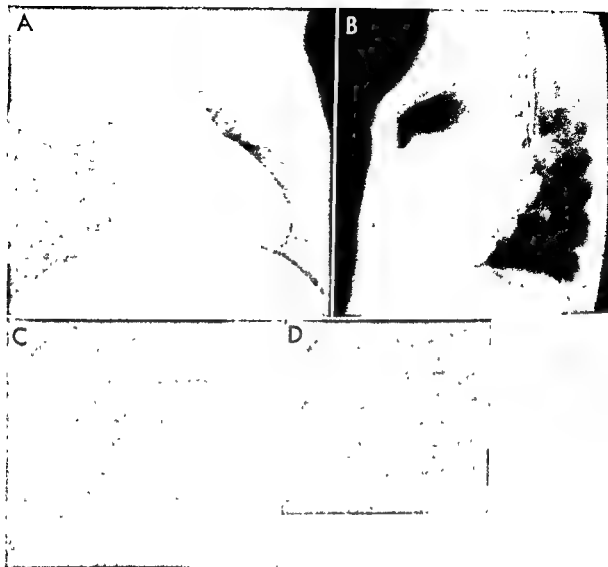

**Fig. 144.**—Severe valvular pulmonary stenosis and atrial septal defect with large right to left interatrial shunt. Girl, aged 10 (B II 470514), cf Figure 195. Considerable hypertrophy of right ventricle, marked dilatation of right atrium, and reduction in vascularity of lungs. Owing to extreme stenosis and the reduced flow, poststenotic dilatation of the pulmonary artery is too slight to be apparent. The vascular picture partly resembles that in tetralogy of Fallot. Deformity of sternum, due to premature synostosis.

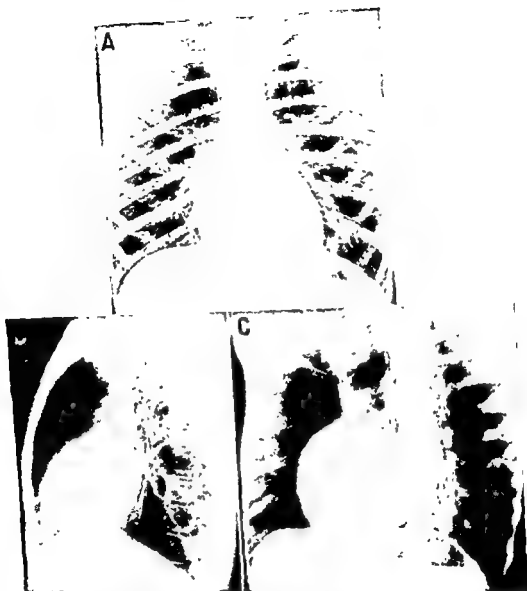

Fig. 148 —Valvular pulmonary stenosis. Girl, aged 9 (B.L. 440127). Moderate poststenotic dilatation of main trunk of pulmonary artery, enlargement of right ventricle and increased contour of surface in anterior thoracic wall, enlargement of right atrium, reduction in peripheral vascularity

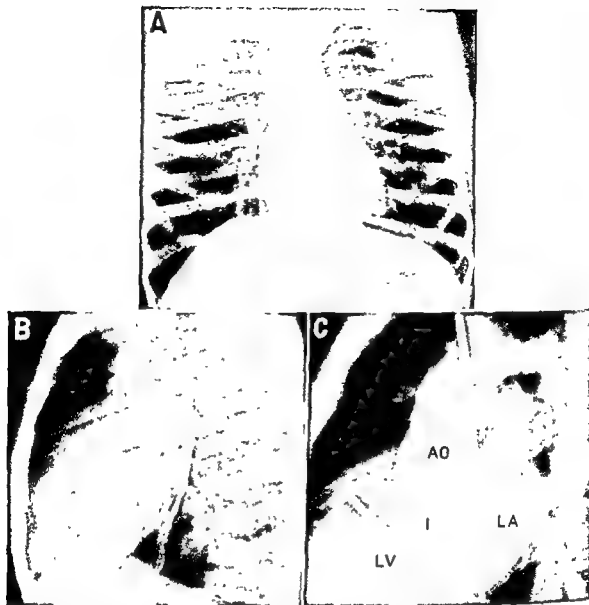

Fig. 147.—Valvular pulmonary stenosis. Boy, aged 9 (JK 441005). A and B, slight poststenotic dilatation of main trunk of pulmonary artery, enlargement of right ventricle with large part of surface contiguous to anterior wall of thorax, considerable reduction in peripheral vascularity, slight backward bulging of left atrium, probably caused by displacement from enlarged right ventricle. C, contrast-filled left atrium is of normal size and displaced dorsally. Picture taken in late systole at end of the T wave. Normal residual blood volume in left ventricle, aorta and infundibulum of normal width. AO, aorta, I, infundibulum, LA, left atrium, LV, left ventricle.



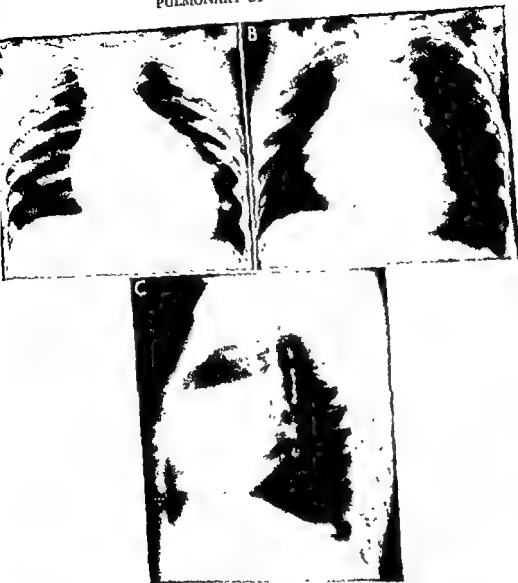

Fig 150.—Valvular pulmonary stenosis. Girl, aged 11 (S 531225), cf Figure 211. Gross hypertrophy and dilatation of right ventricle and considerable enlargement of right atrium. Vascularity of lungs so greatly reduced that the vessel branches are barely identifiable. No demonstrable poststenotic dilatation of pulmonary artery.

ventricular septal defect. From the anatomic point of view, this combination of anomalies includes a number of conditions in which all degrees of stenosis and sizes of septal defect are represented, so that the transition between them is indefinite. Hemodynamically, there is the same wide range. This matter has been discussed in detail on page 138 and is also dealt with in

the section on angiocardiology later in this chapter. Infundibular stenosis without ventricular septal defect has been regarded as rare, but its incidence is presumably higher than was believed earlier.

Infundibular stenosis with or without a ventricular septal defect, and with no left to right shunt, was demonstrated in 17 cases, in five of them there was coincident



ticularly in the severe cases, the atrium was definitely enlarged; the appendage appeared prominent in relation to the adjacent parts, indicating hypertrophy (Fig. 146). In the left oblique projection, marked curvature of the anterior surface of the atrium was visible in several of the severe stenoses (Fig. 148). In severe or moderately severe stenosis, increased activity of the atrium, with deep contractions in presystole, was observed as an expression of increased filling pressure. Although these

nomenon is presumably to be ascribed to displacement of the atrium or backward tilting of the heart, caused by the right ventricular hypertrophy.

A pathologic increase in heart volume was found in about half of the cases. With few exceptions, the increase was moderate and was due to enlargement of the right atrium and ventricle. Gross cardiac enlargement as a sign of heart failure was present in two children, aged 18 months and 3 years, respectively, both with severe ste-

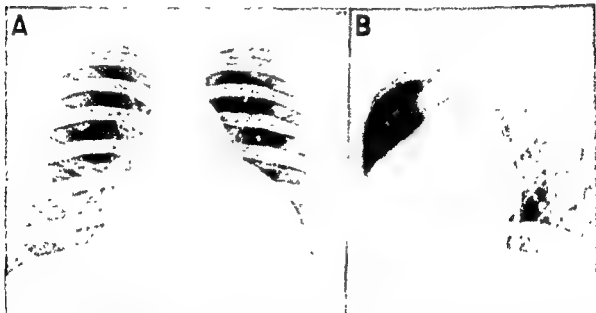

Fig. 149.—Valvular pulmonary stenosis. Man, aged 20 (G # 230924). Great enlargement of right ventricle and atrium, very slight poststenotic dilatation of main trunk of pulmonary artery, considerably reduced vascularity in lungs

findings are distinctly visible on fluoroscopy, they are easiest to analyze on the electrokymogram (pp. 175-176)

As stated earlier, a right to left interatrial shunt was present in 12 cases. This produced no essential differences in the roentgenogram. Neither the left atrium nor the left ventricle was enlarged, nor did the width of the aorta differ from the average.

Inappreciable backward protrusion of the left atrium was observed in several cases, it caused a shallow bulge in the esophagus, simulating slight atrial enlargement (Fig. 147). The angiocardigram in the cases in which this feature was present showed the atrium to be of normal size. The phe-

nomenon (Figs 143 and 150). In one of these cases the vascularity of the lungs was maximally reduced.

#### SUPRAVALVULAR STENOSIS

Our series included one case of supra valvular stenosis (Fig. 151). The roentgenologic findings were identical to those in valvular pulmonary stenosis

#### INFUNDIBULAR STENOSIS

As already pointed out, infundibular stenosis may be present with intact ventricular septum but is usually accompanied by

Fig. 152.—Infundibular stenosis. Girl, aged 12 (G.C. 410529). As shown in the angiocardiogram (Fig. 221, p. 231), third ventricle overlaps inferior part of main trunk of the pulmonary artery in frontal projection. This was not seen clearly on roentgenologic examination. Angulation at level of the pulmonary artery (arrow) is presumably caused by this anomaly.



Fig. 153 (left) —Infundibular stenosis. Man, aged 30 (K.O. 240620). Arrow points to dilated third ventricle, its lower border corresponds to the stenosis, as seen in Figure 220 (p. 230), enlargement of right atrium and ventricle, reduction of vascularity in lungs.

Fig. 154 (right) —Infundibular stenosis. Boy, aged 14 (L.B. 280207).



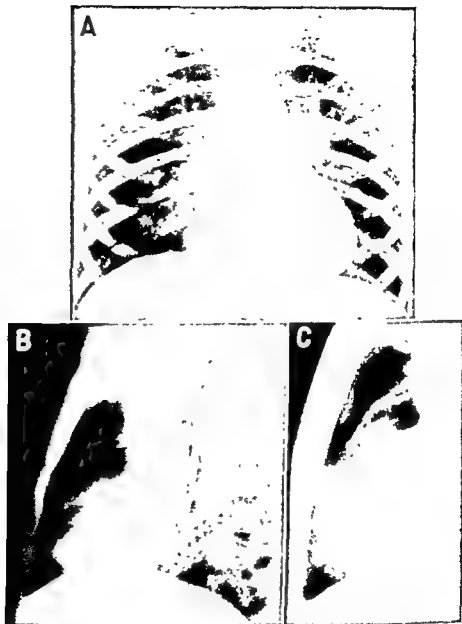

**Fig. 151.**—Supravulvar pulmonary stenosis. Boy, aged 11 (L W 440827), see Figure 213 (p 221). Right ventricle enlarged, with marked curvature of anterior surface (C), very slight poststenotic dilatation of main trunk of pulmonary artery, reduction in peripheral vascularity.

valvular stenosis. Our observations showed that the roentgenologic appearance is seldom characteristic and that the findings are remarkably variable.

Poststenotic dilatation and conspicuous pulsations in the pulmonary artery combined with decreased vascularity of the lungs—which is often found in valvular stenosis—occurred in two cases only. In the others, the pulmonary artery exhibited a normal appearance or was less prominent

than usual. In addition to the aforementioned, reduced vascularity was observed in four cases, all associated with valvular stenosis. Thus, neither poststenotic dilatation of the pulmonary artery nor changes in the peripheral vessels were nearly as common as in valvular stenosis alone.

Evaluation of the main trunk of the pulmonary artery is sometimes difficult because of the partially overlapping third ventricle. A comparison between the roent-



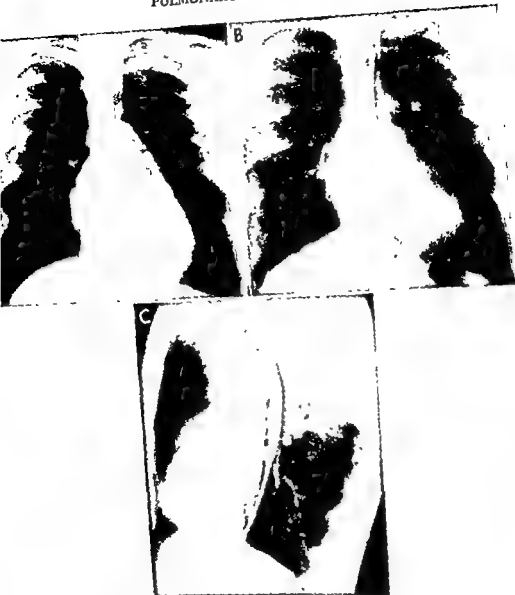

Fig. 156.—Infundibular stenosis. Boy, aged 17 (B H 390705). Slight poststenotic dilatation (arrow in B) of main trunk of pulmonary artery. Vascularity of lungs greatly reduced. Right-sided aortic arch. Moderate dilatation of right atrium.

third ventricle was visible as a moderate local dilatation of the infundibulum. In a third case the infundibular stenosis was seen as a small indentation in the border at the lower part of the infundibulum (Fig. 156).

As in valvular stenosis, there is usually slight enlargement of the right ventricle, with an increase in contiguity to the anterior wall of the thorax. In one case, evaluation of the size of the ventricle was prevented by marked rotation of the heart.

Enlargement of the right atrium and its appendage was visible in six cases. In one of them, the right atrium was divided by a

ulm and the pulmonary artery (p. 176).



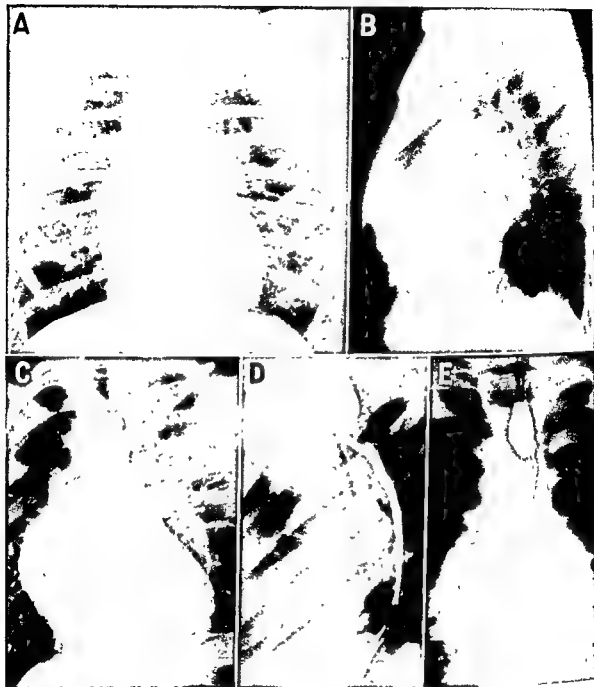

Fig. 155.—Inf right atrium and dilatation clearly esophagus.

genogram (Fig. 152) and the angiocardio-gram (Fig. 221, p 231) shows that, in the case illustrated, the basal part of the "pulmonary arc" was formed by the superior part of the third ventricle. This fact was not clearly evident on the roentgenographic examination. Similar observations were

made in several other cases. In only one of them was the third ventricle so large that it was distinctly visualized against both the pulmonary artery and the sinus region of the ventricle (Fig 153). This feature is specific and indicates the presence of infundibular stenosis. In one additional case, a



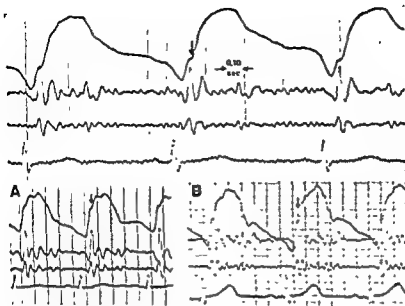

**Figs 158-159 —Pulmonary artery electrokymograms in valvular pulmonary stenosis.**

otic wave incre  
essentially same  
multiple vit  
5-20/10

partition into two partly separate chambers, the cor triatriatum (Fig. 27). There was co-incident right aortic arch, and the left subclavian artery caused an indentation in the esophagus (Fig. 155). In this group, as in infundibular stenosis and ventricular septal defect with right to left shunt, a right-sided aortic arch was not uncommon and was found in four additional cases (Fig. 156). Cardiac catheterization gave no grounds for the presence of an intracardiac right to left shunt.

A pathologic increase in heart volume was present in six cases.

In two patients with extremely mild and moderate infundibular stenosis, respectively, the roentgenologic appearance was normal in every respect.

## ELECTROKYMOGRAPHY

### VALVULAR STENOSIS

On fluoroscopy, large pulsations in the main trunk of the pulmonary artery are a typical although not consistent feature of valvular pulmonary stenosis. An analysis of the pattern of the pulsations by electrokymography has shown that characteristic changes in it can be recorded in many cases (15, 397). One of us (571) analyzed these conditions in 53 cases of valvular stenosis with a systolic pressure gradient across the valve ranging from 10 to 260 mm Hg. In the series in question, no associated malformation of the heart was present except in five cases, in which there was an atrial septal defect through which a left to right shunt took place. Of the 53 patients, 21 had mild stenosis (pressure gradient across the pulmonary valve less than 50 mm Hg), 18 moderate stenosis (gradient less than 100 mm Hg), and 14 severe stenosis (gradient 100 mm Hg or above). The pulmonary artery electrokymograms were more or less abnormal in all the cases of severe stenosis, in most of those of moderate stenosis, and in one-third of the cases of mild stenosis. Tracings were recorded routinely over the proximal, intermediate, and distal segments of the pulmonary artery

In evaluating the tracings, particular importance was ascribed to the following:

1. Time of onset of upstroke and its relation to the first sound.
2. Occurrence and position of an anacrotic notch and the duration of that part of upstroke preceding the notch, i.e., the initial segment or primary upstroke.
3. Course of upstroke above the notch, i.e., secondary upstroke, and the occurrence of superimposed vibrations.
4. Position of the incisura and shape of the dicrotic wave.

In mild stenosis, reduction of the incisura and the dicrotic wave was the only deviation in the shape of the curve (Fig.

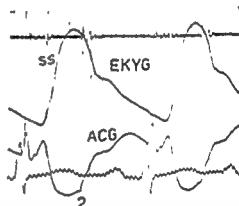

Fig. 157.—Pulmonary artery electrokymogram (EKYG) in mild valvular pulmonary stenosis. Woman, aged 20 (T Z 340405). RV pressure 24/1 mm Hg, PA 15/8. Intermediate segment of pulmonary artery PCG over 2nd R I S. Curve has normal appearance. Low dicrotic wave. Systolic click (ss) recorded 0.01 sec after start of upstroke. ACG, apex cardiogram.

157) when the systolic pressure gradient between the right ventricle and the pulmonary artery was less than 30 mm Hg (calculated as the resting value).

When the pressure gradient exceeded this figure, a break consistently appeared in systolic upstroke in the form of a halt or notch (Figs. 158 and 159). Its position on the ascending limb of the curve was dependent partly on the grade of stenosis and partly on over which segment of the pulmonary artery the recording was made (Fig. 160). Recorded over the middle seg-

ment, II was generally found at about the middle of the limb, except in the cases in this group with the highest pressure gradient, in which it was found at the base of the limb.

notch was invariably present on the curves recorded over the proximal and intermediate levels of the pulmonary artery and at a lower level on the ascending limb than on the curves in the preceding group. In the most severe cases, the following stroke showed a distinct concavity, incisura and dicrotic wave were absent or only inappreciable, and then lay far back on the descending limb.

The hemodynamic basis of the alterations in the shape of the pulmonary artery pulse seems to be the following.

The stenosed valvular membrane acts,

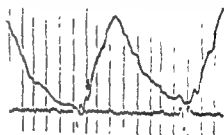

Fig. 16. Pulmonary pressure in valvular pulmonary stenosis and patent ductus arteriosus.

the later part of the isometric phase

is impelled

very (513)

before the

ends on

part of

nted

nsent

of

ry

c

i

and pulmonary at the uprise above the more continuous was peaked (Fig. 16) comparison between the two studies, the amplitude was approximately the same. In the study of the ascending limb, there was a tendency to be situated at the base of the ascending limb.

In severe stenosis, the pressure gradient amounted to 1 mm. Hg. In these features were present in the pressure curves (Figs 161, B and 162).



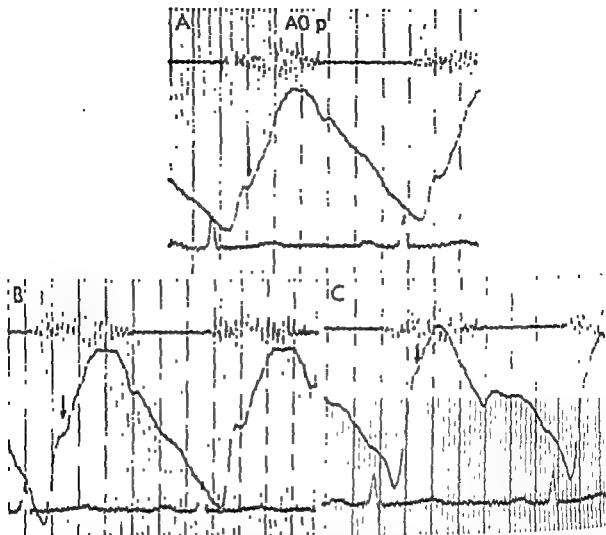

Fig. 160.—Pulmonary artery electrokymograms in mild valvular pulmonary stenosis and atrial septal defect with left to right shunt. Woman, aged 19 (G.S. 360507). RV pressure 50/0 mm Hg. PA 10/3. PCG over 2nd L.I.S. Border tracings. A, proximal part of pulmonary artery. Initial segment starts synchronously with 1st sound and lasts for 0.04 sec, anacrotic notch (arrow) 0.02 sec after beginning of murmur. Secondary upstroke has low gradient, summit at level of aortic component of 2nd sound (AO); incisura and dicrotic wave high up, 0.02 sec after pulmonary component of 2nd sound (p). Relatively low dicrotic wave B, intermediate segment of PA. Initial segment has a duration of 0.08 sec, the anacrotic notch (arrow) is high up on systolic limb, 0.06 sec after beginning of murmur. Secondary upstroke slightly undulating lower down than in nature of rapid systole and dicrotic wave distinct.

ment, it was generally found at about the middle of the limb, except in the cases in this group with the highest pressure gradient, in which it was farther down. On the distal tracings, the notch was delayed and appeared higher up on the ascending limb. Multiple small vibrations were often superimposed on the subsequent upstroke, the gradient of which decreased with the increase in degree of stenosis. The summit of the curve was round. The incisura and dicrotic wave recorded simultaneously with the pulmonary component of the pulmonary second sound were usually di-

notch was invariably present on the curves recorded over the proximal and intermediate levels of the pulmonary artery and occurred at a lower level on the ascending limb than on the curves in the preceding group. In the most severe cases, the following upstroke showed a distinct concavity. The incisura and dicrotic wave were absent or were only inappreciable, and then lay far down on the descending limb.

The hemodynamic basis of the alterations in the shape of the pulmonary artery pulsations seems to be the following

The stenosed valvular membrane acts,

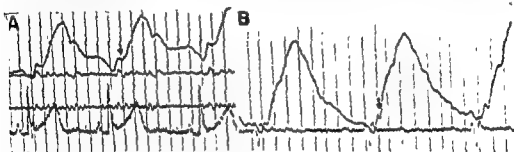

FIG. 161.—A, pulmonary artery electrokymograms in valvular pulmonary stenosis and patent

155/0 mm Hg, PA 20/4

minished. Small postdicrotic waves were sometimes present.

In moderate stenosis—a systolic pressure gradient between the right ventricle and pulmonary artery of 50–100 mm Hg—the uprise above the anacrotic notch was more continuous and the crest of the curve was peaked (Fig. 161, A) (This implies a comparison between curves with approximately the same amplitude.) In a majority of the studies, the anacrotic notch showed a tendency to be situated in the basal segment of the ascending limb.

In severe stenosis, in which the pressure gradient amounted to 100 mm Hg or above, these features were particularly conspicuous (Figs. 161, B and 162.) The anacrotic

during the later part of the isometric phase of contraction, as a piston which is impelled rapidly toward the pulmonary artery (513; see p. 220) and initially dilates it before the ejection phase starts. This corresponds on the electrokymogram to the basal part of systolic upstroke (513) and is represented by the initial segment of the curve. Its onset occurs, on an average, a few hundredths of a second earlier than in normal pulmonary artery curves, starting immediately before the first heart sound or synchronously with it.

On the electrokymogram, this first phase of dilatation, which usually lasts for 0.05 to 0.06 sec, is ended by a notch (15). This notch generally appears with a systolic

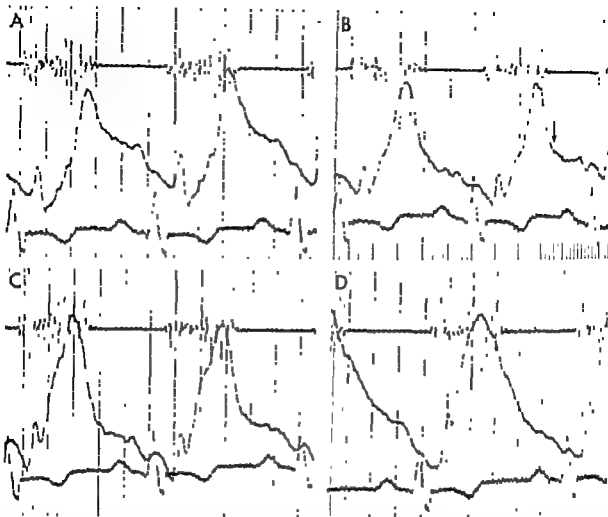

Fig. 162.—Pulmonary artery electrokymograms in severe valvular pulmonary stenosis. Man, aged 20 (M.S. 350519). RV pressure 170/6 mm Hg, PA 8/4 PCG over 2nd L I.S. A, presumably very close to pulmonary orifice. Start of initial segment synchronous with second major component of 1st sound. Broad "notch," concave ascent of secondary upstroke with superimposed small vibrations, peaked summit late in systole, at end of murmur, and indistinct incisura B, distal to A. Anacrotic notch is less deep and broad, synchronous with beginning of murmur, summit a few hundredths of second earlier than in A. Incisura (arrow) relatively far down C, intermediate segment of PA. Only upper part of secondary upstroke shows suggested concave course, corresponding to maximum of murmur. D, distal part of PA. Secondary upstroke has a convex course. Summit appears earlier in systole. Incisura scarcely demonstrable. On all tracings, anacrotic notch lies on lower part of upstroke.

pressure gradient across the valve exceeding 30 mm Hg and is presumably a rebound phenomenon, enhanced by the traction effect on the pulmonary artery caused by the downward pull of the pulmonary annulus in ventricular systole (571).

The ascending limb above the anacrotic notch represents the first part of the true ejection phase. The limb starts synchronously with the first vibrations of the systolic murmur (Figs. 160, 162, and 163).

During the subsequent rise, the murmur increases in amplitude, and small superimposed waves are often seen on the upstroke. They correspond to low-frequency vibrations in the wall of the pulmonary artery, which are plausibly explained as due to turbulence. In severe stenosis, the electrokymogram has a tendency to be sinus-shaped (397), which would appear to be an adjustment to the modified type of ventricular contraction (p. 185). The concave



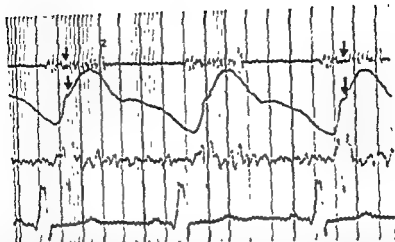

Fig. 163.—Postoperative pulmonary artery electrokymogram in valvular pulmonary stenosis. Boy, aged 10 (C.L. 440519). PCG over pulmonary area; 2, aortic component of pulmonary 2nd sound, pulmonary component was not recorded. Frequency channel, 10 cps. Anacrotic notch (lower arrows) synchronous with the beginning of the systolic murmur (upper arrows). In view of the position of the incisura, closure of the valve should occur 0.08 sec after the aortic component. RV pressure 110/7 mm Hg. PA 18/5.

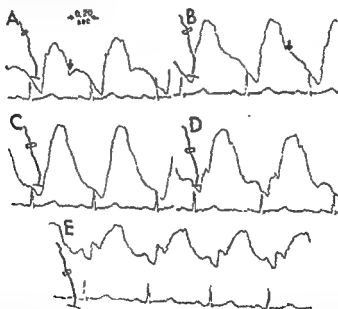

Fig. 164 —Pulmonary artery electrokymogram in valvular pulmonary stenosis, showing variations in appearance of the electrokymogram on recording over different segments of the pulmonary artery.

ity in the systolic rise observed in very severe stenosis has been interpreted as an expression of retarded expansion of the pulmonary artery due to the low pressure.

Reduction of the incisura and dicrotic

electrokymograms in the present series was the variation in shape of the tracings when they were recorded over different levels of the pulmonary artery. As a rule, the greatest pathologic deviations appeared in re-

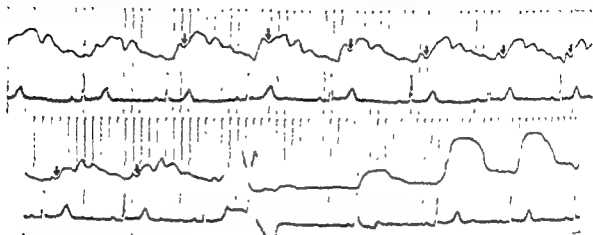

Fig. 165.—Withdrawal curve from the pulmonary artery to right ventricle. Same case as in Figure 160. The anacrotic notch (arrows) is recorded increasingly far down on the ascending limb, the closer the catheter tip approaches the valvular plane.

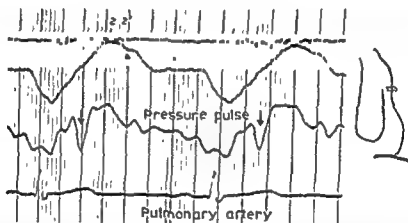

Fig. 166.—Simultaneous recording of electrokymogram and pressure pulse of the pulmonary artery in valvular pulmonary stenosis. Girl, aged 10 (E 1 440429). Schematic drawing shows position of the catheter tip and photocell PCG over pulmonary area 2 and 2'. aortic and pulmonary components of pulmonary 2nd sound. Suction effect during maximum ejection (lower arrow), recorded synchronously with the greatest amplitude of the murmur, is not reflected on the electrokymogram, consequently, inverse pulsations in the pulmonary artery cannot be demonstrated. The incisura on the electrokymogram (upper arrow) and pressure curve are recorded simultaneously with the pulmonary component of the pulmonary 2nd sound. RV pressure 45/5 mm Hg. PA 8/2.

wave is a constant feature of the tracings in all degrees of stenosis. It presumably represents a decreased rebound resulting from impaired mobility and flexibility of the valve.

One of the most salient features of the

cordings close to the orifice (Figs 160, 162, and 164). Thus, in tracings recorded basally, the anacrotic notch was broad and deep and situated in the lower part of the ascending limb. On recording over the superior part of the pulmonary artery, it ap-

peared higher up on the curve and was less prominent. It is interesting that this variation in position of the anacrotic notch had, in some cases, its equivalent in appearance of the pressure pulse curve at varying distances from the pulmonary valve (Fig. 165). As far as the incisura and dicrotic wave are concerned, the reverse applied; they were most distinct in tracings from the superior segment of the artery. As under normal conditions (p. 111), they were inconspicuous on the tracings from the basal part of the artery. On the other hand, an exact correspondence to the pulmonary component of the pulmonary second sound was found in these curves. The gradient of the secondary part of the systolic upstroke, above the notch, was low in the tracings made basally, whereas it increased in those recorded more superiorly.

Exaggeration of the abnormal features on the tracings recorded close to the valve was ascribed to the fact that the hemodynamic changes are most marked in this part of the artery and are reflected distinctly on the electrokymograms.

Density electrokymograms were essentially in agreement with the curves recorded over the border of the pulmonary artery. Similar tracings could be recorded over the vessels of the hilum.

Attempts were also made to record electrokymograms

artery is not as typical. There are also other differences, which are dependent on the time of onset of the systolic upstroke and on the size of the incisura and dicrotic wave. In both pulmonary hypertension and severe pulmonary stenosis, the electrokymogram is characterized by a tendency to a sinus shape. In the former, the incisura and dicrotic wave are situated high up on the descending limb (see p. 365), but in severe pulmonary stenosis are lower down.

An important source of error arises when the recording is made too far down, with



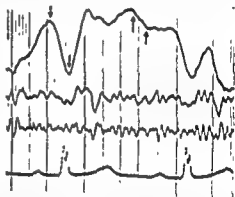

Fig. 167.—Right atrial electrokymogram in moderately severe valvular pulmonary stenosis. Boy, aged 11 (L.W. 421111). Atrial contraction (between left hand arrows) lasts 0.10 sec and is deep in relation to the emptying phase during early diastole (between right-hand arrows), indicating impediment to emptying of atrium. RA pressure, a wave 10 mm Hg, mean pressure, 4 mm.

or the jet of blood from the orifice. No special change in the shape of the electrokymogram produced by the jet could be demonstrated. Superimposition of the aorta hampered the investigation.

An anacrotic notch—which is unquestionably the most characteristic feature of the pulmonary artery electrokymogram in pulmonary stenosis—can, however, be observed in other conditions, e.g. mitral stenosis and sometimes pulmonary hypertension. But in these conditions, the incisura and dicrotic notch are not usually delayed, and the consistent variation

the slit placed partly over the auricular appendage. A superimposed wave from the left atrium then appears in the upstroke of the pulmonary artery curve, simulating the presence of an anacrotic wave. It may also be recalled that an anacrotic notch, which marks the end of the isometric phase of contraction in the right ventricle, can normally be recorded over the most basal segment of the pulmonary artery.

The impediment to emptying of the right atrium in moderately severe and severe pulmonary stenosis is seen on fluoroscopic

enlarged. On the electrokymogram (Figs. 167 and 168) it is recorded as a prolonged and deepened presystolic deflection (16). In our cases, the abnormal atrial contraction generally lasted for 0.10 sec or more. In a few cases with unquestionably impeded emptying, it was shorter, but it was invariably deep in relation to the emptying phase in early diastole. When the pulsations were recorded with the patient in the recumbent position, the duration of contraction increased (see Fig. 169), as is almost invariably the case under normal conditions.

### SUPRAVALVULAR STENOSIS

In this case as well, alterations were present in the electrokymograms from the pulmonary artery and resembled those in valvular stenosis. A notch occurred in the systolic uprise, and the incisura and di-crotic wave were reduced.

### INFUNDIBULAR STENOSIS

Alterations were present in the electrokymograms of the pulmonary artery in 15 cases of infundibular stenosis, including

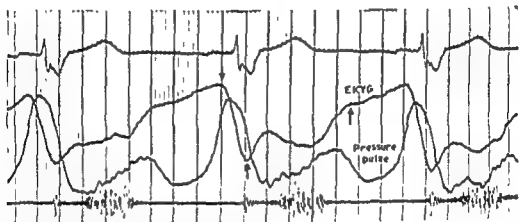

Fig. 168.—Right atrial electrokymogram and pressure pulse in severe valvular pulmonary stenosis. Girl, aged 10 (B.L. 440127). PCG over (between left-hand arrows) 0.11 sec, it is deep, recorded only as an inflection (right-hand arrow of an impediment to atrial emptying. Atrial contraction occurs simultaneously with peak of the wave, which measures 10 mm Hg.

Curves of the same type as in the form of impaired emptying of the atrium just described can be recorded in other conditions, e.g., primary pulmonary hypertension, constrictive pericarditis, and heart failure (475, 571). Consequently, the electrokymogram gives no information regarding the nature of the impediment.

A few cases with an associated right to left interatrial shunt were also studied. The electrokymographic records of both the right and the left atrium had a normal appearance.

In tracings made over the infundibulum of the right ventricle, the onset of the ejection phase was sometimes well defined (Fig. 170).

the simple type and that with coincident ventricular septal defect with or without a shunt. The appearance of the tracings differed from that typical of valvular stenosis. Normal curves were recorded in five cases of mild infundibular stenosis with a pressure gradient across the pulmonary valve not exceeding 30 mm Hg.

Characteristic features of the pulmonary artery curves were a late incisura and di-crotic wave and a more or less horizontal course in systole. The curves thus lacked any real summit and no sinus shape was present (Figs. 171-173). The incisura coincided with the pulmonary component of the second sound on the phonocardiogram. The upstroke was sometimes early and had

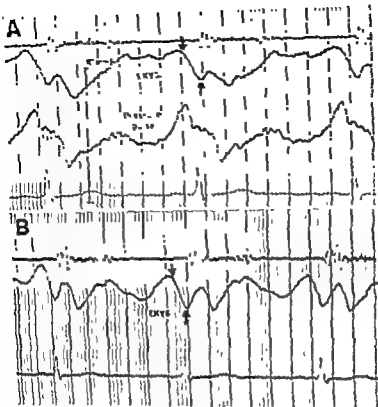

Fig 169 —Right atrial electrolymograms and pressure pulse in mild to moderate mitral regurgitation.





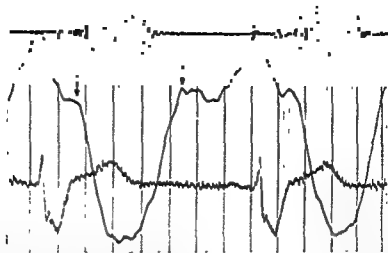

**Fig. 170.**—Electrocardiogram of infundibulum in severe valvular pulmonary stenosis. Girl, aged 10 (B L. 440127). PEG over pulmonary area. Recording made in true lateral projection. At the start of the emptying phase, synchronously with the first vibrations of the murmur, a halt (left-hand arrow) occurs in the systolic deflection. The peak (right-hand arrow) in the ascending limb coincides approximately with closure of the valve.



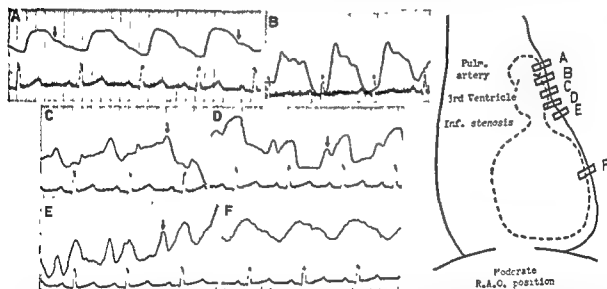

**Fig. 171 (left)**—Pulmonary artery and right ventricular electrocardiograms in infundibular stenosis and associated ventricular septal defect, recorded over segments shown in schematic drawing (Fig. 172). Girl, aged 6 (M H. 470717) A, pulmonary artery, plateau shape during systole, late incisura (arrow) and reduced dicrotic wave B, superior part of infundibulum: the tracing shows the expansion during systole C-E, farther down over the third ventricle: an inward movement of the wall is recorded during systole, a peak (arrows) marks transit into the relaxation phase F, right ventricle below the stenosis ordinary tracing RV pressure 115/9 mm Hg, third ventricle 12/7, PA 12/2

**Fig. 172 (right)**—Schematic representation of position of the photocell in case illustrated in Figure 171.

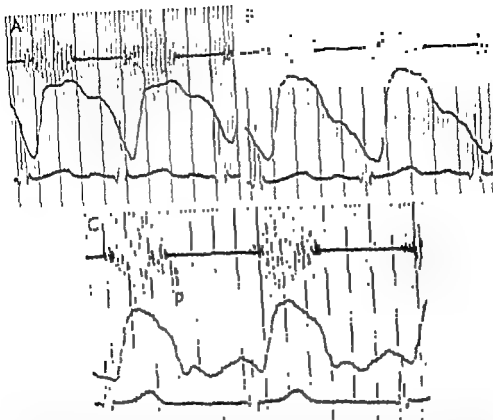

Fig 173.—Pulmonary artery electrokymograms in infundibular stenosis with intact ventricular septum. Girl, aged 8 (M.H. 470414). PCG over 2nd L1S: p, pulmonary component of 2nd sound A, proximal segment Plateau-shaped course, small superimposed vibrations in systole, and suggested concavity at maximum of murmur. B, distal segment of PA. Distinct summit in systole. Onset of descending limb at end of T wave, reduced diastolic wave. Upstroke of first major component of 1st sound. C, presumably at border of infundibulum Upstroke before 1st heart sound Fall in later part of systole

a high gradient. The abnormalities in the curves appeared chiefly on tracings recorded over the proximal segment of the artery, whereas those recorded distally sometimes had a normal configuration.

An anacrotic notch was present in several cases with associated valvular stenosis (Fig. 174). Contrary to the conditions in valvular stenosis alone, the rise above the notch was steepest in the electrokymograms recorded over the basal segment of the artery.

An anacrotic notch was also observed in one case of purely infundibular stenosis.

tery; elsewhere—including the stenosed area—the contraction appeared on the record (Figs. 171 and 172). Below the stenosis, the tracings had a normal appearance.

The electrokymogram of the right atrium was characterized in two cases of severe stenosis by increased presystolic activity as a manifestation of an impediment to emptying (Fig. 175).

### CARDIAC CATHETERIZATION

As we have already mentioned, it is only since cardiac catheterization was intro-

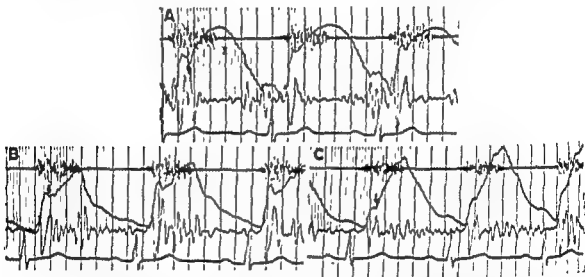

Fig. 174.—Pulmonary artery electrokymograms in combined valvular and infundibular stenosis and ventricular septal defect. Boy, aged 10 (CF 440603) PCG over pulmonary area. Frequency channel, 15 cps. A, superior, B, middle, and C, inferior segment of pulmonary artery. Arrows point to anacrotic notch, steepest gradient of the upstroke above the notch is recorded in the tracings made over the inferior segment. Incisura and dicrotic wave are reduced.

The stenosis was severe. The notch appeared on the tracings from both the pulmonary artery and the infundibulum. The lower part of the rise in these curves may be due to an impact from the infundibular stenosis, which would explain the presence of the notch in this case.

In several cases, the findings at angiocardiology were utilized to facilitate the placing of the photocell for a study of the pulsations of the third ventricle. The tracings from the superior part of the infundibulum showed systolic expansion due to influence of the overlapping pulmonary ar-

teries as a clinical method that pulmonary stenosis with normal aortic root has become a generally recognized clinical entity. Our knowledge of the characteristic clinical picture has been enhanced by this means, so that it is now usually possible to diagnose the condition even without catheterization. It is, however, necessary to resort to cardiac catheterization for an exact determination of the degree of stenosis. This examination was performed in all patients of our series.

The width of the orifice can be calculated if the pressure gradient between the right ventricle and the pulmonary artery, the

stroke volume, the ejection time, and the viscosity of the blood are known. If the patient is in a relatively basal condition at examination, the systolic pressure in the right ventricle can be used as a gauge of the degree of stenosis. In the severest stenoses, the pulmonary flow may be diminished (high arteriovenous oxygen difference), and the stenosis is therefore more

these cases to enter the pulmonary vein and to measure the pulmonary venous wedge (PCA) pressure. In some of the severest cases of stenosis, we made no attempt to pass the catheter through the pulmonary orifice, in view of the risk of arresting the flow completely.

When the pressure in the main trunk of the pulmonary artery is recorded in a pa-

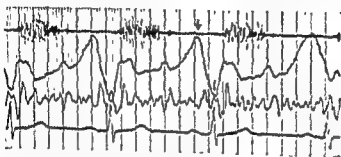

Fig. 175.—Right atrial electrokymogram. Same case as in Figure 174. PCG over pulmonary area. Frequency channel, 15 cps. Atrial contraction (between arrows) prolonged (duration 0.10 sec); it is deep in relation to emptying phase in early diastole.

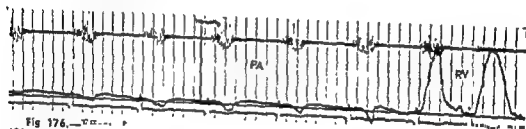

Fig. 176.—On position of flow, a catheter tip in pressure in the pulmonary artery shows that the

severe than is indicated by the pressure in the right ventricle.

The systolic pressure in the right ventricle in our series can be inferred from Figure 129 (p. 143). The lowest pressure recorded was 31 mm Hg and the highest 270 mm Hg. The smallest pressure gradient across the pulmonary valve was 14 mm Hg. The pressure in the pulmonary artery was

patient with severe pulmonary stenosis, the value obtained is lower than the actual value. This is dependent on the following two factors

1. The catheter causes additional narrowing of the orifice. Consequently, in all such cases the patient must be observed closely when the catheter passes the orifice. In one of our cases, the orifice became completely occluded and no pulsations from the pulmonary artery could be recorded. No peripheral pulse could be palpated. The catheter was immediately withdrawn into

the ventricle before the patient had suffered any untoward effect.

2. The pressure recorded in the pulmonary artery is influenced by the high velocity of flow and will therefore be too low when the opening of the catheter lies in the direction of the flow. The rate of flow is greatest at the site of the stenosis and immediately distal to it. This can be observed on recording of the pressure when the catheter is withdrawn from the pulmonary artery into the ventricle. Figure 176 shows a



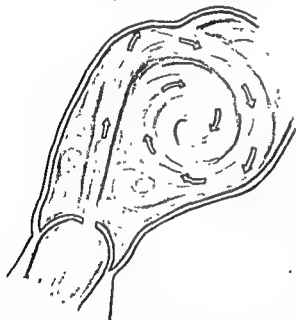

Fig. 177.—Schematic drawing of valvular stenosis with poststenotic dilatation. Eddies arise in the main trunk of the pulmonary artery, pressure therefore varies in the different parts of the vessel

withdrawal curve of this nature in a patient with severe valvular pulmonary stenosis without ventricular septal defect. No effect of the pressure of velocity can be noted in the peripheral part of the pulmonary artery, but the nearer the catheter tip approaches the pulmonary orifice, the greater the fall in pressure during maximum ejection.

The phonocardiogram showed that this fall in pressure occurred when the systolic murmur was maximal. The area of the orifice was determined approximately on the basis of the angiocardiogram. The pressure of velocity was calculated to be about 40

mm Hg. Bayer *et al.* (45) published a curve with a similar appearance, and they also stressed the importance of the pressure of velocity. They stated that this type of curve is characteristic of severe infundibular stenosis. They did not mention how the anatomic diagnosis of the stenosis was confirmed. In our opinion, this pressure tracing is more characteristic of pure valvular stenosis. Obviously, the pressure of velocity affects the pressure curve in infundibular stenosis as well, but not to as great an extent, since severe infundibular stenosis is almost invariably associated with a ventricular septal defect. Consequently, the rate of flow is never as high as in severe valvular stenosis.

In valvular stenosis, a poststenotic dilatation takes place in the main trunk of the pulmonary artery. It is partly dependent on the turbulence arising on the rapid flow through the stenosis (Fig. 177). The pressure therefore varies considerably in this vascular section (adjacent to the valvular plane). An entirely different pressure would be obtained if it were recorded beside the vessel wall instead of centrally at the orifice. As a rule, the relatively inflexible catheter lies in the center of the blood flow, and the pressure of velocity comes into effect.

On the basis of the appearance of the withdrawal curve, it is possible to distinguish between valvular, infundibular, and combined stenosis. This has been stressed in the majority of publications on the hemodynamics of pulmonary stenosis. For this purpose, it is essential to move the catheter extremely slowly, under fluoroscopic control and simultaneous pressure recording.

Withdrawal curves of this kind in various types of pulmonary stenosis are shown in Figure 178. The anatomic diagnosis was confirmed in every instance by angiocardiography. In valvular stenosis, there is a sudden transition from pulmonary to ventricular pressure. The pressure is sometimes lowered slightly distal to the valve, owing to the pressure of velocity. In circumscript, infundibular stenosis with a third ventricle, an intermediate zone is obtained,

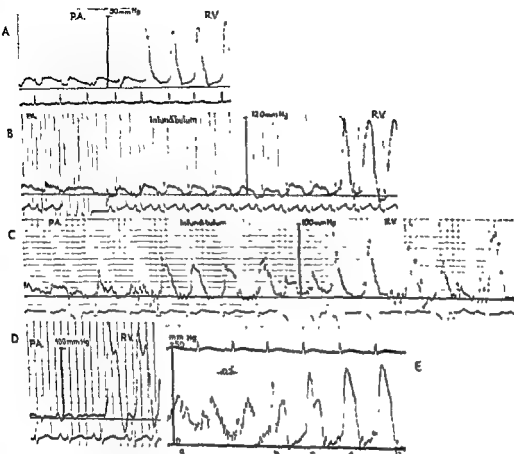

Fig 178 — Withdrawing  
 (1111),  
 r pressu

its systolic pressure is the same as that in the pulmonary artery, whereas the diastolic pressure is that of the ventricle and the shape of the curve is of the ventricular type. In combined valvular and infundibular stenosis, systolic pressure in the intermediate zone is higher than that in the pulmonary artery but lower than that in the right ventricle. When the infundibular stenosis forms a long, constricted channel—seen only in the tetralogy of Fallot—no intermediate zone can be observed.

The sources of error of this method have not always been taken into account. There has not infrequently been failure to confirm the anatomic diagnosis with other methods of investigation. Kirklin *et al.* (389) nevertheless point out that a sudden transition from arterial to ventricular pressure can be observed not only in valvular stenosis but also in purely infundibular stenosis if it is situated close to the valve, as well as in valvular stenosis combined with extremely slight infundibular stricture. In our experience, too, it may be impossible to distinguish valvular from infundibular stenosis of channel type or with only a small third ventricle. This applied in two of our cases, in which the withdrawal curve had the same shape as in valvular stenosis, but the angiocardigram showed the presence of infundibular stenosis only. It often is difficult to interpret the withdrawal curve, owing to the numerous ventricular extrasystoles occurring when the catheter passes through the infundibulum. If, in valvular stenosis, the catheter tip lies in the orifice, it may pass into the pulmonary artery during systole and slip back into the right ventricle during diastole. The pressure curve may then resemble that obtained from the third ventricle in infundibular stenosis (Fig. 178, E).

In this connection, it is important to recall that in severe valvular stenosis there is great hypertrophy of the muscle wall in the infundibulum. In the opinion of some authors (71, 95, 336, 389), this hypertrophy may be sufficient to produce an infundibular stenosis. At autopsy, the infundibulum certainly presents as a long canal, but in

our cases studied by angiocardiology, no true stenosis was found. It is only at the end of systole, after the phase of maximum ejection and in the beginning of diastole, that a strong contraction is observed which causes considerable narrowing of the infundibulum (see p. 220). Thus, this muscular hypertrophy constitutes no obstacle to emptying of the right ventricle, and it is therefore incorrect—as Bing *et al.* (57) have also stressed—to speak of infundibular stenosis. Consequently, we consider infundibular resection to be contraindicated in cases of this nature. In five such cases of valvular stenosis, in which angiocardiology was performed pre- and postoperatively, we found appreciable widening of the infundibulum five to 12 months after valvulotomy (see Fig. 187, p. 195). A true malformation of the infundibulum, with stenosis of the ostium infundibuli combined with valvular pulmonary stenosis, which is so common in tetralogy of Fallot, is uncommon when the ventricular septum is intact.

After operation for valvular stenosis, several authors have found a persistent pressure gradient between the right ventricle and pulmonary artery, which has been considered to be due to hypertrophy of the infundibulum (71, 95, 336). In our experience, a persistent pressure gradient is to be ascribed to incomplete valvulotomy. A pressure gradient between the right ventricle and pulmonary artery in excess of 20 mm Hg was recorded in eight of 23 cases in which catheterization was performed postoperatively. In all these cases the withdrawal curve had the appearance seen in valvular stenosis, and in a few cases in which angiocardiology examination was carried out, it showed persisting valvular stenosis. These cases will be reported in detail by Hanson *et al.* (318).

When the site of stenosis is judged only on the basis of the appearance of the withdrawal curve, it is necessary to avoid the sources of error discussed on this page (Fig. 178, E). Certain of the pressure curves which, in this connection, have been published as evidence of the presence of infundibular stenosis have exhibited the fea-

tures seen in valvular stenosis if, during recording, the catheter tip moved between the pulmonary artery (in systole) and the right ventricle (in diastole).

In circumscribed infundibular stenosis, the infundibulum forms a third ventricle of varying size. The dynamic course in this chamber differs essentially from that in the remainder of the right ventricle, and this does not apply only to the level of the systolic pressure. As a rule, infundibular stenosis is combined with ventricular septal defect. If stenosis is only moderate, a left to right shunt develops (p. 138).

Because cases with an increased flow

of maximum ejection. The systolic contraction persists until 0.46 sec after the R wave, i.e., relaxation of the third ventricle takes place 0.08 sec later than in the inflow tract. The pressure in the pulmonary artery does not start to rise until 0.08 sec after the R wave, and, here as well, the pressure of velocity results in a slight fall in pressure. A notch on the descending limb 0.46 sec after the R wave indicates closure of the pulmonary valve. A study of the phonocardiogram discloses that the aortic component of the second heart sound coincides with the end of systole in the inflow tract of the right ventricle and that the pulmo-

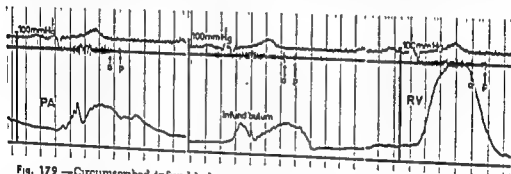

Fig. 179 — Circumscribed infundibular stenosis with ventricular septal defect. Pressure recordings from main trunk of the pulmonary artery (PA), infundibulum and inflow tract of the right ventricle (RV) simultaneous recording. The pressure in the infundibulum (P) and the pressure in the inflow tract (G) are marked and

through the infundibulum exhibit more marked changes, we have chosen one such case to illustrate the hemodynamics in circumscribed infundibular pulmonary stenosis. Figure 179 shows the pressure recordings in the pulmonary artery and the third and right ventricles. The electrocardiogram and phonocardiogram were recorded simultaneously. The isometric contraction in the inflow tract of the right ventricle is seen to start 0.05 sec and systole to end 0.38 sec after the peak of the R wave. The pressure in the third ventricle rises simultaneously with that in the inflow tract, but a fall in pressure caused by the pressure of velocity occurs during the phase

nary component coincides with the end of systole in the third ventricle and the notch in the pulmonary artery. The aortic murmur of the second heart sound (S<sub>2</sub>) in the main part of the right ventricle, i.e., when the blood flow through the infundibular stenosis has ceased. Since no valvular stenosis is present, emptying of the third ventricle is not associated with a murmur. Nor is a murmur recorded between the aortic and pulmonary components of the second heart sound (see p. 149).

In severe pulmonary stenosis without ventricular septal defect, there is a change in the appearance of the ventricular curve



Wiggers (701) found experimentally a change in the shape of the curve in connection with progressive circular constriction of the pulmonary artery. The shape of the ventricular curve was typical of an isometric mode of contraction. The duration of systole was unaffected. A rise in pressure occurred at the end of diastole. Such experimental observations cannot be applied without reservation to the hemodynamics in pulmonary stenosis, in which there is considerable muscular hypertrophy and

greater the degree of stenosis, the earlier the summit of pressure was reached.

The pressure in the right atrium also undergoes a change in severe pulmonary stenosis with intact ventricular septum. The hypertrophied right ventricle presents greater resistance than normally to diastolic filling. The filling pressures rises. This elevated pressure in the right atrium is characterized in particular by a large presystolic rise in pressure (a tall, peaked *a* wave, which also appears on the venous

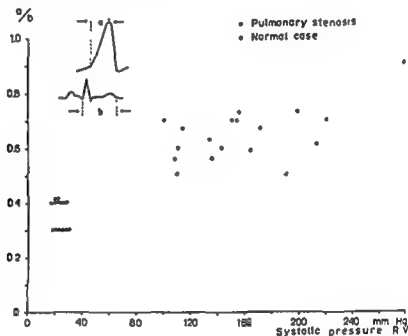

Fig. 180.—Time relation of peak of right ventricular pressure to R-T interval (*a* to *b*) in normal cases and most severe cases of pulmonary stenosis. Correlation with systolic pressure in right ventricle. Peak of right ventricular pressure occurs later in systole in severe pulmonary stenosis than in normal cases. Interval from beginning of ventricular systole to its peak, *a*, R-T interval, *b*.

the pressure in the right ventricle is raised to a far greater degree than in these experiments.

An example of a ventricular pressure curve in pulmonary stenosis is shown in Figure 178. Its contour is seen to be peaked. The summit of pressure is reached late in systole. This is also evident from Figure 180, in which a comparison is made of the recordings in 18 of the patients with the most severe stenosis and in 14 healthy individuals. In acute experiments Wiggers found, on the contrary, that the

pulse curve) (2). Figure 182, A, shows the pressure in the right atrium in a patient with systolic pressure in the right ventricle of 230 mm Hg. The correlation between the height of the *a* wave and the systolic pressure in the right ventricle can be inferred from Figure 181.

In order to make a complete diagnosis in these cases, it does not suffice to demonstrate the presence of pulmonary stenosis and to determine its degree. It is essential, in addition, to ascertain whether a septal defect is present and then to analyze the

shunt. A left to right shunt can be demonstrated on catheterization of the right side of the heart. In our series we were able in this way to detect seven cases of an atrial septal defect and 14 of a ventricular septal defect; in view of the left to right shunt, we classified them as septal defects.

The presence of a right to left shunt is established by means of arterial puncture. In severe pulmonary stenosis combined with ventricular septal defect, the right to left shunt may be large. Such cases were classified as tetralogy of Fallot even if the

shunt is correlated to the degree of stenosis and width of the foramen ovale.

The combination of pulmonary stenosis and ventricular septal defect without a shunt produces the same clinical features as in intact ventricular septum. Catheterization shows the systolic pressure in the right ventricle to lie on the same level as that in the left ventricle or the systemic circulation. It must, however, be borne in mind that the systolic pressure in a peripheral systemic artery is normally somewhat higher than that in the left ventricle. But

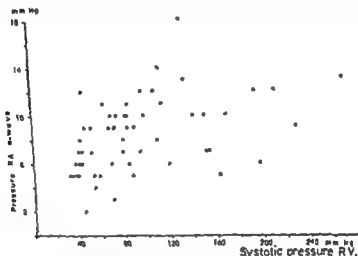

Fig. 181.—Correlation between systolic pressure in right ventricle and presystolic rise in pressure in right atrium (level of a wave) in pulmonary stenosis with intact ventricular septum. Raised pressure in right atrium is present in most cases of severe stenosis but may also be found in mild cases.

aorta was not over-riding. In some cases the stenosis is of such degree that a shunt cannot be demonstrated at rest but only on exertion. In severe stenosis with intact ventricular septum, there may be a right to left shunt through an atrial septal defect or a

even in pulmonary stenosis with intact ventricular septum, the systolic pressure in the right ventricle is often found to be on the level of the systemic pressure (e.g. Case 25/57 in Table 4). Consequently, in older children and adults, an exercise tolerance test may be of value for a differential diagnosis. Thus it should be possible to rule out a ventricular septal defect in Case 46/57 (Table 4), since the pressure in the right ventricle rose from 105 to 187 mm Hg without any fall in arterial oxygen saturation, despite a simultaneous rise in pressure in the brachial artery from 121 to 154 mm Hg. This is, however, necessary with a heavy

more severe the pulmonary stenosis, the more marked is the rise in pressure in the right atrium, especially during atrial systole. By means of a comparison between the clinical and the anatomic picture, Selzer and Carnes (591) showed that the size of

**TABLE 4 --HEMODYNAMICS AT REST AND DURING EXERCISE IN FIVE ADULT PATIENTS WITH PULMONARY STENOSIS OF DIFFERENT TYPES\***

Case No	Sex	Age Year	Body Surface Area, m <sup>2</sup>	Physical Capacity of Heart	Work Load Kcal/min	O <sub>2</sub> Uptake, ml/min	Pulse Rate, beats/min	PULMONARY CIRCULATION		SYSTEMIC CIRCULATION		SHUNT, l./min	PRESSURE, mm Hg						RV Systolic Pressure at 100	ANOMY				
								Stroke Vol., ml	Cardiac Output l./min	Stroke Vol., ml	Cardiac Output l./min		AV O <sub>2</sub> Diff., ml/l.	O <sub>2</sub> Cap vol. %	Arter. O <sub>2</sub> Sat., %	RA		RV			Br. A			
																Mean	Syst	Mean			Syst	Mean	Syst	Mean	Syst
6/55 M 17 1 55	Rest	258	84	33	78	93	—	—	—	181	96	—	—	—	4	35	17	8	12	115	61	—	38	Valvular stenosis
	300	828	112	86	96	86	—	—	—	185	96	—	—	—	—	51	—	—	19	145	79	—	32	
	600	1467	172	123	119	69	—	—	—	190	96	—	—	—	—	76	32	8	162	100	—	24		
46/57 M 29 1 00	83 Rest	327	84	36	91	109	—	—	—	176	98	—	—	—	8	105	19	5	11	121	69	87	40	Valvular stenosis
	300	923	126	76	122	97	—	—	—	176	98	—	—	—	10	157	27	4	15	148	74	96	32	
	600	1410	159	92	153	96	—	—	—	181	96	—	—	—	10	187	27	5	15	154	72	96	26	
56/56 F 25 1.53	10 Rest	203	90	11.5	18	20	58	3.5	39	197	69	17	—	7	220	—	—	—	—	109	67	83	40	Valvular stenosis + atrial septal defect
	50;	—	136	—	—	—	—	—	—	—	51	—	—	—	220	—	—	—	—	142	86	—	37	
25/57 M 24 1.85	27 Rest	332	84	86	39	46	50	67	80	261	83	28	—	—	—	146	12	4	7	145	87	106	—	Valvular stenosis + atrial septal defect
	200	764	123	169	45	37	72	106	86	262	58	61	—	—	—	—	15	3	7	157	81	106	—	
	400	1096	165	218	50	30	64	172	104	270	40	122	—	—	—	—	22	0	13	187	89	120	—	
3/56 M 25 1.94	82 Rest	306	62	28	109	176	33	93	150	178	95	—	16	5	73	28	7	11	110	67	80	42	Infundibular stenosis + ventricular septal defect	
	300	867	77	75	116	118	68	128	131	180	89	19	07	5	102	31	5	16	136	80	98	38		
	600	1558	152	132	118	78	61	255	168	186	58	137	—	—	—	130	37	—	15	142	73	98	27	

For abbreviations see Table 1, p. 119

<sup>1</sup>Pulmonary venous blood assumed to be 97 per cent saturated.

\*Only 2% min of work; cardiac output not determined.

load of work. Since the systolic pressure in the systemic circulation normally rises on exertion (344), the pressure in the right ventricle may, even with an intact septum, coincide with the systemic pressure both at rest and on mild exertion.

A ventricular septal defect can be demonstrated by passage of the catheter into the aorta, which often is possible in overriding aorta but seldom in ventricular septal defect with normal aortic root. It was, however, possible in six of our cases.

The most certain way of ruling out a ventricular septal defect in these cases is by angiocardiology with injection of contrast medium into the right ventricle or possibly into the left. Even if no right to left shunt exists in the presence of a ventricular septal defect, the contrast medium injected into the right ventricle will be forced into the left ventricle during diastole if the injection is made rapidly. Many authors are of the opinion that a septal defect cannot be demonstrated with certainty by angiocardiology (502, 676). We performed this examination in 68 cases of pulmonary stenosis and were able in all of them not only to ascertain the anatomy of the stenosis, but also to demonstrate the presence of any existing defects of the ventricular septum.

The differentiation between tetralogy of Fallot and pulmonary stenosis with intact ventricular septum is—

atrial septal defect—  
29, pre-excitation—  
the physical findings, electrocardiogram, phonocardiogram, and roentgenologic examination often provide sufficient guidance.

At catheterization, a right to left interatrial shunt can be demonstrated by passage of the catheter through the atrial communication, which is nearly always successful if the catheter is inserted through a leg vein. An interatrial shunt does not, however, rule out the existence of a ventricular septal defect as well. As a rule, the communication between the atria consists of a patent foramen ovale covered by a valve, but a true atrial septal defect

may be present (132). After valvulotomy, the right to left shunt gradually disappears, and no left to right shunt arises if the foramen ovale has been covered by a valve. An atrial septal defect can often be easily distinguished from a patent foramen ovale with the balloon catheter technique (see p 445). This simple method was used in six of our cases; a patent foramen ovale could be demonstrated in four of them and a true atrial septal defect in two.

The position of the shunt can be determined by studying the dilution curve or circulation time after injection of dye, ether, or fluorescein into the right atrium and right ventricle (46, 128, 409, 723). However, if some of the test substance injected into the right ventricle regurgitates into the atrium, the examination may be misleading.

In cases with an intact septum and an interatrial shunt, the systolic pressure in the right ventricle as a rule is considerably higher than that in the systemic circulation. That this does not invariably apply is shown by Case 25-37 (Table 4). Unfortunately, the ventricular pressure during exercise was not recorded, but probably it would not have risen more than that in the brachial artery.

In these cases as well, we have found angiocardiology to be the method of choice for establishing the anatomy of the malformation in detail. Sometimes, in fact, this examination is entirely decisive for a differential diagnosis between tetralogy of Fallot and pulmonary stenosis with intact ventricular septum and interatrial shunt.

The anatomic diagnoses in our series of cases are recorded in Table 3 (p 141). Of the 13 patients with a ventricular septal defect, only five had decreased arterial oxygen saturation at rest (89, 69, 67, 67, and 66 per cent, respectively). In three of them it was also possible to pass the catheter through the patent foramen ovale into the left atrium, in which the oxygen saturation was normal.

A right to left interatrial shunt was present in nine cases. The arterial oxygen saturation ranged from 64 to 92 per cent, it

TABLE 4.—HEMODYNAMICS AT REST AND DURING EXERCISE IN FIVE ADULT PATIENTS WITH PULMONARY STENOSIS OF DIFFERENT TYPES\*

Case No	Sex	Age, Year	Body Surface Area, m <sup>2</sup>	Physical Working Capacity, % of Predicted	Work Load kgm/min	O <sub>2</sub> Uptake, ml/min	Pulse Rate, beats/min	PULMONARY CIRCULATION		SYSTEMIC CIRCULATION		Subst. L/min	Pressure, mm Hg						RV Stroke Volume, ml × 100	Aortic
								AV O <sub>2</sub> Diff. ml/L	Cardiac Output l/min	Stroke Vol., ml	AV O <sub>2</sub> Diff. ml/L	Cardiac Output l/min	Stroke Vol., ml	RA	RV	PA	Syst.	Diast.	Mean	
6/55 M	17	1 62	1 07	Rest	300	828	112	33	78	93	—	—	—	—	—	—	—	—	—	—
								33	78	93	—	—	—	—	—	—	—	—	—	—
								33	78	93	—	—	—	—	—	—	—	—	—	—
46/57 M	29	1 96	83	Rest	300	923	126	36	91	109	—	—	—	—	—	—	—	—	—	—
								36	91	109	—	—	—	—	—	—	—	—	—	—
								36	91	109	—	—	—	—	—	—	—	—	—	—
50/56 F	25	1 53	10	Rest	300	1410	159	115	18	20	58	35	39	197	69	—	—	—	—	—
								115	18	20	58	35	39	197	69	—	—	—	—	—
								115	18	20	58	35	39	197	69	—	—	—	—	—
25/57 M	24	1 85	27	Rest	200	764	123	86	39	46	50	67	80	261	83	28	—	—	—	—
								86	39	46	50	67	80	261	83	28	—	—	—	—
								86	39	46	50	67	80	261	83	28	—	—	—	—
3/56 M	25	1 94	82	Rest	300	867	98	28	109	176	33	93	150	178	95	—	—	—	—	—
								28	109	176	33	93	150	178	95	—	—	—	—	—
								28	109	176	33	93	150	178	95	—	—	—	—	—
50/56 F	25	1 53	10	Rest	300	1410	159	115	18	20	58	35	39	197	69	—	—	—	—	—
								115	18	20	58	35	39	197	69	—	—	—	—	—
								115	18	20	58	35	39	197	69	—	—	—	—	—

\*For abbreviations see Table 1, p. 119

†Pulmonary venous blood assumed to be 97 per cent saturated

‡Only 21.2 mm of work. Cardiac output not determined

cal picture in agreement with that in tetralogy of Fallot. During exercise (Case 25/57) the stroke volume decreased in the right ventricle at the same time that it increased in the left ventricle; i.e., the right to left shunt increased, so that the arterial oxygen saturation fell from 83 to 40 per cent. The mechanical systole in the right ventricle could be determined in only one of the cases (56/56). The working capacity was so low that the patient was able to work only for two and one-half minutes with a very low load. The pulse rate then rose to 136 beats per minute, and the arterial oxygen saturation fell from 69 to 54 per cent. The stroke volume at work could not be determined. It was, however, evident that the right ventricle was unable to raise the pressure and shorten mechanical systole to the normal extent (see Fig. 183). As a result, the shortening of diastole at a high pulse frequency was so considerable that diastolic filling of the ventricle decreased.

In pulmonary stenosis combined with ventricular septal defect, the direction and size of the shunt vary with the load of work (Case 3/56). This shows the difficulty of classifying such cases. In the case in question the left to right shunt at rest was, however, so small that the clinical picture was identical with that in pulmonary stenosis with intact ventricular septum.

## ANGIOCARDIOGRAPHY

### VALVULAR STENOSIS

From the surgical point of view, it is desirable for the angiocardio-graphic examination to be aimed mainly at elucidating the anatomic conditions in the outflow tract of the right ventricle and in the pulmonary orifice. Interpretation of the results is facilitated if the contrast medium is injected directly into the right ventricle.

As stressed particularly by Jonsson, Broden and Karnell (369, 371) we have performed angiocardio-graphy in 54 cases of valvular pulmonary stenosis.

Only true frontal and lateral projections were used.

The pathologic-anatomic basis of valvular pulmonary stenosis consists of a conical or domed membrane formed by the fused cusps and provided with a central or slightly eccentric orifice (Fig. 181). In every case the stenosis could be visualized on the contrast examination. It is then seen as a membranous dome, the orifice being outlined by the stream of contrast medium which resembles a jet (Fig. 185). As a rule, the orifice is situated centrally and is of a circular or oval shape.

The width of the orifice varies in the individual case (Figs. 185, 186 and 187). The membrane formed by the cusps is usually most clearly visualized in the lateral view. In the anteroposterior picture, it is often seen in the semiaxial view, owing to the somewhat dorsal course of the outflow tract. We did not observe the constriction of the annulus described by Currens, Kinney, and White (170) in autopsy cases.

Despite fusion of the cusps, the valve is definitely mobile in the majority of cases, and it is often possible to distinguish the three commissures which, in certain phases of the cardiac cycle, are clearly outlined against the cusps (Fig. 190). The individual cusps are usually most distinct during diastole, but unless the membrane is greatly thickened, they can also be identified during systole (Fig. 190). In the case illustrated in Figure 191, there is distinct asymmetry of the membrane and a local thickening extending to its anterior part. A tumor was assumed to be present, and this was confirmed at operation. It resembled that shown in Figure 192 (p. 199). Such a formation should not be confused with the thickening of the free margins of the valve, which causes a distinct filling defect in diastole (Figs. 193 and 194), but is not particularly conspicuous in systole.

The stenotic valvular membrane is usually thicker than normal valves. This also applies in very mild stenosis with a pressure gradient across the valve of 10 to 15 mm Hg. The degree of thickening is extremely

was below 90 per cent in four cases and below 80 per cent in only one case. In an additional eight cases in which the catheter

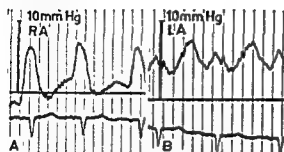

Fig. 182.—Pressure curve from the right (A) and left (B) atria in a case of valvular pulmonary stenosis. Boy, aged 8 (K.P. 450701). Systolic pressure in ventricle, 230 mm Hg. During auricular systole, pressure was somewhat higher in the right atrium, but during the rest of the cardiac cycle it was higher in the left atrium. No intracardiac shunt, presumably, only a small patent foramen ovale.

passed into the left atrium, no right to left interatrial shunt was found. In one of them the systolic right ventricular pressure was 230 mm Hg. The interatrial communication was presumably small.

Pressure curves for both atria in this case are recorded in Figure 182. Even if the *a* wave was somewhat higher in the right than in the left atrium, the pressure during the rest of the cardiac cycle was higher in the left atrium. When such a patient grows older and right ventricular failure develops, the pressure rises to such an extent that a right to left shunt occurs (591, 713). This presents the characteristic picture of cyanose tardive.

#### HEMODYNAMICS DURING EXERCISE

Hemodynamics during exercise were studied in only a few children, and only with a low load. Consequently, in order to throw some light on this question, we have selected different types of pulmonary stenosis in adult patients examined at the Department of Clinical Physiology, Karolinska Sjukhuset, and not otherwise included in our series.

Despite the increased resistance in the outflow tract, the right ventricle can—ow-

ing to hypertrophy—maintain an ordinary stroke volume both at rest and on exertion. In healthy subjects, mechanical systole is shortened during exercise. This shortening can also occur in pulmonary stenosis, but the pressure must then rise still more in order for the stroke volume to remain unaltered. A fairly ordinary stroke volume, both at rest and during exercise, was present in two of the four cases with intact ventricular septum, and the working capacity was normal in both cases (6/55 and 46/57 in Table 4). The two other patients (Cases 56/56 and 25/57) had, on the con-

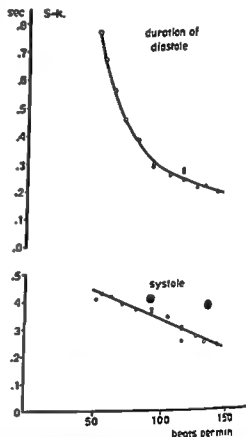

Fig. 183.—Relation between pulse rate and duration of systole at rest and during exercise in severe pulmonary stenosis, Case 56/56 in Table 4 (filled circles), as compared with conditions in healthy subjects (open circles) according to Holmgren (344).

trary, very low stroke volume in the right ventricle even at rest. A considerable shunt from the right to the left atrium was present even at rest, and they exhibited a clini-

cal picture in agreement with that in tetralogy of Fallot. During exercise (Case 25/57) the stroke volume decreased in the right ventricle at the same time that it increased in the left ventricle; i.e., the right to left shunt increased, so that the arterial oxygen saturation fell from 83 to 40 per cent. The mechanical systole in the right ventricle could be determined in only one of the cases (56/56). The working capacity was so low that the patient was able to work only for two and one-half minutes with a very low load. The pulse rate then rose to 136 beats per minute, and the arterial oxygen saturation fell from 69 to 54 per cent. The stroke volume at work could not be determined. It was, however, evident that the right ventricle was unable to raise the pressure and shorten mechanical systole to the normal extent (see Fig 183). As a result, the shortening of diastole at a high pulse frequency was so considerable that diastolic filling of the ventricle decreased.

In pulmonary stenosis combined with ventricular septal defect, the direction and size of the shunt vary with the load of work (Case 3/56). This shows the difficulty of classifying such cases. In the case in question the left to right shunt at rest was, however, so small that the clinical picture was identical with that in pulmonary stenosis with intact ventricular septum.

### ANGIOCARDIOGRAPHY

#### VALVULAR STENOSIS

From the surgical point of view, it is desirable for the angiocardio-graphic examination to be aimed mainly at elucidating the anatomic conditions in the outflow tract of the right ventricle and in the pulmonary orifice. Interpretation of the results is facilitated if the contrast medium is injected directly into the right ventricle, since this prevents overlapping of the other chambers of the heart on the picture. These considerations have been stressed particularly by Jönsson, Brodén and Karnell (369, 371).

We have performed angiocardio-graphy in 54 cases of valvular pulmonary stenosis.

Only true frontal and lateral projections were used.

The pathologic-anatomic basis of valvular pulmonary stenosis consists of a conical or domed membrane formed by the fused cusps and provided with a central or slightly eccentric orifice (Fig 181). In every case the stenosis could be visualized on the contrast examination. It is then seen as a membranous dome, the orifice being outlined by the stream of contrast medium which resembles a jet (Fig. 185). As a rule, the orifice is situated centrally (Figs. 185 and 186). Examples of its eccentric localization are shown in Figures 187 and 188. The width of the orifice varies in the individual case (Figs. 185, 186 and 187). The membrane formed by the cusps is usually most clearly visualized in the lateral view. In the anteroposterior picture, it is often seen in the semiaxial view, owing to the somewhat dorsal course of the outflow tract. We did not observe the constriction of the annulus described by Currens, Kinney, and White (170) in autopsy cases.

Despite fusion of the cusps, the valve is definitely mobile in the majority of cases, and it is often possible to distinguish the three commissures which, in certain phases of the cardiac cycle, are clearly outlined against the cusps (Fig. 190). The individual cusps are usually most distinct during diastole, but unless the membrane is greatly thickened, they can also be identified during systole (Fig 190). In the case illustrated in Figure 191, there is distinct asymmetry of the membrane and a local thickening extending to its anterior part. A tumor was assumed to be present, and this was confirmed at operation. It resembled that shown in Figure 192 (p. 199). Such a formation should not be confused with the thickening of the free margins of the valve, which causes a distinct filling defect in diastole (Figs 193 and 194), but is not particularly conspicuous in systole.

The stenotic valvular membrane is usually thicker than normal valves. This also applies in very mild stenosis with a pressure gradient across the valve of 10 to 15 mm Hg. The degree of thickening is extremely





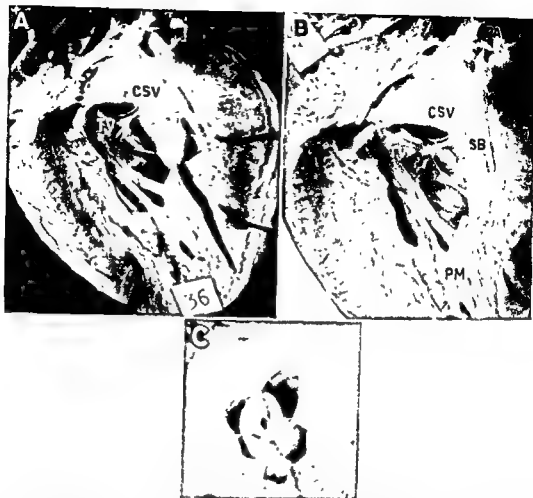

Fig. 184.—Valvular pulmonary stenosis, autopsy specimen. Boy, aged 2. A—B, marked hypertrophy of trabecular system, ventricular wall and crista supraventricularis, at the ventricular apex, fusion of papillary muscles and of papillary muscles and trabeculae C, the cusps, fused into a dome, seen from the pulmonary artery, in center of the dome, an orifice about 1 mm in diameter. CSV, crista supraventricularis, PA, pulmonary artery. PM, papillary muscles, SB, septal band, TV, tricuspid valve.

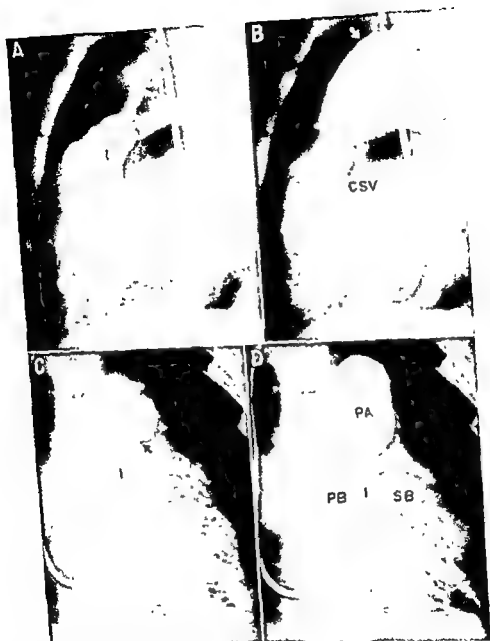

FIG. 106. Right ventricular catheterization study. (A) and (B) show the crista supraventricularis (CSV) and the infundibulum (I). (C) shows the infundibulum (I). (D) shows the pulmonary artery (PA), parietal band (PB), and septal band (SB).

Cent  
of a  
ing c  
to th  
D, I,  
the

thickness of the contracted parietal and septal bands compress the lower part of the infundibulum. The crista supraventricularis bulges in from behind like a powerful muscular ridge. CSV, crista supraventricularis; I, infundibulum; PA, pulmonary artery; PB, parietal band; SB, septal band.



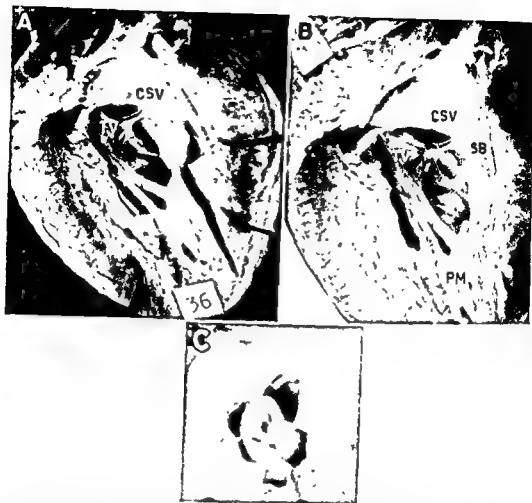

Fig. 184.—Valvular pulmonary stenosis, autopsy specimen. Boy, aged 2. A—B, marked hypertrophy of trabecular system, ventricular wall and crista supraventricularis; at the ventricular apex, fusion of papillary muscles and of papillary muscles and trabeculae. C, the cusps, fused into a dome, an orifice about 1 mm in diameter. CSV, crista supraventricularis, SB, septal artery, PM, papillary muscles, SB, septal

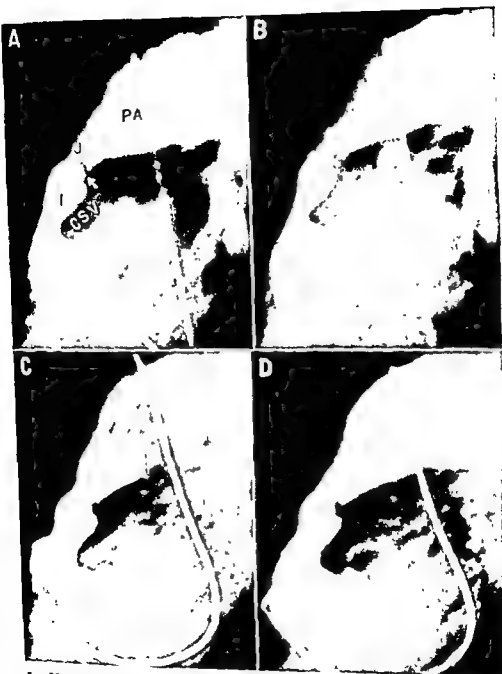

Fig 187 — Valvular pulmonary stenosis. Man, aged 45 (B H 080190). Stably, page 11.  
 orifice, about 5 mm. —  
 monary artery  
 siderably into  
 valvulotomy, — system, B and  
 contrast medium now spurts throug  
 ably because of decreased hypertrop  
 PA, pulmonary artery

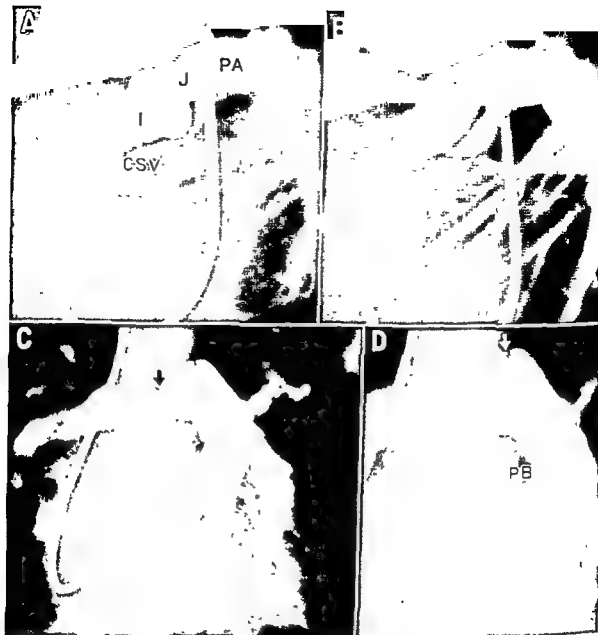

Fig. 186.—Valvular pulmonary stenosis. Girl, aged 10 (A.-L. F. 420206). Central orifice, about 10 mm in diameter (A) The jet of contrast medium flows centrally in the undilated pulmonary artery. A, C and D, systole. B, diastole Cusps inverted, sinuses of Valsalva somewhat irregular, slight thickening of the cusps (A-B) Owing to the dorsal course of the infundibulum and pulmonary artery, the valve is difficult to identify in frontal view C-D, during systole, marked compression by the parietal band Arrow in C indicates narrowing of the right branch of the pulmonary artery (verified at operation) A narrow patent ductus arteriosus causes local dilution of contrast medium in the superior part of the pulmonary artery (arrow in D) CSV, crista supraventricularis, I, infundibulum, J, jet, PA, pulmonary artery. PB, parietal band

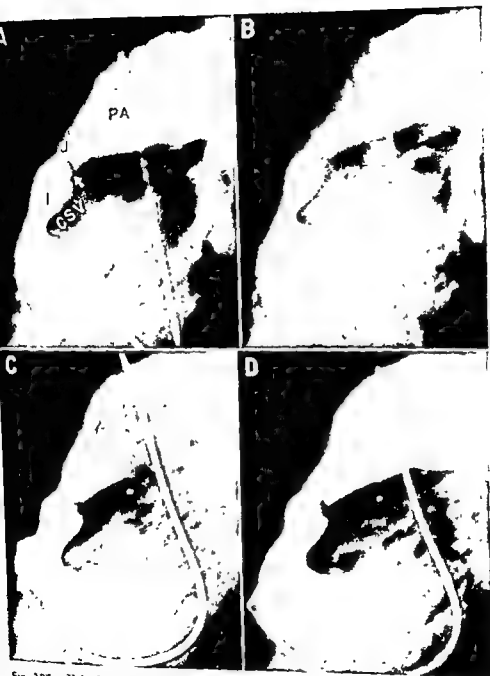

Fig 187.—Valvular pulmonary stenosis. Man, aged 45 (B II. 080420). Slightly eccentric orifice, about 5 mm in diameter. The jet flows along the wall of the pulmonary artery is seen in A and B. Hypertrophic valvulopathy. Arrow in A marks site of stenosis. A and C, systole; B and D, diastole. Contrast medium now spurts through the dilated orifice because of decreased hypertrophy. CSV, catheter; PA, pulmonary artery.



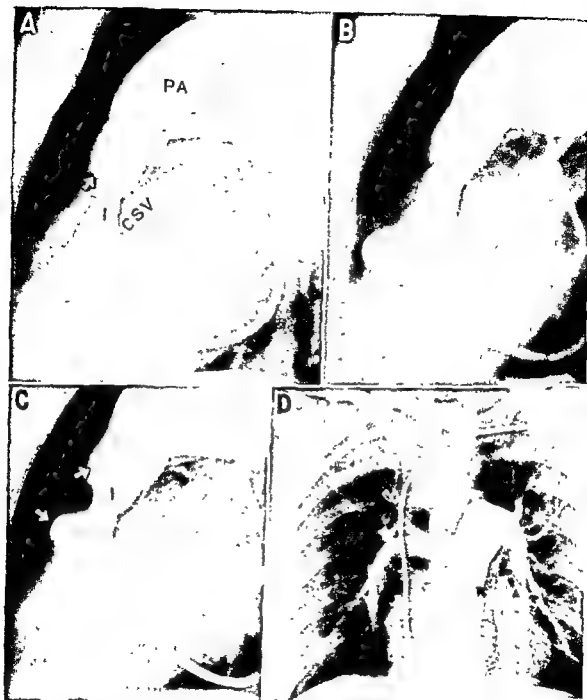

Fig. 188.—Valvular st  
 orifice, about 5 mm in dia  
 (A) During injection, a  
 spreading toward the pulmonary valves (lower arrow in C) CSV, crista supraventricularis, I,  
 infundibulum, PA, pulmonary artery







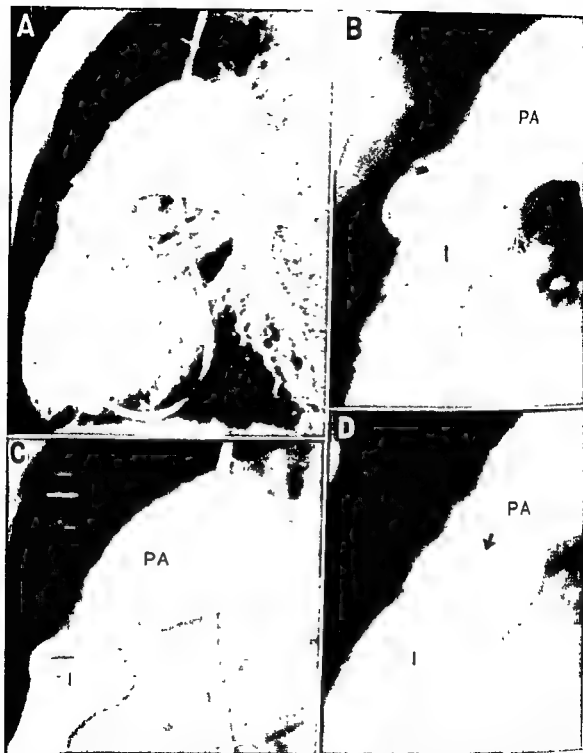

Fig. 190.—Valvular pulmonary stenosis. Woman, aged 30 (S A 231205). Central orifice, 12 mm in diameter. C, jet directed toward anterior wall of pulmonary artery. Main trunk of pulmonary artery dilated distally and anteriorly. During systole, marked narrowing of sinuses of Valvulit-like space, the three commissures and the cusps are visible. A small, central defect in the contrast medium in the pulmonary artery.

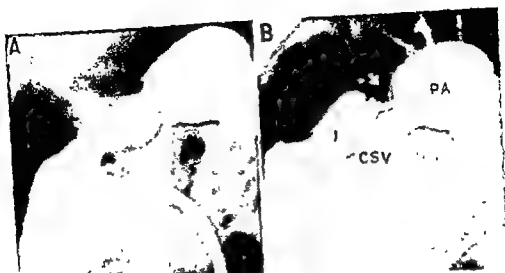

Fig 192 —Autopsy specimen seen from the aorta. In the aortic orifice, a fibrous tumor originating in the noncoronary valve, it resembles the formation shown in Figure 191.



variable. When the cusps are greatly thickened, an observation which we made in several cases, their mobility is definitely decreased and the membrane is rigid (Figs. 195 and 196). In some of these cases, the valve has a distinctly irregular shape in diastole (Figs. 197, 198, A and B). The

direction of the outflow tract (Fig. 200).

It can often be demonstrated that the wall of the right ventricle is thickened because of hypertrophy (Fig. 201). The outline of the crista supraventricularis, including its septal and parietal bands, is accentuated (Fig. 189) and the papillary muscles are prominent (Fig. 202). The hypertrophy also involves the infundibulum, this is most evident during systole (Figs. 185-189). In severe stenosis with hypertrophy of the right ventricle, the septum deviates toward the left ventricle (Fig. 197).

During systole, the contraction is strongly marked in the osium infundibuli, corresponding in the crista supraventricularis and its bands (Figs. 179, 187, 189, 201, 204). If the exposures are made during this phase only, an infundibular stenosis may be simulated. Although the bands are often hypertrophied, their course is normal in valvular stenosis, in contrast to the conditions in infundibular stenosis. We did not see stenosis of the infundibulum due to the hypertrophy in any of our cases.

Interpretation of the findings is greatly facilitated by the rapid succession of the exposures, at least six being made per sec (Figs. 189 and 201). However, in several of our cases, despite this frequency various partly random factors caused only one or two exposures to be made during diastole, whereas all the other pictures were exposed during systole or protodiastole. Conversely, the majority of exposures may be made by chance during diastole (Fig. 205).

The main trunk of the pulmonary artery is usually dilated, but it may be of normal width, as can be inferred from Figures 186 and 189. This was the rule in children un-

der 4 years of age. The dilatation is consistently most marked distally, whereas some variability is found in the conditions in the proximal part of the vessel. Occasionally, there is no dilatation whatever, or the bulb of the artery may be decreased in width (Figs. 187 and 191). In other cases the bulb is extremely wide and the sinuses of Valsalva are then prominent (Figs. 200 and 201). In most cases the dilatation is moderate immediately above the valve. The dilatation is continuous in the ventral and lateral segments of the vessel, whereas the transition between the

of the main trunk may be considerable (Fig. 203) and not infrequently involves both main branches as well (Fig. 222), the branches centrally and peripherally in the lungs being narrow. In one case in which there was also stenosis at the site of origin of the main branches, these vessels were greatly dilated, whereas the main trunk was of ordinary width (Fig. 139). In rare cases the central vessels may also be dilated but exhibit a rapid reduction in caliber. Like

stenotic dilatation. Farthest distally in the main trunk, there is often a distinct but

During injection of contrast medium, a series of extrasystoles often occurs, particularly when the injection is made rapidly. The essential cause of this disturbance in rhythm is probably the movements of the tip of the catheter against the wall of the ventricle during injection and the contact of the strongly hypertonic contrast medium with the endocardium. The increase of fluid content of the ventricle due to the contrast medium is, on the contrary, presumably of only minor importance in the causation of this arrhythmia. In all probability, the flow of medium into the ventricle is immediately compensated by a decreased inflow from the atrium. During this period



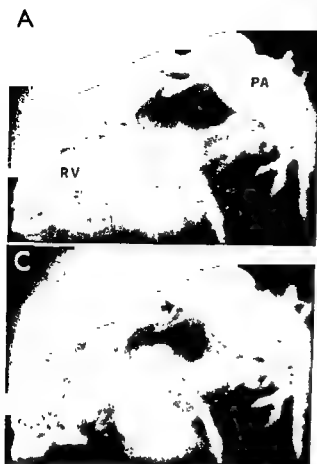

**Fig. 193.**—Valvular pulmonary stenosis. Girl, aged 1 (B.K. 541216). No post-stenotic dilatation of pulmonary artery. The valvular part of the main trunk (bulb of pulmonary artery) is narrow. The thin jet of contrast medium flows centrally in the vessel (arrow in C). The cusps are fused into a dome. The margins of the valve are distinct (arrows in B). PA, pulmonary artery, RV, right ventricle.



**Fig 194** —Valvular pulmonary stenosis Girl, aged 4 (A-BE 520218) A fairly large, round soft-tissue formation (between arrows in A) is visible on the margins of the cusps, it probably represents the thickened free margins of the valve. Slight stenosis (between arrows in B) is also seen at the origin of the right main branch

variable. When the cusps are greatly thickened, an observation which we made in several cases, their mobility is definitely decreased and the membrane is rigid (Figs. 195 and 196). In some of these cases, the valve has a distinctly irregular shape in diastole (Figs. 197, 198, A and B). The site of greatest thickening may be the margin at the orifice (Fig. 199). The valvular plane may be oblique in relation to the main direction of the outflow tract (Fig. 200).

It can often be demonstrated that the wall of the right ventricle is thickened because of hypertrophy (Fig. 201). The outline of the crista supraventricularis, including its septal and parietal bands, is accentuated (Fig. 189) and the papillary muscles are prominent (Fig. 202). The hypertrophy also involves the infundibulum, this is most evident during systole (Figs. 185-189). In severe stenosis with hypertrophy of the right ventricle, the septum deviates toward the left ventricle (Fig. 197).

During systole, the contraction is strongly marked in the ostium infundibuli, corresponding to the crista supraventricularis and its bands (Figs. 179, 187, 189, 201, 204). If the exposures are made during this phase only, an infundibular stenosis may be simulated. Although the bands are often hypertrophied, their course is normal in valvular stenosis, in contrast to the conditions in infundibular stenosis. We did not see stenosis of the infundibulum due to the hypertrophy in any of our cases.

Interpretation of the findings is greatly facilitated by the rapid succession of the exposures, at least six being made per sec (Figs. 189 and 201). However, in several of our cases, despite this frequency various partly random factors caused only one or two exposures to be made during diastole, whereas all the other pictures were exposed during systole or protodiastole. Conversely, the majority of exposures may be made by chance during diastole (Fig. 205).

The main trunk of the pulmonary artery is usually dilated, but it may be of normal width, as can be inferred from Figures 186 and 189. This was the rule in children un-

der 4 years of age. The dilatation is consistently most marked distally, whereas some variability is found in the conditions in the proximal part of the vessel. Occasionally, there is no dilatation whatever, or the bulb of the artery may be decreased in width (Figs. 187 and 194). In other cases the bulb is extremely wide and the sinuses of Valsalva are then prominent (Figs. 200 and 201). In most cases the dilatation is moderate immediately above the valve. The dilatation is continuous in the ventral and lateral segments of the vessel, whereas the transition between the dilated distal part and the bulb often is distinctly marked in the dorsal segment of the vessel (Fig. 190). Dilatation of the main trunk may be considerable (Fig. 203) and not infrequently involves both main branches as well (Fig. 222), the branches centrally and peripherally in the lungs being narrow. In one case in which there was also stenosis at the site of origin of the main branches, these vessels were greatly dilated, whereas the main trunk was of ordinary width (Fig. 139). In rare cases the central vessels may also be dilated but exhibit a rapid reduction in caliber. Like other observers (660), we have been unable to find any direct correlation between the degree of stenosis and the degree of post-stenotic dilatation. Farthest distally in the main trunk, there is often a distinct but hemodynamically unimportant constriction of the anterior wall of the vessel, caused by the pericardial reflection.

#### DISCUSSION

During the series of exposures, the catheter is usually inserted rapidly. The essential cause of this disturbance in rhythm is probably the movements of the tip of the catheter against the wall of the ventricle during injection and the consequent disturbance of the rhythm. This is usually of only minor importance in the causation of this condition.



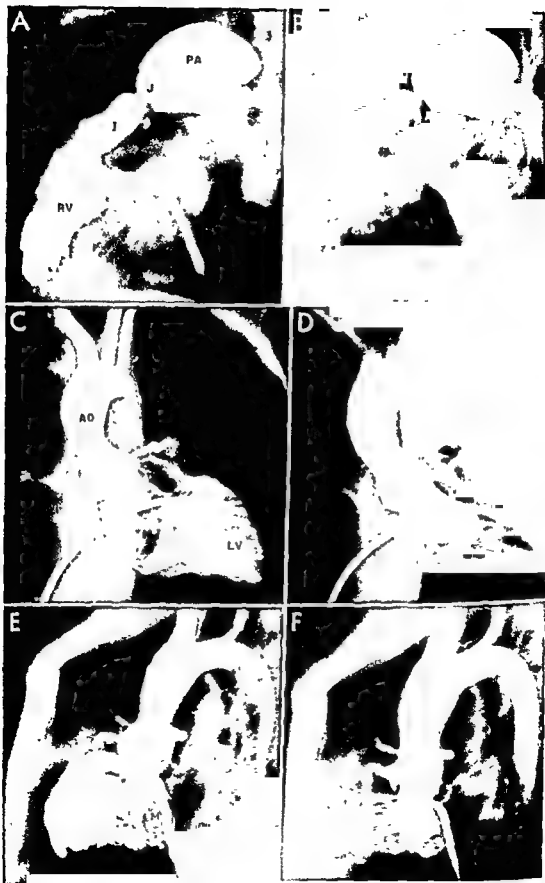

Fig. 195.—Severe valvular pulmonary stenosis and atrial septal defect with large right to left interatrial shunt. Girl, aged 10 (BH 470514) cf Figure 144 Greatly impeded flow



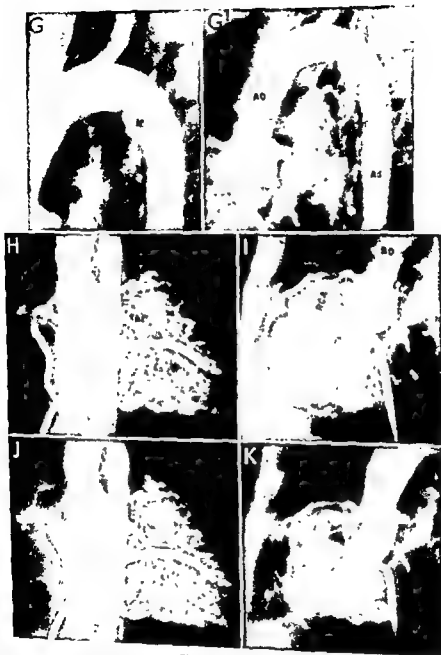

Fig. 195 (cont.)

through orifice only about  
contrast medium, directec  
pericardial reflection (arr  
don either into the right  
when the flow

... (E-F) }  
(arrow points to one  
jet I, infundibulum



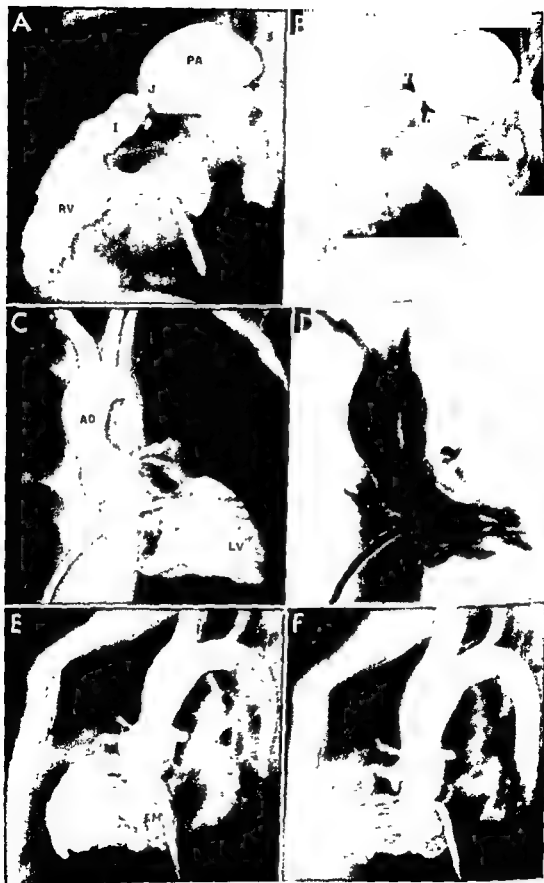

Fig. 195.—Severe valvular pulmonary stenosis and atrial septal defect with large right to left interatrial shunt Girl, aged 10 (BH 470514) cf Figure 144 Greatly impeded flow

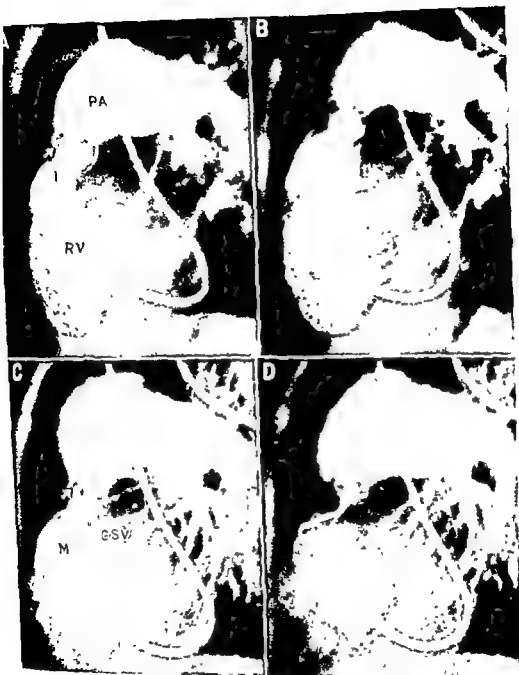

Fig 197.—Valve for pulmonary artery in systole, B

mitral val  
crista su  
downwal



**Fig. 196.**—Valvular pulmonary stenosis Girl, aged 4 (A-C B 511215) Cusps, thick, fused into a dome. Small central orifice, poststenotic dilatation of main trunk of pulmonary artery. Postoperatively (C) good outflow, decrease in poststenotic dilatation CSV, crista supraventricularis, I, infundibulum, PA, pulmonary artery; PM, papillary muscle



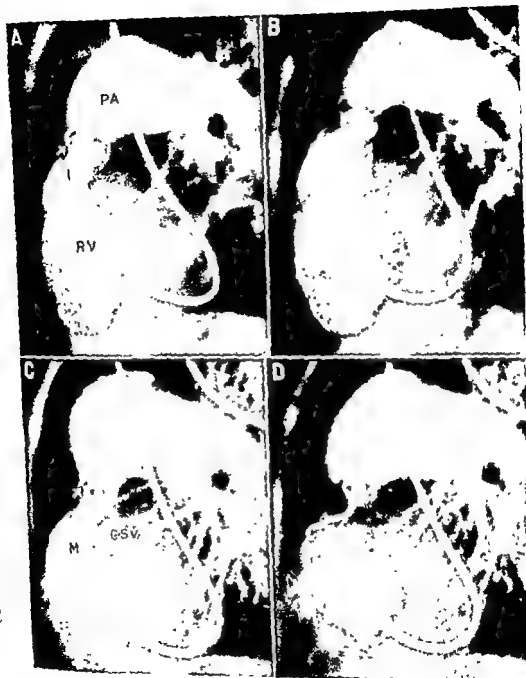

ins  
in1  
Cm



**Fig. 196.**—Valvular pulmonary stenosis Girl, aged 4 (A-C.B. 511215). Cusps, thick, fused into a dome. Small central orifice; poststenotic dilatation of main trunk of pulmonary artery. Postoperatively (C) good outflow, decrease in poststenotic dilatation. CSV, crista supraventricularis, I, infundibulum, PA, pulmonary artery, PM, papillary muscle.



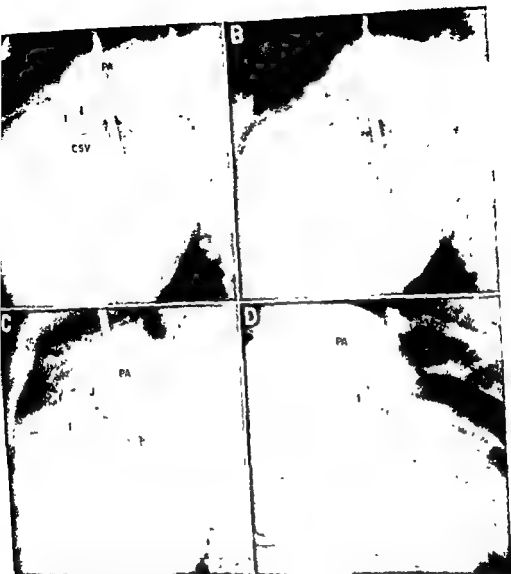

Fig 198a.—Valvular pulmonary stenosis. Boy, aged 8 (K P. 450701). Cusps are thick and rigid and undergo only inappreciable changes during the cardiac cycle. A and C, systole; B, diastole.

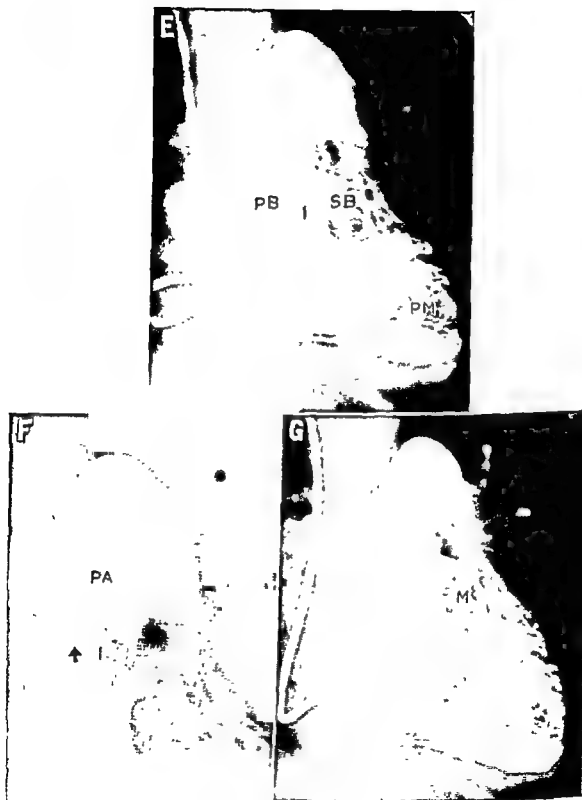

Fig. 197 (cont )

traction of the crista and of both bands on the infundibulum ■ most distinct in comparisons between *E* and *G* and between *B* and *C* No retraction of anterior wall, but lifting of apex and caudal part of the ventricle, corresponding to the attachment of the parietal and septal bands CSV, crista supraventricularis, *I*, infundibulum, *M*, muscular ridge, *PA*, pulmonary artery; *PB*, parietal band, *PM*, papillary muscle, *RV*, right ventricle. *SB*, septal band

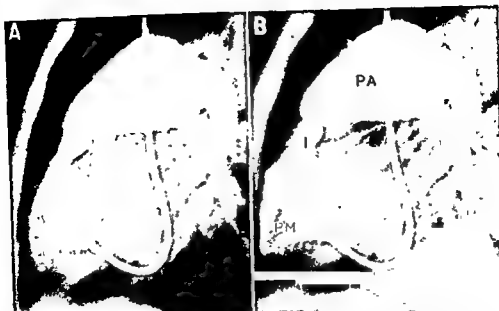

Fig 200 —Valvular pulmonary stenosis. Girl, aged 5 (B N. 480527). Flattened dome, valvular plane oblique in both systole (A) and diastole (B), no narrowing of sinuses of Valsalva, hypertrophied papillary muscles distinct in both pictures. I, infundibulum, PA, pulmonary artery, PM, papillary muscles.





**Fig. 198b.**—Valvular pulmonary stenosis. Boy, aged 2 (H.L. 540305). Irregular, thick, and rigid cusps. The part of the main trunk close to the valve (bulb of pulmonary artery) is very narrow; no poststenotic dilatation of pulmonary artery. *A*, systole, *B*, diastole. *I*, infundibulum; *PA*, pulmonary artery; *RV*, right ventricle



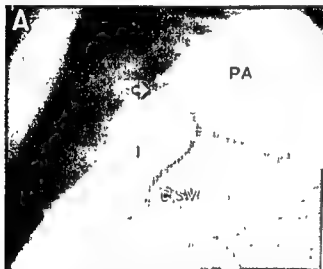

**Fig. 199.**—Valvular pulmonary stenosis. Boy, aged 2 (K.W. 510629) *A*, systole, *B*, diastole. Central orifice, about 3 mm in diameter, cusps mobile. Arrow in *A* points to valvular plane, arrow in *B*, to defect in contrast medium formed by the valvular margins. CSV, crista supratricus; *I*, infundibulum, *PA*, pulmonary artery

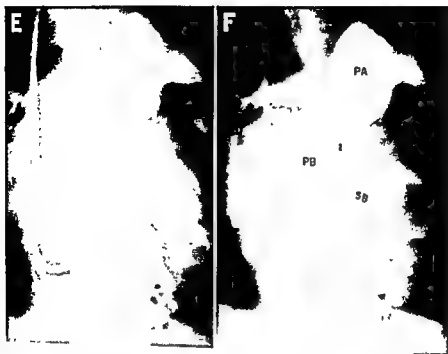

Fig. 201 (cont.)



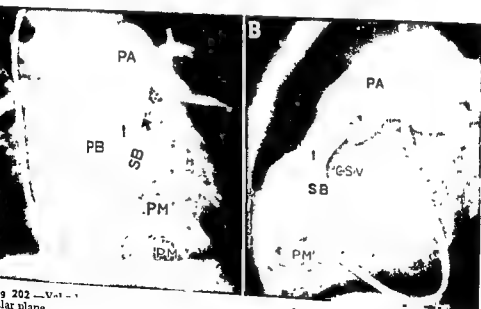

g 202 — Vol. 1  
lar plane  
lary musc  
PA, puln

... cista supraventricu-  
... band, PA, papillary muscles, SB, septal band.

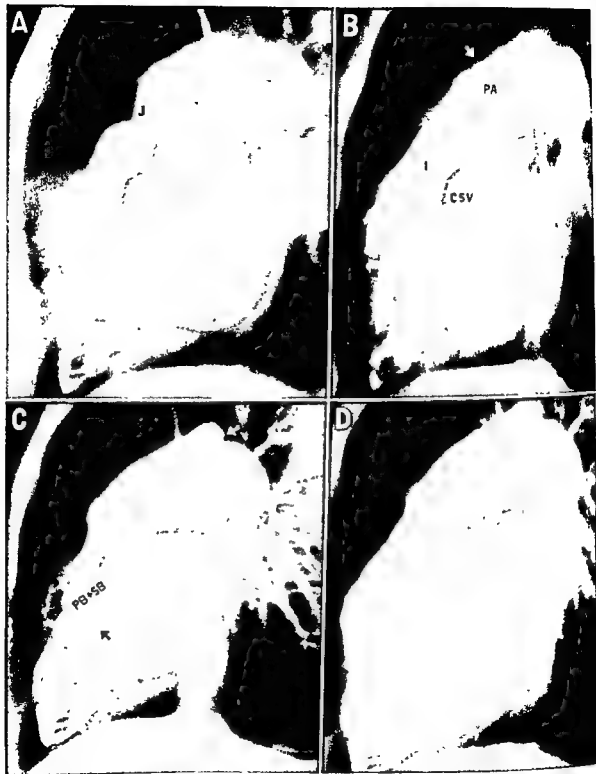

Fig. 201.—Valvular pulmonary stenosis. Girl, aged 6 (B L 440127). Through the ventral orifice in the dome, a 5 mm wide jet of contrast medium spurts toward the anterior wall of the pulmonary artery, which bulges at the site of impact (arrow, B). During the injection, powerful waves, bands partly overlap, arrow marks caudal the ventricular wall is pulmonary artery, PB.

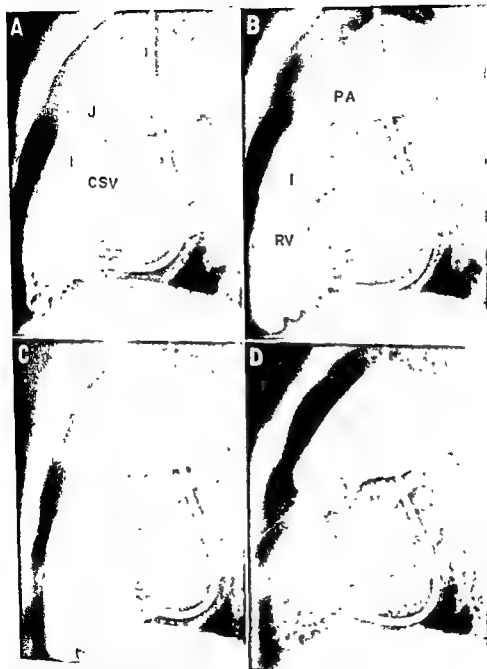

Fig 204.—Valvular pulmonary stenosis. Boy, aged 11 (L.W. 421111). Central orifice. The jet is directed toward anterior wall of pulmonary artery and accompanies it as far as the distal reflection. Here, it turns caudally (A). CSV, central orifice. J, jet.

central orifice

caudally, J, infundibulum, J, jet,

strong contractions are often induced in the right ventricle, particularly at the level of the ostium infundibuli. As a result, the infundibulum is almost shut off from the sinus region of the ventricle and assumes the appearance of a balloon (Fig. 204). After the contrast medium has been deposited in the ventricle, the rhythm of the heart usually returns to normal.

Thus, some of the findings at angiocardi-

pulmonary orifice in the form of a jet. It is usually directed toward the anterior wall of the pulmonary artery, in a section a few centimeters above the valvular plane, where a shallow bulging of the wall marks the impact of the jet (Figs. 201, 204, 206, and 207). In several cases this local bulge was situated high up in the pulmonary artery (Figs. 208, 209, and 210). Although the patients are in the supine position during



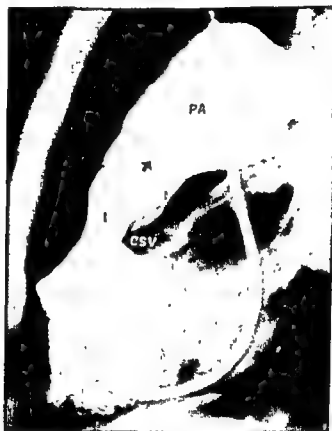

Fig. 203.—Valvular pulmonary stenosis. Girl, aged 10 (E I 440429) Central orifice (arrow), about 5 mm in diameter, great dilatation of pulmonary artery CSV, crista supraventricularis, I, infundibulum, PA, pulmonary artery

ography are influenced by the technique. This has little effect on the interpretation of the purely anatomic conditions, provided exposures are obtained from the different phases of the cardiac cycle. Conclusions regarding the hemodynamic conditions should, on the other hand, be drawn with caution. Certain phenomena nevertheless seem to be well illustrated by angiocardiography.

The blood passes through the stenotic

angiocardiography, which, in view of the weight of the contrast medium, could be expected to result in initial filling of the posterior segment of the pulmonary artery, it is evident that the early opacification takes place in its anterior and cephalic segments only. Distinct turbulence is often seen during the spreading of the contrast medium (Figs. 185, 201, 204-206). The posterior part of the vessel becomes more completely filled only at a later stage. Occa-

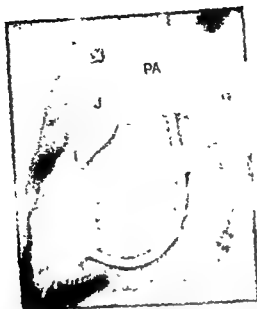

Fig. 206.—Valvular pulmonary stenosis Boy, aged 10 (C.S. 431126) The jet is directed toward the anterior wall of the pulmonary artery, arrow marks site of impact. Dome is flat, with a central orifice, about 5 mm in diameter, eddies in the artery I, infundibulum, J, jet, PA, pulmonary artery



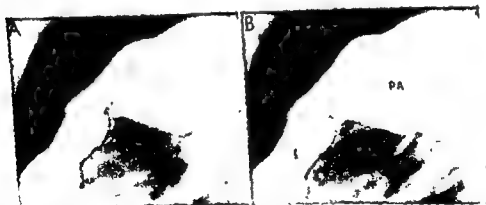

Fig. 207.—Valvular pulmonary stenosis Boy, aged 10 (A.P.P. 440403) The 5-6 mm wide jet impinges on the anterior wall of the main trunk and causes it to bulge outward PA, pulmonary artery, I, infundibulum

sionally, the course of the jet in the artery is axial. Local dilatation of the vessel may then be lacking (Fig. 186) or it may be situated more superiorly and be less distinct (Fig. 185). With a greatly reduced cardiac output — e.g. in heart failure, we observed in one case of severe stenosis that the jet was damped directly above the valvular plane (Fig. 211).

The following picture of the function is obtained in the valvular region and the right ventricle. During the protosystolic phase, there is protrusion of the fused cusps — the dome — into the pulmonary artery (Fig. 212). Figley (253) has pointed out that this protrusion is —



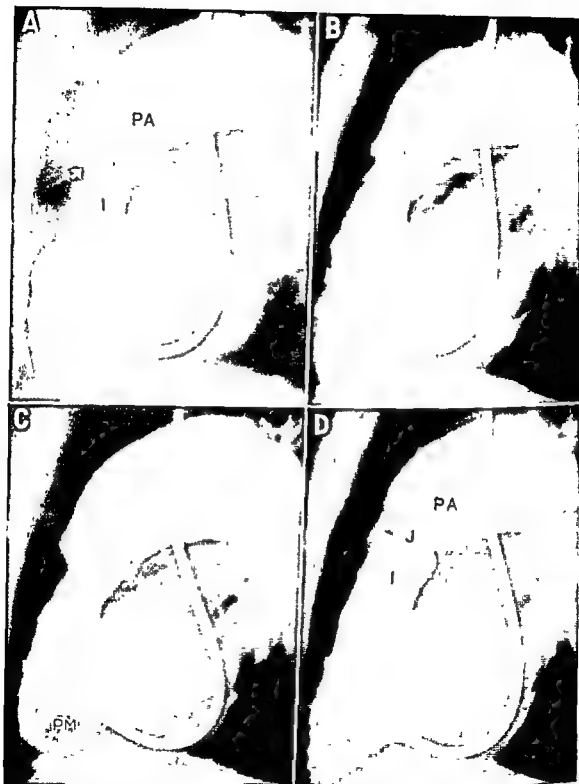

**Fig. 205.**—Valvular pulmonary stenosis. Girl, aged 7 (K.D. 460418). Centrally in the fairly flat dome, there is an orifice about 5 mm in diameter, through which the contrast medium pours without actually forming a jet (D). Turbulence in the pulmonary artery visible in all views, inappreciable dilatation of pulmonary artery. This is an example of the necessity of a rapid succession of exposures. In this case, despite 6 exposures/second, only one exposure was obtained in systole to five or six in diastole. The appearance during systole definitely established the diagnosis. I, infundibulum, J, jet, PA, pulmonary artery, PM, papillary muscle

cases. The membrane is seen to extend farther into the vessel than do normal valves. It is expanded and may be presumed to convey an impact to the blood in the trunk of the pulmonary artery, which is slightly dilated. In some cases, the dome compresses the sinuses of Valsalva into a narrow, slit-shaped space (Fig. 185). The low pressure that occurs beside the jet may possibly contribute to deficient expansion of the sinuses of Valsalva, but it may be noted that their size is not correlated with the degree of stenosis. The initial displacement of

because we endeavored in every case to deposit the contrast medium in the right ventricle. In only one case, in which the tip of the catheter caused bursts of extrasystoles on entering the ventricle, was the injection made into the right atrium. In eight cases, the tip recoiled into the atrium at the end of the injection, so that it was made partly into this chamber. A distinct passage of the contrast medium into the left atrium, because of a right to left shunt, was seen in only three of these cases. Experience from intravenous angiocardiography shows



Fig. 209 —Valvular pulmonary stenosis and atrial septal defect. Boy, aged 14 (C-A II 410928) A powerful jet spurts through the 5 mm wide orifice toward the anterior wall of the main trunk, which bulges outward. Considerable turbulence in pulmonary artery.

the membrane is completed slightly after the S wave in the electrocardiogram. In the subsequent phase, corresponding to the phase of ejection, a caudal displacement takes place in the valvular plane and there is further dilatation of the pulmonary artery.

During diastole, the valvular membrane is inverted and bulges toward the lumen of the ventricle. During this phase, the appearance of the fused cusps differs not at all, or only slightly, from that of normal valves. When the cusps are rigid, no inversion of the valvular membrane occurs and it has an irregular appearance (Figs. 196 and 198).

From the angiocardiographic point of view, we have only limited experience of the anatomy and hemodynamics of the right atrium in pulmonary stenosis. This is

that an initial, massive filling of the left side through the right atrium may cause considerable difficulty in judging of the anatomic conditions in both the pulmonary orifice and the aortic root. In the patients in question, only the latter part of the injection was made into the atrium, and the contrast filling of the left side was delayed to the corresponding extent. Over-riding of the aorta could therefore be ruled out, particularly since the aortic root was at the normal site. In all of the eight cases in which the right atrium was visualized on angiocardiography, it was enlarged. The enlargement was considerable in two of these cases and the auricular appendage

Leaki  
right ve-  
due to



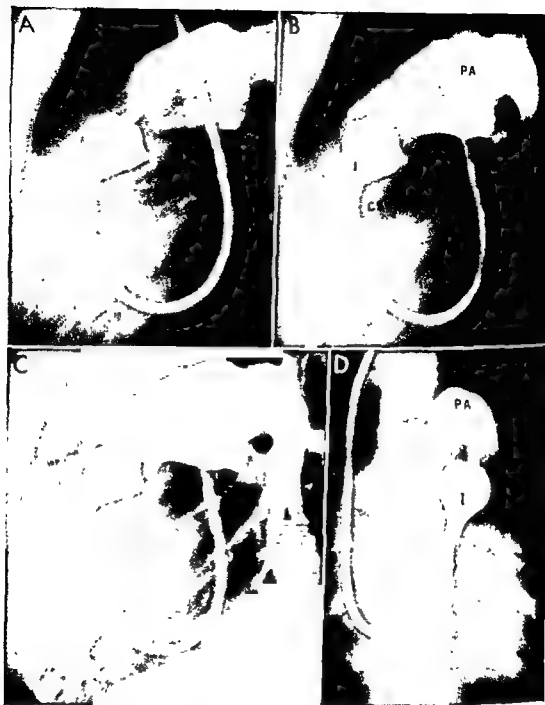

Fig. 208.—Valvular pulmonary stenosis Woman, aged 20 (M.S. 350519) Orifice 3 mm wide Great turbulence and slow mixing in main trunk of pulmonary artery The jet impinges on the wall of the artery at some distance from the orifice A–C, lateral view, D, frontal view. CSV, crista supraventricularis, I, infundibulum, PA, pulmonary artery

A



B



C



D



width of the septal band (continued)



**Fig. 210.**—Valvular pulmonary stenosis. Man, aged 23 (I J 330926). The powerful jet (J) spurts far up into the pulmonary artery, which is greatly dilated in front of the pericardial reflection (arrow in B). This segment has a recess-like appearance. The dilatation does not involve the branches of the pulmonary artery. Discrepancy in shape of the sinuses of Valsalva.



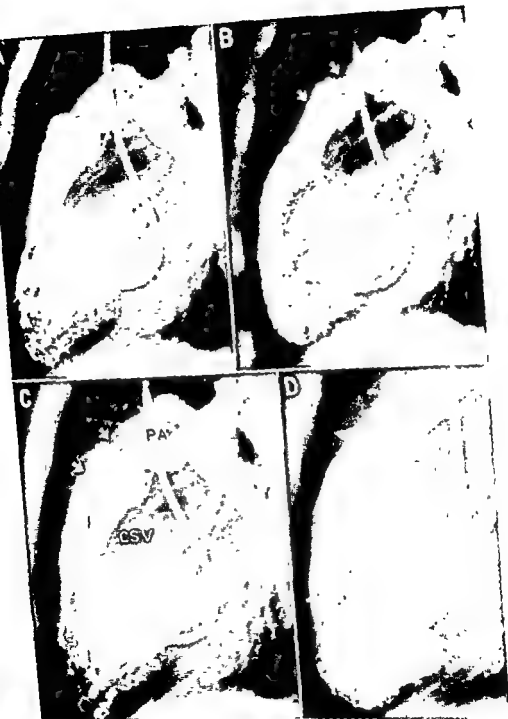

Fig 213 —Supravulvular pulmonary stenosis. Boy, aged 11 (LW 440827). At level of the ostium of the pulmonary bulb, a transverse, thin, membranous stenosis. Pulmonary cusps, about 1.5 cm caudal to it, are intact, they open and close normally. A, systole, B, diastole. In B and C, lower arrows point to valvular plane, upper arrows to the membranous constriction. Inappreciable poststenotic dilatation of pulmonary artery. D, late diastole. The large papillary muscles are seen clearly in E, the posterior is marked PM, that situated anteriorly is immediately above it.



Fig. 211 (cont )

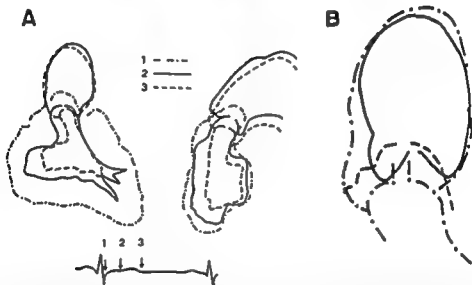

Fig. 212.—Valvular pulmonary stenosis. Boy, aged 6 (T.J. 471008), see Figure 185 A, diagram of mode of contraction in the right ventricle, caudal part is lifted, pulmonary artery with valvular plane is drawn caudally, and infundibulum is compressed from both the posterior direction and the sides B, variation in position and shape of the pulmonary artery and the valvular plane during the cardiac cycle. Solid line, late diastole, broken line, early systole, broken-dotted line, late systole.



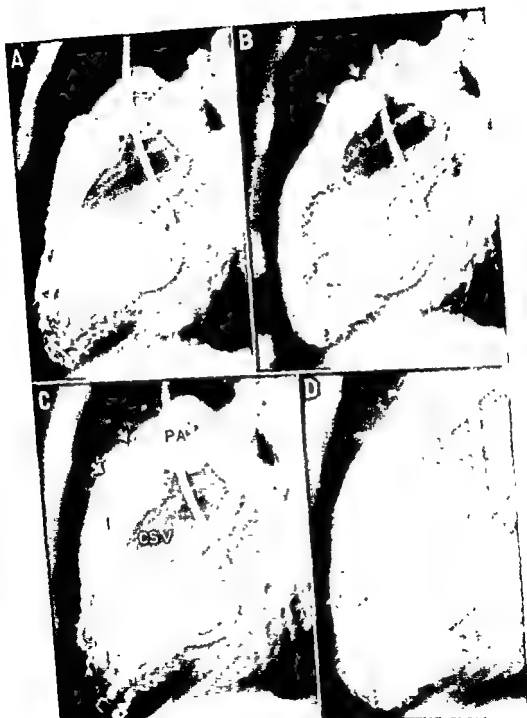

Fig 213 —Supravulvar pulmonary stenosis. Boy, aged 11 (L.W. 440827). At level of the ostium of the pulmonary bulb, a transverse, thin, membranous stenosis. Pulmonary cusps, about 1.5 cm caudal to it, are intact, they open and close normally. A, systole, B, diastole. In B and C, lower arrows point to valvular plane, upper arrows to the membranous constriction. Inappreciable poststenotic dilatation of pulmonary artery. D, late diastole. The large papillary muscles are seen clearly in E, the posterior is marked PM, that situated anteriorly is immediately above it.

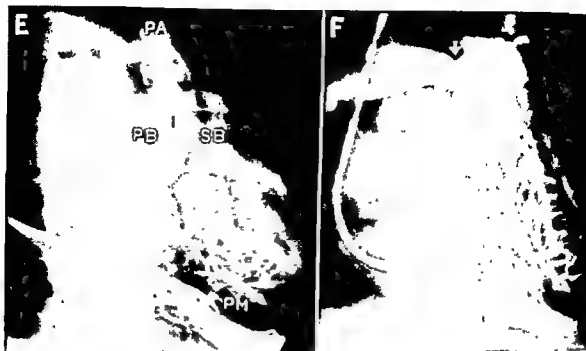

Fig. 213 (cont.)

Slight constriction of the right branch of the pulmonary artery (arrow in F), verified at operation. CSV, crista supraventricularis, I, infundibulum, PA, pulmonary artery, PB, parietal band, PM, papillary muscle, SB, septal band

by the catheter and the resulting leakage of the orifice (Fig 201). Consequently, this phenomenon should not be attributed without reservation to tricuspid incompetence.

In many cases, advantage was taken of the quantity of contrast medium that had passed through the pulmonary circulation for study of the left atrium, left ventricle, and aorta. In every case the left side exhibited a normal configuration. In a few cases, however, the left atrium was small and the aorta narrow. Figure 147 shows how, owing to its position, the undilated left atrium causes displacement of the esophagus and a bulge in it. Similar observations were made in five cases. In such cases, backward displacement of the left atrium on conventional roentgenograms should not be taken as evidence of enlargement.

One of the physical signs of right ventricular hypertrophy is a parasternal lift. Its anatomic basis is clearly illustrated by the findings on angiocardiology. It can be seen in Figures 197 and 204 how, during systole, the curvature of the right ventricle

is accentuated so that it bulges toward the thoracic wall, presumably transmitting an impulse to it which, on palpation, is felt as a lift.

### SUPRAVALVULAR STENOSIS

Our series includes one case of supra-valvular stenosis, it was diagnosed at angiocardiology and confirmed at operation (Fig 213). Above the valve, which is normal as regards appearance and mobility, is seen a septum-like constriction, it appears as a narrow contrast defect in the lumen. During the cardiac cycle, the membrane exhibits only inappreciable mobility.

### INFUNDIBULAR STENOSIS

**MORPHOLOGIC BACKGROUND** — According to Edwards (214), infundibular stenosis is characterized by "localized stenosis of the outflow tract of the right ventricle. The level of the stenosis usually lies several centimeters inferior to the pulmonary orifice,



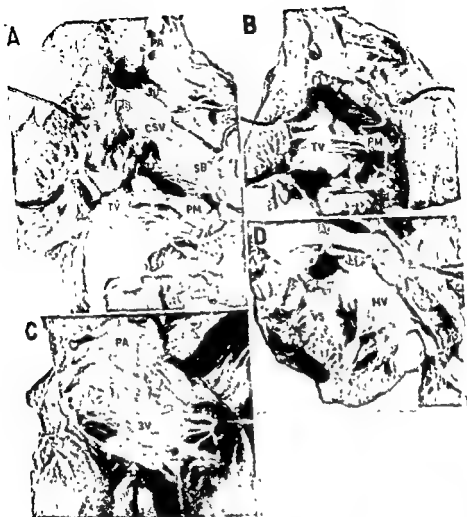

Fig 214 —Infundibular stenosis with displacement of parietal band (type I). A-C, right ventricle, D, left ventricle. With the right part of the crista supraventricularis, the parietal band is

compressed from the right and behind, narrowing the osium infundibuli (arrow in C).



thereby converting the right ventricle into two parts." Lev (424) has classified infundibular stenosis into two types. He wrote:

1. There may be a fibrotic band at the line of junction of the conus and the sinus. This produces a stenosis or atresia of the orifice of the conus, and a division of the right ventricle into two. The conus may be enormously dilated above the constriction.

This type is seen in transposition complexes,

crista (septal band) is more prominent than normal."

Our own observations on autopsy specimens, as well as our findings at angiocardiography in infundibular stenosis without over-riding aorta, have led us to infer that the septal portion of the crista supraventricularis may—on the grounds of fore shortening and an abnormal course—also be involved in the stenosis, either alone or

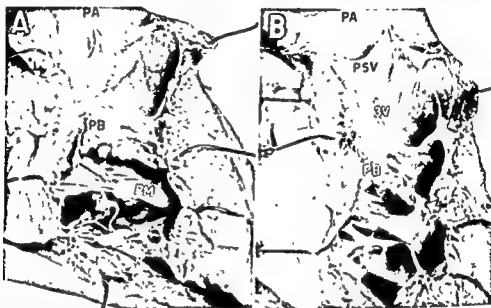

Fig. 215.—Infundibular stenosis (type I). Considerable displacement of parietal band and constriction of ostium infundibuli, which has endocardial thickenings. Third ventricle is wide, considerable hypertrophy of trabeculae and of muscle wall in the sinus region; wall of third ventricle of normal thickness, large pits and channels in left part of ostium infundibuli (arrows in B) PA, pulmonary artery, PB, parietal band, PM, anterior papillary muscle, PSV, pulmonary semilunar valves, SV, third ventricle

or associated with a ventricular septal defect without transposition

2. The entire conus may be shrunken in size. An abnormally formed crista meets the anterior wall to produce a shrunken conus with thick walls, constituting a stenotic outlet to the right ventricle. The endocardium in this region is usually thickened.

This type of conus is commonly seen in transposition complexes

Lev also pointed out that in most cases of tetralogy of Fallot the parietal portion of the crista (parietal band) is "foreshortened and deviated towards the left over the anterior wall of the right ventricle. It is now no longer in close proximity to the anterior tricuspid leaflet. The septal portion of the

in combination with the parietal portion

We have considered it justified to classify infundibular stenosis without over-riding aorta into two main types, on the basis of the morbid anatomy of the infundibular bands. One of the chief advantages of this classification is that it facilitates the interpretation of the angiocardiographic observations

1. In the first type, which is the more common, the right portion of the crista with the parietal band runs in an abnormal direction, it courses ventrally toward the left, and its attachment to the anterior wall of the ventricle is farther up toward the base than usual (Fig. 214) This change in posi-



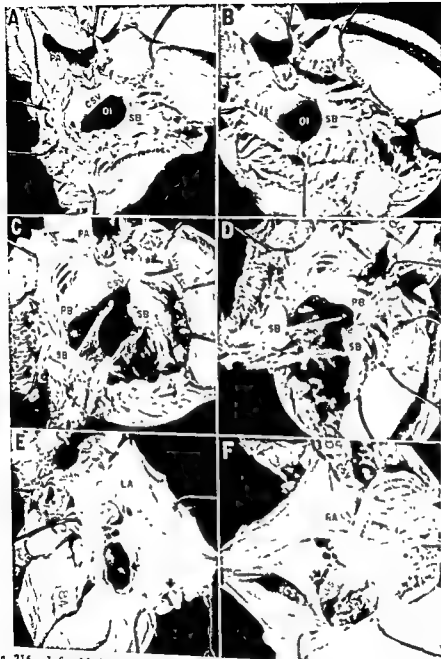

Fig 216 —Infundibular stenosis (type II) and large atrial septal defect. A-D, right ventricle, E, left atrium, F, right atrium. The common type of infundibular stenosis, owing to displacement of the septal wall caudally, but runs anteriorly and to the right, at the level of the crista supraventricularis, it extends as far as the ventricular septum (F). Arrows point to the site of the septal defect at the level of the crista supraventricularis.

tion causes circumscribed constriction of the infundibulum at the ostium from behind, from the right and to some extent from in front (Figs. 214 and 215). Consequently, the degree of stenosis of the infundibulum is essentially dependent on the

ventricular foramen is incomplete or does not take place. The size of the septal defect is partly correlated with the degree of displacement. We studied six autopsy specimens of this type.

2. In the second type, which is presuma-

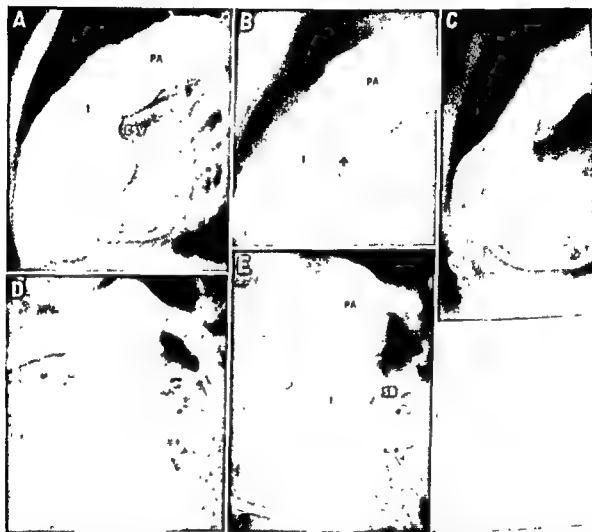

Fig. 217.—Normal right ventricle. Boy, aged 6 (R.I. 470521). During diastole, the infundibulum is dilated into a funnel and its width exceeds that of the pulmonary artery (A and D). During systole, the infundibulum is constricted and its width is then less than that of the normal, open valves and to sinuses of Valvulae. I, infundibulum, PA, pulmonary artery.

extent of displacement of the parietal band. On embryologic grounds, it is understandable that this type of infundibular stenosis is often associated with a ventricular septal defect. Owing to the displacement of the crista and the parietal band ventrally and to the left, the normal closure of the inter-

bly not so common, the *septal* band runs ventrally and to the right and joins the anterior wall of the ventricle more superiorly (Figs. 216 and 399b, p. 432). The left portion of the crista is displaced ventrally. The infundibulum is thereby compressed from behind and from the left, as well as from in-



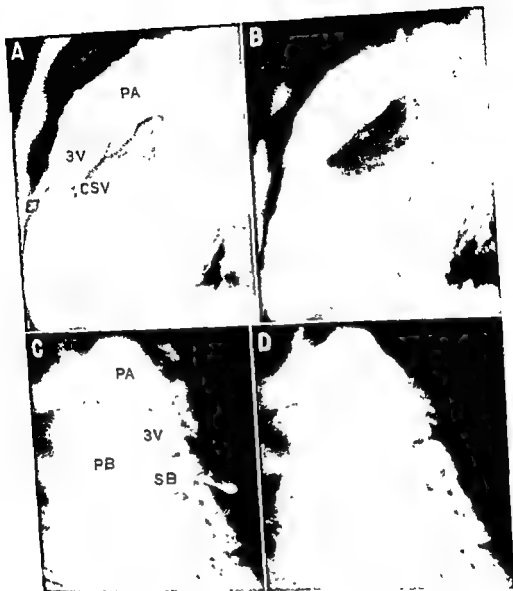

dibawah Pulmonary valve normal CSV, crista supraventricularis, PA, pulmonary artery, PB, parietal band, SB, septal band, 3V, third ventricle.

front. The hypertrophied parietal band has a normal course and there is no associated ventricular septal defect. We have not been able to ascertain the incidence of this isolated anomaly in the course of the septal band. Two such cases are present in our autopsy material.

A combined form, in which both hypertrophied bands of the crista have an abnormal course, is presumably more common. We found three instances in our autopsy material.

A common feature in all these forms is the local constriction of the ostium infundibuli.

Fusion both of the trabeculae below the ostium infundibuli and of the septal band with the papillary muscles has been described, and these conditions are illustrated in Figure 214. Similar anomalies, covered by thickened endocardium and containing small pits and channels, are frequently present at the ostium infundibuli and in the lower part of the third ventricle (Figs. 214 and 216).

**ANGIOCARDIOGRAPHY.**—As a rule, the stenosis is confined to the part around the ostium infundibuli. Transitional cases are found between a tetralogy of Fallot and a ventricular septal defect with a left to right shunt. Angiocardiography should therefore be performed by injection of the contrast medium directly into the right ventricle. This will permit visualization of the anatomic conditions in the outflow tract and demonstration of a possible ventricular septal defect and the relation of the aortic root to it. Associated valvular stenosis will also be depicted.

The tip of the catheter should, if possible, be placed in the apex or, in any event, below the stenosis. If the tip lies in the third ventricle, its anticipated retraction into the sinus part of the ventricle during the injection may not take place. The stenosis will then not be exposed.

For the same reasons as those brought forward in dealing with valvular pulmonary stenosis, it is essential that exposures be made in many phases of the cardiac cycle. During systole—particularly in its final

stage—difficulty may be encountered at angiocardiography in distinguishing between an infundibular stenosis and a normal infundibulum in a state of contraction. The findings during diastole are to some extent decisive for the interpretation. During this phase, the normal infundibulum is dilated into a funnel shape, and its width usually exceeds that of the pulmonary artery (Fig. 217). In stenosis, the ostium infundibuli is never completely dilated. During diastole as well, the bands compress the lumen, and the anterior wall of the ventricle is retracted at the level of the insertion of the infundibular bands. The course of the bands is also changed (Figs. 216 and 219).

In our opinion, 10 of the 14 cases referred to this group represent the aforementioned combined form of infundibular stenosis, for both the parietal and the septal portion of the crista exhibit an abnormal course on the angiocardiogram. Four of them represented simple stenosis with an intact ventricular septum. In the other six a ventricular septal defect could be demonstrated; it was situated in the membranous part of the septum. The aorta was not over-riding.

In the remaining four cases, the essential cause of constriction of the ostium infundibuli was a displacement of the septal band, whereas the effect of the parietal band was slight (Fig. 220). The septal band was hypertrophic, it was greatly displaced to the right and shortened. It produced constriction of the lumen of the ostium infundibuli in the posterior and left parts and, to a lesser extent, in the anterior segment. The ventricular septum was intact in all these cases. Thus the total number of cases of simple infundibular stenosis, with or without valvular stenosis, in which angiocardiographic examination was made amounts to eight.

Infundibular stenosis caused by a change in the course of the parietal band only was diagnosed in six cases. In every case there was an associated ventricular septal defect, and the degree of stenosis was so slight that a left to right shunt was present. These



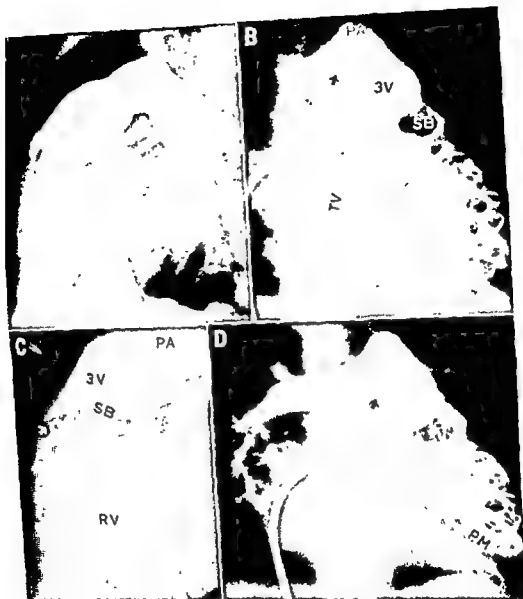

valve, 3V, third ventricle



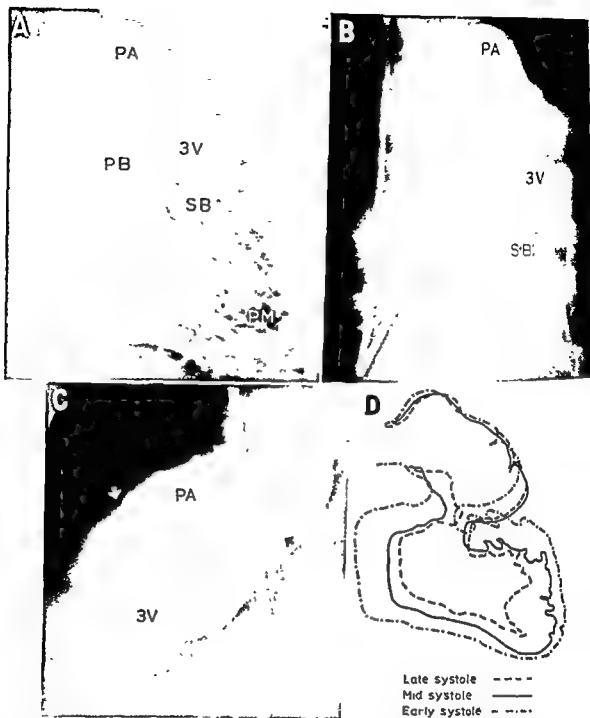

**Fig. 220.**—Infundibular stenosis. Man, aged 28 (K O 240620). Displacement mainly of septal band, but to slight degree of parietal band also. Third ventricle large and encircles pulmonary artery (arrows in C). In B, a tubular bulge in third ventricle overlaps the pulmonary artery (cephalad to 3V). In A, narrow channels are visible at level of septal band. Sinus region is large and extends to left contour of the heart. In C, bulge on anterior aspect (below 3V) represents abnormal insertion of septal band. D, diagram of mode of contraction of right ventricle. During systole, considerable displacement of parietal band caudally and to left, septal band moves in abnormal direction, to left but only inappreciably caudad, incomplete contraction of both sinus region and third ventricle, large residual blood volume. PA, pulmonary artery, PB, parietal band, PM, posterior papillary muscle, SB, septal band, 3V, third ventricle.



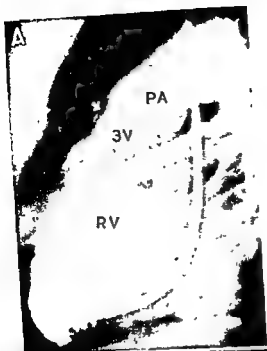

right ventricle, SB, septal band, 3V, third ventricle.





**Fig. 221b.**—Severe simple infundibular stenosis. Boy, aged 10 (K.D. 470602). The ostium infundibuli and adjacent part of the infundibulum are severely stenosed by the circularly constricting parietal and septal bands of the crista supraventricularis, which are greatly displaced and hypertrophied. The blood leaves the sinus of the right ventricle in a narrow jet, which impinges on the anterosuperior wall of the poststenotically dilated pulmonary artery. No stenosis of the pulmonary valve. Ventricular septum intact. The right ventricle is dilated and hypertrophied. PA, pulmonary artery, RV, sinus region of right ventricle. Angiocardiograms were made after transventricular infundibulectomy that did not relieve the obstruction. Later radical resection was performed by open method. This confirmed that no ventricular septal defect was present.

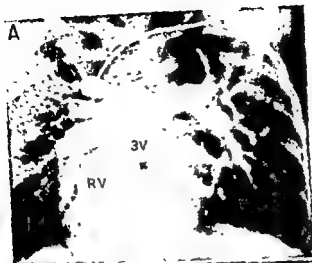

Fig 222 —Infundibular and valvular pulmonary  
13 (GM 391123) Fairly small third ventricle betw  
arrow in C) and infundibular stenosis (lower arrow  
compresses the lumen considerably from the right (c

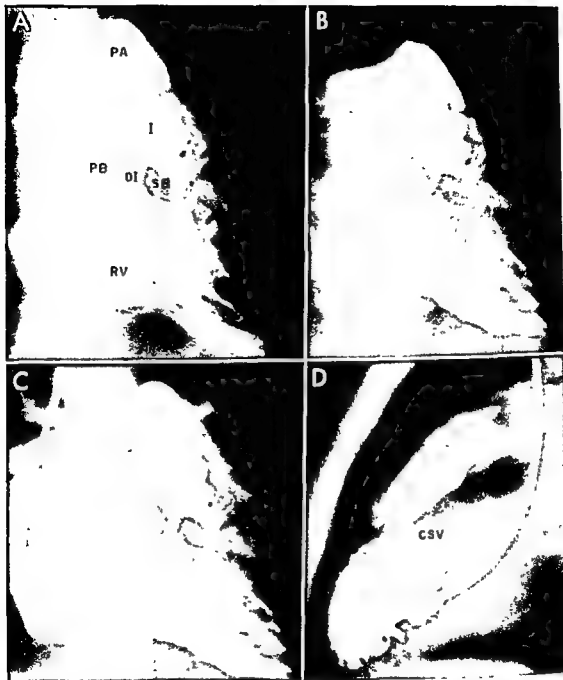

Fig. 223.—Simple infundibular stenosis. Girl, aged 7 (M H 470414). Considerable displacement of both parietal (PB) and septal band (SB) with great constriction of ostium infundibuli (OI) both from the sides (A–C) and from in front (D). Infundibulum of normal width. Ventricular septum intact. I, infundibulum, PA, pulmonary artery, RV, right ventricle, CSV, crista supraventricularis.

cases were therefore classified as ventricular septal defects and are dealt with on page 393.

As may be inferred from Figure 220, D (cf. Fig. 91, p. 87) the abnormal course and insertion of the septal band change the mode of contraction in the infundibulum.

The size of the third ventricle varied con-

the ostium infundibuli are shown in Figures 219 and 221. They were probably caused by fusion of the trabeculae and possibly by thickened endocardium.

The main trunk of the pulmonary artery was dilated in only three cases (Fig. 221, A); in two of them it was associated with valvular stenosis (Fig. 222). In the four other cases in which this combination was



# Pulmonary Atresia with Intact Ventricular Septum

**PULMONARY** atresia generally occurs in association with other malformations, such as ventricular septal defect with overriding aorta ("pseudotruncus") and tricuspid atresia. As an isolated malformation, it is exceedingly rare. The circulatory conditions are the same as in tricuspid atresia, in so far as the right atrium is drained only through a patent foramen ovale or a possible atrial septal defect. The pulmonary circulation is maintained only through a patent ductus arteriosus or, to the extent to which it has had time to develop, by a collateral circuit. Functionally, this is equivalent to a single ventricle, the right ventricle then being merely a blind cavity. In most cases the right ventricle is small (184, 216, 569), but it may be of normal size or even abnormally large (222, 301). The highly pathologic circulation leads to death in early infancy.

Our series contains two such cases, in one of them the right ventricle was of normal size and in the other it was small. In both cases the wall of the right ventricle was greatly hypertrophied.

**GIRL, AGED 3 MONTHS (A K 540610)**—She was premature, with a birth weight of 2.1 kg. She was cyanotic from birth, and heart disease was diagnosed on the first day of life. She gained normally in weight. The cardiac findings were characterized by a pure second sound and a systolic murmur over the apex. The electrocardiogram showed marked right ventricular hypertrophy but no pathologic P waves.

**Roentgenologic examination**—The heart

was moderately enlarged; enlargement was due chiefly to distention of the right atrium. The anterior border of the right ventricle showed increased curvature, as in hypertrophy. A distinct bulge was present in the left superolateral border of the ventricle (Fig. 225a). The main trunk of the pulmonary artery could not be visualized, and the vascularity of the lungs was sparse. The aorta was judged to be of ordinary width.

**Cardiac catheterization**—Pressure was raised in the right ventricle (100/8 mm Hg) but normal pressure in the right atrium, with no abnormally high  $\alpha$  waves (8 mm Hg). The catheter did not pass into the left atrium, and arterial puncture was unsuccessful. No left to right shunt was present at the atrial or ventricular level.

**Angiocardiography**—Contrast medium was injected into the right ventricle (Fig. 225b). The infundibulum and sinus region of the ventricle were slightly dilated. The pulmonary artery did not become filled. The contrast medium remained in the ventricle for an abnormally long time.

was incorrectly interpreted by us as an expression of decreased cardiac output, owing to the numerous arrhythmias which occurred during angiocardiography.

**Autopsy**—The patient died two months later, and autopsy showed a right ventricle of normal size with hypertrophy of the wall (Fig. 225c). The ventricular septum was intact, and the atrioventricular valves were normal. The pulmonary orifice was atresic, as was the main trunk of the pulmonary artery. The foramen ovale was fairly large.

**GIRL, AGED 2½ MONTHS (F.H. 570608)**—She had been cyanotic since birth. She was easily fatigued on feeding, but gained not-





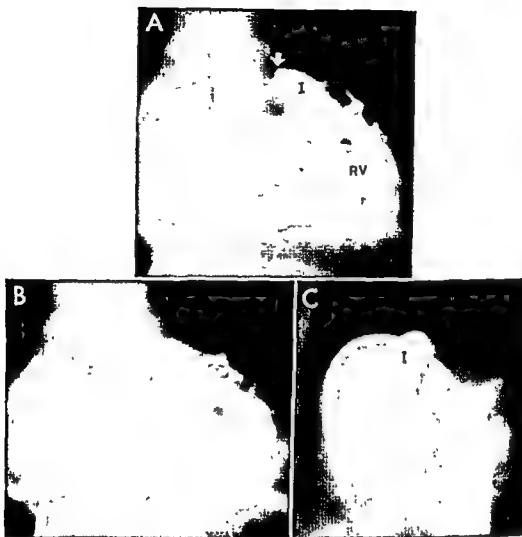

**Fig. 225b.**—Same case as in Figure 225a. Right ventricle large, with marked hypertrophy of wall muscles. Atresia at level of pulmonary orifice (arrow in A). Ventricular septum intact. Leakage to right atrium through orifice of tricuspid valve. I, infundibulum, RV, right ventricle.

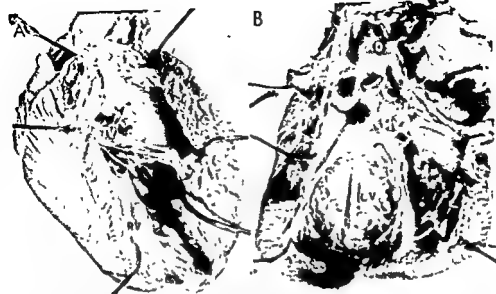

Fig 225a.—Same case as in Figures 225a and 225b. Great hypertrophy of muscles of right ventricle. Atresia at level of pulmonary orifice (arrow). Right ventricle otherwise of normal shape. Ventricular septum intact. Atresia of main trunk of pulmonary artery. Its main branches are present but are narrow. Ductus arteriosus patent and fairly wide and opens into left main branch of pulmonary artery. TV, tricuspid valve, RV, right ventricle, AO, aorta, MV, mitral valve, LV, left ventricle.



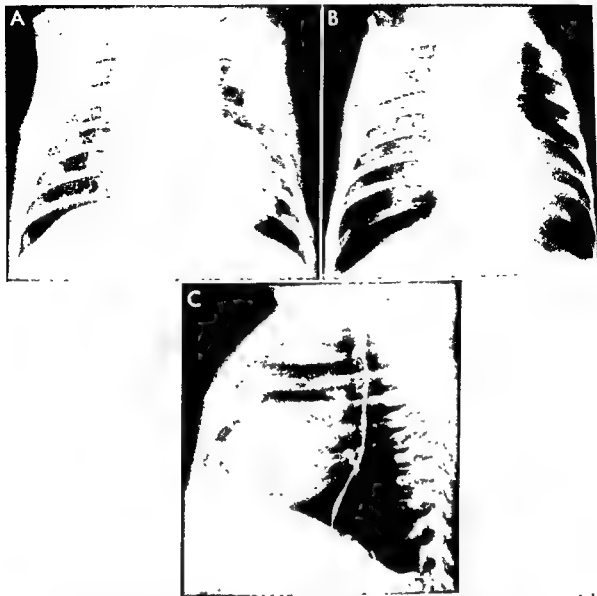

Fig. 226a.—Pulmonary atresia. Girl, aged 2½ months (F.H. 570608). The apex is slightly upturned and rounded. Great enlargement of right atrium. The main trunk and main branches of the pulmonary artery cannot be identified. Great reduction in vascularity of lungs.

mally in weight. The cardiac findings were characterized by an accentuated but pure second sound and a very faint systolic murmur. The electrocardiogram showed signs of right atrial hypertrophy but not ventricular hypertrophy.

**Röntgenologic examination**—Slight enlargement of the heart could be ascribed to dilatation of the right atrium. The apex was upturned and, as in the preceding case, the left border of the ventricle was prominent (Fig 226a). The main trunk of the pulmonary artery was not visualized, the vascularity of the lungs was sparse, and the aorta was somewhat wide. The picture was reminiscent of that in tetralogy of Fallot.

**Cardiac catheterization**—The catheter passed from the right atrium into a ventricle, lying anteriorly, and with a pressure of 132/10 mm Hg. The oxygen saturation in this chamber was 30 per cent, that in the right atrium 35 per cent, and that in the superior and inferior vena cava 40 per cent. Pressure recording in the right atrium showed giant *a* waves (13 mm Hg) and slightly raised mean pressure. The left side of the heart could not be catheterized, and no arterial sample was obtained. When the catheter tip lay in the right ventricle, a small quantity of contrast medium (test dose) was injected under fluoroscopic control. A small cavity, about 2 by 2 cm, was filled, but the most striking feature was that

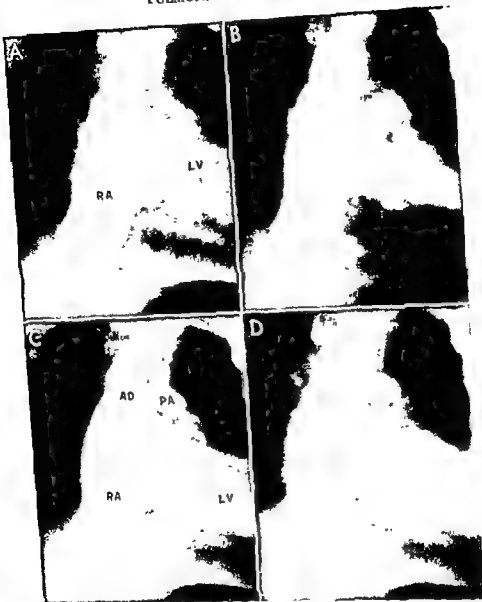

Fig. 226b —Same case as in Figure 226a. The wall of the right ventricle is greatly hypertrophied. Cavity (RV) very small. The pulmonary artery (PA) is filled through a patent ductus arteriosus (arrow in F). The right atrium (RA) is very large; it communicates with the left atrium (LA) through a wide atrial septal defect. The aorta (AO) is given off entirely from the left ventricle (LV). RAA, right auricular appendage (continued)

the contrast medium remained in the cavity, without being transported any farther. Since the injection elicited ventricular tachycardia, the catheter tip had to be withdrawn into the right atrium, into which the final injection of contrast medium was made.

**Angiocardiography**—Large parts of the heart were visualized simultaneously, which made it more difficult to interpret the anatomy,

particularly that of the pulmonary orifice, which was not at first realized to be atresic. In retrospect, when the autopsy findings were available, the small right ventricle—which in

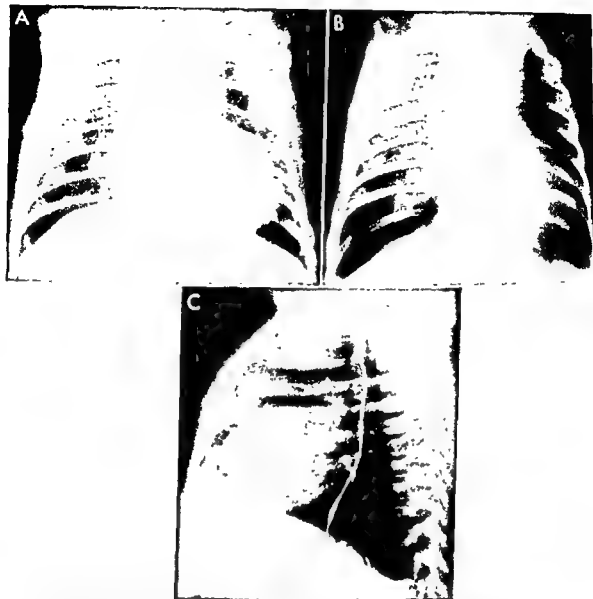

Fig. 226a.—Pulmonary atresia. Girl, aged 2½ months (F.H. 570608). The apex is slightly upturned and rounded. Great enlargement of right atrium. The main trunk and main branches of the pulmonary artery cannot be identified. Great reduction in vascularity of lungs.

mally in weight. The cardiac findings were characterized by an accentuated but pure second sound and a very faint systolic murmur. The electrocardiogram showed signs of right atrial hypertrophy but not ventricular hypertrophy.

*Roentgenologic examination.*—Slight enlargement of the heart could be ascribed to dilatation of the right atrium. The apex was upturned and, as in the preceding case, the left border of the ventricle was prominent (Fig. 226a). The main trunk of the pulmonary artery

*Cardiac catheterization.*—The catheter passed from the right atrium into a ventricle, lying anteriorly, and with a pressure of 132/10 mm Hg. The oxygen saturation in this chamber was 30 per cent, that in the right atrium 35 per cent, and that in the superior and inferior vena cava 40 per cent. Pressure recording in the right atrium showed giant a waves (13 mm Hg) and slightly raised mean pressure. The left side of the heart could not be catheterized, and no arterial sample was obtained. When the catheter lay in the right ventricle, a small quantity of contrast medium (test dose) was injected under fluoroscopic control. A small cavity, about 2 by 2 cm, was filled, but the most striking feature was that

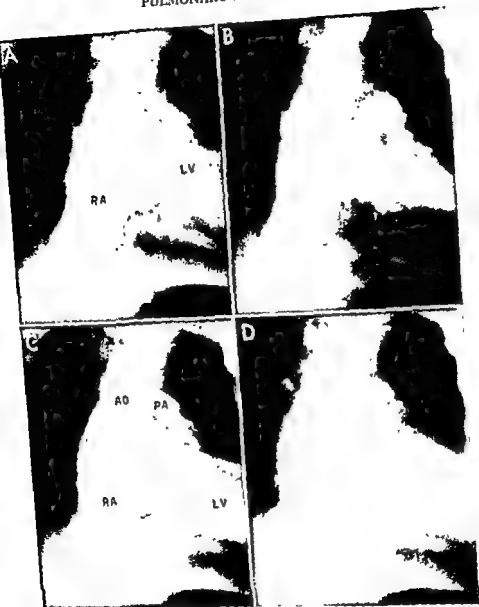

Fig 226b —Same case as in Figure 226a. The wall of the right ventricle is greatly hypertrophied. Cavity (RV) very small. The pulmonary artery (PA) is filled through a patent ductus arteriosus (arrow in F). The right atrium (RA) is very large, it communicates with the left atrium (LA) through a wide atrial septal defect. The aorta (AO) is given off entirely from the left ventricle (LV). RAA, right auricular appendage (continued)

the contrast medium remained in the cavity, without being transported any farther. Since the injection elicited ventricular tachycardia, the catheter tip had to be withdrawn into the right atrium, into which the final injection of contrast was made.

particularly that of the pulmonary orifice, which was not at first realized to be atresic. In retrospect, when the autopsy findings were available, the small right ventricle—which in



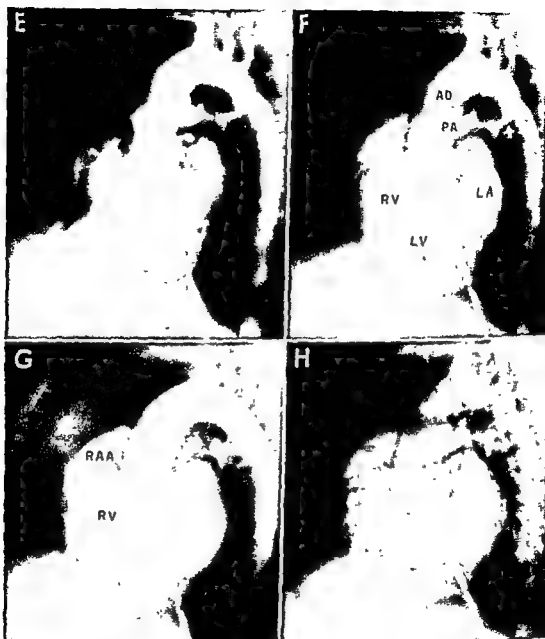

Fig. 226b (cont.)

tum was possible, owing to superimposition of the large right atrium

**Autopsy**—Two weeks after examination, the patient died at the local hospital. At autopsy, the pulmonary orifice was found to be atresic and the main trunk of the pulmonary artery narrow. The other atrioventricular valves were normal. The ductus arteriosus was patent, and the foramen ovale was wide. The ventricular septum was intact and the wall of the right ventricle hypertrophied.

A feature of interest is that a distinct bulge in the left superior border of the heart on the roentgenograms could be ascribed in one case to dilatation of the infundibulum and superior part of the sinus region of the right ventricle (Figs. 225a and b). In the other case the bulge was due to hypertrophy of the left ventricle (Figs. 226a and b). The cardiac outline had the appearance usually stated to be characteristic of tricuspid atresia (p. 700). This illustrates the difficulty of using this particular feature as a basis for a differential diagnosis.

In both cases it should have been possible to make a correct diagnosis based on the findings at catheterization and angiocardiology, but deficient knowledge of this

type of malformation led to misinterpretation of the findings. In our series, such high pressure in a venous chamber as in these two cases had not occurred at such an early age except in exceedingly severe pulmonary stenosis or atresia. Nor had retention of contrast medium in an enclosed cavity, which lacked a vascular appearance, been seen in other cases. In our opinion, injection of a small quantity of contrast medium into the venous chamber, under fluoroscopic control, is practically decisive for the diagnosis. This test injection should determine the subsequent angiocardigraphic procedure. If the ventricle is small, the final injection of contrast medium should be made into the right atrium; if it is of ordinary size, the medium may be injected into the right ventricle.

In both these cases cardiac catheterization was incomplete, but even if all the chambers of the heart had been catheterized, the diagnosis could not have been established without angiocardigraphic examination, for severe pulmonary stenosis with a large right to left interatrial shunt may present the same features at catheterization.

## Stenosis or Atresia of Pulmonary Artery Branches

**STENOSIS** or atresia of the pulmonary artery branches is not infrequently present in combination with intracardiac malformations (231, 236, 494, 501). Considerably more cases would certainly be diagnosed if, at cardiac catheterization, the pressure were always recorded continuously on passage of the catheter from the PCV position to the main trunk of the pulmonary artery (Fig. 227). However, with this procedure, only those stenoses are detected which involve the branches explored by the catheter. At angiocardiology, on the contrary, the anatomy of the whole vascular tree is depicted, so that all the branches can be evaluated. It can therefore be expected that increasing use of angiocardiology will lead to more frequent demonstration of these malformations.

Emanuel and Pattinson (236) stated, on the basis of reports in the literature and experience in their own cases, that in combination with malformation of the bulbus cordis, there is absence of the *left* pulmonary artery branch alone. On the other hand, if the heart is normal or malformations not involving the bulbus cordis are present, it is usually the *right* pulmonary artery branch that is absent. This statement does not agree with the findings in our series.

We have observed 14 cases of stenosis or atresia of one or both main branches of the pulmonary artery in combination with various intracardiac malformations. Thus

atresia of the left branch was present in one case of tricuspid atresia, one of mitral atresia, one of transposition of the great vessels, and one of tetralogy of Fallot. Atresia of the right branch was observed in two cases of tetralogy of Fallot and one of truncus arteriosus communis. Stenosis of the left branch was present in one case of tetralogy of Fallot. Stenosis of the right branch was observed in two cases of valvular pulmonary stenosis, two cases of valvular and infundibular stenosis, and one case of supravalvular pulmonary stenosis. Finally, stenosis of both branches was found in one case of valvular pulmonary stenosis. Angiocardigraphic studies were made in every case. Poststenotic dilatation was invariably demonstrated.

Stenosis at the site of origin of the main branches may be caused by a constricting pericardium or be associated with an extension of fibrous bands from the ligamentum arteriosum (619).

As an isolated malformation, stenosis (311, 490) or atresia (7, 259) of the pulmonary artery branches is rare. Hypoplasia of the main trunk of the pulmonary artery alone is also uncommon (703). Our series contains one case of a membranous impediment in the main trunk slightly distal to the valve. Since the clinical features were identical with those of valvular pulmonary stenosis, this case has been assigned to the relevant section (p. 222).

Multiple stenoses of the peripheral ar-

teries of the lung, in all probability of congenital nature, seem to have been described first by Arvidsson, Möller, and Karnell (21, 23, 490). A familial occurrence was present in two of their cases, as in two cases reported by Van Epps (665).

According to the literature, roentgenologic examination in such cases shows the pulmonary trunk and its main branches to be hypoplastic, of ordinary width or dilated. The central vessels have been described as regular in several cases, and occasionally as aneurysmally dilated. The peripheral vessels have been evaluated as of ordinary width or narrow. Signs of hypertrophy or

case was classified as primary pulmonary hypertension. Dr. G. Jonsson suggested to us the presence of multiple peripheral stenoses; this could be confirmed by a further analysis of the angiocardiograms. The salient features in these cases were as follows.

**BOY, AGED 6 YEARS (C.G. 490706).**—He had had frequent respiratory tract infections. Since he started to walk he had been easily fatigued on exertion; he was particularly troubled by dyspnea, but had never been cyanotic. His development was normal. The heart sounds were normal. A grade 3 systolic murmur was audible over the second left intercostal space and was transmitted to the left axilla. The electrocardiogram was normal.

**Cardiac catheterization.**—The catheter



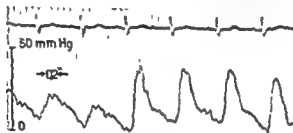

**Fig. 227.**—Stenosis of the right pulmonary artery branch. Girl, aged 17 (Case 78/56) with atrial septal defect. Pressure recorded on withdrawal of the catheter from the right branch of the pulmonary artery to the main trunk.

possibly dilatation of the right ventricle have also been observed. It has been stressed that in many cases the peripheral branches in the hilum are wider than the central ones, so that a tentative diagnosis can be made at ordinary roentgenologic examination (311). Experience particularly in cases studied by selective angiocardiography (23, 311) has shown that the degree and shape of stenosis vary greatly. All transitions have been observed between slight indentation of the vessel and atresia, and between membranous and elongated stenosis.

Our series includes two cases. In one, stenoses were observed in the branches of the left pulmonary artery. Considerable stenosis of the right main branch prevented visualization of its branches, which could not therefore be evaluated. In the other case the peripheral stenoses were present bilaterally. In the first edition of this book, this

passed through the left pulmonary artery.

atrium 1 mm Hg. The catheter passed through a patent foramen ovale into the left atrium (pressure 4 mm Hg), left ventricle (81/6), and pulmonary vein. In the PCA position in the right lung, no typical arterial pulse curve was recorded, but a damped curve with a mean pressure of 7 mm Hg. No shunts were present. The arterial oxygen saturation was 97 per cent.

**Roentgenologic examination.**—The vascularity in the right lung was greatly reduced, and both the central and the peripheral branches were very narrow. In the left lung, the vessels were dilated and both the central and the peripheral branches were normal.

(226, 226) It showed the presence of



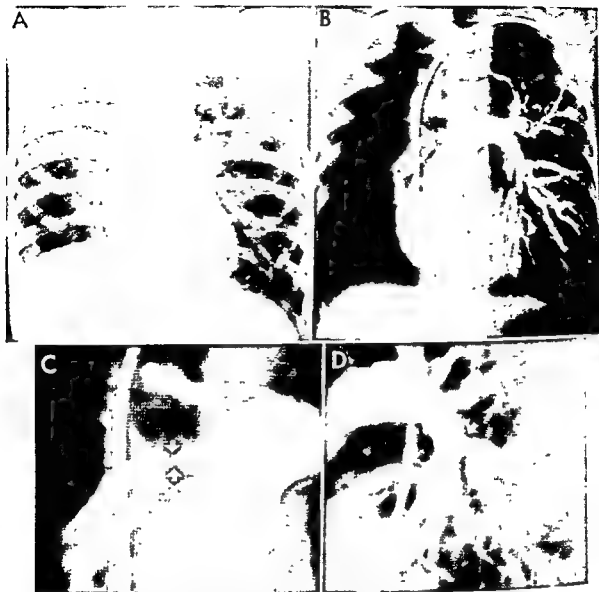

Fig. 228.—Stenosis of pulmonary artery branches. Boy, aged 6 (CG 490706) Marked stenosis of right branch of pulmonary artery, about 2 cm distal to bifurcation (arrows point to stenosis) Distal to the stenosis, the pulmonary artery branches are very narrow. Normal branching on left side Some irregularity in outline of occasional branches and stenosis can be observed

multiple stenoses and poststenotic dilatation of several vessel branches in the left lung, considerable stenosis of the right pulmonary artery, and minimal central branches

GIRL, AGED 4 YEARS (MJ 490620).—The parents had not noticed any symptoms until the past year A murmur had been detected on a routine examination Since then, she had

faint continuous murmur was audible round the whole thorax The electrocardiogram showed right ventricular hypertrophy

Cardiac catheterization—The pressure in the right ventricle was 82/4 mm Hg The catheter could not be advanced into the pulmonary artery (it was introduced through the saphe-

passed through a patent foramen ovale, also a right to left interatrial shunt was demonstrated, with an oxygen saturation of 97 per cent in the pulmonary venous blood and 89 per cent in the arterial blood

Roentgenologic examination—The main trunk of the pulmonary artery was slightly di-

**Angiocardiography**—Contrast medium was injected into the right ventricle. It showed considerable variations in caliber in the main trunk and main branches of the pulmonary artery in systole and diastole, as well as multi-

nostis. Judging by the findings on angiocardiography, the flow through the stenosis must have been extremely small, and the murmur due to it therefore had so little energy that it was inaudible at this great depth.

Multiple stenoses of the pulmonary artery branches produce such a great increase



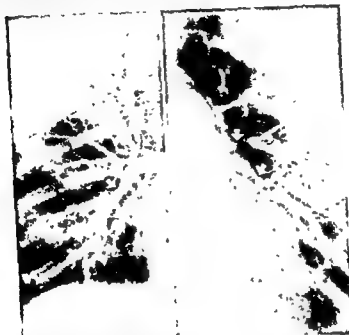

**Fig 229.**—Stenosis of pulmonary artery branches. Girl, aged 3 (M.J. 490620) Stenosis of practically all the pulmonary artery branches on both sides, and poststenotic dilatation of several branches (arrows point to most marked stenoses).

ple stenoses and suggested poststenotic dilatation of the branches in the hilum and peripheral to it on both sides (Fig 229).

The presence of a continuous murmur in peripheral stenoses of the pulmonary artery branches has been described by Moller (490) and has also been demonstrated in experimentally induced stenosis (231). In our first case, there was a pure systolic murmur. It was localized to the left side and was evidently not caused by the ste-

in resistance that a rise in pressure occurs in the right ventricle, together with hypertrophy. Atresia or severe stenosis of only one main branch does not, on the contrary, result in any marked rise in pressure at rest. During exercise, however, there is reason to expect a greater rise than normal, owing to the reduced vascular bed. No exercise tolerance test could be made in our cases. Because of the increased respiratory dead space, the ventilatory work can be anticipated to be greater than normal.

## Pulmonary Stenosis with Ventricular Septal Defect and Right to Left Shunt (Tetralogy of Fallot)

THE TETRALOGY of Fallot is a combination of: (1) pulmonary stenosis, (2) subaortic ventricular septal defect, (3) over-riding aorta, and (4) hypertrophy of the right ventricle due to the three malformations. Their origin is dependent on the evolution of the truncus-conus ridge (see p. 38). This association of anomalies gives rise to a characteristic picture, its degree of severity varying considerably with the anatomy of the malformations. The degree of pulmonary stenosis is the chief decisive factor. Thus, the more severe the stenosis, the greater the diminution in pulmonary blood flow and the larger the shunt. The difficulty of evaluating the degree of over-riding of the aorta has been discussed in connection with the description of the anatomy of ventricular septal defects (p. 339). The borderline between a tetralogy of Fallot and pulmonary stenosis with normal aortic root is indefinite. Severe pulmonary stenosis with a ventricular septal defect may be associated with a large right to left shunt and a clinical picture identical to that of tetralogy of Fallot, even when the aortic root is in normal position (Fig. 127, p. 140). In our series, we have therefore classified such cases under tetralogy of Fallot (see the classification of pulmonary stenosis, p. 138). Additional variations in the signs and symptoms are caused by the development of collateral branches to the pulmonary circulation.

The most extreme degree of pulmonary

stenosis is atresia. According to Taussig (650), cases both of pulmonary stenosis and of atresia were included in the description given by Fallot in 1888. Tetralogy of Fallot is often used to denote cases of stenosis only, whereas those of atresia have been denoted as "pseudotruncus" or as "truncus aorticus" (650). Functionally, the difference is merely one of degree. It may sometimes be impossible on clinical examination to determine whether or not there is any blood flow through the pulmonary orifice. In such cases, the clinical picture is entirely dependent on the size of the pulmonary flow maintained by a patent ductus arteriosus or by collaterals from the bronchial arteries. Clinically, a true truncus arteriosus with aplasia of both branches of the pulmonary artery, the lungs being supplied only through the bronchial arteries, cannot be distinguished from tetralogy of Fallot with pulmonary atresia, closed ductus arteriosus and collateral circulation through the bronchial arteries. The distinction is embryologic and anatomic and is of no clinical importance. Consequently, we have chosen to classify both these types as tetralogy of Fallot with pulmonary atresia (see p. 330).

As a rule, the pulmonary stenosis is infundibular, the whole infundibulum being constricted into a long, narrow channel. It may, however, be confined to the ostium infundibuli, in which case a third ventricle of variable size is formed between the stenosis and the valve. Valvular stenosis alone

is an infrequent finding, whereas combined valvular and infundibular stenosis is common (see further p. 283).

The foramen ovale is remarkably often patent in tetralogy of Fallot, according to Abbott, this applied in 29 of 73 cases (cit. Edwards (216)). There is sometimes a wide interatrial communication which, under certain conditions, may also permit a large right to left shunt. In about 25 per cent of all cases there is a right-sided aortic arch (216, 465).

From the hemodynamic viewpoint, the essential factor is a shunt from the right ventricle to the aorta, which results in arterial oxygen unsaturation, a decrease in pulmonary blood flow, and an increase in systemic flow. As a compensation for the anoxia, polycythemia develops. Bing *et al* (58) and Graf and Mannheim (465) found oxygen consumption decreased in such patients, whereas Morse and Cassels (192) found it to be normal. In the most severe cases, the patients die soon after birth, but when pulmonary stenosis is mild, they may live until middle age. The most common cause of death in the former category is cerebral anoxia, and in the milder cases, with survival for a longer time, death is usually due to heart failure, bacterial endocarditis, cerebral abscess, or cerebral thrombosis.

Tetralogy of Fallot

1911

1912

1913

Our series includes 63 cases of tetralogy of Fallot. Dextrocardia was present in four of them. One patient had atresia of the left main branch of the pulmonary artery and stenosis at the site of origin of the right branch. Pulmonary atresia was present in seven cases. Briefly, these seven cases presented the following additional features.

Boy, AGED 8 YEARS (L.R. 460604).—There was a patent ductus arteriosus, as well as a wide bronchial artery, which maintained a

giocardiography. The main trunk of the pulmonary artery was filled with contrast medium only from the ductus arteriosus and was atretic at the orifice.

Boy, AGED 2 MONTHS (R.N. 530327).—The only source of blood supply to the lungs was through poorly developed bronchial arteries. The diagnosis was based on cardiac catheterization and angiocardiology. Cyanosis was severe. The case might also have been one of truncus arteriosus with aplasia of both branches of the pulmonary artery. Only autopsy could have permitted a differential diagnosis.

Girl, AGED 15 MONTHS (E.B. 510822).—The pulmonary circulation received its blood supply only through the bronchial arteries. Cyanosis was severe. Angiocardiology was not performed. Autopsy disclosed atresia of the pulmonary artery.

Boy, AGED 4 MONTHS (B.L. 520819).—The blood supply to the pulmonary artery took place through a patent ductus arteriosus. An atrial septal defect was also present. The diagnosis was made by cardiac catheterization and angiocardiology, and was verified at autopsy six months later. It was then found that, in addition, a pulmonary vein opened into the coronary sinus.

Boy, AGED 10 YEARS (M.C. 470601).—The pulmonary circulation was supplied only through collaterals from systemic arteries. On angiocardiology, neither the main trunk of the pulmonary artery nor its main branches were filled with contrast medium. The aorta took its origin entirely from the left ventricle.

The patient was not cyanotic.

Boy, AGED 11 YEARS (A.V. 510901).—On angiocardiology, both main branches of the pulmonary artery were filled from systemic collaterals, but the main trunk of the pulmonary artery was not filled. The patient was not cyanotic. The case was severely d

## CLINICAL FEATURES

Retarded physical development is characteristic of all congenital heart diseases with pronounced cyanosis (465, 650). Fig.

## Pulmonary Stenosis with Ventricular Septal Defect and Right to Left Shunt (Tetralogy of Fallot)

THE TETRALOGY of Fallot is a combination of (1) pulmonary stenosis, (2) subaortic ventricular septal defect, (3) over-riding aorta, and (4) hypertrophy of the right ventricle due to the three malformations. Their origin is dependent on the evolution of the truncus-conus ridge (see p. 38). This association of anomalies gives rise to a characteristic picture, its degree of severity varying considerably with the anatomy of the malformations. The degree of pulmonary stenosis is the chief decisive factor. Thus, the more severe the stenosis, the greater the diminution in pulmonary blood flow and the larger the shunt. The difficulty of evaluating the degree of over-riding of the aorta has been discussed in connection with the description of the anatomy of ventricular septal defects (p. 339). The borderline between a tetralogy of Fallot and pulmonary stenosis with normal aortic root is indefinite. Severe pulmonary stenosis with a ventricular septal defect may be associated with a large right to left shunt and a clinical picture identical to that of tetralogy of Fallot, even when the aortic root is in normal position (Fig. 127, p. 140). In our series, we have therefore classified such cases under tetralogy of Fallot (see the classification of pulmonary stenosis, p. 138). Additional variations in the signs and symptoms are caused by the development of collateral branches to the pulmonary circulation.

The most extreme degree of pulmonary

stenosis is atresia. According to Taussig (650), cases both of pulmonary stenosis and of atresia were included in the description given by Fallot in 1888. Tetralogy of Fallot is often used to denote cases of stenosis only, whereas those of atresia have been denoted as "pseudotruncus" or as "truncus aorticus" (650). Functionally, the difference is merely one of degree. It may sometimes be impossible on clinical examination to determine whether or not there is any blood flow through the pulmonary orifice. In such cases, the clinical picture is entirely dependent on the size of the pulmonary flow maintained by a patent ductus arteriosus or by collaterals from the bronchial arteries. Clinically, a true truncus arteriosus with aplasia of both branches of the pulmonary artery, the lungs being supplied only through the bronchial arteries, cannot be distinguished from tetralogy of Fallot with pulmonary atresia, closed ductus arteriosus and collateral circulation through the bronchial arteries. The distinction is embryologic and anatomic and is of no clinical importance. Consequently, we have chosen to classify both these types as tetralogy of Fallot with pulmonary atresia (see p. 330).

As a rule, the pulmonary stenosis is infundibular, the whole infundibulum being constricted into a long, narrow channel. It may, however, be confined to the ostium infundibuli, in which case a third ventricle of variable size is formed between the stenosis and the valve. Valvular stenosis alone

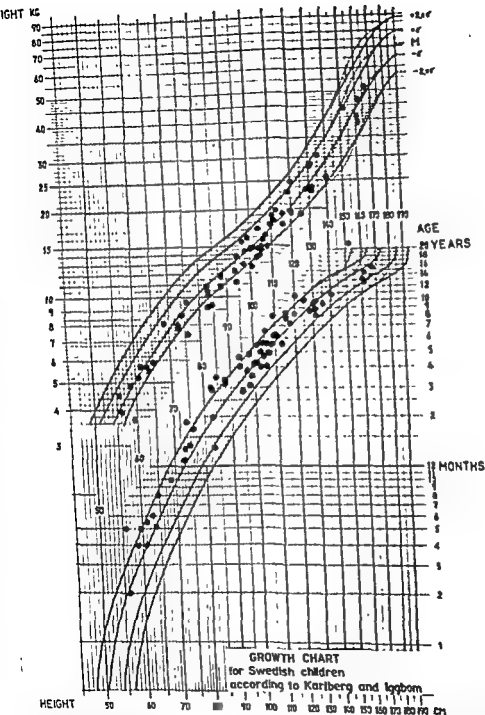

Fig 2III —Physical development of 63 children with tetralogy of Fallot. Stunting of growth is evident. (The relevant growth chart was kindly placed at our disposal by Drs P. Karlberg and S Iggbom [374, 375] )

ure 230 shows the age distribution and physical development in our cases. Stunting of growth is evident.

Cyanosis is the most prominent symptom. In the most severe cases, it is noticeable from birth, but it may sometimes appear only after several years, when physical exertion is greater. The degree of cyanosis is dependent on the absolute quantity of reduced hemoglobin in the capillary blood and not only on arterial oxygen saturation (445), consequently, it becomes more marked when polycythemia develops. There is sometimes no increase in hemoglobin concentration. In such cases, hemoglobin saturation of the blood corpuscles is low, and there is reason to suspect iron deficiency (492, 542). If iron is administered,

of our patients. A squatting position was adopted by 35 of the children; 13 of them were so young that this symptom could not be evaluated. Taussig (650) pointed out the importance of this symptom in patients with an inadequate pulmonary blood flow and stated that "all these children are able to get their breath more easily in this position." According to Lurie (446), the venous return to the heart is improved in the squatting position, and this explains the relief it affords. Brotmacher (104, 105) found an increase in systemic flow confined to the upper part of the body with an increase in oxygen tension. The arterial oxygen saturation returned more rapidly to the resting level after exercise if the patient was in the squatting position.

TABLE 5.—ONSET OF CYANOSIS IN 62 CASES OF TETRALOGY OF FALLOT\*

No OF CASES	AGE			
	0-1 Mo	1-11 Mo	1-3 Yr	4-7 Yr
	23	23	13	3

\*One patient aged 5 months, with pseudotruncus was not cyanotic

polycythemia develops. The hemoglobin metabolism is raised (542). One of us (363) has found that the red blood corpuscles have a shortened survival time (60 to 80 days).

Many of our patients did not exhibit cyanosis until after they were 1 year old (Table 5). Only 1 was acyanotic at the time of examination. Cyanosis is usually the reason why congenital heart disease is suspected. In 19 of our patients the disease was detected in the course of a routine medical examination, when a murmur was heard. Hourglass nails and clubbing of the fingers and toes were present in all but seven children over 1 year of age, and a high hemoglobin concentration (between 15 and 26 Gm per 100 cc) in all but nine, four of whom were less than 5 months old. Dyspnea on exertion was present in 38 cases

~Spells of unconsciousness and sometimes convulsions are more common during the first year of life, they had occurred in 19

PHYSICAL WORKING CAPACITY.—As a result of the right to left shunt, the oxygen transport of the circulatory system is ineffective, and the physical working capacity is therefore low. The effective stroke volume, i.e., the quantity of blood per heart beat which passes from the pulmonary to the systemic circulation, is small. The arterial oxygen saturation falls during exertion, and the low oxygen tension in the tissues limits the patient's ability to carry out physical work. Cerebral anoxia may even become so severe that unconsciousness supervenes. This does not necessarily imply that the oxygen-transporting ability of the circulation has reached its maximum. We have observed cases in which the arterial oxygen saturation fell during exercise to 30 to 40 per cent and the patient was unable to continue, despite a pulse rate no higher than 130 per minute. In some cases, on the other hand, the exercise tolerance test could be continued until the pulse rate had reached about 170 per minute, the arterial oxygen saturation then having fallen to 40 to 50 per cent.

Since most of our patients were small children, it was not as a rule possible to make an exercise tolerance test. The degree of disablement was therefore evaluated only on the basis of the history and of the observations during hospitalization. Thirty-three patients were severely disabled (un-

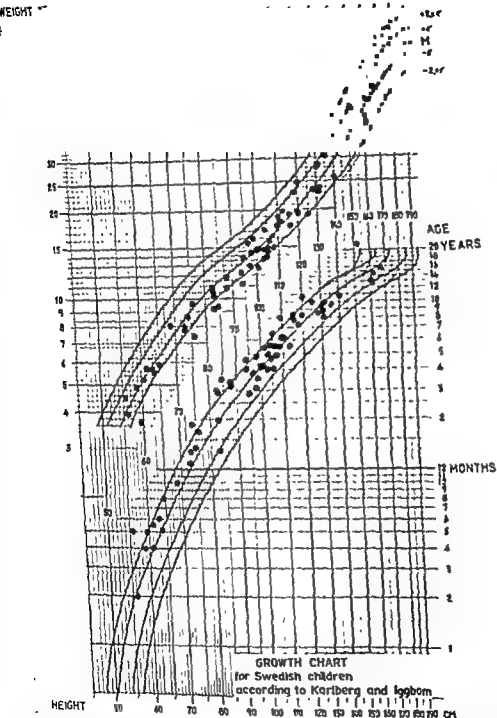

Fig 230 — Physical development of 63 children with tetralogy of Fallot. Stunting of growth is evident. (The relevant growth chart was kindly placed at our disposal by Drs P Karlberg and S Iggbom [374, 375].)



able to walk more than 100 meters on the level). This group includes 16 infants who were referred to hospital at this early age owing to the severity of their symptoms. Moderate disability was present in 17 cases (able to walk 100 to 1,000 meters) and slight disability in 14 cases (able to walk for some distance but lacking normal freedom of movement). Some improvement in the condition is often found after the first year of life, in that the severe attacks cease. On the other hand, both the degree of disablement and the cyanosis become more apparent when the patient has started to walk and thereby undergoes greater strain.

In two cases a Blalock-Taussig operation had been performed earlier. Although the anastomosis functioned, the flow was inadequate and both patients were still deeply cyanotic.

### PHYSICAL SIGNS

**PALPATION OF THE PRECORDIUM.**—Larsen and Mannheim (465) and Métienu and Durand (202) have stressed that precordial heave is common, but the former authors have also emphasized that this phenomenon is presumably due in many cases to a malformation of the thorax of noncardiac origin. In our series, this symptom was marked in five cases, and a slight precordial heave was noted in 11 cases. This contrasts to a certain extent with the roentgenologic findings of a normal-sized heart in most cases of tetralogy of Fallot, but can be explained on the grounds of the marked right ventricular hypertrophy. As a result, the apex beat was faint or not palpable in all our cases, whereas a distinct parasternal lift was observed in 15 cases.

**SOUNDS AND MURMURS**—The first heart sound is normal and is most distinct over the apex (554). Varying descriptions have been given of the second heart sound. Some authors (107, 554) have stated that it is weak or absent over the pulmonary area. Others (36, 202, 650, 713), have pointed out that it is often heard most distinctly and may even be accentuated over the second left interspace. The second sound is

generally regarded to be caused by the closing of the aortic valve. This can easily be demonstrated on the phonocardiogram. When the aorta is over-riding, the valve lies closer to the anterior thoracic wall than normally, and the flow through the aorta is increased. The flow through the pulmonary artery, on the contrary, is reduced, the pressure is low and the orifice often lies more dorsally than normal (see Angiocardiography, p. 295). The sound phenomenon most characteristic of tetralogy of Fallot is therefore the pure second sound, which usually is accentuated over the pulmonary area (Fig. 231). In nine of our 54 cases in which the phonocardiogram was recorded, it was nevertheless possible to observe a faint pulmonary component with a splitting varying between 0.02 and 0.08 sec (Fig. 232, A). It was, however, so faint that it was not audible on auscultation. In their series, Leatham and Wertzman (418) found that the pulmonary component did not appear until after a Blalock-Taussig operation or after valvulotomy.

The systolic murmur is not uniform, with regard to the intensity, to the position in the pulse period or to the site on the precordium at which it is loudest. This is not surprising, in view of the facts brought forward with respect to the systolic murmur in various types of pulmonary stenosis with normal aortic root (see p. 146). In tetralogy of Fallot, there is often combined valvular and infundibular stenosis. The narrow channel into which the infundibulum is converted is presumably of greater importance for the systolic murmur (202, 650). Since there is a ventricular septal defect, there is no difficulty in emptying the right ventricle. Consequently, systole is not prolonged, and the cardiac output through the infundibular or valvular stenosis becomes pathologically decreased. This explains Brown's observation (107) that the systolic murmur is often weaker in tetralogy of Fallot than in "isolated" pulmonary stenosis.

A systolic murmur was present in 57 of our 63 cases. In 42, it was heard and re-

## TETRALOGY OF FALLOT

corded most distinctly in the third or fourth left interspace and in 15 over the pulmonary area. In 18 cases the murmur was classified as loud, in 33 as moderate, and in six as faint. No systolic murmur could be detected in six cases. In three cases, a continuous murmur was audible on both sides of the thorax, owing to large bronchial ar-

teries. In typical cases, the murmur was early systolic, i.e., that characteristic of infundibular stenosis, this is evident from Figure 231. Exceptions were, however, found. Figure 232, B, shows a continuous murmur during the whole of systole, but, surprisingly enough, no definite continuous murmur could be either heard or re-



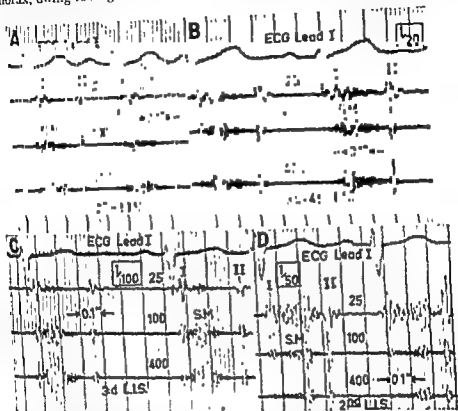

Fig. 231.—Phonocardiograms in four cases of tetralogy of Fallot. A, boy, aged 3 (BS 500122). B, boy, aged 5 (LL 470607). C, boy, aged 6 (GR 460930). D, boy, aged 5 (KJ 480422). In all, infundibular stenosis was shown on angiocardiograms. Note early systolic murmur. The aortic component of the 2nd sound has large amplitudes, no pulmonary component. Boxed figures denote degree of amplification, other figures denote standard frequencies of the filters. L/S, left interspace, SM, systolic murmur.

teries. In typical cases, the murmur was early systolic, i.e., that characteristic of infundibular stenosis, this is evident from Figure 231. Exceptions were, however, found. Figure 232, B, shows a continuous murmur during the whole of systole, but, surprisingly enough, no definite continuous murmur could be either heard or re-

showed great improvement. The continuous murmur was a definite indication of a functioning anastomosis.

Thus, in tetralogy of Fallot, a moderately loud, often early systolic murmur is heard, usually most distinctly in the left third interspace. A strong or accentuated second sound, which is always pure and not split, is audible over the base, to the left of the sternum. Neither a precordial bulge nor a

able to walk more than 100 meters on the level). This group includes 16 infants who were referred to hospital at this early age owing to the severity of their symptoms. Moderate disability was present in 17 cases (able to walk 100 to 1,000 meters) and slight disability in 14 cases (able to walk for some distance but lacking normal freedom of movement). Some improvement in the condition is often found after the first year of life, in that the severe attacks cease. On the other hand, both the degree of disablement and the cyanosis become more apparent when the patient has started to walk and thereby undergoes greater strain.

In two cases a Blalock-Taussig operation had been performed earlier. Although the anastomosis functioned, the flow was inadequate and both patients were still deeply cyanotic.

### PHYSICAL SIGNS

**PALPATION OF THE PRECORDIUM.**—Larsen and Mannheim (465) and Méroux and Durand (202) have stressed that precordial heave is common, but the former authors have also emphasized that this phenomenon is presumably due in many cases to a malformation of the thorax of noncardiac origin. In our series, this symptom was marked in five cases, and a slight precordial heave was noted in 11 cases. This contrasts to a certain extent with the roentgenologic findings of a normal-sized heart in most cases of tetralogy of Fallot, but can be explained on the grounds of the marked right ventricular hypertrophy. As a result, the apex beat was faint or not palpable in all our cases, whereas a distinct parasternal lift was observed in 15 cases.

**SOUNDS AND MURMURS.**—The first heart sound is normal and is most distinct over the apex (554). Varying descriptions have been given of the second heart sound. Some authors (107, 554) have stated that it is weak or absent over the pulmonary area. Others (36, 202, 650, 713), have pointed out that it is often heard most distinctly and may even be accentuated over the second left interspace. The second sound is

generally regarded to be caused by the closing of the aortic valve. This can easily be demonstrated on the phonocardiogram. When the aorta is over-riding, the valve lies closer to the anterior thoracic wall than normally, and the flow through the aorta is increased. The flow through the pulmonary artery, on the contrary, is reduced, the pressure is low and the orifice often lies more dorsally than normal (see Angiocardiography, p. 295). The sound phenomenon most characteristic of tetralogy of Fallot is therefore the pure second sound, which usually is accentuated over the pulmonary area (Fig. 231). In nine of our 54 cases in which the phonocardiogram was recorded, it was nevertheless possible to observe a faint pulmonary component with a splitting varying between 0.02 and 0.08 sec (Fig. 232, A). It was, however, so faint that it was not audible on auscultation. In their series, Leatham and Weitzman (418) found that the pulmonary component did not appear until after a Blalock-Taussig operation or after valvulotomy.

The systolic murmur is not uniform, with regard to the intensity, to the position in the pulse period or to the site on the precordium at which it is loudest. This is not surprising, in view of the facts brought forward with respect to the systolic murmur in various types of pulmonary stenosis with normal aortic root (see p. 146). In tetralogy of Fallot, there is often combined valvular and infundibular stenosis. The narrow channel into which the infundibulum is converted is presumably of greater importance for the systolic murmur (202, 650). Since there is a ventricular septal defect, there is no difficulty in emptying the right ventricle. Consequently, systole is not prolonged, and the cardiac output through the infundibular or valvular stenosis becomes pathologically decreased. This explains Brown's observation (107) that the systolic murmur is often weaker in tetralogy of Fallot than in "isolated" pulmonary stenosis.

A systolic murmur was present in 57 of our 63 cases. In 42, it was heard and re-

parasternal lift is uncommon. Variations in the findings on palpation and auscultation may be noted; they are most frequently due to complicating anomalies or to a less characteristic manifestation of the disease. A diagnosis of tetralogy of Fallot based on physical examination alone is presumably only a probable diagnosis.

### ELECTROCARDIOGRAPHY

The electrocardiogram in tetralogy of Fallot is characterized mainly by hypertrophy of the right ventricle. Although the changes are not as marked as those that may be seen in pulmonary stenosis with intact ventricular septum, they are found more consistently. The QRS complex typical of right ventricular hypertrophy, with a tall R wave and a small S wave to the right over the precordium and a small R wave and a deep S wave to the left, is almost invariably present in tetralogy of Fallot. The CG was normal in only four of our cases. The patients were between 2 and 5 months old, and right ventricular hypertrophy was not yet sufficiently developed to differ from the normal ECG in such young infants. An abnormally tall R and  $V_1$  was present in all but the four infants just mentioned and in the cases with dextrocardia. A tall R wave in VR was, on the other hand, less common. A prolonged ventricular activation time in  $V_1$  was recorded in scarcely half of the cases and then amounted to 0.04 sec. Only in four cases was it as long as 0.06 sec.

A right bundle-branch block was found in none of our patients, but a first degree A-V block with a P-Q interval measuring 0.26 sec was present in one case. In contrast to pulmonary stenosis with intact ventricular septum, the T waves in this group of patients were not pathologic. Abnormally high P waves in  $V_1$  were found about as often as in pulmonary stenosis with intact ventricular septum.

As a rule, the heart was slightly rotated clockwise with a transverse position.

present in four cases

In seven patients with a right to left interatrial shunt, the ECG changes were the same as in the uncomplicated cases. One patient (L.R. 46060-1) with pulmonary atresia had a highly developed collateral circulation through both the bronchial arteries and the ductus arteriosus; this resulted in such an increase in pulmonary blood flow that arterial oxygen saturation was 83 per cent. In this case, the electrocardiogram gave evidence not only of right ventricular hypertrophy but also of left ventricular strain.

### ROENTGENOLOGIC EXAMINATION

In the majority of cases of tetralogy of Fallot, the roentgenologic appearance is typical. The variations are nevertheless great and are essentially to be ascribed to the diversity of the anatomic conditions in the outflow tract of the right ventricle and the pulmonary artery and to the associated modifications in hemodynamics. Thus, the conditions are complicated, and it is by no means in every case that the roentgenologic examination provides sufficient information to assess the degree of severity. Although clinically mild cases usually exhibit only relatively slight changes (Fig. 233), the lack of conspicuous roentgenologic abnormalities does not rule out the presence of considerable disability (Fig. 234).

The most common roentgenologic features in our 71 cases of tetralogy of Fallot were the following:

An enlarged right ventricle, often with a bulging anterior surface and upturned apex.

A concavity in the cardiac border at the site of the infundibulum.

mi

lar

the lungs

Enlargement of the right atrium and dilatation of the aorta were also found in many cases.

With a coeur en sabot, the aforementioned changes were extremely marked. This type was observed in the younger age groups in particular.

The typical outline of the heart in the frontal view is to be attributed chiefly to the



abnormal conditions in the infundibular region, combined with rotation of the heart and enlargement of the sinus region of the right ventricle, which produces tip-tilting of the apex (621, 688). The backward and upward displacement of the apex (Fig. 235) is accentuated by the smallness of the left ventricle (226, 583). The hypertrophy and enlargement of the right ventricle are most easily evaluated in the lateral view;

der at the site of the infundibulum is often distinct (Fig. 236). It was visible in 42 of our cases. A comparison with the angiocardiographic findings shows that this part of the cardiac border corresponds to the site of the stenosis (Fig. 297). This is also the reason for the retraction of the heart in the anterosuperior part of the right ventricle, as seen in the lateral projection (Figs. 235, 236 and 242). This effect may be partly



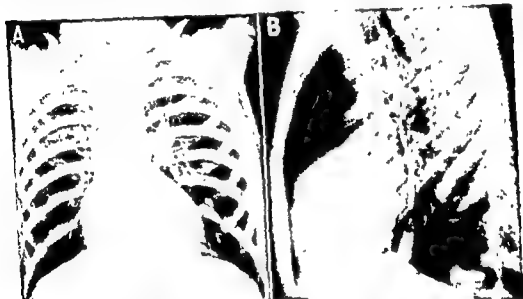

Fig. 234.—Tetralogy of Fallot. Boy, aged 5 (T.A. 481028). Severely disabled. Slight but somewhat more marked roentgenologic findings than in Figure 233. Hypertrophic shape of right ventricle with curvature of anterior surface, inappreciable upturning of apex, main trunk of the pulmonary artery not visible, moderate reduction in vascularity; slight dilatation of aorta, enlargement of right atrium.

they are then apparent as an increased anterior bulging of the often enlarged anterior surface of the heart toward the thoracic wall (Fig. 235). This was observed in 45 of our cases. The curvature of the border of the right ventricle is considerably more marked in tetralogy of Fallot than in pulmonary stenosis with normal aortic root. In the oblique projection, one of the factors which makes it difficult to judge the size and shape of the right ventricle is

masked by the overlapping of the right auricular appendage. In the frontal or oblique projection, slight bulging of the cardiac border above the indentation is not infrequently seen. It is caused by the infundibular chamber (Figs. 236 and 237). The left auricular appendage sometimes forms part of the border in this region, seen

lar region can always be visualized free from the overlapping left auricular appendage and descending aorta. On fluoroscopy an inward movement of the infundibulum

in the lateral view.

A shallow indentation in the cardiac bor-

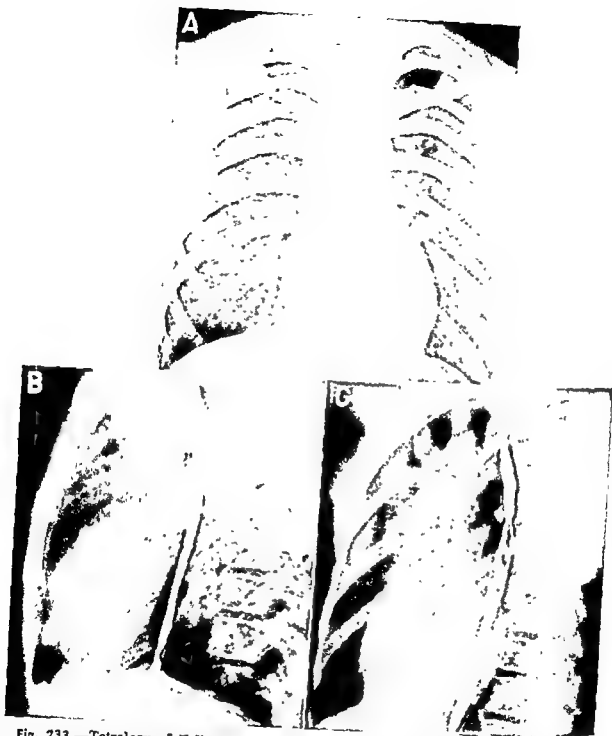

Fig. 233.—Tetralogy of Fallot Boy, aged 15 (B O 371008) Very slightly disabled Only slight hypertrophy of right ventricle, no upturning of apex but distinct dilatation of aorta, ordinary prominence of pulmonary artery, normal vascularity of lungs

## TETRALOGY OF FALLOT

abnormal conditions in the infundibular region, combined with rotation of the heart and enlargement of the sinus region of the right ventricle, which produces tip-tilting of the apex (621, 688). The backward and upward displacement of the apex (Fig. 235) is accentuated by the smallness of the left ventricle (226, 583). The hypertrophy and enlargement of the right ventricle are most easily evaluated in the lateral view;

der at the site of the infundibulum is often distinct (Fig. 236); it was visible in 42 of our cases. A comparison with the angio-

reason for the retraction of the heart in the anterosuperior part of the right ventricle, as seen in the lateral projection (Figs. 235, 236 and 242). This effect may be partly



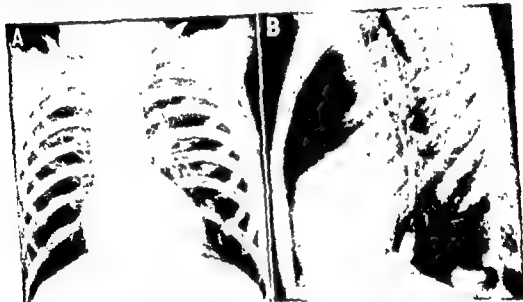

Fig. 234.—Tetralogy of Fallot. Boy, aged 5 (TA 461028). Severely disabled. Slight but somewhat more marked roentgenologic findings than in Figure 233. Hypertrophic shape of right ventricle with curvature of anterior surface, inappreciable upturning of apex, main trunk of the pulmonary artery not visible, moderate reduction in vascularity, slight dilatation of aorta, enlargement of right atrium.

they are then apparent as an increased anterior bulging of the often enlarged anterior surface of the heart toward the thoracic wall (Fig. 235). This was observed in 45 of our cases. The curvature of the border of the right ventricle is considerably more marked in tetralogy of Fallot than in pulmonary stenosis with normal aortic root. In the oblique projection, one of the factors which makes it difficult to judge the size and shape of the right ventricle is the ventral displacement of the ascending aorta, due to overriding. This factor has no disturbing effect in the lateral view.

A shallow indentation in the cardiac bor-

der is then apparent as an increased anterior bulging of the often enlarged anterior surface of the heart toward the thoracic wall (Fig. 235). This was observed in 45 of our cases. The curvature of the border of the right ventricle is considerably more marked in tetralogy of Fallot than in pulmonary stenosis with normal aortic root. In the oblique projection, one of the factors which makes it difficult to judge the size and shape of the right ventricle is the ventral displacement of the ascending aorta, due to overriding. This factor has no disturbing effect in the lateral view.

marked by the overlapping of the right auricular appendage. In the frontal or oblique projection, slight bulging of the cardiac border above the indentation is not infrequently seen. It is caused by the infundibular chamber (Figs. 236 and 237). The left auricular appendage sometimes forms part of the border in this region, seen in the frontal view, as may be inferred from the autopsy findings (Fig. 235). In the right anterior oblique projection, the infundibular region can always be visualized free from the overlapping left auricular appendage and descending aorta. On fluoroscopy, an inward movement of the infundibulum





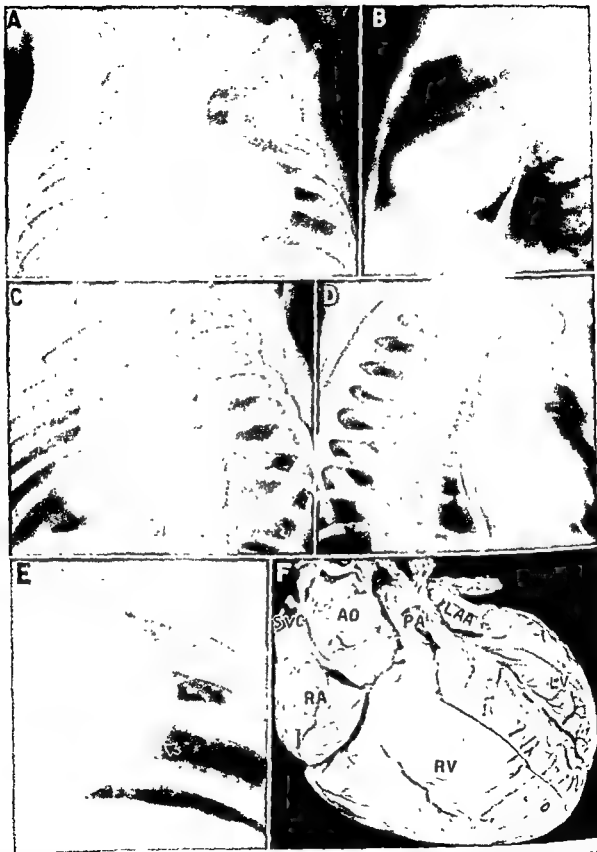

Fig. 235.—Tetralogy of Fallot Girl, aged 1 year (G-B A. 520620), see Figure 273 (p 293) Great hypertrophy of sinus region of right ventricle, spherical anterior surface and marked upturning of apex Arrow in E points to a shallow indentation, corresponding to the borderline between the right and the left ventricle, as seen in the autopsy specimen (F) Borderline between



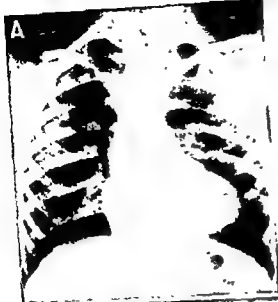

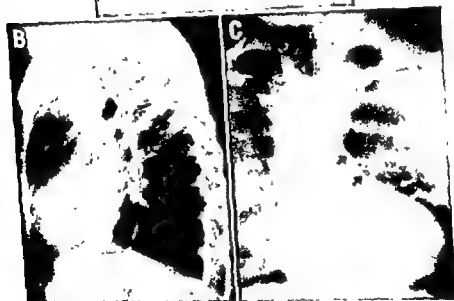

Fig. 236.—Tetralogy of Fallot. Boy, aged 4 (L. P. 491023), see Figure 297 (p. 318). Considerable hypertrophy of sinus region of right ventricle and marked upturning of the apex. C, dilated, right sided aorta displaces trachea to the left and makes a slight indentation in it immediately above the bifurcation, greatly decreased prominence of pulmonary artery, local prominence at the site of the pulmonary artery III caused mainly by the third ventricle (upper arrow) (see Fig. 297), lower arrow marks site of infundibular stenosis. Great reduction in vascularity, vascular markings in lungs are partly reticular, probably representing collateral circulation.

the ventricles is identified by the anterior descending branch of the left coronary artery. Left ventricle is displaced upward and rests like a cap on the large sinus region. The roentgenogram also shows that the left auricular appendage almost entirely overlaps the left segment of the pulmonary artery. Aorta wide and aortic arch right-sided, narrow pulmonary artery, considerable reduction in vascularity of lungs, enlargement of right atrium. AO, aorta, LAA, left auricular appendage, LV and RV, left and right ventricles, PA, pulmonary artery, RA, right atrium, SVC, superior vena cava.



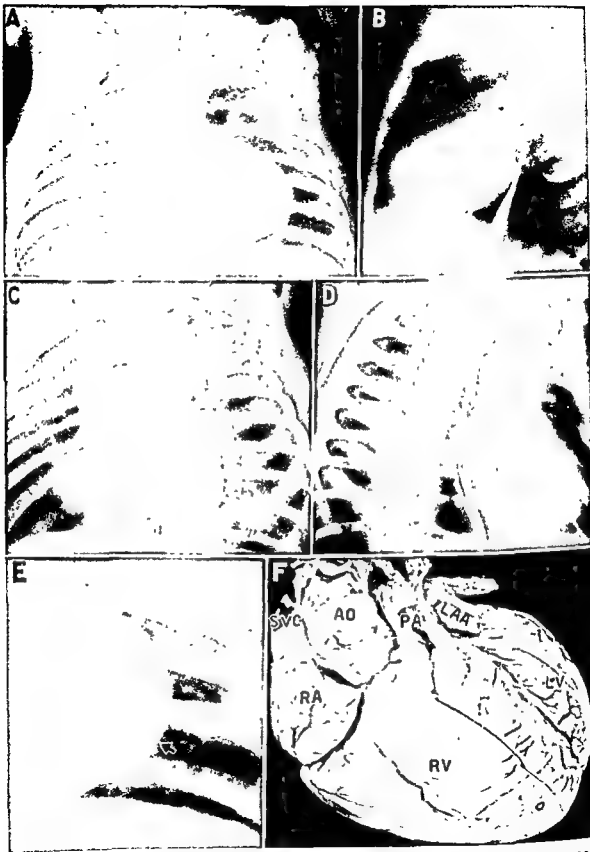

Fig. 235.—Tetralogy of Fallot Girl, aged 1 year (G-B A. 520620), see Figure 273 (p 293). Great hypertrophy of sinus region of right ventricle, spherical anterior surface and marked upturning of apex. Arrow in E points to a shallow indentation, corresponding to the borderline between the right and the left ventricle, as seen in the autopsy specimen (F) Borderline between

kind is illustrated in Figures 238 and 239 (p 290); the wall of the third ventricle was thin, and inverse pulsations with systolic expansion were visible.

The lack of normal prominence of the pulmonary artery (Figs. 235 and 236) is due partly to its small caliber and partly to its abnormal course, obliquely and medially into the mediastinum. A comparison of roentgenologic, angiocardiographic, and

markedly decreased, unless an extensive collateral circulation entirely or partly compensates for the decreased blood volume in the pulmonary circulation. It is best evaluated by correlating the fluoroscopic observations—when the main object is a study of the size of the pulsations—with the findings in roentgenograms made at short exposure times. Even finer branches of the pulmonary vessels appear distinctly in such pictures (Figs 235, 236, 239, 240). Pulsations in the hilar vessels can seldom be seen on fluoroscopy. Movements in the hilar regions



Fig. 219—Tetralogy of Fallot with typical *coeur en sabot* appearance. Boy, aged 2 (V S 510415). Marked curvature of anterior outline of right ventricle, pulmonary artery not visible, greatly reduced vascularity.

electrokymographic examinations shows that, as a rule, only a small, basal segment of the artery is outlined against the lung.

Consequently, because of the unfavorable conditions applying to the projections, it is seldom possible to draw direct conclusions from the roentgenologic examination with respect to the size of the pulmonary artery. Angiocardiography shows that post-stenotic dilatation of the pulmonary artery may be present, although it is not visible on the roentgenogram. Only exceptionally can a distinct "pulmonary arc" be identified, representing slight but definite dilatation of the main trunk.

The vascularity of the lungs usually is

may be caused by impacts from the dilated aorta.

Dilatation of the aorta was observed in one-third of our cases (Figs. 231, 236, 241-243). The dilatation is caused by the increased blood flow. It is not directly related to the degree of pulmonary stenosis.

position in the sense of a displacement of the aortic orifice to the right (202, 659, 722). In tetralogy of Fallot, the ventricular



Fig. 237.—Tetralogy of Fallot Boy, aged 4 (S.J. 480315). At arrow, a small local prominence corresponding, according to findings on angiocardiography, to a third ventricle. Vascularity of the lungs, which was considerably reduced before operation according to Blalock (A), has increased postoperatively (B) No change in outline of heart.



Fig. 238.—Tetralogy of Fallot with infundibular and valvular stenosis. Boy, aged 9 (Y.C. 480315). The trunk of the aorta is displaced to the left.

quently, the actual implication of dextro-position is, in fact, a forward displacement of the aortic root over the right ventricle. Selective angiocardiology shows that the aortic orifice is consistently displaced more or less ventrally to its normal site, but not to the right. In several of our cases, the displacement was, in fact, slightly to the left instead, it was presumably caused by the typical rotation of the heart about a vertical axis.

A right to left interatrial shunt was pres-

ent. When a notch is present at the apex, it constitutes the borderline between the right and the left ventricle (Figs. 235 and 240). Eck (226) has pointed out that, in the left oblique projection, the small left ventricle may sometimes appear as a cap that lies behind and above the right ventricle.

In the majority of our cases, there was no pathologic increase in the heart volume; when enlargement was found, it was only moderate. In the total heart volume, a diminution in volume of the left atrium and left



Fig. 241.—Tetralogy of Fallot with infundibular and valvular stenosis. Boy, aged 7 (L.K. 460207); see Figure 278 (p. 299). Heart has typical *coeur en sabot* shape, main trunk of the pulmonary artery cannot be identified, its central branches are narrow, vascularity of the lungs is reduced. Vascular markings, particularly basally, have distinctly reticular appearance, representing extensive collateral circulation. Aorta is wide.

ent in four cases. The roentgenologic findings differed in no respect from the typical picture in tetralogy of Fallot. Thus, there was no dilatation of the left atrium, and no enlargement of the left ventricle could be demonstrated. In three of the cases, upturning of the apex was conspicuous.

In the slightly enlarged right atrium, the appendage is often prominent, an increase in presystolic activity may be seen on fluoroscopy and can be recorded on the electrokymogram.

It is often difficult to estimate the size of the left ventricle by roentgenologic exami-

nation. When a notch is present at the apex, it constitutes the borderline between the right and the left ventricle (Figs. 235 and 240). Eck (226) has pointed out that, in the left oblique projection, the small left ventricle may sometimes appear as a cap that lies behind and above the right ventricle.

In some cases of tetralogy of Fallot, no definite branches of the pulmonary artery in the hilar region or in the periphery of the lungs, on one or both sides, can be identified either at fluoroscopy or on the roentgenograms. This applies in pulmonary atresia in particular. The vessels in the lungs emanate wholly or partly from a collateral circulation which is distinctly reticular, it is usually most extensive in the vicinity of



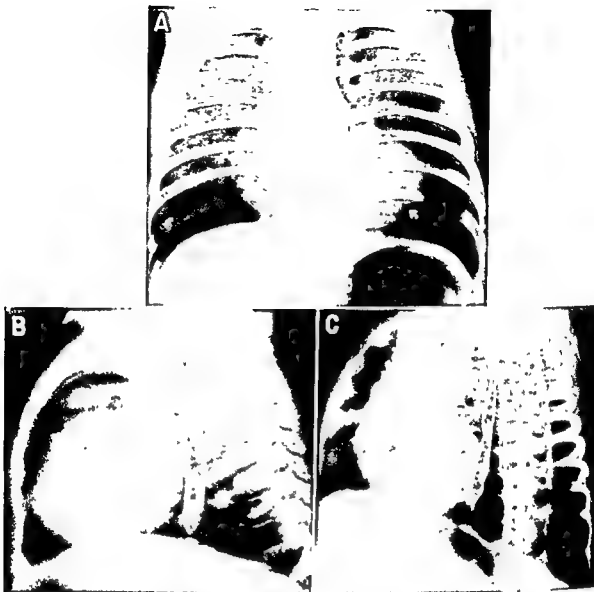

**Fig. 240.**—Tetralogy of Fallot. Girl, aged 4 months (S.S. 520419); see Figure 293 (p. 314). Heart has typical coeur en sabot shape, greatly reduced vascularity, pulmonary artery not visible, large right atrium, marked notch at apex (arrow in A), indicating border between ventricles. At age 8 weeks, changes were barely discernible, except for definite decrease in vascularity.



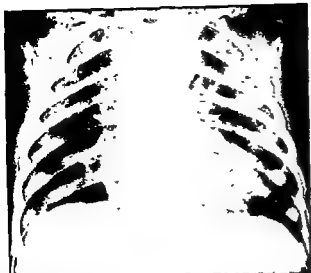

243.—Tetralogy of Fallot Boy, aged 3 (B S. 500122), see Figure 288 (p 309). Aorta wide, on the left extending as far as the clavicle, main trunk of pulmonary artery not great reduction in vascularity

244.—Tetralogy of Fallot Boy aged 3 (B S. 500122) see Figure 288 (p 309)



the hilum and basally (Figs. 241, 242 and 244). The individual elements in this reticular arrangement have a stippled appearance. In some of our cases, a number of tortuous vessels were seen in the basal part

basal part of the lungs was present in several of these cases, it may have been due to the passage of the collaterals through the pleura (Fig. 244, D). Changes in vascular markings characteristic of a collateral cir-



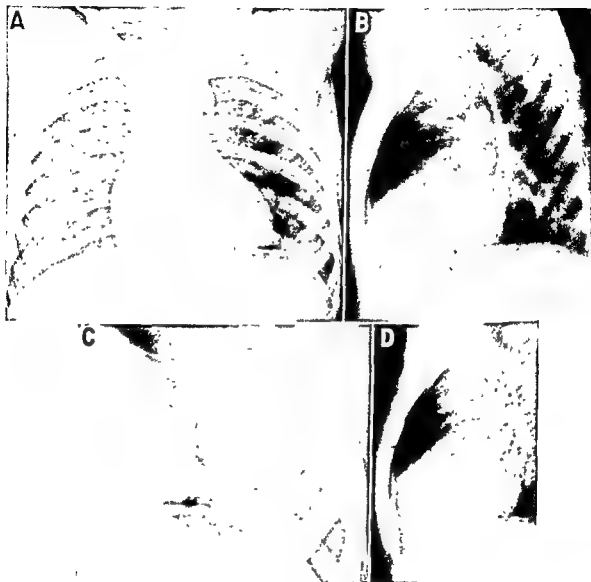

of the left lung, they possibly originated in the phrenic artery (Fig. 245). The collateral circulation may sometimes be so highly developed that one may be inclined to conclude that the pulmonary circulation is increased (Fig. 244).

Thickening of the pleura around the

culcation were observed in 17 cases. Mediastinal vessels, belonging to the collateral circulation, which cause a bulge in the esophagus have been described (156, 226), but were encountered in only one of our cases.

In pulmonary atresia, some of the varia-

100-450903)  
ngs.  
s of



Fig 245.—Tetralogy of Fallot. Girl, aged 5 (MLV 481009), see Figure 290 (p 311). Contrast-filled collaterals are visible, they originate in the dilated left inferior phrenic artery (between arrows)



Fig 246 —Pseudotruncus. Girl, aged 15 months (E.B. 510822). Extremely scanty vascularity both centrally and peripherally, with reticular appearance throughout, owing to the large thymus, aorta is difficult to evaluate. At autopsy, aorta was found to originate almost entirely in right ventricle, bronchial arteries were wide

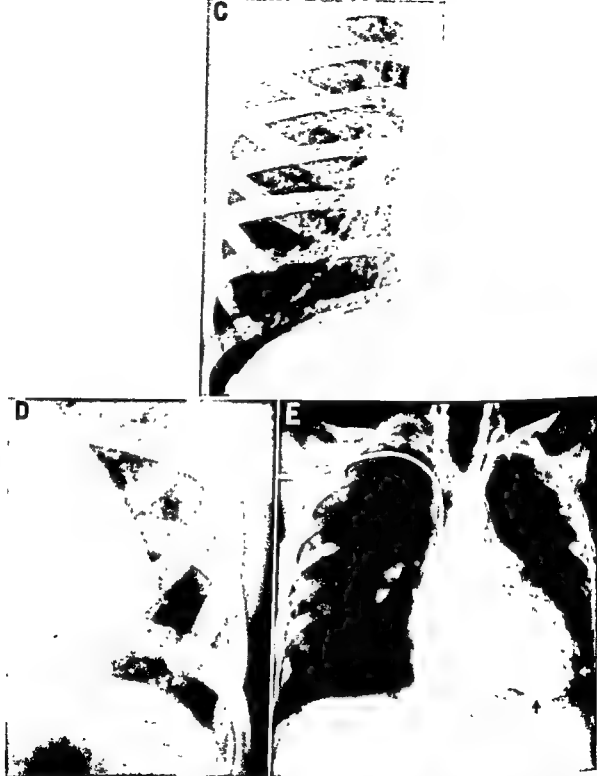

Fig. 244 (cont.).—C, vascularity of lungs is increased and has distinctly reticular appearance D, pleural thickening, possibly also due to the extensive collateral circulation, part of which is filled at angiocardiology (arrows in E) A fine net of collaterals is seen in the left flank, and thicker branches at the left base



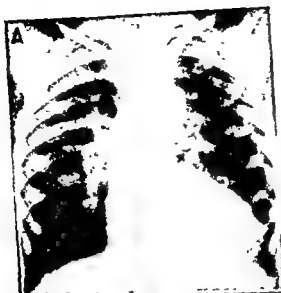

Figure 1. (A) A photograph of a human torso showing the ribcage and spine. (B) A photograph of a human torso showing the ribcage and spine. (C) A photograph of a human torso showing the ribcage and spine.



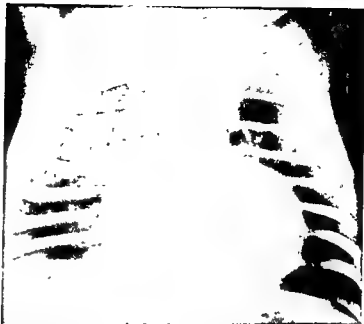

**Fig. 247.**—Pseudotruncus. Boy, aged 2 months (R N. 530327); see Figure 301 (p 324) Right ventricle is grossly hypertrophic, apex is upturned; vascular pedicle narrow, vascularity of lungs considerably reduced



**Fig. 248.**—Pseudotruncus Boy, aged 4 months (B L 520819), see Figure 299 (p. 320) Apex slightly upturned, conspicuous expansion of superior part of mediastinum to right caused by dilated, right-sided aorta, greatly reduced vascularity of lungs, vascular markings have reticular appearance.



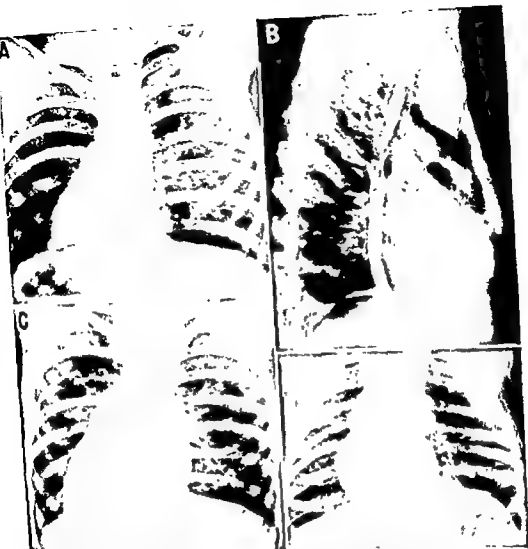

**Figs. 251 and 252 — Tetralogy of Fallot with infundibular and valvular stenosis**

**Fig. 251 (above and below left) —**With mirror-image dextrocardia. Girl, aged 5 (M.P. 481020). see Figure 274 (p. 295). Bulge in superior part of right outline is caused by a small third ventricle. C, definite increase in vascularity postoperatively.

**Fig. 252 (below right) —**With rotation of the heart. Girl, aged 11 (A.M.H. 421218). Right outline of heart is formed by the right ventricle, which overlaps right atrium and lies anterior to it. Aorta is wide and bulges considerably to right. Marked reduction in vascularity. Vascular markings have a reticular appearance, especially basally.

tions found in the roentgenogram are associated with the development of a collateral circulation. Consequently, they are conditioned to some extent by age. During infancy, the roentgenologic appearance is often very typical; it is characterized by extremely sparse vascularity of the lungs and by considerable enlargement and hypertrophy of the right ventricle. Marked concavity of the outline in the infundibular region is often seen, but is not as constant as the other features. If there is a plentiful blood supply through collaterals or a patent

sabot. In the remaining case (Fig 249) the pulmonary circulation was supplied through the ductus arteriosus and bronchial arteries. In this case, pulsations were seen in the hilum, and there was no diminution of pulmonary vascularity. The left atrium was slightly dilated, and angiocardigraphy showed the left ventricle to be as large as the right. The aorta was distinctly dilated. The outline of the apex was normal.

The incidence of a right-sided aortic arch is slightly over 20 per cent in large series



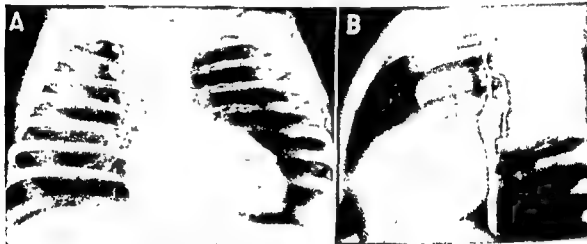

Fig. 250.—Tetralogy of Fallot Boy, aged 11 months (B B. 520329), see Figures 277a and 277b (pp 298 and 299). Aorta long and wide and arch right-sided, descending aorta runs downward on right side. Left subclavian artery passes behind esophagus, causing indentation in it. Small bulge in superior part of left outline (arrow) is formed by narrow pulmonary artery, which is greatly displaced to left. Vascularity is considerably reduced.

ductus, the vessels are dilated, particularly in the hilum, and their pulsations can sometimes be observed. These variations are illustrated in five of our seven such cases (Figs. 246-249), their clinical features are described on page 249. Cardiac catheterization was performed in all seven and angiocardigraphic examination in six of them. An autopsy was made on two patients. In six cases the vascular markings were notably sparse, indicating scanty pulmonary blood flow. In all but one case the right ventricle was enlarged and the apex upturned. The aorta was greatly dilated in three of these cases, whereas it was somewhat on the narrow side in the others. None of them presented a conspicuous *coeur en*

(202, 226). This anomaly was present in eight of our cases. In two of them the aorta ran unusually far in the cephalic direction, and in two the left subclavian artery originated at an abnormal site and caused a typical impression in the esophagus from behind (Fig. 250). Other vascular anomalies, such as a persisting vena cava and communication between the left superior vena cava and the right atrium, were also observed. Dextrocardia or anomalies of rotation other than the characteristic, moderate backward rotation of the apex were observed in four cases (Figs 251-253).

Complicating pulmonary lesions are not uncommon. In two of our cases the lungs were emphysematous and cystic. The de-

onstration of such pulmonary lesions is of great importance as far as the indications for operation are concerned, since the prospect of obtaining satisfactory results is then considerably poorer. Decreased lung volume with an underdeveloped hemithorax were observed in the absence of one pulmonary artery (Figs. 254a and 254b).

### ELECTROKYMOGRAPHY

The abnormal course of the pulmonary artery often makes it difficult, and some-

angiocardiogram, Fig. 271), inverse pulsations were recorded over the greater part of this ventricle (Fig. 257). They were of the same type as those which in other cases occurred only in the vicinity of the valvular plane.

In some cases, the tracing from the infundibular region suggested that a short segment of the outline was formed by the left auricular appendage.

In the aortic electrokymogram, the incisura and dicrotic wave were, as a rule, ill defined and were situated far down on the



Fig. 254a — Tetralogy of Fallot. Boy, aged 11 (H O. 440229). Right main branch of pulmonary artery fairly wide. The left main branch is lacking. Left side of thorax smaller than right.

times impossible, to obtain technically satisfactory electrokymograms of this vessel.

Eighteen cases were studied, tracings from the pulmonary artery were obtained in 16 of them. Both these and the electrokymograms of the infundibular region were of the same type as in infundibular stenosis with ventricular septal defect but without a right to left shunt (Figs. 255 and 256). With predominating valvular stenosis, the pulmonary artery tracings exhibited features typical of both valvular and infundibular stenosis.

In one case in which the third ventricle was unusually large (see p. 261, and the

descending limb (Fig. 258). This may have been dependent on the large blood flow in the dilated aorta, as well as on the drainage through the collaterals. Such alterations were particularly conspicuous in the recordings of a case of pulmonary atresia and a wide patent ductus arteriosus (Fig. 259). The tracings from the pulmonary artery in this case were indicative of a highly abnormal circulation.

An electrokymogram of the right atrium indicating an impediment to its emptying was recorded in a few of the cases (Fig. 260).





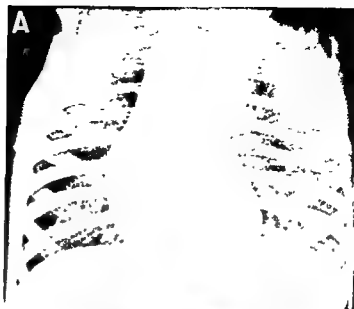

be identified in any projection. There is no definite reduction in vascularity, but it has an abnormal, reticular, stippled appearance. Site of the stomach also anomalous.

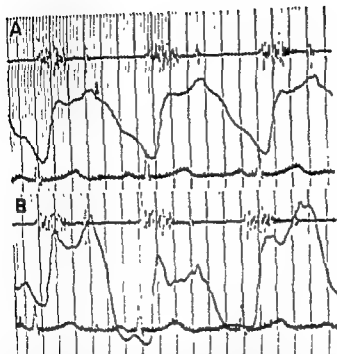

Fig 255 —Electrocardiograms of pulmonary artery and infundibular region in tetralogy of Fallot (valvular and infundibular stenosis). Boy, aged 8 (E.R. 460930) PEG over apex A, pulmonary artery: early upstroke, horizontal course in systole, reduced incisura (arrow) and diastolic wave B, infundibulum, close to valve systolic expansion due to superimposed artery



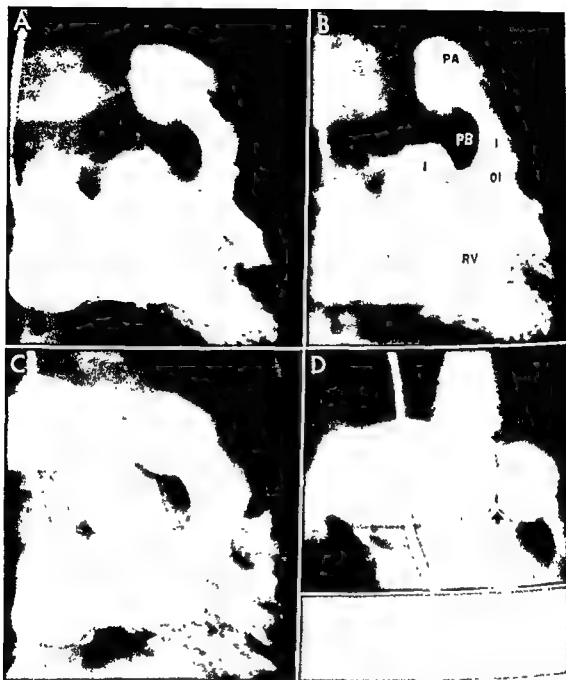

Fig. 254b — Same case as in Figure 254a. Moderate constriction of ostium infundibuli (OI) and of infundibulum of right ventricle (right-hand I). Infundibulum of left ventricle (left-hand I) somewhat wide. Circular constriction (between arrows in D) of right main branch of pulmonary artery, slightly after its origin from the main trunk. Left main branch lacking. Left side of thorax underdeveloped. PA, pulmonary artery, PB, parietal band, RV, right ventricle.



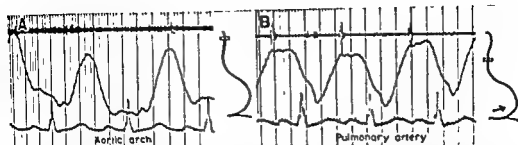

**Fig 259**—Electrocardiograms of aortic arch and pulmonary artery in pulmonary atresia (pseudotruncus) and wide patent ductus arteriosus. Boy, aged 8 (L.N. 460604). PCG: in A, over aortic area (continuous murmur), in B, over apex. Tracing of aortic arch has same appearance as in aortic incompetence. In pulmonary artery tracing, rise is slow and continuous until end of systole, and incisura and dicrotic wave are situated high up.



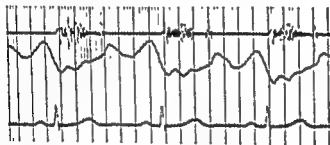

**Fig 260**—Electrocardiogram of right atrium in tetralogy of Fallot, same case as in Figure 255. PCG over apex. Deep presystolic deflection of long duration (0.10 sec). Emptying phase in early diastole is shallow.



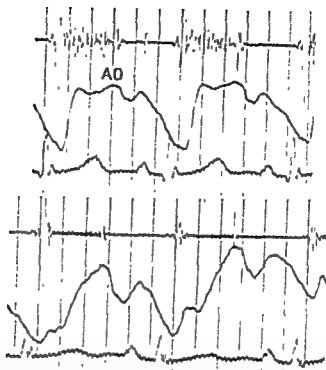

**Fig. 256a (above)** —Electrokymogram of pulmonary artery in tetralogy of Fallot (infundibular and valvular stenosis). Girl, aged 10 (B.S. 450902). PCG over apex. AO, aortic component of 2nd sound. Plateau in systole. Descending limb starts at aortic component and ends with typical segment. Distinct dirotic wave

**Fig. 256b (below)** —Electrokymogram of pulmonary artery in tetralogy of Fallot with pre-dominating valvular stenosis. Boy, aged 10 (S.H. 451227) PCG over apex. Basal anacrotic notch and slow secondary systolic rise. Descending limb with terminating typical segment. Distinct dirotic wave.



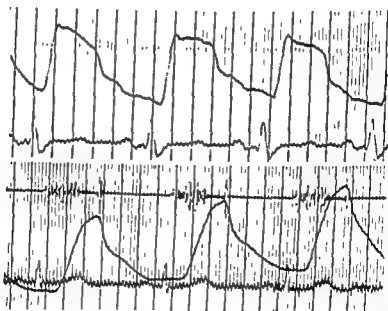

**Fig. 257 (above)** —Electrokymogram of third ventricle in tetralogy of Fallot. Boy, aged 8 (Y.G. 440424). Systolic dilatation of third ventricle

**Fig. 258 (below)** —Electrokymogram of aortic arch in tetralogy of Fallot, same case as in Figure 255. PCG over apex. Incisure and dirotic wave are almost obliterated and are far down on descending limb

lacks the typical appearance of an arterial pulse curve and shows small, irregular deflections and respiratory variations (Fig 261). It is sometimes possible to judge the anatomic conditions of the stenosis on the basis of the withdrawal curve. This matter has been dealt with in more detail on page 182.

In 16 cases the catheter passed from the right ventricle into the aorta, and in five, into the left ventricle. In 15 cases it passed from the right to the left atrium, and in one case to the left ventricle by this route. In an additional case in which the left atrium was not entered, a large atrial septal defect was found at autopsy; the patient died in the course of operation. It is there-

fore probable that a patent foramen ovale or an atrial septal defect is present in a considerably larger number of cases than is disclosed by catheterization. It is, however, more difficult to pass through the foramen ovale than when a leg vein is used.

the right atrium is high, the pressure is usually higher in the former. In our series, systolic pressure (the a wave) in the right atrium averaged 6 mm Hg; in only five cases was it as high as 10 mm Hg. Thus, the rise in pressure in the right atrium is not as marked as in severe pulmonary stenosis with intact ventricular septum. In tetralogy of Fallot, a right to left interatrial shunt can occur only under certain conditions. Of our 15 cases in which the catheter passed from the right to the left atrium, a right to left interatrial shunt was present in seven.

All these seven patients had severe pulmonary stenosis or atresia, and the pressure in the left atrium was extremely low.

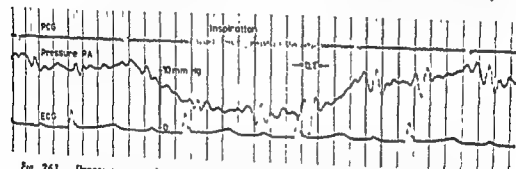

Fig 261—Pressure in pulmonary artery in tetralogy of Fallot with infundibular stenosis. Curve lacks typical appearance of an arterial pulse curve, exhibiting small, irregular deflections and marked respiratory variations in pressure.

fore probable that a patent foramen ovale or an atrial septal defect is present in a considerably larger number of cases than is disclosed by catheterization. It is, however, more difficult to pass through the foramen ovale than when a leg vein is used.

of  
of  
pa  
found no such shunt in three cases in which the left atrium was catheterized, and Lagerlof *et al* (465) made the same observation in four cases. Although the blood flow through the left atrium is abnormally low and that through

Severe pulmonary stenosis with a scanty collateral circulation results in a small reflow to the left atrium and a pressure lower than in the right atrium. In one of the cases, a pulmonary vein opened into the coronary sinus, this caused a further decrease in reflow to the left atrium.

favorable  
teratrial shunt. Obviously, a shunt of this kind is found with a complicating stenosis of the tricuspid valve, and such a case is described on page 731. The eight cases with no interatrial shunt presented the features of uncomplicated tetralogy of Fallot. Thus, a right to left interatrial shunt is associated with tetralogy of Fallot when there is a complicating tricuspid malformation, or when there is very severe stenosis with an

## CARDIAC CATHETERIZATION

The first reports of cardiac catheterization in cases of tetralogy of Fallot (60, 242) were able to elucidate the hemodynamic mechanism in this disease. Since then, the method has been used as a routine diagnostic test (292, 465), even though it is regarded by many workers as superfluous. It is true that in typical cases the diagnosis can be established on the basis of the clinical picture, including the electrocardiogram and roentgenograms, but in some cases the evaluation is difficult. The diagnostic value of cardiac catheterization in such cases as these is, however, limited by the following factors.

A diagnosis of tetralogy of Fallot can be made with the help of cardiac catheterization only if the catheter passes from the right ventricle into both the aorta and the pulmonary artery. The systolic pressure in the right ventricle is the same as that in the aorta, whereas it is low in the pulmonary artery. Pulmonary stenosis is of such a degree that the shunt goes from the right ventricle and into the aorta. Attempts to advance the catheter into the aorta or into the pulmonary artery are often unsuccessful. This applies particularly to young infants, when the catheter must be inserted into a saphenous vein. Owing to the abnormal direction of the infundibulum of the right ventricle (see Fig 269, p 286), considerable difficulty may then be encountered in maneuvering the catheter into the pulmonary artery. In the presence of severe stenosis or atresia, this is obviously impossible.

The question of a differential diagnosis applies first and foremost to pulmonary stenosis with intact ventricular septum and a right to left shunt through an atrial septal defect. The fact that the pressure in the right ventricle is on the same level as that of the systemic artery is of no decisive diagnostic value. This is because a pressure of this order of magnitude is strikingly often found in pulmonary stenosis with intact ventricular septum as well. If the catheter can be passed into the left atrium,

the right to left shunt can be demonstrated. Under certain conditions, such a shunt is also found in tetralogy of Fallot. Blood samples taken simultaneously from the left atrium and the systemic artery then show that a right to left shunt is present both between the atria and between the right ventricle and the aorta.

Determination of the cardiac output ac

especially to all cases with a right to left shunt. The blood flow through the pulmonary artery is small, but since there is often an extensive collateral circulation through the bronchial arteries, Fick's method cannot be used to calculate the pulmonary flow. A fact pointed out by Bing *et al.* (60). Moreover, in the youngest children, oxygen saturation of the blood in the individual chamber of the heart is apt to vary considerably from one minute to the next. All the blood samples cannot be taken simultaneously. Consequently, the best conception of the degree of severity of the disease is obtained by observing the physical capacity of the patients, preferably by means of standardized exercise tolerance tests with concurrent oximetric determinations.

Cardiac catheterization was performed in all our cases. In our opinion, the examination should be made before the question of operation is raised. The main reason is that angiocardiology, with injection of the contrast medium through the catheter directly into the right ventricle, can then be made concurrently. This combined examination always confirms the diagnosis and also gives a clear picture of the anatomy: the right ventricular outflow tract, the ventricular septal defect, the position of the aortic root, and the size and position of the great vessels and their branches, which may be a decisive factor in the choice of surgical technique (see p 288).

In 32 of our cases, the catheter passed into the pulmonary artery. The pressure was subnormal in every instance. An additional decrease in the flow may be produced by the catheter. The curve not infrequently

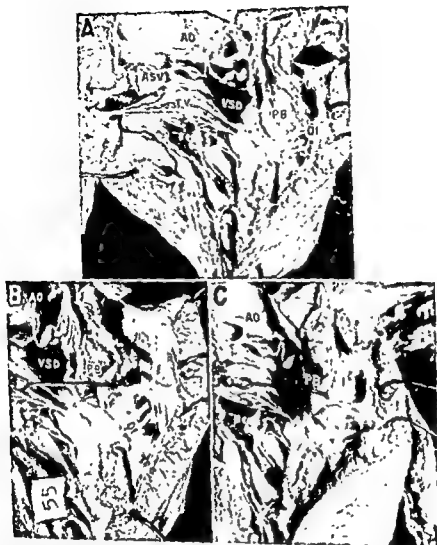

Fig. 262 —Tetralogy of Fallot. Considerable displacement of whole dextrodorsal conus ridge forward and to left, causing great constriction of infundibulum of right ventricle. The ridge (right part of crista supraventricularis) bulging considerably into the right ventricle. Numerous pits and channels are present in the greatly thickened endocardium. The muscular septum, lying to the right of the defect, is dorsal to the medial cusp of the tricuspid valve. Great hypertrophy of the infundibulum. OI, ostium infundibuli defect.



extremely small reflow to the left atrium, or when one of the pulmonary veins opens at an abnormal site.

A shunt of this nature may also develop in right ventricular failure, but this is unusual in children. Esclavissat *et al.* (242) found a right to left interatrial shunt in some cases of tetralogy of Fallot, but they did not discuss its cause. Gasul *et al.* (271) described tetralogy of Fallot in a 9-year-old girl who died of heart failure. Roentgenologic examination disclosed considerable enlargement of the heart, and the ECG showed deviation of the electric axis to the left. Cardiac catheterization was not performed. Autopsy revealed tetralogy of Fallot and a patent foramen ovale 1.5 cm in diameter. The right atrium was enormously enlarged, but the tricuspid valve was not stenosed. In this case, there was evidently a right to left shunt due to cardiac failure. Microscopic examination showed myocardial necrosis, which may explain the heart failure.

### HEMODYNAMICS DURING EXERCISE

In the presence of a large ventricular septal defect with or without over-riding aorta, the systolic pressure must be the same in the left and the right ventricle. Owing to the pulmonary stenosis, the pulmonary flow is restricted, but there is no impediment to emptying of the right ventricle into the aorta. In pulmonary stenosis with intact ventricular septum, the stroke volume at rest can be maintained—up to a certain limit—during exercise as well, despite shortening of the ejection time. This is possible on the grounds of the further rise in pressure in the right ventricle (see p 190).

In the pulmonary stenosis with a large ventricular septal defect or over-riding aorta, the pressure in the right ventricle cannot exceed that in the systemic arteries. A falling stroke volume in the pulmonary circulation could therefore be expected during exercise. Table 8 nevertheless shows that in tetralogy of Fallot (with 50 per cent over-riding aorta) it may remain fairly un-

TABLE 8 — HEMODYNAMICS AT REST AND DURING EXERCISE IN A PATIENT WITH TETRALOGY OF FALLOT\*

Case No	Sex	Age, Year	Body Surface Area, m <sup>2</sup>	Physical Workload Capacitay % of Predicted	Work Load, kC/min	O <sub>2</sub> Uptake, ml/min	Pulse Rate, beats/min	Pulmonary Circulation		Systemic Circulation		Stroke Vol., ml	O <sub>2</sub> Cap., vol %	Art O <sub>2</sub> Sat., %	R → L <sup>1</sup>	L → R <sup>1</sup>	Effective Stroke Vol., ml	Pressure, mm Hg			Dr. V.					
								AV O <sub>2</sub> Diff., ml/L	Cardiac Output, L/min	Stroke Vol., ml	AV O <sub>2</sub> Diff., ml/L							Cardiac Output, L/min	Syst. Diast.	Mean		Syst. Diast.	Mean			
61/56	M	III	1.76	40	Rest	225	78	81	2.8	37	43	52	68	25.0	78	2.7	0.3	33	6	100	12	9	10	110	85	82
					100	746	128	167	4.5	35	69	108	84	25.0	56	6.4	0.1	34	9		12	9	9	127	64	87

\*For abbreviations see Table 1, p 119. †Pulmonary venous blood assumed to be 77 per cent saturated.

conus ridge run forward and often to the left, the parietal band being inserted cephalad (Fig. 262). This produces narrowing of the infundibulum.

In normal cases, the infundibulum is limited anteriorly by the ventricular wall and posteriorly to the left by the ventricular

development of the dextrodorsal ridge, there is a diminution in the part of the anterior ventricular wall included in the conus

usually in the ostium infundibuli. In this case, the infundibulum often forms a separate chamber, corresponding to a third ventricle (Fig. 264). If, on the contrary, the parietal band is fused with the anterior and septal wall immediately below the valvular plane, severe stenosis develops (Fig. 265) or possibly atresia (Fig. 266). Distal to the stenosis or the atresic region, not infrequently normal (Fig. 266) or slightly thickened valves (Fig. 267) are found at the usual site.

Small pits and channels are often present



Fig. 264.—Tetralogy of Fallot. A, anterior wall of the ventricle is dissected out to show right part of the course of the crista supraventricularis and its parietal band and insertion of the band, cranially and far to the left, slightly to right of the septum. Right part of the infundibulum, which lies above, is dissected out and raised to demonstrate position of the band and how it

septal defect.

formation and a proportionate increase in the part formed by the septum (Figs. 263-265). The variations in development of these parts of the infundibulum are the cause of the variable appearance of the outflow tract. When all the components of the conus ridge deviate toward the septum, the infundibulum is converted into an elongated, constricted channel, corresponding to tubular stenosis. When the anomaly is confined mainly to the right part of the crista supraventricularis and its parietal band, a circumscribed stenosis develops,

in the infundibulum and ostium infundibuli (Fig. 262), they resemble those found in infundibular stenosis with normal aortic root. Endocardial thickening of the infundibulum narrows the lumen still more.

Infundibular stenosis is not uncommonly combined with valvular stenosis (Fig. 278). Various figures have been given for the incidence of valvular stenosis in tetralogy of Fallot. Baffes *et al.* (30) gave a detailed account of the anatomic variations in the infundibulum and also of the incidence of valvular stenosis in an autopsy series of 49

changed, despite a considerable rise in the pulse rate. For, during exercise, the systolic pressure in the aorta rose, as in healthy individuals (344). The increase in the pulmonary flow during exercise was, however, smaller than the increase in the systemic

### ANGIOCARDIOGRAPHY

**MORPHOLOGIC BACKGROUND**—In tetralogy of Fallot, there is a developmental anomaly in the infundibular region of the right ventricle. The site of the dextrodorsal



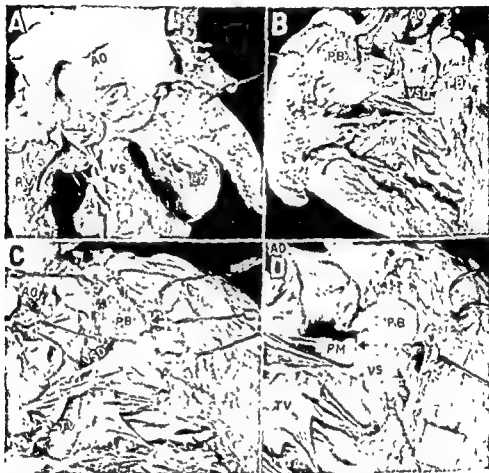

**Fig. 263.**—Tetralogy of Fallot. Marked displacement of the dextrodorsal conus ridge, with considerable constriction of infundibulum, particularly of ostium infundibuli (arrow in C), the part above it is somewhat wider. The way the wide aorta over-rides the ventricular septum is seen in A and B. The narrow part of the septum. Cusps hang down into the left ventricle. The aorta passes through the defect in the septum. AO, aorta; PM, papillary muscle; TV, tricuspid valve.

flow; consequently, the right to left shunt must have increased. The arterial oxygen saturation fell from 78 per cent at rest to 56 per cent during exercise. The effective stroke volume was small under both conditions, as an expression of deficient oxygen transport. Quantitatively as well, this corresponded to the degree of decreased physical working capacity.

When growth proceeds normally, this ridge contributes to formation of the septum and to closure of the interventricular foramen. Its lower part continues as the right boundary of the crista supraventricularis and its parietal band, which normally runs to the right in a caudal direction (Fig. 90, p. 86). In tetralogy of Fallot, these components of the



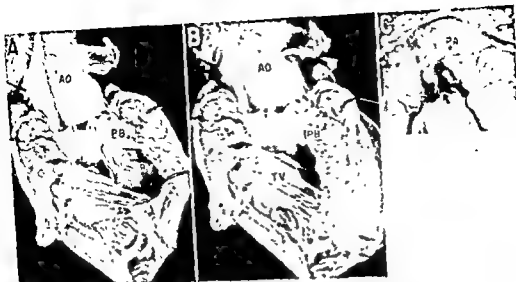

Fig 267.—Tetralogy of Fallot (pseudotruncus). Below the pulmonary orifice, dextrodorsal ... is fused with the ventricular septum, causing atresia of infundibulum. Pulmonary

Fig 268.—Tetralogy of Fallot (pseudotruncus). Great displacement of dextrodorsal conus ridge ar- muscul above V nding points right ventricles VS, ventricular septum



**Fig. 265.**—Tetralogy of Fallot. Dextrodorsal conus ridge is severed and anterior wall of the ventricle lifted to show cephalic insertion (PB on left). Third ventricle is small, and distance between stenosis and valvular plane short. Greatest constriction is at the level of the parietal band (ostium infundibuli). Above the band, the wall of the infundibulum is thin. AO, aorta, OI, ostium infundibuli, PA, pulmonary artery, PB, parietal band; RV, right ventricle; 3V, third ventricle, VS, ventricular septum, VSD, ventricular septal defect.



**Fig. 266.**—Tetralogy of Fallot (pseudotruncus) Dextrodorsal conus ridge is displaced so far cephalad and to the left that it is fused with the ventricular septum, thus causing atresia of the infundibulum. Pulmonary artery is narrow. Pulmonary cusps are normal, the atresia is caudal to them. Pulmonary artery is cut open to show the cusps (arrow in B). PA, pulmonary artery, PB, parietal band, VS, ventricular septum, VSD, ventricular septal defect.

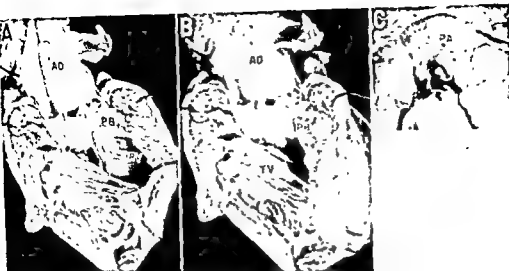

Fig 267.—Tetralogy of Fallot (pseudotruncus). Below the pulmonary orifice, dextrodorsal

Fig 268.—Tetralogy of Fallot (pseudotruncus). Great displacement of aorta. A, ridge and atresia of infundibulum. As usual, muscular part of septum which, in all our series, is above VS in A, VS in B). Aortic cusps hanging being about 50 per cent (B, seen from left). AO, aorta (truncus); RV, right ventricle; VS, ventricular septum.

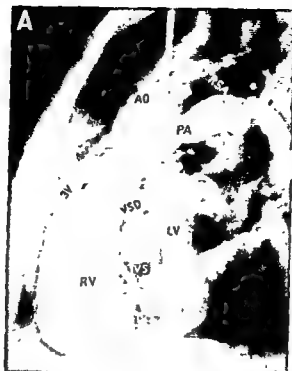

FIG. 263. Transverse section of the heart.

sinus region is large and forms the apex. Superior, curved margin of the septum forms the lower limitation of the septal defect. Irregular shape, with small pits and channels, which pulmonary artery is narrow and aorta wide, its degree of is a slight leakage of contrast medium into the right atrium. A and F, functioning anastomosis (Blalock's operation) between right subclavian artery and right branch of pulmonary artery.

conus ridge is greatly  
ularly ostium infun-  
ed in Figure 264. The  
The ostium has an  
ul-  
ere



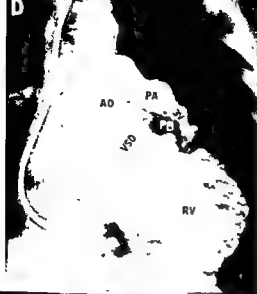

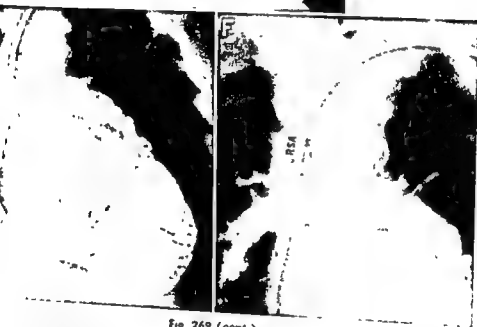

Fig 269 (cont.)

ta, LV and RV, left and right  
conus ridge), II:  
entricular septal



children with tetralogy of Fallot; the majority were less than 3 years of age. Infundibular stenosis or atresia was present in every case. In nine cases there was a combination of infundibular and valvular stenosis; in no case was there valvular stenosis only. Brinton and Campbell (93) found, in a series with a different age distribution, that valvular stenosis alone was present in about one-fifth of the cases.

In tetralogy of Fallot, the ventricular septal defect is almost invariably large. It usually involves the whole membranous part of the septum and extends from the aortic valve down to the muscular part of the septum, of which the thick, curved margin forms the caudal limitation of the defect (Figs. 263, 264, and 268). The aortic root over-rides the ventricular septum to a varying degree.

**ANGIOCARDIOGRAPHIC EXAMINATION.**—In view of the surgical requirements, the angiocardio-graphic examination in tetralogy of Fallot should provide information about the following:

The anatomic conditions in the outflow tract of the right ventricle, with special consideration of the appearance of the infundibular stenosis and its distance from the valvular plane, as well as an estimation of the size of the third ventricle.

The diameter, course, and branching of the pulmonary artery and the presence of any valvular stenosis.

The over-riding of the aorta and an approximate determination of its degree.

The anatomy of the systemic arteries and their position in relation to the pulmonary artery and its main branches.

A prerequisite for a detailed analysis of the anatomy is that angiocardio-graphy be performed in such a way that the regions of the heart and vessels in question are visualized, to the greatest possible extent, without overlapping and with optimal density. This implies that a selective examination must be made, by injecting the contrast medium directly into the right ventricle. If intravenous injection is used, the aforementioned conditions cannot be entirely fulfilled. This is because in one of the paired projections the contrast-filled right atrium overlaps certain parts of the out-

flow tract of the ventricle and makes the interpretation more difficult.

In our choice of projection, we have considered the frontal and lateral to be preferable to oblique projections for several reasons. The aorta and the systemic arteries, as well as the pulmonary artery and its branches, are best depicted in the frontal view. The ventricular septum is usually least distorted in the lateral view, and the over-riding of the aorta can then be established on purely anatomic grounds and the septal defect can be illustrated. The complicated anatomy of the infundibular region is easiest to survey in the frontal and lateral projections.

One drawback is that the superior part of the infundibulum and the bulb of the pulmonary artery overlap the aorta in the lateral projection, but this seldom causes any essential difficulties in the interpretation. When the course of the main trunk of the pulmonary artery runs in an extremely medial direction, its posterior segment may be partly masked by the contrast-filled ascending aorta in the frontal projection. The corresponding segment of the pulmonary artery is, however, seen without overlapping in the lateral view. If the catheter slips out of the right ventricle during the injection and the right atrium also becomes filled, the conditions are less easy to survey and the septal defect can seldom be identified.

We performed an angiocardio-graphic examination in 69 of our cases. In all but one case, the stenosis or atresia of the infundibulum could be visualized; the patient was the first in our series to undergo this examination and the technique was unsatisfactory.

The appearance of the infundibular stenosis varies greatly. In most cases, the whole dextrodorsal conus ridge contributes to the constriction (Figs. 269 and 270), and only exceptionally is the stenosis due essentially to the parietal band (Fig. 271). When the stenosis is circumscribed, the third ventricle may be of the width of a normal infundibulum (Fig. 272), but it may occasionally be grossly dilated (Fig. 271).



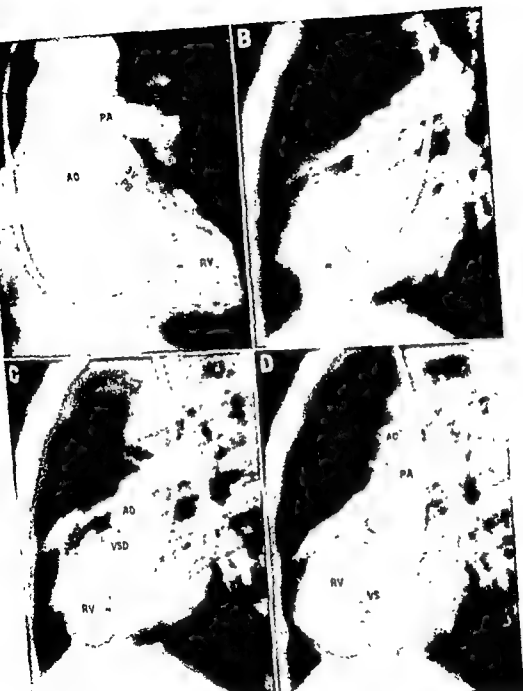

ridge), RV, right ventricle, 3V, third ventricle, VS, ventricular septum, VSD, ventricular septal defect

children with tetralogy of Fallot; the majority were less than 3 years of age. Infundibular stenosis or atresia was present in every case. In nine cases there was a combination of infundibular and valvular stenosis; in no case was there valvular stenosis only. Brinton and Campbell (93) found, in a series with a different age distribution, that valvular stenosis alone was present in about one-fifth of the cases.

In tetralogy of Fallot, the ventricular septal defect is almost invariably large. It usually involves the whole membranous part of the septum and extends from the aortic valve down to the muscular part of the septum, of which the thick, curved margin forms the caudal limitation of the defect (Figs. 263, 264, and 268). The aortic root over-rides the ventricular septum to a varying degree.

**ANGIOCARDIOGRAPHIC EXAMINATION.**—In view of the surgical requirements, the angiocardio-graphic examination in tetralogy of Fallot should provide information about the following:

*The anatomic conditions in the outflow tract of the right ventricle, with special consideration of the appearance of the infundibular stenosis and its distance from the valvular plane, as well as an estimation of the size of the third ventricle.*

*The diameter, course, and branching of the pulmonary artery and the presence of any valvular stenosis*

*The over-riding of the aorta and an approximate determination of its degree.*

*The anatomy of the systemic arteries and their position in relation to the pulmonary artery and its main branches*

A prerequisite for a detailed analysis of the anatomy is that angiocardio-graphy be performed in such a way that the regions of the heart and vessels in question are visualized, to the greatest possible extent, without overlapping and with optimal density. This implies that a selective examination must be made, by injecting the contrast medium directly into the right ventricle. If intravenous injection is used, the aforementioned conditions cannot be entirely fulfilled. This is because in one of the paired projections the contrast-filled right atrium overlaps certain parts of the out-

flow tract of the ventricle and makes the interpretation more difficult.

In our choice of projection, we have considered the frontal and lateral to be preferable to oblique projections for several reasons. The aorta and the systemic arteries, as well as the pulmonary artery and its branches, are best depicted in the frontal view. The ventricular septum is usually least distorted in the lateral view, and the over-riding of the aorta can then be established on purely anatomic grounds and the septal defect can be illustrated. The complicated anatomy of the infundibular region is easiest to survey in the frontal and lateral projections.

One drawback is that the superior part of the infundibulum and the bulb of the pulmonary artery overlap the aorta in the lateral projection, but this seldom causes any essential difficulties in the interpretation. When the course of the main trunk of the pulmonary artery runs in an extremely medial direction, its posterior segment may be partly masked by the contrast-filled ascending aorta in the frontal projection. The corresponding segment of the pulmonary artery is, however, seen without overlapping in the lateral view. If the catheter slips out of the right ventricle during the injection and the right atrium also becomes filled, the conditions are less easy to survey and the septal defect can seldom be identified.

We performed an angiocardio-graphic examination in 69 of our cases. In all but one case, the stenosis or atresia of the infundibulum could be visualized; the patient was the first in our series to undergo this examination and the technique was unsatisfactory.

The appearance of the infundibular stenosis varies greatly. In most cases, the whole dextrodorsal conus ridge contributes to the constriction (Figs. 269 and 270), and only exceptionally is the stenosis due essentially to the parietal band (Fig. 271). When the stenosis is circumscribed, the third ventricle may be of the width of a normal infundibulum (Fig. 272), but it may occasionally be grossly dilated (Fig. 271).

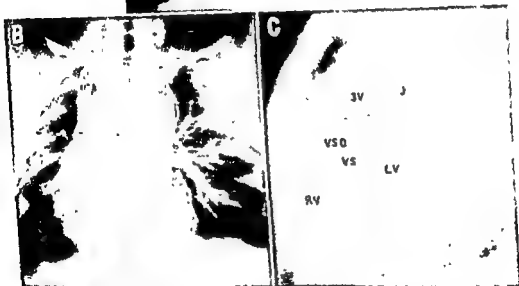

Fig 272 ~Tetralogy of Fallot with infundibular stenosis and constriction of pulmonary orifice, rotation, and left superior vena cava. Boy, aged 4 (P.K. 491010). Infundibular stenosis is confined mainly to ostium infundibuli, which lies just over 2 cm below the valvular plane. Third ventricle is large, its width corresponding to that of the normal infundibulum, in frontal projection, it largely overlaps the dorsally displaced pulmonary artery. At autopsy, pulmonary orifice was found to be stenosed. Only one thickened, malformed cusp is developed, the other is rudimentary. Ventricular septum has thick, curved superior border (just above VS in C). Slight dilatation of aorta, which runs in a wide curve. Degree of over-riding is difficult to evaluate, owing to rotation. Both of pulmonary artery branches are small. The "a" and "b" are the same as in Fig 271.

wide  
LV ar  
septu

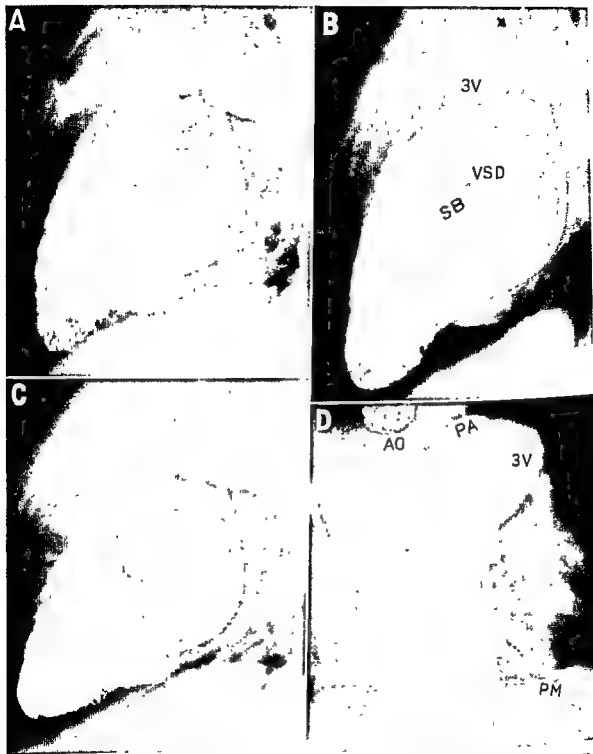

Fig. 271.—Tetralogy of Fallot with infundibular and valvular stenosis. Boy, aged 9 (YG 440424). The infundibular stenosis is confined mainly to the ostium infundibuli. B, insert of right ventricle. Site of infundibular stenosis. AO, aorta, PA, pulmonary artery, PM, papillary muscle, SB, subpulmonary band, 3V, third ventricle. VSD, ventricular septal defect.



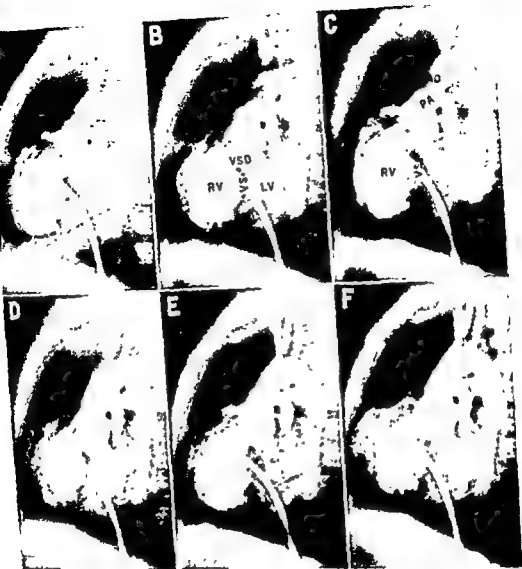

FIG. 1. Echocardiographic images of the heart showing the position of the catheter in the right ventricle (RV) and the left ventricle (LV) in the presence of a ventricular septal defect (VSD). The catheter is inserted into the RV in panel A, and into the LV in panel B. The catheter is inserted into the PA in panel C. The catheter is inserted into the RV in panel D, and into the LV in panel E. The catheter is inserted into the RV in panel F.

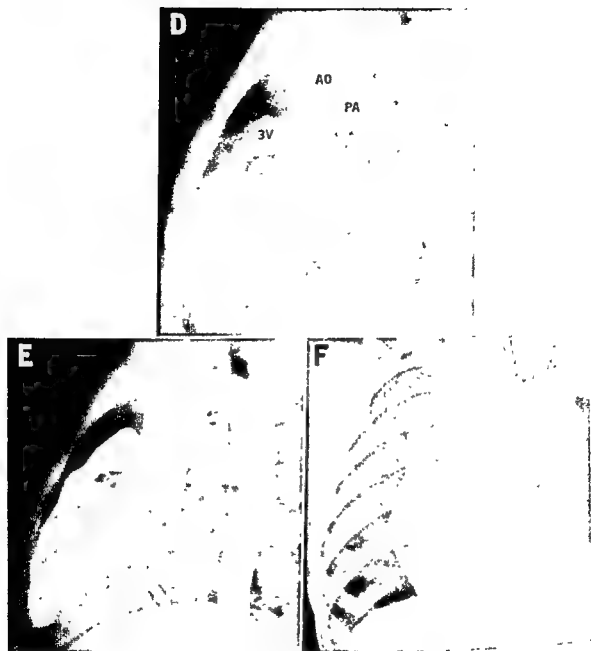

Fig. 272 (cont )



Fig 273.—Tetralogy of Fallot. Girl, aged 1 year (G.B.A. 520620). A 50 per cent over-riding of the aorta. A-F, six serial exposures at intervals of 1/12 sec. Pulse rate about 170/min. Considerable variations between volume and shape in each picture. AO, aorta, I, infundibulum, LV and RV, left and right ventricles, PA, pulmonary artery, VS, ventricular septum, VSD, ventricular septal defect (*continued*).





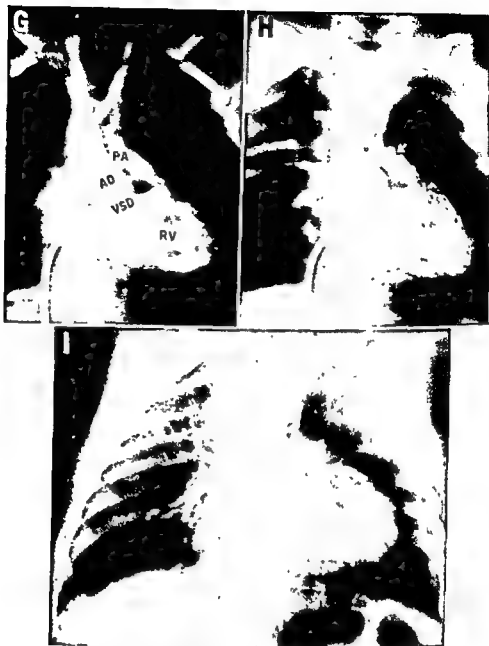

**Fig. 273 (cont).**—**G–H**, marked constriction of whole infundibulum, greatest at ostium infundibuli. Arrow in **H** points to semilunar valves. Septum has a broad, curved upper border. Defect is somewhat more than half as wide as the slightly dilated, right-sided aorta. Pulmonary artery is short and narrow. **I**, peripherally, extremely scanty vascularity of lungs, circulation is slow. Contrast medium has left the heart and aorta but remains in branches of the pulmonary artery, satisfactory visualization of systemic arteries.

## TETRALOGY OF FALLOT

appearance of a domed membrane, which was usually thickened, protruding into the

the valvular plane was seen (Figs. 269, 273, and 274). In severe

third ventricle, and in some cases complete emptying of the contrast blood took place during systole (Figs. 277 and 278). Owing to the abnormal insertion of the parietal band, retraction of the anterior wall of the ventricle at the level of insertion of the band occurs during systole; this is best visualized in the lateral projection (Figs. 273 and 279). The normal direction of the infundibular region in the caudal direction during systole is modified so that there is an appreciable traction in the anterior and downward direction. The contraction of the apical part of the ventricle seems to be less marked than normally (Fig. 273).

The sinus region of the ventricle is usually large; it is strongly trabeculated and rounded by a thickened wall. As a rule, it forms the apex.

Coincident valvular stenosis was found in 24 of the 67 cases with clearly visualized stenosis or atresia (Figs. 271, 277-280). Evaluation of the valvular region may be difficult, owing to several factors. The dimensions of the pulmonary orifice and the bulb of the pulmonary artery are often small, and the orifice is seen in the lateral view against the contrast-filled aorta. The caliber of the bulbous segment of the pulmonary artery directly above the pulmonary ring is often considerably less than that of the distal part of the vessel. This constriction should not be misinterpreted as valvular stenosis. The deformity almost invariably has a sharp borderline and is most distinct in systole. There is usually continuous dilatation of the lumen in the distal direction (Figs. 272 and 281). Decreased mobility of the valve may be due to the small blood flow (Figs. 282 and 283) and provides no definite grounds for a diagnosis of valvular stenosis. We made this diagnosis only when the valve exhibited the typical

most easily and unequivocally. The infundibulum was dilated only moderately or not at all (Figs. 281 and 281-286). In such cases the orifice could be identified with the same degree of certainty as in pul-



Fig. 274—Tetralogy of Fallot with infundibular and valvular stenosis and dextrocardia. Girl, aged 11 (M.P. 481020). Parietal band causes compression from left side, and septal defect lies in left superior segment of sinus region. Small third ventricle. PA, pulmonary artery, PB, parietal band, RV, right ventricle, 3V, third ventricle, VSD, ventricular septal defect.

monary stenosis with intact ventricular septum. In other cases, evaluation was made more difficult by the fact that emptying was not as constantly in the form of a jet, which showed the width of the orifice.

In many of the cases, the valvular plane of the pulmonary artery lay far up and to the back. A characteristic feature is that the main trunk of the pulmonary artery often runs in a markedly dorsal direction (Figs. 271, 272, and 283); consequently, in the

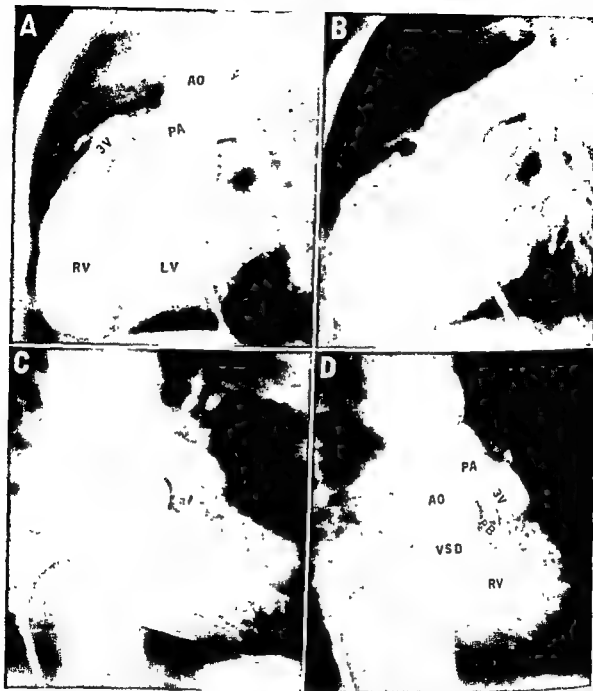

Fig. 275.—Tetralogy of Fallot Boy, aged 3 (G J 500723) Great constriction of whole infundibulum, greatest in ostium infundibuli. Third ventricle is tubular, in frontal projection, it overlaps the dorsally displaced pulmonary artery. Wide aorta is about 50 per cent over-riding. Slight decrease in width of pulmonary artery D, considerably decreased blood flow in pulmonary circulation. AO, aorta, LV and RV, left and right ventricles, PA, pulmonary artery, PB, parietal band (dextrodorsal conus ridge), 3V, third ventricle, VSD, ventricular septal defect.

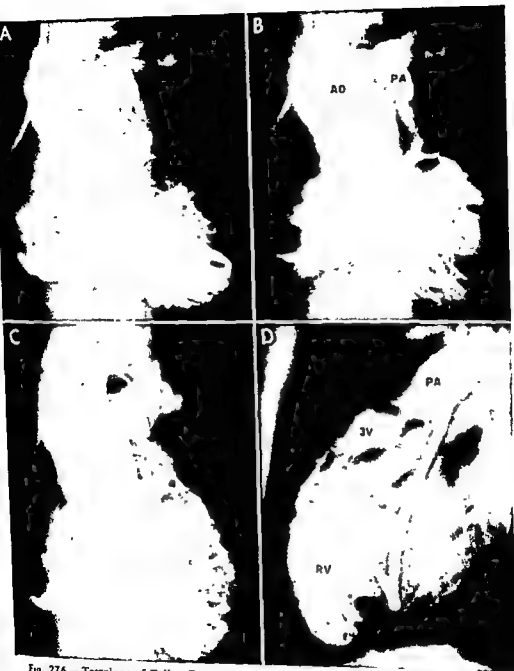

Fig 276 —Tetralogy of Fallot Boy, aged 11 (PK 430730) Marked displacement of both parietal and septal bands, with considerable constriction of the ostium infundibuli in particular, but also of the greater part of the infundibulum AO, aorta, PA, pulmonary artery, RV, right ventricle, 3V, third ventricle

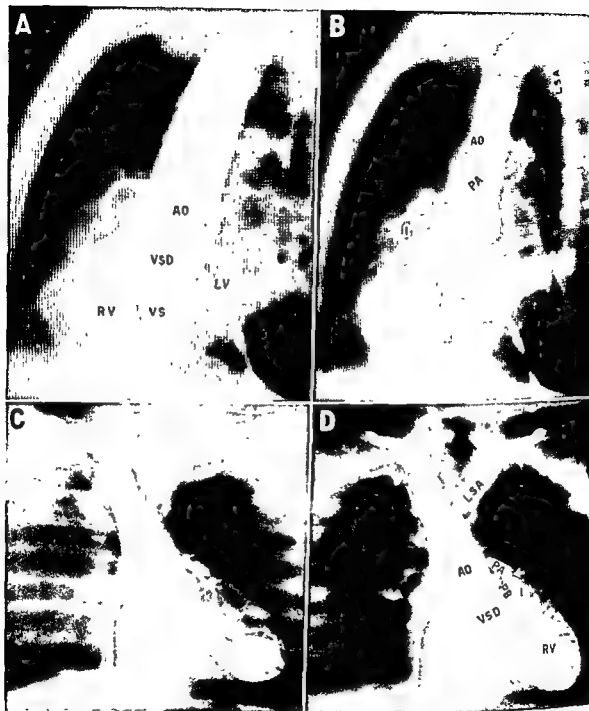

Fig. 277a —Tetralogy of Fallot with infundibular and valvular stenosis. Boy, aged 8 months. Catheterization of valvular stenosis. I, infundibulum, LV and RV, left and right ventricles, PA, pulmonary artery, PB, parietal band (dextrodorsal conus ridge), VS, ventricular septum, VSD, ventricular septal defect.

Fig 277b —Same case as in Figure 277a. Dextrodorsal conus ridge is displaced forward and left and forms an arch over the septal defect (arrow in A). Whole infundibulum is constricted.

ventricle. Pulmonary artery is narrow and aorta wide. AO, aorta, S, infundibulum, LV and RV, left and right ventricles, MV, mitral valve, PA, pulmonary artery, PB, parietal band (dextrodorsal conus ridge), PM, papillary muscles, TV, tricuspid valve, VS, ventricular septum.



Fig 278 —Tetralogy of Fallot with infundibulum. (460207) Cu about 50 per cent.



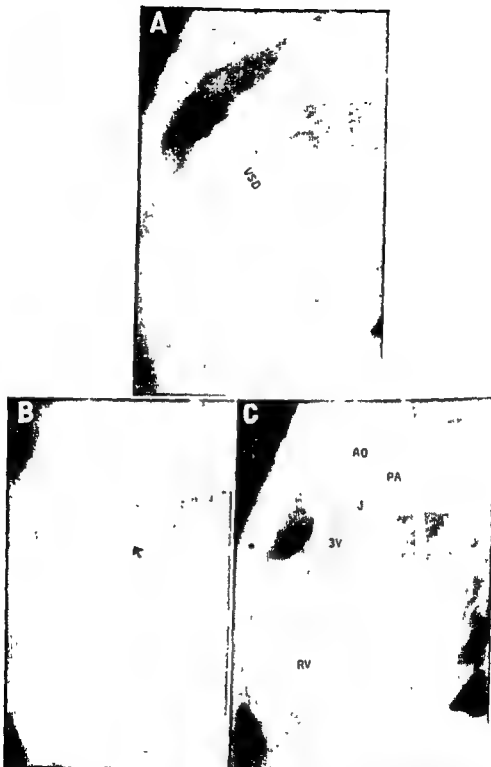

**Fig. 279.**—Tetralogy of Fallot with infundibular and valvular stenosis. Boy, aged 7 (460930). Infundibular stenosis is mainly confined to ostium infundibuli. Insertion of parietal band is on anterior wall (ventrally and below 3V in C). Large sinus region, trabeculation by B points to fused cusps. conus ridge), RV, right

Fig. 279 (cont.)

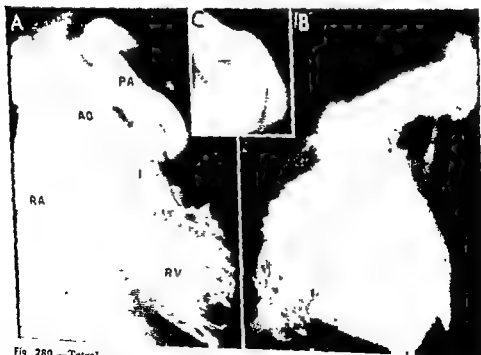

Fig. 280.—Tetralo-  
gic stenosis, the  
pulmonary artery and infundibulum AO, aorta, I, infundibulum, PA, pulmonary artery; RA, right  
atrium, RV, right ventricle



frontal view it is depicted with a distinctly axial course. The artery is sometimes curved, with a downward convexity (Figs. 287 and 288). In other cases it has an essentially normal course.

The width of the pulmonary artery varied greatly. It was generally narrow (Figs. 273, 287, 291, and 293) and often short. Poststenotic dilatation (Figs. 279 and 283) was not as common in our series as in those of other authors (659), being present in only 13 cases. The dilatation was not confined to those cases in which there was con-

basis of the angiocardigram. In not a few cases the caliber of one of the branches was so small that an anastomosis to a systemic artery was regarded as out of the question. One of the main branches was lacking entirely in three cases (Figs. 290 and 291).

Over-riding of the aorta is best diagnosed in the lateral projection. During the injection of contrast medium, pressure increases in the right ventricle, and some of the contrast-mixed blood is expelled through the septal defect into the left ventricle (Figs. 292-295). Vogelpoel *et al.* (676) suc-



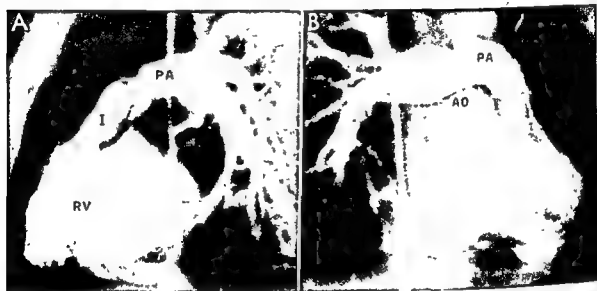

Fig. 281.—Tetralogy of Fallot. Boy, aged 9 (S.H. 451227). Considerable valvular stenosis and inappreciable constriction of infundibulum. The bulb of the pulmonary artery is small and short. Stenosis at the origin of the right main branch, with poststenotic dilatation. Left pulmonary artery hypoplastic PA, pulmonary artery, I, infundibulum, RV, right ventricle, AO, aorta

current or isolated valvular stenosis. In some cases, the bulbous part of the artery was wider than the distal part (Fig. 275). The dilatation sometimes involved the main branches as well (Figs. 254, 272, 284, and 285). It occurred chiefly when valvular stenosis was the dominating impediment to outflow and in stenosis of the origin of the main branches. The latter type of stenosis has been described by many authors (e.g. 619). As a rule, the main branches were narrow, as were the vessels in the hilum (Fig. 273). The main branches of the artery were usually well filled with contrast medium; this permitted the choice of anastomotic operation to be made on the

basis of the angiocardigram. In not a few cases the caliber of one of the branches was so small that an anastomosis to a systemic artery was regarded as out of the question. One of the main branches was lacking entirely in three cases (Figs. 290 and 291).

Over-riding of the aorta is best diagnosed in the lateral projection. During the injection of contrast medium, pressure increases in the right ventricle, and some of the contrast-mixed blood is expelled through the septal defect into the left ventricle (Figs. 292-295). Vogelpoel *et al.* (676) suc-

ceeded in filling the aorta with contrast medium at selective angiocardigraphy in 11 of 16 cases of tetralogy of Fallot. In our series, the aorta could be demonstrated in all 69 cases. Thus, distinct filling of the aorta was obtained even in those cases in which over-riding of the vessel was minimal or lacking and the septal defect was so small that the systolic pressure in the right ventricle greatly exceeded that in the left. In rapid serial depiction, the pulmonary artery generally is visualized before the aorta. Since the course of the septum is mainly frontal, both the septum and the septal defect are usually well visualized in the lateral projection. The defect can,

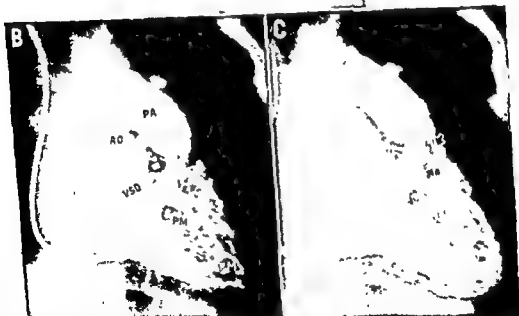

Fig 282 —Tetralogy of Fallot. Boy, aged 8 (J.W. 450227) A, short third ventricle, lying immediately below valve. Constriction involves both ostium and subvalvular part of the infun-



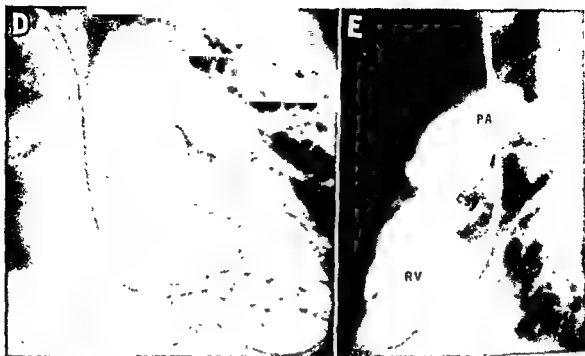

Fig. 282 (cont.)

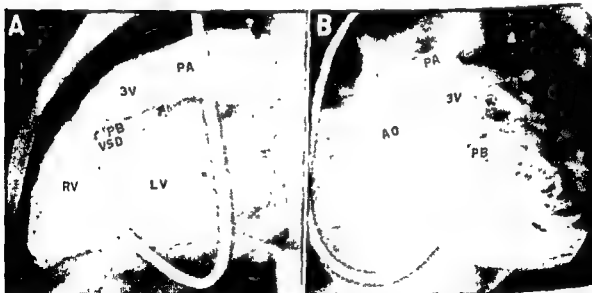

Fig. 283.—Tetralogy of Fallot. Boy, aged 8 (R.B. 450903). Stenosis mainly involves the ostium infundibuli. Large third ventricle and slightly dilated pulmonary artery. Incomplete opening of semilunar valves (arrows), presumably owing to decreased blood flow. A number of contrast-filled channels are seen at level of ostium infundibuli. AO, aorta, LV and RV, left and right ventricles, PA, pulmonary artery, PB, parietal band (dextrodorsal conus ridge), 3V, third ventricle, VSD, ventricular septal defect

however, often be seen as well in the frontal view at the beginning of injection, before the overlapping structures have become filled (Fig. 257).

The position of the aortic root in relation to the septum presented considerable variations, it was estimated approximately according to the following criteria:

1 No or inappreciable over-riding: the aortic root was projected in line with or slightly

arose entirely from the right ventricle (Figs. 301 and 302).

Demonstration of over-riding of the aorta is based on a study of the anatomy of the outflow tract. It does not take into consideration the quantity of contrast medium that can be demonstrated in the aorta or whether this occurs late or early in the serial depiction.

The demonstration of over-riding of the



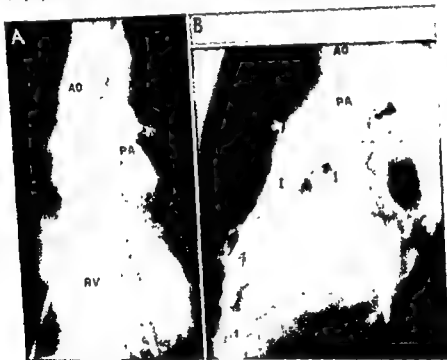

Fig 284 —Tetralogy of Fallot. Man, aged 20 (IN 341116). Combination of severe valvular and slight infundibular stenosis. No over-riding of aorta. The aortic valve lies at the same level as the pulmonary valve. AO, aorta, I, infundibulum of right and of left ventricle, PA, pulmonary artery, RV, right ventricle

behind the septal wall of the left ventricle. One case in which there was no over-riding was classified as tetralogy of Fallot on the grounds of the clinical features (Figs. 284, 285, and 286).

2. Over-riding 25 per cent. the anterior wall of the aorta extended to the septal wall of the right ventricle (Figs. 270, 288, 290, and 297).

3. Over-riding 50 per cent. the aorta sat

aorta is certainly of no apparent importance in planning radical surgery by open methods. Taussig and Bowersfield (651) have, however, stressed the risk of left ventricular failure and pulmonary edema after an anastomotic operation if the aorta arises mainly from the right ventricle, since the

over-riding of the aorta. In this case, the

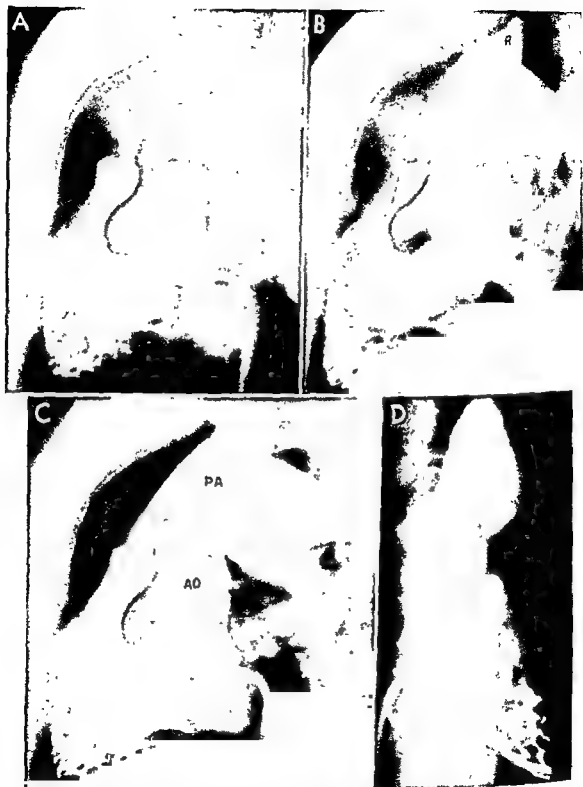

Fig. 285.—Valvular pulmonary stenosis and ventricular septal defect. Boy, aged 14 (SG 401114). A jet of contrast medium is expelled through the 3 mm wide orifice toward the anterior wall of the main trunk. Recesslike bulge (R) directly in front of the pericardial reflection. Contrast medium passes through the defect in the membranous part of the septum into the left ventricle. No over-riding of aorta. Right-sided aortic arch. Pressure in right ventricle 177/0 mm Hg, in left ventricle 125/0 mm Hg. PA, pulmonary artery, AO, aorta (continued).



Fig. 285 (cont.)

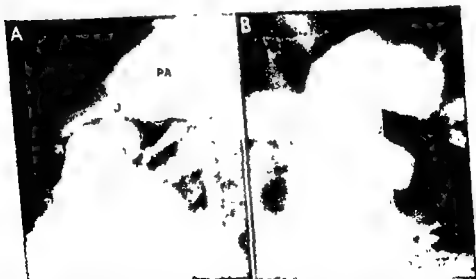

Fig. 286 — Tetralogy of Fallot. Man, aged 35 (H II 220824). Valvular pulmonary stenosis. Bulb of pulmonary artery short and narrow. Distinct constriction (arrow in A) in dorsal aspect of pulmonary artery, at transition between bulb and main trunk. Poststenotic dilatation of distal part of main trunk and whole of main branches J, jet, PA, pulmonary artery.

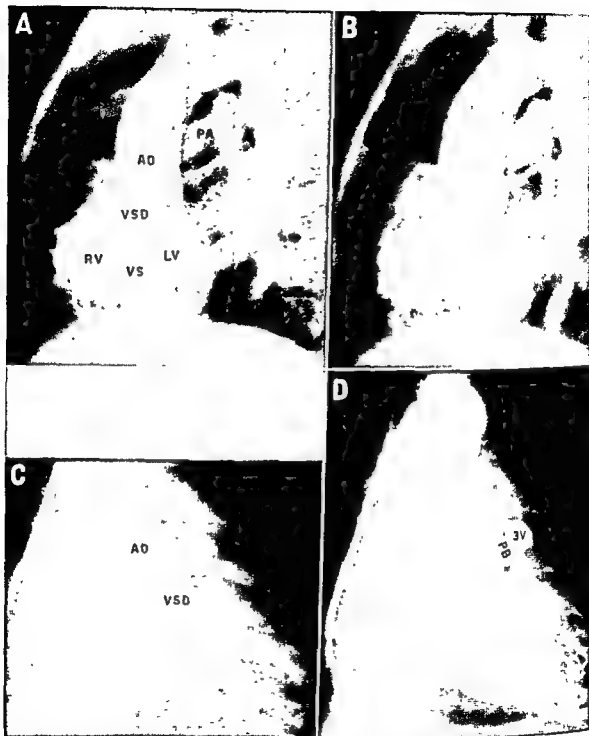

**Fig. 287.**—Tetralogy of Fallot Boy, aged 5 (K J 480422). Great constriction of whole infundibulum, very small third ventricle, extremely wide aorta, over-riding about 25 per cent, pulmonary artery narrow and runs in a curve, large sinus region, trabeculation hypertrophic AO, aorta, LV and RV, left and right ventricles, PA, pulmonary artery, PB, parietal band (dextro-dorsal conus ridge), 3V, third ventricle, VS, ventricular septum, VSD, ventricular septal defect



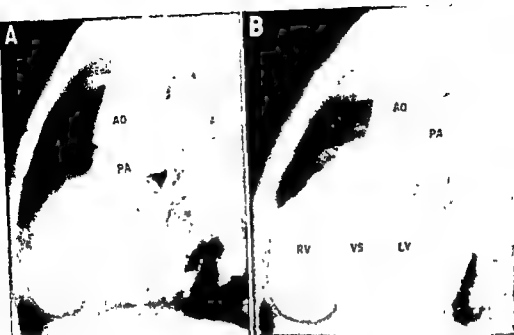

cles, PA, pulmonary artery, VS, ventricular septum





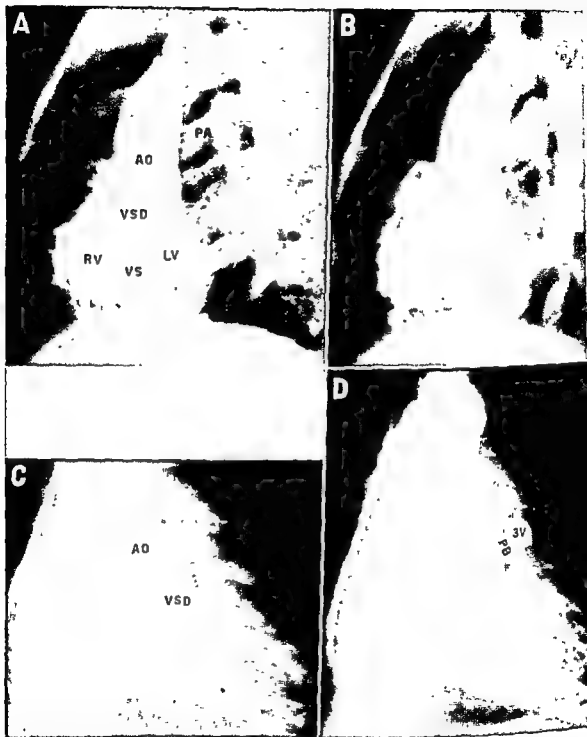

**Fig. 287.**—Tetralogy of Fallot Boy, aged 5 (K J 480422) Great constriction of whole infundibulum, very small third ventricle, extremely wide aorta, over-riding about 25 per cent, pulmonary artery narrow and runs in a curve, large sinus region, trabeculation hypertrophic Aorta, LV and RV, left and right ventricles, PA, pulmonary artery, PB, parietal band (dorsal conus ridge), 3V, third ventricle, VS, ventricular septum, VSD, ventricular septal defect.

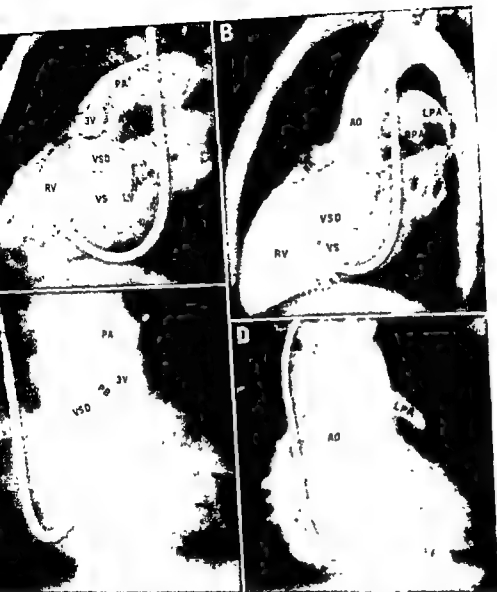

Fig 290 —Tetralogy of Fallot with infundibular and valvular stenosis. Girl, aged 11 (M V, 81009). Great constriction of ostium infundibuli (to right of PB in C). Small third ventricle. Jet of contrast from the valvular orifice into pulmonary artery (slightly below PA in A). Septal defect is almost as wide as the aorta. B, only the left main branch of the pulmonary artery is visible.

RV, right ventricle, VS, ventricular septum, VSD, ventricular septal defect.



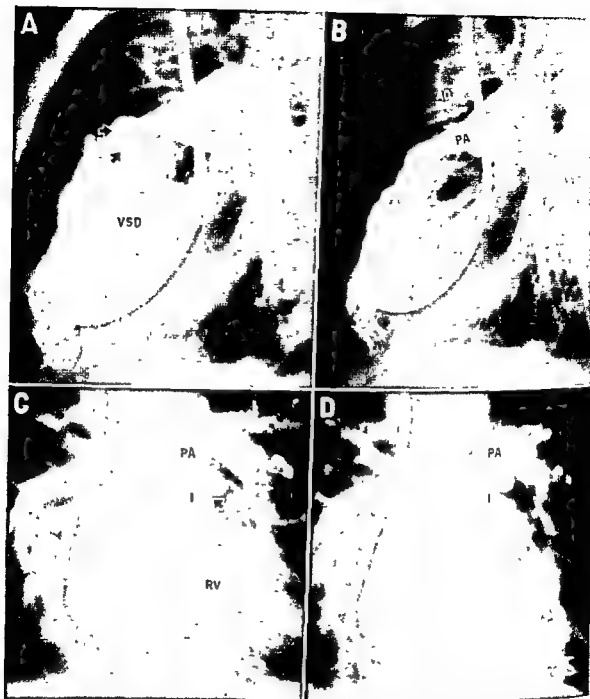

Fig. 289.—Tetralogy of Fallot with infundibular and valvular stenosis. Boy, aged 5 (LH 470204). Cusps are fused into a dome (arrow in C). Large variations in volume in infundibulum (C and D). Above sinuses of Valsalva (arrows in A) main trunk of the pulmonary artery is short and narrow, constriction of both main branches at their origin (slightly to the left of PA in C and D). Wide aorta, over-riding about 50 per cent AO, aorta, I, infundibulum, PA, pulmonary artery, RV, right ventricle, VSD, ventricular septal defect

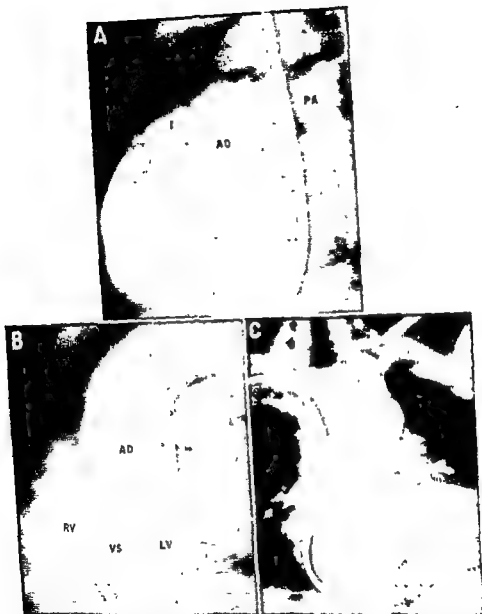

Fig 292.—Tetralogy of Fallot. Boy, aged 3 (H.T. 490411). Extremely large septal defect. Over-riding of aorta about 50 per cent, and wide communication with left ventricle. Aorta is dilated and pulmonary artery is fairly short and narrow. AO, aorta, I, infundibulum, LV and RV, left and right ventricles, PA, pulmonary artery, VS, ventricular septum.



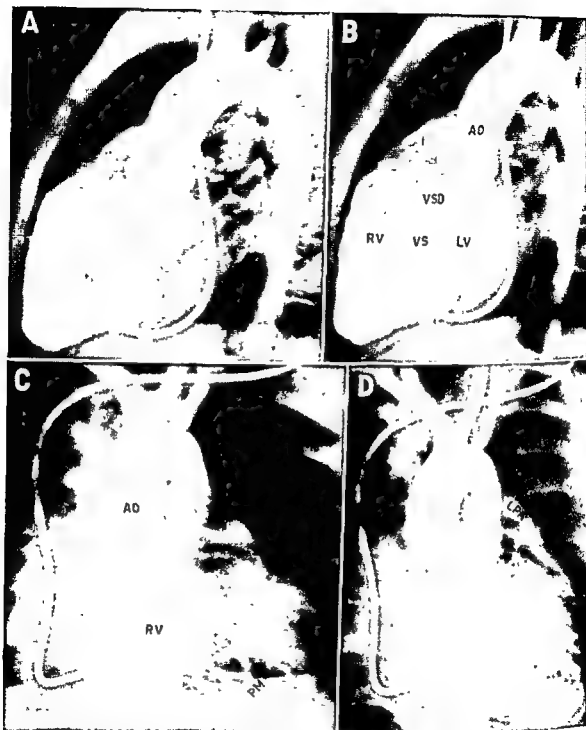

**Fig. 291.**—Tetralogy of Fallot. Girl, aged 5. The constricted infundibulum partly overlaps the aortic. Left branch of the pulmonary artery is narrow, about 25 per cent. As in all the other cases illustrated, the coronary arteries originate in the aorta. AO, aorta; I, infundibulum; LPA, left pulmonary artery; LV and RV, left and right ventricles; PM, papillary muscle; VS, ventricular septum; VSD, ventricular septal defect.

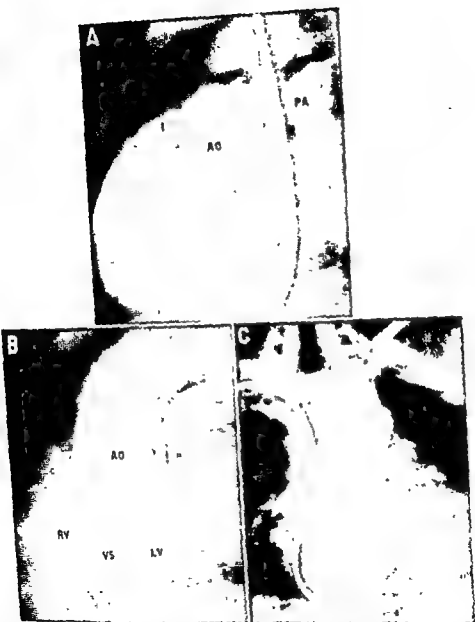

Fig 292.—Tetralogy of Fallot Boy, aged 3 (H.T. 490411). Extremely large septal defect Overriding of aorta about 50 per cent, and wide communication with left ventricle Aorta is dilated and pulmonary artery is fairly short and narrow AO, aorta, I, infundibulum, LV and RV, left and right ventricles. PA, pulmonary artery, VS, ventricular septum.

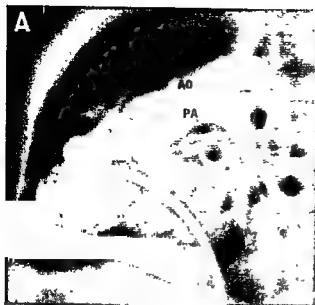

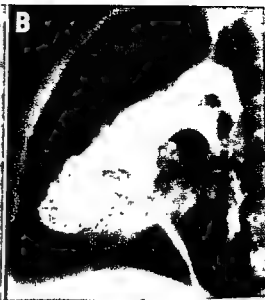

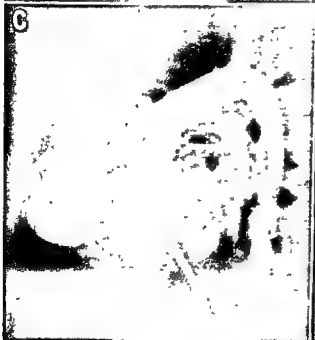

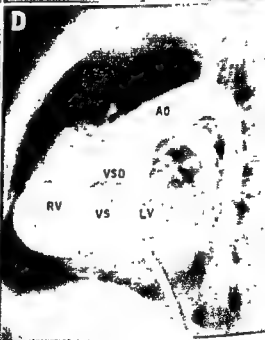

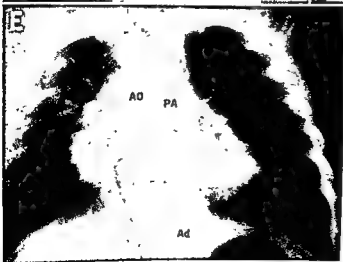

777 ... of Fallot, Girl,  
orta is  
is the  
right ventricle. Communication be-  
tween left ventricle and aorta is rela-  
tively narrow. This is presumably the  
cause of death in left ventricular fail-  
ure after anastomosis (Blalock's op-  
eration) had been performed. Both  
infundibulum and pulmonary artery  
are narrow. Ad, descending aorta, AO,  
ascending aorta, LV and RV left and  
right ventricles, PA, pulmonary ar-  
tery, VS, ventricular septum, VSD,  
ventricular septal defect



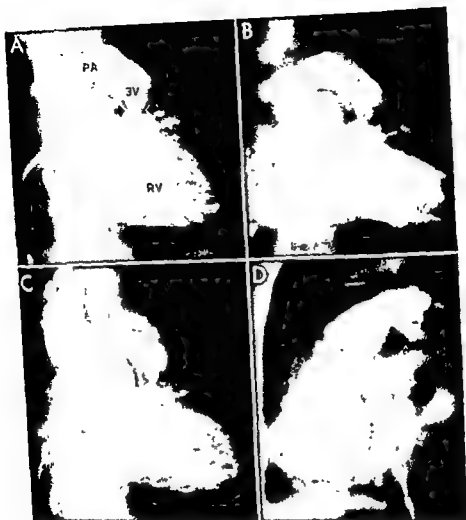

Fig 294.—Tetralogy of Fallot. Boy, aged 1 (R S 530812) Infundibular stenosis with great constriction especially of ostium infundibuli (between arrows in A) through displacement chiefly of parietal band Third ventricle (3V) fairly small. The ventricular septal defect is clearly visible in D PA, pulmonary artery, RV, right ventricle





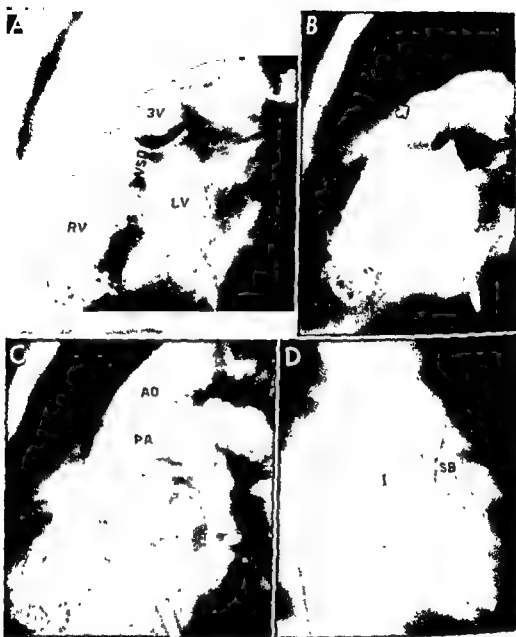

**Fig. 295.**—Tetralogy of Fallot. Girl, aged 1 (K.K. 550918) The outline of the ventricular septal defect (VSD) is distinct. It is about 8 mm wide. Great displacement of both parietal and septal bands, with considerable stenosis of ostium infundibuli. Valvular pulmonary stenosis (arrow in B) as well Aorta 50 per cent over-riding Infundibulum (I) of left ventricle wide. AO, aorta, LV and RV, left and right ventricles, PA, pulmonary artery, SB, septal band, VS, ventricular septum, 3V, third ventricle



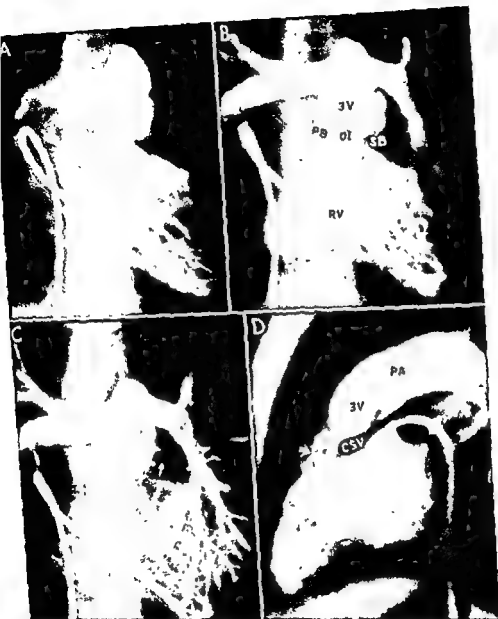

Fig 296.—Tetralogy of Fallot Girl, aged 11 (M.L. 480614). Fairly marked displacement of both parietal (PB) and septal band (SB) with constriction of ostium infundibuli (OI). Numerous small pits and channels are present, particularly on the anterior aspect of the stenosis (arrow in D). Aorta not over-riding or only inappreciably so. AO, aorta, CSV, crista supraventricularis, PA, pulmonary artery, RV, right ventricle, 3V, third ventricle (continued).



Fig. 296 (cont.)

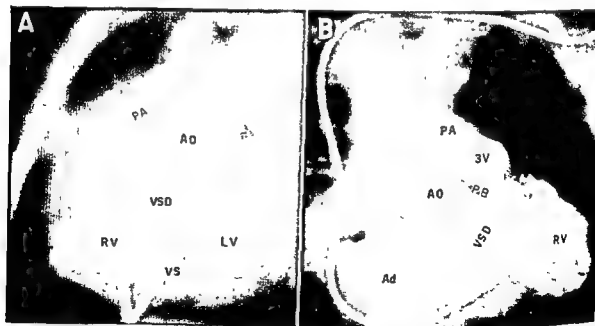

Fig. 297.—Tetralogy of Fallot. Boy, aged 4 (L.P. 491023) Marked stenosis, particularly of ostium infundibuli, with small, contrast-filled channels seen at this site Third ventricle is fairly large. Aorta, the apex. Ad, pulmonary a tricular septum; VSD, ventricular septal defect

The sinus region is large and forms and RV, left and right ventricles, PA, ridge), 3V, third ventricle, VS, ven-

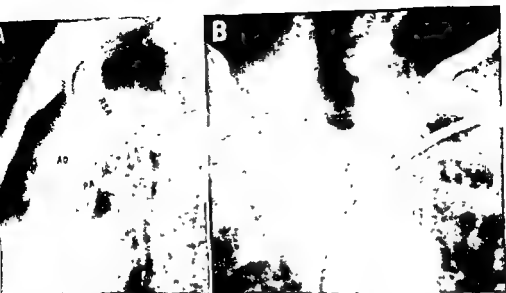

Fig. 298 —Tetralogy of Fallot (Blalock's operation). Boy, aged 12 (L.K. 400930). A, right subclavian artery, which has been brought down and anastomosed with the pulmonary artery, is filled with contrast medium. B, extensive collateral circulation in superior part of thorax. AO, aorta, PA, pulmonary artery, RSA, right subclavian artery.

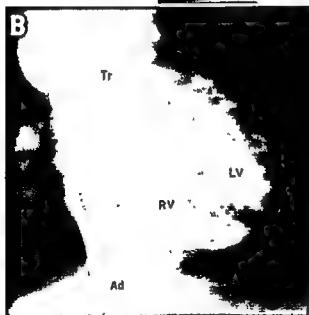

Fig. 1. A. A. A. A. A.

... of infundibulum  
common  
course and  
observed  
r septum



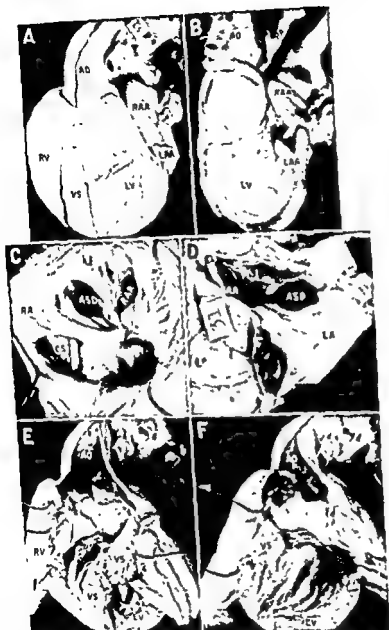

299b —Same case as in Figure 299a. Both ventricles are shown. The common part of septum is entirely lacking, muscular part ends in a curved margin about 2 cm below the aortic valve. Aorta is extremely wide and non-elastic. The parts lying over each ventricle have a thin wall.



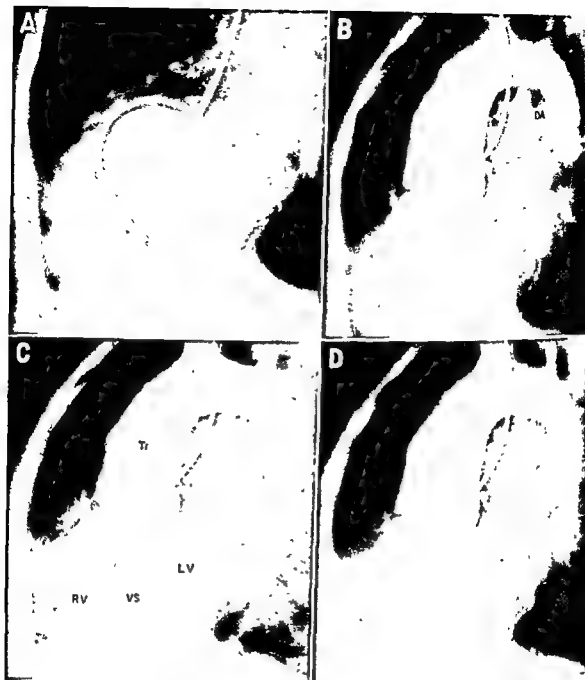

Fig. 300 —Pseudotruncus and patent ductus arteriosus. Boy, aged 8 (L.R. 460604) A-D, up of the catheter, inserted in left ventricle, recoils to the right during injection. D, both ventricles over-riding about 50 per cent. Large septal defect. Pul- the ventricles (DA in B; arrow in C). DA, ductus arteriosus, LV and RV, left and right ventricles, PA, pulmonary artery, Tr, truncus, VS, ventricular septum (continued)



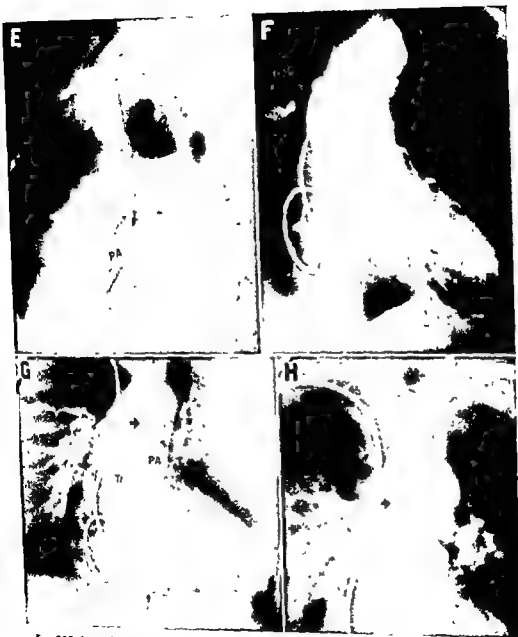

Fig 300 (cont) —E and G contrast plane, where pulmonary a vessel runs toward right lateral bronchial artery





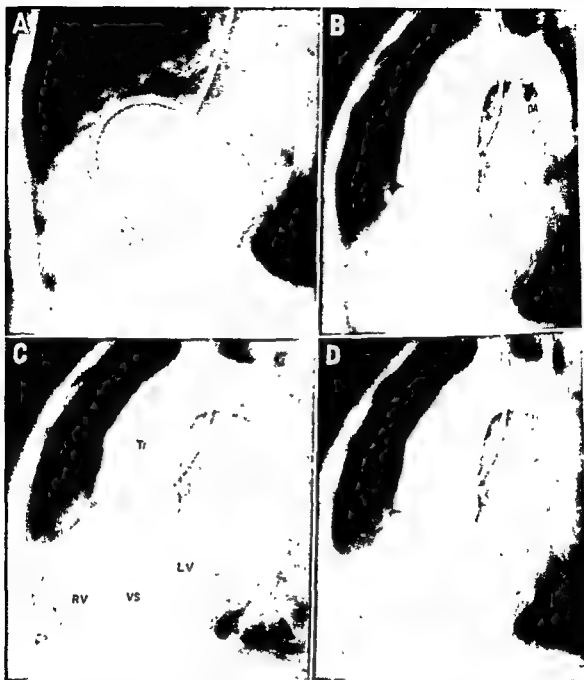

Fig. 300.—Pseudotruncus and patent ductus arteriosus. Boy, aged 8 (L.R. 460604). A-D, up of the catheter, inserted in left ventricle, recoils to the right during injection. D, both ventricles are large, the right is hypertrophic and has a thick wall. Wide aorta, over-riding about 50 per cent. Considerable decrease in caliber below orifice of ductus arteriosus. Large septal defect. Pulmonary artery is filled from a fairly wide patent ductus and not from the ventricles (DA in B, arrow in G). DA, ductus arteriosus, LV and RV, left and right ventricles, PA, pulmonary artery, Tr, truncus; VS, ventricular septum (*continued*).



Fig. 301 (cont)



Fig 302 —Pseudotruncus. Boy, aged 2 months (R.N 530327) No filling of infundibulum of right ventricle nor of pulmonary artery. All the contrast medium flows out through a dilated aorta (truncus). The film, exposed during systole, shows the thick ventricular wall. The small left ventricle, visible in earlier exposures, empties its entire contents during systole, so cannot be visualized. RV, right ventricle, Tr, truncus.



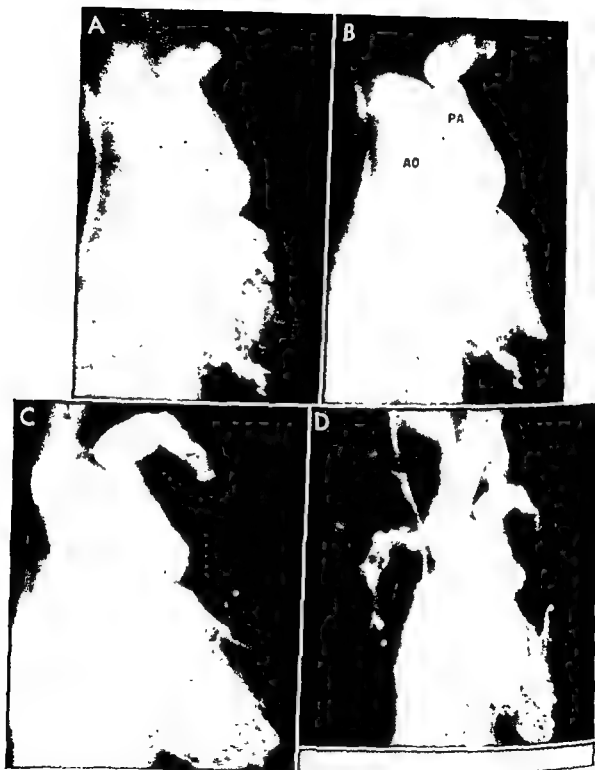

Fig. 301.—Tetralogy of Fallot. Woman, aged 22 (I.L. 330127). Combined valvular and infundibular stenosis. Typical jet in pulmonary artery (E) as in valvular pulmonary stenosis. The pulmonary artery lies to the left of the aorta. Complete transposition of aorta. A-D, frontal view, E-G, lateral view. AO, aorta, PA, pulmonary artery, 3V, third ventricle (continued)



Fig 303b —Functioning anastomosis in tetralogy of Fallot Same case as in Figure 303a. Blalock-Taussig operation was performed, left subclavian artery ( $a_1$ ) being used Infundibular stenosis, the right-sided aorta is 50 per cent over-riding The left carotid artery is given off as the last branch of the ascending aorta AO, aorta; PA, pulmonary artery



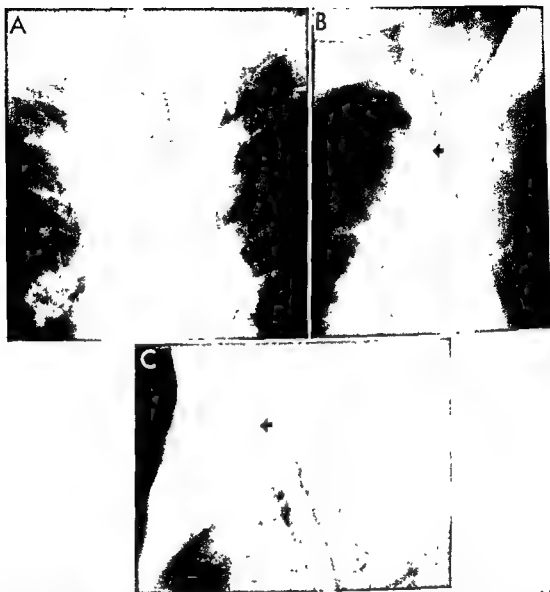

**Fig. 303a.**—Tetralogy of Fallot (Blalock's operation) Girl, aged 10 (B L 450406) cf Fig. 303b Right-sided aorta The anastomosing left subclavian artery runs behind the esophagus and causes an impression in it (arrow in C).

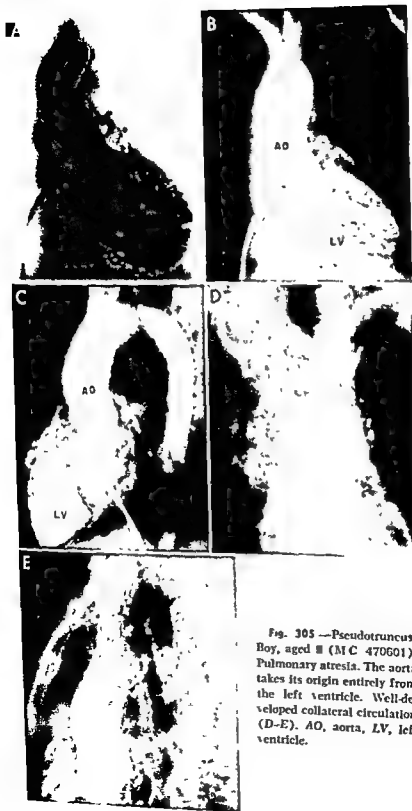

Fig. 305 —Pseudotruncus. Boy, aged 11 (MC 470601). Pulmonary atresia. The aorta takes its origin entirely from the left ventricle. Well-developed collateral circulation (D-E). AO, aorta, LV, left ventricle.

right ventricle and the septal defect was relatively small. After an anastomosis had been carried out, left-sided heart failure occurred and pulmonary edema developed.

We are well aware of the fact that the passage of contrast medium to the left ventricle through the *septal* defect may be dependent on the artificial conditions which arise, owing to the rise in pressure in the



Fig. 304.—Pseudotruncus Boy, aged 6 (A.V. 510904). Extensive collateral circulation. A large collateral (arrow) takes its origin from the anterior wall of the aorta (bronchial artery?).

right ventricle during the injection. Consequently, the passage of contrast medium should not be regarded as conclusive evidence of the direction of the shunt. The same reservation applies to corresponding observations when angiocardiography is performed by means of intravenous injection of contrast medium with the patient in the recumbent position. This is because the possibility cannot be ruled out that the

heavy, contrast-mixed blood creates an artificial flow through the septal defect, which lies posteriorly.

The anatomy of the systemic arteries should be evident from the angiocardiograms. In one of our cases the subclavian artery was lacking on one side, and the blood flow took place through a collateral circulation. In another case, this artery was so short and its course was such that it was considered to be unsuitable for anastomosis to the pulmonary artery. A similar analysis of the vascular anatomy has been used as a guide in considering operation according to Potts's method. Postoperative angiocardiography may also be indicated when reoperation is considered. A functioning anastomosis is illustrated in Figures 298 and 303.

Of our seven cases of pulmonary atresia (pseudotruncus), six were investigated by angiocardiography (Figs. 299, 300 and 302). It was fully evident from the examination that atresia was present in and below the pulmonary orifice. In one case, the main trunk of the pulmonary artery and its branches were filled with contrast medium through a wide ductus arteriosus and a bronchial artery running to the right pulmonary branch of the main trunk (Fig. 300). A wide collateral vessel was also visible in another case (Fig. 304). In these two cases the aorta was wide and the degree of over-riding about 50 per cent. In the four other cases, no filling of the pulmonary vessels was visible. In one of these cases, a narrow patent ductus was, however, found at autopsy, and the aorta was almost completely transposed (Fig. 301). In one, the aorta took its origin completely from the left ventricle (Fig. 305). In the remaining case, it was difficult to determine the position of the aortic root in relation to the ventricular septum, owing to the atypical course of the latter (Fig. 299).

- b) With pulmonary flow via bronchial arteries. Cases of "true" truncus arteriosus without pulmonary arteries are also included in this group. Differential diagnosis cannot be established clinically.

2. Persistent truncus arteriosus, when one or both of the pulmonary arteries take their origin from the truncus.

In persistent truncus arteriosus without pulmonary artery branch stenosis the pressure in the pulmonary artery is as high as that in the aorta. There is both a right to left and a left to right shunt from the ventricles to the truncus. The pulmonary flow is determined by the peripheral resistance in the pulmonary vascular bed. As a rule, it is so low that pulmonary flow is greatly increased and cyanosis is therefore only mild. If the resistance increases, because of changes in the small pulmonary arteries, pulmonary flow may decrease so that considerable cyanosis develops. If only one branch of the pulmonary artery is present, there will be a pronounced reduction in pulmonary flow.

We have observed two cases of persistent truncus arteriosus. One was a 17-year-old girl who underwent cardiac catheterization at another hospital, only the roentgenologic examination, including angiocardioraphy, was performed by us. This patient had a pulmonary artery to one lung only, she was so cyanotic that tetralogy of Fallot had been suspected earlier. In the second case the history was as follows:

Boy, AGE 15 MONTHS (PN 530307) — Heart disease was detected at 11 months of age, on account of a murmur. Physical development was retarded. There was slight external cyanosis only. Dyspnea occurred even on slight exertion. The physical findings were characterized by a marked precordial bulge, a systolic thrill, parasternal lift and a harsh systolic murmur with a maximum over the apex. The second sound was loudest over the pulmonary area. It was accentuated and strikingly pure.

The electrocardiogram in this case showed a right ventricular hypertrophy and, in addition, tall P waves over the right precordium.

In cardiac catheterization, the catheter passed from the right ventricle into the

truncus arteriosus but not into the branches of the pulmonary artery. Systolic pressure was the same in the ventricle and in the truncus. Oxygen saturation of the blood from the truncus was 67 per cent, and its oxygen content was 2.3 volumes per cent higher than that of the right ventricle. The volume of the right to left shunt could not be determined, since the oxygen content of the blood in the left side of the heart was unknown. This is because it cannot be assumed that the pulmonary venous blood is 95 per cent saturated with oxygen in a case with a considerable pulmonary flow, particularly in the presence of a right to left shunt. No

may be obtained in the presence of any large defect in the membranous part of the ventricular septum with a right to left shunt. Gatzsche (292) succeeded in one case in advancing the catheter from the truncus arteriosus into one branch of the pulmonary artery, and confirmed the diagnosis in this way. In our two cases, the diagnosis could be made only after angiocardioraphic examination. The difficulty of establishing the diagnosis on the basis of findings at cardiac catheterization has also been stressed by Anderson et al. (14).

#### ROENTGENOLOGIC EXAMINATION

The roentgen appearance of the heart in true persistent truncus arteriosus is usually the same as in tetralogy of Fallot with pulmonary atresia. Rowe and Vlad (570), however, pointed out that the configuration may be less typical if part of the hypertrophied left ventricle forms a segment in the left border, a bulge appearing at that site at which a concavity is seen in other cases. When a bulge is present at the site of the pulmonary artery, it is caused by the left pulmonary artery and usually has a high take-off (17). If pulmonary arteries are given off from the truncus, the vascularity of the lungs is increased. It is generally stated that the aortic arch is clearly visualized, and the ascending aorta and the aortic arch are often prominent. A right-



IF THE truncus conus ridge fails to develop, the truncus arteriosus does not separate into the aorta and the pulmonary artery (see p. 38). A single artery takes its origin from the ventricles. At the same time, there is a defect in the membranous part of the ventricular septum, which is overriden by the truncus. The defect sometimes involves the whole septum, so that a single ventricle is formed. The aortic arch and the main stem of the pulmonary artery, or both branches separately, are given off from the truncus arteriosus. In rare cases, the sixth branchial arch disappears, and the pulmonary branch on one or on both sides is lacking (216). Still more rarely, the right pulmonary artery is given off from the ascending aorta, proximal to the innominate artery, whereas the left branch is given off from the well developed trunk of the pulmonary artery, which takes its origin in the normal way from the right ventricle (145). The anomaly has been ascribed to abnormal septation of the truncus arteriosus (582). The presence or absence of pulmonary arteries is decisive for the clinical syndrome.

When both lungs are supplied by pulmonary arteries, their blood volume is plentiful unless the pulmonary artery branches are stenosed at the origin of the truncus. The pressure and oxygen content of the pulmonary artery and the aorta are the same.

When pulmonary arteries are lacking, the lungs receive their blood supply through

collaterals, mainly through bronchial arteries. As a rule, the blood volume of the lungs is greatly decreased. The clinical features are the same as in tetralogy of Fallot with pulmonary atresia and a collateral circulation through bronchial arteries ("pseudotruncus" or "truncus aorticus" (650)). It is true that, embryologically, they are widely divergent malformations, but the differential diagnosis can be made only at autopsy. Cases of truncus arteriosus with absence of the pulmonary arteries have therefore been classified by us as tetralogy of Fallot with pulmonary atresia (see p. 248). In the latter malformation, there is usually a patent ductus arteriosus which supplies the lungs with blood. When the sixth aortic arches are lacking, neither the pulmonary arteries nor the ductus arteriosus can exist (216).

By means of angiocardigraphy, we have been able to show how the contrast medium leaves the heart only through the aorta and, via the patent ductus, fills the main trunk of the pulmonary artery in a retrograde direction down to the atresic orifice (Fig 300). It is sometimes possible in this way to differentiate during life between a true truncus arteriosus and "pseudotruncus". Consequently, we have used the following clinical classification

- 1 Tetralogy of Fallot with pulmonary atresia ("pseudotruncus," "truncus aorticus")
  - a) With pulmonary flow through a patent ductus arteriosus

b) With pulmonary flow via bronchial arteries. Cases of "true" truncus arteriosus without pulmonary arteries are also included in this group. Differential diagnosis cannot be established clinically.

2. Persistent truncus arteriosus: when one or both of the pulmonary arteries take their origin from the truncus.

In persistent truncus arteriosus without pulmonary artery branch stenosis the pressure in the pulmonary artery is as high as that in the aorta. There is both a right to left and a left to right shunt from the ventricles to the truncus. The pulmonary flow is determined by the peripheral resistance in the pulmonary vascular bed. As a rule, it is so low that pulmonary flow is greatly increased and cyanosis is therefore only mild. If the resistance increases, because of changes in the small pulmonary arteries, pulmonary flow may decrease so that considerable cyanosis develops. If only one branch of the pulmonary artery is present, there will be a pronounced reduction in pulmonary flow.

We have observed two cases of persistent truncus arteriosus. One was a 17-year-old girl who underwent cardiac catheterization in another hospital, only the roentgenologic examination, including angiocardioraphy, was performed by us. This patient had a pulmonary artery to one lung only, she was so cyanotic that tetralogy of Fallot had been suspected earlier. In the second case, the history was as follows:

Boy, AGED 15 MONTHS (PN 520207)

The electrocardiogram in this case showed a right ventricular hypertrophy and, in addition, tall P waves over the right precordium.

In cardiac catheterization, the catheter passed from the right ventricle into the

truncus arteriosus but not into the branches of the pulmonary artery. Systolic pressure was the same in the ventricle and in the truncus. Oxygen saturation of the blood from the truncus was 67 per cent, and its oxygen content was 2.3 volumes per cent higher than that of the right ventricle. The volume of the right to left shunt could not be determined, since the oxygen content of the blood in the left side of the heart was unknown. This is because it cannot be assumed that the pulmonary venous blood is 95 per cent saturated with oxygen in a case with a considerable pulmonary flow, particularly in a young child (see p. 372). No definite diagnosis could be established on the basis of these findings. The same results may be obtained in the presence of any large defect in the membranous part of the ventricular septum with a right to left shunt. Gatzsche (292) succeeded in one case in advancing the catheter from the truncus arteriosus into one branch of the pulmonary artery, and confirmed the diagnosis in this way. In our two cases, the diagnosis could be made only after angiocardioraphic examination. The difficulty of establishing the diagnosis on the basis of findings at cardiac catheterization has also been stressed by Anderson *et al.* (14).

### ROENTGENOLOGIC EXAMINATION

The roentgen appearance of the heart in true persistent truncus arteriosus is usually the same as in tetralogy of Fallot with pulmonary atresia. Rowe and Vlad (570), however, pointed out that the configuration may be less typical if part of the hypertrophied left ventricle forms a segment in the left border, a bulge appearing at that site at which a concavity is seen in other cases. When a bulge is present at the site of the pulmonary artery, it is caused by the left pulmonary artery and usually has a high take-off (17). If pulmonary arteries are given off from the truncus, the vascularity of the lungs is increased. It is generally stated that the aortic arch is clearly visualized, and the ascending aorta and the aortic arch are often prominent. A right-

sided aortic arch is common. The diagnosis can be made during life, by means of angiocardiography, if one or both of the pulmonary arteries can be seen to take their origin together with the aorta and the coronary arteries from a common trunk.

Both of our cases (Fig. 306) presented an appearance similar, in most respects, to that of tetralogy of Fallot with pulmonary atresia. The right ventricle was enlarged and hypertrophic, its anterior surface was greatly bulging, the apex was upturned, and

cranial pulmonary vessels were excessively narrow and scanty. In the left lung, the vessels were dilated centrally but decreased greatly in caliber in the periphery of the hilum. Consequently, they had the appearance characteristic of pulmonary hypertension in the presence of increased resistance. The total blood volume of the lungs was estimated to be reduced, and there was no enlargement of the left atrium. The aortic arch, which was right-sided, was slightly increased in width.



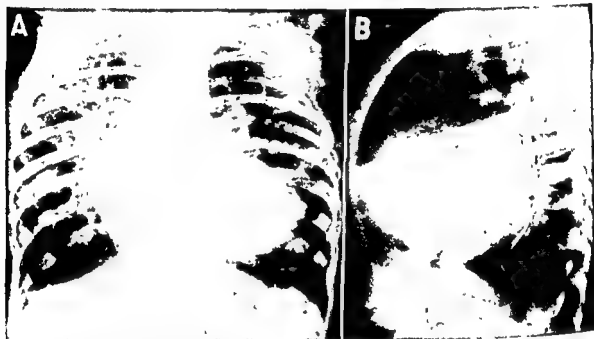

Fig. 306.—Persistent truncus arteriosus. Boy, aged 1 year (P.N. 530307). Enlargement of right ventricle, with upturning and angulation of apex as in tetralogy of Fallot; narrow aorta, main trunk of pulmonary artery cannot be identified, greatly increased vascularity of lungs, dilatation of right and left atria

a distinct concavity in the cardiac border was visible at the site of the infundibulum. The pulmonary artery could not be visualized; the right atrium was enlarged.

The features were nevertheless divergent to some extent in the two cases. In the 1-year-old boy (Fig. 306) the blood volume of the lungs was increased, the left atrium was moderately enlarged, and the aortic arch—which was left-sided, but could not otherwise be judged in detail—was probably narrow. In the 17-year-old patient, the vessels to the right lung were exceedingly sparse, and both the central and the periph-

#### ELECTROKYMOGRAPHY

This examination was performed in one of the cases. The electrokymograms of the pulmonary artery and the aorta are demonstrated in Figure 307. The former had the appearance characteristic of raised pressure in the pulmonary artery. In the latter, which also had an abnormal configuration, the position of the incisura and dicrotic wave farthest down on the descending limb is presumably a manifestation of the increased blood flow and of the raised pulse pressure in the aorta.

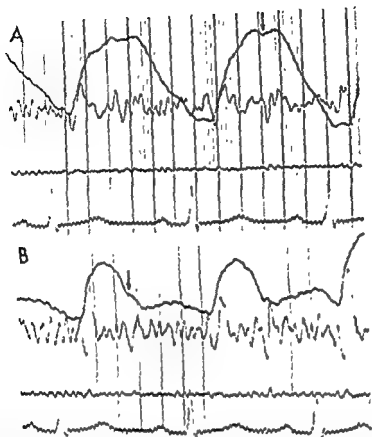

Fig 307.—Electrocardiograms in persistent truncus arteriosus. Girl, aged 17 (S A 361223). Frequency channels, 10 and 20 cps. A, left pulmonary artery. Onset of upstroke at normal interval after Q wave; rise continues until end of systole. Anacrotic notch is present in its superior part. Above it, the rise is slow. Shallow incisura and low dicrotic wave at summit of curve. B, aortic arch. Incisura lies far down (arrow) and dicrotic wave is small. Onset of upstroke occurs at normal time.

sided aortic arch is common. The diagnosis can be made during life, by means of angiocardiology, if one or both of the pulmonary arteries can be seen to take their origin together with the aorta and the coronary arteries from a common trunk.

Both of our cases (Fig. 306) presented an appearance similar, in most respects, to that of tetralogy of Fallot with pulmonary atresia. The right ventricle was enlarged and hypertrophic, its anterior surface was greatly bulging, the apex was upturned, and

eral pulmonary vessels were excessively narrow and scanty. In the left lung, the vessels were dilated centrally but decreased greatly in caliber in the periphery of the hilum. Consequently, they had the appearance characteristic of pulmonary hypertension in the presence of increased resistance. The total blood volume of the lungs was estimated to be reduced, and there was no enlargement of the left atrium. The aortic arch, which was right-sided, was slightly increased in width.



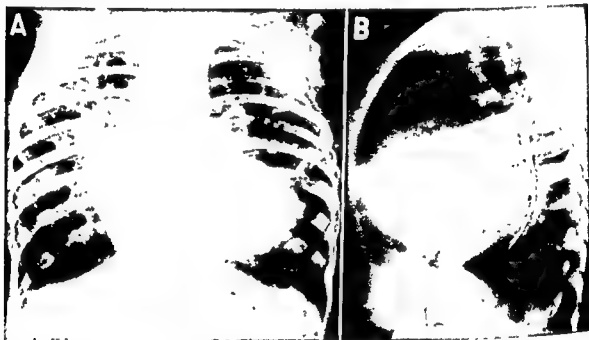

Fig. 306.—Persistent truncus arteriosus. Boy, aged 1 year (P.N. 530307). Enlargement of right ventricle, with upturning and angulation of apex as in tetralogy of Fallot; narrow aorta, main trunk of pulmonary artery cannot be identified, greatly increased vascularity of lungs, dilatation of right and left atria.

a distinct concavity in the cardiac border was visible at the site of the infundibulum. The pulmonary artery could not be visualized; the right atrium was enlarged.

The features were nevertheless divergent to some extent in the two cases. In the 1-year-old boy (Fig. 306) the blood volume of the lungs was increased, the left atrium was moderately enlarged, and the aortic arch—which was left-sided, but could not otherwise be judged in detail—was probably narrow. In the 17-year-old patient, the vessels to the right lung were exceedingly sparse, and both the central and the periph-

#### ELECTROKYMOGRAPHY

This examination was performed in one of the cases. The electrokymograms of the pulmonary artery and the aorta are demonstrated in Figure 307. The former had the appearance characteristic of raised pressure in the pulmonary artery. In the latter, which also had an abnormal configuration, the position of the incisura and dicrotic wave farthest down on the descending limb is presumably a manifestation of the increased blood flow and of the raised pulse pressure in the aorta.

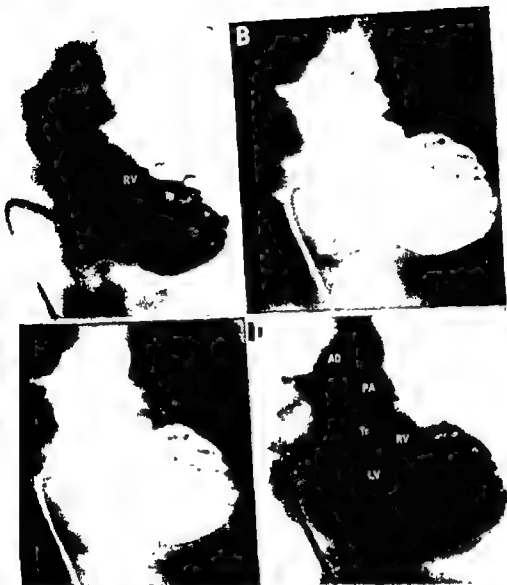

Fig 309.—Persistent truncus arteriosus. Boy, aged 1 year (P.N. 530307) Dilated and hyperrophied right ventricle lies anteriorly to large left ventricle. Ventricular septum lies practically in the frontal plane. About 50 per cent over-riding of truncus. Pulmonary artery arises from dorsal aspect of truncus, just over 1 cm above the valvular plane, its main branches are of about the same width. AO, aorta, LV and RV, left and right ventricles. PA, pulmonary artery. Tr, truncus, VS, ventricular septum (*continued*).



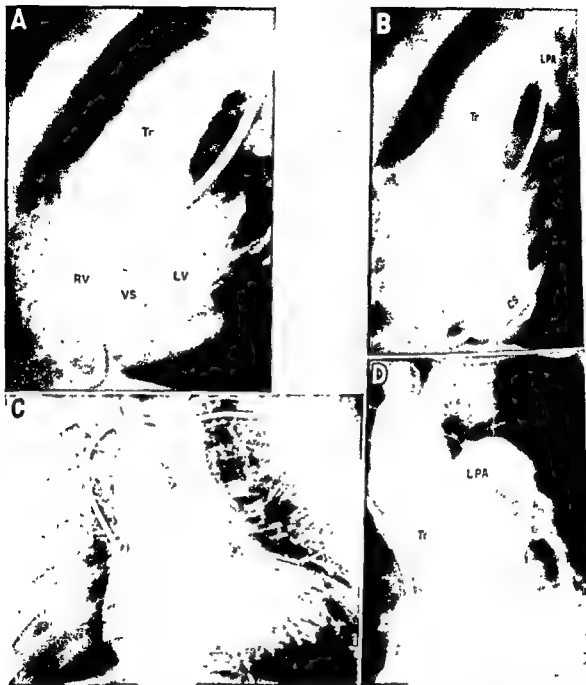

**Fig. 308.**—Persistent truncus arteriosus and atresia of right branch of pulmonary artery. Girl, aged 17 (S A 361223) Shape of heart is the same as in Figure 306, with considerable upturning and angulation of apex. No dilatation of left atrium or left ventricle. Right ventricle is large and thick-walled. The wide truncus overrides the ventricular septum by about 50 per cent. Pulmonary artery arises from left side of truncus, about 3 cm cephalad to valvular plane. Only left branch of pulmonary artery is visible, it divides into two branches of almost equal width. Peripherally, the pulmonary vessels are extremely narrow. No filling of vessels in right lung. During injection, the catheter tip slips into the right atrium, and coronary sinus then becomes filled. AO, aorta, CS, coronary sinus, LPA, left branch of pulmonary artery, LV and RV, left and right ventricles, Tr, truncus, VS, ventricular septum.

## ANGIOCARDIOGRAPHY

An angiocardio-graphic examination was made in both cases, the contrast medium being injected into the right ventricle (Figs 308 and 309)

In both cases the wide truncus arteriosus over-rode a large ventricular septal defect. In the 1-year-old, the pulmonary artery arose from the back of the truncus and branched immediately into two wide main trunks. The central and peripheral vessels of the lungs were also wide. The superior part of the ascending aorta, the aortic arch, and the descending aorta were, on the contrary, narrow.

In the 17-year-old, only the left pulmonary artery had developed. It was wide and arose from the left anterior segment of the truncus. Centrally in the left lung the vessels were wide, but they decreased greatly in width in the periphery of the hilum. The course of the narrow peripheral vessels was somewhat irregular. The right lung was supplied through fine-caliber bronchial arteries which became filled simultaneously with the intercostal arteries. They presumably originated in the descending aorta. The aortic arch, which was narrow,

is that the main part of the collected output of the ventricles was shunted to the pulmonary artery, owing to the low resistance in the pulmonary circulation. The flow through the aorta was therefore reduced, and the aortic arch was narrower than normally. This does not, as a rule, occur in tetralogy of Fallot and should therefore be helpful in differential diagnosis.

In the older patient, in whom only one pulmonary artery was demonstrated to be present, resistance in the pulmonary circulation was increased. Consequently, the major part of the blood flowing through the truncus passed into the systemic circuit. As in tetralogy of Fallot, the aorta was somewhat increased in width.

The pulmonary artery and its main branches ran medially in the mediastinum, this is the reason why they could not be identified on ordinary roentgenologic examination, despite their quite appreciable dilatation. A similar case was diagnosed at angiocardio-graphy by Abrams and Kaplan (4).

A unilateral pulmonary artery has been observed in conditions other than persistent truncus arteriosus and tetralogy of Fallot. As a rule, the abnormal hemithorax then presents a decreased volume, resulting in retraction of the diaphragmatic dome, a reduction in the breadth of the intercostal spaces and displacement of the mediastinum (718). These features were not present in the second case just described.

could a patent ductus arteriosus be identified

In the younger patient, the aortic arch was narrow; the most probable explanation





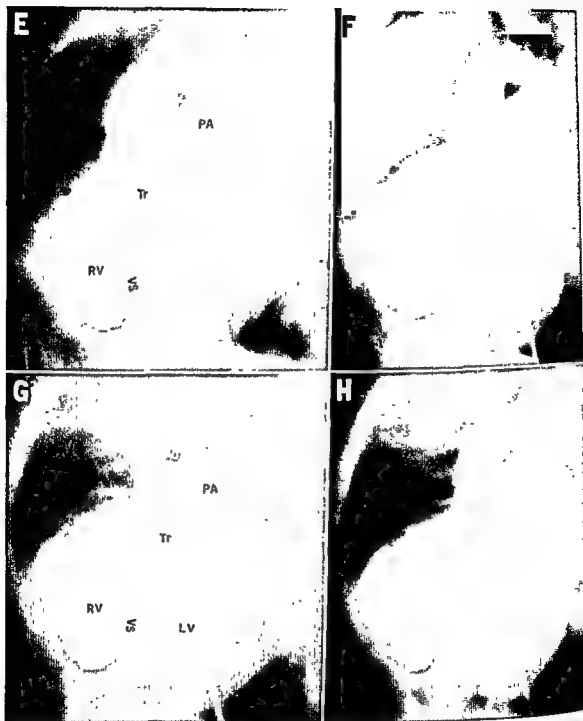

Fig. 309 (cont.)

## ANGIOCARDIOGRAPHY

An angiocardio-graphic examination was made in both cases, the contrast medium being injected into the right ventricle (Figs 8 and 309).

In both cases the wide truncus arteriosus eroded a large ventricular septal defect. In the 1-year-old, the pulmonary artery arose from the back of the truncus and branched immediately into two wide main trunks. The central and peripheral vessels of the lungs were also wide. The superior part of the ascending aorta, the aortic arch, and the descending aorta were, on the contrary, narrow.

In the 17-year-old, only the left pulmonary artery had developed. It was wide and arose from the left anterior segment of the truncus. Centrally in the left lung the vessels were wide, but they decreased greatly in width in the periphery of the hilum. The course of the narrow peripheral vessels was somewhat irregular. The right lung was supplied through fine-caliber bronchial arteries which became filled with contrast medium.

In a patient ductus arteriosus be identified.

In the younger patient, the aortic arch was narrow, the most probable explanation

is that the main part of the collected output of the ventricles was shunted to the pulmonary artery, owing to the low resistance in the pulmonary circulation. The flow through the aorta was therefore reduced, and the aortic arch was narrower than normally. This does not, as a rule, occur in tetralogy of Fallot and should therefore be helpful in differential diagnosis.

In the older patient, in whom only one pulmonary artery was demonstrated to be present, resistance in the pulmonary circulation was increased. Consequently, the major part of the blood flowing through the truncus passed into the systemic circuit. As in tetralogy of Fallot, the aorta was somewhat increased in width.

The pulmonary artery and its main branches ran medially in the mediastinum; this is the reason why they could not be identified on ordinary roentgenologic examination, despite their quite appreciable dilatation. A similar case was diagnosed at angiocardio-graphy by Abrams and Kaplan (4).

A unilateral pulmonary artery has been observed in conditions other than persistent truncus arteriosus and tetralogy of Fallot. As a rule, the abnormal hemithorax then presents a decreased volume, resulting in retraction of the diaphragmatic dome, a reduction in the breadth of the intercostal spaces and displacement of the mediastinum (718). These features were not present in the second case just described.

✓ VENTRICULAR septal defect as an isolated lesion is regarded as one of the most common forms of congenital heart disease. Wood (713) nevertheless pointed out that the incidence figures often given are presumably too high, since other malformations were earlier included under this heading. In combination with other cardiac anomalies, ventricular septal defect is, however, extremely common. In this chapter we shall, however, discuss only the isolated type and such conditions in which, from the functional point of view, the ventricular septal defect is predominant.

Ventricular septal defect and *maladie de Roger* have sometimes been used as synonymous terms. Taussig (650) distinguishes between *maladie de Roger*, "a simple perforation in the ventricular wall," and a high ventricular defect, "when the aortic septum fails to meet the ventricular septum." According to her definitions, the defect is small in *maladie de Roger* and causes only insignificant symptoms. The high septal defects, on the other hand, would give rise to severe symptoms because of their size. As Götzsche (292) has stressed, this classification has no historical justification, since Roger did not make such an anatomic distinction. The cases which Roger described had no signs or symptoms, apart from a murmur. Consequently, if the term *maladie de Roger* is to be used, it is suggested that it be reserved for the mild type.

The clinical features are dependent on the size of the defect. It ranges from a few millimeters to several centimeters in diameter. There are even cases in which the ventricular septum is lacking entirely. Associated malformations are frequently present in such cases.

Descriptions of the anatomy in ventricular septal defect have been given by Roltansky (567), Selzer (589), and Becu et al. (49). In most cases, the defect seen from the left ventricle lies immediately below the aortic valve and seen from the right ventricle lies below the crista supraventricularis. Only in about 10 per cent of cases is the defect situated above the crista supraventricularis. It is almost as uncommon to find a defect in the lower part of the septum.

Clinically, the most important and most usual combination is ventricular septal defect and pulmonary stenosis. In cases with a large left to right shunt, a pressure gradient between the pulmonary artery and the right ventricle is a common finding as a result of loss of velocity (see p. 120). In other cases, the stenosis is due to malformation of the pulmonary valve or the infundibulum. As we have already emphasized (p. 138), a classification of such combined forms of heart disease is always exceedingly difficult. If there is a left to right shunt and the pressure in the pulmonary artery is normal or raised, the ventricular septal defect seems to be the essential factor, even if the difference between the pressure in the

pulmonary artery and that in the right ventricle is considerable. This is because, in the majority of such cases, the high pressure in the right ventricle is caused by the large septal defect. Surgical treatment of the stenosis only is then contraindicated, since it brings about an increase in flow in the pulmonary circulation, whereas the pressure in the right ventricle remains unaltered.

Eisenmenger's complex is characterized anatomically by a subaortic septal defect and an over-riding aorta. In contrast to tetralogy of Fallot, there is no stenosis of the infundibulum or the valvular region. The evaluation of the over-riding of the aorta is, however, often difficult even at autopsy. When there is frank over-riding, no problem exists, but difficulties may be encountered in other cases. As Selzer (590) has pointed out, an impression is easily obtained of over-riding in all cases of subaortic septal defect, since the shape of the superior part of the ventricular septum is normally spiral.

Lew (424) has stated that "an abnormal architecture of the muscle bands of the right ventricle favors an Eisenmenger complex." In these cases, he found that the parietal part of the crista supraventricularis "may be enlarged, or represented by several muscle bundles with a varied configuration."

Many cases have been classified as Eisenmenger's complex even when the aorta was not over-riding. The diagnosis was then based on the clinical and hemodynamic findings (61, 674). In these cases, there was a right to left shunt through the ventricular septal defect. Obviously, the position of the aortic root and the crista supraventricularis is of great importance in the causation of a right to left shunt. Such a shunt can, however, occur even with normal aortic root if the pulmonary vascular resistance is high.

A small ventricular septal defect constitutes a great resistance to the flow, and a considerable fall in pressure occurs on passage of the blood through the defect. The right ventricular pressure may there-

fore be normal if the defect is small. If a very large defect is present there is, on the contrary, equilibration of the pressure in the two ventricles. Selzer (590) has stated that an intraventricular pressure gradient arises only when the defect is less than half the size of the aortic orifice. If the defect is so large that the ventricles function as a single chamber, the size of the flow in the systemic and pulmonary circulation, respectively, is determined by the total resistance in the two vascular systems. If the low resistance in the pulmonary circulation

the systemic circulation. With a large ventricular septal defect there is, however, always increased resistance in the pulmonary circulation, it may sometimes even be higher than that in the systemic circulation, so that the shunt is reversed and goes from right to left. Not only the size of the defect but also its position may be of hemodynamic importance, this will be discussed later (see p. 371).

The increased resistance is due to anatomic changes in the arterioles (176, 216, 219, 283, 593, 639). The vessel lumen is narrowed by a thick muscular media. There are also thick elastic laminae. Dense collagen is sometimes present in the adventitia. This is probably a persistence of the normal fetal type of pulmonary vessels. Later, usually not until after 20 years of age, obliterative intimal lesions appear in the large arteries, whereas the small vessels become dilated (219).

It is conceivable that the pulmonary vascular resistance increases with advancing age. The pulmonary hypertension might cause progression of the vascular changes. Exceedingly high resistance resulting in a right to left shunt may, however, occur even in early childhood (74, 700). We have tried, by means of regular roentgenologic examinations, to follow the changes in shape of the pulmonary vessels and the variations in heart volume in 24 children. In the great majority of cases the picture remained fairly unchanged until the age of 5 to 7



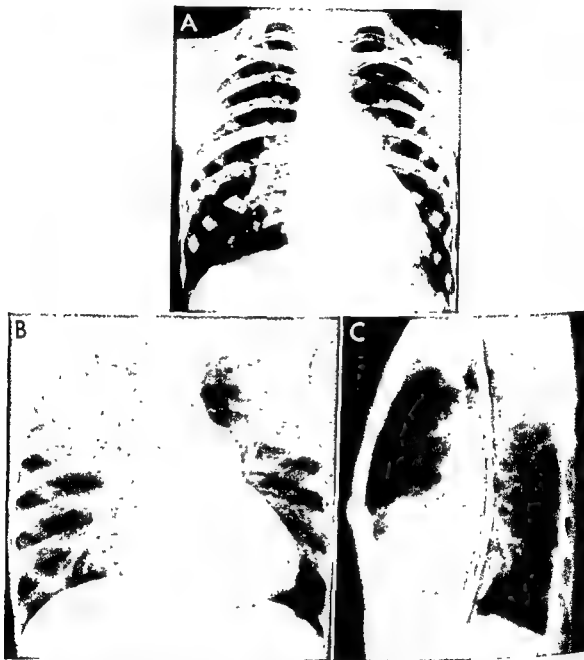

**Fig. 310.**—Ventricular septal defect and pulmonary hypertension. Girl (I.O. 490916) A, at 5 years of age, the pulmonary artery branches are dilated as far as the periphery, but with greatest dilatation centrally B-C, at 8 years, the features are typical of pulmonary hypertension, with narrow, irregularly defined vessels in periphery and wide central vessels. No enlargement of left atrium.

years. Thereafter, a reduction in the caliber of the vessels in the periphery was observed in many cases, as well as a decrease in relative heart volume and in dilatation of the left atrium (Figs. 310 and 311). In a few cases the shape of both the pulmonary vessels and the heart, as well as its relative

volume, were still unaltered at 10 to 15 years of age (Fig. 312). In one case, on the contrary, the typical features of high resistance were present as early as 6 months of age, the picture was unchanged on examination six years later. Thus there is a general tendency to increased resistance with



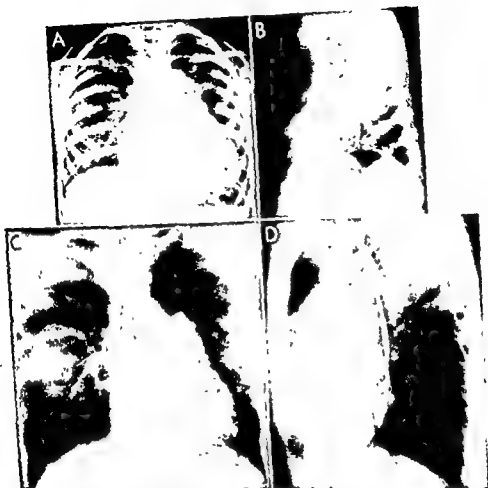

Fig. 311.—Ventricular septal defect and pulmonary hypertension. Girl (L.L.C. 421209). A-B, at 5 years of age, the width of the vessels is slightly decreased in periphery, but there is still considerable increase in heart volume and enlargement of left atrium. C-D, at 13 years, typical picture of increased resistance, with narrow, irregular pulmonary vessels and dilatation of main trunk of pulmonary artery. Inappreciable enlargement of heart, no enlargement of left atrium.

rising age, although large individual variations are found. Muller *et al* (497) were able to demonstrate, in the dog, the presence of changes in the small pulmonary arteries similar to those in pulmonary hypertension, when a large anastomosis had been made between the aorta and the pulmonary artery. This is an indication that increased resistance may arise as a result of high pressure in the pulmonary artery.

A left to right interventricular shunt leads to an increased flow through the

lungs, the left atrium and the ventricles. Since the shunt from the left to the right ventricle occurs mainly during systole, there is no appreciable increase in the diastolic filling of the right ventricle, but only an increased systolic flow. Consequently, a ventricular septal defect is characterized by a wide pulmonary artery and a normal or narrow aorta, enlargement of the left atrium and left ventricle, but a right atrium of normal size. With pulmonary hypertension, hypertrophy of the right ventricle and



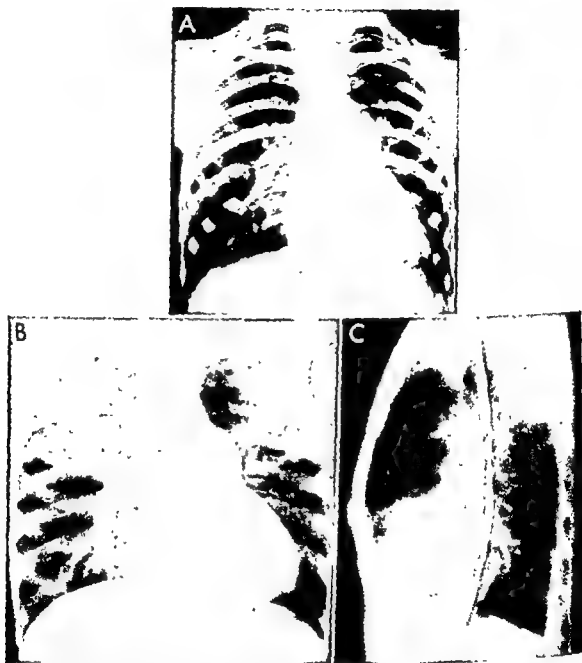

Fig. 310.—Ventricular septal defect and pulmonary hypertension. Girl (IO 490916) A, at 5 years of age, the pulmonary artery branches are dilated as far as the periphery, but with greatest dilatation centrally. B—C, at 8 years, the features are typical of pulmonary hypertension, with narrow, irregularly defined vessels in periphery and wide central vessels. No enlargement of left atrium.

years. Thereafter, a reduction in the caliber of the vessels in the periphery was observed in many cases, as well as a decrease in relative heart volume and in dilatation of the left atrium (Figs. 310 and 311). In a few cases the shape of both the pulmonary vessels and the heart, as well as its relative

volume, were still unaltered at 10 to 15 years of age (Fig. 312). In one case, on the contrary, the typical features of high resistance were present as early as 6 months of age, the picture was unchanged on examination six years later. Thus there is a general tendency to increased resistance with

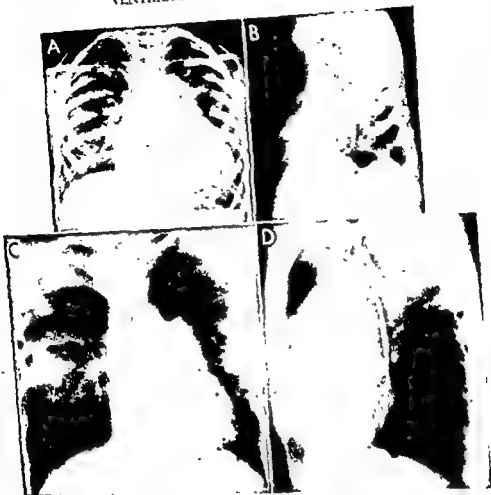

Fig 311.—Ventricular septal defect and pulmonary hypertension. Girl (L-L.C. 421209). A-B, at 3 years of age, the width of the vessels is slightly decreased in periphery, but there is still considerable increase in heart volume and enlargement of left atrium. C-D, at 13 years, typical picture of increased resistance, with narrow, irregular pulmonary vessels and dilatation of main trunk of pulmonary artery. Inappreciable enlargement of heart, no enlargement of left atrium.

rising age, although large individual variations are found. Muller *et al* (497) were able to demonstrate, in the dog, the presence of changes in the small pulmonary arteries similar to those in pulmonary hypertension, when a large anastomosis had been made between the aorta and the pulmonary artery. This is an indication that increased resistance may arise as a result of high pressure in the pulmonary artery.

A left to right interventricular shunt leads to an increased flow through the

lungs, the left atrium and the ventricles. Since the shunt from the left to the right ventricle occurs mainly during systole, there is no appreciable increase in the diastolic filling of the right ventricle, but only an increased systolic flow. Consequently, a ventricular septal defect is characterized by a wide pulmonary artery and a normal or narrow aorta, enlargement of the left atrium and left ventricle, but a right atrium of normal size. With pulmonary hypertension, hypertrophy of the right ventricle and





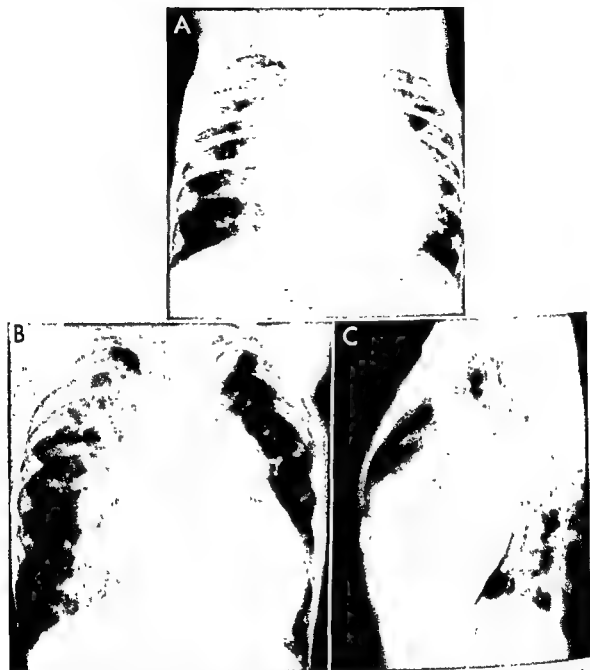

Fig. 312.—Ventricular septal defect and pulmonary hypertension. Boy (L B. 481023). A, 3 months, large left to right shunt with considerable dilatation of pulmonary vessels far out in periphery. B-C, at 9 years, pulmonary vessels still wide, heart volume considerably increased, left atrium large

sometimes dilatation of the right atrium are superimposed. In the presence of a very large shunt the systemic blood flow may be decreased.

Our series contains 117 cases of ventricular septal defect 56 boys and 61 girls. The age distribution is shown in Figure 313, in which the physical development is also re-

corded. Underdevelopment is evident, particularly in the lower age groups. This might be due to the facts that the more severe cases were investigated at an early age and that many such patients die in early childhood. It nevertheless seems most likely to indicate that improvement takes place as the child grows older.



Our cases were divided into the following groups on the basis of the pressure and the shunts:

	NO PULMONARY STENOSIS	PULMONARY STENOSIS
<b>Group 1</b> Normal pressure in right ventricle		
a) No demonstrable shunt	20	—
b) Definite left to right shunt: Oxygen content of blood in right ventricle at least 1 volume per cent higher than that of right atrium...	23*	—
<b>Group 2.</b> Systolic pressure in right ventricle above 30 mm Hg but lower than in left ventricle		
Left to right shunt, ....	27	9
<b>Group 3.</b> Systolic pressure equal in both ventricles		
a) Left to right shunt only	17†	4
b) Mixed shunt, or right to left shunt only, ....	16‡	—
c) Complete mixing of blood in both ventricles (functionally, "single ventricle") ... ..	1	—

\*Including 1 case with associated vascular ring and transposition of the large vessels.

As in all such classifications, it was impossible to adhere to any sharp distinctions. For example, the individual patient may pass from one group into another. This applies in particular to groups 3a and b. If a purely left to right shunt is present at rest, a right to left shunt may develop on exertion. Moreover, it may be difficult to determine whether a decrease in arterial oxygen saturation is caused by a right to left shunt or by incomplete oxygenation of the pulmonary venous blood (see p 372). Nor is there any sharp borderline between groups 2 and 3. Despite such difficulties, this classification—which is essentially in conformity with Selzer's (590)—has proved to be of great value. This is because the various groups correspond to distinct clinical pictures. A description of the anatomy of the malformation in our cases is given together with the account of angiocardiographic examination.

When there is a large left to right shunt and consequently an increased flow through the pulmonary orifice, a systolic pressure gradient between the right ventricle and the pulmonary artery is often found. For, owing to the great velocity of flow, the pressure loss of velocity comes into effect when the pressure is recorded in the main trunk of the pulmonary artery (364). The size of the pressure gradient alone therefore is not decisive for establishing the presence of pulmonary stenosis. The stroke volume must also be taken into account. In healthy subjects we have—under basic conditions—found a pressure gradient above 5 mm Hg seldom and above 10 mm Hg never. In the presence of an extremely large left to right shunt there may, on the contrary, be a gradient of up to 20 mm Hg without any anatomic stenosis in the outflow tract of the right ventricle (see p 120). In our series of ventricular septal defect, we had a case with a large shunt and a pressure gradient of 15 mm Hg although no pulmonary stenosis could be demonstrated by angiocardiography. In another case with a gradient of 12 mm Hg but an inappreciable shunt, angiocardiographic examination disclosed valvular stenosis. Thus cases both with and without an anatomic stenosis are found among those with a pressure gradient between 10 and 20 mm Hg. From the practical point of view, there is little value in demonstrating anatomic stenosis of such inappreciable functional importance as that mentioned above. In these cases angiocardiography was not, in fact, performed with a view to demonstrating the presence of stenosis but in order to determine the site of the ventricular septal defect.

Pulmonary stenosis was present in 13 of our cases, it was infundibular in nine and valvular in three. In the remaining case the type of stenosis could not be determined, since angiocardiography was not performed and the withdrawal pressure curve was not decisive. The size of the pressure gradient in both anatomic and "functional" stenosis can be inferred from Figure 344 (p. 370). In anatomic stenosis, the pressure gradient ranged from 12 to 54 mm Hg. A left to right

nt at rest was present in every case. es with severe stenosis and an Interv- ular right to left shunt have been classi- l as pulmonary stenosis (see p. 138). A ventricular septal defect offers a differ- resistance to the flow than does the tic orifice, even if the area is the same. ng to the shape of the defect, with its arp margins, the friction loss due to the w through it is greater than that through e aortic orifice. The position of the defect y also influence the hemodynamics (cf. 371). Kohout *et al* (400) have pointed t that the rapid isometric contraction of e ventricle facilitates outflow to the aorta d that the flow through the defect would

rule, this form of heart disease is discovered on a routine examination, owing to the loud systolic murmur. This applied in no less than 105 of our cases, the large majority being detected as early as the first year of life.

Definite symptoms produced by the heart disease before 1 year of age were present in 20 of our cases, all belonging to groups 2 and 3. A poor gain in weight, dyspnea, increased fatigability, and constant respira- tory tract infections characterized these patients. An improvement in health can often be noted after the child reaches 1 year of age. In other cases the symptoms become more prominent as the child be- comes more active physically. It is, how-

TABLE 7—MOST IMPORTANT SYMPTOMS IN 117 CASES OF VENTRICULAR SEPTAL DEFECT

Group*	No of Cases	No Sym toms	Fatigue	Dyspnea	Cyanosis	
					At Rest	At Work
1a	20	18	2	—	—	—
1b	23	19	4	1	1†	—
2	27	20	4	7	—	—
3a	17	6	6	9	1‡	2
3b	III	1	14	15	3	7
3c	1	—	1	1	1	—
		With pulmonary stenosis				
2	9	5	1	3		
3a	4	1	2	3		

\*For clarification, see Table 1, page 119

†Associated with vascular ring and tricuspid incompetence

‡Increased oxygen saturation in pulmonary venous blood

therefore start later. The fact that the sys- tolic murmur starts immediately after the first sound nevertheless argues against this assumption. Provided that diastolic pres- sure is lower in the pulmonary artery than in the aorta—which applies in the presence of a large left to right shunt—ejection starts in the right ventricle before opening of the aortic valve. Consequently, the flow through the defect should even start slightly before opening of the aortic valve.

## CLINICAL FEATURES

• Symptoms are usually late in appearing. Great variations are nevertheless found, rangin from patients who live a normal life until an advanced age to those with symptoms even in early childhood. As

ever, striking that some children with an enormously large shunt, pulmonary hyper- tension and considerable enlargement of the heart seem to be completely unaffected and can take part in strenuous games.

Despite the difficulties of making an exact evaluation of the symptoms in chil- dren, we have correlated the symptoms to the different types of ventricular septal de- fect. It can be inferred from Table 7 that such children usually are asymptomatic even if a definite left to right shunt is pres- ent. If, on the other hand, there is pulmo- nary stenosis—

... manifestations. Cyanosis at rest was present in six patients. One of them had respiratory distress caused by a

vascular ring; he died a few days after operation for this anomaly, and autopsy disclosed a large ventricular septal defect. Another patient with cyanosis at rest had a large left to right *shunt* and oxygen unsaturation of the pulmonary venous blood, established by catheterization through a patent foramen ovale. Severe symptoms, as well as signs of heart failure, were present in one case only, it was complicated by auricular flutter and malformation of the tricuspid valve. This patient died at the age of 11 months. Exacerbation subsequently occurred in two cases. The patients became dyspneic at rest but had no edema. Both died during their second year, in connection with a respiratory tract infection. Heart failure does not usually develop until adulthood and is then the most common cause of death. A high mortality in heart failure during the first year of life has, however, been reported by some authors (49, 222, 237, 269, 319, 721). Bacterial endocarditis is a more usual cause of death in children, but did not occur in any of our cases.

The following two cases are examples of the mildest and the most severe form, respectively, of isolated ventricular septal defect.

**BOY, AGED 3 YEARS (J T 500822)** —A congenital cardiac defect was discovered during the neonatal period. He is not particularly lively, but his mother has never noticed cyanosis or dyspnea even on great exertion. His physical and mental development have been fully normal. A moderately loud, high-pitched systolic murmur can be heard over the precordium, it has a definite maximal intensity over the fourth left interspace (Fig 315, A). Both the electrocardiogram and the roentgenologic appearance of the heart are normal. Cardiac catheterization shows normal pressure conditions and no significant left to right shunt. The diagnosis of ventricular septal defect was based on the pathognomonic systolic murmur. We consider the prognosis to be excellent. His parents have been advised to allow him to lead a normal life.

**GIRL, AGED 3 YEARS (E W. 510707)** —A congenital cardiac disease was detected at the age of 6 months. She weighed only 2,280 Gm at birth. Her development has been slow, she now weighs 8,500 Gm and did not learn to walk until after she was 2 years old. She is

considerably disabled and becomes dyspneic when she runs. Particularly in cold weather, she easily becomes cyanotic when she moves about. Palpation shows a slight precordial bulge and a distinct parasternal lift. A faint systolic murmur can be heard; its maximal intensity is in the fourth interspace to the left of the sternum, and the second sound over the pulmonary area is greatly accentuated. The electrocardiogram showed signs of both left and right ventricular hypertrophy. Roentgenologic examination disclosed a grossly enlarged heart with a large left atrium and right ventricle and a greatly dilated pulmonary artery. The blood volume of the pulmonary circulation was increased. Cardiac catheterization revealed equilibrated pressure in both ventricles and signs of a mixed shunt with decreased arterial oxygen saturation (87 per cent).

In this case, with the great resistance in the pulmonary circulation, the enlargement of the heart and arterial oxygen unsaturation, the prognosis must be regarded as extremely uncertain. Probably, the child can live for another few years, but, unless she can be operated on in the future, it must be presumed that a state of irreversible cardiac failure will gradually develop.

### PHYSICAL WORKING CAPACITY

An exercise tolerance test was performed in only 14 cases (Fig. 314). Patients without pulmonary hypertension were found to have a normal or only slightly decreased working capacity, whereas it was very low in those with pulmonary hypertension. If changes in the pulmonary vessels have occurred, the pulmonary flow at work can be increased only by a considerable rise in pressure in the pulmonary artery. But when a large ventricular septal defect is present, the systolic pressure in this vessel cannot exceed the level of the systemic pressure. A right to left shunt occurs instead, and these patients often become cyanotic on exertion. This implies that the effective stroke volume is small during exercise, which explains the decreased working capacity.

### PHYSICAL SIGNS

✓Roger (cited by Brown (107)) gave as the pathognomonic sign a loud systolic murmur with its maximal intensity at the mid-

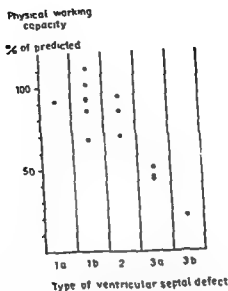

Fig 314 —Physical working capacity, expressed in per cent of predicted value (see p 106), in the different groups of ventricular septal defects. For classification, see page 344



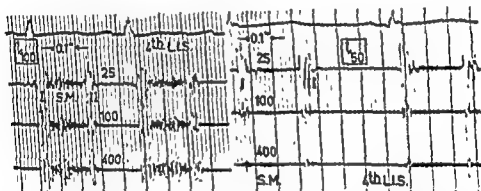

Fig 315 —Phonocardiograms in ventricular septal defect. Left, boy, aged 3 (JT 500822) normal pressures, no definite shunt demonstrable on cardiac catheterization. Systolic murmur has amplitudes up to 400 cps, it fills the whole of systole, with maximal intensity in the fourth left intercostal space. SM, systolic murmur.

dle of the left sternal border, and Brown (107) stated that "little may be added to this original description of Roger." Observations made by a number of authors (107, 202, 360, 503, 554, 620, 713) have nevertheless disclosed that the auscultatory findings in isolated ventricular septal defect are, in fact, subject to considerable variations. For example, a diastolic murmur has been described, and Soulié (620) found no pathologic murmur in five of 70 cases he studied.

We have already stressed the variability of isolated ventricular septal defect. Thus, it ranges from a small, innocent anomaly,

our 20 cases the murmur was sufficiently strong to produce a definite thrill, and in three cases, to produce a slight or suggested thrill. The heart sounds were normal. The phonocardiograms in two cases of this type are shown in Figure 315. In one case (as in one case belonging to group 1b), the murmur was protosystolic. A hypothetical explanation could be that the defect in the muscular part of the septum closes during the muscular contraction in the middle of systole. A murmur of this kind is illustrated in Figure 316.

Neither a precordial bulge, a heaving cardiac impulse, nor a parasternal lift was

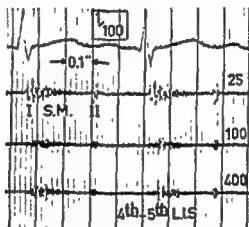

Fig. 316.—Phonocardiogram in ventricular septal defect. Boy, aged 1½ years (T.E. 521008). Small left to right shunt. Oxygen content: of the right atrium 10.2 vol%, of the pulmonary artery 11.7 vol%. Boxed figures denote degree of amplification, other figures denote standard frequencies of the filters I, 1st heart sound, II, 2nd heart sound, L.I.S. left interspace, S.I. systolic murmur.

with practically no effect on the circulation, to a severe lesion with enlargement of the heart, pulmonary hypertension, and its associated hemodynamic changes. Our material also shows that the physical signs vary greatly in relation to the nature of the malformation. The following description is based on our classification, presented on page 344.

1. The mildest cases (group 1a) exhibited only a high-frequency, blowing systolic murmur, grade 4 to 5, filling the whole of systole. It had a concentrated maximal intensity within a limited area, varying in the different cases from the third to fifth left interspace at the sternal margin. In six of

present in any of the cases in this group. In group 1b the physical signs were, on the whole, of the same nature as in the preceding group.

Cases with an increased but not equilibrated pressure in the right ventricle have been classified as group 2. In nine of these cases there was coincident pulmonary stenosis. These and four other cases with pulmonary stenosis and equilibrated pressure (group 3a) were characterized by an extremely loud, harsh, high-pitched systolic murmur. They have already been accounted for in Chapter III (p. 142, Fig. 133).

Several cases belonging to group 2 had palpatory signs of left ventricular hyper-

trophy and a large shunt. A systolic thrill was palpable in every instance. The cardiac impulse was heaving in 11 cases, and a precordial bulge was present in 12. In three cases with the highest right ventricular pressure (57-67 mm Hg) an early systolic pulmonary sound was heard. A third sound was heard in a few cases, otherwise the sounds were normal. The systolic murmur had the same localization and nature as in group I, but was always of very high intensity (Fig. 317). In nine cases a low-frequency murmur in mid-diastole was

slightly split, and had a distinct maximal intensity over the second left interspace (470). An example is given in Figure 318, left.

When the pulmonary resistance is so great that the shunt through the septal defect becomes mixed, the murmur is extremely faint; in several of our cases it was no louder than the physiologic murmur. Group 3b is composed of 16 such cases. A precordial bulge and parasternal lift were present in all. After the first sound, a more or less marked systolic click was heard, as



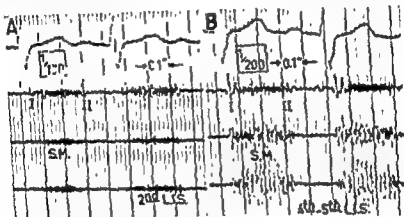

Fig. 317.—Phonocardiogram in ventricular septal defect with left to right shunt and shingle valve.

heard over the apex. Such a murmur seems to be caused by the large flow into the left ventricle during the phase of rapid filling.

Group 3a contains 17 cases without pulmonary stenosis, there was pulmonary hypertension and a left to right shunt only. The physical signs in these cases consisted of a loud systolic murmur, a definite thrill, a heaving cardiac impulse, a marked or distinct precordial bulge, and, usually, a parasternal lift. In six cases the murmur was protosystolic, with large amplitudes up to the highest frequency range, it was thus identical with that found in most cases of tetralogy of Fallot. The second sound was definitely accentuated, was single or only

an expression of both pulmonary hypertension and dilatation. After the faint murmur, systole was ended by a greatly accentuated and not split second sound (Fig. 318, right).

It may be inferred from the foregoing description that the physical signs in ventricular septal defect vary according to the anatomy and the hemodynamics. When the pressure in the pulmonary circulation is normal, the murmur lasts for the whole of systole. There is presumably some relation between the size of the shunt and the intensity of the murmur. With a rise in pulmonary pressure, a precordial bulge is added and, finally, a parasternal lift and an



early pulmonary sound. A diastolic murmur is common in these cases. With equilibrated pressure and a left to right shunt, the murmur is often protosystolic and the second sound is greatly accentuated over the pulmonary area. When the pulmonary resistance reaches such a degree that the shunt becomes mixed, the murmur is faint. In these cases, a systolic click and a greatly accentuated pulmonary sound are present. In cases with pulmonary stenosis

load on the left ventricle, but a marked increase in the burden of work of the right ventricle. In such cases, the patients exhibit isolated right ventricular hypertrophy. With a large ventricular septal defect, there are generally both an increased flow and great resistance in the pulmonary circulation. Consequently, the majority of cases present combined left and right ventricular hypertrophy.

None of our patients in group 1a exhibit

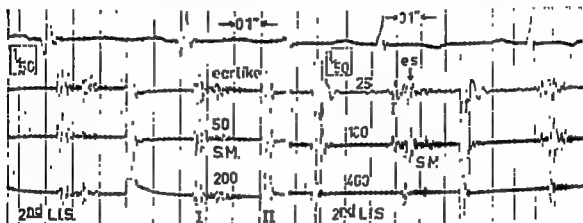

Fig. 318.—Phonocardiograms in ventricular septal defect.

*Left, boy, aged 5 (L.H. 490114).* Equilibrated pressure in both ventricles (80 mm Hg), large left to right shunt, early systolic murmur with maximal intensity over pulmonary area and accentuated 2nd pulmonary sound. Oxygen content of superior vena cava 10.5 vol%; of pulmonary artery 12.6 vol%. Boxed figures denote degree of amplification, other figures denote standard frequencies of the filters. The elevated isoelectric line in the 200 frequency range is due to amplitudes of the 2nd sound being too high to be managed by the amplifier. I, 1st heart sound, II, 2nd heart sound, LIS, left interspace, SM, systolic murmur.

*Right, girl, aged 12 (L.C. 421209).* Equilibrated pressure in both ventricles (120 mm Hg), mixed shunt, arterial oxygen saturation 90%, very marked early systolic pulmonary sound, accentuated 2nd sound over pulmonary area. Boxed figures denote degree of amplification, other figures denote standard frequencies of the filters. I, 1st heart sound, II, 2nd heart sound, es, early systolic pulmonary sound, LIS, left interspace, SM, systolic murmur.

and a large left to right shunt, the murmur becomes even more intense and fills the whole of systole, with large amplitudes up to the highest frequency range.

### ELECTROCARDIOGRAPHY

Ventricular septal defect results in an increased burden on both ventricles. Their work is determined by the size of the shunt and the total resistance in the pulmonary circulation. If the latter is as high as in the systemic circulation, no shunt takes place and there is therefore no increased

signs of ventricular hypertrophy, and left ventricular hypertrophy was present in only six in group 1b. Almost every patient in groups 2 and 3 exhibited either right or left ventricular hypertrophy or both.

In 13 patients an abnormally tall P wave was present in  $V_1$ , all of these patients had marked right ventricular hypertrophy. In ventricular septal defect with a large left to right shunt, enlargement of the left atrium can be seen on the roentgenogram, and in some cases electrocardiographic signs of left atrial enlargement can be observed.

One case was complicated by congenital

auricular flutter. A complete right bundle-branch block was found in two cases and an incomplete right bundle-branch block in 12. In 13 cases the P-R interval was prolonged, but a complete A-V block was not present in any case. Ventricular septal defect is the malformation that has been regarded to be most commonly associated with congenital, complete A-V block (200). The three cases in our material were, however, combined with other malformations, i.e., patent ductus arteriosus (one case), atrial septal (one case), and corrected transposition of the great vessels with pulmonary stenosis and ventricular septal defect (one case). The systolic murmur that is always heard in the presence of a complete A-V block (large stroke volume) has been responsible for an erroneous diagnosis of ventricular septal defect in many cases (140).

#### ROENTGENOLOGIC EXAMINATION

We made a roentgenologic investigation of 127 patients, 116 of them children. Of the 11 adults, all of whom underwent cardiac catheterization, five were sent to our roentgenologic department for consultation.

In isolated ventricular septal defect with a left to right shunt, an increased pulmonary circulation is found on roentgenologic examination. It is manifested as a dilatation of the pulmonary artery and its branches, which may exhibit conspicuous pulsations (131, 177, 403, 477).

The findings varied appreciably in relation to the resistance and the blood flow in the pulmonary circulation.

When the shunt was small or so slight that it could not be demonstrated on cardiac catheterization (group 1), the roentgenologic appearance was either normal (Figs 319 and 320) or showed slight enlargement of the heart, with or without signs of increased vascularity. Marked cardiac enlargement was present in only one case.

When there was an increased interventricular flow, with raised but not equil-

ibrated pressure in the pulmonary circulation (group 2), the heart was enlarged and its outline pathologic. The left atrium was dilated and the appendage was prominent to a varying degree, the right ventricle was enlarged and the pulmonary artery and its central branches were dilated. The enlargement of the right ventricle was seen as an increased contiguity of the heart surface to the anterior wall of the thorax. The apex was often curved, its outline was sometimes irregular, and it was distinctly upturned (Figs. 321 and 322). The dilatation of the left ventricle also contributes to the enlargement of the heart, although this is extremely difficult to judge on the roentgenogram, owing to the concurrent enlargement and hypertrophy of the right ventricle. A shallow indentation in the cardiac outline above the apex was a common finding (Fig. 321). It indicates displacement of the borderline between the ventricles, but provides no information regarding their relative size. Enlargement of the right atrium was a striking feature in this group. The heart volume was sometimes twice the normal volume or more.

The appearance was the same even if the pressure in the pulmonary and the systemic circulation was equilibrated (group 3a), provided the left to right interventricular shunt was large (Fig. 323). When the level of the pressure in the two circulations was the same, but the flow through the pulmonary circulation was smaller, the appearance differed considerably. The peripheral vessels of the lungs were only exceptionally dilated, on the contrary, they were often narrow, whereas the main trunk of the pulmonary artery and its central branches, which exhibited large pulsations, were greatly dilated. This is generally interpreted as an expression of increased resistance in the pulmonary circulation. The aorta was of normal width or narrow. The dilatation of the left atrium was not as great as when the blood flow was large and was inappreciable in some cases (Fig. 324). All intermediate stages between the two types were observed.

These variations in the roentgenologic



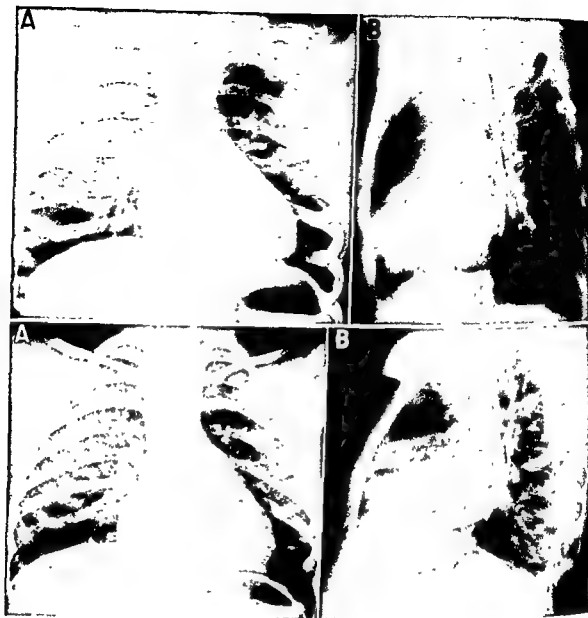

**Figs. 319 and 320.**—Small ventricular septal defects.

**Fig. 319 (above)** —Girl, aged 11 (S O 470127). Appearance of heart is normal and it is not enlarged, normal vascularity of lungs

**Fig. 320 (below)** —Girl, aged 11 (I-L S. 500802) Possibly extremely slight enlargement of left atrium, otherwise no enlargement, normal vascularity of lungs.



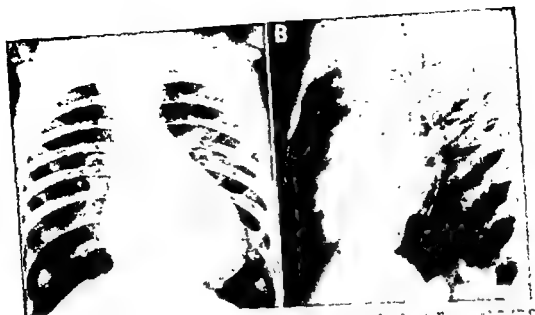

dilatation of main trunk of pulmonary artery.

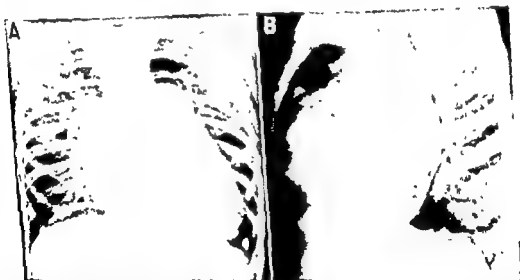

Fig 322 —Ventricular septal defect with large left to right shunt. Boy, aged 2 (A □ 500309)  
Great enlargement of right ventricle, which has hypertrophic shape, considerable dilatation of  
pulmonary artery and peripheral vessels of lungs, great enlargement of left atrium, narrow  
aorta

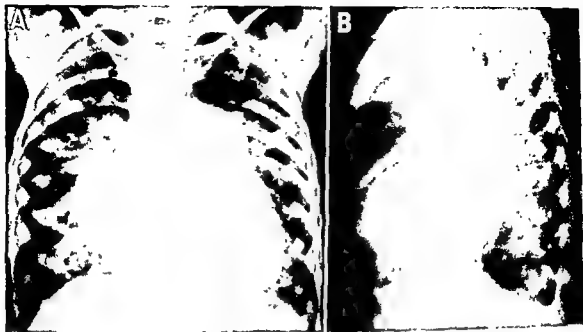

Fig. 323.—Ventricular septal defect with large left to right shunt and equilibrated pressure in ventricles. Girl, aged 4 (A.K. 481015); see Figure 352 (p. 379). Great dilatation of pulmonary artery and peripheral vessels of lungs, very large left atrium.



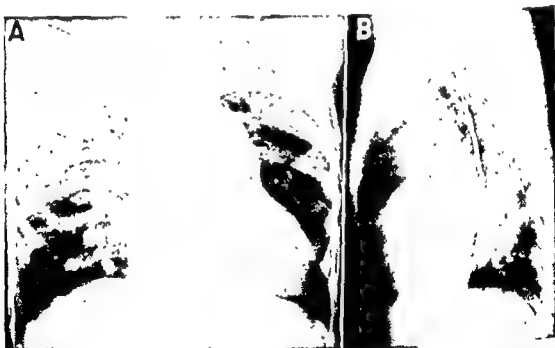

Fig. 324.—Ventricular septal defect with small left to right shunt and equilibrated pressure in ventricles. Girl, aged 4 (A.K. 481015); see Figure 352 (p. 379). Small left to right shunt and equilibrated pressure in ventricles. Right ventricle with hypertrophic shape, pulmonary artery in central parts of the lungs and normal peripheral vessels.



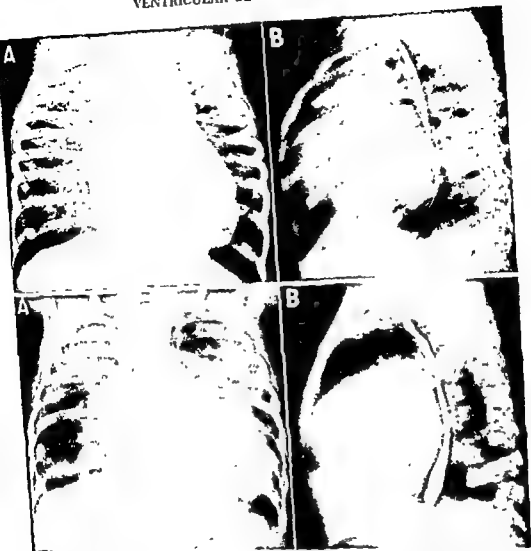

Figs 325 and 326.—Ventricular septal defects with mixed shunt and equilibrated pressure in ventricles

Fig. 325 (above) —Girl, aged 3 (E.W. 510707) Left to right shunt large, enlarged right ventricle, with hypertrophic shape, considerable dilatation of pulmonary artery far out into periphery, left atrium large.

Fig. 326 (below) —Girl, aged 2 (L.M.J. 511210), see Figure 347 (p. 374) Left to right shunt large, large right ventricle, hypertrophic in shape, pulmonary artery greatly dilated, as are vessels far out in periphery, very large left atrium, cyst formations in right lung.

appearance are clearly illustrated by cases with a mixed shunt (group 3b). In seven small children and in one 13-year-old patient, the dominating feature at both cardiac catheterization and roentgenologic examination was the large flow in the pulmonary circulation (Figs 325-327). In another category, comprising seven patients

aged 8 to 37 years and a 2-year-old child, all belonging to the same group, the findings represented a smaller pulmonary flow and increased resistance to the

only three of the 16 cases in group 3b studied by angiocardiology or at autopsy.

In two of them a left to right shunt predominated, and in the other a right to left shunt. The same variations in the roentgenologic appearance and the clinical features were observed in cases with a normal aortic root. Thus, its position does not seem to affect the hemodynamics in the pulmonary circulation in such a way that it is possible, clinically or on the basis of the roentgenologic findings, to say whether or not over-riding of the aorta is present. The roentgenologic appearance is mainly determined by the blood flow and the resistance in the pulmonary circulation.

In ventricular septal defect with a left to right interventricular shunt combined with a local obstruction in the outflow tract of the right ventricle—usually in the infundibulum—the roentgenogram presented the same features as in the uncomplicated cases. We had 12 such cases in our series, an angiocardigraphic examination was also made in all but two of them. Extensive vascularization of the lungs and great dilatation of the left atrium was found in one of these cases (Fig. 333) and moderate engorgement of the vessels in another. In the others, the vascularity was less con-

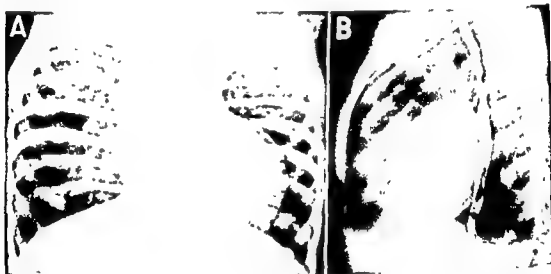

Fig. 335. A. Frontal view. B. Lateral view. In both views, the width of main trunk of pulmonary artery cannot be estimated, considerable vascularity of lungs, moderate enlargement of left atrium.

It has been asserted (403) that, in large ventricular septal defects, the dilatation of the pulmonary artery is due to a primary malformation. There nevertheless seems to be every indication that the dilatation is essentially dependent on the size of the flow and the pressure in the pulmonary circulation, similarly to the conditions in other congenital anomalies with a left to right shunt. We have not infrequently noted an increase in the dilatation of the already widened pulmonary artery and its branches during the first year of life and have interpreted it as an adaptation to the large flow in the pulmonary circulation, as seen in Figure 332

spicuous, and in two of them the increase was barely visible (Fig. 334). In this category of patients as well, there was a good correlation between the dilatation of the left atrium and the size of the left to right shunt. A small indentation in the cardiac outline marked the site of the stenosis in some of the cases.

In all forms of congenital malformations of the heart with a left to right shunt, increased vascularity of the lungs is seen on the roentgenogram. In our experience, the combination of this feature with enlargement and, in particular, hypertrophy of the right ventricle, together with dilatation of



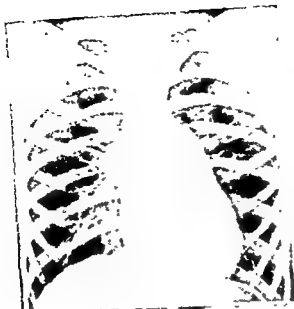

**Figs 328 and 329** —Ventricular septal defects with small mixed shunt and equilibrated pressure in ventricles

**Fig. 328 (above)** —Girl, aged 9 (E S 440723) Shape of right ventricle hypertrophic, distinct dilatation of main trunk of pulmonary artery, peripherally, reduction in vascularity of lungs. No enlargement of left atrium was seen in the lateral view

**Fig 329 (below)** —Girl, aged 10 (L C 421229) Shape of right ventricle hypertrophic, with curvature of apex, considerable dilatation of main trunk of pulmonary artery, normal or slightly reduced vascularity in periphery of lungs, no enlargement of left atrium





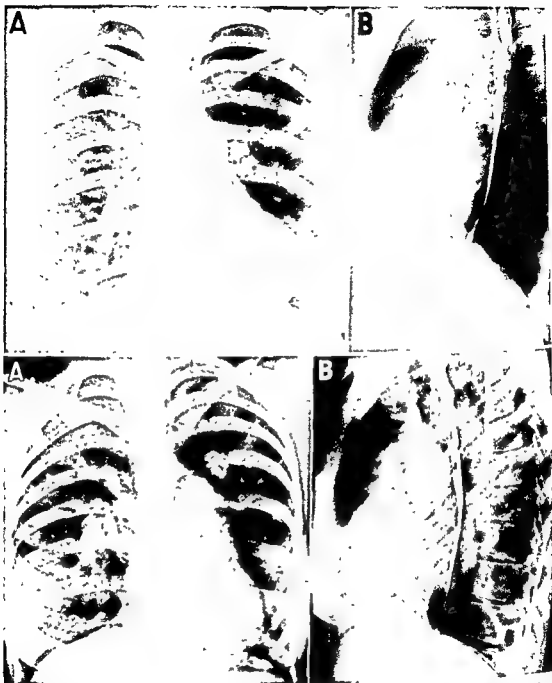

**Figs. 330 and 331.**—Ventricular septal defects with mixed shunt, large right to left shunt during exercise.

**Fig. 330 (above)** —Woman, aged 24 (S B 291103) Hypertrophic shape of right ventricle, moderate dilatation of pulmonary artery, peripherally, reduction in vascularity of lungs, no enlargement of left atrium

**Fig. 331 (below)** —Woman, aged 25 (S W. 280821) Hypertrophic shape of right ventricle, considerable dilatation of pulmonary artery, peripherally, reduction in vascularity of lungs, enlargement of left atrium

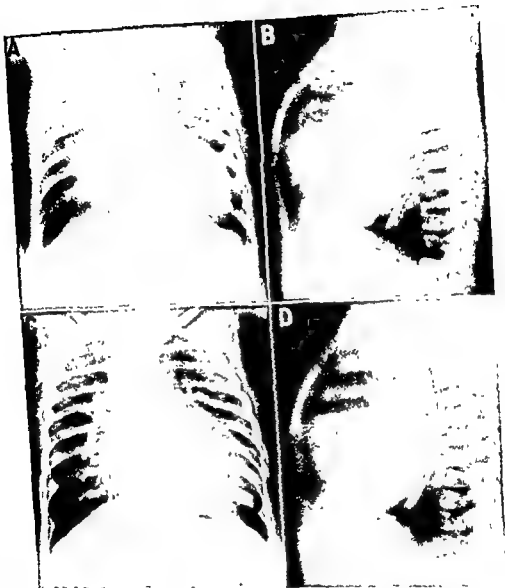

Fig. 332 —Roentgenologic progression in large ventricular septal defect with left to right shunt. Progressive increase in pulmonary vascular markings, shape of right ventricle consistently hypertrophic (*continued*)

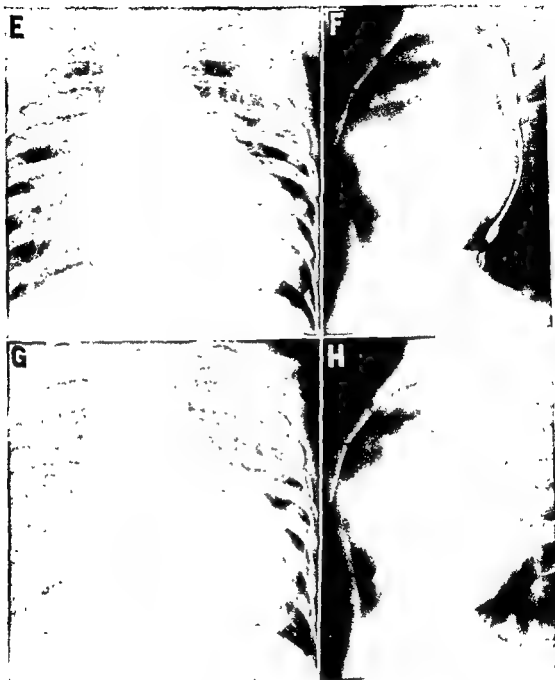

Fig. 332 (cont.)



Fig 334 —Ventricular septal defect and infundibular stenosis with left to right shunt. Boy, aged 17 (T H 351219), see Figure 370 (p 397). Shape of right ventricle hypertrophic, abnormal insertion of septal band of crista supraventricularis (arrow), large third ventricle bulges slightly to left (: nary artery, somewhat increased vascularity in periph left atrium

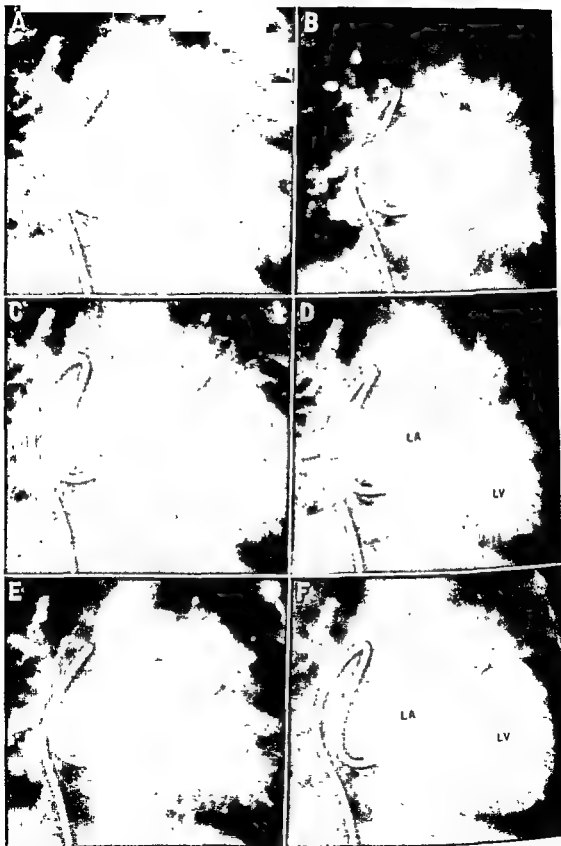

Fig. 335.—Ventricular septal defect with left to right shunt and raised pressure in right ventricle (group 2) Girl, aged 10 months (V U 530527), see Figure 353 (p 380) Great enlarge-



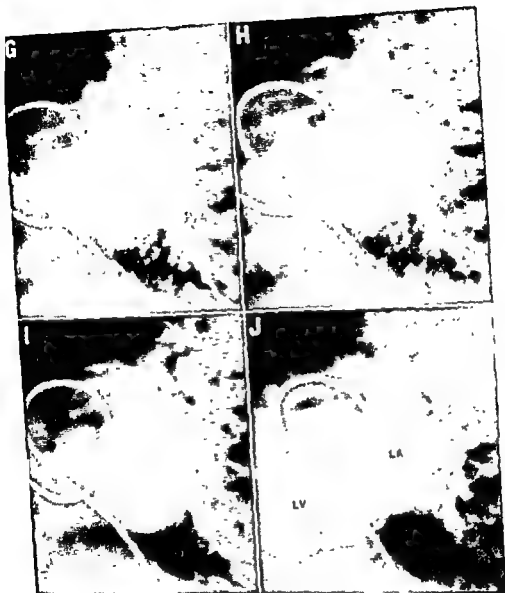

Fig. 335 (cont )

ent and incomplete emptying of left atrium (LA), dilatation of left ventricle (LV) C and J, late  
 aricular systole, E, late ventricular systole

the left atrium, is characteristic of ventricular septal defect with a left to right shunt. Clinically and anatomically, there is enlargement of the left ventricle as well, although it can seldom be demonstrated roentgenologically.

Enlargement of the left atrium is a constant feature which, as far as we are aware, has seldom been stressed in the roentgenologic literature (237, 403, 716). The dila-

### ELECTROKYMOGRAPHY

This examination was performed in 23 cases. The pulmonary artery tracings were recorded in all, the aortic in the majority and the ventricular and atrial tracings in about half.

In group 1 (cf. p. 344), in which six cases were studied, the appearance of the electrokymograms was normal in every re-



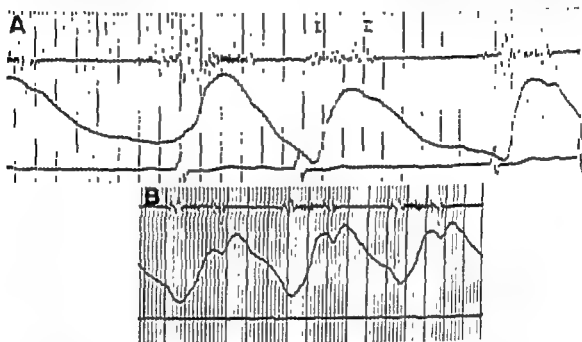

Fig. 335. ECG and electrokymogram in a patient with ventricular septal defect (group 1). A, ECG. The Q wave is reduced in amplitude, the R wave is somewhat increased in amplitude. The gradient of systolic ascent practically normal. The appearance of the tracing varies somewhat with length of the R-R interval. B, basal segment of PA. The dicrotic wave is larger and better delimited from the incisura, which is thereby more prominent than in A. Upstroke is slower and its course concave. The incisura is synchronous with the pulmonary component of the 2nd sound. ECG unintentionally reduced in amplitude.

tation may be so great that it causes elevation of the main branches of the pulmonary artery—usually most distinct on the right side—as well as displacement of the main bronchi and an increase in the angle of bifurcation. The enlargement of the left atrium can be visualized on angiocardio-graphic examination (Fig. 335).

The appearance is the same in patent ductus arteriosus complicated by pulmonary hypertension. The demonstration of dilatation of the aorta favors this diagnosis.

In group 2, four cases were studied in groups 3a and 3b, two and seven, respectively, and, in addition, six cases with associated pulmonary stenosis. In groups 2 and 3, an abnormal pulmonary artery electrokymogram was recorded in all but one case. In this case the pressure in the pulmonary artery was inappreciably raised (33/6 mm Hg) and the shunt was small.

The electrokymogram of the pulmonary artery (Figs 336-340) was characterized by a slow, continuous upstroke with i-

creased duration (0.15–0.20 sec), the summit of the curve coinciding with the end of systole. The incisura was high up on the descending limb, and the dicrotic wave was usually diminished. The incisura coincided with the second sound over the pulmonary

the tracing were found, but they showed no correlation to the degree of hypertension or the resistance in the pulmonary circulation. The configuration of the tracing is dependent to some extent on the segment of the pulmonary artery over which it is recorded



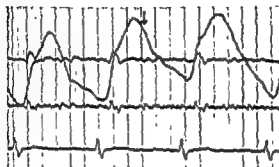

Fig. 337. ECG tracing showing a sinus rhythm with a prominent T wave and a dicrotic wave.

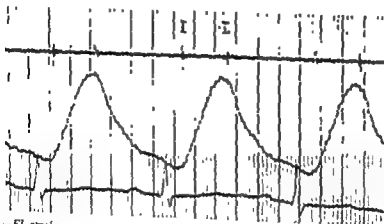

Fig. 338. ECG tracing showing a sinus rhythm with a prominent T wave and a dicrotic wave. The end of systole is obliterated.

area. Onset of upstroke was sometimes delayed. The shape of the curve was rather reminiscent of a sinus wave and is indicative of hypertension in the pulmonary artery. In these cases, the lowest systolic pressure in the pulmonary artery was 50 mm Hg, and the highest 125 mm Hg, corresponding to equilibrated pressure in the ventricles. Variations in the appearance of

(Figs 336, 339, and 340). The shape may also be modified by disturbances of rhythm (Figs 336 and 339).

Similar typical electrokymograms can be recorded in other conditions with pulmonary hypertension, e.g. patent ductus arteriosus (p. 553) and primary pulmonary hypertension (p. 825).

The aortic, ventricular, and arterial



the left atrium, is characteristic of ventricular septal defect with a left to right shunt. Clinically and anatomically, there is enlargement of the left ventricle as well, although it can seldom be demonstrated roentgenologically.

Enlargement of the left atrium is a constant feature which, as far as we are aware, has seldom been stressed in the roentgenologic literature (237, 403, 716). The dila-

### ELECTROKYMOGRAPHY

This examination was performed in 28 cases. The pulmonary artery tracings were recorded in all, the aortic in the majority and the ventricular and atrial tracings in about half.

In group 1 (cf. p. 344), in which six cases were studied, the appearance of the electrokymograms was normal in every re-



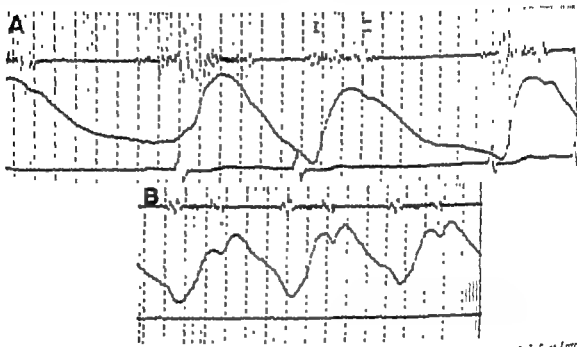

gradient of systolic ascent practically normal. The appearance of the tracing varies with length of the R-R interval. B, basal segment of PA. The dicrotic wave is larger and better limited from the incisura, which is thereby more prominent than in A. Upstroke is slower and its course concave. The incisura is synchronous with the pulmonary component of the second sound. ECG unintentionally reduced in amplitude.

tation may be so great that it causes elevation of the main branches of the pulmonary artery—usually most distinct on the right side—as well as displacement of the main bronchi and an increase in the angle of bifurcation. The enlargement of the left atrium can be visualized on angiocardio-graphic examination (Fig 335).

The appearance is the same in patent ductus arteriosus complicated by pulmonary hypertension. The demonstration of dilatation of the aorta favors this diagnosis.

In group 2, four cases were studied in groups 3a and 3b, two and seven, respectively, and, in addition, six cases with associated pulmonary stenosis. In group and 3, an abnormal pulmonary artery electrokymogram was recorded in all but one case. In this case the pressure in the pulmonary artery was inappreciably raised (33/6 mm Hg) and the shunt was small.

The electrokymogram of the pulmonary artery (Figs 336-340) was characterized by a slow, continuous upstroke with

were particularly conspicuous in the two remaining cases, in which the systolic pressure in the right ventricle below the stenosis exceeded 75 mm Hg. The variations were noted to be typical of infundibular stenosis in every respect (Fig. 342).

diagnosed without the help of cardiac catheterization. Even the degree of severity can be judged with fairly great certainty without this examination. The size of the left to right shunt is largely correlated with the increase in heart volume, and the degree of

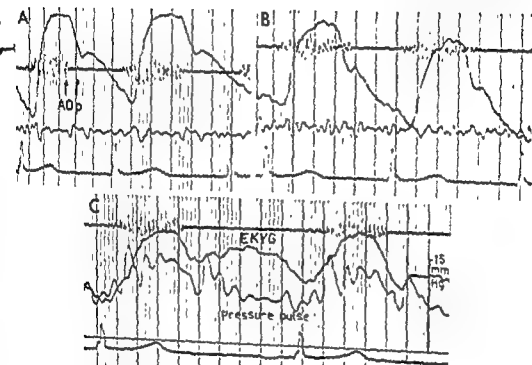

Fig 341.—Pulmonary artery electrokymogram—shunt through ventricular septal defect frequency channel around 10 cps. A, E to A. Ascend. electrokymogram pressure tracing.

### CARDIAC CATHETERIZATION

Cardiac catheterization was performed in all of our cases included in this series. A general survey of the results has been given in connection with the classification of ventricular septal defects (p 344). This classification, which is based on the hemodynamic findings, shows good agreement with the symptoms, physical findings, ECG, and roentgenologic appearance.

A ventricular septal defect can usually be

right ventricular strain in the presence of high pulmonary vascular resistance can be evaluated fairly accurately from the electrocardiograms.

It may, however, be impossible to differentiate cases with very high resistance in the pulmonary circuit (group 3b) from other malformations, such as patent ductus arteriosus and atrial septal defect combined with high pulmonary resistance, or from primary pulmonary hypertension. In such cases, cardiac catheterization is

ings had a normal appearance. Electrocardiograms of the aorta were not recorded in cases with a narrow aorta.

In nine of the cases studied, there was associated infundibular stenosis. In the four mild cases with a pressure gradient

reminiscent of the tracings in uncomplicated atrial septal defect (p. 435) and in anomalous venous return (p. 515) Common features are a more or less conspicuous plateau-shaped course in systole a delayed predicrotic notch, and reduction of



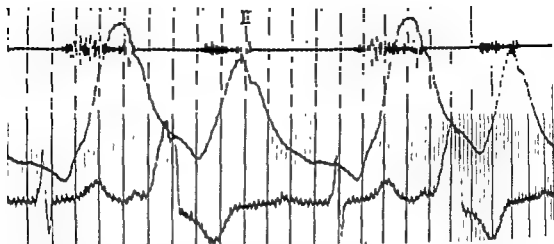

**Fig. 339.**—Electrocardiogram of pulmonary artery in ventricular septal defect (group 3b Woman, aged 23 (I.J. 310201). PCG over pulmonary area Typical pulmonary hypertension curve, appearance varies somewhat with the bigeminal pulse. Decreased amplitude after extra systoles (reduced stroke volume) delayed and more continuous rise in upstroke toward end of systole, incisura synchronous with the 2nd sound (II) (1st sound not recorded)



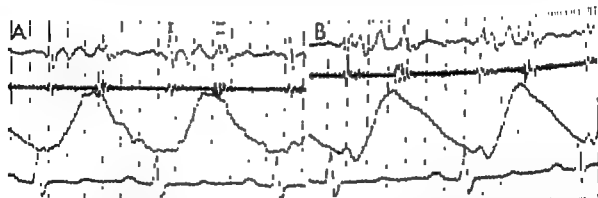

**Fig. 340.**—Electrocardiograms of pulmonary artery (PA) in ventricular septal defect (group 3b) Man, aged 37 (E.M. 170824) PCG over pulmonary area (low and medium frequency ranges) A, middle segment of PA (vertex). I, 1st sound II, 2nd sound Slow rise in systole and a plateau at end of systole, incisura and dicrotic wave cannot be identified B, basal segment of PA Curve is markedly sinus-shaped

across the stenosis of 10 to 30 mm Hg, the tracings had a normal appearance in all essential respects

In three cases in which the pressure gradient ranged from 20 to 40 mm Hg, the pulmonary artery tracings had the configuration illustrated in Figure 341 They were

the dicrotic wave. The typical variations in appearance of curves recorded over different levels of the pulmonary artery are not, on the contrary, electrocardiographic features of atrial septal defect.

The aforementioned variations in appearance of the pulmonary artery curves

ere particularly conspicuous in the two remaining cases, in which the systolic pressure in the right ventricle below the stenosis exceeded 75 mm Hg. The variations were noted to be typical of infundibular stenosis in every respect (Fig. 342).

right shunt is largely correlated with the increase in heart volume, and the degree of

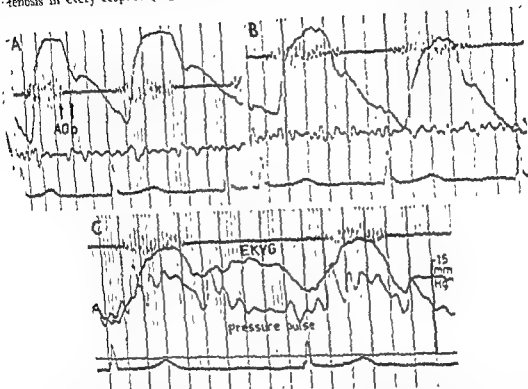

Fig 341.—Pulmonary artery electrokymograms in infundibular stenosis and left to right shunt through ventricular septal defect. Boy, aged 11 (I.L. 430702) PCC over 3rd L.S. Fre-

quency electrokymogram (EKG) tendency to plateau in both curves, partly masked by vibrations on pressure curve. Descending limb and incisura approximately synchronous on the two tracings.

## CARDIAC CATHETERIZATION

Cardiac catheterization was performed in all of our cases included in this series. A general survey of the results has been given in connection with the classification of ventricular septal defects (p. 344). This classification, which is based on the hemodynamic findings, shows good agreement with the symptoms, physical findings, EGG, and roentgenologic appearance.

A ventricular septal defect can usually be

right ventricular strain in the presence of high pulmonary vascular resistance can be evaluated fairly accurately from the electrocardiograms.

It may, however, be impossible to differentiate cases with very high resistance in the pulmonary circuit (group 3b) from other malformations, such as patent ductus arteriosus and atrial septal defect combined with high pulmonary resistance, or from primary pulmonary hypertension. In such cases, cardiac catheterization is of value

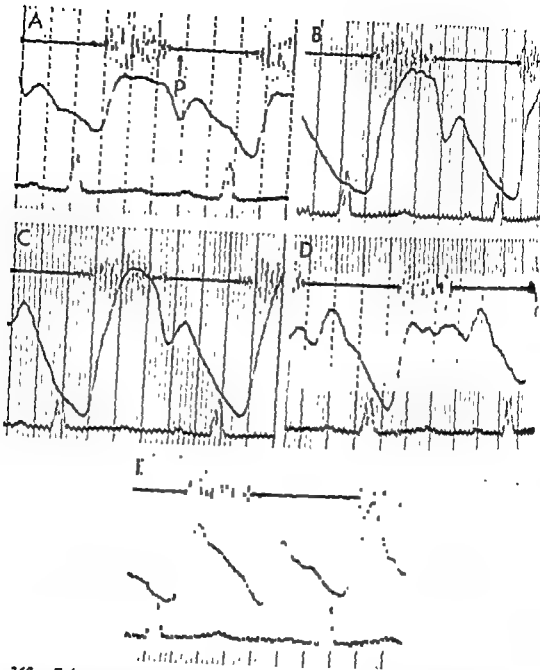

Fig. 342.—Pulmonary artery electrokymograms in infundibular stenosis and left to right shunt through ventricular septal defect. Girl, aged 12. (A) proximal segment of main pulmonary artery. (B) somewhat later. (C) almost ordinary pulmonary artery. (D) almost ordinary pulmonary artery. (E) 0.2 sec earlier. Marked plateau with superiorly positioned catheter. E, superior part of infundibulum. Early systolic pressure.

## VENTRICULAR SEPTAL DEFECT

for the differential diagnosis only if the catheter can be advanced through a ventricular septal defect or a patent ductus. If, on the contrary, the catheter passes from the right atrium to the left, it does not necessarily imply that an atrial septal defect is present. The essential malformation may be a large ventricular septal defect, even if a right to left interatrial shunt can be demonstrated, for a ventricular septal defect combined with a marked increase in

defect can almost invariably be demonstrated in these cases by angiocardiology with injection of contrast medium into the right ventricle. In such cases with high right ventricular pressure, the position of the defect can generally be identified, and the anatomy of the outflow tract of the right ventricle can be visualized. Malformation of the crista supraventricularis and its muscle bands, as well as the position of the aortic root, can be established concurrently.

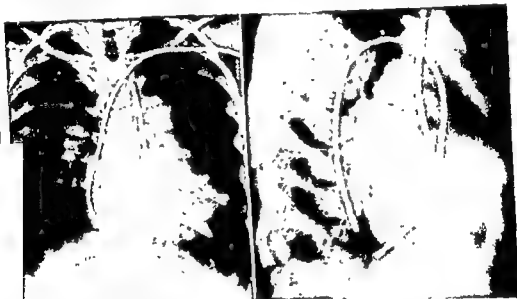

Fig. 343—Passage of catheter from right ventricle, through a defect in the membranous part of the ventricular septum, via the ascending aorta into the descending aorta. Girl, aged 6 ME 470924) Although position of the catheter gives reason to suspect an over-riding aorta, selective angiocardiology showed a normal aortic root

resistance in the pulmonary circuit and severe right ventricular hypertrophy may be associated with a right to left shunt through a patent foramen ovale. A systolic pressure in the right ventricle on approximately the same level as that in a systemic artery is an indication of a communication between the ventricles or between the pulmonary artery and aorta. Even if such a communication is lacking, the pressure in both ventricles may be on the same level at rest (cf Pulmonary Stenosis, p 187), but a difference in pressure often appears on great exertion.

On the other hand, a ventricular septal

defect can almost invariably be demonstrated in these cases by angiocardiology with injection of contrast medium into the right ventricle. In such cases with high right ventricular pressure, the position of the defect can generally be identified, and the anatomy of the outflow tract of the right ventricle can be visualized. Malformation of the crista supraventricularis and its muscle bands, as well as the position of the aortic root, can be established concurrently.

Thus, even if cardiac catheterization is not of decisive importance for diagnosing the presence of a ventricular septal defect, it is indispensable for more exact evaluation of the degree of severity of the disease. On cardiac catheterization, the best evidence of a ventricular septal defect is afforded by passage of the catheter through it, but this is usually successful only when the defect is fairly large. In five of our cases, the catheter seemed to pass from the right ventricle directly into the ascending aorta. It is nevertheless difficult to determine on this basis whether or not the aorta is over-riding. Figure 343 shows passage of the

catheter from the right ventricle, via the defect, into the ascending aorta and aortic arch to the descending aorta. Although the course of the catheter was typical of that in over-riding aorta, angiocardiology disclosed a normal aortic root. In three cases the catheter penetrated the defect and passed into the left ventricle, but could not be advanced into the aorta. In 22 cases the catheter passed through a patent foramen

to the laminary flow in the atrium and ventricle, no effective mixing of the blood occurs until it reaches the pulmonary artery. Several flows with a different oxygen content are present in the right atrium. When there is an atrial septal defect, a blood flow from the left atrium with an extremely high oxygen content is superadded. A large proportion of the blood from the atrial septal defect flows directly into the right ventricle

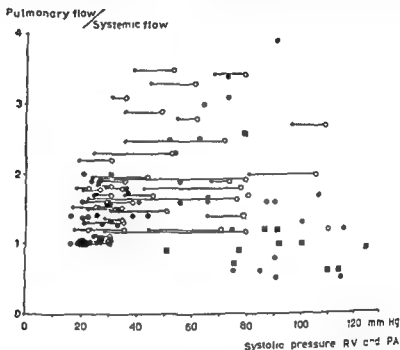

Fig. 344.—Ventricular septal defect: relation of size of the left to right shunt (expressed as the ratio of pulmonary to systemic flow) to systolic pressure in the right ventricle (open circles) and pulmonary artery (dots). In cases with lower pressure in the pulmonary artery than in the right ventricle, a line denotes the pressure gradient. Squares denote cases with a bidirectional shunt. A filled circle or square indicates that there is no pressure gradient.

ovale into the left atrium and the pulmonary vein, and in seven of them it continued into the left ventricle.

In ventricular septal defect, the oxygen content of the right ventricle should be greater than that of the right atrium. A difference of more than 1 volume per cent is usually required for the value to be regarded as significant. The greater the number of blood specimens taken, the smaller the error. This increases the possibilities of demonstrating even a small shunt. It is, however, often difficult to localize the shunt exactly by means of catheterization. Owing

Consequently, if the results of the blood-gas analysis are taken as the only criterion, an atrial septal defect may in some cases be misinterpreted as a ventricular septal defect.

Similarly, in a ventricular septal defect the oxygen content may occasionally be found to be almost the same in the right atrium and ventricle, and higher only when the pulmonary artery is reached, thus simulating a patent ductus. It has been assumed that the flow from the ventricular septal defect is directed toward the pulmonary orifice. This nevertheless presupposes that the

fect lies in the wall between the left ventricle and the infundibular region of the right ventricle, which is uncommon. In the great majority of cases, the flow from the ventricular septal defect must pass round the crista supraventricularis, thus being mixed with the blood in the sinus region of the right ventricle, before it passes into the pulmonary artery.

It has also been stated that a higher oxygen content is found if the specimen is taken from the outflow tract. If this denotes the infundibulum, this statement is incorrect. On the other hand, a higher oxygen content is found if the catheter lies on the other side of the crista supraventricularis, immediately adjacent to the septal defect. With a normal position of the heart, the ventricular septal defect lies dorsocaudally and to the right of the infundibulum. In patent ductus arteriosus with incompetence of the pulmonary valve, as well as in aneurysm of the sinuses of Valsalva with a communication into the right ventricle, the gas analysis gives the same results as in ventricular septal defect. If a ventricular septal defect is combined with tricuspid incompetence—particularly if the medial cusp is deficient—it may be confused with an atrial septal defect.

In most cases of uncomplicated ventricular septal defect there is a left to right shunt only, but with extremely high pulmonary resistance a right to left shunt may occur. Finally, some cases have a considerable shunt in both directions. This is understandable in cases with an exceedingly large ventricular septal defect or complete absence of the septum but is more difficult to explain in the presence of a membranous defect with a diameter of about 2 cm. It has been assumed that a flow through the defect takes place during diastole as well (103) and that the direction of the shunt differs in systole and in diastole. No large flow can, however, occur during diastole, since the diastolic pressure gradient between the ventricles is small, particularly in cases with pulmonary hypertension and right ventricular hypertrophy. In those cases in which we found a large bidirectional shunt, there

was a defect between the subaortic region of the left ventricle and the infundibulum of the right ventricle, with malformation of the crista supraventricularis. The outflow tracts of the two ventricles then communicate, and turbulence during the phase of rapid ejection may produce great mixing of the blood. This seems to be a more reasonable explanation of the development of a large bidirectional shunt.

Figure 3-44 shows the size of the shunt expressed as the ratio of the pulmonary to the systemic flow and its relation to the pressure in the right ventricle and pulmonary artery. If the ratio of the pulmonary to the systemic flow is less than 1 there is a predominant right to left shunt or a right to left shunt only. Not included in the figure are two cases with an associated patent ductus arteriosus, one case with an associated atrial septal defect, and one case with respiratory distress caused by a vascular ring. In the last-mentioned case the pulmonary artery pressure was normal, but since the oxygen saturation varied considerably at examination, the size of the shunt could not be calculated.

The shunt may be considerable without a rise in pressure in the pulmonary artery. In cases with moderate pulmonary hypertension, the shunt is also large, but with more severe hypertension there is not a corresponding increase in the shunt. This fact indicates an increase in the resistance in the pulmonary artery. In some of our cases with considerable pulmonary hypertension, the left to right shunt was extremely small, owing to high resistance. In 12 cases the shunt was mixed, and in five there was a right to left shunt only. In Figure 3-44, the pressure in both the right ventricle and the pulmonary artery is recorded, and the respective values are joined by a line; it is thus possible to infer which of the cases are associated with pulmonary stenosis and also its degree. It is seen that the left to right shunt was sometimes considerable despite pulmonary stenosis.

Raised pressure in the pulmonary artery may also be caused by increased pulmonary



catheter from the right ventricle, via the defect, into the ascending aorta and aortic arch to the descending aorta. Although the course of the catheter was typical of that in over-riding aorta, angiocardiography disclosed a normal aortic root. In three cases the catheter penetrated the defect and passed into the left ventricle, but could not be advanced into the aorta. In 22 cases the catheter passed through a patent foramen

to the laminary flow in the atrium and ventricle, no effective mixing of the blood occurs until it reaches the pulmonary artery. Several flows with a different oxygen content are present in the right atrium. When there is an atrial septal defect, a blood flow from the left atrium with an extremely high oxygen content is superadded. A large proportion of the blood from the atrial septal defect flows directly into the right ventricle.

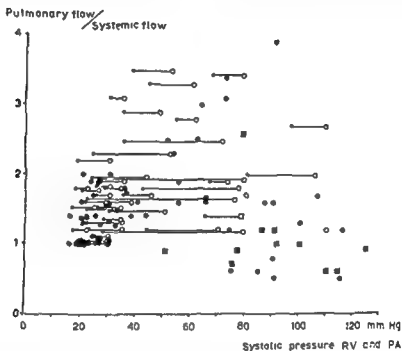

Fig. 344.—Ventricular septal defect. relation of size of the left to right shunt (expressed as the ratio of pulmonary to systemic flow) to systolic pressure in the right ventricle (open circles) and pulmonary artery (dots). In cases with lower pressure in the pulmonary artery than in the right ventricle, a line denotes the pressure gradient. Squares denote cases with a bidirectional shunt. A filled circle or square indicates that there is no pressure gradient

ovale into the left atrium and the pulmonary vein, and in seven of them it continued into the left ventricle

In ventricular septal defect, the oxygen content of the right ventricle should be greater than that of the right atrium. A difference of more than 1 volume per cent is usually required for the value to be regarded as significant. The greater the number of blood specimens taken, the smaller the error. This increases the possibilities of demonstrating even a small shunt. It is, however, often difficult to localize the shunt exactly by means of catheterization. Owing

Consequently, if the results of the blood-gas analysis are taken as the only criterion, an atrial septal defect may in some cases be misinterpreted as a ventricular septal defect

Similarly, in a ventricular septal defect, the oxygen content may occasionally be found to be almost the same in the right atrium and ventricle, and higher only when the pulmonary artery is reached, thus simulating a patent ductus. It has been assumed that the flow from the ventricular septal defect is directed toward the pulmonary orifice. This nevertheless presupposes that the

only 1.8 volumes per cent, thus indicating a right to left intrapulmonary shunt. The presence of any large arteriovenous anastomoses could be excluded by angiographic examination. All these patients with decreased oxygenation of the pulmonary venous blood were small chil-

drren, despite the examination having been performed under anesthesia in most cases.

#### HEMODYNAMICS DURING EXERCISE

The physical working capacity may be normal even in patients with a large left to right shunt (see p 345). A prerequisite is that the effective stroke volume be normal,

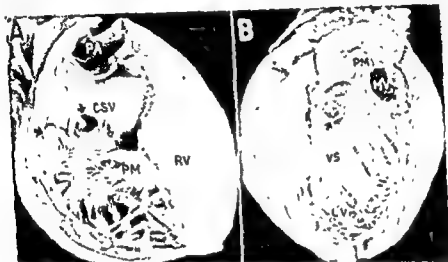

Fig 345.—Large, round defect in membranous part of ventricular septum. Defect (right arrow in A) is in upper part of sinus region of the right ventricle, immediately below the right segment of the crista supraventricularis, beside the superior part of the medial cusp of the tricuspid valve. In the left ventricle, it lies immediately below the anterior cusp of the aortic valve and is visible in the interior of the infundibulum (arrow in B). Defect is bordered by a small remnant of the membranous part of the septum. Right segment of the crista supraventricularis and its parietal band slightly displaced forward. Great hypertrophy of trabeculae, slight hypertrophy

of muscle, VS, ventricular septum

children, and catheterization was performed under anesthesia. This might have led to formation of small atelectases, with resulting variations in the ventilation blood flow ratio throughout the lungs. In this event, the decreased oxygen saturation could be explained by a "physiologic" shunting of the blood in the lungs. It is nevertheless remarkable that decreased oxygen saturation was present in none of the 32 cases of pulmonary stenosis or tetralogy of Fallot in which the pulmonary venous blood was an-

alyzed, despite the examination having been performed under anesthesia in most cases. even with a high pulse rate. Case 35/57 in Table 8, belonging to group 1b, had a normal working capacity and a stroke volume which was still normal with a pulse rate of 162/minute. Despite the large flow through the pulmonary circulation during exercise, the pulmonary artery pressure rose only inappreciably. In pulmonary hypertension, on the contrary, the working capacity is low, as in Case 39/56, belonging to group 3b (Table 8). The stroke volume was low even at rest. An exercise tolerance test could not

venous pressure as a result of left ventricular failure. The PCV pressure was, however, normal in all but six of our cases. In the exceptions it was only slightly raised, the respective figures being 14, 14, 15, 15, 15, and 20 mm Hg. This rise in pressure is not necessarily an expression only of left ventricular failure, but may be caused partly by the increased flow through the left atrium. In two of the cases in question there was, however, a mixed shunt and only a moderate increase in the pulmonary blood flow. The pressure in the right atrium was normal except in three cases. These cases belonged to group 3, and mean pressure in the right atrium was 7, 9, and 10 mm Hg, respectively. Furthermore, the end-diastolic pressure in the right ventricle was raised only in these cases.

The possibility of oxygen unsaturation of the pulmonary venous blood in the presence of a large left to right shunt has been discussed. Some authors (59, 283, 589, 593, 674) have expressed the view that oxygenation is normal even with an extremely large flow, whereas others have found it to be decreased in certain cases (518, 714).

Catheterization of the pulmonary vein was performed in 18 of our cases, and the catheter then passed through a patent foramen ovale. No demonstrable interatrial shunt was present. In six of these cases the oxygen saturation of the pulmonary vein was decreased (91, 88, 85, 81, 77, and 70 per cent, respectively). All the patients were small children (aged 4 years, 14, 10, 9, 4, and 3 months, respectively), with a large left to right interventricular shunt and pulmonary hypertension. In the remaining 12 cases the oxygen saturation of the pulmonary venous blood was 93 per cent (two cases), 94 per cent (one case), and over 95 per cent (nine cases). The age of the patients ranged from 6 months to 15 years, and most of them had a large left to right shunt.

In two of the cases with decreased oxygenation of the pulmonary venous blood, the oxygen content was also determined during breathing of 100 per cent oxygen.

TABLE 8.—HEMODYNAMICS IN 2 PATIENTS WITH VENTRICULAR SEPTAL DEFECT (In one patient studied both at rest and during exercise, the pulmonary artery pressure was normal, in the other, pulmonary hypertension was present, and no exercise test was performed.)\*

Case No	Sex	Age, Years	Body Surface Area, M <sup>2</sup>	Physical Working Capacity, % of Predicted	Work Load, kg/min	O <sub>2</sub> Uptake, ml/min	Pulse Rate, beats/min	PULMONARY CIRCULATION			SYSTEMIC CIRCULATION			O <sub>2</sub> Cap. vol. %	Art. O <sub>2</sub> Sat. %	Shunt, l./min	RV Mean Syst.	Pressure, mm Hg						
								AV O <sub>2</sub> Diff., ml/L	Cardiac Output, l/min	Stroke Vol., ml	AV O <sub>2</sub> Diff., ml/L	Cardiac Output, l/min	Stroke Vol., ml					PA		Br. A.				
																		Syst.	Diast.	Mean	Syst.	Diast.	Mean	
35/57	M	20	2.06	92	Rest	330	82	19.8	16.7	204	25.0	13.2	161	18.8	96	3.5	27	21	11	17	141	94	108	
					300	915	105	40.3	22.7	216	62.7	14.7	140	19.0	96	8.0	—	32	11	23	142	86	107	
					600	1452	130	49.6	29.3	225	84.0	17.3	133	18.6	95	12.0	36	27	15	20	141	77	100	
					900	2144	162	62.2	34.6	214	95.9	22.4	138	19.3	95	12.2	49	30	13	21	146	82	101	
39/56	M	43	1.78	94	Rest	263	104	102.1	2.6	25	65.2	3.1	30	30.5	92	0.5	4	133	110	75	92	133	133	133

\*For abbreviations see Table 1, p. 110.

†Pulmonary venous blood assumed to be 100 per cent saturated.

be analyses were made with the Van Slyke apparatus. Full oxygen saturation was not obtained and the oxygen content increased by only 1.8 volumes per cent, thus indicating a right to left intrapulmonary shunt. The presence of any large arteriovenous anastomoses could be excluded by angiocardigraphic examination. All these patients with decreased oxygenation of the pulmonary venous blood were small chil-

dren, despite the examination having been performed under anesthesia in most cases.

#### HEMODYNAMICS DURING EXERCISE

The physical working capacity may be normal even in patients with a large left to right shunt (see p. 315). A prerequisite is that the effective stroke volume be normal.

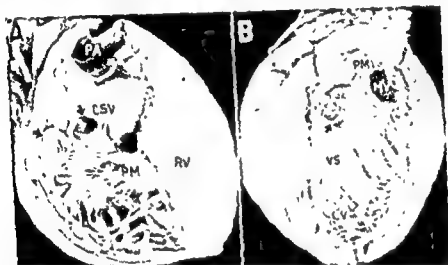

Fig 245—Large, round defect in membranous part of ventricular septum. Defect (right arrow in A) is in upper part of sinus region of the right ventricle, immediately below the right segment of the crista supraventricularis, beside the superior part of the main pulmonary artery.

and to the left.

and to the left.

dren, and catheterization was performed under anesthesia. This might have led to formation of small atelectases, with resulting variations in the ventilation blood flow ratio throughout the lungs. In this event, the decreased oxygen saturation could be explained by a "physiologic" shunting of the blood in the lungs. It is nevertheless remarkable that decreased oxygen saturation was present in none of the 32 cases of pulmonary stenosis or tetralogy of Fallot in which the pulmonary venous blood was an-

alyzed, despite the examination having been performed under anesthesia in most cases.

even with a high pulse rate. Case 35/57 in Table 8, belonging to group 1b, had a normal working capacity and a stroke volume which was still normal with a pulse rate of 162 minute. Despite the large flow through the pulmonary circulation during exercise, the pulmonary artery pressure rose only inappreciably. In pulmonary hypertension, on the contrary, the working capacity is low, as in Case 39/56, belonging to group 3b (Table 8). The stroke volume was low even at rest. An exercise tolerance test could not



Fig. 346.—Small, fairly round defect in membranous part of ventricular septum (arrow in B). Medial cusp of the tricuspid valve is rudimentary and fused to the septum. It covers the septal defect entirely and is perforated by a small hole directly opposite the defect (arrow in A). The chordae tendineae of this cusp are lacking. Appearance of the other cusps is normal. AO, aorta; ASV, aortic semilunar valves; LV, left ventricle; RA, right atrium; TV, tricuspid valve.

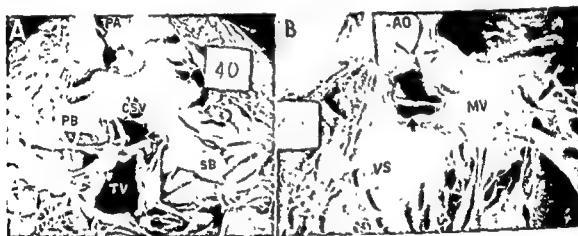

Fig. 347.—Same case as in Figure 326. Large, oval defect in membranous part of the ventricular septum, directly above the medial cusp of the tricuspid valve (arrow). In B, one of the chordae tendineae of the mitral valve is foreshortened and inserted cephalad. Left anterior cusp of the aortic valve is with both bands and trabeculae are hypertrophied. Aorta is not over-riding. AO, aorta; CSV, crista supraventricularis; MV, mitral valve; PA, pulmonary artery; PB, parietal band; SB, septal band; TV, tricuspid valve; VS, ventricular septum.

be made during catheterization, but there is reason to assume that the right to left shunt would have increased during exercise.

#### ANGIOCARDIOGRAPHY

**MORPHOLOGIC BACKGROUND**—The membranous septal defects are invariably situ-

ated in the posterosuperior part of the right ventricle, immediately below the crista supraventricularis, beside and above the medial cusp of the tricuspid valve (Fig 345). They vary considerably in size and are usually round or oval (Figs 345-347). In the left ventricle, they are always found high up under the aortic valve. When there



Fig. 348. Gross specimen of the heart showing a large ventricular septal defect. The aorta is to the right.

show course of the septal band in the anterior direction, especially to the right, and the

SB, septal band, TV, tricuspid valve

■ coincident over-riding of the aorta, the septal defect is large and often oval. While most of the ventricular defects are related to the membranous portion of the septum, it is exceptional for a defect to be restricted to this portion, as Beca et al (49) have pointed out.

The right segment of the crista supraventricularis and its parietal band usually run in an abnormal direction, that is, forward (Fig 348). The parietal band is foreshortened and is inserted more cephalad and farther to the left than normally. There is generally only inappreciable narrowing of the ostium infundibuli.

The defects in the muscular part of the

The defects in the muscular part of the

septum vary greatly in site, shape, and size. In the right ventricle, they are almost invariably situated caudal to the crista supra-ventricularis and farther to the left of the tricuspid valve (Fig. 349).

When there is an anomaly of the dextrodorsal conus ridge (see Chapter 1, on Embryology), a large defect is found in the right dorsal segment of the infundibulum of the right ventricle, and a wide communi-

ty of the contrast medium into the left ventricle should be helpful in a study of ventricular septal defect. This is because advantage is taken of the direction of the blood flow in the defect, and optimal density in and adjacent to it can be anticipated. Injection of the contrast medium by this method was made in one of our cases. The catheter was introduced into the left ventricle, after it had passed into the left



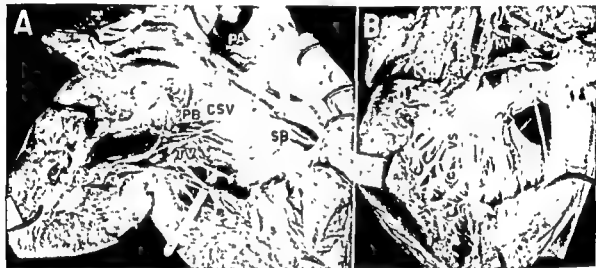

hypertrophy of all muscular elements of the right ventricle and trabeculae of the left (pressure in the ventricles was equilibrated). The crista supra-ventricularis and its bands are at the normal site CSV, crista supra-ventricularis, MV, mitral valve, PA, pulmonary artery; PB, parietal band, SB, septal band, TV, tricuspid valve, VS, ventricular septum.

cation between the ventricles (Figs 48, p 46, and 350)

**ANGIOCARDIOGRAPHIC EXAMINATION** — The indications for angiocardio-graphic examination in ventricular septal defect with a left to right or mixed shunt have become successively broadened. The constant advances in heart surgery have now made it possible to carry out successful repair of these defects, their demonstration on angiocardio-graphy has therefore become a topical matter. It may be presumed that determination of the site of the defect and, if possible, of its size are of paramount importance for consideration of the surgical aspects of the case.

From the technical viewpoint, injection

of the contrast medium into the left atrium through a patent foramen ovale. The findings are illustrated in Figure 351a. The septal defect allowed passage of a wide flow of contrast medium to the right ventricle, it was most clearly visualized during initial filling of the ventricle. The defect was subaortic, and its width estimated as slightly more than half the transverse section of the aorta. The aorta was over-riding. The degree of over-riding was difficult to establish, since oblique projections were used. At autopsy one year later, the observations were confirmed in all essentials (Fig. 351b).

Injection of the contrast medium into the left atrium is, conversely, associated with considerable drawbacks. The atrium is di-

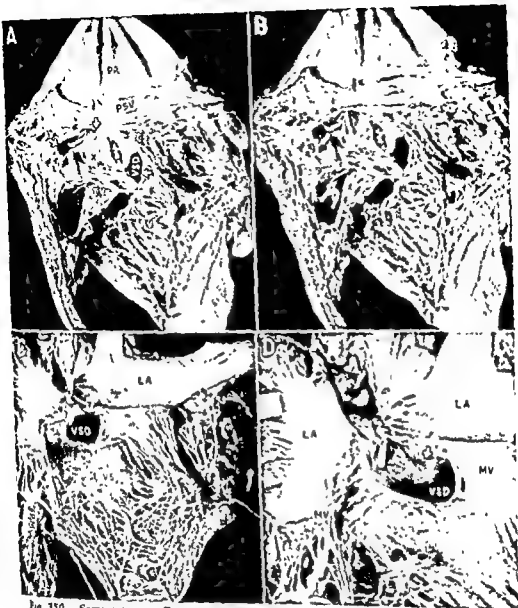

Fig 350 — Same case as in Figure 366 Woman, aged 21 (11 31000) (11 31000)

the right ventricle. The intracardial segment of the aorta is short, and opens directly into the right ventricle. The cusps of the aortic valve are attached at the level of the pulmonary valve. The trabeculae of the right ventricle are greatly hypertrophied and their appearance is abnormal. The pulmonary valve is of somewhat less than the normal width. A part of the posterior cusp of the mitral valve is displaced right part of the infundibulum of the right ventricle. The left ventricle is also hypertrophied. CSV, coronary semilunar valves, tricuspid valve, tricuspid septal defect.





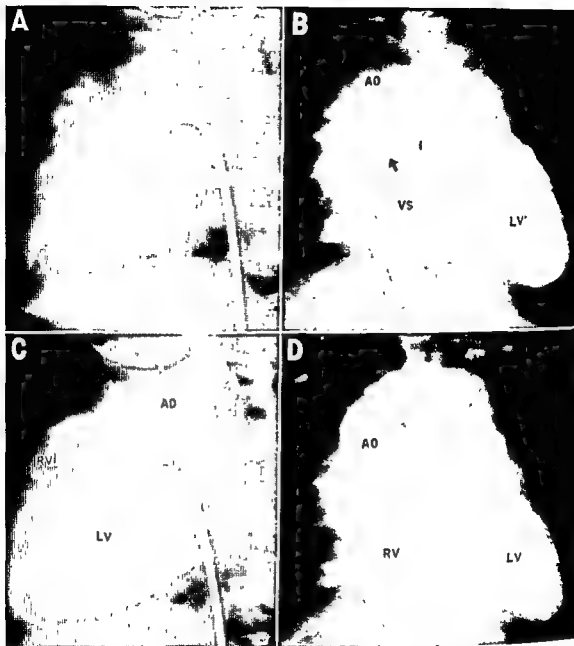

**Fig. 351a.**—Large defect in membranous part of ventricular septum and 50 per cent overriding of aorta. Girl, aged 9 months (Y P 520616) Injection of contrast medium into left ventricle through a catheter passed via the foramen ovale, pictures taken in 45° oblique projections. Septal defect lies between cusps of the aortic valve and muscular part of the ventricular septum (arrow in B); width is about 1 cm. Contrast medium passes into both right ventricle and a defect, partly because of the overriding of aorta. LV and RV, left and right ventricles, VS, ventricular septum



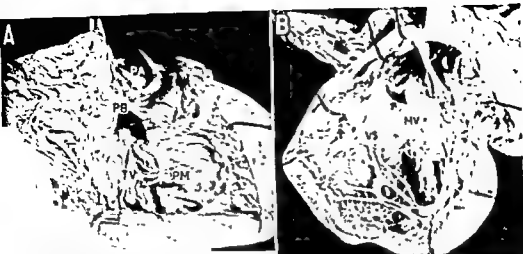

Fig. 351b.—Same case as in Figure 351a. In right ventricle (A), defect (arrow) is immediately above the medial cusp of the tricuspid valve and below the parietal band, which is thin, foreshortened and inserted far cranially. In left ventricle (B), defect (right arrow) is in the membranous part of the ventricular septum, immediately below the aortic valve. Its width is about 2.4 cm. of the normal size. Con of r PB,

Fig. 352.—Ventricular catheterization. Catheter is inserted into RA and LA. Diluted by the large qu left and right atria, LV

lated, owing to the increased blood flow in the pulmonary circulation. The large quantity of blood in the atrium causes great dilution of the contrast medium (Fig. 352). Unfavorable conditions as far as the projections are concerned, with partial overlapping of the relevant region of the ventricle by the contrast-filled atrium, may also mar the results.

When the contrast medium is injected intravenously, the recirculation to the right ventricle is the essential finding. Owing to

provided there is a definite rise in pressure in the right ventricle. With a systolic ventricular pressure of less than 50 mm Hg we have only exceptionally succeeded in producing any direct passage of the contrast medium into the left ventricle. In the light of our experience, the injection should preferably be completed within 1 sec if possible, we have taken 12 exposures per second, otherwise six per second. This is because passage of the contrast medium through the defect could be induced only

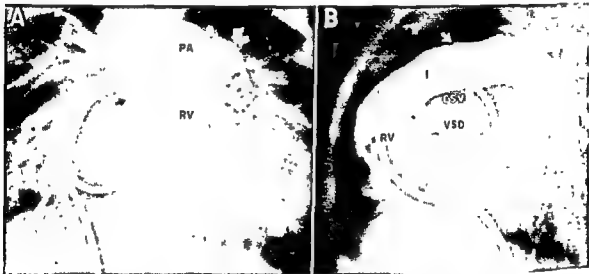

Fig. 353.—Defect in membranous part of ventricular septum. Girl, aged 10 months (VU 530527). Contrast medium passes into the infundibulum of the left ventricle and outlines the lower surface of the aortic cusps (arrow in A and to the right of CSV in B). No apparent stenosis of the infundibulum of the right ventricle (arrow in B points to pulmonary valve). CSV, coronary supraventricularis, I, infundibulum of right ventricle. PA, pulmonary artery, RV, right ventricle, VSD, ventricular septal defect

dilution of the medium on passage through the pulmonary circulation, a study of the recirculation cannot be expected to provide satisfactory information regarding the anatomic conditions. This fact has been fully substantiated by our experience.

In most cases, one is obliged to inject the contrast medium into the right ventricle. If the septal defect is to be visualized by means of direct passage of the medium into the left ventricle, the injection must be made so rapidly that an instantaneous rise in pressure occurs in the ventricle and reverses the shunt. With the present technique this method seems practicable only

during diastole, and the rise in pressure caused by the injection is of short duration. During systole, the pressure in the left ventricle usually predominates, blood which is not contrast-mixed then passes into the right ventricle and dilutes the contrast medium.

We consider that, in these investigations, as well, frontal and lateral projections are preferable to oblique projections. It is true that the plane of the septum deviates from the frontal plane in the thorax, and the image of the defect is distorted in both frontal and lateral views. Theoretically, the defect is visualized without distortion in



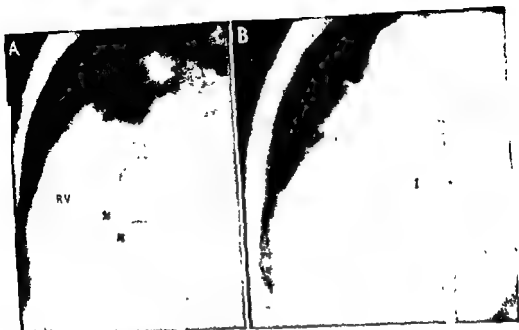

Fig 354 — Small defect in membranous part of ventricular septum. Girl, aged 8 (B-VJ 430527). Contrast medium spurts in a 3-4 mm wide jet into infundibulum (I) of left ventricle. Defect lies between arrows. RV, right ventricle.



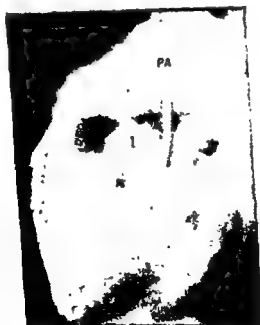

Fig 355 — Defect in membranous part of ventricular septum. Boy, aged 7 (L.B. 481023). Defect 1 cm wide (between arrows) lies directly below crista supraventricularis (CSV). Good filling of infundibulum (I) of left ventricle and outlining of lower surface of aortic cusp. PA, pulmonary artery.

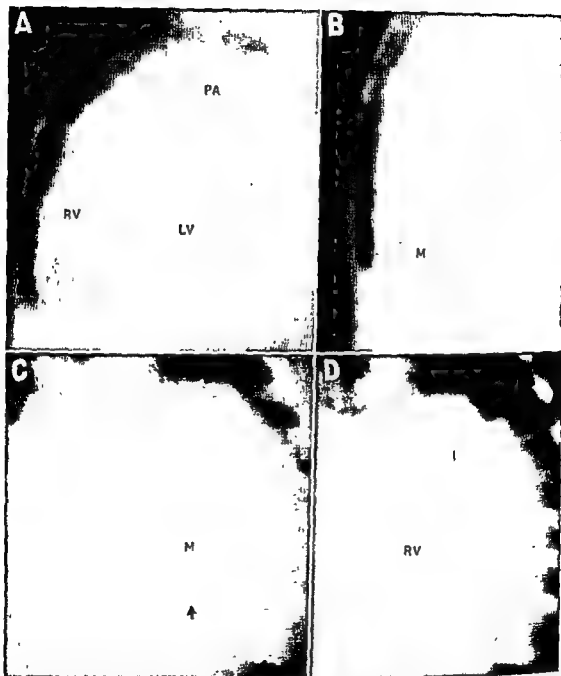

Fig. 356a.—Large defect in muscular part of ventricular septum and abnormal muscular ridge. Boy, aged 3 months (L G 530425) Great dilution of contrast medium, owing to large left ventricle. Right ventricle is large and its infundibulum wide, but the apical portion is small. I, infundibulum of right ventricle, M, muscular ridge, PA, pulmonary artery, RV, right ventricle.

one plane and axially in the other when oblique projections are used. But this implies that it can be visualized in one plane only, which makes it more difficult to determine the position of the defect. Moreover, the relation of the aortic root to the ventricular septal defect is best judged in the frontal and lateral projections. This also applies to evaluation of the position of

right ventricle passes into the subvalvular region of the left ventricle, it becomes dammed up below the aortic cusps during diastole (Figs. 354 and 355). During systole, the contrast medium flows out of the septal defect, and that part of it which was accumulated below the valve in the left ventricle is conveyed into the aorta.

A septal defect in the muscular part of

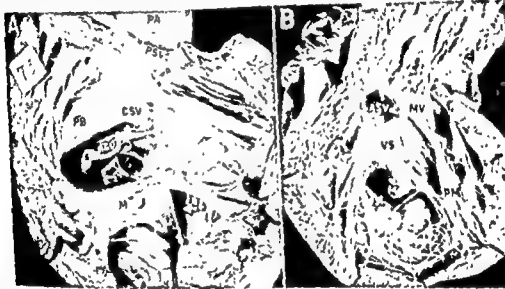

Fig. 356b.—Same case as in Figure 356a. A, right, and B, left, ventricle. Basal part of right ventricle is traversed by a thick muscular ridge (M), possibly consisting of maldeveloped papillary muscles. It runs from the basal part of the anterior wall, obliquely and backward, through a large septal defect, which is left unoperated. A large defect of the septum is visible in the lower part of the image.

IV, tricuspid valve, VS, ventricular septum.

the defect in relation to the crista supraventricularis.

The findings on injection of the contrast medium into the right ventricle in the presence of a defect in the membranous part of the septum are illustrated in Figure 353. The septal defect can be identified in the right superior corner of the sinus region, below the crista supraventricularis, corresponding to the segment immediately below the aortic valve in the left ventricle.

When the contrast-mixed blood from the

the septum, lying more caudally to the crista supraventricularis, below and to the left of the membranous part of the septum was visualized in two cases (Figs. 356a and 357).

tricular septal defect with a mixed systolic and diastolic flow was made in 18 cases. Unquestionably, over-riding of the aorta could be demonstrated in only one case (Fig. 358). In



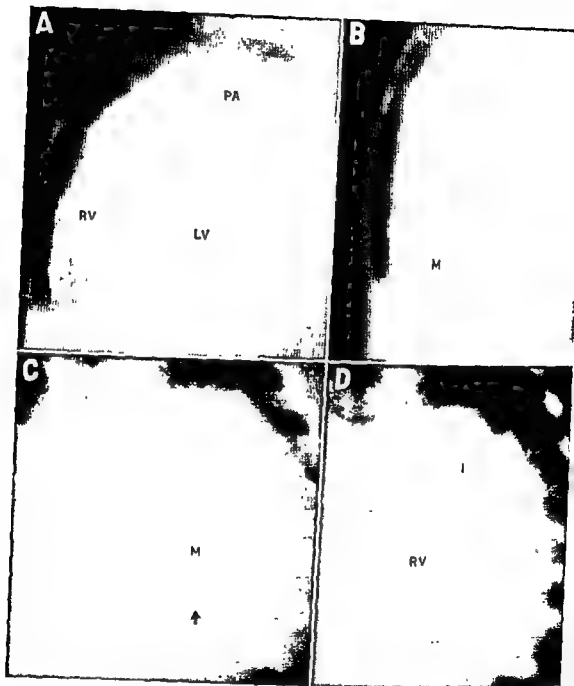

Fig. 356a.—Large defect in muscular part of ventricular septum and abnormal muscular ridge. Boy, aged 3 months (L.G. 530425). Great dilution of contrast medium, owing to large left to right shunt. There is a large filling defect in the right ventricle, starting at the arrow in C and extending upward. The muscular ridge (M) is seen in B.

l, pulmonary artery, RV, right ventricle

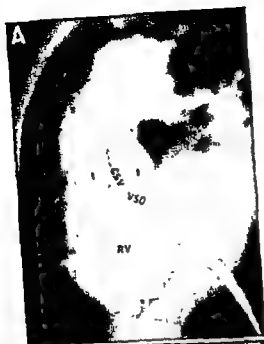

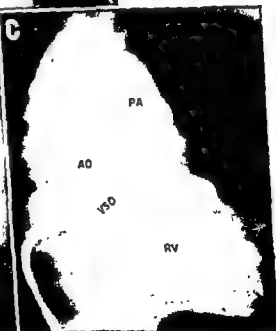

Fig 358.—Defect in membranous part of ventricular septum with equilibrated pressure in ventricles Girl, aged 2 (M A 520909) Wide defect, at the usual site in the right segment of the sinus region (A and C) Pulmonary artery distinctly dilated, aorta of normal width and about 50 per cent over-riding Greater part of the contrast medium passes into the pulmonary artery AO, aorta, CSV, crista supra-ventricularis, LV, infundibulum of the ventricles, LV and RV, left and right ventricles, PA, pulmonary artery, VS, ventricular septum, VSD, ventricular septal defect.





**Fig. 357.**—Large defect in muscular part of ventricular septum. Girl, aged 3 (E W. 510707). Defect is caudal to the crista supraventricularis. A large quantity of contrast medium passes into left ventricle. Trabeculae of the right ventricle are hypertrophied. I, infundibulum of right ventricle, LV and RV, left and right ventricles, PA, pulmonary artery, VSD, ventricular septal defect.

the aorta only through a wide ventricular septal defect situated either in the membranous or in the muscular part of the septum (Figs. 357 and 359-365). In most cases, the septal defect is not so sharply outlined by the contrast medium that its exact width can be determined. Obviously, the width of the flow of the medium is no more than a minimum measurement.

latter event, the superior part of the ridge is displaced to the left and fused with the anterior wall of the ventricle close to the septum. Since the position of the inferior part of the ridge is normal, the septal defect lies in the superior part of the infundibulum, close to the pulmonary semilunar valves.

The following inferences may therefore



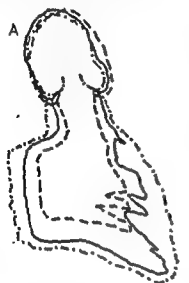

Late systole ---  
Early systole ———  
Late diastole - - - - -



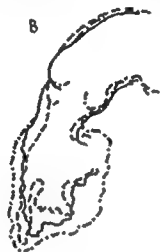

Late systole ---  
Early systole ———  
Late diastole - - - - -

Fig. 339b. —  
339a A, frontal  
left During sy  
hypertrophied

The conditions were unusual in the case illustrated in Figure 366. Malformation of the dextrodorsal conus ridge permitted filling of a large segment adjacent to the right part of the infundibulum and visualization of the aortic root, which was situated at an unusually high level and communicated directly with the outflow tract of the right ventricle. We have examined two other such cases.

The dextrodorsal conus ridge may be normal (Fig 367) or only partially malformed, as shown in Figure 370. In the

be drawn from the results of the angiocardiographic studies. In ventricular septal defect with a mixed shunt, the aortic root may be at the normal site. Moreover, frank overriding of the aorta, or displacement of the aortic root so that it lies side by side with the septum (as in Fig. 360), may occur in the presence of a left to right shunt only. As we have already stressed (p 339), these observations lend strong support to the view that, in subaortic septal defect, the direction of the shunt is determined mainly by the resistance in the pulmonary circulation.



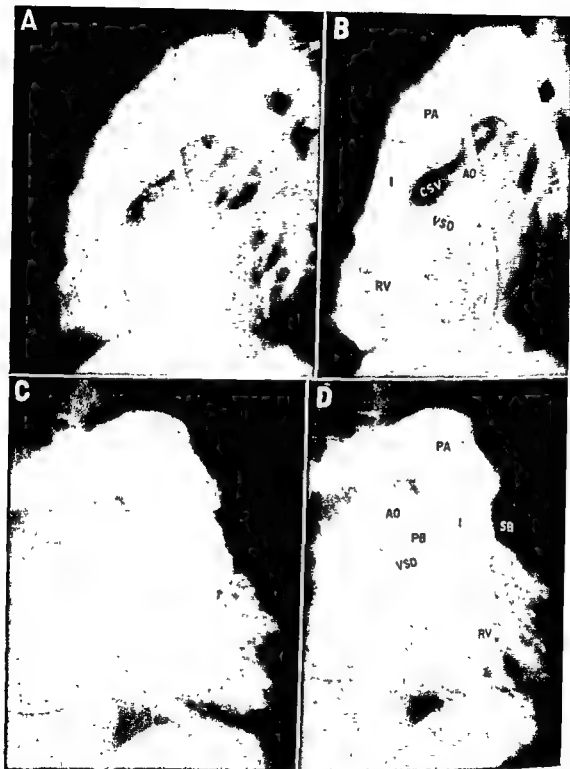

**Fig. 359a.**—Defect in membranous part of ventricular septum. Girl, aged 11 (E S 440723). Infundibulum of right ventricle is slightly constricted, owing to forward displacement of right segment of the crista supraventricularis and the parietal band. The latter is foreshortened and inserted cranially. The constriction is not so severe as to be reflected in the pressure tracing. The defect lies at the usual site. Contrast medium passes into the aorta, which is not over-riding, but lies side by side with the muscular part of the septum. Pulmonary artery wide, aorta of normal width or somewhat narrower than normally, trabeculae hypertrophied. AO, aorta, CSV, crista supraventricularis, I, infundibulum of right ventricle, PA, pulmonary artery, PB, parietal band, RV, right ventricle, SB, septal band, VSD, ventricular septal defect.

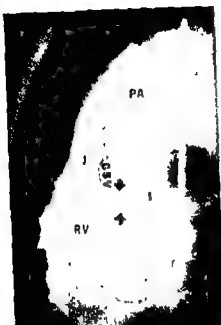

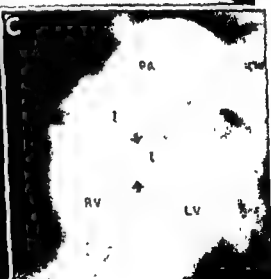

Fig 361 (above left).—Defect in membranous part of interventricular septum.

520323). Defect (Chambers, 1950, p. 100).

Cir  
my  
aor

right ventricle



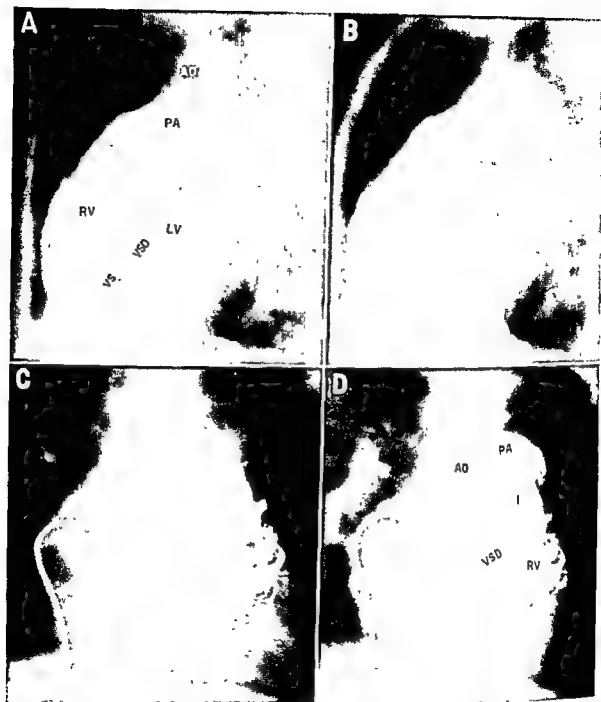

Fig. 360.—Defect in membranous part of ventricular septum with large left to right shunt and equilibrated pressure in ventricles. Boy, aged 1 yr. (S K. 530513). Defect is at the usual site in the right segment of the sinus region (D). Because of rotation of the heart, relation of the aortic root to the septum is difficult to judge. II is probably not over-riding. During systole (C),

nc

A



B



C



D



Fig 364 —Large defect in membranous part of ventricular septum. Girl, aged 7 (IO 490916). The defect lies distinctly caudad to infundibulum (*I*) of both ventricles. On catheterization, the catheter could be advanced into the aorta. Mixed shunt. Equalized pressure in ventricles. Aorta narrow, AO, aorta, LV, left ventricle, PA, pulmonary artery. RV, right ventricle.



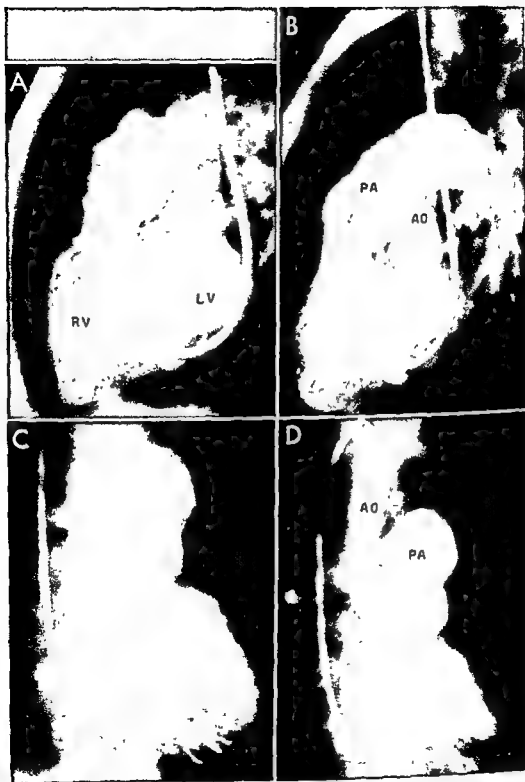

**Fig. 363.**—Large ventricular septal defect. Boy, aged 12 (RK 430503). The defect involves the greater part of the septum. Aorta (AO) narrow, not over-riding. Aortic arch has abnormal course. Mild coarctation of aorta. Pulmonary artery (PA) wide. LV and RV, left and right ventricles.

and to a lesser degree by the position of the aortic root

A defect in the membranous part of the ventricular septum combined with infundibular stenosis was studied by angiocardiology in eight cases. In several of them, our main object at the time of the investigation was not the visualization of the septal defect, but demonstration of the stenosis

was observed in every case. In six cases, the infundibular stenosis was caused by the parietal band of the crista supraventricularis, which had an abnormal course, it compressed the ostium infundibuli from the right, from behind, and, in some extent, from in front as well. In the two remaining cases, the stenosis was caused by both the parietal and the septal band. A

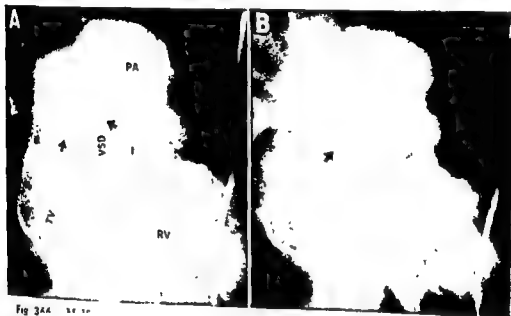

Fig 344  
ure 350  
which th  
outlined  
the pulm  
right ven

and elucidation of the anatomy of the pulmonary orifice. Consequently, the contrast medium was not, in every case, injected with the rapidity necessary for identification of a septal defect.

A septal defect at a typical site was demonstrated in three such cases (Figs 368 and 369). The aorta was not over-riding. In several of the other cases there was distinct dilution of the contrast medium in the outflow tract of the right ventricle. The filling defect was no more localized than in the other cases, consequently, it was not helpful in identification of the septal defect. Recirculation to the right ventricle

case of this kind is illustrated in Figure 368. The infundibulum was large in all cases.

In two of the cases with a mixed shunt, the parietal band of the crista supraventricularis was slightly displaced to the left, causing inappreciable deformity of the ostium infundibuli, although this could not be detected on the pressure curve tracing. We did not classify this lesion as a stenosis.

A defect in the membranous part of the ventricular septum combined with valvular pulmonary stenosis was observed in three cases (Fig 371). In one, a patent ductus arteriosus was also present, its other as-





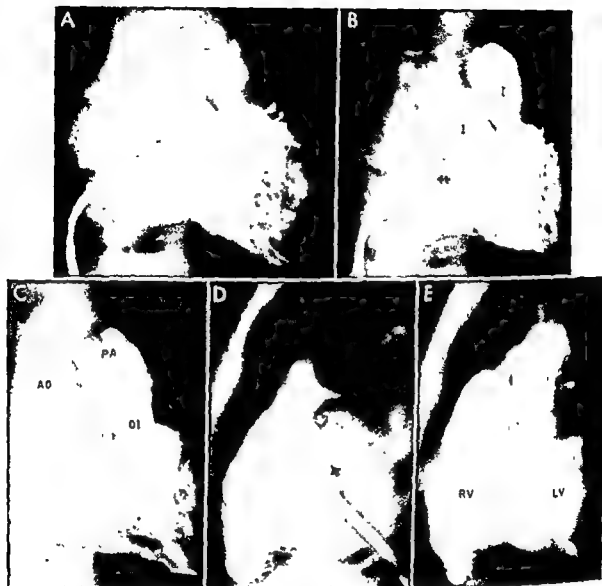

Fig. 365.—Large defect in membranous part of ventricular septum. Girl, aged 7 (SS 480417). Defect (between arrows) is about 1.5 cm in diameter. Ostium infundibuli of right ventricle (OI) slightly constricted from both right and left side. Width of aorta distinctly reduced. AO, aorta, I, infundibulum, LV, left ventricle, PA, pulmonary artery, RV, right ventricle.

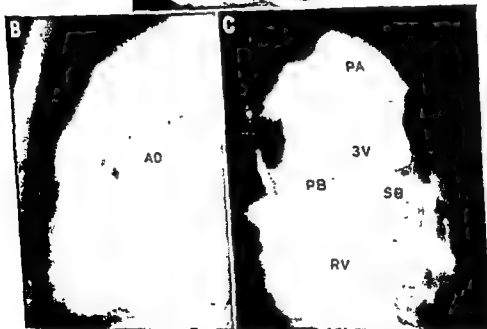

Fig 368 —Defect in the membranous part of the ventricular septum and infundibular stenosis. Boy, aged 17 (T H 351219) Displacement of the septal and the parietal band, which bulge into the lumen and constrict the ostium infundibuli from the sides, from in front (arrow in A) and from behind (CSV). Large third ventricle, as wide as a normal infundibulum. The defect is in the right superior part of the sinus, below the crista supraventricularis (arrow in B). Contrast medium is present in the infundibulum of the left ventricle (just above PB in C) and in the aorta (E), which is not over-riding. AO, aorta, CSV, crista supraventricularis, PA, pulmonary artery, PB, parietal band, RV, right ventricle, SB, septal band, 3V, third ventricle.

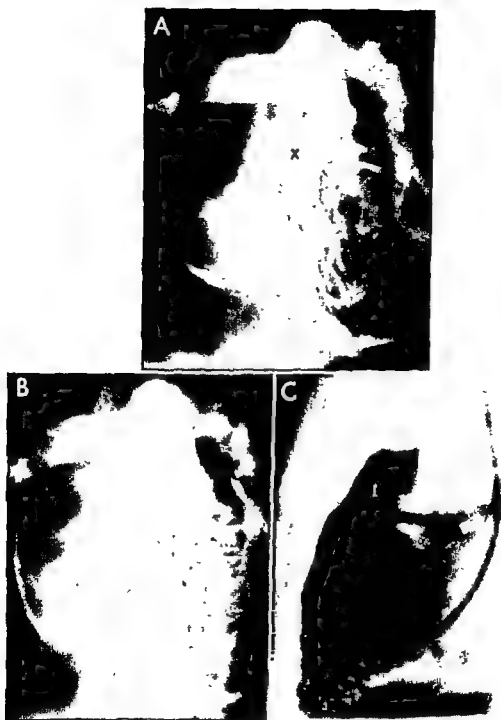

Fig. 367.—Small ventricular septal defect at site of infundibulum. Boy, aged 4 (P 501110). A thin jet of contrast medium (arrow in C) spurts through the small defect into infundibulum of the left ventricle. Pressure in right ventricle only 30/0 mm Hg. In A and distinct dilution of contrast medium (x) at site of septal defect.

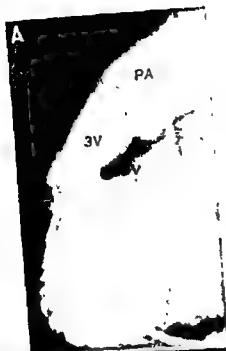

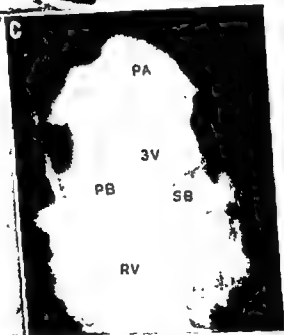

Fig 368 —Defect in the membranous part of the ventricular septum and infundibular stenosis. Boy, aged 17 (T H 351219). Displacement of the septal and the parietal band, which bulge into the lumen and constrict the ostium infundibuli from the sides, from in front (arrow in B), which is not over-riding AO, aorta, CSV, crista supraventricularis, PA, pulmonary artery, PB, parietal band, RV, right ventricle, SB, septal band 3V, third ventricle

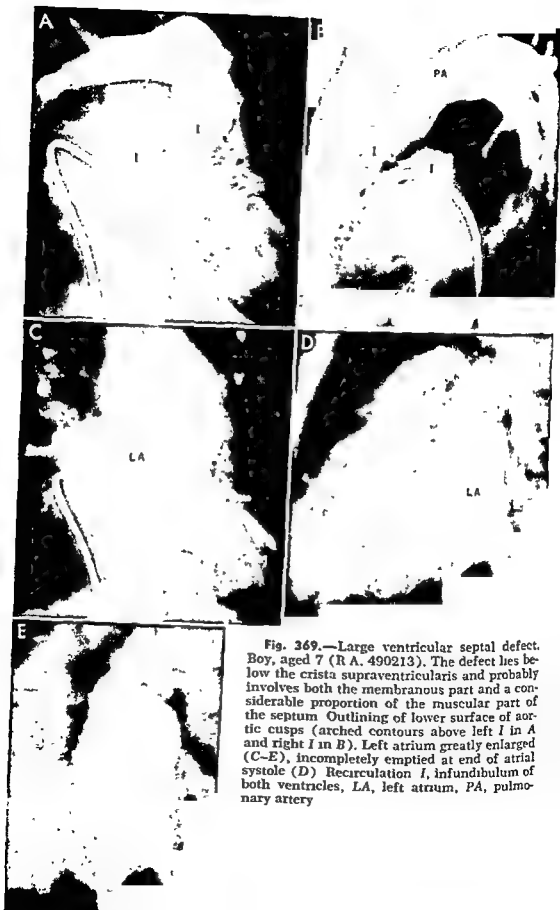

Fig. 369.—Large ventricular septal defect. Boy, aged 7 (R A. 490213). The defect lies below the crista supraventricularis and probably involves both the membranous part and a considerable proportion of the muscular part of the septum. Outlining of lower surface of aortic cusps (arched contours above left I in A and right I in B). Left atrium greatly enlarged (C-E), incompletely emptied at end of atrial systole (D). Recirculation I, infundibulum of both ventricles, LA, left atrium, PA, pulmonary artery.



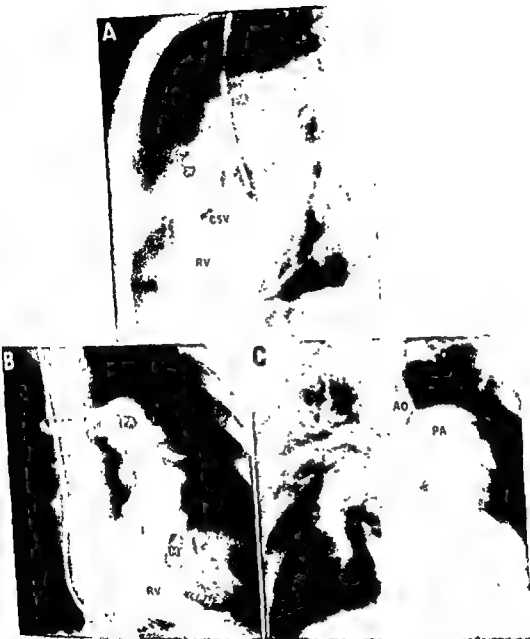

Fig 370a—Subvalvular ventricular septal defect with displacement of superior part of the dextrodorsal conus ridge. Mixed shunt and equilibrated pressure in the ventricles. Man, aged 37 (E.M. 170824). Defect, which is only partly filled with contrast medium, is immediately below the pulmonary valve (white arrow in A points to the valvular plane) and above the crista supra-

ventricularis. I, infundibulum, M, superior right segment of dextrodorsal conus ridge, PA, pulmonary artery, PM, papillary muscle, RV, right ventricle



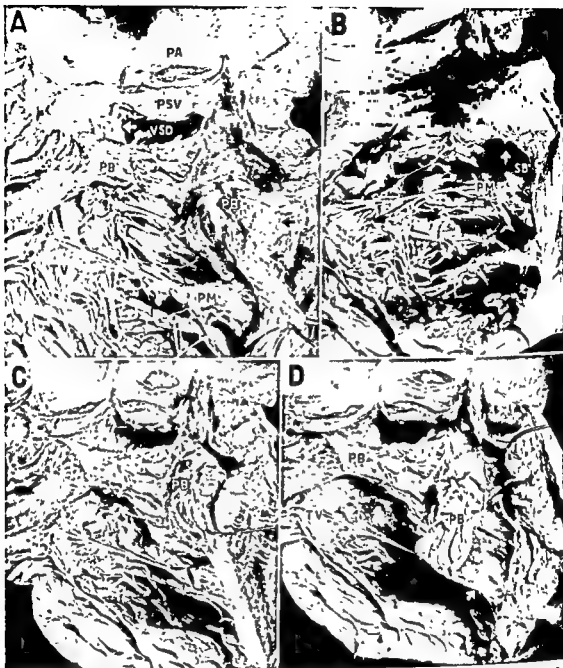

**Fig. 370b.**—Same case as in Figure 370a. Superior segment of dextrodorsal conus ridge is greatly displaced down and to left and fused with anterior wall of ventricle, close to septum (black-arrows in A). Between ridge and septum is a narrow channel (arrow, B and D; cut open in D and E) of appearance as in tetralogy of Fallot. Large septal defect in right posterior part of infundibulum, close to the valve. Caudal segment of dextrodorsal conus ridge is at the normal site but thin. Considerable hypertrophy of both the abnormal trabeculae and actual wall muscles in the right ventricle, which is large. Anterior papillary muscle is displaced, originating in septum and fused with the septal band. Pulmonary artery is grossly dilated, numerous atheromatous nodules, numerous semilunar valves. In

narrower than normal AO, aorta, ASV, aortic semilu.

ridge (right segment of crista supraventricularis) muscle, PSV, pulmonary semilunar valves, SB, septal septal defect (continued)

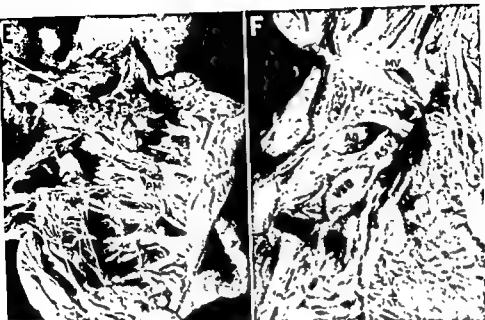

Fig 370b. (cont.)

Fig 371.—Defect in membrane

anc  
(B)  
def  
wa  
na





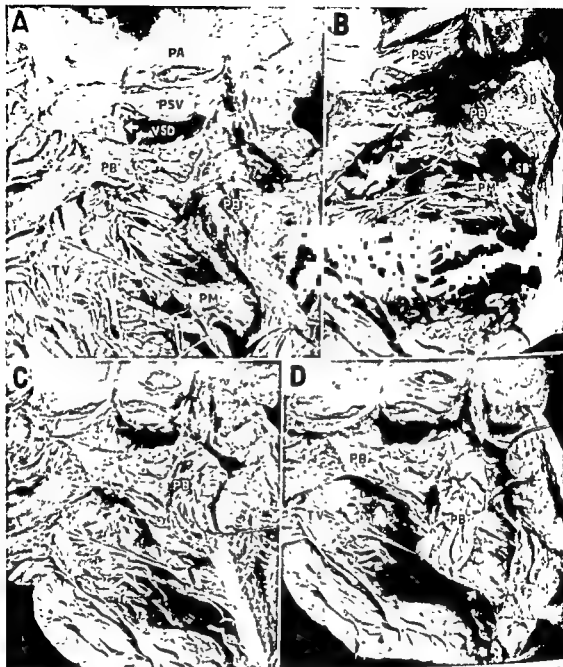

Fig. 370b.—Same case as in Figure 370a. Superior segment of dextrodorsal conus ridge is greatly displaced down and to left and fused with anterior wall of ventricle, close to septum (black-arrows in A). Between ridge and septum is a narrow channel (arrow, B and D, cut open in D and E) of appearance as in tetralogy of Fallot. Large septal defect in right posterior part of infundibulum, close to the valve. Caudal segment of dextrodorsal conus ridge is at the normal site but thin. Considerable hypertrophy of both the abnormal trabeculae and actual wall muscles in the right ventricle, which is large. Anterior papillary muscle is displaced, originating in septum and fused with the septal band. Pulmonary artery is grossly dilated, numerous atheromatous plaques. Normal semilunar valves. In left hand down

(right segment of crista supraventricularis, almonary semilunar valves, SB, septum) (continued)

Fig. 370b. (cont.)

Fig. 371. — Defect in membrane and . . .  
 (B) I . . .  
 defect . . .  
 with . . .  
 No dilatation of the pulmo-  
 nary artery. AU, aorta, I, infundibulum. PA, pulmonary artery. PB, parietal band

pects are therefore discussed in Chapter 16, which is on this cardiac anomaly. Since the case is a good illustration of the angiocardigraphic findings in ventricular septal defect with associated malformations, the angiocardigram is shown here (Fig. 372). The septal defect is wide and lies at the typical site in the membranous part of the septum; the aortic root is normal. The valvular stenosis exhibits the characteristic

recess-like outward bulge of the infundibulum is illustrated in Figure 373.

#### VENTRICULAR SEPTAL DEFECT WITH TRICUSPID INCOMPETENCE

In ventricular septal defect combined with tricuspid incompetence, the findings on cardiac catheterization are similar to those in atrial septal defect (37). When the



**Fig. 372.**—Defect in membranous part of ventricular septum, valvular pulmonary stenosis, and patent ductus arteriosus. Girl, aged 4 months (B.K.S. 521028), see Figure 499 (p. 551). Defect is below the crista supraventricularis (black arrow in B), contrast medium passes into the infundibulum of the left ventricle and the aorta. White arrow in B points to the valvular stenosis. Pulmonary orifice is not visible. Dilution of contrast medium in the pulmonary artery (A) affords evidence of an aortopulmonary communication. AO, aorta, I, infundibulum, PA, pulmonary artery, VSD, ventricular septal defect.

appearance of an expanded membrane. The patent ductus cannot, however, be identified on the angiocardigram, it can only be surmised on the grounds of a diffuse dilution of the contrast medium in the main trunk of the pulmonary artery. Judging by the findings on cardiac catheterization, no valvular stenosis was anticipated, since the systolic pressure was the same on both sides of the valve. After ligation of the ductus arteriosus, the stenosis could also be demonstrated hemodynamically on renewed catheterization.

An unusual finding consisting of a

defect in the membranous part of the septum, one of the cusps of the tricuspid valve may be fused to the septal defect and thereby prevent an interventricular shunt. If the valve is fenestrated, a shunt to the right atrium occurs instead (310, 534). This is demonstrated by one autopsy case (Fig. 346) not belonging to our series and by one case in which both cardiac catheterization and angiocardiology were performed. In such cases, it is exceedingly difficult to make a clinical diagnosis.

**BOY, AGED 6 MONTHS (PT 520724)**—The boy was mongoloid. The heart disease was de-

Fig 373—Recess-like bulge in infundibulum of right ventricle. Boy, aged 1 (O.L. 550607). The recess (R), which shows marked contractility, overlaps the anterior aspect of the pulmonary artery.

Fig 374a—Ventricular and atrial septal defect with tricuspid incompetence. 18 months (O.L. 550607).

ected at 2 months of age. He had never exhibited cyanosis, dyspnea, or edema.

plete right bundle-branch block, and tall R waves in  $V_1$ - $V_4$ .

**Röntgenologic examination (Fig 374a).—**The heart was enlarged. The right ventricle was dilated, and its anterior surface bulged as in hypertrophy. The size of the left ventricle could not be estimated. Both atria were enlarged. The main trunk of the pulmonary ar-

Fig 374b (legend on facing page)



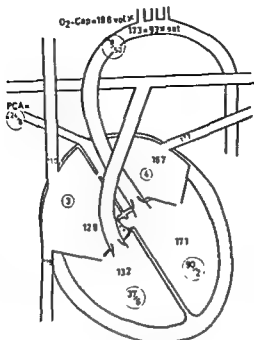

Case PT 520724, 8 months

Fig. 375 —Ventricular septal defect with tricuspid incompetence. Schematic drawing demonstrating the hemodynamics. Figures in circles denote systolic and diastolic pressure in mm Hg (in atria, the mean pressure), other figures denote oxygen content in volumes %.

tery and its branches in and peripheral to the hilum were dilated, and there was increased vascularity of the lungs. The pulmonary artery exhibited lively pulsations. The aorta was narrow.

**Cardiac catheterization**—The results are shown in Figure 375. The catheter passed from the right to the left atrium and was then advanced into the left ventricle and into the aorta. It was not possible to pass the catheter from the right ventricle into the left ventricle or the aorta. The pulmonary artery could not be catheterized. Recording of the PCA pressure showed a characteristic, undamped arterial pulse curve with systolic pressure somewhat lower than that in the right ventricle, in which the pressure was only slightly raised. Pulmo-

nary stenosis could therefore be ruled out. The pressure in the right atrium was normal, with no abnormal rise during ventricular systole. Gas analysis showed the passage of oxygenated blood to the right atrium and of somewhat more to the right ventricle. These findings were in entire agreement with those usually present in atrial septal defect. Moreover, there was presumably a small right to left interatrial shunt. It is true that the mean pressure was higher in the left atrium than in the right, but during inspiration the fall was greater in the former, and a right to left shunt could then arise.

← Fig. 374b.—Same case as in Figure 374a. Small atrial septal defect (left arrow in A and arrow in B) and large, oval defect in membranous part of the ventricular septum (C, D and arrow in E). Most of the ventricular septal defect is covered by the ...

were found to be dilated, as were the pulmonary artery and its branches. Recirculation to the right ventricle occurred while contrast medium was still present in it and in the right atrium. These findings could be explained on the grounds of a ventricular septal defect, but were not proof of its existence.

On the second examination, in which the contrast medium was injected selectively through a catheter with the tip in the left atrium, the main part of the medium was emptied into the left ventricle. A small quantity leaked into the right atrium, but no communication between the atria could be clearly visualized. The enlarged left atrium overlapped the basal region of the ventricle, and the supposed ventricular septal defect could not be identified. The filling proceeded rapidly, and to a relatively greater degree in the right ventricle than in the right atrium. We considered the results to warrant the assumption of an atrial septal defect, but it was regarded as uncertain whether or not a ventricular septal defect was also present.

*Subsequent course.*—The patient was sent home. At a check-up one year later, the heart was found to have undergone further enlargement. It was therefore decided to repair the atrial septal defect. At operation, only a small atrial septal defect was found, which did not suffice to explain the clinical features. When the defect was closed, the right atrium dilated further. The patient died in connection with the operation.

*Autopsy* (Fig 374b) disclosed a grossly enlarged heart with dilatation of both ventricles, but still greater dilatation of the right atrium. The foramen ovale was not covered by the valve, but had an opening about 5 mm in diameter. The medial cusp of the tricuspid valve was fused to the ventricular septum and covered a defect in the membranous part of the septum. The cusp was rudimentary, the chordae tendineae were lacking, and it was perforated with small holes which allowed passage of blood from the left ventricle to the right atrium. The other cusps were normal.

A shunt from left ventricle to right atrium may take place even if the cusps of the tricuspid valve are normal. This is because part of the membranous portion of the septum—the so-called atrioventricular portion—forms a dividing wall between the left ventricle and the floor of the right atrium. A defect in this portion of the septum results in direct communication between left ventricle and right atrium (216, 250). We have no such case in our series

## DEFECT INVOLVING THE ENTIRE VENTRICULAR SEPTUM (SINGLE VENTRICLE)

As a hemodynamic conception, a single ventricle implies that both the aorta and the pulmonary artery take their origin from a common ventricle. Anatomically, there is not necessarily a single ventricle. The second ventricle may be present as a rudimentary cavity. This often applies in tricuspid or mitral atresia. In such cases, the right or the left ventricle consists of a small outlet chamber or of an entirely closed, non-functioning cavity. Single ventricle in the anatomic sense denotes a condition in which the two ventricles form a common chamber, owing to complete absence of the septum. Even if remnants of the septum are present but the defect is so large that the blood in the ventricles is entirely mixed, one is justified in speaking of a single ventricle.

In the majority of cases in which the ventricular septum is lacking, lesions of the atrioventricular valves are also present. Such cases in our series are reported in the relevant chapters, i.e., tricuspid stenosis (A.A. 380728) and mitral atresia (E.L. 520823). The patients usually present transposition of the great vessels as well (216).

Single ventricle with normal atrioventricular valves can be regarded as a special group among the ventricular septal defects. Presumably, some remains of the septum exist, but the defect is so great that the blood from the two ventricles is completely mixed. We had two cases in our series. The salient features were as follows.

**BOY, AGED 16 (O.H. 391109)**—The patient also had slight valvular pulmonary stenosis, transposition of the great vessels, and absence of the inferior vena cava, the lower part of the body being drained by the hemiazygos vein. He had been cyanotic since the age of 2 months.

as well as an accentuated second sound in the pulmonary area. Blood samples from the





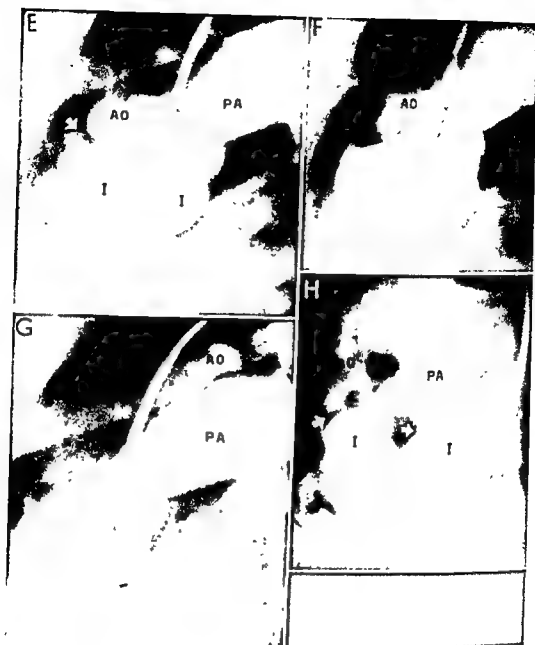

Fig. 376 (cont )



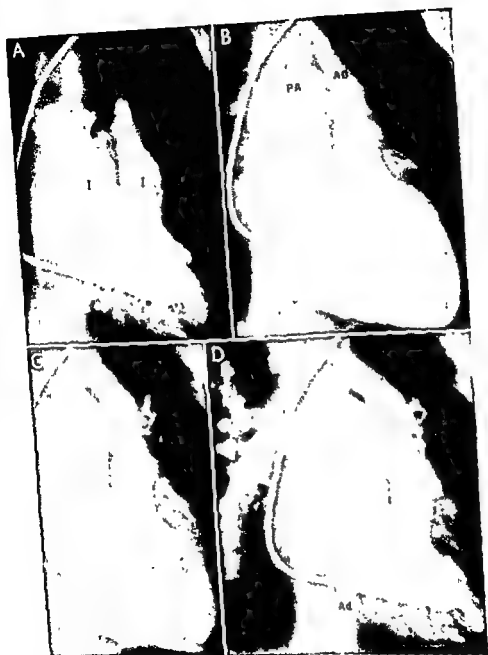

Fig 377.—Single ventricle. Boy, aged 8 (C-G L 491103). A small septum is visible be-

right ventricle and from systemic arteries had the same oxygen saturation (83 per cent).

*Roentgenologic examination.*—This showed situs inversus. The heart was slightly enlarged. The main trunk of the pulmonary artery was dilated, the ascending aorta ran on the right side, and the aortic arch produced a slight impression in the dorsal aspect of the trachea and esophagus. The descending aorta was visible

pathologic murmur was present. The oxygen saturation of blood samples from the right ventricle and aorta was the same (78 per cent). The *electrocardiogram* showed large amplitudes, but no ventricular hypertrophy.

*Roentgenologic examination.*—This showed no enlargement of the heart or any characteristic change in shape. The left vascular outline was prominent and had an unusually lengthy

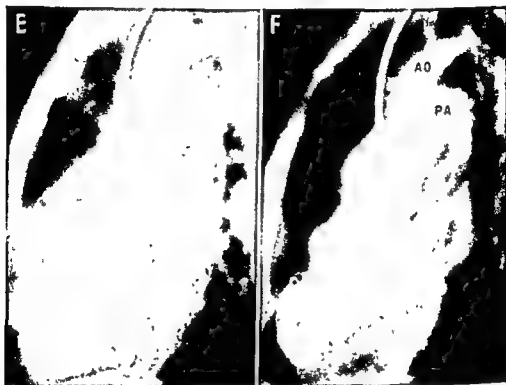

Fig. 377 (cont)

on the left side. The vascularity of both lungs was greatly increased.

*Angiocardiography.*—The contrast medium was injected into a chamber from which both the wide pulmonary artery and the narrower aorta were given off in transposed position (Fig. 376). Stenosis was present in the outflow tract of the aorta and pulmonary artery. The inferior vena cava was lacking, and the catheter was introduced into the heart through the hemiazygos vein.

BOY, AGED 11 YEARS (C-G L 491103).—Transposition of the great vessels was also present. The child had only slight cyanosis, but had always been severely disabled, particularly by dyspnea. The second sound was accentuated over the pulmonary area, but no

course. Absence of the typical impression of the aortic arch in the esophagus and trachea, as well as the course of the descending aorta in the midline in front of the spine, indicated that the aforementioned vascular outline might have represented the ascending aorta. The main trunk of the pulmonary artery could not be identified. The central and peripheral pulmonary vessels were greatly dilated.

*Angiocardiography.*—The contrast medium was injected into the ventricle. It is seen from Figure 377 that the aorta and pulmonary artery are given off from the same chamber, the aorta on the left, somewhat anterior to a greatly dilated pulmonary artery. No remains of the septum could be identified in the ventricle, except between the two infundibula.

A PATENT foramen ovale is present in 20 to 25 per cent of all adults (51, 216). In such cases, the septa are fully developed and the valve covers the opening, but is imperfectly fused. In normal individuals, the pressure

in the left atrium is lower than in the right atrium, which causes a rise in pressure in the right atrium, that the foramen ovale may open and a right to left shunt develop.

By atrial septal defect is meant an opening between the atria which is not covered by the valve and which therefore permits blood flow in both directions. If no other abnormalities are present in the heart or the pulmonary circulation, a left to right intratrial shunt arises, with increased and ineffective blood flow through the right atrium and ventricle, the pulmonary circulation, and the left atrium. This part of the circulatory system becomes dilated, except for the left atrium, which is of normal size because it is drained into the right atrium through the defect, during both systole and diastole. In severe cases, there is diminution of the flow through the left ventricle and the systemic circulation and an increase in the arteriovenous oxygen difference.

When there is a complicating cardiac malformation, the picture may be entirely

different. Extreme examples are atresia of the tricuspid or mitral valve, when only the presence of the defect is compatible with life. Consequently, it is essential to confine the clinical conception of atrial septal defect to entirely uncomplicated cases or those associated with only slight cardiac malformations which have little influence on the clinical features. The most common of them are mitral stenosis (Lutembacher's syndrome) and mild pulmonary stenosis. The classification of cases of combined pulmonary stenosis and atrial septal defect has been discussed (p. 138). We have classified cases with such mild pulmonary stenosis that a left to right shunt is present as atrial septal defects. Pulmonary hypertension may cause changes in the clinical picture, but since the raised pressure is so intimately associated with the shunt, these cases will be discussed with the uncomplicated ones.

#### ANATOMY

The anatomy of the two atria differs greatly (see p. 64) and partly explains the hemodynamics in atrial septal defect. The left atrium has a thick muscle wall, and only the appendage is trabeculated. The right atrium, in contrast, has an extensive trabecular network, and the wall between the trabeculae is exceedingly thin (Fig. 67, p. 67). Consequently, the right atrium more easily becomes dilated. In



Fig. 3. A, B, underdevelopment of septum primum and possibly C, underdevelopment of septum secundum (J.W. 440828). Arrows point to the foramina venarum minimarum D, underdevelopment of septum secundum (J.W. 450227). E and F, perforated valve with absorption at abnormal sites, underdevelopment of septum secundum and abnormally large foramen ovale (K.J. 1897156). Arrow points to Chiari's net. G and H, underdevelopment of septum secundum and absorption into septum primum at an abnormal site (K.J. 1895123) I, underdevelopment of septum secundum and over-resorption of septum primum (K.J. 189525) FoO, fossa ovalis, IVC and SVC, inferior and superior venae cavae, LA and RA, left and right atria, LAA and RAA, left and right auricular appendages, MV, mitral valve, TV, tricuspid valve, VCS, valve of coronary sinus, VVC, valve of vena cava, PV, pulmonary vein (continued)

## ATRIAL SEPTAL DEFECT

the rest of the heart. The left ventricle is, however, normal (51). The right ventricle is dilated, as is the pulmonary artery. In uncomplicated atrial septal defect, the hypertrophy of the right ven-

It is of great practical importance to establish the anatomy of the defect, since different surgical techniques are currently used for repair of different kinds of atrial septal defects. Classification of the defects should take these surgical considerations into account.

In conformity with other authors (390,



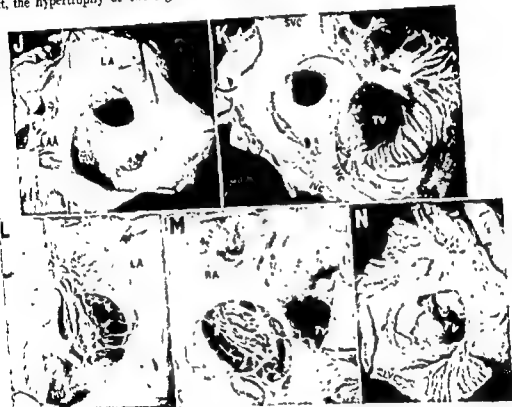

tricle involves mainly the bands of the crista supraventricularis and the trabeculae. With coincident pulmonary hypertension or pulmonary stenosis, there is also thickening of the ventricular wall.

Both the size and the site of the atrial septal defect vary considerably (Figs 378-384), depending on the nature of the developmental anomalies of the septum primum and septum secundum (see Chap 1, p 19)

428) we have adopted the following classification

- A. Common atrium.
- II Foramen ovale defect.
- C Sinus venosus defect.
- D Ostium primum defect.

Several defects of different type may be present in the same individual.

**A COMMON ATRIUM.**—The septum is absent, with the possible exception of small



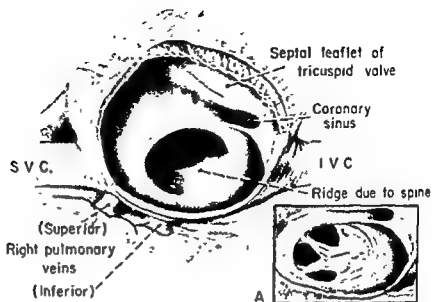

**Fig. 379.**—Figures 379 through 384 depict atrial septal defects from the surgeon's point of view as he stands on the right side of the supine patient, with the patient's head to the left. This is a foramen ovale defect in which the valvula foraminis ovalis is absent. A, variation of the foramen ovale defect in which part of the valve remains as a fenestrated membrane (From Lewis *et al.*, *Ann. Surg.* 142:401, 1955.)



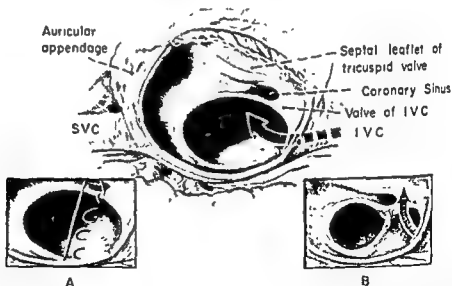

**Fig. 380.**—In this foramen ovale defect, the valvula foraminis ovalis is absent, and the prominent valve of the inferior vena cava creates a false lower margin. A, first repair suture in place. B, first repair suture tied (From Lewis *et al.*, *Ann. Surg.* 142:401, 1955.)

ridges along part of the margin of the common atrial chamber.

**B FORAMEN OVALE DEFECT.**—This type of defect arises either through a developmental arrest of the septum secundum or by over-resorption of the septum primum, which normally forms the valvula foraminis ovalis within the oval limits of the limbus (Fig 379). In the former case, the result is an opening too large to be closed by the septum primum, in the latter, the

**C. SINUS VENOSUS DEFECT.**—This has long been described as a special type (29, 273, 300, 332, 351, 664, 678), but it was not accorded any great interest until the introduction of surgical treatment of atrial septal defects (306, 308, 350, 430, 497a, 568, 686); see Figure 381. This defect has the following characteristics (1) it is situated above the fossa ovalis, (2) the septum has no upper or posterior margin, (3) the pulmonary vein from the upper lobe of the

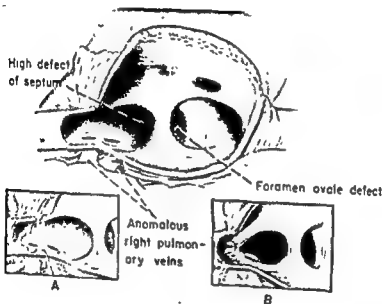

Fig 381.— pair stitch is p et al, Ann Su

septum primum will no longer form a valve adequate to close the foramen ovale. The latter condition seems to be the more common. The defect may not only involve the fossa ovalis but extend toward the inferior vena cava, so that there is no lower margin of the defect above the orifice of this vessel (Fig 380). The blood can thereby be shunted more easily from the inferior vena cava to the left atrium (52, 366). On closure of the defect, there is a risk that the inferior vena cava will open into the left atrium instead of the right (366, 429). It is therefore important to be aware of this type of defect.

right lung, and sometimes that from the middle and lower lobe as well, is connected with the superior vena cava at its opening into the right atrium. According to Ross (568) the defect may lie within the orifice of the superior vena cava, in its medial wall. It sometimes extends as far as the fossa ovalis (Fig 382).

**D OSTIUM PRIMUM DEFECT.**—This type of defect lies in the lower part of the atrial septum (Fig 383). The atrial septum has no margin above the ventricular septum. The defect is attributable to lack of fusion of the components of the atrial septum to the atrioventricular endocardial cushions





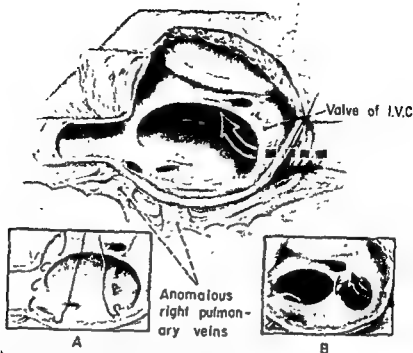

**Fig. 382.**—Large defect which has the characteristics of both a high defect and a foramen ovale defect. A, the upper stitch is the same as the first repair stitch of a high defect. The lower stitch is identical with the first repair stitch of the type of foramen ovale defect as shown in Figure 380. B, upper and lower stitches tied. (From Lewis *et al*, Ann Surg. 142 401, 1955)



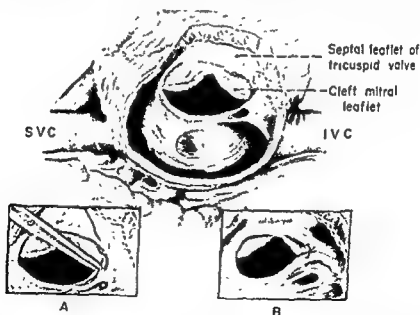

**Fig. 383** — Persistent ostium primum with closed foramen ovale A, repair of this defect employing the lowermost part of the left atrial wall to avoid injuring the conduction system B, first stitch tied. (From Lewis *et al*, Ann Surg. 142 401, 1955.)

and represents a persistence of the interatrial foramen primum (see pp. 19 and 22). This lack of fusion is dependent on a disturbance in development of the endocardial cushions

All transitional forms are found between this type of atrial septal defect and a common atrioventricular canal (Fig 384) with a defect involving the lower part of the atrial septum and the upper part of the ventricular septum and with a common

view of the fact that there is an indefinite transition to a common atrioventricular canal, it might be desirable to assemble the defects in one group. Weidman *et al.* (691) and Wakai and Edwards (680) use the term persistent common atrioventricular canal and distinguish between a partial and a complete type. Campbell and Missen (138) use the term endocardial cushion defects and divide the defects into three types, as follows. Grade I: This defect "usually

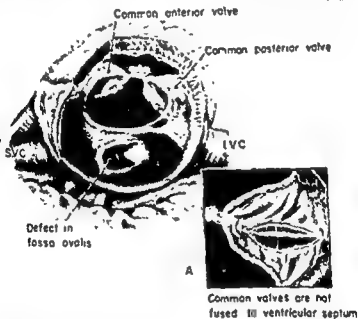

Fig 384.—Common atrioventricular canal with small foramen ovale defect. A, detail of dorsal, common atrioventricular valve, which has been split to show how it is suspended above the ventricular septum by numerous small chordae (From Lewis *et al.*, *Ann Surg*, 142:401, 1955)

atrioventricular valve. Even in cases with complete division of the atrioventricular canal and intact ventricular septum, malformations of the atrioventricular valves are usually present. They are commonly in the form of a bifid anterior mitral cusp and sometimes in the form of a malformed septal tricuspid cusp. Occasional cases with normal valves have, however, been described (70), we have seen such a case, verified at autopsy, and another in which no valvular deformity was found at operation under direct vision in the open heart. From the embryologic standpoint, and in

consists of a persistent ostium primum and a bifid anterior mitral cusp. Division of the A-V canal occurs, and the tricuspid valve is commonly normal, though occasionally it may be malformed instead of—or even as well as—the mitral valve." Grade II. "Here the dorsal and ventral cushions have just succeeded in fusing, as shown by the narrow bridge of fibrous valvular tissue attached to the upper surface of the ventricular septum, but the fusion has been insufficient to allow the formation of either the anterior leaflet of the mitral valve or the septal leaflet of the tricuspid valve, so that

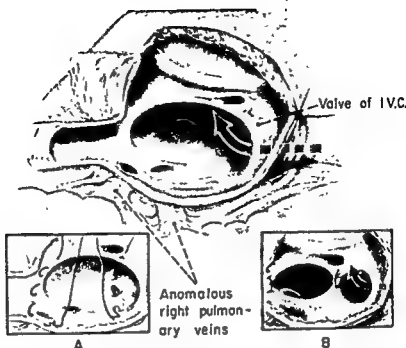

Fig. 382.—Large defect which has the characteristics of both a high defect and a foramen ovale defect. A, the upper stitch is the same as the first repair stitch of a high defect. The lower stitch is identical with the first repair stitch of the type of foramen ovale defect as shown in Figure 380. B, upper and lower stitches tied. (From Lewis *et al*, *Ann. Surg.* 142 401, 1955)

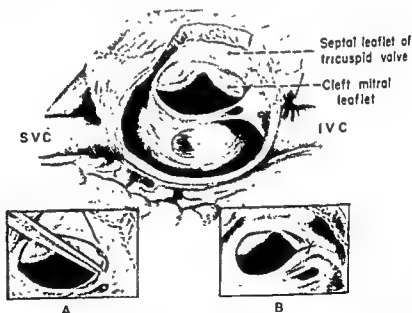

Fig. 383.—Persistent ostium primum with closed foramen ovale. A, repair of this defect employing the lowermost part of the left atrial wall to avoid injuring the conduction system. B, first stitch tied. (From Lewis *et al*, *Ann. Surg.* 142 401, 1955)

mm Hg in the mildest case. With a very large left to right shunt and a large flow through the pulmonary orifice, a pressure gradient of up to 20 mm Hg can be recorded even though no anatomic stenosis is present. This has been discussed in detail on page 120. In three cases the systolic pressure in the pulmonary artery was 50 mm Hg or above. In one case, interpreted earlier as atrial septal defect with pulmonary hypertension, a persistent ostium arterioventriculare commune could be diagnosed on angiocardigraphic examination two years later.

Complicating mitral stenosis increases the left to right shunt and aggravates the condition. The mitral stenosis is probably of rheumatic origin. Bedford *et al* (51) have stated that in 25 per cent of all cases of atrial septal defect there is associated mitral stenosis, and that this applies to women in particular. According to Edwards (216), the diagnosis of Lutembacher's syndrome has been groundless in many of the cases reported, since the thickening of the cusps, which is so often observed in adults, has been misinterpreted as mitral stenosis. If the origin is rheumatic, the incidence must vary considerably in relation to the geographic incidence of rheumatic fever. In Sweden, this illness has been extremely uncommon during the past decade. Our series includes only one case of Lutembacher's syndrome, verified at operation. The patient was a 6-year-old girl (R J 461030) she had not had rheumatic fever.

## CLINICAL FEATURES

Taussig (650) has stated that patients with atrial septal defect often have a characteristic appearance. Their build is frail, they are underdeveloped, and puberty is delayed. The skin is thin and transparent. In our experience, this picture is also seen in other conditions with an extremely large left to right shunt and decreased systemic blood flow (ventricular septal defect and patent ductus arteriosus). Figure 385 shows the physical development and age distribution of our patients. It is true that most of

them are normally developed, but there are many below the norm, and among the latter are patients with a large shunt or pulmonary hypertension.

The clinical picture varies with the size of the defect. It ranges from severe symptoms as early as the first year of life (190, 677) to no symptoms even at a fairly advanced age (161). Death during the first year of life is, however, considerably more unusual than in ventricular septal defect (139, 319). The increased burden on the right ventricle gradually leads to congestive failure, but not, as a rule, until the third to fifth decade (51, 52, 139, 561). As right ventricular failure develops, the direction of the shunt changes and cyanosis appears (187). In contrast to the findings in the majority of congenital heart diseases, bacterial endocarditis is rare in cases of atrial septal defect (216).

Forty-one of our patients were entirely asymptomatic. In the others, the most usual symptom was increased fatigability, the next in order being dyspnea. Slight peripheral cyanosis on exertion was found in eight. Cyanosis is not necessarily central, but may be explained on the grounds of the reduction in systemic flow and the resulting increase in the arteriovenous oxygen difference. Particularly during the first year of life, respiratory infections are strikingly frequent.

In one of our cases, heart failure appeared at 2½ years of age. Cardiac catheterization had been performed five months earlier. An extremely large left to right shunt was found and fairly normal mean pressure in the pulmonary artery, but a large pulse amplitude, the systolic pressure was 35 mm Hg and the diastolic pressure 6 mm. Physical signs of mitral regurgitation were present, and operation disclosed an ostium primum defect with cleft mitral valve.

## PHYSICAL WORKING CAPACITY

The physical working capacity in adults with atrial septal defects has been studied at the department of Clinical Physiology,

both valves appear to have been incompetent: no interventricular communication remains, but there is a large persistent ostium primum." Grade III: "If fusion of the dorsal and ventral cushions fails entirely, the common A-V canal persists, and with it the ostium primum and a high ventricular septal defect, the three deficiencies being continuous."

From the clinical viewpoint, the main consideration is to distinguish between defects which only join the two atria and those which also have an interventricular communication. We have classified the latter type as persistent ostium atrioventricular commune and have accounted for such defects in Chapter 13. The former type has been assigned to the group of atrial septal defects under the heading of ostium primum defects. If the atrioventricular valves are normal, or so inappreciably malformed that no regurgitation of any functional consequence occurs, these defects produce the same clinical features as other types of atrial septal defect.

If significant regurgitation takes place through the atrioventricular valves, the clinical picture is no longer the same. A distinction should therefore be made between ostium primum defects with mitral or tricuspid regurgitation and those without regurgitation.

It is possible, mainly with the help of angiocardiology and injection of contrast medium into the left atrium, to diagnose the various types of atrial septal defect with a fairly high degree of certainty. In our first series of cases, angiocardigraphic examination was only exceptionally performed, consequently, the anatomy of the defect was not established in a large proportion of them. Re-examination has been made in several of these earlier cases, permitting their proper classification. In two cases, which were earlier interpreted as being instances of partial anomalous drainage of the pulmonary veins, complementary examination revealed a sinus venosus defect, which could be verified at operation

Our series includes 77 cases of atrial septal defect, all studied by cardiac catheterization. In addition, 17 adults were examined roentgenologically (the remaining investigations, including cardiac catheterization, were performed at other clinics).

In 53 of these 77 cases, the defect could be classified according to the foregoing criteria on the basis of the angiocardio-graphic features (see p. 450) and findings at operation (33 cases) or autopsy (4 cases). The distribution in the respective groups was as follows:

	No of Cases
A Common atrium .....	2
■ Foramen ovale defect.....	33
a) In the region of the fossa ovalis.....	31
b) In the region of the orifice of the inferior vena cava .....	2
C. Sinus venosus defect.....	6
D Ostium primum defect.....	12
a) Without regurgitation in the A-V valves .....	8
b) With regurgitation in the A-V valves ..	2
c) Uncertain regurgitation ....	2

In two of the 12 cases with an ostium primum defect, the atrioventricular valves were normal, as shown by autopsy in one and operation (on the open heart) in the other. A cleft mitral valve without regurgitation was observed in one case at operation (on the open heart) and in another at autopsy. In four cases in which operation was performed with the closed technique, no regurgitation was palpable, but this does not necessarily rule out the presence of slight malformation of the valves. Only in two patients not yet operated on were there physical signs of regurgitation.

A large preponderance of women has been found in other series (562). In our material, 43 patients were girls and 34 boys.

Complicating cardiac anomalies were present in nine cases, i.e., mitral stenosis (one case), mild coarctation of the aorta (one case), valvular pulmonary stenosis (six cases), and infundibular pulmonary stenosis (one case). Pulmonary stenosis could be demonstrated by angiocardiology, despite a pressure gradient of only 19

Karolinska Sjukhuset (366). In patients under 25 years of age, the working capacity was usually normal despite a large left to right shunt. Patients over 25 years old, on the contrary, had a low working capacity. Ten children aged 6 to 17 years had exercise tolerance tests, the working capacity was decreased in only one of them, although several had an extremely large shunt. Four patients with normal working capacity in the test were stated in the history to be markedly disabled by their heart disease. Subjective complaints often make their appearance, in fact, when the patients are informed of the presence of heart disease.

## PHYSICAL SIGNS

Atrial septal defect as an isolated malformation with a left to right shunt is characterized by signs of right ventricular dilatation, a systolic murmur over the pulmonary area, a split second sound and, if

An analysis of our 77 cases gave the following results:

**PALPATION OF THE PRECORDIUM**—Precordial heave was found in most cases. In all four cases with pulmonary hypertension it was conspicuous. In the others it was only faintly discernible or at most moderate. Roesler (562) has pointed out that the right ventricle may be displaced far to the left by a greatly enlarged right atrium. The right ventricular lift toward the thoracic wall is then palpated so far to the left that it may be difficult to distinguish from an increase in the breadth of the apex beat in left ventricular hypertrophy. The pulsations in the dilated pulmonary artery can sometimes be palpated (713). In severe cases, the peripheral artery pulse is small. Increased pressure in the right atrium may result in dilatation of the veins.

Reinhold and Nadas (554) have stated that the phlebogram is characteristic, with a marked v wave of approximately the same size as the m wave.

**SOUNDS AND MURMURS.**—In our cases, the first heart sound was normal. An early systolic pulmonary sound (417) could be demonstrated with certainty in only three cases, and in two of them there was associated pulmonary hypertension (see Fig. 389). In an additional three cases, one of them with pulmonary hypertension, the occurrence of this sound phenomenon was regarded as somewhat doubtful. Thus, the sound phenomenon in question does not seem to be a regular feature of those cases of dilatation of the pulmonary artery that are not combined with pulmonary hypertension (416, 417), except in mild valvular pulmonary stenosis. The question of why this systolic click is so often found in cases of idiopathic dilatation of the pulmonary artery with normal pressure conditions does not appear to have been finally answered.

Wide splitting of the second sound was a constant finding in all our cases with a moderate or large shunt without pulmonary hypertension. In the three cases with pulmonary hypertension, it was not possible to distinguish between the two components of the second sound (Fig. 389). In atrial

cardiographically, the interval between the aortic and pulmonary components varied from 0.04 to 0.08 sec. The intensity of both components was about the same.

The typical systolic murmur is another important sign. In all uncomplicated cases, it has a distinct maximum over the pulmonary area. It ranges from faint to moderately loud and is, as a rule, considerably fainter than in ventricular septal defect and pulmonary stenosis (417). It is therefore seldom accompanied by a thrill. It is early systolic in time.

Phonocardiographic studies have shown that the murmur exhibits great similarities to that which can be recorded in healthy children, in whom blood flow is increased during exercise. It is true that, during exercise, this takes place principally by means of an increase in the pulse rate, without any

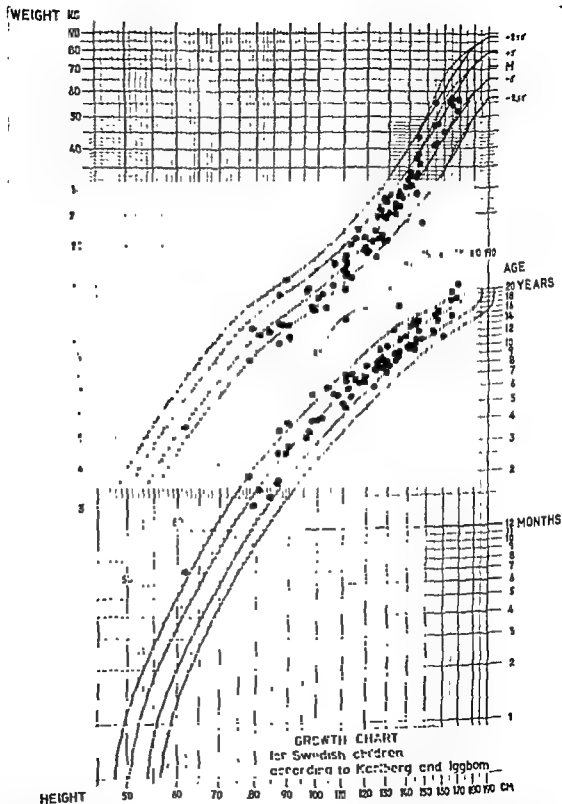

Fig. 385.—Physical development in 77 cases of atrial septal defect. Height and weight majority of patients are within normal limits, several are below norm, among them, patient with large shunt or pulmonary hypertension. (Relevant growth chart was kindly placed at disposal by Drs P Karlberg and S Iggbom [374, 375] )

Karolinska Sjukhuset (366). In patients

the contrary, had a low working capacity. Ten children aged 6 to 17 years had exercise tolerance tests, the working capacity was decreased in only one of them, although several had an extremely large shunt. Four patients with normal working capacity in the test were stated in the history to be markedly disabled by their heart disease. Subjective complaints often make their appearance, in fact, when the patients are informed of the presence of heart disease.

## PHYSICAL SIGNS

• Atrial septal defect as an isolated malformation with a left to right shunt is characterized by signs of right ventricular dilatation, a systolic murmur over the pulmonary area, a split second sound and, if the shunt is large, an apical diastolic murmur as well (38, 51, 75, 107, 202, 415, 416, 481, 554, 650, 713).

An analysis of our 77 cases gave the following results

**PALPATION OF THE PRECORDIUM**—Precordial heave was found in most cases. In all four cases with pulmonary hypertension it was conspicuous. In the others it was only faintly discernible or at most moderate. Roesler (562) has pointed out that the right ventricle may be displaced far to the left by a greatly enlarged right atrium. The right ventricular lift toward the thoracic wall is then palpated so far to the left that it may be difficult to distinguish from an increase in the breadth of the apex beat in left ventricular hypertrophy. The pulsations in the dilated pulmonary artery can sometimes be palpated (713). In severe cases, the peripheral artery pulse is small. Increased pressure in the right atrium may result in dilatation of the veins.

Reinhold and Nadas (554) have stated that the phlebogram is characteristic, with a marked v wave of approximately the same size as the a wave.

**SOUNDS AND MURMURS**—In our cases, the first heart sound was normal. An early systolic pulmonary sound (417) could be demonstrated with certainty in only three cases, and in two of them there was associated pulmonary hypertension (see Fig. 389). In an additional three cases, one of them with pulmonary hypertension, the occurrence of this sound phenomenon was regarded as somewhat doubtful. Thus, the sound phenomenon in question does not seem to be a regular feature of those cases of dilatation of the pulmonary artery that are not combined with pulmonary hypertension (416, 417), except in mild valvular pulmonary stenosis. The question of why this systolic click is so often found in cases of idiopathic dilatation of the pulmonary artery with normal pressure conditions does not appear to have been finally answered.

• Wide splitting of the second sound was a constant finding in all our cases with a moderate or large shunt without pulmonary hypertension. In the three cases with pulmonary hypertension, it was not possible to distinguish between the two components of the second sound (Fig. 389). (In atrial septal defect, splitting of the second sound seems to be dependent on the low resistance in the pulmonary circulation.) (365) Phonocardiographically, the interval between the aortic and pulmonary components varied from 0.01 to 0.08 sec. The intensity of both components was about the same.

• The typical systolic murmur is another important sign. In all uncomplicated cases, it has a distinct maximum over the pulmonary area. It ranges from faint to moderately loud and is, as a rule, considerably fainter than in ventricular septal defect and pulmonary stenosis (417). It is therefore seldom accompanied by a thrill. It is early systolic in time.

Phonocardiographic studies have shown that the murmur exhibits great similarities to that which can be recorded in healthy children, in whom blood flow is increased during exercise. It is true that, during exercise, this takes place principally by means of an increase in the pulse rate, without any



notable increase in the stroke volume. It nevertheless implies a more rapid flow through the pulmonary orifice, since ventricular systole is also shortened. Figures 386 and 388 show the phonocardiograms in five cases of atrial septal defect. They should be compared with the recordings in Figure 387, which are taken from Mannheimer and Paulin's investigations (467)

The ejection time of the right ventricle is not prolonged in atrial septal defect, even though the stroke volume may be more than three times the normal one (365). This implies that the velocity of flow through the pulmonary orifice is so great that an intense murmur may arise. It is nevertheless difficult to draw any definite conclusions regarding the volume of the

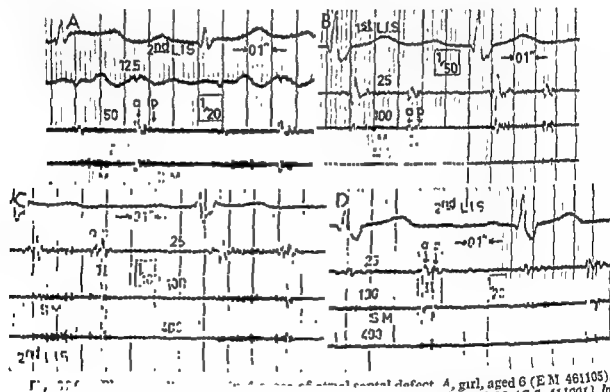

Fig. 386. Phonocardiograms in five cases of atrial septal defect. A, girl, aged 6 (EM 461105). B, girl, aged 10 (GS 411001). In C and D, the splitting of the 2nd sound is marked. The numbers denote degree of amplification, other figures denote standard frequencies of the filters. II a and b, aortic and pulmonary components of 2nd sound, DM, diastolic murmur, LIS, left interspace.

on the physiologic murmur at rest, after exercise, with a rise in the pulse rate, after inhalation of amyl nitrite, and on slowing of the pulse rate after administration of dihydroergotamine.

(We are able, partly on the basis of this experience, to share the view of Taussig (650) and of Blount *et al* (75) that the systolic murmur in atrial septal defect is not caused by the blood flow through the defect, but by "the increased blood flow through the pulmonary artery" (75). It has also been stated that the murmur is due to a "functional" or "relative" stenosis (51, 75)

flow from the intensity of the murmur. This is because a considerable role is played by the distance between pulmonary artery and thoracic wall (cf. Fig. 134, p. 148). It can be inferred from Figure 390 that the murmur may be louder in a healthy subject than in a patient with atrial septal defect. Particularly in an adult, the murmur may be faint despite a large shunt. A widely split second sound is a more constant sign. When there is coincident pulmonary stenosis, valvular or infundibular, the murmur has the same appearance as in these malformations (see p. 146).

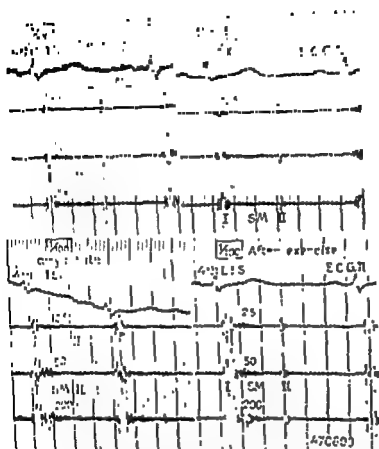

Fig 387.—Phonocardiograms of a healthy child. Boy, aged 6. Note the physiologic midsystolic murmur, it is best seen in the 200 frequency range at rest and after dihydroergotamine (HE). After both exercise and amyl nitrite, the systolic murmur becomes louder and protosystolic in time. Note also the decreased amplitude of the 2nd sound, due to hypotension, after inhalation of amyl nitrite. Boxed figures denote degree of amplification, other figures denote standard frequencies of the filters. I, 1st sound, LIS, left interspace, SM, systolic murmur. Figs 387 and 388, from Mannheim, E., in Levine, S Z [ed]. *Advances in Pediatrics* [Chicago: Year Book Publishers, Inc., 1955], Vol VII.)

A pansystolic murmur over the apex and in the left axilla, caused by mitral regurgitation, was heard in only two of our 12 cases classified as ostium primum defects.

During the first month of life, a murmur is seldom heard (139, 569). Since during fetal life the flow passes in the normal way

In 32 cases there was a short, low frequency mid-diastolic apical murmur, probably caused by the rapid flow through the tricuspid orifice in the beginning of the filling phase of the right ventricle. Auscultation and phonocardiography do not seem to afford the possibility of distinguishing



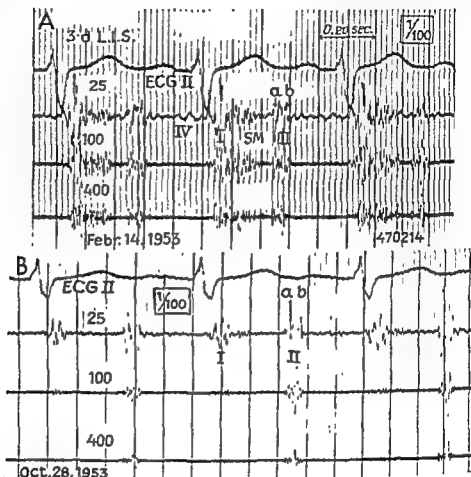

filters II a and b, aortic and pulmonary components of 2nd sound, L I S, left lower systolic murmur.

from right to left atrium, the right ventricle is of normal size at birth. Some time elapses before it becomes dilated and the stroke volume increases sufficiently to produce a systolic murmur.

✓A diastolic murmur was heard in five cases over the pulmonary area (Fig 386, A) and was interpreted as a sign of pulmonary incompetence (Graham Steell murmur)

between cases with and without mitral stenosis (75, 503). Figure 389 is a phonocardiogram of a case of Lutembacher's syndrome (verified at operation) and pulmonary hypertension. The loud systolic murmur, the accentuated but not definitely split second sound, the apical diastolic murmur, and the auricular sound gallop are the salient features.

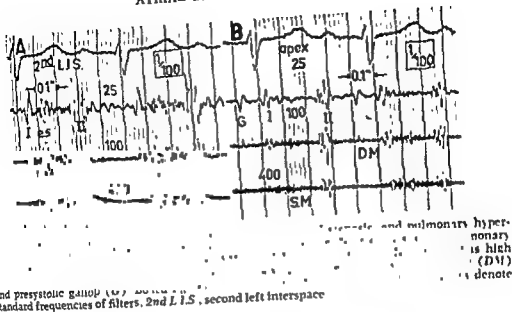

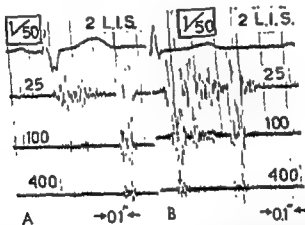

Fig 390.—Phonocardiograms A, in atrial septal defect Boy, aged 6 (C G 510526) The ram of pulmonary to systemic flow was 2 1 B, in a healthy boy, aged 10 (K A 450408) The physiologic systolic murmur may sometimes be louder than the systolic murmur in atrial septal defect Boxed figures denote degree of amplification, other figures denote standard frequencies of the filters, 2 L I S , second left interspace

To sum up it may be stated that physical examination and phonocardiography usually lead to a correct diagnosis in uncomplicated atrial septal defect. The characteristic findings are a fairly faint protosystolic murmur over the second left interspace, a split but not accentuated second sound, and frequently a diastolic murmur over the apex. In addition, there is sometimes a parasternal lift displaced to the left and, in

severe cases, a small peripheral artery pulse.

When the malformation is complicated by pulmonary stenosis, the murmur is louder. If pulmonary hypertension supervenes, the second sound is accentuated and not definitely split. In these cases, an early systolic pulmonary sound is usually heard and recorded.

A pansystolic murmur over the apex and in the left axilla, caused by mitral regurgitation, was heard in only two of our 12 cases classified as ostium primum defects.

During the first month of life, a murmur is seldom heard (139, 569). Since during fetal life the flow passes in the normal way

In 32 cases there was a short, low-frequency mid-diastolic apical murmur, probably caused by the rapid flow through the tricuspid orifice in the beginning of the filling phase of the right ventricle. Auscultation and phonocardiography do not seem to afford the possibility of distinguishing

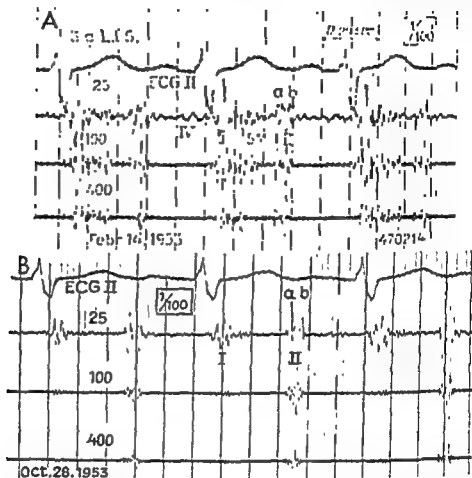

Fig 388.—Phonocardiograms in atrial septal defect. Boy, aged 6 (S P. 470214). A, preoperative, and B, postoperative examination. Note the fairly loud systolic murmur and split 2nd sound. After operation, the murmur has disappeared and splitting of the 2nd sound is far less marked. Boxed figures denote degree of amplification, other figures denote standard frequencies of the filters II a and b, aortic and pulmonary components of 2nd sound, LIS, left interspace, SM, systolic murmur

from right to left atrium, the right ventricle is of normal size at birth. Some time elapses before it becomes dilated and the stroke volume increases sufficiently to produce a systolic murmur

✓A diastolic murmur was heard in five cases over the pulmonary area (Fig 386, A) and was interpreted as a sign of pulmonary incompetence (Graham Steell murmur)

between cases with and without mitral stenosis (75, 503). Figure 389 is a phonocardiogram of a case of Lutembacher's syndrome (verified at operation) and pulmonary hypertension. The loud systolic murmur, the accentuated but not definitely split second sound, the apical diastolic murmur, and the auricular sound gallop are the salient features.

us defect with partial anomalous  
us return and no other malformations.  
diagnosis was confirmed at operation.  
other patients had an ostium primum  
ct, one with mitral regurgitation and  
without. On the other hand, left axis  
ation was lacking in five patients with  
ostium primum defect, in one with  
sical signs of mitral regurgitation. The  
agnosis could be verified at operation in  
e of these five cases.  
thus it is not possible by electrocardiogr-

and Bedford, Papp, and Parkinson (51).  
Healey *et al.* (322) analyzed the correla-  
tion between the roentgenologic features  
and the changes in the hemodynamics in  
12 cases of this cardiac anomaly.

The roentgenologic appearance is char-  
acterized by:

.....

tricle.

A narrow aorta

Absence of dilatation of the left atrium.

Fig 392—Atrial septal defect. Boy, aged 6 (S P 470214), see Figure 419. Considerable en-  
largement of  
wall, norma  
of pulmona  
ment of left

raphy to distinguish with certainty between  
an ostium primum defect and other types  
of atrial septal defect or between cases with  
and without mitral regurgitation. However,  
if left axis deviation is present, the exist-  
ence of an ostium primum defect is highly  
probable.

## ROENTGENOLOGIC EXAMINATION

Accounts of the main roentgenologic  
findings in atrial septal defect have been  
given by Assmann (25), Roesler (562, 563)

A roentgenologic examination was made  
in 91-77 children and adolescents and 17  
adults (see p 416).

Dilatation of the main trunk of the pul-  
monary artery and of its central and pe-  
ripheral branches (Fig 392) was the most  
constant feature and was present in every  
case. The pulsations in the main trunk and  
its central branches were often large, as an  
indication of raised pulse pressure. Aneu-  
rysmal dilatation of the pulmonary artery,  
which has been observed in adults, was not  
seen in any of the children. When there was

## ELECTROCARDIOGRAPHY

The electrocardiographic changes in atrial septal defect are confined to the right side of the heart. The left to right shunt places an increased burden on the right atrium and ventricle, which become dilated (diastolic overloading of right ventricle [126]) and, to some extent, hypertrophied. When there is associated pulmonary stenosis or pulmonary hypertension, the hypertrophy becomes more conspicuous whereas the dilatation is inappreciable since, with increasing right ventricular hypertrophy,

between the degree of electrocardiographic changes and the pressure in the right ventricle, in conformity with the findings of other workers (604).

In some series, prolongation of the PR interval was recorded in up to 25 per cent of the cases (502, 616), but in our series it was recorded in only eight cases. One patient had a congenital complete A-V block. Tall, peaked P waves in  $V_1$ , often observed in severe pulmonary stenosis as a result of right atrial hypertrophy, are not as common in atrial septal defect when there is chiefly dilatation of the atrium. Slight P wave

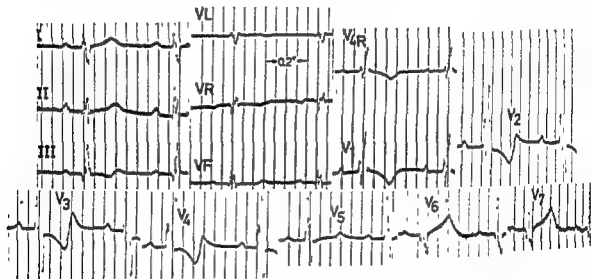

Fig. 391.—Electrocardiogram in atrial septal defect. Boy, aged 14 (E II 400219). Incomplete right bundle-branch block, normal pressure in pulmonary artery, large left to right interatrial shunt

the left to right shunt becomes smaller (see p. 442). Dilatation of the right ventricle results in a prolonged activation time. Incomplete right bundle-branch block, sometimes combined with right ventricular hypertrophy, is the most characteristic electrocardiographic finding in atrial septal defect (38, 673).

In our series only four patients had a normal electrocardiogram. An incomplete right bundle-branch block (Fig 391) was present in 58 cases, and a complete right bundle-branch block, in three. Marked right ventricular hypertrophy was present in 13 cases and slight right ventricular hypertrophy in 31. No definite correlation existed

anomalies were, however, seen in 15 cases. Auricular flutter was present in two cases and was regularized by digitalis.

Left axis deviation in combination with incomplete right bundle-branch block, and sometimes signs of left ventricular hypertrophy, has been described as characteristic of ostium primum defects (69, 564, 656), even if these features are not constant (52). According to some authors, they are typical only of cases combined with mitral regurgitation (81, 502). In the frontal plane, the QRS loop rotates counterclockwise.

Left axis deviation was present in eight of our patients. One of them had a sinus

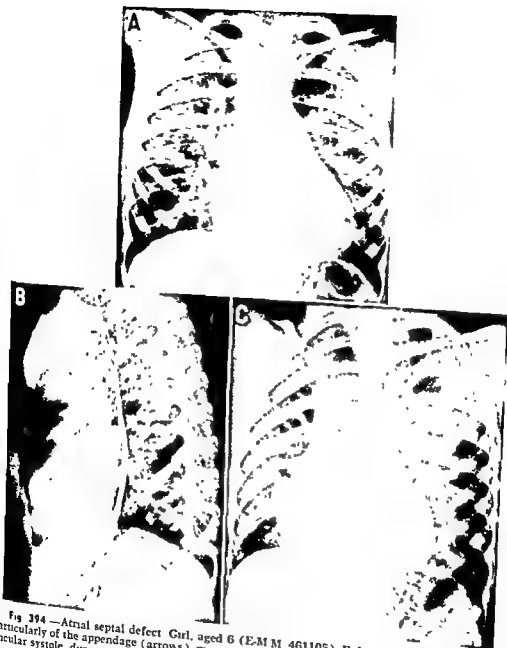

Fig 394 — Atrial septal defect. Girl, aged 6 (E-M M 461105) Enlargement of right atrium, particularly of the appendage (arrows), most conspicuous in the left oblique projection. A, ven-tricular systole, during which the atrial enlargement is accentuated.



associated pulmonary hypertension, the vessels had the same appearance as in uncomplicated atrial septal defect (Fig. 393).

The enlargement of the right atrium caused by the increased blood flow is a typical feature of atrial septal defect, but it may be difficult to establish roentgenologically. In the opinion of Bedford *et al.* (51), this is to be ascribed to the displacement of the tricuspid orifice to the left, which Roesler (562) has said to be a characteristic

oblique projection. The selective dilatation of the auricular appendage and of the part anterior to the crista supraterrimalis, is presumably due to the greater distensibility of the structure in this part of the atrium. Anatomically, the posterior wall bears a greater resemblance to the left atrium, which is known to be less distensible than the right. Distinct dilatation of the posterior part of the right atrium as well was present in only two of our cases. III

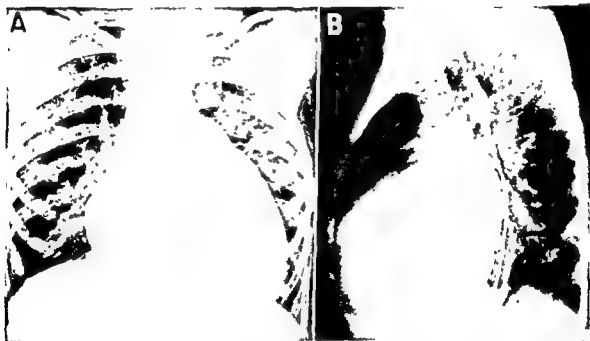

Fig. 393 Atrial septal defect. Boy, aged 7 (C.H. 461121) see Figure 378, J and K. Large left to right shunt. greatly enlarged thoracic infundibulum. Considerably increased vascularity both centrally and peripherally, enlargement of right atrium, but not of left, aorta narrow

finding at autopsy. In our series, which consisted for the greater part of children, the atrial enlargement was seldom a dominant feature on the roentgenogram. The dilatation involves both the appendage and the anterior and lateral parts of the atrium, it is seen as a prolongation and sometimes as a bulging of the right cardiac outline (Fig. 394). The auricular appendage may be prominent. If the heart is shifted to the left, the right cardiac outline may have the normal appearance (Fig. 395) and the atrial enlargement can be visualized only in the

both, there were an extremely large shunt and pulmonary hypertension, and in one of them a complete A-V block was superadded. These observations confirm Schewel's findings (583) with respect to the development of dilatation of the right atrium.

Enlargement of the right ventricle was marked in most cases. It was lacking in all cases with a small shunt and inappreciable or no increase in heart volume, and was difficult to evaluate in some cases with a relatively large shunt. The enlargement is

due to dilatation, which involves both the inflow and the outflow tract. On the roentgenogram, it is seen as an increase in contiguity of the ventricle to the thoracic wall (Fig. 392). The dilatation of the infundibulum is visualized best in the lateral projection. Dilatation of the right ventricle, which is usually associated with slight shifting of the heart to the left, is often considerable. The right ventricle usually forms the apex. In most cases, the apex merges with the dome of the diaphragm. The apex, however, may be slightly lifted and curved, without being upturned. An upturned apex was observed in only three of our cases. The borderline between the right and the left ventricle may be marked by a notch at the apex (Fig. 396). In our series, this notch was not seen as often as in ventricular septal defect.

Marked curvature of the anterior wall of the right ventricle is not one of the features of uncomplicated atrial septal defect. This change in the outline is usually seen in hypertrophy of the actual wall musculature. In our cases of atrial septal defect, it was observed only when there was a complicating rise in pressure in the ventricle, irrespective of whether it was caused by pulmonary hypertension or by pulmonary stenosis.

In atrial septal defect, the aorta is narrow, depending on the reduced flow in the systemic circulation. In one-fourth of our cases it was, however, of the normal width. Irrespective of the size of the aortic arch, the segment outlined against the lung is smaller than its actual extent, owing to the dilatation of the pulmonary artery. The bulge made by the aortic arch in the esophagus is shallow. In the oblique projection, the narrow ascending aorta cannot always be visualized without overlapping of the greatly dilated vessels around the hilum.

The superior vena cava is generally poorly visualized, and in the frontal projection the right mediastinal outline often coincides with the paravertebral outline (Fig. 392). This effect is caused by the decreased flow through the aorta and the

vena cava and by the typical shifting of the heart to the left.

Although the blood volume in the pulmonary circulation is increased with an atrial septal defect, the left atrium is not enlarged. This applies even when the shunt is large and has been observed by other authors (401). The absence of left atrial enlargement in the presence of a left to right shunt is crucial to the diagnosis and indicates that the shunt takes place above the atrioventricular plane. This feature, which in our experience is characteristic of both ostium primum and secundum defects, facilitates a differential diagnosis on roentgenologic examination from ventricular septal defect and patent ductus arteriosus. Moderate or inappreciable backward bulging of the atrium was seen in only six of our cases of atrial septal defect.

In our series, the heart volume was almost consistently increased, in several cases to more than twice the normal volume. The largest hearts were observed in the presence of a septum primum defect. However, in the majority of these cases, enlargement was of the same degree as in the septum secundum defects. Only in six cases with an extremely small shunt was it normal. The successive enlargement of the heart during the first year of life in one of our cases is illustrated in Figure 397.

*Atrial septal defect complicated by raised pressure in the right ventricle.*—In 10 of these cases (six children and three adults) valvular pulmonary stenosis or infundibular stenosis (one case) was present. In eight of them there was increased curvature of the anterior surface of the heart, indicating hypertrophy of the right ventricle (Fig. 398). In other respects, the roentgenologic appearance was the same as in uncomplicated atrial septal defect. In the other two cases, all the features were identical. The roentgenologic appearance and autopsy findings in a case of atrial septal defect with complicating mild infundibular stenosis are shown in Figure 399.

*In cases with pulmonary hypertension and increased*



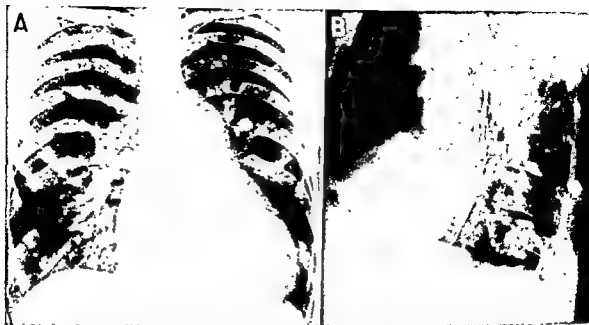

**Fig. 395.**—Atrial septal defect. Man, aged 35 (W.M. 160106). The heart is shifted to the left. Enlargement of the atrium is difficult to judge in the frontal view. There is considerable dilatation of the main trunk of the pulmonary artery, and both the aorta and superior vena cava are narrow.



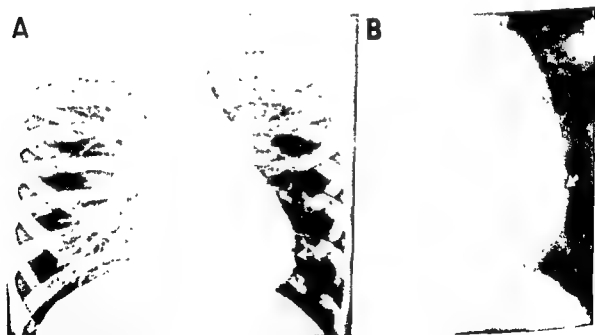

**Fig. 396.**—Atrial septal defect. Boy, aged 11 (B.O. 430820). Borderline between right and left ventricles is seen as a shallow notch (arrows).



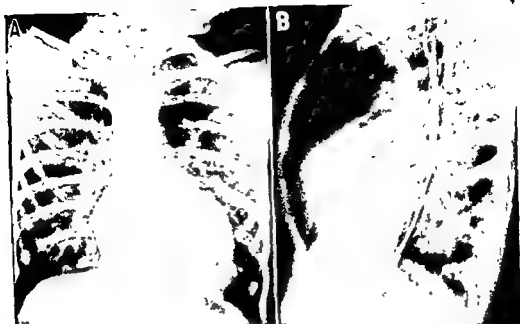

Fig 398 — Atrial septal defect and valvular pulmonary stenosis. Girl, aged 4 (H N 480622). Right ventricle large and hypertrophic, with bulging of anterior surface, increased vascularity of lungs both centrally and peripherally, enlargement of right atrium, aorta and superior vena cava narrow.

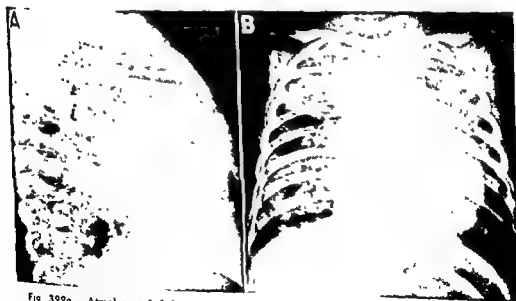

Fig 399a — Atrial septal defect and valvular pulmonary stenosis. Boy, aged 5 months (S G-V 530830). great increase in vascularity of lung of pulmonary artery.



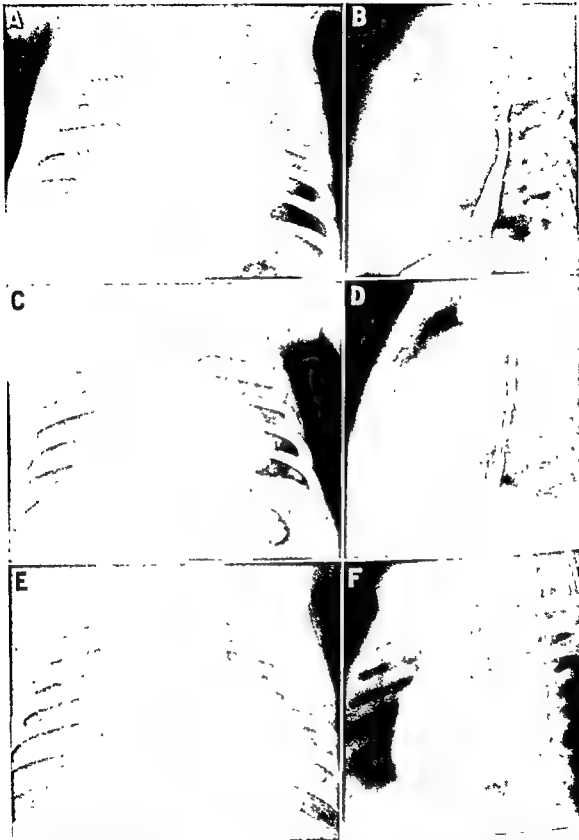

**Fig. 397.**—Atrial septal defect Boy (A T 520827) Size and configuration of the heart during infancy A and B, at 6 weeks of age, no increase in heart volume, outline normal C and D, at 3 months, slight enlargement of heart E and F, at 7 months, outline typical of atrial septal defect, moderate enlargement of heart, increased vascularity of lungs. Enlargement of right atrium difficult to determine



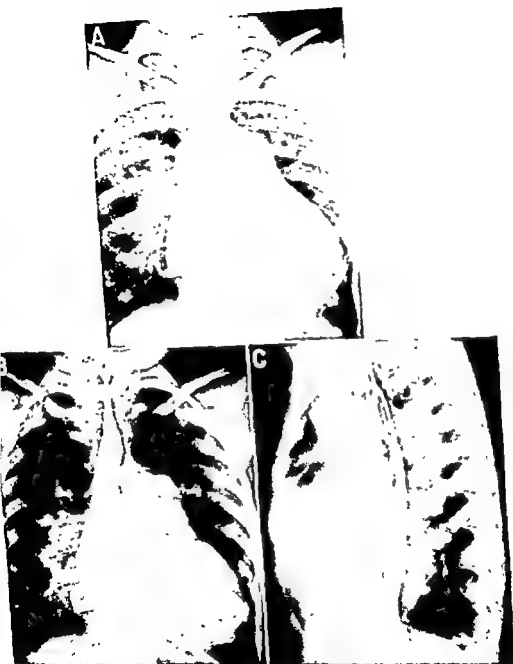

Fig 400 —Atrial septal defect and mitral stenosis (Lutembacher's syndrome) Girl, aged 7 (R.J. 461030) As in uncomplicated atrial septal defect with a large left to right shunt, there are enlargement of the right ventricle and atrium, dilatation of the pulmonary artery, and greatly increased vascularity of the lungs, both centrally and peripherally. No enlargement of the left atrium. Narrow aorta. Pulmonary hypertension. Anterior surface of the right ventricle is slightly bulging.



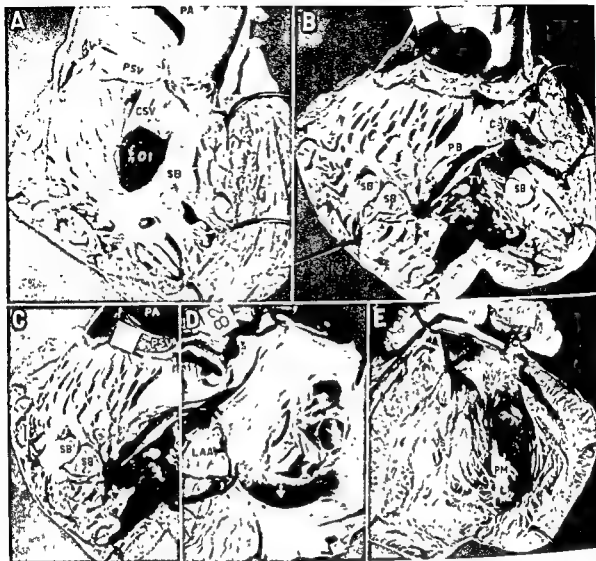

Fig 399b.—Same case as in Figure 399a. Great over-resorption of septum primum and

are somewhat short and thick. Hypertrophy of trabeculae in the right ventricle, hypertrophy of the actual wall muscles. Appearance of left ventricle (E) is normal, apart from extensive network of trabeculae (see Fig 59, p. 58). White arrow in D points to mitral orifice. CSV, crista supraventricularis, I, infundibulum, LAA, left auricular appendage, MV, mitral valve, OI, ostium infundibuli, PA, pulmonary artery, PB, parietal band, PM, papillary muscle, PSV, pulmonary semilunar valve, TV, tricuspid valve, VS, ventricular septum.

right ventricle also presented the change in shape characteristic of hypertrophy. Both the main trunk of the pulmonary artery and its central and peripheral branches were dilated. The left atrium was not enlarged (Fig. 393).

An examination was made in one case of coincident mitral stenosis (Lutembacher's syndrome), disclosed at autopsy. The roent-

genogram and the fluoroscopic findings were typical of atrial septal defect. None of the features gave direct reason to assume the presence of mitral stenosis. The left atrium was not dilated. The aorta was extremely narrow, whereas the pulmonary artery exhibited considerable dilatation (Fig 400).

Complicating aortic stenosis was present



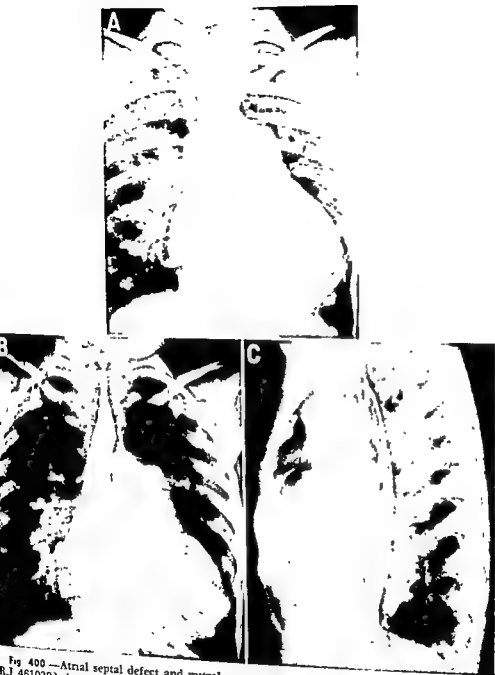

Fig. 400 — Atrial septal defect and pulmonary hypertension (R.J. 461030) A. Frontal view showing enlargement of pulmonary artery and increased vascularity. B. Frontal view showing enlargement of pulmonary artery and increased vascularity. C. Lateral view showing enlargement of pulmonary artery and increased vascularity.



in one case and could not be diagnosed roentgenologically.

The roentgenologic appearance in uncomplicated atrial septal defect is typical but not specific. The same roentgenologic features are present when there is a pulmonary vein with an aberrant opening into the right atrium, and a distinction between these two conditions can be made only by means of special investigations (see p. 444). With complete anomalous venous return the right atrium is, however, usually greatly

atrial septal defect is complicated by raised ventricular pressure, the appearance is in several respects similar to that in ventricular septal defect with a mixed shunt.

No conclusive evidence has been brought forward of the possibility of diagnosing a coincident mitral stenosis by means of roentgenologic examination. Both an aneurysmal dilatation of the pulmonary artery and an exceedingly narrow aorta may be found in uncomplicated atrial septal defect as well. If an enlarged left atrium is pres-

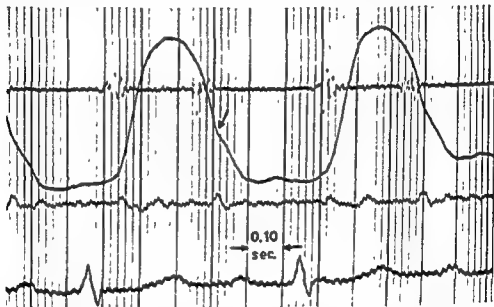

Fig. 401.—Electrokymogram of pulmonary artery in atrial septal defect. Girl, aged 7 (B.L. 460110) PCG over apex. Frequency channel, 20 cps. Time marking, 0.10 sec between thick lines. Onset of rise is rounded. Gradient of upswing is normal. Incisura (arrow) is poorly defined, since the dicrotic wave is absent. Pressure: in RV 35/4 mm Hg, PA 33/4.

dilated and the heart is grossly enlarged. In the majority of cases, it is not difficult to distinguish between a ventricular and an atrial septal defect. When the latter is uncomplicated, dilatation of the left atrium is seldom found, whereas this is the rule in a ventricular septal defect with a left to right shunt. In atrial septal defect, the roentgenogram shows dilatation of the enlarged right ventricle; in ventricular septal defect, the curvature of its anterior surface caused by the hypertrophy is more conspicuous. The aorta is fairly often narrow in ventricular septal defect as well, and this feature is of very limited value as far as a differential diagnosis is concerned. When

ent, this is rather an argument against Lutembacher's syndrome, provided there is no heart failure.

### ELECTROKYMOGRAPHY

The electrokymograms recorded over the pulmonary artery in atrial septal defect with a left to right shunt often show typical alterations. The tracings from the aorta, atria, and ventricles, on the contrary, usually show no distortion.

Electrokymograms were recorded in 30 cases, neither right ventricular failure nor pulmonary hypertension was present in any of them. An incomplete right bundle-

branch block was present in 29 cases and a complete block in one

Abnormal tracings from the pulmonary artery are demonstrated in Figures 401-405. The characteristic features were the

sound (Fig 401). The slope of the upstroke was normal, and the rise occurred at a normal interval after Q-R. The onset was sometimes round and therefore not always exactly identifiable

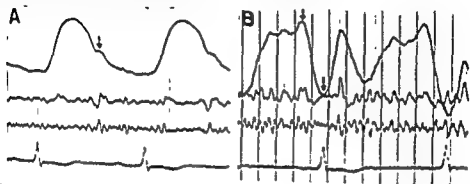

Fig 402 —

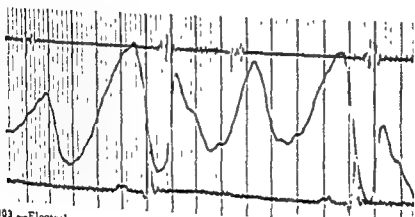

Fig 403 —

broad and strikingly round summit and the late transit into the diastolic phase. The positions of the incisura and the dicrotic wave on the descending limb varied, but they were never high up. The dicrotic wave was usually low. The incisura coincided with the pulmonary component of the second

... impediment to atrial emptying

Tracings with this appearance were recorded in 11 of the 27 cases in which there was no associated pulmonary stenosis. In the remaining 16 they were normal. The alterations described in the electrokymogram of the pulmonary artery presumably imply that, during the prolonged reduced



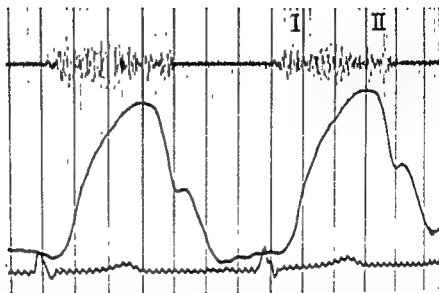

**Fig. 404.**—Electrokymogram of pulmonary artery in atrial septal defect. Boy, aged 11 (B O 430820). PCG over pulmonary area, I, 1st sound, II, 2nd sound, split. In comparison with preceding cases, the appearance of the electrokymogram is somewhat modified, as maximal dilatation of the pulmonary artery occurs at the end of systole. Protodiastolic phase, 0.06 sec. Dicrotic wave is low. Incisura coincides with the second component of the 2nd pulmonary sound. Pressure: in RV 35/2 mm Hg, PA 35/7.



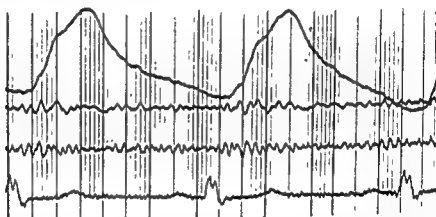

**Fig. 405.**—Electrokymogram of pulmonary artery in atrial septal defect. Man, aged 37 (O M 160106). Complete right bundle-branch block. Frequency channels, 10 and 20 cps. Appearance of this electrokymogram differs from the others. An inflection is present in the prolonged upstroke. Protodiastolic phase cannot be defined, and incisura and dicrotic wave are reduced. Pressure in RV 21/0 mm Hg, PA 20/12. Extremely large left to right shunt.

ejection, this artery sustains its distention and that its collapse during diastole occurs more continuously than normally, without any marked rebound on closure of the valve. This is probably caused by the increased stroke volume in the right ventricle and the decreased resistance in the pulmonary circulation, with a resulting rise in the

pulse pressure. There was, however, no simple correlation with the findings in the electrokymogram, since normal tracings were sometimes recorded in cases with a greatly increased flow and raised pulse pressure.

With associated pulmonary stenosis, electrokymographic alterations typical of valv-

lar stenosis were found in two of three cases.

Abnormal electrokymograms from the right atrium were recorded in four cases (Figs 335 and 403). Their appearance was that in the presence of an impediment to atrial emptying. Odman (516) recorded such abnormal tracings over the right atrium in the majority of his series of 32 patients, chiefly adults, with atrial septal defect. This is probably to be ascribed to the fact that hemodynamic changes were more advanced than in our series.

In the tracings from the ventricles, the diastolic limb showed such large variations in the individual cases that no conclusions regarding the filling conditions in these chambers are warranted on the basis of its shape.

# CARDIAC CATHETERIZATION

The clinical features had long given reason for suspicion that the blood is shunted from left to right through the atrial septal defect (562). With the introduction of cardiac catheterization, it became possible to confirm this supposition (85, 189).

## INTERATRIAL PRESSURE RELATIONS —

Pressure recordings from both the right and the left atrium were made for the first time by Courmand *et al* (165) in three cases of atrial septal defect in children. In one of these cases, however, there was coincident pulmonary stenosis, with a systolic pressure of 59 mm Hg in the right ventricle. The right ventricular pressure was also raised in the other two cases. The mean pressure in the left atrium was 1.6 to 4 mm Hg.

... atrial systole (the *a* wave) was more marked in the left atrium. (b) A positive notch, corresponding to the beginning of ventricular systole, was present in the right atrial curve. It was lacking in the left. (c) The fall in pressure associated with the displacement of the atrioventricular plane toward the apex during ventricular systole was less marked in the right atrium than in

the left. (d) The rise in pressure during the ventricular ejection phase was considerably greater in the left atrium. (e) The fall in pressure during the phase of rapid ventricular filling was more marked in the left atrium. The pressure in the left atrium was higher during the whole of the cardiac cycle, with the exception of a short period corresponding to point (c). This was stated to be dependent on the fact that upward and downward movement of the ventricular base was more marked on the left side, a fact pointed out earlier by Wiggers. For this reason, a right to left shunt could also arise. Soulié (620) stated that the pressure in the right atrium attained a maximum more rapidly during ventricular systole, with a right to left shunt as a result. Calazel *et al* (127) found that, with an uncomplicated atrial septal defect, the left atrial pressure exceeded the right during most of the cardiac cycle. The right atrial pressure was higher only at the beginning of auricular filling. In these cases, a small right to left shunt was present in addition to the dominant left to right shunt; it was considered to be caused by the reversal in the pressure gradient at the beginning of auricular filling.

Pressure recordings from the left and right atria have seldom been made in healthy subjects. We had the opportunity of making such a recording in a 6-year-old boy (UW 470212), he had never shown any symptoms of heart disease, and the electrocardiogram and roentgenologic appearance of the heart were normal. He was admitted to our clinic on account of a systolic murmur, which we nevertheless interpreted as a physiologic murmur. Cardiac catheterization showed normal pressure in the right ventricle and pulmonary artery and no shunts. The catheter passed through a patent foramen ovale. The pressure recordings from the atria (Fig. 406, A) exhibited, on the whole, the same features as those described by Courmand *et al* (165).



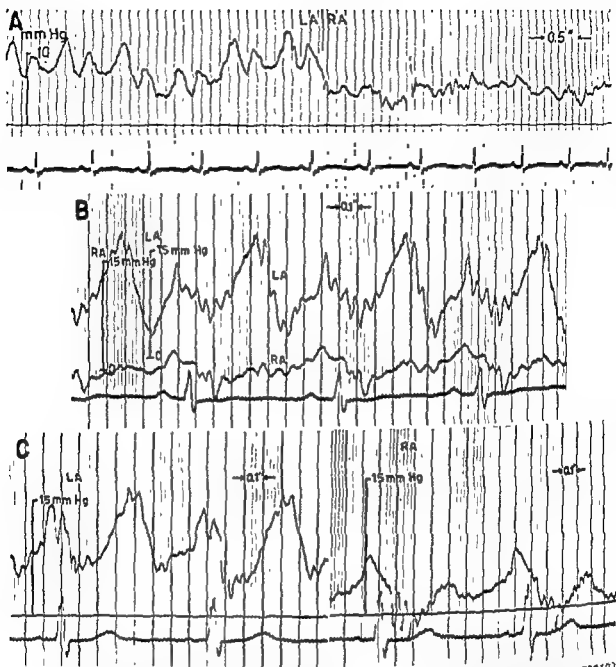

**Fig. 406.**—Pressure recordings from right and left atria. **A**, healthy boy, aged 11 (U W. 470212) with a physiologic, systolic murmur. Withdrawal curve on passage of catheter from the left to the right atrium through a patent foramen ovale. **B**, girl, aged 7 (B O. 461003). Simultaneous recording with one catheter in each atrium. Extremely small patent ductus arteriosus, normal pressure in right ventricle, patent foramen ovale. **C**, boy, aged 7 (B ■ 460607). Coarctation of aorta and patent foramen ovale.

sponding to the movement of the ventricle downward toward the apex was almost equally marked in both atria. (3) Pressure in the left atrium was higher than in the right during the whole cardiac cycle. The greatest difference in pressure was recorded slightly before the opening of the atrioventricular valves, and the next greatest during atrial systole. The respiratory variations in the pressure were more conspicuous in the left atrium, as had been shown earlier in the dog by Brecher and Opdyke (89).

Pressure recordings from both atria were made simultaneously with two catheters in

tation of the aorta with a patent foramen ovale (a 7-year-old boy, B.S. 460607). The blood pressure in the upper half of the body was slightly raised (140/90 mm Hg), and there was only slight enlargement of the left atrium and left ventricle. The atrial pressure curves did not differ from those in the normal case.

In atrial septal defect, the pressure remains higher in the left atrium than in the right (288, 441), but some interatrial equilibration of the pressure takes place. If the defect is extremely large, the same pressure is recorded in all four chambers of the

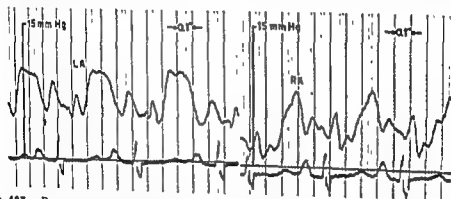

Fig. 407.—Pressure recordings from right and left atria in large, uncomplicated atrial septal defect. Girl, aged 8 (B.L. 460110). Pressure curves are fairly similar. Right atrium has an abnormally high *a* wave.

one case in which the catheter passed through a patent foramen ovale, no interatrial shunt was present and pressure in both ventricles was normal (Fig. 406, B). The patient was a 7-year-old girl (B.O. 461003) with a small patent ductus. The shunt was extremely small (0.9 volume per cent difference between the right ventricle and the pulmonary artery). There was good reason to suppose that this small shunt would have little influence on the pressure in the left atrium. The pressure curve was, in fact, similar to that in the normal case. The most salient difference between the pressure curves was the *a* wave in the right atrium.

In the left atrium the *a* wave was higher (Figure 406, C), shows the recordings from both atria in a case of uncomplicated coar-

ctation of the aorta during the end of diastole (187). Figure 407 shows the pressure recording from both atria in a patient who had an uncomplicated but large atrial septal defect, verified at operation. When the defect is small, the course of the pressure in the right atrium remains at normal levels (Fig. 408).

The normal interatrial pressure relation may be entirely altered when there are malformations of the atrioventricular valves (see p. 731) or in conditions which cause increased right ventricular pressure. The atrial pressure in pulmonary stenosis has been discussed on page 186, and Figure 182 shows the pressure recordings from both atria in a case of severe pulmonary stenosis. The tall *a* wave in the right atrium is considerably higher than the *a* wave in the left atrium, whereas the *v* wave remains higher in the latter. The same change in atrial

pressure is found in right ventricular hypertrophy caused by a large ventricular septal defect and great resistance in the pulmonary circulation. Figure 409 shows simultaneous pressure recordings from both atria in such a case (15-year-old girl, G.G. 390314); the resistance in the pulmonary circulation was so great that a right to left interventricular shunt had developed, and the left to right shunt was extremely small. The catheter had passed through a patent, non-functioning foramen ovale. The pressure was almost identical in the two atria. In this case, the blood flow was greater

This is because of the greater distensibility of the right atrium. In the left atrium, which is less distensible, the *v* wave is higher. With the opening of the mitral valve, an unusually rapid fall in pressure occurs in the left atrium and the *a* wave is low. Both of these features indicate low resistance to the flow to the left ventricle, which has become more thin-walled and distensible. The respiratory variations are more marked in the left atrium (see p. 439). The interatrial shunt passed alternately in both directions, largely due to the respiration. Since the ductus arteriosus was

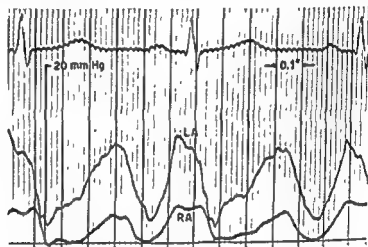

Fig. 408.—Simultaneous pressure recordings from both atria in a case of small atrial septal defect. Girl, aged 8 (G.H. 460502). Pressure in the right atrium is the same as in normal subjects

through the right atrium than through the left.

In this connection, it is of interest to consider the change in the atrial pressure when the pressure in the two ventricles is reversed. We performed cardiac catheterization in one case of transposition of the great vessels with an atrial septal defect and an intact ventricular septum. Pressure tracings were obtained from both atria and both ventricles. Systolic pressure was 19 mm Hg in the left ventricle and 78 mm in the right. Figure 694 (p. 788) shows the pressure recordings from the atria. It is seen that the *a* wave in the right atrium is high, as an expression of the increased pressure required to fill the hypertrophied right ventricle. The *v* wave, in contrast, is not abnormally high, despite the large flow

not patent (verified on angiocardiography) the mixed shunt was essential for life.

In uncomplicated atrial septal defect, we have consistently found higher pressure in the left atrium throughout the cardiac cycle. Our series, however, consisted exclusively of children, and none of them had heart failure at the time when catheterization was performed. In cases with pulmonary hypertension, especially when right ventricular failure develops, the atrial pressure changes and a right to left shunt can be demonstrated (152, 187, 351, 451, 642).

Selzer and Lewis (594) assembled the cases of atrial septal defect with chronic cyanosis reported in the literature. Cardiac catheterization was not, however, performed in these cases. As in a later publication by Selzer (590), it is stressed that a





er injection of dye, Swan *et al.* (637, 641, 642) were able to demonstrate a small right to left shunt causing no significant decrease in arterial oxygen saturation. As a rule, the shunt was most easily recorded on injection of dye into the inferior vena cava, but in high-lying defects combined with anomalous connection of right pulmonary veins to superior vena cava, the shunt was best recorded by injection into the superior vena cava. A right to left shunt demonstrable by gas analysis was, however, found in only one case with high right ventricular pressure.

The results of angiocardiographic examinations have also been brought forward as evidence of a mixed shunt in atrial septal defect. Lind and Wegelius (438) demonstrated passage of the contrast medium from the right to the left atrium when the injection was made into the inferior vena cava. It is not evident from their publication whether the patients in question had an uncomplicated atrial septal defect or whether there was coincident right ventricular hypertrophy or tricuspid valve disease. Pulmonary stenosis was present in two of the cases in which Friedlich *et al.* (264) demonstrated a right to left shunt on angiocardiography. In two cases of uncomplicated atrial septal defect we injected the contrast medium into the inferior vena cava, but were unable to observe any passage of the contrast medium from the right to the left atrium, we therefore abandoned this method (see p. 450).

In atrial septal defect, a decrease in the arterial oxygen saturation is not proof of a right to left shunt. When there is an extremely large left to right shunt, there is sometimes reduced oxygenation of the blood in the lungs. Many writers have repudiated this possibility, whereas others have found evidence in support of it. This question has been discussed on page 372, in connection with ventricular septal defect. Wood (714) found decreased oxygen saturation in samples from the pulmonary veins in some cases of atrial septal defect and stated that the rapid rate of flow through the capillaries of the lungs might be respon-

sible. In 64 of our cases the catheter passed through the defect, and in four of them the pulmonary venous samples were unsaturated; the figures were 86, 87, 90, and 88 per cent, respectively.

To sum up, it may be stated that the occurrence of a left to right shunt in atrial septal defect is unquestionable. Some authors (127, 590, 637) have found that a right to left shunt may be present in addition. Our experience with a series of children is that a right to left shunt of sufficient size to be demonstrable by gas analysis is lacking in the uncomplicated cases.

Little (440) has shown in experiments on dogs that the distensibility of the right atrium is considerably greater than that of the left. The anatomy of the two atria indicates that this also applies in man (see p. 75). Hull (351) pointed out that the inflow to the left ventricle offers greater resistance than the inflow to the right. This is because the left ventricle has a thicker wall, the mitral orifice is smaller than the tricuspid orifice, and the inflow tract of the left ventricle is narrower and more elongated than that of the right. Dow and Dexter (205) and McCord *et al.* (451) have stressed that the pressure-volume relationship of the right ventricle is decisive for the direction of the flow. The thin-walled right ventricle is more distensible and can undergo a greater increase in volume than the left, with a corresponding diastolic pressure. If the defect is very large, functionally a common atrium, the same pressure is obtained during end-diastole in both atria and both ventricles (187), but the diastolic volume is then considerably greater in the right ventricle than in the left. This relationship is altered in right ventricular hypertrophy.

The blood flow through the defect is dependent on the size of the defect and the pressure difference between the left and right atrium. Although this pressure difference is small, it is nevertheless present in both systole and diastole, and the shunt may therefore be considerable. The defect must, however, be at least 1 cm in diameter

an adult for any significant shunt to be.

**PULMONARY CAPILLARY ARTERIAL PULSE (PCA PRESSURE).**—Wood (713) emphasized that if the catheter is advanced so far into a pulmonary vein that the vessel is blocked, the arterial pulse curve may resemble a pressure curve from a pulmonary artery. Weissel et al. (692, 3) gave a more detailed description of this phenomenon. They found, in a series of 12 cases, that PCA pressure did not exceed 33 mm Hg even when pressure in the pulmonary artery was considerably raised. The pressure is damped in the small arteries, which are consistently narrowed.

The PCA pressure was recorded in 60 of 100 cases of atrial septal defect, and in all except four the pulmonary artery pressure was also recorded. Tracings of the PCA pressure were made in an additional 67 patients with various kinds of heart disease. Among them were patients with normal pressure in the pulmonary artery, with pulmonary hypertension and with pulmonary stenosis; the pulmonary artery pressure was recorded in 59 of them. Good agreement was found between the pulmonary artery pressure and the PCA pressure (Figs 410 and 411). In 14 cases, marked pulmonary hypertension was present. The PCA pressure was damped (Fig 412) in these cases, and the highest mean pressure recorded was 40 mm Hg.

Wood (714) obtained a typical arterial pulse curve only in the presence of an atrial septal defect in which the flow was large and the resistance in the pulmonary circulation low. In other cases, in which the catheter penetrated a patent foramen ovale, the curve was damped. In our experience, an undamped arterial pulse curve is obtained even in cases without a shunt and with normal pressure in the pulmonary artery (see Fig 413).

**CATHETERIZATION AS AID IN DIAGNOSIS OF ATRIAL SEPTAL DEFECT.**—In cardiac catheterization, the criterion of an atrial septal defect is greater oxygen saturation of samples from the right atrium than from the venae cavae. This cannot, however, be

accepted as proof, since the same result is obtained in other malformations, i.e., (1) a pulmonary vein opening into the right atrium (possibly through the coronary sinus), (2) a ventricular septal defect with tricuspid incompetence, (3) a defect between the left atrium and the coronary sinus, (4) a defect between the left ventricle and the right atrium (216, 250), and (5) a communication between the aorta and the right atrium. The last-mentioned anomaly is extremely rare and results in entirely different clinical features, including a loud continuous murmur.

The blood entering the right atrium through the superior and inferior venae cavae and through the coronary sinus differs greatly with respect to the oxygen saturation. Because the blood is poorly mixed in the atrium, gas analysis provides no definite information about the shunt. During ventricular diastole, part of the flow from the atrial septal defect passes directly into the ventricle. Consequently, the oxygen saturation of samples from the right ventricle is often found to be appreciably higher than that of samples from the atrium, which would seem to be an indication of ventricular septal defect. It has been considered that the oxygen content of the superior vena cava and of the right atrium must differ by at least 2 volumes per cent to permit a diagnosis of atrial septal defect (292, 314). Greater certainty can be insured if a large number of samples from both venae cavae and from different parts of the atrium are analyzed. The volume of the shunt can best be estimated by calculating the difference between the oxygen saturation of the blood from both venae cavae and from the pulmonary artery, in which the blood is effectively mixed. However, it is then necessary to demonstrate the presence of a communication between the atria by some other method and at the same time to rule out a left to right shunt to the right ventricle or to the pulmonary artery. Both a ventricular septal defect and a patent ductus can be ruled out on the basis of the physical find-



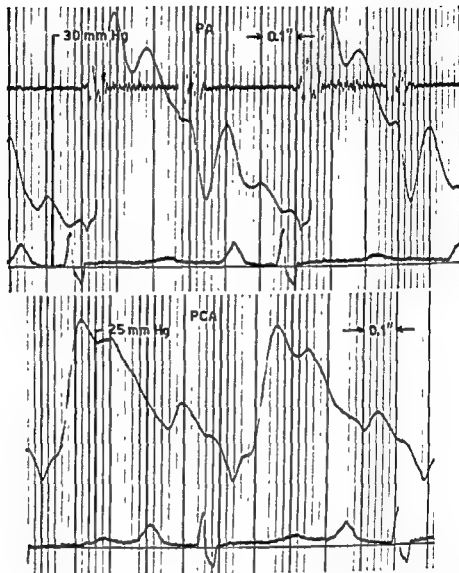

... catheter from left to right shunt and nor-  
 ide in the pulmonary  
 volume and low pe-  
 08 sec after the PA

pressure.

electrocardiography, phonocardiography or angiocardiology.

The most definite evidence of an anomalous communication between different chambers of the heart or the vascular system is the passage of a catheter through it. If the catheter passes from the right to the left atrium, a non-functioning but patent foramen ovale may, however, also be present. This happens very easily if the catheter is introduced into the atrium through the inferior vena cava. If a left to right shunt can be demonstrated at the same time, it

may be due to the opening of a pulmonary vein into the right atrium. Consequently, the passage of the catheter from the right to the left atrium is not, in itself, of any diagnostic value. On the other hand, catheterization of the left atrium and pulmonary vein provides valuable information about the oxygen saturation of the pulmonary venous blood and the presence of a right to left interatrial shunt. By means of angiocardiology with injection into the left atrium, it can be established whether the catheter has passed through a patent fora-

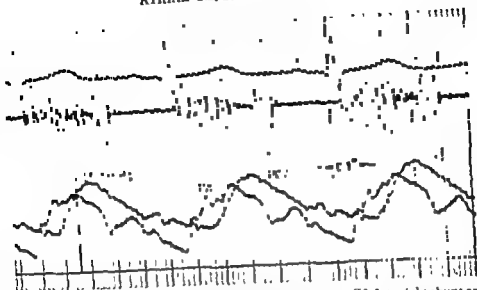

Fig. 411.—PA and PCA pressures in atrial septal defect with small left to right shunt and normal pressure in pulmonary artery. Girl, aged 8 (G.H. 460502). Pulse amplitude is not as large as in Figure 410. Time interval between the pressures is 0.11 sec.



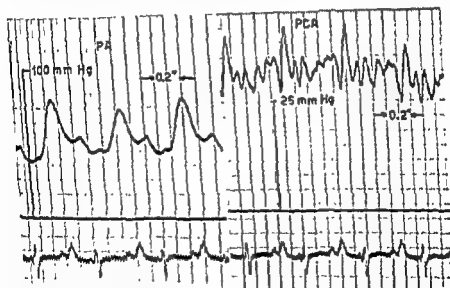

Fig. 412.—PA and PCA pressures in Lutembacher's syndrome with pulmonary hypertension. Girl, aged 11 (R.J. 461030). PCA pressure is not typical of an arterial pulse curve.

men ovale or a true atrial septal defect (p. 454).

We have earlier, with Bjork and Crafoord (64), described a simple method for distinguishing between a true defect and a patent foramen ovale which is covered by the valve. A catheter, provided with a bal-

loon on the tip, after Hanson (317), is introduced into the left atrium and filled with contrast medium (30 per cent Diodrast or Urokon) so that it can barely be drawn back into the right atrium (Fig. 414). This gives an idea of the size of the defect. If the catheter has passed through a foramen

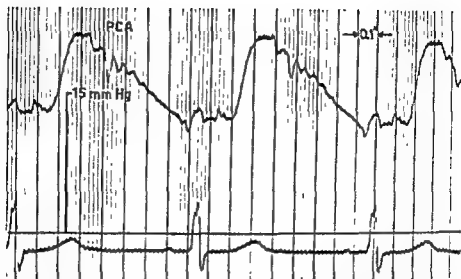

Fig. 413.—PCA pressure in coarctation of the aorta Boy, aged 7 (B S. 460607). Catheter passed through a patent foramen ovale. No shunts were present, and pressure in the pulmonary artery was normal PCA pressure exhibits a typical, undamped arterial pulse curve.



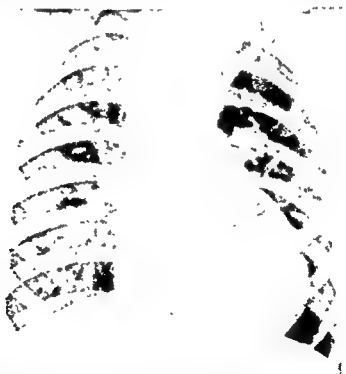

Fig. 414.—Atrial septal defect Boy, aged 3 (B S 500913) The balloon is so distended that it can barely be drawn back from the left atrium into the right. If the catheter passes through a patent foramen ovale covered by the valve, it must be entirely emptied before it can be passed from the left to the right atrium

male entirely covered by the valve, the balloon must be emptied if it is to be withdrawn into the right atrium. The septum may occasionally be fenestrated, and a mistake may be made if the catheter has penetrated a small hole instead of the large defect. Varnauskas and Werko (670) have described a catheter provided with two balloons which permits closure of the defect. With another catheter, the right side of the heart can be catheterized again, and the effect on the oxygen content and pressure can be recorded.

Some idea of the position of the defect

vein has advanced via a septal defect and the left atrium or has passed directly into the pulmonary vein from the right atrium. The existence of a venous connection can be established with certainty on the basis of the position of the catheter only if the pulmonary vein opens into the superior vena cava above the right atrium. A foramen ovale defect is most easily penetrated if the catheter is introduced through a saphenous vein, whereas a sinus venosus defect is best catheterized through an arm vein. When evaluating the position of a defect on the basis of the course of the cath-

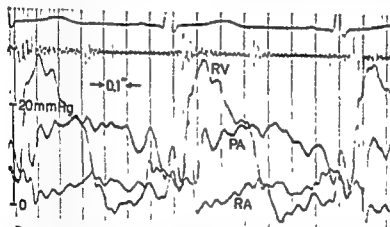

Fig 415 —Pressure records from right atrium (RA), right ventricle (RV), and pulmonary artery (PA) in atrial septal defect. Man, aged 29 (Case 53/56). The ratio of pulmonary to systemic flow was 3.6:1. At the end of diastole, the pressures in right atrium, right ventricle, and pulmonary artery are on the same level.

can be obtained by observing on the fluoroscopy screen how the catheter passes through the defect (70, 293, 642, 681). In an ostium primum defect, the catheter advances far down toward the atrioventricular plane. A foramen ovale defect lies between this plane and the orifice of the superior vena cava, in the anteroposterior projection, it lies somewhat to the right of the midline. When a sinus venosus defect is present, the catheter passes through it high up, at the orifice of the superior vena cava. Moreover, in such cases there is generally anomalous drainage of pulmonary veins. It may, however, be difficult or impossible to determine on fluoroscopy whether a catheter lying in a pulmonary

arter, it must be borne in mind that all types of atrial septal defect may be combined with a patent foramen ovale. Thus, when an ostium primum defect is present, the catheter may advance through a patent foramen ovale and the position of the defect be misinterpreted.

The dye-dilution curve technique may provide valuable information about the position of the defect and opening of pulmonary veins (640, 642, 644, 681, 691).

In atrial septal defect, the resistance in the pulmonary vascular bed is low. Despite a pulmonary flow of up to 20 liters per minute in adults, the pressure in the pulmonary artery is generally normal (366, 714). If the shunt is large, the pulse amplitude is



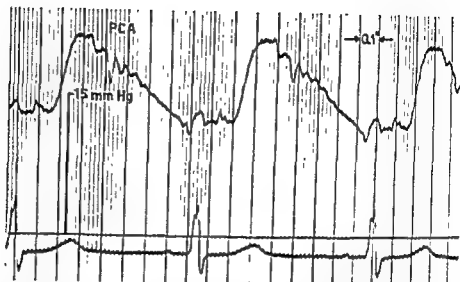

**Fig. 413.**—PCA pressure in coarctation of the aorta. Boy, aged 7 (B S. 460607). Catheter passed through a patent foramen ovale. No shunts were present, and pressure in the pulmonary artery was normal. PCA pressure exhibits a typical, undamped arterial pulse curve.



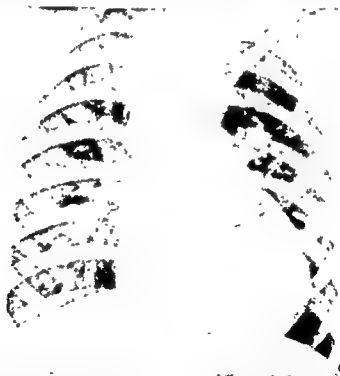

**Fig. 414.**—Atrial septal defect. Boy, aged 3 (B S. 500913). The balloon is so distended that it can barely be drawn back from the left atrium into the right. If the catheter passes through a patent foramen ovale covered by the valve, it must be entirely emptied before it can be passed from the left to the right atrium.

ovale entirely covered by the valve, the balloon must be emptied if it is to be withdrawn into the right atrium. The septum may occasionally be fenestrated, and a mistake may be made if the catheter has penetrated a small hole instead of the large defect. Varnauskas and Werko (670) have described a catheter provided with two balloons which permits closure of the defect. With another catheter, the right side of the heart can be catheterized again, and the effect on the oxygen content and pressure can be recorded.

Some idea of the position of the defect

vein has advanced via a septal defect and the left atrium or has passed directly into the pulmonary vein from the right atrium. The existence of a venous connection can be established with certainty on the basis of the position of the catheter only if the pulmonary vein opens into the superior vena cava above the right atrium. A foramen ovale defect is most easily penetrated if the catheter is introduced through a saphenous vein, whereas a sinus venosus defect is best catheterized through an arm vein. When evaluating the position of a defect on the basis of the course of the cath-

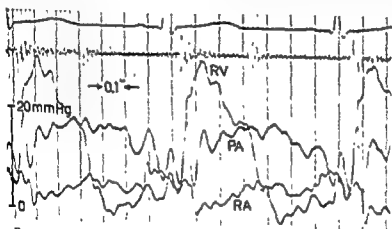

Fig 413 —Pressure tracings from the right ventricle (RV), pulmonary artery (PA), and pulmonary artery (PA).

and pulmonary artery (PA) and pulmonary artery (PA).

can be obtained by observing on the fluoroscopy screen how the catheter passes through the defect (70, 293, 642, 681). In an ostium primum defect, the catheter advances far down toward the atrioventricular plane. A foramen ovale defect lies between this plane and the orifice of the superior vena cava. In the anteroposterior projection, it lies somewhat to the right of the midline. When a sinus venosus defect is present, the catheter passes through it high up at the orifice of the superior vena cava. Moreover, in such cases there is generally anomalous drainage of pulmonary veins. It may, however, be difficult or impossible to determine on fluoroscopy whether a catheter lying in a pulmonary

arter, it must be borne in mind that all types of atrial septal defect may be combined with a patent foramen ovale. Thus, when an ostium primum defect is present, the catheter may advance through a patent foramen ovale and the position of the defect be misinterpreted.

The dye-dilution curve technique may provide valuable information about the position of the defect and opening of pulmonary veins (640, 642, 644, 681, 691).

In atrial septal defect, the resistance in the pulmonary vascular bed is low. Despite a pulmonary flow of up to 20 liters per minute in adults, the pressure in the pulmonary artery is generally normal (366, 714). If the shunt is large, the pulse amplitude is



increased, with a somewhat high systolic pressure and a diastolic pressure close to the end-diastolic pressure in the right ventricle (Fig. 415). Thus the mean pressure is normal and the resistance lower than in healthy individuals at rest. Normally, the pressure does not rise during exertion until the blood flow has increased more than threefold (162). In atrial septal defect, on the other hand, a rise in pressure has been recorded during exertion (333), but in a group of adult patients we found a rise usually no more marked than in healthy subjects (366).

Severe pulmonary hypertension is considerably more uncommon than in ventricular septal defect and patent ductus arteriosus. Nor are the changes in the small pulmonary arteries characteristic of pulmonary hypertension (see p. 339) seen as often in atrial septal defect (216, 219, 323). An extremely large ventricular septal defect or a wide patent ductus results in the same pressure in the systemic and in the pulmonary circulation. Only by means of increased resistance in the pulmonary circulation can the shunt be limited, so that an adequate systemic circulation is maintained. In atrial septal defect, on the contrary, the shunt is limited by the diastolic filling of the right ventricle. It is evident from Figure 416 that in the cases with the largest shunt, the pulmonary artery pressure was not remarkably high. Pulmonary hypertension was present in only three cases. The shunt was fairly small in only one of them, indicating that the resistance was high.

The cause of the high resistance in the pulmonary circulation in some cases is not known. It is present more often in adults than in children (34, 186, 187, 219, 380, 502, 691). Occasional cases with pulmonary hypertension in childhood have nevertheless been reported in large series (139, 196, 691). Wood (714) has stated that in the few cases of atrial septal defect in which pulmonary hypertension is present, the pulmonary changes have not developed as a result of the large pulmonary flow but have existed since very early childhood. Of

32 adult patients investigated at the Department of Clinical Physiology, Karolinska Sjukhuset, only one had moderately raised pulmonary vascular resistance, and, judging by the history, it had been present since early childhood.

The fact that the incidence of pulmonary hypertension has often been found to

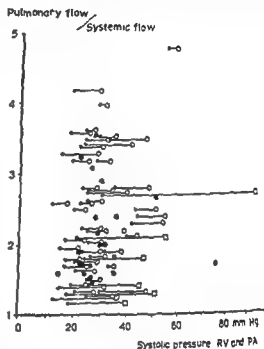

Fig. 416.—Atrial septal defect; relation of size of the left to right shunt (expressed as ratio of pulmonary to systemic flow) to systolic pressure in the right ventricle (open circles) and pulmonary artery (dots). In cases with pulmonary artery pressure lower than pressure in the right ventricle, a line denotes the pressure gradient. When anatomic pulmonary stenosis is present, the right ventricular pressure is denoted by a square. A filled circle denotes no pressure gradient.

be higher in adults than in children is not proof that the lesions have been acquired in adulthood, as a result of the large pulmonary flow. Naturally, the incidence of various types of heart disease investigated at our laboratories does not represent the true incidence. It is probable that the proportion of children and adults is not the same, but it is not known which category is predominant. Adult patients with pulmonary hypertension may be over-represented. A small atrial septal defect causes no symp-

## ATRIAL SEPTAL DEFECT

toms even in adults, and the murmur is heard so faintly through a thick thoracic wall that heart disease is not necessarily detected, even if medical advice is sought. Children far more often than adults undergo medical examination, either at health check-ups or in connection with respiratory tract infections. The murmur is more

large left to right shunt was present, and pressure in the pulmonary artery was raised (76/41 mm Hg). An atrial septal defect 2.5 cm in diameter and a mitral orifice about 7 mm wide were found at operation. Thus, it is exceedingly difficult to diagnose Lutembacher's syndrome clinically, and the diag-

symptoms, and patients with pulmonary hypertension belong to this category. The question of the causation of pulmonary hypertension cannot be answered with any degree of certainty until the development has been followed in a large series of cases, from early childhood to maturity, by means of repeated examinations.

Pulmonary hypertension is considerably more common in persistent ostium atrio-ventricular commune, in view of the direct inter-ventricular communication. Other types of atrial septal defect as well may be combined with ventricular septal defect and pulmonary hypertension.

A small pressure gradient between the right ventricle and the pulmonary artery may occur even when there is no stenotic malformation in the outflow tract of the ventricle. In the presence of a large left to right shunt, the rate of flow through the pulmonary orifice is so high that the pressure of velocity is responsible for an apparent pressure gradient (364).

True pulmonary stenosis was present in seven cases, valvular stenosis in six and infundibular stenosis in one. In all these cases there was a left to right shunt only.

Complicating mitral stenosis (Lutembacher's syndrome) was present in one case. As already mentioned, it was not possible to make this diagnosis on the basis of the physical findings or the roentgenologic examination. Nor did the pressure recording from the left atrium show a curve typical of mitral stenosis, this is not surprising in view of the drainage of the left atrium through the defect. Mean pressure in the left atrium was 10 mm Hg. An extremely

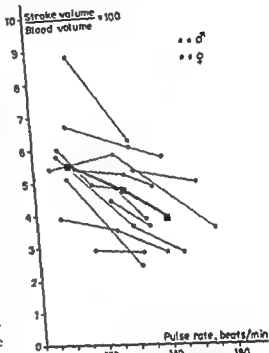

Fig. 417.—Atrial septal defect, change in stroke volume of right ventricle with rising pulse rate during exercise. The size of the stroke volume in the individual cases can be compared, since it is expressed as a percentage of the blood volume in healthy subjects at

mean values in all cases (From Jönsson et al., *Acta med. scandinav.* 159:275, 1957.)

nosis is, in fact, usually made at autopsy. Demonstration of a diastolic pressure gradient between left atrium and ventricle is of diagnostic value, but in this case the left ventricular pressure could not be recorded.

### HEMODYNAMICS DURING EXERCISE

The effect of heavy work on the hemodynamics in atrial septal defect has been

studied at the Department of Clinical Physiology, Karolinska Sjukhuset (366). It was found that the pressure in the right ventricle often does not rise more than in healthy subjects during exercise, but that the stroke volume of the ventricle is considerably reduced (Fig. 417). This implies that the increase in flow through the defect is not as great as the increase in flow in the systemic circuit, and in some cases it is even possible to demonstrate an absolute decrease in the shunt. Thus the load on the right ventricle does not seem to increase markedly during exercise. When the left to right shunt lies on the atrial level, the stroke volume of the left ventricle during exercise cannot be determined with the Fick principle. In patients with a small or moderately large defect, it seems to be normal, since these patients have a normal physical working capacity. In patients with a very large defect and low physical working capacity it is, on the contrary, low. This situation is also indicated by the anatomic conditions in these patients, i.e., a small left ventricle and narrow aorta.

#### ANGIOCARDIOGRAPHY

The diagnosis of atrial septal defect is usually well substantiated by the clinical and roentgenologic findings. Notwithstanding, this does not exclude the possibility that a pulmonary vein with an aberrant opening into the right atrium may actually be responsible for the changes, either wholly or partly. The effect on the hemodynamics is, in fact, the same in both of these conditions. A detailed analysis of the anatomic basis from this point of view can seldom be made at the roentgenologic examination.

Nowadays, an atrial septal defect is amenable to surgical treatment. A prerequisite for an intervention of this nature is that the existence of the defect has been convincingly demonstrated by means of one or other of the examinations. Thus, from the point of view of the surgeon, it is desirable for the presence of the defect to be established anatomically as well. Moreover, its

size and position should be determined if possible.

We have already stressed that cardiac catheterization affords only limited possibilities of giving anatomic proof of the existence of an atrial septal defect, unless a balloon catheter is used. With respect to the possibility of demonstrating, in addition, the presence of pulmonary veins with anomalous openings, the reader is referred to page 522.

Many workers have endeavored to visualize the defect by means of angiocardiology. In our opinion, the results of examination with intravenous injection of the contrast medium do not warrant further attempts with this technique. This is because direct demonstration of the septal defect (or defects) presupposes a passage of the contrast medium from the right atrium to the left. In uncomplicated atrial septal defect, the flow—at least in our experience (see p. 442)—is directed from the left to the right atrium during the greater part of the cardiac cycle. Consequently passage of the contrast medium in the opposite direction can be brought about only by reversing the shunt. The rise in pressure in the right atrium caused by rapid intravenous injection does not, as a rule, seem to suffice for this purpose. This applies, in our experience, even when the injection is made selectively through a catheter with the tip placed in the right atrium, immediately beside the septum and pointing to the defect (Fig. 418). It is true that the catheter recoils somewhat from the septum during the injection, but this is presumably only a minor cause of the lack of the desired effect.

When the contrast medium is injected intravenously or into the right atrium, an abnormal inflow into the atrium is sometimes disclosed by a local mixing defect. Interpretation of the implication of local filling defects in the right atrium is made more difficult by the fact that, even normally, blood flows into the right atrium from three directions, namely, both caval veins and the coronary sinus. A dilution effect can therefore be evaluated as path-

ologic only if it is at a typical site and appears when the atrium is well opacified. Under these conditions, Figley *et al* (254) observed such a pathologic mixing defect in three of 13 cases of uncomplicated atrial septal defect.

In complicated atrial septal defect, which is associated with a marked rise in pressure in the right ventricle, the defect can sometimes be visualized irrespective of whether the contrast medium is injected intraven-

(204). Owing to dilution by the blood, particularly during passage through the pulmonary circulation, the density of the contrast medium is usually greatly reduced. Considerable difficulties may therefore be encountered in determining whether it is actually present in the right atrium during recirculation. Soloff and Zatuchni (618) nevertheless attached great importance to this reopacification of the right atrium and claimed to have demonstrated that it is pos-



Fig. 418.—Atrial septal defect of foramen ovale type. Boy, aged 11 (S P 470214). Tip of the catheter is placed in the right atrium, beside the septal defect and directed toward it. The jet of contrast medium deviates and is collected by the powerful blood flow through the septal defect.

ously or selectively into the right atrium. The increased resistance in the right ventricle causes such changes in the interatrial pressure relations that passage of the medium to the left atrium takes place.

In uncomplicated atrial septal defect, the recirculation of the contrast medium to the right atrium is an expression of the left to right shunt occurring in this condition. As in ventricular septal defect, the practical value of demonstrating recirculation appears to be insignificant. Moreover, this observation must be interpreted with caution

sible, with this method, to distinguish between septum secundum and primum defects. They stated that in the former type the posterior border of the right atrium is hazy and irregular, owing to local dilution by blood from the shunt, partial opacification of the left atrium occurring simultaneously. In septum primum defects, on the contrary, they found poor definition of the inferior portion of the dorsal border of the right atrium, as well as opacification of the left ventricle as soon as the right atrium became filled with contrast medium. In

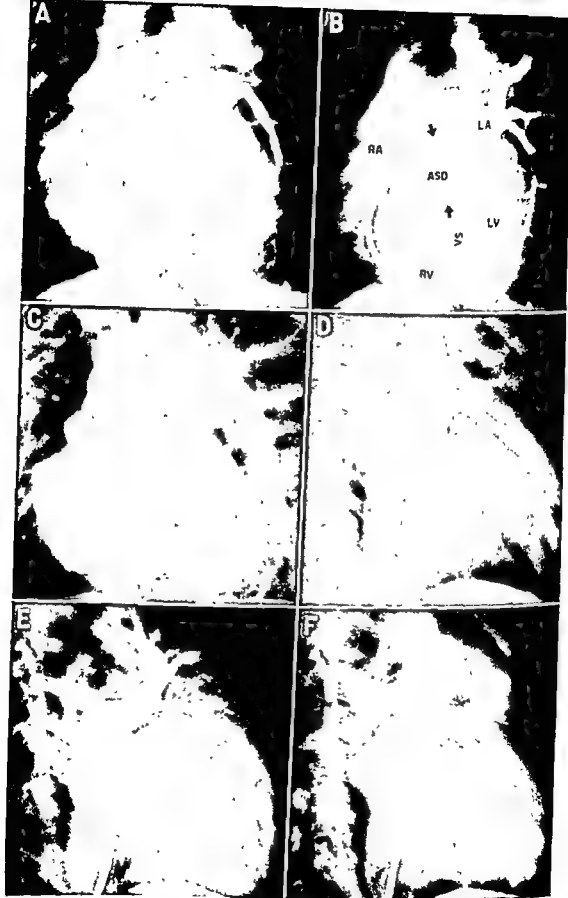

Fig. 419 (legend on facing page)

any event, no definite views can be expressed with regard to the size of the defect or its exact position. This holds good even when the injection is made into the right ventricle or the pulmonary artery, as was fully evident in six of our cases. Furthermore, even if the contrast medium can definitely be shown to appear in the right atrium during recirculation, the possibility remains that it has been transported by pulmonary veins with aberrant openings.

Under these hemodynamic conditions, it seems that an atrial septal defect is visualized best if the contrast medium is deposited in the left atrium, in which case the opacified stream passing through the septum will indicate the approximate size and site of the defect.

We have found that even if contrast medium is injected rapidly into the atrium through a conventional catheter provided only with a hole in the tip, the results are unsatisfactory. Mixing with the blood in the left atrium is incomplete, and reflux to one or several of the pulmonary veins is common and is apt to decrease still further the desired local density beside the septum (Fig. 419).

One solution of the problem is to inject the contrast medium so that it is directed toward the septum. By blocking the opening in the tip of the catheter and allowing the medium to run out through multiple holes in the sides instead, the greater part of it can be expected to follow the flow in the direction of the right atrium. In the Lehman type of catheter, all the lateral holes were bored perpendicular to the longitudinal axis of the catheter. Experience with this method has shown that the injection must be given rapidly, if the desired density is to be achieved, it should preferably be continued . . .

through the atrial septal defect from below. As a rule the catheter then advances in the left atrium in a smooth curve, and the injection is made at a certain distance above the atrioventricular border. The movements of the catheter during injection are minimal, and the contrast medium is more easily taken up by the blood flow into the right atrium.

If the catheter is introduced through an arm vein, its tip is propelled toward the atrioventricular border during injection, owing to attempts of the post . . .

left ventricle, with the risk of the septal defect being incompletely outlined and the septum lying deformed . . .

It the examination. We have found that the best information is provided by exposures in the oblique projection, corresponding to an angle of 45°.

Owing to the short injection time, a rapid change of exposures must be made. This requires a short exposure time. In our examinations, we have considered it desirable to use a frequency of 12 pairs of exposures per sec and an exposure time of 3/1,000 (1/330) sec. In older children and adults the rate must, however, be reduced to six pairs of exposures per sec, because the roentgen tube does not tolerate the necessary increase in load per time unit. Since, in the presence of an ostium primum defect in particular, it has proved necessary for exposures to be made in both ventricular systole and ventricular diastole, the lower frequency of exposures is not invariably adequate. This technique has been worked out successively and has been applied in a total of 55 cases (639).

In order to evaluate the site and size of the defect, it is necessary to make a series

Fig. 419.—Same case as in Figure 418 . . .

atrium A-C  
identify the  
pulmonary  
and B, 2/1  
and RV, left

of exposures of the initial stage of the injection phase (Fig. 354, A and B). The serial changer must therefore be started before the injection is begun. The septal defect can generally be studied only on pictures obtained before opacification of the left ventricle has taken place. This is be-

the septal defect, the smaller is the quantity of contrast medium carried into the right atrium and the greater is the opacification of the left ventricle. When the foramen ovale is patent, there is either no leakage to the right atrium (Fig. 420) or only inappreciable leakage (Fig. 445b).



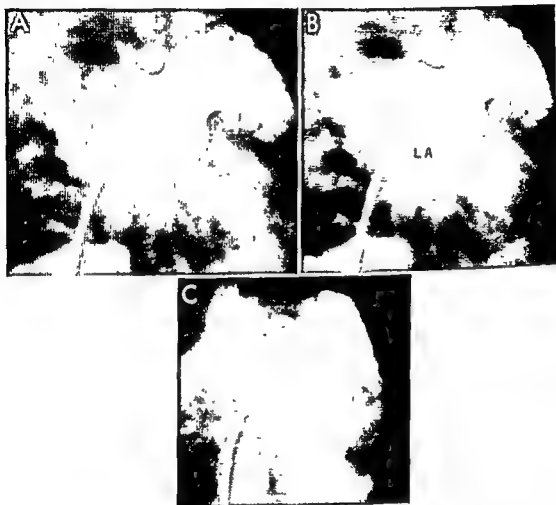

**Fig. 420.**—Patent foramen ovale and ventricular septal defect. Boy, aged 1 (M.Z. 541103) Injection into left atrium (LA) shows no passage of contrast medium to right atrium. Atrial septum well delimited (C). Position and course of the catheter typical of those in a defect at the site of the foramen ovale. A and B, right anterior oblique projection. C, left anterior oblique projection.

cause, in the axial projection, its infundibulum and the aortic root are directly superimposed on the atrial septum, so that it is practically impossible to make any evaluation. When the atrial septal defect is large, the greater part of the contrast medium is usually borne into the right atrium by the blood stream, only a small proportion passing into the left ventricle. The smaller

Figures 421–436 show part of the findings in some cases in which the method was successful, owing to use of a specially designed catheter and a rapid series of exposures. The pictures show that the contrast-mixed blood passes through the septum, as a stream of varying width, into the right atrium, mixing with the blood flowing in from the venae cavae and coronary sinus

The continued use of this angiocardio-graphic technique has shown that it contributes to more exact evaluation of the nature of the defect, provided that injection of the contrast medium is sufficiently rapid and that satisfactory opacification is obtained. Forty-five of the 55 cases examined fulfilled these requirements. The remaining 10 could not be judged in this respect, but the examination confirmed the presence of an atrial septal defect. The essential causes

tainty in these cases as in those in which operation was done under direct vision in the open heart.

The angiocardio-graphic observations described hereafter refer to cases in which operation was performed or the diagnosis verified at autopsy.

A foramen ovale defect was considered, on the basis of the operative findings, to be present in 20 cases. On the angiocardio-grams, the defect was situated in the pos-

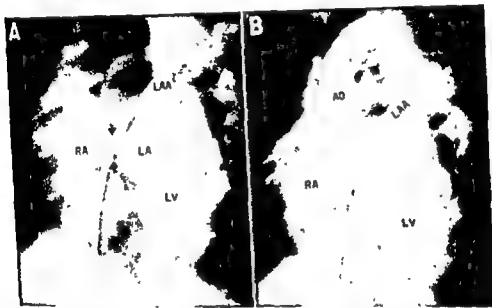

Fig 421.—Atrial septal defect of foramen ovale type. Girl, aged 5 (M A 481009). The defect, which is fairly small, lies between the arrows in A. The greater part of the contrast medium passes into the left ventricle and only a small quantity into the right atrium. No operation performed. AO, aorta; LA and RA, left and right atria; LAA, left auricular appendage; LV, left ventricle.

of an unsatisfactory quality of the angiocardio-grams were unduly slow injection of contrast medium, because a sufficiently wide-bore catheter could not be introduced, and recoil of a catheter, provided only with a hole in the tip, into the right atrium.

In 32 of the aforementioned 45 cases, the angiocardio-graphic findings could be compared with those at operation. The greater proportion of atrial septal defects were, however, repaired by circumclusion, the blind technique being used. Consequently, evaluation of the anatomic details presumably cannot have the same degree of cer-

tainor part of the atrial septum, usually just above the upper border of the inferior vena cava (Figs 423–426). For, the catheter inserted through the defect generally advanced into the left atrium in the direction of the left superior pulmonary vein. This finding nevertheless applied only if the catheter was inserted through the defect and did not pass through a patent foramen ovale. A more or less marked, thin ridge was present between the septal defect and the base of the ventricle (Figs. 425 and 427), representing the basal remains of the septum. If the defect was so large that it





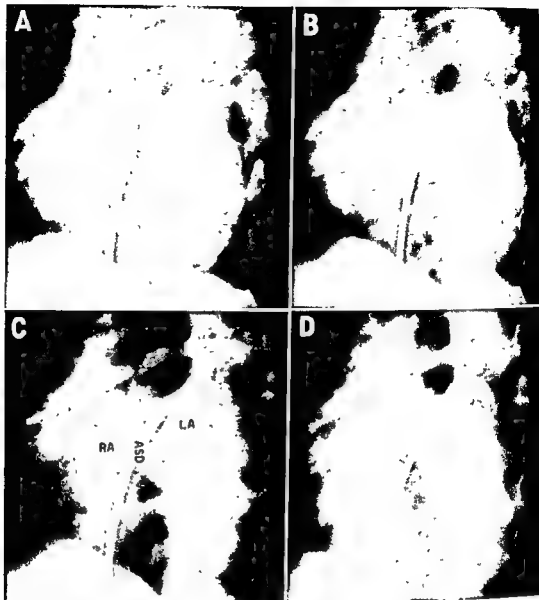

**Fig. 422a.**—Same case as in Figure 421, left anterior oblique position. Illustrates the necessity of obtaining multiple views of the atrial septal defect. 1/12 sec after bolus injection; 2/12 sec after bolus injection; 3/12 sec after bolus injection; 4/12 sec after bolus injection; 5/12 sec after bolus injection; 6/12 sec after bolus injection; 7/12 sec after bolus injection; 8/12 sec after bolus injection; 9/12 sec after bolus injection; 10/12 sec after bolus injection; 11/12 sec after bolus injection; 12/12 sec after bolus injection. aorta, ASD, atrial septal defect, LA and RA, left and right atria; LV and RV, left and right ventricles, VS, ventricular septum (*continued*)

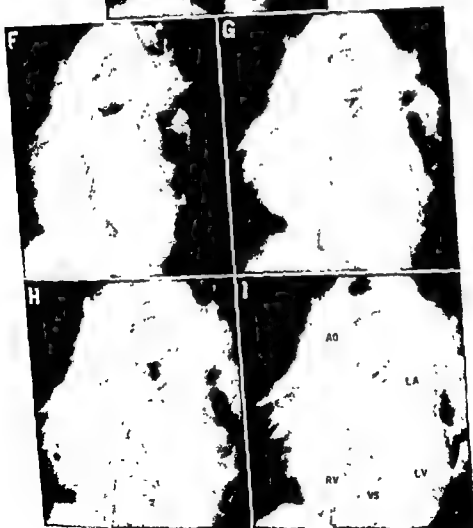

Fig. 422a (cont)

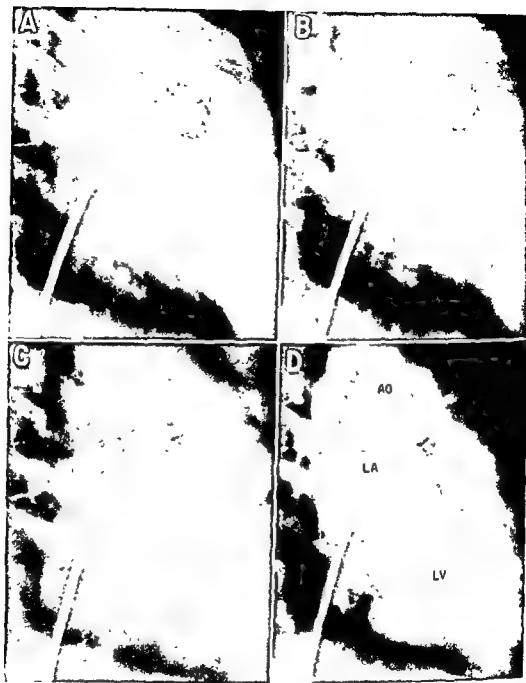

Fig. 422b.—Same case as in Figures 421 and 422a, right anterior oblique position AO, aorta, LA, left atrium, LV, left ventricle



Fig 423.—Atrial septal defect of foramen ovale type. Girl, aged 8 (D.A. 471001). Since the septum is not depicted altogether tangentially, the lower margin of the defect is not fully distinct. Lack of interatrial passage of contrast medium at the base of the ventricle nevertheless argues against the presence of a septum primum defect. LA and RA, left and right atria.

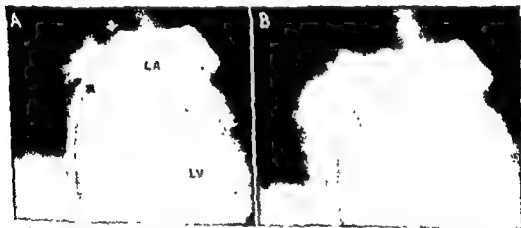

Fig 424.—Small atrial septal defect of foramen ovale type. Girl, aged 3 (I.N. 531015). Upper arrow points to superior part of septum and lower arrow to lower margin of defect. LA, left atrium, LV, left ventricle.



Fig. 425.—Atrial septal defect of foramen ovale type. Girl, aged 5 (A-B N. 510418). Large defect (between arrows) at site of foramen ovale. The catheter has advanced into the typical position in this type of defect: far to the rear and upward LA, left atrium, LAA, left auricular appendage, RA, right atrium.

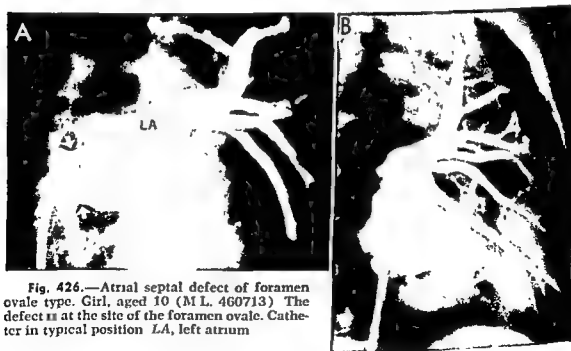

Fig. 426.—Atrial septal defect of foramen ovale type. Girl, aged 10 (M L. 460713) The defect is at the site of the foramen ovale. Catheter in typical position LA, left atrium

extended almost to the base of the ventricle, it was difficult to distinguish it from an ostium primum defect.

In one case, in which operation disclosed a defect of the inferior vena cava type, the most remarkable angiocardigraphic feature was the rapid, intense opacification of this vein, indicating direct passage of blood from the left atrium to the inferior vena cava (Fig 428).

A sinus venosus defect was present in two cases. On the angiocardigrams, it was

dium, during its passage from left to right atrium, followed the base of the ventricle in an even stream, unbroken by any remains of the septum bulging into it (Figs. 431-434). As a result, its course was usually sharply delimited from the atrioventricular border by a fairly straight margin (Figs. 434 and 435). In one of the cases there was a coincident small defect in the uppermost part of the ventricular septum. This appeared on the angiocardigrams as a small hollow between the atrioventricular



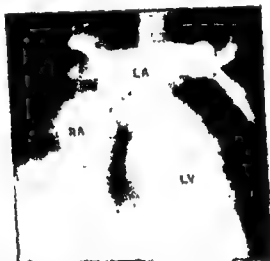

Fig 427.—Atrial septal defect of foramen ovale type. Boy, aged 8 (C G. 510326). The central rays are directed 30° caudally and the patient rotated 45°. Defect (between arrows) at site of foramen ovale extends almost to base of ventricle. LA, left atrium; LV, left ventricle; RA, right atrium.

depicted high up in the atrial septum, at the level of the orifice of the superior vena cava (Figs. 429 and 430). A typical feature of this kind of defect was that the stream of contrast medium followed the superior wall of the atrium into the right atrium, without being interrupted by any protruding remains of the septum. This typical localization of the defect would seem to provide sufficient grounds for the aforementioned special diagnosis, even though the aberrant opening of the right pulmonary veins invariably present in this lesion cannot be demonstrated on the angiocardigrams.

An ostium primum defect was present in 10 cases. The most typical angiocardigraphic feature was that the contrast me-

diastolic bulging toward the atria in ventricular systole (Fig 435). In three cases the possible existence of a low ridge in the basal part of the atrial septum could not be ruled out by angiocardigraphy. At operation, a thin ridge, which did not permit a suture to be anchored, was found in only one of these cases. The catheter advanced through the atrial septal defect generally passed through the left atrium far more basally than in cases with a foramen ovale defect. The catheter tip was usually observed caudad to the left auricular appendage.

Unusual features were observed in the case illustrated in Figure 436.

The size of the defect showed a wide range of variation in both the



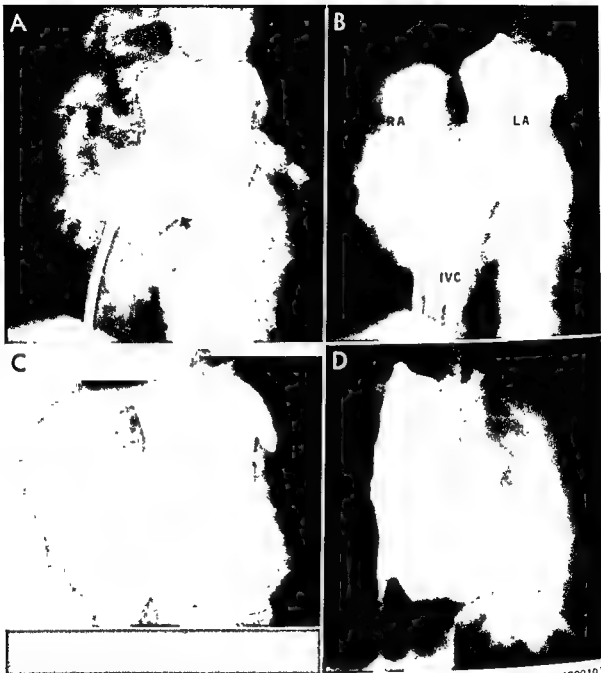

**Fig. 428.**—Large atrial septal defect of inferior vena cava type. Boy, aged 16 (E B 400219). The septal defect (between arrows) extends far dorsally (see position of catheter in D) and into the inferior vena cava. Part of the stream of contrast medium flows directly into this vessel (A and B). IVC, inferior vena cava, LA and RA, left and right atria.

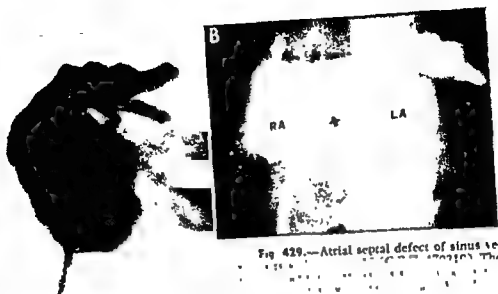

Fig 429.—Atrial septal defect of sinus venosus type. (B J 430720) The defect (between arrows) is directly below the orifice of the superior vena cava. The left and right atria.



Fig 430 —Atrial septal defect of sinus venosus type. Girl, aged 13 (B J 430726) The defect (between arrows) is directly below the orifice of the superior vena cava. AO, aorta, LA, left atrium, LAA, left auricular appendage. LV, left ventricle, RA, right atrium.





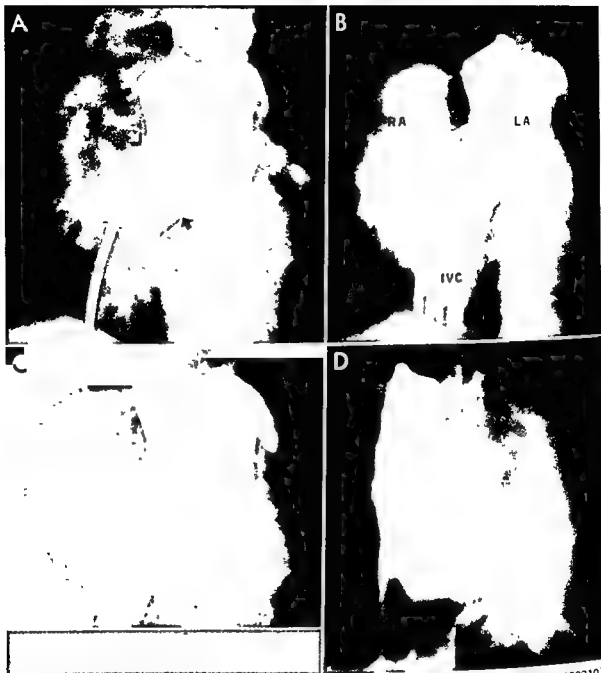

**Fig. 428.**—Large atrial septal defect of inferior vena cava type. Boy, aged 16 (E B 400219). The septal defect (between arrows) extends far dorsally (see position of catheter in D) and into the inferior vena cava. Part of the stream of contrast medium flows directly into this vessel (A and B). IVC, inferior vena cava, LA and RA, left and right atria.

septum secundum and septum primum defects. On technical grounds, the width of the defect could be estimated only in the left anterior oblique view. The dimensions given at operation were generally somewhat larger. We have been unable to establish the cause of this discrepancy. In several cases the basal ridge in the defect was poorly visualized, possibly because the atrial septum was not depicted tangentially enough. It must also be borne in mind that the basal ridge, seen in the left anterior oblique view, is somewhat distorted on de-

of the atrium. The course of the catheter sometimes facilitates the interpretation, by suggesting a possible anterior or posterior margin of the defect. There is, however, reason to assume that in several of our cases the catheter did not pass along the margin of the defect, but more in the center of it. Moreover, the extent to which the catheter can deform the margins of the septum is unknown. In none of our cases did multiple defects appear on the angiocardigrams.

It must also be mentioned that regurgita-

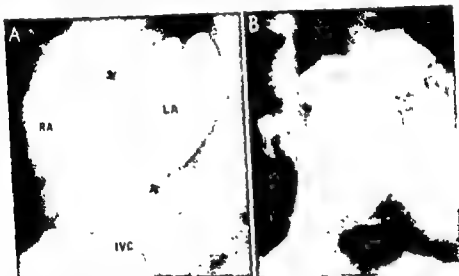

Fig 432 —Large atrial septal defect of ostium primum type. Girl, aged 8 (E-M M 461103). The defect (between arrows) extends to the base of the ventricle. The catheter runs just above the atrioventricular border (B). LA and RA, left and right atria, IVC, inferior vena cava.

pletion, owing to the slope of the atrioventricular plane and that it includes those parts of the basal septum not involved by the defect. In some cases we tested exposures in the left anterior oblique view with the rays directed about 30° caudally, in order to depict the ridge tangentially to the atrioventricular plane (Figs 427 and 436). The value of this depiction is, however, limited both by superimposition of the heart on the liver and by the unavoidable distortion in depiction in the other plane.

In the right anterior oblique view, the septal defect cannot be expected to stand out sufficiently sharply from the other parts

tion to pulmonary veins, resulting in their opacification, did not occur unless part of the catheter lay in the orifice of any of the veins or in its immediate vicinity. Consequently, pulmonary veins with anomalous drainage into the right atrium were not visualized in these examinations.

On films exposed in the right anterior oblique view, an approximately tangential depiction of the mitral orifice is obtained. In every case we considered that we were able, on the basis of the angiocardigraphic observations, to rule out associated mitral stenosis. In one of our cases in which mitral stenosis was found at operation,

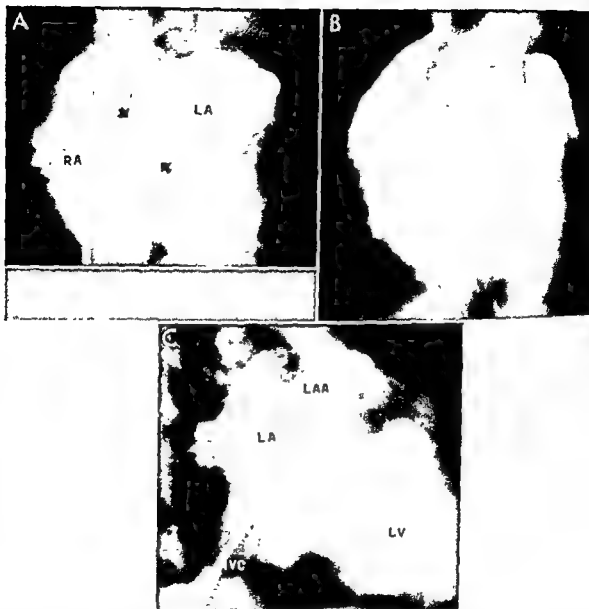

Fig. 431.—Atrial septal defect of ostium primum type. Girl, aged 8 (M.O. 470615). The defect (between arrows) is situated far down and anteriorly in the septum. The catheter, which impinges on the upper margin of the defect (A), lies in a plane anterior to the left auricular appendage, slightly above the atrioventricular border (C). IVC, inferior vena cava, LA and RA, left and right atria, LAA, left auricular appendage, LV, left ventricle.



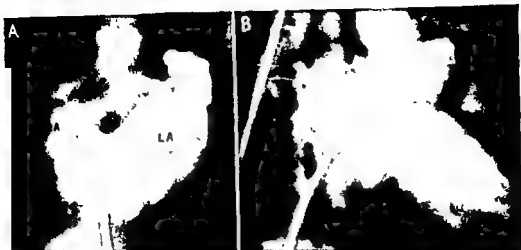

Fig 434.—Atrial septal defect of ostium primum type. Boy, aged 11 (K-O K 431119) The large defect extends to the base of the ventricle. No remains of the septum are visible basally. LA and RA, left and right atria.



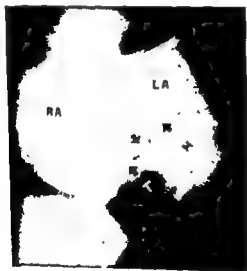

Fig 435.—Atrial septal defect of ostium primum type. Boy, aged 11 (K-O K 431119) The large defect extends to the base of the ventricle. No remains of the septum are visible basally. LA and RA, left and right atria.

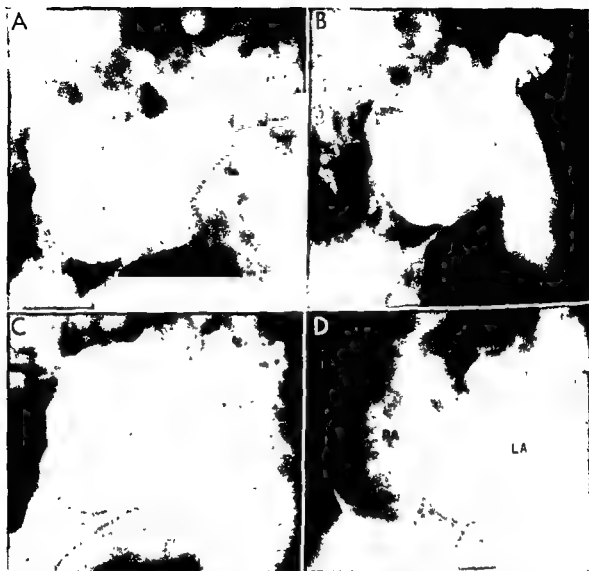

Fig. 433.—Large atrial septal defect of osium primum type. Woman, aged 34 (A N 211118). The catheter follows the atrioventricular border (A–C). The defect lies directly above the ventricular septum. Its size is difficult to evaluate (D) owing to insufficiently oblique projection. LA and RA, left and right atria.



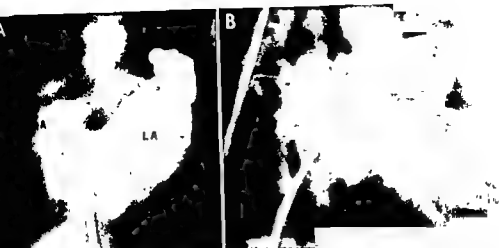

Fig 434.—Atrial septal defect of ostium primum type. Boy, aged 11 (K-O K 431119). The large defect extends to the base of the ventricle. No remains of the septum are visible basally. LA and RA, left and right atria



Fig 435.—Atrial septal defect of ostium primum type. Boy, aged 11 (K-O K 431119). The defect lies far basally, its upper part is slightly indented, which the upper part is slightly indented into a small hollow (arrow) which bulge upward in ventricular systole. LA and RA, left and right atria



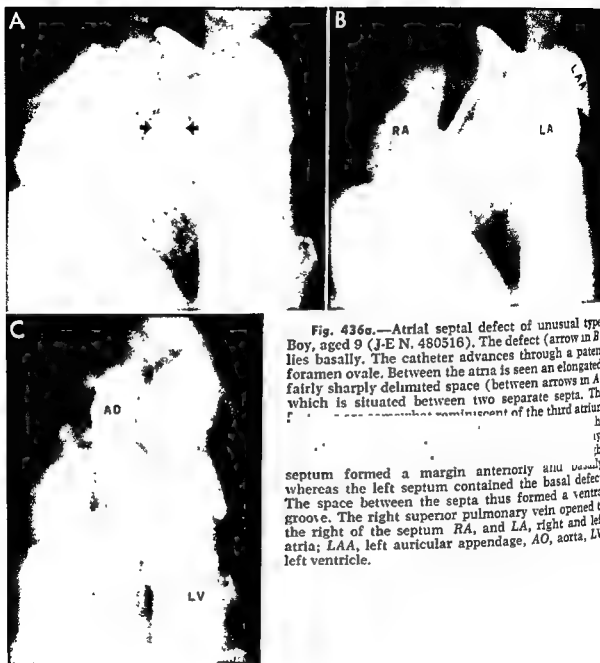

**Fig. 436a.**—Atrial septal defect of unusual type. Boy, aged 9 (J-E N. 480516). The defect (arrow in B) lies basally. The catheter advances through a patent foramen ovale. Between the atria is seen an elongated, fairly sharply delimited space (between arrows in A) which is situated between two separate septa. The

septum formed a margin anteriorly and basally, whereas the left septum contained the basal defect. The space between the septa thus formed a ventral groove. The right superior pulmonary vein opened to the right of the septum. RA, and LA, right and left atria; LAA, left auricular appendage, AO, aorta, LV, left ventricle.



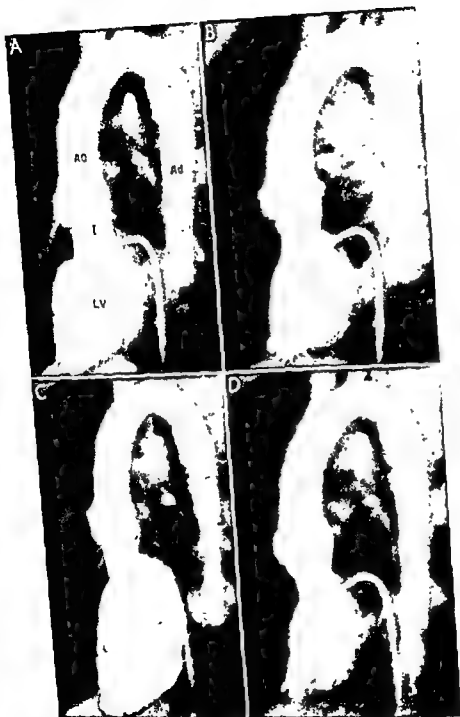

Fig 436b — Same case as in Figure 436a. Contrast medium injected into the left ventricle to rule out a complicating septal defect below the valves. No regurgitation of contrast medium to left atrium. AO, ascending aorta; I, infundibulum; LV, left ventricle.





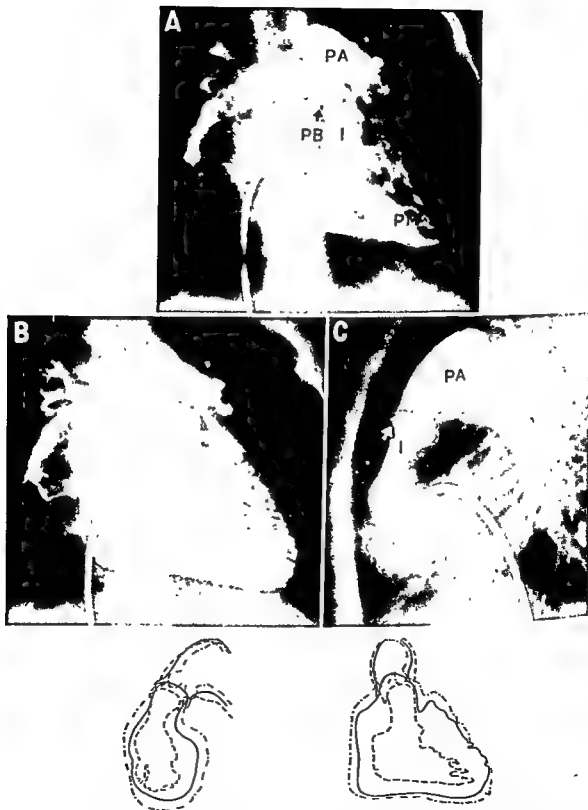

Late systole----- Late diastole----- Early systole-----

Fig. 437.—Atrial septal defect and valvular pulmonary stenosis. Boy, aged 4 (L-O-B).  
 (A) late systole. (B) late diastole. Valves are fixed into a dense (arrows) with a central orifice. The  
 CSV, crista supraventricularis. I, papillary muscle, SB, septal band

Fig. 438 — Atrial septal defect and valvular pulmonary stenosis. Man, aged 48 (Y.C. 880912). Apart from hypertrophy of the right ventricle (B), the conventional roentgenogram does not differ from that in uncomplicated atrial septal defect (A). Cusps of the pulmonary valve are fused into a dome (arrows in B) with a central orifice. CSV, crista supraventricularis, I, infundibulum, PA, pulmonary artery.

diographic examination had not been made.

Incompetence of the atrioventricular valves cannot be established by this method, but requires separate injection of contrast medium into the ventricles if it is to be demonstrated on angiocardiology. In such examinations, lack of regurgitation of contrast medium into the atrium presumably rules out incompetence of the valves (Fig 436b). Positive findings must be interpreted with caution, in view of the fact that closure of the valves may be prevented by the catheter. Grant *et al* (298) have chosen to introduce the catheter into

the left ventricle via the aorta, which would seem to obviate this source of error.

In four of our cases, associated valvular pulmonary stenosis was visualized by injection of contrast medium into the right ventricle. The stenosis presented the typical appearance of a dome with a central orifice (Figs 437 and 438). In two other cases, in which angiocardiology examination was performed by injection into the left atrium, the contrast medium was so greatly diluted during passage into the right atrium and ventricle that the stenosis could not be identified. Slight infundibular stenosis was visualized in one case.

## Persistent Ostium Atrioventriculare Commune

**PERSISTENT OSTIUM** atrioventriculare commune is a malformation arising through underdevelopment of the dorsal and ventral atrioventricular endocardial cushions, so that they fail to fuse. As a result, the embryonic atrioventricular canal persists, and fusion of the septum primum with the atrioventricular cushions does not take place. The omission of the latter process causes a large defect in the lower part of the atrial septum, corresponding to the ostium primum, as well as in the superior region of the ventricular septum, in its membranous part. The atrial septal defect has a typical crescentic shape, and the septum stretches in an arch across the atrioventricular canal. The cusps are invariably deformed. Both the anterior mitral cusp and the septal tricuspid cusp are cleft as far as the base. This cleft continues through the superior part of the ventricular septum. Sometimes there is a common atrioventricular valve, with an anterior and a posterior cusp, which hang down into both ventricles (Fig. 443b). The differentiation from ostium primum defects has been discussed on page 415.

The atrioventricular cusps are usually incompetent. Consequently, there is not only a shunt between the right and the left side of the heart, but also regurgitation from the ventricles to the atria. Since the chambers of the right side of the heart offer lower resistance to filling than those of the left

side, a dominantly left to right shunt takes place. Presumably, the blood is shunted not merely from the left atrium to the right and from the left ventricle to the right, but also directly from the left atrium to the right ventricle during ventricular diastole, and from the left ventricle to the right atrium during ventricular systole. If the defect is extremely large, there are possibilities of a bidirectional shunt, and in cases with high pulmonary vascular resistance a dominantly right to left shunt can occur.

This malformation is severe and often leads to heart failure at an early age. More than half the patients die during their first year of life and only a few survive until adult age (216, 138, 502, 680). The malformation is frequently associated with mongolism (216, 265, 649).

We have seven such cases in our series. mongolism was present in one of them. Autopsy was performed in four cases. Three patients are still alive.

### CLINICAL FEATURES

The chief symptoms and physical findings in our cases may be inferred from Table 9. The course was severe, with early appearance of cardiac failure and death in four cases. All the patients were incapacitated and physical development was usually retarded. Cyanosis was present in all but one case, but was not prominent. All had

TABLE 9.—PERSISTENT OSTIUM ATRIOVENTRICULARE COMMUNE  
SYMPTOMS AND PHYSICAL FINDINGS IN 7 CASES

CASE	AGE AT DEATH	HISTORY AND GENERAL CONDITION	CYANOSIS	DYSPNEA	CARDIAC FINDINGS
M.B. 500121 (girl)	4 yr. 4 mo	Heart disease detected at age 4 mo; development normal, since age 4, unable to play like other children, past 3 months, successive deterioration, confined to bed, edema and liver enlargement	Slight in recent months	Mod	Precordial bulge; parasternal lift, acc. 1st sound; acc. 2nd sound over pulm. area, systolic murmur (grade 4), max. over apex, peripheral pulses weak
B.N. 530908 (girl)	1 yr.	Poor weight gain, cannot stand with support but can sit, 1 attack of unconsciousness at 6 mo., edema earlier, disappeared after digitalization	Slight since age 2 mo	Mod	No precordial bulge; acc. 2nd sound over pulm. area; no murmur; peripheral pulses weak
B. 540421 (boy)	2 mo	Mongoloid, hospitalized from birth until death, poor weight gain, gradual deterioration, last few weeks, too feeble to take the breast, tube fed	Slight, disappeared on breathing O <sub>2</sub>	Mod.	From age 2 wk., moderately loud systolic murmur to right of sternum, peripheral pulses strikingly weak
L.O.F. 461018 (boy)	Alive 8 yr. 7 mo	Retarded physical development, fatigued during slight exercise, unable to play like other children, never edema	Slight, periodic	Mod. on exertion	Precordial bulge; parasternal lift; thrill, acc. 2nd sound and grade 3 systolic murmur over pulm. area; pansystolic murmur over apex transmitted to left axilla; mid-diastolic murmur over apex
I.K. 530414 (girl)	Alive 2 yr. 10 mo	Poor weight gain first year, since then improvement, started to walk at 18 mo., only slightly incapacitated, no edema, but liver enlargement	0	Slight on exertion	Precordial bulge, heaving apex beat, acc. 2nd sound over pulm. area, pansystolic and mid-diastolic murmur over apex
B.D. 560308 (boy)	7 mo	Poor weight gain, acute heart failure at age 7 mo., with pulmonary edema and liver enlargement	Slight at age 7 mo	Mod since age 3 mo	No precordial bulge; grade 2 systolic murmur over apex, peripheral pulses weak
A.K. 520426 (girl)	Alive 3 yr. 1 mo	Repeated respiratory infections, unable to run, no edema, but liver enlargement	Slight since birth	Mod. on exertion	Slight precordial bulge; parasternal lift; acc. 2nd sound and systolic murmur over pulm. area, pansystolic and mid-diastolic murmur over apex

dyspnea, either at rest or on exertion. The second sound over the pulmonary area was accentuated. In one case there was no murmur, but in most of the others a systolic murmur was heard over the pulmonary area, indicating an increased pulmonary flow, as well as an apical systolic murmur, caused by regurgitation in the atrioventricular valves. The peripheral artery pulse was

small in the most severe cases, as an expression of a low output in the systemic circulation.

**ELECTROCARDIOGRAPHY.**—In ostium primum defects, both with and without inter-ventricular communication, the electrocardiogram is often characteristic, with an incomplete right bundle-branch block in combination with left axis deviation (cf. p

424). In persistent ostium atrioventriculare commune, the interventricular communication usually results in high pressure in the right ventricle, consequently, electrocardiographic signs of right ventricular hypertrophy are often found (Fig. 439). In cases with mitral regurgitation, left ventricular hypertrophy may also be present.

In our series left axis deviation was pres-

#### ROENTGENOLOGIC EXAMINATION

The roentgenologic findings in this cardiac malformation have only rarely been commented on in the literature (24, 488, 566, 650).

The roentgenologic appearance in four of our seven cases is illustrated in Figures 440-442. It was characterized by enlarge-

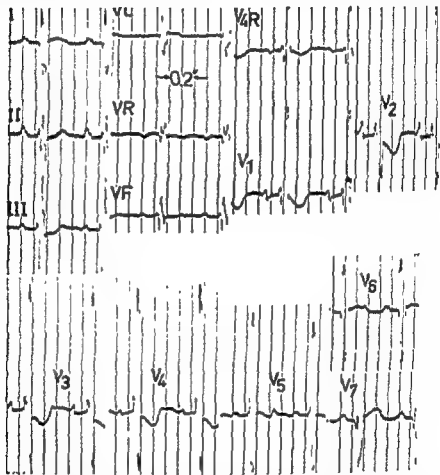

Fig. 439.—Electrocardiogram in persistent ostium atrioventriculare commune Girl, aged 4 (M.B. 500121). Cardiac failure was present, and she was taking digitals.

ent in five cases. Thus this feature was lacking in two cases, in which the diagnosis was verified at autopsy. An incomplete right bundle-branch block was present in five cases, hypertrophy of only the right ventricle in three, hypertrophy of only the left ventricle in one, and combined hypertrophy in two cases. High, peaked P waves were recorded in four cases. A prolonged P-R interval has often been found (656), but in our series the interval was normal.

ment of the right side of the heart, dilatation of the main trunk of the pulmonary artery and its central and peripheral branches, and a considerably increased heart volume. In contrast to other writers (265), we do not consider that any special features are present in the frontal view which permit a differential diagnosis from uncomplicated atrial septal defect.

The dilatation of the right atrium was marked and was most pronounced in the



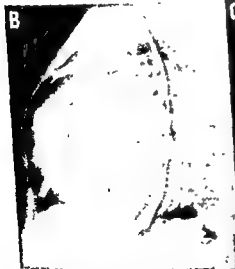

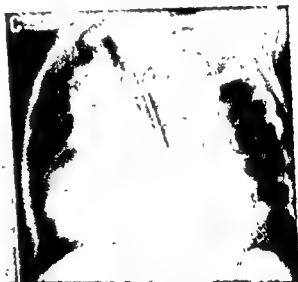

Fig. 440g — Persistent ostium atrioventriculare commune. Girl, aged 4 (M.B. 500121). Heart volume increased to more than double, great enlargement of right atrium and ventricle, long contiguity of surface of ventricle to anterior wall of thorax, greatly increased vascularity of lungs, no enlargement of left atrium



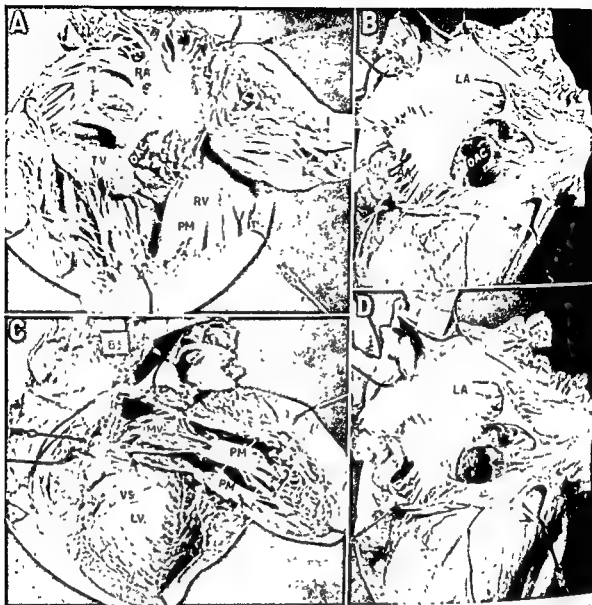

**Fig. 440b.**—Same case as in Figure 440a. Large defect in caudal part of atrial septum (OAC in A and B) and in cranial parts of ventricular septum. Cusps of the mitral valve extend through the ventricular septal defect (the arrow in C) into the right ventricle and are partly fused with cusps of the tricuspid valve. Medial and anterior cusps of the tricuspid valve are greatly malformed (arrow in A)—small, thick, nodulated, with short chordae tendineae. Right atrium is extremely large, and trabeculae greatly hypertrophied. Wall musculature is also thickened. Left atrium of normal size, no thickening of its wall. Papillary muscles of the greatly enlarged right ventricle are fused and run in an abnormal direction, considerable hypertrophy of trabeculae and wall muscles. Slight hypertrophy of trabeculae of left ventricle. Cusps of mitral valve slightly thickened. LA and RA, left and right atria, LAA, left auricular appendage, LV and RV, left and right ventricles, MV, mitral valve, OAC, persistent ostium atrioventriculare commune, PM, papillary muscle, TV, tricuspid valve, VS, ventricular septum.

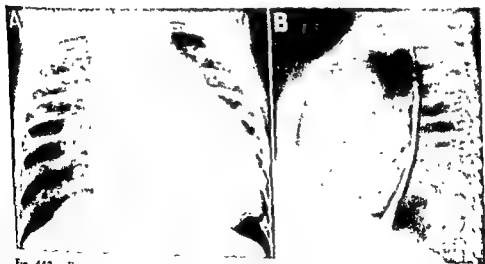

Fig. 442 — Posterior mediastinal mass.  
 See Figure 443  
 ventricle, great



cases in which severe heart failure had developed.

There was increased contiguity of the right ventricle to the anterior wall of the thorax, as in dilatation. The apex was upturned in the cases in which enlargement and hypertrophy of both the right and the left ventricle were found at autopsy. The size of the left ventricle could not be estimated by roentgenologic examination in any of the cases. The main trunk of the pulmonary artery exhibited increased pulsations in those cases in which evaluation was not hampered by the thymus. Since most of the patients were infants, the width of the aorta was somewhat difficult to judge. Only in one case could the aorta be visualized clearly and was seen to be of ordinary width. In the other cases it was presumably narrow, this was confirmed in the four autopsied cases.

In four cases the left atrium was not enlarged, in two there was suggested enlargement, and in the remaining case the atrium was definitely dilated. Enlargement or lack of enlargement of the left atrium showed no definite relation to the presence or absence of mitral incompetence, studied by selective angiocardiography. Friedman and Ash (205), like Taussig (650), have pointed out that it is not uncommon to find no enlargement of the heart in asymptomatic patients. In most cases, however, the enlargement is moderate or considerable.

### CARDIAC CATHETERIZATION

Since the communication between the right and left side of the heart is on the level of the atrioventricular plane, it may be of diagnostic value to make a careful study under fluoroscopy of the position of the catheter on passage through the defect (cf. p. 447). A patent foramen ovale is not infrequently present as well, and if the catheter passes through it, the malformation may be misinterpreted as a foramen ovale defect. A left to right shunt not only at atrial level, but also at ventricular level, has been stated to indicate a persistent os-

tium atrioventriculare commune (681). In our experience, however, this is often found in isolated atrial septal defect as well. In our foramen ovale defects, an average 25 per cent of the left to right shunt took place at ventricular level. This is because, during the phase of rapid filling, the blood from the left atrium flows through the defect down toward the tricuspid orifice, without any effective mixing with the blood in the right atrium.

In persistent ostium atrioventriculare commune, pulmonary hypertension usually is present, and the arterial oxygen saturation is often decreased. Both these findings are unusual in uncomplicated atrial septal defect in children. Consequently, if a left to right shunt, mainly at the atrial level, is found in combination with pulmonary hypertension and somewhat decreased arterial oxygen saturation, the first suspicion should be of a persistent ostium atrioventriculare commune. Selective angiocardiography is, however, necessary for a definite anatomic diagnosis.

Cardiac catheterization was performed in six of our cases. Table 10 shows the results in five of them. In case M.B. 500121, there was severe cardiac failure, the pressure was raised in both the right and the left atrium (13 and 16 mm Hg, respectively), as was the pressure in the right ventricle, which was systemic. The blood-gas analysis did not provide any reliable data regarding the shunts, owing to the poor condition of the patient, with irregular respiration and periodic cardiac arrhythmia. The arterial oxygen saturation was exceedingly low (52 per cent).

The right ventricular pressure was raised in every case. In two cases the catheter could not be advanced into the pulmonary artery, but the presence of pulmonary stenosis could nevertheless be ruled out. This was partly because the PCA pressure was high and partly on account of the physical signs and the angiocardiographic findings.

The left to right shunt was large, and in all but one case a moderate right to left shunt was also present.

TABLE 10—PERSISTENT OSTIUM ATRIOVENTRICULARE COMMUNE. FINDINGS ON CARDIAC CATHETERIZATION IN 5 CASES\*

Case	O <sub>2</sub> Content, vol. %						Pressures, mm Hg					
	IVC	IVC	RA	RV	PA	PV	A		V		IV	
							Mean	Diast.	Mean	Diast.	Mean	End-diast.
BN 530508	85	103	105	118	122	101	75	164	—	—	—	—
LOF 461018	104	—	122	—	—	100	89	167	5	—	4	96
IK 530414	104	115	110	155	—	—	—	189	6	10	—	—
BD 560308	70	74	103	106	111	—	81	137	10	56	3	—
AK 520426	74	99	88	120	117	—	95	135	3	56	4	—
	85	104	113	123	—	148	82	158	5	64	10	—

\*For abbreviations see Table 1, p. 119 †Data from catheterization performed one year earlier

## ANGIOCARDIOGRAPHY

At venous (peripheral) angiocardiology, rapid, lengthy opacification of all the chambers of the heart is a characteristic feature, as pointed out by Gasul (272), Goodwin *et al.* (286), and Abrams and Kaplan (4). It is obvious that no details of the pathologic anatomy beyond those apparent from ordinary roentgenologic examination are disclosed by this procedure.

A thorough, selective examination implies that both the atrial and the septal defect are depicted. Experience shows that this requires two injections of contrast medium, one into the left atrium and the other into one of the ventricles. We performed selective angiocardiology in six of our cases, but confined the examination to a study of the ventricle, since the existence of an atrial septal defect had been fully evidenced at catheterization. The catheter for injection was introduced into the left ventricle in three cases and into the right ventricle in the other three. In two of the cases, the movement of the catheter during injection permitted the direct conclusion that the atrioventricular orifice was a common one. For, in one of them the catheter tip passed from the right ventricle to the left during angiocardiology (Fig. 443a), and in the other it passed in the opposite direction.

In two of the three cases in which left ventricular injection was made, the ventricular septal defect was directly visualized (Fig. 444b), and in one of them definite reflux to the left atrium was established. In the third case, the catheter was rapidly repelled into the right atrium at the beginning of injection, so that all four chambers of the heart were filled, and then appeared during prolonged opacification.

When the contrast medium was injected into the right ventricle, the ventricular septal defect was clearly visualized in two cases (Fig. 443a), and a distinct reflux to the left atrium was observed in one of them. Severe cardiac failure was present in the remaining case. Emptying of the greatly



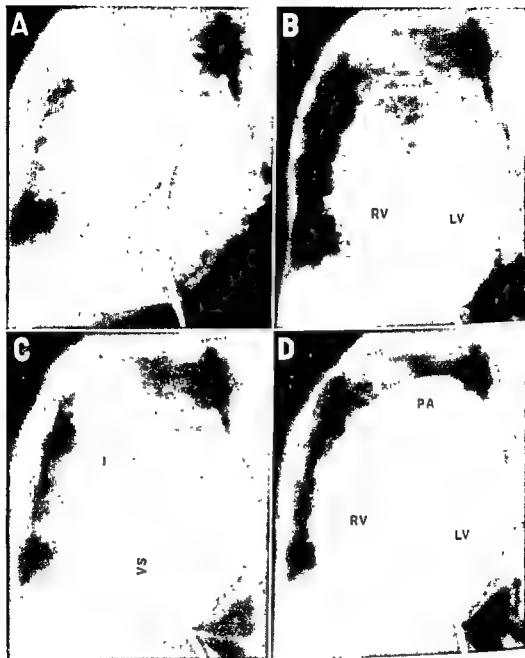

**Fig. 443a.**—Persistent ostium atrioventriculare commune. Girl, aged 1 year (B N, 530908). A and E, the catheter, introduced into the right atrium, advances into the left ventricle and continues, via the ventricular septal defect, into the right ventricle. B and F, during injection, the catheter tip recoils into the left ventricle. Most of the contrast medium in both ventricles passes into the pulmonary circulation (C and G, D and H), only a small quantity passes into the narrow ventricles are large, but the right is larger than the left. left and right ventricles, PA, pulmonary artery, VS, ven-

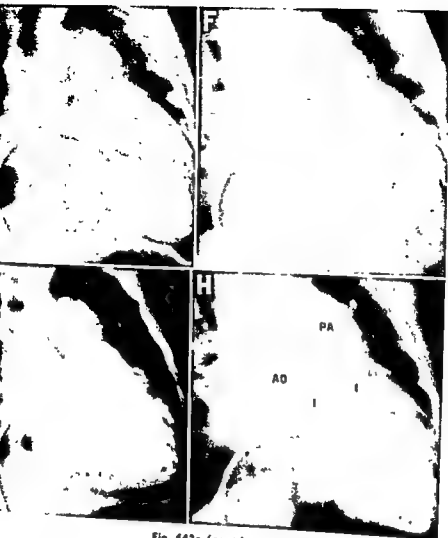

Fig 443a (cont )



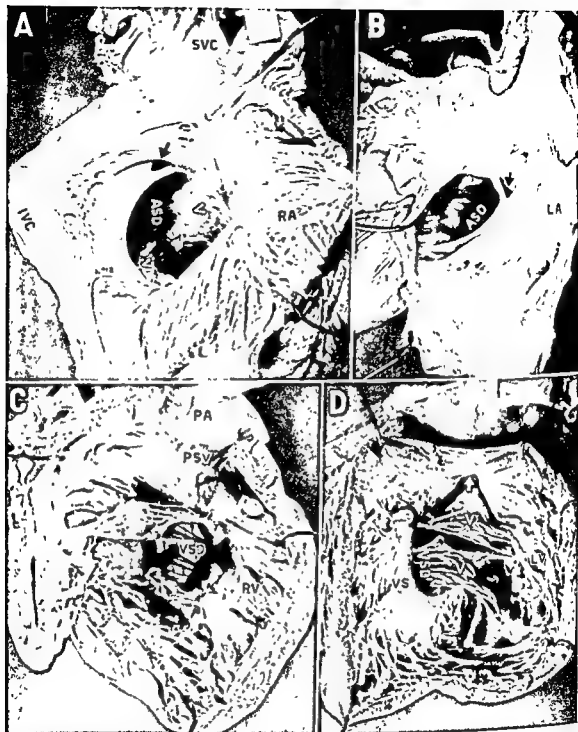

Fig. 443b.—Same case as in Figure 443a. Large defect in caudal part of the atrial septum (ASD) with posterior cusps are present. The cusps are attached to the same size, and the left is of normal size. The pulmonary artery is wide and aorta (arrow in D) and SVC, inferior and superior right ventricles, PA, pulmonary valves, VSD, ventricular septal defect.



**Fig 444a** — Persistent ostium atrioventriculare commune. Girl, aged 6 months (B P. 570331). Considerable enlargement of the heart with great dilatation of right ventricle and slight enlargement of left. Right ventricle has hypertrophic shape. Greatly increased blood volume in pulmonary circulation.



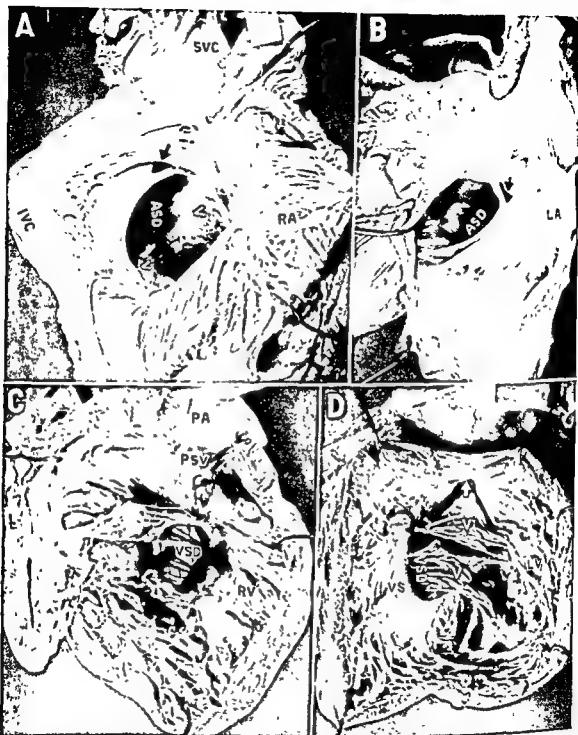

**Fig. 443b**—Same case as in Figure 443a. Large defect in caudal part of the atrial septum (ASD) and small defect at site of the foramen ovale (arrows in A and B). Atria communicate with ventricles through a common orifice. Around the orifice are four cusps, two anterior and two posterior, their medial segments are partially fused, giving the impression that only two large cusps are present, one anterior and one posterior. A large number of the chordae tendineae of the cusps are attached to the margin of a large ventricular septal defect. Both ventricles are of the same size, and thickness of their walls is the same. The right atrium is large, with powerful trabeculation; the left is of normal size. The right ventricle is large, with powerful trabeculation and aorta (arrow in D). SVC, inferior and superior ventricles, PA, pulmonary, VSD, ventricular septal defect.

## Communication Between Left Atrium and Coronary Sinus

SINCE the anterior cardinal vein is in intimate contact with the dorsal wall of the left atrium, a communication between this vessel and the left atrium can arise during fetal life. It has not yet been elucidated whether this communication arises on account of abnormal development of the atrial sinus region, or whether it is due to an impediment to emptying of the cardinal vein in question, with resulting dilatation of a thebesian vein. In most of the cases described in the literature, there has been either a demonstrable impediment to outflow in the form of partial obliteration of the coronary sinus (43, 483, 520, 647), usually close to its entry into the right atrium, or constriction or atresia of the left innominate vein (43, 353). In the former case, the cardinal vein has opened into the left atrium through an orifice usually devoid of a valve (43, 353, 358). A similar anomalous entry of the left posterior cardinal vein has also been described (119). In cases in which pressure measurements have been made, higher pressure has been recorded in the veins drained by the left superior vena cava than in the rest of the venous system (353). This is because the pressure is higher in the left atrium than in the right.

In those cases in which the coronary sinus has a free outflow to the right atrium, the anterior cardinal vein communicates with the left atrium, but drainage to the

right atrium takes place via the coronary sinus. Consequently, there is no rise in pressure in the cardinal vein. Owing to the higher pressure in the left atrium, there is a left to right shunt to the coronary sinus. The hemodynamic conditions are the same as in atrial septal defects. The communication

described a additional case in a thorough study of the literature. Weidman *et al* (691) mentioned the existence of this anomaly, but gave no references and reported no case of their own.

In one of our cases with mitral atresia and intact atrial septum, the left atrium was drained entirely through such a communication with the coronary sinus (see p 739). Our series also contains two cases in which the diagnosis could be made by means of cardiac catheterization and angiocardiography. One of the patients also had a functionally unimportant coarctation of the aorta, and in the other a persisting left superior vena cava opening into the coronary sinus was demonstrated. The salient features were as follows

BOY, AGED 10 YEARS (P H 450612) — Heart disease — at age cardiac character mainly s s k



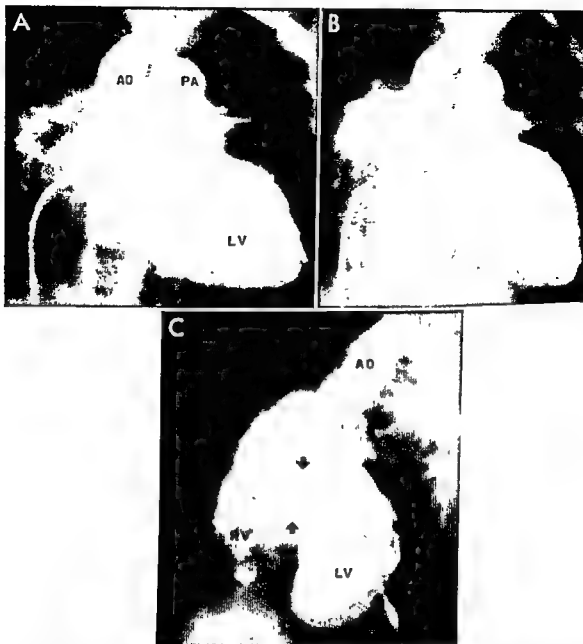

Fig. 444b.—Same case as in Figure 444a. The catheter tip has passed from the right atrium into the left ventricle (LV) through an ostium primum and an atrioventricular orifice common to the two ventricles. Large ventricular septal defect (between arrows in C) and passage of contrast medium into right ventricle (RV). Pulmonary artery (PA) somewhat wider than aorta (AO). VS, ventricular septum.

dilated right ventricle took place so slowly in this case, and the contrast medium was so greatly diluted, that no diagnostic data of value were obtained.

In all except the last-mentioned case, a

left to right shunt was demonstrated at the atrial level after passage of the contrast medium through the pulmonary circulation, providing additional evidence of a concomitant atrial communication.



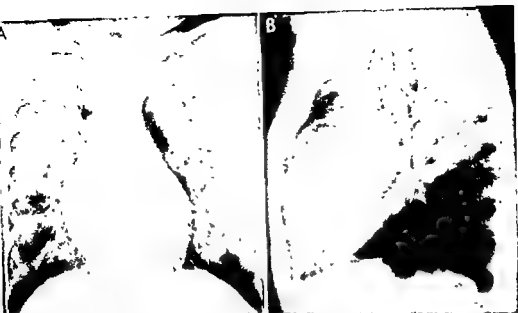

Fig 445a.—Communication between left atrium and coronary sinus. Boy, aged 10 (P.H. 450612). Enlargement of right atrium and ventricle. Moderately increased blood volume of lungs, with no marked enlargement of left atrium.

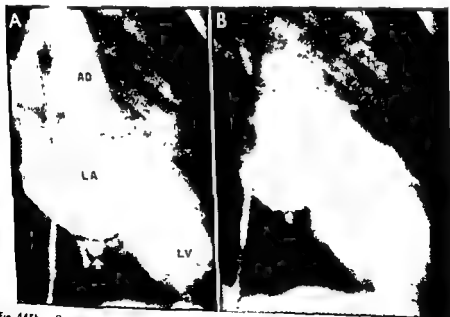

Fig 445b.—Same case as in Figure 445a. Catheter tip in right atrium.

distinctly palpable. The electrocardiogram was normal.

**GIRL, AGED 15 (E.J. 420909).**—Heart disease was detected at a mass miniature-roentgenologic examination at age 12 years. She has never had any cardiac symptoms. Physical examination showed slight parasternal pulsations, a widely split second sound (0.08 sec), a grade 3, fairly high-frequency systolic murmur over the pulmonary area, and a low-frequency mesodiastolic murmur over the apex. The blood pressure was 125/80 mm Hg. The electrocardiogram showed an incomplete right bundle-branch block.

### ROENTGENOLOGIC EXAMINATION

In both cases the roentgenologic appearance was the same as in uncomplicated atrial septal defect. It was characterized by enlargement of the right atrium and dilatation of the right ventricle, as well as by a dilated pulmonary artery with wide central and peripheral branches. A remarkable feature was that the left atrium was slightly dilated in one case. The presence of mild coarctation of the aorta in one case and a persistent left superior vena cava in the other could not be established until cardiac catheterization and angiocardiology were done.

### CARDIAC CATHETERIZATION

In the first case (P.H.) the catheter passed into the left atrium through a patent foramen ovale. According to angiocardiology examination with injection of contrast medium into the left atrium, the valve covered the opening completely. Oxygen saturation of the blood in the left atrium and brachial artery was normal (96 per cent). A small left to right shunt was present at the atrial level. The oxygen saturation of the pulmonary artery blood was 78 per cent, and the ratio of pulmonary to systemic flow was 1.5:1. The coronary sinus was not catheterized, and the diagnosis was made on the basis of the angiocardiology findings.

In the second case (E.J.) the catheter could not be advanced from the right atrium into the left, although it had been introduced into a leg vein. From the left

arm, the catheter passed through a persistent left superior vena cava into the coronary sinus and right atrium, and thence into the right superior vena cava. The oxygen saturation of the blood in both caval veins was the same (67 per cent). Far down in the left superior vena cava, at the opening of the coronary sinus, a great mixture of arterial blood was obtained (saturation 89 per cent). The catheter could be advanced from this position into the left atrium and thence into the left ventricle, where the blood had normal oxygen saturation (98 per cent). A large left to right shunt was present. The oxygen saturation of the blood in the right atrium, right ventricle, and pulmonary artery was 90 per cent, and the ratio of pulmonary to systemic flow was 2.8:1. The pulmonary artery pressure was normal (29/11 mm Hg). The diagnosis could be made on the basis of these observations, and the anatomic details of the malformation were demonstrated with the help of angiocardiology examination.

### ANGIOCADIOGRAPHY

In one case (P.H.) the contrast medium was deposited in the left atrium. The injection was made into a catheter advanced through the foramen ovale. Leakage through the foramen ovale was inappreciable, and the absence of any further communication in the atrial septum was demonstrated. Early filling of the coronary sinus was observed, evidently via a communication with the left atrium. The actual communication was not visualized. Opacification of the right atrium was due entirely to the inflow of contrast medium-mixed blood from the coronary sinus. The passage of an interatrial shunt via the coronary sinus could thus be demonstrated by angiocardiology (Fig. 445).

In the other case (E.J.) the contrast medium was injected into the left superior vena cava, which emptied into the greatly dilated coronary sinus. Slightly proximal to the confluence of the flows in the sinus, great dilution of the contrast medium was



Fig 445a — Communication between left atrium and coronary sinus. Boy, aged 10 (PH 450612). Enlargement of right atrium and ventricle. Moderately increased blood volume of lungs, with no marked enlargement of left atrium

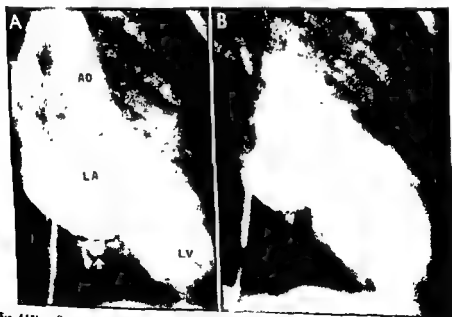

Fig 445b — Same case as in Figure 445a. Catheter tip advanced into left atrium. LA, left atrium; LV, left ventricle.



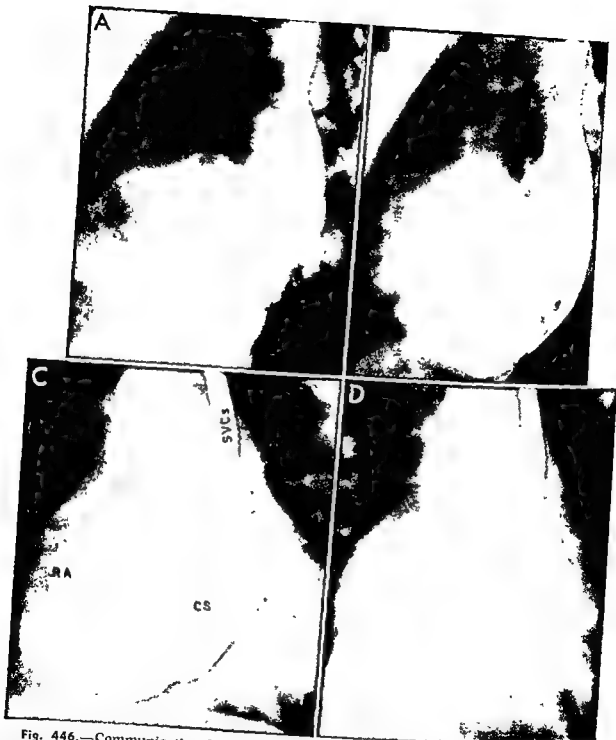

Fig. 446.—Communication between left atrium and coronary sinus. Girl, aged 15 (EJ 420909). Injection of contrast medium into left superior vena cava (SVCs). This vessel opens into a greatly dilated coronary sinus (CS), which communicates with the left atrium. A large quantity of blood is shunted from the left to right atrium through this communication. This causes the considerable dilution of contrast medium in the coronary sinus. RA, right atrium.

observed, it was due to inflow of blood un-mixed with contrast medium from the left atrium (Fig. 446). After passage of the medium through the pulmonary circulation and opacification of the left atrium, the coronary sinus was once more visualized. The left upper pulmonary vein

opened to the right of the left superior vena cava; the other veins had the ordinary opening into the atrium. These findings, together with the observations at cardiac catheterization, unquestionably indicated the presence of a communication between left atrium and coronary sinus.

IF ONE or several but not all of the pulmonary veins are drained into the right atrium or a systemic vein, the hemodynamic situation is identical with that in atrial septal defect. If, on the contrary, all blood from the lungs is drained into the right side of the heart, there is complete mixing of the arterial and venous blood. A communication between the right side and the left side of the heart then becomes a prerequisite for life

#### A. COMPLETE ANOMALOUS DRAINAGE

This malformation presents a characteristic syndrome, and detailed descriptions of its hemodynamics have been given in recent years (268, 382, 613, 697). The most common variant is drainage of the pulmonary veins into a persisting left superior vena cava, followed in order by drainage into the coronary sinus, the right atrium, the right superior vena cava, or, less frequently, the portal vein or the ductus venosus (99, 111, 178, 210, 215, 268, 382, 498, 596, 613, 697, 706). Such malformations are considerably more usual than was formerly supposed, formerly they were, in all probability, easily overlooked when autopsy was done.

Our series includes 11 cases. In seven of them, the pulmonary veins were drained into a persisting left superior vena cava,

which communicated with the right superior vena cava. In two cases, the pulmonary veins emptied into the coronary sinus, and in two cases, into the right atrium. In addition, we had one case with complete anomalous venous return, mitral atresia, single ventricle, and transposition of the aorta. It is reported in detail in Chapter 25, on Mitral Atresia.

#### CLINICAL FEATURES

The malformation is severe and death often occurs before 1 year of age. However, an increasing number of patients who have reached adult age have been reported on (111, 210, 268, 291, 489, 502, 596, 613, 643, 697). The prognosis is mainly determined by the size of the interatrial communication. The malformation can be compared to a common atrium in association with a varying degree of mitral stenosis, an intact atrial septum then corresponding to atresia of the mitral orifice and a very large atrial septal defect corresponding to a normal mitral valve.

The clinical features are also dependent on the size of the pulmonary flow. This is usually exceedingly large. The arterial oxygen saturation is then only inappreciably decreased and the patient is not cyanotic. The pulmonary flow is smaller in cases with complicating high pulmonary vascular resistance or pulmonary stenosis, and the

arterial oxygen saturation may be so low that cyanosis appears. Even these patients may reach a relatively high age, provided that the interatrial communication is so large that a relatively normal systemic flow can be maintained.

If the interatrial communication is very small, heart failure appears as early as the first year of life. Only a small proportion of the blood returned to the heart from the pulmonary and systemic circuits can pass through the atrial septal defect. The stroke volume of the left ventricle is therefore

were the main clinical features. Edema developed a few weeks before death. One patient was operated on at the age of 6 months, when heart failure had just started to develop. She died two days later. The autopsy findings in two of the cases may be inferred from Figures 451b and 453b.

The course was less severe in the other patients. One of them had been cyanotic since birth; in this case associated pulmonary stenosis was present. Cyanosis appeared in four cases after one year of age, but was only of mild degree. Two patients

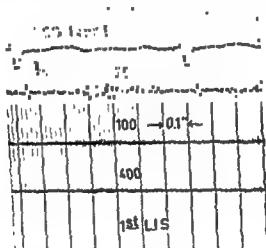

Fig. 447.—Phonocardiogram in complete anomalous drainage of pulmonary veins. Boy, aged 8 (M.M. 460108). A typical continuous murmur is recorded over the first left interspace (L.I.S.). Boxed figures denote degree of amplification, other figures denote standard frequencies of the filters.

small. Although the arterial oxygen saturation is high, the systemic flow is inadequate. Right ventricular failure develops, the pulmonary flow then decreases, and arterial oxygen saturation falls. The pressure rises in both the pulmonary and the systemic veins, and peripheral edema as well as pulmonary edema appears. This state rapidly leads to death.

Four of our 11 patients had this severe course, with a fatal outcome during the first two years of life. The heart disease was detected soon after birth, because of a murmur. Poor weight gain, dyspnea, increased fatigability, slight cyanosis on exertion, and repeated

had cyanosis on exertion only. They all had dyspnea and increased fatigability of such degree that they were definitely disabled. No edema had been present.

The cardiac findings were characterized by a precordial bulge, parasternal lift, and a systolic murmur over the pulmonary area. The second sound over the pulmonary area was split, and the pulmonary component was accentuated. In two cases a venous hum was also audible. It is a frequent occurrence in this malformation (382, 613). Figure 447 shows that the murmur is of the same nature as that in patent ductus arteriosus.



~ IF ONE or several but not all of the pulmonary veins are drained into the right atrium or a systemic vein, the hemodynamic situation is identical with that in atrial septal defect. If, on the contrary, all blood from the lungs is drained into the right side of the heart, there is complete mixing of the arterial and venous blood. A communication between the right side and the left side of the heart then becomes a prerequisite for life

#### A. COMPLETE ANOMALOUS DRAINAGE

This malformation presents a characteristic syndrome, and detailed descriptions of its hemodynamics have been given in recent years (268, 382, 613, 697). The most common variant is drainage of the pulmonary veins into a persisting left superior vena cava, followed in order by drainage into the coronary sinus, the right atrium, the right superior vena cava, or, less frequently, the portal vein or the ductus venosus (99, 111, 178, 210, 215, 268, 382, 498, 596, 613, 697, 706). Such malformations are considerably more usual than was formerly supposed, formerly they were, in all probability, easily overlooked when autopsy was done.

Our series includes 11 cases. In seven of them, the pulmonary veins were drained into a persisting left superior vena cava,

which communicated with the right superior vena cava. In two cases, the pulmonary veins emptied into the coronary sinus, and in two cases, into the right atrium. In addition, we had one case with complete anomalous venous return, mitral atresia, single ventricle, and transposition of the aorta, it is reported in detail in Chapter 25, on Mitral Atresia.

#### CLINICAL FEATURES

~The malformation is severe and death often occurs before 1 year of age. However, an increasing number of patients who have reached adult age have been reported on (111, 210, 268, 291, 489, 502, 596, 613, 643, 697). The prognosis is mainly determined by the size of the interatrial communication. The malformation can be compared to a common atrium in association with a varying degree of mitral stenosis, an intact atrial septum then corresponding to atresia of the mitral orifice and a very large atrial septal defect corresponding to a normal mitral valve.

The clinical features are also dependent on the size of the pulmonary flow. This is usually exceedingly large. The arterial oxygen saturation is then only inappreciably decreased and the patient is not cyanotic. The pulmonary flow is smaller in cases with complicating high pulmonary vascular resistance or pulmonary stenosis, and the

arterial oxygen saturation may be so low that cyanosis appears. Even these patients may reach a relatively high age, provided that the interatrial communication is so large that a relatively normal systemic flow can be maintained.

If the interatrial communication is very small, heart failure appears as early as the first year of life. Only a small proportion of the blood returned to the heart from the pulmonary and systemic circuits can pass through the atrial septal defect. The stroke volume of the left ventricle is therefore

were the main clinical features. Edema developed a few weeks before death. One patient was operated on at the age of 11 months, when heart failure had just started to develop. She died two days later. The autopsy findings in two of the cases may be inferred from Figures 451b and 453b.

The course was less severe in the other patients. One of them had been cyanotic since birth; in this case associated pulmonary stenosis was present. Cyanosis appeared in four cases after one year of age, but was only of mild degree. Two patients

Fig 447.—Phonocardiogram in complete anomalous drainage of pulmonary veins. Boy, aged 8 (M.M. 460108). A typical continuous murmur is recorded over the first left interspace (L1S). Bowed figures denote degree of amplification, other figures denote standard frequencies of the filters.

small. Although the arterial oxygen saturation is high, the systemic flow is inadequate. Right ventricular failure develops, the pulmonary flow then decreases, and arterial oxygen saturation falls. The pressure rises in both the pulmonary and the systemic veins, and peripheral edema as well as pulmonary edema appears. This state rapidly leads to death.

Four of our 11 patients had this severe course, with a fatal outcome during the first two years of life. The heart disease was detected soon after birth, because of a murmur. Poor weight gain, dyspnea, increased fatigability, slight cyanosis on exertion, and repeated respiratory tract infections

had cyanosis on exertion only. They all had dyspnea and increased fatigability of such degree that they were definitely disabled. No edema had been present.

The cardiac findings were characterized by a precordial bulge, parasternal lift, and a systolic murmur over the pulmonary area. The second sound over the pulmonary area was split, and the pulmonary component was accentuated. In two cases a venous hum was also audible. It is a frequent occurrence in this malformation (382, 613). Figure 447 shows that the murmur is of the same nature as that in patent ductus arteriosus.

In one patient, an 18-year-old girl, the

physical signs were the same as in pulmonary hypertension. The second sound was greatly accentuated and not split. Over the pulmonary area, only a faint systolic and a protodiastolic murmur were audible. She had been cyanotic since 5 years of age, initially only on exertion, but later at rest as well. Neither cardiac catheterization nor angiocardiology was performed. She died suddenly 18 months after examination.

larity of the lungs is marked, as an expression of the increased blood volume in the pulmonary circulation; the right ventricle and right atrium are enlarged, whereas the aorta is often narrow. The small size of the left atrium is not apparent on the plain roentgenogram. The enlarged right atrium presumably occupies part of the site of the left atrium, so that the decreased volume of the latter chamber is compensated for

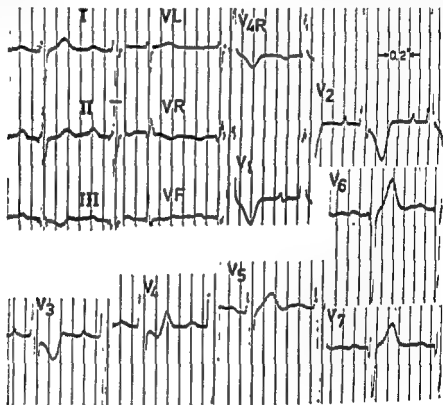

Fig. 448.—Electrocardiogram in complete anomalous venous return. Boy, aged 7 (TA 470220)

Autopsy showed marked changes in the small pulmonary arteries, with obliteration of the lumen in large areas.

On the electrocardiogram the salient features were marked right ventricular hypertrophy, an incomplete right bundle-branch block, and tall P waves over the right precordium (Fig 448)

#### ROENTGENOLOGIC EXAMINATION

The features common to the different types are due to the left to right shunt. The pulmonary artery is dilated and the vascu-

larity of the lungs is marked, as an expression of the increased blood volume in the pulmonary circulation. The heart volume is increased.

1. PULMONARY VEINS OPENING INTO PERSISTENT LEFT SUPERIOR VENA CAVA—The specific roentgenologic appearance is characterized by great dilatation of the superior part of the mediastinum, caused by the aneurysmally dilated venae cavae (382, 650, 697). The veins are widened, particularly anteriorly and laterally, and the dilatation is usually fairly symmetrical in the frontal view (Figs. 449 and 450). The expansion of the veins may occasionally be more pronounced on the left side. Keil





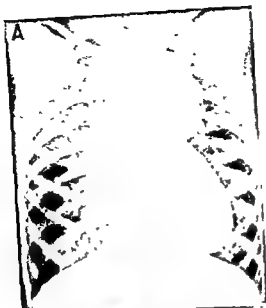

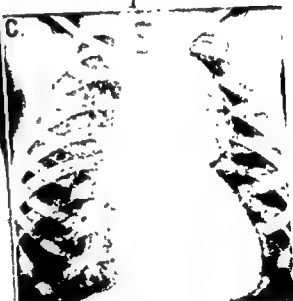

Fig. 450.—Complete anomalous venous return via left superior vena cava and valvular pulmonary stenosis. Boy, aged 7 (T.A. 470220), see Figure 457. Great dilatation of left and right superior venae cavae, enlargement of right atrium and ventricle without signs of hypertrophy, apex rounded but not upturned, greatly increased vascularity of lungs; no enlargement of left atrium; moderate increase in heart volume.

*et al.* (382) have pointed out that these typical roentgenologic features may be lacking during the first months of life.

In six of our seven cases (Figs 449-452) the roentgenologic appearance was characteristic in every respect. The dilatation of the venae cavae was so great that the aortic arch and pulmonary artery could not be visualized without overlapping. The pulsations in the venae cavae were small. Otherwise, all those features characteristic of a left to right shunt at the atrial level were

appendage and partly along the atrioventricular border, were enormously dilated. It may be inferred from Figure 453a that this dilatation, present in one of the cases, simulated enlargement of the left atrium and its appendage, whereas, in reality, the atrium was small. The right atrium and ventricle were greatly dilated, as were the pulmonary artery and its central and peripheral branches. The shape of the aorta was normal. In Taussig's case, as in our other two cases, no corresponding dilatation at the site of the left atrium was seen on roentgenologic examination.

**3 PULMONARY VEINS OPENING DIRECTLY INTO THE RIGHT ATRIUM**—The roentgenologic appearance was in agreement with that in a large atrial septal defect (Fig. 456).

age of 1 year (Figs. 451a and 452). In the remaining case the diagnosis could be established only at autopsy, at 18 months of age.

The abnormal course of the pulmonary veins and the presence of a common venous trunk draining into the vena cava could not be demonstrated on plain roentgenograms, but only with the help of angiocardiology.

Blumenthal *et al.* (76) found, at repeated examinations of patients with various forms of complete abnormal venous return, that the heart had the normal size at birth and underwent successive, marked enlargement during the following months, with a coincident increase in vascularity of the lungs, which was remissive of the conditions in transposition of the great vessels, a typical feature in some of our cases.

**2. PULMONARY VEINS OPENING INTO THE CORONARY SINUS**—Taussig (650) has described the roentgenologic findings in this anomaly. Snellen and Albers (613) mentioned a case, verified at autopsy, with an identical roentgenologic appearance. In two of our cases, the diagnosis was established post mortem (Figs 453b and 454). All the pulmonary veins opened into the lower part of the left superior cardinal vein, corresponding to the oblique vein of Marshall and the coronary sinus (Fig. 455). These veins, which, even normally, run partly in the posterior wall of the left atrium (see Fig 3a, p 4), partly behind the auricular

## ELECTROKYMOGRAPHY

See page 515

## CARDIAC CATHETERIZATION

In this condition, the anatomy can often be established by means of passage of the catheter into the abnormal pulmonary veins. The other most characteristic finding is the same oxygen content in samples from all the chambers of the heart, the pulmonary artery, and the aorta.

Cardiac catheterization was performed in eight of our cases. Anatomic pulmonary stenosis was present in two cases, but a pressure gradient was found in other cases as well (Table 11). This is in agreement with the usual findings in the presence of an increased flow through the pulmonary orifice (see p. 120). The arterial oxygen saturation was lower in the cases with pulmonary stenosis or any marked rise in pulmonary artery pressure. In two cases (R.J. 520127 and L.J. 560707) the pressure in the right atrium was raised (mean pressure 9 mm Hg). Both patients died within a month of the appearance of heart failure.

Swan *et al.* (643) found that the oxygen saturation of the pulmonary artery blood often exceeds that of the systemic blood by a few per cent, indicating a preferential



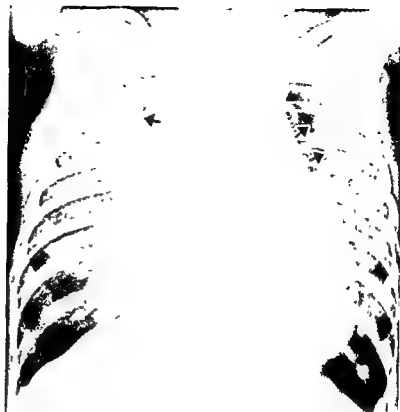

**Fig. 451a.**—Complete anomalous venous return via left and right superior venae cavae. Boy, aged 1 yr (R J 520127). Typical appearance, with dilatation of left superior vena cava (arrows on right), right superior vena cava (arrow on left), right atrium and ventricle, and greatly increased vascularity of lungs. No enlargement of left atrium was seen in lateral projection.

**Fig. 451b** —Same case as in Figure 451a. Greatly enlarged right ventricle occupies entire anterior portion of the heart (A) its bands and the trabeculae (E) sally (D). Right atrium is greatly of actual wall muscles (C). A (cephalic portion of left anterior) usual way in front of the great. Probe in II is in right innominate vein. Left atrium is small (F), arrow points to small septal defect. Pulmonary artery is very wide and the aorta narrow (A). AO, aorta, CSV, crista; LIV and RIV, left and right innominate veins; LRV and RRV, left and right ventricles; MV, mitral valve; PA, pulmonary artery; SVC, superior vena cava, TV, tricuspid valve.



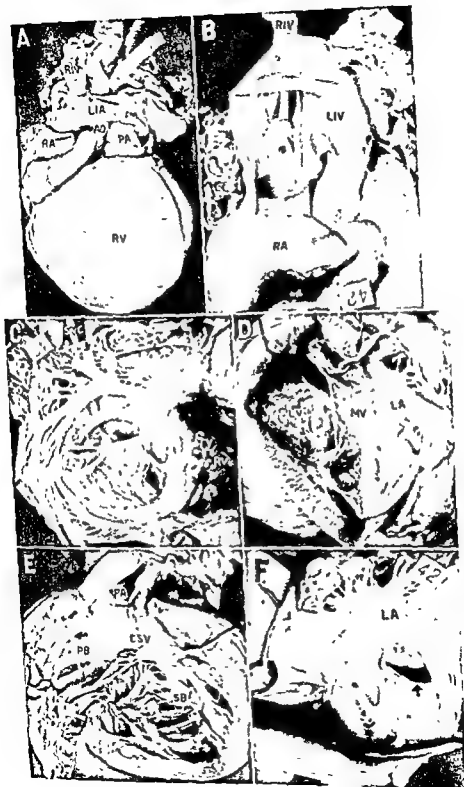

Fig. 451b (legend on facing page)



TABLE 11.—COMPLETE ANOMALOUS DRAINAGE OF PULMONARY VEINS: SYMPTOMS AND MAIN FINDINGS ON CARDIAC CATHETERIZATION IN 8 CASES IN RELATION TO SIZE OF THE INTERATHRAL COMMUNICATION \*

CASE	AGE AT DEATH, YEAR	INTERATHRAL COMMUNICATION	$Q_p/Q_s^1$	PRESSURE, mm Hg					ART $O_2$ Sat, %	COMMENT
				RV		PA				
				Syst	End-diast	Syst	Diast			
R J 520127 (boy)	11/12	Small foramen ovale	(1)†	70	9	50	20	PA = 79	Heart failure; cath. 1 mo before death; autopsy	
L J. 560707 (girl)	6/12	Small foramen ovale	(23)‡	79	9	—	—	RV = 88	Operation in early heart failure; patient died 2 days later; autopsy	
T A 470220 (boy)	9	Foramen ovale defect 1.5 cm in diameter	1 0	65	7	33	7	81	Patient died at operation; autopsy; patient severely handicapped, could walk 100 m; never heart failure	
M M 460108 (boy)	Alive at 10	Foramen ovale defect, size unknown	1 2	65	7	51	13	81	Patient moderately handicapped, can walk 2 km; never heart failure; operation	
M J 461024 (girl)	8	Atrial septal defect	1 7	83	10	32	6	75	Valvular pulmonary stenosis; cyanosis since birth; patient severely handicapped, can walk a few 100 m; never heart failure	
G B 441109 (boy)	12	Foramen ovale defect, size unknown	5 1	—	—	—	—	91	Patient moderately handicapped; never heart failure	
S J 410426 (boy)	14	Large foramen ovale defect	4 1	43	6	25	6	III	Never heart failure; physical working capacity 50% of normal, after operation normal working capacity	
G J 280713 (man)	28	Large foramen ovale defect	3 9	42	1	29	6	93	Never heart failure, physical working capacity 55% of normal; operation	

\*For abbreviations see Table 1, p 119

<sup>1</sup> $Q_p$  = pulmonary flow,  $Q_s$  = systemic flow

†Atrial puncture was not performed. Calculations were made on the assumption of an arterial oxygen saturation of the same level as that in the right side of the heart

Fig 452 —Complete anomalous venous return. Girl, aged 11 months (LJ 560707) A-B show the difficulty, during the first six months of life, of visualizing the dilatation of the left superior vena cava, which, together with dilatation of the right superior vena cava, usually gives the picture the characteristic appearance. At 1 year of age this dilatation of the vessels is distinct (C-D). Arrows in C and D point to dilatation of left superior vena cava.



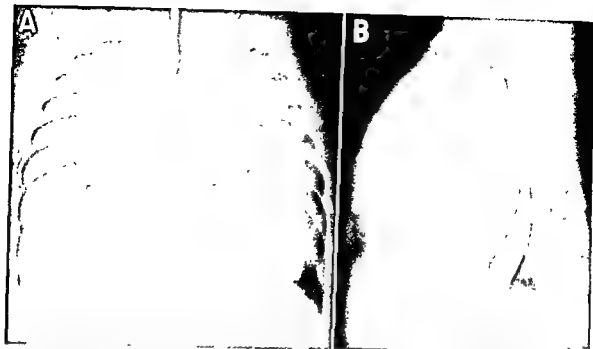

**Fig. 453a.**—Complete anomalous venous return via coronary sinus. Boy, aged 1 yr (BL 530329). Considerable increase in heart volume, enlargement of right atrium and ventricle, greatly increased vascularity of lungs; marked backward bulging of heart at site of left atrium, due to widened coronary sinus.

**Fig. 453b.**—Same case as in Figure 453a. The greatly dilated coronary sinus (A), which runs beside the dorsal wall of the small left atrium (C), opens into the large right atrium. The left atrium and coronary sinus are cut open, and their relative size can be seen. D, detail of the left atrium. Hypertrophy of trabeculae of right atrium. Foramen ovale is patent and there are defects in the atrial septum. E, detail of the right atrium. F, detail of the coronary sinus. G, detail of the pulmonary artery. H, detail of the papillary muscle. I, detail of the crista supraventricularis. J, detail of the nae cavae. K, detail of the left atrium. LAA and RAA, detail of the pulmonary artery; PM, papillary

the  
ge.  
sinus, CSV, crista supraventricularis, cc,  
nae cavae, LA, left atrium, LAA and RAA,  
dge, PA, pulmonary artery; PM, papillary



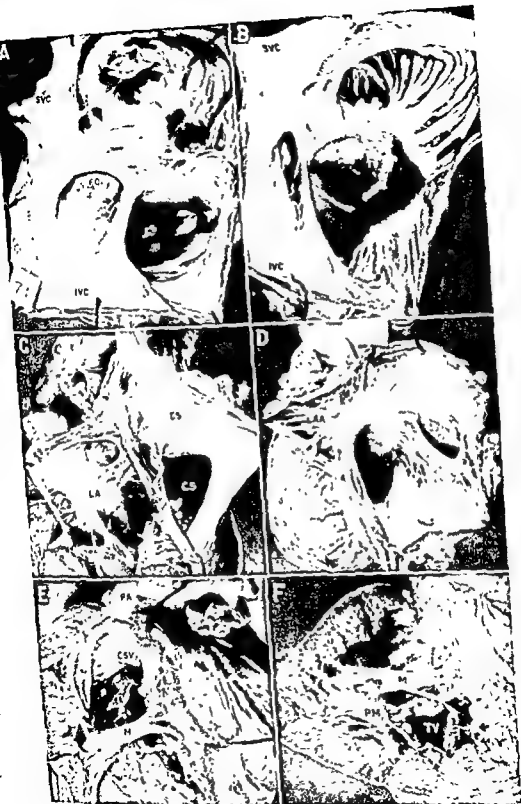

Fig 453b (legend on facing page)



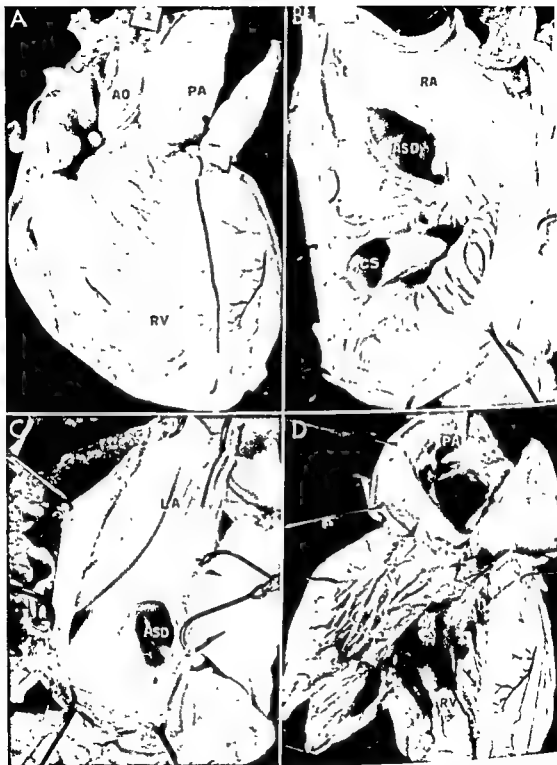

Fig. 454.—Complete anomalous venous return through the coronary sinus. Girl, aged 18 (GE 370422). All the pulmonary veins open into the left superior vena cava, which drains via a greatly dilated coronary sinus (CS) into the right atrium (RA). Left atrium (LA) small and of muscles of right ventricle. Pulmonary artery branching takes place just distally to the val-



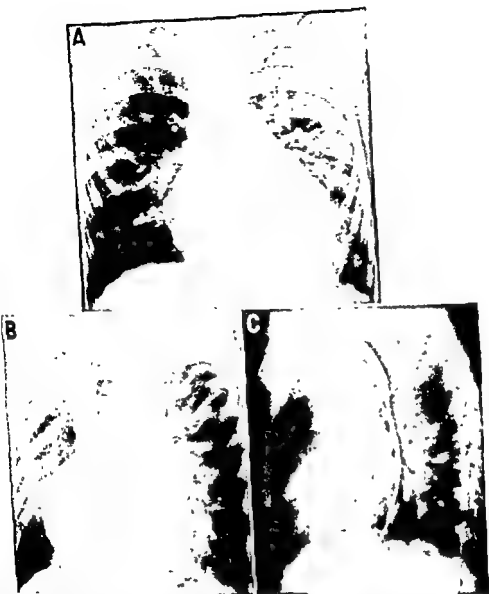

Fig 455 —Complete anomalous venous return, drainage into coronary sinus, wide septal defect, valvular pulmonary stenosis and stenosis at origin of right branch. Girl, aged 8 (M.J. 461024), see Figure 460. The appearance is the same as in large atrial septal defect. Considerable dilatation of right atrium and ventricle, no dilatation of left atrium, greatly increased vascularity of left lung, normal in right lung.

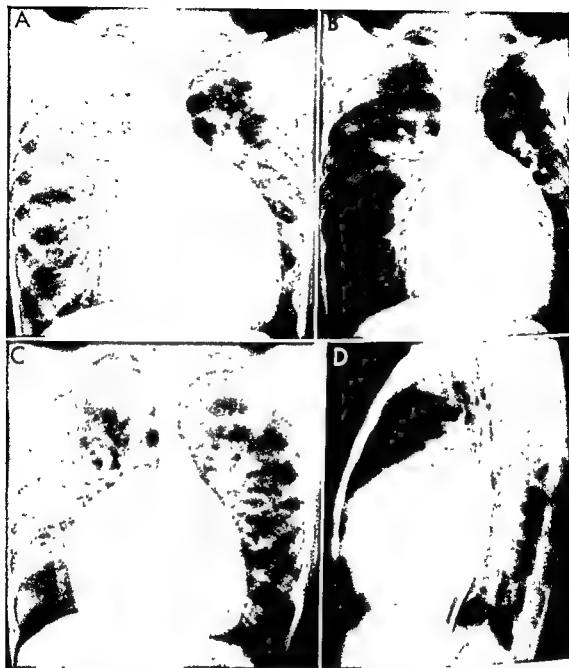

Fig. 456a.—Complete anomalous venous return with great enlargement of right atrium and ventricle. Boy, aged 11 (G.B. 441109). Greatly increased blood volume in pulmonary circulation, with no enlargement of left atrium.



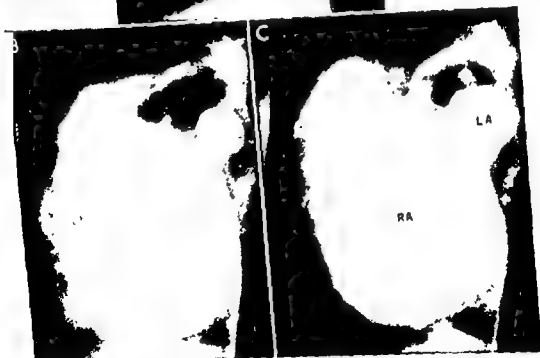

Fig 456b —Same case as in Figure 456a Angiocardiography Right atrium (RA) is enormously enlarged, whereas the left atrium (LA) is very small consisting chiefly of the appendage



shunting of blood from the inferior vena cava across the atrial septal defect. This is greatly supported by the findings in one of our patients (M J. 461024). In this case all the pulmonary veins opened into the dilated coronary sinus. This emptied into the right atrium and accounted for the left to right shunt. The right to left shunt was through the atrial septal defect. Angiocardiography clearly demonstrated that this shunt was mainly due to the stream from the inferior vena cava, while the blood from the coronary sinus to a high extent entered the tricuspid orifice.

### HEMODYNAMICS DURING EXERCISE

In complete anomalous venous return combined with a large interatrial communication, the *hemodynamics at rest* do not differ greatly from those in an isolated large atrial septal defect. In addition to the large left to right shunt there is, however, a small right to left shunt, which is not usually the case in uncomplicated atrial septal defect. The *hemodynamics during exercise* were studied in one adult patient, not included in our material (Table 12). It was found that during exercise the rise in pressure in the pulmonary circuit was greater than normal. The stroke volume of the right ventricle decreased, and the arterial oxygen saturation fell. The systemic flow could not be determined during exercise, but the findings indicate that a relatively greater proportion of the venous reflux passes into the systemic circuit than at rest. The systemic arterial pressure can therefore rise in the normal way, but at the cost of decreased arterial oxygen saturation. In our case, the effective stroke volume was only 60 cc at rest. In view of the patient's total blood volume (345) it should have been 90 cc.

### ANGIOCARDIOGRAPHY

1. PULMONARY VEINS OPENING INTO A PERSISTENT LEFT SUPERIOR VENA CAVA — In this anomaly, the findings on roentgenologic examination and catheterization are so typical that angiocardiography cannot

TABLE 12.—COMPLETE ANOMALOUS VENOUS RETURN\*  
(Man, aged 28 [G.J. 280713], hemodynamic findings at rest and during exercise;  
body surface area, 1.62 m<sup>2</sup>; height, 178 cm; weight, 48.8 kg.)

Work Load	O <sub>2</sub> Uptake, ml/min	Pulse Rate, beats/min	PULMONARY CIRCULATION		SYSTEMIC CIRCULATION		SHUNT, L/min		PRESSURE, mm Hg				
			A-V O <sub>2</sub> diff, ml/L	Cardiac output, l/min	A-V O <sub>2</sub> diff, ml/L	Cardiac output, l/min	L → R	R → L	RA Mean	RV Syst	PV Syst	Brach art. Diast	Diast
Rest	220	78	10.7	21.5	41.8	5.5	168	0.8	0	42	29	6	109
200 kg/min	644	106	26.3	24.5	230	276	70		0	71	0	18	127

\*For abbreviations see Table 1, p. 119.

be expected to give any information of decisive diagnostic importance. If, however, operation is contemplated, this examination should be made in order to ascertain the anatomic details. From the surgical viewpoint, it is desirable to analyze the position of the pulmonary veins in relation to the left superior vena cava and to the left atrium, respectively, and to determine the size of the left atrium and the width of the mitral orifice.

Angiocardiographic examination was performed in six of our seven cases. In the first three of them, the contrast medium was injected primarily through a catheter with the tip in the caudal part of the aneurysmally dilated left superior vena cava, in the hope of visualizing the pulmonary veins by means of reflux (Figs. 457 and 459). This was not successful, although the injection was made rapidly. The rise in pressure during the injection was insufficient to reverse the shunt. The pulmonary veins could, however, be visualized by means of injection of the contrast medium into the pulmonary artery.

Figures 457-459 show that, in both cases, all the pulmonary veins joined in a single trunk which emptied into the left superior vena cava; it did not communicate with the left atrium. The communication between the left and the right superior vena cava consisted of the greatly dilated left innominate vein.

The left atrium, which was small, was filled from the right atrium, but no detailed conclusions could be drawn regarding the size and position of the septal defect. In three cases (Fig. 457), the left ventricle and the aorta were also visualized. The aorta was narrow, indicating a decreased output to the systemic circulation. The left atrium was distinctly visualized in only two cases. It should be possible to demonstrate the left atrium selectively, by injection of contrast medium through a catheter introduced into the atrium via the atrial septal defect. We have not, however, had reason to perform such a complementary examination.

## 2 PULMONARY VEINS OPENING INTO THE

CORONARY SINUS.—In our case, angiocardiography was done on three occasions, with injection into: (1) the right ventricle; (2) the right atrium, the jet of contrast medium being directed toward the atrial septum, and (3) the coronary sinus. All the pulmonary veins opened into the right atrium. The communication between the atria was through an atrial septal defect (Fig. 460).

We also performed angiocardiography in a case of severe tetralogy of Fallot combined with complete anomalous venous return to the coronary sinus disclosed at autopsy. Owing to the markedly decreased blood flow through the lungs, the abnormal venous return could not be visualized angiocardiographically.

3 PULMONARY VEINS OPENING DIRECTLY INTO THE RIGHT ATRIUM.—In our case, diagnosis by exclusion was made on the basis of the findings at catheterization and angiocardiography. The exceedingly small left atrium presupposed the presence of complete anomalous venous return (Fig. 456). At catheterization, the abnormal inflow could be localized to the right atrium.

## B. PARTIAL ANOMALOUS DRAINAGE

The anatomic conditions vary greatly. The most usual form is opening of veins from the right upper lobe into the superior vena cava, which was described by Meckel in 1820. The pulmonary veins may also open directly into the right atrium, the inferior vena cava, the azygos vein, the left innominate vein, a persisting left superior vena cava, the left subclavian vein, the coronary sinus, the ductus venosus, the portal vein, or one of the gastric veins (99, 203, 215, 264, 268, 274, 334, 399, 498, 513). These venous anomalies are often associated with severe intracardiac malformations. Here we shall, however, discuss only cases in which the venous anomaly is isolated or the predominant malformation. Atrial septal defects of sinus venosus type usually are associated with anomalous

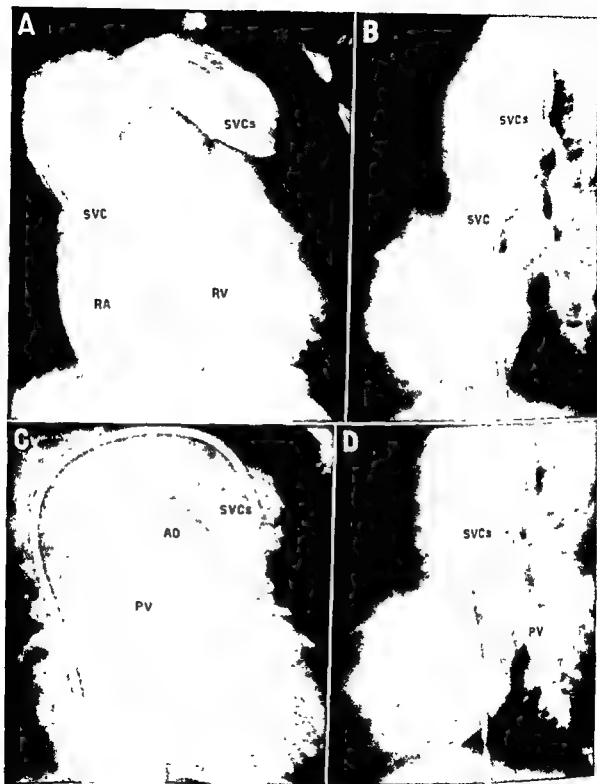

Fig. 457a.—Complete anomalous venous return via left superior vena cava and valvular pulmonary stenosis. Panel A: RA, RV, SVC, SVCs. Panel B: SVC, SVCs. Panel C: AD, PV, SVCs. Panel D: SVCs, PV.



Fig 457b.—Same case as in Figure 457a. Diagram of course of the pulmonary veins and their position in relation to the small left atrium. LA, left atrium.

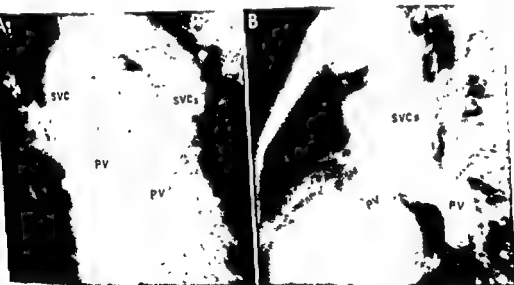

Fig 458.—Complete anomalous venous return. Man, aged 28 (G J 280713). All the pulmonary veins (PV) open into the left superior vena cava (SVCs), which, like the right superior vena cava (SVC), is greatly dilated. A, frontal view, B, lateral view.

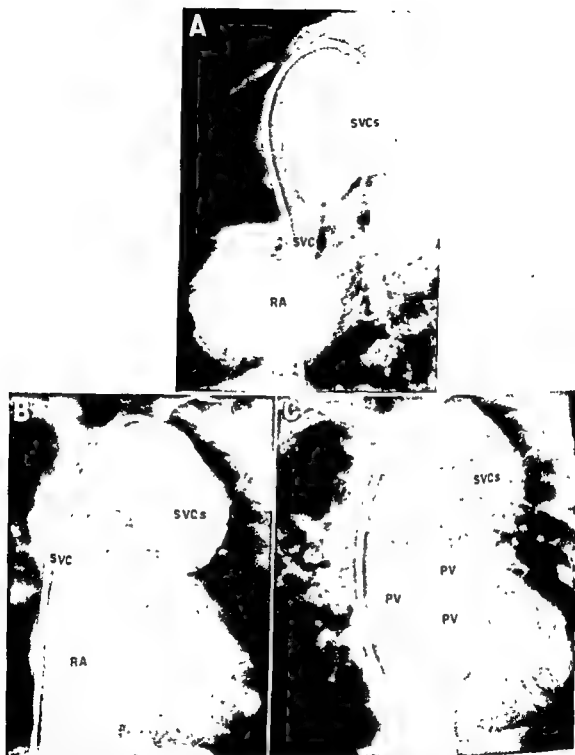

Fig. 459.—Complete anomalous venous return via left superior vena cava. Boy, aged 8 (M M 460108) Contrast medium is injected into the aneurysmally dilated left superior vena cava A and B, no reflux to the pulmonary veins, but they are filled owing to recirculation. They all communicate with the left superior vena cava (C) Passage of contrast medium from the right to left atrium is almost inappreciable PV, pulmonary vein, RA, right atrium, SVC, right, and SVCs, left, superior vena cava

drainage of the veins from the upper or middle lobe of the lung. These cases have been classified as atrial septal defect.

Our series contains five cases. A foramen ovale defect was present in two cases, and in one of them there was mild valvular pulmonary stenosis as well. The veins from the right lung or one of its lobes opened into the superior vena cava 1 to 2 cm from its entry into the right atrium. In one case a more complicated venous anomaly was

moderately severe atrial septal defect, i.e., a parasternal lift as an expression of right ventricular enlargement, a systolic murmur, and a split second sound over the pulmonary area (Fig. 461).

The electrocardiogram also exhibited the same changes as in atrial septal defect, namely, an incomplete right bundle-branch block, sometimes combined with right ventricular hypertrophy. Both of these features were present in three cases, whereas in one

Fig. 460 —Complete anomalous venous return, drainage into right atrium through coronary sinus. Girl, aged 8 (M.J. 461024). Catheter is inserted into the coronary sinus.

present, it is described in greater detail in connection with the angiocardiographic findings (see p. 524).

### CLINICAL FEATURES

If only half of the pulmonary flow is drained into the right side of the heart, symptoms are seldom apparent in childhood and the patient may live to an advanced age (613). The malformation nevertheless implies an increased pulmonary flow and a resulting increased load on the right side of the heart, although cardiac failure does not develop until adulthood. The cardiac findings were the same as in

there was right ventricular hypertrophy only, and in the fifth one there was an incomplete right bundle-branch block alone.

### ROENTGENOLOGIC EXAMINATION

As in the preceding group of cases, the common roentgenologic features are dependent on the left to right shunt. They are usually considerably less conspicuous than in complete anomalous venous return.

1. PULMONARY VEINS OPENING INTO SUPERIOR OR INFERIOR VENA CAVA OR DIRECTLY INTO RIGHT ATRIUM —When the veins of the right lung are drained into the inferior vena cava, this is usually visualized dis-



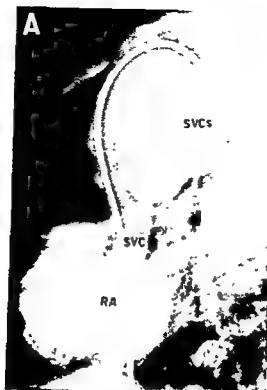

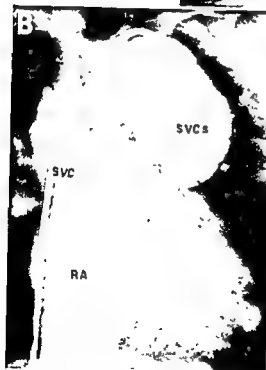

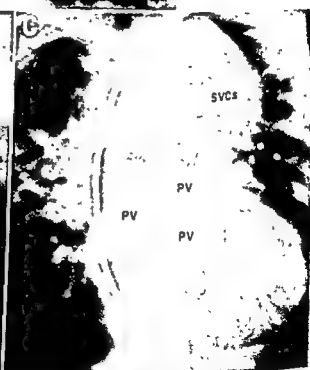

F - 459 Complete angiogram

left, superior vena cava

left superior vena cava. Boy, aged 8 (MM  
nally dilated left superior vena cava. A  
d owing to recirculation. They all com-  
contrast medium from the right to left  
right, right atrium, SVC, right, and SVCs,

tively on ordinary roentgenologic examination. The larger pulmonary veins have a normal course paracardially, and usually

left, and anomalies of the right lung are common, in the form of malformed and abnormally distributed bronchi, as well as an abnormal arterial inflow of vessels from the descending thoracic aorta (Halasz *et al.*, 313).

by Dotter, 1949, 1950, 1951.



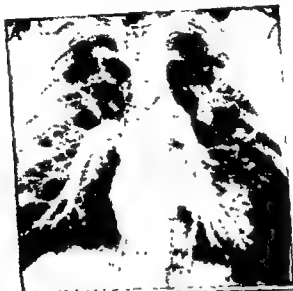

Fig 462b.—Same case as in Figure 462a. All the pulmonary veins (PV) on the right side drain into the superior vena cava and open into its lower part. The pulmonary veins on the left side open into the left atrium (LA), which is small. AO, aorta; PA, pulmonary artery.

Grishman *et al.* (302), Arvidsson (21), Findlay and Maier (255), Welt and Nedey (694), Runstrom and Sigroth (572), and Bruwer (114), among others. Angiocardiography was performed in most of the cases and the pulmonary veins were visualized in detail. In such cases the right hemithorax usually is considerably smaller than the

We investigated a case in which all the veins of the right lung joined a trunk which emptied into the superior vena cava at its entry into the right atrium (Fig 462). The venous trunk in question did not, however, appear as distinctly as in cases with the pulmonary veins opening into the inferior vena cava. A remarkable observation in our



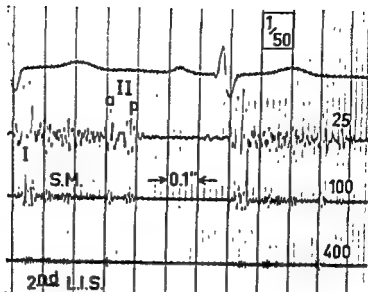

Fig. 461.—Phonocardiogram in case of drainage of veins of the right lung into superior vena cava. Girl, aged 18 (I D 360412). Findings are the same as in atrial septal defect: a fairly faint systolic murmur (SM) and widely split but not accentuated second sound. Boxed figures denote degree of amplification; other figures denote standard frequencies of the filters. II a and p, aortic and pulmonary components of the 2nd sound; L.I.S., left interspace.



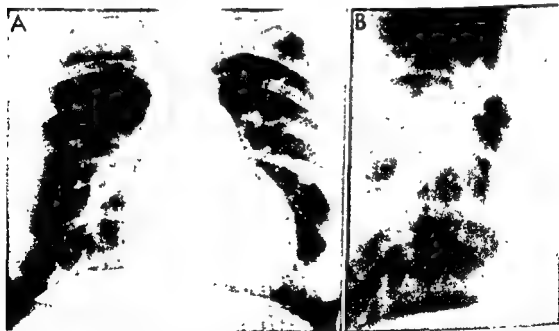

Fig. 462a.—Partial anomalous venous return. Girl, aged 15 (A O. 411125). The pulmonary veins on the right side have an abnormal course, so that the vascularity is sparse paracardially (B). All the pulmonary veins run toward the superior vena cava.

tinctly on ordinary roentgenologic examination. The larger pulmonary veins have a normal course paracardially, and usually

left, and anomalies of the right lung are common, in the form of malformed and abnormally distributed bronchi, as well as an abnormal arterial inflow of vessels from the descending thoracic aorta (Halasz et al., 313).

by Dotter, Halasz, and



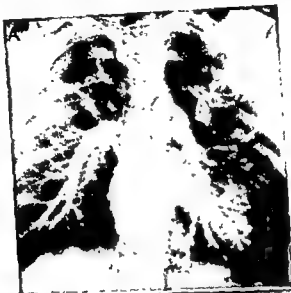

Fig 462b—Same case as in Figure 462a. All the pulmonary veins (PV) on the right side drain into the superior vena cava and open into its lower part. The pulmonary veins on the left side open into the left atrium (LA), which is small. AO, aorta; PA, pulmonary artery.

Gershman et al (302), Arvidsson (21), Findlay and Maier (255), Welt and Nedey (634), Runström and Sigroth (572), and Bruwer (114), among others. Angiocardiography was performed in most of the cases and the pulmonary veins were visualized in detail. In such cases the right hemithorax usually is considerably smaller than the

We investigated a case in which all the veins of the right lung joined a trunk which emptied into the superior vena cava at its entry into the right atrium (Fig 462). The venous trunk in question did not, however, appear as distinctly as in cases with the pulmonary veins opening into the inferior vena cava. A remarkable observation in our



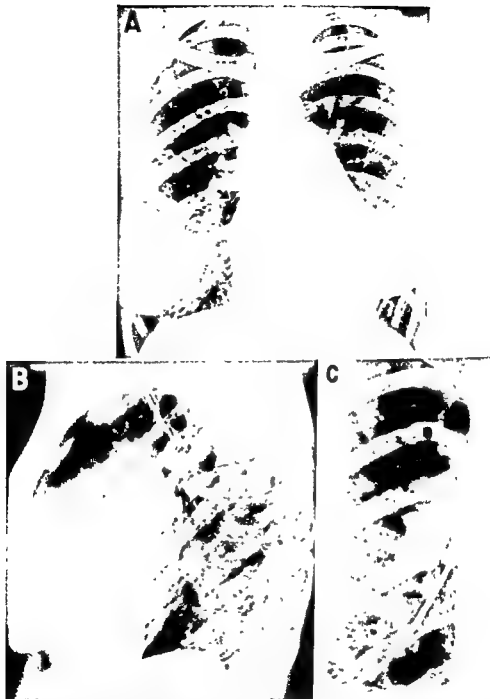

Fig. 463.—Partial anomalous venous return and atrial septal defect of sinus venosus type. Woman, aged 24 (G E 290918). Considerable enlargement of right atrium and ventricle, without signs of pulmonary hypertension. The vessel which has a lengthy contiguity to the anterior part of the superior vena cava (C), which the catheter lies in C. It runs cephalad, in an abnormal direction, and is not given off by the pulmonary artery. Considerably increased vascularity of lungs, pulmonary artery wide, no enlargement of left atrium.

case was the sparse vascularity paracardially on the right side. The lung was not underdeveloped, and the right and left hemithorax were symmetrical.

If, on the contrary, isolated pulmonary veins open into the superior vena cava or directly into the right atrium, the roentgenologic appearance is more difficult to analyze. The features usually give no reason for one to suspect the presence of anomalous venous return, but are in every respect in conformity with the appearance in uncomplicated atrial septal defect.

In our series, pulmonary veins opening into the superior vena cava or into the right atrium were identified by other means in five cases. In three of them, an associated atrial septal defect could be identified with certainty. In the other two, the presence of such a defect could be ruled out with a high degree of probability. The difficulty of demonstrating on the roentgenograms that the pulmonary veins have an aberrant opening seems to be dependent mainly on the fact that the course of the veins differs to such a slight extent from the normal course. In one case it could, however, be shown that the veins joined into one trunk instead of into two, as normally, and that the venous trunk lay strikingly far cephalad. This indicated an abnormal course of the inferior pulmonary vein on the right side (Fig 464). A pulmonary vein opening into the right atrium was disclosed in two cases by direct passage of the catheter from the atrium into the vein (Fig 465).

Figure 463 shows a pulmonary vein which had a course entirely in agreement with that which could be catheterized from the superior vena cava. Presumably, the vein drained only a small part of the lung. The greatly increased blood volume in the pulmonary circulation was due essentially to a large atrial septal defect.

**2. PULMONARY VEINS OPENING INTO THE AZYGOS VEIN**—We have one such case in our series. The course of the azygos vein was abnormal, and the peculiar anatomy is evident from Figure 466.

**3. PULMONARY VEINS OPENING INTO THE INNOMINATE VEIN**—Patterson (529) de-

scribed a case in which the veins of the upper lobe and the superior part of the lower lobe on the left side drained into the left innominate vein. We have no such case in our series.

### ELECTROKYMOGRAPHY

In six of the 10 cases studied, the electrokymograms from the pulmonary artery presented the same characteristic change in shape as in uncomplicated atrial septal defect (Figs. 467 and 468).

The tracings from the right atrium were normal except in one case. In this case the electrokymogram was typical of an impediment to atrial emptying (Fig. 469). One variant is illustrated in Figure 468. Curves were also recorded over the dilated superior venae cavae in three cases in which there was complete anomalous venous return (Fig. 470). Electrocardiography confirmed that the pulsations were of venous type.

### CARDIAC CATHETERIZATION

If the aberrant pulmonary veins open directly into the right atrium, the findings on catheterization are the same as in atrial septal defect. As a rule, however, they open into the superior vena cava. This anomaly can be distinguished from atrial septal defect by taking several samples at different levels of the superior vena cava. The most certain means of demonstrating the anomaly is by passing the catheter into the relevant pulmonary vein from the superior vena cava. This could be done in all our cases. On the other hand, it is exceedingly difficult to determine whether the catheter has passed from the right atrium directly into the pulmonary vein, or whether it has first passed through the foramen ovale and the left atrium. It may also be difficult to determine, on the basis of passage of the catheter into the pulmonary veins, how many lobes have anomalous drainage. We therefore performed angiocardigraphic examination to obtain a more detailed anatomic diagnosis (see p 522). If the catheter passes into the left atrium, this does not



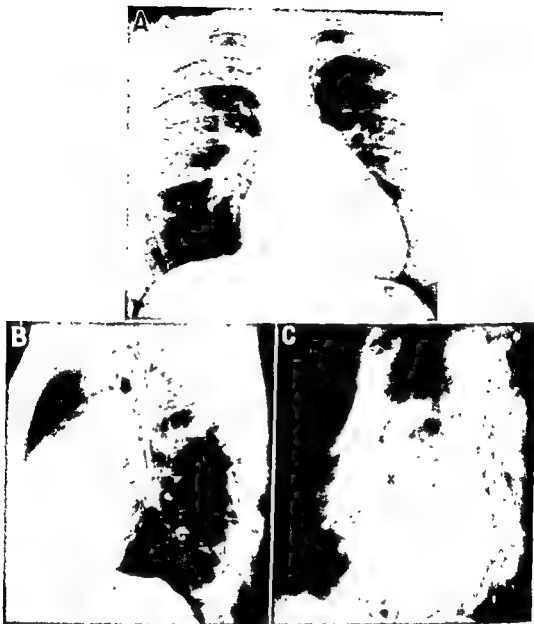

**Fig. 464a.**—Partial anomalous venous return and atrial septal defect of sinus venosus type. Girl, aged 18 (B.L. 360118). Moderately increased heart volume, enlargement of right atrium and ventricle. The ventricular surface has a long contiguity to the anterior thoracic wall, as in dilatation. Moderately increased vascularity of lungs. Pulmonary veins on the right side join in a thick trunk, at an abnormally high level (x in C). No enlargement of left atrium. Aorta narrower than normally.

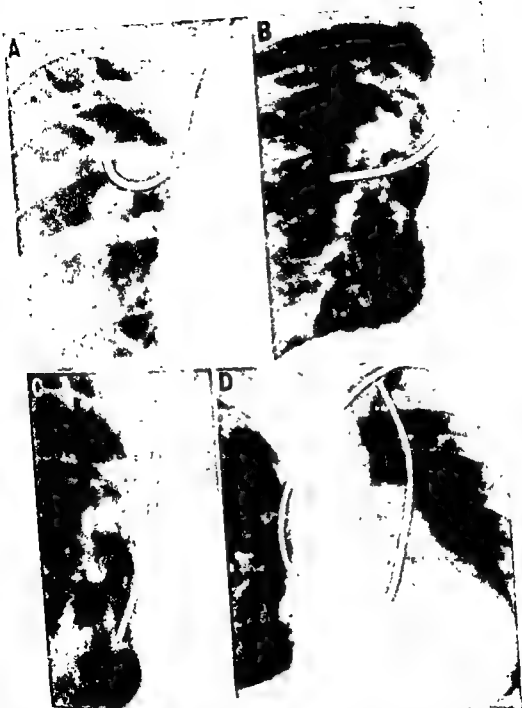

Fig 464b --Same case as in Figure 464a A-C, catheter is inserted in different pulmonary veins on the right side The superior veins open into the lower part of the superior vena cava (A and B), the inferior veins open into the sinus venarum (C) D, catheter is advanced through the atrial septal defect into one of the superior pulmonary veins on the left side



Fig. 465.—Partial anomalous venous return and patent foramen ovale (see Fig 474, p 525) Girl, aged 8 (I.L 471116). The catheter from the left arm passes via the right atrium into a pulmonary vein with an anomalous opening. The tip of the catheter introduced from the right leg lies in the left atrium.



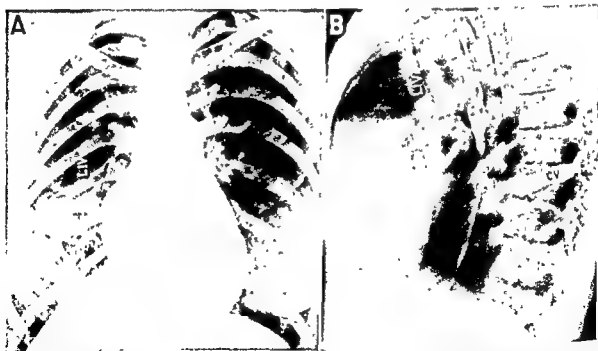

Fig. 466a —Partial anomalous venous return and abnormal systemic veins. Woman, aged 26 (M L 270630), see Figure 475. Left innominate vein, which lies far out in the paren-

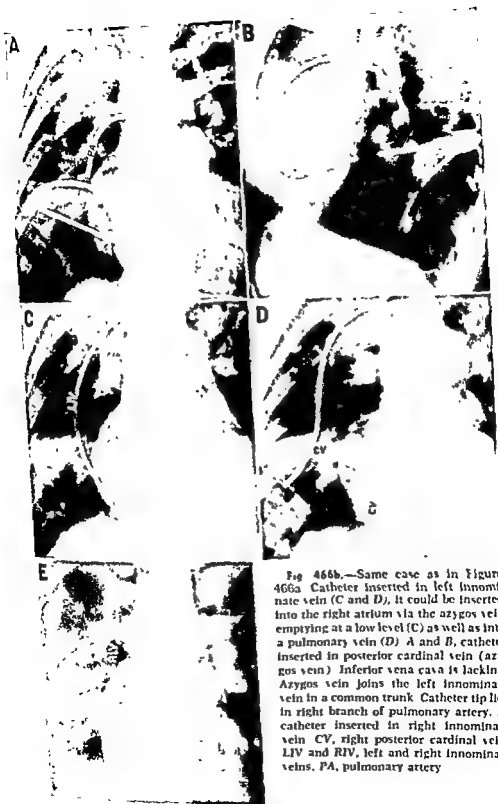

Fig 466b.—Same case as in Figure 466a. Catheter inserted in left innominate vein (C and D), it could be inserted into the right atrium via the azygos vein emptying at a low level (C) as well as into a pulmonary vein (D). A and B, catheter inserted in posterior cardinal vein (azygos vein). Inferior vena cava is lacking. Azygos vein joins the left innominate vein in a common trunk. Catheter tip lies in right branch of pulmonary artery. E, catheter inserted in right innominate vein. CV, right posterior cardinal vein, LRV and RIV, left and right innominate veins, PA, pulmonary artery.





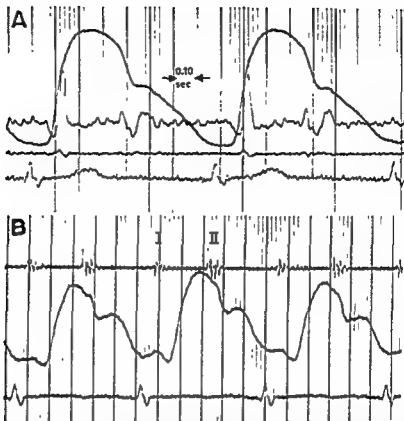

**Fig. 467.**—Electrocardiograms of pulmonary artery in partial anomalous venous return and atrial septal defect. Woman, aged 26 (M.L. 270630). Frequency channels, 10 and 20 cps. Time marking, 0.10 sec between thick lines. A, before operation. The part of the curve corresponding to reduced ejection is broad and rounded. Protodiastole, 0.06 sec. The dicrotic wave is low. Pressure: in RV 30/3 mm Hg, in PA 14/4. B, after operation. PCG over pulmonary area I 1st sound, II, 2nd sound. The electrocardiogram has normal appearance. Pressure: in RV 17/4 mm Hg, in PA 15/4.



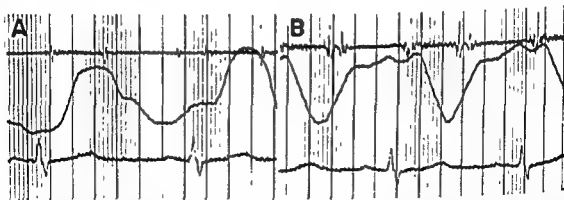

**Fig. 468.**—Electrocardiograms in partial anomalous venous return. Boy, aged 6 (A.B. 470612). A, pulmonary artery. PCG over 3rd left interspace. Tracing has the same appearance as in Figure 467, A. B, right atrium. PCG over pulmonary area. Deep systolic deflection owing to influence of right ventricle. Emptying phases in presystole and systole are shallow. Configuration of the curve is not pathologic.



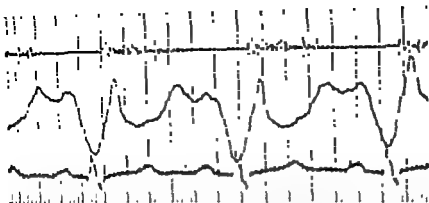

Fig 469 —Electrocardiogram of right atrium in complete anomalous venous return. Boy, aged 11 (J 410426) PCG over 2nd L I S. The deflection during atrial systole has a duration of 0.10 sec and a greater relative depth than the deflection in the early part of diastole. The curve has appearance typical of an impediment to atrial emptying.

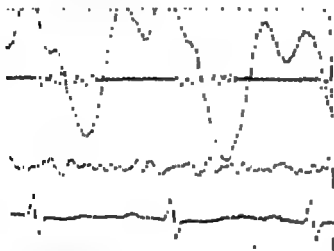

Fig 470 —Electrocardiogram of dilated left superior vena cava in complete anomalous venous return. Boy, aged 11 (T.A. 470220) PCG over pulmonary area. Electrocardiogram shows venous stasis.

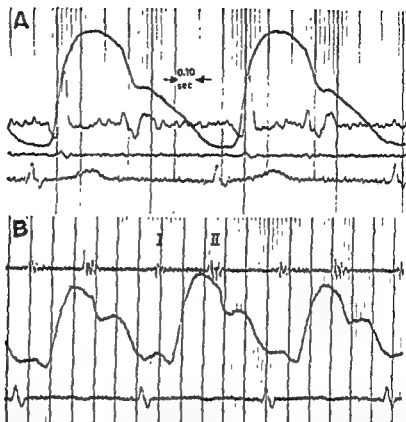

Fig. 467.—Electrokymograms of pulmonary artery in partial anomalous venous return and atrial septal defect. Woman, aged 26 (M.L. 270630). Frequency channels, 10 and 20 cps. Time marking, 0.10 sec between thick lines. A, before operation. The part of the curve corresponding to the

Protodiastole, 0.06 sec. The dicrotic wave is after operation. PCG over pulmonary area I, is normal appearance. Pressure, in RV 17/4

11111 Fig. 111 1 A 10/4

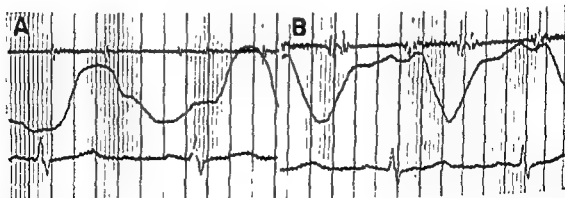

Fig. 468.—Electrokymograms in partial anomalous venous return. Boy, aged 11 (A.B. 470612). A, pulmonary artery pressure, before operation. The appearance of the curve is not pathologic. B, after operation. The appearance of the curve is not pathologic.

view, since the operative procedure differs according to whether there is anomalous venous return only, an atrial septal defect, or a combination of both malformations.

The contrast medium can be injected either into the main trunk of the pulmonary artery or into the right ventricle. Despite this selective procedure, the density of the contrast medium is definitely decreased in the pulmonary veins, owing to great dilution. In some of our cases opacification oc-

curring simultaneously in the two atria, in the left it was seen earliest in the left lateral segment, and in the right in the superior segment, thus indicating that a pulmonary vein emptied into the right atrium. In the lower part of this chamber there was, on the contrary, distinct dilution caused by the flow from the inferior vena cava.

On rapid injection of contrast medium into the vena cava, transient retrograde



Fig 472 — Partial anomalous venous return to right superior vena cava and superior part of sinus venarum. Girl, aged 18 (ID 360412). Left catheter (1) lies in the pulmonary vein, opening into the superior vena cava, right catheter (2) passes through the right atrium into a pulmonary vein which opens into the superoposterior part of the sinus venarum.

curred simultaneously in the two atria, in the left it was seen earliest in the left lateral segment, and in the right in the superior segment, thus indicating that a pulmonary vein emptied into the right atrium. In the lower part of this chamber there was, on the contrary, distinct dilution caused by the flow from the inferior vena cava.

An aberrant pulmonary vein can be visualized selectively by injection of the contrast medium via a catheter introduced into the vein (Törn, 654). It is important

filling of a pulmonary vein opening into it is sometimes obtained. Nordenström has shown that if the intrathoracic pressure is temporarily greatly increased, this leads to considerably better opacification of such pulmonary veins (Fig. 473). In peripheral (venous) angiocardiology, on the contrary, no reflux to pulmonary veins can be anticipated. The appearance of local dilution effects in the vena cava or right atrium can, however, indicate the presence of abnormal emptying in such cases (254, 596).

necessarily imply the presence of an atrial septal defect, but there may be a patent foramen ovale in combination with anomalous pulmonary veins. This can be elucidated with the help of a balloon catheter (see p. 445) or by angiocardiology with injection into the left atrium. The possibility of differentiating between atrial septal defect and anomalous pulmonary venous connection by means of indicator-dilution techniques has been discussed in a series of papers from the Mayo Clinic (637, 640, 642, 644).

All of our cases had normal pressure in the pulmonary artery. Mild valvular pulmonary stenosis was present in one case. The

but it was not abnormally high. Since the right atrium is distensible, it permits a large flow without a rise in pressure.

### ANGIOCARDIOGRAPHY

1. PULMONARY VEINS OPENING INTO THE INFERIOR VENA CAVA.—In several of the cases reported in the literature, the abnormal vascular anatomy of the right lung was visualized on angiocardiology. We have no case of our own to illustrate this fact.

2. PULMONARY VEINS OPENING INTO RIGHT SUPERIOR VENA CAVA AND RIGHT ATRIUM.—One or several pulmonary veins emptying into the right superior vena cava

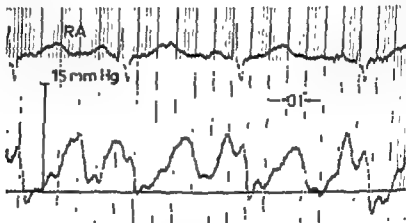

Fig. 7 (A B raised.)

... right atrium Bov, aged 5 not

systolic pressure in the right ventricle was 50 mm Hg and in the pulmonary artery 25 mm. In all but one case the catheter advanced into the left atrium. In two cases there was only a patent foramen ovale, and in two a small atrial defect was present. No right to left shunt could be demonstrated. The pressure in the left atrium was higher than in the right, but the difference was not as great as normally, amounting to only 1 to 3 mm Hg. The pressure in the right atrium was not, however, significantly raised (Fig. 471). Owing to the increased flow through the right atrium, a rise in pressure would have been anticipated, particularly during ventricular systole. It is true that the *v* wave was as high as the *a* wave,

immediately above the orifice of the right atrium can be identified on cardiac catheterization (Figs. 463, 464, and 472). As already stated, if the catheter passes into a pulmonary vein after being introduced into the right atrium, it may be difficult or impossible to determine whether it has also passed through the atrial septum. This applies particularly when the catheter has been introduced through a leg vein. Consequently, it is often uncertain whether the pulmonary vein opens into the right or the left atrium.

Angiocardiology is then warranted in order, if possible, to ascertain the anatomy and course of the pulmonary veins. This is of importance from the surgical point of



It should be possible to obtain additional information by blocking one of the branches of the pulmonary artery with a balloon and making the injection through the catheter peripherally to the balloon, according to Nordenström's technique (506).

An eventual concomitant atrial septal defect can be studied after introduction of the balloon catheter into the left atrium, or by

**AZYGOS VEIN.**—In our case, the object of angiocardigraphic examination was to identify the normal and pathologic pulmonary veins and to visualize the abnormal flow into the affected systemic veins.

After the catheter had been introduced from the azygos vein, via the right atrium, into the right ventricle, the dilated pulmonary artery and its branches could be visu-



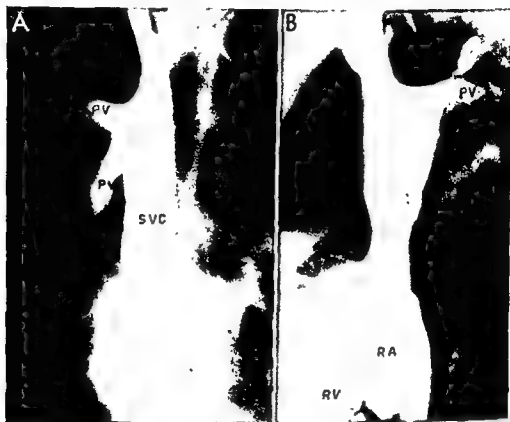

Fig. 473.—Partial anomalous venous return and coarctation of the aorta. Girl, aged 16 (E.I. 410918). The veins of the right upper and middle lobe (PV) open posteriorly into the superior vena cava.

rapid injection of contrast medium into this chamber (p 450). If the defect is blocked even on slight distention of the balloon, or if there is little or no passage of contrast medium into the right atrium, a patent foramen ovale presumably is present (Fig. 474). In this event, aberrant pulmonary veins are entirely responsible for the shunts, provided that the presence of a communication between the left atrium and coronary sinus can be ruled out (p. 486)

### 3. PULMONARY VEINS OPENING INTO THE

alized selectively (Fig. 475). In the right lung, the branches to the lower and middle lobes were somewhat elongated. The vessels were nevertheless of the same width as those of the left lung, and no hypoplasia of the vascular tree of the kind observed in cases with anomalous venous return to the inferior vena cava (203) was present. The aberrant pulmonary veins emptied into the azygos vein. The other pulmonary veins opened into the left atrium

The hepatic veins were visualized by

4. PULMONARY VEINS CONNECTING WITH LEFT SUPERIOR VENA CAVA, DRAINING INTO THE RIGHT ATRIUM AND ALSO CONNECTED TO THE RIGHT SUPERIOR VENA CAVA — Roentgenologic findings in such cases have been described by Fitzgerald Peel *et al.*

(135). In our series, this anomaly was observed in, for example, ventricular and atrial septal defect, tetralogy of Fallot, mitral atresia, and the Taussig-Bing complex. It can almost invariably be demonstrated on ordinary roentgenologic examination except in cases in which the mediastinal vessels are masked by the thymus. The course of the vessel in the lateral, left superior part of the mediastinum is typical (Fig. 476).

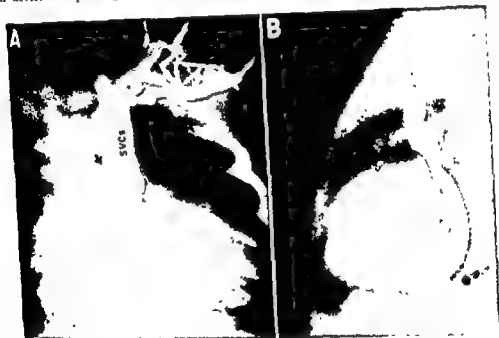

Fig. 476.—Persisting left superior vena cava and mitral atresia. Girl, aged 1 yr (S.A. 511101). Right superior vena cava is probably lacking. The azygos vein (arrow) opens into the left superior vena cava (SVCs).

(256). Similar reports of drainage of a left superior pulmonary vein into the left superior vena cava have been given by Ödman (515), and of total drainage of pulmonary veins into the right superior vena cava and right atrium by Sepulveda *et al.* (596), among others. We have seen none of these types.

#### ANOMALOUS SYSTEMIC VEINS WITHOUT A RIGHT TO LEFT SHUNT

A persistent left superior vena cava is a fairly common secondary finding in the investigation of congenital heart disease

The anomaly may appear as an isolated malformation. The additional details of the course are best studied by cardiac catheterization or intravenous angiocardiology. The vein usually opens into the coronary sinus (Fig. 476).

Anomalies of the azygos and the hemiazygos vein are illustrated in Figures 8 (p. 10), 477, and 478. In one case (Fig. 478) the normal communication between the azygos and the hemiazygos vein had not developed. The hemiazygos vein was drained instead into the left innominate vein through the accessory hemiazygos vein. Since the thymus was at an abnormal site





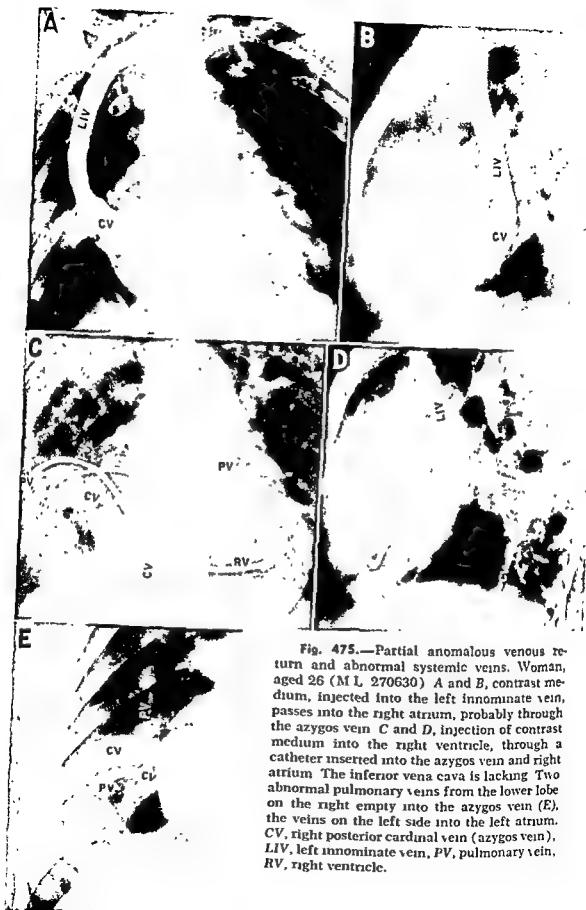

**Fig. 475.**—Partial anomalous venous return and abnormal systemic veins. Woman, aged 26 (M L 270630) A and B, contrast medium, injected into the left innominate vein, passes into the right atrium, probably through the azygos vein C and D, injection of contrast medium into the right ventricle, through a catheter inserted into the azygos vein and right atrium The inferior vena cava is lacking Two abnormal pulmonary veins from the lower lobe on the right empty into the azygos vein (E), the veins on the left side into the left atrium. CV, right posterior cardinal vein (azygos vein), LIV, left innominate vein, PV, pulmonary vein, RV, right ventricle.

means of reflux from the right atrium. Cardiac catheterization, angiocardiology, and operation showed that the inferior vena cava was lacking

4 PULMONARY VEINS CONNECTING WITH A LEFT SUPERIOR VENA CAVA, DRAINING INTO THE RIGHT ATRIUM AND ALSO CONNECTED TO THE RIGHT SUPERIOR VENA CAVA.—Roentgenologic findings in such cases have been described by Fitzgerald Peel *et al.*

(135). In our series, this anomaly was observed in, for example, ventricular and atrial septal defect, tetralogy of Fallot, mitral atresia, and the Taussig Bing complex. It can almost invariably be demonstrated on ordinary roentgenologic examination except in cases in which the mediastinal vessels are masked by the thymus. The course of the vessel in the lateral, left superior part of the mediastinum is typical (Fig 476).

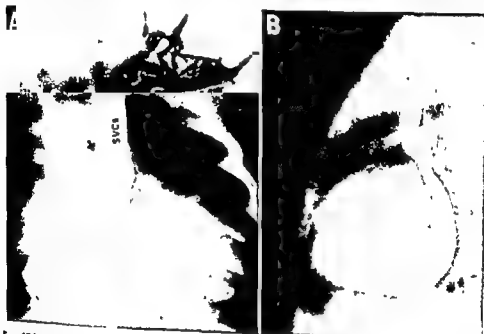

Fig 476 — Dorsal view of the heart and superior vena cava (SV)

(256) Similar reports of drainage of a left superior pulmonary vein into the left superior vena cava have been given by Ödman (515), and of total drainage of pulmonary veins into the right superior vena cava and right atrium by Sepúlveda *et al.* (596). among others. We have seen none of these types

#### ANOMALOUS SYSTEMIC VEINS WITHOUT A RIGHT TO LEFT SHUNT

A persistent left superior vena cava is a fairly common secondary finding in the investigation of congenital heart disease

The anomaly may appear as an isolated malformation. The additional details of the course are best studied by cardiac catheterization or intravenous angiocardiology. The vein usually opens into the coronary sinus (Fig 476).

Anomalies of the azygos and the hemiazygos vein are illustrated in Figures 8 (p. 10), 477, and 478. In one case (Fig. 478) the normal communication between the azygos and the hemiazygos vein is developed instead of the accessory hemiazygos vein. Since the thymus was at an abnormal site



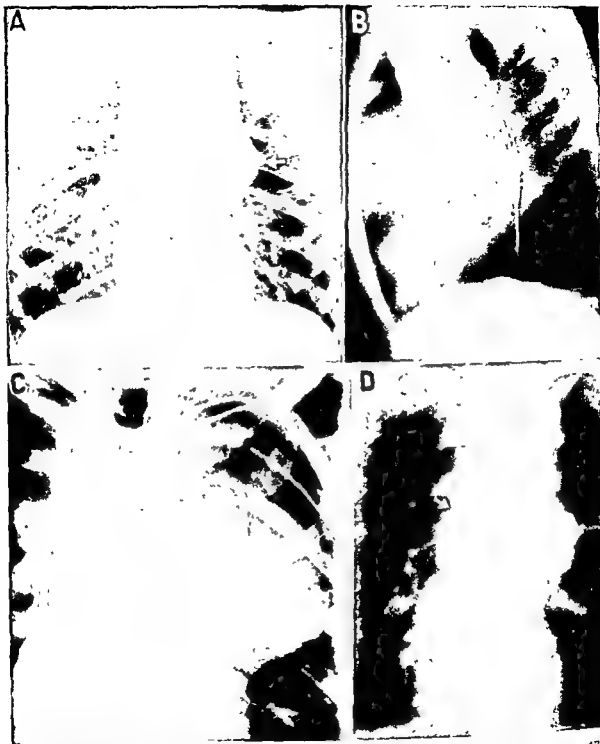

Fig. 477.—Abnormally draining systemic veins. Boy, aged 7 (A R. 470325); see Figure 478. Increase in breadth of superior part of the mediastinum, somewhat reminiscent of complete anomalous venous return to the left superior vena cava. It does not have the same rounded appearance. Catheter is passed into the right superior vena cava and left innominate vein. Tip has advanced into the left superior vena cava, which drains the hemiazygos vein and probably the azygos vein, at the level of the thyroid gland.

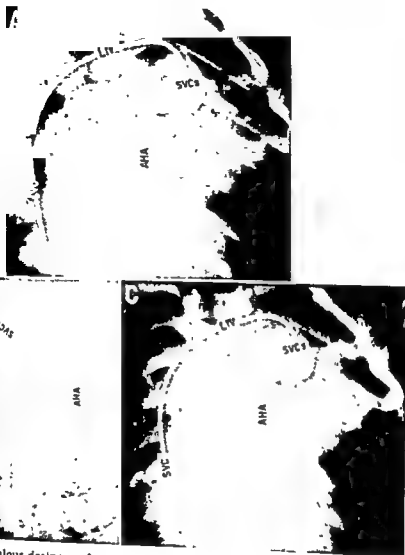

Fig 478 — Anomalous drainage of systemic veins. In panel A, the left atrium, inferior vena cava, and part of the superior vena cava empty in the left superior vena cava, SVC, right

to the left in the mediastinum, the appearance bore a faint likeness to that in anomalous venous return to a persisting left superior vena cava. The shape of the heart and the vascularity of the lungs had, however, the ordinary appearance. A similar malformation was described by Weber (687) in 1829.

The other case (Fig 8), in which more comprehensive anomalies of the systemic veins were present, is described in detail in Chapter 1, on Embryology.

In our series, we had no cases in which systemic veins opening into the left atrium gave rise to cyanosis (256, 267, 353, 452, 658).



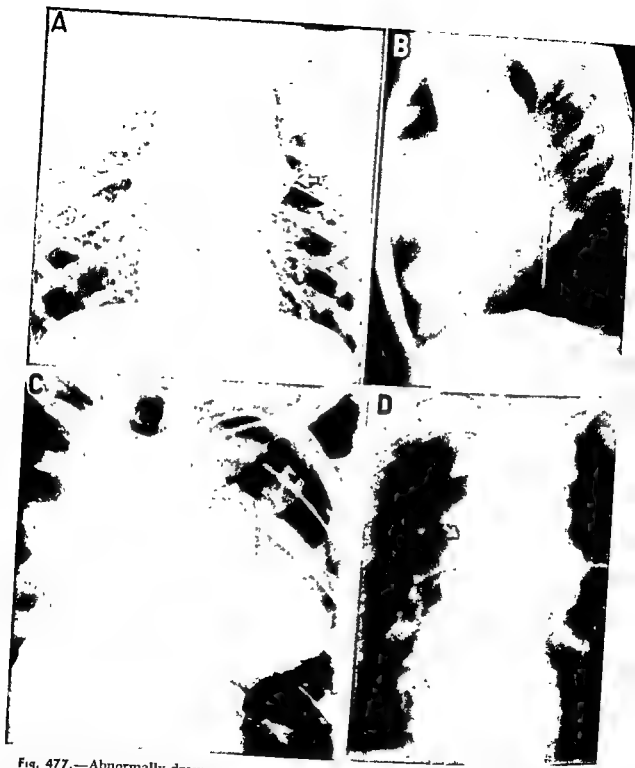

Fig. 477.—Abnormally draining systemic veins. Boy, aged 7 (A.R. 470325), see Figure 478. Increase in breadth of superior part of the mediastinum, somewhat reminiscent of complete anomalous venous return to the left superior vena cava. It does not have the same rounded appearance. Catheter  $\blacksquare$  passed into the right superior vena cava and left innominate vein. Tip has advanced into the left superior vena cava, which drains the hemiazygos vein and probably the azygos vein. No vessel visible at the site of the azygos vein above the right main bronchus, at the level of the bifurcation (arrow in D). In A, the triangular bulge (arrow) is caused by the thymus, which lies farther to the left than normally, probably owing to the vascular anomaly.

are of interest in a discussion of this question

**BOY, PREMATURE (G.L. 490812).**—The infant weighed 1,020 Gm at birth. During his first three weeks of life, no murmur was audi-

per minute. He resumed breathing in a few minutes, and a continuous murmur typical of patent ductus was then heard. Instead the same observations were made during several attacks of asphyxia which occurred in the following weeks. The auscultatory findings were subsequently entirely normal. The latest examination was made when he was 2 years old, and the heart findings were then normal.

**GIRL, NEWBORN (L.C. 520611).**—The patient had hemolytic disease of the newborn. She exhibited signs of cerebral involvement

first day of life because of hemolytic disease of the newborn. His respiration was extremely irregular and he was slightly cyanotic. During the first three weeks, a systolic murmur of varying intensity was heard over the pulmonary area. The auscultatory findings were subsequently normal. He was given repeated blood transfusions, but slight anemia persisted. Dur-

tion of the respiration and an improvement in the general condition. At 15 days of age, cardiac catheterization was performed in association with an exchange transfusion. The catheter was introduced with the utmost caution into the pulmonary artery, it passed with ease through the ductus arteriosus into the descending aorta. The relevant pressures and results of the gas analyses are shown in Table 13. The fact that the ductus was patent was demonstrated by the passage of the catheter. The dif-

TABLE 13.—MAIN FINDINGS ON CARDIAC CATHETERIZATION IN 2 CASES OF PATENT DUCTUS ARTERIOSUS IN THE NEONATAL PERIOD\*

CASE	PRESSURE MM Hg			O <sub>2</sub> CONTENT VOL %		COMMENTS
	RV	PA	Aorta	RV	PA	
L.C. 520611 (4 weeks)	30/0	—	—	92	11.1	Air breathing
G.J. 521011 (4 weeks)	30/3	30/18	—	10.0	10.4	100% O <sub>2</sub> breathing
G.J. 521011 (15 days)	33/0	37/22	70/60	98	10.4	Air breathing

\*The ductus subsequently closed spontaneously. In case L.C. 520611 the shunt decreased on breathing 100 per cent oxygen

and has regressed.

was performed at the age of 4 weeks (Table 13).

On this occasion there was a continuous murmur, and gas analysis showed a left to right shunt to the pulmonary artery. The right ventricular pressure was probably normal (normal values for this age group are lacking). On the patient's breathing 100 per cent oxygen the shunt decreased, since the pressure remained unchanged, this must have been due to narrowing of the ductus arteriosus. When the patient was discharged from the hospital at the age of 2 months, the murmur was still audible. When she was 4 years old, the murmur was still audible.

**BOY, NEWBORN (G.J. 521011).**—The infant was transferred from the obstetric clinic on his

ference between the oxygen content of the right ventricle and that of the pulmonary artery was not sufficient to afford definite evidence of a shunt. The most probable explanation of the murmur heard in the first three weeks of life is the patency of the ductus; the findings on cardiac catheterization give some support to this assumption.

Both the clinical observations and the results of cardiac catheterization indicate that asphyxia retards closure of a normal ductus arteriosus. On the other hand, it is not known whether this condition is in any

follow-up study of the mental and physical development in 85 children with asphyxia neonatorum made by one of us in collaboration with Hellstrom, no case with a patent ductus was found (328).

**ANATOMY.**—The ductus arteriosus varies greatly in width, length and shape. It is

WHEN A PATENT ductus arteriosus occurs in combination with an intracardiac malformation or an anomaly of the aortic arch system, it may have a beneficial effect on the circulation. Conversely, as an isolated lesion it always implies an increased burden on the heart. In all probability it is a true malformation and not merely a persistence of a communication normally present during fetal life. When an extremely wide ductus is found in newborn infants, there is an unquestionable malformation of the vessel which has prevented its closure at birth. Anatomic changes have also been found in the presence of a small patent ductus. Thus, the wall—particularly the intima—is far thinner than normally and the media contains much collagen (216).

**CLOSURE OF THE NORMAL DUCTUS ARTERIOSUS.**—The time at which the ductus normally closes has been much discussed. It is essential in this connection to distinguish between the anatomic and the functional closure. Complete obliteration takes place at a greatly varying time, ranging from two weeks to several months after birth (154). Functional closure is presumably brought about by contraction of the muscles of the duct. The wall of the ductus arteriosus is more muscular than that of other arteries (645). Barcroft's (39) physiologic studies of the fetal and neonatal circulation in the lamb showed that the ductus ceases to function a few minutes after birth. Dawes and his co-workers (183) reported similar ex-

periments, but found that the ductus was still patent 1½ hours after the beginning of ventilation. Experimental studies have shown that an increase in arterial oxygen tension promotes closure of the ductus (81, 384, 550).

Eldridge and Hultgren (230) found lower oxygen saturation of the arterial blood in the foot than in the hand in many healthy infants during the first days of life. This might have been due to a veno-arterial shunt through the ductus arteriosus. However, the babies were crying during sampling of the blood, and, in our experience, the pressure in the pulmonary artery can then rise to up to three times the resting level. The angiocardiographic technique has also been used to study closure of the ductus in infants (379, 437). The contrast medium may, however, affect vascular tonus (655) and thereby bring about a change in pressure in both the systemic and the pulmonary circuits. For this reason, it is difficult to draw any definite conclusions regarding the size and direction of the shunt.

It is a common observation that a systolic murmur may appear during the first days of life and then disappear entirely. It has been assumed that this is caused by functioning of the ductus arteriosus, which then closes after a few days (650). No proof has been brought forward in support of this hypothesis. The following cases, which we had the opportunity of observing,

of interest in a discussion of this question

Boy, PREMATURE (G.L. 490812) —The infant weighed 1,020 Gm at birth. During his

per minute. He resumed breathing in a few minutes, and a continuous murmur typical of patent ductus was then heard. Instead of the same observations were made during several attacks of asphyxia which occurred in the following weeks. The auscultatory findings were

one exhibited signs of cerebral involvement

first day of life because of hemolytic disease of the newborn. His respiration was extremely irregular and he was slightly cyanotic. During the first three weeks, a systolic murmur of varying intensity was heard over the pulmonary area. The auscultatory findings were subsequently normal. He was given repeated blood

tion of the respiration and an improvement in the general condition. At 15 days of age, cardiac catheterization was performed in association with an exchange transfusion. The catheter was introduced with the utmost caution into the pulmonary artery, it passed with ease through the ductus arteriosus into the descending aorta. The relevant pressures and results of the gas analyses are shown in Table 13. The fact that the ductus was patent was demonstrated by the passage of the catheter. The dif-

TABLE 13

Case	CARDIAC PRESSURE			VOL. %		Comments
	RV	PA	Aorta	RV	PA	
L.C. 520611	30/0	—	—	92	11.1	Air breathing
(4 weeks)	30/3	30/18	—	10.0	10.4	100% O <sub>2</sub> breathing
G.J. 521011	33/0	37/22	70/60	98	10.4	Air breathing
(15 days)						

The ductus subsequently closed spontaneously. In case L.C. 520611 the shunt decreased on breathing 100 per cent oxygen.

and her respiration was slow and deep. The hemolytic anemia was corrected by means of repeated blood transfusions.

ference between the oxygen content of the right ventricle and that of the pulmonary artery was not sufficient to afford definite evidence of a shunt. The most probable explanation of the murmur heard in the first three weeks of life is the patency of the ductus; the findings on cardiac catheterization give some support to this assumption.

On this occasion there was a continuous murmur, and gas analysis showed a left to right shunt to the pulmonary artery. The right ventricular pressure was probably normal (normal values for this age group are lacking). On the patient's breathing 100 per cent oxygen, the shunt decreased, since the pressure remained unchanged, this must have been due to narrowing of the ductus arteriosus. When the patient was discharged from the hospital at the age of 2 months, the murmur was still audible. When she was readmitted two months later because of severe brain damage, no pathologic murmur could be heard. She died at the age of 8 months. No cardiac malformation was found at autopsy and the ductus arteriosus was obliterated.

Boy, NEWBORN (G.J. 521011) —The infant was transferred from the obstetric clinic on his

Both the clinical observations and the results of cardiac catheterization indicate that asphyxia retards closure of a normal ductus arteriosus. On the other hand, it is not known whether this condition is in any way associated with a persistent patent ductus. In all of our cases, closure of the ductus took place eventually. In connection with a follow-up study of the mental and physical development in 85 children with asphyxia neonatorum made by one of us in collaboration with Hellstrom, no case with a patent ductus was found (328).

ANATOMY —The ductus arteriosus varies greatly in width, length and shape. It is



usual to differentiate a cylindric, a funnel-shaped, a window-shaped, and an aneurysmal ductus. In the funnel-shaped type, the ductus is wider at the aortic end and narrows toward the pulmonary artery. In the window-shaped and aneurysmal types, it forms a wide, direct communication between the aorta and the pulmonary artery. The ductus arteriosus runs from the aorta, immediately below the origin of the left subclavian artery, to the pulmonary artery,

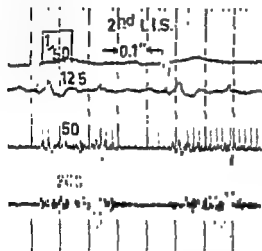

Fig. 479.—Patent ductus arteriosus. Phonocardiogram illustrating a typical continuous murmur in a 10-day-old girl (L C 520611). At 4 months of age, no murmur was audible. Bowed figures denote degree of amplification, other figures denote standard frequencies of the filters L.I.S., left interspace.

near the bifurcation. A right-sided ductus is extremely uncommon.

Our series comprised 138 cases of patent ductus arteriosus 103 girls and 35 boys. The preponderance of females in our series is in agreement with the general sex incidence of this cardiac malformation.

Cardiac catheterization was performed in only 47 of our cases, they therefore comprise selected material. They consisted partly of cases in which the clinical diagnosis was uncertain, or a coincident malformation was suspected, and partly of cases with marked clinical signs and symptoms. Other cardiac anomalies were, in fact, found in 12 of these cases: ventricular septal defect (two cases), ventricular septal defect and pulmonary stenosis (one case),

atrial septal defect (one case), aortic stenosis (five cases), valvular pulmonary stenosis with stenosis of the right branch of the pulmonary artery (one case), infundibular stenosis with coarctation of the aorta (one case), and complete A-V block (one case). Thus, 126 cases of uncomplicated patent ductus arteriosus remain, the diagnosis was confirmed at operation in every case. In addition, angiocardiographic examination only was performed on four adults who were treated at another clinic and for this reason are not included in the clinical description.

Both age distribution and physical development are recorded in Figure 480. Those patients who showed the greatest degree of underdevelopment were also those with the most severe heart disease, with a large shunt, and with considerable enlargement of the heart.

#### CLINICAL FEATURES

✓ Since the ductus arteriosus joins two arterial systems differing greatly in pressure throughout the cardiac cycle, a flow can take place during both systole and diastole. The resistance is occasionally greater in the pulmonary than in the systemic circulation, and the flow then goes from the pulmonary artery to the aorta. The blood may sometimes be shunted through the ductus only during systole.

The left to right shunt through the ductus implies an ineffective flow which places an additional burden on the left ventricle. This flow passes from the aorta to the ductus and continues through the pulmonary circulation to the left atrium and back to the left ventricle. These chambers and vessels therefore become dilated. If pressure in the pulmonary artery is high, the right ventricle is also overburdened and becomes hypertrophied.

The most common cause of death is heart failure, which does not usually appear until the fourth decade (133), but may occasionally appear as early as the first year of life (447). Many deaths have also been caused by bacterial endocarditis.

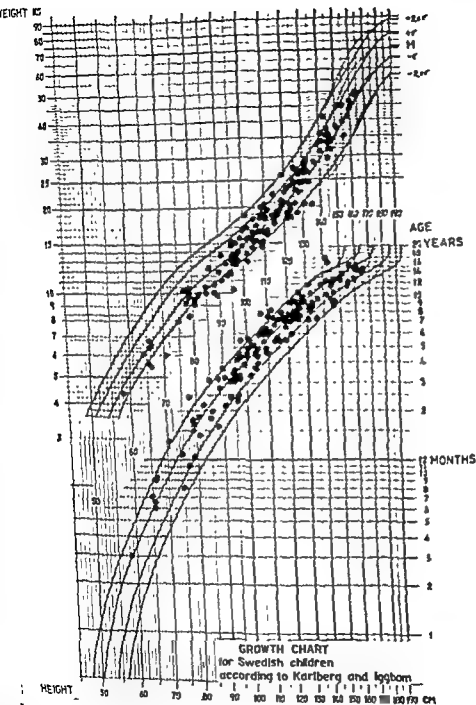

Fig 480 — Phorolant J

Greatest L  
of heart.  
Iggbom J

The overwhelming majority of our patients were asymptomatic. Our series nevertheless comprises only children under 17 years of age, and symptoms seldom make their appearance before adult age. More or less marked symptoms were, however, present in 28 cases. The most common mani-

disability, and three of these patients were cyanotic. It is always exceedingly difficult to judge the statements in the history, and the normal physical tolerance of a child of a certain age is hard to determine. After an operation, the parents not uncommonly state that a marked improvement has taken place, even when, preoperatively, the child was said to "behave exactly like a healthy child." Consequently, it is probable that a larger number of children than the aforementioned actually had symptoms of some kind.

In our series, the age distribution was the same among those with and without symptoms. The symptoms had an early onset, in 10 cases during the first months of life. In certain cases the symptoms were first noticed after the child had started to walk, but in only two cases did an exacerbation occur during school age. Of the 47 patients who underwent cardiac catheterization, 21 had symptoms and 26 were asymptomatic. Pulmonary hypertension was a characteristic feature in the patients with symptoms, all but three had a systolic pressure in the pulmonary artery in excess of 40 mm Hg, whereas pressure was raised in only four of the asymptomatic patients.

The *physical working capacity* was determined in only nine cases. It was low when pulmonary hypertension was present, but was normal in cases with normal or only slightly raised pulmonary artery pressure, even if the left to right shunt was large

in his classic lecture to medical students in Edinburgh in 1900. The murmur is both systolic and diastolic in time, it has a definite crescendo up to the second sound and then decreases in amplitude, waning in late diastole. It is usually localized to the second left interspace and is transmitted to the left axilla and to the interscapular region. The murmur is characterized by its accentuation during systole. In many cases there is a distinct pause after the end of the first sound, the murmur then begins in mid-systole. On the phonocardiogram, this is manifested by a shift of the murmur to the right in the cardiac cycle. It was this shift, heard by Gibson on simple auscultation, that led him to infer that the murmur was on a vascular and not on a cardiac basis. In infants, the position of the murmur in the cardiac cycle can be determined only with difficulty on auscultation, owing to their rapid heart rate. It nevertheless appears distinctly on the phonocardiogram (167, 296, 462, 463, 466).

Figure 481 shows phonocardiograms in four typical cases of patent ductus arteriosus. A and B are from patients with a small patent ductus and a fairly insignificant shunt, whereas C and D are from patients with a wide patent ductus and a large shunt. In the latter instance, the murmur is seen to fill the whole of the cardiac cycle. It is probable that the murmur occurs when the blood flows out of the patent ductus into the pulmonary artery. Flow through the ductus is greatest when the difference between the pressure of the aorta and the pulmonary artery is most marked, i.e., when the pulse wave through the aorta has reached the ductus, about 0.02 sec after its start from the aortic orifice. This slight delay does not explain the fact that the maximum intensity of the murmur coincides with the second sound. The flow is nevertheless retarded by a narrow ductus, and the maximal inflow to the pulmonary artery therefore occurs only with the second sound. When the ductus is extremely wide, the systolic accentuation occurs at the beginning of systole. A purely systolic murmur is sometimes heard in such cases, ow-

### PHYSICAL SIGNS

The most characteristic finding in patent ductus is the *continuous murmur*. It was described for the first time by Gibson (276)

ing to the fact that a pressure gradient is present only during systole.

Cases in which the characteristic continuous murmur is lacking have sometimes been denoted as atypical, or the term atypical murmur has been used. In our series, 15

a louder systolic murmur (Fig. 482). In one case there was a faint diastolic murmur only (Fig. 483). The other 10 patients, who had a left to right shunt only, presented a loud murmur which started immediately after the first sound and ended with the

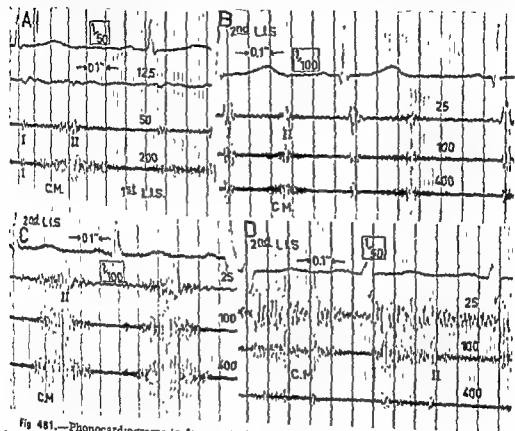

Fig 481.—Phonocardiograms in four typical cases of patent ductus arteriosus. A girl, age 15, with a continuous murmur. A, girl, age 15, with a continuous murmur. B, girl, age 15, with a continuous murmur. C, girl, age 15, with a continuous murmur. D, girl, age 15, with a continuous murmur.

publication  
LIS, left

CM, continuous murmur.

such cases were found, cardiac catheterization disclosed considerable pulmonary hypertension in all of them. The hemodynamic features of these cases are discussed in more detail later (p. 558). A mixed or a reversed shunt only was present in five of them, in two of these cases there was an extremely faint systolic murmur and in two

second sound. In some of the cases there were, however, small vibrations at the beginning of diastole (Fig. 484). A murmur may be lacking entirely (603, 698).

A marked third sound or a short, low-frequency mesodiastolic murmur over the apex can often be heard and recorded in cases with a large left to right shunt

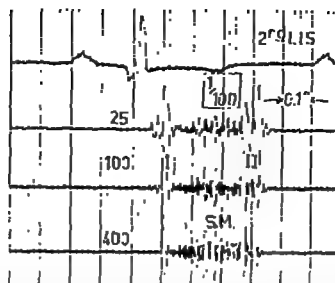

Fig. 482.—Phonocardiogram in atypical case of patent ductus arteriosus. Girl, aged 7 (L.C. 460210), thin, with no cyanosis. Roentgenologic examination showed greatly enlarged heart. Systolic murmur with slightly split, accentuated second sound, no diastolic murmur. Pressure, aortic 67/47 mm Hg, PA 82/54 (see p. 558). Mixed shunt. Oxygen saturation in the descending aorta, 84 per cent. Very large ductus, circumference at operation, 38 mm. Boxed figures denote degree of amplification, other figures denote standard frequencies of the filters. II, 2nd heart sound, SM, systolic murmur, L I S, left interspace.

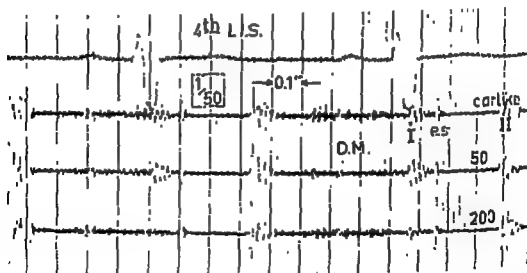

Fig. 483.—Phonocardiogram in atypical case of patent ductus arteriosus. Girl, aged 7 (L.C. 460210), thin, with no cyanosis. Roentgenologic examination showed greatly enlarged heart. Systolic murmur with slightly split, accentuated second sound, no diastolic murmur. Pressure, aortic 67/47 mm Hg, PA 82/54 (see p. 558). Mixed shunt. Oxygen saturation in the descending aorta, 84 per cent. Very large ductus, circumference at operation, 38 mm. Boxed figures denote degree of amplification, other figures denote standard frequencies of the filters. I, 1st sound, II, 2nd sound, D.M., diastolic murmur, es, early pulmonary sound, L I S, left interspace.

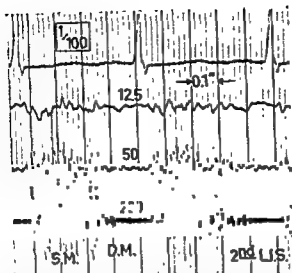

Fig. 484.—Phonocardiogram in atypical case of patent ductus arteriosus. Boy, aged 3 (L.H. 490418). Murmur begins with high amplitudes immediately after the 1st sound. After the 2nd sound, there are only faint protodiastolic vibrations. No continuous murmur. Pressure, aorta 95/42 mm Hg. PA 80/50. At operation, the ductus was found to be as wide as the aorta. Left to right shunt. After operation, a systolic murmur persists, probably due to valvular or subvalvular aortic stenosis. Boxed figures denote degree of amplification, other figures denote standard frequencies of the filters. I, 1st sound, II, 2nd sound, DM, diastolic murmur, LIS, left interspace, SM, systolic murmur.

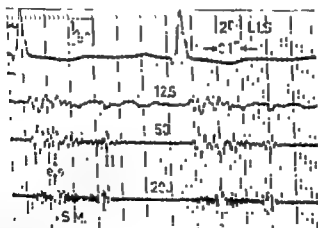

Fig. 485.—Phonocardiogram in atypical case of patent ductus arteriosus. Boy, aged 3 (L.H. 490427). Physical and mer heart. High pulmonary pressure with marked stenosis. Other figures denote standard frequencies of the filters. I, 1st sound, II, 2nd sound, DM, diastolic murmur, LIS, left interspace, SM, systolic murmur.

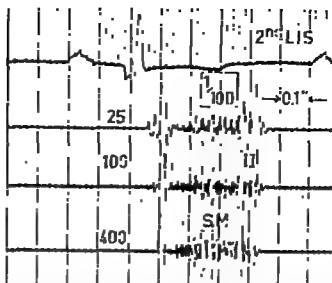

Fig. 482.—Phonocardiogram in atypical case of patent ductus arteriosus. Girl, aged 7 (L.C. 460210); thin, with no cyanosis. Roentgenologic examination showed greatly enlarged heart. Systolic murmur with slightly split, accentuated second sound, no diastolic murmur. Pressure aortic 67/47 mm Hg, PA 82/54 (see p. 558). Mixed shunt. Oxygen saturation in the descending aorta, 84 per cent. Very large ductus; circumference at operation, 38 mm. Boxed figures denote degree of amplification, other figures denote standard frequencies of the filters. II, 2nd heart sound, SM, systolic murmur, L I S, left interspace.

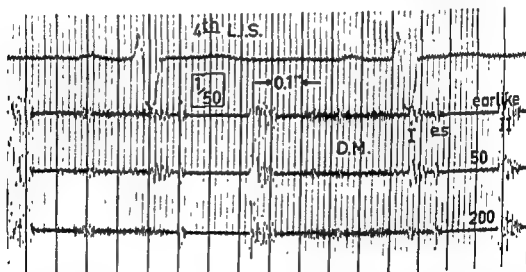

Fig. 483.—Phonocardiogram in atypical case of mixed shunt. Girl, aged 7 (L.C. 460210); thin, with no cyanosis. Roentgenologic examination showed greatly enlarged heart. Diastolic murmur, no systolic murmur. Boxed figures denote degree of amplification, other figures denote standard frequencies of the filters. I, 1st sound, II, 2nd sound, D.M., diastolic murmur, earl ke, early pulmonary sound, L I S, left interspace.

■ then usually heard over the whole thorax. (5) Venous hum of the neck. This murmur ■ easy to distinguish, since the diastolic component is strongest, it is heard most distinctly to the right of the sternum and above the clavicle, and better in the upright than in the recumbent position. A venous hum on abnormal venous return to the left superior vena cava is, on the contrary, more difficult to differentiate from a patent ductus arteriosus (Fig 447, p. 491). (6) Multiple stenoses in the peripheral parts of the branches of the pulmonary artery (490). (7) A vascular communication between a coronary artery and the pulmonary artery (62).

A ventricular septal defect associated with aortic regurgitation may give rise to a murmur simulating that in patent ductus arteriosus (78, 292, 650, 705). Although we have no personal experience of such cases, we feel that it should be possible by phonocardiography to distinguish these murmurs from the typical or atypical murmur in patent ductus arteriosus.

In the mildest cases of patent ductus, a faint continuous murmur ■ the only finding on clinical examination. If the murmur is louder, a thrill is also present. With a large shunt, there is considerable enlargement of the heart. Precordial bulge and a resistant, laterally displaced apex beat, of increased breadth, are then found. Pulmonary hypertension causes right ventricular hypertrophy, the whole precordium is then heaving and the second sound over the pulmonary area accentuated. A large diastolic flow from the aorta to the pulmonary artery lowers the diastolic pressure in the systemic circulation, and the amplitude of the pulse becomes greater, as in aortic incompetence.

Cyanosis is uncommon in patent ductus arteriosus. Two of our patients had, however, exhibited cyanosis since the first months of life. In these cases there was a reversed shunt, but no difference in the degree of cyanosis in the upper and lower half of the body could be observed. In three other cases with a reversed shunt, no cyanosis was present.

## ELECTROCARDIOGRAPHY

A narrow patent ductus with an insignificant shunt is associated with so small an

When the shunt through the ductus is larger, signs of left ventricular hypertrophy arise. If pulmonary hypertension is superadded, there is overburdening of the right ventricle as well, and signs of right ventricular hypertrophy also make their appearance.

In our series isolated left ventricular hypertrophy was present in 21 cases, isolated right ventricular hypertrophy in five cases, and combined hypertrophy in 14. Cardiac catheterization was performed in 32 of the 43 cases with a pathologic electrocardiogram. All of those patients with signs of left ventricular hypertrophy had a large left to right shunt, and all with signs of right ventricular hypertrophy had a systolic pressure in the right ventricle in excess of 50 mm Hg. In one of the five patients with isolated right ventricular hypertrophy the condition was complicated by an atrial septal defect and in another by pulmonary stenosis, and in three cases there was high pulmonary vascular resistance. The three last-mentioned patients also had abnormally high P waves in V<sub>1</sub>.

The P-R interval was not prolonged in any of our cases, but in one case there was a congenital complete A-V block. An incomplete right bundle-branch block was present in four cases.

As in ventricular septal defect, the ECG picture varies considerably with the size of the shunt and the pulmonary artery pressure. The ECG has no features specific to patent ductus arteriosus. Consequently, it is of no great diagnostic value, although it gives a good idea of the degree of hemodynamic disturbances.

## ROENTGENOLOGIC EXAMINATION

The increased blood flow in the aorta up to the mouth of the ductus arteriosus, in the



We found a systolic click (417) (see p. 419) in only six cases, but it may possibly have been masked in many cases by the murmur. It occurred 0.05 to 0.10 sec after the beginning of the first sound (Fig. 485).

A view generally held is that infants with a patent ductus arteriosus usually present a systolic murmur alone (177, 273, 557, 569, 650, 725). This is considered to be dependent on the low pressure gradient between the pulmonary artery and the aorta found at this age. In our experience, even

In infants, the murmur varies with respiration and with the variation in intrathoracic pressure produced by it. On crying or forced breathing, the murmur may be inaudible or audible only in systole. It is often necessary to listen for some time, preferably when the patient is asleep as well, before the continuous murmur can be heard. As we have already mentioned, it may be difficult to hear the diastolic murmur in infants, owing to the rapid heart rate with shortening of diastole in particular. Consequently, the

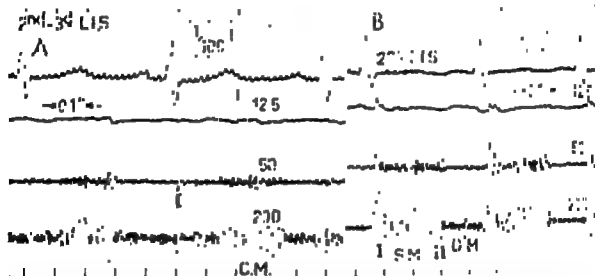

Fig 486.—Phonocardiograms in patent ductus arteriosus in infancy. A, boy, aged 6 months (R H 520302) No cardiac symptoms. At routine examination, typical continuous murmur (CM) was heard. Operation at 11 months of age showed a short, wide ductus with 30 mm circumference and retarded

with vibrations during diastole (DM), no typical con-  
 crease of amplification, other figures denote standard  
 space.

during the first month of life the pressure in the aorta is considerably higher than in the pulmonary artery during both systole and diastole, consequently, there is nothing to prevent a continuous murmur. Our series includes nine children less than 12 months old, a continuous murmur was lacking in only three of them. The youngest patient, aged 3 months, had a typical continuous murmur. Three of the 10 children aged 1 to 2 years had an atypical murmur. These six patients with a systolic murmur only had a wide ductus and pulmonary hypertension.

phonocardiogram often confirms the diagnosis in children of this age (Fig 486).

A continuous murmur can also be heard in other cardiac or vascular anomalies (296). The following are pertinent in the present connection: (1) Aortic pulmonary septal defect. (2) Aneurysm of a sinus of Valsalva with rupture into the right ventricle or atrium. (3) Arteriovenous fistula in the thorax. (4) Collateral circulation between the bronchial and the pulmonary arteries in tetralogy of Fallot with severe pulmonary stenosis or atresia. The murmur

is then usually heard over the whole thorax.

(5) Venous hum of the neck. This murmur is easy to distinguish, since the diastolic component is strongest, it is heard most distinctly in the right of the sternum and above the clavicle, and better in the upright than in the recumbent position. A venous hum on abnormal venous return to the left superior vena cava is, on the contrary, more difficult to differentiate from a patent ductus arteriosus (Fig. 447, p. 491). (6) Multiple stenoses in the peripheral parts of the branches of the pulmonary artery (490). (7) A vascular communication between a coronary artery and the pulmonary artery (62).

A ventricular septal defect associated with aortic regurgitation may give rise to a murmur simulating that in patent ductus arteriosus (78, 292, 650, 705). Although we have no personal experience of such cases, we feel that it should be possible by phonocardiography to distinguish these murmurs from the typical or atypical murmur in patent ductus arteriosus.

In the mildest cases of patent ductus, a continuous murmur is the only finding on clinical examination. If the murmur is louder, a thrill is also present. With a large shunt, there is considerable enlargement of the heart. Precordial bulge and a resistant, laterally displaced apex beat, of increased breadth, are then found. Pulmonary hypertension causes right ventricular hypertrophy, the whole precordium is then heaving and the second sound over the pulmonary area accentuated. A large diastolic flow from the aorta to the pulmonary artery lowers the diastolic pressure in the systemic circulation, and the amplitude of the pulse becomes greater, as in aortic incompetence.

Cyanosis is uncommon in patent ductus arteriosus. Two of our patients had, however, exhibited cyanosis since the first months of life. In these cases there was a reversed shunt, but no difference in the degree of cyanosis in the upper and lower half of the body could be observed. In three other cases with a reversed shunt, no cyanosis was present.

## ELECTROCARDIOGRAPHY

A narrow patent ductus with an insignificant shunt is associated with so small an extra burden on the heart that no signs of hypertrophy appear on the ECG. A normal ECG was found in 95 of our cases.

When the shunt through the ductus is larger, signs of left ventricular hypertrophy arise. If pulmonary hypertension is superadded, there is overburdening of the right ventricle as well, and signs of right ventricular hypertrophy also make their appearance.

In our series isolated left ventricular hypertrophy was present in 21 cases, isolated right ventricular hypertrophy in five cases, and combined hypertrophy in 14. Cardiac catheterization was performed in 32 of the 43 cases with a pathologic electrocardio-

in the right ventricle in excess of 50 mm Hg. In one of the five patients with isolated right ventricular hypertrophy the condition was complicated by an atrial septal defect and in another by pulmonary stenosis, and in three cases there was high pulmonary vascular resistance. The three last-mentioned patients also had abnormally high P waves in V<sub>1</sub>.

The P-R interval was not prolonged in any of our cases, but in one case there was a congenital complete A-V block. An incomplete right bundle-branch block was present in four cases.

As in ventricular septal defect, the ECG picture varies considerably with the size of the shunt and the pulmonary artery pressure. The ECG has no features specific to patent ductus arteriosus. Consequently, it

## ROENTGENOLOGIC EXAMINATION

The increased blood flow in the aorta up to the mouth of the ductus arteriosus, in the

We found a systolic click (417) (see p. 419) in only six cases, but it may possibly have been masked in many cases by the murmur. It occurred 0.05 to 0.10 sec after the beginning of the first sound (Fig. 485).

A view generally held is that infants with a patent ductus arteriosus usually present a systolic murmur alone (177, 273, 557, 569, 650, 725). This is considered to be dependent on the low pressure gradient between the pulmonary artery and the aorta found at this age. In our experience, even

In infants, the murmur varies with respiration and with the variation in intrathoracic pressure produced by it. On crying or forced breathing, the murmur may be inaudible or audible only in systole. It is often necessary to listen for some time, preferably when the patient is asleep as well, before the continuous murmur can be heard. As we have already mentioned, it may be difficult to hear the diastolic murmur in infants, owing to the rapid heart rate with shortening of diastole in particular. Consequently, the

Fig. 486.—Phonocardiograms in patent ductus arteriosus in infancy. A, boy, aged 6 months (R H 520302) No cardiac symptoms. At routine examination, typical continuous murmur (CM) was heard. Operation at 11 months of age showed a short, wide ductus with 30 mm circumference. B, girl, aged 11 months (J W. 511218) Repeated, severe bronchopneumonia and retarded physical development. High pressure in pulmonary artery (48/30 mm Hg) and aorta (103/37). At operation, the ductus was found to be even wider than the aorta. Murmur is late systolic (SM) with vibrations during diastole (DM); no typical continuous murmur. Boxed figures denote degree of amplification, other figures denote standard frequencies of the filters. L I S, left inter space

during the first month of life the pressure in the aorta is considerably higher than in the pulmonary artery during both systole and diastole, consequently, there is nothing to prevent a continuous murmur. Our series includes nine children less than 12 months old, a continuous murmur was lacking in only three of them. The youngest patient, aged 3 months, had a typical continuous murmur. Three of the 10 children aged 1 to 2 years had an atypical murmur. These six patients with a systolic murmur only had a wide ductus and pulmonary hypertension.

phonocardiogram often confirms the diagnosis in children of this age (Fig. 486).

A continuous murmur can also be heard in other cardiac or vascular anomalies (296). The following are pertinent in the present connection. (1) Aortic pulmonary septal defect. (2) Aneurysm of a sinus of Valsalva with rupture into the right ventricle or atrium. (3) Arteriovenous fistula in the thorax. (4) Collateral circulation between the bronchial and the pulmonary arteries in tetralogy of Fallot with severe pulmonary stenosis or atresia. The murmur



Fig 487.—Patent ductus arteriosus. Girl, aged 5 (A M 470903). Increased vascularity of the lungs, enlargement of left atrium and ventricle, no increased contiguity of surface of right ventricle to anterior wall of the thorax, indicative of hypertrophy, no apparent dilatation of aorta.

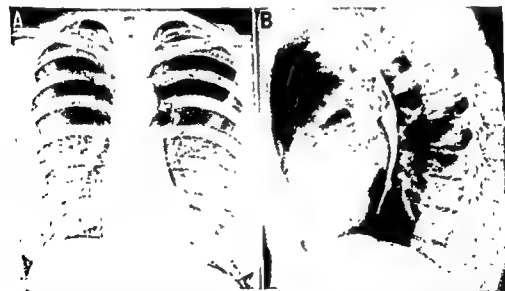

Fig 488.—Patent ductus arteriosus. Woman, aged 26 (G P 270812), see Figure 508 (p 563). Increased vascularity of lungs, enlargement of left atrium, slight dilatation of ascending aorta and aortic arch, with distinct infundibulum (arrow in A)

pulmonary circulation, left atrium, and left ventricle causes dilatation of these vessels and chambers of the heart. Roentgenologic examination of 81 patients, 77 children and four adults, showed that the appearance is to some extent the same as in ventricular septal defect. However, in patent ductus arteriosus, the ascending aorta and the aortic arch are usually dilated and the right ventricle is not enlarged. In ventricular septal defect with a definite left to right shunt, the aorta is of normal width or narrow and the right ventricle is enlarged and hypertrophic. When patent ductus is complicated by pulmonary hypertension, hypertrophy of the right ventricle results. It is then nearly always difficult to make a roentgenologic differential diagnosis between ventricular septal defect and patent ductus.

**UNCOMPLICATED PATENT DUCTUS ARTERIOSUS.**—In the roentgenologic examination, two factors are of special importance: the width of the aorta and the size of its pulsations. It is not, however, invariably possible to identify the aorta on the roentgenograms in small children. It was clearly outlined in only 12 of our 25 patients under 3 years of age. During the first year of life, the aortic arch lies medially and may be wholly or partly overlapped by the thymus; consequently, it cannot be visualized without overlapping to the same extent as later. The aortic arch is occasionally distinct despite complete overlapping by the thymus. The evaluation is facilitated to some degree by contrast filling of the esophagus. Of 115 patients consisting of children over 3 years old and adults, 49 presented dilatation of the aorta, and in the rest it had a normal appearance (Figs. 487–491). The pulsations of the aorta were often distinctly increased, this could be observed in small children as well, although it was sometimes impossible to reach a definite decision, owing to their greatly increased heart rate and restlessness.

A conclusive finding is a local dilatation of the aortic arch (Figs. 488, 489, and 491). Its morphologic basis is a funnel-shaped widening of the aorta around the opening of the ductus arteriosus, denoted as the in-

fundibulum (629). Jönsson and Saltzman (372) have pointed out that it can be demonstrated on ordinary roentgenologic examination and observed it in about 50 per cent of adult patients. It is not such a common finding in children. We observed it in only 20 of our 126 children. In the age group under 3 years, it was seen in one case only. It may be that the degree of dilatation of the infundibulum depends on the age of the patient, since it cannot be demonstrated as frequently in older children as in adults. In the youngest children, its visualization is also hampered by technical difficulties. Exposures are seldom obtained during maximal inspiration, and the aortic arch is therefore less prominent. A dilated infundibulum of the aorta is indicative but not pathognomonic of a patent ductus in children. We have observed in healthy individuals a structure whose appearance differs in no respect. Thus when a dilated infundibulum of the aorta appears as an isolated finding, which applied in four of our cases it is of no decisive diagnostic importance.

Calcifications at the site of the ductus arteriosus were not seen in our series. They seem to have been described chiefly in older patients (474).

In most of our cases the main trunk of the pulmonary artery and its branches in the hilum were dilated, as an indication of an increased blood volume in the pulmonary circulation. The dilatation of the main trunk was seldom gross; it was usually moderate, not infrequently slight, and sometimes lacking entirely. The pulsations in the main trunk were distinctly increased in size in not a few of the cases, but they were only occasionally as conspicuous as in a large ventricular or atrial septal defect. The increased pulsations are presumably due partly to associated movements transmitted from the aorta. Another probable contributory factor is the blood flow from the ductus which, although it is continuous, varies in size during the cardiac cycle.

Left atrial enlargement is a characteristic feature of patent ductus arteriosus (201, 240). It is caused by the increased blood flow in the pulmonary circulation. The



Fig 487.—Patent ductus arteriosus. Girl, aged 5 (A K 470903). Increased vascularity of the lungs, enlargement of left atrium and ventricle, no increased contiguity of surface of right ventricle to anterior wall of the thorax, indicative of hypertrophy, no apparent dilatation of aorta.

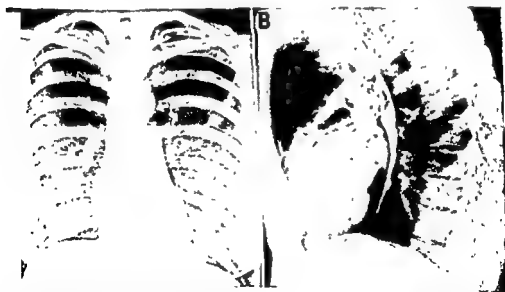

Fig 488 —Patent ductus arteriosus Woman, aged 26 (G P 270812), see Figure 508 (p 563). Increased vascularity of lungs, enlargement of left atrium, slight dilatation of ascending aorta, with distinct infundibulum (arrow in A).



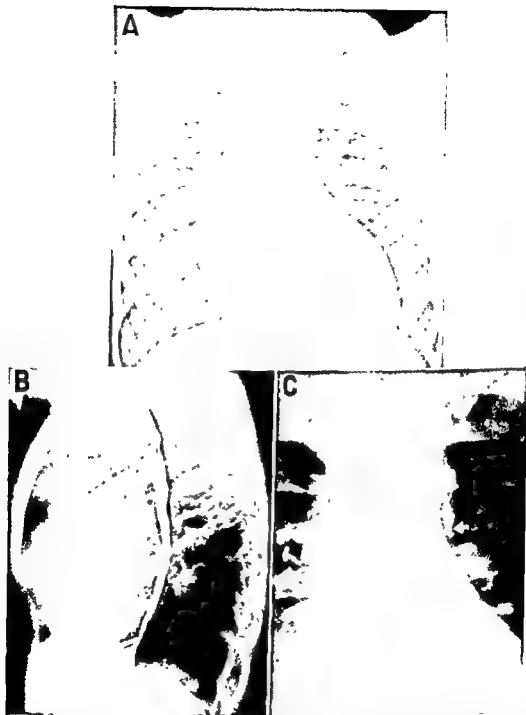

**Fig. 489.**—Patent ductus arteriosus with slight pulmonary hypertension. Boy, aged 10 (G.P. 421217). Greatly increased vascularity of lungs, enlargement of left atrium and left and right ventricles, marked dilatation of ascending aorta and aortic arch, with distinct infundibulum (arrow in C).

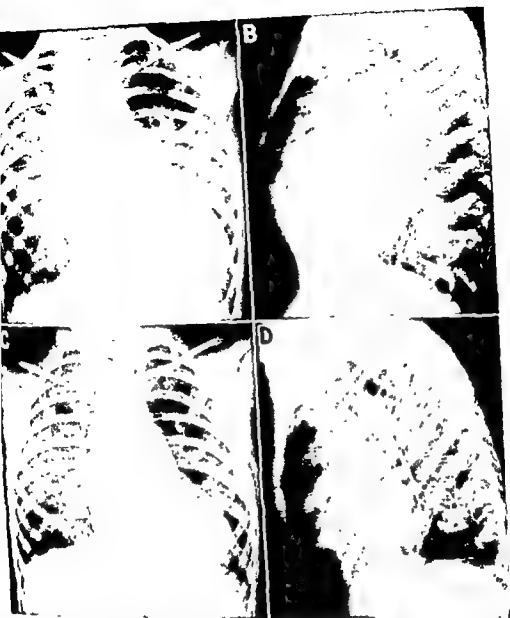

Fig 490 —Patent ductus arteriosus with very large left to right shunt Boy, aged 3 (L H 490-118) A and B, before ligation of the ductus. Considerable increase in heart volume, with enlargement of left atrium and left and right ventricles, pronounced dilatation of pulmonary arteries. C and D, after ligation of the ductus. Marked reduction in heart size and lung volume.



atrium was enlarged in 93 of our 104 cases with a left to right shunt only. No dilatation of the auricular appendage was found. When the shunt is small, the atrium is not enlarged. In 20 cases with typical clinical findings and a diagnosis verified at operation, the roentgenologic appearance was also normal in every other respect.

The enlargement of the left ventricle, which is due mainly to dilatation, may be difficult to judge objectively on roentgeno-

ment was present in a few cases (Fig 490). In half of the cases the heart was definitely but moderately enlarged, and in the rest the values for the heart volume lay at the upper limit of the normal range of variations. Postoperatively, there was usually a rapid normalization of the heart volume.

The variations in the heart volume in a newborn infant with intermittent patent ductus arteriosus illustrate the effect of the shunt on the size of the heart.



Fig. 491.—Patent ductus arteriosus. Girl, aged 14 (SS 401116). Considerable dilatation of ascending aorta and aortic arch, with distinct infundibulum (arrow).

logic examination. When the dilatation is distinct, there is increased curvature of the posterior and lateral border of the ventricle, and a depression of the apex into the diaphragm is often seen.

The increase in the heart volume is to be ascribed to the dilatation of both the left atrium and the left ventricle. Gross enlarge-

Two days later, a continuous murmur was heard and the heart volume had increased to 54 ml. After a further seven days, the auscultatory findings were once more normal and the heart volume was 40 ml. At 11 months of age, both the heart volume and the physical findings were normal.

Fig. 492.—Changes in roentgenologic appearance of heart in connection with opening and closure of the ductus arteriosus in a newborn child. Girl (L.C. 520611). A and B, on the 5th day of life, heart of normal size and outline, vascularity of lungs normal; auscultatory findings normal. C and D, on the 7th day, considerable increase in heart volume and vascularity of lungs, continuous murmur. E and F, on the 14th day, heart volume and vascularity of lungs approximately the same as on 5th day, decrease in size of left atrium, normal auscultatory findings. →

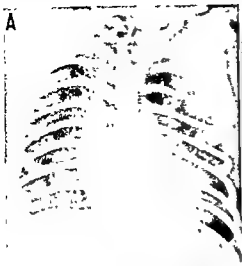

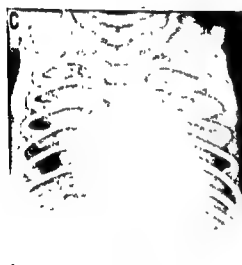

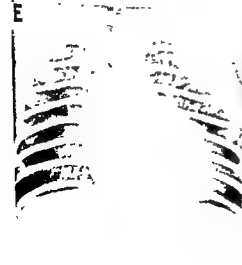

Fig 492 (legend on facing page)

**PATENT DUCTUS ARTERIOSUS COMPLICATED BY SEVERE PULMONARY HYPERTENSION.**—In 19 cases, pulmonary hypertension was recorded on cardiac catheterization. The roentgenologic appearance differed in certain respects in this group of patients (Figs. 493–495, 496, 497, and 498). There was increased contiguity of the heart surface to the wall of the thorax, sometimes with definite curvature of the anterior border and an upturned apex

Table 14 (see p. 558) and two adults, the shunt through the ductus was mixed or reversed. It is noteworthy that the ascending aorta and the aortic arch were not dilated in these cases (Figs. 494–497). In one case with a reversed shunt (Fig. 495), neither the left atrium nor the left ventricle was enlarged and the vascularity of the lungs was not increased. In the periphery of the lungs, the vessels were, in fact, narrow. In another case with a reversed shunt through

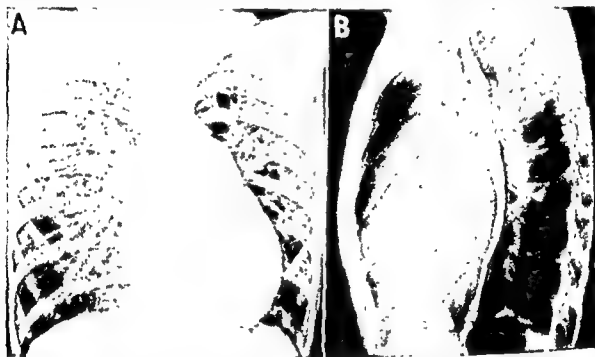

Fig. 493.—Patent ductus arteriosus with pulmonary hypertension. Girl, aged 10 (LR 430114), see Figure 575 (p. 630). Moderate increase in heart volume and vascularity of lungs, enlargement of left atrium and left and right ventricles, curvature of apex, dilatation of pulmonary artery and aorta.

as indications of right ventricular enlargement and hypertrophy. The pulmonary artery was, on the whole, more dilated. The cases with the most marked dilatation of the pulmonary artery were, in fact, found in this group. Special investigations were required in several of the cases in order to make a differential diagnosis between ventricular septal defect and patent ductus with pulmonary hypertension. When infundibular dilatation of the aortic arch could be demonstrated (Fig. 489) it was, however, of valuable diagnostic importance.

In seven cases, the five children listed in

the ductus and a left to right shunt through a ventricular septal defect (Fig. 497), the appearance was the same as in a mixed shunt through the ductus (cf Figs. 494 and 496). No calcifications were observed in the pulmonary vessels.

In these cases as well, the size of the left atrium varied consistently in relation to the blood volume in the pulmonary circulation. The right atrium was enlarged in most cases.

Associated malformations were present in 12 cases. They consisted of atrial septal defect, ventricular septal defect, ventricu-



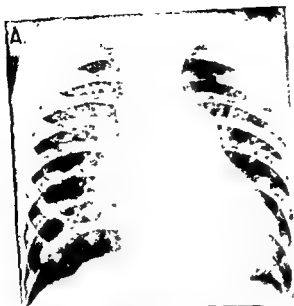

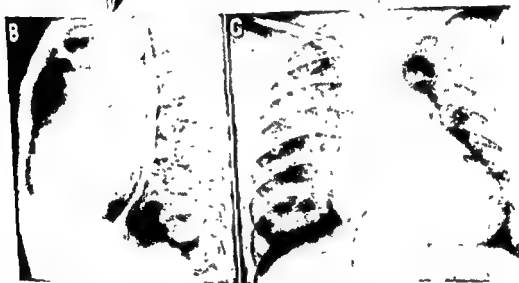

Fig. 494.—Patent ductus arteriosus with equilibrated pressure in pulmonary artery and aorta. Girl, aged 11 (I H 510424), see Figure 521 (p. 574). Mixed shunt, moderate enlargement of left atrium, considerable enlargement of right ventricle, great dilatation of pulmonary artery, none of the aorta. C, catheter passes through ductus into aortic arch and out into innominate artery.



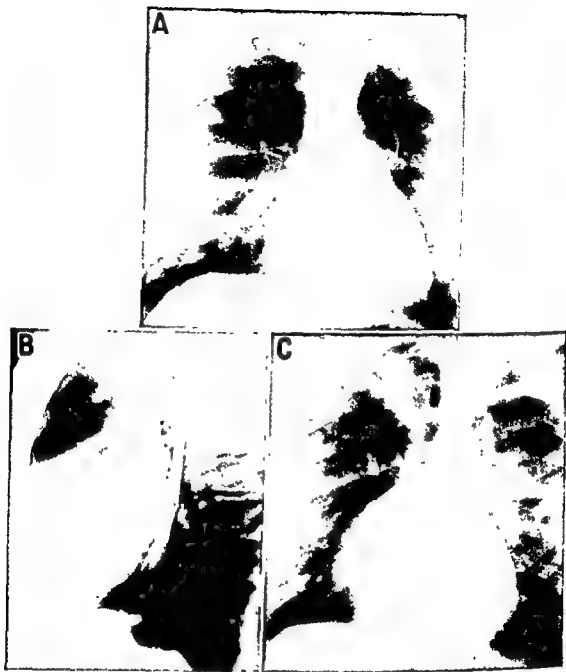

Fig. 495.—Patent ductus arteriosus with equilibrated pressure in pulmonary artery and aorta  
 Girl, aged 14 (R K 380309) Reversed shunt, no inc:  
 ventricle, enlargement

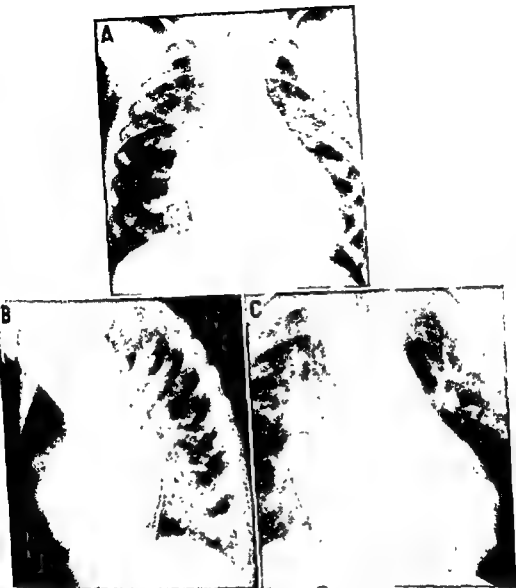

Fig. 498 — Patent ductus arteriosus with equilibrated pressure in pulmonary artery and aorta. Boy, aged III (J A 471225), see Figure 519 (p 572) Mixed shunt, considerable enlargement of left atrium, right ventricle, and right atrium, greatly increased vascularity of lungs, no dilatation of aorta, infundibulum cannot be visualized



Fig. 497.—Patent ductus arteriosus with equilibrated pressure in pulmonary artery and aorta, and ventricular septal defect. Girl, aged 8 months (I.N. 520422); see Figure 520 (p. 574). Reversed shunt through the ductus and a left to right interventricular shunt; great increase in heart volume with enlargement of left atrium in particular, greatly increased vascularity of lungs. Pulmonary artery is wide, but overlapping of the thymus makes it difficult to judge the width of both this artery and the aorta.



Fig. 498.—Wide patent ductus arteriosus and pulmonary hypertension. Girl, aged 11 (A.B. 431028). The main trunk of the pulmonary artery (arrow) is considerably dilated. Vessels in periphery of lungs narrow and somewhat irregularly delimited.

lar septal defect and pulmonary stenosis (Fig. 499), valvular pulmonary stenosis (Fig. 500), and aortic stenosis (two cases). They caused no specific changes in the roentgenologic appearance and were disclosed only on cardiac catheterization and angiocardiography.

### ELECTROKYMOGRAPHY

A study of 22 cases showed that alterations were present chiefly in the electroky-

cord over the ascending aorta, the characteristic features were absence of the peak in the upper part of the systolic upstroke and very slight prominence of the incisura and dicrotic wave (Fig. 501). They often lay far down on the descending limb. The onset of the systolic upstroke was sometimes early, and in some cases it was initially rounded, as in aortic incompetence. The most striking feature of the tracings of the aortic arch was the alterations in the descending limb (see Fig. 501).

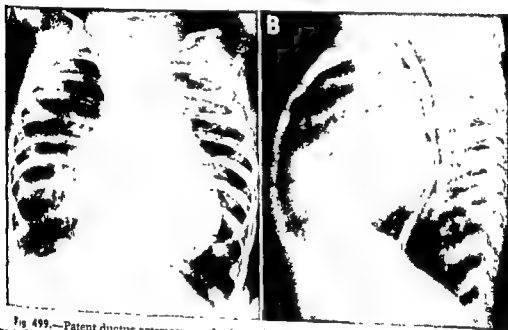

Fig. 499.—Patent ductus arteriosus. (A) Frontal view. (B) Lateral view.

mograms of the aorta and the pulmonary artery.

In the group in which cardiac catheterization was not performed—in which any appreciable rise in the pulmonary artery pressure or a large shunt was presumably rare—aortic curves with a pathologic appearance were recorded in six cases and abnormal pulmonary artery curves in two. In the remaining 11 of the 17 cases studied in this group, the tracings were normal.

In the abnormal electrokymograms re-

The pathologic pulmonary artery curves were characterized by a plateau in systole with superimposed deflections and by an irregularly shaped dicrotic wave (Fig. 501).

In three cases with normal pulmonary artery pressure on catheterization, the electrokymograms were normal in the presence of a small shunt but abnormal when the shunt was large. In the pulmonary artery curves, a peak in early diastole was a typical finding (Fig. 502). It is presumably a manifestation of the extra dilatation of the pul-





**Fig. 497.**—Patent ductus arteriosus with equilibrated pressure in pulmonary artery and aorta, and ventricular septal defect. Girl, aged 8 months (I.N. 520422); see Figure 520 (p. 574). Reversed shunt through the ductus and a left to right interventricular shunt; great increase in heart volume with enlargement of left atrium in particular, greatly increased vascularity of lungs. Pulmonary artery is wide, but overlapping of the thymus makes it difficult to judge the width of both this artery and the aorta.



**Fig. 498.**—Wide patent ductus arteriosus and pulmonary hypertension. Girl, aged 11 (A.B. 431028). The main trunk of the pulmonary artery (arrow) is considerably dilated. Vessels in periphery of lungs narrow and somewhat irregularly deformed.

lar septal defect and pulmonary stenosis (Fig 499), valvular pulmonary stenosis (Fig 500), and aortic stenosis (two cases). They caused no specific changes in the roentgenologic appearance and were disclosed only on cardiac catheterization and angiocardiography.

#### ELECTROKYMOGRAPHY

A study of 26 cases showed that alterations were present chiefly in the electroky-

corded over the ascending aorta, the characteristic features were absence of the peak in the upper part of the systolic upstroke and very slight prominence of the incisura and dicrotic wave (Fig. 501). They often lay far down on the descending limb. The onset of the systolic upstroke was sometimes early, and in some cases it was initially rounded, as in aortic incompetence. The most striking feature of the tracings of the aortic arch was the alterations in the descending limb (see Fig 501).

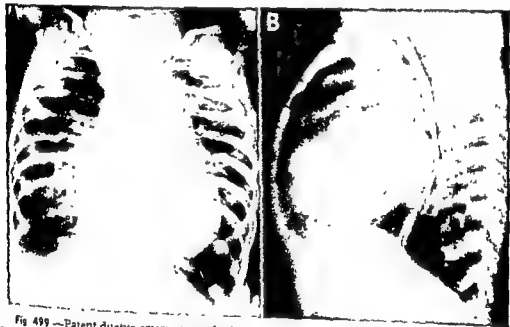

Fig 499 —Patent ductus arteriosus, valvular pulmonary stenosis, and defect in membranous part of the ventricular septum. Girl, aged 4 months (B K-S 521028), see Figure 372 (p 400). The roentgenologic appearance is dominated by a large left to right shunt. Great dilatation of left atrium and enlargement of both ventricles. Owing to the wide, overlapping pulmonary artery, width of the aorta cannot be evaluated.

mograms of the aorta and the pulmonary artery.

In the group in which cardiac catheterization was not performed—in which any appreciable rise in the pulmonary artery pressure or a large shunt was presumably rare—aortic curves with a pathologic appearance were recorded in six cases and abnormal pulmonary artery curves in two. In the remaining 11 of the 17 cases studied in this group, the tracings were normal.

In the abnormal electrokymograms re-

The pathologic pulmonary artery curves were characterized by a plateau in systole with superimposed deflections and by an irregularly shaped dicrotic wave (Fig 501).

In three cases with normal pulmonary artery pressure on catheterization, the electrokymograms were normal in the presence of a small shunt but abnormal when the shunt was large. In the pulmonary artery curves, a peak in early diastole was a typical finding (Fig 502). It is presumably a manifestation of the extra dilatation of the pul-

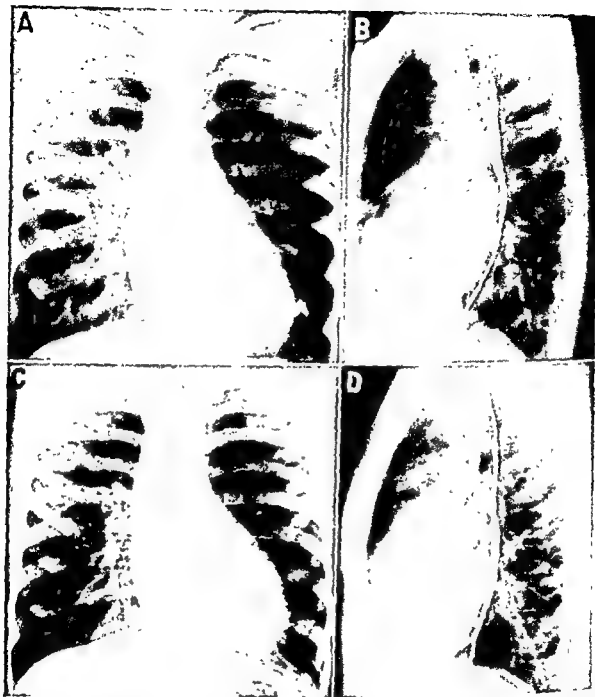

Fig. 500.—Patent ductus arteriosus and pulmonary stenosis. Girl, aged 10 (MN 420410). A and B, before ligation of the ductus. Roentgenologic appearance is entirely similar to that in patent ductus arteriosus with increased blood flow in the pulmonary circulation. No features are indicative of pulmonary stenosis. C and D, after ligation of the ductus. Reduction in heart volume and vascularity of lungs. It is still impossible to identify features of pulmonary stenosis.

monary artery, due to the blood flow through the patent ductus.

With a left to right shunt through the ductus combined with pulmonary hypertension, the electrokymogram of the aorta presented in five cases the same typical deformity as in the preceding groups (Figs. 503 and 505). In three of the cases, the

The electrokymogram from the left atrium in the same case showed a long contraction phase (0.10 sec), possibly ascribable to the large flow through the atrium.

Postoperative electrokymograms are illustrated in Figure 504.

In pulmonary hypertension with a right to left shunt through the ductus, the appear-

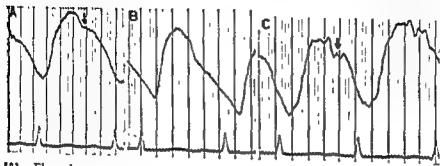

Fig 501.—Electrocardiograms in patent ductus arteriosus. A, normal; B, left ventricle (apex); C, pulmonary artery. Normal PA pressure on catheterization.

Fig 502.—Electrocardiograms in patent ductus arteriosus. Girl, aged 5 (A H 461118). A, aortic arch. Incisura and dicrotic wave are absent. B, left ventricle (apex). Short isometric contraction phase. Systolic deflection starts 0.05 sec after the Q wave. C, pulmonary artery. Possible extra wave in diastole (arrow). Normal PA pressure on catheterization.

appearance of the pulmonary artery curves was entirely or partly the same as in primary pulmonary hypertension. Salient features were a prolonged systolic upstroke and a reduced incisura and dicrotic wave rising high up on the descending limb. A high peak, which in one case deformed the curve recorded over the vessels in the left atrium (Fig 503), was probably a manifestation of the shunt.

The appearance of the electrokymograms in the single case investigated (Fig 506) differed from that in the others. In the aortic tracings, the onset of ascent was late. The upstroke ended, as normally, with a peak. The incisura was distinct. The dicrotic wave in the aortic arch tracing was both broader and higher than normally, possibly owing to the fact that the blood flow from the pulmonary artery is partly taken up in this segment of

the aorta. The electrokymogram of the pulmonary artery presented the same alterations as in pulmonary hypertension. The broad but low diastolic wave and the markedly convex diastolic limb were particularly striking. Corresponding features were present in the tracing recorded over the left

competence are recorded over the aorta.

In the pulmonary artery curves, a marked peak following the systolic upstroke (443) is probably a specific though inconstant feature. When pulmonary hypertension is present, typical pulmonary artery electrokymograms are often recorded with essen-



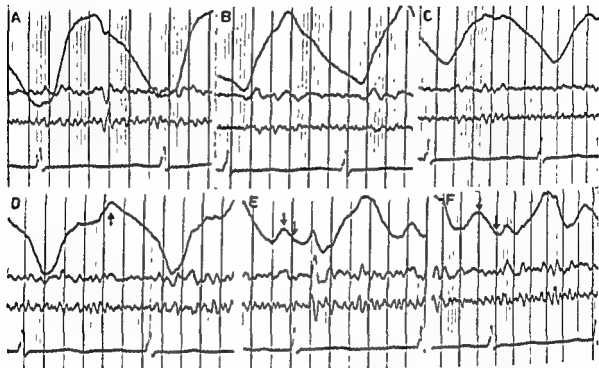

Fig. 503.—Electrokymograms in patent ductus arteriosus. Girl, aged 10 (L R. 430114) Frequency channels 10 and 20 cps A, ascending aorta B, aortic arch. In the aortic tracings, incisura and diastolic wave are diminished Slow systolic upstroke in tracing from the aortic arch C, pulmonary artery Upstroke continues until the end of a lying directly below summit of the curve PA pressure D, PA pressure E, right atrium Tracing of normal contraction, 0.06 sec, atrial contraction indicated by during contraction, 0.10 sec.

hilum. Electrocardiographically, the right atrium showed no increased activity during prestroke.

The abnormal electrokymograms of the aorta in patent ductus arteriosus with a left to right shunt are similar in several respects to those in aortic incompetence (213). They differ only with regard to the shape of the systolic rise. In patent ductus, its transit into the diastolic limb is curved, in aortic incompetence, it is usually terminated by a peak (see p. 663).

When there is a reversed shunt through the ductus, no tracings indicative of in-

usually the same appearance as in other conditions with raised pressure in this artery

### CARDIAC CATHETERIZATION

It is generally possible to diagnose a patent ductus arteriosus by means of clinical examination, phonocardiography, electrocardiography, and roentgenologic examination. The continuous murmur is the most salient feature. Other cardiac malformations which cause a similar murmur are rare, and they seldom present the same clinical features. Moreover, the murmur

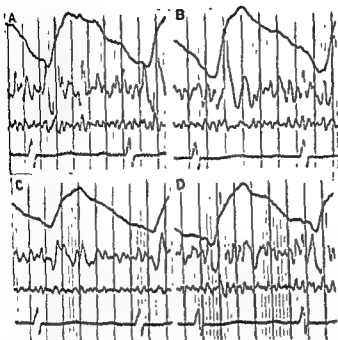

Fig 504 — Postoperative electrokymograms, same case as in Figure 503. A, ascending aorta Upstroke ends in a peak, incisura and dicrotic wave, which are still small, lie closer to summit of the curve than preoperatively B, aortic arch Upstroke has the normal steep slope, but incisura and dicrotic wave are still small C, pulmonary artery Incisura is at the normal site, dicrotic wave is small, upstroke has the normal gradient No postoperative catheterization. D, left hilum Tracing of almost normal appearance

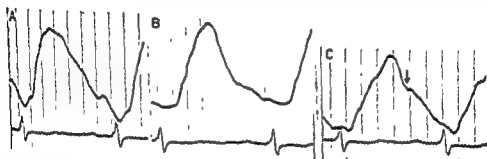

Fig 505. — Electro-  
aged 9 (G P 421)  
pulmonary artery  
wave PA pressu

U. S. ARMY 216

differs somewhat in nature. It often has another localization. There is sometimes an accentuation during diastole, and the typical systolic crescendo around the second sound is frequently lacking. When patent ductus is combined with extremely high pressure in the pulmonary artery, and particularly when a reversed shunt is present, it is often impossible to diagnose it by the aforementioned methods. To establish the diagnosis in these atypical cases, cardiac catheterization and angiocardiographic ex-

through it. This was successful in 35 of our cases, and must mainly be ascribed to the fact that most of the patients who underwent this examination had an extremely wide ductus. However, it is in fact the cases with a wide patent ductus that are hard to diagnose clinically, and catheterization therefore offers a simple means of establishing the diagnosis. The position of the catheter must then be determined exactly, under fluoroscopic control in several projections. This seldom presents any diffi-



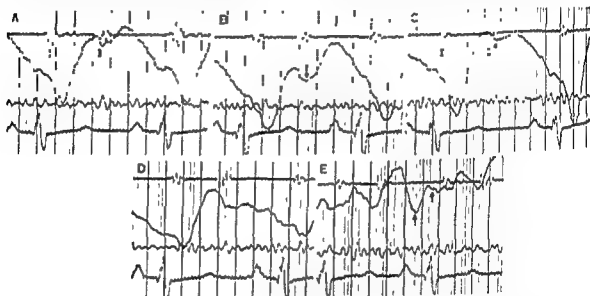

**Fig. 506.**—Electrocardiograms in patent ductus arteriosus with reversed shunt. Girl, aged 16 months. *A*, 1st and 2nd pulmonary artery; *B*, 1st and 2nd pulmonary artery; *C*, 1st and 2nd pulmonary artery; *D*, left hilum; *E*, right atrium.

2nd component of the 2nd pulmonary sound, diastolic wave distorted and diastolic limb strongly convex. *D*, left hilum. Alterations of same nature as in *C*. *E*, right atrium. Ordinary curve, positive wave deformed by ventricular influence (between arrows) corresponds to atrial systole.

amination are necessary. The majority of our patients could be operated on without special investigations. But when the nature of the murmur or the other clinical features were in any way atypical, cardiac catheterization was performed. Even in cases in which the diagnosis was unquestionable but we had reason to suspect pulmonary hypertension, the patient underwent catheterization. Thus, this examination was made in 47 of our cases.

The most definite evidence of a patent ductus is given by passage of the catheter

cultures. The catheter passes from the pulmonary artery directly into the descending aorta. In one case it was, however, impossible to determine the position of the catheter with certainty. The heart was rotated counterclockwise, so that the pulmonary artery lay to the right of the midline. It was not until angiocardiographic examination was performed that the catheter could be seen to have passed through a high ventricular septal defect into the ascending aorta.

If the catheter does not penetrate the

ductus, it is necessary to rely on the gas analysis, which shows a higher oxygen content in samples from the pulmonary artery than from the right ventricle. The diagnostic value of this finding is nevertheless limited, for the following reasons. (1) The same condition applies in aortic septal defect. (2) A similar result may be obtained in ventricular septal defect (see p 370). (3) When a patent ductus is combined with pulmonary incompetence, the oxygen content of samples from the right ventricle may be almost as high as that of samples from the pulmonary artery, but higher than that of samples from the right atrium. Consequently, the condition may be interpreted as a ventricular septal defect. It is therefore necessary to make an angiocardio-graphic examination to confirm the anatomic diagnosis.

In pulmonary hypertension, it is of the utmost importance to determine the direction of the shunt through the patent ductus. Samples must be taken simultaneously from the brachial artery and the descending aorta (or the femoral artery). When there is a reversed shunt, the oxygen content is higher in the vessels of the upper half of the body. Burchell *et al* (122) have nevertheless demonstrated that the blood from the ductus can, to some extent, also pass into the aortic arch and into the upper half of the body.

The pressure in the pulmonary artery gives a better conception of the degree of severity of the disease. A marked correlation is found between the severity of the symptoms and the pulmonary artery pressure. With severe pulmonary hypertension, the picture changes, this applies to the clinical findings, the electrocardiogram, and the roentgenologic appearance.

A narrow patent ductus is associated with such high local resistance and, consequently, with so large a fall in pressure from the aorta to the pulmonary artery that no pulmonary hypertension develops. An extremely wide ductus presents such slight resistance in comparison with the peripheral resistance that there is a very small pressure gradient between the aorta and

the pulmonary artery. The blood flow in the systemic and in the pulmonary circulation is then determined by the total resistance in the respective circulations. If the resistance in the pulmonary circulation were normal, the greater part of the output of the left ventricle would pass through the ductus into the pulmonary circulation, and no normal systemic flow could be maintained. In cases with an extremely wide ductus, increased resistance in the pulmonary vascular bed is invariably present. The resistance may even be higher than in the systemic circulation, and the shunt through the ductus then becomes reversed. The shape and direction of the patent ductus are also of importance for the size of the shunt.

In 15 of our cases there was fairly severe pulmonary hypertension (pressure almost equilibrated with the systemic pressure during systole or diastole). The pulmonary artery pressure was probably not much increased in the 48 cases in which cardiac catheterization was not performed. In eight cases the pressure in the pulmonary artery and the aorta was practically equilibrated during both systole and diastole. In two of these cases the shunt was reversed, and in three the shunt through the ductus was mixed. A left to right shunt only was present in the remaining three cases, as well as in seven in which the diastolic pressure was the same in the pulmonary artery and the aorta, but the systolic pressure was higher in the latter. A continuous murmur was lacking in 12 of these 15 cases. Thus, a typical continuous murmur was audible in three cases despite equilibrated diastolic pressure. In these cases there was a large left to right shunt. When there is a mixed shunt, the blood flow is

tion (observed

573 and 5/4)

Patent ductus arteriosus with marked pulmonary hypertension and a mixed or entirely reversed shunt is one of the forms of congenital heart disease that is difficult to diagnose without the help of cardiac catheterization. In addition, it presents a



TABLE 14 — MAIN FINDINGS ON CARDIAC CATHETERIZATION IN 5 CASES OF PATENT DUCTUS ARTERIOSUS WITH A REVERSED OR MIXED SHUNT\*

As a result of the low oxygen saturation in the lower half of the body the oxygen content of samples from the inferior vena cava is lower than that of samples from the superior vena cava

Case	O <sub>2</sub> Content, vol. %						Pressure, mm Hg										
							O <sub>2</sub> Cap. vol. %	RV		PA			PCV Mean	Duc. Aorta			
	SVc	IVc	RA	RV	PA	Duc. Aorta		BrA	RA Mean	Spd	End- Diast	Spd		Diast	Mean	Spd	Diast
Reversed shunt, R K 380309 (16 yr)	159	137	151	142	148	175	206	27.4	6	119	6	105	70	86	4	108	70
IN 520422† (8 mo)	99	94	93	127	129	134	—	165	0	75	2	75	37	118	10	75	30
Mixed shunt, L C 460210; (7 yr)	123	—	112	117	126	147	175	175	2	72	8	82	51	64	22	67	47
I H 510424 (22 mo)	99	89	91	98	100	124	132	15.9	3	66	5	67	41	56	15	72	29
J A 471225 (6½ yr)	99	81	91	88	124	136	143	150	6	66	9	66	40	55	14	80	40

† For abbreviations see Table I, p. 110.

For abbreviations see Table 2, p. 119

Combined with large ventricular septal defect

Combined with valvular aortic stenosis

great therapeutic problem. These conditions applied in five of our cases, and they will therefore be discussed in more detail. The most important findings on catheterization may be inferred from Table 14. In every case the catheter passed through the patent ductus.

**GIRL, AGED 16 (R K. 380309)**—She had been cyanotic since birth. The cyanosis was equally marked in the upper and lower halves of the body. She was greatly disabled. The shunt passed only from the pulmonary artery to the aorta. Oxygen saturation in the upper part of the body was also greatly decreased, this may have been due to oxygen unsaturation in the lungs or to passage of the blood from the ductus to the aortic arch.

**GIRL, AGED 8 MONTHS (I.N. 520422).—**Development was slow. She was dyspneic but not cyanotic. There was a large shunt from the left ventricle to the right, but no or only an insignificant shunt from the aorta to the pulmonary artery. No sample could be obtained from the brachial artery, but since the oxygen content of the descending aorta was low and the diastolic pressure in the pulmonary artery was higher than in the aorta, there was probably a right to left shunt through the ductus. At operation, the ductus arteriosus was found to be as wide as the descending aorta. The patient died 10 hours after ligation of the ductus. Autopsy disclosed a 7 mm wide defect in the muscular part of the ventricular septum.

GIRL, AGED 7 YEARS (L.C. 460210).—There was a shunt in both directions through the ductus. At operation, a very slight coarctation was found distal to the ductus, it seemed to be of no functional consequence. The ductus could be ligated without complications. At follow-up examination a systolic murmur was still present, but it had changed in nature, so that it was typical of aortic stenosis. At exam-

but no hypertension was present in the upper part of the body. Angiocardiographic examination showed valvular aortic stenosis and marked coarctation of the aorta. On direct puncture of the left ventricle, a pressure of 224/98 mm Hg was recorded, with a systolic pressure gradient across the orifice of 100 mm Hg. The raised pressure in the pulmonary circulation remained on practically the same level as before operation, and was due partly to the increased filling pressure in the left ventricle.

GIRL, AGED 22 MONTHS (IH 510424) — Since her first year of life she had been cyanotic, to an equal degree in the upper and lower half of the body. The shunt passed in both

directions through the ductus. At operation, an aneurysmal patent ductus was found. The patient died six days later. Pressure measurements during the operation showed the pulmonary artery pressure to be 75/46 mm Hg before closure of the ductus, and 40/24 after its closure.

BOY, AGED 6½ YEARS (J.A. 471225). — He

A continuous murmur was lacking in all of these five cases and no diagnosis could be made on the basis of the cardiac findings, the ECG or the roentgenologic appearance. The picture was that of a large ventricular septal defect with pulmonary hypertension. The large blood pressure amplitude typical of patent ductus was also absent. The diagnosis could be established by means of cardiac catheterization. A characteristic feature of these cases with a right to left or mixed shunt through the ductus was a lower oxygen content in the inferior vena cava than in the superior vena cava, contrary to the normal conditions.

The resistance in the pulmonary vascular bed is increased. There are anatomic changes in the small pulmonary arteries similar to those found in ventricular septal defect (p. 339). Judging by our material, high resistance may be present very early in life. This is in agreement with the findings of other authors (11, 133, 175, 352, 612).

When resistance in the pulmonary circulation is so high that there is a right to left shunt only, the patent ductus has been regarded as a safety valve for the pressure in the pulmonary artery. In such cases, the patients often die in connection with closure of the ductus (11, 175, 233, 287, 318, 612, 685). Although the flow from the pulmonary artery to the aorta through the patent ductus is altogether ineffective for oxygen transport, it is nevertheless of importance for maintaining the pressure in the systemic arteries. In these patients, the

vascular system has become adapted to a small pulmonary flow and a large systemic flow. After closure of the ductus, the systemic pressure must be maintained only by means of the flow through the pulmonary circulation. This flow must therefore be increased, and an increase in flow can occur only through an increase in pulse rate and a further rise in pressure in the right ventricle. The fall in arterial pressure and rise in pulse rate result in a poorer coronary flow, and the risk of ventricular fibrillation is great. If the shunt through the ductus is mixed, particularly if the left to right shunt predominates, operation seems to be successful (87, 122, 352).

One of our two patients with only a right to left shunt was operated on (I.N. 520122). Her death shortly after operation cannot be ascribed to closure of a safety valve, because she still had a safety valve in the form of a large ventricular septal defect. One of our three patients with a mixed shunt died six days after operation, whereas the two others were operated on with considerable success. A decisive question for the results of operation is whether the changes in the pulmonary vessels are reversible.

At postoperative catheterization in three cases with considerable pulmonary hypertension, we found normal pressure in two cases and only slightly raised pressure in one. The pressure had decreased from 100/60 to 26/8, from 65/30 to 20/5 and from 80/50 to 37/12 mm Hg, respectively. This decrease in pressure was more marked than could be ascribed to the decrease in pulmonary flow, indicating a decrease in resistance. Similar results have been reported by many authors (12, 87, 122, 133, 228, 233, 601). A fairly long time, several months to a year, seems to be required for the pressure to become normalized. Hultgren *et al* (352) reported a case in which the fall in pressure six weeks after operation was only 100/68 to 65/40 mm Hg.

Levinson *et al* (427) have described a characteristic pulmonary artery pulse pressure contour in patent ductus arteriosus,

## DIAGNOSIS OF CONGENITAL HEART DISEASE

TABLE 14.—MAIN FINDINGS ON CARDIAC CATHETERIZATION IN 5 CASES OF PATIENT DUCTUS ARTERIOSUS WITH A REVERSED OR MIXED SHUNT\*  
As a result of the low oxygen saturation in the lower half of the body the oxygen content of samples from the inferior vena cava is lower than that of samples from the superior vena cava.

Case	PRESSURE, MM Hg															
	SVC	IVC	RA	RV	PA	Dee. Aorta	BrA	O <sub>2</sub> Cap. vol. %	RV		PA		PCV Mean	Dee. Aorta		
									HA Mean	Syst	Diast	Syst		Diast	Syst	Diast.
Reversed shunt, R K 380309 (16 yr)	15.9	13.7	15.1	14.2	14.8	17.5	20.6	27.4	6	119	6	105	70	4	108	70
IN 520422† (8 mo)	9.9	9.4	9.3	12.7	12.9	13.4	—	16.5	0	75	2	75	37	10	75	30
Mixed shunt, LC 460210; (7 yr)	12.3	—	11.2	11.7	12.6	14.7	17.5	17.5	2	72	8	82	54	22	67	47
IH 510124 (22 mo)	9.9	8.9	9.1	8.8	10.0	12.4	13.2	15.9	3	66	5	67	41	15	72	29
JA 471225 (6½ yr)	9.9	8.1	9.1	8.8	12.4	13.6	14.3	15.0	6	66	9	66	40	14	80	40

†Combined with valvular disease.  
†Combined with large ventricular septal defect.  
†Combined with aortic regurgitation.

For abbreviations see Table 1, p. 110

†Combined with valvular aortic stenosis.

†Combined with large ventricular septal defect.

\*For abbreviations see Table 1, p. 119

great therapeutic problem. These conditions applied in five of our cases, and they will therefore be discussed in more detail. The most important findings on catheterization may be inferred from Table 14. In every case the catheter passed through the patent ductus.

GIRL, AGED 16 (R K. 380309) —She had been cyanotic since birth. The cyanosis was equally marked in the upper and lower halves of the body. She was greatly disabled. The shunt passed only from the pulmonary artery to the aorta. Oxygen saturation in the upper part of the body was also greatly decreased, this may have been due to oxygen unsaturation in the lungs or to passage of the blood from the ductus to the aortic arch.

GIRL, AGED 8 MONTHS (IN 520422) —Development was slow. She was dyspneic but not cyanotic. There was a large shunt from the left ventricle to the right, but no or only an insignificant shunt from the aorta to the pulmonary artery. No sample could be obtained from the brachial artery, but since the oxygen content of the descending aorta was low and the diastolic pressure in the pulmonary artery was higher than in the aorta, there was probably a right to left shunt through the ductus. At operation, the ductus arteriosus was found to be as wide as the descending aorta. The patient died 10 hours after ligation of the ductus. Autopsy disclosed a 7 mm wide defect in the muscular part of the ventricular septum.

GIRL, AGED 7 YEARS (L C. 460210) —There was a shunt in both directions through the ductus. At operation, a very slight coarctation was found distal to the ductus, it seemed to be of no functional consequence. The ductus could be ligated without complications. At follow-up examination a systolic murmur was still present, but it had changed in nature, so that it was typical of aortic stenosis. At examination four years later, the symptoms of coarctation were accentuated. The arterial pulses in the lower part of the body were not palpable, but not in the upper part.

marked coarctation of the aorta. On direct puncture of the left ventricle, a pressure of 224/28 mm Hg was recorded, with a systolic pressure gradient across the orifice of 100 mm Hg. The raised pressure in the pulmonary circulation remained on practically the same level as before operation, and was due partly to the increased filling pressure in the left ventricle.

GIRL, AGED 22 MONTHS (I H 510424) —Since her first year of life she had been cyanotic, to an equal degree in the upper and lower half of the body. The shunt passed in both

directions through the ductus. At operation, an aneurysmal patent ductus was found. The patient died six days later. Pressure measurements during the operation showed the pulmonary artery pressure to be 75/46 mm Hg before closure of the ductus, and 40/24 after its closure.

BOY, AGED 6½ YEARS (J.A. 471225) — He had never been cyanotic and was only slightly disabled. There was a large left to right shunt through the ductus, and a small right to left shunt as well. This mixed shunt could also be visualized on angiocardiography (Fig. 519, p. 573). At operation, an extremely wide ductus was found (15 cm in diameter). Operation was followed by marked improvement.

A continuous murmur was lacking in all of these five cases and no diagnosis could be made on the basis of the cardiac findings, the ECG or the roentgenologic appearance. The picture was that of a large ventricular septal defect with pulmonary hypertension. The large blood pressure amplitude typical of patent ductus was also absent. The diagnosis could be established by means of cardiac catheterization. A characteristic feature of these cases with a right to left or mixed shunt through the ductus was a lower oxygen content in the inferior vena cava than in the superior vena cava, contrary to the normal conditions.

The resistance in the pulmonary vascular bed is increased. There are anatomic changes in the small pulmonary arteries similar to those found in ventricular septal defect (p. 339). Judging by our material, high resistance may be present very early in life. This is in agreement with the findings of other authors (11, 133, 175, 352, 612).

When resistance in the pulmonary circulation is so high that there is a right to left shunt only, the patent ductus has been regarded as a safety valve for the pressure in the pulmonary artery. In such cases, the patients often die in connection with closure of the ductus (11, 175, 233, 287, 348, 612, 695). Although the flow from the pulmonary artery to the aorta through the patent ductus is altogether ineffective for oxygen transport, it is nevertheless of importance for maintaining the pressure in the systemic arteries. In these patients, the

vascular system has become adapted to a small pulmonary flow and a large systemic flow. After closure of the ductus, the systemic pressure must be maintained only by means of the flow through the pulmonary circulation. This flow must therefore be increased, and an increase in flow can occur only through an increase in pulse rate and a further rise in pressure in the right ventricle. The fall in arterial pressure and rise in pulse rate result in a poorer coronary flow, and the risk of ventricular fibrillation is great. If the shunt through the ductus is mixed, particularly if the left to right shunt predominates, operation seems to be successful (87, 122, 352).

One of our two patients with only a right to left shunt was operated on (I.N. 520422). Her death shortly after operation cannot be ascribed to closure of a safety valve, because she still had a safety valve in the form of a large ventricular septal defect. One of our three patients with a mixed shunt died six days after operation, whereas the two others were operated on with considerable success. A decisive question for the results of operation is whether the changes in the pulmonary vessels are reversible.

At postoperative catheterization in three cases with considerable pulmonary hypertension, we found normal pressure in two cases and only slightly raised pressure in one. The pressure had decreased from 100/60 to 26/8, from 65/30 to 20/5 and from 80/50 to 37/12 mm Hg, respectively. This decrease in pressure was more marked than could be ascribed to the decrease in pulmonary flow, indicating a decrease in resistance. Similar results have been reported by many authors (12, 87, 122, 133, 228, 233, 601). A fairly long time, several months to a year, seems to be required for the pressure to become normalized. Hultgren *et al* (352) reported a case in which the fall in pressure six weeks after operation was only 100/68 to 65/40 mm Hg.

Levinson *et al* (427) have described a characteristic pulmonary artery pulse pressure contour in patent ductus arteriosus.



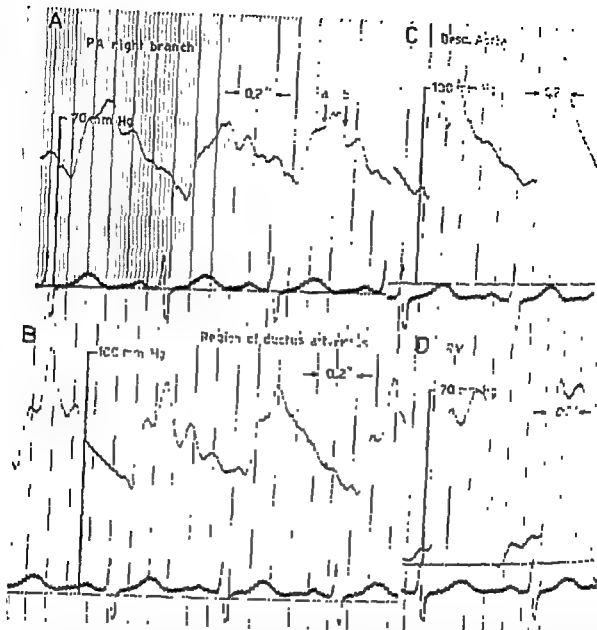

**Fig. 507.**—Patent ductus arteriosus. Pressure recordings from right main branch of the pulmonary artery (A), region of the ductus arteriosus (B), descending aorta (C) and right ventricle (D). In A is seen an extra peak, it starts at *a*, ends at *b* and measures 7 mm Hg. It is caused by the blood flow through the ductus from the aorta. B was recorded after catheter was withdrawn from the right main branch of the pulmonary artery and was considered to be in the main trunk. The level and shape of the curve nevertheless agree with the curve from the descending aorta (C). On recording curve B, the catheter had thus slipped into the aorta. When the ductus is short and wide, it may be impossible to determine on fluoroscopy whether the catheter tip lies in the aorta or the pulmonary artery.

On continuous pressure recording when the catheter was withdrawn from the right branch of the pulmonary artery into the right ventricle, systolic and diastolic pressure rose on passage of the catheter past the region of the ductus arteriosus. The rise was considerable and was regarded as an effect of the transmission of systemic pressure through the patent ductus.

We also found the pulmonary artery pulse pressure curve to be characteristic in patent ductus. Figure 507 shows the pressure recording in a 4-year-old girl (K G 500327) with an extremely wide patent ductus. Marked respiratory variations can be noted. The curve from the right branch of the pulmonary artery (A) exhibits an extra systolic peak which starts 0.24 sec after the Q wave. This rise in pressure, which is only moderate (about 7 mm Hg), coincides with the summit of the pressure curve from the descending aorta (C) and therefore appears to be caused by the flow through the ductus. In relation to the velocity of the pulse wave from the left ventricle through the aorta and to the ductus, this extra peak on the pulmonary artery curve occurs later than the peak caused by the output of the right ventricle. Thus, an apparently unfeasible situation arises, in that the systolic pressure in the pulmonary artery is higher than in the right ventricle.

The pressure curve recorded when the catheter was withdrawn into the main trunk of the pulmonary artery at the mouth of the patent ductus (B) shows considerably higher pressure, both systolic and diastolic. This is strange, since the pressure gradient between the main trunk and a main branch cannot, as a rule, be measured. This rise in pressure in the main trunk cannot be ascribed to the fact that the tip of the catheter was directed against the flow from the patent ductus. A calculation of the pressure of velocity, based on the blood flow through the ductus and the width of the ductus shows that the rate of flow is so small that no measurable change in pressure can take place. The only plausible explanation of the high pressure in the main trunk is that the catheter tip did not,

in fact, lie in the trunk, but that it had passed through the ductus, with the result that the pressure recorded was that of the aorta. The curve is in good agreement with the aortic curve (C). If the patent ductus is short and wide, the catheter can easily pass into the aorta when it is withdrawn from a branch of the pulmonary artery into the main trunk.

The large blood flow through the left side of the heart results in enlargement of the left atrium, and there is thus reason to anticipate a rise in pressure in this chamber. Consequently, it is of interest to record the PCV pressure. A satisfactory recording could be obtained in 28 cases, in 14 of them the mean pressure was between 10 and 20 mm Hg. In one case with an associated atrial septal defect and in two other cases with a patent foramen ovale, direct pressure measurements could be made in the left atrium. Patient R K., 380309, with a shunt only from the pulmonary artery to the aorta and consequently a small blood flow through the left side of the heart, had a low PCV pressure (4 mm Hg).

Pulmonary stenosis may sometimes be masked by a patent ductus, since the flow through the ductus raises the pressure in the pulmonary artery to the same level as that in the right ventricle. This rise in pressure occurs later in systole, with a maximum at the beginning of relaxation of the right ventricle. At the beginning of the ejection phase of the right ventricle, there is a pressure gradient between right ventricle and pulmonary artery, whereas the maximal systolic pressure level may be the same in both. Ekstrom (228) was able to demonstrate pulmonary stenosis in 12 cases in which a systolic murmur was present after operation for a patent ductus. Catheterization was not, however, performed preoperatively. In our series, pulmonary stenosis was diagnosed postoperatively in three cases, pressure recordings had been made before operation in two of them. One of the patients also had a ventricular septal defect, the pulmonary stenosis was not evident on catheterization until after the operation. In patient B K-S, 521028 valvu-

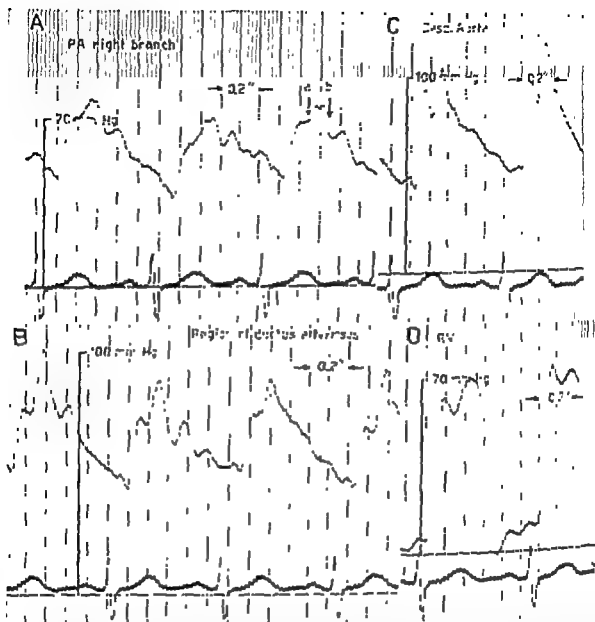

Fig. 507.—Patent ductus arteriosus Pressure recordings from right main branch of the pulmonary artery (A), region of the ductus arteriosus (B), descending aorta (C) and right ventricle (D) In A is seen an extra peak, it starts at *a*, ends at *b* and measures 7 mm Hg. It is caused by the blood flow through the ductus from the aorta. B was recorded after catheter was withdrawn from the right main branch of the pulmonary artery and was considered to lie in the main trunk. The level and shape of the curve nevertheless agree with the curve from the descending aorta (C). On recording curve B, the catheter had thus slipped into the aorta. When the ductus is short and wide, it may be impossible to determine on fluoroscopy whether the catheter tip lies in the aorta or the pulmonary artery.

On continuous pressure recording when the catheter was withdrawn from the right branch of the pulmonary artery into the right ventricle, systolic and diastolic pressure rose on passage of the catheter past the region of the ductus arteriosus. The rise was considerable and was regarded as an effect of the transmission of systemic pressure through the patent ductus.

We also found the pulmonary artery pulse pressure curve to be characteristic in patent ductus. Figure 507 shows the pressure recording in a 4-year-old girl (K.G. 500327) with an extremely wide patent ductus. Marked respiratory variations can be noted. The curve from the right branch of the pulmonary artery (A) exhibits an extra systolic peak which starts 0.24 sec after the Q wave. This rise in pressure, which is only moderate (about 7 mm Hg), coincides with the summit of the pressure curve from the descending aorta (C) and therefore appears to be caused by the flow through the ductus. In relation to the velocity of the pulse wave from the left ventricle through the aorta and to the ductus, this extra peak on the pulmonary artery curve occurs later than the peak caused by the output of the right ventricle. Thus, an apparently unfeasible situation arises, in that the systolic pressure in the pulmonary artery is higher than in the right ventricle.

The pressure curve recorded when the catheter was withdrawn into the main trunk of the pulmonary artery at the mouth of the patent ductus (B) shows considerably higher pressure, both systolic and diastolic. This is strange, since the pressure gradient between the main trunk and a main branch cannot, as a rule, be measured. This rise in pressure in the main trunk cannot be ascribed to the fact that the tip of the catheter was directed against the flow from the patent ductus. A calculation of the pressure of velocity, based on the blood flow through the ductus and the width of the ductus, shows that the rate of flow is so small that no measurable change in pressure can take place. The only plausible explanation of the high pressure in the main trunk is that the catheter tip did not,

in fact, be in the trunk, but that it had passed through the ductus, with the result that the pressure recorded was that of the aorta. The curve is in good agreement with the aortic curve (C). If the patent ductus is short and wide, the catheter can easily pass into the aorta when it is withdrawn from a branch of the pulmonary artery into the main trunk.

The large blood flow through the left side of the heart results in enlargement of the left atrium, and there is thus reason to anticipate a rise in pressure in this chamber. Consequently, it is of interest to record the PCV pressure. A satisfactory recording could be obtained in 28 cases, in 14 of them the mean pressure was between 10 and 20 mm Hg. In one case with an associated atrial septal defect and in two other cases with a patent foramen ovale, direct pressure measurements could be made in the left atrium. Patient R.K., 380309, with a shunt only from the pulmonary artery to the aorta and consequently a small blood flow through the left side of the heart, had a low PCV pressure (4 mm Hg).

Pulmonary stenosis may sometimes be masked by a patent ductus, since the flow through the ductus raises the pressure in the pulmonary artery to the same level as that in the right ventricle. This rise in pressure occurs later in systole, with a maximum at the beginning of relaxation of the right ventricle. At the beginning of the ejection phase of the right ventricle, there is a pressure gradient between right ventricle and pulmonary artery, whereas the maximal systolic pressure level may be the same in both. Ekstrom (228) was able to demonstrate pulmonary stenosis in 12 cases in which a systolic murmur was present after operation for a patent ductus. Catheterization was not, however, performed preoperatively. In our series, pulmonary stenosis was diagnosed postoperatively in three cases, pressure recordings had been made before operation in two of them. One of the patients also had a ventricular septal defect, the pulmonary stenosis was not evident on catheterization until after the operation. In patient H.K.S., 521028, alvu-



lar pulmonary stenosis had, however, been demonstrated on angiocardiology prior to the operation (Fig. 372, p. 400). Table 15 shows the pressure in the right ventricle and pulmonary artery before and after operation, respectively.

In patient B.K.S. 521028, the pulmonary artery pressure did not become normalized after operation; this was due to the presence of the ventricular septal defect. Operation nevertheless resulted in a decrease in the total left to right shunt, and the condition became greatly improved. All of the

TABLE 15.—PATENT DUCTUS ARTERIOSUS AND PULMONARY STENOSIS: PRESSURE IN RIGHT VENTRICLE AND PULMONARY ARTERY BEFORE AND AFTER OPERATION

CASE	PRESSURE, mm Hg			
	Before Op		After Op	
	RV	PA	RV	PA
M.N. 420410 (10½ yr.)	—	—	39/3	28/7
G.P. 421217 (9 yr.)	65/0	65/30	45/0	20/5
B.K.S. 521028* (16 months)	74/0	68/21	71/8	50/8

\* Combined with large ventricular septal defect

patients in question had only very slight pulmonary stenosis, of no great clinical importance.

In two other cases with pulmonary stenosis demonstrated at angiocardiology, catheterization was not performed after operation. In one case valvular stenosis had been present and the pressure gradient was only 7 mm Hg. In the other case the stenosis was infundibular, and the pressure gradient between the inflow tract of the right ventricle and the infundibulum was 22 mm Hg.

#### HEMODYNAMICS DURING EXERCISE

In cases with normal or only slightly raised pulmonary artery pressure at rest, a left to right shunt will take place during exercise as well. It can be inferred from Table 16 that the shunt does not necessarily increase as much as the systemic flow. The

TABLE 16.—PATENT DUCTUS ARTERIOSUS: HEMODYNAMIC FINDINGS AT REST AND DURING EXERCISE IN ONE CASE\*

Case No	Sex	Age, Year	Body Surface Area, M <sup>2</sup>	Physical Working Capacity, % or Predicted	Work Load, kcal/min	O <sub>2</sub> Uptake, ml/min	Pulse Rate, beats/min	PULMONARY CIRCULATION			SYSTEMIC CIRCULATION			O <sub>2</sub> Cap., vol. %	Art O <sub>2</sub> Sat., %	Shunt l./min L. → R	PRESSURE, mm Hg						
								AV O <sub>2</sub> D.F., ml/L	Cardiac Output, l/min	Stroke Vol., ml	AV O <sub>2</sub> D.F., ml/L	Cardiac Output, l/min	Stroke Vol., ml				RV			PA			
																	Mean	Syst.	Diast.	Mean	Syst.	Diast.	Mean
69/56	F	34	1.55	79	Rest	260	88	16.1	16.2	184	34.9	7.5	85	17.9	90	8.7	33	26	10	16	150	68	91
					200	812	116	37.5	21.6	180	70.6	11.5	100	18.1	97	10.1	44	37	9	22	159	67	100
					400	1204	150	47.6	25.3	169	85.1	14.2	95	18.3	96	11.1	63	40	7	24	167	70	103

\* For abbreviations see Table 1, p. 119.



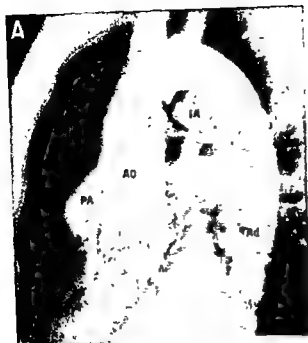

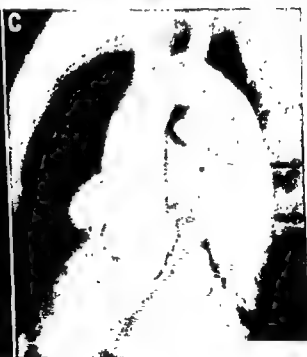

Fig 508 — Distance 3 — — — — —

Th  
Ost  
201

IA, pulmonary artery.

lar pulmonary stenosis had, however, been demonstrated on angiocardigraphy prior to the operation (Fig. 372, p. 400). Table 15 shows the pressure in the right ventricle and pulmonary artery before and after operation, respectively.

In patient B.K.S. 521028, the pulmonary artery pressure did not become normalized after operation; this was due to the presence of the ventricular septal defect. Operation nevertheless resulted in a decrease in the total left to right shunt, and the condition became greatly improved. All of the

TABLE 15 — PATENT DUCTUS ARTERIOSUS AND PULMONARY STENOSIS. PRESSURE IN RIGHT VENTRICLE AND PULMONARY ARTERY BEFORE AND AFTER OPERATION

CASE	PRESSURE, MM Hg			
	Before Op		After Op	
	RV	PA	RV	PA
M.N. 420410 (10½ yr.)	—	—	39/3	28/7
G.P. 421217 (9 yr.)	65/0	65/30	45/0	20/5
B.K.S. 521028* (16 months)	74/0	68/21	71/8	50/8

\* Combined with large ventricular septal defect

patients in question had only very slight pulmonary stenosis, of no great clinical importance.

In two other cases with pulmonary stenosis demonstrated at angiocardigraphy, catheterization was not performed after operation. In one case valvular stenosis had been present and the pressure gradient was only 7 mm Hg. In the other case the stenosis was infundibular, and the pressure gradient between the inflow tract of the right ventricle and the infundibulum was 22 mm Hg.

### HEMODYNAMICS DURING EXERCISE

In cases with normal or only slightly raised pulmonary artery pressure at rest, a left to right shunt will take place during exercise as well. It can be inferred from Table 16 that the shunt does not necessarily increase as much as the systemic flow. The

TABLE 16. — PATENT DUCTUS ARTERIOSUS: HEMODYNAMIC FINDINGS AT REST AND DURING EXERCISE IN ONE CASE\*

Case No	Sex	Age, Year	Body Surface Area, m <sup>2</sup>	Physical Working Capacity, % of Predicted	Work Load, kg/min	O <sub>2</sub> Uptake, ml/min	Pulse Rate, beats/min	Pulmonary Circulation			Systemic Circulation			O <sub>2</sub> Cap., vol. %	Art. O <sub>2</sub> Sat., %	Shunt l/min L → R	Pressure, mm Hg						
								AV O <sub>2</sub> Dif., ml/L	Cardiac Output, l/min	Stroke Vol., ml	AV O <sub>2</sub> Dif., ml/L	Cardiac Output, l/min	Stroke Vol., ml				PA			Br A			
																	Syst.	Diast.	Mean	Syst.	Diast.	Mean	RV Mean
69/56	F	34	1.55	79	Reh	260	88	161	162	184	349	7.5	85	17.9	96	8.7	33	26	10	16	150	68	91
					200	812	118	375	31.8	186	706	11.5	111	18.1	97	10.1	44	37	9	23	159	67	100
					400	1204	150	476	25.3	169	85.1	14.2	95	18.3	96	11.1	63	40	7	24	167	70	103

\* For abbreviations see Table 1, p. 110

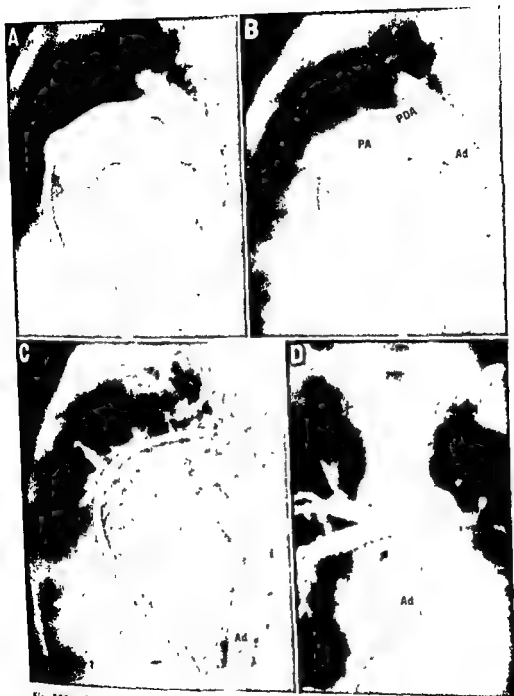

Fig 300 n.

sla  
tory  
inj  
cos  
ter

quantity of blood shunted per heart beat thus decreases during exercise. We have found this to apply in other cases in which the shunt was determined under a heavy work load. It is nevertheless likely that considerable individual variations occur, because in some cases the rise in pressure during exercise is more marked in the systemic than in the pulmonary circuit, with a resulting increase in the pressure gradient between aorta and pulmonary artery. No exercise tolerance test was made in any of our cases with high pulmonary vascular resistance, but Eliasch *et al.* (232) reported a case in which relatively heavy work was performed. Such work was found to be associated with a decrease in cardiac output in the pulmonary circulation.

### ANGIOCARDIOGRAPHY

When the clinical findings have shown the presence of a typical patent ductus arteriosus, there are seldom indications for angiocardigraphic examination. An angiographic analysis of the vascular anatomy is not of such value from the surgical viewpoint that it outweighs the inevitable risks of the investigation. It is warranted in cases in which the clinical findings are questionable or when essential anatomic data are desirable. When some associated malformation is suspected, the angiocardigraphic examination should be planned with special consideration to this factor.

*Determination of the site and shape of the patent ductus presupposes its optimal filling with contrast medium. Consequently, the examination should be made selectively, by injection of the contrast medium into the aorta when the direction of the shunt through the ductus is from left to right, and into the pulmonary artery when the shunt is reversed or mixed. Overlapping by contrast medium-filled irrelevant structures is then reduced to a minimum, and this facilitates the interpretation still more.*

Angiocardiology was performed in 19 of our cases. Various methods were applied.

**THORACIC AORTOGRAPHY**—This method, according to Jonsson *et al.* (369, 370), with

injection of the contrast medium through a catheter with the tip placed in the ascending aorta, was used mainly in cases in which the catheter could not be passed through the patent ductus on right heart catheterization. Some typical findings are illustrated in Figure 508. This technique was used in seven investigations. If the blood flow in the aorta is extremely large and the width of the radial artery does not permit the use of a catheter of sufficiently large caliber, the rate of injection will be too slow and the ductus cannot be visualized. The passage of contrast medium into the pulmonary artery at the site of the ductus nevertheless confirms the diagnosis.

This method is presumably that most suited for disclosure of an aortic septal defect (298), but no such case was present in our material.

**THORACIC AORTOGRAPHY WITH MODIFIED TECHNIQUE** (Jonsson *et al.* (369).—Contrast medium was injected through a catheter introduced into the ductus arteriosus via the pulmonary artery, with the tip placed in the aorta beside the mouth of the ductus (Figs 509 and 510). Passage of the catheter to the aorta at the site of the ductus is proof of patency of the ductus, but an analysis of the anatomy requires angiocardigraphic examination.

*In order to obtain optimal filling of the ductus, we have in some cases withdrawn the catheter from the aorta into the pulmonary artery during the injection, which was therefore made partly into the ductus (Figs 511 and 512).*

**INJECTION OF CONTRAST MEDIUM INTO THE LEFT ATRIUM**—This was done through a catheter which had passed through an atrial septal defect or a patent foramen ovale. The density in the aorta was not satisfactory with this technique, and it would be suitable only when the shunt is small.

**INJECTION OF CONTRAST MEDIUM INTO THE RIGHT VENTRICLE**—This method was reserved for cases with complicating malformations, such as ventricular septal defect, infundibular stenosis, and valvular pulmonary stenosis. The prime object of the investigation was to identify these compli-

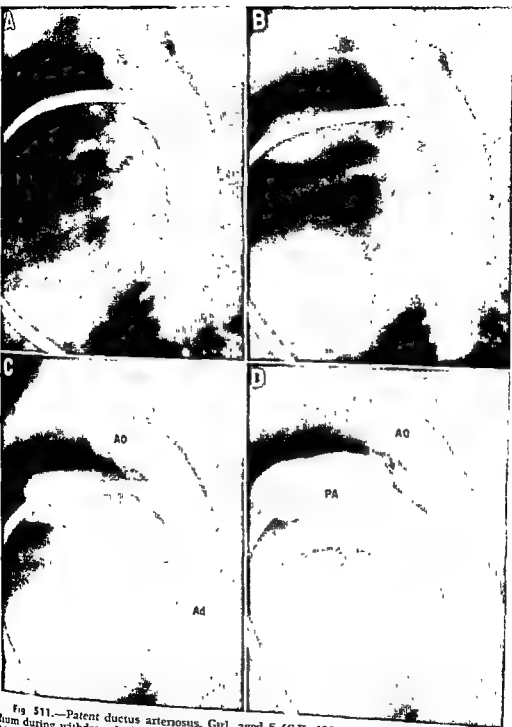

Fig 511.—Patent ductus arteriosus. Girl, aged 5 (S.K. 480425) Injection of contrast medium during withdrawal of tip of catheter into the pulmonary artery (A-D). The small infundibulum is prolonged into a short, funnel-shaped ductus, about 3 mm in diameter (arrow in D). Ad, descending aorta, AO, aortic arch, PA, pulmonary artery

cating anomalies (Figs. 119 and 513). Valvular pulmonary stenosis is illustrated in Figure 514. During catheterization, no pressure gradient was recorded in the pulmonary orifice. The valvular stenosis was detected at angiocardiographic examination. The blood flow from the aorta causes dilution of the contrast medium in the pulmonary artery (281). When the shunt is small, a tiny filling defect is seen at the site

aortic septal defect. The method provides no information about the anatomy of the ductus, and the dilution effect in the pulmonary artery should be regarded as a secondary finding. In none of the cases in which this technique was used was there sufficient density in the aorta, after the contrast medium had passed through the pulmonary circulation, to permit the identification of the patent ductus arteriosus,

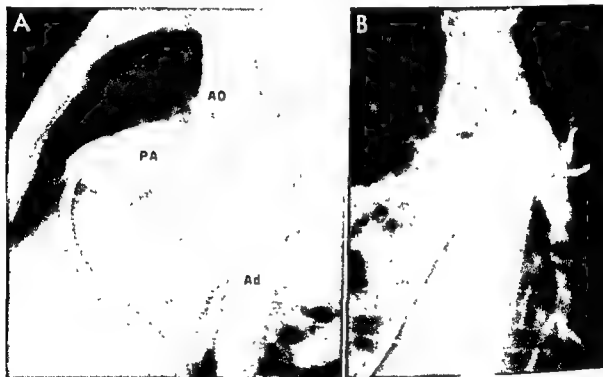

Fig. 510.—Patent ductus arteriosus. Boy, aged 6 (Y.M. 481005). The catheter tip lies in a short, wide ductus. Strongly marked infundibulum (slightly below AO). Ad, descending aorta, AO, aortic arch, PA, pulmonary artery.

of origin of the ductus (Fig. 186, p. 194). With a larger shunt, there is diffuse dilution of the medium in the main trunk of the pulmonary artery (Fig. 372, p. 400), or a large blood deposit, containing little contrast medium, is visible (Fig. 515). The size of the filling defect varies greatly during different phases of the cardiac cycle, as stressed particularly by Wegelius and Lind (689). This phenomenon constitutes indirect proof of patency of the ductus, provided the filling defect appears at the typical site. When the shunt is large it is, however, impossible to rule out the possibility that the blood flow may be transmitted through an

although reopacification only of the pulmonary artery supported the view that the shunt took place through the ductus.

Elevation of the main trunk of the pulmonary artery and of its left main branch

The finding is of almost no value, according to our experience, difficult to evaluate objectively.

A partly patent ductus rarely seen is depicted in Figure 516, and an unusual anomaly of the right ventricle in a case of patent ductus arteriosus is demonstrated in Figure 517. The considerable dilatation of the left

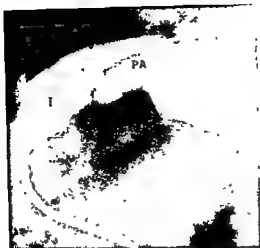

Fig 514.—Patent ductus arteriosus and valvular pulmonary stenosis. Girl, aged 11 months (AJ 560127) Wide ductus with large left to right shunt. This produces great dilution of the contrast medium in the main trunk of the pulmonary artery (PA) The valvular pulmonary stenosis (halfway between I and PA) cannot be demonstrated on catheterization, owing to high pressure in pulmonary artery (41/18 mm Hg). I, infundibulum

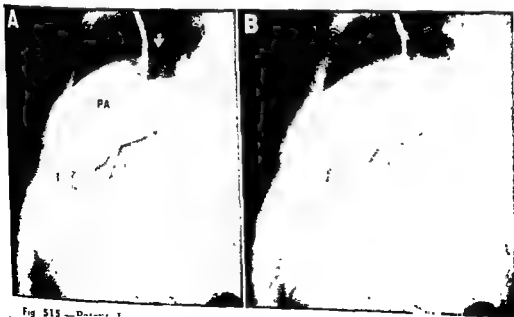

Fig 515 — Ductus arteriosus  
dilatation  
the c  
I, inf



Fig. 512.—Patent ductus arteriosus. Boy, aged 10 (L K 431231). Injection of contrast medium during withdrawal of tip of catheter. Wide, short ductus, about 15 mm in diameter. Ad, descending aorta. PA, pulmonary artery, PDA, patent ductus arteriosus

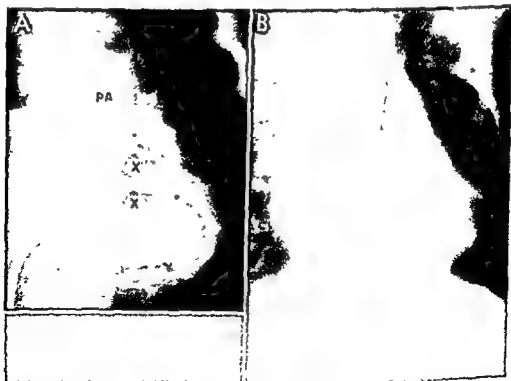

Fig. 513.—Patent ductus arteriosus and infundibular stenosis. Girl, aged 8 months (K B 550630). Constriction at the level of the ostium infundibuli (X in A) is probably caused both by displacement of the septal band and by adhesion of the trabeculae to the papillary muscles. On catheterization, the infundibular stenosis is masked by a wide patent ductus, through which a catheter is advanced into the descending aorta (B) PA, pulmonary artery

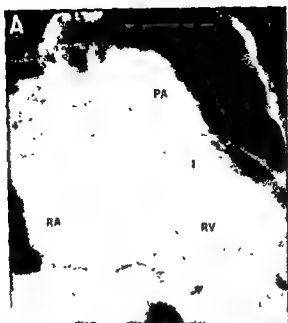

Fig 517.—Patent ductus arteriosus and anomaly of right ventricle. A) In the region of the ductus arteriosus. B) In the region of the right ventricle. C) In the region of the right ventricle.



Fig. 516.—Ductus arteriosus inserted into left (470225), with aorta. Ad, desc artery.

ascending aorta, DA, ductus arteriosus; LSA, left subclavian



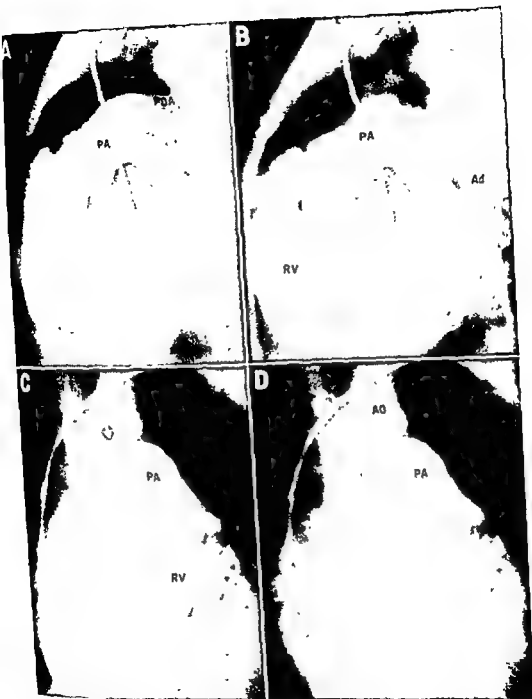

Fig 3196 —Patent ductus arteriosus with equilibrated pressure in pulmonary artery and aorta. Boy, aged 11 (IA 471905).  
 through the wt  
 thoracic aorta;  
 scending aorta  
 RV, right vent



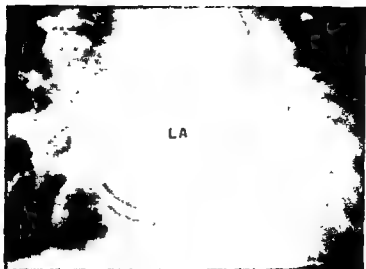

**Fig. 518.**—Patent ductus arteriosus Girl, aged 3 (K.O. 510303). Contrast medium injected into pulmonary artery. Owing to greatly increased flow in pulmonary circuit, both left atrium (LA) and pulmonary veins considerably dilated.



**Fig. 519a.**—Same case as in Figure 519b Thoracic aortography A, diastole. Blood flow from the ductus arteriosus dilutes the contrast medium as far as into the ascending aorta B, systole Passage of medium through the wide ductus into the pulmonary artery AO, aorta; PDA, patent ductus arteriosus

atrium and pulmonary veins with a greatly increased flow is apparent in Figure 518.

**INJECTION OF CONTRAST MEDIUM INTO THE PULMONARY ARTERY.**—Such injection was made when the flow in the ductus was mixed or reversed. Owing to the rise in pressure caused by the rapid injection, the ductus can be visualized even if the flow through it is large. This technique is illustrated in Figures 519 to 521. In Figure 519, during diastole, the shunt is directed toward the aorta, and both the aortic arch and the ascending aorta can be visualized in this phase. During systole, the shunt changes its direction. Aortography was also performed, the ductus could then be identified only during systole. This observation is in agreement with the calculated resistances and the pressure curves from the aorta and the pulmonary artery.

It must, however, be borne in mind that

the artificial conditions during angiocardiology do not permit any exact conclusions regarding the direction of the flow through the ductus in ordinary circumstances. The chief object of angiocardiology is visualization of the ductus, and conclusions relative to the circulatory physiology can be drawn only with great caution. This is illustrated by the findings in one of our cases with a reversed shunt through the ductus (Table 14 and Fig 520). During angiocardiology, which was performed under anesthesia and with the lungs saturated with oxygen, the shunt was mixed instead. It was directed during diastole toward the pulmonary artery and during systole toward the aorta. It is not improbable that the pulmonary resistance was altered by the high oxygen concentration, with a resulting change in direction of the blood flow during diastole.



**Fig. 520.**—Patent ductus arteriosus with equilibrated pressure in pulmonary artery and aorta. Girl, aged 8 months (I.N. 520422). Injection into right ventricle. **A**, diastole. Blood flow through the ductus from the aorta (arrow). **B**, systole. Reversed flow, filling of entire descending aorta. Ad, descending aorta, PA, pulmonary artery.



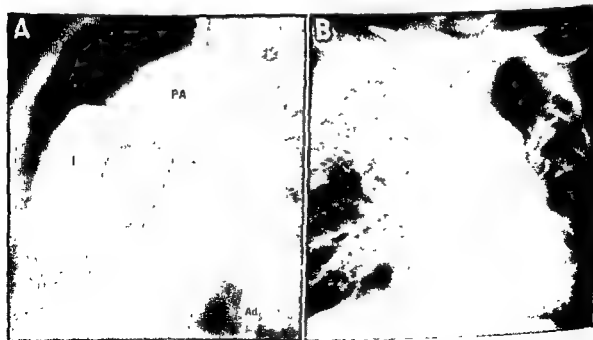

**Fig. 521.**—Patent ductus arteriosus with equilibrated pressure in pulmonary artery and aorta. Girl, aged 11 months (I.H. 510424). Injection into right ventricle. **A**, during diastole, right to left shunt descending aorta. **B**, widespread cystic with irregular distribution of the vesicles, artery.

atrium and pulmonary veins with a greatly increased flow is apparent in Figure 518.

**INJECTION OF CONTRAST MEDIUM INTO THE PULMONARY ARTERY**—Such injection was made when the flow in the ductus was mixed or reversed. Owing to the rise in pressure caused by the rapid injection, the ductus can be visualized even if the flow through it is large. This technique is illustrated in Figures 519 to 521. In Figure 519, during diastole, the shunt is directed toward the aorta, and both the aortic arch and the ascending aorta can be visualized in this phase. During systole, the shunt changes its direction. Aortography was also performed, the ductus could then be identified only during systole. This observation is in agreement with the calculated resistances and the pressure curves from the aorta and the pulmonary artery.

It must, however, be borne in mind that

the artificial conditions during angiocardiology do not permit any exact conclusions regarding the direction of the flow through the ductus in ordinary circumstances. The chief object of angiocardiology is visualization of the ductus, and conclusions relative to the circulatory physiology can be drawn only with great caution. This is illustrated by the findings in one of our cases with a reversed shunt through the ductus (Table 14 and Fig. 520). During angiocardiology, which was performed under anesthesia and with the lungs saturated with oxygen, the shunt was mixed instead. It was directed during diastole toward the pulmonary artery and during systole toward the aorta. It is not improbable that the pulmonary resistance was altered by the high oxygen concentration, with a resulting change in direction of the blood flow during diastole.





**Fig. 520.**—Patent ductus arteriosus with equilibrated pressure in pulmonary artery and aorta. Girl, aged 8 months (I.N. 520422). Injection into right ventricle. **A**, diastole. Blood flow through the ductus from the aorta (arrow). **B**, systole. Reversed flow, filling of entire descending aorta **Ad**, descending aorta, **PA**, pulmonary artery.



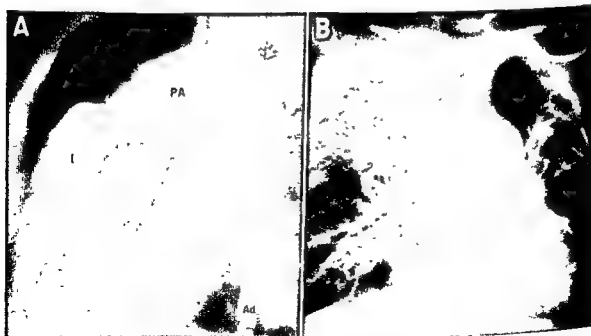

artery and aorta  
right to left shunt  
widespread cystic  
degeneration of the ves-

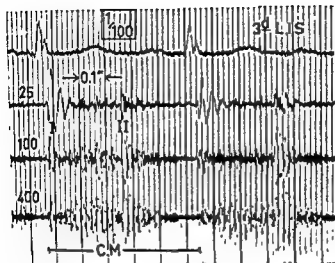

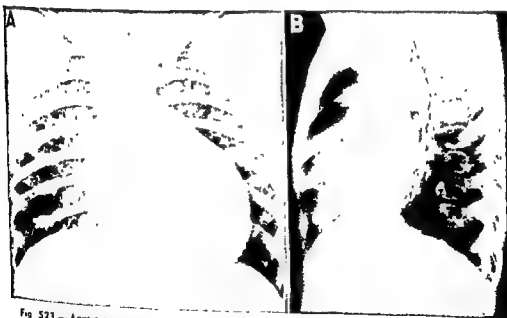

Fig 523.—Aortic sinus aneurysm with aortic arch narrowing (430913), see Figure 525 M. left to right shunt, greatly aortic arch extremely narrow.

## Aortic Sinus Aneurysm with Communication to the Right Ventricle

**ANEURYSM OF the aortic sinus** may be congenital or acquired, in the latter case it is usually of syphilitic origin. In the congenital type, no symptoms are apparent until rupture takes place. This is associated with the sudden development of a communication between the aorta and, as a rule, the right ventricle, but sometimes the right atrium or the pulmonary artery.

Both the anatomy and the clinical features have been described by Jones and Langley (362) in a survey of 25 cases of this malformation. The aneurysm was in the right aortic sinus in 20 cases and in the posterior sinus in five. In 21 cases there was a communication with one of the chambers of the heart. No less than five were regarded as congenital, whereas rupture had occurred postnatally in 16 cases. When the aneurysm was in the right aortic sinus the communication was with the right ventricle, and when it was in the posterior sinus, with the right atrium.

According to Taussig (650), rupture takes place only after puberty, and the malformation would therefore never be manifest clinically in younger children. When rupture occurs, there is a sudden onset of severe symptoms and signs, which often lead rapidly to death. We have not observed any such case, but our series includes two cases of a congenital fistula between the aorta and the right ventricle.

**GIRL, AGED 7 (M.E. 450913).**—A murmur had been present since birth. She developed normally and was neither cyanotic nor disabled. The blood pressure was 110/50 mm Hg. She had no precordial bulge or pathologic pulsations. The *cardiac findings* were completely dominated by an extremely loud, continuous murmur, which exhibited both a systolic and a diastolic accentuation and had a maximum over the third left interspace. The nature of the murmur thus differed somewhat from that in patent ductus. The phonocardiogram (Fig 522) showed that the systolic accentuation started immediately after the first sound, reached its maximum in midsystole, and waned toward the second sound. Immediately after the second sound, the murmur was once more accentuated and decreased slowly in intensity toward the middle of diastole (cf. the phonocardiogram in patent ductus arteriosus, p. 534). In so-called atypical patent ductus, the murmur has the same appearance during systole, but is not continuous, and the diastolic murmur is short and faint or is lacking altogether.

The electrocardiogram showed slight left ventricular hypertrophy.

**BOY, AGED 13 (E.L. 381031).**—Heart disease was diagnosed at 1 year of age, but he had already exhibited cardiac symptoms. His physical development was retarded. He was distinctly disabled, the chief complaint being dyspnea. He had never been cyanotic. The blood pressure was 150/0 mm Hg. The *cardiac findings* were characterized by a pronounced precordial bulge and conspicuous pulsations over the precordium, as well as an extremely loud, continuous murmur with a maximum over the third to fourth left interspaces. The phonocardiogram had the same appearance as in the previous case, except that the ampli-

both centrally and peripherally, were dilated. The pulsations in the main trunk were conspicuous. The ascending aorta was markedly dilated, whereas the aortic arch was poorly visualized.

### CARDIAC CATHETERIZATION

The results of cardiac catheterization (Table 17) are the same as in ventricular

(91 and 89 per cent, respectively). Such a decrease need not, however, be an indication of a right to left shunt, but may be due to oxygen unsaturation of the lungs, as we have observed in other cases with a left to right shunt (cf. Chapter 11, Ventricular Septal Defect).

Even if the results of cardiac catheterization seem to argue in favor of ventricular septal defect, this diagnosis cannot explain

TABLE 17.—AORTIC SINUS ANEURYSM WITH COMMUNICATION TO RIGHT VENTRICLE: RESULTS OF CARDIAC CATHETERIZATION IN 2 CASES

Case	O <sub>2</sub> CONTENT, VOL %						O <sub>2</sub> Cap	PRESSURE, MM Hg				
	SVC	IVC	RA	RV	PA	FA		RA	RV	PA	PCV	Aorta
M.E. 450913 (7 yr)	11.2	12.8	11.4	12.8	12.8	15.0 = 91%	16.5	1	24/7	22/7	8	93/25
E.L. 381031 (12 yr)	12.9	—	11.2	14.7	14.0	89% sat	18.7	5	120/16	100/45	12	—

Fig. 325.—Aortic sinus aneurysm with communication to right ventricle. Girl, aged 7 (M.E. 450913). Passage of contrast medium from left anterior sinus of Valsalva into right ventricle (arrows) AO, aorta.

septal defect. Patient M.E., 450913, had a small shunt and normal pressure; this was in good agreement with the mild nature of the disease. Patient E.L., 381031, who had severe symptoms, had a large shunt and elevated pressure in the right ventricle and pulmonary artery. Arterial oxygen saturation was slightly decreased in both cases.

the murmur. A patent ductus arteriosus with pulmonary incompetence or a ventricular septal defect with aortic incompetence can, on the other hand, present similar features. Angiocardiographic examination is therefore required to establish the diagnosis. On arterial catheterization for thoracic aortography it was possible in one case

tudes were considerably higher and the diastolic accentuation was more marked.

The *electrocardiogram* showed a complete right bundle-branch block, pronounced right ventricular hypertrophy, but also signs of left ventricular hypertrophy. The P waves were tall in  $V_{1R}$  and  $V_1$ .

A communication between the aortic sinus and right atrium via a dilated and tortuous branch of the right coronary artery was diagnosed by Grant *et al.* (298) at thoracic aortography. Cases with a com-

branches (671) or of the main pulmonary arteries only (222, 109) have been described. In our two cases, the common features were increased vascularity of the lungs as a manifestation of a left to right shunt, as well as enlargement of the heart and a narrow aortic arch. The last-mentioned feature is in contrast to the conditions in patent ductus arteriosus.

In the first case (Fig. 523), the enlargement of the heart was moderate. It could be



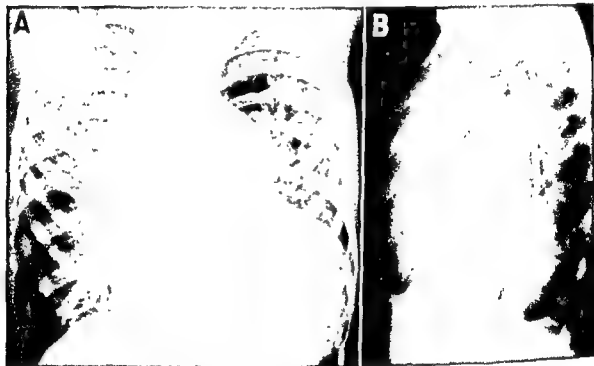

Fig. 524.—Aortic sinus aneurysm with communication to right ventricle. Boy, aged 13 (E.L. 381031), see Figure 526. Gross increase in heart volume, with enlargement of all chambers greatest of both ventricles, greatly increased vascularity of lungs, dilatation of main trunk of pulmonary artery. Ascending aorta is wide, aortic arch narrow.

munication between a branch of the left coronary artery and the right ventricle have been described by Baylis and Campbell (46) and by Davis *et al.* (180). A similar case with a communication to the pulmonary artery has been reported by Neill and Mounsey (504).

#### ROENTGENOLOGIC EXAMINATION

Little is known of the roentgenologic findings in aortic sinus aneurysm with a fistula. Expansile pulsations of the smaller

ascribed to the dilatation of both ventricle and the left atrium. The dilatation of the pulmonary artery was less conspicuous than could be expected to correspond to the increased vascularity of the lungs. This was presumably due to the overlapping of the pulmonary artery by the dilated infundibulum of the right ventricle. The aorta was strikingly narrow.

In the other case (Fig. 524), the heart was grossly enlarged, owing to great dilatation of the ventricles and of the left atrium. The pulmonary artery and its branches

both centrally and peripherally, were dilated. The pulsations in the main trunk were conspicuous. The ascending aorta was markedly dilated, whereas the aortic arch was poorly visualized.

### CARDIAC CATHETERIZATION

The results of cardiac catheterization (Table 17) are the same as in ventricular

(91 and 89 per cent, respectively). Such a decrease need not, however, be an indication of a right to left shunt, but may be due to oxygen unsaturation of the lungs, as we have observed in other cases with a left to right shunt (cf. Chapter 11, Ventricular Septal Defect).

Even if the results of cardiac catheterization seem to argue in favor of ventricular septal defect, this diagnosis cannot explain

TABLE 17—AORTIC SINUS ANEURYSM WITH COMMUNICATION TO RIGHT VENTRICLE: RESULTS OF CARDIAC CATHETERIZATION IN 2 CASES

Case	O <sub>2</sub> CONTENT, VOL %						O <sub>2</sub> CAP	PRESSURE, MM Hg				
	SVC	IVC	RA	RV	PA	FA		RA	RV	PA	PCV	Aorta
M.E. 450913 (7 yr)	11.2	12.8	11.4	12.8	12.8	15.0 = 91%	16.5	1	24/7	22/7	6	93/25
E.L. 381031 (13 yr)	12.9	—	11.2	14.7	14.0	89% sat	18.7	5	120/16	100/45	12	—

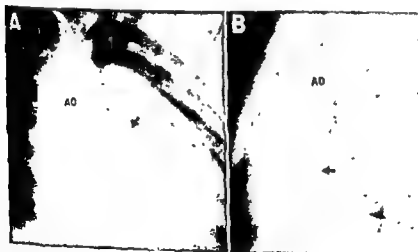

Fig 523.—Aortic sinus aneurysm. (450913) Passage of contrast medium (arrows) AO, aorta

septal defect. Patient M.E., 450913, had a small shunt and normal pressure, this was in good agreement with the mild nature of the disease. Patient E.L., 381031, who had severe symptoms, had a large shunt and elevated pressure in the right ventricle and pulmonary artery. Arterial oxygen saturation was slightly decreased in both cases

the murmur. A patent ductus arteriosus with pulmonary incompetence or a ventricular septal defect with aortic incompetence can, on the other hand, present similar features. Angiocardiographic examination is therefore required to establish the diagnosis. On arterial catheterization for thoracic aortography it was possible in one case



**Fig. 526.**—Aortic sinus aneurysm with communication to right ventricle. Boy, aged 13 (E.L. 381031) In front of and in contact with the aortic bulb is an egg-shaped cavity into which the contrast medium passed from the aorta. AO, aorta, An, aneurysm, PA, pulmonary artery. Diagnosis was confirmed at operation



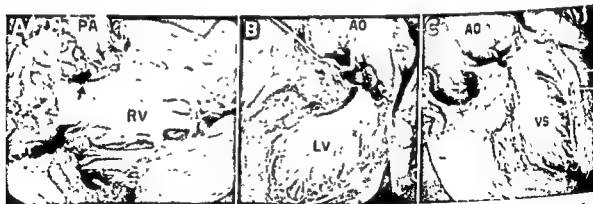

**Fig. 527.**—Aortic sinus at (E.L. 440822). Wide commun the aortic valve (arrow in C) cle is dilated and thick-walled. AO, aorta, LV and RV, left and right ventricles, A, pulmonary artery, VS, ventricular septum.

ME 450913) to advance the catheter directly from the bulb of the aorta into the right ventricle, in which the pressure was proved not to be elevated.

### ANGIOCARDIOGRAPHY

Thoracic angiocardiology in case M.E. 50913 (Fig 525) showed a leakage of contrast medium from the left segment of the aortic bulb into the sinus part of the right ventricle. The density was not, however, sufficient to permit visualization of the fistula. The aortic sinuses were not deformed and the bulb of the aorta was of ordinary width, whereas the suprabulbar segment was narrow.

In patient E L, 381031, the contrast medium was injected into the right ventricle. No ventricular septal defect could be visualized, and, in view of the existing pressure conditions in the right ventricle, it should

be possible to rule out such a defect on the basis of the angiocardiological findings. The pulmonary orifice was slightly widened and the pulmonary artery greatly dilated. The left atrium was enlarged. Concurrently with the visualization of the aorta, an egg-shaped aneurysmal formation was seen beside the anterior segment of the aortic root (Fig 526); it bulged toward the lumen of the right ventricle below and to the right of the infundibulum. Recirculation of the contrast medium in the right ventricle could be demonstrated.

An autopsy specimen from a 6-day-old boy (L L, 440822), who was not included in our clinical series, is shown in Figure 527.

An aneurysmal sinus of Valsalva without a fistula to atrium or ventricle has been diagnosed by means of thoracic aortography (248) and venous angiocardiology (628). We have observed no such case.



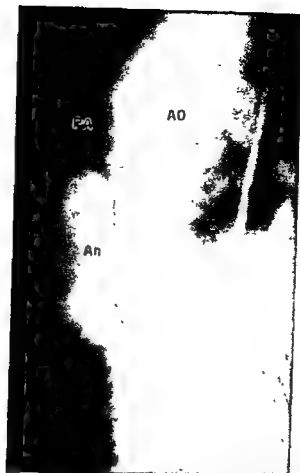

Fig 526.—Aortic sinus aneurysm with communication to right ventricle. Boy, aged 13 (E.L. 381031) In front of and in contact with the aortic bulb is an egg-shaped cavity into which the contrast medium passed from the aorta. AO, aorta, An, aneurysm, PA, pulmonary artery. Diagnosis was confirmed at operation.

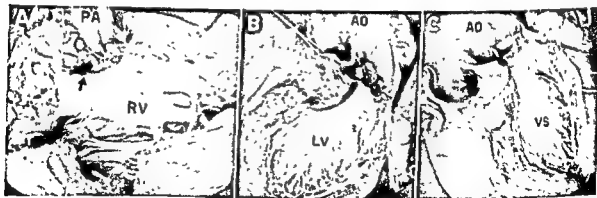

Fig. 527.—Aortic sinus aneurysm with communication to right ventricle. Boy, aged 6 days (L.L. 440822). Wide communication (arrow in B), just over 5 mm, between left anterior cusp of the aortic valve (arrow in C) and infundibulum of the right ventricle (arrow in A). This ventricle is dilated and thick-walled. AO, aorta, LV and RV, left and right ventricles, PA, pulmonary artery, VS, ventricular septum.

(M.E. 450913) to advance the catheter directly from the bulb of the aorta into the right ventricle, in which the pressure was proved not to be elevated.

#### ANGIOCARDIOGRAPHY

Thoracic angiocardiology in case M.E. 450913 (Fig. 525) showed a leakage of contrast medium from the left segment of the aortic bulb into the sinus part of the right ventricle. The density was not, however, sufficient to permit visualization of the fistula. The aortic sinuses were not deformed and the bulb of the aorta was of ordinary width, whereas the suprabulbar segment was narrow.

In patient L, 381031, the contrast medium was injected into the right ventricle. No ventricular septal defect could be visualized, and, in view of the existing pressure conditions in the right ventricle, it should

be possible to rule out such a defect on the basis of the angiocardiological findings. The pulmonary orifice was slightly widened and the pulmonary artery greatly dilated. The left atrium was enlarged. Concurrently with the visualization of the aorta, an egg-shaped aneurysmal formation was seen beside the anterior segment of the aortic root (Fig. 526), it bulged toward the lumen of the right ventricle below and to the right of the infundibulum. Recirculation of the contrast medium in the right ventricle could be demonstrated.

An autopsy specimen from a 6-day-old boy (L L, 440822), who was not included in our clinical series, is shown in Figure 527.

An aneurysmal sinus of Valsalva without a fistula to atrium or ventricle has been diagnosed by means of thoracic aortography (248) and venous angiocardiology (628). We have observed no such case.

IT IS usual to distinguish between an "infantile" and an "adult" type of coarctation of the aorta. These terms (*type ordinaire du nouveau-né* and *type ordinaire de l'adulte*), introduced by Bonnet (79) in 1903, were based on the anatomic conditions. According to Bonnet, the infantile type is characterized by an elongated constriction between the left subclavian artery and a patent ductus arteriosus, and is often combined with intracardiac malformations. The adult type is stated to present only a short constriction immediately below the origin of the left subclavian artery. Taussig (650) points out that "each of these types is a distinct anatomical entity" and that "the two conditions present entirely different clinical syndromes."

This classification has been subject to some criticism. The original anatomic distinction cannot be regarded as adequate. The "infantile" type is also encountered in adults, and the "adult" type in the newborn. Edwards (216) has suggested the following classification instead:

- 1 Coarctation of the aorta with closed ductus arteriosus
  - a) Coarctation in the vicinity of the ligamentum arteriosum
  - b) Coarctation in unusual locations
  - c) Coarctation with stenosis of the right or the left subclavian artery
2. Coarctation of the aorta with patent ductus arteriosus
  - a) Coarctation distal to the aortic mouth of the ductus

- b) Coarctation proximal to the aortic mouth of the ductus
  - (I) Without systemic collaterals
  - (II) With systemic collaterals

This classification, based on the anatomic findings, is also adequate as far as the clinical syndrome is concerned, since the development of the collateral circulation and the position and width of the ductus arteriosus play a prominent role in the hemodynamics. Coarctation of the aorta is not uncommonly associated with a patent ductus, according to Abbott (1), this applies to 9 per cent of all cases. The ductus is often so narrow that no shunt can be demonstrated on cardiac catheterization, even if the mouth of the ductus is proximal to the coarctation, with a resulting large pressure gradient. The direction of the shunt through a ductus situated distal to the coarctation is determined by the development of the collateral circulation. If it is extensive, the shunt may go from the aorta to the pulmonary artery, but if collaterals are lacking and the coarctation is severe, the blood is shunted from the pulmonary artery to the descending aorta.

Bahn *et al* (33) have stressed the importance of the collateral circulation. They stated that in cases with a ductus arteriosus proximal to the coarctation, collaterals are formed *in utero*, but when the ductus lies distal to the coarctation, the fetal circulation is not affected and therefore no collaterals are developed. They described three

# COARCTATION OF THE AORTA

es belonging to the latter group; death occurred at the age of 3, 7, and 25 months, respectively. In all three cases, the collaterals were poorly developed. The authors considered the cause of death to be left ventricular failure due to obstructive hypertension.

It is nevertheless probable that collaterals can develop in *utero* even when the ductus is distal to the coarctation. If coarctation is severe and the ductus of the usual width, the blood flow through the ductus is insufficient to supply the descending aorta, including the placental circulation. If the ductus is abnormally wide, i.e., malformed, the fetal circulation can, on the contrary, be maintained without collaterals. Similarly, no collaterals are developed if the coarctation is only of moderate degree. The type of malformation which allows the fetal circulation to be maintained without the aid of collaterals is associated with a poorer prognosis after birth, whereas the type in which collaterals are formed in *utero* is likely to function better postnatally.

The clinical syndrome varies according to the degree of coarctation and the width of the ductus. An extreme case is a malformation consisting of complete interruption of the aortic arch in combination with an abnormally wide ductus and no collateral circulation. The fetal type of circulation through the ductus then persists postnatally. From the clinical viewpoint, it is essential to distinguish between cases with a fetal direction of the circulation and those with a left to right shunt through the patent ductus. The former present entirely divergent features, whereas the latter do not differ to any great extent from cases with a closed ductus. A left to right shunt may occur even when the ductus is distal to the coarctation. Such cases have been described by Taylor *et al* (653), Johnson *et al* (292) and Getzsche (359). One of us had the opportunity, at another hospital, of performing cardiac catheterization in a case of this kind, which is not included in our series. The systolic pressure in the pulmonary artery was 35 mm Hg. The catheter passed through the patent ductus into the

descending aorta, in which the systolic pressure was 60 mm Hg. There was a moderately large left to right shunt through the ductus.

In the following discussion, coarctation of the aorta will be classified into two main groups:

A. Coarctation of the aorta; the ductus may be closed or patent. When it is patent, the shunt goes from the aorta to the pulmonary artery.

B. Coarctation of the aorta with a fetal type of circulation through the patent ductus

## A COARCTATION OF THE AORTA

The term "adult type" of coarctation of the aorta is still more misleading than the term "infantile type." Apart from the fact that the "adult" type may also be found in the newborn, the term is apt to be associated with the so-called shodiac hypothesis concerning the pathogenesis of coarctation. According to this hypothesis, the constriction arises in connection with closure of the ductus arteriosus. The smooth muscles which cause this closure are said to involve the aortic wall as well. This theory is not, however, tenable (216). As in other forms of congenital anomalies, it is presumably a matter of an embryonic malformation, consequently, it is incorrect to speak of an "adult" type.

Other cardiac malformations are often found in combination with coarctation of the aorta. The most common is a bicuspid aortic valve. Abbott (1), for example, in her series of 183 cases found malformations of the aortic cusps of a definitely congenital type in 25.1 per cent (46 cases). Reifstein (551) gave a still higher incidence, i.e., 42.3 per cent. A bicuspid aortic valve does not in itself necessarily result in any functional disturbance, but incompetence of the cusps is very likely to occur on the basis of the hypertension and dilatation of the aorta caused by the coarctation. Obviously, this is aggravated by bacterial endocarditis, which frequently occurs in such patients. Reifstein (551) found a bi-

cuspid aortic valve in almost three-quarters of his cases of bacterial endocarditis. Aortic incompetence gradually appeared as a result of sclerosis of the bicuspid valve in no less than one-fourth of the cases in a large series studied by Campbell and Baylis (134). Aortic stenosis may also develop upon congenital bicuspid valves (611). As regards other complicating malformations, Abbott (1) found a patent ductus in 9 per cent, an atrial septal defect in 3 per cent, and sub-aortic stenosis in 2 per cent. According to Wood (713), rheumatic mitral stenosis is not uncommon.

The anatomy of the coarctation varies greatly, this applies to its localization and extent and to the degree of constriction. From the clinical and hemodynamic aspects, the degree of stenosis and extent of the collateral circulation are the features of main interest. From the surgical viewpoint, on the contrary, the anatomic conditions play the most important role. They will be discussed with the description of the angiocardio-graphic findings

In coarctation of the aorta, the symptoms can be referred to (1) hypertension in the upper part of the body (often cerebral symptoms), (2) the low pulse pressure in the lower part of the body, (3) cardiac symptoms caused by the increased burden on the left ventricle. Many authors have stressed that the symptoms are late in appearing, usually only in adulthood (85, 423, 650), whereas others have found marked symptoms at an early age, sometimes even in infancy (33, 118, 129, 306, 383, 388, 407, 500, 565).

According to Abbott (1) and Reifstein (551), the mortality rate is low during the first 10 years of life and rises during the second decade. During the first decade, death is usually due to bacterial endocarditis or complicating anomalies (e.g., sub-aortic stenosis), but during the second decade, rupture of the aorta and intracranial hemorrhages become increasingly frequent. It is not until middle age that heart failure is one of the main causes of death

There are 61 cases of coarctation of the aorta in our series. In addition, 34 adults

from other clinics underwent roentgenologic examination alone; only the roentgenologic features of these cases will be discussed. In five of our 61 cases a complicating congenital malformation was present, i.e., mitral incompetence (one case), aortic incompetence (one case), mitral stenosis (one case), aortic and mitral incompetence (one case), ventricular septal defect and endocardial fibroelastosis (one case). At operation the ductus arteriosus was found to be patent in 22 cases, but in most of them the lumen was very narrow. A left to right shunt was established on preoperative cardiac catheterization in only 17 cases. In every case the ductus took its origin from the aorta, proximal to the coarctation. In only three cases was the difference between the oxygen content in the right ventricle and in the pulmonary artery more than 1 volume per cent. A continuous murmur was present in 10 cases

Our series consisted of 38 boys and 23 girls, a preponderance of males has also been found in other series.

### CLINICAL FEATURES

Taussig (650) has pointed out that children with coarctation of the aorta are strikingly heavily built and often have a healthy appearance. The physical development in our series is recorded in Figure 528. Only two patients were overweight. Height was normal. There was no underdevelopment of the lower part of the body.

Only 14 children had symptoms. Slight disability was present in three. Five patients suffered from headache; they all had marked hypertension. Heart failure was present in three patients with associated malformations: one with a large left to right shunt through a patent ductus, combined with pulmonary hypertension; one with aortic and mitral regurgitation, and one with ventricular septal defect and endocardial fibroelastosis. The last-mentioned patient died at the age of 6 weeks. An additional two patients were severely disabled and suffered from dyspnea. One of them had mitral incompetence and the other a

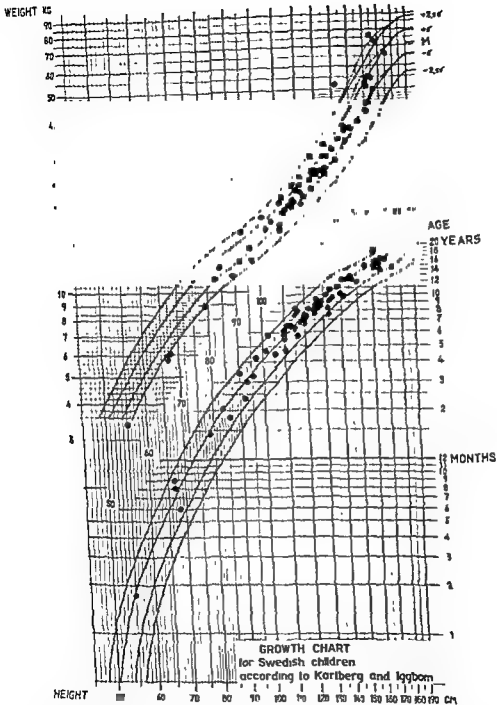

Fig 528 —Physical development in children with coarctation of aorta. Height was normal in every case, and only two children were overweight. (Relevant growth chart was kindly placed at our disposal by Drs P Karlberg and S Iggbom [374, 375].)

wide patent ductus arteriosus with a large left to right shunt and pulmonary hypertension.

In an additional two cases, in which there was no complicating anomaly, cardiac symptoms appeared during the first year of life; a brief account follows.

Boy (K.B. 501119).—Nothing abnormal was noticed during the first months of life. From 8 months onward, he suffered from dyspnea. At this time, a roentgenologic examination because of pneumonia disclosed enlargement of the heart. At 11 months of age, he was admitted for the first time to the pediatric clinic of our hospital, because of a fresh respiratory tract infection. Coarctation of the aorta was diagnosed on this occasion. The blood pressure was 120/60 mm Hg in the arms and was not measurable in the legs. Only a faint systolic murmur was audible over the aortic area. Loose râles were heard over both lungs. The roentgenologic appearance was characterized by considerable enlargement of the left atrium and left ventricle (see Fig. 545). During the following year, the heart increased greatly in size and right ventricular hypertrophy was superadded. A precordial bulge had developed. It was therefore decided to operate at this early age. Cardiac catheterization and angiocardiology were performed preoperatively. No shunts were present, but there were raised PCV pressure (13 mm Hg) and considerable pulmonary hypertension (60/32 mm Hg), which were attributed to left ventricular failure. The ECG showed marked left ventricular hypertrophy, but also signs of right ventricular hypertrophy and an incomplete right bundle-branch block. The P waves in leads I and II were notched and broad. After operation, rapid improvement took place and the heart decreased in size.

Boy, (A.A. 540310).—He progressed normally during the first months of life, then gained poorly in weight. An acute exacerbation occurred in conjunction with a respiratory tract infection at 3 months of age. He suffered thereafter from dyspnea. Roentgenologic examination showed great enlargement of the left ventricle and left atrium (see Fig. 543). The blood pressure in the arms was 130 mm Hg and in the legs 80 mm Hg (flush method (284)). A systolic murmur (grade 3) was audible over the pulmonary area and apex. The ECG showed considerable left ventricular hypertrophy, and notched and broad P waves in leads I and II. Cardiac catheterization was performed. As soon as the catheter entered the right atrium, paroxysmal tachycardia started, it was stopped by the administration of 2 ml of Cedilanid. Consequently, the pressure in the

pulmonary circulation was not recorded before digitalization. It nevertheless lay at the upper limit for the normal range of variations (31/8 mm Hg). The PCV pressure was normal (5 mm Hg).

The fact that cardiac symptoms may appear at an early age has been stressed by Gross (306), among others. He states that they are most prominent during infancy and then regress successively, so that later development of the patient is normal. Lang and Nadas (407) have shown that patients with heart failure during the first months of life respond very well to medical therapy, provided that digitalization is adequate and diuretics are given. In our experience, the symptoms may show some progression even after the first year of life. The reason for this early appearance of cardiac symptoms has not been established. The degree of stenosis cannot be the decisive factor, since many of our asymptomatic patients had atresia or extremely severe stenosis.

According to Bahn *et al.* (33), left ventricular failure develops when the ductus arteriosus closes in those cases in which it is distal to the coarctation and collaterals are lacking (see p. 582). The development of the collateral circulation presumably plays a considerable role in decreasing the burden on the left ventricle. The collaterals appear to increase during early childhood. The left atrial enlargement which we have observed in young children and which has later regressed (see p. 600) is also an indication of a decrease in the load on the left ventricle during this period. Obviously, complicating cardiac diseases increase the risk of early heart failure. Endocardial fibroelastosis may occur in combination with coarctation of the aorta (77).

### PHYSICAL WORKING CAPACITY

The physical working capacity is generally good in children with uncomplicated coarctation of the aorta. The well developed collateral circulation ensures a good blood supply to the lower part of the body, and the coarctation does not limit physical activity. Even adult patients may have good

working capacity. Thus a 20-year-old man (not included in our series) was able, in an exercise tolerance test on a bicycle ergometer, to perform work amounting to 1,200 kpm per minute, in a steady state with a pulse rate of 180 beats per minute, with no fatigue of the leg muscles.

### PHYSICAL SIGNS

The most important sign in coarctation of the aorta is the difference between the blood pressure in the upper and in the lower part of the body. Blood pressure measurements in the arms and legs are not always performed routinely at health check-ups at schools and child welfare centers. Palpation of the femoral artery should therefore always be performed. This is a simple and

a fetal type of circulation. The pulsations in the femoral and dorsales pedes arteries are extremely faint or impalpable. On the other hand, the blood pressure in the upper

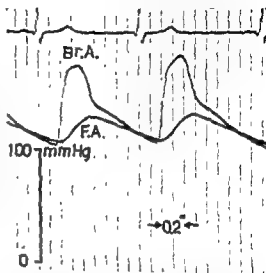

Fig 530.—Coarctation of the aorta. Man, aged 20 (B.B. 360902). Intra-arterial pressures, measured through catheters in brachial and femoral arteries. Note the small pulse amplitude in the femoral artery.

part of the body is not necessarily markedly raised in children (Fig. 529). After 10 years of age, there is a tendency to more marked hypertension. Both systolic and diastolic pressures are raised, but the pulse amplitude in particular is greater than normal. The mean pressure is only inappreciably lower in the legs than in the arms, but the pulse amplitude is extremely low (Fig. 530). Werko et al. (695) found that the renal blood flow was only slightly decreased, an observation indicating that perfusion is satisfactory distal to the coarctation.

In one of our cases, the pressure was higher in the right arm than in the left; atresia was present at the site of origin of the left subclavian artery. In another case (J.B. 490905) no pulsations were palpable in the legs and only faint pulsations in both arms, whereas the carotid artery on both sides exhibited strong pulsations. No blood pressure was measurable in the extremities,

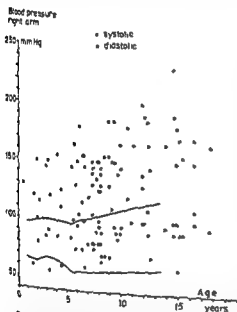

Fig 529.—Coarctation of the aorta. Systolic (filled circles) and diastolic (open circles) blood pressure, measured with a cuff, in the right arm (in mmHg). Note the pre-Nac.

rapid method of examination which has as great a justification as auscultation of the heart, it will reveal all cases of coarctation of the aorta with the exception of those with



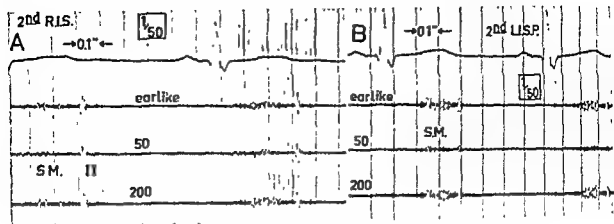

FIG. 57. Phonocardiograms in coarctation of the aorta. Boy, aged 7 (B S 460607) A, over

degree of amplification, other figures denote standard frequencies of the filters.

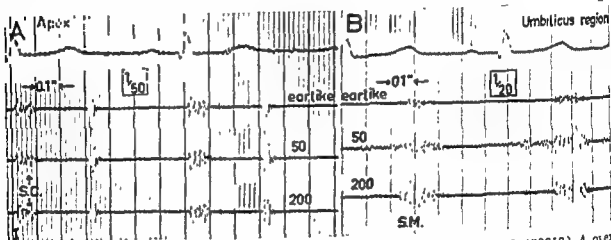

FIG. 58. Phonocardiograms in coarctation of the aorta. Boy, aged 7 (B S 460613) A, over  
 mur (SM) is due to the coarctation and is transmitted caudally. The murmur is early diastolic but is not typical of a continuous murmur. Boxed figures denote degree of amplification, other figures denote standard frequencies of the filters.

but on puncture of the carotid artery a systolic pressure of 140 mm Hg was recorded. The coarctation was situated in the aortic arch, which had an abnormal course (see Angiocardiography, p 621). Both carotid arteries originated proximal to the coarctation, but the arteries to the arms were given off distal to it. A similar case has been described by McGregor and Medalie (453).

In rare cases, the pressure may be higher in the left arm, i.e., when the right sub-

clavian artery originates distal to the coarctation and the left subclavian artery proximal to it (98). Palpation of the abdominal aorta should never be omitted, in view of the possibility of a low-lying coarctation. Our series includes one case of coarctation of the abdominal aorta. No pulsations were palpable in the epigastrium. The constriction started slightly below the diaphragm, and extended to the origin of the renal arteries.

Apart from the difference between the

blood pressure in the upper and lower parts of the body, the physical signs are usually sparse in children. Subcutaneous collaterals in the back or abdomen were observed in only four of our cases.

On the other hand, all of our patients had a faint to moderately loud systolic murmur, usually localized to the first or second intercostal space, sometimes to the left of the sternum and sometimes to the right as well. The murmur was often transmitted to the back, and was then most distinct over the interscapular region (Fig. 531). The intensity is often greatest at the end of systole, and the murmur sometimes ends after the second sound, even when the ductus arteriosus is closed. A typical continuous murmur was audible in only 10 of our 22 cases with a patent ductus.

The murmur may be extremely faint, particularly in infants. We have had the opportunity of following one case from the neonatal period until 4 years of age. No murmur was audible until after the patient was 1 year old.

The blood flow through the coarctation cannot be the cause of the murmur in every case. Atresia of the aortic isthmus is often present, and the murmur is audible even in these cases. Complicating anomalies and the blood flow through the collaterals may be responsible for a murmur (307). This explains the great variation in the localization and nature of the murmur. In coarctation of the abdominal aorta, the murmur is audible over the abdomen (355). This observation may, however, also apply in coarctation at the usual site, slightly distal to the origin of the left subclavian artery (Fig. 532). The murmur is probably caused by the blood flow through the coarctation, and is transmitted to the abdominal aorta. In our case of constriction of the abdominal aorta a continuous murmur was heard cephalad to the umbilicus (Fig. 533).

In the cases complicated by aortic or valvular disease or ventricular septal defect, physical findings typical of these malformations were present.

An apical diastolic murmur was heard in five cases without associated malforma-

tions. This murmur has been interpreted by many authors as a relative mitral stenosis due to the dilatation of the left ventricle and atrium. In the opinion of Wood (713), the murmur may be due to slight thickening of the mitral cusps.

When hypertension is fairly severe, the second sound is accentuated (Fig. 532). Dilatation of the ascending aorta was the probable cause of the early systolic sound (*claquement aortique protosystolique*

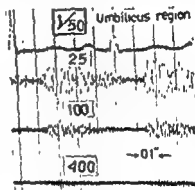

Fig. 533.—Phonocardiogram in coarctation of the abdominal aorta. Girl, aged 12 (L.W. 450919). A continuous murmur was recorded in the umbilical region. Boxed figures denote degree of amplification; other figures denote standard frequencies of the filters.

(432)) heard over the aortic area or the apex in 12 of our cases (Fig. 532, A). There is a great similarity between the *claquement aortique protosystolique* in these cases and the early systolic sound in cases of dilatation and hypertension of the pulmonary artery (see p. 419). In 13 of our cases, the cardiac impulse was resistant and increased in breadth, as an expression of left ventricular hypertrophy.

Retinal changes of the type described by Granstrom (297) in adults are seldom present in children. Only four of the patients with severe hypertension had slight retinal changes in the form of narrow, tortuous arteries.

#### ELECTROCARDIOGRAPHY

The electrocardiogram was normal in 23 of the 53 cases with isolated coarctation or

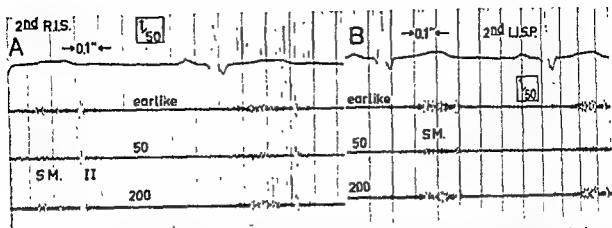

Fig. 531.—Phonocardiograms in coarctation of the aorta. Boy, aged 7 (B S. 460607). A, over 2nd right interspace (RIS) Fairly faint systolic murmur (SM) and split second sound B, over 2nd left interspace (LISP) Murmur on the patient's back is of at least the same kind by the collateral circulation. Boxed figures denote de standard frequencies of the filters

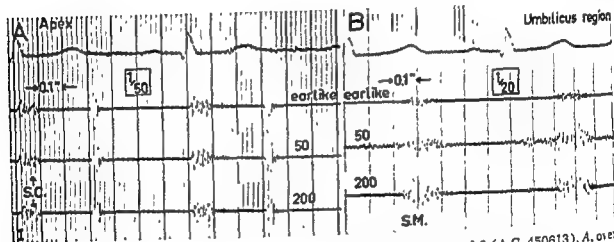

Fig. 532.—Phonocardiograms in coarctation of the aorta. Boy, aged 9 (A.C. 450613). A, over Apex (A) Fairly faint systolic murmur (SM) and split second sound (S2) is recorded B, over Umbilicus region (U) Murmur on the patient's back is of at least the same kind by the collateral circulation. Boxed figures denote standard frequencies of the filters

but on puncture of the carotid artery a systolic pressure of 140 mm Hg was recorded. The coarctation was situated in the aortic arch, which had an abnormal course (see Angiocardiography, p. 621) Both carotid arteries originated proximal to the coarctation, but the arteries to the arms were given off distal to it. A similar case has been described by McGregor and Medalie (453)

In rare cases, the pressure may be higher in the left arm, i.e., when the right sub-

clavian artery originates distal to the coarctation and the left subclavian artery proximal to it (98). Palpation of the abdominal aorta should never be omitted, in view of the possibility of a low-lying coarctation. Our series includes one case of coarctation of the abdominal aorta. No pulsations were palpable in the epigastrium. The constriction started slightly below the diaphragm, and extended to the origin of the renal arteries

Apart from the difference between the



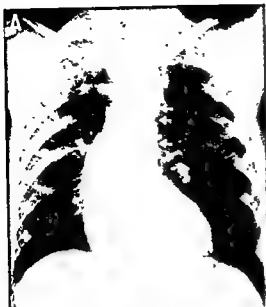

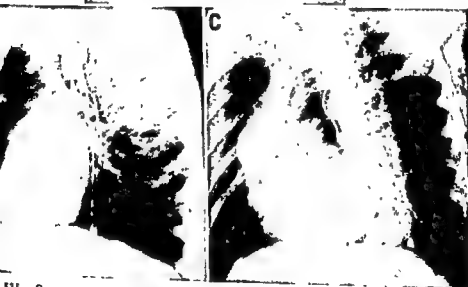

535 —Coarctation of the aorta Bow road 2 (A C 450010)

— accessory arteries (arrow in B)

with associated patent ductus arteriosus without any appreciable shunt. Signs of left ventricular hypertrophy were present in 13 cases. In these cases a pathologic P wave, indicating enlargement of the left atrium, was often seen. When the load on the left ventricle decreases after operation, normalization of the ECG takes place and may occur very rapidly (Fig. 534). In two patients

#### ROENTGENOLOGIC EXAMINATION

In the majority of cases of coarctation of the aorta, the roentgenologic appearance is of such a nature that a diagnosis can be made without resort to special examination.

We made a roentgenologic examination of 95 patients: 61 children and 34 adults

The appearance found in adults, with de-

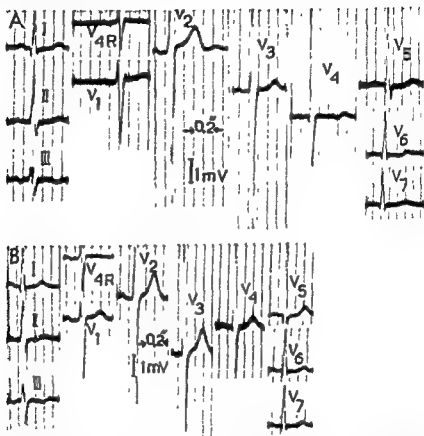

Fig. 534.—Electrocardiogram in coarctation of the aorta. Boy, aged 16 (O.E. 390318). A, before operation: inversion of T waves in  $V_4$  and slight depression of T waves in  $V_1$ – $V_3$ . B, 18 days after operation: the ECG is normal

there was combined left and right ventricular hypertrophy, and these patients had marked pulmonary hypertension as a manifestation of left ventricular failure. In one patient complicating mitral incompetence was, however, present.

The high incidence of right bundle-branch block is noteworthy (726). It was present in 17 of our cases. In two cases there was a complete right bundle-branch block and in another two a prolongation of the P-R interval.

formation of the superior part of the mediastinum, dilatation of the ascending aorta, dilatation of the poststenotic segment of the descending aorta, enlargement of the left ventricle, notching of the ribs, and dilatation of the internal mammary arteries, is to a great extent characteristic in children as well (Figs 535 and 536). The changes in the appearance caused by the collaterals are, however, less prominent and cannot, as a rule, be demonstrated at all during the first years of life.

## COARCTATION OF THE AORTA

depending on the extent to which this segment of the vessel is retracted toward the mediastinum. If the subclavian artery is wide and there is poststenotic dilatation of the descending aorta and the constricted segment is curved forward, as is common, a double-curved, partly overlapping outline of characteristic appearance is seen in the mediastinum (Figs. 535, 538, and 539)

the stenosis was slight or lacking.

not pathognomonic of coarctation of the aorta.

It is generally possible on an ordinary roentgenologic examination to determine



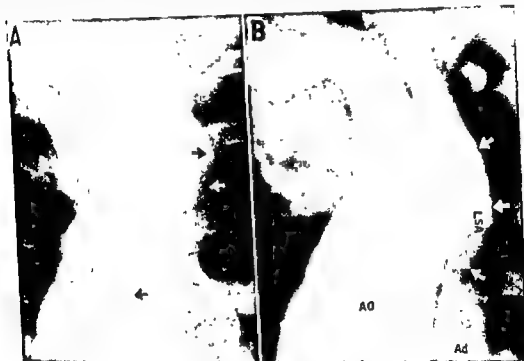

the right accentuates the impression in the esophagus at the level of the left main bronchus (bottom arrow in A). Ad, descending aorta, AO, ascending aorta, LSA, left subclavian artery.

Only in rare cases does the distal segment of the aortic arch have a common outline with the mediastinal pleura (Fig. 546). Figley (252) has pointed out that there may be a break in the mediastinal outline at the level of the transition to the descending aorta. This is caused by retraction of the segment of the vessel at the stenosis (Fig. 540). In our series, it was observed in both adults and children, particularly when the

the site of the stenosis by identifying the upper borderline of the descending aorta. Since in this segment of the aorta it

most suitable, so that the vessel is depicted over the spinal column (Fig. 538), this has already been stressed by Wolke (710). Part of the subclavian artery can then be visualized as well, which is seldom possible in

The most constant and, at the same time, the most specific feature is the deformation of the superior part of the mediastinum. Among the publications on this subject, mention may be made of those of Schatzki and Hallermann (578), Ernstene and Robins (241), Wolke (710), Gladnikoff (280), Fleischner (258) and Bruwer and Pugh (117). On the basis of 75 of his own cases, Figley (252) has given a comprehensive description of the roentgenologic features,

seen at the normal site of the aortic arch or slightly below it. It is caused by the dilated left subclavian artery (Figs. 535-537), but this vessel and the aortic arch may occasionally be superimposed in the mediastinal outline. The aortic arch may sometimes have a separate outline, medial to the lateral borderline of the subclavian artery (Figs. 535 and 537).

The appearance of the superior segment of the mediastinal outline on the left side is



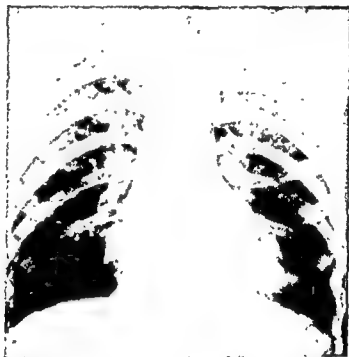

Fig. 536.—Coarctation of the aorta. Boy, aged 6 (K.P. 460131). Mediastinal changes are less marked than in Figure 535. Slight notching of the 4th-6th right ribs and 7th-8th left ribs

with special reference to the anatomy of the mediastinum.

The details of the mediastinal deformation are subject to considerable variations and may be difficult to analyze. This is because the vessels of the mediastinum are visualized only to the extent to which they form an outline against the lung.

In 68 cases, we made a parallel study of the roentgenograms and the angiograms, taken in frontal and lateral projections. The absence of any distinct aortic arch segment is due partly to the narrowness of the arch and partly to its abnormal course. A definite prominence is nevertheless usually

determined by the course and width of the subclavian artery. When this vessel is dilated, as is often the case, the mediastinum is broader than normally. The mediastinum may have a convex, straight, concave, or S-shaped outline, according to the width and course of the vessel in question. However, hypoplasia of the left subclavian artery, demonstrated in angiocardiology and operation in one of our cases, could not be predicted on the basis of the mediastinal picture.

The transition into the descending aorta is often marked by an indentation in the mediastinal outline. Its appearance varies,

the lateral projection. It is not, however, possible to determine the exact length and shape of the stenosis, owing to the displacement of the distal segment of the aortic arch. This is because it is depicted more or less axially in the frontal or oblique projection, even if the segment happens to form an outline against the lung. As a rule the descending aorta can be identified directly lateral to the spinal column, as a faintly bulging outline due to poststenotic dilata-

tion contributes to this shift (Figs. 538 and 539). It should, however, be borne in mind that the same local deviation of the esophagus may occur normally, although it is then less marked. No definite displacement of the esophagus at the level of the dilated left subclavian artery was demonstrated in our series. The mediastinal deformity was not visible in our infants, nor did it appear in a 13-year-old boy with a greatly dilated pulmonary artery associated

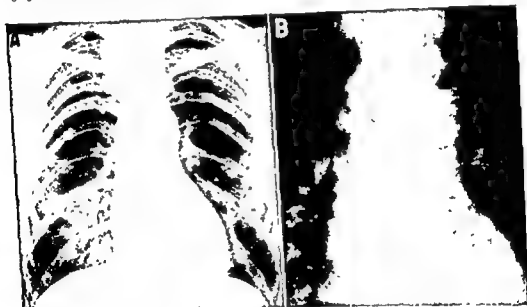

Fig 539.—Coarctation of the aorta. Man, aged 29 (T II 240602). Considerable poststenotic dilatation of descending aorta (arrow in B), slight dilatation of ascending aorta and left subclavian artery, inappreciable enlargement of left ventricle, plentiful notching of ribs

tion of the vessel and a slightly curved course. In one of our cases no such outline of the descending aorta was visible. Angiocardiography showed that the entire vessel was situated anterior to the spinal column, closer to the midline than in other cases.

The interpretation of the mediastinal changes may be facilitated by a study of the course of the esophagus. The indentation made in it by the aortic arch is often lacking or slight. If there is considerable displacement of the stenosed segment, the esophagus sometimes deviates forward and to the right at the level of the carina and the left main bronchus. The poststenotic dilata-

tion of the vessel and a slightly curved course.

The ascending aorta may be of normal width or dilated. The dilatation is most distinct in the supravalvular segment. It may, as illustrated in Figure 535, be considerable and of the same appearance as in valvular or subvalvular aortic stenosis.

Enlargement of the left ventricle is common and occurred in slightly more than half of our cases. In our series, the enlargement was generally moderate. Gross enlargement was present in the infants, in two children with associated patent ductus and a large left to right shunt, in one of them with heart failure as well, and in two ado-





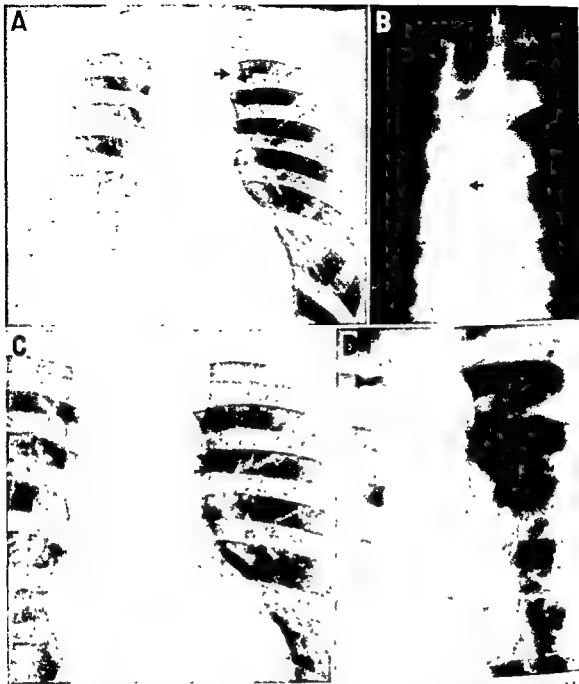

**Fig. 538.**—Coarctation of the aorta. Man, aged 23 (B.S. 30). Considerable poststenotic dilatation of the descending aorta (arrow in C), most distinct in the oblique projection (D). Left subclavian artery (right arrow in A) overlaps the aortic arch (left arrow in A). Typical displacement of the esophagus (arrow in B), dilatation of the ascending aorta, no notching of the ribs

We made roentgenologic examinations of infants with coarctation of the aorta. One of them showed considerable enlargement of the heart during the first day of life. A reduction in size took place during the following days, succeeded by an increase. This course is a normal occurrence (1938a). The left atrium was not enlarged. The initially increased vascularity of the lungs gradually regressed. No mediastinal deformity could be demonstrated. On examination one and three years later, the heart was still enlarged and the left ventricle

formity could be visualized and the ascending aorta was not prominent. The vascularity of the lungs was increased, presumably as a manifestation of pulmonary stasis. At 14 months of age, as well as one year later, the enlargement of the left atrium was still as distinct. A shallow indentation in the mediastinal outline marked the site of the coarctation. In the fourth patient (Fig. 543), who was investigated at 4 months of age, the left atrium was greatly dilated and the left ventricle exhibited considerable enlargement and in-

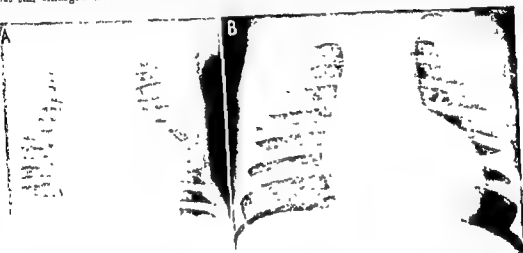

Fig. 541.—Coarctation of the aorta. Girl (C.N. 521030) Shape of heart at A, 1 day, B, 1 year. On latter examination, gross hypertrophy of left ventricle has appeared, which gives the heart the appearance typical of the disease at this age.

exhibited the typical hypertrophy (Fig. 541). The left atrium was dilated. At the last examination, distinct deformity of the aorta was seen. No erosion of the ribs could be demonstrated.

Another patient was examined at 3 weeks of age. A complicating ventricular septal defect and left to right shunt was present. The heart was considerably enlarged, all its chambers being involved, not least the left and right atrium. No mediastinal deformity was displayed and notching of the ribs was not present. Of the remaining two, one was examined for the first time at barely 3 months of age. The heart was moderately enlarged and the left atrium was distinctly dilated (Fig. 542). No mediastinal de-

creased curvature. The same appearance was found in a 1-year-old child (Fig. 545), who was operated on at 18 months of age, owing to heart failure. This typical roentgenologic appearance is important from the prognostic viewpoint, since it implies severe overloading of the left ventricle, which makes it necessary to consider early operation.

We had eight cases in the 1 to 5 year age group. The heart was large in all of them, in six, enlargement could be attributed to dilatation of the left atrium and a large left ventricle (Fig. 544). In an additional case, all chambers of the heart were dilated, the left atrium to the greatest degree (Fig.

lescents with complicating aortic and mitral incompetence, respectively. The change in the shape of the left ventricle was not uniform, and the appearance and position of the apex varied. In some of the cases its outline was definitely curved.

Ever since Roesler (561) and Railsback and Dock (546) pointed out that notching



Fig. 540.—Coarctation of the aorta. Woman, aged 23 (VS 30) Discontinuity of mediastinal outline corresponding to segment at level of the coarctation (upper right arrow). Large impression in the esophagus (left arrow). Contour of the descending aorta is indicated by the lower right arrow

of the ribs appears on the roentgenogram in coarctation of the aorta, such notching has been one of the classic findings in this malformation. Later experience (252) has nevertheless shown that notching of the ribs may occur in other conditions and that it is therefore not specific for coarctation of the aorta. Moreover, this feature can never be demonstrated in small children. It may also be lacking in adults, a fact which does

not necessarily imply that the stenosis is less severe from the functional viewpoint. The notches usually occur bilaterally on the third to eighth ribs; they may be multiple or single and are on the lower margins of the ribs, corresponding to the upper margin of the costal sulcus. In our series, notching of the ribs was found in retrospect as small irregularities in the outline of the ribs in a few patients 2 to 3 years of age, but such irregularities could not be visualized distinctly in these cases before the age of 4 or 5. Unilateral notching of the ribs was not present in any of the cases.

Another characteristic roentgenologic feature has been described by Odman (514). He has pointed out that the tortuous and dilated internal mammary arteries are projected in the lateral view as soft tissue densities behind the sternum. These arteries are not visible as distinctly in children as in adults. In one case we were able to identify them in a 4-year-old child, but they could be seen more frequently only after the age of 10 (see Fig. 549).

Indentations in the esophagus caused by dilated mediastinal vessels belonging to the collateral circulation (226, 306, 587) were seen in only one of our cases.

Some of the variations which occur in the roentgenologic appearance of the heart and the aorta are dependent on the varying age of the patients. This applies in particular to the development of the collateral circulation and to the size of the left atrium and left ventricle.

Few accounts have been given of the roentgenologic appearance in coarctation of the aorta during the first weeks of life. Buchs (118) followed the clinical course and the change in roentgenologic appearance in six cases from the neonatal period until 3 to 5 months of age. He demonstrated, for example, that there is an initial stage of decompensation, with generalized enlargement of the heart and pulmonary stasis. This is followed by regression of the cardiac dilatation, together with a successive increase in the prominence of the ascending aorta and a decrease in the prominence of the pulmonary artery.

545) In several cases the heart volume was increased to more than twice the normal. The enlargement of the left atrium could not be ascribed in any case to coincident mitral valve disease. In one case with associated patent ductus arteriosus and a large left to right shunt, there was reason to assume that the abnormal flow contributed to enlargement of the atrium. In one case the left atrium had decreased distinctly in size within three months after operation for coarctation. Four years later, no enlarge-

present in 24 of them. Moderate enlargement was found in most of the others. Considerable enlargement was present in four patients with associated aortic or mitral incompetence (Fig 547) and with associated patent ductus with a large left to right shunt, with or without heart failure (Fig. 548). In all these complicated cases, the left atrium was considerably enlarged. In 18 cases inappreciable or moderate enlargement was present, and in the remaining 20 cases there was no dilatation of the

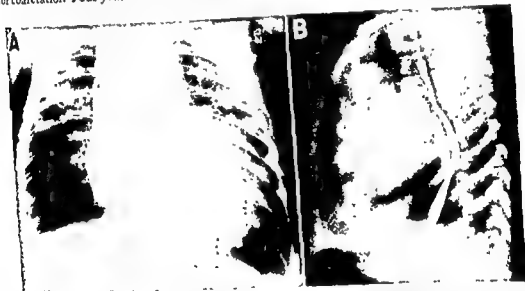

Fig 543.—Coarctation of the aorta. Boy, aged 4 months (A.A. 540310). Considerable increase in heart volume, dilatation of left atrium and ventricle in particular. The great hypertrophy and dilatation of the left ventricle is reflected in marked curvature of the left border, which we have otherwise seen only in atresia of the tricuspid valve. Pronounced pulmonary status. Aorta cannot be evaluated.

ment of the atrium was present and the heart volume was normal. In two other cases no definite regression of left atrial dilatation could be observed one and one-half and three years, respectively, after operation.

Small erosions of the ribs were observed in two 3-year-old children. A typical deformity of the mediastinal outline was not seen before 2 years of age. This sign has only occasionally been observed at an earlier age (476).

The age group 1 to 15 years includes 42 patients. No enlargement of the heart was

atrium. In the case with associated mitral incompetence, the atrial enlargement was unchanged four years after operation. The internal mammary arteries appeared distinctly (Fig 549), and notching of the ribs was observed in slightly less than half of the cases. The mediastinal deformity was, with few exceptions, typical in this group. In one case the coarctation was situated particularly high up (Figs 550a and 550b).

In 35 patients, all over 15 years old, the roentgenologic appearance was characteristic and in agreement with the description of other writers. Definite enlargement of the

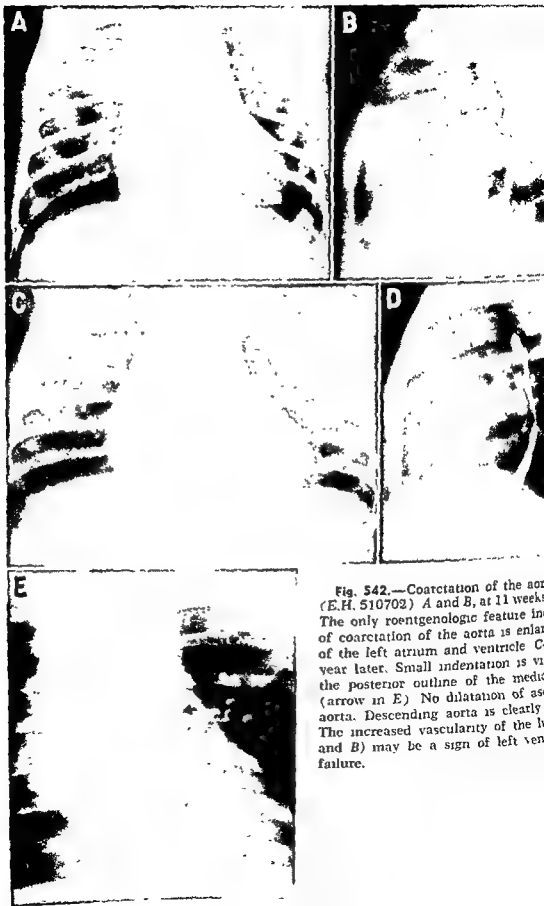

Fig. 542.—Coarctation of the aorta (E.H. 510702) A and B, at 11 weeks. The only roentgenologic feature indicative of coarctation of the aorta is enlargement of the left atrium and ventricle. C, 1 year later. Small indentation is visible on the posterior outline of the mediastinum (arrow in E). No dilatation of ascending aorta. Descending aorta is clearly visible. The increased vascularity of the lungs (A and B) may be a sign of left ventricular failure.

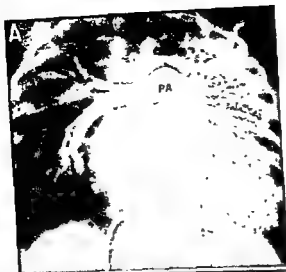

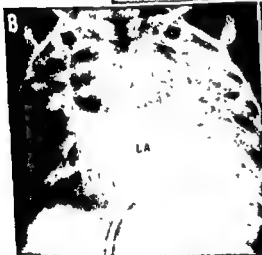

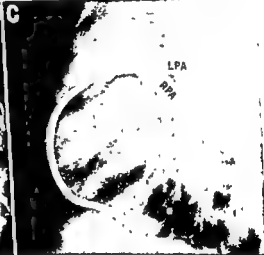

Fig 544b —Same case as in Figure 544a. The enlarged left atrium (B) lifts the right branch of the pulmonary artery but does not markedly displace the secondary branches. In the lateral projection (C), the site of the latter is normal and the right branches run caudally to and in front of the left branches. LA, left atrium, LPA and RPA, secondary branches of left and right pulmonary arteries, PA, pulmonary artery

left atrium was present in one case, and only slight enlargement in 12.

Enlargement of the left atrium is thus a prominent feature in small children with coarctation of the aorta. The typical forward deviation of the esophagus at the level of the coarctation tends to accentuate the impression of atrial enlargement. We were therefore careful to bear this fact in mind

of the left atrium is far less common and less marked in adults than in children. There is no reason to assume that the adults in our series represent a selection of patients who have never exhibited left atrial enlargement. It is, on the contrary, probable that dilatation of the left atrium in children gradually regresses, presumably as an expression of a decrease in the over-

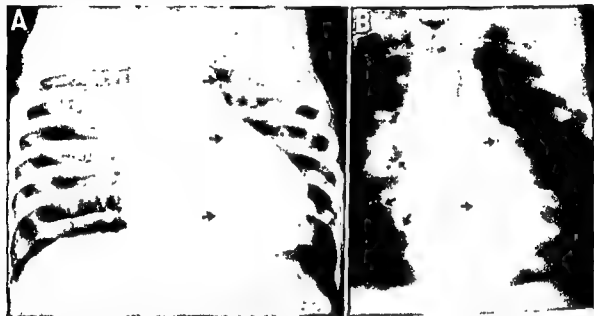

Fig. 544a.—Coarctation of the aorta. Girl, aged 4 (A.O. 480727). The greatly enlarged left atrium overlaps the right and forms part of the right border of the heart (left arrows in B). Esophagus is displaced to the left (lower right arrow in A and upper right arrow in B). Dilated subclavian artery (top arrow in A). Notching of ribs.

in our interpretation. Angiocardiography, performed through the left atrium or the pulmonary artery (Figs. 544 and 546b), nevertheless showed that the atrium was, in fact, enlarged. The enlargement, which was considerable when heart failure was present and unquestionable in the other cases, is presumably an expression of the impeded emptying of the left ventricle, owing to the fact that the collateral circulation is relatively undeveloped at this time. This view is supported by other observations. When the collaterals were sparse but the left atrium was not dilated, a definite communication in the stenosis could be shown on angiocardiography and was confirmed at operation (Fig. 551). Dilatation

loading of the left ventricle by means of improved collateral circulation.

### ELECTROKYMOGRAPHY

Electrokymograms were recorded over the ascending aorta, the aortic arch (left subclavian artery), and the descending aorta in 10 cases. The pulsations of the left atrium were studied in some older children and a few adults.

Pathologic tracings with a sinus-shaped appearance and a delayed upstroke were obtained on recording the aortic pulsations below the stenosis in four cases (Figs. 552-554). Taken over a segment still lower down, the curves were modified by an extra wave in early systole (Figs. 552 and



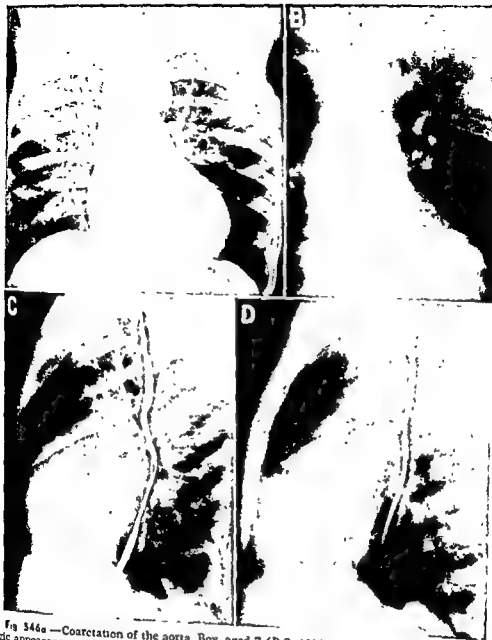

Fig 346a — Coarctation of the aorta. Boy, aged 7 (R & L views).

logic appearance with a  
The marked bul  
The subclavian  
outline (see I in  
B and D, posterior  
aorta and

stasis and dilatation of ascending aorta. C and D, at 19 months. Considerable increase in heart volume, great enlargement of left atrium and forward displacement of the anterior wall of the thorax, marked pulmonary stasis. E and F, one year later (eight months after C and D). Increase in heart volume, precordial bulge, pulmonary stasis, great enlargement of left atrium, vascular





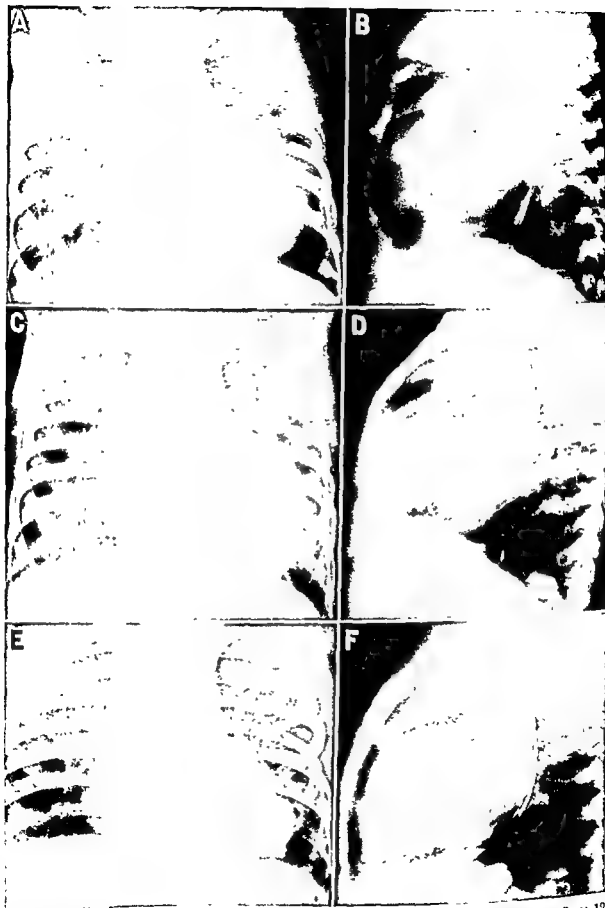

Fig. 545.—Coarctation of the aorta. Boy (K B 501119), see Figure 558. A and B, at 12 months of age. Increase in heart volume, with distinct enlargement of left atrium, pulmonary

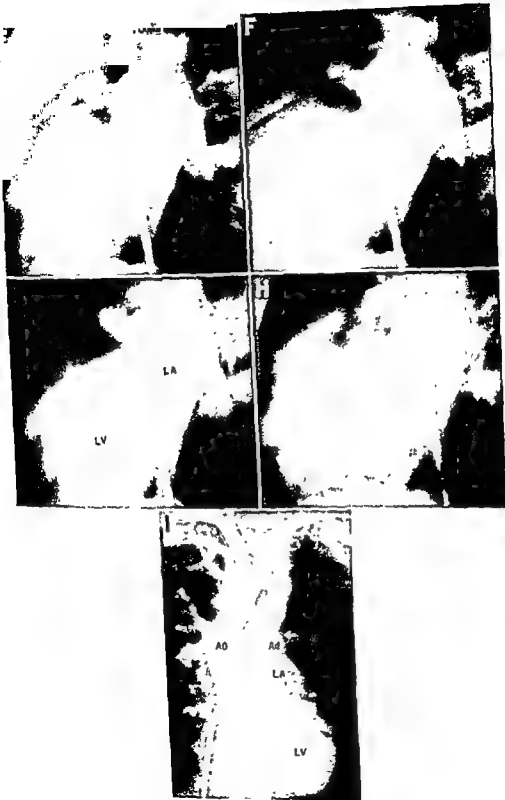

Fig. 546b (cont )



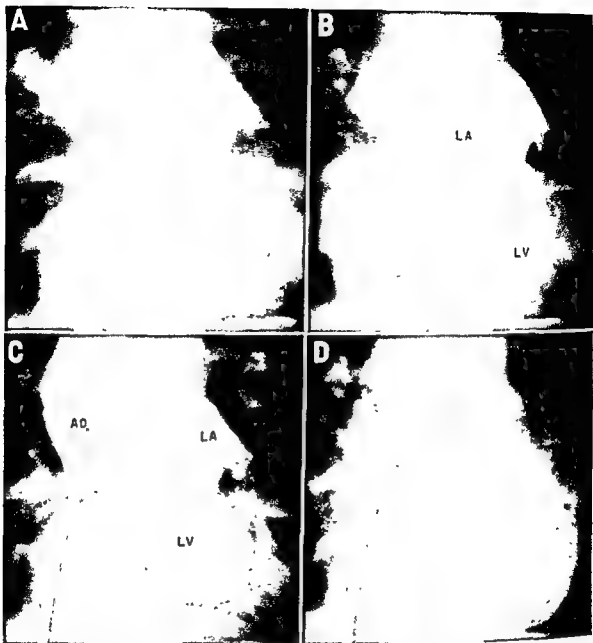

**Fig. 546b.**—Same case as in Figure 546a. Injection of contrast medium into the left atrium, which is large and does not empty to same extent as normally. (H, late ventricular diastole.) Left ventricle has a thick wall and is distinctly dilated. Moderately large quantity of residual blood. (B) Small leakage of contrast medium to right atrium through the foramen ovale. Arrow in I points to the coarctation. No poststenotic dilatation of descending aorta. Ad, descending aorta. AO, ascending aorta and aortic arch, LA, left atrium, LV, left ventricle (continued)

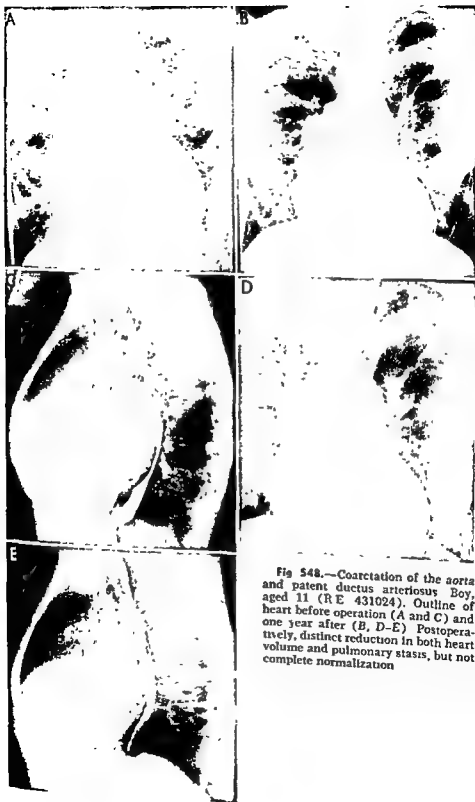

Fig 548.—Coarctation of the aorta and patent ductus arteriosus. Boy, aged 11 (RE 431024). Outline of heart before operation (A and C) and one year after (B, D-E). Postoperatively, distinct reduction in both heart volume and pulmonary stasis, but not complete normalization.



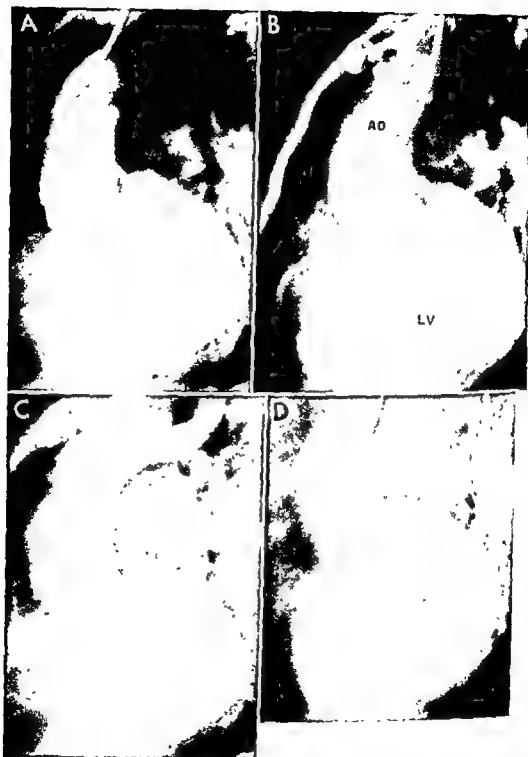

Fig. 547.—Coarctation of the aorta and aortic incompetence. Boy, aged 15 (A.C. 420325). All pictures taken after end of injection. Marked regurgitation from aorta (AO) to left ventricle (LV), which is large.



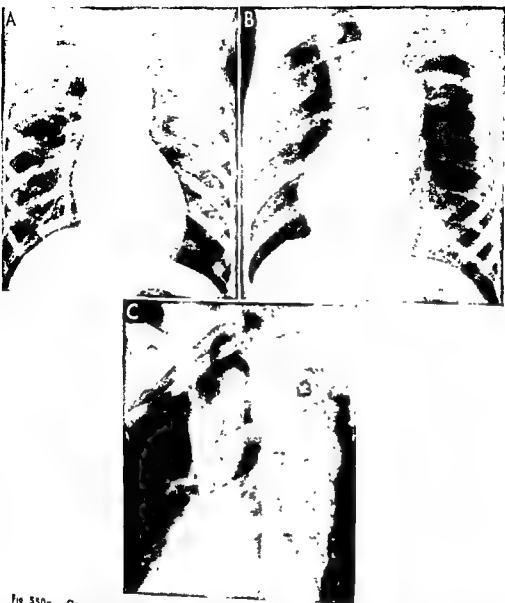

Fig 550a —Coarctation of the aorta. Girl, aged 8 (E S 461008) Fairly high-lying coarctation (arrow in C) with considerable poststenotic dilatation. Typical medial and forward displacement of constricted segment.

553). In two other cases, such alterations were barely discernible. In the others, the configuration was the same in the electrokymograms recorded above and below the stenosis.

Several factors presumably constitute the hemodynamic basis of the alterations in the electrokymograms recorded over the post-stenotic region. They are the altered shape

Fig. 549.—Coarctation of the aorta. Boy, aged 9 (G.V. 440127). The wide, tortuous mammary arteries are outlined on the inner aspect of the anterior thoracic wall (arrows).

of the pulse wave in the stenosis (396), the volume and type of the collateral flow and, possibly, the movements in the aortic wall produced by the impact of the pulse wave on the stenosed segment.

Fluoroscopic observations showed that the pulsations in the descending aorta were usually small. This applied particularly in a comparison with the segment of the aorta and the left subclavian artery above the stenosis. These conditions can be demon-

strated convincingly with roentgenkymography (412, 627). In cases with a fairly wide communication in the stenosis established on angiocardiology and at operation—but also in a few cases with total or subtotal stenosis—the pulsations were, however, demonstrated to have the same large amplitude on each side of the stenosis.

In the tracings of the ascending aorta and the aortic arch, the dicrotic wave was small in several cases. In the former curves, the incisura was low down on the descending limb (Fig. 553), presumably as an expression of the increased pulse amplitude in the prestenotic portion of the aorta. An electrokymogram with the same appearance was obtained in one case with associated incompetence of the aorta (Fig. 555).

The left atrial tracings were normal. In one case with coincident mitral valve disease, it was possible to rule out electrokymographically that it was due to stenosis. On the other hand, it was not possible to establish the existence of mitral incompetence, which was strongly indicated by the clinical findings (Fig. 556).

In coarctation of the aorta with a fetal type of circulation, the pulmonary artery tracing had the appearance characteristic of pulmonary hypertension (Fig. 557). The aortic electrokymograms were, on the contrary, normal.

### CARDIAC CATHETERIZATION

The diagnosis of coarctation of the aorta is made on the basis of the physical findings. Consequently, cardiac catheterization may appear to be superfluous. We nevertheless made this examination in all but 10 of our cases, on the following indications: (1) To ascertain whether there was any complicating intracardiac malformation in clinically atypical cases. (2) To determine the pulmonary artery and pulmonary capillary venous pressures in cases with signs or symptoms of left ventricular failure. (3) In order to perform angiocardiology with injection into the pulmonary artery, this was the main indication for catheterization of the right side of the heart.

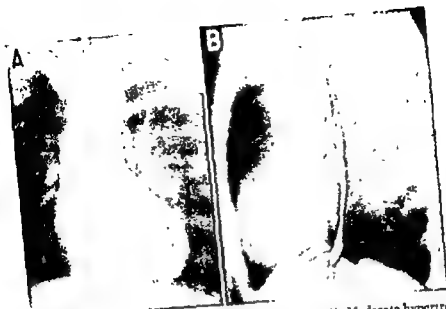

FIGURE 45(228). Moderate hypertrophy of left  
ventricle, dilatation of the aorta, no demon-  
stration in the stenosis.







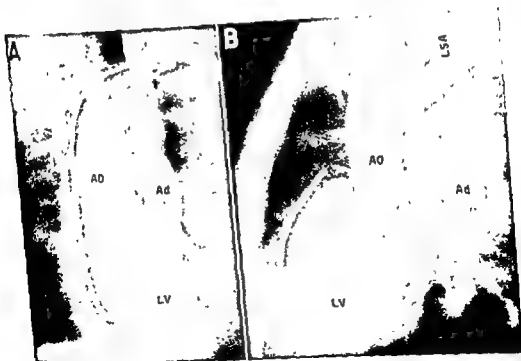

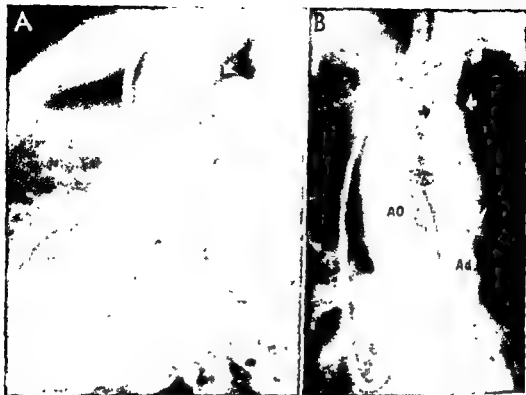

**Fig. 550b.**—Same case as in Figure 550a. The coarctation (arrows) lies directly below the origin of the left subclavian artery. Moderately well-developed collateral circulation. Contrast medium injected into pulmonary artery Ad, descending aorta; AO, ascending aorta

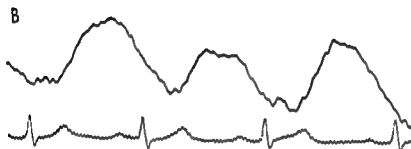

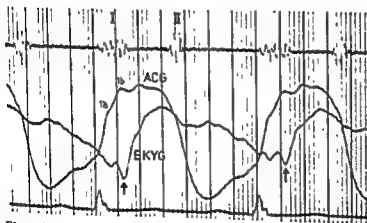

Fig 355.—Electrocardiogram showing aortic incompetence. EKG, electrocardiogram; ACG, aortic catheterization; EKG, electrocardiogram.



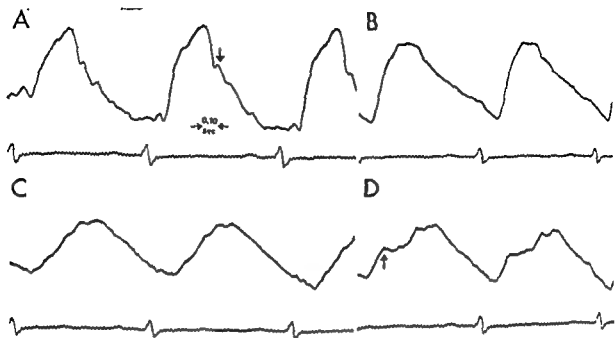

**Fig. 552.**—Electrokymograms in coarctation of the aorta. Man, aged 24 (S.J. 270125). Time marking, 0.10 sec between thick lines. *A*, ascending aorta. Onset of upstroke at normal time. Dicrotic wave small (arrow). *B*, aortic arch. Suggested reduction of dicrotic wave. Onset of upstroke, 0.14 sec after Q wave. *C*, descending aorta directly below the stenosis. Curve is sinus-shaped. Incisura and dicrotic wave are obliterated. Onset of upstroke, 0.18 sec after Q wave, still farther down. As in *C*, but modified by a positive wave (arrow) with onset 0.15 sec after Q wave.



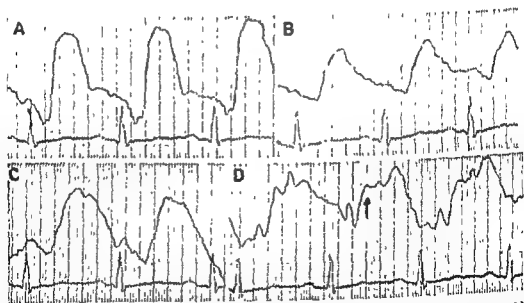

**Fig. 553.**—Electrokymograms in coarctation of the aorta. Girl, aged 17 (B.T. 370611). *A*, ascending aorta. Incisura far down and dicrotic wave small. Onset of upstroke at normal time. *B*, aortic arch (left subclavian artery). Incisura and dicrotic wave lacking in prominence. *C*, descending aorta directly below the stenosis. Onset of upstroke is late—0.21 sec after Q wave. Summit of curve is displaced toward diastole. Tendency to a sinus shape. *D*, still farther down. Positive wave (arrow) with a high gradient in first part of upstroke. Irregular small deflections are superimposed on the curve before the crest is reached in late diastole.

Fig 554

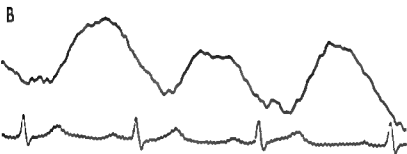

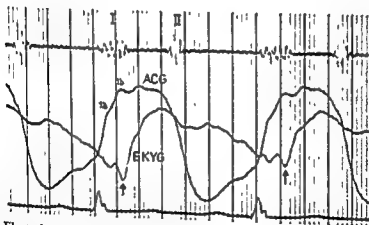

Fig 555.—Electrokymogram of ascending aorta in a boy with aortic incompetence. Boy, age 12. Electrocardiogram at normal tension. ACG, apex cardiogram. EKG, electrocardiogram.

of the aorta and associated  
Onset of upstroke in aortic  
wave I, 1st sound, II, 2nd  
tricuspid valve, 1b, opening of



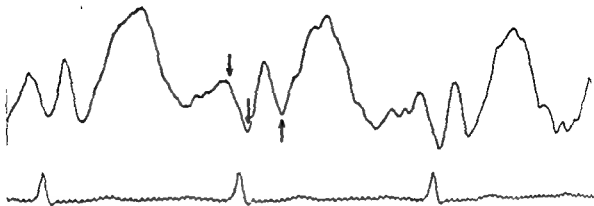

**Fig. 556.**—Left atrial electrokymogram in coarctation of the aorta with associated mitral incompetence. Girl, aged 9 (M.L. 431114). Atrial systole (between left-hand arrows) is not prolonged—0.08 sec. Upstroke, corresponding to the filling phase in systole (right arrow), is at the normal time—0.18 sec after Q wave. Tracing has the normal appearance.



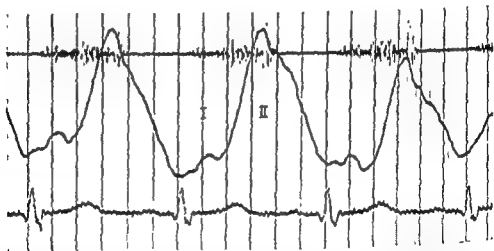

**Fig. 557.**—Electrocardiogram of pulmonary artery in coarctation of the aorta with fetal type of circulation. Boy, aged 12 (L.A. 420531). PCG over pulmonary area. Onset of upstroke late—0.17 sec after Q wave; slope continuous to the summit, at the end of systole. Incisura and diastolic wave poorly defined and lie high up on the descending limb. They are synchronous with the 2nd pulmonary sound. I, 1st sound; II, 2nd sound.

In coarctation of the aorta, complicating malformations are usually localized to the left side of the heart, and particularly to the aortic orifice. No information is therefore given by catheterization of the right side of the heart.

Mild pulmonary hypertension with a mean pulmonary artery pressure between 20 and 30 mm Hg occurred fairly often. Any more marked rise in pressure (mean pressure between 40 and 90 mm Hg) was observed only in patients with associated malformations, such as a wide patent ductus and mitral or aortic valve lesions. In seven cases in which coarctation was present as an isolated malformation, the PCV pressure was slightly raised (12 to 16 mm Hg at rest). All these patients had distinct enlargement of the left atrium.

A patent ductus arteriosus is often present in combination with coarctation of the aorta. However, as a rule it is so narrow that it lacks any functional importance. A left to right shunt could be demonstrated in only 17 of our 22 cases in which the ductus was found to be patent at operation. Only in three cases was the difference between the oxygen content of the right ventricle and the pulmonary artery more than 1 volume per cent.

### ANGIOCARDIOGRAPHY

In view of the indications for operation, angiographic examination in coarctation of the aorta has been regarded in some quarters as unnecessary. In Sweden, it is performed routinely, since the surgeons wish to obtain exact information about the anatomy of the stenosis before operation. It is of paramount importance to diagnose the low-lying, possibly multiple stenoses, as well as the elongated type of coarctation or atresia, in which a graft is required at operation.

A detailed account of the roentgenologic anatomy in coarctation of the aorta has been given by Jonsson, Brodén, and Karnell (370). Their series consisted of 36 patients, all over 6 years old and all examined by thoracic aortography. On the basis of

this material, they illustrated the different anatomic variants and also suggested the following classification for an appraisal of the cases from the surgical viewpoint:

- Group I: Distal part of the arch fairly long and wide
- Group II: Distal part of the arch fairly long but narrow
- Group III: Distal part of the arch short
- Group IV: Distal part of the arch entirely without a lumen—atresia

This classification is also fully applicable in younger children.

The results of angiocardiology depend greatly on sufficient density of the contrast medium in the aorta.

When *intravenous injection* is used, the density is not infrequently unsatisfactory, owing to dilution of the contrast medium during passage of the aorta (574, 585).

Acceptable results which are not, however, invariably satisfactory can be anticipated with *injection into the main trunk of the pulmonary artery or the right ventricle* (Fig 551). Using this method, we were able to obtain detailed information about the appearance of the stenosis and the collateral circulation in 26 of 43 children. Satisfactory depiction of the anatomy of the aorta but somewhat incomplete information regarding the extent of the collaterals were obtained in 10 cases. In the remaining seven cases, the angiocardigrams were of poorer quality, so that the collateral vessels and the deformity at the site of coarctation were to some extent incompletely outlined.

Some of the unsuccessful cases were among the first in our series to be examined, at a time when the technique was not yet fully developed to give adequate information. The others consisted partly of cases with considerable dilatation of the left atrium, in combination with left ventricular strain or patent ductus arteriosus with a left to right shunt. In three patients, all adolescents, dilution of the contrast medium on passage through the pulmonary circuit was presumably responsible for unsatisfactory opacification of the aorta, despite absence of any noteworthy atrial en-

largement or stasis. It is probable that such conditions are more generally applicable in examination of adults.

In *thoracic aortography*, the anatomy of the isthmus region can be seen in all its details, the collateral circulation can be visualized, and the course of filling of the descending aorta can be followed. Various techniques have been reviewed and illustrated by Jonsson (368). In 28 examinations we used the technique devised by Jönsson *et al* (370), consisting of introduction of a Cournand or Lehman catheter into the ascending aorta after exposure of the radial artery. It has been recommended that the tip of the catheter be placed in the middle segment of the ascending aorta. We have often preferred to allow the injection to start in its lower part, but at a safe distance from the coronary orifices. This is because the relatively fine caliber of the catheters (no 4-7) used in children makes it necessary to increase the pressure of injection. Consequently, the tip of the catheter may recoil appreciably during the injection, with a resulting risk of an overdose of the contrast medium to the cerebral vessels if the distance from the vessels of the neck is not sufficiently great.

As stated on page 124, we subsequently modified the technique and made the injections through catheters with lateral holes and a sealed tip. As a rule, the contrast medium was then deposited in the lower part of the ascending aorta. We performed thoracic aortography mainly in adults and adolescents and less often in children. The youngest child to be investigated with this method was 18 months of age (Fig. 558).

In some cases a polyethylene catheter was introduced percutaneously into the radial artery according to Seldinger's method (588) and the tip of the catheter placed in the ascending aorta. Catheters of this material are not at present as stiff as Cournand or Lehman catheters, it is therefore necessary to use a somewhat lower pressure of injection in view of the greater risk of troublesome recoiling.

In one case the contrast medium was in-

jected into the left atrium after the catheter introduced into the saphenous vein had been passed through a patent foramen ovale. The result was satisfactory. A very diluted flow of contrast medium into the pulmonary artery by means of a leak through the foramen ovale caused no essential difficulties in the interpretation.

Retrograde brachial aortography was performed in two infants and one small child (Fig. 559). This method has been described by Castellanos and Pereiras (148, 149), and its value has been confirmed by many authors (3, 123, 379, among others). One of our infants examined with this technique represented coarctation of the aorta with a fetal direction of the circulation (see p. 640, Fig. 583).

Experience from 75 angiocardigraphic examinations on 71 patients showed that the orifice could only exceptionally be visualized by means of passage of a contrast-filled jet through it (Figs. 560 and 561). In the large majority of cases, the maximal stenosis involved a short segment and had the appearance of a membrane. Specimens from the stenosed segment taken at operation and autopsy in three cases are shown in Figures 563-565. In most of the cases the aortic arch was curved downward, owing to the typical displacement of its distal segment. As a rule, the middle segment of the arch was narrower than normally and of the same width as the dilated left subclavian artery. The middle segment was wider in cases with a distinct communication in the stenosis (Figs. 551 and 561). The distance from the left subclavian artery to the systemic arteries on the right side was strikingly short. In one case the coarctation was situated in the aortic arch proximal to the left subclavian artery (Fig. 562). The latter probably served as a collateral via the left carotid artery.

Filling of the descending aorta took place slowly. In approximately half of the cases, the contrast medium was observed in the descending aorta before opacification of the collaterals, indicating the presence of a communication in the stenosis. In the remainder, the descending aorta



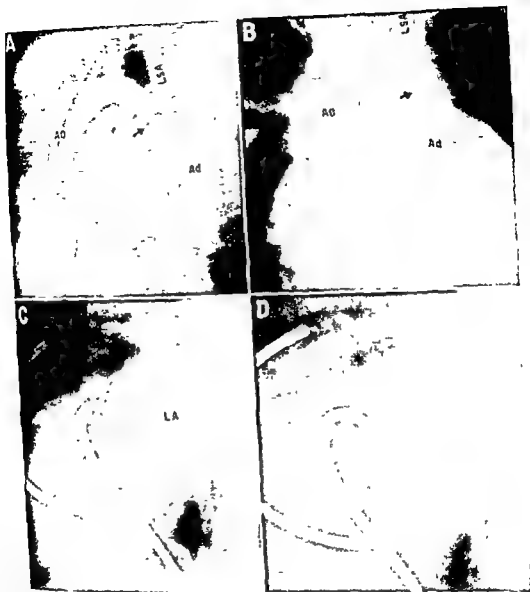

Fig 53A—Contrast of the aorta. B, and C, 10 months (K.P. 501110). A and B, thoracic aorta; C, early ventricular systole, immediately after the R wave in the ECG; D, late ventricular systole (picture slightly enlarged). Ad, descending aorta; AO, ascending aorta and aortic arch; LA, left atrium; LSA, left subclavian artery.



was not filled until after the collaterals had been visualized. Local poststenotic dilatation was generally less conspicuous in children under 7 years of age than in older children and adults. The degree of dilatation varied considerably (Figs 550, 551, 560 and 566-570). Caudal to this segment, the descending aorta was strikingly narrow in many cases.

With few exceptions, the collateral circulation was sparsely developed in children

In our series, they were far less extensive in children (Fig. 566) than in the majority of adults, in whom these vascular trunks and the mammary arteries formed a predominant part of the collateral circulation (Fig. 572).

The ascending aorta was dilated in more than half of our cases. The dilatation was most apparent in the segment above the aortic bulb. It was not especially marked in four patients with incompetence of the

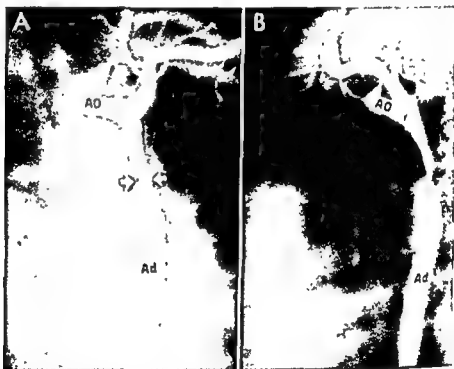

Fig. 559.—Coarctation of the aorta. Boy, aged 1 month (B.E. 560801). Contrast medium injected into brachial artery through catheter inserted in this vessel. The coarctation (arrows), about 2 cm caudal to origin of left subclavian artery, has a lumen about 1 mm wide. Poststenotic dilatation of descending aorta (Ad). AO, aortic arch.

under 7 years of age. Scapular anastomoses and the meshwork of vessels at the superior aperture of the thorax, corresponding mainly to cervical collaterals, could be demonstrated in most of the cases but were not as extensive as in older children and adults. The internal mammary arteries exhibited only moderate dilatation and slightly increased tortuosity. Jonsson *et al* (370) have described collateral arterial trunks connecting the intercostal arteries given off by the costocervical trunk and the superior part of the aorta (Fig. 571).

aortic cusps or in a patient with associated aortic valvular stenosis (see Fig. 609, p 668, Aortic Stenosis). In one case with complicating mitral incompetence, the ascending aorta was not dilated, but was possibly somewhat narrow (Fig. 573).

Three sinuses of Valsalva were visible in all but one of the patients, in whom only two sinuses could be identified with certainty (Fig. 574).

A patent ductus arteriosus of small caliber was found in 22 cases at operation for stenosis of the isthmus. It had been demon-



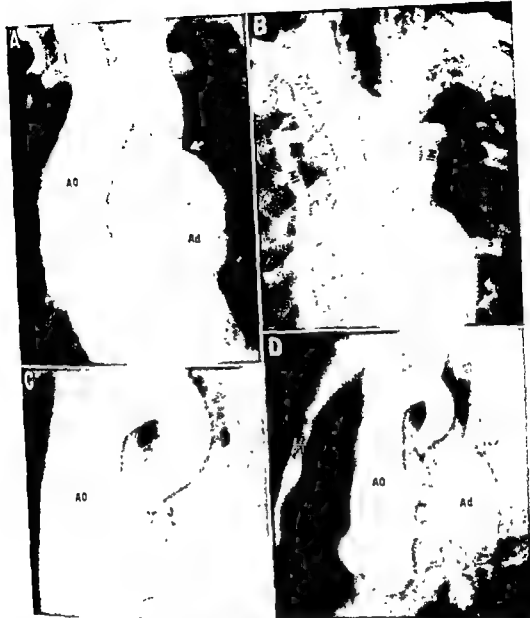

Fig 360 —Coarctation of the aorta (type 1) Man, aged 29 (T B 240602) Membranous stricture with an aneurysm of typical d  
 larly dot  
 mamma  
 aorta, J, jcs, Ad, internal mammary arteries

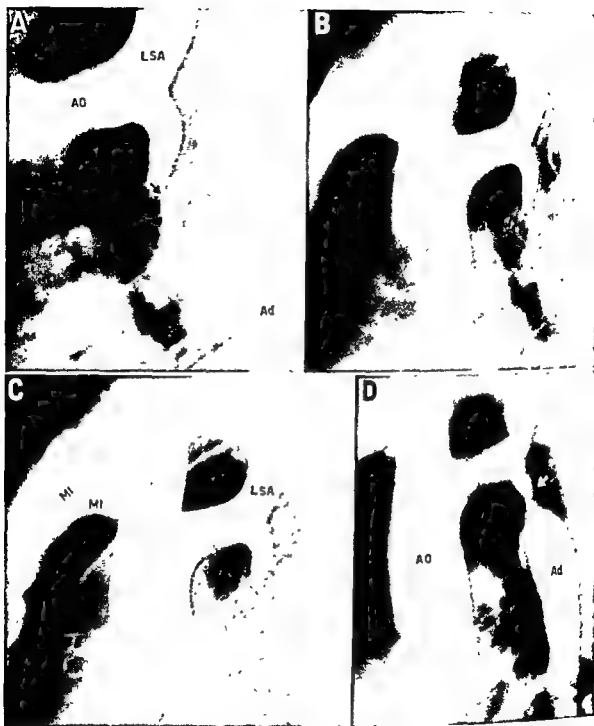

Fig. 561.—Coarctation of the aorta (type II). Man, aged 31 (R.A. 210114) A-C, before operation. Stricture, almost 1 cm long, has dilatation. Left subclavian artery on. Narrow prestenotic segment is no longer displaced forward (arrow). Considerable reduction in collateral circulation despite relatively narrow anastomosis. Ad, descending aorta, AO, ascending aorta and aortic arch; LSA, left subclavian artery, MI, internal mammary arteries.



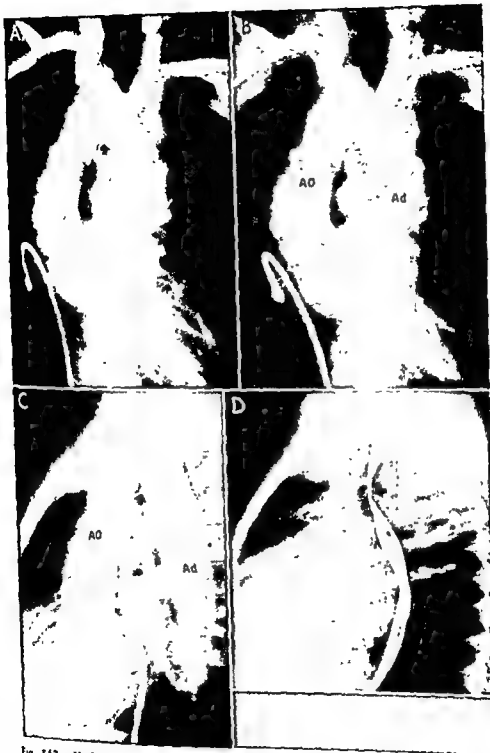

Fig 562 —High-lying coarctation of the aorta. Catheter in the aorta.



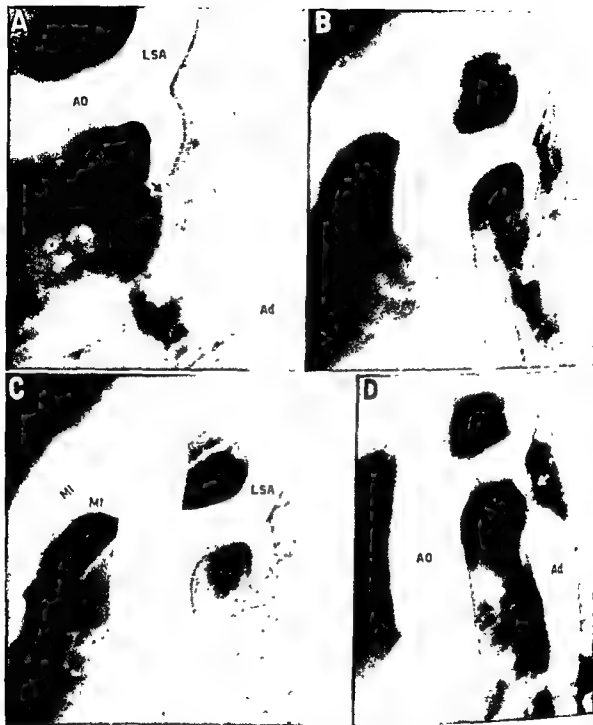

Fig. 561.— A-C, before operation. D, after operation. A, aortic arch, 1 cm long, has relatively narrow anastomosis. Ad, descending aorta, AO, ascending aorta and aortic arch, LSA, left subclavian artery, MI, internal mammary arteries.

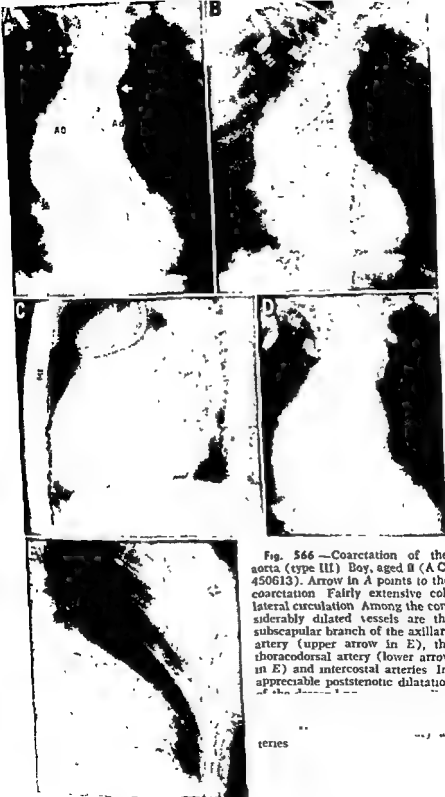

Fig. 566 —Coarctation of the aorta (type III) Boy, aged 11 (A.C. 450613). Arrow in A points to the coarctation. Fairly extensive collateral circulation. Among the considerably dilated vessels are the subscapular branch of the axillary artery (upper arrow in E), the thoracodorsal artery (lower arrow in E) and intercostal arteries. Inappreciable poststenotic dilatation of the descending aorta.

series



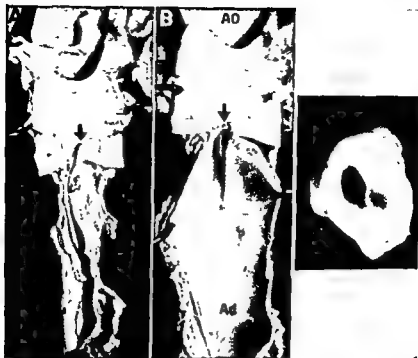

**Fig. 563 (left).**—Membranous coarctation of aorta with central orifice about 1 mm wide. Child, aged 1 month. Arrow points to the orifice. No poststenotic dilatation of the descending aorta. *Ad*, descending aorta, *AO*, aortic arch.

**Fig. 564 (right).**—Membranous coarctation of aorta with large eccentric orifice.



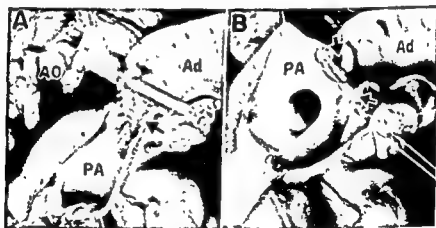

**Fig. 565.**—Coarctation of the aorta slightly over 1 cm long, with central orifice 2 mm in diameter. Upper arrow in *B* points to orifice. In *A*, probe is in the coarctation. Arrow in *A* and lower arrow in *B* point to a short patent ductus, about 1 mm wide. *Ad*, descending aorta, *AO*, aortic arch, *PA*, pulmonary artery.

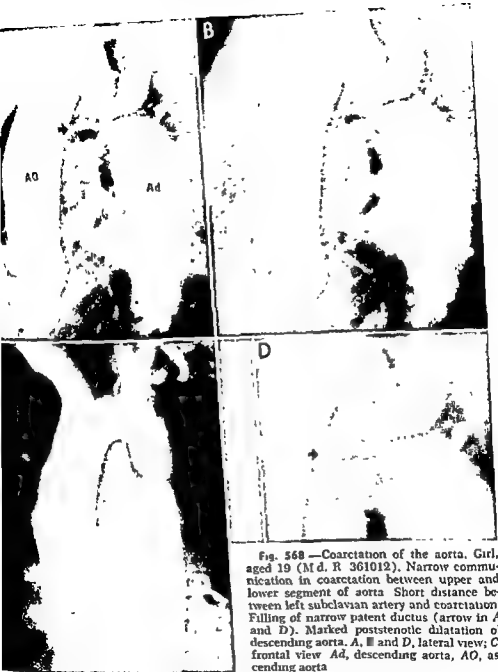

Fig. 568 — Coarctation of the aorta. Girl, aged 19 (M.d. R 361012). Narrow communication in coarctation between upper and lower segment of aorta. Short distance between left subclavian artery and coarctation. Filling of narrow patent ductus (arrow in A and D). Marked poststenotic dilatation of descending aorta. A, B and D, lateral view; C, frontal view. Ad, descending aorta, AO, ascending aorta.



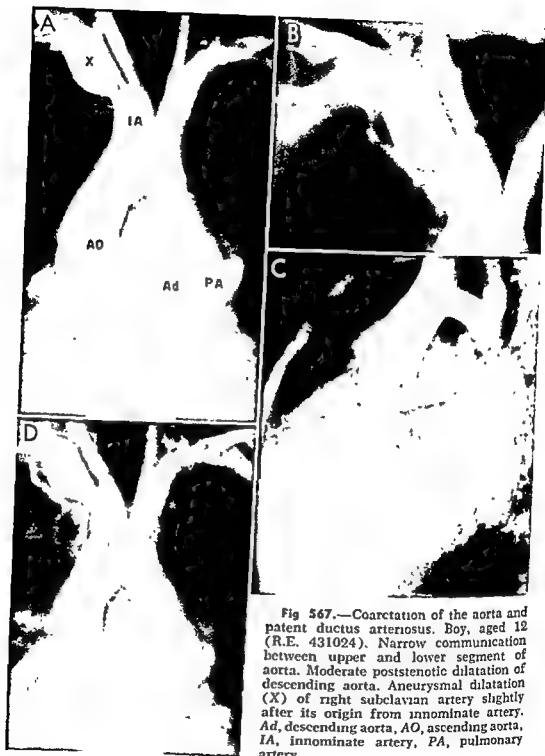

Fig 567.—Coarctation of the aorta and patent ductus arteriosus. Boy, aged 12 (R.E. 431024). Narrow communication between upper and lower segment of aorta. Moderate poststenotic dilatation of descending aorta. Aneurysmal dilatation (X) of right subclavian artery slightly after its origin from innominate artery. Ad, descending aorta, AO, ascending aorta, IA, innominate artery, PA, pulmonary artery.

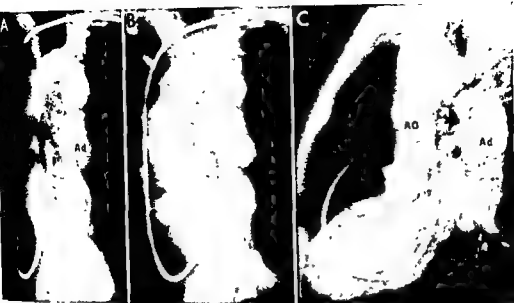

Fig 570 —Coarctation of the aorta, Boy, aged 9 (B E 451228) Contrast medium injected into main trunk of pulmonary artery. Narrow communication between two segments of aorta. Fairly marked poststenotic dilatation of descending aorta. Ad, descending aorta; AO, ascending aorta.



Fig 571 —Coarctation of the aorta. Girl, aged 14 (C M. 421022) Fairly well-developed collateral circuit. Arrows point to collateral arterial trunks.



Fig. 369.—Coarctation of the aorta. Male aged 19 (S.E.P. 350521). Typical forward and medial displacement of constricted segment (arrows). Fairly pronounced post-stenotic dilatation of descending aorta (Ad). Lumen of coarctation (arrow in A) about mm in diameter AO, ascending aorta.



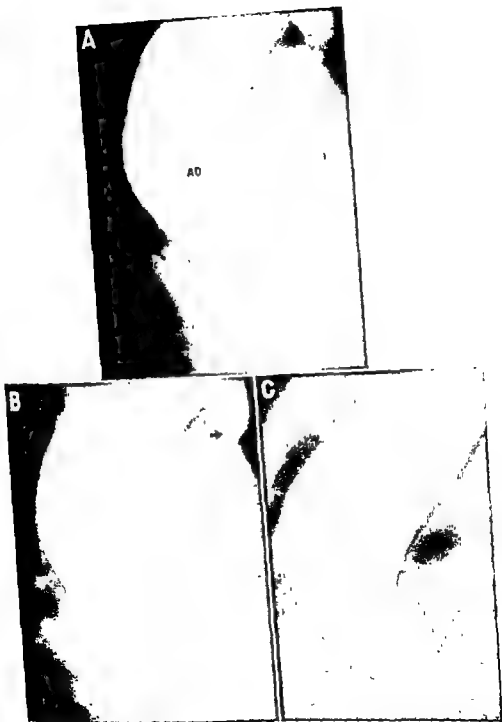

Fig 574 —Coarctation of the aorta. Boy, aged 4 (L P 490212) Arrow in B points to the coarctation. Only two sinuses of Valsalva are visible. A and B, frontal projection. A, diastole, B, systole. AO, aorta.



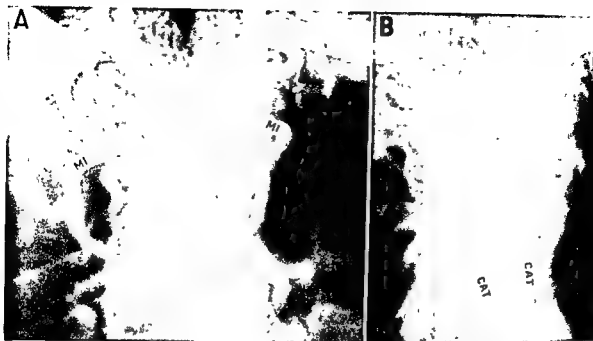

Fig. 572.—Coarctation of the aorta. Man, aged 26 (K.M. 270313). Extensive collateral circulation; dilated collateral arterial trunks CAT, collateral arterial trunks, MI, internal mammary arteries



Fig. 573.—Coarctation of the aorta. Girl, aged 11 (M.L. 431114). Ascending aorta is narrow, no poststenotic dilatation of descending aorta, which is displaced dorsally by the enlarged left subclavian artery. The stenotic segment is labeled AD, the dilated segment is labeled Ad.

tated into the left ventricle (Fig. 576). A similar but extremely small leakage of contrast medium was seen in two other cases, but aortic incompetence could not be established clinically.

Figure 577 presents both an intercostal aneurysm below the coarctation observed preoperatively and an aneurysm due to rupture of a suture, both of them were identified on thoracic aortography.

In one case, an incidental finding on angiocardiology was an intracardiac de-

#### B. COARCTATION OF THE AORTA WITH FETAL TYPE OF CIRCULATION THROUGH THE PATENT DUCTUS

This malformation consists of marked coarctation proximal to a wide patent ductus and poorly developed collateral circulation. When there is total aplasia of the aortic arch in combination with an extremely wide ductus, the systemic circulation is divided into two separate circuits. The upper part of the body receives blood

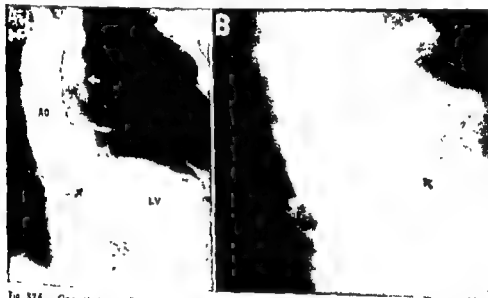

Fig. 576 - Coarctation of the aorta.

Wh  
bon  
in

formity interpreted as herniation of the ventricular septum (Fig. 64, p. 63).

Very mild coarctation of the aorta with no clinical manifestations was detected incidentally on angiocardiology in one case of atrial septal defect, in one of mitral incompetence, and in one of interatrial communication through the coronary sinus (Fig. 445, p. 487). The constriction produced inappreciable deformity of the lumen and caused no displacement of the vessel. In one case the coarctation was situated in the abdominal aorta, at the origin of the superior mesenteric and renal arteries.

from the left ventricle, whereas the lower part is supplied by the right ventricle.

A malformation of this nature is compatible with practically normal circulation during fetal life. At birth, a sudden, dramatic change occurs. The right ventricle must then supply the pulmonary circulation and, in addition, the descending aorta. The level of the systemic pressure must be maintained by the pulmonary artery. When respiration starts, the resistance in the pulmonary circulation falls. Even if it does not fall as much as normally, the pulmonary flow must be very large to raise the pressure to the level of the systemic pressure. More-

strated on angiocardiographic examination in only four of them (Figs. 567 and 568). This is in agreement with the observations of Jönsson *et al.* (370) that when the ductus is narrow and the shunt small, dem-

passed into the pulmonary vessels although the ductus could not be visualized.

In one case a patent ductus was depicted by injecting the contrast medium into it, this resulted in simultaneous depiction of

Fig. 575.—Coarctation of the aorta and patent ductus arteriosus. Girl, aged 3 (A.J. 530401). Injection of contrast medium into patent ductus, which lies directly below the subtotal coarctation. Left to right shunt through ductus. AO, ascending aorta PA, pulmonary artery.

onstration of the ductus is hampered by overlapping collaterals. In many of the aforementioned cases, the contrast medium was injected into the pulmonary artery, which further decreased the possibilities of depicting the ductus. In an additional few of our cases, the contrast medium

the lower border of the coarctation (Fig. 575).

In two cases, there were clinical grounds for suspecting associated aortic incompetence, it was confirmed by thoracic aortography. The contrast medium passed from the aorta through the orifice and regurgitated

over, the arterial oxygen saturation is low in the lower part of the body. Thus, a highly pathologic circulation is started abruptly and places an enormous load on the heart, mainly on the right ventricle. The blood flow through the left ventricle is also increased in proportion to the increase in the pulmonary flow, but this is insignificant in comparison with the overloading of the right ventricle. Such patients die during the first days of life, presenting a picture of right ventricular failure. If the resistance in the pulmonary vascular bed remains high postnatally, the pulmonary flow is small. The stroke volume of the left ventricle will be small, but sufficient to maintain a normal pressure and flow in the upper part of the body, including the coronary circulation. The stroke volume of the right ventricle will also be small. The load on the heart thus decreases, but the arterial oxygen saturation in the lower part of the body falls concurrently. In such circumstances, very high resistance in the pulmonary vascular bed plays an essential role in regulating the circulation under these exceptional pathologic conditions. Cardiac catheterization has never been performed on such newborn patients. Consequently, the hemodynamic course outlined here is theoretical only, but it is in agreement with the clinical features and the findings at autopsy.

Calodney and Carson (129) made a comprehensive study of coarctation of the aorta in early infancy. They found that individuals with a wide ductus have the greatest degree of right-sided dilatation and that "they may survive for several days." They also stated "Those patients with the greatest hypertension"

severe intracardiac malformations which are so often present in these cases (650). This observation does not agree with our experience. Our series comprises four essentially uncomplicated cases and three with intracardiac malformations. The clinical features differed in the two groups. Three of the infants in the first group died during the neonatal period, they presented a picture of right ventricular failure. They were not examined at the cardiologic clinic, but were admitted to the general pediatric department. Autopsy was performed, but the specimens were not kept. The course in these three cases was as follows.

Boy (GL 520927)—Birth weight was 3,700 Gm. Since his first day of life, his mother had noticed that he tired easily and turned gray when he was at the breast. Respiration had always been rapid. At 13 days of age he suddenly became unconscious, he was admitted to hospital in a moribund condition and died 10 hours later. He had an ashen-gray color with marked cyanosis of the lips, considerable edema, and marked dyspnea. Both the radial and the femoral artery pulse were impalpable. The cardiac findings were characterized by a faint systolic murmur and a greatly accentuated second sound over the pulmonary area. A few râles were audible over the lungs. The liver was enlarged. The ECG showed pronounced right axis deviation, only the standard leads were recorded. Autopsy revealed severe coarctation proximal to a patent ductus arteriosus which continued directly into the descending aorta. No intracardiac malformations were present.

Boy (TE 521107)—Birth weight was 3,410 Gm. At the age of 6 days he suddenly became cyanotic and dyspneic. When admitted to the pediatric department he was found to have marked dyspnea, slight generalized cyanosis and slight scrotal edema. A harsh systolic murmur was heard, but no accentuation of the heart sounds. The veins were dilated. The femoral pulse could not be palpated. The liver was enlarged. Nothing abnormal was heard on auscultation of the lungs. He died two hours later. Autopsy showed enlargement of the right ventricle and severe coarctation proximal to a patent ductus arteriosus which continued directly into the descending aorta.

A

II

Girl (GL 540314)—At 1 day of age, she was admitted to the surgical clinic because of atresia of the esophagus, for which she underwent operation. During the first few days

and (3) they had the highest blood pressure. The cases described by Bahn et al (33) belonged to this type.

The early death has been ascribed to the





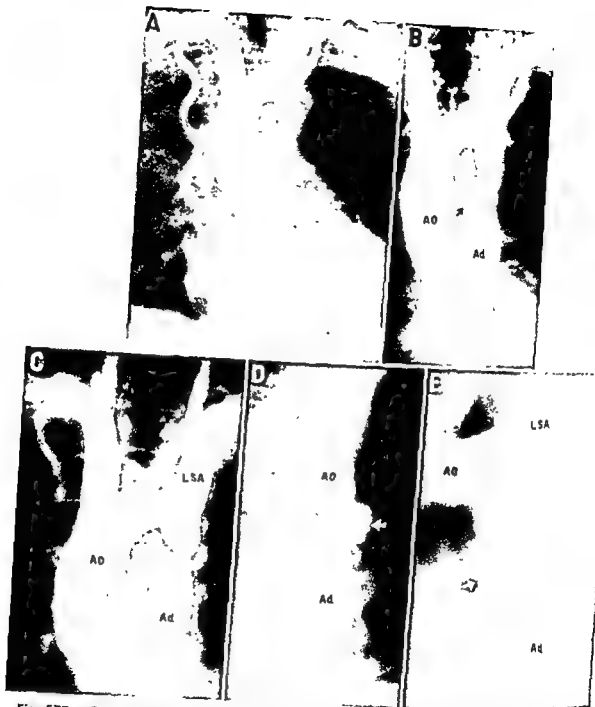

**Fig. 577.**—Coarctation of the aorta (type I) Girl, aged 16 (B.T. 370611) A and B, before operation Extensive collateral circulation, slight poststenotic dilatation of descending aorta, aneurysmal dilatation of an intercostal artery immediately below the coarctation (arrow in B), verified at operation. C-E, after operation. A slight constriction at the level of the anastomosis Small postoperative aneurysm at the level of the suture line on the anterior aspect of the vessel (arrow in D and E). C and D, frontal projection, E, lateral projection Ad, descending aorta, AO, ascending aorta and aortic arch, LSA, left subclavian artery

over, the arterial oxygen saturation is low in the lower part of the body. Thus, a highly pathologic circulation is started abruptly and places an enormous load on the heart, mainly on the right ventricle. The blood flow through the left ventricle is also increased in proportion to the increase in the pulmonary flow, but this is insignificant in comparison with the overloading of the right ventricle. Such patients die during the first days of life, presenting a picture of right ventricular failure. If the resistance in the pulmonary vascular bed remains high postnatally, the pulmonary flow is small. The stroke volume of the left ventricle will be small, but sufficient to maintain a normal pressure and flow in the upper part of the body, including the coronary circulation. The stroke volume of the right ventricle will also be small. The load on the heart thus decreases, but the arterial oxygen saturation in the lower part of the body falls concurrently. In such circumstances, very high resistance in the pulmonary circulation should be most advantageous for the heart. It must be assumed that a mechanism exists which maintains

pathologic conditions. Cardiac catheterization has never been performed on such newborn patients. Consequently, the hemodynamic course outlined here is theoretical only, but it is in agreement with the clinical features and the findings at autopsy.

Calodney and Carson (129) made a comprehensive study of coarctation of the aorta in early infancy. They found that individuals with a wide ductus have the greatest degree of right-sided dilatation and that they may survive for several days. They also stated "Those patients with the great-

severe intracardiac malformations which are so often present in these cases (650). This observation does not agree with our experience. Our series comprises four essentially uncomplicated cases and three with intracardiac malformations. The clinical features differed in the two groups. Three of the infants in the first group died during the neonatal period, they presented a picture of right ventricular failure. They were not examined at the cardiologic clinic, but were admitted to the general pediatric department. Autopsy was performed, but the specimens were not kept. The course in these three cases was as follows.

Boy (G.L. 520927).—Birth weight was 3,700 Gm. Since his first day of life, his mother had noticed that he tired easily and turned gray when he was at the breast. Respiration had always been rapid. At 13 days of age he suddenly became unconscious, he was admitted to hospital in a moribund condition and died 10 hours later. He had an ashen-gray color with marked cyanosis of the lips, considerable edema, and marked dyspnea. Both the radial and the femoral artery pulse were impalpable. The cardiac findings were characterized by a faint systolic murmur and a greatly accentuated second sound over the pulmonary area. A few râles were audible over the lungs. The liver was enlarged. The ECG showed pronounced right axis deviation, only the standard leads were recorded. Autopsy revealed severe coarctation proximal to a patent ductus arteriosus which continued directly into the descending aorta. No intracardiac malformations were present.

Boy (T.E. 521107).—Birth weight was 3,410 Gm. At the age of 6 days he suddenly became cyanotic and dyspneic. When admitted to the pediatric department he was found to have marked dyspnea, slight generalized cyanosis and slight scrotal edema. A harsh systolic murmur was heard, but no accentuation of the heart sounds. The veins were dilated. The femoral pulse could not be palpated. The liver was enlarged. Nothing abnormal was heard on auscultation of the lungs. He died two hours later. Autopsy showed enlargement of the right ventricle and severe coarctation proximal to a patent ductus arteriosus which continued directly into the descending aorta. Apart from a small atrial septal defect, no intracardiac malformations were found.

Girl (I.G. 540314).—At 1 day of age, she was admitted to the surgical clinic because of atresia of the esophagus, for which she underwent operation. During the first few days

the highest blood pressure. The cases described by Bahn *et al* (33) belonged to this type. The early death has been ascribed to the

after operation her condition was satisfactory, but when she was 9 days old a sudden exacerbation took place, with generalized cyanosis and severe dyspnea. Death occurred 24 hours later. No murmur had been audible. Autopsy disclosed severe coarctation proximal to an extremely wide ductus arteriosus which continued directly into the descending aorta. The esophageal anastomosis had healed satisfactorily, and the cause of death was considered to be heart failure.

*Roentgenologic examination* of these three newborn infants, none of whom had

had never shown any signs of heart failure. Her physical development was retarded, she had not learned to walk. Cyanosis was only periodic. Physical examination showed an accentuated, pure second sound over the pulmonary area but no murmur. The blood pressure, determined with the flush method (284), was 150 mm Hg in the arms and 90 mm in the legs. The ECG showed marked right ventricular hypertrophy.

*Roentgenologic examination* showed only moderate enlargement of the heart, with marked right ventricular hypertrophy. The pulmonary vessels had the same appearance as



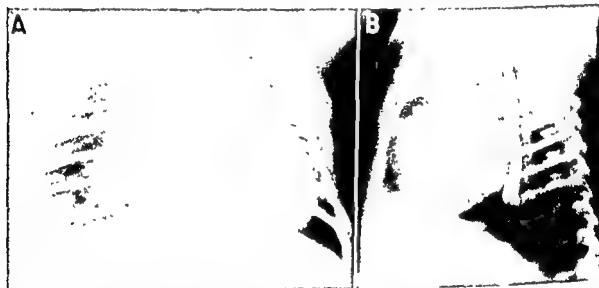

Fig. 578.—Coarctation of the aorta with fetal type of circulation through the ductus. Boy, aged 1 week (T. E. 521107). Definite enlargement of heart, without normal postnatal reduction in volume, increased vascularity of lungs, left atrium of normal size, the thymus overlaps the great vessels.

any intracardiac malformation, showed a definite increase in the heart volume, which seemed to be due to dilatation of the right atrium and right ventricle. Vascularity of the lungs was augmented (Fig. 578). The anatomic details of the aorta and the pulmonary artery could not be identified, but they are hard to evaluate at this age, even in normal cases. The appearance is in agreement with the few descriptions found in the literature (326, 476, 650), but it is far from characteristic, and it would scarcely be possible to make an exact roentgenologic diagnosis on the basis of these findings alone.

The features differed in the fourth case.

GIRL, AGED 1½ YEARS (A.D. 541112).—She

in high pulmonary vascular resistance. On angiocardiography with injection into the right ventricle, the contrast medium passed from the pulmonary artery into a wide patent ductus arteriosus which continued directly into the ascending aorta (Fig. 579). The aortic arch was atretic slightly proximal to the ductus arteriosus, and no collaterals could be demonstrated.

The following values were obtained on cardiac catheterization:

	O <sub>2</sub> CONTENT VOL. %	PRESSURE MM. Hg
SVC	11.9	
RA	9.8	I
RV	9.3	90/4
PA	8.8	71/49
Descending aorta	9.2–48% sat	
O <sub>2</sub> cap	19.0	71/49

Since the oxygen content was the same in samples from the pulmonary artery and



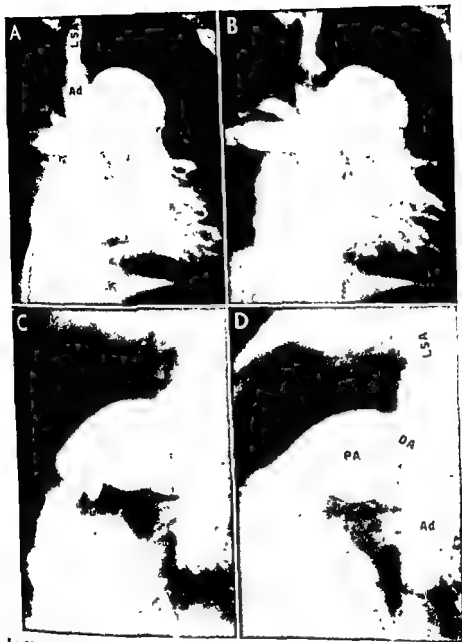

Fig 379 —Coarctation of the aorta (case 541112). Cor through a w subclavian ar

descending aorta, there could have been no passage of oxygenated blood from the ascending to the descending aorta. This observation agrees with the angiocardiographic findings. If it is assumed that the pulmonary venous blood had an oxygen saturation of 97 per cent, the arteriovenous oxygen difference was 10 volumes per cent, and the pulmonary flow was therefore very small. As mentioned above, the roentgenograms indicated the presence of

BOY, AGED 2 MONTHS (R H. 521220) — Heart disease was diagnosed when he was 1 month old. He then became cyanotic during feedings and when he cried, but he had no dyspnea or edema. He gained poorly in weight. The cardiac findings were characterized by a greatly accentuated second sound over the pulmonary area and a systolic murmur over the second right interspace. The femoral pulse was palpable. At 20 months of age he exhibited no cyanosis at rest but only on exertion, it was not more marked in the lower part of the body. The ECG showed right ventricular hypertrophy and abnormally tall P waves in  $V_1$ .

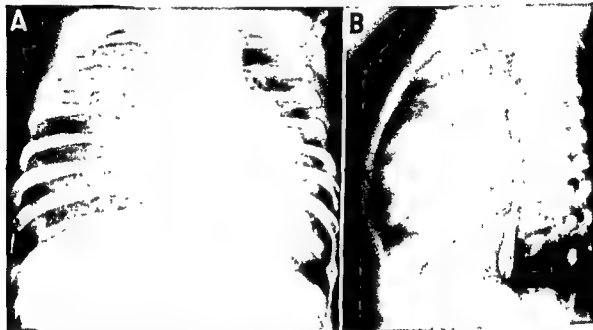

Fig. 580.—Coarctation of the aorta with fetal type of circulation, transposition of aorta and over-riding of pulmonary artery (Taussig-Bing complex). Boy, aged 7 weeks (R H. 521220), see Figure 582. Greatly increased heart volume with enlargement of right atrium and ventricle, dilatation of pulmonary artery, greatly increased vascularity of lungs, left atrium of normal size, narrow aorta.

high pulmonary vascular resistance, thus distinguishing this case from the other three. The high resistance seems to account for the patient's survival.

None of the patients with an intracardiac malformation showed any symptoms during the neonatal period. In one case there were a ventricular septal defect and incomplete transposition of the great vessels (Taussig-Bing complex), and in the other two there was a moderately large ventricular septal defect. Both cardiac catheterization and angiocardiography were performed.

BOY, AGED 9 YEARS (L A 420531) — Heart disease was detected, owing to a murmur, on a routine examination during his first year of life. He started to walk at 1 year of age. Thereafter he easily became tired on exertion and was irritable. The physical findings were characterized by a greatly accentuated second sound and a loud, harsh systolic murmur over the pulmonary area. The blood pressure was 185/95 mm Hg in the arms and 150/90 mm Hg in the legs. The ECG showed right ventricular hypertrophy.

GIRL, AGED 8 MONTHS (E T 551005). — At 6 months of age a murmur was heard, and congenital heart disease diagnosed. She gained

poorly in weight. There was no cyanosis or dyspnoea. The blood pressure (flush method) was 140 mm Hg in the arms and 105 mm in the legs. A pansystolic murmur was audible over the apex, and the second sound was accentuated over the pulmonary area. The ECG showed marked right ventricular hypertrophy, but also signs of left ventricular hypertrophy.

When coarctation of the aorta of this type is combined with an intracardiac shunt, the roentgenologic appearance is dominated by the increased blood flow in the

The lungs exhibited increased vascularity as a sign of a left to right shunt. The anomalous origin of the subclavian artery produced a typical impression in the esophagus.

In the 9-year-old boy (L.A. 420531), there were definite signs of a left to right shunt (Fig 581), consisting of considerable dilatation of the pulmonary artery and its branches, enlargement of the right ventricle, and suggested dilatation of the left

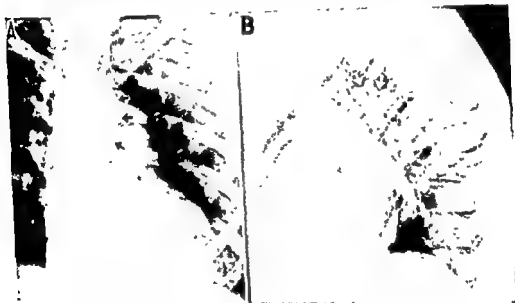

Fig 581 Coarctation of the aorta with aortic aneurysm. A, lateral view; B, frontal view. Both show evidence of dilatation through the ductus. Rev

pulmonary circulation. This has also been pointed out by Seaman and Goldring (586).

In one infant (R.H. 521220), the right atrium, right ventricle and presumably the left ventricle as well were enlarged (Fig 580). The pulmonary artery and its branches were dilated, as in the presence of an increased blood flow in the pulmonary circulation. No exact evaluation of the aorta could be made. In the other infant (E.T. 551005), the whole heart was enlarged, not least the right and left atria

atrium. The aortic arch could not be visualized either on the roentgenogram or on fluoroscopy. The ascending aorta was narrow. The descending aorta was clearly visible below the pulmonary artery. In the lateral projection, a vessel outline appeared which, on comparison with the angiogram, could be identified as the superior border of the ductus arteriosus.

The findings on cardiac catheterization are recorded in Table 18. In these cases, the characteristic feature of the hemodynamics is that the pulmonary artery and the de-

scending aorta have the same pressure and practically the same oxygen content. In one case (E.T. 551005) there was, however, a small blood flow through the coarctation, and the oxygen content of the descending aorta was slightly higher than that of the pulmonary artery. In both cases with a ventricular septal defect, the oxygen saturation of the blood in the descending aorta was only slightly decreased, owing to the left to right interventricular shunt. It was, however, decreased to such a degree that samples from the inferior vena cava had a definitely lower oxygen content than samples from the superior vena cava. The diagnosis could be established on the basis of these findings.

Patient R.H. (521220) was only 2 months old at the time of examination. At this age, the oxygen saturation may vary appreciably from one minute to the next, as in this case. The samples from the superior and inferior venae cavae were taken in immediate sequence at the beginning of the examination. A considerably lower oxygen content was found in the former, which is understandable in view of the fact that the upper part of the body was supplied by the right ventricle. In this complicated case, the anatomic diagnosis could be made only with the help of the angiocardigraphic findings.

The *angiocardigraphic examination* in this case (Fig 582) was made by injection of the contrast medium into the right ventricle. The aorta was transposed and the pulmonary artery over-rode a wide ventricular septal defect, i.e., Taussig-Bing complex. The distal segment of the aortic arch was aplastic. The pulmonary artery communicated with the descending aorta through the ductus arteriosus, which had the same width as these vessels. The internal mammary and intercostal arteries presented the normal anatomic appearance.

The other infant (E.T. 551005) was examined at 8 months of age. On angiocardigraphy with injection of contrast medium into the right ventricle, a typical ventricular septal defect could be demonstrated at the site of the membranous part

TABLE 18—MOST IMPORTANT FINDINGS ON CARDIAC CATHETERIZATION IN 3 CASES OF COARCTATION OF THE AORTA WITH FETAL TYPE OF CIRCULATION THROUGH A PATENT DUCTUS AND AN INTRACARDIAC MALFORMATION\*

Case	O <sub>2</sub> CONTENT, VOL. %										PRESSURE, MM Hg								AS902 MALFORM
	SVC	IVC	RA	RV	PA	Aorta		LA	LV	O <sub>2</sub> Cap	RA	RV	PA	Aorta		LV			
						Asc	Desc							Asc	Desc				
LA 420531 (9 yr.)	17.4	13.1	10.5	19.8	18.8	23.5	19.0	—	—	23.5	2	120/8	110/50	180/90	85/50	—	VSD		
III 521220 (2 mo.)	6.2	9.9	8.5	15.3	13.6	—	14.4	18.0	17.5	19.4	2	77/4	75/40	—	80/32	6	Taussig-Bing complex VSD		
ET 551005 (9 mo.)	10.1	8.4	10.3	12.0	12.0	—	13.5	—	—	15.6	2	85/10	81/36	—	71/46	—			

\*For abbreviations see Table 1, p 119



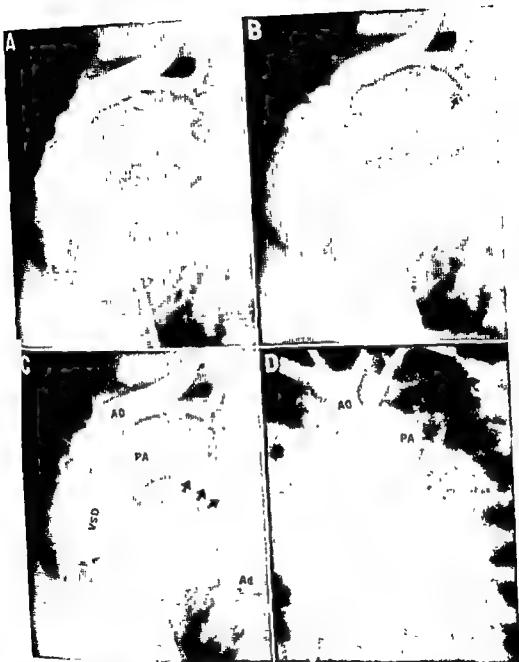

Fig 382.—Coarctation of the aorta with fetal type of circulation, transposition of aorta, and over riding of the pulmonary artery.

AO, aorta; PA, pulmonary artery; VSD, ventricular septal defect.



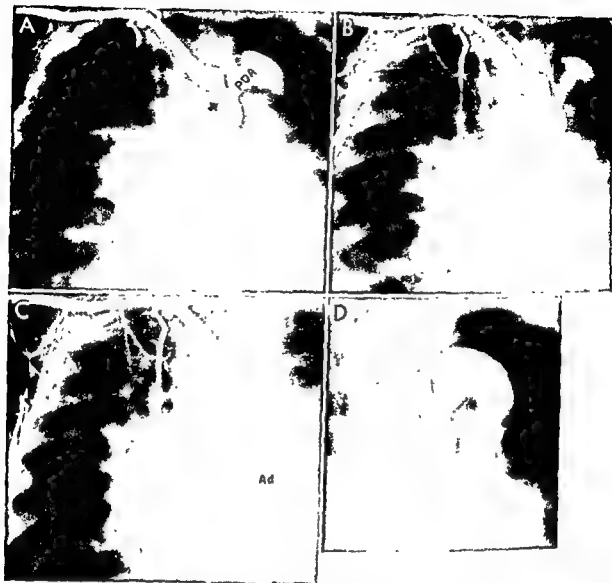

Fig. 583.—Coarctation of the aorta with fetal type of circulation and ventricular septal defect. Girl, aged 8 months (E.T. 551005) On injection of tery, opacification is obtained in diastole both of the ao (arrow in A and G) and of descending aorta (Ad) below tus (PDA) and part of the pulmonary artery (PA) In ductus in the opposite direction, and the contrast medium therefore flows into the descending aorta (C and E) (continued)

of the septum, below the crista supraventricularis. The pulmonary artery, ductus arteriosus, and descending aorta continued into each other without any definite borderline. At complementary aortography, performed by retrograde injection into the right brachial artery, it could be established that a communication was present in the coarctation, which was a membranous type (Fig. 583).

In the 10-year-old boy (L.A. 420531) we

performed both thoracic aortography and, at a later session, injection of the contrast medium into the pulmonary artery.

Thoracic aortography (Fig. 584, A-D) showed that the distal segment of the aortic arch was aplastic and the ascending aorta narrow. Only scanty collaterals could be identified. Slight filling of the descending aorta gradually took place through its communications. In this form of coarctation it is advisable to use a smaller quantity of



Fig 583 (cont.)

contrast medium than usual for thoracic aortography, in order to avoid an overdose in the cerebral vessels.

When the contrast medium was injected into the pulmonary artery (Fig 584, E-F), a direct communication was visible between the pulmonary artery and the descending aorta. As in the previous case, this communication consisted of a patent ductus of the same width as the vessels in question. The coronary vessels to the right side of the heart were definitely wider than the corre-

sponding vessels to the left ventricle, presumably as a manifestation of the increased burden on the right ventricle. The atretic segment of the aorta was about 5 cm long.

Thus in all our cases a characteristic feature was that the pulmonary artery communicated directly with the descending aorta through the ductus arteriosus, without causing any displacement of the aorta. The ventral displacement of the aorta at the level of the constriction, which is a typical feature in all usual forms of

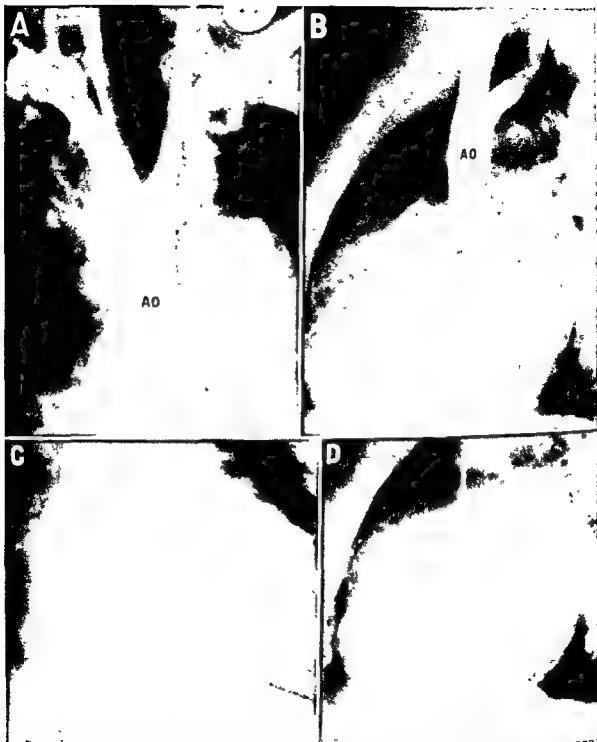

Fig. 584 — Coarctation of the aorta with fetal type of circulation. Boy, aged 8 (L.A. 420531). The descending aorta is dilated and the descending aorta to mouth of the descending aorta is dilated. The descending aorta is dilated (A-D) and the descending aorta is dilated (A-D).



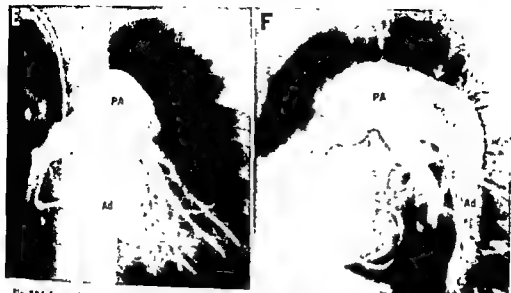

Fig 584 (cont.) —E-F, injection of contrast medium into the dilated pulmonary artery. The wide patent ductus continues in an even arch directly into the descending aorta (arrow in F). Ad, descending aorta, PA, pulmonary artery.

arctation of the aorta, was thus lacking in these cases

From the clinical and hemodynamic viewpoints, these cases have a great similarity to a patent ductus combined with high resistance in the pulmonary circulation and a reversed shunt only, these cases being unsuitable for operation. It is true that no severe symptoms were present in case L A 420531, but the prognosis was regarded as poor in view of the hypertension and the great overburdening of the right ventricle. It was considered that the hypertension in the upper part of the body could be eliminated by surgical treatment of the vascular anomaly, even if the circulation could not be entirely normalized. Operation was therefore performed on this indication.

Using a graft, an anastomosis was made between the ascending and descending aorta. The patent ductus was then closed. The course was satisfactory during the first days after operation, but heart failure developed after a week, and the patient died.

It thus appears as though cases of coarctation of the aorta with a fetal type of circulation through the patent ductus have a better prognosis if an intracardiac malformation is present, permitting some oxygenated blood to pass into the descending aorta. The patients may, however, die early (40, 597). On the other hand, children with no associated intracardiac malformation have been known to survive for some time (222, 638, 653), as in one of our cases.

**VASCULAR RING** as a clinical concept denotes those anomalies of the aortic arch system which cause symptoms of tracheal and esophageal compression. In contradistinction to other malformations of this system (coarctation of the aorta and patent ductus arteriosus), vascular ring gives rise to no cardiac signs or symptoms. A patent ductus often forms an essential part of the vascular ring, but it may be obliterated.

The anatomy of the vascular ring varies. Edwards (216) has classified the different types according to a basic pattern of the aortic arch system, with a double aortic arch and double ductus arteriosus. The various types may develop from obliteration or aplasia of certain parts of this vascular system (Fig. 64, p. 63). There is sometimes a functioning double aortic arch, but some parts of the ring may lack a lumen or be entirely resorbed. In the latter event, there is no ring from the anatomic viewpoint, but the anomaly may still cause symptoms of compression (Fig. 585).

From the clinical standpoint, the only factor of importance is the degree of constriction. Some forms of the anomaly are asymptomatic. This applies particularly to the most common type—a left-sided aortic arch and left-sided descending aorta, the right subclavian artery is given off by the descending aorta and passes behind the esophagus, or between the trachea and the esophagus. This type occurs in 0.5 per cent of all individuals.

If the ring is narrow, severe symptoms appear as early as the neonatal period. According to Taussig (650), the compression decreases as the child grows, and the malformation therefore causes no symptoms in older children and adults. In our opinion, the most severe forms are incompatible with life, and the patients die in infancy of asphyxia or pneumonia.

We have three cases with typical symptoms in our series; a brief account of them is given here to illustrate the clinical features.

**GIRL, AGED 5 DAYS (C.Z. 500717)**—Admitted to our hospital because of stridor, she exhibited marked air hunger and deep respiratory retractions. Feeding presented great difficulties, about 1½ hours were required for each feeding, since there was constant regurgitation. She gained weight poorly. Her condition deteriorated, and operation was therefore performed. y  
n  
confirm  
been re.  
(229).

**BOY, AGED 18 MONTHS (J.G. 500630)**—Stridor had been present since birth, but there was no appreciable air hunger at rest and respiration was completely normal during sleep. He contracted repeated respiratory tract infections but had no dysphagia. He was brought to our outpatient department for asthmatic children. The diagnosis of vascular ring was verified at operation.

**BOY, AGED 1 MONTH (H.K. 540120)**—Since birth he had exhibited both inspiratory and expiratory stridor, with retraction in the epigastrium. He had not suffered from vomiting and gain in weight was satisfactory. The diagnosis was verified at operation.



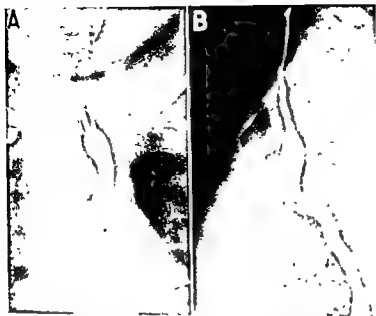

Fig 585 —Vascular ring Boy, aged 3 months (T X 530527) Compression of trachea and esophagus slightly above the bifurcation



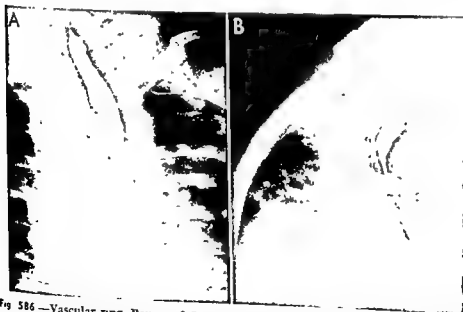

Fig 586 —Vascular ring Boy, aged 6 months (M Z 541103). Compression of the trachea and esophagus is caused by the right aortic arch which runs behind the esophagus and by a fairly wide patent ductus arteriosus and left subclavian artery

The presence of a vascular ring should be suspected in newborns with stridor associated with air hunger or dysphagia, and in cases in which stridor persists for any length of time. Owing to pressure on the recurrent laryngeal nerves, the voice is often hoarse. The diagnosis is established by roentgenologic examination, at which compression of both the trachea and the esophagus can be demonstrated (505) (Figs. 585 and 586). Thoracic aortography seems to be superfluous and often useless. Part of the ring may consist of fibrous strands which cannot be visualized with this technique. Moreover, the indications for operation are based on the clinical syndrome, not on the anatomic details.

A special form of vascular anomaly, often associated with respiratory distress,

is caused by an abnormal course of the left pulmonary artery. It arises to the right of the midline, runs backward and then to the left between trachea and esophagus. The condition was first described in 1954 by Welsh and Munro (684) and by Potts *et al.* (541). Additional cases have been reported by other authors (335, 709). Roentgenologically, this vascular anomaly is disclosed by a characteristic indentation in the anterior wall of the esophagus, just below the level of the aortic arch, and compression of the lower part of the trachea or right main bronchus. The abnormal course of the pulmonary artery can be confirmed on angiocardiography (335). Emphysema may be present bilaterally or in the right lung only.

## Valvular and Subvalvular Aortic Stenosis

CONGENITAL AORTIC stenosis may be valvular, the cusps then being fused into a dome (Fig 612), or subvalvular (subaortic stenosis) (Fig 593). In the latter type, the stenosis is caused by a fibrous ring in the infundibulum of the left ventricle, immediately beneath the membranous part of the ventricular septum and close to the anterior cusp of the mitral valve, which is sometimes involved. The cusps of the aortic valve may be thickened, owing to secondary changes (216, 439) (Fig. 597b).

It does not seem possible at present to distinguish clinically between valvular and subaortic stenosis. Some authors (100, 107, 326) have stated that the physical findings differ significantly in the two types, but others have been unable to verify this statement (137, 386). According to Campbell and Kauntze (137), the presence of calcifications is the most conclusive evidence of valvular stenosis. As a rule, however, they are not visible roentgenologically until adult age. Moreover, calcifications have also been observed in subaortic stenosis (292).

Many authors are of the opinion that subaortic stenosis is the more common type (650, 713), but others have found a high incidence of valvular stenosis as well (137, 386). This discrepancy may be explained by the difficulty in determining whether valvular stenosis is of congenital or of rheumatic origin. Such determination is not

always possible even at autopsy. If the stenosis is diagnosed before 10 years of age, it is an argument in favor of a congenital malformation, but does not afford conclusive proof. Furthermore, if the heart disease is detected only later in childhood or in adulthood, a rheumatic origin cannot be ruled out, even though there is no history of clinically manifest rheumatic fever or chorea. Calcifications of the valves are common in rheumatic aortic stenosis, but

probably responsible for the stenosis (377, 439, 360).

*Our series* includes 23 children with congenital aortic stenosis. In addition, two patients from other clinics underwent roentgenologic examination only. In three cases, aortic stenosis was combined with aortic incompetence, in one case with coarctation of the aorta and in one case with partial anomalous venous return and coarctation of the aorta. Mild aortic stenosis was also observed in five cases of patent ductus arteriosus (see p 532). In no case was there a history of suspected rheumatic fever or chorea. In eight cases the heart disease was, however, diagnosed only after 5 years of age, but in 13 it was diagnosed before the age of 3 years. Subvalvular stenosis was present in two cases in which autopsy was performed. In three other cases the



anatomic diagnosis was established by angiocardiology; valvular stenosis was present in two of them and subvalvular in one.

The sex distribution (19 boys and four girls) showed, as in other series, a large preponderance of males.

### CLINICAL FEATURES

Physical underdevelopment has been regarded as common in aortic stenosis (107). All of our patients were normally developed (Fig. 587).

Fourteen of our patients were entirely asymptomatic. In the other nine there was increased fatigability (seven cases), dyspnea (four cases), anginal pain (three cases), and attacks of syncope (one case). A 14-year old girl (B.D., 370625) had displayed dyspnea on exertion since her second year of life. During the past two years deterioration had taken place, and she suffered from great fatigue and anginal pain. One year after examination by us, she died suddenly. Autopsy disclosed severe subaortic stenosis (about  $2 \times 4$  mm) 2 to 3 mm below the base of the aortic valve. The posterior cusp was thickened, and wart-like elevations were present on the convexity. The appearance of the other cusps was normal. The left ventricle was grossly hypertrophied. An 11-year-old boy died suddenly at play. He had had no cardiac symptoms earlier. The ECG was normal, and roentgenologic examination had shown no enlargement of the heart but slight left ventricular hypertrophy. On the phonocardiogram, the appearance of the murmur was that in only moderately severe stenosis. Autopsy showed the presence of subvalvular aortic stenosis.

In many cases, congenital aortic stenosis is so mild that it gives rise to no symptoms. Even the long-term prognosis is good in such cases (100, 107, 502). Stenosis may, on the other hand, be so severe that symptoms appear in childhood. Sudden death is not uncommon and may occur at an early age (88, 479, 502). The patient generally has a history of one or more attacks of

syncope, but sudden death has been known to occur without any previous cardiac symptoms, as in one of our cases. In some of such cases both heart volume and electrocardiogram have been normal. Bacterial endocarditis is also a common cause of death.

### PHYSICAL WORKING CAPACITY

The physical working capacity may be normal in mild aortic stenosis. By means of a rise in pressure in the left ventricle, a normal stroke volume can be maintained both at rest and during exercise. Evaluation of the physical working capacity is, however, hampered by the fact that such patients should not work under such a heavy load that the pulse rate rises above 150 per minute.

In one of our severest cases, that of a 16-year-old girl, the physical working capacity was estimated to be only 200 kgm per minute. The stroke volume was small even at rest (52 ml).

### PHYSICAL SIGNS

Aortic stenosis in children is easily diagnosed on clinical examination, owing to the typical nature of the murmur. A loud, harsh, systolic murmur is heard; it has a maximum over the aortic area and is transmitted to the large vessels of the neck. The intensity of the murmur increases with the degree of stenosis. In mild cases, the murmur is the only physical finding. In severe stenosis, the left ventricle becomes hypertrophied; the cardiac impulse is increased in breadth, heaving and displaced laterally. Symptoms from the peripheral circulation are also present in the form of low blood pressure and a small pulse amplitude.

According to Brofman and Feil (100), it is possible to differentiate clinically between valvular and subaortic stenosis. They state that the latter is associated with a distinct second sound over the aortic area, whereas in the former type the second aortic sound is weaker or lacking. This difference has also been stressed by Brown

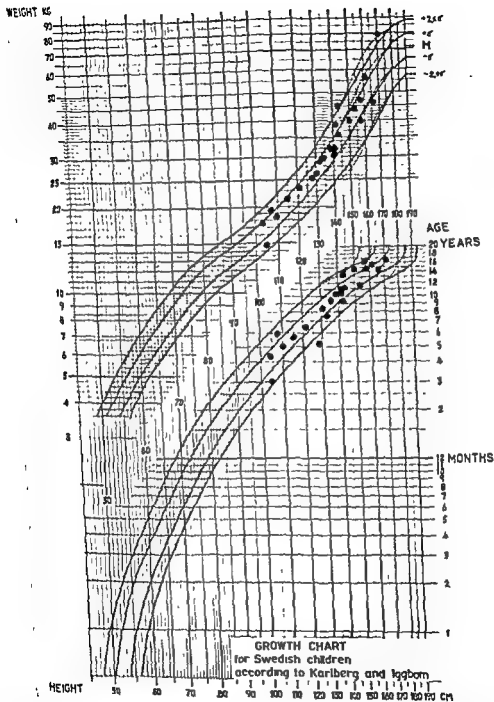

Fig 387 —Physical development in 23 children with valvular or subvalvular aortic stenosis. Both height and weight are normal ( Relevant growth chart was kindly placed at our disposal by Drs P Karlberg and S Iggbom [374, 375] )

(107). Kiloh (386) has stated, on the contrary, that the second aortic sound is of no diagnostic value. Even in cases with definite valvular stenosis, confirmed at autopsy, the second sound was sometimes entirely normal. A diastolic murmur is considered to be an indication of a valvular lesion (137, 386), but it may also be present in subaortic stenosis when the cusps are deformed (326, 683).

All of our patients presented a characteristic, harsh systolic murmur with a maximum over the second right intercostal space and transmission to the arteries of the neck. In the most severe stenoses, the murmur was so strong that a thrill was palpated over the aortic area and the vessels of the neck. The second aortic sound was normal in all but three cases. All three patients had subaortic stenosis established at operation or autopsy; the second aortic sound could be neither heard nor recorded phonocardiographically.

The phonocardiogram in aortic stenosis has been described by Leatham (414), among others. Characteristically, the systolic murmur is diamond-shaped. Such a murmur was recorded in all of our cases. We found a distinct difference between the mild and the severe cases of stenosis. Cases with cardiac symptoms and electrocardiographic and roentgenologic signs of left ventricular hypertrophy exhibited a systolic murmur with extremely high amplitudes. The murmur started immediately after the first sound, reached a maximum in midsystole or somewhat later, and ended only with the second sound. In mild cases (no symptoms, normal heart size, and normal ECG), the amplitude of the murmur was lower, reached a maximum during the first half of systole, and ended 0.04 to 0.06 sec before the second sound. Examples are shown in Figure 588, in which *A* is a phonocardiogram in mild stenosis, *B* in moderately severe stenosis, and *C* and *D* in severe stenosis. An aortic early systolic sound (417) (*claquement aortique protosystolique* (432)), was demonstrable in nine cases; aortic incompetence was present in two of them. This loud, sharply delimited

sound of high frequency occurs 0.06 to 0.08 sec after the beginning of the first sound and is recorded best over the apex, where it is not masked by the murmur (Fig. 588, *B*).

In three cases there were coincident aortic stenosis and incompetence, the latter probably being the dominating feature. A characteristic to and fro murmur was audible in every case; its diastolic component was often most distinct over the third left interspace (Fig. 589). According to White (699), no case of isolated congenital aortic incompetence has been described. As a rule, it is combined with some other cardiac or aortic malformation (107). Our series contains two cases in which aortic incompetence was combined with coarctation of the aorta. If there is considerable regurgitation, the stroke volume of the left ventricle is also large, and an early systolic ejection murmur of moderate intensity can be heard without the presence of aortic stenosis.

Low systolic pressure and a small pulse amplitude were present in 12 cases and were most conspicuous when the stenosis was severe. The three patients with coincident aortic stenosis and incompetence had low diastolic pressure as well.

Characteristic changes in the contour of the arterial pulse curve are present in aortic stenosis (100, 303, 579). Piezoelectric recording of the carotid pulse shows a slow rise, a plateau formation with vibrations, and a slow decline. The femoral pulse curve, on the contrary, has a normal contour. Brofman and Feil (100) have stated that it is possible to distinguish between valvular and subvalvular stenosis on the basis of the pulse curve. In valvular stenosis they found the incisura and the dicrotic wave with its following vibrations to be lacking and the fall of the descending limb to be slower. In subaortic stenosis, there was stated to be a more rapid fall, a distinct incisura, and a dicrotic wave followed by vibrations. These conclusions were based on clinical investigation of 10 cases, which were not verified at autopsy. Piezoelectric recordings of the pulse curve were made in about half of our cases, a change in the carotid pulse curve was noted in all of them (Fig. 590). In

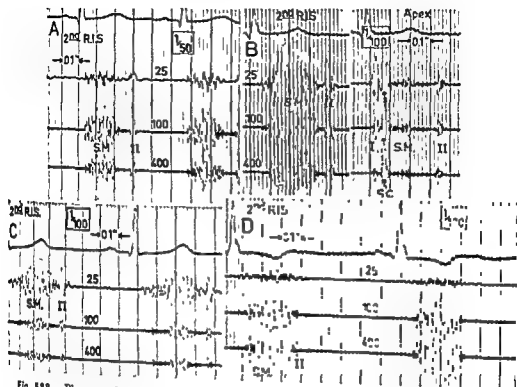

Fig 588—Phonocardiograms in valvular and subvalvular aortic stenosis. A mild stenosis

Boy, aged 9 (JA 450500) N  
 protos  
 systolic  
 severe  
 logic  
 tudes  
 Typic  
 stenosis  
 show

one case confirmed at autopsy—severe sub-aortic stenosis—there was only a suggestion of an incisura and a dicrotic wave

In our opinion, therefore, it is impossible to distinguish between valvular and sub-aortic stenosis by means of either the auscultatory findings or the pulse tracings. The intensity of the second sound and the shape of the pulse curve seem to depend instead on the degree of stenosis. In severe sub-aortic stenosis, the second aortic sound was diminished, despite the fact that there

was only a slight lesion of the valve. A hypothetical explanation is that, in severe subaortic stenosis, closure of the cusps is damped by the blood present in the space

between the cusps still retain some flexibility, the occurrence of a sound on their inversion at the beginning of diastole is plausible, since the diastolic pressure in the aorta is normal, whereas the pressure

(107). Kiloh (386) has stated, on the contrary, that the second aortic sound is of no diagnostic value. Even in cases with definite valvular stenosis, confirmed at autopsy, the second sound was sometimes entirely normal. A diastolic murmur is considered to be an indication of a valvular lesion (137, 386), but it may also be present in subaortic stenosis when the cusps are deformed (326, 683).

All of our patients presented a characteristic, harsh systolic murmur with a maximum over the second right intercostal space and transmission to the arteries of the neck. In the most severe stenoses, the murmur was so strong that a thrill was palpated over the aortic area and the vessels of the neck. The second aortic sound was normal in all but three cases. All three patients had subaortic stenosis established at operation or autopsy; the second aortic sound could be neither heard nor recorded phonocardiographically.

The phonocardiogram in aortic stenosis has been described by Leatham (414), among others. Characteristically, the systolic murmur is diamond-shaped. Such a murmur was recorded in all of our cases. We found a distinct difference between the mild and the severe cases of stenosis. Cases with cardiac symptoms and electrocardiographic and roentgenologic signs of left ventricular hypertrophy exhibited a systolic murmur with extremely high amplitudes. The murmur started immediately after the first sound, reached a maximum in midsystole or somewhat later, and ended only with the second sound. In mild cases (no symptoms, normal heart size, and normal ECG), the amplitude of the murmur was lower, reached a maximum during the first half of systole, and ended 0.04 to 0.06 sec before the second sound. Examples are shown in Figure 588, in which A is a phonocardiogram in mild stenosis, B in moderately severe stenosis, and C and D in severe stenosis. An aortic early systolic sound (417) (*claquement aortique protosystolique* (432)), was demonstrable in nine cases; aortic incompetence was present in two of them. This loud, sharply delimited

sound of high frequency occurs 0.06 to 0.08 sec after the beginning of the first sound and is recorded best over the apex, where it is not masked by the murmur (Fig 588, B).

In three cases there were coincident aortic stenosis and incompetence, the latter probably being the dominating feature. A characteristic to and fro murmur was audible in every case; its diastolic component was often most distinct over the third left interspace (Fig. 589). According to White (699), no case of isolated congenital aortic incompetence has been described. As a rule, it is combined with some other cardiac or aortic malformation (107). Our series contains two cases in which aortic incompetence was combined with coarctation of the aorta. If there is considerable regurgitation, the stroke volume of the left ventricle is also large, and an early systolic ejection murmur of moderate intensity can be heard without the presence of aortic stenosis.

Low systolic pressure and a small pulse amplitude were present in 12 cases and were most conspicuous when the stenosis was severe. The three patients with coincident aortic stenosis and incompetence had low diastolic pressure as well.

Characteristic changes in the contour of the arterial pulse curve are present in aortic stenosis (100, 303, 579). Piezoelectric recording of the carotid pulse shows a slow rise, a plateau formation with vibrations, and a slow decline. The femoral pulse curve, on the contrary, has a normal contour. Brofman and Feil (100) have stated that it is possible to distinguish between valvular and subvalvular stenosis on the basis of the pulse curve. In valvular stenosis they found the incisura and the dicrotic wave with its following vibrations to be lacking and the fall of the descending limb to be slower. In subaortic stenosis, there was stated to be a more rapid fall, a distinct incisura, and a dicrotic wave followed by vibrations. These conclusions were based on clinical investigation of 10 cases, which were not verified at autopsy. Piezoelectric recordings of the pulse curve were made in about half of our cases, a change in the carotid pulse curve was noted in all of them (Fig. 590). In

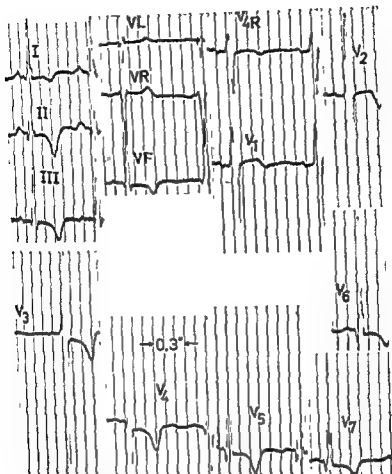

Fig 591.—Electrocardiogram in severe subaortic stenosis. Girl, aged 14 (B D 370625). Sudden death one year later. Marked left ventricular hypertrophy.

behind the cusps—in the ventricle—is low. The only definite conclusion we can draw from our series is that the second sound over the aorta may be lacking in cases of severe subaortic stenosis.

#### ELECTROCARDIOGRAPHY

Aortic stenosis is frequently so mild, and the extra burden on the left ventricle so slight, that no signs of left ventricular hypertrophy appear on the electrocardiogram. In 14 of our cases the ECG was normal, and in the other nine there were signs of isolated left ventricular hypertrophy (Fig 591). Among the latter were all three cases of combined aortic stenosis and incompetence. Thus, only six of the 20 cases of

isolated stenosis exhibited electrocardiographic changes. The changes become more marked on exertion (Fig. 592) and may appear in cases with a normal ECG at rest.

#### ROENTGENOLOGIC EXAMINATION

Observations in large series of cases of congenital aortic stenosis (107, 137, 207,

The ascending aorta is dilated and its pulsations have an increased amplitude. The aortic arch, on the contrary, is not prominent. It may be normal in appearance or narrow. The left ventricle is enlarged and

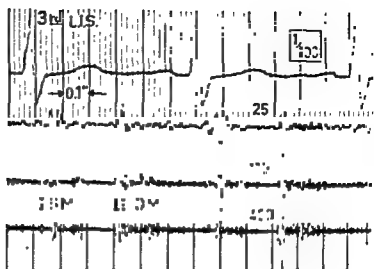

Fig. 589. Piezoelectric technique with simultaneous recording. Girl, aged 6/ST

degree of amplification, other figures denote standard frequencies of the filters.

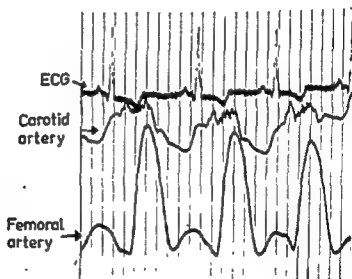

Fig. 590.—Arterial pulse curves in subaortic stenosis. Girl, aged 14 (B.D. 370625), see Figure 588, D. Piezoelectric technique with simultaneous recording. Carotid pulse curve is sinus-shaped, with slow ascent and the systolic murmur on the plateau of the tracing. Although the femoral pulse curve is slightly damped, its appearance is normal.

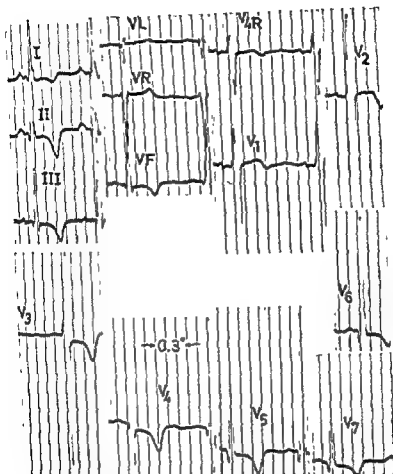

Fig 591.—Electrocardiogram in severe subaortic stenosis. Girl, aged 14 (B D 370625). Sudden death one year later. Marked left ventricular hypertrophy.

behind the cusps—in the ventricle—is low. The only definite conclusion we can draw from our series is that the second sound over the aorta may be lacking in cases of severe subaortic stenosis.

#### ELECTROCARDIOGRAPHY

Aortic stenosis is frequently so mild, and the extra burden on the left ventricle so slight, that no signs of left ventricular hypertrophy appear on the electrocardiogram. In 14 of our cases the ECG was normal, and in the other nine there were signs of isolated left ventricular hypertrophy (Fig 591). Among the latter were all three cases of combined aortic stenosis and incompetence. Thus, only six of the 20 cases of

isolated stenosis exhibited electrocardiographic changes. The changes become more marked on exertion (Fig. 592) and may appear in cases with a normal ECG at rest.

#### ROENTGENOLOGIC EXAMINATION

Observations in large series of cases of congenital aortic stenosis (107, 137, 207, 386, 458) have shown that the roentgenologic appearance has the following characteristics:

The ascending aorta is dilated and its pulsations have an increased amplitude. The aortic arch, on the contrary, is not prominent. It may be normal in appearance or narrow. The left ventricle is enlarged and



exhibits increased curvature and elongation. None of these features is, however, consistently present.

We made a roentgenologic examination in 25 cases of congenital aortic stenosis; all of the patients were under 19 years of age. In four there was coincident aortic incompetence, which was probably the dominating lesion in three of them (p. 647). Coarctation of the aorta was present as an associated defect in an additional two cases, in one of them with anomalous pulmonary venous return as well. In one case

bulge of the supravalvular segment of the aortic outline (Figs. 594 and 595). This is usually particularly distinct in the left oblique projection and is also well visualized in the frontal projection. If the aorta can be demonstrated in the lateral view, it is then seen to be closer to the thoracic wall than normally. In one of our cases (Fig. 608) angiocardigraphic examinations, performed in the frontal and lateral projections and in oblique projections, showed that both dilatation and an abnormal course are responsible for the change

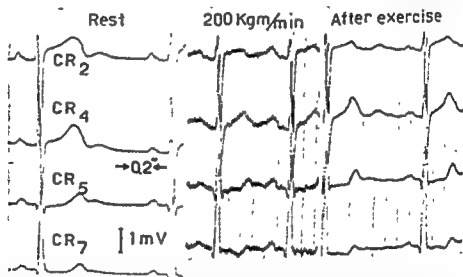

Fig. 592.—Electrocardiogram before, during, and after exercise (200 kg/min) in subaortic stenosis. Boy, aged 13 (K.S. 440512). Pressure in left ventricle 185/15 mm Hg. At rest, only slight depression of S-T interval in CR<sub>5</sub>. During and immediately after exercise, the depression is more marked.

of valvular aortic stenosis and coarctation of the aorta, the picture was dominated by a coincident wide patent ductus arteriosus, this case is therefore accounted for in Chapter 16. The angiocardigram obtained after closure of the ductus, which illustrates the aortic anomalies, is nevertheless reproduced in this chapter (Fig. 609, p. 668).

In 14 of the 20 cases of uncomplicated aortic stenosis, including two with subvalvular stenosis established on angiocardiology and at operation, respectively, distinct dilatation of the ascending aorta was visible (Fig. 593, a and b). In nine of them there was, in addition, a more localized

in shape of the aorta. Thus, the ascending aorta describes a wide curve forward and to the right. In eight cases, the aorta showed no deformity (Fig. 596). In one of them, subvalvular stenosis was found at autopsy (Fig. 597). No hypoplasia of the aorta was observed.

The pulsations in the ascending aorta were large, whether or not dilatation was present. The largest pulsations were visible in the supravalvular segment.

The aortic arch is characterized by Brown (107) as small and inconspicuous in aortic stenosis. In our series, it was dilated in scarcely half the cases and of the ordinary appearance in the remainder, with one

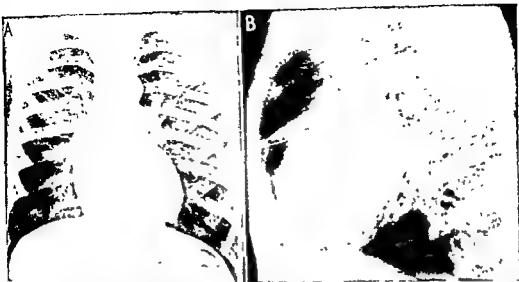

Fig 593a —Subvalvular aortic stenosis. Boy, aged 16 (C.W. 440427). Hypertrophy of left ventricle, with an increase in breadth of apex. Poststenotic dilatation of ascending aorta. Enlargement of left atrium, caused by impediment to outflow to the hypertrophied left ventricle.



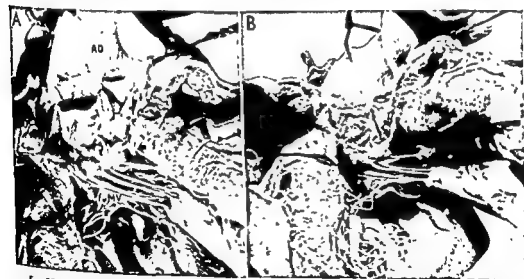

Fig 593b —Same case as in Figure 593a. About 1 cm below the thickened but otherwise normal aortic cusps, circular constriction of the infundibulum by an irregular structure, resembling a cusp and below AC primary cusps (see).



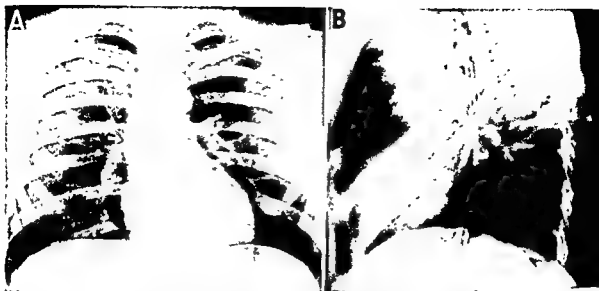

**Fig. 594.**—Aortic stenosis. Boy, aged 15 (B.W. 370329). Slight enlargement of left ventricle; appearance as in hypertrophy. Suprabulbar dilatation of ascending aorta, visible as a bulge in the outline (arrow in A). Left atrium normal, inappreciable increase in heart volume



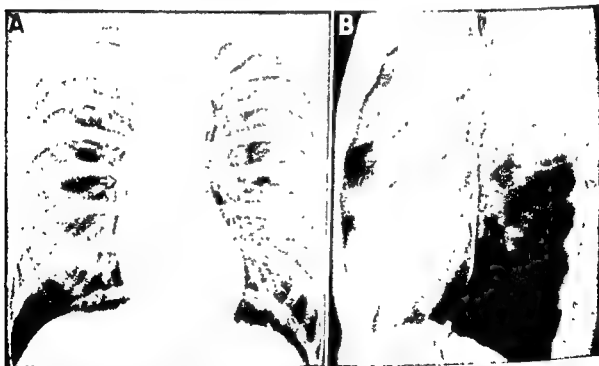

**Fig. 595.**—Valvular aortic stenosis. Boy, aged 14 (V.S. 390318); see Figure 608. No enlargement of left ventricle, no increase in heart volume, elongation of ascending aorta, which is dilated, particularly in suprabulbar segment (arrow in A).



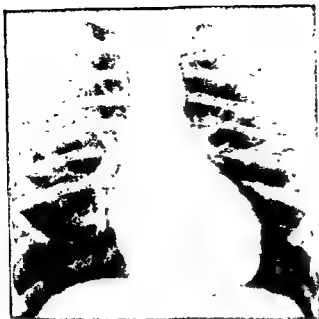

Fig. 596.—Aortic stenosis Boy, aged 11 (C F 420207) Hypertrophy of left ventricle, no dilation of aorta, increase in heart volume.

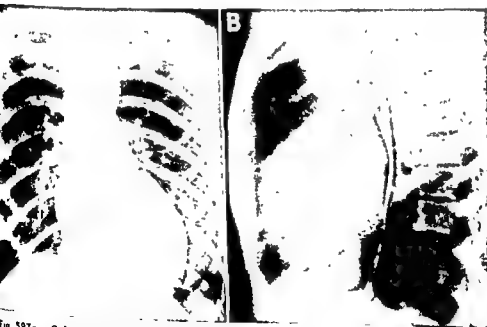

Fig. 597a —Subvalvular aortic stenosis Girl, aged 14 (B D. 370625) Great hypertrophy and enlargement of left ventricle, distinct increase in heart volume, no or inappreciable dilatation of ascending aorta

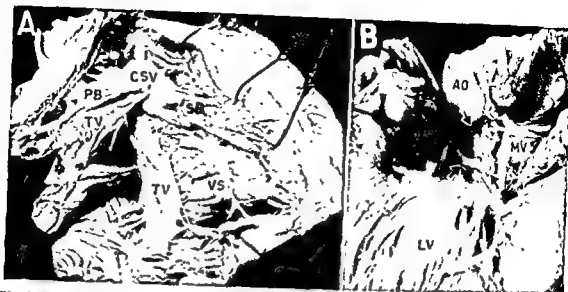

Fig. 597b.—Same case as in Fig. 597a. The membranous part of the septum presses the lumen in a semicircular shape. The septum and anterior cusp of the mitral valve and base of the posterior cusp of the tricuspid valve are visible. The right ventricle (A), causing considerable curvature of the septal band. AO, aorta, CSV, crista supraventricularis, I, infundibulum, LV, left ventricle, MV, mitral valve, PB, parietal band, SB, septal band, TV, tricuspid valve; VS, ventricular septum.

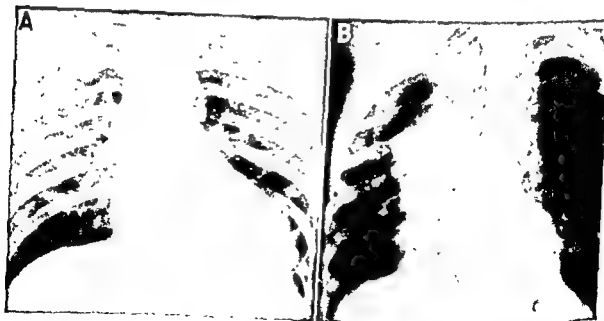

Fig. 598.—Aortic incompetence and stenosis. Boy, aged 14 (LG 380119). Considerable hypertrophy and dilatation of left ventricle, gross dilatation of ascending aorta and aortic arch, extending into superior part of descending aorta. Dilatation is most conspicuous in the supra-bulbar region (arrows). Distinct increase in heart volume

exception, in which it was narrow. Large pulsations were also observed over this segment of the aorta, and in 18 out of 20 cases an abnormal electrokymogram was recorded.

The width and shape of the descending aorta were normal. The pulsations were of ordinary size, in contrast to the cases with coincident aortic incompetence, in which they were distinctly increased even in the dilated segment below the aortic arch.

No calcifications of the aortic orifice could be demonstrated, either on the roentgenogram or on fluoroscopy. In Campbell and Kauntze's series (137), the youngest patient with calcifications was 18 years old.

The left ventricle was enlarged in barely half of our cases, the left and posterior part of its outline exhibiting increased curvature and elongation. In some cases distinct curvature of the apex was visible. The enlargement was not marked and was presumably due mainly to hypertrophy. The heart volume was only moderate.

the aortic isthmus.

The clinical observations gave reason for us to assume that stenosis was more severe in seven of the cases than in the remainder (see p 648). In one of the probably least advanced of these cases (Fig 595), angiocardiology showed the existence of valvular stenosis (Fig. 608), but the width of the orifice could not be determined. No enlargement or change in shape of the left ventricle was found on either roentgenologic or angiocardiographic examination. The ascending aorta was greatly dilated, elongated, and curved. The heart volume was not increased, this observation also applied in an additional two cases of severe stenosis.

In a second case (Fig 596) in which angiocardiology with injection of contrast medium into the pulmonary artery was also performed, and in which the clinical findings indicated the presence of a severe degree of stenosis, it could not be de-

termined whether it was valvular or subvalvular. The left ventricle was moderately enlarged and the heart volume increased to a corresponding degree, whereas the aorta had the usual width and appearance. Moderate enlargement of the heart was also present in one case of severe subvalvular aortic stenosis.

Considerable enlargement of the heart was seen in one case of subvalvular stenosis (Fig. 597), as well as in one case of severe stenosis complicated by coarctation of the aorta and anomalous pulmonary venous return.

In all of the other cases, in which stenosis was probably slight, the enlargement of the left ventricle and increase in heart volume were not conspicuous or were lacking. In view of the fact that cardiac enlargement may be slight even in very severe stenosis and that sudden death may occur even when the heart is not enlarged—as in one of our cases—only a distinct increase in heart volume presumably is of any decisive prognostic importance in the individual case. No relation was found between the appearance of the aorta and the degree of stenosis.

The cardiac configuration may not be typical if the aorta is not dilated and the change in shape of the left ventricle is not prominent. In three of our cases the appearance was normal in every respect.

It is not possible to distinguish between valvular and subvalvular stenosis on the basis of the roentgenogram. Poststenotic dilatation of the aorta occurs in both conditions (96, 309, 479, 486), but it may be lacking in both. Calcifications of the aortic orifice, which cannot as a rule be identified in children, argue in favor of valvular stenosis, but they have also been described in the subvalvular form. Nor does a study of the type of the aortic pulsations by means of electrokymography provide any decisive information.

The roentgenologic features differed somewhat in three cases in which stenosis was combined with aortic incompetence (Figs 598 and 599). Thus, the dilatation of the aorta involved the superior segment of



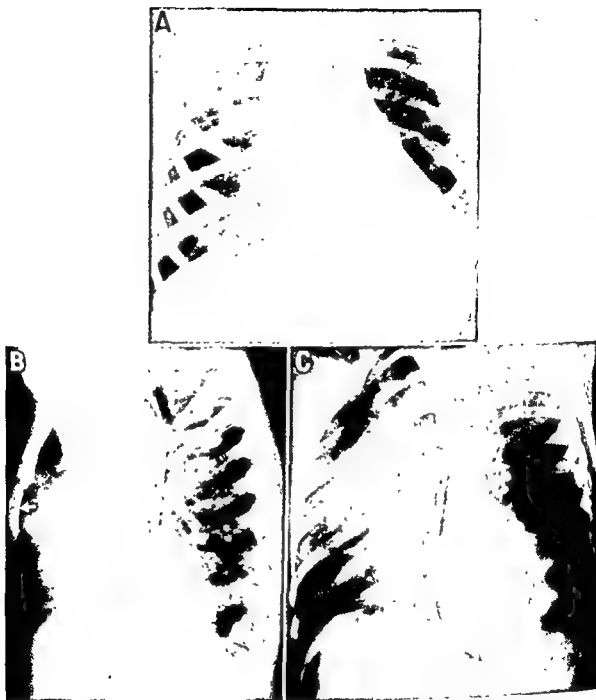

**Fig. 599.**—Aortic incompetence and stenosis. Boy, aged 6 (ST 470619), see Figure 613. Considerable increase in heart volume with great dilatation of left ventricle, marked widening of ascending aorta, particularly the anterior segment. Arrow in *B* indicates a shallow indentation on dorsal surface of the sternum.

the descending aorta as well, and the pulsations in it were also large. The ascending aorta was considerably dilated. There were great dilatation of the left ventricle and lateral displacement of the apex in two of the cases. In the third, the left ventricle was only moderately enlarged. The heart volume was increased to a corresponding degree. Aortic stenosis present as an associated malformation may be difficult to detect roentgenologically, particularly when in combination with another aortic anomaly. None of the roentgenologic findings gave us reason to suspect its existence in two cases of patent ductus arteriosus in our series. Nor could it be established in two cases of atrial septal defect with a left to right shunt at the atrial level.

In certain respects, the roentgenologic findings pertaining to the respective sides of the heart are similar in aortic and in pulmonary stenosis. Increased poststenotic pulsations are typical of both conditions. Poststenotic dilatation nevertheless seems to be a more constant feature of pulmonary stenosis than of aortic stenosis, at any rate if the comparison is confined to the pulmonary valvular form. Hypertrophy and possible enlargement of the relevant ventricle, with or without an effect on the total heart volume, is a characteristic feature of both aortic and pulmonary stenosis. On the other hand, dilatation and hypertrophy of the right atrium are often found in moderately severe and severe pulmonary stenosis, whereas corresponding changes in the left atrium are seldom part of the picture in aortic stenosis.

### ELECTROKYMOGRAPHY

The occurrence of abnormal pulsations in the thoracic aorta could be established in all 16 cases studied.

In aortic stenosis, the electrokymogram of the ascending aorta showed the following alterations. The upper part of the systolic upstroke, which normally ends in a peak, was more or less rounded (Figs. 600-605) or this limb rose more or less continuously (Fig. 604). The incisura and protodiastolic

phase were indistinct. The dicrotic wave was reduced variably and in some cases was merely suggested. Small vibrations were sometimes superimposed on the systolic limb (Figs. 603 and 605). An aortic notch was only exceptionally present and was never as distinct as in pulmonary stenosis. The appearance of the curves varied to some extent according to the segment of the vessel over which they were recorded (Fig. 605). This variation was mainly of the same regular nature as that in tracings recorded in normal cases (p. 113). The alterations in the electrokymograms seemed to be essentially an expression of the prolonged emptying of the left ventricle and of the abnormal function of the aortic orifice.

In the curves from the aortic arch as well, changes were found in the configuration of the upstroke (Figs. 602-605). As a rule, the rise continued until the end of systole. A halt was sometimes present, and marked the transition into a somewhat slower upswing in the upper part. The incisura and dicrotic wave were usually diminished and were sometimes obliterated. In some cases, the diastolic limb had a curved course, convex upward.

In the curves of both the ascending aorta and the aortic arch, the onset of systolic upstroke occurred without noticeable delay. The systolic click recorded in six cases on the phonocardiogram registered simultaneously over the apex appeared concurrently with the beginning of ejection in the aorta, at at most 0.03 sec later, as disclosed by the onset of upstroke on the ascending aorta electrokymograms (553) - see Figures 604 and 605.

In two of the mild cases, the tracing of the aortic arch exhibited no significant changes, whereas that of the ascending aorta was definitely pathologic. In one case, the reverse applied.

In severe or moderately severe stenosis (see p. 659 and Figs. 602-605), the systolic upstroke in the aortic arch curves was distinctly prolonged as compared with that in the mild cases. It was nevertheless remarkable that in two of the cases of severe sub-



valvular stenosis the electrokymograms showed only moderate deviations from the normal. A continuous rise in the systolic upstroke on the ascending aorta curves was only exceptionally seen. These features are illustrated in Figure 605, in which the in-

descending limb in the tracings from the aortic arch in the two most severe case was noteworthy.

Electrokymography does not seem to provide any means of differentiating between valvular and subvalvular stenosis. In

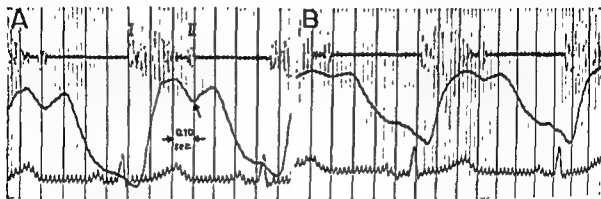

Fig. 600.—Electrocardiograms in mild aortic stenosis. Boy, aged 10 (C.M. 440427). PCG over aortic arch. Time marking, 0 10 sec between thick lines. A, ascending aorta. Tracing practically normal, but systolic upstroke ends without a distinct peak, gradient of upstroke normal. Incisura (arrow) corresponds to 2nd aortic sound B, aortic arch. Suggested rounding of upper part of contour of upstroke, protodiastolic phase preceding incisura somewhat ill-defined; no other deformities I, 1st sound, II, 2nd sound.

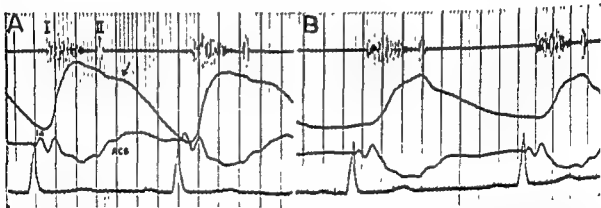

Fig. 601.—Electrocardiograms in mild aortic stenosis. Girl, aged 16 (A.W. 380913). PCG over ascending aorta. Abnormal wave low (arrow) gives a false impression of decreased gradient), diastolic wave obliterated. I, 1st sound, II, 2nd sound, Ia, presumed closure of mitral valve.

clination time is definitely prolonged, ranging from 0.16 to 0.20 sec in curves recorded from different segments of the aorta. Superimposed small vibrations in upstroke occurred only in the severe cases. The degree of reduction of the diastolic wave could not be taken as a gauge of the degree of stenosis. The position of the wave far down on the

comparative series of 20 cases of acquired aortic stenosis, the electrokymograms showed the same changes in configuration as in the congenital cases.

It is known that in aortic stenosis, as in pulmonary stenosis, a suction effect occurs in the poststenotic segment at one stage in the phase of rapid ejection, although in

verse movements of the vessel wall cannot be recorded either on border or on density electrokymograms. The probable reason is that the effect is not apparent in the peripheral segment of the vessel. The conditions at the actual site of the aortic root cannot,

reduction in the phase of isometric contraction. The same phenomenon was noted in curves recorded over the left ventricle (Fig. 603). The ascending aortic curves were also characterized by a rapid fall from the summit. The incisura and greatly reduced

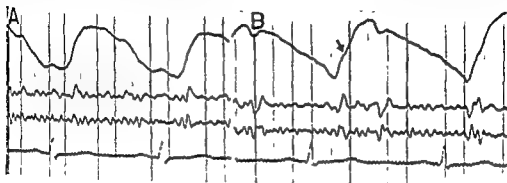

Fig. 602 — Electrocardiograms

(VS 39) Part of c prominent; diastolic wave, diastolic limb slightly convex, anacrotic inflection (arrow).

Fig. 603 — Electrocardiograms in severe subvalvular aortic stenosis. Girl, aged 14 (VS 370625)

A, ascending aorta. Small vibrations on the ascending aortic curve, which has not delay discernible anacrotic wave.

however, be evaluated by electrokymography.

In the three cases in which aortic incompetence predominated, the systolic upstroke showed the normal steep gradient in the ascending aorta curves. As opposed to the conditions in isolated stenosis, onset of upstroke was early. It was recorded at the latest 0.08 sec after the Q wave, indicating a

diastolic wave occurred far down on the descending limb. Another finding was a pre-systolic upswing in the upstroke (Fig. 607); it was probably due to the influence of aortic systole.

In the electrokymograms from the aortic arch, the incisura and diastolic wave were

valvular stenosis the electrokymograms showed only moderate deviations from the normal. A continuous rise in the systolic upstroke on the ascending aorta curves was only exceptionally seen. These features are illustrated in Figure 605, in which the in-

descending limb in the tracings from the aortic arch in the two most severe cases was noteworthy.

Electrokymography does not seem to provide any means of differentiating between valvular and subvalvular stenosis. In a

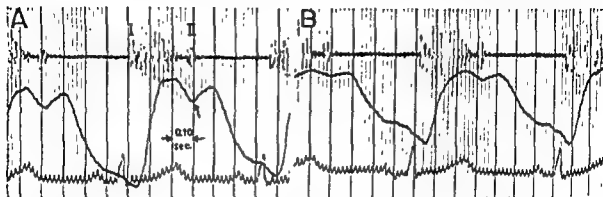

Fig. 600.—Electrocardiograms in mild aortic stenosis. Boy, aged 10 (C.M. 440427). PCG over ascending aorta. Tracing practically normal.

formities. I, 1st sound, II, 2nd sound.

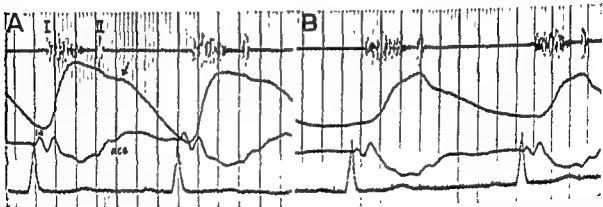

Fig. 601.—Electrocardiograms in mild aortic stenosis. Girl, aged 16 (A.W. 380913). PCG over ascending aorta. Abnormal aortic wave low (arrow). The curve gives a false impression of decreased gradient, aortic wave low (arrow).

he curve gives a false impression of decreased gradient), aortic wave low (arrow), dicotic wave obliterated I, 1st sound, II, 2nd sound; Ia, presumed closure of mitral valve

clination time is definitely prolonged, ranging from 0.16 to 0.20 sec in curves recorded from different segments of the aorta. Superimposed small vibrations in upstroke occurred only in the severe cases. The degree of reduction of the dicotic wave could not be taken as a gauge of the degree of stenosis. The position of the wave far down on the

comparative series of 20 cases of acquired aortic stenosis, the electrokymograms showed the same changes in configuration as in the congenital cases.

It is known that in aortic stenosis, as in pulmonary stenosis, a suction effect occurs in the poststenotic segment at one stage in the phase of rapid ejection, although in-

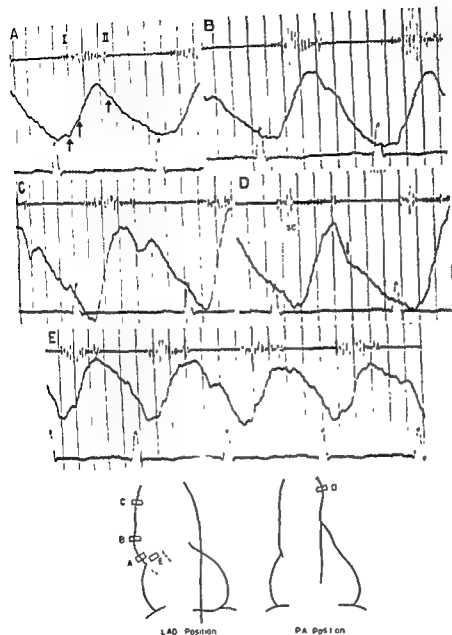

Fig. 605 — Electrokymograms in severe aortic stenosis. Boy, aged 11 (C.F. 420207) PCG over

LAO Position PA Position  
 A, anacrotic notch, incisura distinct, diastolic wave only moderately diminished. D, aortic arch  
 PCG over the apex, shows systolic click (sc) Slow systolic upstroke, incisura lies far down, in-  
 distinct diastolic wave E, density electrokymogram recorded above the aortic root. Distinct  
 anacrotic notch, incisura and diastolic wave cannot be identified The electrokymogram varies  
 somewhat in the different cardiac cycles I, 1st sound, II, 2nd sound

protodiastolic phase preceding the incisura was poorly defined. The upstroke had the same appearance as in aortic stenosis. It is unquestionable that, in certain cases, the aortic arch tracings in both aortic stenosis and in aortic incompetence may be identical.

stenosis, although it may provide some information. In severe stenosis with marked left ventricular hypertrophy, the left atrial pressure is raised; this can be established by recording the pulmonary capillary venous pressure. Any marked rise in pressure

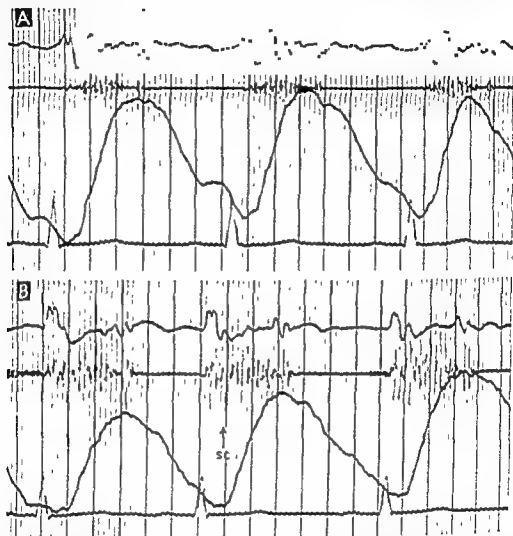

Fig. 604.—Electrocardiograms in severe aortic stenosis and coarctation of the aorta. Boy, aged 9 (L.J. 460810). PCG over aortic area in A and over apex in B. Electrocardiograms recorded over ascending aorta. Onset of upstroke 0.13 sec after Q wave. More or less continuous systolic rise. Incisura and aortic valve closure wave almost obliterated. Systolic click (SC) at onset of aortic systolic ejection.

In two cases of severe aortic stenosis, the electrocardiogram recorded over the left atrium was abnormal, indicating the presence of an impediment to atrial emptying.

#### CARDIAC CATHETERIZATION

Catheterization of the right side of the heart is of little diagnostic value in aortic

in the pulmonary circulation is present only when there is left ventricular failure.

In order to establish the degree of aortic stenosis more exactly, it is necessary to determine the pressure gradient across the orifice, as well as the stroke volume of the left ventricle. If the foramen ovale is patent, it is possible to make direct measurements of the pressure in the left ventricle



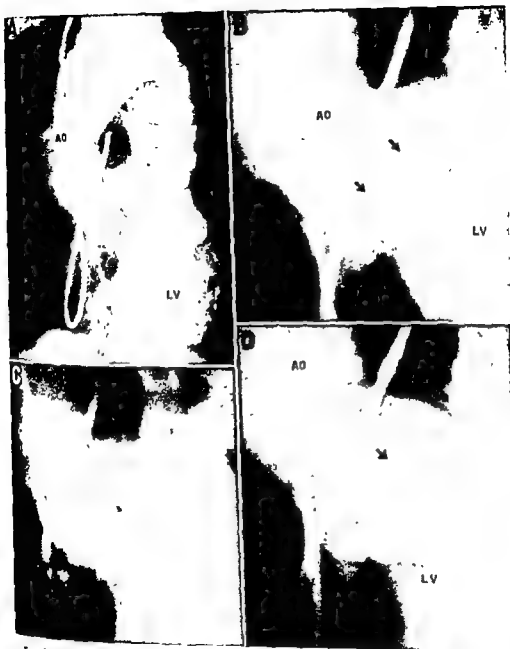

Fig 408.—Valvular aortic stenosis. Boy, aged 14 (V S. 390318). Injection into pulmonary artery. Aortic valve not outlined. During diastole: whole ascending aorta and this segment. Course of the aorta: aortic valve not outlined. AO

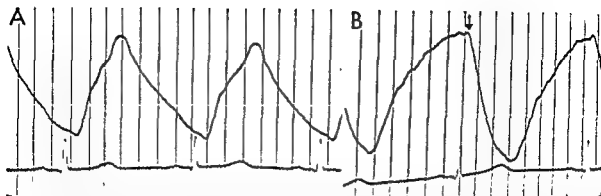

Fig. 606.—Electrolymograms in combined aortic incompetence and aortic stenosis. Boy aged 11 (K.H. 431007). A, aortic arch. Anacrotic notch, slow inclination in later part of upstroke probably representing prolongation of phase of reduced ejection, incisura and dirotic wave obliterated. Tracing shows great similarities to that in Figure 603, B. B, left ventricle. Early systolic deflection, 0.06 sec after Q wave (arrow) indicating shortening of isometric contraction phase

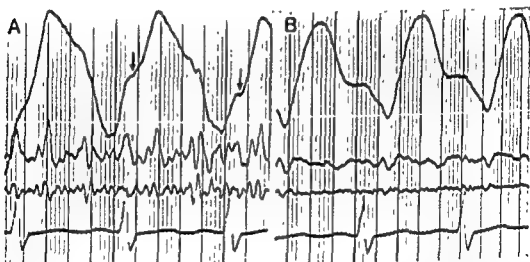

Fig. 607.—Electrolymograms in combined aortic incompetence and aortic stenosis. Boy, aged 11 (K.H. 431007). A, aortic arch. Presystolic upswing 7 sec after the Q wave, 11 sec after the Q wave. Upstroke is steep and has inclination time of 0.08 sec. Rapid fall in second half of systole. Indistinct incisura and dirotic wave B, aortic arch. Incisura and dirotic wave lie far down on diastolic limb

Fig. 608 —Valvular aortic stenosis. Row and 14 / V.C. 2002191. 1  
Aortic cusps are fused into a dome  
along dorsal side.





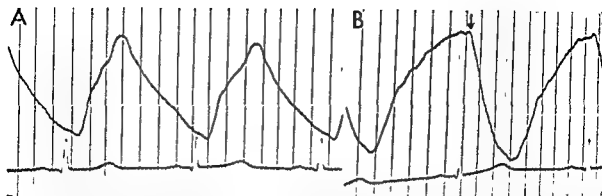

**Fig. 606.**—Electrocardiograms in combined aortic incompetence and aortic stenosis. Boy aged 9 (K.H. 431007). A, aortic arch Anacrotic notch; slow inclination in later part of upstroke probably representing prolongation of phase of reduced ejection; incisura and diastolic wave of illerated. Tracing shows great similarities to that in Figure 603, B. B, left ventricle Early systolic deflection, 0.06 sec after Q wave (arrow) indicating shortening of isometric contraction phase



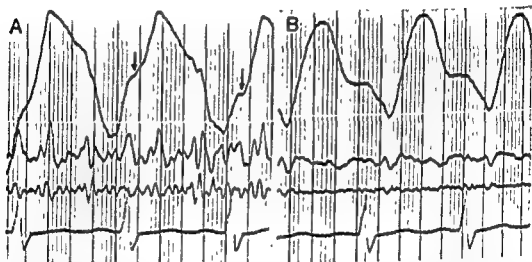

**Fig. 607.**—Electrocardiograms in combined aortic incompetence and aortic stenosis. Boy, age 11 (S.T. 470619). Frequency channels, 10 and 20 cps A, ascending aorta. Presystolic upswing probably due to atrial influence. The true upstroke (arrows) starts 0.07 sec after the Q wave, is steep and has inclination time of 0.08 sec. Rapid fall in second half of systole. Indisinct incisura and diastolic wave B, aortic arch Incisura and diastolic wave lie far down on diastolic limb

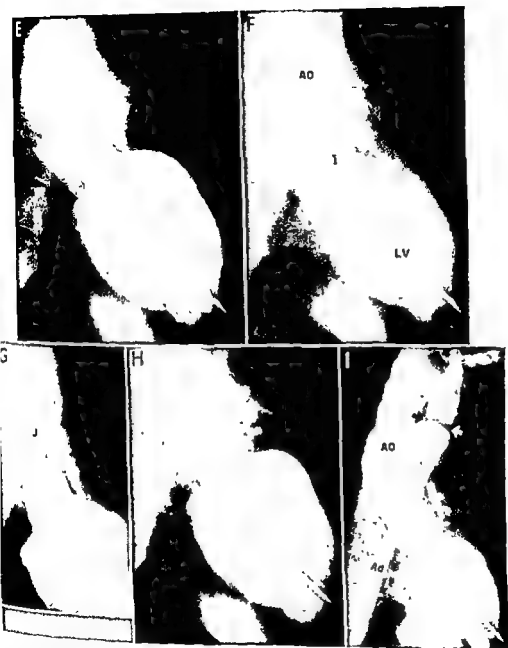

Fig. 609 (cont )



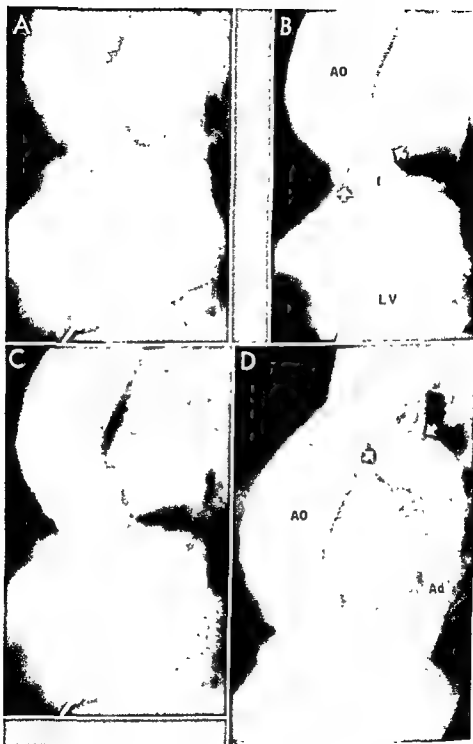

Fig. 609.—Valvular aortic stenosis and coarctation of the aorta. Girl, aged 11 (L C 460210). Percutaneous catheterization of the aorta. Coarctation of the aorta (Ad). Moderate post-stenotic dilatation of the aorta (continued).

through a catheter introduced from the right side of the heart. As a rule, left heart catheterization must be performed. After puncture of the left atrium from the back (67) or transbronchially (9, 247), a narrow catheter is introduced through the needle and advanced into the left ventricle and thence into the aorta (32, 63). Another method is to puncture the

patient was a 13-year-old boy with subvalvular stenosis, the left ventricular pressure was 185 mm Hg systolic and 15 mm end-diastolic. The other was a 5-year-old boy with valvular stenosis; the left ventricular pressure was 190/27 mm Hg.

### ANGIOCARDIOGRAPHY

formed in 11 of our cases. The pulmonary artery and pulmonary capillary venous pressure were found to be normal in all but one patient. This was a 16-year-old girl (E.I. 410918) with severe valvular stenosis, mild coarctation of the aorta, and anomalous pulmonary venous drainage, the veins from the right upper and middle lobes opening into the superior vena cava (see Angiocardiography). She died in connection with operation, and the diagnosis could be verified at autopsy. On percutaneous puncture of the left ventricle, a systolic pressure of 279 mm Hg and an end-diastolic pressure of 34 mm were recorded. The pressure gradient across the aortic valve was 146 mm Hg. The left to right shunt was 2.8 liters per minute, with systemic flow of 4.0 ( $\approx 2.8$  ml per  $m^2$  S.A.) and a pulmonary flow of 6.8 liters per minute. The left ventricular stroke volume was only 52 ml ( $\approx 36$  ml per  $m^2$  S.A.). The mean pressure in the pulmonary artery was slightly raised (24 mm Hg), but the PCV pressure was not recorded. In view of the high diastolic pressure in the left ventricle, the left atrial pressure must also have been high. Since the pressure in the right atrium was normal, the fall in pressure over the pulmonary vascular bed draining into the superior vena cava was greater than that over the normally drained part. Bronchspirometry showed that the right lung was responsible for a greater part of the total oxygen uptake than normally, indicating an increased blood flow through the right lung. Percutaneous left ventricular puncture as performed in another two cases. One

The essential prerequisite for angiocardiographic diagnosis of the nature of the impediment to outflow in valvular and subvalvular aortic stenosis, respectively, is satisfactory opacification of the left ventricle and aorta. In venous angiocardiography, the limitation of the method in this respect is particularly apparent. However, in our experience there are difficulties in demonstrating the anatomic changes even by means of the semiselective technique with injection of contrast medium into the pulmonary artery. This is partly because in the frontal or oblique projections the opacified left atrium and pulmonary veins are completely or partly superimposed on the aortic root and outflow tract of the left ventricle. Only in the lateral view is the aortic orifice depicted without superimposition of these structures. We applied the semiselective technique in three cases of aortic stenosis, but the impediment could be localized on the basis of the angiocardiograms in only one of them (Fig 608). The width of the orifice could be determined neither in the frontal nor in the lateral views nor on complementary examination in other cases.

Contrast medium directly into the left ventricle after puncturing it percutaneously. This selective method was later used by Lehman *et al* (421) in a large series, including cases of acquired aortic stenosis.

We have made such examinations in aortic and mitral disease in collaboration with Drs. V. O Björk, G. Malmström, and B. Nordenström (65). Three of our cases of congenital aortic stenosis are included in this series. It can be inferred from Figures



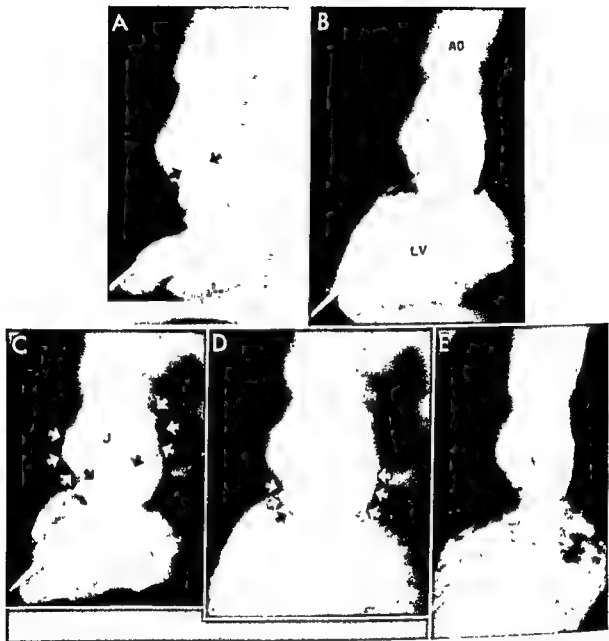

**Fig. 610.**—Subvalvular aortic stenosis. Boy, aged 13 (K S 440512). Percutaneous puncture of left ventricle (LV) and direct injection of contrast medium. In the infundibulum (arrows in D), about 1 cm below the fundibulum and bulb of aortic cusps are distinct, the outline. (Courtesy of Dr. B. Nordenstrom, Thoracic Clinic, Karolinska Sjukhuset.)



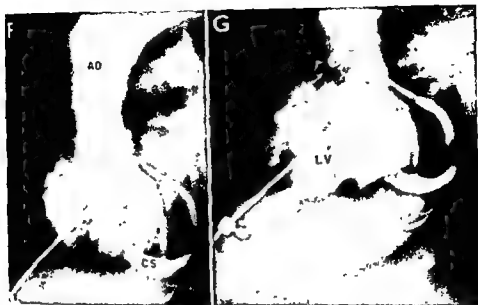

Fig 611 (cont.)



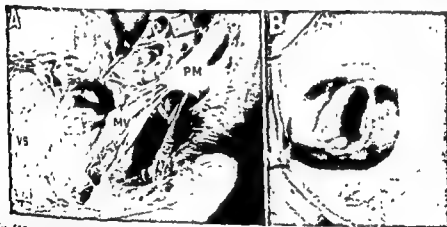

Fig 612 —Valvular aortic stenosis. The cusps are thick and partly calcified. A, view from left ventricle showing muscles and trabeculae of left ventricle. B, view from right ventricle showing aortic septum.



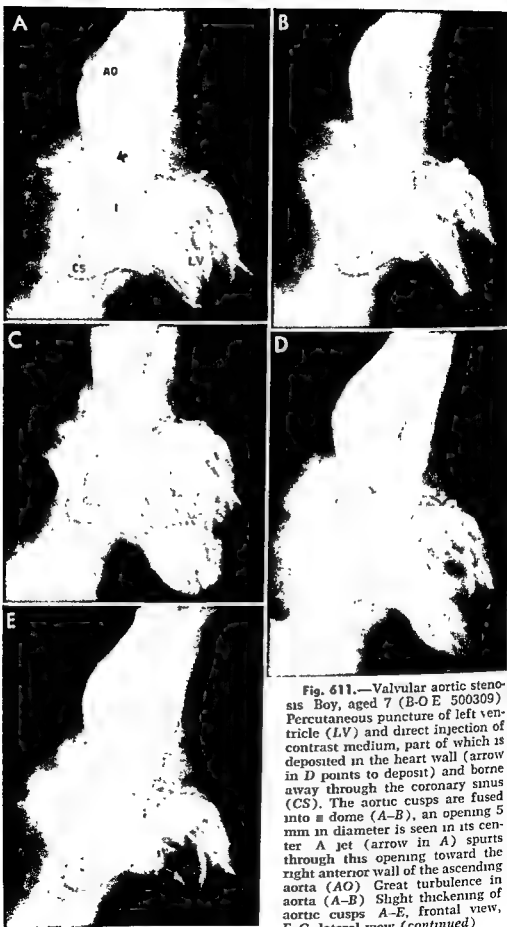

**Fig. 611.**—Valvular aortic stenosis. Boy, aged 7 (B-O E 500309). Percutaneous puncture of left ventricle (LV) and direct injection of contrast medium, part of which is deposited in the heart wall (arrow in D points to deposit) and borne away through the coronary sinus (CS). The aortic cusps are fused into a dome (A-B), an opening 5 mm in diameter is seen in its center. A jet (arrow in A) spurts through this opening toward the right anterior wall of the ascending aorta (AO). Great turbulence in aorta (A-B). Slight thickening of aortic cusps. A-E, frontal view, F-G, lateral view (continued)



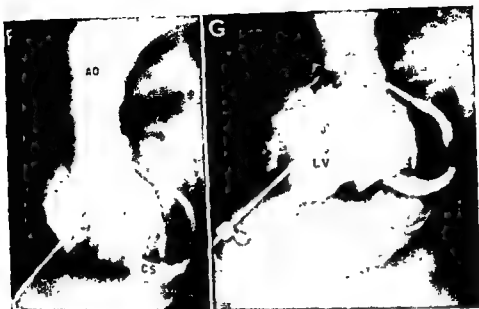

Fig. 611 (cont.)



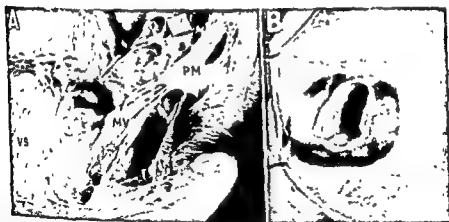

Fig. 612 — Valvular aortic stenosis. The cusps, fused into a dome with a central orifice, are dark and partly calcified. A, view from left ventricle. B, view from aorta. Great hypertrophy of wall muscles and trabeculae of left ventricle. MV, mitral valve, PM, papillary muscle, VS, ventricular septum.



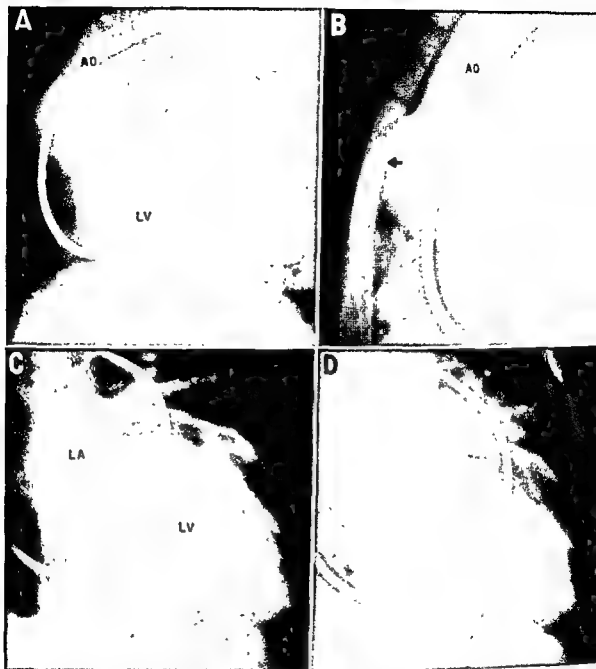

Fig. 613.—Aortic incompetence and stenosis. Boy, aged 6 (S.T. 470619) Both left ventricle and ascending aorta are greatly dilated. At arrow in B, ascending aorta is locally dilated and contiguous to the sternum. AO, aorta, LA, left atrium, LV, left ventricle

609, 610, and 611 that this method allows selective depiction of the left ventricle and aorta, so that the exact nature of the valvular or subvalvular stenosis can be established. There are reasons to believe that even mild forms of the anomaly can be detected with this form of angiocardiology. In coarctation of the aorta with suspicions of associated valvular or subvalvular stenosis, this method seems to be particularly suitable for depicting both malformations in the same examination (Fig. 609).

In one of our cases with dominating aortic incompetence (Fig. 613) in which the injection was made into the pulmonary artery, no stenosis of the aortic orifice could be visualized. It could, however, be concluded that aortic incompetence was present on the ground of the fact that the

between the ventricle and the aorta. Both the ascending aorta and the left ventricle were greatly dilated.

# 21

## Pulmonary Incompetence

WHEN THERE is a large flow through the pulmonary artery due to a left to right shunt, the orifice is often so greatly dilated that functional incompetence of the cusps arises. As an isolated malformation, pul-

tence of the cusps is not associated with such marked regurgitation as in corresponding damage to the aortic valve. Experimental studies have shown that dogs are well able to tolerate total extraction of

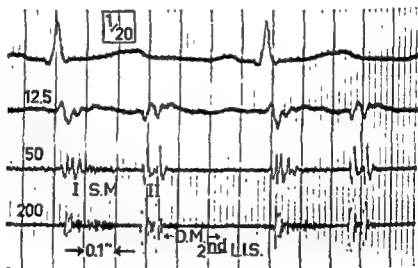

Fig. 614.—Phonocardiogram in pulmonary incompetence. Boy, aged 7 (S.A. 441115). There is a faint systolic murmur (S.M.), duplicated 2nd sound (II) and faint protodiastolic murmur (D.M.). Boxed figures denote degree of amplification, which was high in this case, owing to faintness of the murmurs, other figures denote standard frequencies of the filters.

monary incompetence is extremely rare, but several cases have been reported in recent years (18, 493, 502). Congenital absence of the pulmonary valve has also been described (141).

Since the diastolic pressure in the pulmonary artery is normally low, incompe-

the pulmonary valve during an observation period of 14 months (234).

Our series contains two patients with pulmonary valvular incompetence: a 7-year-old boy and a 9-year-old girl. They had never exhibited cardiac symptoms. On physical examination, a long diastolic

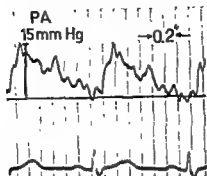

Fig 615—Same case as in Figure 614. Pressure recording from the pulmonary artery shows low diastolic pressure.

murmur was found, as well as a shorter systolic murmur with a maximum over the second left interspace. The second sound over the pulmonary area was duplicated (Fig 614). The electrocardiographic record was completely normal.

On roentgenologic examination no abnormalities were visible in the shape of the heart, and the appearance of the pulmonary artery was normal. There was no pathologic increase in the heart volume.

No shunts could be demonstrated on cardiac catheterization. The pressure in

the right ventricle was normal (20.2 and 32.8 mm Hg, respectively). The pulmonary artery systolic pressure was also normal (15.0 and 22.4 mm Hg, respectively). The diastolic level was abnormally low (Fig 615). A distinct notch was seen, followed by a fall in pressure to zero. The leak through the pulmonary valve seemed to be insignificant and had not given rise to any enlargement or hypertrophy of the right ventricle. The heart disease was diagnosed so late that it could not be stated with certainty to be congenital.

# Ebstein's Malformation of the Tricuspid Valve

**EBSTEIN'S DISEASE** is characterized by deformity of the tricuspid valve. The anterior cusp is usually normally attached to the fibrous ring surrounding the atrioventricular orifice, but the other cusps are attached to the ventricular wall. The cusps are greatly deformed and displaced downward into the ventricle. The atrium is grossly dilated and forms an enormous chamber together with the supraventricular (proximal) region of the right ventricle.

Baker *et al.* (35) have stated—on the basis of studies on the normal development of the atrioventricular valves made by Odgers (512), among others—that the anomaly presumably arises during early embryonic development. It is due to inhibition of the normal regression and retraction of connective tissue and musculature in the valvular primordium. The displacement in the attachment of the cusps of the tricuspid valve can therefore be regarded as a direct result of this abnormal process. Some post-mortem findings are illustrated in one of our cases.

and atrium. The right ventricle rested like a cap on the dorsally situated, small left ventricle. The distance from the attachment of the cusps of the tricuspid valve to the apex was 8 cm, and from the diaphragmatic surface to the pulmonary valve, 10 cm. Corresponding measurements in the left ventricle were 6 and 4 cm.

The part of the right ventricle below the valvular orifice (the distal part) was about five

cuspid valve were attached to the ventricular wall, 1 to 1.5 cm below the annulus fibrosus. The anterior cusp was smaller than the others. The cusps were fused together and formed a network with clefts of varying size. This feature, together with the presence of numerous short chordae tendineae, which limited the mobility of the cusps, must have resulted in considerable incompetence. The papillary muscles were small and at abnormal sites. There was considerable hypertrophy of the trabeculae and their arrangement was abnormal. The actual ventricular wall was fairly thin (about 2 mm), this also applied to the region forming part of the right atrium. The trabeculae of the right atrium were greatly hypertrophied. Apart from a few minute defects (Fig. 629b, D), the atrial septum was intact. The foramen ovale was closed. The left atrium was small. The mitral orifice was normal and 1.5 cm in width.

The size of the proximal and distal parts of the right ventricle varies appreciably. In most reports, the proximal part has been stated to be larger than the distal, and the former is almost invariably denoted as dilated and thin-walled (45, 238, 305, 719). Cases have, however, been described in which the distal part was also greatly dilated (68, 719), this observation agrees with the findings in our autopsy case.

Judging by the findings at autopsy, there is often incompetence of the tricuspid

he (719), but stenosis may also be present (385, 425). Clinical signs of regurgitation in the form of a pathologic venous pulse and liver pulsations are lacking; the competence has therefore been regarded of minor importance and as producing no signs until the development of heart failure (68, 238). The distensible right atrium, which is greatly dilated in Ebstein's disease, allows regurgitation of a considerable volume of blood without the

The explanation of the dilatation of the distal part of the ventricle, such as was seen in our autopsy case, appears to be tricuspid incompetence.

The malformation results in the right ventricle having difficulty in maintaining an adequate pulmonary flow. The pressure in the right atrium is raised and, if the foramen ovale is patent, a right to left shunt and cyanosis occur.

Some patients have lived to a consider-

TABLE 19 — EBSTEIN'S DISEASE. SYMPTOMS AND SIGNS IN 11 CASES

CASE	CYANOSIS ONSET	SYMPTOMS	PHYSICAL SIGNS
S. 470825 (girl, 7 yr.)	On exertion, at 1 yr	From 5 yr, easily tired, can walk fairly far, dyspnea after running	No precordial bulge, parasternal lift, faint systolic murmur over apex, distinct gallop rhythm over apex, double 2nd sound over 2nd L.I.S.
J. 450106 (girl, 7½ yr.)†	Slight on exertion, at 6 mo	Moderately disabled, never able to play like a healthy child	Slight precordial bulge, systolic thrill over apex, moderately loud systolic murmur over apex; sounds of normal intensity, opening snap of tricuspid valve, liver enlargement
N. 451028 (girl, 8 yr.)	Slight, at birth	Rapidly dyspneic and tired on exertion, no more than 3 flights of stairs	No precordial bulge, faint systolic murmur + short protodiastolic murmur over apex; nor- mal intensity of sounds, opening snap of tri- cuspid valve
SN. 410721 (girl, 12 yr.)‡	Moderate, at 7 yr	Increasingly disabled since age 7, increased fatigability, dyspnea at rest, walks maxi- mum of 50 m	Precordial bulge, parasternal lift, systolic thrill and very loud, harsh systolic murmur, maximum over apex; faint diastolic murmur over apex, presystolic murmur, acc. 1st sound, 2nd sound inaudible
L.J.L. 411229 (boy, 15 yr.)	0	None	No precordial bulge, parasternal lift, acc. 1st sound, pansystolic murmur over 4th L.I.S.
B.C. 410203 (boy, 12 yr.)	Moderate, at birth	Since birth attacks of paroxysmal tachycar- dia, moderately dis- abled, dyspneic and tired on slight exer- tion	† .

†Died one year later of heart failure

‡Died 18 months later of heart failure

appearance of any symptoms from the systemic veins (719). In several cases, the shape of the pressure curve from the right atrium has been similar to that in tricuspid incompetence (94, 294, 600). A rise in pressure in the atrium without regurgitation to the systemic veins might occur during ventricular systole by means of contraction of the proximal part of the ventricle. The wall in this part of the ventricle is nevertheless thin and is presumably of subordinate importance in this respect

able age (53, 169), but many have died in childhood. Sudden death has also been reported.

It was formerly considered difficult, if not impossible, to diagnose this disease *in vivo*. During recent years, however, several reports have appeared with detailed descriptions of a characteristic clinical picture (68, 393, 719).

Our series contains six cases of Eb-

## Ebstein's Malformation of the Tricuspid Valve

**EBSTEIN'S DISEASE** is characterized by deformity of the tricuspid valve. The anterior cusp is usually normally attached to the fibrous ring surrounding the atrioventricular orifice, but the other cusps are attached to the ventricular wall. The cusps are greatly deformed and displaced downward into the ventricle. The atrium is grossly dilated and forms an enormous chamber together with the supraventricular (proximal) region of the right ventricle.

Baker *et al.* (35) have stated—on the basis of studies on the normal development of the atrioventricular valves made by Odgers (512), among others—that the anomaly presumably arises during early embryonic development. It is due to inhibition of the normal regression and retraction of connective tissue and musculature in the valvular primordium. The displacement in the attachment of the cusps of the tricuspid valve can therefore be regarded as a direct result of this abnormal process. Some post-mortem findings are illustrated in one of our cases.

**GIRL, AGED 11 YEARS (I J. 450106, Fig 629b)**  
—Autopsy showed a greatly enlarged heart, with enormous dilatation of the right ventricle and atrium. The right ventricle rested like a cap on the dorsally situated, small left ventricle. The distance from the attachment of the cusps of the tricuspid valve to the apex was 11 cm, and from the diaphragmatic surface to the pulmonary valve, 10 cm. Corresponding measurements in the left ventricle were 6 and 4 cm.

The part of the right ventricle below the valvular orifice (the distal part) was about

cuspid valve were attached to the ventricular wall, 1 to 1.5 cm below the annulus fibrosus. The anterior cusp was smaller than the other two. The cusps were fused together and formed a network with clefts of varying size. This structure, together with the presence of numerous short chordae tendineae, which limited mobility of the cusps, must have resulted in considerable incompetence. The papillary muscles were small and at abnormal sites. There was considerable hypertrophy of the trabeculae and their arrangement was abnormal. The ventricular wall was fairly thin (about 2 mm), this also applied to the region forming part of the right atrium. The trabeculae of the right atrium were greatly hypertrophied. A from a few minute defects (Fig 629b, D), the atrial septum was intact. The foramen ovale was closed. The left atrium was small. The mitral orifice was normal and 1.5 cm in width.

The size of the proximal and distal parts of the right ventricle varies appreciably. In most reports, the proximal part has been stated to be larger than the distal, and the former is almost invariably denoted as dilated and thin-walled (45, 238, 305, 71). Cases have, however, been described in which the distal part was also greatly dilated (68, 719), this observation agreed with the findings in our autopsy case.

Judging by the findings at autopsy, there is often incompetence of the tricuspid

be misinterpreted as mitral valve disease. The similarity was particularly evident in three of our cases in which an extra sound reminiscent of an opening snap was heard over the apex (Fig. 616, B and D). Similar observations have been reported by others (72, 484). According to Grob *et al.* (305), the heart sounds are faint, this observation did not apply in our cases.

The absence of a parasternal lift in combination with cyanosis has been regarded as characteristic of Ebstein's disease (484). Our case S.N. 410721 nevertheless presented a marked parasternal lift and a precordial bulge. Right ventricular hypertrophy was evident on the ECG. Moreover, the systolic murmur was considerably louder than in the other cases (Fig. 616, C). Since no other cardiac malformation could

in one case (Fig. 616, A) a loud sound was audible in midsystole. Its occurrence, as well as that of the diastolic extra sounds, is presumably best explained on the grounds of the pathologic changes in the movements of the tricuspid valve cusps.

Peripheral edema was present in none of our cases, but one patient had an enlarged liver. She died one year after being examined by us, cardiac failure had developed rapidly, with massive edema and a pathologic venous pulse. Another patient died of heart failure 16 months after the examination.

### ELECTROCARDIOGRAPHY

Cardiac arrhythmias are extremely common in Ebstein's disease. The Wolff-Parkinson-White syndrome was present in one of our cases and has also been reported in the literature (108, 290, 294), and attacks of paroxysmal tachycardia are frequent occurrences. In our series, no other form of congenital heart disease was associated with such a high incidence of arrhythmias in the course of cardiac catheterization. The ECG is characteristic. Figure 617

shows the electrocardiograms in two of our cases.

The greatly dilated, hypertrophied right atrium results in tall, broad P waves, particularly over the right precordium. The P-Q interval is usually prolonged. In the patient who died, autopsy disclosed a greatly dilated, thin-walled right ventricle. As in right ventricular dilatation caused by a large atrial septal defect, an M-shaped QRS complex is present, although it is still more marked in Ebstein's disease. Yater and Shapiro (719) found, in histologic examinations, that the right bundle branch was not interrupted. Both R and R<sub>1</sub> are low over the right precordium. Since the right ventricle works under normal pressure, right ventricular hypertrophy should not occur. One of our patients (S.N. 410721) nevertheless exhibited both electrocardiographic and physical signs of right ventricular hypertrophy. Severe tricuspid incompetence is associated with an increased burden on the ventricle, and hypertrophy could arise on these grounds. In the case in question, the pressure curves from the right atrium and right ventricle appeared almost identical, only the amplitude being lower in the atrium. Autopsy 16 months later disclosed severe tricuspid incompetence, as well as marked muscular hypertrophy of the small, distal part of the right ventricle.

### ROENTGENOLOGIC EXAMINATION

Even a few years ago, the roentgenologic appearance in Ebstein's disease was regarded as uncharacteristic and consequently as of little value for diagnostic purposes (107, 650). Later investigations have shown that the appearance is typical, so that difficulties are seldom encountered in making a diagnosis (294). When the roentgenogram is judged against the background of the clinical findings, the diagnosis can be considered as established in the majority of cases.

The salient features are

Enlargement of the right atrium and right ventricle

Sparse vascularity of the lungs and, in most



stein's disease, all diagnosed *in vivo*. In addition, a roentgenologic examination was made of one adult patient from another hospital.

### CLINICAL FEATURES

The chief symptoms and signs in our cases are assembled in Table 19. More than

increased working capacity (550 kgm per minute).

### PHYSICAL SIGNS

Physical signs are by no means characteristic. A systolic murmur over the apex (Fig. 616) is the most constant finding and has been reported in practically all the pub-



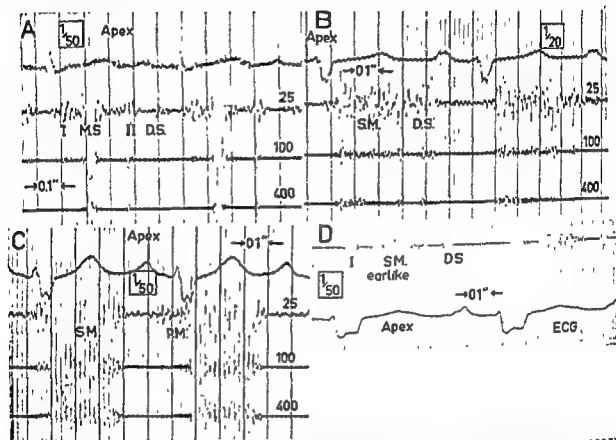

cases of Ebstein's disease. A, girl, aged 7 (L.S. 470825). B, faint diastolic sound (DS) recorded over the apex. C, murmur (SM) and an extra diastolic sound (DS) recorded over the apex. D, a very loud systolic murmur (SM) and faint presystolic sound (PS) recorded over the apex. Boxed figures denote degree of amplification of the filters.

slight cyanosis was present in only two cases and had appeared fairly late in one of them.

All but one of our patients were distinctly disabled. The most common symptoms were increased fatigability and dyspnea. One patient, a 15-year-old boy (L.J.L. 411229), had no symptoms, but the exercise tolerance test showed moderately de-

pressed cases. Tricuspid incompetence seems to be the most plausible explanation for the murmur. Since the cusps of this valve lie far to the left, the sound phenomenon is heard and recorded best over the apex. A diastolic murmur appears to be more uncommon but was audible in most of our cases. In two it was presystolic (Fig. 616, C). Consequently, the condition is apt to

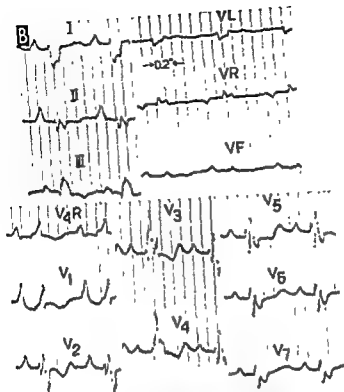

Fig 617 (cont.).—B, girl, aged 8 (I J 450106) High, peaked P waves over right precordium. Right bundle-branch block with probable right ventricular hypertrophy.



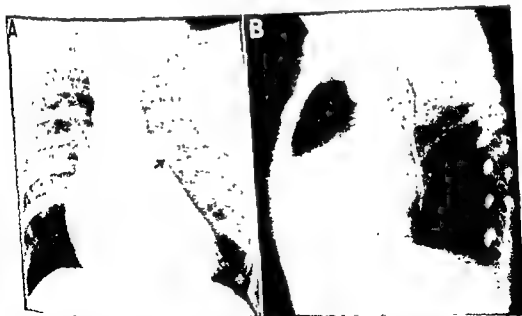

Fig 618.—Ebstein's disease Girl, aged 6 (LS 470825) Considerable dilatation of right atrium and ventricle. Long contiguity of surface of ventricle to anterior wall of the thorax. In A, the main trunk of the pulmonary artery can be identified (arrow) Centrally and peripherally, great reduction in vascularity of the lungs. Aorta is narrow

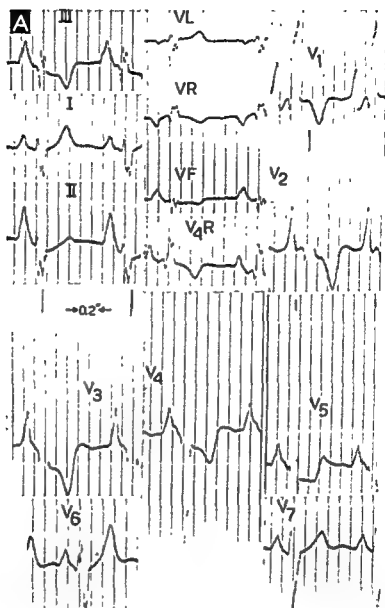

Fig. 617.—Electrocardiograms in Ebstein's disease. A, girl, aged 12 (S.N. 410721). High, peaked P waves, predominantly over right precordium. Right ventricular hypertrophy and right bundle-branch block, with secondary S-T and T changes over right precordium (continued).

cases, lack of the normal prominence of the pulmonary artery

As a rule, a narrow aorta

We made roentgenologic examinations of seven patients: six children and one adult.

Enlargement of the right atrium was considerable and sometimes enormous (Figs. 618–622). All parts of the atrium, including the appendage, were dilated. Since the dilatation was in the forward, upward, and lateral directions, there was a great increase in the contiguity of the surface to the

wall of the thorax. In some cases, the atrium extended to the level of the aortic arch, and its lateral border was long and curved. The dilatation also involved the posterior segment of the atrium, which usually formed the whole or the greater part of the posterior border of the heart in the lateral projection. Angiocardiography and cardiac catheterization showed that the valvular plane lay far to the left

The pulsations over the atrium are usually small, a feature that has been par-

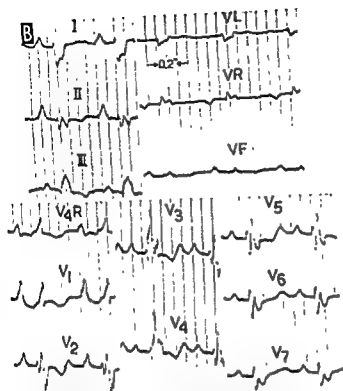

Fig. 617 (cont) —B, girl, aged 8 (I J 450106) High, peaked P waves over right precordium  
 1st bundle-branch block with probable right ventricular hypertrophy



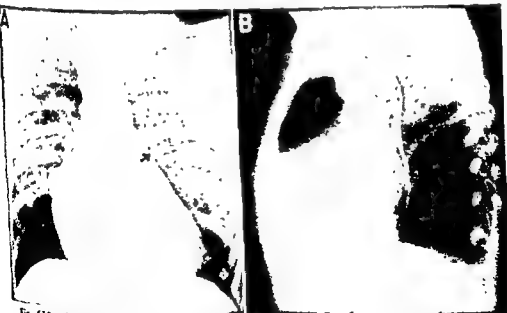

Fig. 618 —Ebstein's disease Girl, aged 8 (LS 470825). Considerable dilatation of right  
 atrium and ventricle. Long contiguity of surface of ventricle to anterior wall of the thorax. In A,  
 the main trunk of the pulmonary artery can be identified (arrow). Centrally and peripherally,  
 great reduction in vascularity of the lungs. Aorta is narrow.

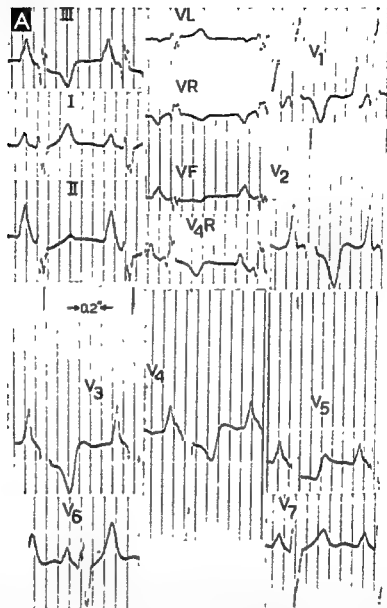

Fig. 617.—Electrocardiograms in Ebstein's disease. A, girl, aged 12 (S N. 410721) High peaked P waves, predominantly over right precordium Right ventricular hypertrophy and right bundle-branch block, with secondary S-T and T changes over right precordium (continued).

cases, lack of the normal prominence of the pulmonary artery

As a rule, a narrow aorta

We made roentgenologic examinations of seven patients: six children and one adult.

Enlargement of the right atrium was considerable and sometimes enormous (Figs. 618-622). All parts of the atrium, including the appendage, were dilated. Since the dilatation was in the forward, upward, and lateral directions, there was a great increase in the contiguity of the surface to the

wall of the thorax. In some cases, the atrium extended to the level of the aortic arch, and its lateral border was long and curved. The dilatation also involved the posterior segment of the atrium, which usually forms the whole or the greater part of the posterior border of the heart in the lateral projection. Angiocardiography and cardiac catheterization showed that the valvular plane lay far to the left.

The pulsations over the atrium are usually small, a feature that has been pa-



Fig 621.—Ebstein's disease. Girl, aged 12 (S N 410721). Right atrium and ventricle are still more dilated than in Figures 618–620, so that the shape of the heart differs to some extent

ticularly stressed by Engle *et al.* (238). Increased presystolic pulsations were, however, observed by Blacket *et al.* (68) and by Wright *et al.* (717). Among the factors on which the size of the pulsations depend are the volume of the atrium, the degree of tricuspid incompetence, the end-diastolic pressure in the right ventricle, and possible cardiac failure and atrial arrhythmia. Consequently, individual variations are to be expected.

In our patients, the pulsations were not enlarged, and in three cases they were distinctly small. The electrokymogram showed no increased presystolic activity. There was strikingly early systolic expansion of the atrial wall in four of them (see p. 687).

The infundibulum of the right ventricle was greatly dilated. In advanced cases the sinus region also was so markedly dilated that the whole of the left border of the heart



Fig. 619.—Ebstein's disease. Girl, aged 8 (I.N. 451026). Dilatation of right atrium and ventricle more marked than in Figure 618. Infundibulum is so dilated that it overlaps the whole main trunk of the pulmonary artery. Greatly reduced vascularity of lungs, very narrow aorta.

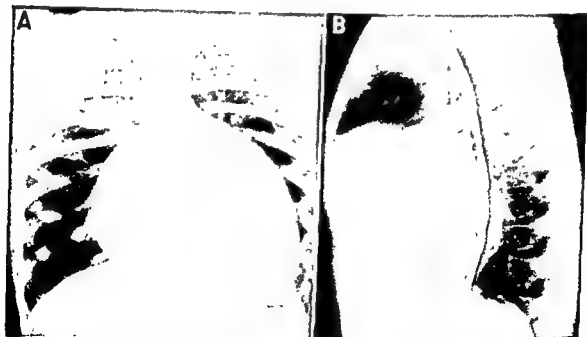

Fig. 620.—Ebstein's disease. Girl, aged 9 (I.J. 450106). see Figure 629. Enormous dilatation of right atrium and ventricle, forming the whole anterior part of the heart. In B, the atrial appendage fills the space between infundibulum and anterior thoracic wall. Left ventricle and aorta, greatly decreased in volume, lie dorsally. Marked reduction in vascularity of the lungs, aorta extremely narrow.



Fig 621 —Ebstein's disease. Girl, aged 12 (S N. 410721) Right atrium and ventricle are still more dilated than in Figures 618-620, so that the shape of the heart differs to some extent

ticularly stressed by Engle *et al.* (238). Increased presystolic pulsations were, however, observed by Blacket *et al.* (68) and by Wright *et al.* (717). Among the factors on which the size of the pulsations depend are the volume of the atrium, the

In our patients, the pulsations were not enlarged, and in three cases they were distinctly small. The electrokymogram showed no increased presystolic activity. There was strikingly early systolic expansion of the atrial wall in four of them (see p 687).

The infundibulum of the right ventricle was greatly dilated. In advanced cases the sinus region also was so markedly dilated that the whole of the left border of the heart

Consequently, individual variations are to be expected



was prolonged, curved and displaced laterally (Figs. 619-622). The anterior surface of the heart showed extensive contiguity to the thoracic wall, caused by both the right atrium and the right ventricle.

The pulmonary artery usually lacks prominence; comparisons with the angiocardigrams show that it is largely masked by the greatly dilated infundibulum. Pulmonary artery electrokymograms could, however, be recorded in all five patients examined, although in the advanced cases

arch is the only part of the aorta to be projected above the enlarged heart. The impression in the esophagus made by the narrow aortic arch is shallow.

Enlargement of the heart is an almost constant feature, and the heart volume may amount to three to four times the normal volume.

In all seven of our cases, the roentgenogram was characteristic of Ebstein's disease. The individual differences in the outline are mainly to be ascribed to the

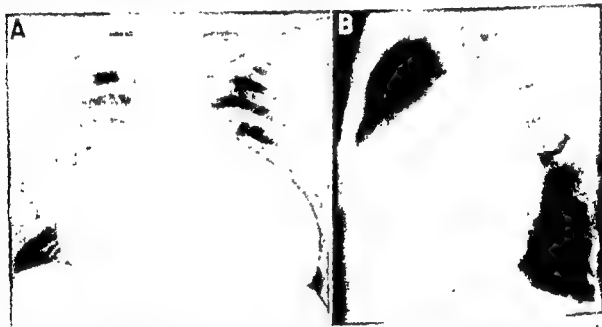

Fig. 622.—Ebstein's disease. Man, aged 42 (M.S. 120124). Shape of the heart resembles that in Figure 621. Dilatation of the right atrium and ventricle is still more pronounced (see Figs 618-621).

only tracings over a short segment were obtained. The caliber of the pulmonary artery cannot be evaluated by ordinary roentgenologic examination, and only in the mildest of our cases (Fig 618) did it appear distinctly. The pulsations were small. The vascularity of the lungs was extremely sparse, in several cases it was grossly reduced. Vascularity has been stated to be normal in less advanced and in mild cases (68, 294).

In most cases the aorta is narrow. As a rule, only the superior segment of the ascending aorta is visualized, owing to overlapping by the enlarged right atrial appendage. In extreme cases (Fig 622) the

variation in size of the right atrium and ventricle. The most advanced form of the malformation was seen in the adult patient and the least pronounced changes in the youngest patient

A similar roentgenologic appearance, characterized by dilatation of the right atrium and ventricle, decreased prominence of the pulmonary artery and reduced vascularity of the lungs, is seen in valvular pulmonary stenosis with heart failure. The poststenotically dilated pulmonary artery is then masked by the greatly dilated infundibulum.

From the purely roentgenologic standpoint, the appearance also shows great simi-

to that in exudative pericarditis. Differences are nevertheless present. In exudative pericarditis, the pulsations are exceedingly small over all parts of the heart. It is true that in Ebstein's disease these pulsations may be small over the right atrium, but they are of ordinary size over the left ventricle. Further, a narrow aorta is not a feature of Ebstein's disease. In contrast to exudative pericarditis

emptying. These changes in the shape of the pulsations were interpreted as an effect of tricuspid incompetence. For some reason this did not appear in the tracings from the auricular appendage, which were of normal appearance.

In two other cases (Fig. 625), a marked upstroke occurred before the Q wave in the right atrial tracing. The upstroke was followed, shortly after the R wave, by a deep

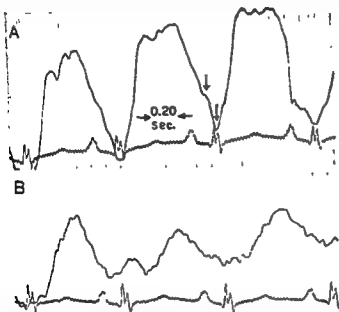

Fig. 623—Electrocardiograms of right atrium in Ebstein's disease. Girl, aged 8 (IM 451026). A, body of atrium. Curve is characterized by an early upstroke, starting at QRS, a plateau shape during ventricular systole and an unimpeded phase of emptying. No prolongation of atrial systole (between arrows). B, auricular appendage. Normal tracing.

### ELECTROKYMOGRAPHY

A study was made of five cases. Particular interest was focused on the pulsations over the right atrium. Their appearance varied somewhat in every case, and variations also occurred in different parts of the atrium. No increased presystolic activity was recorded.

In two cases (Figs. 623 and 624) the main upstroke in the atrial tracing started at the QRS in the ECG, and the course was slightly peaked or horizontal during ventricular systole. In early diastole, it was succeeded by a rapid and deep phase of

deflection. Similar curves were recorded over most segments of the atrium. They could not be explained on the basis of tricuspid incompetence and must presumably be ascribed to abnormal movements of the atrium as a whole. The possibility of such positional effects has been pointed out by Soloff *et al.* (617).

In a third case, there was a complete difference between the shape of the electrokymogram of the auricular appendage and of that recorded over the segment which possibly corresponded to the part of the right ventricle incorporated with the atrium (Fig. 626). The former showed an ordinary

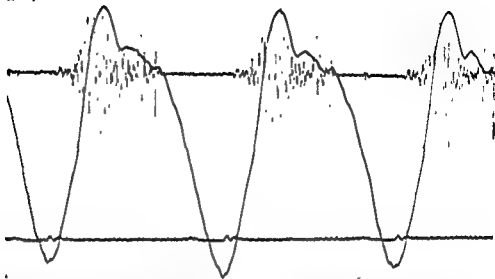

Fig. 624.—Electrokymogram of the right atrium in Ebstein's disease. Boy, aged 15 (L.J.L. 411229). PCG recorded over tricuspid area. The curve is characterized by an early upstroke, starting at QRS, it ends in early systole in a peak, coinciding with the maximum of the systolic murmur. During the rest of systole, a suggested plateau, in diastole, a marked emptying phase

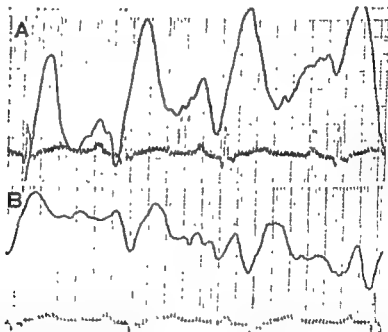

Fig. 625.—Electrokymograms of right atrium in Ebstein's disease. Girl, aged 7 (L.S. 470825). A, body of atrium. Main upstroke starts before Q, early-systolic collapse, atrial systole of normal duration. B, auricular appendage. Curve has the same general appearance as that in A.

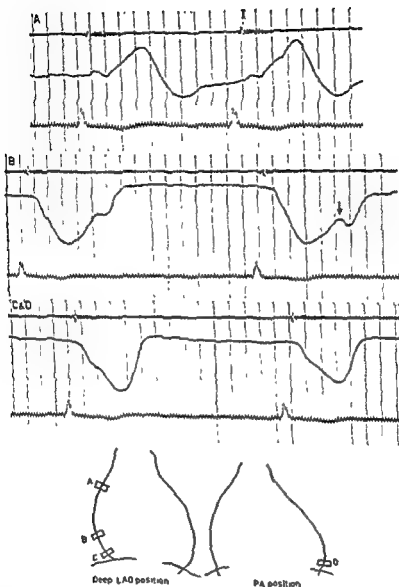

Fig 62A Electrophysiological recordings (see scheme) showing fibrillation of normal rhythm

filling phase during ventricular systole, whereas the latter had the shape of an abnormal ventricular curve and was characterized by a rapid filling phase in early diastole, ended abruptly by a limb with a lengthy horizontal course. The appearance was thus the same as that characterizing the ventricular electrokymogram in con-

were slightly abnormal in three cases, but the alterations were entirely uncharacteristic.

### CARDIAC CATHETERIZATION

The performance of cardiac catheterization in Ebstein's disease is associated with severe cardiac arrhythmias, particularly

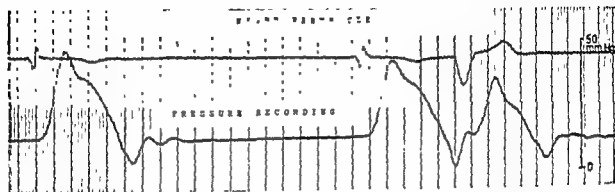

Fig. 627.—Man, aged 42 (M.S. 120124). Pressure curve from lower part of right atrium, proximal to cusps of the tricuspid valve. Appearance is the same as in constrictive pericarditis. Systolic pressure 48 mm Hg, diastolic 15.

TABLE 20.—EBSTEIN'S DISEASE: RESULTS OF CARDIAC CATHETERIZATION IN 6 CASES\*

CASE	O <sub>2</sub> CONTENT, VOL. %							ARTERIAL O <sub>2</sub> Sat. %	O <sub>2</sub> CAP VOL. %	PRESSURE, MM Hg				
										RV		PA		
	SVC	IVC	RA	RV	PA	PV	LA			RA Mean	Syst	End- diast	Syst	Diast
SN 410721	12.2	11.7	11.9	10.8	—	—	—	85	23.4	15	33	9	27	17
IJ 450106	11.3	11.1	10.9	10.2	10.4	—	—	90	22.2	14	36	6	24	7
IN 451026	10.3	11.6	11.3	11.3	11.3	—	—	94	19.1	13	23	8	24	8
LS 470825	10.0	—	10.5	10.6	10.6	—	—	81	19.5	—	14	5	13	7
LJL 411229	11.4	12.8	11.4	11.6	11.3	—	—	97	17.6	4	16	4	13	4
BC 440203	12.9	16.0	14.4	14.8	14.6	20.1	17.9	90	20.5	6	33	7	28	9

\*For abbreviations see Table 1, p 119

strictive pericarditis. Similar curves were recorded over the apex, which belonged to the right ventricle. The curves indicate rapid dilatation of the ventricle, and of the part of it incorporated with the atrium, to maximal filling, and of its persistence for the rest of diastole. The pressure curves were also in agreement with those usually recorded in constrictive pericarditis (Fig 627).

The pulmonary artery electrokymograms

when the catheter passes through the tricuspid orifice. Continuous supervision of the electrocardiogram is therefore of prime importance. Some authors have stated that the examination is associated with great risks for the patient (393, 459, 502).

On the basis of the position of the catheter, it is possible to demonstrate conclusively the enormous enlargement of the right atrium and the abnormal position of the tricuspid orifice. The catheter coils up

in the atrium and the borderline between it and the right ventricle can be recognized. In the frontal projection, this borderline appears abnormally far to the left. The right ventricle lies anteriorly, as usual, and the infundibulum is also at the ordinary site.

be done in our six cases. The results are shown in Table 20. In all but the mildest case, the pressure in the right atrium was increased, and in four cases a rise in pressure occurred during ventricular systole, indicating tricuspid incompetence. The end-

Fig 628.—Ebstein's disease. Girl, aged 8 (I.N. 451026). Pressure recordings from pulmonary artery (PA), right ventricle (RV) and right atrium (RA). Atrial and ventricular curves are strikingly similar, and no distinct transition can be seen on the withdrawal curve. Atrial curve shows signs of tricuspid incompetence.



Fig 629a.—Ebstein's disease. Girl, aged 11 (I.J. 450106). Contrast medium was injected into right atrium. Right atrium and ventricle are enormously dilated. On the serial exposures, it can be seen how the highly diluted contrast medium flows back and forth between the two chambers.

may be difficult to obtain a pressure reading from the right ventricle. The catheter is apt to be repelled into the atrium during ventricular systole. Arrhythmia may sometimes prevent completion of the reading. Complete catheterization of the right side of the heart and the pulmonary artery could

diastolic pressure was high in the right ventricle. The systolic rise in pressure had a distinct appearance, with a short phase of ejection. No sudden change in the shape of the curve was seen on withdrawal of the catheter from the ventricle to the atrium (Fig 628).

Decreased arterial oxygen saturation was

present in four patients, probably due to a small right to left shunt through a patent foramen ovale, verified in one case. One of these patients had become cyanotic at the age of 7 years. The reason seemed to be successive dilatation of the right atrium, the foramen ovale then became larger, with a concurrent rise in pressure in the right atrium. In case I.N. 451026, the cyanosis was clearly of the peripheral type, owing to

the low cardiac output. The arteriovenous oxygen difference was large.

### ANGIOCARDIOGRAPHY

When typical clinical features and a characteristic roentgenologic picture are present, the indications for angiocardio-graphic examination in this condition are only relative. The anatomic and functional

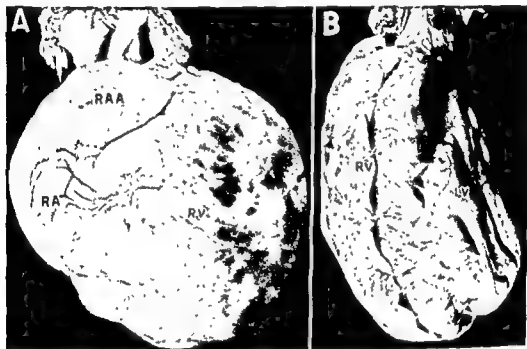

Fig. 629b.—Same case as in Figure 629a. Right atrium and ventricle are enormously en-

larged (upper and right arrows in D) Cusps of the tricuspid valve are greatly deformed, the medial and posterior cusps are fused into a funnel with a single, large opening at the bottom (I in D and E) Margins of the cusps are thickened, and a network of strands extends toward the walls of the right ventricle (E) The greater part of the anterior cusp is free. This results in two communications between the right atrium and ventricle (1 and 2 in D-F) After severing of the fused part between the medial and posterior cusps, the three cusps together form a wide tube (G), which is attached to the ventricular wall just over 1 cm below the annulus fibrosus In H, the heads of the pins mark the lower margin of the annulus fibrosus, arrow points to the marginal attachment of the cusps to the muscle wall The chordae tendineae are small and some are lacking Structure of the right ventricle is completely altered. Actual papillary muscles are lacking The thick muscular ridges, seen in the left region of the right ventricle (M in E), are probably abnormal papillary muscles The trabeculae are greatly hypertrophied and their course is entirely abnormal No thickening of the actual wall musculature Pulmonary artery is narrow, the valve normal (left lower arrow in D). AF, annulus fibrosus; F, fused part of tricuspid valve; FoO, fossa ovalis; RA, right atrium, RAA, right auricular appendage, SVC, superior vena cava; RV, right ventricle; LV, left ventricle (continued).

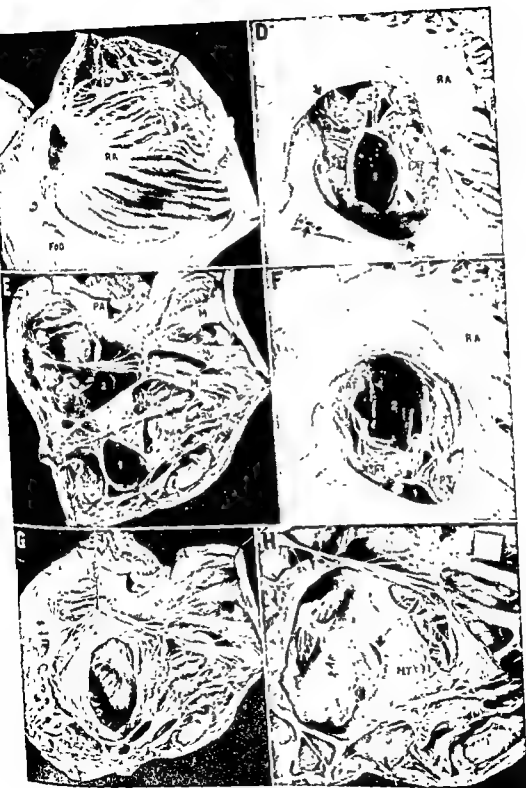

Fig 629b (cont )





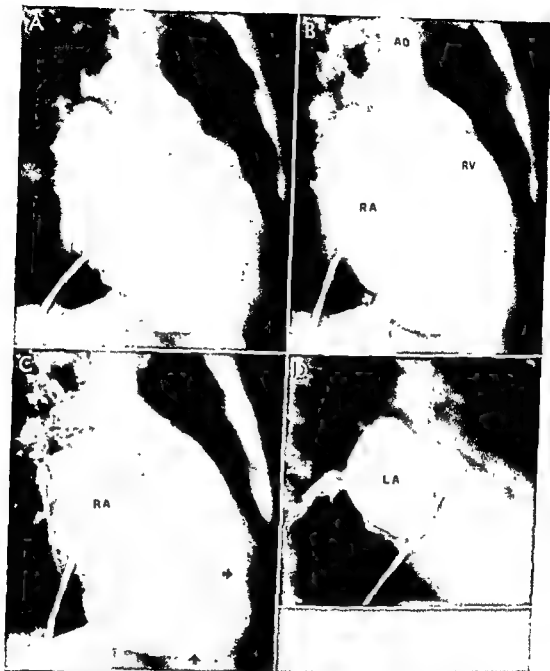

Fig. 630.—Ebstein's disease. Boy, aged 11 (BC 440203) An indentation in the outline (arrow in B) marks the border between the large right atrium (RA) and the right ventricle (RV) The tricuspid valve originates far down in the ventricle (lower arrow in C). The right atrium and the portion of the ventricle incorporated with it are seen in A, here, the contrast medium has reached the valvular plane In C, the sinus region of the ventricle is also opacified, so that both sides of the tricuspid valve are outlined (cf. E) and the valve (upper arrow in C) is distinctly visualized Left atrium (LA) small AO, aorta



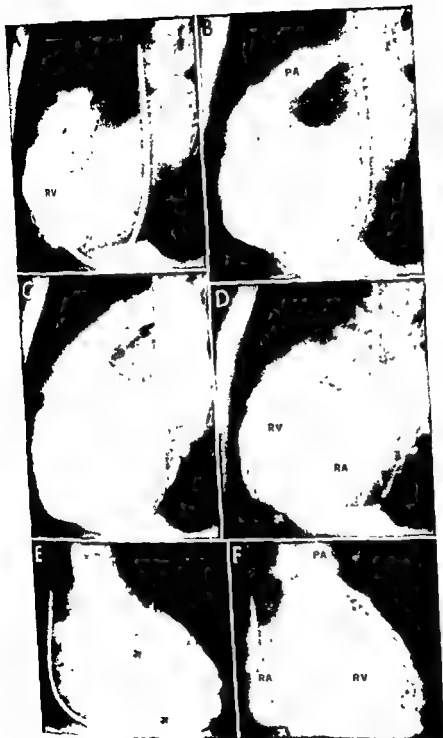

Fig. 631.—Echocardiography. (A-D) Contrast medium injected into the right ventricle (RV) and regurgitation of contrast medium into the right atrium (RA). The tricuspid valve is in the sagittal plane, arrow in F points to the site of reduced flow. A-D, lateral views; E-F, frontal view.

data that can be provided by angiocardiology are of limited value, particularly since surgical correction of the tricuspid anomaly has not hitherto been successful. Moreover, it has been questioned whether angiocardiology is not associated with greater risks in this condition than in most other forms of heart disease. Several deaths have been reported in direct connection with this examination.

A typical angiocardigraphic picture, in which the right atrial enlargement, as well as the abnormal site of the tricuspid valve and the "atrialized" portion of the right ventricle appear, was described in 1951 by Soloff *et al.* (617). Similar observations have been made by other authors (68, 393, 459). These features are not, however, constant. Their depiction is hampered by dilution of the contrast medium in the usually greatly dilated right atrium, regurgitation in the tricuspid orifice—which further decreases opacification—and the inappreciable thickness of the tricuspid valve. When there is a right to left shunt, the left side of the heart is depicted simultaneously with the right atrium and ventricle, so that the details of the tricuspid region become still more difficult to identify.

In three of our cases the contrast medium was injected into the right atrium. The enormous enlargement of this chamber in one of them is seen in Figure 629a. In the right ventricle, there was marked dilatation of the infundibulum and the sinus region. Displacement of the tricuspid valve

could be established in all three cases, but: the "atrialized" portion of the ventricle could not be delimited. It is seen in Figure 630 that on emptying of the right atrium, the infundibulum of the right ventricle and the pulmonary artery are opacified before the sinus region of the ventricle; this is to be ascribed to the abnormal arrangement of the tricuspid leaflets. A right to left shunt on the atrial level was present in one of these cases. No noteworthy cardiac arrhythmias occurred on injection of the contrast medium or after it.

In the fourth case, the contrast medium was injected into the right ventricle, in order to depict it selectively and to demonstrate directly the regurgitation in the tricuspid valve. The enlargement of the right ventricle and displacement of the tricuspid valve are shown in Figure 631. The massive leakage into the right atrium is considerably greater than can be explained by the presence of the catheter in the orifice, and presumably is due to the incompetent, abnormally situated tricuspid valve. No disturbances in heart rhythm were produced by introduction of the catheter into the ventricle. Injection of contrast medium into the right ventricle is warranted only when this applies. In this case, injection caused only a few extrasystoles. Slow emptying of the right atrium was a feature common to all four cases. The pulmonary artery was well visualized in the two relatively mild cases and was only sparsely opacified in the other two.

IN TRICUSPID atresia, all venous blood passes from the right atrium to the left atrium, usually through a patent foramen ovale. A large atrial septal defect is sometimes present. The arterial and the venous blood are completely mixed in the heart and, from the functional standpoint, there is a cor triloculare biatriatum. The right atrium is dilated and hypertrophied, owing to difficulties in emptying. The foramen ovale is seldom as wide as a normal tricuspid orifice. The left atrium and left ventricle are also enlarged, and the mitral orifice becomes dilated on account of the large blood flow. The right ventricle, in contrast, is small, and Taussig (650) has therefore denoted these cases as underdeveloped right ventricle. It was this feature that she regarded as characteristic of the roentgenologic appearance and the electrocardiogram.

The pulmonary circulation is usually maintained by the pulmonary artery, which in most cases takes its origin from the underdeveloped right ventricle, thus, in turn, receives blood through a ventricular septal defect. The pulmonary flow is generally decreased, either because of pulmonary stenosis or owing to the fact that the ventricular septal defect is so small that it impedes the flow. Pulmonary atresia is sometimes present, in this event, the lungs receive blood from the aorta, through a patent ductus or collaterals. The right ventricle is then a blind pouch which com-

municates only with the left ventricle or comprises a separate, entirely closed cavity which may be so small that it is easily overlooked at autopsy. Microscopic examination may be required to demonstrate its existence (216).

Tricuspid atresia may be combined with transposition of the great vessels. This is of no consequence from the functional viewpoint, since the venous and the arterial blood are completely mixed. Astley *et al* (26) were unable to note any difference between the findings in cases with and without transposition. The factor of essential importance is the distribution of the blood between the pulmonary and the systemic circulation. Pulmonary stenosis may be present irrespective of whether the great vessels are at the normal site or are transposed.

Our series contains 14 cases of tricuspid atresia. In four, the diagnosis was verified at autopsy. Cardiac catheterization and angiocardiology were performed in 10 cases, and venous angiocardiology alone, in an additional two cases.

#### CLINICAL FEATURES

The age distribution, anatomy of the malformation, and most important signs, symptoms, and findings are recorded in Table 21.

The symptoms vary according to the size of the pulmonary flow. One of our patients

TABLE 21.—TRICUSPID ATRESIA: ANATOMY OF MALFORMATIONS, SIGNS, SYMPTOMS, AND CLINICAL FEATURES IN 14 CASES

CASE	OTHER MALFORMATIONS*	GENERAL CONDITION	CYANOSIS	LIVER ENLARGEMENT	MURMUR	VASCULARITY OF LUNGS (X-RAY EXAM)
Y.W. 540101 (girl, 2 wk.)	Autopsy: Pulm. atresia + underdev RV + patent foramen ovale + pat. ductus arteriosus	Sudden death at age 2 mo	Severe since birth	0	0	Decreased
S.L. 530307 (boy, 7 mo)	Autopsy: Pulm. atresia + underdev. RV + VSD + ASD + patent ductus arteriosus + mirror-image dextrocardia	Relatively good development; acute exacerbation with infection, death at age 1 yr	Severe since birth	0	0	Decreased
M.C. 520907 (girl, 2 mo.)	Autopsy + Angio: Patent foramen ovale + small VSD + underdev. RV	Attacks of cyanosis, unconsciousness; death at age 3 mo.	Severe since birth	Slight, no pulsations	Faint systolic	Decreased
G.H. 490707 (girl, 3½ yr)	Cath + Angio: Pulm atresia† + ASD + pulm. circ. via bronchial arteries†	Walks only about 10 m	Severe since birth	Moderate; pulsating	Harsh systolic (grade 4) 2nd L I S.	Decreased
P.C. 500324 (boy, 3½ yr.)	Cath. + Angio: ASD + wide VSD + underdev. RV + pulm stenosis + transpos. of aorta	Walks only 100 m	Severe since birth	0	Harsh systolic (grade 4) 2nd L I S.	Decreased
A.E. 530130 (girl, 1 yr 1 mo)	Cath. + Angio: ASD + wide VSD + underdev RV; no pulm. stenosis	Poor weight gain; gen'l condition good	Slight on exertion	0	Harsh systolic (grade 4) 3rd L I S	Normal
H.M. 460212 (boy, 6¼ yr)	Angio: ASD + transpos of PA and aorta, both take origin from LV + no RV identified	Walks over 1,000 m	Moderate since birth	Slight; no pulsations	Harsh systolic 3rd R I S	Slightly increased
I.K. 531109 (girl, 7 mo)	Cath + Angio + Autopsy: Patent foramen ovale + small VSD + underdev RV	Attacks of cyanosis, death postop at age 7 mo	Severe since age 5 mo	Moderate; no pulsations	Harsh systolic apex	Decreased
H.K. 530209 (boy, 1 mo)	Cath + Angio: ASD + VSD + transpos of PA and aorta + pulm stenosis	Attacks of cyanosis, tube feeding, death at age 5 mo	Severe since birth	Moderate, no pulsations	Faint systolic	Decreased

\*Cath = cardiac catheterization Angio = angiocardiology

†Verified at operation

survived only two months, whereas another was alive at 13 years of age and was only moderately disabled. Patients have been known to reach adult age (108). The arterial oxygen saturation is decreased, but with a large pulmonary flow, it is not invariably so severe that cyanosis develops.

sible for the murmur. The second sound is usually pure, since the pulmonary component is entirely lacking (in pulmonary atresia) or is so faint that it cannot be detected (in the presence of decreased pulmonary flow). In one case (A.E. 530130) with normal vascularity of the lungs, both the

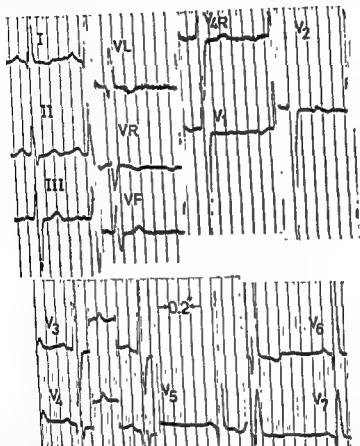

Fig 432.—Electrocardiogram in tricuspid atresia. Boy, aged 6 (H.M. 460212). Transposition of pulmonary artery and aorta, but both take their origin from the left ventricle. Right ventricle could not be identified.

Two of our patients exhibited only slight cyanosis. The majority nevertheless showed marked cyanosis from birth.

The physical signs are not characteristic. A precordial bulge was present in none of our cases. There may be no murmur whatever, but a systolic murmur is often heard and may be very loud. It has no typical localization. Both a ventricular septal defect and pulmonary stenosis may be respon-

sible for the murmur. The second sound is usually pure, since the pulmonary component is entirely lacking (in pulmonary atresia) or is so faint that it cannot be detected (in the presence of decreased pulmonary flow). In one case (A.E. 530130) with normal vascularity of the lungs, both the

aortic and the pulmonary components of the second sound nevertheless appeared over the pulmonary area on the phonocardiogram.

When the atrial septal defect or the patent foramen ovale is small, the right atrium may have difficulty in emptying and therefore becomes dilated and hypertrophic. During atrial systole, the rise in pressure is extremely marked and causes

symptoms in the form of a pathologic venous pulse and a palpable hepatic pulse. If, on the contrary, the right atrium can be drained without difficulty through a large atrial septal defect, these symptoms are lacking (650). The liver was enlarged in five of our cases.

### ELECTROCARDIOGRAPHY

Left ventricular hypertrophy demonstrable on the ECG in a cyanotic child is characteristic of tricuspid atresia. The underdeveloped right ventricle and the dilatation and hypertrophy of the left ventricle and atrium and, in particular, of the right atrium cause characteristic changes in the electrocardiogram.

In our cases, there was left axis deviation. The chest leads were recorded in all but two cases. In  $V_{4R}$ , the R wave was low and the S wave deep. In  $V_{6-7}$ , the R wave was tall and the S wave small or lacking. The P wave was tall over the right precordium and tall, peaked and notched in leads I and II. The S-T interval was depressed in three cases, and in two of them the T wave was inverted (Fig. 632). A left bundle-branch block was recorded in one case. A rotation anomaly was present in two cases, there was right axis deviation and the chest leads showed a mirror image as compared with the other cases.

### ROENTGENOLOGIC EXAMINATION

Opinions have varied with respect to the possibilities of diagnosing tricuspid atresia on roentgenologic examination. Taussig (650) has stated that the configuration is so typical that underdevelopment or absence of the right ventricle can be established. Wittenborg *et al* (708) found that there were, as a rule, no specific roentgenologic features. They expressed the view that a differentiation from tetralogy of Fallot cannot be made in the majority of cases, since it is not possible to determine on the basis of the roentgenogram whether the right or the left ventricle is enlarged. Astley *et al.* (26) raised the objection that, in tri-

cuspid atresia, the shape of the ventricular area is characteristic, with angulation and local prominence of the left superior cardiac border in its lateral and dorsolateral aspects. They ascribed this feature to overlapping of an enlarged left auricular appendage and stated that it was specific for tricuspid atresia.

We made a roentgenologic examination in 14 cases of tricuspid atresia: 10 without and four with transposition of the great vessels.

In our series, an enlarged ventricular area of the typical shape described by Astley *et al.* was distinctly visible in six cases, but was never pronounced (Figs. 633 and 634). It was nevertheless established by angiocardiology and autopsy that this part of the heart belonged to the left ventricle, whereas the left auricular appendage formed the superior, medial part of the cardiac border. The harmonious curvature of the lateral segment of the left cardiac border can be attributed entirely to the left ventricle. The same typical shape of the left cardiac border has, however, been observed in other forms of congenital heart disease as well (cf. Fig. 262, p. 281).

Underdevelopment of the right ventricle can seldom be demonstrated directly on roentgenologic examination. Only in one case did the right anterior segment of the cardiac border show such a distinct concavity that it could be ascribed to hypoplasia of the right ventricle (Fig. 635). The absence of a bulging ventricular outline below the aorta cannot be taken as evidence of underdevelopment of the right ventricle, since the same shape may be seen in tetralogy of Fallot, owing to the anterior position of the aorta. We found that the lower, anterior segment of the heart was often strikingly rounded in the lateral projection. This is presumably because it is formed by the left ventricle. No increase in contiguity to the thoracic wall was seen in our cases.

Unquestionable enlargement of the right atrium could be established in only four cases, in which the atrium exhibited a greatly elongated and bulging border (Fig. 636). At angiocardiology or autopsy, the

A



C

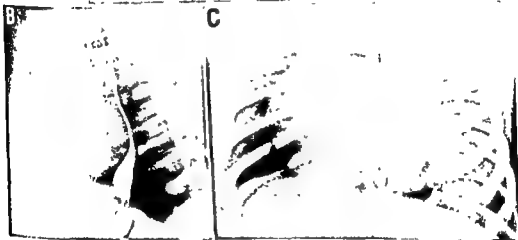

Fig. 22

Greatly reduced vascularity of lungs, vascular markings have a reticular appearance, probably representing a collateral circulation



symptoms in the form of a pathologic venous pulse and a palpable hepatic pulse. If, on the contrary, the right atrium can be drained without difficulty through a large atrial septal defect, these symptoms are lacking (650). The liver was enlarged in five of our cases.

### ELECTROCARDIOGRAPHY

Left ventricular hypertrophy demonstrable on the ECG in a cyanotic child is characteristic of tricuspid atresia. The underdeveloped right ventricle and the dilatation and hypertrophy of the left ventricle and atrium and, in particular, of the right atrium cause characteristic changes in the electrocardiogram.

In our cases, there was left axis deviation. The chest leads were recorded in all but two cases. In  $V_{4R}$ , the R wave was low and the S wave deep. In  $V_{6-7}$ , the R wave was tall and the S wave small or lacking. The P wave was tall over the right precordium and tall, peaked and notched in leads I and II. The S-T interval was depressed in three cases, and in two of them the T wave was inverted (Fig. 632). A left bundle-branch block was recorded in one case. A rotation anomaly was present in two cases; there was right axis deviation and the chest leads showed a mirror image as compared with the other cases.

### ROENTGENOLOGIC EXAMINATION

Opinions have varied with respect to the possibilities of diagnosing tricuspid atresia on roentgenologic examination. Taussig (650) has stated that the configuration is so typical that underdevelopment or absence of the right ventricle can be established. Wittenborg *et al.* (708) found that there were, as a rule, no specific roentgenologic features. They expressed the view that a differentiation from tetralogy of Fallot cannot be made in the majority of cases, since it is not possible to determine on the basis of the roentgenogram whether the right or the left ventricle is enlarged. Astley *et al.* (26) raised the objection that, in tri-

cuspid atresia, the shape of the ventricular area is characteristic, with angulation and local prominence of the left superior cardiac border in its lateral and dorsolateral aspects. They ascribed this feature to overlapping of an enlarged left auricular appendage and stated that it was specific for tricuspid atresia.

We made a roentgenologic examination in 14 cases of tricuspid atresia: 10 without and four with transposition of the great vessels.

In our series, an enlarged ventricular area of the typical shape described by Astley *et al.* was distinctly visible in six cases, but was never pronounced (Figs. 633 and 634). It was nevertheless established by angiocardiology and autopsy that this part of the heart belonged to the left ventricle, whereas the left auricular appendage formed the superior, medial part of the cardiac border. The harmonious curvature of the lateral segment of the left cardiac border can be attributed entirely to the left ventricle. The same typical shape of the left

Underdevelopment of the right ventricle can seldom be demonstrated directly on roentgenologic examination. Only in one case did the right anterior segment of the cardiac border show such a distinct concavity that it could be ascribed to hypoplasia of the right ventricle (Fig. 635). The absence of a bulging ventricular outline below the aorta cannot be taken as evidence of underdevelopment of the right ventricle, since the same shape may be seen in tetralogy of Fallot, owing to the anterior position of the aorta. We found that the lower, anterior segment of the heart was often strikingly rounded in the lateral projection. This is presumably because it is formed by the left ventricle. No increase in contiguity to

the right only four cases, in which the atrium exhibited a greatly elongated and bulging border (Fig. 636). At angiocardiology or autopsy, the



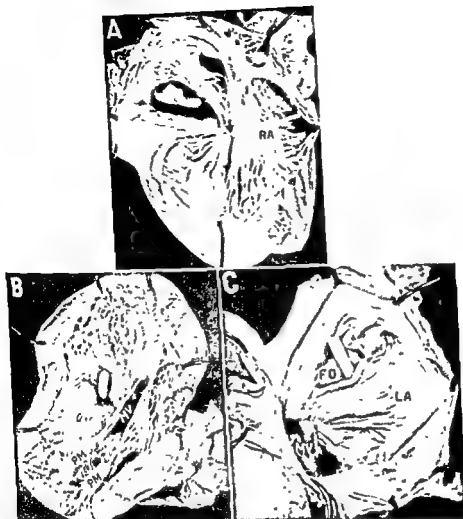

Fig 39. *small c*  
*passes*  
*cle lar*  
 ventricular right ventricle lies anteriorly, slightly to the left of the atrioventricular border. Atresia of the pulmonary artery (Fig 39, p 39) Long, fairly wide patent ductus FO, foramen ovale, LA and RA, left and right atria, LV, left ventricle, MV, mitral valve, PM, papillary muscles.

atrium was found to be enlarged in every case. Thus, this observation applied even in the presence of the distinct concavity in the anterior and lateral border of the right segment of the heart described as characteristic of tricuspid atresia (Fig. 635). It may therefore be inferred that the possibilities of evaluating the size of the right atrium by

vessels were not transposed. The vascularity was usually sparse, and in some cases the vascular markings had the same appearance as in a collateral circulation (Fig. 633). An increased blood volume in the lungs occurred in only one case. This was one of the four in which the great vessels were transposed. In the remaining three



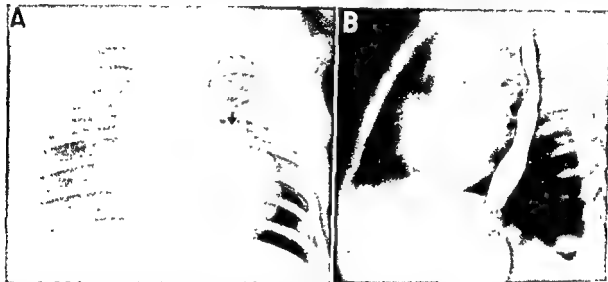

**Fig. 634a.**—Tricuspid atresia, patent foramen ovale, rudimentary right ventricle with closed ventricular septum, pulmonary atresia, and patent ductus arteriosus. Girl, aged 14 days (Y.W. 540101). see Figure 39, p. 39. Left ventricle is grossly enlarged, and left border, which is greatly curved, has typical shape. Medial, superior part of left border of the heart is formed by the enlarged left auricular appendage (arrow in A). Main trunk of the pulmonary artery not visible, considerable reduction in vascularity of lungs.

ordinary roentgenologic examination are limited. One of the main reasons is that the position of the atrium is more or less abnormal, owing to underdevelopment of the right ventricle (708).

Snow (614) has pointed out that, in oblique projections, the pulsations over the anterior and posterior areas of the heart are asynchronous, owing to increased systolic activity of the right atrium. Their appearance even in an extremely oblique projection seems to be specific for tricuspid atresia. The same phenomenon can, however, be observed in other forms of heart disease with an enlarged, hypertrophied right atrium if the examination is made in a less extreme oblique projection.

The pulmonary artery could be identified in only three of the cases in which the great

vessels, the vascularity was normal or reduced.

The left atrium was slightly or moderately enlarged in nine cases.

The width of the aorta was hard to judge, particularly in the infants. Unquestionable dilatation could only rarely be shown. A right-sided aortic arch, which has been stated to be about as common as in tetralogy of Fallot (708), was observed in two cases (Figs 635 and 637).

The heart volume was increased in every case. In the majority the enlargement was moderate, and only exceptionally was it more pronounced.

Dextrocardia was present in two cases.

From the roentgenologic viewpoint, it may be difficult to distinguish between tricuspid atresia and tetralogy of Fallot, es-



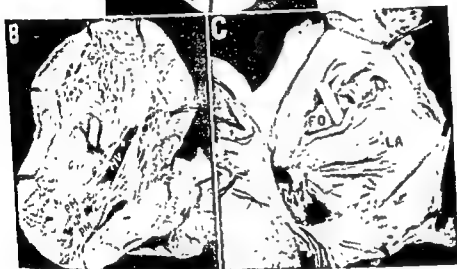

Fig. 38. The right atrium is a small passage. The primary right ventricle lies anteriorly, slightly to the left of the atrioventricular border. Atresia of the pulmonary artery (Fig. 39, p. 39). Long, fairly wide patent ductus. FO, foramen ovale, LA and RA, left and right atria, LV, left ventricle, MV, mitral valve, PM, papillary muscles.



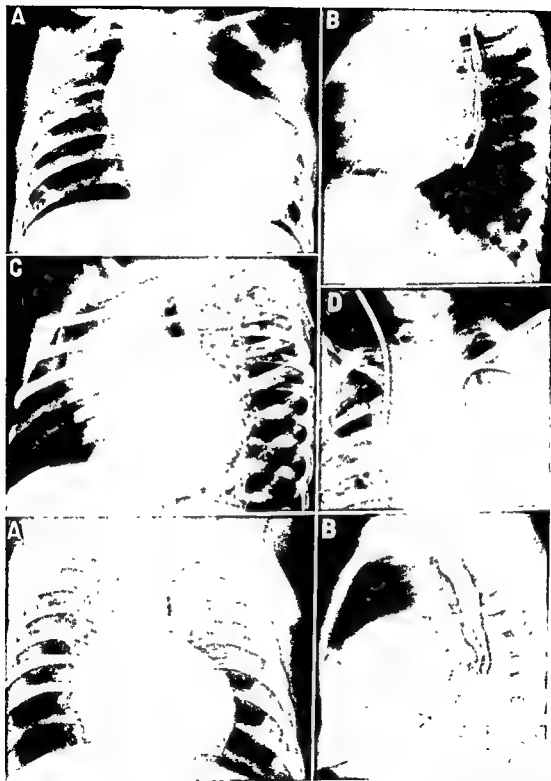

Fig. 635 (above) —Tricuspid atresia, pulmonary atresia, and atrial septal defect. Girl, aged 3  
 The right atrium cannot be estimated. The right atrial border (arrow in A) is straight. The aortic arch is normal. The pulmonary artery is greatly retracted. The inter-  
 aricular septal defect, and

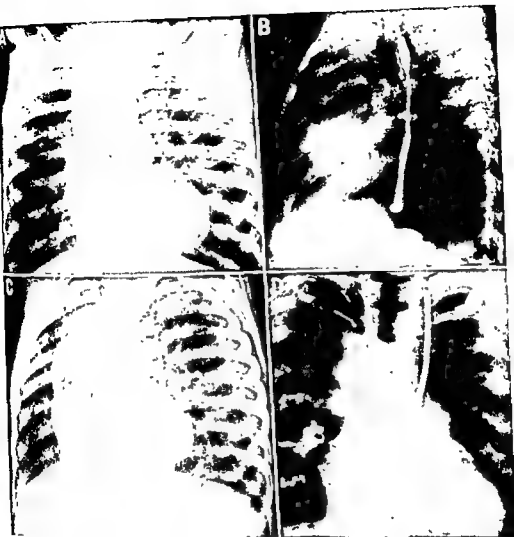

Fig 63

superior v.  
ance as in

Catheter inserted in left superior vena cava

small right ventricle Girl, aged 7 months (I-L K 531109), see Figure 642 As in the preceding cases considerable enlargement of left ventricle, dilatation of right and left atria as well, pronounced reduction in vascularity of lungs

pecially in combination with pulmonary atresia (Fig. 247, p. 268). The shape of the heart presents great similarities, its size is approximately the same, and decreased vascularity of the lungs is typical of both conditions. Unquestionable differences are nevertheless sometimes present. In tri-

monary blood volume. In many cases the similarities in the appearance are, however, so great and the differences so indistinct that it is not possible to make a roentgenologic differential diagnosis. This applied in our cases when tricuspid atresia was combined with dextrocardia (Fig. 638) or with

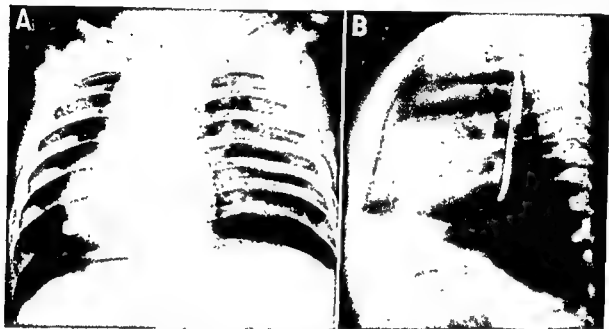

Fig. 638a.—Tricuspid atresia, ventricular septal defect, pulmonary atresia, rudimentary right ventricle, patent ductus arteriosus and dextrocardia. Boy, aged 6 months (S.L. 530307). Appearance as in tetralogy of Fallot. Reduced vascularity of lungs.

cuspid atresia, the apex—which may be round or blunted—is never angulated, a feature which is often characteristic of tetralogy of Fallot (Fig. 240, p. 262). Moreover, the lateral and superior segments of the ventricle differ in appearance. Despite the decreased vascularity of the lungs, the left atrium often bulges toward the esophagus in tricuspid atresia. In tetralogy of Fallot, dilatation of the left atrium is present only in rare cases with increased pul-

monary blood volume. In many cases the similarities in the appearance are, however, so great and the differences so indistinct that it is not possible to make a roentgenologic differential diagnosis. This applied in our cases when tricuspid atresia was combined with dextrocardia (Fig. 638) or with

### CARDIAC CATHETERIZATION

When the catheter is directed toward the transposition of the great vessels without an increase in vascularity of the lungs, or when the right ventricle was relatively large (Fig. 637). In cases combined with rotation, the appearance may be entirely uncharacteristic (Figs. 639 and 640).

Fig. 638b.—Same case as in Figure 638a. A small, shallow dimple (arrow in A) is seen at the site of the tricuspid orifice. A large valve covers a wide foramen ovale (probe in A and C). Right atrium is large and trabeculae are hypertrophied. Left atrium is of normal size; mitral orifice is wide. Small right ventricle with completely abnormal anatomy, situated anteriorly to the left. Atresia immediately below the pulmonary valve (arrow in D). Large ventricular septal defect, through which papillary muscles run into a large left ventricle. Right-sided aortic arch. Pulmonary artery is narrow and is patent as far as the valvular plane. Patent ductus is severed. AO, aorta; IVC and SVC, inferior and superior venae cavae, LA and RA, left and right atria, LV and RV, left and right ventricles, MV, mitral valve, PA, pulmonary artery, VSD, ventricular septal defect. →



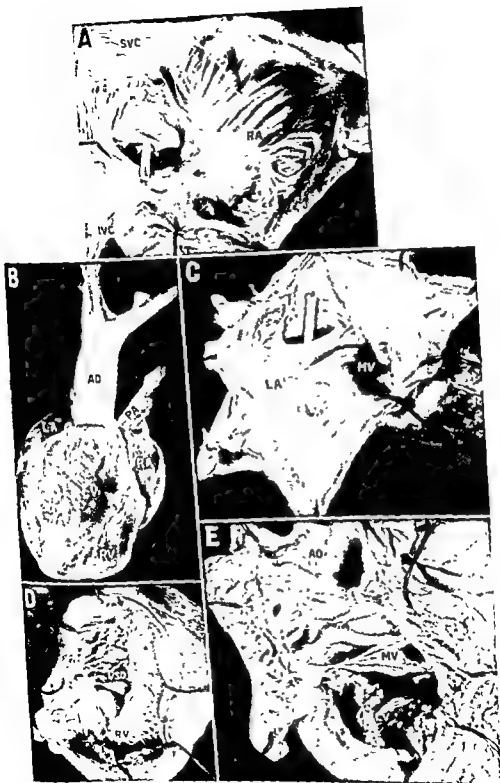

Fig. 638b (legend on facing page)





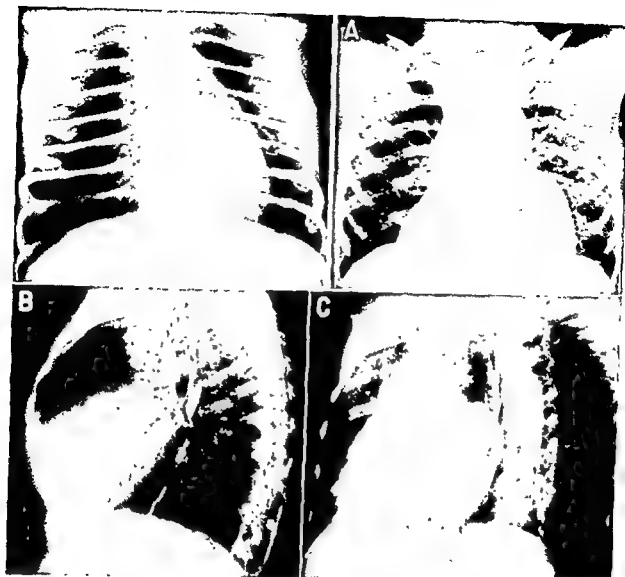

**Fig. 639 (above left)** —Tricuspid atresia, probably single ventricle, pulmonary stenosis, and rotation anomaly. Boy, aged 4 weeks (H K 530209), see Figure 647. Notch in left border (arrow) marks site of the aortic orifice. The ascending aorta is on the left side. Greatly reduced vascularity of lungs.

**Fig. 640 (above right and below).**—Tricuspid atresia, single ventricle and rudimentary outlet chamber, pulmonary stenosis, and anomalous drainage of systemic veins. Boy, aged 8 (H M 451003), see Figure 650. Great increase in heart volume, considerable enlargement of left atrium and the anteriorly situated ventricle. Bulge in the superior part of the left cardiac border corresponds to the infundibulum of an outlet chamber. The greatly expanded right cardiac border is due to a pouch-like bulge, probably the right atrium. Great dilatation of aorta. Main trunk of the pulmonary artery cannot be identified. Reduced vascularity of lungs, suggested collateral circulation.

the right ventricle, for it slips upward and to the left and passes into the left atrium. The large shunt from the right to the left atrium can be demonstrated by gas analysis. These are the most characteristic findings on cardiac catheterization in tricuspid atresia.

The same findings may, however, be noted in severe tricuspid stenosis. Angiocardiography is required for a detailed anatomic analysis.

In nine of our 10 cases in which cardiac catheterization was performed, the catheter could be passed into the left side of the heart (Table 22). A large right to left inter-

munication between the atria, can be established by means of intravenous injection of contrast medium or of injection into the right atrium. It is usually possible to obtain satisfactory visualization of the left atrium and left ventricle. The right ventricle, on the other hand, which is the last of the cavities to become filled, can be distinguished from the other chambers of the heart only incompletely or not at all. The pulmonary artery is generally clearly visible only when it is normal in size or dilated. A patent ductus is occasionally visualized. Complementary injection of the contrast medium into the left ventricle is, as a rule,

TABLE 22.—TRICUSPID ATRESIA: MOST IMPORTANT FINDINGS ON CARDIAC CATHETERIZATION IN 10 CASES\*

Case	O <sub>2</sub> CONTENT, VOL %						O <sub>2</sub> CAP. VOL %	PRESSURE, MM Hg RA	
	SVC	IVC	RA	LA	PV	LV		Syst	Mean
G.R. 490707	21.0	11.4	11.4	—	—	—	21.5	10	5
P.C. 500324	19.3	19.6	20.6	23.3	30.6	22.4	31.2	8	5
A.E. 530130	8.7	8.0	9.2	10.6	—	10.8	17.4	4	0
H.K. 531109	8.4	8.2	8.2	9.6	17.0	—	17.5	8	5
H.K. 330209	4.3	5.0	4.8	—	12.2	5.8	12.3	2	0
H.M. 451003	13.5	14.8	17.9†	18.9‡	30.0	19.2	30.9	—	5
A.F. 530307	10.0	11.2	10.1	11.2	19.8	12.4	21.2	11	8
K.H. 481217	17.8	17.8	18.1	24.4	—	23.2	28.7	7	4
P.P. 520411	13.8	13.4	13.2	17.5	21.0	15.3	21.4	4	3
J.E. 4364■	13.6	12.8	13.6	—	19.8	15.2	20.8	6	3

\*For abbreviations see Table 1, p. 119

†At orifice of SVC (single atrium)

‡At orifice of pulmonary vein

mal shunt was present in every instance. In one case there was a single atrium from the functional aspect. Systemic veins opened into the left atrium. The right atrium was rudimentary, forming an out-pouching on the right side of the heart, and was in wide communication with the left atrium (Fig. 650).

In five cases, the mean pressure in the right atrium was close to the upper limit for the normal range of variations, a tall a wave was sometimes present.

#### ANGIOCARDIOGRAPHY

The essential indication for angiocardiography is to demonstrate the existence of tricuspid atresia and, if possible, to visualize the pulmonary artery.

Tricuspid atresia, as well as the com-

necessary for more consistent visualization of the right ventricle and the pulmonary artery. Consequently, several angiocardiographic examinations are required for a detailed anatomic analysis in tricuspid atresia. On practical grounds, such a special investigation is warranted only when the pulmonary artery is poorly visualized and an anastomotic operation is contemplated.

Angiocardiographic examination was made in 12 of our cases. In two the injection was made intravenously, in six into the right atrium, in one into the left atrium, and in two into the left ventricle. In one case two investigations were performed; the contrast medium was injected in one into the atrium and in the other into the ventricle. Frontal and lateral projections

were used. The fact that the atrioventricular plane is not depicted optimally in these projections is of minor importance. This is because of lack of filling of the right ventricle in the first exposures in the series shows that tricuspid atresia is present. It is of greater consequence from the surgical point of view that the position of the pulmonary artery in relation to both the aorta and the systemic arteries is established best in the frontal and lateral projections.

moderately enlarged in several cases. In all but one, the appendage was situated to the left, beside the vessel trunk. Janker and Hallerbach (357) have stated that the left atrium lies farther to the left than normally, and have attributed this shift to rotation, on the grounds of enlargement of the left ventricle. The atrium was at the normal site in our series.

Enlargement of the left ventricle, which was a constant feature, was shown on

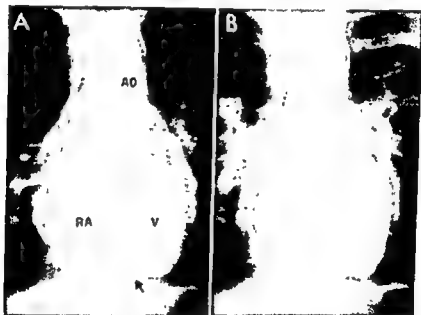

Fig. 641.—Tricuspid atresia, single ventricle, transposition of great vessels, and pulmonary stenosis. Boy, aged 3 (P.P. 520411). Right atrium is greatly enlarged. Its medial border (arrow in A) is distinct and lies far to the left, partly occupying the site of the right ventricle. Aorta and pulmonary artery are transposed, they take their origin from a common ventricle (V).

The right atrium, including the appendage, was enlarged in every case. The borderline between the atrium and the right ventricle was sharply defined and was often strikingly medial in position (Fig. 641). In one case the auricular appendage lay to the left of the vessel trunk and partly behind it.

The left atrium was filled via the interatrial communication. Its width can be determined only if the septum is depicted tangentially; this seems to necessitate the use of oblique projections. In the frontal view, the atria probably show some degree of overlapping, so that the communication appears to be wider than it actually is. The left atrium, as well as the appendage, was

angiocardiography to be due to both dilatation and hypertrophy.

The right ventricle was visualized clearly in only three cases. It was relatively large (Figs. 645 and 646) and had a wide communication with the left ventricle. In the two autopsy cases, in which the investigation had included angiocardiography but the right ventricle could not be identified, or only partially, by this means, the septal defect was found to be extremely narrow (Fig. 642). Experience in other series (159) has also shown that the right ventricle is hard to identify. A typical finding is that no filling takes place in that segment of the heart which normally corresponds to part of the

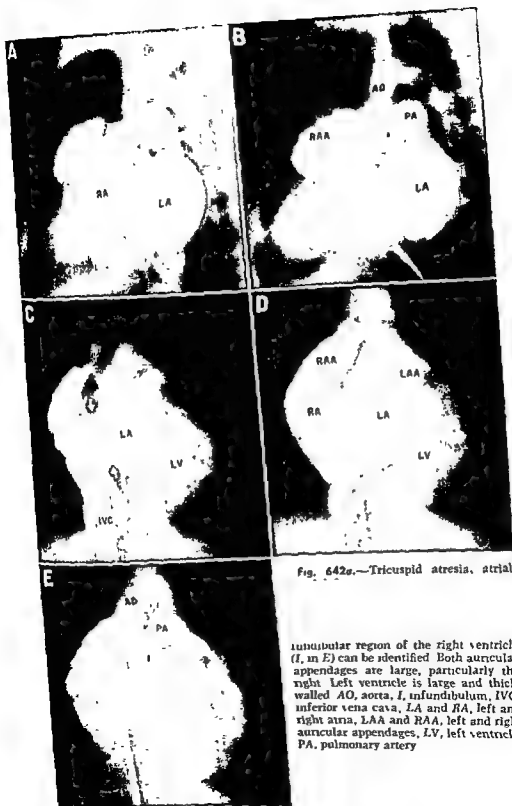

Fig. 642a.—Tricuspid atresia, atrial

infundibular region of the right ventricle (I, in E) can be identified. Both auricular appendages are large, particularly the right. Left ventricle is large and thick-walled. AO, aorta, I, infundibulum, IVC, inferior vena cava, LA and RA, left and right atria, LAA and RAA, left and right auricular appendages, LV, left ventricle, PA, pulmonary artery.

were used. The fact that the atrioventricular plane is not depicted optimally in these projections is of minor importance. This is because of lack of filling of the right ventricle in the first exposures in the series shows that tricuspid atresia is present. It is of greater consequence from the surgical point of view that the position of the pulmonary artery in relation to both the aorta and the systemic arteries is established best in the frontal and lateral projections.

moderately enlarged in several cases. In all but one, the appendage was situated to the left, beside the vessel trunk. Janker and Hallerbach (357) have stated that the left atrium lies farther to the left than normally and have attributed this shift to rotation on the grounds of enlargement of the left ventricle. The atrium was at the normal site in our series.

Enlargement of the left ventricle, which was a constant feature, was shown on



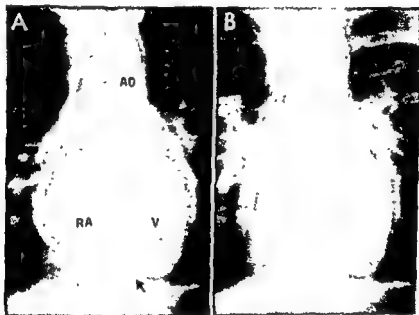

Fig. 641.—Tricuspid atresia, single ventricle, transposition of great vessels, and pulmonary stenosis. Boy, aged 3 (P.P. 520411). Right atrium is greatly enlarged. Its medial border (arrow in A) is distinct and lies far to the left, partly occupying the site of the right ventricle. Aorta and pulmonary artery are transposed, they take their origin from a common ventricle (V).

The right atrium, including the appendage, was enlarged in every case. The borderline between the atrium and the right ventricle was sharply defined and was often strikingly medial in position (Fig. 641). In one case the auricular appendage lay to the left of the vessel trunk and partly behind it.

The left atrium was filled via the interatrial communication. Its width can be determined only if the septum is depicted tangentially, this seems to necessitate the use of oblique projections. In the frontal view, the atria probably show some degree of overlapping, so that the communication appears to be wider than it actually is. The left atrium, as well as the appendage, was

angiocardiography to be due to both dilatation and hypertrophy.

The right ventricle was visualized clearly in only three cases. It was relatively large (Figs. 645 and 646) and had a wide communication with the left ventricle. In the two autopsy cases, in which the investiga-

only partially, by this means, the defect was found to be extremely narrow (Fig. 642). Experience in other series (159) has also shown that the right ventricle is hard to identify. A typical finding is that no filling takes place in that segment of the heart which normally corresponds to part of the



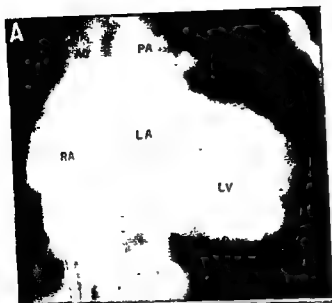

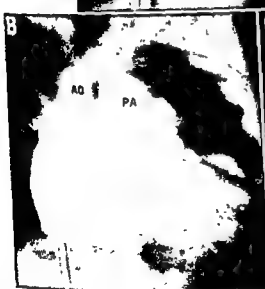

Fig. 4. Angiogram showing the heart chambers and major vessels. A: Frontal view of the heart. B: Frontal view of the heart. C: Frontal view of the heart.



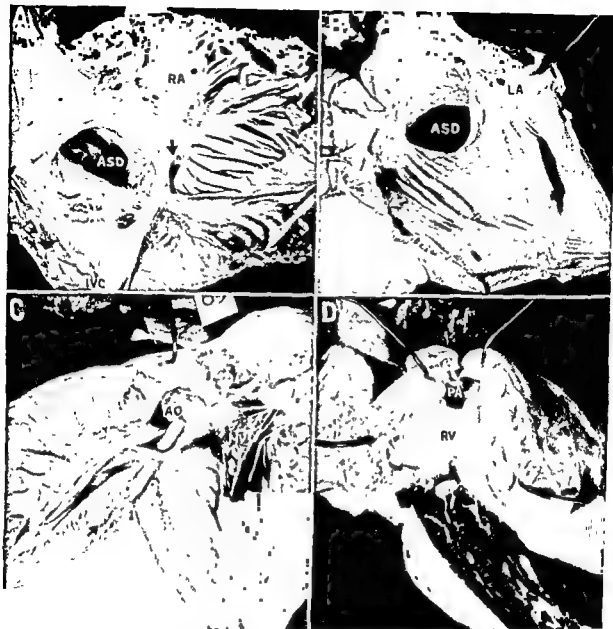

**Fig. 642b.**—Same case as in Figure 642a Dilatation of both atria, greater of the right (arrow in A, the atresia, in B, mitral valve) Large atrial septal defect Small right ventricle (arrow in C, the slit-shaped sinus region) lies far to the right in the anterior wall, directly beside the atrio-ventricular border, it consists mainly of the infundibulum (RV in D) A 3 mm wide ventricular septal defect opens at the lower margin of the infundibulum (in C and D, the probe lies in the defect). Large left ventricle with great hypertrophy of trabeculae and wall muscles, narrow pulmonary artery with normal valves, wide aorta AO, aorta, ASD, atrial septal defect, IVC, inferior vena cava; LA and RA, left and right atria, LV and RV, left and right ventricles, MV, mitral valve, PA, pulmonary artery

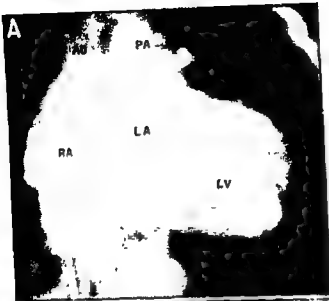

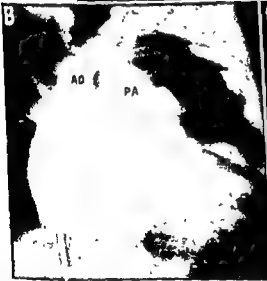

Fig 643.—Tricuspid atresia, atrial septal defect, ventricular septal defect, and small right ventricle. Girl, aged 1 yr (A E 530130). The atrial septal defect is probably very wide. Margins of the right ventricle cannot be identified. AO, aorta, IVC, inferior vena cava, LA and RA, left and right atria, LV, left ventricle, PA, pulmonary artery.



Fig. 644a.—Tricuspid atresia, large foramen ovale, small ventricular septal defect and rudimentary right ventricle. Girl, aged 11 weeks (M.C. 520907). The large atria partly overlap each other. Only the infundibulum (I in F) of the right ventricle is visible, the rest is indistinct. Infundibulum and pulmonary artery narrow, left ventricle large and thick-walled, wide aorta. AO, aorta, I, infundibulum, IVC, inferior vena cava, LA and RA, left and right atria, LAA and RAA, left and right auricular appendages, LV, left ventricle, PA, pulmonary artery.



Fig. 644. Same case as in Figure 644a. Right atrium is large, with highly developed trabeculation (arrow in A). LA, left atrium, LV, left ventricle, RA, right atrium, RV, right ventricle, FO, foramen ovale.

FO, foramen ovale, LA, left atrium, LV, left ventricle, RA, right atrium, RV, right ventricle.

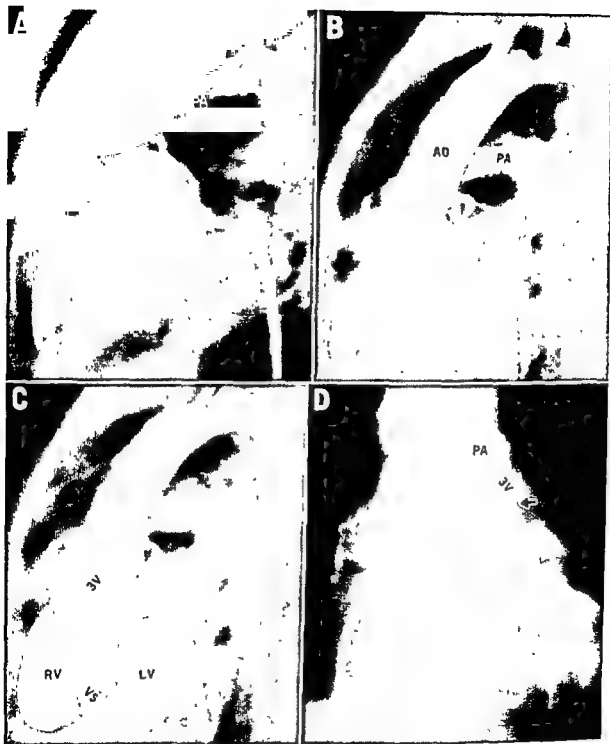

Fig. 645.—Tricuspid atresia, large ventricular septal defect, infundibular stenosis, left-sided superior vena cava and over-riding aorta. Boy, aged 4 (P.C. 500324). Catheter is introduced through the mitral orifice and ventricular septal defect, tip lies in right ventricle. Right ventricle is distinctly larger than in the preceding cases. Considerable stenosis of the entire infundibulum, greatest at the level of the ostium of over-riding is difficult to judge, since RV, left and right ventricles, PA, pulm (continued).



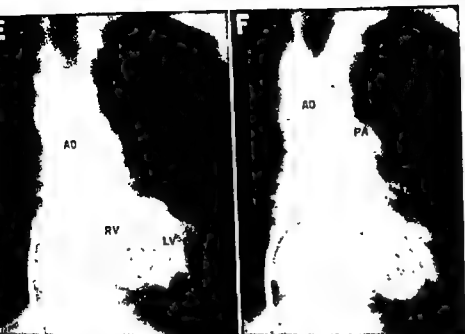

Fig 645 (cont )

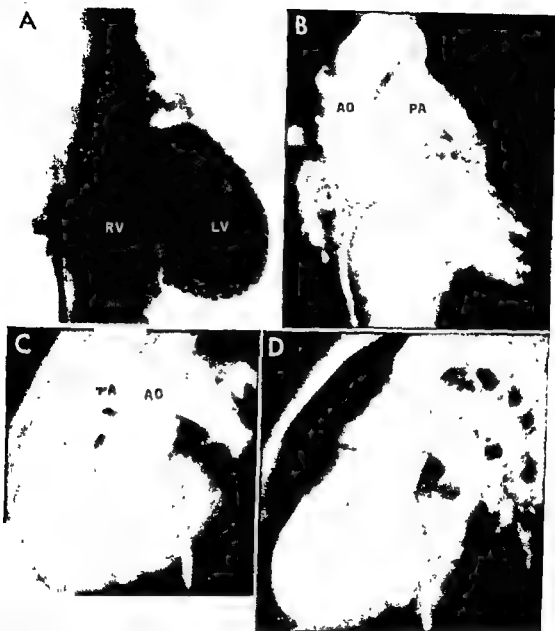

Fig. 646.—Tricuspid atresia. Boy, aged 13 (J.A.E. 430429). Injection of contrast medium into left ventricle (LV) communicating with right ventricle (RV) through a wide ventricular septal defect. Reduced blood flow through pulmonary circuit. Aorta (AO) increased in width. Large atrial septal defect but no demonstrable communication between right atrium and ventricle.

Fig. 647.—Tricuspid atresia, probably single ventricle, pulmonary stenosis, and corrected transposition of great vessels. Boy, aged 4 weeks (H.K. 530209). Injection into inferior vena cava. Large reflux into pulmonary veins on both sides (B, H and I). Wide interatrial communication. There is probably a common ventricle with an outlet chamber to the aorta, which lies to the left. The outlet chamber is filled later than the rest of the ventricle (A). As far as the valvular plane, the pulmonary artery is narrow. Position and nature of the stenosis cannot be determined. Ad, descending aorta, AO, aorta, I, outlet chamber, IVC, inferior vena cava, LA and RA, left and right atria, PA, pulmonary artery, V, ventricle →

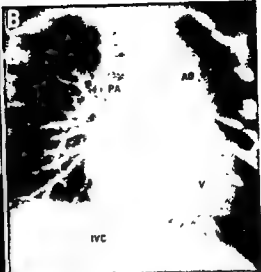

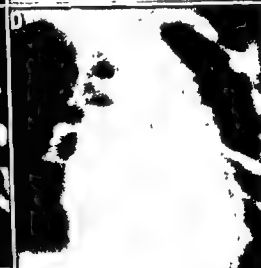

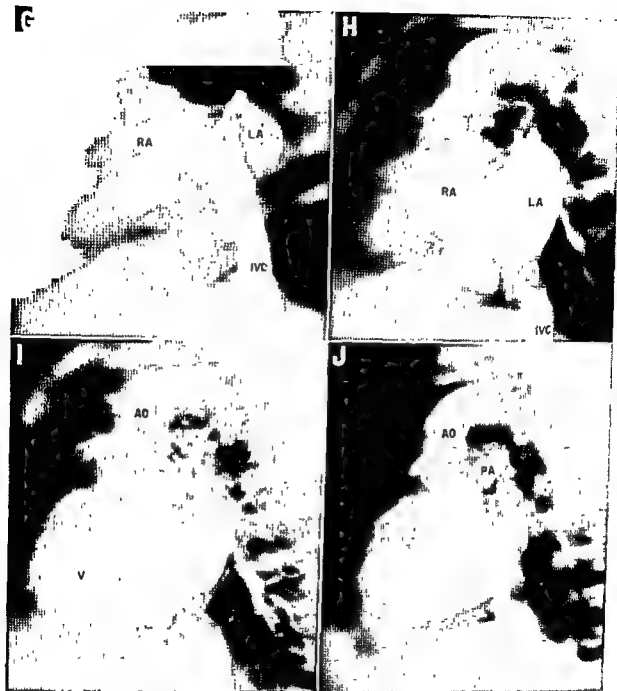

Fig. 647 (cont )

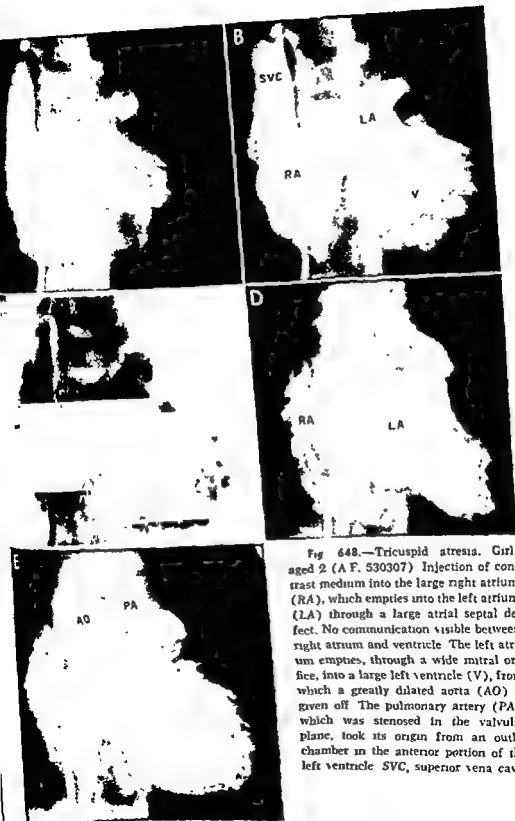

Fig 648.—Tricuspid atresia. Girl, aged 2 (A F. 530307) Injection of contrast medium into the large right atrium (RA), which empties into the left atrium (LA) through a large atrial septal defect. No communication visible between right atrium and ventricle The left atrium empties, through a wide mitral orifice, into a large left ventricle (V), from which a greatly dilated aorta (AO) is given off The pulmonary artery (PA), which was stenosed in the valvular plane, took its origin from an outlet chamber in the anterior portion of the left ventricle SVC, superior vena cava.





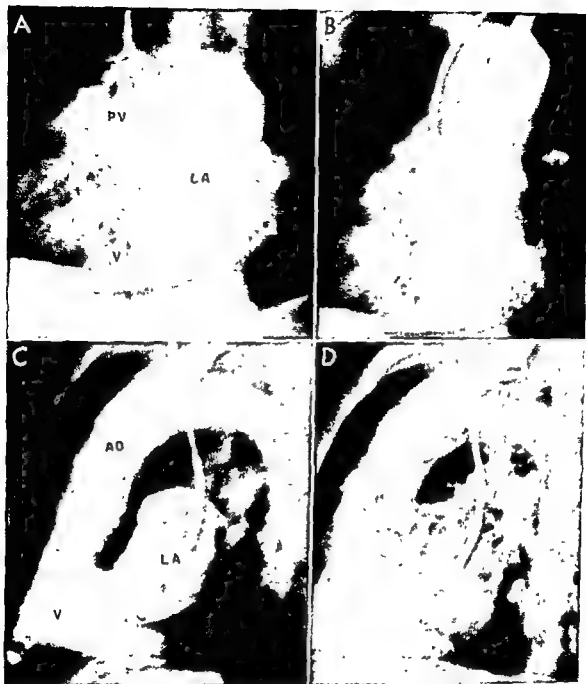

Fig. 649.—Tricuspid atresia. Boy, aged 6 (K-Y H 481217). Contrast medium injected into left atrium (LA), communicating with right ventricle (V), which is transposed. Aorta (AO) given off from right ventricle and rotated forward and to left. Probable atresia of pulmonary artery at level of valve. Circulation in the pulmonary circuit is maintained chiefly through a wide patent ductus (X) and a moderately well-developed collateral circuit. C, injection of contrast medium into inferior vena cava (IVC) at its entry into right atrium (RA). The atrium is large, has a dorsal position, and communicates through a high, posterior defect, about 1 cm wide, in the atrial septum (sinus venosus defect), with the left atrium, into which all its blood is emptied. PV, pulmonary veins, PA, pulmonary artery (*continued*).

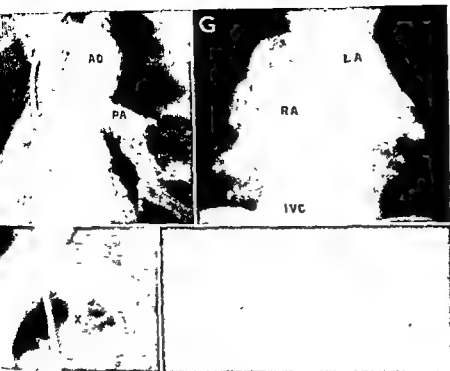

Fig. 649 (cont )

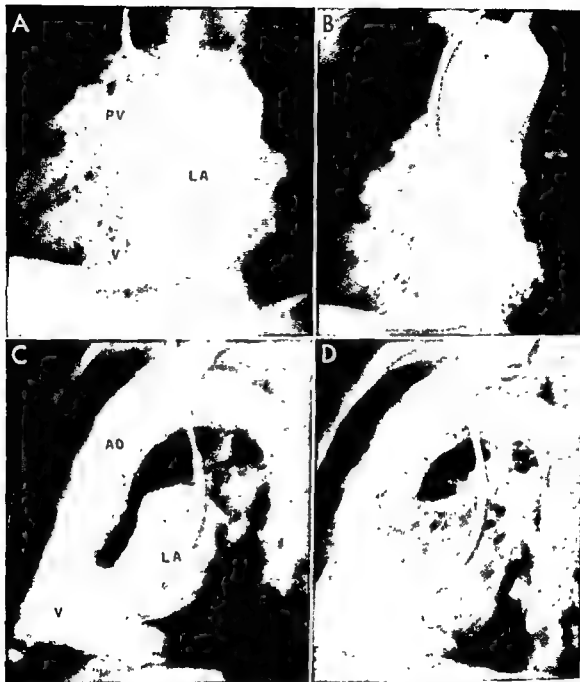

Fig. 649.—Tricuspid atresia. Boy, aged 6 (K-Y.H. 481217). Contrast medium injected in left atrium (LA), communicating with right ventricle (V), which is transposed. Aorta (A) given off from right ventricle and rotated forward and to left. Probable atresia of pulmonary artery at level of valve. Circulation in the pulmonary circuit is maintained chiefly through wide patent ductus (X) and a moderately well-developed collateral circuit. C, injection of contrast medium into inferior vena cava (IVC) at its entry into right atrium (RA). The atrium large, has a dorsal position, and communicates through a high, posterior defect, about 1 cm wide, in the atrial septum (sinus venosus defect), with the left atrium, into which all its blood is emptied. PV, pulmonary veins, PA, pulmonary artery (*continued*)

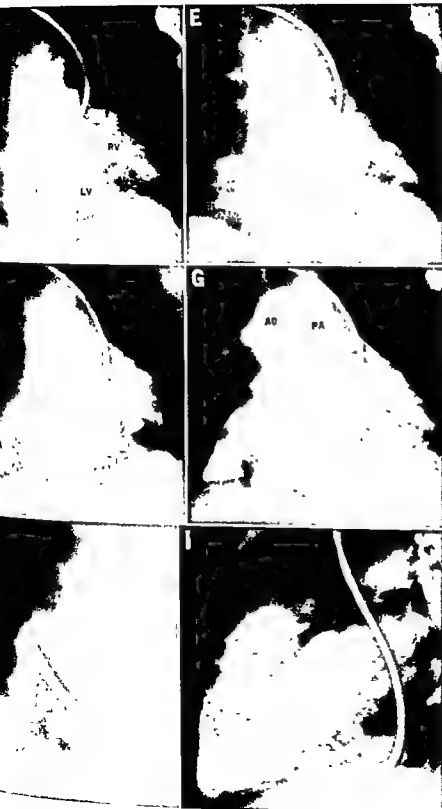

Fig. 650 (cont)



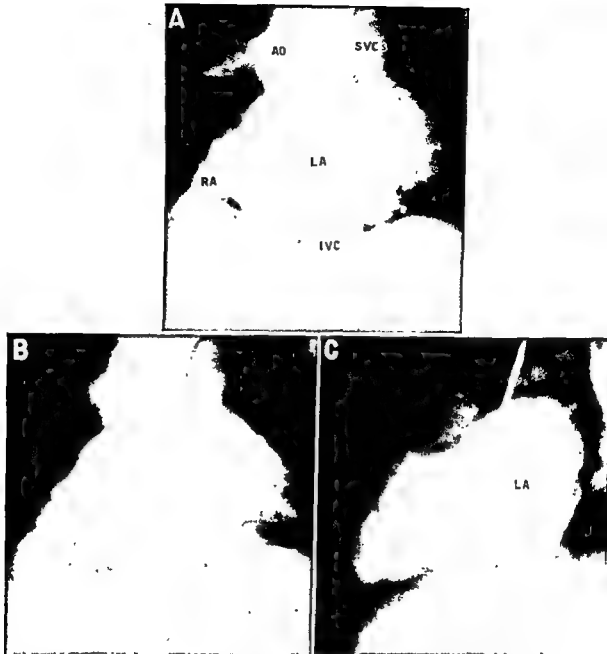

**Fig. 650.**—Tricuspid atresia, single ventricle and rudimentary outlet chamber, pulmonary stenosis and anomalous drainage of systemic veins. Boy, aged 8 (H M. 451003). Injection of contrast medium into A—C, atrium, D—I, ventricle. Inferior and left superior venae cavae open into a large atrium, lying dorsally and having the appearance of a left atrium. In its right portion is an outpouching, probably representing a rudimentary right atrium or an auricular appendage. The large atrium is drained into a large ventricle, lying farthest anteriorly. It is divided by a remnant of the septum into an underdeveloped right ventricle, lying on the left (RV and I in D) and a large portion from which the greatly dilated aorta originates (LV in D). Pulmonary artery (P) is seen in C. SVC, superior vena cava; IVC, inferior vena cava; AO, aorta; RA, right atrium; LA, left atrium; RV, right ventricle; LV, left ventricle; P, pulmonary artery; S, ventricle.

## Tricuspid Stenosis

CONGENITAL TRICUSPID stenosis is rare and is presumably always combined with other cardiac malformations. The most common associated anomalies are atrial and ventricular septal defects. Pulmonary stenosis or pulmonary atresia is sometimes

proportion of the blood flow is shunted from the right atrium to the left. As is invariably the case in complicated anomalies, the classification is difficult. It appears practical to base it on the malformation regarded as having the greatest functional

TABLE 23 — TRICUSPID STENOSIS: ANATOMY OF MALFORMATIONS, SIGNS, SYMPTOMS AND CLINICAL FINDINGS IN 3 CASES

AGE	OTHER MALFORMATION <sup>a</sup>	GENERAL CONDITION	CYANOSIS	LIVER ENLARGEMENT	CARDIAC FINDINGS
60728 F, 12 yr.)†	Cath + Autopsy Single ventricle + transpos of great vessels + pulm stenosis (4 × 4 mm) + patent foramen ovale (1.5 cm) + dextrocardia, tricuspid orifice, 4 × 4 mm	Can walk max, 25 m on level	Severe since birth	0	Acc 2nd sound over pulm area, syst mur, 3rd L.I.S
E.H. 430123 (girl, 11 yr.)	Cath + Angio Valvular pulm stenosis with intact vent septum + small RV + patent foramen ovale;	Can walk 1,000 m	Severe since birth	Slight, not pulsating	Loud systolic murmur, 3rd L.I.S
L.E. 461207 (boy, 8 yr.)	Cath + Angio ASD + valvular pulm stenosis + small but hypertrophic RV	Mod disabled	Slight since age 3 yr.	0	Systolic murmur grade 4, 2nd L.I.S
D.B. 460308 (girl, 8 yr.)	Cath + Angio Tetralogy of Fallot + patent foramen ovale	Can walk about 100 m, unable to run	Severe since birth	0	Pure 2nd sound over pulm. area, short, early-syst murmur, 3rd L.I.S

<sup>a</sup>Cath = cardiac catheterization; Angio = angiocardiology  
<sup>†</sup> Died of a cerebral abscess at age 16  
<sup>‡</sup> Verified at operation.

present and, occasionally, transposition of the great vessels (584). According to Lev (421), the cusps may be short and thin, with small papillary muscles, or thickened, with stubby papillary muscles. The cusps are sometimes fused into a cone. As a rule, the foramen ovale is patent, and a varying

importance. Tricuspid stenosis of a somewhat severe degree has such a profound effect on both the hemodynamics and the clinical features that one is justified in assemblage in one group cases involving this anomaly.

The clinical features vary both with the

inflow tract of the right ventricle (136, 146) (see Figs. 642-644 and 648).

In two cases infundibular stenosis was demonstrated and filling of the pulmonary artery was satisfactory (Fig. 645). The pulmonary artery was visualized in an additional eight cases, but the anatomy of the pulmonary orifice could not be evaluated in four of them, since the right ventricle was not visible (Fig. 643). Distinct valvular stenosis was depicted in two cases, in one there was moderate obstruction of the orifice, and in another it was atresic, the pulmonary artery being opacified through a patent ductus arteriosus (Fig. 649). A narrow pulmonary artery was seen in one case with a single ventricle (Fig. 647).

Slight or moderate dilatation of the aorta was a regular feature.

One case differed in many respects from the others (Fig. 650). Two investigations were made, the first with injection into the left atrium and the second with injection into the ventricle. The left superior and the inferior venae cavae opened into a large atrium, which had the appearance of a left atrium. In its right portion was seen an out-pouching, which we supposed to be either a right atrium or an appendage. The left atrium drained into a large ventricle. It was divided into two parts by a small remnant of the septum, one was large and lay anteriorly to the right, and the other was small and lay on the left. The greatly dilated aorta originated from the former and the narrow pulmonary artery from the latter. No right superior vena cava could be identified in these studies.



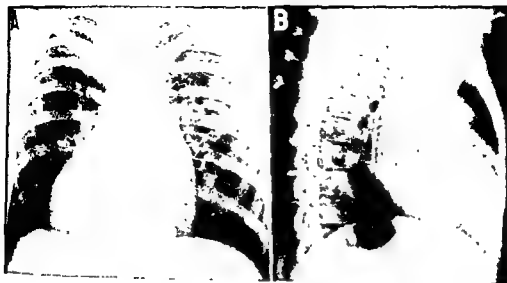

Fig 651a—Thoracic





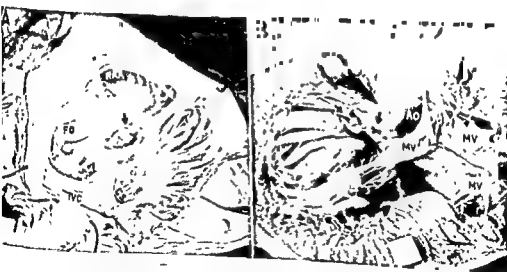

degree of stenosis of the tricuspid orifice and with the nature of the associated malformations. Severe stenosis combined with a patent foramen ovale gives rise to the same signs and symptoms as tricuspid atresia. The larger the communication between the atria, the more easily can emptying take place and the less likely are signs of right atrial hyperactivity to occur.

Our series contains four cases of tricuspid stenosis. The complete diagnosis, as well as the most important symptoms and signs, are recorded in Table 23. In one case, the diagnosis was established only at autopsy. In the other two the diagnosis was based on cardiac catheterization and angiocardiology.

### CLINICAL FEATURES

All four patients were cyanotic and moderately to severely disabled.

The symptoms and signs were dominated entirely by an associated pulmonary stenosis. Both the murmur and the pulmonary component of the second sound nevertheless differed from those usually found in pulmonary stenosis, this feature will be discussed in connection with the hemodynamics. In case A.A. 380728, the second sound over the pulmonary area was accentuated, owing to transposition of the aorta. The liver was enlarged in one case, but exhibited no pulsations.

### ELECTROCARDIOGRAPHY

Pronounced right ventricular hypertrophy was present in three cases, it was combined in two with pulmonary stenosis with an intact ventricular septum and in the other with tetralogy of Fallot. Case A.A. 380728, in which the ventricular septum was lacking entirely and there were also transposition of the great vessels, pulmonary stenosis, and dextrocardia, exhibited left ventricular hypertrophy and counterclockwise rotation of the heart. All of the patients had abnormally tall P waves over the right precordium, and two had them in leads I and II as well. They were then broad

and notched, indicating enlargement of both the right and the left atrium.

### ROENTGENOLOGIC EXAMINATION

As far as we are aware, no descriptions have been given of congenital tricuspid stenosis as an isolated lesion. Brown *et al.* (108) described a case combined with an ostium primum defect and a small defect in the muscular part of the ventricular septum. The features were essentially the same as in their cases of tricuspid atresia. In our material as well, associated malformations, as recorded in Table 23, were present in all four cases.

In the first case (Fig. 651), dextrocardia was present, and this made the interpretation more difficult. The salient features were reduced vascularity of the lungs, a narrow aorta, an ordinary pulmonary artery, undilated atria, and a ventricular region lacking any typical shape.

In the second case (Fig. 652), the remarkable feature was that the enlarged right atrium was partly interposed between the sternum and the anterior surface of the heart. As a result, the whole heart was somewhat dorsally displaced. We have otherwise observed this phenomenon, which is unusual, only when the right ventricle is underdeveloped (cf. Fig. 658). The shape of the ventricular region was uncharacteristic. The pulmonary artery had the usual appearance, whereas the vascularity of the lungs was markedly decreased.

In the third case, the picture was dominated by great enlargement of the right atrium and considerable dilatation of the pulmonary artery and its left main branch, as well as greatly reduced blood volume in the lungs. The left atrium was not enlarged.

In the fourth case, the roentgenologic appearance was typical in every respect of tetralogy of Fallot.

Reduced vascularity of the lungs was thus the only feature present in every case. If the right atrium is greatly enlarged in such cases, the possibility of stenosis of the tricuspid valve must be considered. When the atrium is emptied through associated



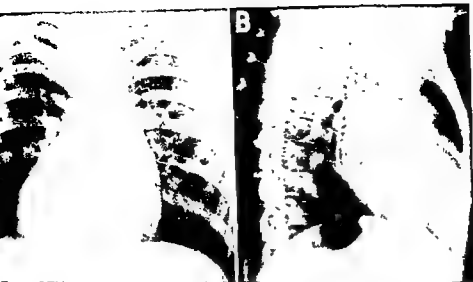

31a — Tricuspid stenosis, subvalvular pulmonary stenosis, single ventricle, and dextro-  
 307, aged 14 (A.A. 380728). Right auricular appendage is large and causes a bulge in



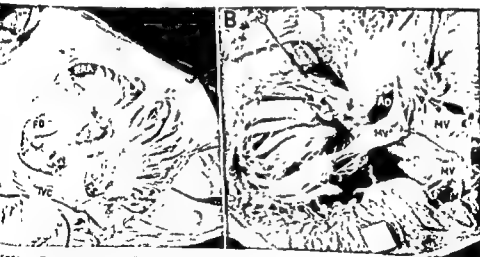

31b — Same case as in Fig. 31a. The



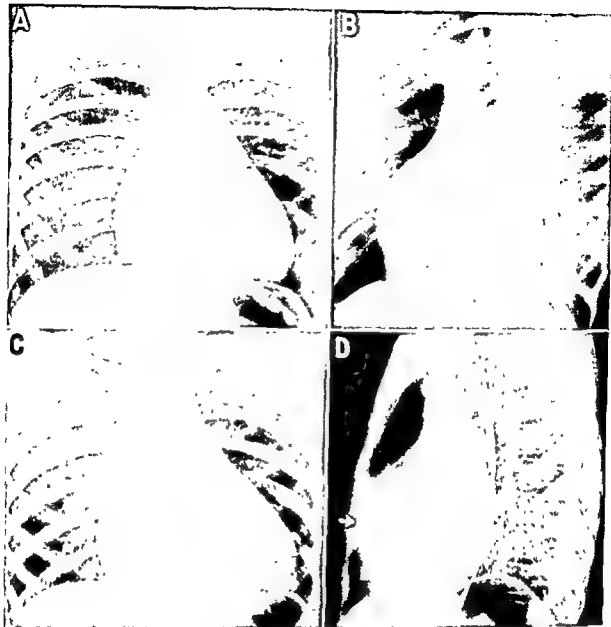

**Fig. 652.**—Tricuspid stenosis and valvular pulmonary stenosis. Girl, aged 9 (E.H. 430128), see Figure 657. A, at age 9; B–D, at age 11. Considerable enlargement of right atrium; its appendage shows long surface contiguity to anterior wall of the thorax (arrow in D). Caudad to it, there is a large space between the anterior wall of the heart and the thorax. Relative heart volume increased somewhat between examinations. Reduction in vascularity of lungs.



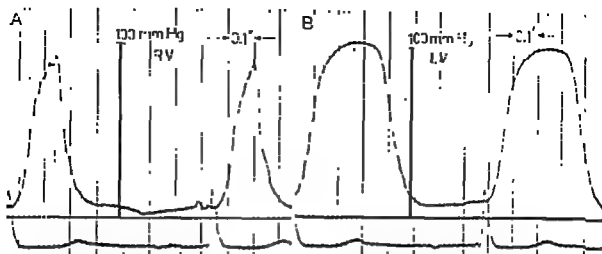

Fig. 653.—Tricuspid stenosis combined with tetralogy of Fallot. Girl, aged 8 (D.B. 46058). Pressure curve from the right ventricle (A) shows a shortened ejection phase, whereas that from the left ventricle (B) shows this phase to be somewhat prolonged.

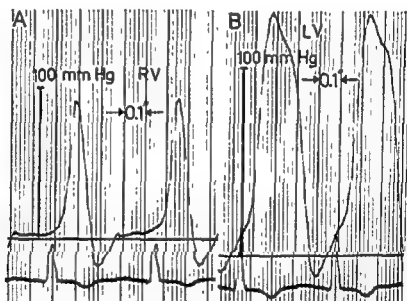

Fig. 654.—Tricuspid stenosis with valvular pulmonary stenosis. Girl, aged 11 (E.H. 430128). Pressure curves from the right (A) and the left (B) ventricle show changes similar to those in Figure 653.

in one of an over-riding aorta—the ejection phase is strikingly short, indicating small diastolic filling. The large shunt from the right atrium to the left results in increased diastolic filling of the left ventricle, which has a considerably longer ejection phase (Figs 653, B and 654, B).

Decreased filling of the right ventricle and a fall in the stroke volume may also be caused by right ventricular failure. It is nevertheless hardly probable that the right ventricle would become incompetent at this age, in the presence of such mild pul-

but fills the whole interval between the first sound and the pulmonary component of the second sound. The duration of the murmur corresponds to the ejection phase of the right ventricle (Fig. 653).

In cases E.H. 430128 and L.E. 461207, the systolic murmur was louder and lasted until the aortic component (Fig. 656). In pulmonary stenosis, the pulmonary component usually occurs considerably later than the aortic component, but in these cases the former could not be distinguished. It probably occurred earlier and was masked

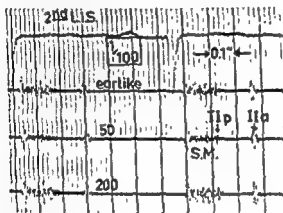

Fig. 655.—Phonocardiogram in tricuspid stenosis. Systolic murmur (S.M.) over the aortic component, which is the pulmonary component, the short right atrial component phase. Bored in the filters.

monary stenosis and tetralogy of Fallot, respectively. The normal end-diastolic pressure in the right ventricle is a further argument against ventricular failure.

The shortened ejection phase in the right ventricle is reflected on the phonocardiogram. It is particularly apparent in case D.B. 460508 (Fig. 655), in which the blood from the ventricle could escape into the over-riding aorta. The aortic component of the second sound is slightly late, but the most striking feature is that the pulmonary component occurs abnormally early and is extremely faint, inaudible to the ear. The systolic murmur, caused by the blood flow through the pulmonary stenosis, is short

by the murmur, which could not, therefore, be due to pulmonary stenosis alone. In case E.H. 430128 a sound was recorded 0.10 sec after the second sound. It could not be an opening snap of the tricuspid valve, since the summit of the *v* wave in the right atrium occurred before the second sound. It was probably a loud third sound due to dilatation of the left ventricle. Moreover, a faint protosystolic murmur was present

#### ANGIOCARDIOGRAPHY

Angiocardiographic examination was performed in three cases. In one in which tricuspid stenosis was combined with

ogy of Fallot, selective angiocardiography was used, in view only of the latter malformation. The contrast medium was injected into the right ventricle; consequently, the tricuspid stenosis was not visualized.

In two other cases (Fig. 657), the contrast medium was injected into the right atrium. Frontal and lateral projections were chosen, since, in view of the fact that the level of the systolic pressure was the same in both ventricles, it was considered essential to establish the position of the aortic

them. The examination gave no grounds for suspecting the presence of a communication between the ventricles. In both cases the left atrium and ventricle and the aorta had a normal shape and size. Filling of a small right ventricle via the right atrium, when the left atrium and ventricle have not yet been visualized, affords strong indirect evidence of the existence of tricuspid stenosis as well. It is, of course, not improbable that similar features could be ob-



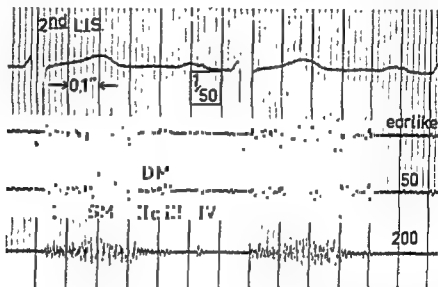

... stenotic valvular pulmonary stenosis and patent SM) over the 2nd left interspace the 2nd sound (IIa). No pulmonary present, as well as a 3rd heart ably of atrial origin (IV) Boxed idard frequencies of the filters

root. It is possible that these projections were not ideal for study of the stenosed atrioventricular valve. However, because of the anteromedial position of the anterior segment of the atrium, it is uncertain whether the orifice would have been visualized better in oblique projections. The two cases exhibited almost identical features. The right atrium emptied into the right ventricle by means of a narrow stream of contrast medium. The ventricle was small and its wall greatly thickened. Typical valvular pulmonary stenosis and a distinctly dilated pulmonary artery were depicted. An interatrial communication was present in one of

served in primary hypoplasia of the right ventricle without stenosis of the tricuspid orifice (cf. pp. 736 and 737).

#### UNDERDEVELOPED RIGHT VENTRICLE WITHOUT TRICUSPID ATRESIA OR STENOSIS

We had one case of an underdeveloped right ventricle without tricuspid stenosis. There was a coincident large ventricular septal defect, both infundibular and valvular pulmonary stenosis, a patent foramen ovale and a patent ductus arteriosus. Complete diagnosis was made only at autopsy.

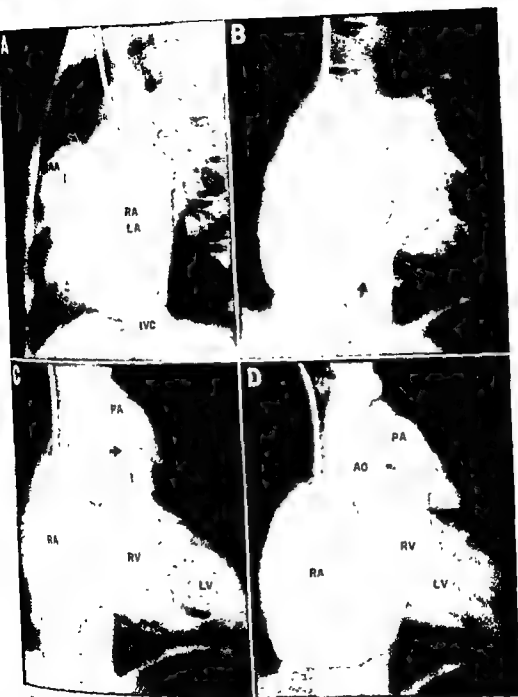

Fig. 457.—Tricuspid stenosis and valvular pulmonary stenosis. Girl, aged 9 (E.H. 430128). Arrow in B points to a thin, membranous filling defect, II represents either the anterior medial border of right atrium or the atrioventricular bundle. Truncus aortae is markedly stenosed. Right coronary artery is not seen. Aorta is not seen. L4 and L5, left and right atria. LV and RV, left and right ventricles. PA, pulmonary artery. RAA, right auricular appendage.



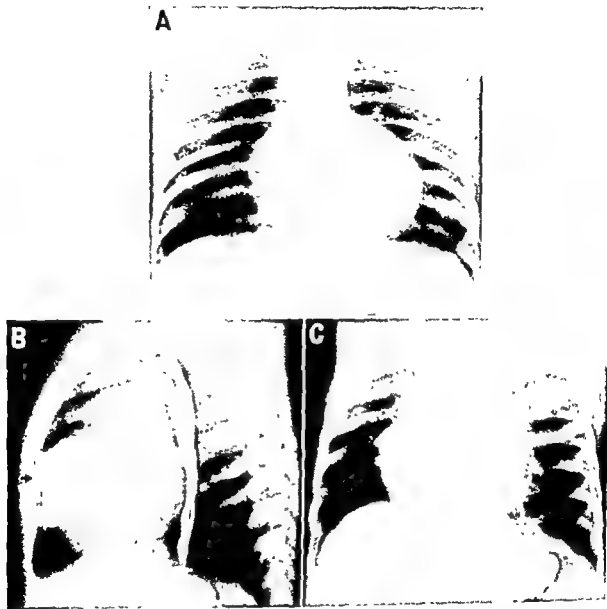

Fig. 658.—Underdeveloped right ventricle and patent foramen ovale. Girl, aged 1 yr. (K.E. 510426). Heart has same appearance as in tricuspid atresia, with considerable enlargement of right atrium and left ventricle. Right auricular appendage = contiguous to anterior wall of the thorax (arrow in B). Greatly reduced vascularity of lungs.

**GIRL, AGED 1 YEAR (K.E. 510426).**—A murmur was noted immediately after birth, but development was normal until 7 months of age, when she began to have attacks of cyanosis and loss of consciousness. Successive exacerbation took place and she became permanently cyanotic. On examination, she presented moderate cyanosis but neither dyspnea nor edema. The cardiac findings were characterized by a very loud, long systolic murmur which lasted throughout the second sound, it had a maximum over the second left inter-space. No precordial bulge was present.

**Electrocardiography**—This showed left

ventricular hypertrophy, but also signs of right ventricular activity, although less than normally.

**Roentgenologic examination.**—The heart was moderately enlarged (Fig 658), the right atrium was greatly dilated and was contiguous to the anterior wall of the thorax. The ventricular portion had a characteristic shape; there was considerably increased curvature with a slight prominence in the superior lateral segment, indicating that it was formed chiefly by the left ventricle. The ventricle was greatly dilated and enlarged.

The vascularity of the lungs was sparse and

the pulmonary artery could not be identified. The appearance was thus in good conformity with the assumption of an underdeveloped right ventricle.

**Cardiac catheterization (Fig 659).**—The catheter was introduced through the saphenous vein. It could not be passed through the tricuspid orifice but could on the other hand, be advanced into the left atrium and ventricle. No right to left interatrial shunt was found, but a right to left inter-ventricular shunt was present. The blood had presumably passed, during diastole, from the right atrium through the right ventricle to the left ventricle.

**Angiocardiographic examination.**—This was performed by injection of the contrast medium into the greatly enlarged right atrium through a catheter with the tip directed toward the foramen ovale. The contrast medium passed into the left atrium, and the left ventricle was visualized immediately, whereas no right ventricle could be identified. Only in retrospect was it observed that an extremely small right ventricle had been depicted in the first exposures in the series. The tricuspid orifice was patent, but it could not be established whether or not stenosis was present. No satisfactory filling of the pulmonary artery was obtained. This would have required complementary angiocardiography with injection into the left ventricle; this examination was not made. No patent ductus arteriosus was visible.

**Autopsy.**—The patient died one month later. Autopsy was performed at the Pediatric Clinic in Gothenburg; the autopsy report has kindly been placed at our disposal by Dr. L.E. Carlsson. There were considerable hypertrophy and moderate dilatation of the left ventricle and right atrium. The tricuspid orifice was of about normal width and led to a small ventricle (about  $1.5 \times 1$  cm), this, in turn, communicated with the left ventricle through a large defect in the muscular part of the ventricular septum. Circumscribed infundibular stenosis (3 mm in diameter) was found in the right ventricle, with dilatation of the infundibulum into a small, thin-walled third ventricle. The pulmonary artery was of practically normal width, and the ductus arteriosus was patent.

Hypoplasia of the right ventricle without tricuspid stenosis has been described by Cooley *et al* (159). In one case the right coronary artery was lacking, but in another "there was no obvious reason for the right ventricle hypoplasia."

In order to explain the findings on catheterization, it is necessary to assume that the small right ventricle functioned as a channel through which the blood flow passed, during diastole, from the right atrium to the left ventricle. There was, in fact, no right to left interatrial shunt. The passage

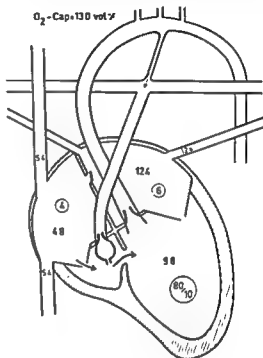

Fig. 659.—Underdeveloped right ventricle

CONTRAST MEDIUM O<sub>2</sub> CONTENT IN VOLUMES %.

of the contrast medium from the right atrium to the left atrium during angiocardiography was due to the fact that the injection was made with the tip of the catheter directed toward the foramen ovale. No such sequence of events is found in uncomplicated atrial septal defect, but it may take place in cases in which the small right ventricle offers high resistance to the flow.

This rare malformation is difficult to distinguish from tricuspid stenosis or atresia, a fact also stressed by Cooley *et al* (159).

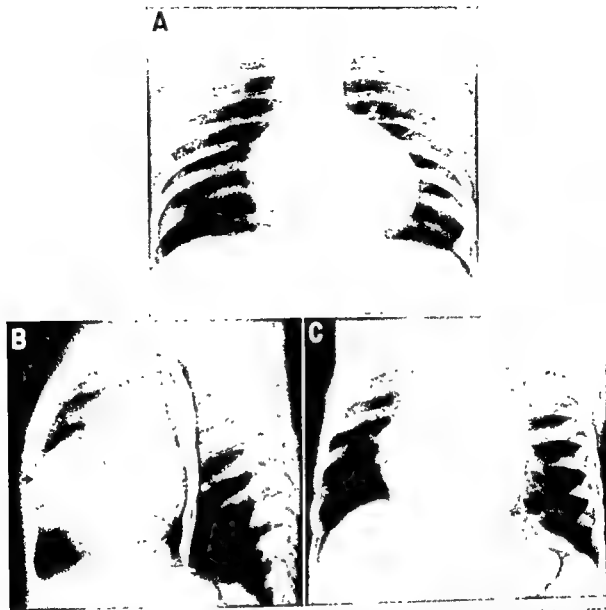

Fig. 658.—Underdeveloped right ventricle and patent foramen ovale. Girl, aged 1 yr. (K.E. 510426). Heart has same appearance as in tricuspid atresia, with considerable enlargement of right atrium and left ventricle. Right auricular appendage is contiguous to anterior wall of the thorax (arrow in B). Greatly reduced vascularity of lungs

**GIRL, AGED 1 YEAR (K.E. 510426)**—A murmur was noted immediately after birth, but development was normal until 7 months of age, when she began to have attacks of cyanosis and loss of consciousness. Successive exacerbation took place and she became permanently cyanotic. On examination, she presented moderate cyanosis but neither dyspnea nor edema. The cardiac findings were characterized by a very loud, long systolic murmur which lasted throughout the second sound, it had a maximum over the second left inter-space. No precordial bulge was present.

**Electrocardiography**—This showed left

ventricular hypertrophy, but also signs of right ventricular activity, although less than normally.

**Roentgenologic examination**—The heart was moderately enlarged (Fig 658), the right atrium was greatly dilated and was contiguous to the anterior wall of the thorax. The ventricular portion had a characteristic shape, there was considerably increased curvature with slight prominence in the superior lateral segment, indicating that it was formed chiefly by the left ventricle. The ventricle was greatly dilated and enlarged.

The vascularity of the lungs was sparse and

TABLE 25—MITRAL ATRESIA ANATOMY OF ASSOCIATED MALFORMATIONS, SYMPTOMS AND CLINICAL FINDINGS IN 7 CASES

CASE	ASSOCIATED MALFORMATIONS*	GENERAL CONDITION	CYANOSIS	LIVER	CARDIAC FINDINGS
520823 (ad., mo.)	Angio + Cath. + Autopsy Communication between atria via coronary sinus + single ventricle + patent ductus	Underdeveloped, easily fatigued; death at age 11 mo	Severe since birth	Large pulsating	Precordial bulge; acc. 2nd sound over pulm area; no murmur
511101 (ad., mo.)	Angio + Autopsy Comple- te anomalous venous return in RA + rudimen- tary LA + large RV + ru- dimentary LV + small VSD + valv. pulm steno- sis + origin of aorta and PA from RV	Spells of uncon- sciousness, easily fatigued; death at age 7 mo.	Severe since birth	Normal	Acc. pure 2nd sound over pulm. area; harsh systolic murmur, 4th L I S
490814 (ov., yr.)	Angio + Cath ASD + VSD + transpos of great vessels + large RV + small LV	Walks max 30-40 m on the level	Severe since birth	Slightly enlarged	Acc. pure 2nd sound over pulm area; harsh systolic murmur over whole precordium
551221 (ov., 1 yr ad.)	Angio + Cath Common atrium + single ventricle + transpos of great ves- sels + stenosis or atresia of left pulmon artery branch	Underdeveloped; dyspnea	Severe since birth	Normal	Murmur late in systole, 2nd R I S
491124 (ad., yr.)	Angio + Cath Dextrocar- dia + small ASD + trans- pos of great vessels + large RV with small out- let chamber (LV?) from which PA takes its origin	Normal develop- ment; walks max 200 m	Severe since birth	Normal	Precordial bulge, 2nd sound nor- mally split, high- frequency diastolic murmur, 4th L I S
490719 (ov., yr.)	Angio + Cath All pulmo- nary veins opening into RA + ASD + large VSD with overriding aorta + small LV	Retarded devel- opment, walks max 300 m; dyspnea	Slight	Normal	Precordial bulge; acc 2nd sound; grade 4 pansystolic murmur + low- frequency diastolic murmur over apex
551018 (ad., mo.)	Autopsy Common atrium + large RV + small LV + large VSD + patent duc- tus arteriosus + aplasia of inf vena cava (lower part drained by hemiazygous v) + 10 accessory spleens	Severe dyspnea, edema, death at age 3 mo	Slight	Marked en- large- ment	Grade 4 systolic murmur

\* Cath = cardiac catheterization. Angio = angiocardiology

enlarged liver is as common a finding in tricuspid stenosis. The second heart sound is usually accentuated, owing to the position of the aorta or pulmonary hypertension. The presence of a murmur is due to an associated malformation, such as pulmonary stenosis or ventricular septal defect. A murmur may be lacking. A diastolic murmur is sometimes heard, probably due to the large flow through the tricuspid valve.

### ELECTROCARDIOGRAPHY

The ECG varies according to the nature of the associated malformations. All except one of our cases showed right ventricular hypertrophy.

small, rudimentary, non-functioning blind pouches. In one case, S P. 551221, the ECG

CONGENITAL MITRAL atresia is considerably less common than tricuspid atresia. From the functional standpoint they are similar, in that in both malformations there is a cor triloculare biatriatum, with complete arteriovenous mixing of the blood in the heart.

If a large atrial septal defect is present, the left atrium can be drained without difficulty into the right atrium. Edwards (216) has described the autopsy findings in five cases in which the communication between the atria consisted of a patent foramen ovale. Under such conditions, there is difficulty in emptying the left atrium. The pressure rises, the foramen ovale is dilated, and the valve is forced over to the right atrium, thus permitting a left to right shunt. A ventricular septal defect allows the flow to pass from the right ventricle to the left. A single ventricle is sometimes present. The great vessels are often transposed.

As a rule, the pulmonary flow is decreased. The high pressure in the left atrium results in pulmonary hypertension and increased resistance in the pulmonary vascular bed, thus causing a diminution in the pulmonary flow.

Mitral atresia is sometimes combined with atresia of the aortic valve, the left ventricle is then a nonfunctioning cavity (266). The systemic flow is maintained by the pulmonary artery through the ductus arteriosus. Patients with such malforma-

tions survive for at most a few days after birth (650).

Our series contains seven cases of mitral atresia. The anatomic diagnosis and symptoms and signs are assembled in Table 2. The diagnosis was verified at autopsy in three cases. Transposition of the great vessels was present in five cases. Two patients had complete anomalous venous return.

#### CLINICAL FEATURES

All but one of our patients were cyanotic from birth. Even three patients without pulmonary stenosis were severely cyanotic. Since there was a marked impediment to emptying the left atrium, the pulmonary flow was decreased. In case E.L. 520823 the foramen ovale was sealed, and the only communication between the atria consisted of an opening between the left atrium and the coronary sinus. It was only  $5 \times 5$  mm and was insufficient for effective drainage of the left atrium. All of the pulmonary veins opened normally on the left side. The patient was deeply cyanotic. On the other hand, cyanosis was only slight in one patient with complete anomalous pulmonary venous drainage and in another with a common atrium.

Severe disability characterized all of our cases. Three patients died during the first year of life. The oldest patient was aged 9 years, in this case all the pulmonary veins opened into the right atrium.



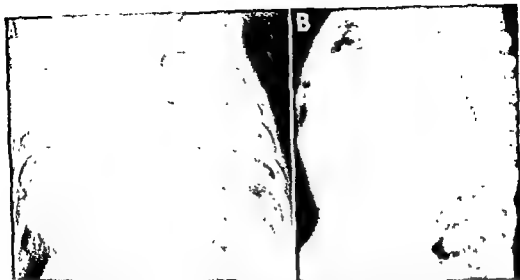

Fig 661.—Mitral atresia, drainage of left atrium through the coronary sinus, single ventricle, and patent ductus arteriosus. Girl, aged 7 months (E L 520823), see Figure 666. Greatly enlarged left ventricle, patent ductus arteriosus, and patent foramen ovale.



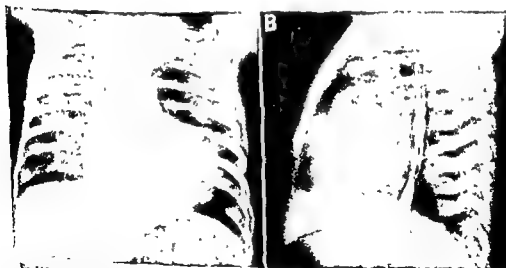

Fig 662.—Mitral atresia, complete abnormal venous return to right atrium, rudimentary left ventricle, valvular pulmonary stenosis, patent ductus arteriosus, and patent foramen ovale. Girl, aged 7 months (E L 520823), see Figure 666.

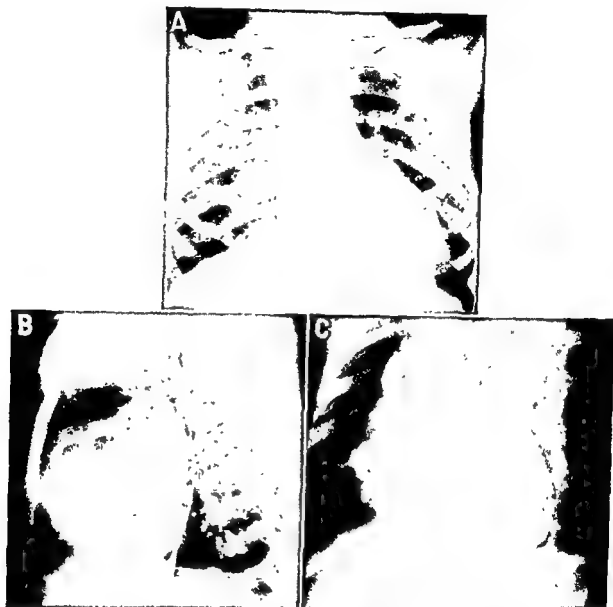

Fig. 660.—Mitral atresia, transposition of great vessels, and rudimentary left ventricle. Boy, aged 3 (G A. 490814), see Figure 665. Enlargement of right atrium and ventricle, shape of the latter is hypertrophic. Narrow vascular pedicle, as in transposition of the great vessels; considerably increased vascularity of lungs, no enlargement of left atrium.

showed no definite ventricular hypertrophy, a single ventricle was present

#### ROENTGENOLOGIC EXAMINATION

The roentgenologic findings in this condition are unspecific and presumably seldom give rise to suspicions of mitral atresia. The roentgenologic appearance is highly variable, due to the multiplicity and divergent nature of the associated malformations. The size of the left atrium in particu-

lar is subject to great variations, depending on its draining conditions and the possible occurrence of anomalous venous return. These variable features are illustrated by three of our cases (Figs. 660–662).

**BOY, AGED 3 YEARS (G A. 490814, Fig. 660)**  
—The heart, which was moderately enlarged, had a strikingly narrow vascular pedicle with no distinct aortic arch segment. The pulmonary artery was not visualized, but the lungs had abundant vascularization. The right atrium and ventricle were enlarged, but the left atrium was not dilated. The appearance was

artery. These conditions also apply in complete anomalous venous return to the right atrium. The only difference is that, in the latter malformation, samples from the left atrium also have the same oxygen content as the aforementioned vessels, whereas in mitral atresia, saturated blood is found. In our cases, the catheter did not pass into the left atrium. Moreover, the results of gas analyses are somewhat unreliable in infants with severe cyanosis. The saturation of the blood may vary considerably from one moment to the next, and all the blood

there is also a rise in pressure in the right atrium, with giant *a* waves fully comparable to those seen in tricuspid atresia (Fig. 663).

It is scarcely possible to diagnose mitral atresia with certainty by means of cardiac catheterization, even if the oxygen content and the pressure are determined in all the chambers of the heart and the great vessels. Complementary angiocardigraphic examination is required, not the least reason for which is to establish the nature of the associated malformations that exist.

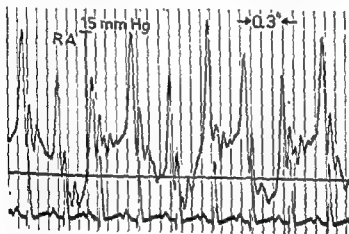

Fig. 663.—Mitral atresia. Girl, aged 9 months (E L 520823). Pressure recording from right atrium shows giant *a* waves.

samples cannot be taken simultaneously. It is sometimes possible to demonstrate transposition of the aorta by means of the position of the catheter (e.g., G. A. 490814). In case E L 520823, the catheter passed through the patent ductus into the descending aorta. The pressure was the same in the aorta and in the pulmonary artery, and the oxygen content of the two vessels was also the same, it could not be determined whether or not a shunt was present. A murmur was audible. At autopsy three months later, only a narrow patent ductus was found (inner diameter at most 2 mm). The pressure in the right ventricle corresponds to the systemic pressure. The flow through the right atrium is exceedingly low and the resistance to filling of the hypertrophied ventricle high. Consequently,

#### ANGIOCADIOGRAPHY

It should be possible at angiocardiology to establish the diagnosis by injection of the contrast medium into the left atrium. This could, however, be done in only one

case as a complementary examination with injection of contrast medium into the ventricle, this was shown to be single. Both the aorta and the pulmonary artery, which were transposed, were given off entirely from it.

In one case, intravenous injection showed only that the right atrium was enlarged and the great vessels transposed. Definitive





artery. These conditions also apply in complete anomalous venous return to the right atrium. The only difference is that, in the latter malformation, samples from the left atrium also have the same oxygen content as the aforementioned vessels, whereas in mitral atresia, saturated blood is found. In our cases, the catheter did not pass into the left atrium. Moreover, the results of gas analyses are somewhat unreliable in infants with severe cyanosis. The saturation of the blood may vary considerably from one moment to the next, and all the blood

there is also a rise in pressure in the right atrium, with giant *a* waves fully comparable to those seen in tricuspid atresia (Fig. 663).

It is scarcely possible to diagnose mitral atresia with certainty by means of cardiac catheterization, even if the oxygen content and the pressure are determined in all the chambers of the heart and the great vessels. Complementary angiocardigraphic examination is required, not the least reason for which is to establish the nature of the associated malformations that exist.

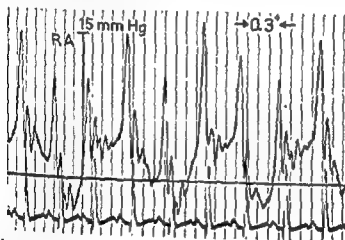

Fig 663 — Mitral atresia. Girl, aged 2 months (E L 520823). Pressure recording from right atrium shows giant *a* waves

samples cannot be taken simultaneously. It is sometimes possible to demonstrate transposition of the aorta by means of the position of the catheter (e.g., G A 490814). In case E L 520823, the catheter passed through the patent ductus into the descending aorta. The pressure was the same in the aorta and in the pulmonary artery, and the oxygen content of the two vessels must also be the same, it could not be determined whether or not a shunt was present. No murmur was audible. At autopsy three months later, only a narrow patent ductus was found (inner diameter at most 2 mm). The pressure in the right ventricle corresponds to the systemic pressure. The flow through the right atrium is exceedingly large and the resistance to filling of the hypertrophied ventricle high.

## ANGIOCADIOGRAPHY

It should be possible at angiocardiology to establish the diagnosis by injection of the contrast medium into the left atrium. This could, however, be done in only one of our cases (Fig 664). It could be shown that the left atrium emptied exclusively into the right atrium.

Here, this was shown to be single. Both the aorta and the pulmonary artery, which were transposed, were given off entirely from it.

In one case, intravenous injection showed only that the right atrium was enlarged and the great vessels transposed. Definitive

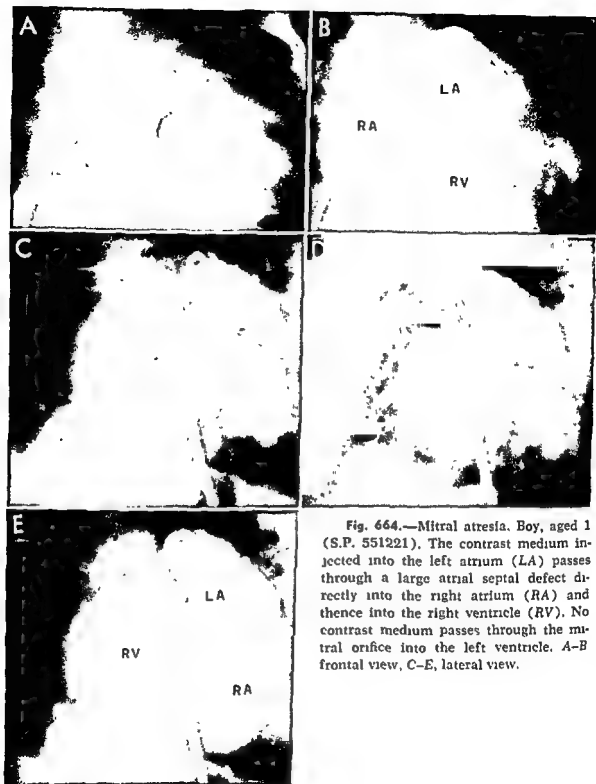

Fig. 664.—Mitral atresia. Boy, aged 1 (S.P. 551221). The contrast medium injected into the left atrium (LA) passes through a large atrial septal defect directly into the right atrium (RA) and thence into the right ventricle (RV). No contrast medium passes through the mitral orifice into the left ventricle. A-B frontal view, C-E, lateral view.



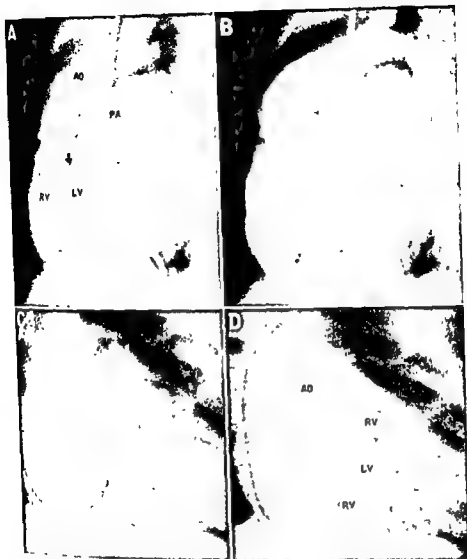

Fig 663 — Mitral atresia, transposition of great vessels, and rudimentary left ventricle. Boy, aged 3 (G A 490814). Tip of the catheter is in the rudimentary left ventricle, which communicates through a 1 cm-wide septal defect with the large right ventricle (arrow in A points to defect). Pulmonary artery arises from the left ventricle, which lies behind the right. During inspiration, the catheter tip recouls into the large right atrium, and the coronary sinus and cardiac veins become partly filled. Owing to the right ventricular enlargement, the small cardiac vein (1 in F and G) is larger than the middle cardiac vein (3 in F and G). 1, great cardiac vein, 2, small cardiac vein, 3, middle cardiac vein. Ad, descending aorta, AO, aorta, CS, coronary sinus, LV and RV, left and right ventricles, PA, pulmonary artery, RA, right atrium (continued)

analysis. Selective angiocardiology was therefore performed, with injection of the contrast medium into the left ventricle; both the right ventricle and a wide ventricular septal defect were visualized at the same time (Fig. 665). The left ventricle

showed considerable enlargement of the right atrium, whereas the details of the other parts of the heart were poorly visualized, owing to dilution of the contrast medium. When—in the second examination—the contrast medium was injected into the

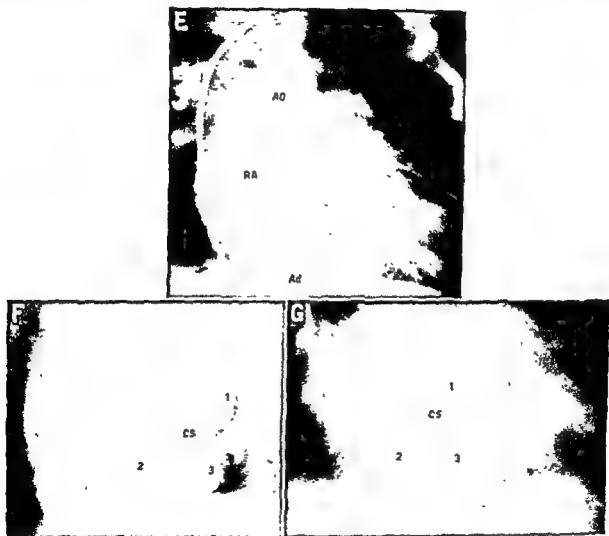

Fig. 665 (cont)

was small and had the appearance of an outlet chamber. The pulmonary artery arose from it. No direct evidence of mitral atresia was afforded, since the left atrium was not visualized. The diagnosis was made on the basis of the underdevelopment of the left ventricle, despite its wide communication with the right ventricle, and the findings on cardiac catheterization.

In a second case (Fig. 666), the first examination—using intravenous injection—

large ventricle, the aorta was clearly visualized and a patent ductus could also be identified. Slight filling was obtained of an anteriorly placed small portion of the single ventricle. The pulmonary artery arose from this smaller cavity, which appeared on the angiocardiology as an outlet chamber having a wide communication with the large ventricle. Since we were anxious to visualize the left atrium as well—which appeared from the ordinary roentgenologic examina-

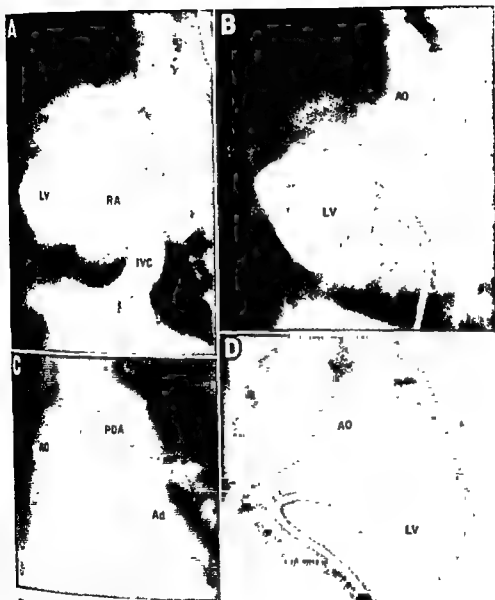

Fig 666a — Mitral atresia, single ventricle, and patent ductus arteriosus. A, B, C, D, left ventricle, E-H, right atria, I, inferior vena cava, J, ascending aorta, K, descending aorta, L, patent ductus arteriosus. The heart is single ventricle, which communicates with an outlet chamber (G). The aorta runs in a curve down the right, is large (G), and runs with the ventricle. The mitral orifice (Ad, descending aorta, AO, ascending aorta, IVC, inferior vena cava, LA and RA, left and right atria; LV, single ventricle. PA, pulmonary artery, PDA, patent ductus arteriosus, RV, right ventricle (outlet chamber), VS, ventricular septum (continued)

analysis. Selective angiocardiology was therefore performed, with injection of the contrast medium into the left ventricle, both the right ventricle and a wide ventricular septal defect were visualized at the same time (Fig. 665). The left ventricle

showed considerable enlargement of the right atrium, whereas the details of the other parts of the heart were poorly visualized, owing to dilution of the contrast medium. When—in the second examination—the contrast medium was injected into the

Fig. 665 (cont)

was small and had the appearance of an outlet chamber. The pulmonary artery arose from it. No direct evidence of mitral atresia was afforded, since the left atrium was not visualized. The diagnosis was made on the basis of the underdevelopment of the left ventricle, despite its wide communication with the right ventricle, and the findings on cardiac catheterization.

In a second case (Fig. 666), the first examination—using intravenous injection—

large ventricle, the aorta was clearly visualized and a patent ductus could also be identified. Slight filling was obtained of an anteriorly placed small portion of the single ventricle. The pulmonary artery arose from this smaller cavity, which appeared on the angiogram as an outlet chamber having a wide communication with the larger ventricle. Since we were anxious to visualize the left atrium as well—which appeared from the ordinary roentgenologic examina-



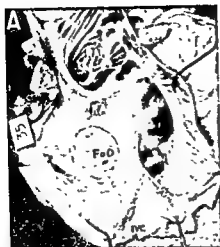

Fig. 666b — Same case as in Figure 666a. Hollow (arrow in D) is seen at the junction of the inferior vena cava and the right atrium. Cerebral artery; Foramen ovale; Pulmonary artery; Right ventricle; Malformation of the heart; LA, left atrium; IVC, inferior vena cava; RV, right ventricle (outlet chamber); PA, pulmonary artery; RAA, right atrial appendage; TV, tricuspid valve; VVC, valve of the inferior vena cava.



tion to be grossly enlarged—an additional angiocardigraphic examination was made. The contrast medium was injected into the outlet chamber, in order to obtain—via the return flow from the lungs—sufficient density in the left atrium. This was found to be

ings that are illustrated in Fig 666b).

In a third case, the contrast medium was injected intravenously. The right atrium, which was filled through a persistent left superior vena cava, was extremely large and partly occupied the site of the left

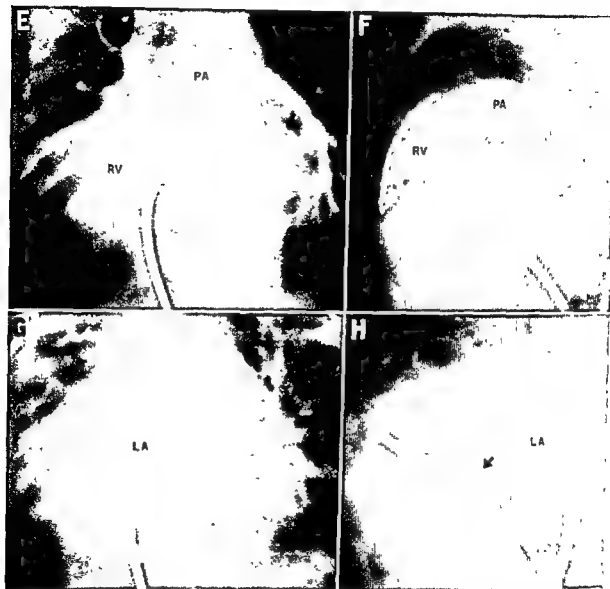

Fig. 666a (cont )

greatly enlarged, it showed inappreciable variations in volume and emptied slowly into the right atrium alone. The borderline between the left atrium and the large ventricle was sharply delimited, and a small bulge was visible in its medial segment. This possibly represented the site of the atresic mitral orifice (cf. the autopsy find-

ings that are illustrated in Fig 666b). The aorta was transposed and arose from a large right ventricle. The pulmonary artery, which was inappreciably filled, arose to the right of the aorta and behind it. The left atrium could not be identified. Autopsy disclosed that the left atrium was the size of a pea and that all of the pulmonary veins emptied into the right atrium. The mitral

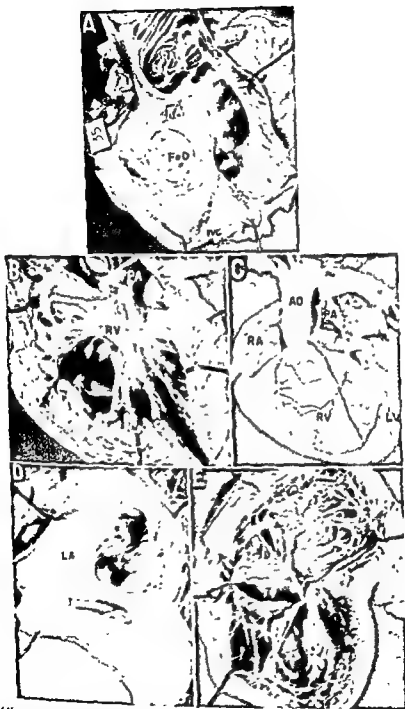

Fig. 666b.—Same case as in Figure 666a. Hollow (arrow in D) is seen at the site of mitral atresia. Coronary sinus connects the left and right atria (probe in A and D), which are enlarged. Tricuspid orifice opens into a single ventricle. The outflow tract to the pulmonary artery and adjacent part of the right ventricle is partly separated from the rest of the ventricle by abnormal columnar trabeculae. Thus smaller chamber lies forward and to the right. Malformed crista supraventricularis (RV in B), AO aorta, F&O fossa ovalis, IVC, inferior vena cava, LA and RA, left and right atria, LV, single ventricle, PA, pulmonary artery, RAA, right auricular appendage, RV, right ventricle (outlet chamber), TV, tricuspid valve, VVC, valve of vena cava.

tion to be grossly enlarged—an additional angiocardigraphic examination was made. The contrast medium was injected into the outlet chamber, in order to obtain—via the return flow from the lungs—sufficient density in the left atrium. This was found to be

ings that are illustrated in Fig. 666b.

In a third case, the contrast medium was injected intravenously. The right atrium which was filled through a persistent left superior vena cava, was extremely large and partly occupied the site of the left

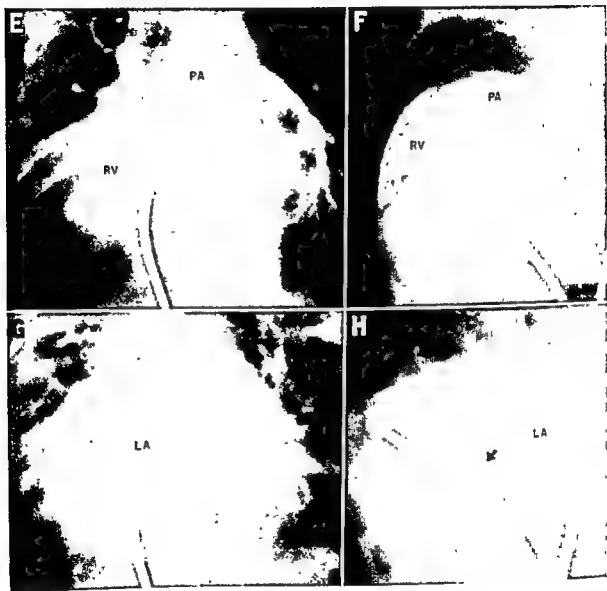

Fig. 666a (cont)

greatly enlarged; it showed inappreciable variations in volume and emptied slowly into the right atrium alone. The borderline between the left atrium and the large ventricle was sharply delimited, and a small bulge was visible in its medial segment. This possibly represented the site of the atresic mitral orifice (cf. the autopsy find-

ings that are illustrated in Fig. 666b. The aorta was transposed and arose from a large right ventricle. The pulmonary artery, which was inappreciably filled, arose to the right of the aorta and behind it. The left atrium could not be identified. Autopsy disclosed that the left atrium was the size of a pea and that all of the pulmonary veins emptied into the right atrium. The mitral

In one of the two remaining cases, selective angiocardiology showed that, during recirculation, the ventricles were opacified only through the right atrium, into which the left atrium emptied.

In the last case, the contrast medium was injected into the hemiazygos vein, which emptied into the coronary sinus (Fig. 667). The examination was so greatly hampered by the marked rotation of the heart that no decisive diagnostic data were obtained. The exact situation could be clarified only at autopsy.

To sum up, it can be stated that a diagnosis of mitral atresia can be established with most certainty on angiocardiology by injection of contrast medium into the left atrium when this chamber can be shown to empty only into the right atrium. If the pulmonary veins are transposed, the same phenomenon can be demonstrated after visualization of a small left atrium, filled from the opacified right atrium via an atrial septal defect. Lack of opacification of the left ventricle from the left atrium during recirculation is presumably of no decisive diagnostic value.

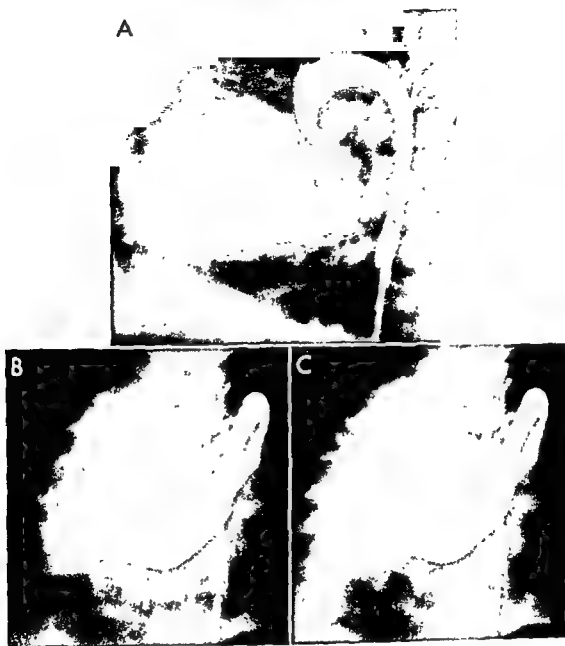

Fig. 667.—Mitral atresia and rotation anomaly. Girl, aged 1 (M.H. 551016). Contrast medium injected into hemiazygos vein, which probably drains the lower part of the body. It empties into the left superior vena cava. The inferior vena cava cannot be identified.

orifice was atresic. There was stenosis of the infundibulum of the hypoplastic left ventricle, which communicated with the right ventricle through a septal defect.

In one case, injection of contrast medium into the right atrium resulted in direct filling of a small left atrium as well. This emptied solely into the right atrium. Complementary examination, with injection of contrast medium into the right

ventricle, disclosed the presence of a ventricular septal defect, through which a small left ventricle was opacified. The aorta, which was narrow, showed an inappreciable degree of over-riding. On recirculation, good opacification of the right atrium occurred, without visualization of the left atrium. It was therefore concluded that all the pulmonary veins were transposed.



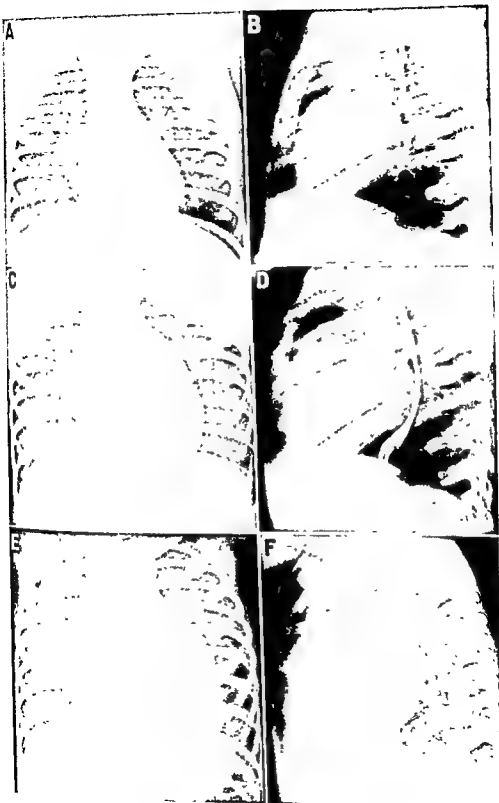

Fig. 668a (legend on facing page)





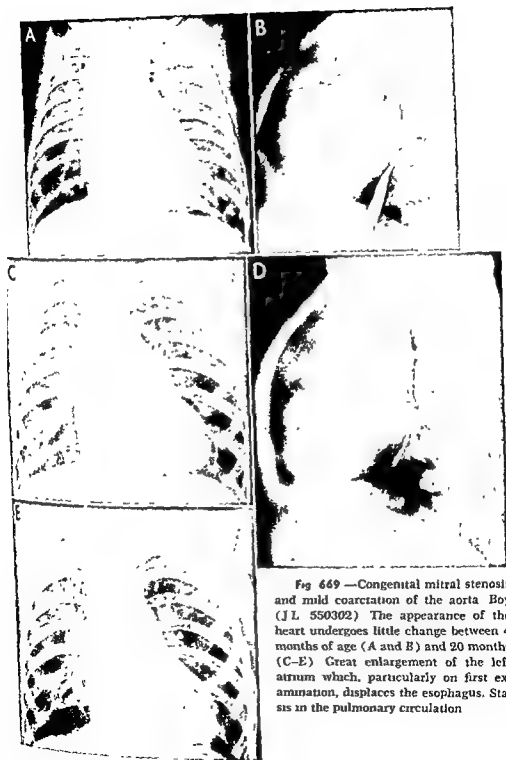

**Fig 669** —Congenital mitral stenosis and mild coarctation of the aorta. Boy (JL 550302). The appearance of the heart undergoes little change between 4 months of age (A and B) and 20 months (C-E). Great enlargement of the left atrium which, particularly on first examination, displaces the esophagus. Stasis in the pulmonary circulation.



The cardiac findings were characterized by an accentuated first sound and a loud, long diastolic murmur over the apex.

The electrocardiogram showed notched P waves in leads I and II, but no right ventricular hypertrophy was recorded from the chest leads.

The first roentgenologic examination was made when the patient was 1 year old (Fig. 668a). The heart, which on repeated examina-

complete A-V block developed in the course of catheterization, which was therefore stopped (The ECG returned to its former state on the following day.) Consequently, we obtained no samples from the pulmonary artery, and the PCV pressure could not be recorded. The arterial oxygen saturation was slightly decreased. Thus, catheterization gave little information of value for the diagnosis. The physical find-



Fig. 668b.—Same case as in Figure 668a. Cusps of the mitral valve form a thick, irregular ring (MV) with a small central orifice (lower arrows). A biopsy specimen taken from the cusps

TABLE 27—CONGENITAL MITRAL STENOSIS.  
FINDINGS ON CARDIAC CATHETERIZATION IN 2 CASES\*

CASE	O <sub>2</sub> CONTENT, VOL %						O <sub>2</sub> CAP VOL %	PRESSURE, MM Hg							
	SVC	IVC	RA	RV	PA	Fem A		RA		RV		PA		PCV	
								Mean	Syst	End - diast		Syst	Diast	wave	Mean
W. 510415	84	107	87	90	—	158	195	4	50	3		61†	45†	—	—
J.L. 550302	108	121	101	102	105	142	145	2	30	4		29	11	15	9

\*For abbreviations see Table 1, p 119

†Complete A-V block appeared on pressure recording in PA. Catheterization was terminated, and PCV pressure was not recorded.

tions during the second year of life was found to increase successively in size, had a typical outline. It was characterized by dilatation of the left atrium, a prominent auricular appendage, enlargement of the right ventricle and atrium, and dilatation of the central pulmonary vessels and the superior vena cava. The width of the aorta and pulmonary artery could not be estimated, since these vessels were partially overlapped by the thymus.

Cardiac catheterization was performed at 2 years of age, the results are seen in Table 27 A

ings and roentgenologic appearance were nevertheless so typical that a diagnosis of mitral stenosis was regarded as unquestionable. Angiocardiography was not performed, on account of the A-V block.

The diagnosis was confirmed at autopsy (Fig. 668b), which showed the cusps of the

what small but not hypoplastic. A number of



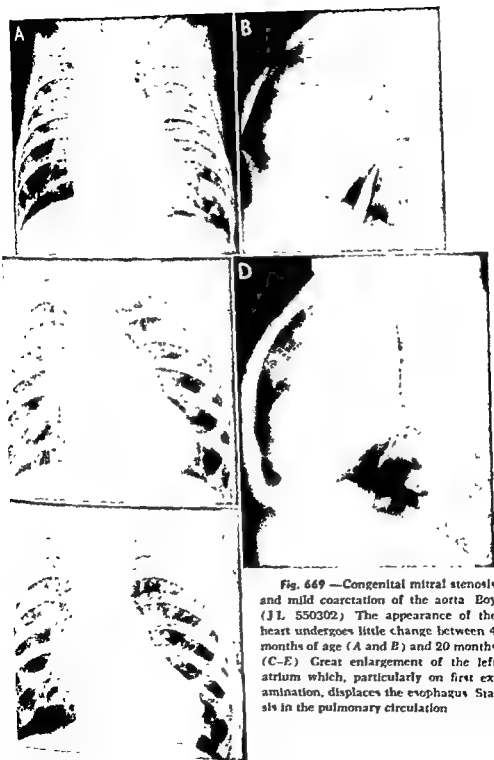

**Fig. 669** —Congenital mitral stenosis and mild coarctation of the aorta. Boy (J.L. 550302). The appearance of the heart undergoes little change between 4 months of age (A and B) and 20 months (C-E). Great enlargement of the left atrium which, particularly on first examination, displaces the esophagus. Stasis in the pulmonary circulation.

yellowish-white, thickened strands, probably endocardial fibroelastosis, were present in the endocardium. The right ventricle and atrium were dilated, and there was pronounced hypertrophy of the trabeculae. The atrial and ventricular septa were intact. The ductus arteriosus was obliterated.

The other patient had slight stenosis, associated with very mild coarctation of the aorta. The diagnosis was based on the physical findings and roentgenologic examinations.

BOY, AGED 1 YEAR 8 MONTHS (J.L. 550302).—Development was normal and he was asymptomatic. A murmur was detected when he was newborn.

The cardiac findings were characterized by an apical presystolic murmur and a short,

vascular markings in the lungs, with indistinct hili, as in venous stasis (Fig. 669). The vessels had a normal appearance.

Cardiac catheterization showed normal coronary artery pressure. The mean PCV pressure was normal, but the *a* wave was abnormally high (Fig. 670).

Angiocardiography was performed by injection of contrast medium into the pulmonary artery. It is seen from Figure 671 that the atrium was greatly enlarged and that it varied considerably during different phases of the cardiac cycle. The left ventricle was of ordinary size, and there was no definitely normal increase in the thickness of its wall. There was suggested dilatation of the ascending aorta. Coarctation, producing inapparent narrowing of the lumen, was visible distal to the origin of the subclavian artery from the aortic arch. Since the coarctation caused

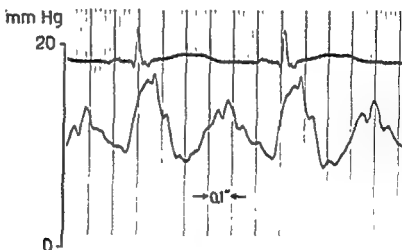

Fig. 670.—Congenital mitral stenosis. Boy, aged 8 months (J.L. 550302). Pressure recording in PCV position. The mean pressure is normal, but the *a* waves are abnormally high.

diamond-shaped murmur in late systole. The coarctation, visualized on angiocardiography, was very mild. The femoral pulse was

sometimes seen in coarctation of the aorta with a direct communication between the upper and lower segments of the vessel.

The electrocardiogram showed an incomplete right bundle-branch block, but neither atrial nor ventricular hypertrophy.

Roentgenologic examinations were made repeatedly between the age of 4 months and 2½ years. The picture was invariably the same. It was characterized by distinct enlargement of the heart, entirely attributable to dilatation of the left atrium, a prominent auricular appendage, and suggested abnormal

marked hemodynamic changes, the considerable enlargement of the left atrium can be explained only by an impediment in the atrioventricular plane. It was difficult to judge whether fibroelastosis of the left ventricle was a contributory factor, but it seemed unlikely in view of lack of thickening of the ventricular wall and the distinct variations in size of the ventricle during the cardiac cycle.

Hilbish and Cooley (334a) attach great importance to stagnation of the contrast medium in the enlarged left atrium. They stated this phenomenon to be significant of mitral stenosis, even in cases with coarctation of the aorta and hypertension and probable signs of left ventricular failure. In our experience, however, it

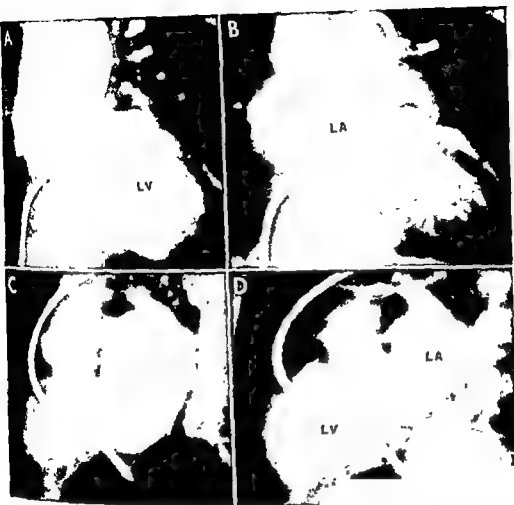

Fig. 671 — Congenital mitral stenosis and mild coarctation of the aorta (see Fig. 669). Boy, aged 1 (J.L. 550302). Contrast medium injected into pulmonary artery. The greatly enlarged left atrium (LA) empties very incompletely in atrial systole (A and D). Ordinary appearance of left ventricle (LV). The degree of mitral stenosis cannot be evaluated.

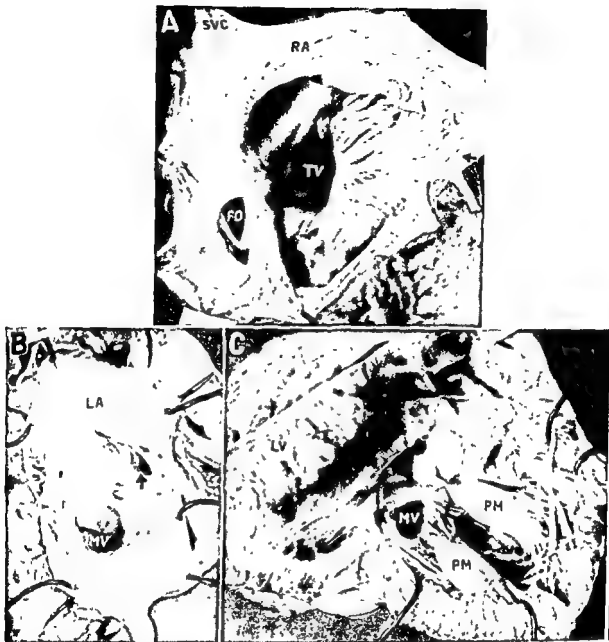

Fig. 672.—Mitral stenosis and patent foramen ovale. Boy, aged 8 months (T.G. 530420). Cusps of the mitral valve are fused into a funnel-shaped tube with an orifice about 7 mm in diameter (MV in B and C). Enlargement of the right atrium but not of the left. The valve does not entirely cover the foramen ovale (arrow in B). Chiari's net is seen in the right atrium (arrow in A). FO, foramen ovale, LA and RA, left and right atria, LV, left ventricle; MV, mitral valve, PM, papillary muscle, TV, tricuspid valve, SVC, superior vena cava

justified to diagnose mitral stenosis in cases only on the basis of the aforementioned phenomenon.

Figure 672 illustrates an autopsy specimen which does not belong to our series, in which the cusps are fused into an annular membrane which greatly constricts the

view of surgical intervention, it is essential to determine whether the malformation is associated with hypoplasia of the ventricle. In this event, valvulotomy is indicated. Definite estimation of the size of the left ventricle can presumably be made only by means of angiocardiology. We have had no experience of this exami-

nation in congenital mitral stenosis, but no difficulties have been encountered in visualizing the left ventricle in adults with acquired mitral stenosis. The contrast medium has then been injected either into the pulmonary artery or directly into the left atrium by the technique of percutaneous puncture (66).

Valvulotomy can be performed even in the presence of fibroelastosis. Two of the patients described by Bower *et al.* (82) were operated on, and one survived. There were also a wide patent ductus and a reversed shunt, and the effect of operation was therefore less evident. The patent ductus was not ligated.

"DUPLICATION OF the mitral orifice" is a malformation consisting of an extra opening in one of its cusps. This might give rise to incompetence of the mitral valve, but it is generally regarded as being of no clinical importance (409, 543). Clinically manifest, congenital mitral incompetence is an exceedingly rare condition. Prior (543) has published an account of one patient who died at 26 years of age. Heart disease had been detected only six years earlier, but the autopsy findings were considered to be indicative of a congenital malformation. Prior wrote: "The free margin of the posterior leaflet was rolled, and there were no chordae tendineae from this leaflet to the papillary muscles." The foramen ovale was patent and only partly covered by the valve. Edwards (218) described a case with a cleft mitral valve, in which heart failure and death occurred at 8 years of age. Helmholz *et al.* (329) reported six cases with corrected transposition of the great vessels, combined with severe malformation of the left atrioventricular valve, which was incompetent.

Our series numbers three cases of mitral incompetence. The heart disease was discovered so early—before 6 months of age—that it must be regarded as a congenital malformation. In one of the patients (M.N. 450424) there was also corrected transposition of the great vessels.\*

\*In the previous edition of our book, this was described as a rotation anomaly.

### CLINICAL FEATURES

The main symptoms and clinical findings are given in Table 28. Case M.N. 450424 was mild, but the two other patients had severe signs and symptoms.

### CARDIAC FINDINGS

Cardiac findings consisted of a left ventricular thrust, a long, loud systolic murmur over the apex, a loud third sound, but no opening snap, and no accentuation of the first sound (Fig. 673). Case B.G. 38120 also had a faint mid-diastolic murmur over the apex. The second sound over the pulmonary area was accentuated in the two severe cases, in which pulmonary hypertension was present. Right ventricular hypertrophy was so severe that it had produced a precordial bulge. Cardiac failure and enlargement of the liver had already developed in these cases, but peripheral edema was lacking.

### ELECTROCARDIOGRAPHY

The findings on patient M.N. 450424 are discussed in connection with the electrocardiographic features in corrected transposition (see p. 808). The other two patients showed signs of pronounced left ventricular hypertrophy, as well as P mitrale. Although both had pulmonary hypertension, only one of them had signs of right ventricular hypertrophy as well (Fig. 674).

## ROENTGENOLOGIC EXAMINATION

Two of the cases presented a roentgenologic appearance which was, in all essentials, the same as that in advanced, acquired mitral incompetence. The left atrium (Figs. 575 and 676) was aneurysmally dilated and the appendage was prominent, the right

interpretation more difficult. A comparison with the angiocardigram showed that the greater part of the anatomical left ventricle lay to the right of the right ventricle and that the aorta, which was narrow, ascended on the left side. The pulmonary artery, which ran medially in the mediastinum, was not visualized on conventional roent-

TABLE 28 — CONGENITAL MITRAL INCOMPETENCE: SYMPTOMS AND CLINICAL FINDINGS IN 3 CASES

Case	AGE AT			GENERAL CONDITION	CYANOSIS	LIVER ENLARGEMENT, EDEMA	CARDIAC FINDINGS
	Diagnosis of Heart Disease	Onset of Symptoms	Examination				
M.N. 450484 (col)	4 mo	5 yr	8 yr.	Physical devel. normal, able to run, on greater exertion, more dyspneic and easily tired than normal children	0	0	Slight precordial bulge, lat. displacement of apex beat, over apex, syst. thrill, long, loud syst murmur, loud 3rd sound
DE 381013 (col)	6 mo	1-2 mo	6 yr	Poor weight gain in 1st year, never able to run more than short distance, worse in recent months, managing only 1 flight of stairs, dyspnea; normal height but underweight	0	Slightly enlarged liver, no edema	Marked precordial bulge, apex beat broad, displaced laterally; wide neck veins, over apex, long, loud syst murmur & 3rd sound, loud diast murmur over 3rd LIS, acc 2nd pulm. sound
BC 381206 (col)	3 mo	10 yr	13 yr.	Successive deterioration in past 3 yr, grade III disability, dyspnea, height normal but underweight	Slight, lips	Slightly enlarged liver, no edema	Marked precordial bulge, apex beat broad, displaced laterally, loud syst & faint diast. murmur over whole precordium, acc 2nd pulm. sound

atrium and ventricle as well as the left ventricle were greatly enlarged. The main trunk of the pulmonary artery and its central branches were dilated, whereas the peripheral vessels of the lungs were narrow, indicating increased resistance in the pulmonary circulation. The aorta was markedly narrow, as an expression of a small output. No intracardiac calcifications were observed. The heart volume was greatly increased.

In the third case (Fig. 677), there was a corrected transposition which made the in-

terpretation more difficult. The central pulmonary vessels were slightly dilated. There was great dilatation of the left atrium, but its appendage was not prominent.

The characteristic appearance in the first two cases—enormous dilatation of the left atrium, enlargement of the left ventricle, dilatation of the central lung veins, and peripheral changes in the pulmonary vessels indicative of increased resistance in this circuit—was highly suggestive of extremely severe mitral incompetence.

The appearance was less specific in the



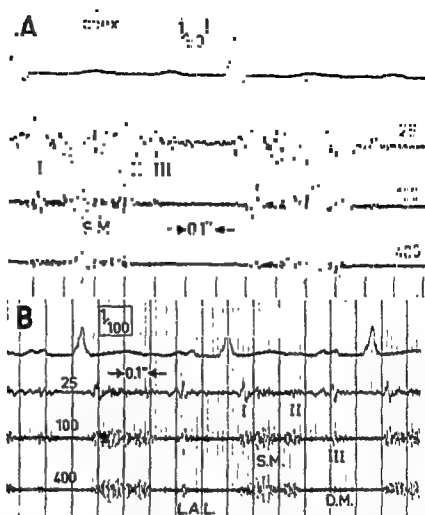

Fig. 673.—Phonocardiograms in two cases of mitral incompetence. A, girl, aged 8 (M.N. 450424). A loud systolic murmur (SM) and broad, fairly high-pitched 3rd sound (III) are recorded over the apex. B, girl, aged 6 (B.E. 461013). A loud systolic murmur (SM), faint 2nd sound (II), broad 3rd sound (III) and possibly a mid-diastolic murmur (DM) are recorded over the left axillary line (LAL) at the level of the mammillae. Boxed figures denote frequency of amplification, other figures denote standard frequencies of the filters.



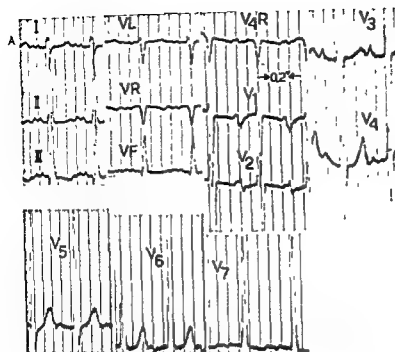

1 874.—A, mitral incompetence. Grl, aged 6 (B E 461013), with moderately raised pressure in the pulmonary artery (*continued*).

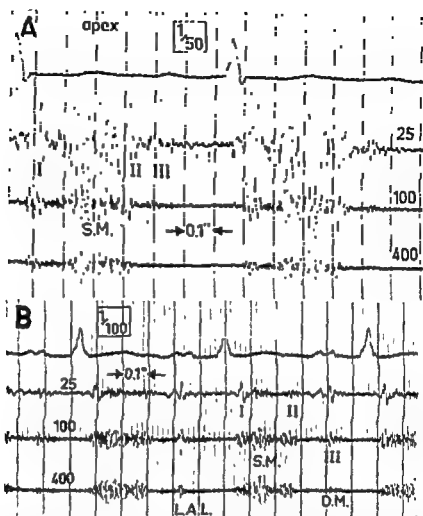

Fig. 673.—Phonocardiograms in two cases of mitral incompetence. A, girl, aged 8 (M.N. 450424). A loud systolic murmur (SM) and broad, fairly high-pitched 3rd sound (III) are recorded over the apex. B, girl, aged 11 (B.E. 461013). A loud systolic murmur (SM), faint 2nd sound (II), broad 3rd sound (III) and possibly a mid-diastolic murmur (DM) are recorded over the left axillary line (LAL) at the level of the mammillae. Boxed figures denote frequency of amplification, other figures denote standard frequencies of the filters.



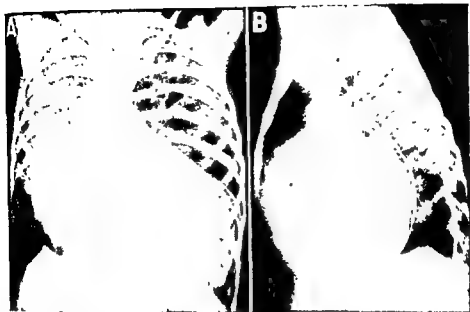

Fig 675 —Mitral incompetence. Girl, aged 11 (B E 461013) Heart volume is more than four times normal. Left atrium is enormously dilated, forming the greater part of the right border. Considerable enlargement of the other chambers of the heart, extremely narrow aorta, great dilatation of arteries and veins centrally in lungs, peripherally, vessels are fairly narrow, middle lobe emphysematous

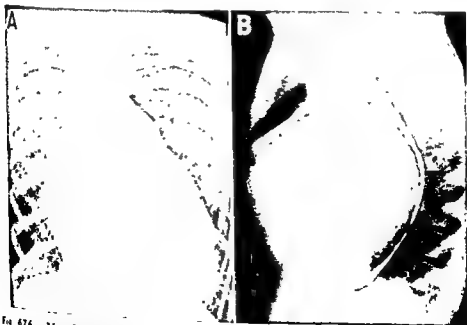

Fig 676 —Mitral incompetence. Girl, aged 13 (B G 381206) Considerable increase in heart volume. Great enlargement of all chambers of the heart, greatest of the left atrium, which forms part of the right border. Marked dilatation of vessels centrally in the lungs, reduction peripherally, narrow aorta

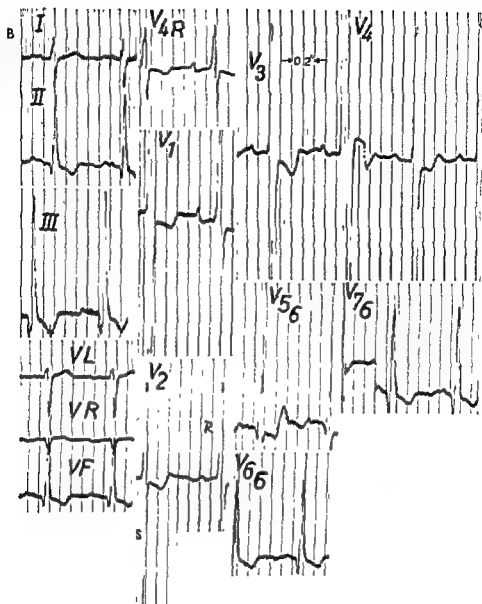

Fig. 674 (cont) —B, mitral incompetence Girl, aged 13 (B G 381206), with severe pulmonary hypertension



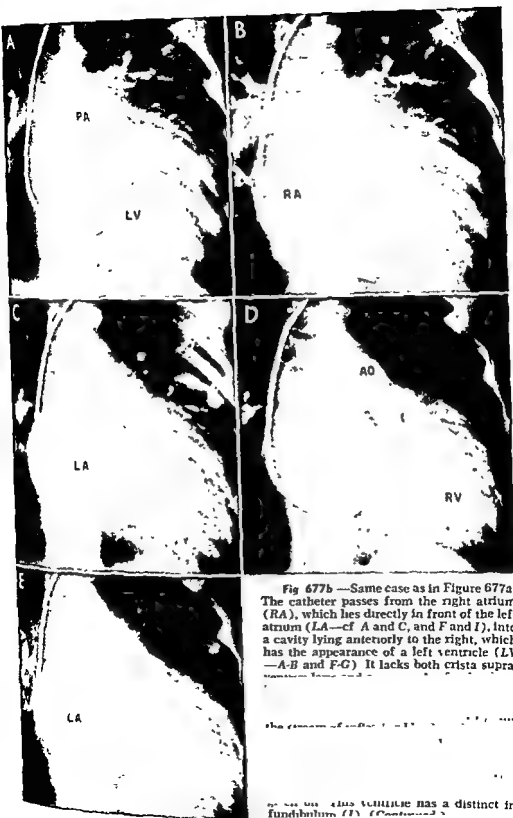

**Fig 677b** —Same case as in Figure 677a. The catheter passes from the right atrium (RA), which lies directly in front of the left atrium (LA—cf A and C, and F and I), into a cavity lying anteriorly to the right, which has the appearance of a left ventricle (LV—A-B and F-G). It lacks both crista supraventricularis and a

the stream of contrast is seen to flow into the

of the left atrium has a distinct infundibulum (I). (Continued)



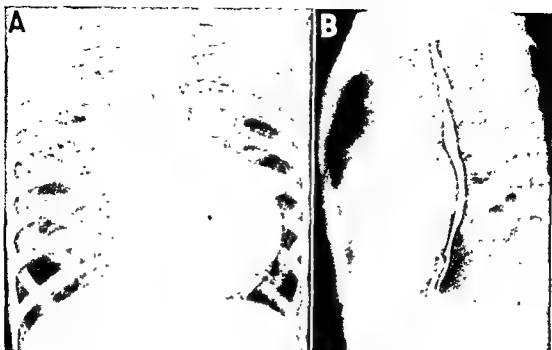

Fig. 677. 8 (M.N., 4) . . . . .  
 aorta lies . . . . .  
 cannot be identified. The left cardiac outline is formed chiefly by the right ventricle. Slight pulmonary stasis.

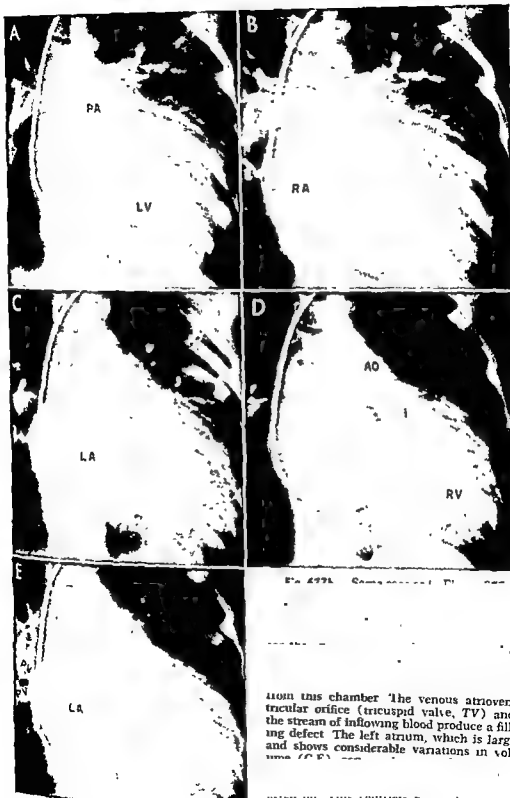

Fig. 477L. Computed Tomography of the Heart.

from this chamber. The venous atrioventricular orifice (tricuspid valve, TV) and the stream of inflowing blood produce a filling defect. The left atrium, which is large and shows considerable variations in volume (C-E),



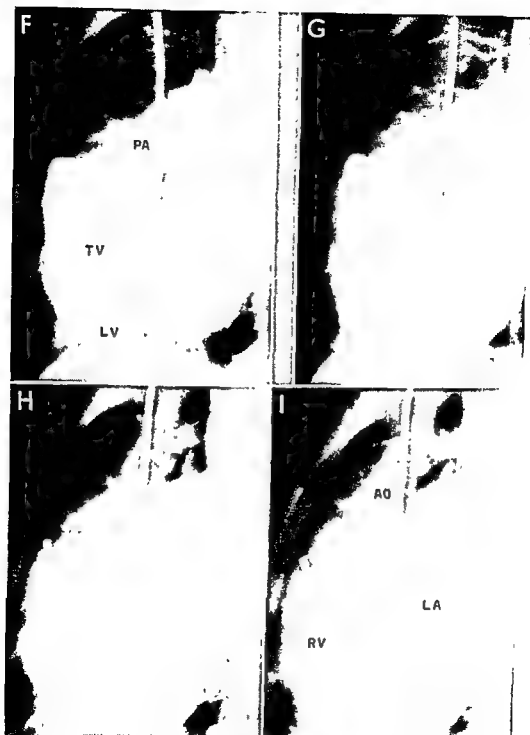

Fig. 677b (cont )

remaining case. By electrokymographic recording of the pulsations in the left atrium it was possible to make a tentative roentgenologic diagnosis of mitral incompetence

ment to emptying, as usually recorded in mitral stenosis, could therefore be ruled out with a high degree of probability.

### ELECTROKYMOGRAPHY

Seemingly typical findings in the electrokymogram of the left auricular appendage

### CARDIAC CATHETERIZATION

The findings obtained on cardiac catheterization are shown in Table 29.

In the mildest case (M.N. 450424), there

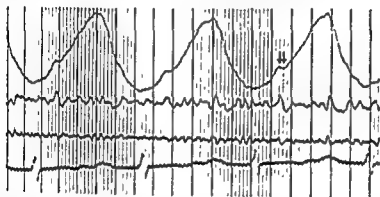

Fig. 678—Electrokymogram of left auricular appendage in congenital mitral incompetence. Girl, aged 8 (M.N. 450424). The descent (between arrows) coinciding with the first part of the ventricular ejection phase is short—0.02–0.03 sec. Continuous rise during the remainder of systole. Normal downward deflection in early diastole.

TABLE 29—CONGENITAL MITRAL INCOMPETENCE FINDINGS AT CARDIAC CATHETERIZATION IN 3 CASES

CARDIAC CATHETERIZATION IN 3 CASES														
Case	O <sub>2</sub> CONTENT, VOL %							O <sub>2</sub> CAP	PRESSURE, MM Hg					
	SVC	HC	RA	RV	PA	PCV	FA		RA	RV	PA	PCV		
M.N. 450424	9.8	10.1	11.1	11.3	11.5	14.1	14.1 = 91%	15.5	5	32/5	27/14	15	20	15
B.E. 461013	8.0	7.8	7.1	7.1	7.0	—	11.7 = 82%	14.3	1	65/5	57/5	—	—	18*
B.G. 381206	11.7	—	11.8	12.3	11.6	—	16.0 = 89%	18.0	5	85/5	70/30	—	—	20*
* Discard.														

\*Damped.

were made in the one case investigated. They consisted of a shortening of the descent marking the movement of the atrioventricular plane toward the apex during the ejection phase of the ventricle, and a continuous rise during and beyond ventricular systole. These features, as well as a normal downward deflection in early diastole, argued in favor of mitral incompetence (Fig. 678). On the other hand, no increased presystolic activity was present. An imped-

was normal pulmonary artery pressure but raised PCV pressure. The curve was not damped and the *v* waves were high (Fig. 679). In the other two cases, the pulmonary artery and PCV pressures were both raised, but the curve of the latter was damped, as is usual when the resistance in the pulmonary vascular bed is high. As a result of this, no tall *v* waves occur.

A small admixture of arterial blood in the right atrium was found in case M.N.



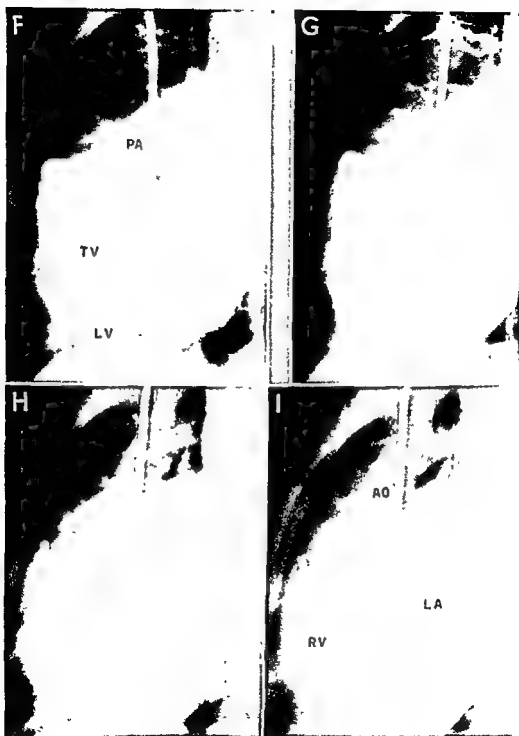

Fig. 677b (cont )

these patients (BE 461013) died in her home one year after examination; it was far from Stockholm and there was no opportunity of performing an autopsy. The other (B.G. 381206) died two years after examination, autopsy was carried out at the County Hospital of Jönköping. The anterior cusp of the mitral valve was found to be lacking and the posterior cusp was rigid. Both the left and the right ventricle were hypertrophied, and the left atrium was

greatly dilated. The pathogenesis of this valvular defect may possibly be analogous to that in Ebstein's disease. In the latter condition, the malformation is considered to arise during the early embryonic stage, owing to incomplete regression and retraction of the connective tissue and musculature of the valvular primordium (35). In our case, in which the anterior cusp of the mitral valve was absent, this process may have failed entirely to take place.

450424, which would indicate an atrial septal defect or anomalous venous return to the right atrium. The shunt was small, but was regarded as significant; this view was substantiated by the findings on angiocardiology. The clinical picture was not, however, affected by this small shunt, the mitral incompetence being the dominating feature. There was probably a patent foramen ovale which, owing to the dilatation of the left atrium, was so greatly widened that the valve did not cover the opening and

the right ventricle, which was enlarged, became filled slowly. Slight opacification of the right atrium occurred simultaneously. No definite conclusions regarding the exact nature of the mitral valve lesion could be drawn, since optimal visualization of the orifice was not obtained with the projections used. Slow emptying of the left atrium, as in this case, is usually found in mitral stenosis, but the extent to which the modified emptying conditions in the presence of dominating mitral incompetence

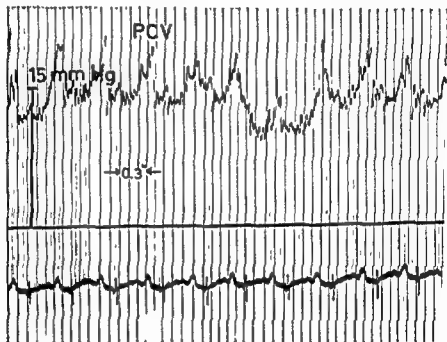

Fig. 679.—PCV pressure curve in mitral incompetence Girl, aged 8 (M.N. 450424) Normal pressure in right pulmonary artery and a small shunt from left to right atrium PCV pressure raised and *a* waves high

thus permitted a left to right shunt. A case of this kind was described by Prior (543).

In all the cases the arterial oxygen saturation was slightly decreased, owing to deficient oxygenation of the lungs. The arteriovenous oxygen difference was not high

can be demonstrated by angiocardiology has not been determined. The enlargement of the right ventricle is nevertheless an argument in favor of mitral incompetence. The corrected transposition provides an explanation of the abnormal relative positions of the chambers of the heart.

The two severe cases presented a characteristic picture. The mitral incompetence was undoubtedly congenital. Symptoms of heart failure appeared in early childhood, and the heart was enormously enlarged. Consequently, it must have been a question, not of duplication of the mitral valve, but of severe malformation of its cusps. One of

#### ANGIOCARDIOGRAPHY

Angiocardigraphic examination was done in one case (M.N. 450424), with the medium injected into the left ventricle (Fig. 677b). The pulmonary artery took off from this ventricle.

The left atrium was greatly dilated and

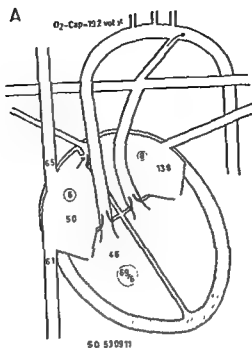

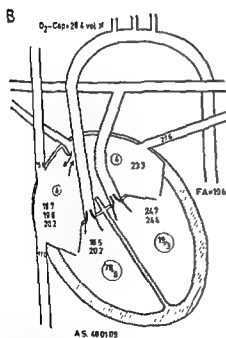

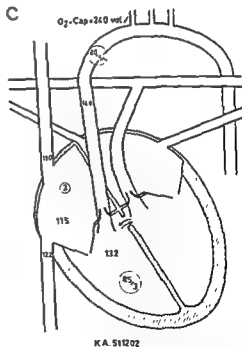

Fig. 680 —Examples of the hemodynamics in complete transposition of the great vessels. A, with patent foramen ovale and patent ductus arteriosus B, with atrial septal defect. C, with ventricular septal defect

## A. COMPLETE TRANSPOSITION

IF THE aorta arises from the right ventricle and the pulmonary artery from the left ventricle, two separate circulatory systems co-exist. In one of them, which comprises the left side of the heart and the pulmonary circuit, oxygenated blood circulates. In the other, consisting of the right side of the heart and the systemic circuit, the circulating blood is venous. During fetal life, this malformation does not imply any markedly pathologic circulation, because the blood in the circulatory systems is effectively mixed through the foramen ovale and the ductus arteriosus. The gas exchange takes place in the placenta, which belongs to the systemic circulation. The only deviation from the normal course is that the more oxygenated blood from the inferior vena cava—of which a large proportion normally passes, via the foramen ovale and the left side of the heart, to the upper part of the body—returns instead to the lower part of the body through the left side of the heart, the pulmonary artery and the ductus arteriosus.

Immediately after birth, once the placental circulation has ceased and the pulmonary circulation is established, a pathologic circulation arises. If there is no communication between the two systems, death ensues. The larger the communication, the greater chance the patient has of surviving. For the blood is well oxygenated

in the lungs, but the oxygenated blood has difficulty in reaching the systemic circuit.

In the presence of an extremely large ventricular septal defect, when the septum is entirely lacking or is so poorly developed that the blood from the ventricles is completely mixed, the great vessels are frequently transposed. This often applies in tricuspid or mitral atresia. In these cases with a single functioning ventricle, the relative position of the great vessels is of no importance whatever for the hemodynamics, consequently, they should not be classified as cases of transposition.

The communication between the two circulatory systems usually consists of a patent foramen ovale or atrial septal defect, patent ductus arteriosus, ventricular septal defect, or a combination of these anomalies. Some examples of the different types of circulation are shown in Figure 680. A less common communication is by means of an abnormal venous return, the opening either of a systemic vein into the left atrium or of a pulmonary vein into the right atrium (as a rule, via a systemic vein). This is hard to establish clinically and is easily overlooked at autopsy. It has also been maintained that bronchial arteries and veins are able to convey a large proportion of the flow between the two systems (27, 216).

The importance of these associated malformations is evident from the survey of

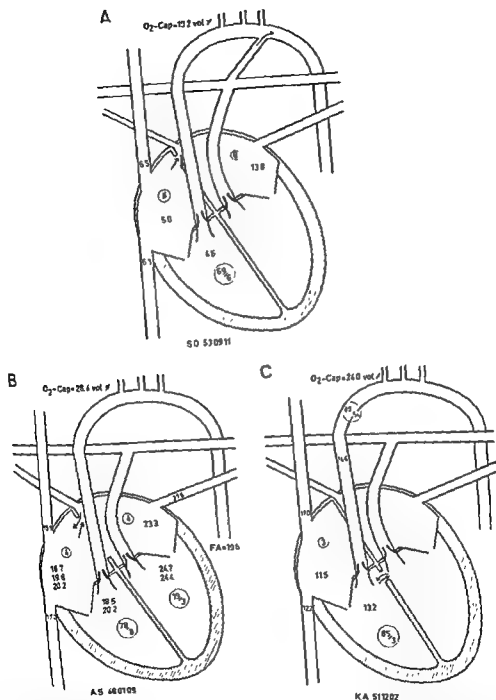

Fig. 480.—Examples of the hemodynamics in complete transposition of the great vessels. A, with patent foramen ovale and patent ductus arteriosus. B, with atrial septal defect. C, with ventricular septal defect



123 cases reported by Hanlon and Blalock (315). The patients with a ventricular septal defect lived the longest, the mean figure being 4 years and 1 month, whereas the mean survival time for the whole series was 19 months. Complicating pulmonary stenosis is often present and alters the clinical syndrome appreciably (47).

Transposition of the great vessels is a relatively common malformation. Keith *et al.* (381) assembled 62 of their own cases during a 10 year period, but only 44 were typical, uncomplicated cases. Astley and Parsons (27) have given an account of 16 cases. Nadas (502) found 36 cases in a series of 577 patients with congenital heart disease.

Two autopsy cases are demonstrated in Figures 681 and 682.

Our series, consisting of 15 cases (10 boys and five girls), has been divided into the following three groups:

- 1 With a patent foramen ovale and patent ductus arteriosus (three cases).
- 2 With an atrial septal defect (three cases).
3. With a ventricular septal defect (nine cases)

In six of the nine cases in group 3 there were additional malformations i.e., atrial septal defect (one case), patent ductus arteriosus, atrial septal defect, and atresia of the left main branch of the pulmonary artery (one case), patent foramen ovale and valvular pulmonary stenosis (one case), and pulmonary stenosis (three cases). The age ranged from 2 weeks to 14 years.

### CLINICAL FEATURES

Since in this malformation the circulation is practically normal during fetal life but exceedingly deficient postnatally, marked signs and symptoms are evident from birth onward. The decreased ability of the oxygenated blood to pass into the systemic circulation results in severe cyanosis. In order to maintain the oxygen transport, the cardiac output must be large. The heart volume increases rapidly from birth (see Fig. 692a).

Cyanosis is the most prominent symptom. It was present from birth in all of our cases except two, in which it was first observed at 1 month of age but subsequently increased rapidly in intensity. It has been stated that in cases with a patent foramen ovale and a patent ductus, cyanosis may be less severe in the lower half of the body, thus indicating that the blood is shunted from the pulmonary to the systemic circuit through the patent ductus (27, 650). We did not find this to apply in our cases. Clubbing of the fingers had not developed in the children less than 4 months old. None of the three children who had started to walk was a squatter.

The physical development was retarded, and the older children were severely disabled. Three children had spells of unconsciousness with convulsions. Dyspnea during exertion or even at rest was often seen.

The prognosis was poorest in the patients with only a patent foramen ovale and a patent ductus. All of them died during the first year of life. Cases have, however, been known to survive until adult age (544). In our experience, the presence of a large atrial septal defect seems to be as favorable as a ventricular septal defect. Long survival in cases with only an associated atrial septal defect has, in fact, been reported by Rossi (569).

### PHYSICAL SIGNS

The most characteristic cardiac finding is a greatly accentuated second sound over the pulmonary area. It is strikingly pure and presumably is to be ascribed to the closure of the aortic cusps alone. The pulmonary orifice lies too far dorsally for the closure of its cusps to be heard or recorded.

The murmurs may vary in nature, depending to some extent on the type of associated malformation. A loud pansystolic murmur was present in seven of the nine patients with ventricular septal defect, but four of them also had pulmonary stenosis. A loud systolic murmur was also found in one patient with a patent foramen ovale and patent ductus, but the other patients

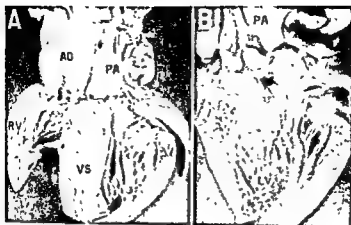

Fig 601 — Transposition of the large arteries, PA, ventricular septum

entrices are of  
w in B) in the  
ventricles, PA,

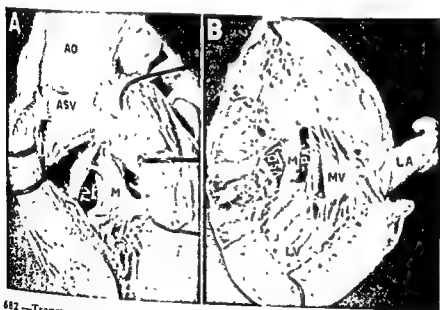

Fig 602 — Transposition of the large arteries, ASV, mitral valve, LV and pulmonary artery, TV

Transposition of the large arteries

presented only a faint murmur or none at all. Lichtenstein and Mannheimer (435), Keith *et al.* (382), and Anderson and Adams (13) found that a systolic murmur was particularly characteristic of cases with an associated ventricular septal defect.

### ELECTROCARDIOGRAPHY

The right ventricle must work against the systemic pressure and with an in-

creased blood flow. Consequently, pronounced right ventricular hypertrophy is a constant finding in transposition of the great vessels. It was found in our 13 cases in which chest leads were used. Since the flow through the left ventricle is also increased, signs of left ventricular hypertrophy are sometimes present as well. This applied in one case (K.O. 521130), in which the communication between the circulatory systems consisted of a patent foramen ovale and patent ductus. The pressure must then be higher in the left ventricle than in the right. If there is a large atrial septal defect with mixing of the blood in both directions, the pressure in the left ventricle may fall to the level of the normal pulmonary artery pressure. This could be established in case A.S. 480109, and the ECG therefore showed enormous dominance of the right ventricle (Fig. 683). Pathologic P waves (broad, notched, or peaked) were present in eight cases.

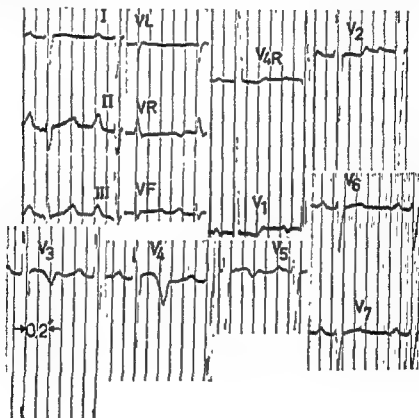

Fig. 683. ECG in case of transposition of the great vessels and ventricular septal defect.

creased blood flow. Consequently, pronounced right ventricular hypertrophy is a constant finding in transposition of the great vessels. It was found in our 13 cases in which chest leads were used.

Since the flow through the left ventricle is also increased, signs of left ventricular hypertrophy are sometimes present as well. This applied in one case (K.O. 521130), in which the communication between the circulatory systems consisted of a patent foramen ovale and patent ductus. The pressure

### ROENTGENOLOGIC EXAMINATION

The roentgenologic findings in transposition of the great vessels are usually characteristic. Taussig (649) was the first to describe them in detail. Further variants have since been reported (5, 27, 150).

The characteristic features are:

- A change in the relative position of the aorta and pulmonary artery, whereby the latter is visualized very incompletely or not at all
- Dilatation of the vessel branches centrally



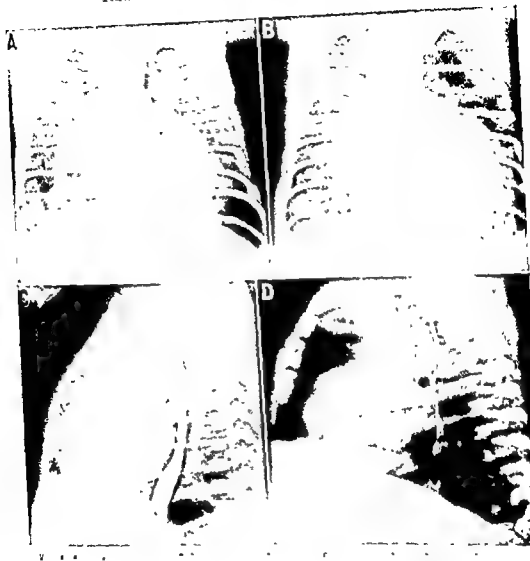

and peripherally in the lungs, as an expression of an increased pulmonary circulation.

Enlargement of the ventricles and frequently of both atria.

All of our 15 patients underwent roentgenologic examination and 11 of them angiocardigraphic examination as well.

In transposition of the great vessels, the aorta lies anteriorly and the pulmonary artery runs behind it, therefore, in the frontal view, these vessels are super-

imposed. As a rule, the aortic arch can be identified. In most cases, this is due to the fact that the aorta runs in a wide curve close to the midline, more or less sagittally. In other cases, the cause is a markedly horizontal course, so that the aortic root is extremely far to the left and the aortic arch is medially (27). The mediastinum is therefore seen to be narrow. We observed this most distinctly in infants (Figs. 684-686) but it was also fairly characteristic in

presented only a faint murmur or none at all. Lichtenstein and Mannheimer (435), Keith *et al.* (382), and Anderson and Adams (13) found that a systolic murmur was particularly characteristic of cases with an associated ventricular septal defect.

### ELECTROCARDIOGRAPHY

The right ventricle must work against the systemic pressure and with an in-

creased blood flow. Consequently, pronounced right ventricular hypertrophy is a constant finding in transposition of the great vessels. It was found in our 13 cases in which chest leads were used. Since the flow through the left ventricle is also increased, signs of left ventricular hypertrophy are sometimes present as well. This applied in one case (K.O. 521130), in which the communication between the circulatory systems consisted of a patent for-

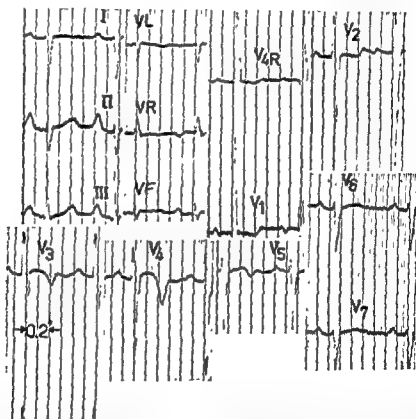

Fig. 683.—Electrocardiograms in complete transposition of the great vessels and atrial septal defect. Boy, aged 6 (A S. 480109) Pressure in right ventricle 78/8 mm Hg, in left ventricle 19/3

must then be higher in the left ventricle than in the right. If there is a large atrial septal defect with mixing of the blood in both directions, the pressure in the left ventricle may fall to the level of the normal pulmonary artery pressure. This could be established in case A S. 480109, and the ECG therefore showed enormous dominance of the right ventricle (Fig. 683). Pathologic P waves (broad, notched, or peaked) were present in eight cases.

### ROENTGENOLOGIC EXAMINATION

The roentgenologic findings in transposition of the great vessels are usually characteristic. Taussig (649) was the first to describe them in detail. Further variants have since been reported (5, 27, 150)

The characteristic features are

A change in the relative position of the aorta and pulmonary artery, whereby the latter is visualized very incompletely or not at all

older children (Figs 687 and 688). Keith *et al* (381) have pointed out that the narrowness of the mediastinum is most striking at birth, before the heart occupies a larger part of the space in it, owing to its increased volume. In our cases, the dilated pulmonary artery was only exceptionally depicted in the frontal view (Fig. 689).

The thymus may occasionally cause difficulties in the evaluation, but it was not

ascending aorta can seldom be observed in the lateral view.

The essential cause of the dilatation of the central and peripheral pulmonary vessels is the increased flow, but the raised pressure in the pulmonary circulation must also be a contributory factor. The central vessels of the lungs often exhibit distinct pulsations. Reduced vascularity of the lungs was present in three cases in which there



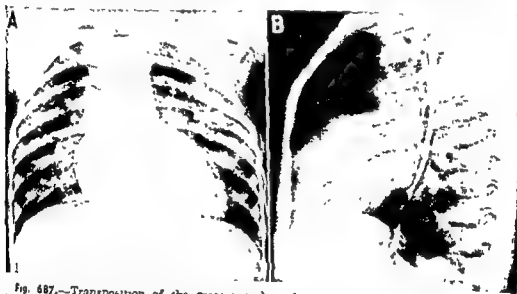

Fig. 687.—Transposition of the great vessels and atrial septal defect. Boy, aged 6 (A & B, 10109), see Figure 695. Considerable hypertrophy of the right ventricle is not distinctly narrower than normally, but is visualized. Greatly increased vascularity of lungs.

able in our cases. As a rule, the variations in the course of the aorta are greater than that of the pulmonary artery, and in a common variant the aorta may ascend in a wide curve to the left in the mediastinum (27, 150). In many such cases, corrected transposition of the great vessels presumably is present.

In oblique projections, the width of the mediastinum is usually increased. This applied in our cases, but it was somewhat difficult to estimate. The width should be maximal in the lateral projection, but it is hard to judge owing to the fact that the great vessels are poorly visualized in this projection. The ventral course of the

was associated pulmonary stenosis or atresia (Figs 688 and 690).

Enlargement and hypertrophy of the right ventricle are typical features and can almost invariably be demonstrated roentgenologically (Figs 685–687). The left ventricle, on the contrary, is difficult to evaluate because of the coincident right ventricular enlargement. The shape of the ventricular region is generally characteristic, it has a long, laterally bulging segment and a distinctly angulated apical portion, which is often separate from the diaphragmatic dome and is directed downward and outward (Figs. 684–687). No marked concavity at the

Fig. 685.—Transposition of the great vessels and small atrial septal defect. Boy, aged 3 months (B.E. 520821). Considerable increase in heart volume, with enlargement of all chambers, particularly the right atrium and ventricle. Narrow vascular pedicle. Neither the aorta nor the main trunk of the pulmonary artery can be visualized. Greatly increased vascularity of lungs.

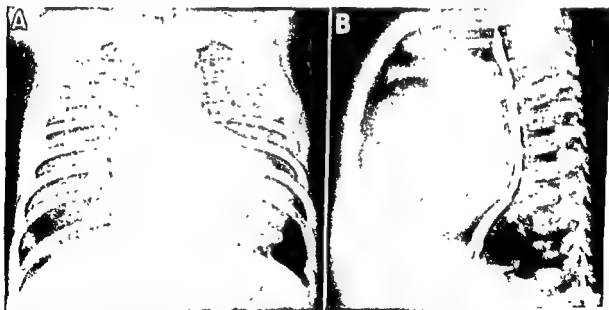

Fig. 686.—Transposition of the great vessels, patent foramen ovale, and patent ductus arteriosus. Girl, aged 4 months (K.O. 521130). Considerable enlargement of heart, especially the right ventricle and left atrium. Vascular pedicle is narrow, but somewhat broader than in the preceding cases, as in those cases, no aortic arch segment is visible. Main trunk of the pulmonary artery cannot be visualized. Greatly increased vascularity of lungs.



Fig 690.—Transposition of the great vessels. Girl, aged 14 (M S 410726) Reduced blood volume in pulmonary circulation, with irregular, reticular vascular markings in both lungs, as in collateral circuit. Considerable dilatation of aorta. Thus it is seen distinctly in *B* that the left outline both of the aortic arch and that of descending aorta lie fairly far to the left. The main trunk and main branches of the pulmonary artery are indistinct, and the impression in the esophagus is lengthy.





**Fig. 688.**—Transposition of the great vessels. Girl, aged 3 (E P 520605) Great hypertrophy of right ventricle, with upturning of apex and bulging of anterior surface The main trunk of the pulmonary artery cannot be delimited. Upper mediastinum narrow. Decreased blood volume in pulmonary circulation



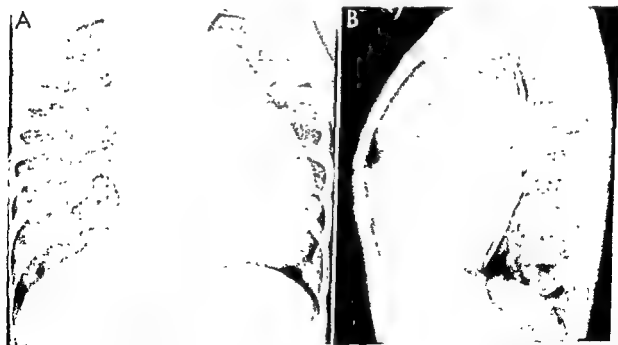

**Fig. 689** —Transposition of the great vessels Boy, aged 3 (H E 510828) Pulmonary artery wide and runs in abnormal direction far to left Hypertrophy of right ventricle, with forward bulging of anterior thoracic wall Increased blood volume in pulmonary circulation and enlargement of left atrium

An enlarged right atrium was observed in more than half the cases. In several the enlargement was extremely marked (Figs. 684, 685, and 691). We were not able to establish definitely a feature demonstrated by Taussig (649), namely, rhythmic variations in the volume of the right atrium when the communication between the two circuits consists of a patent foramen ovale and patent ductus.

Enlargement of the left atrium was present in nine cases; in seven of them the dilatation was fairly great or considerable

the shunts and, to a lesser degree, on their localization. Thus, the appearance was the same in the cases with associated patent foramen ovale and patent ductus (Figs. 684 and 686) and in one case with a small atrial septal defect only (Fig. 685). The increased blood volume of the lungs, which is essentially compensatory, is an expression of the inadequate communication between the right and left side of the heart. All the chambers of the heart were enlarged in these cases. In another case with an atrial septal defect, in which the shunt passed

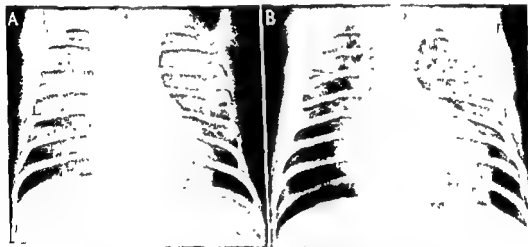

Fig. 692. Transposition of the great vessels. The heart has the appearance typical of transposition.

The heart has the appearance typical of transposition.

(Figs. 686 and 691). This was confirmed in the three autopsy cases. The dilatation is a manifestation of the increased blood volume of the lungs and appears to be a roentgenologic feature as typical as the enlargement of the right atrium.

The heart is almost invariably enlarged. The heart volume was increased in all of our cases, in seven of them to twice the normal volume or more. Taussig (649) has shown that the heart rapidly becomes enlarged postnatally. This is illustrated by two of our cases (Figs. 684 and 692).

The variations in the roentgenologic appearance depend chiefly on the volume of

through a probably wide communication, the appearance differed from the foregoing. Thus, the vascularity of the lungs was only slightly increased, the left atrium was not dilated, and the heart was far less enlarged.

Four cases with an associated ventricular septal defect also presented, in all essentials, the same typical appearance as that first described. In one of them (Fig. 693), not investigated by angiocardiology, autopsy revealed in addition mild valvular pulmonary stenosis.

From a differential diagnostic viewpoint it must be remembered that the appearance



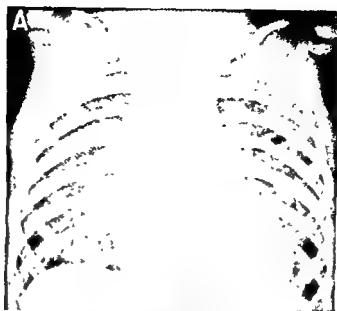

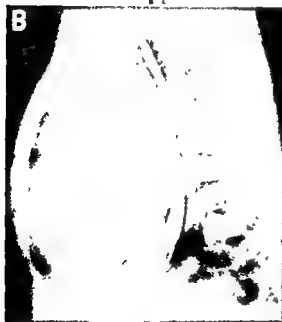

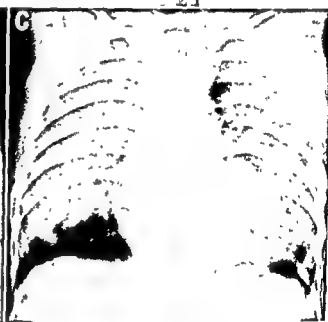

FIGURE 1. Thoracic radiographs of a patient with a large, well-defined, rounded, soft-tissue mass in the right lower lung zone. The mass is associated with a small amount of pleural thickening. The mass is located in the lower lung zone, and the pleural thickening is located in the lower lung zone. The mass is located in the lower lung zone, and the pleural thickening is located in the lower lung zone. The mass is located in the lower lung zone, and the pleural thickening is located in the lower lung zone.

5112  
only  
vascularity of lungs.

appearance in transposition of the great vessels shows many similarities to that in pulmonary atresia with a wide patent ductus. In both conditions increased vascularity of the lungs is typical, despite the fact that the main trunk of the pulmonary artery cannot be identified. Moreover, the ventricles are enlarged, and the left atrium may be dilated and the heart volume increased. In pulmonary atresia, however, the aorta is usually greatly dilated and the aortic arch is prominent (cf. Fig. 249, p.

cardiac catheterization and angiocardiology are required, sometimes on several occasions, with injection into both circulatory systems.

The anterior position of the aorta can be established by fluoroscopy during catheterization. It is seldom possible to demonstrate transposition of the pulmonary artery in this way.

Cardiac catheterization is of diagnostic value only if pressure recordings and blood samples can be obtained from all four

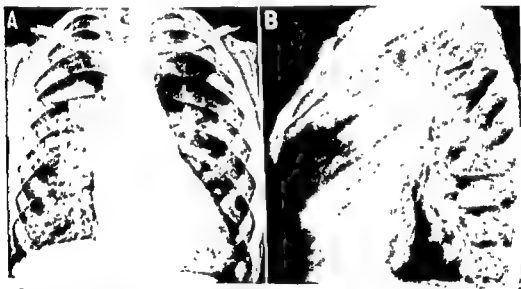

Fig. 693.—Transposition of the great vessels with a septal defect. Boy, aged 12. Right atrium, pulmonary artery, and aortic vessels, greatly increased.

269) There may be identical findings in true persistent truncus arteriosus (cf. Fig. 306, p. 332).

### CARDIAC CATHETERIZATION

The clinical features, the ECG and the roentgenologic appearance are usually so characteristic as to establish the diagnosis. The typical features are severe cyanosis with an early onset, considerable cardiac enlargement and an increased pulmonary flow. The nature of the associated anomalies is usually obvious from the clinical findings with

... of left atrium

chambers of the heart and from the great vessels. This was, however, possible in only two of our 11 cases in which catheterization was performed. The blood in the aorta has a lower oxygen content than that in the pulmonary artery. Evaluation of the volume of the shunts is uncertain, since they vary greatly from moment to moment (130).

Figure 680 shows examples of the findings on cardiac catheterization in transposition of the great vessels combined with

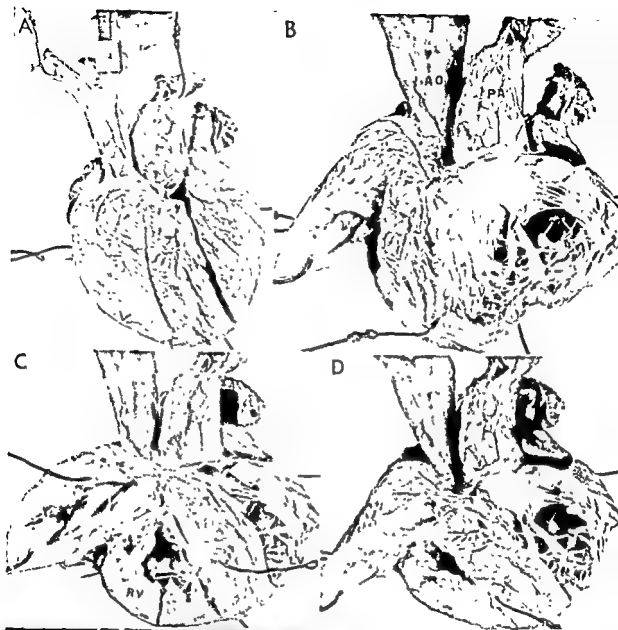

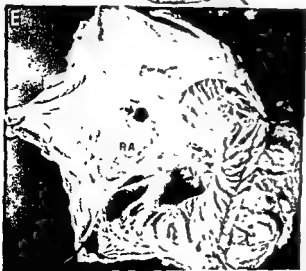

Fig. 692b.—Same case as in Figure 692a. Pulmonary artery (PA) somewhat wider than aorta (AO). Small atrial septal defect (left arrow in E) at site of foramen ovale. Right arrow in E points to tricuspid orifice. Right ventricle (RV) considerably more thick walled than left (LV). cf. RV and LV (left ventricle) in C. RA, right atrium.

resistance in the two vascular systems (see p. 339). The relation between the resistance of the circulations probably varies considerably with the respiration. In an interatrial shunt as well, the respiration is an important factor. As was pointed out in the discussion of the hemodynamics in atrial septal defect, respiration causes greater variations in the pressure in the left atrium than in that in the right (p. 439).

The variations in the shunt from one moment to the next could be demonstrated in case A S 480109, since many samples were taken from the different chambers of the heart. The oxygen content of samples from the right atrium ranged from 18.5 to 20.2 volumes per cent, and equally large differences were found in samples from the right ventricle. An analysis of the pressure curves from both atria provided an explanation of this variation (Fig. 694). Unfortunately, we were unable to take simultaneous pressure tracings from both atria, but the recordings were made under similar conditions. The most outstanding difference was that respiration was associated with considerably greater variations in the left atrium than in the right. Consequently, the pressure was lower in the left atrium than in the right during inspiration and higher during expiration.

There is also a possibility of a change in the direction of the interatrial shunt during each cardiac cycle. In the case in question, the right ventricle was a high-pressure chamber, whereas the left ventricle was a low-pressure chamber. In direct contrast to the normal conditions, the right ventricle offered greater resistance to diastolic filling than did the left ventricle. During ventricular diastole, the blood may be shunted from the right atrium to the left atrium. A rapid fall in pressure on opening of the mitral valve is also seen on the pressure curve from the left atrium; it is considerably more pronounced than in cases with normal pressure in the left ventricle. On the other hand, the *v* wave is, as normally, higher in the left atrium. This is due to the fact that the left atrium, because of its structure, is less distensible than the right. It should therefore

be possible for a left to right shunt to take place during this phase (cf. p. 440).

### ANGIOCADIOGRAPHY

In our series, 11 of the patients underwent an angiocardigraphic examination. In seven cases the contrast medium was injected into the right ventricle, in three into the left ventricle, and in one by the intravenous route. A complementary examination with injection into the left ventricle was made on a later occasion in one of the cases investigated by right ventricular injection.

As far as the choice of projection is concerned, many authors recommend the left anterior oblique view (270). However, for the same reasons as in other forms of transposition of the aorta (p. 820), the relation of this vessel to the right ventricle is visualized best in the true lateral view. In our investigations, the films were exposed synchronously in the frontal and lateral projections in every case.

The communication between the right and the left side of the heart is usually small. Consequently, it is seldom possible to make a complete analysis of the anatomy of both circulatory systems on a single examination. This applies irrespective of whether intravenous injection is used or a selective procedure with injection of the contrast medium into one of the ventricles or atria. Each system must be visualized separately.

Transposition of the aorta is best established selectively, by injection of the contrast medium into the right ventricle. The aorta arises entirely from the infundibulum. The site of the aortic orifice does not, however, correspond exactly to the normal position of the pulmonary orifice, since the infundibulum is nearly always directed obliquely upward to the right (Figs. 695 and 699). The aortic orifice may occasionally lie far to the left. A feature common to all the cases is that the ascending aorta lies ventrally and joins the descending aorta in a wide curve. The aorta

to right intracardiac shunt. The catheter did not pass into the aorta and arterial puncture was unsuccessful. It should be possible to demonstrate the reversed flow through the patent ductus by simultaneous puncture of the brachial and the femoral artery, since the oxygen saturation should be higher in the latter. In one case the right to left interatrial shunt could be established.

In the presence of an atrial septal defect (Fig. 680, B), an interatrial shunt in both directions was demonstrated. No other shunts were present. The pressure in the left ventricle corresponded to the normal pulmonary artery pressure, whereas that in the right ventricle was systemic. These findings are decisive for the diagnosis.

If the atrial septum is intact and the ventricular septal defect is small, it usually is not possible to advance the catheter into the left side of the heart. Therefore, in a case of this kind, only a left to right inter-ventricular shunt could be demonstrated (Fig. 680, C). The abnormal site of the aorta was demonstrated on fluoroscopy, by means of passage of the catheter from the right ventricular into the aorta, which was seen to lie far ventrally. The fact that the oxygen content of the aorta is higher than that of the right ventricle is not proof of patency of the ductus, since this often applies in uncomplicated ventricular septal defect.

In a case with a large ventricular septal defect, the catheter entered the left ventricle and the pulmonary artery. In another case with both a ventricular and an atrial septal defect, the left side was entered through the interatrial communication. A shunt was present at both the atrial and the ventricular level, but the oxygen content of the pulmonary artery was much higher than that of the aorta.

The way in which the blood is shunted between the circulatory systems has been the subject of much speculation. The direction of the circuit has been discussed by Becker and Brill (47) on the basis of the autopsy findings in three cases. In their opinion, when both the foramen ovale and

the ductus arteriosus are patent, the blood flows from the right atrium to the left and from the pulmonary artery to the aorta. They also state that, with an associated atrial septal defect, the interatrial shunt is mixed, and with a ventricular septal defect the direction is from left to right during systole, and vice versa during diastole. Campbell *et al.* (130) have expressed the view that, even if the shunt must be equally large in both directions, it can—during various short periods—flow mainly in one or the other direction. Taussig (650) stresses that, with a patent foramen ovale combined with a patent ductus, the interatrial shunt can be directed only from right to left, provided the valve covers the opening and impedes the flow in the opposite direction. The shunt through the ductus would pass from the pulmonary artery to the aorta. The pressure then decreases in the left atrium and increases in the right, until the foramen ovale opens and the blood is shunted into the left atrium. She was able to observe at fluoroscopy how the right atrium increased successively in size and then collapsed suddenly. This rhythmic variation in volume was independent of the cardiac rhythm. In a similar way, the shunt through a ventricular septal defect would change direction periodically, by means of a shunt in one direction causing a rise in pressure in one of the systems, after which the shunt would be reversed. Campbell *et al.* (130) were, however, unable to observe any variations in pressure either in the ventricles or in the atria.

Astley and Parsons (27) have stated that the shunt through the ventricular septal defect goes from right to left and the reflow through the bronchial veins. With an atrial septal defect, they consider that the direction is from left to right, the reflow taking place through the bronchial arteries.

As is always the case with a large ventricular septal defect, the pressure in the two ventricles is equilibrated, as is the systolic pressure in the two arterial systems, provided neither pulmonary nor aortic stenosis is present. The volume and direction of the shunt are determined by the total

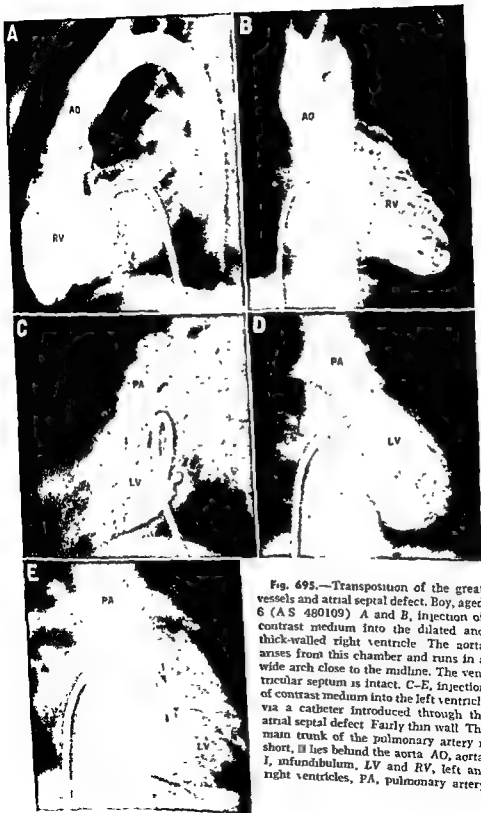

Fig. 695.—Transposition of the great vessels and atrial septal defect. Boy, aged 6 (AS 480109) A and B, injection of contrast medium into the dilated and thick-walled right ventricle. The aorta arises from this chamber and runs in a wide arch close to the midline. The ventricular septum is intact. C-E, injection of contrast medium into the left ventricle via a catheter introduced through the atrial septal defect. Fairly thin wall. The main trunk of the pulmonary artery is short,  $\square$  lies behind the aorta. AO, aorta, I, infundibulum, LV and RV, left and right ventricles, PA, pulmonary artery



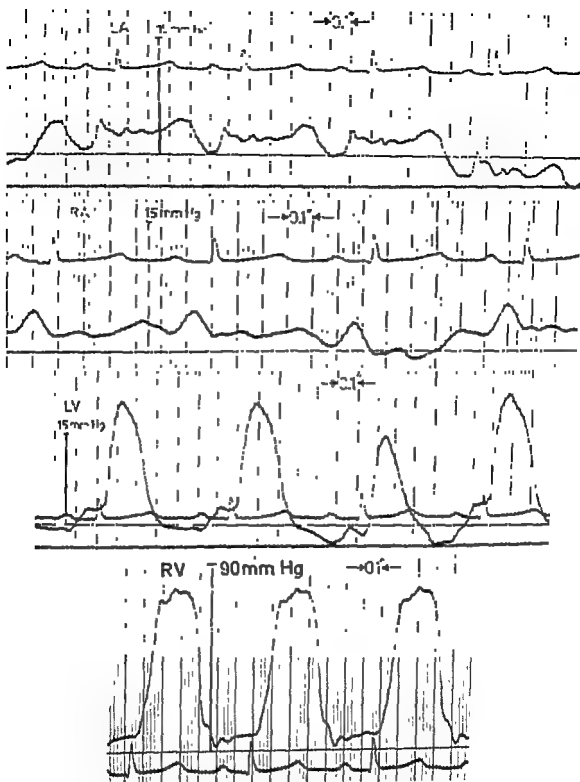

Fig. 694.—Complete transposition of the great vessels and atrial septal defect. Boy, aged 6 years. The pressure tracings in the right and left ventricles show that the right ventricular pressure corresponds to normal pulmonary pressure. The rapid fall in pressure in the left atrium at the opening of the mitral valve, this permits a right to left interatrial shunt. Since the left atrium is less distensible than the right, pressure is higher in the former during ventricular systole, and a left to right interatrial shunt occurs. The greater respiratory variations in pressure in the left atrium also permit a periodic change in direction of the shunt.

cardiographic examination. A patent ductus was distinctly depicted in one case (Fig. 697). A surgical anastomosis between the right subclavian artery and the pulmonary artery is shown in Fig. 698.

The left side of the heart can be visual-

ized selectively if the catheter can be passed through a patent foramen ovale or an atrial or a ventricular septal defect. The contrast medium may be injected into the atrium or the ventricle. This procedure was used as a complementary examination in one of our cases in order to obtain a more complete picture of the anatomy (Fig. 695). The pulmonary artery, which was short, ran backward to the right. The ventricular septum

was found to be intact, and the communication was in the form of an atrial septal defect (Fig. 680, B). The left ventricle was smaller than the right ventricle, the wall of which was hypertrophic, whereas that of the former was thin. These observations are

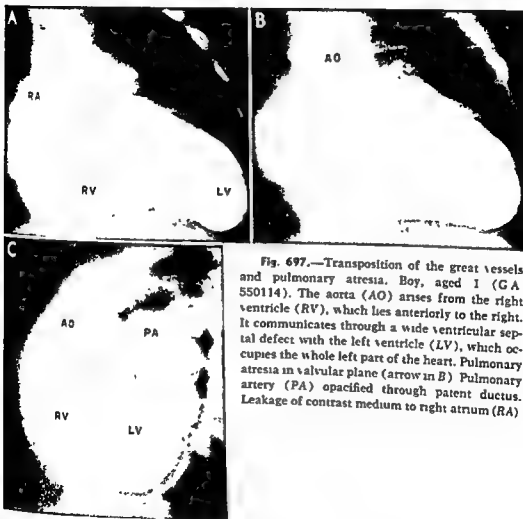

Fig. 697.—Transposition of the great vessels and pulmonary atresia. Boy, aged 1 (GA 550114). The aorta (AO) arises from the right ventricle (RV), which lies anteriorly to the right. It communicates through a wide ventricular septal defect with the left ventricle (LV), which occupies the whole left part of the heart. Pulmonary atresia in valvular plane (arrow in B). Pulmonary artery (PA) opacified through patent ductus. Leakage of contrast medium to right atrium (RA).

ized selectively if the catheter can be passed through a patent foramen ovale or an atrial or a ventricular septal defect. The contrast medium may be injected into the atrium or the ventricle. This procedure was used as a complementary examination in one of our cases in order to obtain a more complete picture of the anatomy (Fig. 695). The pulmonary artery, which was short, ran backward to the right. The ventricular septum

thus in good agreement with the pressure conditions in recordings from the ventricles (p. 788).

#### B. INCOMPLETE TRANSPOSITION (TAUSSIG-BING COMPLEX)

Just as the position of the aortic root may vary from normal to complete transposition, the pulmonary artery root may be

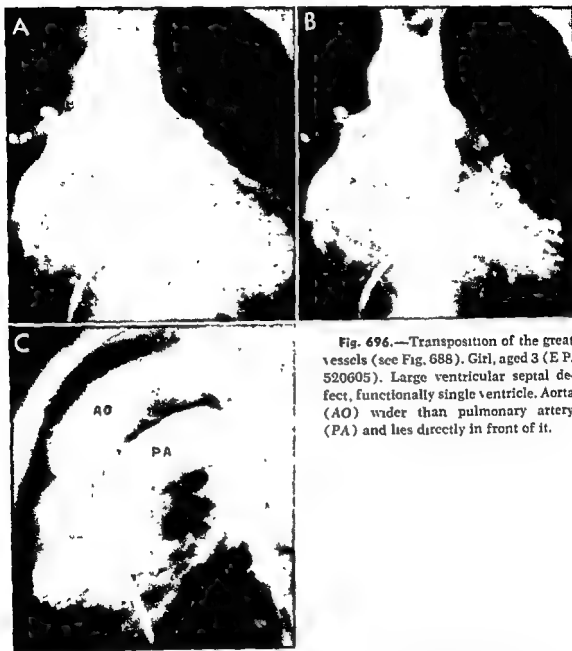

Fig. 696.—Transposition of the great vessels (see Fig. 688). Girl, aged 3 (E.P. 520605). Large ventricular septal defect, functionally single ventricle. Aorta (AO) wider than pulmonary artery (PA) and lies directly in front of it.

width was seen with associated pulmonary stenosis or atresia (Figs 696-698).

If the ventricles communicate through a sufficiently wide defect, this can be depicted by injection of the contrast medium into the right ventricle. Both this ventricle and the aorta, as well as the left ventricle and pulmonary artery, are then visualized simultaneously (Figs. 696, 699, and 700). The right ventricle and aorta can be demonstrated in a corresponding way after injection of contrast medium into the left

ventricle (Figs 697, 698, and 701). Stenosis or atresia of the pulmonary orifice was disclosed by these means in three cases. Stenosis and atresia are illustrated in Figures 697 and 698.

An interatrial communication can be demonstrated by intravenous injection of contrast medium (158) or by selective injection into the right atrium.

In two cases in which a patent ductus had been diagnosed clinically, it could not be demonstrated with certainty on angio-

cardiographic examination. A patent ductus was distinctly depicted in one case (Fig. 697). A surgical anastomosis between the right subclavian artery and the pulmonary artery is shown in Fig. 698.

The left side of the heart can be visual-

ized to be intact, and the communication was in the form of an atrial septal defect (Fig. 680, B). The left ventricle was smaller than the right ventricle, the wall of which was hypertrophic, whereas that of the former was thin. These observations are

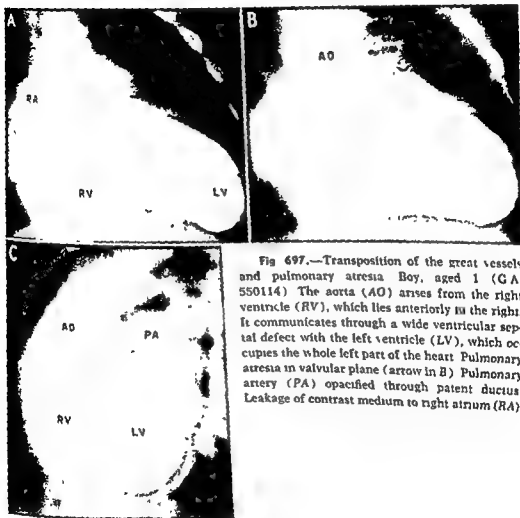

Fig 697.—Transposition of the great vessels and pulmonary atresia. Boy, aged 1 (GA 550114). The aorta (AO) arises from the right ventricle (RV), which lies anteriorly in the right. It communicates through a wide ventricular septal defect with the left ventricle (LV), which occupies the whole left part of the heart. Pulmonary atresia in valvular plane (arrow in B). Pulmonary artery (PA) opacified through patent ductus. Leakage of contrast medium to right atrium (RA).

ized selectively if the catheter can be passed through a patent foramen ovale or an atrial or a ventricular septal defect. The contrast medium may be injected into the atrium or the ventricle. This procedure was used as a complementary examination in one of our cases in order to obtain a more complete picture of the anatomy (Fig. 695). The pulmonary artery, which was short, ran backward to the right. The ventricular septum

thus in good agreement with the pressure conditions in recordings from the ventricles (p. 788).

#### B INCOMPLETE TRANSPOSITION (TAUSSIG-BING COMPLEX)

Just as the position of the aortic root may vary from normal to complete transposition, the pulmonary artery root may be



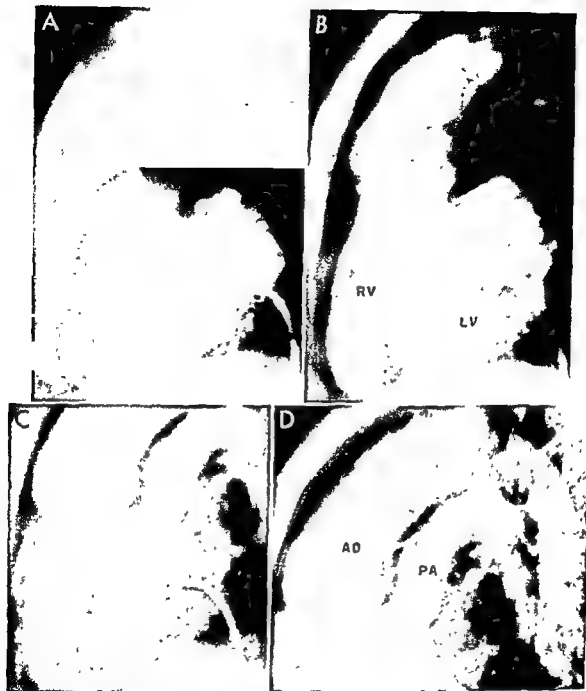

**Fig. 698.**—Transposition of the great vessels (see Fig 690). Girl, aged 14 (M.S 410726) The wide aorta (AO) lies directly in front of the narrow pulmonary artery (PA) Both ventricles are well developed, the aorta takes its origin from the right (RV) and the pulmonary artery from the left (LV) Stenosis at origin of pulmonary artery Large ventricular septal defect. Blalock-Taussig operation performed earlier, with anastomosis between right subclavian artery (RSA) and right main branch of the pulmonary artery (*continued*)



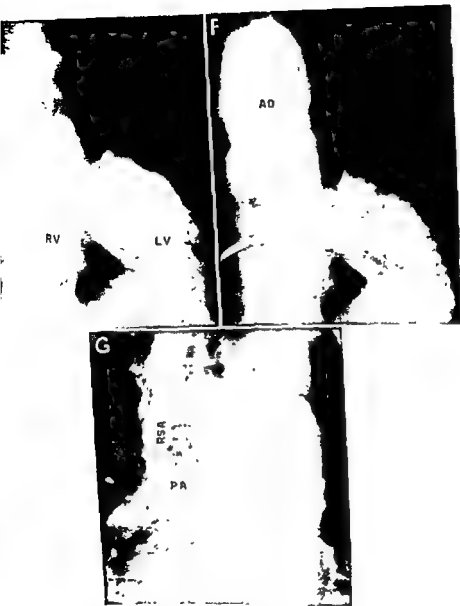

Fig. 698 (cont.)



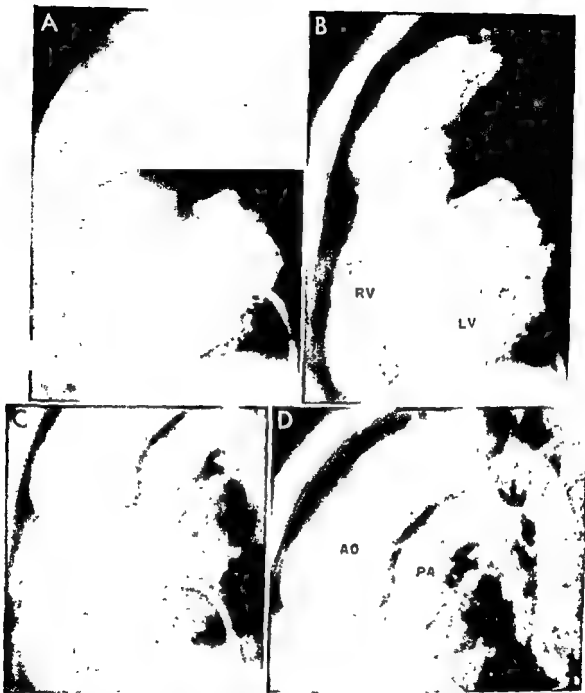

**Fig. 698.**—Transposition of the great vessels (see Fig 690) Girl, aged 14 (MS 410726). The wide aorta (AO) lies directly in front of the narrow pulmonary artery (PA). Both ventricles are well developed, the aorta takes its origin from the right (RV) and the pulmonary artery from the left (LV). Stenosis at origin of pulmonary artery. Large ventricular septal defect. Blalock-Taussig operation performed earlier, with anastomosis between right subclavian artery (RSA) and right main branch of the pulmonary artery (*continued*)



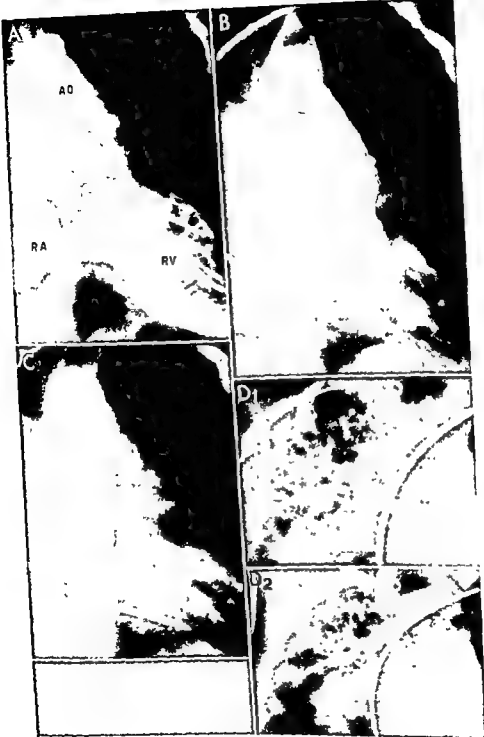

Fig 700 —Transposition of the great vessels Boy, aged 6 (K J 490702) The right atrium



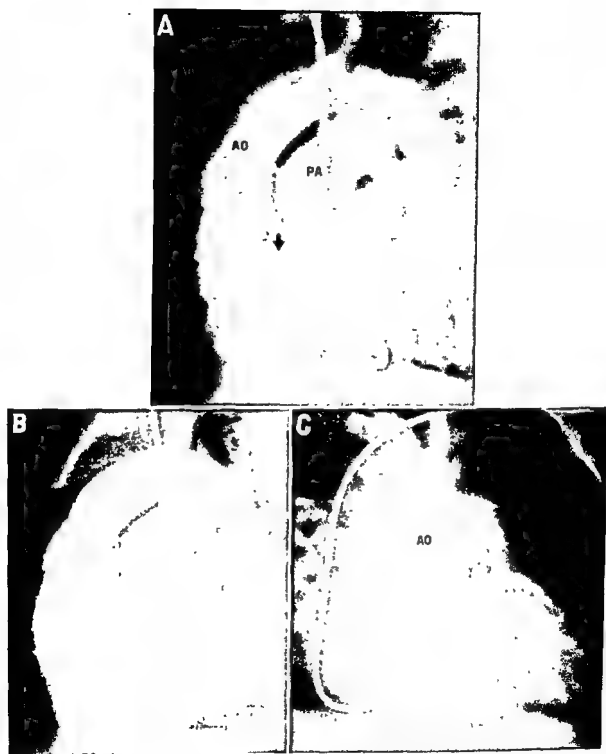

Fig. 699.—Transposition of the great vessels and ventricular septal defect. Boy, aged 2 (K A 511202). Injection of contrast medium into the large right ventricle. Wide septal defect (arrow).

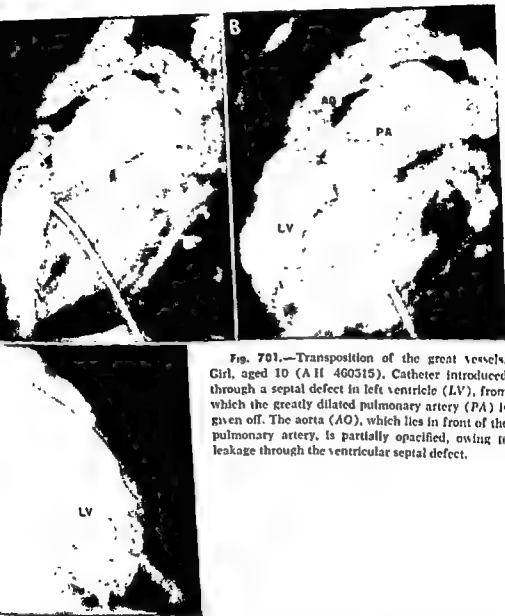

Fig. 701.—Transposition of the great vessels. Girl, aged 10 (A II 460315). Catheter introduced through a septal defect in left ventricle (LV), from which the greatly dilated pulmonary artery (PA) is given off. The aorta (AO), which lies in front of the pulmonary artery, is partially opacified, owing to leakage through the ventricular septal defect.

over-riding (107) or completely transposed. In incomplete transposition of the great vessels, both are at an abnormal site, but one of them is not completely transposed. An anatomic description of the malformation was given by Brown (107) as early as 1939, whereas the characteristic complex was first described in its entirety by Taussig and Bing (652) and has been given their name. It consists of "transposed aorta, a

large pulmonary artery which arises primarily from the right ventricle and partially over-rides the ventricular septum, a high ventricular septal defect and a right ventricular hypertrophy." The aorta lies ventrally and to the right of the pulmonary artery. At autopsy, the latter appears on the exterior to be "approximately in its normal position," but is found on dissection to be over-riding. At angiocardiography, we have

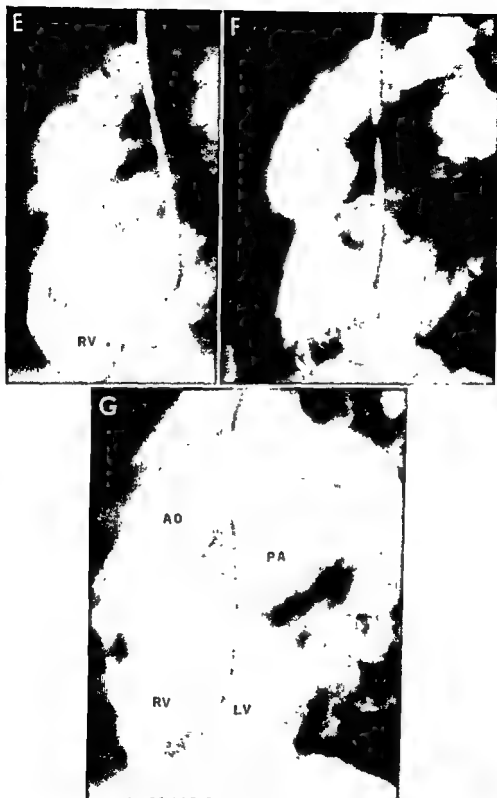

Fig. 700 (cont.)

performed, with end-to-end anastomosis between right subclavian artery and pulmonary branch to right upper lobe (D). Postoperatively, considerable dilatation of pulmonary branches ( $D_1$ ) to upper lobe

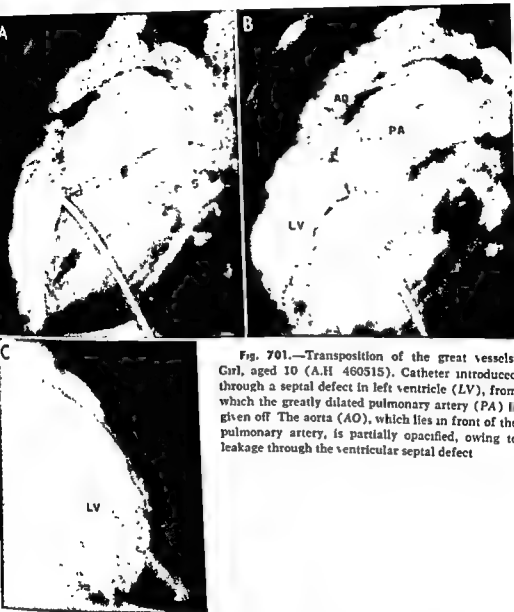

Fig. 701.—Transposition of the great vessels Girl, aged 10 (A.H. 460515). Catheter introduced through a septal defect in left ventricle (LV), from which the greatly dilated pulmonary artery (PA) is given off. The aorta (AO), which lies in front of the pulmonary artery, is partially opacified, owing to leakage through the ventricular septal defect.

over-riding (107) or completely transposed. In incomplete transposition of the great vessels, both are at an abnormal site, but one of them is not completely transposed. An anatomic description of the malformation was given by Brown (107) as early as 1939, whereas the characteristic complex was first described in its entirety by Taussig and Bing (652) and has been given their name. It consists of "transposed aorta, a

large pulmonary artery which arises primarily from the right ventricle and partially over-rides the ventricular septum, a high ventricular septal defect and a right ventricular hypertrophy." The aorta lies ventrally and to the right of the pulmonary artery. At autopsy, the latter appears on the exterior to be "approximately in its normal position," but is found on dissection to be over-riding. At angiocardiology, we have

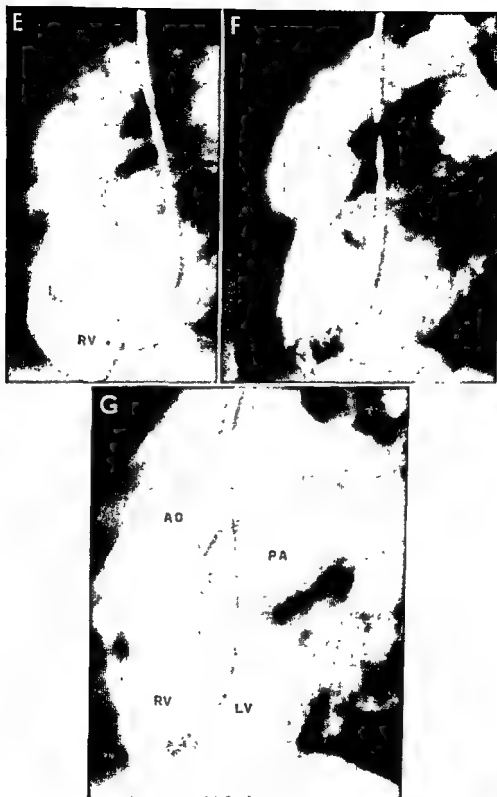

Fig. 700 (cont )

performed, with end-to-end anastomosis between right subclavian artery and pulmonary branch to right upper lobe (D). Postoperatively, considerable dilatation of pulmonary branches ( $D_1$ ) to upper lobe

## ROENTGENOLOGIC EXAMINATION

In three of the cases, the appearance was consistent with that described as characteristic of the Taussig-Bing complex (487, 652). There were considerable dilatation of the main trunk of the pulmonary artery and greatly dilated and pulsating central and peripheral vessels in the lungs, marked hypertrophy and enlargement of the right ventricle, and probable enlargement of the left ventricle as well. The right atrium was distinctly enlarged, and the left atrium slightly dilated. The peripheral vessels in the lungs were definitely dilated, although not in proportion to the central vessels. In all essentials, the appearance was reminiscent of that in ventricular septal defect with pulmonary hypertension.

Angiocardiography showed the main trunk of the pulmonary artery to take its origin more dorsally than normal. Consequently, on conventional roentgenologic examination in the right anterior oblique projection, the pulmonary artery should have been far less distinct than in the frontal view. This finding did, in fact, apply in all three cases. However, this sign can scarcely be used with any great degree of certainty for the diagnosis, in view of the fact that similar variations in the position of the pulmonary artery are seen in various forms of heart disease with dilatation of the pulmonary artery.

In the fourth case, the roentgenologic appearance was uncharacteristic, owing to the fact that the heart was rotated and displaced to the left, as an effect of widespread left-sided atelectasis of the lung.

Pulmonary stenosis, which has been observed by other authors as an associated malformation (663), was present in none of our cases.

## CARDIAC CATHETERIZATION

If the catheter passes into both the aorta and the pulmonary artery, the position of the great vessels can be determined on fluoroscopy, but their relation to the ven-

TABLE 30.—TAUSSIG-BING COMPLEX: RESULTS OF CARDIAC CATHETERIZATION IN 4 CASES\*

Case	O <sub>2</sub> Content, vol %										Pressure, mm Hg					
	SVC	IVC	RA	RV	PV	LA	LV	PA	Aorta	Pulm. A.	RA	RV	LA	LV	PA	Aorta
											Mean	Syst	End-diast	Syst	End-diast	Syst
LK 530325	120	100	108	127	—	—	—	141	—	139	—3	95	7	—	—	—
UO 450508	141	149	149	163	—	—	—	—	276	—	—1	91	3	93	—	91
OL 520424	98	92	102	104	—	17.2	148	—	189	—	5	91	9	97	—	—
KL 520412	97	97	101	150	184	18.4	186	158	194	11.7	2	82	2	90	46	—

\*For abbreviations see Table 1, p. 119.

found that although the pulmonary artery appears to be at the normal site in the frontal projection, it lies dorsally in the lateral projection.

Taussig and Bing have stressed that, clinically, this complex resembles Eisenmenger's complex. The most salient difference is that cyanosis is present from birth, whereas in Eisenmenger's complex it usually becomes noticeable only at puberty.

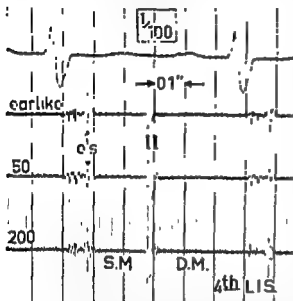

Fig 702.—Phonocardiogram in Taussig-Bing complex. Boy, aged 9 (U.O. 450908). Over the 4th left interspace (4th LIS), an early systolic sound (es), faint systolic murmur (SM), accentuated second sound (II), and faint protodiastolic murmur (DM) were recorded. Boxed figures denote degree of amplification, other figures denote standard frequencies of the filters

Our series contains five cases of this malformation. In one, the complex was combined with coarctation of the aorta with a fetal type of circulation through a patent ductus arteriosus. An account has been given of this case in connection with the former malformation (p 636). Several cases with associated coarctation of the aorta have been reported (6, 482, 487, 707).

The four other cases presented the following features

Boy, AGED 11 MONTHS (L.K. 530325) —

Congenital heart disease was diagnosed immediately after birth, on account of a murmur. He exhibited no other symptoms or signs until after 6 months of age. Cyanosis of the lips was then noticed when he cried, and later at rest as well. He gained weight poorly and was unable to sit up at 11 months. He presented a slight precordial bulge, a systolic thrill over the apex, and pulsations over the precordium. An accentuated, split first sound (systolic click) and a short, loud systolic murmur were heard over the apex. A continuous murmur was audible over the first right interspace. The ECG showed combined left and right ventricular hypertrophy.

BOY, AGED 9 YEARS (U.O. 450908).—Cyanosis was first observed at 2 weeks of age. His physical development was retarded. He was greatly disabled but was not a squatter. Examination disclosed marked, generalized cyanosis and clubbing of the fingers and toes. The cardiac findings were characterized by a parasternal lift, an early, split first sound over the apex (systolic click), a greatly accentuated but pure second sound, much louder to the left of the sternum than to the right, an extremely short, faint systolic murmur over the second left interspace, and a long, faint diastolic murmur over the third interspace to the left of the sternum (Fig 702). The ECG showed pronounced right ventricular hypertrophy and tall P waves in the right precordial leads. There was also transposition of the abdominal viscera

BOY, AGED 4 YEARS (O.E. 520424).—A systolic murmur was heard immediately after birth. Cyanosis and dyspnea were noticed at 2 weeks of age. He gained weight poorly. Both physical and mental development were markedly retarded. At 4 years, he was unable to speak or walk and weighed only 11.4 kg. Examination showed severe cyanosis and marked clubbing of the fingers and toes. The cardiac findings consisted of a precordial bulge, a parasternal lift, an accentuated but not split second sound, a faint early-systolic murmur over the pulmonary area and a mid-diastolic, short, low-frequency murmur over the apex. The ECG disclosed marked right ventricular hypertrophy

BOY, AGED 3 YEARS (K.L. 520412).—Congenital heart disease was diagnosed at 2 months of age, because of a murmur. Cyanosis was not observed before 6 months of age. At 11 months he was able to walk, but was easily fatigued on exertion. He presented severe cyanosis, clubbing of the fingers and toes, a parasternal lift, an accentuated, pure second sound, and a faint, early-systolic murmur over the pulmonary area. The ECG showed marked right ventricular hypertrophy.

## ROENTGENOLOGIC EXAMINATION

In three of the cases, the appearance was consistent with that described as characteristic of the Taussig-Bing complex (487, 652). There were considerable dilatation of the main trunk of the pulmonary artery and greatly dilated and pulsating central and peripheral vessels in the lungs, marked hypertrophy and enlargement of the right ventricle, and probable enlargement of the left ventricle as well. The right atrium was distinctly enlarged, and the left atrium slightly dilated. The peripheral vessels in the lungs were definitely dilated, although not in proportion to the central vessels. In all essentials, the appearance was reminiscent of that in ventricular septal defect with pulmonary hypertension.

Angiocardiography showed the main trunk of the pulmonary artery to take its origin more dorsally than normal. Consequently, on conventional roentgenologic examination in the right anterior oblique projection, the pulmonary artery should have been far less distinct than in the frontal view. This finding did, in fact, apply in all three cases. However, this sign can scarcely be used with any great degree of certainty for the diagnosis, in view of the fact that similar variations in the prominence of the main trunk in different projections have been observed.

In the fourth case, the roentgenologic appearance was uncharacteristic, owing to the fact that the heart was rotated and displaced to the left, as an effect of widespread left-sided atelectasis of the lung.

Pulmonary stenosis, which has been observed by other authors as an associated malformation (663), was present in none of our cases.

## CARDIAC CATHETERIZATION

If the catheter passes into both the aorta and the pulmonary artery, the position of the great vessels can be determined on fluoroscopy, but their relation to the ven-

TABLE 30.—TAUSSIG-BING COMPLEX. RESULTS OF CARDIAC CATHETERIZATION IN 4 CASES\*

Case	O <sub>2</sub> CONTENT VOL. %										PRESSURE, MM Hg										
	SVC	IVC	RA	RV	PV	LA	LV	PA	Aorta	Trans A.	O <sub>2</sub> Cap vol. %	HA	RV		LA	LV		PA		Aorta	
													Syst	End - diast		Syst	End - diast	Syst	Diast.	Syst	Diast.
1 A. 5/13/34	12.0	10.0	10.8	12.7	—	—	—	14.1	—	13.9	19.6	-3	95	7	—	—	—	—	—	—	
U. Q. 4/8/36	14.1	14.9	14.9	16.3	—	—	21.5	—	17.1	—	27.6	-1	91	3	—	93	—	—	91	67	
O. E. 3/24/34	9.8	9.2	10.2	10.4	—	17.2	14.8	—	—	—	18.9	5	91	9	7	97	—	—	—	—	
N. L. 5/24/32	9.7	9.7	10.1	15.0	18.8	18.4	18.6	15.8	—	11.7	19.1	2	82	2	5	90	9	46	—	—	

\*For abbreviations see Table 1, p. 179.



Fig. 703.—Incomplete transposition of the great vessels, ventricular septal defect, levocardia, and transposition of the aorta. There is a considerable increase in heart size, the left ventricle is difficult to see, the aortic arch is in the normal position, normal impression of aortic arch in the esophagus, left-sided superior vena cava; slight enlargement of atria, strongly marked precordial bulge.



Fig. 704.—Complete transposition of aorta and incomplete transposition of pulmonary artery. The aorta is in the normal position, the pulmonary artery is in the normal position, the aorta is in the normal position, the pulmonary artery is in the normal position.

tricular septum cannot be determined. Angiocardiographic examination with injection of the contrast medium into the right ventricle is therefore required for a more exact anatomic diagnosis. In one of our cases the catheter passed only into the aorta, and in two cases only into the pulmonary artery. In the fourth case it entered neither the pulmonary artery nor the aorta, but advanced into the left atrium and ven-

tricle was the same in samples from pulmonary artery and aorta. The continuous murmur in the latter case may have indicated the presence of a patent ductus, which would have been able to equalize the difference between the oxygen content of the two vessels. The murmur in patent ductus is not, however, usually continuous when the pressure in the pulmonary artery is so high. Nor was it possible to determine by angio-

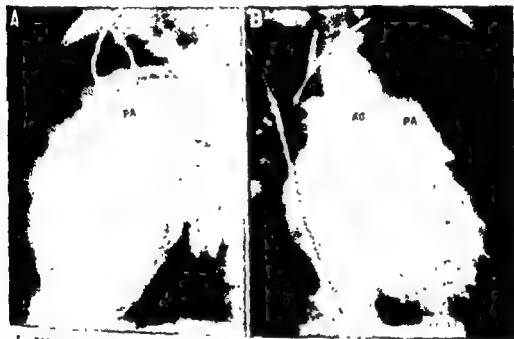

Fig 708.—Incomplete transposition of the great vessels.

tricle through an atrial septal defect. The left side was also catheterized in another case, in which the catheter passed through a patent foramen ovale. The systolic pressure must be the same in the two ventricles, in the aorta and in the pulmonary artery (Table 30).

The oxygen content usually is higher in samples from the pulmonary artery than from the aorta (252, 502, 672). This applied in one of our two cases in which samples were obtained from both arteries. In the other case, however, the oxygen con-

tent was the same in samples from pulmonary artery and aorta. The continuous murmur in the latter case may have indicated the presence of a patent ductus, which would have been able to equalize the difference between the oxygen content of the two vessels. The murmur in patent ductus is not, however, usually continuous when the pressure in the pulmonary artery is so high. Nor was it possible to determine by angio-

#### ANGIOCARDIOGRAPHY

The importance of angiocardiography in diagnosis of the Taussig-Bing complex has been stressed by Martin and Lewis (480). In our cases this examination was performed selectively, by injection of the contrast medium into the right ventricle in three cases, and into the left ventricle in the remaining case.

The ventricular septal defect was clearly visualized in the lateral view in three of the cases (Fig. 704), and the positional relation of the great vessels to it could be determined. The aorta was given off entirely from the right ventricle, whereas the greatly dilated pulmonary artery had a dorsal origin, although its course was more ventral than is typical in complete transposition (Figs. 704 and 705). The biventricular

origin of the pulmonary artery was most apparent in the case illustrated in Figure 704. A similar picture has been published by Gasul *et al.* (270).

In the frontal view, the positional relation of the aorta and pulmonary artery was essentially the same as in ventricular septal defect with a normal origin of the vessels apart from the high position of the aortic root, due to the transposition.

## Corrected Transposition of the Great Vessels

IN COMPLETE transposition of the great vessels, the oxygen saturation of the blood in the pulmonary artery is higher than that in the aorta. In functionally corrected transposition there is, on the contrary, a normal route of blood flow through the heart and great vessels, even though—anatomically—the great arteries are transposed. In all cases hitherto described, the aortic orifice has been situated anteriorly to the left and the pulmonary orifice posteriorly to the right, or the aortic orifice anteriorly to the right and the pulmonary orifice posteriorly to the left (359). Correction can take place through inversion of the bulbar, ventricular, or sino-atrial region (142).

Ventricular inversion is most common. The pulmonary artery then arises from a ventricle which, structurally, has the appearance of a left ventricle, but which communicates with the right (venous) atrium through an orifice provided with two cusps. The aorta is given off from a ventricle which has the appearance of a right ventricle, but which receives blood from the left (arterial) atrium through an orifice with three cusps. There is inversion of the coronary arteries (538).

As a rule there are coincident malformations, such as valvular deformities, a septal defect, or patent ductus arteriosus (538, 636, 682). In 1956, Cardell (142) assembled 24 cases from the literature and described one of his own. Corrected transpo-

sition without other cardiac malformations was present in only two of 18 cases in which a complete anatomic description was given. In one case there was coincident situs inversus viscerum (538), which, clinically, can arouse false suspicions of mirror-image dextrocardia (257). Additional cases have subsequently been reported by Helmholz *et al.* (329) and Platzer (538). Much has been written about the origin of the malformation (90, 197, 320, 420, 422, 532, 533, 623), but no generally accepted concept exists.

The cause of the peculiar arrangement of the ventricles in corrected transposition is regarded by Lewis and Abbot (431) to be that the cardiac tube has bent in the reverse direction to the normal one, so that the aortic limb turns upward on the left side of the common ventricle, instead of the right (local mirror image). Lochte (442), on the other hand, expressed the view that it is due to left-hand twisting of the early ventricular loop. Shaner (599) partly adhered to the latter view after thorough studies of different types of transposition in the embryonic heart of the pig and comparison of his findings with corrected transposition in an infant who died of bronchopneumonia and meningitis at 10 months of age.

Shaner has stated the cause of transposition of the great vessels to be a delayed descent of the aorticopulmonary (*conus*)

septum. In his opinion, this septum normally grows down in the frontal plane from the region of the fourth to sixth branchial arch arteries toward the conus cushions (1 and 3) and fuses with them. This development is followed by a 90° rotation of the conus cushions and the ventricular loop, the conus septum then being twisted spirally. If growth of the conus septum is somewhat delayed for one reason or another, so that the 90° rotation occurs before the septum has reached the conus cushions, it will instead fuse with the two conus cushions (2 and 4) situated at right angles to the aforementioned ones (1 and 3). In this event, spiral twisting of the septum cannot take place, but the septum remains in the frontal plane. The part of the truncus in front of the septum (aorta) will therefore arise from the right ventricle, and the part behind it (pulmonary artery), from the left ventricle (Fig. 706).

According to Shaner, another type of complete transposition exists, although it is rare. In this type, the great arteries are attached to their usual ventricles, but the ventricles themselves have been reversed by a left-hand twisting of the early ventricular loop. This reverse twisting must occur early, long before division of the primitive atrioventricular canal. When this has taken place by fusion of the dorsal and ventral atrioventricular cushions, the right atrium will communicate with the left ventricle (and aorta) and the left atrium with the right ventricle (and pulmonary artery). See Figure 707.

Shaner regards corrected transposition as a combination of the two forms just described, a left-hand twist of the ventricular loop and a delayed descent of the aortopulmonary septum.

According to Helmholtz *et al* (329), coincident mitral incompetence is present in many cases of corrected transposition. This is probably related to the left-hand twist of the ventricular loop, and is due to a developmental disturbance of the left atrioventricular valve.

Most of the cases of corrected transposition in the literature have only been diag-

nosed post mortem, but in recent years detailed descriptions of the clinical features have been given (13, 329). If this malformation is borne in mind, it can easily be diagnosed, particularly with the help of angiocardiology.

The first edition of this book contained two cases of a condition described as a rotation anomaly, combined in one case with valvular pulmonary stenosis and ventricular septal defect, and in the other with mitral incompetence. They were accounted for in the chapters on pulmonary stenosis and mitral incompetence, respectively. With consideration to the findings at examination and the views now prevailing, these cases should, however, rightly be assigned to the chapter on corrected transposition of the great vessels, as also pointed out by Anderson *et al.* (13). An additional two cases have been observed since 1955. All four patients had associated malformations, i.e., (1) mitral incompetence (patient M.N.); (2) pulmonary stenosis and ventricular septal defect (patient B.H.), (3) a large atrial septal defect involving practically the whole septum (patient A.-M.E.); and (4) ventricular septal defect and stenosis of the valve between left atrium and right ventricle (patient U.S.). In the first patient the picture was so clearly dominated by mitral incompetence that we considered this to justify an account of the patient in Chapter 27. The salient features in the other cases were as follows.

BOY, AGED 8½ YEARS (B.H. 450218).—Heart disease was diagnosed on a routine examination when the patient was 8 months of age. Development was normal. He was only slightly disabled, he could play with healthy children of the same age, but his physical activity was somewhat less than theirs. He exhibited slight generalized cyanosis and clubbing of the fingers and toes. The physical findings were characterized by bradycardia, a bruit de canon, an inaudible second sound, and a long, high-frequency, loud systolic murmur over the second right intercostal space.

GIRL, AGED 11 YEARS (A.-M.E. 48303).—A murmur was heard at birth, and congenital heart disease was diagnosed. Development was normal, and she had never had any cardiac symptoms. The physical findings were



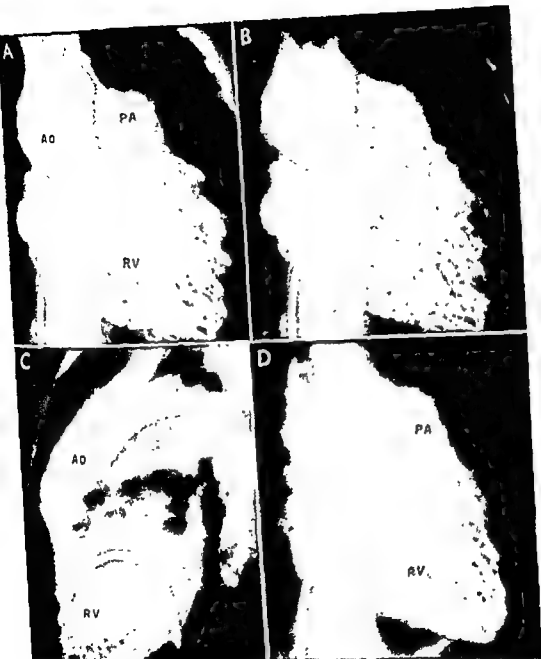

Fig. 786—Uncorrected transogram of the great vessels boy aged 3 (H.F. 510428). The aorta (AO) is given off entirely from the right ventricle (RV). Only the part of the vessel close to the valve has an abnormal position. It lies in front of the pulmonary artery (PA) and to the right of it. The ventricle lying anteriorly from which the aorta is given off, has the appearance typical of a right ventricle (fs). Slight leakage of contrast medium to left side.

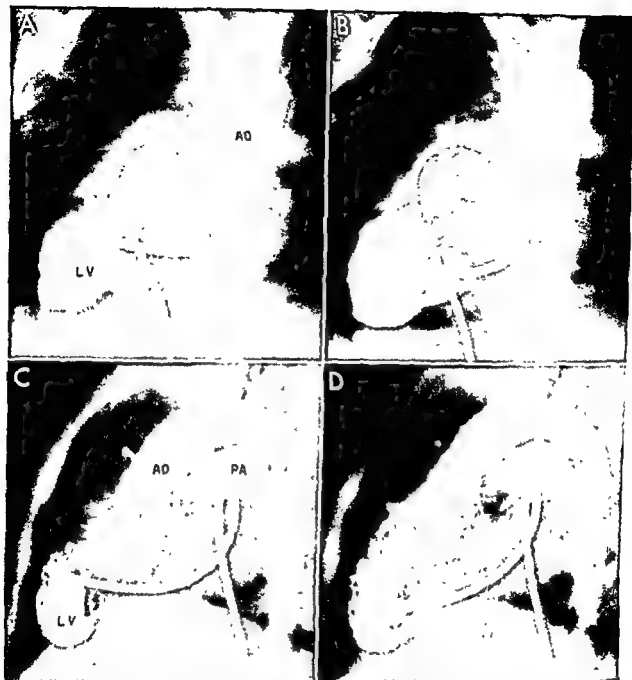

Fig. 707.—Transposition of the ventricles. Boy, aged 1 (TN 551105). The catheter advances from the right atrium directly into a chamber (LV) with the appearance of a left ventricle, which lies anteriorly to the right, owing to bending of the primitive heart tube and rotation to left instead of to right. From this ventricle is given off the aorta (AO), which lies in front of and to left of pulmonary artery (PA) in position typical of left-hand rotation of the heart tube. Slightly above and to right of LV in A and C, filling defect is visible, it is caused by the tricuspid valve and inflowing blood from the right atrium. Ventricular septum intact. Pulmonary artery opacified through patent ductus. (Courtesy of Dr. F. Ulfspärre, Kronprinsessan Lovisas Barnsjukhus, Stockholm.)

characterized by a parasternal lift, an accentuated, pure second sound, and a grade 2, early-systolic murmur over the third right intercostal space, as well as a faint diastolic murmur over the fourth right intercostal space.

Boy, AGED 11 MONTHS (U.S. 550209) — A murmur was heard at 2 months of age, and congenital heart disease was diagnosed. Cyanosis and dyspnea were observed from 4 months of age. Weight gain was somewhat poor. On examination he exhibited slight generalized cyanosis, severe dyspnea at rest, but no edema. A slight precordial bulge was present, a pure second sound, more marked over the "pulmonary area" than over the "aortic area," and a grade 5, systolic and diastolic (to

The pulmonary orifice lies more dorsally and caudally and slightly more to the right than is normal. If the pressure in the pulmonary artery is normal, the pulmonary component of the second sound is inaudible. The aortic component, on the contrary, is heard as an accentuated, pure second sound over the "pulmonary area." To the right of the sternum, the second sound is faint. This can be inferred from Figure 708, showing the phonocardiogram in the second case, in which there was an atrial septal defect with a large arteriovenous shunt and normal pressure in the pulmo-

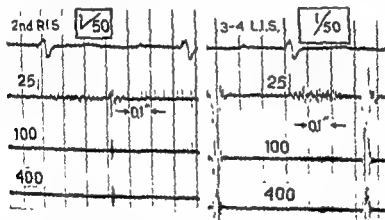

Fig 708 — Phonocardiogram in corrected transposition of the great vessels. The second sound is fainter over the 2nd right intercostal space than over the 3-4 left intercostal space.

and 120) murmur over the fourth left intercostal space. He died a few days after the investigations were completed. The autopsy findings can be inferred from Figure 710b.

## CLINICAL FEATURES

### PHYSICAL SIGNS

Although in these cases the physical findings are chiefly characteristic of the associated malformations, certain of them are attributable to the transposition.

The aortic orifice lies more ventrally, cranially, and to the left than normal. The position corresponds approximately to the normal position of the aortic orifice.

The pulmonary artery. The systolic murmur was loudest one intercostal space farther down than is customary in atrial septal defect. The intensity of the murmur was low, which is explained by the great distance between the pulmonary artery and the thoracic wall. Its high frequency nevertheless shows that the velocity of flow through the pulmonary orifice was high, i.e., the stroke volume was large.

## ELECTROCARDIOGRAPHY

An A-V block has been found in many of

According to Anderson *et al.* (13), a reversal of the QRS pattern, with QR in lead V<sub>1</sub> and RS in lead V<sub>6</sub>, is another typical change. High voltage of the P waves in lead II was also a fairly constant feature in their series.

In our small series, complete atrioven-

electrocardiograms in all the cases, including that with associated mitral incompetence.

The electrocardiographic pattern is dependent partly on the hypertrophy of the ventricles that may be caused by associated anomalies and partly on the position of the



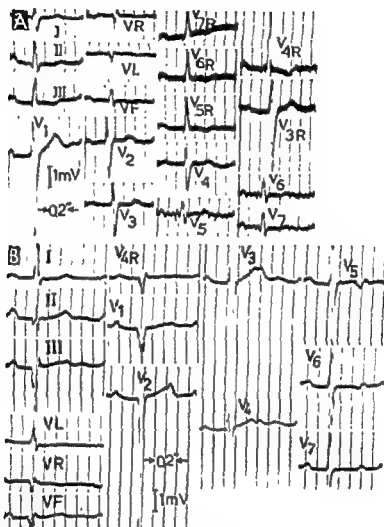

**Fig. 709.**—Electrocardiograms in corrected transposition of the great vessels A, girl, aged 8 (A-M E. 480303), with associated atrial septal defect and normal pulmonary artery pressure B, girl, aged 11 (M N. 450424), with associated regurgitation in valve between left atrium and right ventricle The pulmonary artery pressure was normal C, boy, aged 8½ (B H 450218), with associated pulmonary stenosis and ventricular septal defect D, boy, aged 6 months (U S 550209), with associated ventricular septal defect and stenosis of the valve between left atrium and right ventricle (*continued*)

tricular dissociation was present in one case (B.H.) and a first degree A-V block with a P-R interval of 0.22 sec in two cases (M.N. and A-M.E.). The P-R interval was normal in only one case (U.S.). This is apparent from Figure 709, which shows the

various chambers of the heart in the thorax. Both factors vary appreciably. The rotation of the heart is highly individual (cf. Angiocardiography). If no associated malformation is present, the left ventricle works under an abnormally low pressure

(pulmonary circuit) and with a normal stroke volume, whereas the right ventricle works under a pressure that is abnormally high for this chamber (systemic circuit).

In two of our cases the pulmonary artery pressure was normal, in one (A-M.E.) there was an atrial septal defect, and in the other (M.N., see Chap. 27), incompetence of the valve between the left atrium and right ventricle. Thus the stroke volume

is due to the anterior thoracic wall (see Angiocardiography, Fig. 715). Figure 709, A shows the electrocardiogram in this case. The transitional zone lies between leads  $V_{1R}$  and  $V_1$ . In leads  $V_{3-7}$  the QRS complex has the appearance that can be seen over a hypertrophied right ventricle, and in leads  $V_{3R-7R}$  the QRS pattern can be explained by dilatation of the left ventricle.

In the other case (M.N.) both ventricles

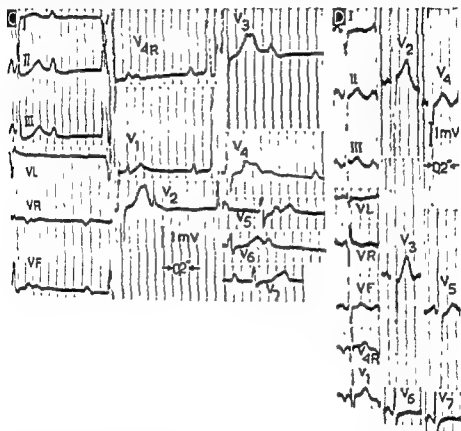

Fig. 709 (cont)

of the left ventricle was increased in the former case, and that of the right ventricle, in the latter. The position of the ventricles was entirely different in the two cases. In the former the ventricular septum lay somewhat to the right of the midline, approximately in the sagittal plane, with the left ventricle entirely to the right of the midline and the right ventricle mainly to the left of it. Both ventricles were con-

lay entirely to the left of the midline, the left to the right and slightly in front of the right ventricle, and the septum at an angle of about  $45^\circ$  to the sagittal plane. The orifice between right atrium and left ventricle lay in the sagittal plane, directly to the left of the midline. Consequently, ventricular cavity complexes were obtained in leads  $V_{4R}$  and  $V_1$  (Fig. 709, B). Only a low voltage of R was recorded over the thin-walled



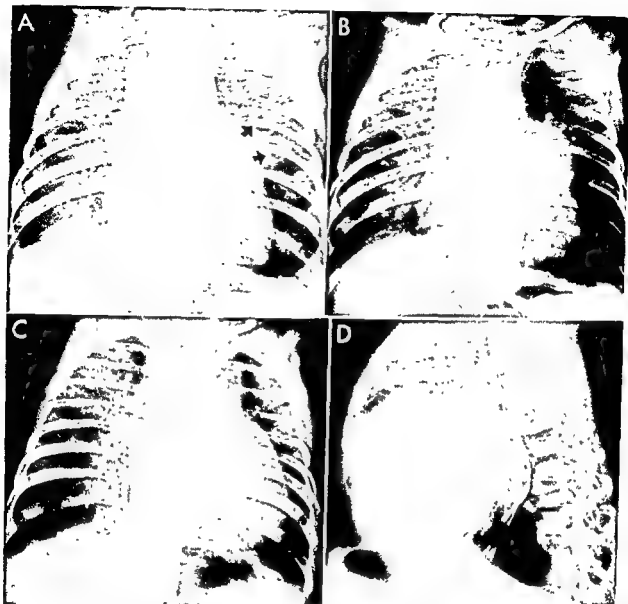

**Fig. 710a.**—Corrected transposition of the great vessels and ventricular septal defect. Boy, aged 6 months (U S 550209) see Figure 710b. The large left atrium produces a local bulge in the left outline (arrows in A). Hypertrophy of right ventricle with forward bulging of anterior thoracic wall. Increased blood volume in pulmonary circulation.

left ventricle. Tall R spikes with S-T and T deviation were, on the contrary, recorded over the hypertrophied, dilated right ventricle in leads  $V_6$ -7.

A large ventricular septal defect was present in two cases. In one (B.H.) it was combined with pulmonary stenosis and in the other (U.S.) with stenosis of the atrio-ventricular valve between left atrium and right ventricle. In the former case the position of the ventricles was the reverse of the normal one, and the ECG showed reversal

of the QRS pattern and signs of right ventricular hypertrophy (Fig. 709, C). In the latter case the positional relation of the ventricles was fairly normal, and the ECG showed the features of right ventricular hypertrophy and an incomplete right bundle-branch block (Fig. 709, D).

#### ROENTGENOLOGIC EXAMINATION

As pointed out by Anderson *et al* (13), the size and shape of the heart in corrected



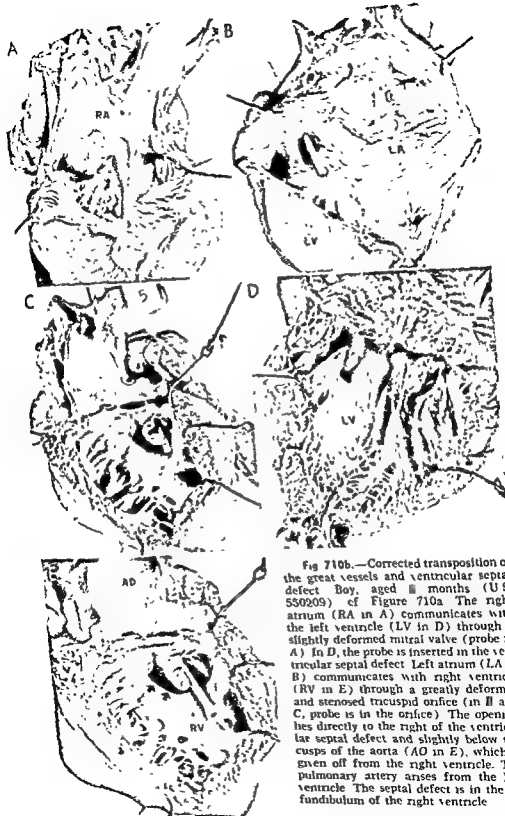

Fig 710b.—Corrected transposition of the great vessels and ventricular septal defect. Boy, aged 3 months (US 550209) of Figure 710a. The right atrium (RA in A) communicates with the left ventricle (LV in D) through a slightly deformed mitral valve (probe in A). In D, the probe is inserted in the ventricular septal defect. Left atrium (LA in B) communicates with right ventricle (RV in E) through a greatly deformed and stenosed tricuspid orifice (in B and C, probe is in the orifice). The opening lies directly to the right of the ventricular septal defect and slightly below the cusps of the aorta (AO in E), which is given off from the right ventricle. The pulmonary artery arises from the left ventricle. The septal defect is in the infundibulum of the right ventricle.

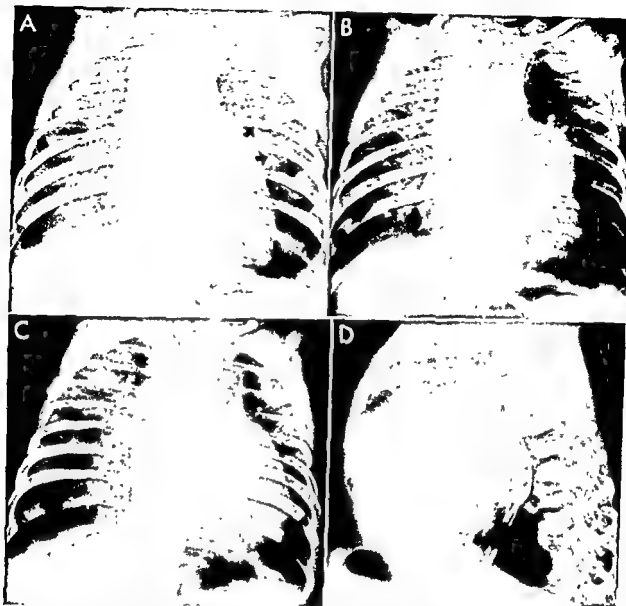

Fig. 710a.—Corrected transposition of the great vessels and ventricular septal defect. Boy, aged 6 months (U S 550209): see Figure 710b. The large left atrium produces a local bulge in the left outline (arrows in A). Hypertrophy of right ventricle with forward bulging of anterior thoracic wall. Increased blood volume in pulmonary circulation.

left ventricle. Tall R spikes with S-T and T deviation were, on the contrary, recorded over the hypertrophied, dilated right ventricle in leads  $V_{6-7}$ .

A large ventricular septal defect was present in two cases. In one (B H) it was combined with pulmonary stenosis and in the other (U S.) with stenosis of the atrio-ventricular valve between left atrium and right ventricle. In the former case the position of the ventricles was the reverse of the normal one, and the ECG showed reversal

of the QRS pattern and signs of right ventricular hypertrophy (Fig. 709, C). In the latter case the positional relation of the ventricles was fairly normal, and the ECG showed the features of right ventricular hypertrophy and an incomplete right bundle-branch block (Fig. 709, D).

#### ROENTGENOLOGIC EXAMINATION

As pointed out by Anderson *et al.* (13), the size and shape of the heart in corrected



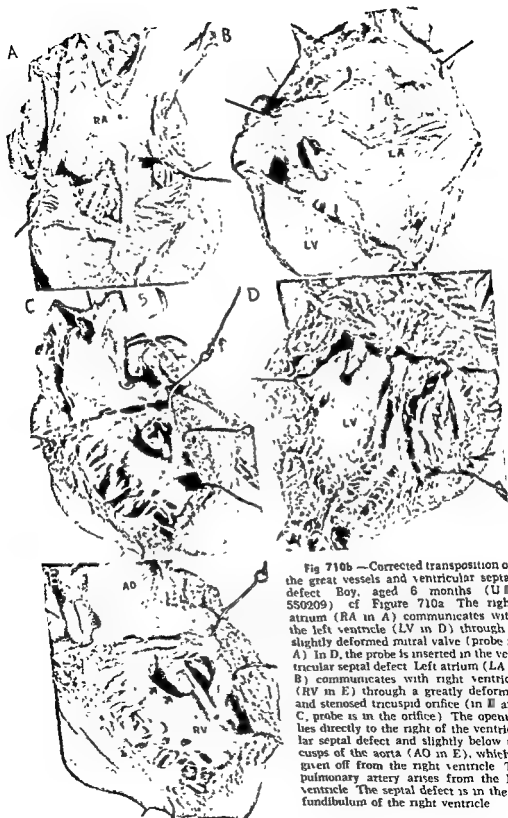

Fig 710b —Corrected transposition of the great vessels and ventricular septal defect Boy, aged 6 months (U# 550209) cf Figure 710a The right atrium (RA in A) communicates with the left ventricle (LV in D) through a slightly deformed mitral valve (probe in A) In D, the probe is inserted in the ventricular septal defect Left atrium (LA in B) communicates with right ventricle (RV in E) through a greatly deformed and stenosed tricuspid orifice (in B and C, probe is in the orifice) The opening lies directly to the right of the ventricular septal defect and slightly below the cusps of the aorta (AO in E), which is given off from the right ventricle The pulmonary artery arises from the left ventricle The septal defect is in the infundibulum of the right ventricle



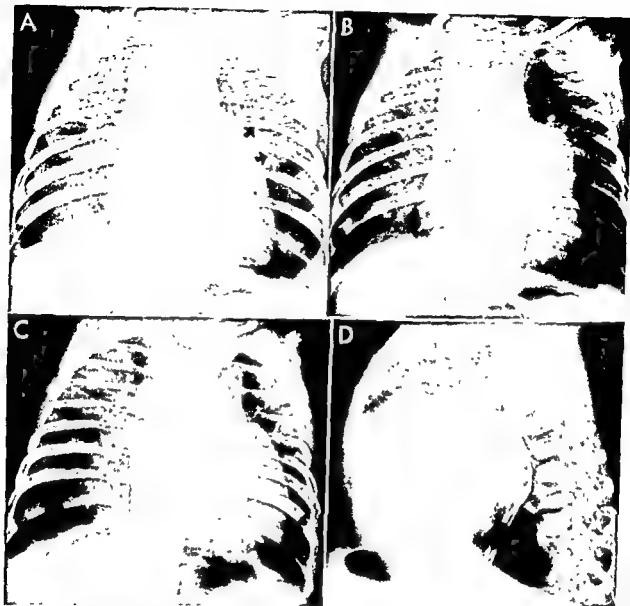

**Fig 710a.**—Corrected transposition of the great vessels and ventricular septal defect. Boy, aged 8 months (U.S. 550209) see Figure 710b. The large left atrium produces a local bulge in the left outline (arrows in A). Hypertrophy of right ventricle with forward bulging of anterior thoracic wall. Increased blood volume in pulmonary circulation.

left ventricle. Tall R spikes with S-T and T deviation were, on the contrary, recorded over the hypertrophied, dilated right ventricle in leads  $V_6$ -7.

A large ventricular septal defect was present in two cases. In one (B.H.) it was combined with pulmonary stenosis and in the other (U.S.) with stenosis of the atrio-ventricular valve between left atrium and right ventricle. In the former case the position of the ventricles was the reverse of the normal one, and the ECG showed reversal

of the QRS pattern and signs of right ventricular hypertrophy (Fig. 709, C). In the latter case the positional relation of the ventricles was fairly normal, and the ECG showed the features of right ventricular hypertrophy and an incomplete right bundle-branch block (Fig. 709, D).

#### ROENTGENOLOGIC EXAMINATION

As pointed out by Anderson *et al.* (13), the size and shape of the heart in corrected



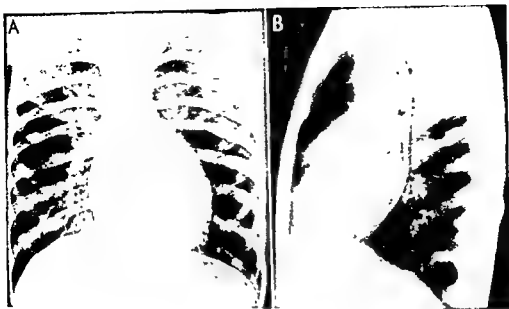

Fig 712 — Coarctation of the aorta, stenosis, and the heart is rotated (cf Fig 711)

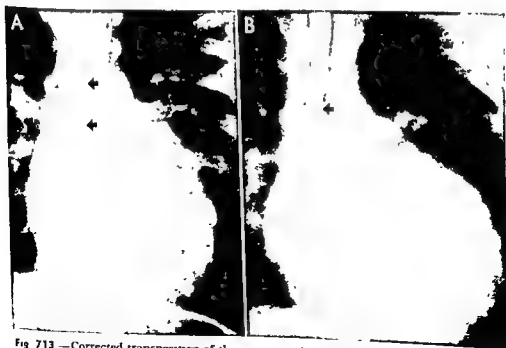

Fig 713 — Corrected transposition of the great vessels. A, boy, aged 8 (R H 450012). B, girl, aged 8 (M N 450494). Coarctation of the aorta. A) Upper arr. B) Upper arr.



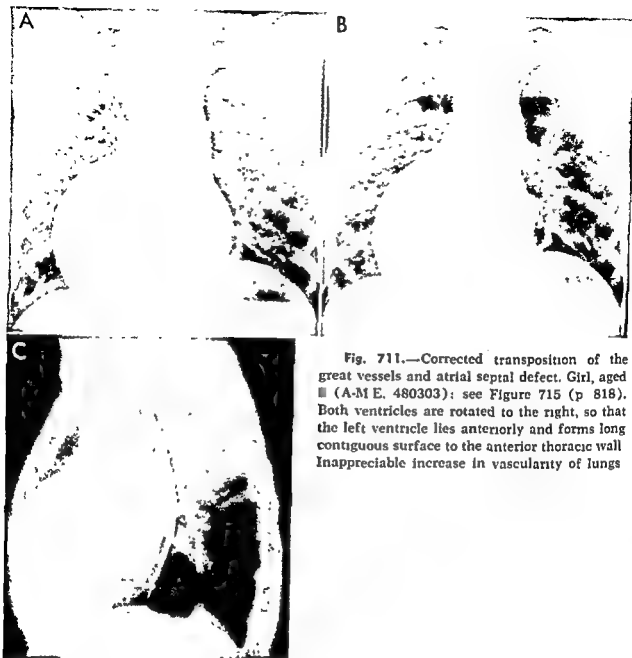

Fig. 711.—Corrected transposition of the great vessels and atrial septal defect. Girl, aged ■ (A-M E. 480303); see Figure 715 (p 818). Both ventricles are rotated to the right, so that the left ventricle lies anteriorly and forms long contiguous surface to the anterior thoracic wall. Inappreciable increase in vascularity of lungs

transposition of the great vessels are largely determined by the associated malformations. Consequently, no uniform, characteristic picture exists, but the picture varies from case to case (Figs. 677a and 710-712). However, when those features that are directly due to the abnormal position of the great vessels and ventricles are conspicuous, there are good reasons for making a presumptive diagnosis of corrected transposition. Thus the cardiac apex is often broad and upturned (Figs. 677a

and 712). The left superior cardiovascular outline, which in this condition is not infrequently formed by the aorta alone, is strikingly elongated and has a slightly convex (Fig. 712) or faintly concave course (Fig. 677a). The pulmonary artery generally cannot be identified as a separate outline. This finding seems to apply even if the artery is poststenotically dilated. Owing to its medial position, it often produces an impression in the esophagus from the left (Fig. 713) or displaces a long segment of

Fig 714 —Corrected transposition of the great vessels, ventricular septal defect, pulmonary stenosis, and complete atrioventricular block. Panel A and B show the transposition of the ventricles, and panel C shows the ventricular septal defect. Panel D shows the pulmonary stenosis and is given off from the right ventricle. Panel D point to valve.

(continued)

this structure. The impression made by the aortic arch in the esophagus is ordinary or may be lacking (Fig. 713).

With coincident stenosis of the arterial arterioventricular orifice, the picture is, however, dominated by the enlargement of the left atrium (Fig. 710), and the aforementioned features are not apparent.

### CARDIAC CATHETERIZATION

The abnormal position of the orifices, great vessels, and ventricles can sometimes be established merely on the basis of the passage of the catheter (329). The position of the catheter must, however, be studied in both the frontal and lateral views. The situation of the semilunar orifices is the most typical and constant feature (cf Angiocardiography), whereas that of the ventricles may vary appreciably. It may nevertheless often be difficult to advance the catheter into the pulmonary artery. If there is a large septal defect with a bidirectional shunt, it may be practically impossible to determine by gas analysis whether the catheter lies in the venous or arterial ventricle. In such cases, the angiocardiograms are decisive for the diagnosis.

Catheterization not infrequently provides valuable information about associated malformations. Table 31 shows the findings at cardiac catheterization in three of our cases, the fourth case is accounted for in Table 29 (p 769). Only in the last-mentioned case was it possible to advance the catheter into the pulmonary artery. This was one of the earliest cases in our series of cardiac catheterizations. We had observed the abnormal position of the catheter, but had interpreted it as due only to a rotation anomaly of the heart.

Patient A-M E. had a defect involving practically the whole atrial septum. There was not only a very large left to right shunt, but also a small right to left shunt, with an arterial oxygen saturation of 92 per cent, as compared with 96 per cent in the pulmonary venous blood. The pressure in the venous ventricle was not raised.

In two patients the pressure in this ven-

TABLE 31 — CORRECTED TRANSCRIPTION OF THE GREAT VESSELS: FINDINGS ON CARDIAC CATHETERIZATION IN 3 CASES\*

CASE	O <sub>2</sub> CONTENT, VOL. %						PRESSURE, MM Hg										
	SVC	IVC	RA	LA	PV	Ventricles		RA	LA	Ventricles				Arterial		Aorta	
						Venous	Arterial			Venous	End-diast	Syst	End-diast	Syst	End-diast	Syst.	Diast
A-M E 480303	14.4	13.4	16.0	18.3	18.3	160	175	5	5	31	2	86	6	108	6	—	—
L-B H 450218	11.7	13.4	12.3	20.4	21.0	128	203	7	9	100	6	—	—	—	—	—	—
U S 550209	6.7	7.0	6.7	—	—	7.8	—	3	—	65	4	—	—	—	—	60	42

\*For abbreviations see Table I, p. 119

\*For abbreviations see Table 1, p 119



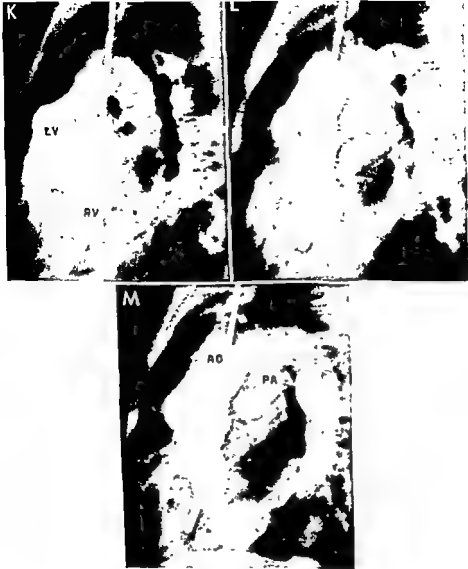

*Fig. 714 (cont )*



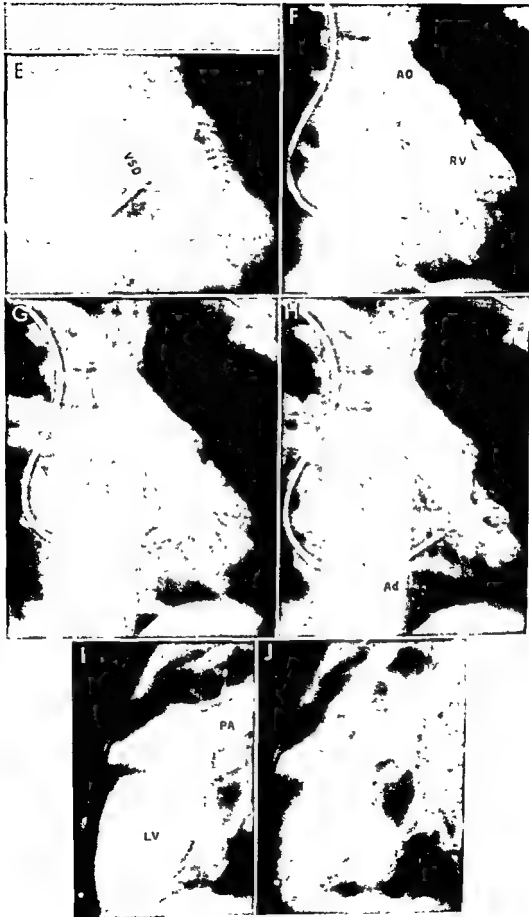

Fig. 714 (cont.)



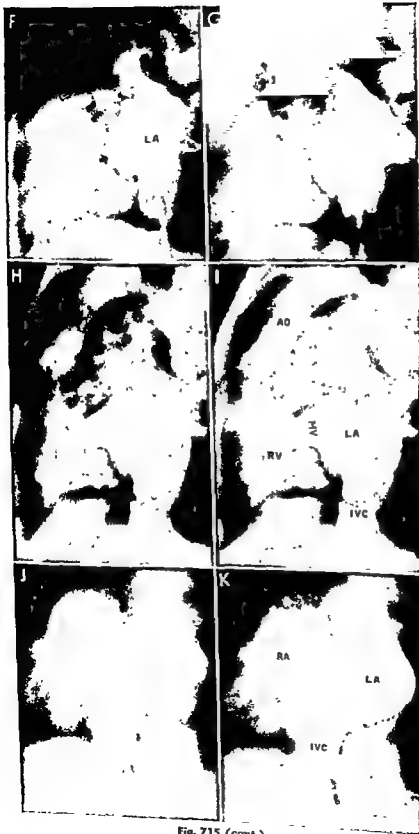

Fig. 715 (cont.)

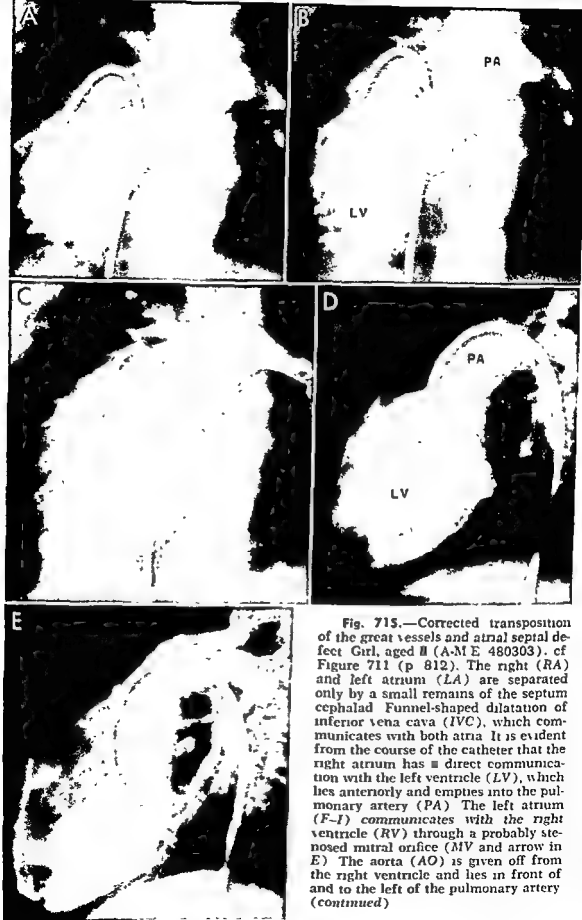

Fig. 715.—Corrected transposition of the great vessels and atrial septal defect. Girl, aged 11 (A-M E 480303). cf Figure 711 (p 812). The right (RA) and left atrium (LA) are separated only by a small remains of the septum cephalad. Funnel-shaped dilatation of inferior vena cava (IVC), which communicates with both atria. It is evident from the course of the catheter that the right atrium has a direct communication with the left ventricle (LV), which lies anteriorly and empties into the pulmonary artery (PA). The left atrium (F-I) communicates with the right ventricle (RV) through a probably stenosed mitral orifice (MV and arrow in E). The aorta (AO) is given off from the right ventricle and lies in front of and to the left of the pulmonary artery (continued)

## Primary Pulmonary Hypertension

**RAISED PRESSURE** in the pulmonary artery may be found in congenital heart disease with a left to right shunt, left ventricular failure, mitral stenosis, diffuse embolism of the pulmonary artery, schistosomiasis, periarteritis nodosa, and in chronic pulmonary disease. Pulmonary hypertension may also exist in the absence of any primary disease of the heart or lungs. It is caused by narrowing of the small arteries in the pulmonary circulation. In order to maintain an adequate cardiac output, the pressure must rise. This disease, which is generally denoted as primary pulmonary hypertension, is somewhat rare. Each author has reported only a few cases (56, 92, 151, 172, 208, 209, 245, 285, 304, 324, 404, 602, 696, 720).

Anatomically, there are changes in the small arteries of the type described in congenital heart disease with a left to right shunt (see p 339). The lumen is greatly constricted, owing to intimal and medial thickening. Moreover, the vessels are often thrombosed, giving rise to severe obstruction in the pulmonary circulation. The large arteries, on the contrary, are not involved.

The pathogenesis is unknown. In the discussion of high pulmonary vascular resistance it has been suggested that in some cases it is present from the first

months of life, whereas in others increased resistance has not developed even in adult age, despite a large blood flow. Another factor, possibly congenital, seems to be responsible. Primary pulmonary hypertension may occur even in infancy (56), as in one of our cases.

### CLINICAL FEATURES

The signs and symptoms are caused by the difficulty in maintaining an adequate cardiac output and by the elevated pressure in the pulmonary circulation. They often appear only on exertion and are chiefly in the form of increased fatigability, syncope, angina pectoris, dyspnea, tachycardia, hemoptysis, and cyanosis.

Right ventricular hypertrophy develops secondarily to the pulmonary hypertension, and congestive failure gradually supervenes. Death may be sudden.

In our series, three cases of primary pulmonary hypertension were diagnosed. One patient (M J 490620), reported on in the previous edition, exhibited deviating features. There were localized constrictions of the arterial branches in the periphery of the hilum, with poststenotic dilatation. A faint continuous murmur was audible round the whole thorax, an auscultatory finding that has earlier been described in a case with peripheral stenosis of the pulmonary artery (490). This case has there-



tricle was, on the contrary, as high as in the systemic circulation. Both patients had a large ventricular septal defect. In one of them (B.H.) it was combined with valvular pulmonary stenosis and a veno-arterial shunt, and in the other (U.S.), with stenosis of the atrioventricular valve, between the left atrium and the arterial (right) ventricle, and a mixed interventricular shunt. Stenosis of the atrioventricular valve probably reduced the flow from left atrium to right ventricle, which favored the occurrence in diastole of a veno-arterial shunt from left to right ventricle through the ventricular septal defect. In systole, on the other hand, the shunt presumably passed in the opposite direction. The patient had both a systolic and a diastolic murmur, of the nature of a to and fro murmur. The diastolic component differed altogether from the diastolic murmur characteristic of mitral stenosis. The to and fro murmur can possibly be explained by the shunt in both systole and diastole. At autopsy, all the semilunar valves were found to have a normal appearance.

### ANGIOCADIOGRAPHY

Angiocardiography is the simplest and most certain clinical method for diagnosis of corrected transposition of the great vessels. In view of the variable position of the chambers of the heart, we—like Anderson *et al* (13)—have found that the best information generally is provided by exposures in the true frontal and lateral views. The abnormal position of the ventricles makes it, however, difficult to determine their identity. We have used the following as criteria of a right ventricle: a distinctly developed infundibulum, a crista supraventricularis bulging into the lumen, and in the sinus region, reticular trabeculation more or less clearly related to the papillary muscles. The criteria of the left ventricle were absence of an infundibulum or only a very short one, no crista supraventricu-

laris, more longitudinal and less marked trabeculation, and a more triangular shape with the base facing cephalad (Fig. 714).

Angiocardiographic examination was performed in three of our cases. In all of them the pulmonary artery lay behind the aorta and to the right of it (Figs. 677b, 714, and 715). The pulmonary artery arose from the superior part of the left ventricle, fairly far dorsally (Figs. 677b, 714, and 715). The aorta, on the other hand, was given off from the right ventricle, to the left of the pulmonary artery and in front of it. The ascending aorta ran obliquely upward and medially toward the aortic arch, which was at the usual site (Figs. 677b and 714).

In one case (A-M.E.) there were also an extremely large atrial septal defect and a greatly dilated inferior vena cava opening into both right and left atrium (Fig. 715). The arterial atrioventricular orifice was stenosed and converted into an elongated funnel.

In the second case (B.H.) a large ventricular septal defect was present (Fig. 714). On injection into the right ventricle, a large proportion of the contrast medium passed into the left ventricle, instead of opacifying the right. On injection into the left ventricle, this chamber was completely opacified, with only inappreciable leakage into the right ventricle, probably owing to the difference between the diastolic pressure in the pulmonary artery and that in the aorta. This difference applies irrespective of whether or not an associated ventricular septal defect is present in transposition of the great vessels.

In the third case (M.N.) there was associated incompetence of the arterial atrioventricular orifice (mitral incompetence). During ventricular systole, marked regurgitation of contrast medium took place from the right ventricle into the enlarged left atrium (cf. C, systole, and D-E, diastole, in Fig. 677b).

had very pronounced hypertrophy, whereas only slight changes were present in the patient with the lowest pressure in the pulmonary artery (B A. 370730). An abnormally tall P wave in  $V_1$  was present in one case. In two there were also indications of an incomplete right bundle-branch block.

#### ROENTGENOLOGIC EXAMINATION

The roentgenologic appearance is characterized by enlargement and hypertrophy

order—were, on the contrary, of normal width and exhibited normal pulsations. The peripheral vessels of the lungs were very narrow, and an abrupt diminution in caliber in the periphery of the hilum was the most striking roentgenologic feature. These changes in the vascular anatomy were equally marked in all parts of the lungs and were apparently of a similar degree in all the cases.

There was considerable curvature of the anterior surface of the right ventricle, as



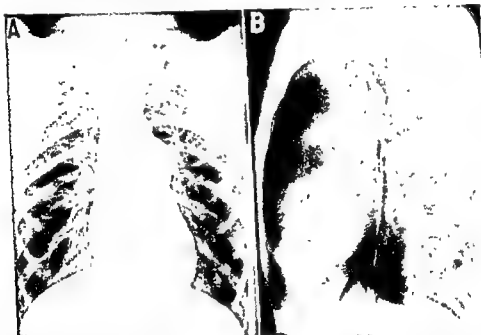

Fig 717.—Primary pulmonary hypertension. Boy, aged 11 (L O 430514), see Figure 725. Hypertrophy of right ventricle, considerable dilatation of main trunk of pulmonary artery. Appearance of the central branches is normal, whereas peripheral vessels of the lungs are extremely narrow. Aorta of normal width, no enlargement of heart.

of the right ventricle, dilatation of the pulmonary artery, and narrowness of the peripheral vessels of the lungs. In advanced cases, the right atrium is dilated. The aorta is usually narrow. As a rule, the pulsations in the main trunk of the pulmonary artery are large.

In our cases, the dilatation of the pulmonary artery was pronounced and the pulsations extremely large, except in the oldest patient. The central branches—corresponding to the branches of the secondary

seen in hypertrophy. In every case there was an increase in the contiguity of the heart to the anterior wall of the thorax, as an expression of the ventricular enlargement (Figs 717–719).

Possible slight enlargement of the right atrium was seen in one case; the appendage

two cases and of normal width in the remaining case. The heart volume was moder-

fore been classified as stenosis of the pulmonary artery branches.

**GIRL, AGED 18 YEARS (E.S. 330606).**—She was asymptomatic until 10 months of age, when she contracted severe pertussis complicated by pneumonia. After this illness, a marked exacerbation took place. She was easily fatigued, was unable to sit up, and suffered from tachycardia. Her physical development was retarded, and she was never able to play like a healthy child. A murmur was noted at 7 years of age. During the past few years, her condition had become steadily worse, she was so severely disabled that she could scarcely walk up one flight of stairs. On several occasions she had typical attacks of angina pectoris. Since 3 years of age she had exhibited

rest, but particularly at work; this is in agreement with the findings of Dresdale *et al.* (208).

### PHYSICAL SIGNS

The most characteristic feature is an accentuated second sound over the pulmonary area. It may be so marked that it is easily palpated over the second left intercostal space. The intensity of the second sound depends not only on the pressure in the pulmonary artery, but on the distance between the valves and the stethoscope. Right ven-



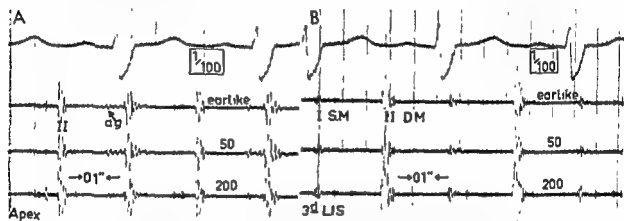

**Fig. 716.**—Phonocardiograms in primary pulmonary hypertension. Girl, aged 18 (E.S. 330606) A, apex. Very faint late systolic murmur, atrial sound gallop (ag). B, 3rd left inter-space (3rd L.I.S.). Highly accentuated second sound (II), faint protodiastolic murmur (DM). Boxed figures denote degree of amplification, other figures denote standard frequencies of filters.

cyanosis on exertion, during the past year it was also present at rest. Apart from pertussis and pneumonia at 10 months of age, she had had no pulmonary illness.

**GIRL, AGED 16 YEARS (B.A. 370730).**—She had been apparently healthy. For the past two years she had suffered from dyspnea and tachycardia on exertion and could manage only three flights of stairs.

**BOY, AGED 11 YEARS (L.O. 430514).**—Slight disability had been present since he was 2 to 3 years old, he could run only about 20 meters and this always produced fatigue and dyspnea. He had never been cyanotic.

In none of the cases was a primary pulmonary disease found on clinical or roentgenologic examination. In case E.S. 330606, spirometry showed slightly raised functional residual capacity. The oxygen consumption per liter of ventilation was low at

tricular hypertrophy is manifested as a parasternal lift of varying degree.

The murmurs are not typical and may be lacking entirely, as was noted in one of our cases. Two of them presented a faint, systolic murmur over the pulmonary area and a faint protodiastolic murmur as well. An atrial sound gallop was heard in the clinically most severe case (Fig. 716). An early systolic click over the pulmonary area, found in many cases of pulmonary hypertension associated with a left to right shunt, was not audible in any of these cases of primary pulmonary hypertension.

### ELECTROCARDIOGRAPHY

The ECG is characterized by right ventricular hypertrophy. Two of our patients

ately increased in two cases and normal in the third.

Röntgenologic findings mainly in agreement with the observations in our cases have been reported by Dresdale *et al.* (208, 209). They pointed out that the central vessels of the lungs may also be dilated, a feature which seems to be more common in adults than in children. As a rule the peripheral pulmonary vessels are narrow, but it has been stated that they may have a normal appearance. We are, however, inclined to believe that the change in the caliber of the vessels in the periphery of

aortic root. Moreover, in both conditions there are generally large pulsations in the pulmonary artery. It is possible, however, to differentiate between pulmonary hypertension and pulmonary stenosis by means of electrokymographic recordings of the pulsations in the pulmonary artery. Presumably, this differential diagnosis is easy from the clinical point of view.

### ELECTROKYMOGRAPHY

Characteristic electrokymograms from the pulmonary artery can be recorded in

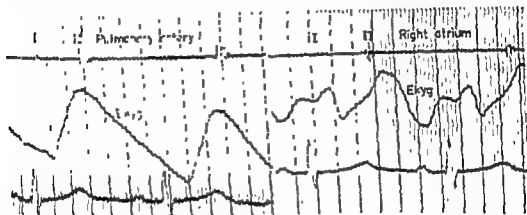

Fig. 720.—Electrokymograms in primary pulmonary hypertension. Boy, aged 11 (L O 430514). PCG over pulmonary area. Left, the pulmonary artery curve is characterized by a slow

pearance. I, 1st sound, II, 2nd sound

the hilum has not been taken sufficiently into account in the evaluation of these cases.

The roentgenologic appearance in primary pulmonary hypertension is characteristic but not specific. Exactly the same features may be found in other forms of pulmonary hypertension, e.g., in patent ductus arteriosus, in atrial septal defect, and in ventricular septal defect, particularly in cases in which the shunt is entirely or dominantly reversed. An identical roentgenologic appearance and the same fluoroscopic findings may also be present in valvular pulmonary stenosis with normal

many forms of pulmonary hypertension. In our three cases of primary pulmonary hypertension so studied, such typical tracings were also observed.

The common features of the curves were: a slow rise of the systolic limb, with the summit at the end of systole; a small diastolic wave; and an abnormal position of the incisura, high up on the diastolic limb, in the immediate vicinity of the crest. These also characterize the pressure curves from the pulmonary artery. The diastolic wave on the electrokymogram was greatly diminished, and a distinct incisura was recorded in only one case (Fig. 721). In the two



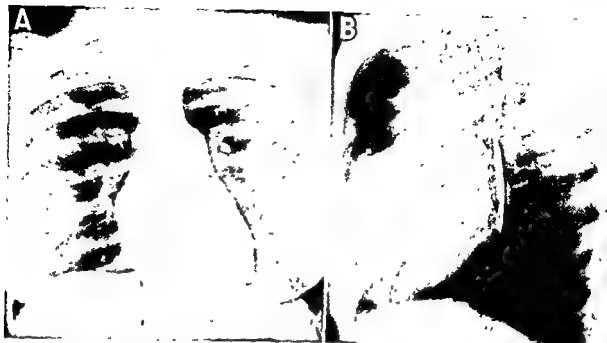

Fig. 718.—Primary pulmonary hypertension. Girl, aged 16 (B A. 370730). Hypertrophy of right ventricle, dilatation of main trunk of pulmonary artery, central vessels of normal width, peripheral vessels very narrow, narrow aorta, slight increase in heart volume



Fig. 719.—Primary pulmonary hypertension. Girl, aged 18 (E S 330606). Great hypertrophy of right ventricle and marked curvature of anterior surface of heart, considerable dilatation of main trunk of pulmonary artery. Width of the central vessels is unchanged, whereas vessels in the periphery are extremely narrow. Aorta narrow, slight enlargement of right atrium, appendage prominent, moderate increase in heart volume

time pressure argues in favor of a ventricular septal defect, but does not exclude primary pulmonary hypertension. In cases with practically equilibrated pressure in the ventricles a ventricular septal defect can always be demonstrated on angiocardio-

gen unsaturation, but no right to left shunt could be demonstrated on venous angiocardiology. Consequently, deficient oxygenation of the blood in the lungs is the only explanation of the anomaly.

In most cases, however, decreased arte-



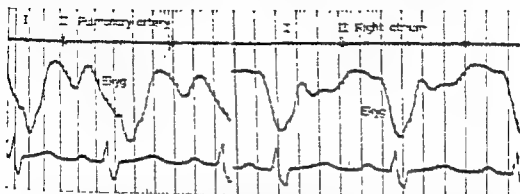

Fig 722.—Electrocardiograms in primary pulmonary hypertension. Girl, aged 18 (E.S. 330606). PEG over pulmonary area. Left, the pulmonary artery curve shows a somewhat slow upstroke, with crest of the curve closer to the end of systole than normally. The incisure and diastolic wave cannot be identified. The positive diastolic wave does not correspond to a diastolic wave, since it occurs too late in relation to the QRS complex. The curve is incised, but in view of the right ventricle, it is a sound.

TABLE 32.—PRIMARY PULMONARY HYPERTENSION: MOST IMPORTANT FINDINGS ON CARDIAC CATHETERIZATION IN 3 CASES\*

Case	PRESSURE mm Hg							ART O <sub>2</sub> SATURATION %
	RV	PA	PCV	LA	LV	PCA	Systemic Artery	
E.S. 330606 (18 yr.)	64	65/53 (damped)	8	—	—	—	130/100†	73
E.A. 370730 (16 yr.)	51/6	53/29	6	5	112/11	10 (damped)	—	96
L.O. 430514 (11 yr.)	103/8	96/46	3	—	—	—	100/53	96

\*For abbreviations see Table I, p. 119.

†Measured with a cuff.

phy by rapid injection directly into the right ventricle, even if there is no right to left shunt. Since the injection also takes place during diastole, the contrast medium is forced over to the left ventricle.

Cardiac catheterization was performed in our three cases (Table 32), and a left to right shunt could then be excluded. In one case (E.S. 330606), there was arterial oxy-

gen saturation has been regarded as a result of a right to left shunt through a patent foramen ovale.

In one case the pressure in the pulmonary circulation was on the same level as that in the systemic circulation, which is highly indicative of ventricular septal defect. An intact ventricular septum could, however, be demonstrated on angiocardio-

## DIAGNOSIS OF CONGENITAL HEART DISEASE

others, it was, respectively, almost entirely flattened and obliterated (Figs. 720 and 722). In one of these, an extra wave was recorded in diastole; it may have been reflected from the periphery. The onset of upstroke followed the Q wave after a nor-

to diagnose pulmonary hypertension with certainty and to make an exact estimate of its degree. A diagnosis of primary pulmonary hypertension can, however, be made only after other causes of a rise in pressure in the pulmonary artery have been ruled

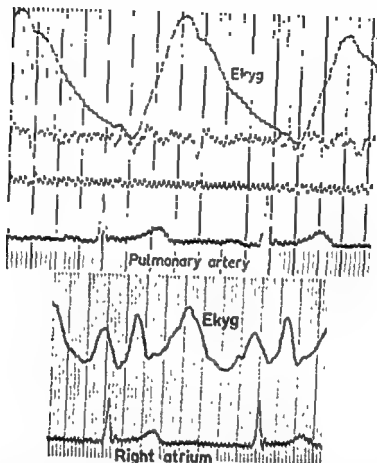

Fig. 721.—Electrocardiograms in primary pulmonary hypertension. Girl, aged 16 (BA 370730). Upper tracings, sinus-shaped pulmonary artery curve. The incisura is situated high up. Reduced diastolic wave. Lower tracings, configuration of the right atrial curve is normal.

mal interval and was well defined in all the cases.

In one case, the electrocardiogram recorded over the right atrium showed alterations corresponding to a changed volume-pressure relationship in the atrium, with increased presystolic activity (Fig. 722). In the two others, the appearance of the atrial tracings was normal (Figs. 720 and 721).

## CARDIAC CATHETERIZATION

It was only with the introduction of cardiac catheterization that it became possible

out. By catheterization it can be established whether a left to right shunt exists or a raised PCV pressure is present as an indication of primary disease of the left side of the heart. But it is not always possible, even on catheterization, to rule out a ventricular septal defect. The resistance in the pulmonary circulation may be so high that no left to right shunt occurs. As a rule, a small right to left shunt is present in such cases, but in primary pulmonary hypertension as well the arterial oxygen saturation may be slightly lowered. A systolic pressure in the right ventricle on the same level as the sys-



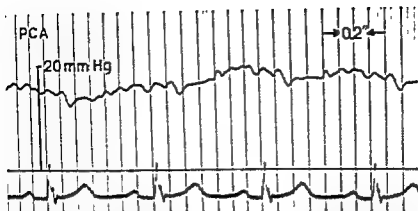

Fig 724 —PCA pressure curve in primary pulmonary hypertension Girl, aged 16 (B.A. 0730) The curve does not have the typical appearance of an arterial pulse curve, but is damped (cf. Fig 413, p. 446).



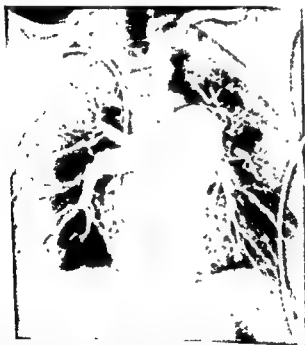

Fig 725 —Primary pulmonary hypertension Boy, aged 11 (I.O. 430514) Hypertrophy of right ventricle, considerable dilatation of main trunk of pulmonary artery and its main branches, abrupt diminution in vessel caliber in periphery of the hilum, peripheral pulmonary vessels extremely narrow



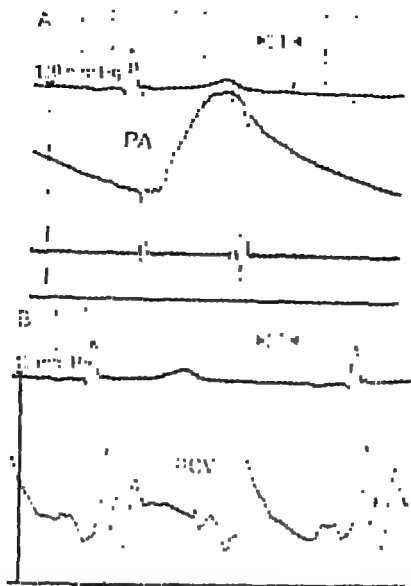

Fig. 723.—Primary pulmonary hypertension Boy, aged 11 (LO 430514) A, the pressure curve from the pulmonary artery shows a slow rise, as well as a slow descending limb. The incisura lies close to the summit of the curve. B, the PCV pressure is not raised. The shape is not that of a venous pulse curve, but exhibits uncharacteristic deflections.

ography with rapid injection into the right ventricle.

When peripheral resistance is high, the pressure curve from the pulmonary artery has a characteristic shape. The pressure rises slowly, so that the summit appears late. The incisura lies high on the descending limb, which declines slowly. The curve becomes more sinus-shaped (Fig 723, A).

The PCV pressure was not obtained in one case, but there were no signs of a valvular lesion in the left side of the heart,

and the left atrium was not found to be enlarged on roentgenologic examination. In the other cases the pressure was not raised, thus showing that the pulmonary hypertension was not due to lesions of the left side of the heart. The curve did not have the shape of a typical venous pulse curve, but exhibited uncharacteristic deflections (Fig 723, B). The PCA pressure could be recorded in one of our cases (Fig. 724). The curve did not resemble an arterial curve, but was greatly damped. This find-



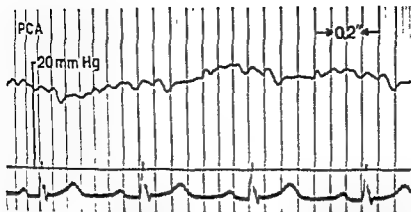

Fig. 724—PCA pressure curve in primary pulmonary hypertension. Girl, aged 16 (B.A. 17730). The curve does not have the typical appearance of an arterial pulse curve, but is damped (cf Fig 413, p 446).



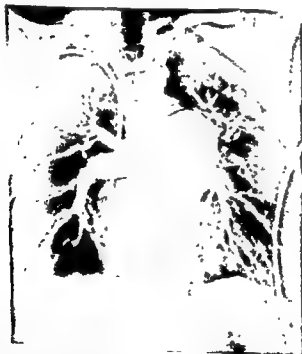

Fig. 725—Primary pulmonary hypertension. Boy, aged 11 (L.O. 430514). Hypertrophy of right ventricle, considerable dilatation of main trunk of pulmonary artery and its main branches abrupt diminution in vessel caliber in periphery of the hilum peripheral pulmonary vessels extremely narrow

ing is an indication of constrictive vascular changes between the PCV and the PCA position.

Werkö and Eliasch (696) made exercise tolerance tests in combination with cardiac catheterization in cases of primary pulmonary hypertension. They found a rise in pressure in the pulmonary artery, but an inappreciable increase in the cardiac output and unchanged cardiopulmonary blood volume, which indicated vasoconstriction. On blocking the stellate ganglion, they found the pulmonary resistance to be somewhat increased. Hexamethonium bromide was given for some time, but it had no effect on the symptoms. Dresdale *et al.* (209) found that both Priscoline and ganglionic block (with TEB) caused a fall in the pulmonary artery pressure. The effect was, however, brief and did not appear with oral administration.

### ANGIOCARDIOGRAPHY

Angiocardiographic examination with injection of the contrast medium into the right ventricle was performed in one of the cases. The ventricle was hypertrophied and showed increased trabeculation. The ventricular septum was intact, and the presence of a septal defect can be regarded as ruled out. Had it been present, it should have been visualized under the existing pressure conditions in the right ventricle.

There was definite dilatation of both the main trunk and the main branches of the pulmonary artery. Branching in the periphery of the hilum—corresponding to the transition into branches of the third order—was associated with an abrupt diminution in the caliber of the vessels (Fig. 725). The narrow peripheral vessels of the lungs had an otherwise normal appearance, and their outlines were regular.

## "Idiopathic" Dilatation of the Pulmonary Artery

IN THE presence of a left to right shunt, the main trunk of the pulmonary artery is dilated because of an abnormally large flow, and in pulmonary stenosis, to a great extent because of turbulence. Even in completely healthy individuals, the main trunk of this artery may be found to be strikingly wide. It should then be regarded as an extreme normal variant. The more thoroughly the patients are examined, the smaller will be the number of cases classified as "idiopathic" dilatation of the pulmonary artery. It is especially difficult to rule out mild pulmonary stenosis (282, 662). A pressure gradient of 10 to 15 mm Hg between the pulmonary artery and the right ventricle has often been noted (299, 373). A gradient of this order of magnitude under basic conditions should be considered pathologic. Normally, the rate of flow is not sufficiently high to produce a pressure of velocity of this order of magnitude (364).

Our series contains five cases in which the pulmonary artery was conspicuously wide although no other abnormal feature could be demonstrated.

WOMAN, AGED 21 YEARS (E S 301018).—A

in the right ventricle (17/2 mm Hg) and pulmonary artery (15/2 mm Hg).

GIRL, AGED 15 YEARS (G G 380213).—After scarlet fever at the age of 7 years, she had contracted acute nephritis; since then she had frequently had proteinuria in association with throat infections. She presented a number of



Fig. 726.—"Idiopathic" dilatation of the pulmonary artery. Girl, aged 15 (M V. 470521). Appearance of the heart is normal, apart from a distinct bulge in the border at the site of the main trunk of the pulmonary artery. Normal vascularity of lungs.

nervous symptoms and often complained of breathlessness on exertion. She was sent for a cardiologic examination because a wide "pulmonary arc" had been found on the roentgenogram. The cardiac findings were normal, as was the electrocardiogram. Cardiac catheter-

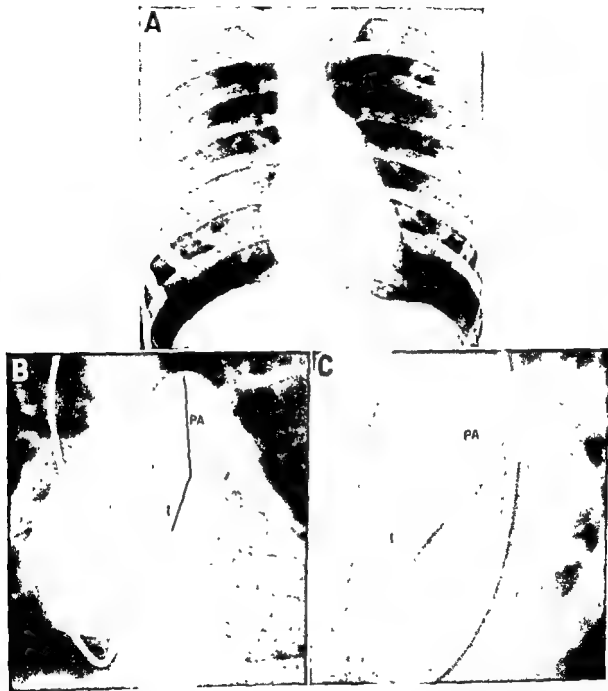

Fig. 727.—“Idiopathic” dilatation of the pulmonary artery. Girl, aged 15 (G.G. 380213). Bulge in the superior part of the left cardiac border is due wholly to the main trunk of the pulmonary artery. Its width lies within the normal range of variations. The main trunk possibly ascends somewhat farther to the left than usual. Otherwise, appearance of the heart is normal, as is vascularity of the lungs. I, infundibulum, PA, pulmonary artery.

ization disclosed no shunts, pressure in the right ventricle was 20/3 mm Hg and in the pulmonary artery 23/6 mm Hg. The blood pressure was 110/70 mm Hg in the arm and 145/80 mm Hg in the leg. Nothing abnormal was found in the urine.

BOY, AGED 18 YEARS (S.B. 340814)—A

murmur was detected when he was 11 years old, but he had never had cardiac symptoms or signs and was able to participate in strenuous sports. Examination revealed a short, faint systolic murmur; it was regarded as physiologic. A loud, early systolic sound was heard over the pulmonary area (417), and the sec-

and sound was split. The *electrocardiogram* was normal. *Cardiac catheterization* revealed no shunts. Pressure in the right ventricle was 22.2 mm Hg and in the pulmonary artery 17/4.

GIRL, AGED 8 YEARS (M.V. 470521).—On roentgenologic examination of the lungs made because of a respiratory tract infection, a wide pulmonary artery was found. She had never had cardiac symptoms or signs. The physical

of "idiopathic" pulmonary dilatation as a special entity, the criteria are essentially roentgenologic and are based on estimation of the pulmonary artery as dilated. The normal range of variations in its width are unknown; consequently, the estimation is made on somewhat arbitrary grounds.

All of our cases exhibited a pulmonary artery that was wider than the average (Figs 726 and 727), whereas the central and peripheral pulmonary vessels had the normal appearance. The pulsations over the pulmonary artery were not enlarged, a feature that has been stated by other authors to be typical (373). In the two cases in which *electrokymography* was performed, the tracings had a normal appearance. In none of the cases were the configuration and size of the heart abnormal.

11.9 mm Hg

GIRL, AGED 14 YEARS (R.M.B. 410309).—A murmur was heard on routine examination when she was 10 years old. She had never had any cardiac symptoms. Examination disclosed a very faint early-systolic murmur and an early systolic sound over the pulmonary area. The *electrocardiogram*

# ANGIOCARDIOGRAPHY

Angiocardiographic examination by injection of the contrast medium into the right ventricle in two of the cases revealed no abnormal conditions. The shape of the pulmonary artery was normal (Fig. 727), and its increased width was regarded as a normal variation.

## ROENTGENOLOGIC EXAMINATION

Particularly in childhood, a prominent pulmonary artery is a common isolated roentgenologic finding. It may be due to the position of the heart and need not imply that the artery is dilated. In a classification

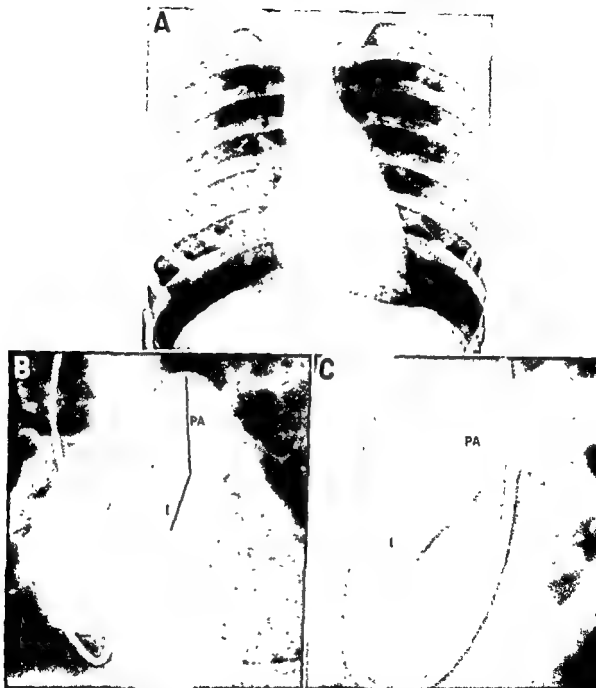

Fig. 727.—“Idiopathic” dilatation of the pulmonary artery. Girl, aged 15 (G G 380213). Bulge in the superior part of the left cardiac border is due wholly to the main trunk of the pulmonary artery. Its width lies within the normal range of variations. The main trunk possibly extends somewhat farther to the left than usual. Otherwise, appearance of the heart is normal, as is the vascularity of the lungs. I, infundibulum, PA, pulmonary artery.

ization disclosed no shunts, pressure in the right ventricle was 20/3 mm Hg and in the pulmonary artery 23/6 mm Hg. The blood pressure was 110/70 mm Hg in the arm and 145/80 mm Hg in the leg. Nothing abnormal was found in the urine.

Boy, aged 18 years (S B 340814).—A

murmur was detected when he was 5 years old, but he had never had cardiac symptoms or signs and was able to participate in strenuous sports. Examination revealed a short, faint systolic murmur, it was regarded as physiologic. A loud, early systolic sound was heard over the pulmonary area (417), and the sec-

- 17 ..
- clinical and hemodynamic study, *Am. Heart J* 54:182, 1957.
- 18 Arey, L. B.: *Developmental Anatomy* (6th ed., Philadelphia, W. B. Saunders Company, 1954).
- 19 Aron, D. and Cohen, O. ..
- 20 ..
- 21 Arvidsson, H.: Anomalous pulmonary vein arising from the inferior ..
- 22 ..
- 23 .. and Magidson, P.: Angiocardiography in mitral disease, *Acta radiol* 47:87, 1957.
- 24 Ash, R., Wolman, I., and Bromer, R.: Diagnosis of congenital cardiac defects in infancy. A study of 32 cases with necropsies, *Am J Dis Child* 58:8, 1939.
- 25 Assmann, H.: *Die klinische Röntgenagnostik der inneren Erkrankungen* (4th ed., Leipzig, Georg Thieme, 1928).
- 26 Astley, R., Oldham, J. S., and Parsons, C.: Congenital tricuspid atresia, *Brit Heart J* 15:267, 1953.
- 27 Astley, R., and Parsons, C.: Complete transposition of the great vessels, *Brit Heart J* 14:13, 1952.
- 28 Astrand, P. O. ..
- 29 Atkinson, W. J., Jr., Dean, J. L., Kennerdell, E. H., and Lambertsen, C. J.: A multiple anomaly of the human heart and pulmonary veins, *Anat Rec* 78:383, 1940.
- 30 Baffes, T. G., Johnson, F. R., Potts, W. J., and Gibson, S.: Anatomic variations in the tetralogy of Fallot, *Am Heart J* 46:657, 1953.
- 31 Bagger, M., et al.: On methods and complications in catheterization of heart and ..
- 32 ..
- 33 Bahn, R. C., Edwards, J. E., and DuShane, J. W.: Coarctation of the aorta as a cause of death in early infancy, *Pediatrics* 8:192, 1951.
- 34 Bailey, C. P.; Downing, D. F.; Geckler, G. D.; Likoff, W.; Goldberg, H.; Scott, J. C., and Jantzen, O.: Congenital interatrial communications: Clinical and surgical considerations with a description of a new surgical technic, atrio-septopexy, *Ann Int Med* 33:222, 1950.
- 35 ..
- 36 .. and Suzman, S.: Morbus caeruleus: A study of 50 cases after the Blalock-Taussig operation, *Brit Heart J* 11:170, 1949.
- 37 Baldwin, E. de F.; Moore, L. V., and Noble, R. P.: The demonstration of ventricular septal defect by means of right heart catheterization, *Am. Heart J* 32:152, 1946.
- 38 Barber, J. M., Magidson, O., and Wood, P.: Atrial septal defect. With special reference to the electrocardiogram, the pulmonary artery pressure and the second heart sound, *Brit Heart J* 12:277, 1950.
- 39 Barcroft, J.: *Researches on Prenatal Life* (Oxford, Basil Blackwell & Mott, Ltd., 1944).
- 40 Barger, J. D., Creasman, R. W., and Edwards, J. E.: Bilateral ductus arteriosus associated with interruption of the aortic arch, *Am J. Clin. Path.* 24:441, 1954.
- 41 Barratt-Boyes, B. G., and Wood, E. H.: The oxygen saturation of blood in the venae cavae, right-heart chambers and pulmonary vessels of healthy subjects, *J Lab & Clin Med* 50:93, 1957.
- 42 Barry, A., and Patten, B. M.: *The Structure of the Adult Heart*, in Gould, S. E. (ed.) *Pathology of the Heart*, (Springfield, Ill.: Charles C Thomas, Publisher, 1953).
- 43 Bauer, K.: Ein Fall von Verdoppelung der oberen Hohlvene und ein Fall von Einmündung des Sinus coronarius in den linken Vorhof, *Morph. Arbeiten* 6:221, 1896.
- 44 Bauersfeld, S. R., Adkins, P. C., and Kent, E. M.: Patent ductus arteriosus in infancy, *J. Thoracic Surg* 33:123, 1957.
- 45 Bayer, O.; Loogen, F., and Wolter, H. H.: *Der Herzkatheterismus bei angeborenen und erworbenen Herzfehlern* (Stuttgart, Georg Thieme, 1954).
- 46 Baylis, J. H., and Campbell, M.: An unusual cause for continuous murmur, *Guy's Hosp Rep* 101:174, 1952.
- 47 Becker, M. C., and Brill, R. M.: Complete transposition of the great vessels. Report



## BIBLIOGRAPHY

An extensive bibliography is to be found in the following 13 works:

- Bayer, O., Loogen, F., and Wolter, H. D.: *Der Herzkatheterismus bei angeborenen und erworbenen Herzfehlern* (Stuttgart: Georg Thieme, 1954).
- Brown, J. W.: *Congenital Heart Disease* (London: Staples Press, Ltd., 1950).
- Donzelot, E., and D'Allaines, F. (ed.): *Traité des cardiopathies congénitales* (Paris: Masson et Cie, 1954).
- Dotter, C. T., and Steinberg, I.: *Angiocardiography* (New York: Paul B. Hoeber, Inc., 1951).
- Götzsche, H.: *Congenital Heart Disease* (Copenhagen: M.D. Thesis, Univ. of Copenhagen, 1952).
- Gould, S. E. (ed.): *Pathology of the Heart* (Springfield, Ill.: Charles C Thomas, Publisher, 1953).

- Mannheimer, E.: *Morbus Caeruleus* (Basel: S Karger, 1949).
- Mannheimer, E.: Phonocardiography in Children, in Levine, S. Z. (ed.): *Advances in Pediatrics* (Chicago: Year Book Publishers, Inc., 1955), Vol. VII.
- Nadas, A. S.: *Pediatric Cardiology* (Philadelphia: W. B. Saunders Company, 1957).
- Roesler, H.: *Clinical Roentgenography of the Cardiovascular System* (Springfield, Ill.: Charles C Thomas, Publisher, 1946).
- Rossi, E.: *Herzkrankheiten im Säuglingsalter* (Stuttgart: Georg Thieme, 1954).
- Soulié, A.: *Cardiopathies congénitales* (Paris: L'Expansion scientifique française, 1952).
- Taussig, H.: *Congenital Malformations of the Heart* (New York: Commonwealth Fund, 1947).

## REFERENCES

1. Abbott, M. E.: Coarctation of the aorta of the adult type II. Statistical study and historical retrospect of 200 recorded cases with autopsy of stenosis or obliteration of the descending arch, *Am Heart J* 3 392 and 574, 1928.
2. Abrahams, D. G., and Wood, P. H.: Pulmonary stenosis with normal aortic root, *Brit. Heart J.* 13 519, 1951.
3. Abrams, H. L.: Radiological aspects of operable heart disease: II Retrograde brachial aortography, *Circulation* 14: 593, 1956.
4. Abrams, H. L., and Kaplan, H. S.: An-  
... ..
5. A. Diagnosis of complete transposition of the great vessels, *Radiology* 57 500, 1951.
6. Alcott, D. L., Sanfilippo, P., and Edwards, J. E.: Taussig-Bing complex associated with anomalous right subclavian artery arising proximal to coarctation of the aorta, *Pediatrics* 18 561, 1956.
7. Alexander, S. C., Figiel, E. J., and Class, R. N.: Congenital absence of the left pulmonary artery, *Am. Heart J* 50 465, 1955.
8. Allanby, K. D., and Campbell, M.: Congenital pulmonary stenosis with closed ventricular septum, *Guy's Hosp Rep* 98 18, 1949.
9. Allison, P. R., and Linden, M. V.: The bronchoscopic measurement of left auricular pressure, *Circulation* 7 669, 1953.
10. Anderson, R. C., and Adams, P.: Differentiation of associated cardiac defects in transposition of the great vessels, *Journal-Lancet* 75 60, 1955.
11. Anderson, R. C., Adams, P., and Varco, R. L.: Patent ductus arteriosus with reversal of flow. Clinical study of 10 children, *Pediatrics* 18 410, 1956.
12. Anderson, J. M., and Coles, H. M. T.: Patent ductus arteriosus with pulmonary hypertension. A review of 9 cases, including one with reversal of blood flow through the ductus, *Thorax* 10 338, 1955.
13. Anderson, R. C., Lillehei, C. W., and Lester, R. G.: Corrected transposition of the great vessels of the heart, *Pediatrics* 20 626, 1957.
14. Anderson, R. C., Obata, W., and Lillehei, C. W.: Truncus arteriosus. Clinical study of 14 cases, *Circulation* 16 586, 1957.
15. Andersson, T.: Electrokymographic studies in pulmonary stenosis and tetralogy of Fallot, *Acta radiol* 36 345, 1951.
16. Andersson, T.: Electrokymographic ex-

## REFERENCES

- M C. Ventricular septal defect: Clinical and hemodynamic patterns, *Am J. Med* 18 871, 1955
- 75 Blount, S. G.; Swan, H.; Censini, G., and McCord, M. C. Atrial septal defect: Clinical and physiologic response to complete closure in 11 patients, *Circulation* 9:801, 1954
- 76 Blumenthal, S.; Blanc, W., and Griffiths, S. P.: Complete anomalous pulmonary venous drainage in infancy, *Circulation* 14:913, 1956
- 77 Bonham-Carter, R. C. Personal communication.
- 78 Bonham-Carter, R. C., and Walker, C. H. M.: Continuous murmurs without patent ductus arteriosus, *Lancet* 268 272, 1955
- 79 Bonnet, L. M.: Sur la lésion due sténose congenitale de l'aorte dans la région de l'isthme, *Rev. méd.* 23-108, 255, 335, 418, 481, 1903
- 80 Boone, B., Ellinger, G., and Gillick, F.: Electrocardiography of the heart and great vessels, principles and application, *Ann Int. Med* 31:1030, 1949.
- 81 Born, G. V. R., Dawes, G. S., Mott, J. C., and Rennick, B. R.: The constriction of the ductus arteriosus caused by oxygen and by asphyxia in newborn lambs, *J. Physiol.* 132 304, 1956
- 82 Bower, B. D., Gerrard, J. W., D'Abreu, A., and Parsons, C. G.: Two cases of congenital mitral stenosis treated by valvotomy, *Arch. Dis. Childhood* 28:91, 1953
- 83 Bramwell, C.: Coarctation of the aorta II Clinical features, *Brit. Heart J* 9 100, 1947
- 84 Brandenburg, R. O., and Du Shane, J. W.: Clinical features of persistent common atrioventricular canal, *Proc. Staff Meet., Mayo Clin* 31 509, 1956
- 85 Brannon, E. S., Weens, H. S., and Warren, J. V.: Atrial septal defect: Study of hemodynamics by the technique of right heart catheterization, *Am J. M. Sc* 210-480, 1945
- 86 Braudo, J. L., Javett, S. N., Adler, D. I., and Kessel, I.: Isolated congenital mitral stenosis: Report of 2 cases with mitral valvotomy in one, *Circulation* 15 358, 1957
- 87 Braun, K., Milwidsky, H., Izak, G., and Schor, S.: Pulmonary hypertension in patent ductus arteriosus relieved by surgery, *Angiology* 11 329, 1954
- 88 Braverman, I. B., and Gibson, S.: The outlook for children with congenital aortic stenosis, *Am. Heart J* 53 487, 1957
- 89 Brecher, G. A., and Opdyke, H. F.: Effect of normal and abnormal respiration on hemodynamics of experimental interatrial septal defects, *Am. J. Physiol.* 162: 507, 1950.
- 90 Bredt, H.: Formdeutung und Entstehung des missgebildeten menschlichen Herzens: I-V, *Arch. path. Anat.* 296: 114, 1935
- 91 Bremer, J. L.: The earliest blood vessels in man, *Am. J. Anat.* 16:447, 1914
- 92 Brill, I. C., and Krygier, J. J.: Primary pulmonary vascular sclerosis, *Arch. Int. Med.* 68:560, 1941.
- 93 Britton, W. D., and Campbell, M.: Necropsies in some congenital diseases of the heart, mainly Fallot's tetralogy, *Brit. Heart J* 15:335, 1953
- 94 Broadbent, J. C., Wood, E. H., Burchell, H. B., and Parker, R. L.: Ebstein's malformation of the tricuspid valve: Report of 3 cases, *Proc. Staff., Meet. Mayo Clin*, 28 79, 1953
- 95 Brock, R.: Control mechanisms in the outflow tract of the right ventricle in health and disease, *Guy's Hosp. Rep* 104:356, 1955
- 96 Brock, R., and Fleming, P. R.: Aortic subvalvular stenosis: A report of 11 cases diagnosed during life, *Guy's Hosp. Rep.* 105:391, 1956
- 97 Brock, R.; Milstein, B. B., and Ross, D. N.: Percutaneous left ventricular puncture in the assessment of aortic stenosis, *Thorax* 11 163, 1956
- 98 Brodén, B.; Jonsson, G., and Katnell, J.: Thorakale Aorthographie in einem Fall von Isthmusstenose der Aorta mit Ursprung der Arteria subclavia dextra unterhalb der Stenose, *Cardiologia* 21:589, 1952
- 99 Brody, H.: Drainage of the pulmonary veins into the right side of the heart, *Arch. Path.* 33:221, 1942
- 100 Brofman, B. L., and Feil, H.: The diagnosis of congenital subaortic stenosis. Application of hemodynamic principles, *Circulation* 6:817, 1952
- 101 Broman, I.: *Normale und abnorme Entwicklung des Menschen* (Wiesbaden: J. F. Bergmann, 1911).
- 102 Broman, I.: *Grundriss der Entwicklungsgeschichte des Menschen* (Munich. J. F. Bergmann, 1921)
- 103 Brostoff, P., and Rodbard, S.: Hydrodynamics in ventricular septal defects, *Am. Heart J.* 51:325, 1956.
- 104 Brotmacher, L.: Haemodynamic effects of squatting during repose, *Brit. Heart J* 19:559, 1957.
- 105 Brotmacher, L.: Haemodynamic effects of squatting during recovery from exertion, *Brit. Heart J.* 19:567, 1957.

- of 3 cases and a review of the literature, Arch. Pediat. 65:249, 1948.
48. Becu, L. M.; Fontana, H. S.; Du Shane, J. W.; Kirklin, J. W.; Burchell, H. B., and Edwards, J. E.: Anatomic and pathologic studies in ventricular septal defect, Circulation 14:349, 1956.
  49. Becu, L. M.; Swan, H. J. C.; Du Shane, J. W., and Edwards, J. E.: Ebstein malformation of the left atrioventricular valve in corrected transposition of the great vessels with ventricular septal defect, Proc Staff Meet., Mayo Clin 30: 483, 1955.
  50. Becu, L. M.; Tauxe, W. N.; Du Shane, J. W., and Edwards, J. E.: A complex of congenital cardiac anomalies. Ventricular septal defect, biventricular origin of the pulmonary trunk, and subaortic stenosis, Am Heart J. 50 901, 1955
  51. Bedford, D. E.; Papp, C., and Parkinson, J.: Atrial septal defect, Brit. Heart J 3 37, 1941
  52. Bedford, D. E.; Sellors, T. H.; Somerville, W.; Belcher, J. R., and Besterman, E. M. M.: Atrial septal defect and its surgical treatment, Lancet 1 1255, 1957.
  53. Benard, H.; Pequignot, H.; Pestel, M., and Nata F.: Maladie d'Ebstein et sténose tricuspéidienne bien tolérée pendant 55 ans, chez une mère de 5 enfants, complication, cérébrale terminale, Bull Soc Méd Hôp Paris 70:858, 1954
  54. Bengtsson, E.: Studies on the Electrocardiogram and Working Capacity in Healthy Subjects and Cases with Certain Electrocardiographic Abnormalities During Acute Infectious Disease (Stockholm P. E. Norstedt & Soner, 1957)
  55. Benninghoff, A.; Herz, in Bolk, Goppert, Kallius, and Lubosch: Handbuch der vergleichenden Anatomie der Wirbeltiere (Wien, Urban & Schwarzenberg, 1933), VI
  56. Berthrong, M., and Cochran, T. H.: Pathological findings in 9 children with "primary" pulmonary hypertension, Bull Johns Hopkins Hosp. 97:69, 1955
  57. Bing, R. J.; Reber, W.; Sparks, J. E.; Bal-  
.....
  58. Bing, R. J.; Spencer, J. A., and Griswold, H. E.: Physiological studies in heart disease. VI Adaptations to anoxia in con-  
..... Bull
  59. ...., F  
.....  
heart disease: I Procedures, Bull. Johns Hopkins Hosp 80:107, 1947
  60. Bing, R. J.; Vandam, L. D., and Gray, F.  
.....
  - D.: Physiological studies in congenital heart disease: II. Results of preoperative studies in patients with tetralogy of Fallot, Bull. Johns Hopkins Hosp 80:121, 1947.
  61. Bing, R. J.; Vandam, L. D., and Gray, F. D.: Physiological studies in congenital heart disease: III Results obtained in five cases of Eisenmenger's complex, Bull. Johns Hopkins Hosp 80 323, 1947.
  62. Björck, G., and Crafoord, C.: Arteriovenous aneurysm on the pulmonary artery simulating patent ductus arteriosus Botalli, Thorax 2:65, 1947.
  63. Bjork, V. O.: Direct pressure measurement in the left atrium, the left ventricle and the aorta, Acta chir. scandinav. 107:466, 1954
  64. Björk, V. O.; Crafoord, C.; Jonsson, B.; Kjellberg, S. R., and Rudhe, U.: Atrial septal defects: A new surgical approach and diagnostic aspects, Acta chir scandinav. 107:499, 1954
  65. Bjork, V. O.; Kjellberg, S. R.; Malmstrom, G.; Nordenstrom, B., and Rudhe, U.: A cardiographic study of the mitral and aortic valves, Acta radiol., supp., to be published
  66. Bjork, V. O.; Kjellberg, S. R.; Malmstrom, G., and Rudhe, U.: Diagnosis of mitral insufficiency, Am Heart J., 49 719, 1955
  67. Bjork, V. O.; Malmstrom, G., and Uggla, L. G.: Left auricular pressure measurement in man, Ann Surg 138 718, 1953
  68. Blacket, R. B.; Sinclair-South, B. C.; Palmer, A. J.; Hallday, J. H., and Mladov, J. K.: Ebstein's disease: A report of 5 cases, Australasian Ann Med 1 26, 1952
  69. Blount, S. G., in Lam, C. R. (ed.) In-  
.....  
..... W. B  
..... 18
  70. Blount, S. G.; Balchum, O. J., and Gensini, G.: The persistent ostium primum atrial septal defect, Circulation 13 499, 1956
  71. Blount, S. G.; van Elk, J.; Balchum, O. J., and Swan, H.: Valvular pulmonary stenosis with intact ventricular septum. Clinical and physiologic response to open valvuloplasty, Circulation 15 814, 1957
  72. Blount, S. G.; McCord, M. C., and Gelb, I. J.: Ebstein's anomaly, Circulation 15 210, 1957
  73. Blount, S. G.; McCord, M. C.; Komesu, S., and Lanier, R.: Roentgen aspects of isolated valvular pulmonic stenosis, Radiology 62 337, 1954
  74. Blount, S. G.; Mueller, H., and McCord,

- M. C. Ventricular septal defect. Clinical and physiologic response to complete closure in 5 patients. *Circulation* 9 801, 1954.
75. McCord, M. C. Atrial septal defect: Clinical and physiologic response to complete closure in 5 patients. *Circulation* 9 801, 1954.
76. Blumenthal, S., Blanc, W., and Griffiths, S. P. Complete anomalous pulmonary venous drainage in infancy. *Circulation* 14 913, 1956.
77. Bonham-Carter, H. C. Personal communication.
78. Bonham-Carter, R. C., and Walker, C. H. M. Continuous murmurs without patent ductus arteriosus. *Lancet* 268:272, 1955.
79. Bonnet, L. M. Sur la lésion dite sténose congénitale de l'aorte dans la région de l'isthme. *Rev. méd.* 23 108, 255, 335, 418, 481, 1903.
80. Boone, H., Ellinger, G., and Gillick, F. *Fluorobaryum* . . .
81. . . . .
82. . . . .
83. Bramwell, C. Coarctation of the aorta. II. Clinical features. *Brit Heart J* 100, 1947.
84. Brandenburg, R. D., and Du Shane, J. W. Clinical features of persistent common atrioventricular canal. *Proc Staff Meet., Mayo Clin* 31 509, 1956.
85. Brannon, E. S., Weens, H. S., and Warren, J. V. Atrial septal defect. Study of hemodynamics by the technique of right heart catheterization. *Am. J. M. Sc.* 210 480 1945.
86. Braudo, J. L., Javett, S. N., Adler, D. I., and Kessel, J. Isolated congenital mitral stenosis. Report of 2 cases with mitral valvotomy in one. *Circulation* 15 358, 1957.
87. Braun, K., Milwidsky, H., Izak, G., and Schor, S. Pulmonary hypertension in patent ductus arteriosus relieved by surgery. *Angiology* 5 329, 1954.
88. Braverman, I. B., and Gibson, S. The outlook for children with congenital aortic stenosis. *Am Heart J* 53 487, 1957.
89. Brecher, G. A., and Opdyke, D. F. Effect of normal and abnormal respiration on hemodynamics of experimental interatrial septal defects. *Am. J. Physiol.* 162, 507, 1950.
90. Bredt, H. Formdeutung und Entstehung des missgebildeten menschlichen Herzens: I-V. *Arch. path. Anat.* 296: 174, 1935.
91. Bremer, J. L. The earliest blood vessels in man. *Am. J. Anat.* 16:447, 1914.
92. Brill, I. C., and Krygiel, J. J. Primary pulmonary vascular sclerosis. *Arch. Int. Med.* 68:560, 1941.
93. Brinton, W. D., and Campbell, M. Necropsies in some congenital diseases of the heart, mainly Fallot's tetralogy. *Brit. Heart J* 15 335, 1953.
94. Broadbent, J. C., Wood, E. H., Burchell, H. B., and Parker, H. L. Ebstein's malformation of the tricuspid valve: Report of 3 cases. *Proc Staff, Meet Mayo Clin.* 28 79, 1953.
95. Brock, R. Control mechanisms in the outflow tract of the right ventricle in health and disease. *Guy's Hosp Rep.* 104 350, 1955.
96. Brock, R., and Fleming, P. R. Aortic subvalvular stenosis. A report of 5 cases diagnosed during life. *Guy's Hosp Rep* 105:391, 1956.
97. Brock, R., Milstein, B. B., and Ross, D. N. Percutaneous left ventricular puncture in the assessment of aortic stenosis. *Thorax* 11 163, 1956.
98. Brodén, B., Jonsson, G., and Karnell, J. Thorakale Aorthographie in einem Fall von Isthmusstenose der Aorta mit Ursprung der Arteria subclavia dextra unterhalb der Stenose. *Cardiologia* 21 589, 1952.
99. Brody, H. Drainage of the pulmonary veins into the right side of the heart. *Arch. Path.* 33 221, 1942.
100. Brofman, B. L., and Fell, H. The diagnosis of congenital subaortic stenosis. Application of hemodynamic principles. *Circulation* 6 817, 1952.
101. Broman, I. Normale und abnorme Ent. . . . .
102. . . . .
103. Brostoff, P., and Rodbard, S. Hydrodynamics in ventricular septal defects. *Am Heart J* 51 325, 1956.
104. Brotmacher, L. Haemodynamic effects of squatting during repose. *Brit Heart J* 19 559, 1957.
105. Brotmacher, L. Haemodynamic effects of squatting during recovery from exertion. *Brit Heart J* 19 567, 1957.

106. Brown, A. J.: The development of the pulmonary vein in the domestic cat, *Anat. Rec.* 7:299, 1913.
107. Brown, J. W.: *Congenital Heart Disease* (London: Staples Press, Ltd., 1950).
108. Brown, J. W.; Heath, D.; Morris, T. L., and Whitaker, W.: Tricuspid atresia, *Brit. Heart J.* 18:499, 1956.
109. Brown, J. W.; Heath, D., and Whitaker, W.: Cardioaortic fistula, a case diagnosed in life and treated surgically, *Circulation* 12:819, 1955.
110. Brown, J. W.; Heath, D., and Whitaker, W.: Ebstein's disease, *Am. J. Med.* 20:322, 1956.
111. Bruce, R. A., and Hagen, J. M. V.: Anomaly of total pulmonary venous connection, *Am Heart J.* 47:785, 1954.
112. Bruce, R. A.; Merendino, K. A.; Pamphush, J. J.; Bergy, G. G., and Brock, L. L.: Functional evaluation of mitral valvulotomy: Superiority of the treadmill exercise tolerance test to clinical and resting hemodynamic evaluations in selecting patients, *Am. J. Med.* 20:745, 1956.
113. Bruce, R. A., and Rodgers, D. L.: Quantitative effects of medical and surgical treatment of mitral stenosis on exercise tolerance, *Am J. Med.* 15:35, 1953.
114. Bruwer, A.: Roentgenologic findings in anomalous pulmonary venous connection, *Proc Staff Meet., Mayo Clin* 28:480, 1953.
115. Bruwer, A.: Roentgenologic findings in total anomalous pulmonary venous connection, *Proc Staff Meet., Mayo Clin* 31:171, 1956.
116. Bruwer, A. J.: Posteroanterior chest roentgenogram in two types of anomalous pulmonary venous connection, *J. Thoracic Surg* 32:119, 1956.
117. Bruwer, A., and Pugh, D. G.: A neglected roentgenologic sign of coarctation of the aorta, *Proc Staff Meet., Mayo Clin* 27:377, 1952.
118. Buchs, S.: Das Klinische Bild der Isthmusstenose der Aorta in den ersten Lebensmonaten, *Ann Paediat* 175:102, 1950.
119. Buhlmann, A., and Kalin, R.: Einmündung der unteren Hohlvene in der linken Vorhof, *Schweiz Med Wchnschr* 85:1172, 1955.
120. Burch, G.: *A Primer of Venous Pressure* (Philadelphia: Lea & Febiger, 1950).
121. Burchell, H. B.: Total anomalous pulmonary venous drainage. Clinical and physiologic patterns, *Proc. Staff Meet., Mayo Clin* 31:161, 1956.
122. Burchell, H. B.; Swan, H. J. C., and Wood, E. H.: Demonstration of differential effects on pulmonary and systemic arterial pressure by variation in oxygen content of inspired air in patient with patent ductus arteriosus and pulmonary hypertension, *Circulation* 8:681, 1953.
123. Burford, T., and Carson, M. S.: Visualization of aorta and its branches by retroarterial Diadrast injection, *J. Pediat.* 33:675, 1948.
124. Butler, E. G.: The relative role played by the embryonic veins in the development of the mammalian vena cava posterior, *Am. J. Anat* 39:267, 1927.
125. Butler, H.: Some derivatives of the foregut venous plexus of the albino rat, with reference to man, *J. Anat.* 86:95, 1952.
126. Cabrera, E., and Monroy, R. J.: Systolic and diastolic loading of the heart: II. Electrocardiographic data, *Am Heart J.* 43:669, 1952.
127. Calazel, P.; Gerard, R.; Daley, R.; Draper, A.; Foster, J., and Bing, R. J.: Physiological studies in congenital heart disease: XI. A comparison of the right and left auricular, capillary and pulmonary artery pressures in patients with auricular septal defect, *Bull Johns Hopkins Hosp.* 88:20, 1951.
128. Callahan, J. A.; Brandenburg, R. O., and Swan, H. J. C.: Pulmonary stenosis and interatrial communication with cyanosis. Hemodynamic and clinical study of 10 patients, *Am J Med.* 19:189, 1955.
129. Calodney, M. M., and Carson, M. J.: Coarctation of the aorta in early infancy, *Pediatrics* 37:46, 1950.
130. Campbell, J. A.; Bing, R. J.; Handelsman, J. C.; Griswold, H. E., and Hammond, M.: Physiological studies in congenital heart disease: VIII. The physiological findings in 2 patients with complete transposition of the great vessels, *Bull Johns Hopkins Hosp* 84:269, 1949.
131. Campbell, M.: Visible pulsation in relation to blood flow and pressure in the pulmonary artery, *Brit Heart J* 13:438, 1951.
132. Campbell, M.: Simple pulmonary stenosis. Pulmonary valvular stenosis with a closed ventricular septum, *Brit Heart J.* 16:273, 1954.
133. Campbell, M.: Patent ductus arteriosus. Some notes on prognosis and on pulmonary hypertension, *Brit Heart J* 17:511, 1955.
134. Campbell, M., and Baylis, J. H.: The course and prognosis of coarctation of the aorta, *Brit Heart J* 18:475, 1956.
135. Campbell, M., and Deuchar, D. C.: The left-sided superior vena cava, *Brit Heart J* 16:423, 1954.

## REFERENCES

- 136 Campbell, M., and Hills, T. H.: Angiocardiography in cyanotic congenital heart disease, *Brit Heart J.* 12:65, 1950.
- 137 Campbell, M., and Kauntze, R.: Congenital aortic valvular stenosis, *Brit. Heart J.* 13:179, 1953.
- 138 Campbell, M., and Missen, G. A. K.: Endocardial cushion defects: Common atrio-ventricular canal and ostium primum, *Brit. Heart J.* 19:403, 1957.
- 139 Campbell, M.; Neill, C., and Suzman, S.: The prognosis of atrial septal defect, *Brit. M. J.* 5032.1375, 1957.
- 140 Campbell, M., and Thorne, M. G.: Congenital heart block, *Brit Heart J.* 18:90, 1956.
- 141 Campeau, L. A., Ruble, P. E., and Cooksey, W. B.: Congenital absence of the pulmonary valve, *Circulation* 15:397, 1957.
- 142 Cardell, B. S.: Corrected transposition of the great vessels, *Brit. Heart J.* 18:186, 1956.
- 143 Carlgren, L. E., and Eek, S.: in Mannheimier (465).
- 144 Carlsten, A.; Holmgren, A.; Linroth, K., Sjostrand, T., and Strom, G.: Relationship between low values of alveolar carbon monoxide concentration and carboxyhemoglobin percentage in human blood, *Acta physiol scandinav.* 31:62, 1954.
- 145 Caro, C., Lermenda, V. C., and Lyons, H. A.: Aortic origin of the right pulmonary artery, *Brit Heart J.* 19:345, 1957.
- 146 Carson, M. J., Burford, T. H.; Scott, W. G., and Goodfriend, J.: Diagnosis of pulmonary stenosis by angiocardiography, *J. Pediatr.* 33:525, 1948.
- 147 Castellanos, A.: Las anomalias de las venas cavas, sus tipos anatomicos, su diagnostico radiologico, *Arch med inf.* 20:191, 1951.
- 148 Castellanos, A., and Pereiras, R.: Retrograde or counter-current aortography, *Am. J. Roentgenol.* 63:559, 1950.
- 149 Castellanos, A., Pereiras, R., and Cazafias, D.: Diagnosis of coarctation of aorta by means of retrograde aortography, *Arch med inf.* 11, 1942, No 1.
- 150 Castellanos, A. ....
- 151 Chapman, D. W., Abbott, J. P., and Latson, J.: Primary pulmonary hypertension: Review of literature and results of cardiac catheterization in 10 patients, *Circulation* 15:35, 1957.
- 152 Chapman, C. D., and Fraser, R.: Clinical and hemodynamic features of uncomplicated interatrial defect in adults, *Am. Heart J.* 46:352, 1953.
- 153 Chavez, I., Dorbecker, N., and Celis, A.: Direct intracardiac angiocardiography: Its diagnostic value, *Am. Heart J.* 33:560, 1947.
- 154 Christie, A.: Normal closing time of the foramen ovale and the ductus arteriosus, *Am J Dis Child.* 40:323, 1930.
- 155 Conant, J., and Kurland, L.: Pulmonary tuberculosis associated with anomalous common left pulmonary vein entering the left innominate vein, *J. Thoracic Surg.* 16:422, 1947.
- 156 Cooley, R. N.; Bahnsen, H. T., and Hanlon, C. R.: Angiocardiography in congenital heart disease of cyanotic type, *Am. J. Surg.* 1949.
- 157 Cooley, J. C., and Kirklin, J. W.: The surgical treatment of persistent common atrioventricular canal: Report of 12 cases, *Proc. Staff Meet., Mayo Clin.* 31:523, 1956.
- 158 Cooley, R. N., and Sloan, R. D.: Angiocardiography, 1949.
159. ....
160. ....
161. ....
161. Coulshed, N., and Little, T. R.: Atrial septal defect in the aged, *Brit. M. J.* 5010:76, 1957.
- 162 Courmand, A.: Some aspects of the pulmonary circulation in normal man and in chronic cardiopulmonary diseases, *Circulation* 2:641, 1950.
163. Courmand, A.; Baldwin, J. S., and Himmelstein, A.: *Cardiac Catheterization in Congenital Heart Disease* (New York: Commonwealth Fund, 1949).
- 164 Courmand, A.; Bing, R. J.; Dexter, L.; Dotter, C. T.; Katz, L. N.; Warren, J. V., and Wood, E. H.: Report of Committee on Cardiac Catheterization and Angiocardiography of the American Heart Association, *Circulation* 7:769, 1953.
165. Courmand, A.; Motley, H. L.; Himmelstein, A.; Dresdale, D., and Baldwin, J. S.: Recording of blood pressure from the left auricle and the pulmonary veins in human subjects with interauricular septal defects, *Am. J. Physiol.* 150:267, 1947.

166. Cournaud, A., and Ranges, H. A.: Catheterization of right auricle in man. *Proc. Soc. Exper. Biol. & Med.* 46:452, 1941.
167. Crafoord, C.; Mannheimer, E., and Wiklund, T.: The diagnosis and treatment of patent ductus arteriosus (Botalli) in connection with 20 operated cases, *Acta chir. scandinav.* 91:97, 1944.
168. Cregg, H. A.; Smith, P. W.; Wilson, C. W., and Bull, J. W.: Cardioangiography, *Radiology* 65:368, 1955.
169. Cucci, C. E., and Warren, J. E.: The Ebstein's anomaly: Report of a case (with atypical right bundle branch block) diagnosed during life, and review of the literature, *Acta cardiol.* 11:539, 1956.
170. Currens, J. H.; Kinney, T. D., and White, P. D.: Pulmonary stenosis with intact interventricular septum: Report of 11 cases, *Am. Heart J.* 30:491, 1945.
171. Curtin, J. Q.: Congenital cardiac anomaly: Persistent common atrioventricular ostium, *Am Heart J.* 44:884, 1952.
172. Cutler, J. G.; Nadas, A. S.; Goodale, W. T.; Hickler, R. B., and Rudolph, A. M.: Pulmonary arterial hypertension with markedly increased pulmonary resistance: The pulmonary vascular obstruction syndrome, *Am. J. Med.* 17:485, 1954.
173. Dack, S., and Paley, D. H.: The ventricular electrokymogram, *Am J Med.* 12:331, 1952.
174. Dack, S., and Paley, D. H.: Great vessel and auricular electrokymograms, *Am. J. Med.* 12:447, 1952.
175. Dammann, J. F.; Berthrong, M., and Bing, R. J.: A presentation of the syndrome of patency of the ductus arteriosus with pulmonary hypertension and shunting of blood flow from pulmonary artery to aorta, *Bull. Johns Hopkins Hosp.* 92:128, 1953.
176. Dammann, J. F., and Ferencz, C.: The significance of the pulmonary vascular bed in congenital heart disease, *Am Heart J.* 52:210, 1956.
177. Dammann, J. F., and Sell, C. G. R.: Patent ductus arteriosus in the absence of a continuous murmur, *Circulation* 6:110, 1952.
178. Darling, R. C.; Rothney, W. B., and Craig, J. M.: Total pulmonary venous drainage into the right side of the heart, *Lab Invest* 14:45, 1957.
179. Davies, L. G.; Goodwin, J. F.; Steiner, R. E., and van Leuven, B. D.: The clinical and radiological assessment of the pulmonary arterial pressure in mitral stenosis, *Brit Heart J.* 15:393, 1953.
180. Davis, C., Jr.; Dillon, R.; Fell, E. H., and Gasul, B. M.: Anomalous coronary artery simulating patent ductus arteriosus, *J.A.M.A.* 160:1047, 1956.
181. Davis, C. L.: Development of the human heart from its first appearance to the stage found in embryos of 20 paired somites, *Carnegie Contrib. Embryol.* 19:245, 1927.
182. Davis, F., and MacConaill, M. A.: Cor biloculare, with a note on the development of the pulmonary veins, *J. Anat.* 71:437, 1936-1937.
183. Dawes, G. S.; Mott, J. C.; Widdicombe, J. G., and Wyatt, D. G.: Changes in the lungs of the new-born lamb, *J. Physiol.* 121:141, 1953.
184. Dekker, M. A.; Dankmeijer, J., and Snellen, H. A.: De hypoplastische hartkamer, *Nederl. tijdschr. geneesk.* 99:3391, 1955.
185. De la Cruz, M. V., and da Rocha, J. P.: An ontogenetic theory for the explanation of congenital malformations involving the truncus and conus, *Am Heart J.* 51:782, 1956.
186. Denolin, H.; Hanson, J., and Lequime, J.: Etude hemodynamique de la communication inter-auriculaire, *Acta cardiol.* 11:12, 1956.
187. Dexter, L.: Atrial septal defect, *Brit Heart J.* 18:209, 1956.
188. Dexter, L.; Haynes, F. W.; Burwell, C. S.; Eppinger, E. C.; Sosman, M. C., and Evans, J. M.: Case I. Atrial septal defect and pulmonary hypertension, *Invest.* 26:541, 1947.
189. Dexter, L.; Haynes, F. W.; Burwell, C. S.; Eppinger, E. C.; Sosman, M. C., and Evans, J. M.: Studies of congenital heart disease III Venous catheterization as a diagnostic aid in patent ductus arteriosus, tetralogy of Fallot, ventricular septal defect and auricular septal defect, *J. Clin. Invest.* 26:561, 1947.
190. Dexter, L.; Whittenberger, J. L.; Haynes, F. W.; Goodale, W. T.; Gorlin, R., and Sawyer, C. G.: Effect of exercise on circulatory dynamics of normal individuals, *J. Appl. Physiol.* 3:439, 1951.
191. Didon, H.: Über Missbildungen des rechten Vorhofes, seiner Venen sowie der Lungenvenen, *Arch. path. Anat.* 309:1, 1942.
192. Dighiero, J.; Fiandra, O.; Barcia, A.; Cortés, H., and Stanham, J.: Multiple pulmonary stenoses with pulmonary hypertension. Report of a case, *Acta radiol.* 48:439, 1957.
193. Di Guglielmo, L., and Guttadauro, M.: A roentgenologic study of the coronary

- arteries in the living, *Acta radiol*, supp 97, 1952.
- 194 Di Guglielmo, L., and Guttadauro, M.: Anatomic variations in the coronary arteries, *Acta radiol* 41:393, 1954.
  - 195 Di Guglielmo, L., and Guttadauro, M.: Unusual coronary branch in a case of coarctation, *Acta radiol* 42:141, 1954.
  - 196 Disenhouse, R. B., Anderson, R. C., Adams, P., Novick, R., Jorgens, J., and Levin, B.: Atrial septal defect in infants and children, *J. Pediatr* 44:269, 1954.
  - 197 Doerr, W.: Zwei weitere Fälle von Herzmisbildungen. Ein Beitrag zu Spitzers phylogenetischer Theorie *Arch path Anat*, 301:668, 1938.
  - 198 Doerr, W.: Die formale Entstehung der wichtigsten Missbildungen des arteriellen Herzens, *Beitr path Anat* 115:1, 1955.
  - 199 Donald, K. W., Bishop, J. M., Cummings, G., and Wade, O. L.: The effect of exercise on the cardiac output and circulatory dynamics of normal subjects, *Clin Sc* 14:37, 1955.
  - 200 Donoso, E., Braunwald, E., Jick, S., and Graham, A.: Congenital heart block, *Am J Med* 20:869, 1956.
  - 201 Donovan, M. S., Neuhauser, E., and Sosman, M. C.: The roentgen signs of patent ductus arteriosus, *Am J Roentgenol* 50:302, 1953.
  - 202 Donzelot, E., and D'Allaines, F. (ed.): *Traite des cardiopathies congénitales* (Paris: Masson & Cie, 1954).
  - 203 Dotter, C. T., Hardisty, N. M., and Steinberg, I.: Anomalous right pulmonary vein entering the inferior vena cava. Two cases diagnosed during life by angiocardiology and cardiac catheterization, *Am J M Sc* 218:31, 1949.
  - 204 Dotter, C. T., and Steinberg, I.: *Angiocardiography* (New York: Paul B Hoeber Inc 1951).
  - 205 Dow, J. W., and Dexter, L.: Circulatory dynamics in atrial septal defect, *J Clin Invest* 29:809, 1950.
  - 206 Dow, J. W., Levine, H. D., Elkan, M., Haynes, F. W., Hellems, H. K., Whittenberger, J. W., Ferris, G. B., Goodale, W. T., Harvey, W. P., Eppinger, E. C., and Dexter, L.: Studies of congenital heart disease. IV. Uncomplicated pulmonary stenosis, *Circulation* 1:267, 1950.
  - 207 Downing, D. F.: Congenital aortic stenosis. Clinical aspects and surgical treatment, *Circulation* 14:188, 1956.
  - 208 Dresdale, D. T., Lichtom, R. J., and Schultz, M.: Recent studies in primary pulmonary hypertension including pharmacodynamic observations on pulmonary vascular resistance, *Bull. New York Acad Med*, 30:195, 1954.
  - 209 Dresdale, D. T., Schultz, R., and Lichtom, R. J.: Primary pulmonary hypertension: Clinical and hemodynamic study, *Am. J. Med* 11:686, 1951.
  - 210 Drueppel, L. G.: Complete pulmonary venous drainage into the portal vein with multiple congenital anomalies, *Am Heart J* 53:790, 1957.
  - 211 Durbin, I. N., Holfinshead, W. H., and Durham, N. C.: Congenitally insufficient tricuspid valve accompanied by an anomalous septum in the right atrium, *Arch. Path.* 38:225, 1944.
  - 212 Du Shane, J. W.: Total anomalous pulmonary venous connection: Clinical aspects, *Proc. Staff Meet., Mayo Clin.* 31:167, 1956.
  - 213 Dussailant, C., Alessandri, H., and Lepe, A.: Applications cliniques de la méthode électrokymographique, *Acta cardiol.* 7:474, 1952.
  - 214 Edwards, J. E.: Stenosis of Ostium Infundibuli, in Gould, S. E. (ed.): *Pathology of the Heart* (Springfield, Ill.: Charles C Thomas, Publisher, 1953).
  - 215 Edwards, J. E.: Pathologic and developmental considerations in anomalous pulmonary venous connection, *Proc Staff Meet. May 1956*.
  - 216 Edwards, J. E.: *Pathologic and developmental considerations in anomalous pulmonary venous connection*, *Proc Staff Meet. May 1956*.
  - 217 Edwards, J. E.: *Pathologic and developmental considerations in anomalous pulmonary venous connection*, *Proc Staff Meet. May 1956*.
  - 218 Edwards, J. E.: *Pathologic and developmental considerations in anomalous pulmonary venous connection*, *Proc Staff Meet. May 1956*.
  - 219 Edwards, J. E.: *Pathologic and developmental considerations in anomalous pulmonary venous connection*, *Proc Staff Meet. May 1956*.
  - 220 Edwards, J. E.: *Pathologic and developmental considerations in anomalous pulmonary venous connection*, *Proc Staff Meet. May 1956*.
  - 221 Edwards, J. E.: *Pathologic and developmental considerations in anomalous pulmonary venous connection*, *Proc Staff Meet. May 1956*.
  - 222 Edwards, J. E.: *Pathologic and developmental considerations in anomalous pulmonary venous connection*, *Proc Staff Meet. May 1956*.



- Anomalies of the Heart and Great Vessels* (Springfield, Ill.: Charles C Thomas, Publisher, 1954).
223. Edwards, J. E., and DuShane, J. W.: Thoracic venous anomalies: I. Vascular connection of the left atrium and the left innominate vein (levoatria-cardinal vein) associated with mitral atresia and premature closure of the foramen ovale (case 1). II. Pulmonary veins draining wholly into ductus venosus (case 2), *Arch Path.* 49:517, 1950.
  224. Edwards, J. E.; DuShane, J. W.; Alcott, D. L., and Burchell, H. B.: Thoracic venous anomalies: III. Atresia of the common pulmonary vein, the pulmonary veins draining wholly into the superior vena cava (case 3); IV. Stenosis of the common pulmonary vein (cor triatriatum) (case 4), *A.M.A., Arch. Path.* 51: 446, 1951.
  225. Edwards, J. E., and Helmholtz, H. F.: A classification of total anomalous pulmonary venous connection based on developmental considerations, *Proc Staff Meet., Mayo Clin* 31:151, 1956.
  226. Eck, S.: Roentgenologic Examination, in *Mannheimer* (465).
  227. Einthoven, W., and Geluk, M. A.: Die Registrierung der Herztöne, *Arch ges Physiol* 57:617, 1894.
  228. Ekstrom, G.: The surgical treatment of patent ductus arteriosus. A clinical study of 290 cases, *Acta chir scandinav.*, supp 169, 1952.
  229. Ekstrom, G., and Sandblom, P.: Double aortic arch, *Acta chir. scandinav.* 102. 183, 1951.
  230. Eldridge, F. L., and Hultgren, H. N.: The physiologic closure of the ductus arteriosus in the newborn infant, *J. Clin. Invest* 34:987, 1955.
  231. Eldridge, F., Selzer, A., and Hultgren, H.: Stenosis of a branch of the pulmonary artery: An additional cause of continuous murmurs over the chest, *Circulation* 15 865, 1957.
  232. Eliasch, H.; Eriksson, K., and Werko, L.: Patent ductus arteriosus in the adult, *Acta med scandinav.* 155:135, 1956.
  233. Ellis, F. H., Kirklin, J. W., Callahan, J. H., and Wood, E. H.: Patent ductus arteriosus with pulmonary hypertension, *J. Thoracic Surg.* 31 288, 1956.
  234. Ellison, R. G.; Brown, W. J., Hague, E. E., and Hamilton, W. F.: Physiologic observation in experimental pulmonary insufficiency, *J. Thoracic Surg.* 30 633, 1955.
  235. Elster, S. K.: Congenital atresia of pulmonary and tricuspid valves, *Am J. Dis. Child.* 79:692, 1950.
  236. Emanuel, R. W., and Pattinson, J. N.: Absence of the left pulmonary artery in Fallot's tetralogy, *Brit. Heart J.* 18:289, 1956.
  237. Engle, M. A.: Ventricular septal defect in infancy, *Pediatrics* 14. 16, 1954.
  238. Engle, M. A.; Payne, T. P. B.; Bruuns, C., and Taussig, H. B.: Ebstein's anomaly of the tricuspid valve: Report of 3 cases and analysis of clinical syndrome, *Circulation* 1. 1246, 1950.
  239. Engström, B., Kjellberg, S. R.; Persson, L., and Rudhe, U.: Some aspects of the use of electrokymography in cardiac investigations, *Acta radiol* 31:435, 1949.
  240. Eppinger, E. C., and Burwell, C. S.: The mechanical effects of patent ductus arteriosus on the heart, *J. A.M.A.* 115-1262, 1940.
  241. Ernstenc, A. C., and Robins, S. A.: The roentgenographic diagnosis of stenosis of the descending arch (coarctation) of the aorta, *Am J. Roentgenol* 25 243, 1931.
  242. Esclavissat, M. Puech, P., and Limon-Lason, R.: La téralogie de Fallot avec communication interauriculaire Étude de 3 cas, *Arch mal coeur* 46 1107, 1953.
  243. Eternod, A.: Premiers stades de la circulation sanguine dans l'oeuf et l'embryon humain, *Verhandl Schweiz naturf. Ges* 6.624, 1898.
  244. Evans, H. M.: On the development of the aortae, cardinal and umbilical veins and other blood-vessels of vertebrate embryos from capillaries, *Anat Rec.* 3 498, 1909.
  245. Evans, W., Short, D. W., and Bedford, D. E.: Solitary pulmonary hypertension, *Brit Heart J* 19 93, 1957.
  246. Faber, V.: Fall von Cor triatrium, *Centralbl allg Path. u. path. Anat* 61 225, 1934.
  247. Facquet, J., Lemoine, J. M., Alhomme, P., and Lefebvre, J.: La mesure de la pression auriculaire gauche par voie trans-bronchique, *Arch mal coeur* 8 741, 1952.
  248. Falholt, W., and Thomson, G.: Congenital aneurysm of the right sinus of Valsalva, diagnosed by aortography, *Circulation* 8.549, 1953.
  249. Fedorow, V.: Über die Entwicklung der Lungenvene, *Anat Hefte* 40 529, 1910.
  250. Ferencz, C.: Atrio-ventricular defect of membranous septum Left ventricular-right atrial communication with malformed mitral valve simulating aortic stenosis, report of a case, *Bull Johns Hopkins Hosp* 100 209, 1957.

251. Ferencz, C., Johnson, A. L., and Wiglesworth, F. W.: Congenital mitral stenosis, *Circulation* 9:161, 1954
252. Figley, M. M.: Accessory roentgen signs of coarctation of the aorta, *Radiology* 62:671, 1954
253. Figley, M. M.: Personal communication.
254. Figley, M. M., Nordenström, B., Stern, A., and G. . . . .
255. . . . .  
shes of the pulmonary vessels and their clinical significance, *Surgery* 29:604, 1951
256. Fitzgerald Peel, A. A., Blum, K., Kelley, J. C. C., and Semple, T.: Anomalous pulmonary and systemic venous drainage, *Thorax* 11:119, 1956.
257. Flehmig, R.-W., and Pries, H.: Ein Beitrag zur Differentialdiagnose der Dextrokardie, *Ztschr. Kreislaufforsch.* 45:272, 1956.
258. Fleischner, F.: Occurrence and diagnosis of dilatation of the aorta distal to the area of coarctation, *Am J Roentgenol* 61:199, 1949
259. Flynn, J. E., Siebens, A. A., and Williams, S. F.: Congenital absence of a main branch of the pulmonary artery, *Am J M Sc* 228:673, 1954
260. Fowler, N. O., Westcott, R. N., and Scott, R. C.: Normal pressure in the right heart and pulmonary artery, *Am Heart J* 46:264, 1953
261. Frazer, J. E.: The formation of the pars membranacea septi, *J Anat & Physiol* 51:19, 1916
262. Fredzell, G., Lind, J., Ohlson, E., and Wegelius, C.: Direct roentgenography in two planes simultaneously at 0.08 second intervals, *Am J Roentgenol* 63:548, 1950
263. Freedman, M. E., Schnader, G. L., Brostoff, P., Kimmelblot, S., and Katz, L.: Effects of training on response of cardiac output to muscular exercise in athletes, *J. Appl. Physiol* 8:37, 1955
264. Friedlich, A., Bing, R. J., and Blount, S. G.: Physiological studies in congenital heart disease IX: Circulatory dynamics in the anomalies of venous return to the heart including pulmonary arteriovenous fistula, *Bull Johns Hopkins Hosp.* 86:20, 1950
265. Friedman, S., and Ash, R.: Persistent common atrioventricular canal, *A M A Am J Dis Child* 93:619, 1957
266. Friedman, S., Murphy, L., and Ash, R.: Congenital mitral atresia with hypoplastic nonfunctioning left heart, *A M A Am J Dis Child* 90:176, 1955
267. Gardner, D. L., and Cole, L.: Long survival with inferior vena cava draining into left atrium, *Brit. Heart J.* 27:93, 1955
268. Gardner, F., and Oram, S.: Persistent left superior vena cava draining the pulmonary veins, *Brit. Heart J.* 15:305, 1953.
269. Gasul, B. M.; Dillon, R. F.; Vrla, V., and Hail, G.: Ventricular septal defects: Their natural transformation into those with infundibular stenosis or into the . . . . .
270. . . . .  
*Value of Venous Angiocardiography in the Diagnosis of the Cyanotic Types of Congenital Malformations of the Heart* (Springfield, Ill.: Charles C Thomas, Publisher, 1957).
271. Gasul, B. M.; Richmond, T. B., and Krakower, C. A.: A case of tetralogy of Fallot with a patent foramen ovale (pentalogy) showing a marked left ventricular hypertrophy and left axis deviation, *J. Pediat.* 35:413, 1949
272. Gasul, B. M., Weiss, H.; Fell, E. H., Dillon, R. F.; Fisher, D. L., and Marienfeld, C. J.: Angiocardiography in congenital heart disease correlated with clinical and autopsy findings, *A M A Am J Dis Child* 85:404, 1953
273. Geddes, A. C.: Abnormal superior vena cava, *Anat. Anz.* 41:449, 1912.
274. Geraci, J. E., and Kirklin, J. W.: Transplantation of left anomalous pulmonary vein to left atrium: Report of case, *Proc. Staff. Meet., Mayo Clin.* 28:472, 1953
275. Gerritsen, J. W.: *Fonocardiografische Beelden voor de diagnostiek van enige aangeboren en verworven hartgebeften*. Thesis (Groningen: Boekdrukkerij Voorheen Gebroeders Housema, 1957).
276. Gibson, G. A.: Persistence of the arterial duct and its diagnosis, *Edinburgh M. J.* 8:1, 1900
277. Gibson, S.: The clinical significance of heart murmurs in children, *M. Clin. North America* 30:35, 1946.
278. Gibson, S., White, H.; Johnson, F., and Potts, W. J.: Congenital pulmonary stenosis with intact ventricular septum, *A M A Am J Dis Child* 87:26, 1954.
279. Glaboff, J. J., Gohmann, J. T., and Little, J. A.: Atresia of the pulmonary artery with intact interventricular septum, *J. Pediat.* 37:396, 1950
280. Gladmkoff, H.: The roentgenologic picture of coarctation of the aorta and its anatomical basis, *Acta radiol.* 27:8, 1946
281. . . . .

- Anomalies of the Heart and Great Vessels* (Springfield, Ill.: Charles C Thomas, Publisher, 1954).
223. Edwards, J. E., and DuShane, J. W.: Thoracic venous anomalies. I. Vascular connection of the left atrium and the left innominate vein (levoatria-cardinal vein) associated with mitral atresia and premature closure of the foramen ovale (case 1), II. Pulmonary veins draining wholly into ductus venosus (case 2), Arch. Path. 49:517, 1950.
  224. Edwards, J. E.; DuShane, J. W.; Alcott, D. L., and Burchell, H. B.: Thoracic venous anomalies. III. Atresia of the common pulmonary vein, the pulmonary veins draining wholly into the superior vena cava (case 3), IV. Stenosis of the common pulmonary vein (cor triatriatum) (case 4), A.M.A., Arch. Path. 51: 446, 1951.
  225. Edwards, J. E., and Helmholz, H. F.: A classification of total anomalous pulmonary venous connection based on developmental considerations, Proc Staff Meet., Mayo Clin 31:151, 1956.
  226. Eek, S.: Roentgenologic Examination, in Mannheimer (465)
  227. Einthoven, W., and Geluk, M. A. Die Registrierung der Herztöne, Arch. ges. Physiol 57 617, 1894
  228. Ekstrom, G.: The surgical treatment of patent ductus arteriosus. A clinical study of 290 cases, Acta chir scandinav, supp. 169, 1952
  229. Ekstrom, G., and Sandblom, P.: Double aortic arch, Acta chir scandinav 102 183, 1951.
  230. Eldridge, F. L., and Hultgren, H. N.: The physiologic closure of the ductus arteriosus in the newborn infant, J Clin Invest 34:987, 1955.
  231. Eldridge, F., Selzer, A., and Hultgren, H.: Stenosis of a branch of the pulmonary artery. An additional cause of continuous murmurs over the chest, Circulation 15:865, 1957
  232. Eliasch, H., Eriksson, K., and Werko, L.: Patent ductus arteriosus in the adult, Acta med scandinav 155 135, 1956
  233. Ellis, F. H., Kirklin, J. W., Callahan, J. H., and Wood, E. H.: Patent ductus arteriosus with pulmonary hypertension, J. Thoracic Surg 31 288, 1956
  234. Ellison, H. G., Brown, W. J., Hague, E. E., and Hamilton, W. F.: Physiologic observation in experimental pulmonary insufficiency, J. Thoracic Surg 30 633, 1955.
  235. Elster, S. K.: Congenital atresia of pulmonary and tricuspid valves, Am J. Dis. Child. 79:692, 1950.
  236. Emanuel, R. W., and Pattinson, J. N.: Absence of the left pulmonary artery in Fallot's tetralogy, Brit. Heart J. 18:289, 1956.
  237. Engle, M. A.: Ventricular septal defect in infancy, Pediatrics 14:16, 1954.
  238. Engle, M. A.; Payne, T. P. B.; Bruins, C., and Taussig, H. B.: Ebstein's anomaly of the tricuspid valve: Report of 3 cases and analysis of clinical syndrome, Circulation 1:1246, 1950.
  239. Engström, B.; Kjellberg, S. R.; Persson, L., and Rudhe, U.: Some aspects of the use of electrokymography in cardiac investigations, Acta radiol. 31:435, 1949.
  240. Eppinger, E. C., and Burwell, C. S.: The mechanical effects of patent ductus arteriosus on the heart, J.A.M.A. 115 1262, 1940
  241. Ernestene, A. C., and Robins, S. A.: The roentgenographic diagnosis of stenosis of the descending arch (coarctation) of the aorta, Am J Roentgenol 25 243, 1931.
  242. Esclavissat, M.; Puech, P., and Limon-Lason, R.: La tétralogie de Fallot avec communication interauriculaire. Étude de 6 cas, Arch. mal. coeur 46 1107, 1953
  243. Eternod, A.: Premiers stades de la circulation sanguine dans l'oeuf et l'embryon humain, Verhandl. Schweiz. naturf. Ges. 6 624, 1898
  244. Evans, H. M.: On the development of the aortae, cardinal and umbilical veins and other blood-vessels of vertebrate embryos from capillaries, Anat. Rec. 3:498, 1909
  245. Evans, W., Short, D. W., and Bedford, D. E.: Solitary pulmonary hypertension, Brit. Heart J. 19 93, 1957
  246. Faber, V.: Fall von Cor triatriatum, Centralbl. allg. Path. u. path. Anat. 61 225, 1934.
  247. Faquet, J., Lemoine, J. M., Alhomme, P., and Lefebvre, J.: La mesure de la pression auriculaire gauche par voie trans-bronchique, Arch. mal. coeur 8 741, 1952.
  248. Falholt, W., and Thomson, G.: Congenital aneurysm of the right sinus of Valsalva, diagnosed by aortography, Circulation 8 549, 1953
  249. Fedorow, V.: Über die Entwicklung der Lungenvene, Anat. Hefte 40:529, 1910
  250. Ferencz, C.: Atrio-ventricular defect of membranous septum. Left ventricular-right atrial communication with malformed mitral valve simulating aortic stenosis, report of a case, Bull. Johns Hopkins Hosp. 100 209, 1957

- 310 Gutzeit, K.: Ein Beitrag zur Frage der Herzmissbildungen an Hand eines Falles von kongenitalen Defektbildung im häufigsten Defekt in dem diesem Septumdefekt anliegenden Klappenzipfel der Valvula tricuspidalis, *Arch. path. Anat.* 237 355, 1922.
- 311 Gyllensvärd, Å., Lodin, H., Lundberg, A., and Møller, T. Congenital, multiple peripheral stenoses of the pulmonary artery, *Pediatrics* 19:399, 1957.
- 312 Hackenstetter, H. A. Über einige typische ...  
drainage of the right lung into the inferior vena cava, *Circulation* 14 826, 1956.
- 314 Handelsman, J. C., Bing, R. J., Campbell, J. A., and Griswold, H. E. Physiological studies in congenital heart disease. V The circulation in patients with isolated septal defects, *Bull. Johns Hopkins Hosp.* 82:615, 1948.
- 315 Harlan, C. R., and Blalock, A. Complete transposition of the aorta and the pulmonary artery. Experimental observations on venous shunts as corrective procedures, *Ann. Surg.* 127 385, 1948.
- 316 Hansen, A. T. *Pressure Measurement in the Human Organism* (Copenhagen Teknisk Forlag, 1949).
- 317 Hanson, H. E. Temporary unilateral occlusion of the pulmonary artery in man, *Acta chir. Scandinav.* suppl. 167, 1954.
- 318 Hanson, J. S., Ikko, D., Crafoord, C., and Ovenfors, C. O. Results of surgery for congenital pulmonary stenosis, *Circulation* 18 588, 1958.
- 319 Harned, H. S., Crothers, C. H., and Whittemore, R. Diagnosis of atrial and ventricular septal defects, *AMA Am. J. Dis. Child.* 90 211, 1955.
- 320 Harris, J. S., and Farber, S. Transposition of the great cardiac vessels with special reference to the phylogenetic theory of Spitzer, *Arch. Path.* 28:427, 1939.
- 321 Healey, R. F., Dexter, L., Elkin, M., and Sosman, M. C. Roentgenographic changes in pulmonary stenosis, *Am. J. Roentgenol.* 63 813, 1950.
- 322 Healey, R. F., Dow, J. W., Sosman, M. C., and Dexter, L. The roentgenographic appearance of interatrial septal defect. A report of 12 cases, *Am. J. Roentgenol.* 63 648, 1950.
- 323 Heath, D., and Whitaker, W. The small pulmonary blood vessels in atrial septal defect, *Brit. Heart J.* 19:327, 1957.
- 324 Heath, D.; Whitaker, W., and Brown, J. W. Idiopathic pulmonary hypertension, *Brit. Heart J.* 19:83, 1957.
- 325 Hedman, C.; Lind, J., and Wegelius, C.: Caval reflux in angiocardiography and the dynamics of the right atrium, *Brit. Heart J.* 15:143, 1953.
- 326 ...
- 327 Heimens, H. A., Haynes, F. W., and Dexter, L. Pulmonary capillary pressure in man, *J. Appl. Physiol.* 2:24, 1949.
- 328 Hellstrom, B., and Jonsson, B.: Late prognosis in asphyxia neonatorum, *Acta paediat.* 42:398.
- 329 Helmholtz, H. F.; Daugherty, G. W., and Edwards, J. E. Congenital "mitral" insufficiency in association with corrected transposition of the great vessels: Report of probable clinical case and review of six cases studied pathologically, *Proc. Staff Meet., Mayo Clin.* 31 82, 1956.
- 330 Henderson, C. B., Jackson, F., and Swan, W. C. A. Edstein's anomaly diagnosed during life, *Brit. Heart J.* 15:360, 1953.
- 331 Hennig, G., and Boone, B. Electrokymograph for recording heart motion utilizing the roentgenoscope, *Am. J. Roentgenol.* 54 217, 1945.
- 332 Hepburn, D.: Double superior vena cava, right pulmonary veins opening into the right auricle, and a special interauricular foramen, *J. Anat. & Physiol.* 21:438, 1886-87.
- 333 Hickam, J. B. Atrial septal defect: A study of intracardiac shunt, ventricular outputs and pulmonary pressure gradient, *Am. Heart J.* 38:801, 1949.
- 334 Hickie, J. B.; Gimlette, T. M. D., and Bacon, A. P. C. Anomalous pulmonary venous drainage, *Brit. Heart J.* 18 365, 1956.
- 334a Hildash, T. F., and Cooley, R. N.: Congenital mitral stenosis, *Am. J. Roentgenol.* 76 743, 1956.
- 335 Hillier, H. G., and Maclean, A. D. Pulmonary artery ring, *Acta radiol.* 48:434, 1957.
- 336 Hummelstein, A.; Jameson, A. G.; Fishman, A. P., and Humphreys, G. H. *Surgery* 42 121, 1957.
- 337 His, W. Ueber die Entwicklung der Form und der Abtheilung des Herzens, *Cong. period. intern. Sc. Med.*, Copenhagen, 1884, *J. Sect. d'Anat.* p. 32.
- 338 His, W. *Anatomie menschlicher Embryonen*. III. Zur Geschichte der Organe (Leipzig: F. C. W. Vogel, 1885).
- 339 His, W.: *Beiträge zur Anatomie des*

- sign of patent ductus arteriosus, *Brit. Heart J.* 13:242, 1951.
282. Goetz, R. II., and Nellen, M.: Idiopathic dilatation of the pulmonary artery, *South African M. J.* 27:360, 1953.
  283. Goldberg, H.; Silber, E. N.; Gordon, A., and Katz, L. N.: The dynamics of Eisenmenger's complex: An integration of the pathologic, physiologic and clinical features, *Circulation* 4 343, 1951.
  284. Goldring, D., and Wohltmann, H.: Flush method for blood pressure determinations in newborn infants, *J. Pediat.* 40: 285, 1952.
  285. Goodale, F., and Thomas, W. A.: Primary pulmonary arterial disease, *A.M.A. Arch. Path.* 58:568, 1954.
  286. Goodwin, J. F.; Steiner, R. E.; Mounsey, J. P. D.; McGregor, A. G., and Wayne, E. J.: A critical analysis of the clinical value of angiocardiology in congenital heart disease, *Brit. J. Radiol.* 26:161, 1953.
  287. Gordon, A. J., Donoso, E., Kuhn, C. L. A., Ravitch, M. M., and Himmelstein, A.: Patent ductus arteriosus with reversal of flow, *New England J. Med.* 251 923, 1954.
  288. Gorlin, R., and Gorlin, S. G.: Hydraulic formula for calculation of the area of the stenotic mitral valve, other cardiac valves and central circulatory shunts, *Am Heart J.* 41:1, 1951.
  289. Gorlin, R., Haynes, F. W., Goodale, W. T., Sawyer, C. G., Dow, J. W., and Dexter, L.: Studies of the circulatory dynamics in mitral stenosis, *Am Heart J.* 41:30, 1951.
  290. Gotshalk, H. C., Civin, H., and Mills, G.: Electrocardiographic changes and brain abscess with malformed tricuspid valve, *J.A.M.A.* 155 1411, 1954.
  291. Gott, V. L., Lester, H. G., Lillehei, C. W., and Varco, R. L.: Total anomalous pulmonary return. An analysis of 30 cases, *Circulation* 13 543, 1956.
  292. Göttsche, H.: *Congenital Heart Disease* (Copenhagen 1952).
  293. Göttsche, H.: Heart catheterization in interatrial septal defect: The technique of localizing the defect accurately in order to differentiate between ostium secundum defects and ostium primum defects, Second European Congress of Cardiology, Stockholm, 1956.
  294. Göttsche, H., and Falholt, W.: Ebstein's anomaly of the tricuspid valve. A review of the literature and report of 11 new cases, *Am. Heart J.* 47 587, 1954.
  295. Göttsche, H., Pedersen, A. P., Hansen, A. T., and Eskildsen, P.: Right ventricular pressure in pulmonary stenosis, *Acta med. scandinav.*, supp. 266, p. 445, 1952.
  296. Graf, W.; Moller, T., and Mannheim, E.: The continuous murmur, *Acta med. scandinav.*, supp. 196, p. 167, 1947.
  297. Granstrom, K. O.: Retinal changes in coarctation of the aorta, *Brit. J. Ophth.* 35:143, 1951.
  298. Grant, R. P., Sanders, R. J., Morrow, A. G., and Braunwald, E.: Symposium on diagnostic methods in the study of left-to-right shunts, *Circulation* 16:791, 1957.
  299. Greene, D. G., Baldwin, E. de F., Baldwin, J. S., Himmelstein, A.; Roh, C. E., and Courmand, A.: Pure congenital pulmonary stenosis and idiopathic congenital dilatation of the pulmonary artery, *Am J. Med.* 6:24, 1949.
  300. Greenfield, W. S.: A case of malformation of the heart with large deficiency in the interauricular septum, patency of the foramen ovale, and stenosis of the aortic orifice, *J. Anat. & Physiol.* 24:423, 1889-1890.
  301. Greenwald, W. E., Du Shane, J. W.; Burchell, H. B., Bruwer, A., and Edwards, J. E.: Congenital pulmonary atresia with intact ventricular septum: two anatomic types, *Circulation* 14:945, 1956.
  302. Grishman, A., Poppel, M. H., Simpson, R. S., and Sussman, M. L.: The roentgenographic and angiocardiology aspects of (1) aberrant insertion of pulmonary veins associated with interatrial septal defect and (2) congenital arteriovenous aneurysm of the lung, *Am J. Roentgenol.* 62 500, 1954.
  303. Grishman, A., Steinberg, M. F., and Sussman, M. L.: Congenital aortic and subaortic stenosis with associated anomalies of the aorta, *M. Clin. North America* 27 543, 1947.
  304. Griswold, H. E.: Primary pulmonary hypertension in children, *Abst. 24th Am Heart Assoc Meet.*, 1951.
  305. Grob, M., Bettex, M., and Rossi, E.: *Zur Diagnostik des Morbus Ebstein*, *Helvet. paediatr. acta* 7 85, 1952.
  306. Gross, R. E.: *The Surgery of Infancy and Childhood* (Philadelphia W. B. Saunders Company, 1953).
  307. Gross, R. E.: Coarctation of the aorta, *Circulation* 7 757, 1953.
  308. Gross, E. R.; Watkins, E., Jr.; Pomeranz, J. H.: A method for the diagnosis of congenital aortic stenosis, *Am. Heart J.* 47 587, 1954.
  309. Gruenewald, P.: Subaortic stenosis of the left ventricle. Report of six cases, *J. Tech. Methods* 27:187, 1947.

## REFERENCES

- Selective angiocardiology, *Acta radiol* 32:486, 1949.
- 370 Jonsson, G.; Brodén, B., and Karnell, J.: Thoracic aortography, *Acta radiol*, supp 89, 1951.
- 371 Jonsson, G., Brodén, B., and Karnell, J.: Angiocardiographic demonstration of pulmonary stenosis, *Acta radiol* 40:547, 1953.
- 372 Jonsson, G., and Saltzman, G.-F.: Infundibulum of patent ductus arteriosus—a diagnostic sign in conventional roentgenograms, *Acta radiol*, 38 8, 1952.
- 373 Kaplan, B. M., Schlachter, J. G.; Graham, G., and Miller, G.: Idiopathic congenital dilatation of the pulmonary artery, *J Lab & Clin Med* 41 697, 1953.
- 374 K... ..
- 375 K... ..
- 376 Katz, L., Rall, E., and Cheer, S.-N.: The cardiodynamic changes in the aorta and left ventricle due to stenosis of the aorta, *J Clin Invest* 5:205, 1927-28.
- 377 Keith, A.: Malformations of the heart, *Lancet* 11 359, 1909.
- 378 Keith, A.: *Human Embryology and Morphology* (6th ed., London: Edward Arnold & Co., 1948).
- 379 Keith, J. D., and Forsyth, C.: Aortography in Infants, *Circulation* 2:907, 1950.
- 380 Keith, J. D., and Forsyth, C.: Auricular septal defects in children, *J Pediatr* 38 172, 1951.
- 381 Keith, J. D., Neill, C. A., Vlad, P., Rowe, R. D., and Chute, A. L.: Transposition of the great vessels, *Circulation* 7:830, 1953.
- 382 Keith, J. D., Rowe, R. D., Vlad, P., and O'Hanley, J. H.: Complete anomalous pulmonary venous drainage, *Am J Med*, 16 23, 1954.
- 383 Kempton, J. J., and Waterston, D. J.: Coarctation of aorta presenting as cardiac failure in early infancy, *Brit M J* 50:42 442, 1957.
- 384 Kennedy, J. A.: A new concept of the cause of patency of the ductus arteriosus, *Am J M Sc* 204 570, 1942.
- 385 Kilby, R. A., Du Shane, J. W., Wood, E. H., and Burchell, H. H.: Ebstein's malformation. A clinical and laboratory study, *Medicine* 35:161, 1956.
- 386 Kiloh, G. A.: Pure aortic stenosis, *Brit Heart J* 12 33, 1950.
- 387 King, T. W.: An essay on the safety-valve function in the right ventricle of the human heart and on the gradations of this function in the circulation of warm-blooded animals, *Guy's Hosp Rep* 2: 104, 1837.
- 388 Kirklin, J. W., Burchell, H. B.; Pugh, D. G.; Burke, E. C., and Mills, S. D.: Surgical treatment of the aorta and surgical treatment of pulmonic stenosis with intact ventricular septum, *Circulation* 8:849, 1953.
- 390 Kirklin, J. W.; Daugherty, G. W.; Burchell, H. B., and Wood, E. H.: Repair of the partial form of persistent common atrioventricular canal: So-called ostium...
- 391 K... ..
- 392 Kirstein, L., Jönsson, G.; Karnell, J., and Philipson, J.: EEG after angiocardiology...
- 393 K... ..
- 394 Kjellberg, S. R., Lind, J.; Lonroth, H., and Rudhe, U.: Variations in heart volume in normal children of school age, *Acta radiol* 41:441, 1954.
- 395 Kjellberg, S. R., and Olsson, S.: Roentgenologic studies of the sphincter mechanism of the caval and pulmonary veins, *Acta radiol* 41 481, 1954.
- 396 Kjellberg, S. R., and Rudhe, U.: Electrokymographic studies of coarctation of the aorta, *Acta radiol* 34:145, 1950.
- 397 Kjellberg, S. R., and Rudhe, U.: Electrokymography of the pulmonary artery in cases of pulmonary stenosis, *Acta radiol* 36 133, 1951.
- 398 Kjellberg, S. R., Rudhe, U., and Sjöstrand, T.: The relation of the cardiac volume to the weight and surface area of the body, the blood volume and the physical capacity for work, *Acta radiol*, 31 113, 1949.
- 398a Kjellberg, S. R., Rudhe, U., and Zetterstrom, R.: Heart volume variations in the neonatal period, *Acta Radiol* 42 173, 1954.
- 399 Knutson, J. R. H., Taylor, H. E., Pruitt, R. D., and Dry, T. J.: Anomalous pulmonary venous drainage diagnosed by catheterization of the right side of the

- menschlichen Herzens* (Leipzig: Vogel, 1886).
340. Hochstetter, F.: Entwicklungsgeschichte des Gefäß-systems, *Ergebn. d. Anat. u. Entw. gesch.* 1 (1891), 3 (1893).
  341. Hochstetter, F.: *Pars membranacea septi*: Wissenschaftliche Aerztegesellschaft in Innsbruck, *Wien Klin. Wchnschr.* 11:247, 1898.
  342. Hochstetter, F.: Die Entwicklung des Blutgefäß-systems, in *Hartwig's Handbuch* (1906).
  343. Holling, H. E., and Zak, G. A. Cardiac catheterization in the diagnosis of congenital heart disease, *Brit. Heart J* 12: 153, 1950.
  344. Holmgren, A.: Circulatory changes during muscular work in man. With special reference to arterial and central venous pressures in the systemic circulation, *Scandinav. J Clin & Lab Invest.* vol. 8, supp 24, 1956.
  345. Holmgren, A., Jonsson, B.; Levander, M., Linderholm, H.; Sjöstrand, T., and Strom, G.: Low physical working capacity in suspected heart cases due to inadequate adjustment of peripheral blood flow (vasoregulatory asthenia), *Acta med scandinav.* 158:413, 1957
  346. Holmgren, A., Jonsson, B., Linderholm, H., Sjöstrand, T., and Strom, G.: Physical working capacity in cases of mitral stenosis in relation to heart volume, total amount of hemoglobin and stroke volume, *Acta med. scandinav.* 162:99, 1958
  347. Holmgren, A., and Mattson, K. H.: A new ergometer with constant load at varying pedalling rate, *Scandinav. J Clin & Lab. Invest* 6:137, 1954
  348. Holswade, G. R., and Goldberg, H. P.: Patent ductus arteriosus, *Bull New York Acad. Med.* 29:694, 1953.
  349. Holzmann, M. *Erkrankungen des Herzens und der Gefässe*, in Schunz, H. R., et al *Lehrbuch der Röntgendiagnostik* (Stuttgart Georg Thieme, 1952)
  350. Hudson, R.: The normal and abnormal inter-atrial septum, *Brit Heart J* 17: 489, 1955
  351. Hull, E.: The cause and effects of flow through defects of the atrial septum, *Am Heart J* 38:350, 1949
  352. Hultgren, H.; Selzer, A., Pardy, A., Holman, E., and Gerbode, F.: The syndrome of patent ductus arteriosus with pulmonary hypertension, *Circulation* 8:15, 1953
  353. Hurwitt, E. S.; Escher, D. J. W., and Citrin, L. I.: Surgical correction of cyanosis due to entrance of left superior vena cava into left auricle, *Surgery* 36: 903, 1955
  354. Ingalls, N. W.: Communication between the right pulmonary veins and the superior vena cava, *Anat. Rec.* 1:14, 1907
  355. Inmon, T. W., and Pollack, B. E.: Coarctation of the abdominal aorta, *Am Heart J* 52:314, 1956.
  356. Ivemark, B. L.: Implications of agenesis of the spleen on the pathogenesis of conotruncus anomalies in childhood, *Acta paediat.*, supp. 104, 1955
  357. Janker, R., and Hallerbach, H.: Die Röntgenkinematographische Darstellung der Tricuspidalstenose, *Fortschr Geb. Röntgenstrahlen* 75:393, 1951
  358. Jeffray, J.: *Observations on the Heart* (Glasgow. John Smith & Son, 1835), p 1.
  359. Johnson, A. L., Ferencz, C., Wigglesworth, E. W., and McRae, D. L.: Coarctation of the aorta complicated by patency of the ductus arteriosus. Physiologic considerations in the classification of coarctation of the aorta, *Circulation* 4:242, 1951
  360. Joly, F.; Carlotti, J., and Sicot, J.-R.: Les communications interventriculaires, *Arch mal. coeur* 44:602, 1951.
  361. Joly, F., Folli, G., and Carlotti, J.: Etude électrocardiographique comparée des triologies et tetralogies de Fallot, *Arch mal coeur* 12:1108, 1952
  362. Jones, A. M., and Langley, E. A.: Aortic sinus aneurysm, *Brit. Heart J.* 11:325, 1949.
  363. Jonsson, B.: Red blood cell survival in cyanotic congenital heart disease, *Acta paediat* 46:595, 1957
  364. Jonsson, B.: Influence of pressure loss of velocity on pulmonary arterial pressure recorded through a heart catheter, *Scandinav J Clin & Lab Invest* 9:249, 1957
  365. Jonsson, B.: The split second heart sound and its correlation to the pulmonary vascular resistance, *Cardiologia* 32:155, 1958
  366. Jonsson, B., Linderholm, H., and Pinardi, G.: Atrial septal defect. A study of physical working capacity and hemodynamics during exercise, *Acta med scandinav* 159:275, 1957.
  367. Jonsson, G.: Selective visualization in angiocardiology, *J Fac Radiologists* 3:125, 1951
  368. Jonsson, G.: Selective Angiocardiology and Thoracic Aortography, in McLaren, J. W. (ed.) *Modern Trends in Diagnostic Radiology*, Second Series (London Butterworth & Co., Ltd., 1953, New York. Paul B Hoeber, Inc.)
  369. Jonsson, G., Brodén, B., and Karnell, J.

- Lewis, F. T., and Abbot, M. E.: Reversed torsion of the human heart, *Anat. Rec.* 9:103, 1915
- Lian, C., Minot, G., and Welt, J.: *Phonocardiographie* (Paris: Masson & Cie, 1911).
- Lian, C., and Welt, J. J.: Le claquement artériel pulmonaire protosystolique, *Arch mal coeur* 30:946, 1937.
- Licata, R. H.: The human embryonic heart in the ninth week, *Am J Anat.* 64:73, 1954
- Lichtenstein, A., and Mannheim, E.: In Mannheim (465).
- Lind, J.: Heart volume in normal infants, *Acta radiol., supp* 82, 1950.
- Lind, J., and Wegelius, C.: Changes in the circulation at birth, *Acta paediat.* 41:495, 1952
- Lind, J., and Wegelius, C.: Atrial septal defects in children, *Circulation* 7 819, 1953
- Linell, F.: Subaortal stenosis, *Nord med* 28 2555, 1945
- Little, R. C.: Volume elastic properties of the right and left atrium, *Am J Physiol* 158 237, 1949
- Little, R. C., Opdyke, D. F., and Hawley, J.: Dynamics of experimental atrial septal defects, *Am J Physiol* 158 241, 1949
- Lochte, Dr.: Ein Fall von Situs viscerum irregularis, nebst einem Beitrag zur Lehre von der Transposition der arteriellen grossen Gefassstamme des Herzens, *Beitr path Anat* 24:187, 1898
- Luisada, A.: Pulsations of the pulmonary vessels. *Electrokymography*, *Proc 1st Conf.*, 1950, U.S. Pub. Health Service Publication, no. 59, 1950
- Luisada, A., and Fleischner, F. G.: *Fluorocardiography* (Electrokymography), *Am J Med* 11 756, 1949
- Lundsgaard, C.: Studies on cyanosis II Secondary causes of cyanosis, *J Exper Med* 30 271, 1919
- Lurie, H.: Postural effects in tetralogy of Fallot, *Am J Med* 15 297, 1953.
- Lyon, R. A., and Kaplan, S.: Patent ductus arteriosus in infancy, *Pediatrics* 13 357, 1954
- Lyons, W. S., Hanlon, D. G., Helmholz, H. F., Du Shane, J. W., and Edwards, J. E.: Congenital cardiac disease and splenitis, *Proc Staff Meet., Mayo Clin* 32 277, 1937
- McClure, C. F. W., and Butler, E. G.: The development of the vena cava inferior in man, *Am J Anat* 35 331, 1925
- McClure, C. F. W., and Huntington, C. S.: The mammalian vena cava posterior, *Am Anat Memoirs*, no. 15, 1929
- McCord, M. C., and Komesu, J., and Blount, S. G.: The characteristics of the right atrial pressure wave associated with right ventricular hypertrophy, *Am. Heart J* 45:706, 1953.
- McCotter, R. E.: Three cases of the persistence of the left superior vena cava, *Anat. Rec* 10:371, 1916
- McGregor, M., and Medalle: Coarctation of the aorta, *Brit Heart J.* 14:531, 1952.
- McKee, H. M.: Heart sound in normal children, *Am. Heart J* 16:79, 1938
- McKeown, T., McMahon, B., and Parsons, C.: The familial incidence of congenital malformation of the heart, *Brit Heart J* 15:273, 1953.
- McKusick, V. A.; Webb, G. N.; Drayshaw, J. R., and Talbot, S. A.: Spectral
- Am Heart J 19:492, 1940.
- Magri, G., and Zambelli, G.: La stenosi aortica congenita. Considerazioni clinico-radiologiche su sei casi personali, *Minerva med* 44:1745, 1953.
- Mahaim, C., and von Nieuwenhuizen, C. L. C.: Le diagnostic de la maladie d'Ebstein. Cinq nouvelles observations, *Arch mal coeur* 50 465, 1957.
- Mall, F. P.: A study of the structural unit of the liver, *Am J Anat.*, p. 227, 1906.
- Mannheimer, E.: Calibrated phonocardiography and electrocardiography, *Acta paediat.*, vol. 27, supp II, 1940.
- Mannheimer, E.: Patent ductus arteriosus, *Acta paediat* 32:635, 1945
- Mannheimer, E.: On the clinical diagnosis in congenital heart disease, *Acta paediat* 36 671, 1917.
- Mannheimer, E.: The diagnostic value of cardiac catheterization in isolated pulmonary stenosis and large interventricular septal defects, *Arch Dis. Childhood* 24:264, 1949.
- Mannheimer, E.: *Morbus Caeruleus* (Basel: S. Karger, 1949).
- Mannheimer, E.: Nouveaux points de vue sur l'établissement du diagnostic de la persistance du canal artériel, *Arch mal coeur* 43 324, 1950
- Mannheimer, E.: *Phonocardiography in Children*, in Levine, S. Z. (ed.), *Advances in Pediatrics* (Chicago: Year Book Publishers, Inc., 1955), Vol. VII
- Mannheimer, E., Bengtsson, E., Kramer, R., Warth, J., Wade, G., Wegelius, C., and Winberg, J.: Some rare types of cardiac and vascular malformations, *Acta paediat.*, supp. 83, p. 194, 1951
- Mannheimer, E., Bengtsson, E., and Win-



- heart: Report of 3 cases, *Proc. Staff Meet., Mayo Clin.* 25:52, 1950.
400. Kohout, F. W.; Silber, E. N.; Schlichter, J. G., and Katz, L. N.: The dynamics of the Eisenmenger complex, II, *Am. Heart J.* 50:337, 1955.
  401. Kraemer, W. F.; Gensini, G.; Blount, S. G., Jr., and Lanier, R. R.: Roentgen aspects of atrial septal defect, ostium secundum, *Acta radiol.* 44:441, 1955.
  402. Kramer, T. C.: The partitioning of the truncus and conus and the formation of the membranous portion of the interventricular septum in the human heart, *Am. J. Anat.* 71:343, 1942.
  403. Kroop, I. G., and Grishman, A.: Isolated interventricular septal defect with dilatation of the pulmonary artery (including a discussion of the mechanism of the pulmonary vascular sclerosis in congenital heart disease), *Am. Heart J.* 40:125, 1950.
  404. Kuida, H., Dammin, G. J., Haynes, F. W., Rapaport, E., and Dexter, L.: Primary pulmonary hypertension, *Am. J. Med.* 23:166, 1957.
  405. Lagerlof, H., and Werko, L.: Studies on the circulation of blood in man. VI The pulmonary capillary venous pressure pulse in man, *Scandinav. J. Clin. & Lab. Invest.* 1 147, 1949.
  406. Landtman, B.: Mechanically induced disturbances in the heart action. Observations made on heart catheterization of 142 children, *Acta paediat.* 39:1, 1950.
  407. Lang, H. T., and Nadas, A. S.: Coarctation of the aorta with congestive heart failure in infancy. Medical treatment, *Pediatrics* 17 45, 1956.
  408. Larsson, Y., Mannheim, E., Moller, T., and Lagerlof, H.: Congenital pulmonary stenosis without overriding aorta, *Am. Heart J.* 42 70, 1951.
  409. Lasser, R. P., Gordon, A. J., Boran, R., and King, F. H.: The use of an oximetrically determined circulation time from the right ventricle to ear in congenital heart disease, *Circulation* 6 106, 1952.
  410. Latimer, H. B., and Vurden, H. N.: A case of complete absence of the inferior vena cava, *J. Kansas M. Soc.* 45 346, 1944.
  411. Laubry, C., Cottenot, P., Routier, D., and Heim de Balsac, R.: *Radiologie clinique du coeur et des gros vaisseaux* (Paris: Masson & Cie, 1939).
  412. Laubry, C., and Heim de Balsac, R.: Mise en évidence par la radiokymographie de la sténose de l'isthme aortique, *Arch. mal. coeur* 30 394, 1937.
  413. Laubry, C., and Pezza, C.: *Traité des maladies congénitales du coeur* (Paris: J. B. Baillière et fils, 1921).
  414. Leatham, A.: Phonocardiogram of aortic stenosis, *Brit. Heart J.* 13:153, 1951.
  415. Leatham, A.: Phonocardiography, *Brit. M. Bull.* 8:33, 1952.
  416. Leatham, A., and Gray, I.: Auscultatory and phonocardiographic signs of atrial septal defect, *Brit. Heart J.* 18:193, 1956.
  417. Leatham, A., and Vogelpoel, L.: The early systolic sound in dilatation of the pulmonary artery, *Brit. Heart J.* 16 21, 1954.
  418. Leatham, A., and Weitzman, D.: Auscultatory and phonocardiographic signs of pulmonary stenosis, *Brit. Heart J.* 19: 303, 1957.
  419. Le Cat. *Hist. Acad. roy. d. sc. anat.* 1738, p. 44.
  420. Leebow, A. A., and Farland, W.: "Corrected transposition" and persistent rudimentary "right aorta," as evidence in support of Spitzer's theory, *Arch. Path.* 32:356, 1941.
  421. Lehman, J. S., Musser, B. G., and Lykens, H. D.: Cardiac ventriculography, *Am. J. Roentgenol.* 77:207, 1957.
  422. Leo, H.: Ueber einen Fall von Entwicklungshemmung des Herzens, *Arch. path. Anat.* 103 503, 1886.
  423. Lequime, J., and Charles, R.: Cardiopathies congénitales opérables, *Acta chir. belg.* suppl. 1, 1951.
  424. Lev, M.: *Autopsy Diagnosis of Congenitally Malformed Hearts* (Springfield, Ill: Charles C. Thomas, Publisher, 1953).
  425. Lev, M., Gibson, S., and Miller, R. A.: Ebstein's disease with Wolf-Parkinson-White syndrome, *Am. Heart J.* 49 724, 1955.
  426. Levine, S. A.: *Clinical Heart Disease* (Philadelphia: W. B. Saunders Company, 1937).
  427. Levinson, D. C., Crosby, R. S., Griffith, G. C., Meehan, J. P., Zinn, W. J., and Dimitroff, S. P.: A diagnostic pulmonary artery pulse pressure contour in patent ductus arteriosus found during cardiac catheterization, *Am. J. M. Sc.* 22, 46, 1951.
  428. Lewis, F. J., Taufic, M., Varco, R. L., and Niazi, S.: The surgical anatomy of atrial septal defects. Experiences with repair under direct vision, *Ann. Surg.* 142 401, 1955.
  429. Lewis, F. J., Varco, R. L., and Taufic, M.: Repair of atrial septal defects in man under direct vision with the aid of hypothermia, *Surgery* 36 538, 1954.
  430. Lewis, F. J., Varco, R. L., Taufic, M., and Niazi, S. A.: Direct vision repair of tri-atrial heart and total anomalous pulmonary venous drainage, *Surg., Gynec. & Obst.* 102 713, 1956.

- pulmonare e dell'aorta ascendente nell'omo, Arch sc. med. 82:24, 1946
- Mustard, W. T.; Rowe, R. D., Keith, J. D., and Sirek, A.: Coarctation of the aorta with special reference to the first year of life, Ann. Surg. 141:429, 1955
- Nadas, A. S.: Tetralogy of Fallot with unilateral pulmonary atresia—A clinically diagnosable and surgically significant variant, Circulation 8:328, 1953
- Nadas, A. S.: Pediatric Cardiology (Philadelphia: W. B. Saunders Company, 1957)
- Nadas, A. S., and Ahmuring, M. M.: Apical diastolic murmurs in congenital heart disease, Am Heart J 43:691, 1952.
- Neill, C., and Mounsey, P.: Auscultation in patent ductus arteriosus with a description of two fistulae simulating patent ductus, Brit. Heart J 20:61, 1958
- Neuhauser, E.: Tracheo-esophageal constriction produced by right aortic arch and left ligamentum arteriosum, Am J. Roentgenol 62:493, 1949
- Nordenstrom, B.: Temporary unilateral occlusion of the pulmonary artery, Acta radiol., supp 108, 1954
- Núñez, V. B., and Ponsdomenech, E. R.: Heart puncture II Cardioangiography. Clinical and electrocardiographic results, Am Heart J 41:855, 1951
- Nutzel, H.: Beitrag zur Kenntnis der Missbildungen im Bereiche der oberen Hohlvene, Frankfurt Ztschr Path 15 1, 1914
- Nylin, G.: Isolated mitral stenosis. A short summary of clinical roentgenological, phonocardiographic, electrocardiographic and pathophysiologic examination of 200 cases, Acta med scandinav., supp 266 797, 1952
- Ogders, P. N. B.: The formation of the venous valves, the foramen secundum and the septum secundum in the human heart, J. Anat 69 412, 1935.
- Ogders, P. N. B.: The development of the pars membranacea septi in the human heart, J. Anat 72 247, 1938
- Ogders, P. N. B.: Development of atrio-ventricular valves in man, J. Anat 73 643, 1938
- Odman, P.: Personal communication
- Odman, P.: The appearance of the internal mammary arteries in coarctation of the aorta, Acta radiol 39:47, 1953
- Odman, P.: A persistent left superior vena cava communicating with the left atrium and pulmonary vein, Acta radiol 40:554, 1953
- Odman, P.: Elektrokymographische studies of normal and abnormal right auricles, Acta radiol. 44:353, 1955.
- Ödman, P.: Thoracic aortography by means of a radioactive polyethylene catheter inserted percutaneously, Acta radiol. 45 117, 1956.
- Ordway, N. K.: Studies in congenital cardiovascular disease: IV. Impaired pulmonary diffusion of oxygen in persons with left-to-right shunts, Yale J. Biol. & Med. 24:292, 1952.
- " " "
- " " "
- Ott, M.: Ein Fall von Einmündung des Sinus coronarius in den linken Vorhof, Arch Entwicklgsmechan. Organ 29, 33, 1910.
- Owens, C.O.: Venous communications between the cardiac veins and the large venous trunks in the superior part of the mediastinum, Acta radiol 46:518, 1956
- Parsons, C. G.: Cor triatriatum: Concerning the nature of an anomalous septum in the left auricle, Brit. Heart J. 12 327, 1950
- Patten, B. M.: The closure of the foramen ovale, Am J. Anat 48:19, 1931
- Patten, B. M.: Development defects at the foramen ovale, Am J. Path 14, 135, 1938
- Patten, B. M.: The Cardiovascular System, in Morris' Human Anatomy (New York: Blakiston Company, 1943)
- Patten, B. M.: Human Embryology (New York: Blakiston Company, 1947), section on Heart
- Patten, B. M.: The Development of the Heart of Man, Ill.
- Patten, B. M., Sommerfield, W. A., and Pass, G. H.: Functional limitations of the foramen ovale in the human foetal heart, Anat Rec 44:165, 1929
- Patterson, J.: An unusual anomaly of the left pulmonary vein, JAMA 61 1898, 1913.
- Paulin, S., and Mannheim, E.: The physiological heart murmur in children, Acta paediat. 46:438, 1957.
- Pedersen, A., and Therkelsen, F.: Cor triatriatum. A rare malformation of the heart, probably amenable to surgery, Am. Heart J 47 676, 1954.
- Fernkopf, E., and Wirtinger, W.: Die Transposition der Herzostien—ein Versuch der Erklärung dieser Erscheinung, Ztschr Anat. 100:563, 1933

- berg, J.: Pure congenital mitral stenosis due to fibro-elastosis, *Cardiologia* 21: 574, 1952.
470. Mannheim, E.; Ikkos, D., and Jonsson, B.: Prognosis of isolated ventricular septal defects, *Brit Heart J* 19:333, 1957.
471. Mannheim, E., and Jonsson, B.: Heart sounds and murmurs in congenital pulmonary stenosis with normal aortic root, *Acta paediat.*, supp. 100 (in honour of Arvid Wallgren), p. 167, 1954.
472. Mannheim, E.; Larsson, Y.; Moller, T.; Lagerlof, H., and Werko, L. A.: Congenital isolated pulmonary stenosis, *Acta paediat.* 38:484, 1949.
473. Maralst, F.; Daley, R.; Draper, A.; Heimbecker, R.; Dammann, F.; Kieffer, R.; King, J. T.; Ferencz, C., and Bing, R. J.: Physiological studies in congenital heart disease. X. The physiological findings in 34 patients with isolated pulmonary valvular stenosis, *Bull Johns Hopkins Hosp* 88:1, 1951.
474. Margulis, A. R.; Figley, M. M., and Stern, A. M.: Unusual roentgen manifestations of patent ductus arteriosus, *Radiology* 63:334, 1954.
475. Marions, O., and Odman, P.: Elektrokymographische observations in myxoma of the left atrium, *Acta radiol* 47 461, 1957.
476. Marks, D., Shapiro, R., and Joseph, L.: Roentgenographic diagnosis of coarctation of the aorta in a 2-day-old infant, *J Pediat* 43:453, 1953.
477. Marquis, R. M.: Ventricular septal defect in early childhood, *Brit. Heart J* 12 265, 1950.
478. Marquis, R. M.: Unipolar electrocardiography in pulmonary stenosis, *Brit Heart J* 13 89, 1951.
479. Marquis, R. M., and Logan, A.: Congenital aortic stenosis and its surgical treatment, *Brit Heart J* 17 373, 1955.
480. Martin, J. A., and Lewis, B. M.: Transposition of the aorta and levoposition of the pulmonary artery, *Am Heart J.* 43 621, 1952.
481. Matthews, M. B.: Atrial septal defects, *St. Thomas Hosp Rep.* 10, 1949.
482. Maxwell, G. G., and Crumpton, C. W.: The Taussig-Bing syndrome. A report of two further cases, one complicated by aortic coarctation, *Am J. Med* 17 578, 1954.
483. Meckel, J. F.: *Handbuch der menschlichen Anatomie* (Berlin Buchhandlung des Hallischen Waisenhauses, 1817), vol. 3, p. 59.
484. Medd, W. E., Matthews, M. B., and Thurstfield, W. R.: Ebstein's disease, *Thorax* 9:14, 1954.
485. Melin, K. A.: Elektroencephalographische Untersuchungen an angio-kardiographierten Patienten, *Ztschr. Kinderh* 71:301, 1952.
486. Métiann, C.; Durand, M.; Guillemot, R., and Heim de Balsac, R.: Sténose aortique infundibulaire congénitale: Présentation de deux cas personnels vérifiés anatomiquement, *Cardiologia* 21:106, 1952.
487. Métiann, C.; Durand, M.; Guillemot, R., and Heim de Balsac, R.: Un nouveau cas de syndrome de Taussig-Bing diagnostique in vivo et vérifié anatomiquement, *Acta radiol* 8:76, 1953.
488. Métiann, C.; Durand, M., and Heim de Balsac, R.: Persistance de l'orifice auriculo-ventriculaire commun (ostium commune), in Donzelot and D'Allaines (202).
489. Miller, G., and Pollack, B. E.: Total anomalous pulmonary venous drainage, *Am. Heart J.* 48:127, 1955.
490. Moller, T.: A case of peripheral pulmonary stenosis, *Acta paediat.* 42 390, 1953.
491. Moragues, V.: Persistent common atrio-ventricular ostium. Report of a case, *Am Heart J* 25 123, 1943.
492. Morse, M., and Cassels, D. E.: Arterial
493. Morton, R. F., and Stern, T. N.: Isolated pulmonic valvular regurgitation, *Circulation* 14 1069, 1956.
494. Moss, A. J., Austin, W. O., and O'Loughlin, J. J.: Congenital absence or atresia of a main branch of the pulmonary artery, *A.M.A. Am. J. Dis. Child.* 92 398, 1956.
495. Muller, E.: *Larobok i ryggradsjurens jamforande anatomi* (2nd ed., Stockholm Albert Bonnier, 1922).
496. Muller, H.: Die unkomplizierte angeborene Pulmonalstenose, *Schweiz med Wchnschr* 55:619, 1925.
497. Muller, W. H., Dammann, J. F., and Head, W. H.: Changes in the pulmonary vessels produced by experimental pulmonary hypertension, *Surgery* 34 363, 1953.
- 497a. Muller, W. H., Jr., Smith, W., Dammann, J. F., Jr., Adams, F. H., and Darsie, M. L.: Considerations and physiologic studies in the closure of interauricular septal defects, *Surgery* 37 1, 1955.
498. Munck, W.: Ueber abnormen Verlauf der Lungenvenen, *Acta path. et microbiol. scandinav* 10 321, 1933.
499. Muratori, G.: Origine, distribuzione e struttura dei vasi nutritivi dell'arteria

- sistent common atrio-ventricular canal, *Am Heart J* 45:623, 1953
- 65 Rogers, H M.; Rudolph, L. C., and Cordes, J H. Coarctation of the aorta in infancy. Report of two cases with death from left ventricular failure, *Am. J. Med* 13 803, 1952
- 66 Rogers, M., and Edwards, J.. Incomplete division of the atrioventricular canal with patent interatrial foramen primum (persistent common atrioventricular ostium), *Am Heart J* 36:28, 1948
67. v Rokutansky Die Defecte der Schenkwände des Herzens (Vienna. 1875)
- 588 Ross, D N The sinus venosus type of atrial septal defect, *Guy's Hosp Rep.* 105 376, 1956
- 569 Rossi, E: *Herzkrankheiten im Säuglingsalter* (Stuttgart. Georg Thieme. 1954).
- 570 Rowe, R, and Vlad, P: Persistent truncus arteriosus. Report of 2 cases with right aortic arch, *Am Heart J* 46 296, 1953
571. Rudhe, U Electrocardiography with special reference to valvular pulmonary and infundibular stenosis, *Acta radiol.* supp. 134, 1956
- 572 Runytmom, G., and Sigroth, K Two cases of vascular anomalies in the lung, *Acta med scandinav.* supp 246 176, 1950
- 573 Ruskun, H., and Samuel, E Calcification in the patent ductus arteriosus, *Brit J Radiol* 23 710 1950
- 574 Salén, E F., and Wiklund, T Angiocardiography in coarctation of the aorta, *Acta radiol* 30 299, 1948
- 575 Saltzman, G-F The conventional roentgenogram in the commonest congenital malformations of the heart and great vessels in adults and juveniles: *Acta radiol.* supp 114, 1954
- 576 Sato, S Über die Entwicklung der Atrioventrikularkanal, *Arch. Anat. Hist. Exp. Med.* 193, 1914
- 577 Scammon, H E., and Morris, E H A statistical summary of the data on the time of obliteration of the foramen ovale, ductus arteriosus and ductus venosus in man, *Anat Rec* 15 165, 1918
- 578 Schatzki, H., and Hallermann, W.. Ueber die Isthmusstenose der Aorta, *Fortschr Geb Röntgenstrahlen* 42 324, 1930
- 579 Schmid, F., and Mannheim, E Diagnostik der angeborenen valvulären und subvalvulären Aortastenosen, *Arch Kreislaufforsch* 18 107, 1952
- 580 Schmidt, F T Bidrag til kundskaben om Hjertets Udviklingshistorie, *Nord med Ark* 2 23 1, 1870
581. Schoph, D.: Das Syndrom von Lutembacher, *Cardiologia* 22:129, 1953.
582. Schubert, W., and Ruickoldt, E.: Ein Beitrag zu den Missbildungen der Arteria pulmonalis, *Arch. Kinderh.* 151: 52, 1935
- 583 Schwedel, J.: *Clinical Roentgenology of the Heart* (New York: Paul B. Hoeber, Inc., 1946)
584. Scott, G. W.: A description of the heart in 2 cases, *Guy's Hosp Rep* 104:67, 1955.
- 585 Scott, N G The development of angiocardiography and aortography, *Radiology* 56:485, 1951.
586. Seaman, W B., and Goldring, D: Coarctation of the aorta with patent ductus arteriosus, *J. Pediatr.* 47:588, 1955.
- 587 Segers, M., and Brombart, M Multiple notches in the esophagus in coarctation of the aorta, *Acta cardiol.* 7:356, 1952.
- 588 Seldinger, S I. Catheter replacement of the needle in percutaneous arteriography A new technique, *Acta radiol* 39: 368, 1953
- 589 Selzer, A Defect of the ventricular septum Summary of 12 cases and review of the literature, *Arch. Int. Med.* 84 798, 1949
- 590 Selzer, A Defects of the cardiac septums, *J A M A* 154:129, 1954.
- 591 Selzer, A., and Carnes, W H The role of pulmonary stenosis in the production of chronic cyanosis, *Am Heart J.* 45, 382, 1953
- 592 Selzer, A., Carnes, W H., Higgins, C A., and Holmes, R O. The syndrome of pulmonary stenosis with patent foramen ovale, *Am J Med* 23, 1949
- 593 Selzer, A., and Laqueur, G. L. The Eisenmenger complex and its relation to the uncomplicated defect of the ventricular septum, *A.M.A. Arch. Int. Med* 87 218, 1951
- 594 Selzer, A., and Lewis, A M The occurrence of chronic cyanosis in cases of atrial septal defect, *Am J M Sc* 218 516, 1949
- 595 Seppala, F., Heikel, P E., Kyllonen, K E J., and Sipilä, W Pulmonalatriesie bei Fallotscher Tetralogie, *Ztschr Kreislaufforsch* 45 409, 1956
- 596 Sepulveda, G., Lukas, D. S., and Steinberg, I Anomalous drainage of pulmonary veins, *Am J Med* 18 883, 1955
- 597 Sewart, M Congenital interruption of the aortic arch, *Arch. Dis. Childhood* 23-63, 1948
- 598 Shaner R F The occurrence of the aortic arch, *Arch. Dis. Childhood* 23-63, 1948

533. Pernkopf, E., and Wirtinger, R.: Das Wesen der Transposition im Gebiete des Herzens, ein Versuch der Erklärung auf entwicklungsgeschichtlicher Grundlage, *Arch. path Anat.* 295:143, 1935.
534. Perry, E. L.; Burchell, H. B., and Edwards, J. E.: Congenital communication between the left ventricle and the right atrium: Coexisting ventricular septal defect and double tricuspid orifice, *Proc Staff Meet., Mayo Clin.* 24:198, 1949.
535. Petit, R., and Déchamps, G.: A propos d'un nouveau cas de coeur triatrial, *Arch. franç. pédiat.* 12:1133, 1955.
536. Pfenning, E.: Anomale Septumbildung im linken Vorhof des menschlichen Herzens, *Arch. path Anat.* 307:579, 1940-41.
537. Pichon, E.: Étude des malformations congénitales, *Nouveau traité méd.* 10:601, 1933.
538. Platzer, W.: Zwei Fälle von Transpositionen mit funktioneller Korrektur, *Arch. path Anat.* 327:400, 1955.
539. Pollack, A. A.; Taylor, B. E.; Odel, H. M., and Burchell, H. B.: Pulmonary stenosis without septal defect, *Proc. Staff Meet., Mayo Clin.* 23:516, 1948.
540. Ponsdomenech, E. R., and Nuñez, B. V.: Heart punctures in man for Diodrast visualization of the ventricular chambers and great arteries. I Its experimental, anatomophysiological bases and technique, *Am. Heart J.* 41:643, 1951.
541. Potts, W. J.; Holinger, P. H., and Rosenblum, A. H.: Anomalous left pulmonary artery causing obstruction to right main bronchus. Report of a case, *JAMA* 155:1409, 1954.
542. Prader, A., and Rossi, E.: Blutuntersuchungen beim Morbus caeruleus, *Helvet. paediat. acta* 8:159, 1950.
543. Prior, J. T.: Congenital anomalies of the mitral valve. Two cases associated with long survival, *Am. Heart J.* 46:649, 1953.
544. Pung, S.; Gottstein, W. K., and Hirsch, E. F.: Complete transposition of great vessels in a male aged 18 years, *Am. J. Med.* 18:155, 1955.
545. Putschar, W. G. J., and Manion, W. C.: Congenital absence of the spleen and associated anomalies, *Am. J. Clin. Path.* 26:429, 1956.
546. Railsback, O. C., and Dock, W.: Erosion of the ribs due to stenosis of the isthmus (coarctation) of the aorta, *Radiology* 12:58, 1929.
547. Ramsbotham, cited by Nutzel (508).
548. Ramsbotham, *Lehrbuch und Atlas der Anatomie des Menschen*, Georg Thieme Verlag, Stuttgart, 1929.
549. Reagan, F. P.: A century of study upon the development of the eutherian vena cava inferior, *Anat. Rev. Biol.* 4:179, 1929.
550. Record, R. G., and McKeown, T.: The effect of oxygen deficiency on closure of the ductus arteriosus in the newborn guinea pig, *Clin. Sc.* 14:711, 1955.
551. Reifstein, G. H.; Levine, S. A., and Gross, R. E.: Coarctation of the aorta. A review of 104 autopsied cases of the "adult type," 2 years of age or older, *Am. Heart J.* 33:146, 1947.
552. Reinhold, J., and Rudhe, U.: Relation of the first and second heart sounds to events in the cardiac cycle, *Brit. Heart J.* 19:473, 1957.
553. Reinhold, J., Rudhe, U., and Bonham-Carter, R. E.: The heart sounds and the arterial pulse in congenital aortic stenosis, *Brit. Heart J.* 17:327, 1955.
554. Reinhold, J. D., and Nadas, A. S.: The role of auscultation in the diagnosis of congenital heart disease, *Am. Heart J.* 47:405, 1954.
555. Retzer, R.: The "moderator band" and its relation to the papillary muscles, with observations on the development and structure of the right ventricle, *Bull. Johns Hopkins Hosp.* 20:168, 1909.
556. Reynolds, G.: Ebstein's disease. A case diagnosed clinically, *Guy's Hosp. Rep.* 99:276, 1950.
557. Richards, M. R.; Merritt, K. K.; Samuels, M. H., and Langmann, A. G.: Congenital malformations of the cardiovascular system is a series of 6,053 infants, *Pediatrics* 15:12, 1955.
558. Riley, R. L.; Himmelstein, A.; Motley, H. L.; Weiner, H. M., and Courmand, A.: Studies of the pulmonary circulation at rest and during exercise in normal individuals and in patients with chronic pulmonary disease, *Am. J. Physiol.* 152:372, 1948.
559. Robb, J. S., and Robb, R. C.: The normal heart—atomy and physiology of structural units, *Am. Heart J.* 23:455, 1942.
560. Rodrigo, F. A.: The determination of the oxygenation of blood in vitro by using reflected light, *Am. Heart J.* 45:809, 1953.
561. Roesler, H.: Beiträge zur Lehre von den angeborenen Herzfehlern. IV. Untersuchungen an zwei Fällen von Isthmusstenose der Aorta, *Wien. Arch. inn. Med.* 15:521, 1928.
562. Roesler, H.: Interatrial septal defect, *Arch. Int. Med.* 54:338, 1934.
563. Roesler, H.: *Die angeborenen Herzfehler*, III, 1928.
564. Rogge, H.: *Die angeborenen Herzfehler*, II, 1928.

- sinuses with pseudocoarctation of the aorta, *Brit. Heart J.* 18, 85, 1956.
- 1943
- 630 Stoebber, H.: Ein weiterer Fall von Cor triatriatum mit eigenartig gekreuzter Mundung der Lungenvenen, *Arch. path Anat* 193 252, 1908.
- 631 Stohr, P.: Ueber den Klappenapparat in conus arteriosus der Selachier und Ganoiden, *Morphol. Jahrb.* 2, 197, 1876.
- 632 Streeter, G. L.: Developmental horizons in human embryos: Description of age group XI, 13 to 20 somites, and age group XII, 21-29 somites, *Carnegie Contrib. Embryol* 30 209, 1942.
- 633 Streeter, G. L.: Developmental horizons in human embryos: Description of age group XIII, embryos about 4 or 5 millimeters long, and age group XIV, period of indentation of the lens vesicle, *Carnegie Contrib. Embryol.* 31, 27, 1945.
- 634 Streeter, G. L.: Developmental horizons in human embryos: Description of age groups XV, XVI, XVII and XVIII, *Carnegie Contrib. Embryol* 32 133, 1948.
- 635 Streeter, G. L.: Developmental horizons in human embryos: Description of the age groups XIX, XX, XXI, XXII and XXIII, being the fifth issue of a survey of the Carnegie Collection, *Carnegie Contrib. Embryol* 34 165, 1951.
- 636 Stuart, K. L., and Flint, H. E.: Transposition of ventricles and arterial stems with cerebral abscess, *Postgrad Med J* 33 131, 1957.
- 637 Swan, H., Burchell, H. B., and Wood, E. H.: Differential diagnosis at cardiac catheterization of anomalous pulmonary venous drainage related to atrial septal defects or abnormal venous connections, *Proc. Staff Meet., Mayo Clin* 28 452, 1953.
- 638 Swan, H., Trapnell, J. M., and Denst, J.: Congenital mitral stenosis and systemic right ventricle with associated pulmonary vascular changes: frustrating surgical repair of patent ductus arteriosus and coarctation of the aorta, *Am. Heart J.* 38 814, 1949.
- 639 Swan, H., Zapata-Diaz, J., Burchell, H. B., and Wood, E. H.: Pulmonary hypertension in congenital heart disease, *Am J Med* 16 12, 1954.
- 640 Swan, H. J., Hetzel, P. S., Burchell, H. B., and Wood, E. H.: Relative contribution of blood from each lung to the left-to-right shunt in atrial septal defect, *Circulation* 14, 200, 1956.
641. Swan, H. J. C., Burchell, H. B., and Wood, E. H.: The presence of venoarterial shunts in patients with interatrial communications, *Circulation* 10 705, 1954.
642. Swan, H. J. C., Kirklin, J. W., Bicu, L. M., and Wood, E. H.: Anomalous connection of right pulmonary veins to superior vena cava with interatrial com-
643. total anomalous pulmonary venous drainage, *Proc. Staff Meet., Mayo Clin* 31, 177, 1956.
644. Swan, H. J. C., and Wood, E. H.: Anomalous connection of the pulmonary and systemic veins, *Proc. Staff Meet., Mayo Clin.* 32, 463, 1957.
645. Swenson, A.: Beitrag zur Kenntnis von dem histologischen Bau und dem postembryonalen Verschluss des ductus arteriosus Bojall, *Zschr. mikr.-anat. Forsch.* 46, 275, 1939.
646. Tandler, J.: The Development of the Heart, in Keibel and Mall, *Manual of Human Embryology* (Philadelphia: J. B. Lippincott Company, 1912).
647. Tandler, J.: Anatomie des Herzens in von Bardenheben, K.: *Handbuch der Anatomie des Menschen* (Jena: Gustav Fischer, 1913).
648. Tandler, J.: *Lehrbuch der systematischen Anatomie* (Leipzig: F. C. W. Vogel, 1926).
649. Taussig, H.: Complete transposition of the great vessels: Clinical and pathological features, *Am. Heart J.* 16 728, 1938.
650. Taussig, H.: *Congenital Malformations of the Heart* (New York: Commonwealth Fund, 1947).
651. Taussig, H., and Bauersfeld, H.: Follow-up studies on the first 1,000 patients operated on for pulmonary stenosis or atresia, *Cardiologia* 21 541, 1952.
652. Taussig, H., and Bing, R. J.: Complete transposition of the aorta and a levo-position of the pulmonary artery, *Am. Heart J.* 37 551, 1949.
653. Taylor, B. E., Knutson, J. R. B., Burchell, H. B., and Swan, H. J.:
654. Torn, G.: Radiological demonstration of right pulmonary vein opening into the superior vena cava, *Radiol. clin.* 21 336, 1952.
655. Tornell, G., and Lindgren, P.: Blood circulation during and after peripheral arteriography, *Acta radiol.* 49, 425, 1958.

- the conus and truncus arteriosus, *Am J. Anat.* 84:431, 1949.
599. Shaner, H. F.: Complete and corrected transposition of the aorta, pulmonary artery and ventricles in pig embryos, and a case of corrected transposition in a child, *Am J. Anat.* 88:35, 1951.
  600. Shephard, R. J.: The atrial pressure tracing in congenital heart disease, *Brit Heart J.* 17:225, 1955.
  601. Shepherd, J. T.; Callahan, J. A., Du Shane, J. W., Kirklin, J. W., and Wood, E. H.: Coarctation of the aorta with patent ductus arteriosus opening at the coarctation, *Am. Heart J.* 50:225, 1955.
  602. Shepherd, J. T., Edwards, J. E.; Burchell, H. B., Swan, H. J. C., and Wood, E. H.: Clinical, physiological, and pathological considerations in patients with idiopathic pulmonary hypertension, *Brit Heart J.* 19:70, 1957.
  603. Shepherd, J. T., Weidman, W. H., Burke, E. C., and Wood, E. H.: Hemodynamics in patent ductus arteriosus without a murmur, *Circulation* 11:404, 1955.
  604. Silverblatt, M. L., Rosenfeld, I., Grishman, A., and Donoso, E.: The vectorcardiogram and electrocardiogram in interatrial septal defect, *Am Heart J.* 53:380, 1957.
  605. Silverman, B. K., Nadas, A. S.; Wittenborg, M. H., Goodale, W. T., and Gross, R. E.: Pulmonary stenosis with intact ventricular septum. Correlation of clinical and physiologic data with review of operative results, *Am J Med* 20:53, 1956.
  606. Sinclair, J. G.: A five-chambered human heart, *Anat Rec* 90:41, 1944.
  607. Sjostrand, T.: Changes in the respiratory organs of workmen at an ore melting works, *Acta med scandinav*, supp 196:687, 1947.
  608. Sjostrand, T.: A method for determination of total hemoglobin content of the body, *Acta physiol. scandinav* 16:211, 1948.
  609. Sjostrand, T.: The electrocardiographic work and hypoxemia tests, *Scandinav. J Clin & Lab. Invest* 3:1, 1951.
  610. Slonim, N. B., Ravin, A., Balchum, O. J., and Dressler, S. H.: The effect of mild exercise in the supine position on the pulmonary arterial pressure of 5 normal human subjects, *J Clin Invest* 33:1022, 1954.
  611. Smith, D. E., and Matthews, M. H.: Aortic valvular stenosis with coarctation of the aorta. With special reference to the development of aortic stenosis upon congenital bicuspid valves, *Brit Heart J.* 17:198, 1955.
  612. Smith, G.: Patent ductus arteriosus with pulmonary hypertension and reversed shunt, *Brit. Heart J.* 16:233, 1954.
  613. Snellen, H. A., and Albers, F. H.: The clinical diagnosis of anomalous pulmonary venous drainage, *Circulation* 18:801, 1952.
  614. Snow, P. J. D.: Tricuspid atresia. A new radioscopic sign, *Brit. Heart J.* 14:387, 1952.
  615. Sobin, S. S., Carson, M. J., Johnson, J. L., and Baker, C. R.: Pulmonary valvular stenosis with intact ventricular septum. Isolated valvular stenosis and valvular stenosis associated with interatrial shunt, *Am Heart J.* 48:416, 1954.
  616. Sodi-Pallares, D., and Calder, R. M.: *New Bases of Electrocardiography* (St. Louis: C. V. Mosby Company, 1956).
  617. Soloff, L. A.; Stauffer, H. M., and Zatzuchni, J.: Ebstein's disease. Report of the first case diagnosed during life, *Am J. M. Sc.* 222:554, 1951.
  618. Soloff, L. A., and Zatzuchni, J.: Angiocardiographic diagnosis of cardiac septal defects with left-to-right flow, *Circulation* 14:1003, 1956.
  619. Søndergaard, T.: Coarctation of the pulmonary artery, *Dan. M. Bull.* 1:46, 1954.
  620. Soulié, P. (ed.): *Les cardiopathies Congénitales* (Paris: L'Expansion scientifique Française, 1952).
  621. Soulié, P., Chiche, P., and Voci, G.: Etude radiologique de l'infundibulum et de l'artère pulmonaire dans la tétrade de Fallot, *Arch. Radiol. et Elect.* 1951.
  622. *atomie* (1939)
  623. *'s nor-*  
*Arch*
  624. Sprague, H.: The clinical value of phonocardiography, *Circulation* 9:127, 1954.
  625. Stackelberg, H., Lind, J., and Wegelius, C.: Absence of inferior vena cava diagnosed by angiocardiography, *Cardiologia* 21:583, 1952.
  626. Stahlman, M.; Kaplan, S.; Helmsworth, J. A., Clark, L. G., and Scott, H. W.: Syndrome of left ventricular-right atrial shunt resulting from high interventricular septal defect associated with defective septal leaflet of the tricuspid valve, *Circulation* 12:813, 1955.
  627. Stauffer, H. M., and Rigler, L. G.: Dilation and pulsation of the left subclavian artery in the roentgen-ray diagnosis of coarctation of the aorta. Roentgenkymographic studies in 13 cases, *Circulation* 1:294, 1950.
  628. Steinberg, I.: Aneurysm of the aortic

- sinuses with pseudocoarctation of the aorta, *Brit. Heart J.* 18 85, 1956.
- 29 Stenberg, M., Grishman, A., and Sussman, M. L.: Angiocardiography in congenital heart disease. III. Patent ductus arteriosus, *Am. J. Roentgenol* 50 307, 1943
- 30 Stoeber, H.: Ein weiterer Fall von Cor triatriatum mit eigenartig gekreuzter Mündung der Lungenvenen, *Arch path Anat* 193 252, 1908
- 31 Stohr, P.: Ueber den Klappenapparat in conus arteriosus der Selachier und Ganoiden, *Morphol Jahrb* 2:197, 1876
- 32 Streeter, G. L.: Developmental horizons in human embryos. Description of age group XI, 13 to 20 somites, and age group XII, 21-29 somites, *Carnegie Contrib Embryol* 30 209, 1942
- 33 Streeter, G. L.: Developmental horizons in human embryos. Description of age group XIII, embryos about 4 or 5 millimeters long, and age group XIV, period of ...
- 34 ...
- 35 Streeter, G. L.: Developmental horizons in human embryos. Description of the age groups XIX, XX, XXI, XXII and XXIII, being the fifth issue of a survey of the Carnegie Collection, *Carnegie Contrib Embryol* 34 165, 1951.
- 36 Stuart, K. L., and Flint, H. E.: Transposition of ventricles and arterial stems with cerebral abscess, *Postgrad Med J* 33 131, 1957
- 37 Swan, H., Burchell, H. B., and Wood, E. H.: Differential diagnosis of cardiac catheterization of anomalous pulmonary venous drainage related to atrial septal defects or abnormal venous connections, *Proc Staff Meet., Mayo Clin* 28 452, 1953
- 38 Swan, H., Traphell, J. M. and ...
41. Swan, H. J. C.; Burchell, H. B., and Wood, E. H.: The presence of venoarterial shunts in patients with interatrial communications, *Circulation* 10:705, 1954.
42. Swan, H. J. C., Kirklin, J. W.; Becu, L. M., and Wood, E. H.: Anomalous connection of right pulmonary veins to superior vena cava with interatrial communications. Hemodynamic data in 8 cases, *Circulation* 16:54, 1957.
- 43 Swan, H. J. C., Toscano-Barboza, E., and Wood, E. H.: Hemodynamic findings in total anomalous pulmonary venous drainage, *Proc. Staff Meet., Mayo Clin* 31 177, 1956
- 44 Swan, H. J. C., and Wood, E. H.: Anomalous connection of the pulmonary and systemic veins, *Proc Staff Meet., Mayo Clin* 32 463, 1957.
- 45 Swensson, A.: Beitrag zur Kenntnis von dem histologischen Bau und dem postembryonalen Verschluss des ductus arteriosus Botalli, *Ztschr. mikr.-anat Forsch.* 46 275, 1939
- 46 Tandler, J.: The Development of the Heart, in Keibel and Mall *Manual of Human Embryology* (Philadelphia, J. B. Lippincott Company, 1912)
- 47 Tandler, J.: Anatomie des Herzens in von Bardeleben, K. *Handbuch der ...*
- 48 ...
- 49 Taussig, H.: Complete transposition of the great vessels. *Clinical and ...*
- 50 ...
- 51 Taussig, H., and Bauersfeld, R.: Follow-up studies on the first 1,000 patients operated on for pulmonary stenosis or atresia, *Cardiologia* 21 541, 1952.
- 52 Taussig, H., and Bing, R. J.: Complete transposition of the aorta and a levoposition of the pulmonary artery, *Am Heart J* 37 551, 1949
- 53 Taylor, B. E., Knutson, J. B., Burchell, H. B., Daugherty, G. W., and Wood, E. H.: Patent ductus arteriosus associated with coarctation of the aorta, *Proc. Staff Meet., Mayo Clin* 25 62, 1950
- 54 Tori, G.: Radiological demonstration of right pulmonary vein opening into the superior vena cava, *Radiol clin* 21 336, 1952
- 55 Tornell, G., and Lindgren, P.: Blood circulation during and after peripheral arteriography, *Acta radiol* 49 425, 1958



- 656: Toscano-Barbosa, E.; Brandenburg, R O., and Burchell, H. B.: Electrocardiographic studies of cases with intracardiac malformations of the atrioventricular canal, *Proc. Staff Meet., Mayo Clin.* 31:513, 1956.
657. Truex, R. C., and Copenhaver, W. M.: Histology of the moderator band in man and other mammals with special reference to the conduction system, *Am J. Anat* 80:173, 1947.
658. Tuchman, H., Brown, J. F., Huston, J. H.; Weinstein, A. B., Rowe, G. G., and Crumpton, C. W.: Superior vena cava draining into left atrium, *Am J. Med.* 21:481, 1956.
659. Ulfspærre, F.: Angiocardiography, in Mannheim (465)
660. Van Buchem, F. S. P.: Abstracts of papers, Seventh International Congress of Radiology, Copenhagen, 1953, p. 54
661. Van Buchem, F. S. P.: Dilatation of the pulmonary artery in pulmonary stenosis, *Circulation* 13 719, 1956.
662. Van Buchem, F. S. P.; Nieveen, J., Marzing, W., and van der Slikke, L. B.: Idiopathic dilatation of the pulmonary artery, *Dis Chest* 28 326, 1955
663. Van Buchem, F. S. P., van Wermeskerken, J. L., and Orie, N. G. N.: Transposition of the aorta (Taussig's syndrome), *Acta med. scandinav.* 137:66, 1950
664. Van Cleave, C. D.: A multiple anomaly of the great veins and interatrial septum in a human heart, *Anat. Rec.* 50:45, 1931.
665. Van Epps, E. F.: Primary pulmonary hypertension in brothers, *Am J Roentgenol* 78:471, 1957
666. Van Lingen, B., and Bauersfeld, S. R.: The electrocardiogram in Ebstein's anomaly of the tricuspid valve, *Am Heart J* 50:13, 1955
667. Van Lingen, B., McGregor, M., Kaye, J., Meyer, M. J., Jacobs, H. D., Braudo, J. L., Bothwell, T. H., and Elliott, G. A.: Clinical and cardiac catheterization findings compatible with Ebstein's anomaly of the tricuspid valve. A report of two cases, *Am Heart J* 43 77, 1952
668. Van Slyke, D. D., and Neill, J. M.: The determination of gases in blood and other solutions by vacuum extraction and manometric measurement, *J Biol Chem.* 61:523, 1924
669. Varnauskas, E.: Studies in hypertensive cardiovascular disease with special reference to cardiac function, *Scandinav J Clin. & Lab. Invest.* suppl 7, 1955
670. Varnauskas, E., and Werko, L.: Temporary occlusion of interatrial septal defect in man, *Scandinav. J. Clin. & Lab. Invest.* 6:51, 1954.
671. Venning, B. M.: Aneurysm of the sinuses of valsalva, *Am. Heart J.* 42:57, 1951.
672. Vineberg, A., and Gialloreti, O.: Report of a successful operation for stenosis of common pulmonary vein (cor triatriatum), *Canad. M.A.J.* 74:719, 1956
673. Vizcaino, M.; Vaquero, M., and Islas, R. P.: Interatrial communication: A study of 20 cases, *Am. Heart J.* 37:684, 1949.
674. Voci, G., Joly, F., and Carlotti, J.: Etude physiopathologique de la circulation pulmonaire dans un cas de complexe d'Eisenmenger, *Bull. mém Soc méd Hôp Paris*, p 636, 1952.
675. Vogelpoel, L., and Schrire, V.: The role of auscultation in the differentiation of Fallot's tetralogy from severe pulmonary stenosis with intact ventricular septum and right-to-left interatrial shunt, *Circulation* 11:714, 1955
676. Vogelpoel, L., Schrire, V., Nellen, M., and Goetz, R. H.: The differentiation of the tetralogy of Fallot from severe pulmonary stenosis with intact ventricular septum and right-to-left interatrial shunt, *Angiology* 8:215, 1957.
677. Wagner, J., and Graham, G. R.: Atrial septal defect in children, *Brit. Heart J* 19:318, 1957
678. Wagstoffe, W. W.: Two cases of free communication between the auricles, by deficiency of the upper part of the septum auricularum, *Tr. Path. Soc London* 19 96, 1868.
679. Wahlund, H.: Determination of the physical working capacity, *Acta med scandinav.* suppl 215, 1948
680. Wakai, C. S., and Edwards, J. E.: Developmental and pathologic considerations in persistent common atrioventricular canal, *Proc Staff Meet., Mayo Clin.* 31 487, 1956
681. Wakai, C. S., Swan, H. J. C., and Wood, E. H.: Hemodynamic data and findings of diagnostic value in nine proved cases of persistent common atrioventricular canal, *Proc Staff Meet., Mayo Clin* 31 500, 1956
682. Walmsley, T.: Transposition of the ventricles and the arterial stems, *J Anat* 65 528, 1930-31
683. Walsh, B. J., Connerty, H. V., and White, P. D.: Congenital subaortic stenosis, with deformity of the aortic valve, *Am Heart J* 25 837, 1943.
684. Welsh, T. M., and Munro, I.: Congenital stridor caused by an aberrant pulmonary artery, *AMA Arch Dis Childhood* 29:101, 1954

## REFERENCES

- 685 Waterman, D H, Samson, P. S., and Bailey, C P.: The surgery of patent ductus arteriosus. A report of the section on cardiovascular surgery, *Dis. Chest* 29: 102, 1956.
- 686 Watkins, E., Jr., and Gross, R. E.: Experiences with surgical repair of atrial septal defects, *J Thoracic Surg* 30:469, 1955
- 687 Weber. Ueber Varietaten der Venen, *Arch Anat u Physiol* 1829, p 1.
- 688 Wegelius, C., and Lind, J. The dynamics of the heart. Observations by angiocardiography, *J. Fac. Radiologists* 3:193, 1952
- 689 Wegelius, C., and Lind, J. The role of the exposure rate in angiocardiography, *Acta radiol* 39:177, 1953.
- 690 Wegelius, C., and Lind, J.. Diagnostic Evaluation of the Heart Dynamics by Angiocardiography, in *Malvern, J W* (H Hoeber, Inc)
- 691 Weidman, W H, Swan, H J C., Du Shane, J W, and Wood, E H. A hemodynamic study of atrial septal defect and associated anomalies involving the atrial septum, *J Lab & Clin Med* 50 165, 1957
- 692 Weissel, W. Beitrag zur Pathophysiologie des Lungenkreislaufs, *Cardiologia* 21 410, 1952
- 693 Weissel, W, Salzman, F., and Vetter, H. Pulmonary capillary arterial pressure pulse in man, *Brit Heart J* 14 47, 1952
- 694 Welti, J J., and Nedey, R. Un cas d'anomalie veineuse pulmonaire droite diagnostiquée sur un cliché thoracique standard Drainage dans la veine cave inférieure, *Arch mal coeur* 43 464, 1950
- 695 Werko, L., Ek, J., Bucht, H., and Karnell, J. Cardiac output, blood pressures and renal dynamics in coarctation of the aorta, *Scandinav J Clin & Lab Invest* 8 193, 1956
- 696 Werko, L., and Elhasch, H. Circulatory studies in a case of primary pulmonary hypertension, *Cardiologia* 21 403, 1952
- 697 Whitaker, W. Total pulmonary venous drainage through a persistent left superior vena cava, *Brit Heart J* 16 177, 1954
- 698 Whitaker, W., Heath, D., and Brown, J W. Patent ductus arteriosus with pulmonary hypertension, *Brit Heart J* 17 121, 1955
- 699 White, F D. *Heart Disease* (New York The Macmillan Company, 1947)
- 700 Wiederhelm, C A., and Bruce, R A. Diagnosis of central shunts from abnormalities of peripheral dye dilution curves, *Am Heart J* 54:205, 1957.
701. Wiggers, C. J.: Dynamics of ventricular contraction under abnormal conditions, *Circulation* 5:321, 1952.
- 702 Wild, J. B., Eckstein, J W., Van Epps, E. F., and Culbertson, J. W.: Three patients with congenital pulmonic valvular stenosis surviving for more than 57 years, *Am. Heart J.* 53:393, 1957.
- 703 Williams, C. B.; Lange, R. L., and Hecht, H. H.; Postvalvular stenosis of the pulmonary artery, *Am Heart J* 53:393, 1957
- 704 . . . . .
- in the duration of phases of the cardiac cycle in normal hearts as studied by electrokymograph, *Am Heart J* 40:485, 1950
705. Winchell, P., and Bashour, F.. Ventricular septal defect with aortic incompetence simulating patent ductus arteriosus, *Am J Med* 20 361, 1956
706. Wintler, S. T., Ehrenfeld, E. N., and Feldman, J. Total drainage of pulmonary veins into the right atrium, *Arch Dis Childhood* 27:539, 1952
707. Witham, A. C. Double outlet right ventricle. A partial transposition complex, *Am Heart J* 53 928, 1957.
- 708 Wittenborg, M H.; Neuhauser, E. H., and Sprunt, W H.; Roentgenographic findings in congenital tricuspid atresia with hypoplasia of the right ventricle, *Am J Roentgenol* 66 712 1951
- 709 Wittenborg, M H., Tantiwongse, T., and Rosenberg, B F. Anomalous course of left pulmonary artery with respiratory obstruction, *Radiology* 67 339, 1956
- 710 Wolke, K. Two cases of coarctation (stenosis of the isthmus) of the aorta, *Acta radiol* 18 319, 1937.
- 711 Wood, E. H. Special technics of value in the cardiac catheterization laboratory, *Proc Staff Meet, Mayo Clin* 28 58, 1953
- 712 Wood, E H., Geraci, J E.; Pollack, A A., Groom, D., Taylor, B E., Pender, J., and Pugh, D G. General and special technics in cardiac catheterization, *Proc Staff Meet, Mayo Clin.* 23 494, 1948
- 713 Wood, P. *Diseases of the Heart and Circulation* (London Eyre & Spottiswoode, Ltd., 1950)
- 714 Wood, P. Pulmonary hypertension, *Brit M Bull* 8 348, 1952
- 715 Wood, P. Round table discussion, Second European Congress of Cardiology, Stockholm, 1956.
716. Wood, P.; Magidson, O., and Wilson, P A O. Ventricular septal defect with a

656. Toscano-Barbosa, E.; Brandenburg, R. O., and Burchell, H. B.: Electrocardiographic studies of cases with intracardiac malformations of the atrioventricular canal, *Proc. Staff Meet., Mayo Clin.* 31:513, 1956.
657. Truex, R. C., and Copenhaver, W. M.: Histology of the moderator band in man and other mammals with special reference to the conduction system, *Am. J. Anat.* 80:173, 1947.
658. Tuchman, H.; Brown, J. F., Huston, J. H.; Weinstein, A. B.; Rowe, G. G., and Crumpton, C. W.: Superior vena cava draining into left atrium, *Am. J. Med.* 21:481, 1956.
659. Ulfspærre, F.: Angiocardiography, in Mannheimer (465).
660. Van Buchem, F. S. P.: Abstracts of papers, Seventh International Congress of Radiology, Copenhagen, 1953, p 54.
661. Van Buchem, F. S. P.: Dilatation of the pulmonary artery in pulmonary stenosis, *Circulation* 13:719, 1956.
662. Van Buchem, F. S. P., Nieveen, J.; Marling, W., and van der Slikke, L. B.: Idiopathic dilatation of the pulmonary artery, *Dis Chest* 28 326, 1955.
663. Van Buchem, F. S. P., van Wermeskerken, J. L., and Orie, N. G. N.: Transposition of the aorta (Taussig's syndrome), *Acta med. scandinav.* 137:66, 1950.
664. Van Cleave, C. D.: A multiple anomaly of the great veins and interatrial septum in a human heart, *Anat Rec* 50 45, 1931.
665. Van Epps, E. F.: Primary pulmonary hypertension in brothers, *Am J Roentgenol* 78 471, 1957.
666. Van Lingen, B., and Baversfeld, S. II: The electrocardiogram in Ebstein's anomaly of the tricuspid valve, *Am Heart J* 50 13, 1955.
667. Van Lingen, B., McGregor, M., Kaye, J., Meyer, M. J., Jacobs, H. D., Braudo, J. L., Bothwell, T. H., and Elliott, G. A.: Clinical and cardiac catheterization findings compatible with Ebstein's anomaly of the tricuspid valve. A report of two cases, *Am Heart J* 43 77, 1952.
668. Van Slyke, D. D., and Neill, J. M.: The determination of gases in blood and other solutions by vacuum extraction and manometric measurement, *J. Biol. Chem.* 61 523, 1924.
669. Varnauskas, E.: Studies in hypertensive cardiovascular disease with special reference to cardiac function, *Scandinav J. Clin & Lab Invest*, supp 7, 1955.
670. Varnauskas, E., and Werko, L.: Temporary occlusion of interatrial septal defect in man, *Scandinav. J. Clin. & Lab. Invest.* 6:51, 1954.
671. Venning, B. M.: Aneurysm of the sinuses of valsalva, *Am. Heart J.* 42:57, 1951.
672. Vineberg, A., and Gialloredo, O.: Report of a successful operation for stenosis of common pulmonary vein (cor triatriatum), *Canad. M.A.J.* 74:719, 1956.
673. Vizzaino, M., Vaquero, M., and Islas, II. P.: Interatrial communication: A study of 20 cases, *Am. Heart J.* 37:684, 1949.
674. Vocl, G.; Joly, F., and Carlotti, J.: Etude physiopathologique de la circulation pulmonaire dans un cas de complexe d'Eisenmenger, *Bull. mém. Soc. méd. Hôp. Paris*, p 636, 1952.
675. Vogelpeol, L., and Schrire, V.: The role of auscultation in the differentiation of Fallot's tetralogy from severe pulmonary stenosis with intact ventricular septum and right-to-left interatrial shunt, *Circulation* 11:714, 1955.
676. Vogelpeol, L., Schrire, V.; Nellen, M., and Goetz, R. H.: The differentiation of the tetralogy of Fallot from severe pulmonary stenosis with intact ventricular septum and right-to-left interatrial shunt, *Angiology* 8 215, 1957.
677. Wagner, J., and Graham, G. R.: Atrial septal defect in children, *Brit. Heart J.* 19 318, 1957.
678. Wagstoffe, W. W.: Two cases of free communication between the auricles, by deficiency of the upper part of the septum auricularum, *Tr. Path. Soc. London* 19 96, 1868.
679. Wahlund, H.: Determination of the physical working capacity, *Acta med. scandinav.*, supp 215, 1948.
680. Wakai, C. S., and Edwards, J. E.: Developmental and pathologic considerations in persistent common atrioventricular canal, *Proc. Staff Meet., Mayo Clin.* 31:487, 1956.
681. Wakai, C. S., Swan, H. J. C., and Wood, E. H.: Hemodynamic data and findings of diagnostic value in nine proved cases of persistent common atrioventricular canal, *Proc. Staff Meet., Mayo Clin.* 31 500, 1956.
682. Walmsley, T.: Transposition of the ventricles and the arterial stems, *J. Anat.* 65 528, 1930-31.
683. Walsh, B. J., Connerty, H. V., and White, P. D.: Congenital subaortic stenosis, with deformity of the aortic valve, *Am. Heart J.* 25 837, 1943.
684. Welsh, T. M., and Munro, I. B.: Congenital stridor caused by an aberrant pulmonary artery, *AMA Arch. Dis. Childhood* 29:101, 1954.

# Index

## A

**ANASTOMOSES**, intersubcardinal, 11

**ANESTHESIA**  
for angiocardiology, 130  
for cardiac catheterization, 130

**ANEURYSM**  
aortic sinus, with communication to right ventricle, 576-581  
intercostal, 631  
postoperative, of right ventricle, 235

**ANGIOCARDIOGRAPHY**, 124  
anesthesia, 130  
apparatus, 125, 130  
catheters, 124  
complications, 132  
contrast medium, 128  
injection pressure and rate, 124, 128

current intensity, 130  
electrocardiogram with, 130  
exposure  
marking, 130  
time, 130

extrasystole during, 130  
film changer, serial, 130  
projections, 130  
roentgen apparatus and tubes, 130  
selective, 124  
of left heart, 128, 131  
syringe (automatic) for, 128  
venous, 124

**ANIMALS** (LOWER VERTEBRATES) heart in, 48

**ANULUS FIBROSUS**  
left, 78  
right, 64

**ANOMALOUS DRAINAGE**, see Pulmonary veins, anomalous drainage

**AORTA**  
anatomy, 98  
bulb of, 98

coarctation, see Coarctation of aorta  
development, 62  
normal, electrokymogram of, 110

over riding  
in tetralogy of Fallot, 248, 302

in ventricular septal defect, 355, 387  
persistence of communication with pulmonary artery, 39

valve  
cusps, 98  
terminology, 98  
vascular anomalies  
embryology, 63  
in tetralogy of Fallot, 305

**AORTAE**  
dorsal, 62  
ventral, 62  
**AORTIC ARCH**  
definitive, 63  
development, 62  
electrocardiogram of, 113  
infundibular dilatation, 340, 546

in patent ductus arteriosus, 540

right sided, 168  
vascular ring, 644

**AORTIC CHANNEL**, 38

**AORTIC INCOMPETENCE**  
with aortic stenosis, 647, 650, 663, 675

in coarctation of aorta, 584, 618, 630

**AORTIC PULMONARY SEPTAL DEFECT**, 39

**AORTIC SINUS ANEURYSM**, with communication to right ventricle, 576-581

anatomy, 576, 580  
angiocardiology, 581  
cardiac catheterization, 579  
cardiac findings, 576  
electrocardiology, 576, 578

phonocardiography, 576  
roentgenologic examination, 578

**AORTIC STENOSIS**, valvular and subvalvular, 41, 647-675

anatomy, 658, 673  
angiocardiology, 671  
arterial pulse curve, 650  
in atrial septal defect, 432  
blood pressure, 650  
cardiac catheterization, 664  
clinical features, 648  
differentiation of valvular and subvalvular, 648, 650

electrocardiology, 653  
electrocardiography, 661  
exercise tolerance tests in, 105

left ventricle in, 92  
physical development, 648  
physical signs, 648  
physical working capacity, 648

prognosis, 648  
roentgenologic examination, 653

sex incidence, 648

**AORTIC VALVE**  
anatomy, 98  
bicuspid, 583

**AORTOGRAPHY**  
retrograde brachial, 616  
thoracic, 128

catheter insertion for, 119, 616

in coarctation of aorta, 616  
in patent ductus arteriosus, 564

**ARTERIAL PULSE**  
in aortic stenosis, 650  
of collaterals in coarctation of aorta, 587  
in patent ductus arteriosus, 559  
piezoelectric recording in aortic stenosis, 650

- note on acyanotic Fallot's tetralogy, Brit. Heart J. 16:387, 1954.
717. Wright, J. L., Burchell, H. B., Kirklin, J. W., and Wood, E. H.: Congenital displacement of the tricuspid valve (Ebstein's malformation): Report of a case with closure of an associated foramen ovale for correction of the right-to-left shunt, Proc. Staff Meet., Mayo Clin 29: 278, 1954.
  718. Wyman, S. M.: Congenital absence of a pulmonary artery: Its demonstration by roentgenography, Radiology 62:321, 1954.
  719. Yater, W. M., and Shapiro, M. J. Congenital displacement of the tricuspid valve (Ebstein's disease). Review and report of a case with electrocardiographic abnormalities and detailed histologic study of the conduction system, Ann Int Med 11:1042, 1938.
  720. Yu, P. N., Lovejoy, F. W., Joos, H. A., Nye, R. E., Beatty, D. C., and Simpson, J. H. Studies of pulmonary hypertension: VI. Pulmonary "capillary" pressure in various cardio-pulmonary diseases at rest and under stress, Am Heart J. 49: 31, 1955.
  721. Zacharioudakis, S. C., Terplan, K., and Lambert, E. C.: Ventricular septal defects in the infant age group, Circulation 16:374, 1957.
  722. Zdansky, E.: *Röntgendiagnostik des Herzens und der grossen Gefässe Zweite auflage* (Vienna: Springer-Verlag, 1949).
  723. Ziegler, R. F.: Circulation time determinations from the right ventricle, Circulation 4:905, 1951.
  724. Ziegler, R. F.: *Electrocardiographic Studies in Normal Infants and Children* (Springfield, Ill.; Charles C Thomas, Publisher, 1951).
  725. Ziegler, R. F.: The importance of patent ductus arteriosus in infants, Am. Heart J. 43:553, 1952.
  726. Ziegler, R. F.: The genesis and importance of the electrocardiogram in coarctation of the aorta, Circulation 9:371, 1954.
  727. Zijlstra, W. G.: *Communications* Netherla

# COCARCATION OF AORTA, 582-543

of abdominal aorta, 588, 589,

III

"adult" type, 582, 583

anatomy, 582, 584, 615

angiocardiology, 615

aortic incompetence in, 584,

618, 630

blood pressure, 587, 643

cardiac catheterization, 608

cardiac failure in, 584

classification, 582, 615

clinical features, 584

complicating malformations,

583, 584, 615

electrocardiography, 589

electrocardiography, 600

femoral pulse, 587

with fetal type of circulation

through patent ductus,

583, 608, 631

angiocardiology, 638

associated malformations,

633, 636, 643

cardiac catheterization, 637

prognosis, 643

roentgenologic examina-

tion, 634, 637

"infantile" type, 582, 583

intercostal aneurysm in, 631

jet in, 616

localization of stenosis, 593

mediastinum deformation in,

590, 592, 595

mitral incompetence in, 584

mitral stenosis in, 589

patent ductus arteriosus in,

582, 615, 618, 631, 641

phonocardiography, 589

physical development, 584

physical signs, 587

physical working capacity,

586

retinal changes 589

roentgenologic examination,

590

sex incidence, 584

thoracic aortography, 616

CONOVENTRICULAR SULCUS, 38

CONTRAST MEDIUM FOR ANGIO-

CARDIOGRAPHY, 128

injection

pressure and rate, 124, 128

in pulmonary stenosis, 201,

217

leakage from right ventricle

to atrium, 217

syringe for, 128

test for hypersensitivity, 133

COVUS (fetal), 18, 38

developmental defects, 39

ridges, 38, 41

defects, 39, 45

dextrodorsal, 44, 387

sinistroventral, 44

CONUS (infundibulum)

of left ventricle, 92

of right ventricle, 64, 83, 87

# CORONARY ARTERIES, anatomy,

98

## CORONARY SINUS

anatomy and embryology, 14,

64

communication with left atrium,

485-489

## CORONARY VEINS: anatomy, 98

COR TRIATRIUM, 168

## CRISTA SUPRAVENTRICULARIS

anatomy and embryology, 44,

64, 83

in infundibular stenosis, 224

parietal band anomaly, 45

septal band, 44, 83

## CRISTA TERMINALIS anatomy

and embryology, 33

## CUSHIONS

of atrioventricular canal, See

Endocardial cushions

endocardial, See Endocardial

cushions

## CYANOSIS in tetralogy of Fal-

lot, 249, 250

## II

## DIVERTICULUM of right ven-

tricle, 571

## DUCTS OF COVIER embryology,

1

## DUCTUS ARTERIOSUS

closure

delayed by anoxia, 531

normal, 530

embryology, 63

skodiatic hypothesis, 583

## DUCTUS ARTERIOSUS, PATENT,

530-575

anatomy, 531

angiocardiology, 564

associated malformations,

546

blood-gas analyses, error in

interpretation, 557

cardiac catheterization, 532,

554

clinical features, 532

and coarctation of aorta, 582,

615, 618, 631, 641

continuous murmur, 534, 538,

554

lacking, 535, 559

electrocardiology, 539

electrocardiography, 551

hemodynamics during exer-

cise, 562

phonocardiography, 534

physical development, 532

physical signs, 534

pulmonary artery pressure,

557

after operation, 559

and pulmonary hypertension,

546, 557

and pulmonary stenosis, 561

roentgenologic examination,

539

and tetralogy of Fallot, 253

uncomplicated, 540

# DUCTUS VENOSUS ARANTII, II

## II

## ERSTEIN'S MALFORMATION of

tricuspid valve, 678-696

anatomy, 678

angiocardiology, 692

cardiac catheterization, 690

clinical features, 680

early embryonic develop-

mental theory, 57

electrocardiology, 681

electrocardiography, 687

foramen ovale in, 679

peripheral edema in, 681

phonocardiography, 680

physical signs, 680

roentgenologic examination,

681

## EISENHANGER'S COMPLEX, 339

## ELECTROCARDIOGRAPHY, 104

with angiocardiology, 130

apparatus with phonocardi-

gram, 102

in exercise tolerance tests,

103

## ELECTROKYMOGRAPHY, 108

apparatus, 108

normal tracings, 110

phonocardiogram with, 109

relationship, 110

## EMBRYOLOGY, 1-63

great veins, 1-16

pulmonary veins, 14

sinus region, 12

systemic veins, 1

heart, 16-62

atria and atrioventricular

canal, 19

closure of interventricular

foramen, 41

conus septum and truncus

arteriosus, 38

ventricular septum, 31

large arteries, 62-63

## EMBRYOPATHY, in authors'

cases, 135

## ENDOCARDIAL CUSHIONS, 19, 36,

41, 56

defects, 413, 415

malformation, 39

## ENDOCARDIAL FIBROELASTOSIS,

752

## ENDOCARDITIS, BACTERIAL, 583,

584, 648

## ERGOMETER, BICYCLE, 105, 106

Esophagus compression by

vascular ring, 644

## EUSTACHIAN VALVE, 33

## EXERCISE TOLERANCE TESTS, 105

in presence of shunt, 117

## F

## FIBROELASTOSIS, ENDOCARDIAL,

752

## FLUOROSCOPY, 107

for positioning of catheter,

125

**ARTERIAL PULSE** (*Cont*)  
**ARTERIAL PUNCTURE**, technique, 118  
**ARTERIES**, *see also* specific vessels  
     development, 62  
     large, embryology, 62  
**ATRESIA**, *see* Mitral, Pulmonary and Tricuspid atresia  
**ATRIA**  
     appendage, anatomy, 64, 78  
     common, 411  
     development, 18, 19  
     electrokymogram of, 113  
     embryology, 14  
     *left*  
         communication with coronary sinus, 485-489  
         double, 26  
         enlargement in coarctation of aorta, 600  
         enlargement in mitral stenosis, 754, 756  
         enlargement in patent ductus arteriosus, 540  
         enlargement in ventricular septal defect, 364  
         normal, 75, 108  
         oblique vein of, 4, 12  
         rudimentary septum formations, 34  
         strands in, 34  
     in lower vertebrates, 54, 60  
     *right*  
         normal, 64, 107  
         oxygen saturation, 123  
     third, 22, 167 f  
**ATRIAL SEPTAL DEFECT**, 409-471  
     anatomy, 409  
     angiocardiology, 450  
         technique for left to right shunt, 125  
     balloon catheter in diagnosis, 445  
     cardiac catheterization  
         in diagnosis, 443  
         interatrial pressure relations, 437  
         PCA pressure, 443  
     classification, 411  
     clinical features, 417  
     common atrium, 411  
     complicating anomalies, 409, 416  
     electrocardiography, 424  
     electrokymography, 434  
     embryology, 21, 33  
     foramen ovale defect, 413, 447, 455  
     hemodynamics during exercise, 449  
     left atrium in, 429  
     mitral stenosis with, 409, 417, 432, 449  
     ostium primum defects, 413, 416, 424  
     angiocardiology, 453, 461  
     cardiac catheterization, 447  
     differentiation from per-

sistent ostium atrioventricular commune, 416  
     electrocardiography, 424, 425  
     roentgenologic examination, 429  
     PCA pressure, 443  
     phlebogram, 419  
     phonocardiography, 419, 423  
     physical development, 417  
     physical signs, 419  
     physical working capacity, 417  
     pressure relations, interatrial, 437  
     pulmonary hypertension in, 429  
     with pulmonary stenosis, 138, 416, 420  
     pulmonary vascular resistance, 447  
     roentgenologic examination, 425  
     shunts  
         left to right, 409, 442  
         mixed, 442  
         right to left, 437, 441, 442  
         volume of, 443  
     sinus venosus defect, 413, 447, 461  
     persistence of vestibule, 33  
**ATRIAL SEPTUM**  
     in lower vertebrates, 54, 60  
**ATRIOVENTRICULAR CANAL**, 19, 44  
     common, 415  
     persistent, 415  
**ATRIOVENTRICULAR CUSHIONS**, *see* Endocardial cushions  
**ATRIOVENTRICULAR VALVES**, *see* Mitral and Tricuspid valve  
**AURICLE**, *see* Atria  
**AURICULAR APPENDAGE**  
     left, 78, 108  
     right, 64, 107  
**A-V BLOCK**  
     in corrected transposition of great vessels, 807  
     ventricular septal defect and, 351  
**AZYGOS VEIN**  
     accessory hemiazygos, 12  
     anomalies, 527  
     embryology, 11

## B

**BANDS**  
     moderator, of right ventricle, 87  
     parietal, of right ventricle  
         abnormal, 224, 283  
         normal, 44, 83  
     septal, anatomy, 44, 83  
**BLOOD FLOW**  
     calculations in catheterization, 116  
     pressure loss of velocity, 119, 182, 344, 449

**BLOOD-GAS ANALYSIS**  
     in atrial septal defect, 443  
     in cardiac catheterization, 116

**BULB**  
     of aorta, 98  
     of pulmonary artery, 91  
**BULBUS CORDIS**, 18, 60  
     in lower vertebrates, 54, 56  
**BUNDLE-BRANCH BLOCK**  
     in atrial septal defect, 424  
     in coarctation of aorta, 590  
     in ventricular septal defect, 351

## C

**CARDIAC CATHETERIZATION**, *see* Catheterization

**CARDIAC VEINS**, 98

**CARDINAL VEINS**  
     anterior  
         communication with left atrium, 485  
         embryology, 1, 12  
         persistent (strands), 12  
         posterior, embryology, 1, 4, 9  
**CASE MATERIAL** (authors'), 134  
**CATHETER PASSAGE THROUGH DIFFERENT COMMUNICATIONS**  
     abnormally drained pulmonary veins, 515  
     ductus arteriosus, 556, 743  
     interatrial, 189, 279, 444, 709  
     interventricular, 279, 369

**CATHETERIZATION, CARDIAC**, 115  
     anesthesia, 130  
     apparatus for pressure recording, 115  
     blood flow calculations, 116  
     blood-gas analyses, 116  
     catheter insertion, 118  
     complications, 132  
     normal values, 119  
     pressure recording  
         artifacts, 120  
         frequency response, 115  
         manometer, 115  
         normal values, 119  
         time lag, 116  
     shunt, calculations, 116

**CATHETERS**  
     for angiocardiology, 124  
         knotting of, 132  
         position in right ventricle, 125  
     for cardiac catheterization, 118  
     insertion technique, 118  
     with manometer, 115  
     position, 120

**CHIARI'S NET**, 33

**CIRCULATORY SYSTEM** embryology, 1-63

**CLAQUEMENT AORTIQUE PROTO-SYSTOLIQUE**, 589, 650

OXYGEN SATURATION

- in anomalous drainage of pulmonary veins, 495
- in atrial septal defect, 442, 443
- determinations in catheterization, 116
- normal values, 123
- in presence of shunt, 117, 123
- in ventricular septal defect, 372

P

PAPILLARY MUSCLES anatomy, 83, 92

PARIAL BAND of right ventricle

- abnormal, 224, 283
- normal, 44, 83

PATENT DUCTUS ARTERIOSUS, see Ductus arteriosus patent

PCA PRESSURE

- in atrial septal defect, 443
- in primary pulmonary hypertension, 828

PCV PRESSURE

- in aortic stenosis, 671
- in coarctation of aorta, 615
- in mitral incompetence, 769
- in patent ductus arteriosus, 561
- in primary pulmonary hypertension, 828
- in ventricular septal defect, 372

PERABODIL-DIODRASE for angiocardiology, 128, 130

PERICARDIUM

- defect, 571
- reflection, anatomy, 91

PULBOGRAM in atrial septal defect, 419

PHONOCARDIOGRAPHY, CALIBRATED, 101

"ear-like" tracing, 101

electrocardiography with, 102

electrokymography with, 109

relationship, 110

filters, 101

attenuation curves, 101

microphone, 101

normal values, 103

recording apparatus, 101

recording technique, 102

PHYSICAL WORKING CAPACITY, 105

PORTAL VEIN, embryology, 8

PRECORBIUM palpation, in pulmonary stenosis, 145

PRESSURE RELATION, interatrial

in atrial septal defect, 437

in pulmonary stenosis with normal aortic root, 187, 189

in tetralogy of Fallot, 279

in transposition of great vessels, 786

PSEUDOTRUNCUS, 248, 328, 330

PULMONARY ARTERY

- anatomy and embryology, 63, 83, 91

atresia, 248, 264, 328

branches, stenosis or atresia of, 244-247

bulb, 91

"idiopathic" dilatation, 831-833

angiocardiology, 833

cardiac catheterization, 831-833

electrocardiography, 831, 833

physical findings, 831

roentgenologic examination, 833

normal, electrokymogram of, 110

orifice, 64

oxygen saturation, 123

persistence of communication with aorta, 39

pressure recording, 119

respiratory distress from anomaly of, 646

unilateral, 337

PULMONARY ATRESIA WITH INTACT VENTRICULAR SEPTUM, 236-243

PULMONARY CHANNEL embryology, 38

PULMONARY HYPERTENSION, see also Pulmonary hypertension, primary

in aortic sinus aneurysm, 579

in atrial septal defect, 448

in coarctation of aorta, 615

in mitral incompetence, 769

in mitral stenosis, 754

in patent ductus arteriosus, 546, 557

in persistent ostium athroventriculare commune, 478

in Taussig-Bing complex, 799

in ventricular septal defect, 339, 371

working capacity in, 373

PULMONARY HYPERTENSION, PRIMARY, 821-830

angiocardiology, 830

cardiac catheterization, 826

clinical features, 821

electrocardiography, 822

electrokymography, 825

foramen ovale in, 827

phonocardiography, 822

physical signs, 822

roentgenologic examination, 823

PULMONARY INCOMPETENCE, 676-677

in atrial septal defect, 422

PULMONARY STENOSIS, see also Pulmonary stenosis with normal aortic root

in anomalous drainage of pulmonary veins, 495

with atrial septal defect, 416

"functional" or "relative" with atrial septal defect, 420

and patent ductus, 561

with tricuspid stenosis, 728

with ventricular septal defect, 187, 191, 226, 338, 344

and right to left shunt, see Tetralogy of Fallot

PULMONARY STENOSIS WITH NORMAL AORTIC ROOT, 136-235

angiocardiology in, 191

and atrial septal defect, 138

cardiac catheterization, 180

cardiac findings, 145

changes in ventricular curve, 185

classification, 138

clinical features, 139

combined, cardiac catheterization, 182, 184

diagnosis of types, 182

differentiation from tetralogy of Fallot, 138, 139, 187, 189, 218, 278

electrocardiography, 150

electrokymography, 158

foramen ovale in, 187, 189

hemodynamics, 139

during exercise, 190

infundibular, 60, 162

anatomy, 138, 137

angiocardiology, 228

cardiac catheterization, 182

cardiac findings, 146, 148, 149

classification, 224

electrokymography, 176

hemodynamics, 185

morphologic background, 222

phonocardiography, 148

roentgenologic examination, 164

terminology, 184

left heart in, 222

malformations with, 138

membrane in

supraaortic, 149

valvular, 191, 217

murmurs, 145

phonocardiography, 146

physical development with, 142

physical signs, 145

physical working capacity, 144

precordial palpation, 145

pressure recording

in right atrium, 186

in right ventricle, 186

roentgenologic examination, 153

septal defects, 138

shunts with, 138, 187, 189

sounds, 145



## FORAMEN

interventricular, 36

closure, 36, 41

of Panizza, 62

## FORAMEN OVALE

with anomalous pulmonary veins, 511, 522

closure, 22

defect, 413, 447, 455

in Ebstein's malformation, 679

embryology, 22

in mitral atresia, 738

in mitral incompetence, 760

patent, significance, 409

primitive, embryology, 21

in pulmonary hypertension (primary), 827

in pulmonary stenosis with normal aortic root, 187, 189

in tetralogy of Fallot, 249, 279

in transposition of great vessels, 772

in tricuspid atresia, 697

in tricuspid stenosis, 727, 728

## FORAMEN PRIMUM, 19

persistent, 22

## FORAMEN SECUNDUM, 19, 21

FRICTION LOSS due to flow, 345

## G

GRAHAM STEELL MURMUR, 422

GREAT VESSELS transposition, *see* Transposition of great vessels

## H

## HEART

anatomy and physiology, 64-100

development, 16

embryology, 1

in lower vertebrates, 48

volume, calculations, 108

## HEART DISEASE, CONGENITAL

classification, 134

incidence, 134

## HEMIAZYGOS VEIN

anomalies, 527

embryology, 11

## HEMORHECTOR, 116

HEPATIC VEINS embryology, 4, 8

HEREDITY in authors' cases, 135

HYPERTENSION, PULMONARY, *see* Pulmonary hypertension

## I

INFUNDIBULAR STENOSIS, *see* under Pulmonary stenosis with normal aortic root

## INFUNDIBULUM

of aortic arch, 540

of left ventricle, 92

of right ventricle, 83, 91

INNOMINATE VEINS: embryology, 1, 4

INTRATRIAL DEFECTS, 21

*see also* Atrial septal defect

INTRATRIAL PRESSURE RELATIONS

in atrial septal defect, 437

in tetralogy of Fallot, 279

in transposition of great vessels, 786

INTERCOSTAL VEINS: first, embryology, 4

INTERVENTRICULAR DEFECTS, 36  
*see also* Ventricular septal defect

## L

LAMINARY FLOW, 123

LIMBUS FOSSAE OVALIS, 22

## LIVER

fetal circulation, 4, 8

pulse in tricuspid atresia, 700

LUTENBACHER'S SYNDROME, 409, 417, 422, 432, 449

## M

MALADIE DE ROGER, 338

MAMMARY ARTERIES, in coarctation of aorta, 596, 618

MANOMETER for cardiac catheterization, 115

MEDIASTINUM deformation in coarctation of aorta, 590, 592, 595

MESENTERIC VEIN, 8

MITRAL ATRESIA, 738-751

angiocardiology, 743

cardiac catheterization, 742

cardiac findings, 739

clinical features, 738

electrocardiography, 739

foramen ovale in, 738

roentgenologic examination, 740

MITRAL INCOMPETENCE, 760-771

angiocardiology, 770

cardiac catheterization, 769

cardiac findings, 760

clinical features, 760

in coarctation of aorta, 584

in corrected transposition of great vessels, 804

electrocardiography, 760

electrocardiography, 769

foramen ovale in, 760

in persistent ostium atrioventriculare commune, 472

roentgenologic examination, 761

MITRAL STENOSIS, 752-759

anatomy, 754, 758

angiocardiology, 754, 756

with atrial septal defect, 409, 417, 432, 449

cardiac catheterization, 754, 756

cardiac findings, 754, 756

in coarctation of aorta, 589

electrocardiography, 754, 756

roentgenologic examination, 754, 756

MITRAL VALVE

anatomy, 78

malformations, 415

MODERATOR BAND, 87

MURMURS

continuous

in aortic sinus aneurysm, 576

in patent ductus arteriosus, 534, 538, 554, 589

in tetralogy of Fallot, 253

diastolic

in aortic incompetence, 650

in atrial septal defect, 422

in coarctation of aorta, 589

in Ebstein's disease, 680

Graham Steell, 422

in mitral incompetence, 760, 761

in mitral stenosis, 754

in primary pulmonary hypertension, 822

in ventricular septal defect, 349, 350

systolic

in atrial septal defect, 419

physiologic, 104

in ventricular septal defect, 346, 349, 350, 351

## N

NORLANDER, OLOF, 130

## O

OBLIQUE VEIN of left atrium, 4, 12

OMPHALOMESENTERIC VEINS embryology, 1, 4, 8

OSTIUM ATRIOVENTRICULARE COMMUNE, PERSISTENT, 56, 472-484

angiocardiology, 479

cardiac catheterization, 478

cardiac findings, 473

clinical features, 472

differentiation from ostium primum defects, 416

electrocardiography, 473

roentgenologic examination, 474

OSTIUM INFUNDIBULI anatomy, 83

OSTIUM PRIMUM defects, *see* under Atrial septal defect

embryology, 19

OSTIUM VENOSUM anatomy, 87

OXYGEN analyses in cardiac catheterization, 116

SUBCARDINAL VEINS. embryology, 9,  
 SUBCARDINAL VENOUS SINUS: embryology, 11  
 SUBCLAVIAN VEINS. embryology, 1  
 SULCUS conoventricular, 38

## T

TAUSSIG-BING COMPLEX, 638, 791  
 TECHNIQUES, 101-131  
   for anesthesia, 130  
   angiocardiology, 124  
   calibrated phonocardiography, 101  
   cardiac catheterization, 115  
   electrocardiography, 104  
   electrokymography, 108  
   exercise tolerance tests, 105  
   roentgenologic examination, 106  
 TETRALOGY OF FALLOT, 248-329  
   anatomy, 248, 282  
   angiocardiology examination, 288  
   morphologic background, 282  
   arterial oxygen saturation, 278  
   cardiac catheterization, 278  
   clinical features, 249  
   crista supraventricularis in, 224  
   differentiation from pulmonary stenosis with normal aortic root, 138, 139, 187, 189, 248, 278  
   electrocardiography, 255  
   electrokymography, 273  
   foramen ovale in, 249, 279  
   hemodynamics, 249  
   during exercise, 280  
   interatrial shunt, right to left, 279  
   with patent ductus arteriosus, 253  
   physical development, 249  
   physical signs, 252  
   physical working capacity, 250  
   with pulmonary atresia, 248, 249  
   roentgenologic examination, 255  
   and tricuspid stenosis, 728, 731, 735  
 THEBESIAN VALVE embryology, 33  
 THORACIC AORTOGRAPHY, 128  
 TRABECULAE CARNEAE, 34  
 TRACHEA compression by vascular ring, 644  
 TRANSPOSITION OF GREAT VESSELS, 772-802  
   complete, 772  
   anatomy, 772  
   angiocardiology, 787

associated malformations, 772  
 cardiac catheterization, 785  
 clinical features, 774  
 electrocardiography, 776  
 foramen ovale in, 772  
 physical development, 774  
 physical signs, 774  
 roentgenologic examination, 776  
 shunts, direction of, 786  
 corrected, 803-820  
   angiocardiology, 820  
   associated malformations, 803  
   cardiac catheterization, 814  
   clinical features, 807  
   electrocardiography, 807  
   physical signs, 807  
   roentgenologic examination, 810  
 incomplete (Taussig-Bing complex), 791  
   angiocardiology, 801  
   cardiac catheterization, 799  
   clinical features, 798  
   physical signs, 798  
   roentgenologic examination, 799  
 TRICUSPID ATRESIA, 697-726  
   anatomy, 703, 707, 715  
   angiocardiology, 709  
   cardiac catheterization, 706  
   clinical features, 697  
   electrocardiography, 700  
   foramen ovale in, 697  
   liver pulse in, 700  
   physical signs, 699  
   roentgenologic examination, 700  
 TRICUSPID INCOMPETENCE  
   in Ebstein's malformation, 680  
   in persistent ostium atrioventriculare commune, 472  
   in ventricular septal defect, 400  
 TRICUSPID ORIFICE anatomy, 75  
 TRICUSPID STENOSIS, 727-737  
   anatomy, 727, 729  
   angiocardiology, 733  
   cardiac catheterization, 731  
   cardiac findings, 727  
   clinical features, 728  
   electrocardiography, 728  
   foramen ovale in, 727  
   roentgenologic examination, 728  
 TRICUSPID VALVE  
   anatomy, 75, 83  
   Ebstein's malformation, see Ebstein's malformation of tricuspid valve malformations, 415  
 TRILOGY OF FALLOT, 138  
 TRUNCUS AORTICUS, 248, 330  
   embryology, 18, 38  
   in lower vertebrates, 56, 60

persistent, 39, 330-337  
   angiocardiology, 337  
   cardiac catheterization, 331  
   classification, 330  
   classified as tetralogy of Fallot, 248, 330  
   electrokymography, 332  
   embryology, 39  
   physical signs, 331  
   roentgenologic examination, 331  
 TUMOR- in pulmonary stenosis, 191

## U

UMBILICAL VEINS. embryology, 1, 9  
 UKROGAFIN<sup>®</sup> for angiocardiology, 130  
 UKOKOV for angiocardiology, 128

## V

VALVES, see specific structures  
 VALVULOTOMY aneurysm in right ventricle after, 235  
 VASCULAR LESIONS pulmonary, 339, 821  
 VASCULAR MARKING  
   in abnormal drainage of pulmonary veins, 492  
   in atrial septal defect, 425  
   in Ebstein's malformation, 681  
   in patent ductus arteriosus, 540  
   in persistent ostium atrioventriculare commune, 474  
   in persistent truncus arteriosus, 332  
   in pulmonary stenosis, 157, 164  
   in tetralogy of Fallot, 261  
   in transposition of great vessels, 777  
   in tricuspid atresia, 702  
   in ventricular septal defect, 351  
 VASCULAR RESISTANCE, 118  
 VASCULAR RING, 644-646  
 VEINS, see also specific vessels  
   anomalies, 4, 9, 12, 527  
   development, 1  
   of Marshall, 12  
   systemic, anomalous, without right to left shunt, 527  
 VENAE ADHESENTES. embryology, 8  
 VENAE CAVAE  
   anatomy, 64  
   double, 4  
   inferior  
     absence of superior part, 12  
     embryology, 4  
     primitive, 12

**PULMONARY STENOSIS WITH NORMAL AORTIC ROOT**  
(Cont.)  
supravalvular  
angiocardiology, 222  
electrokymography, 176  
roentgenologic examination, 162  
and tetralogy of Fallot, 138, 139, 187, 189.  
**tumor in orifice in, 191**  
**valvular**  
anatomy, 136, 191  
angiocardiology, 191  
cardiac catheterization, 182, 184  
cardiac findings, 146, 149  
cusp fusion, 191, 215  
electrokymography, 168  
phonocardiography, 146  
roentgenologic examination, 153  
ventricular pressure curves, 185  
and ventricular septal defect, 138  
withdrawal curves in catheterization, 182, 184

**PULMONARY STENOSIS WITH VENTRICULAR SEPTAL DEFECT AND RIGHT TO LEFT SHUNT, see Tetralogy of Fallot**

**PULMONARY VALVE**  
anatomy, 91  
congenital absence, 676  
terminology, 91

**PULMONARY VASCULAR RESISTANCE, increased**  
in atrial septal defect, 448  
in patent ductus arteriosus, 557  
in primary pulmonary hypertension, 830  
in ventricular septal defect, 339, 350, 367, 371

**PULMONARY VEINS**  
anatomy and embryology, 14, 75  
common, 14  
dilatation, 26  
sphincters, 83

**PULMONARY VEINS, ANOMALOUS DRAINAGE, 490-529**  
into azygos vein, 515, 524  
complete, 490  
anatomy, 490  
angiocardiology, 506  
cardiac catheterization, 495  
cardiac findings, 491  
clinical features, 490  
electrocardiology, 492  
electrokymography, 515  
hemodynamics during exercise, 506  
roentgenologic examination, 492  
into coronary sinus, 495, 507

**embryology, 15**  
into inferior vena cava, 511, 522  
into innominate vein, 515  
into left superior vena cava, right atrium, and right superior vena cava, 527  
partial, 507  
anatomy, 507  
angiocardiology, 522  
cardiac catheterization, 515  
cardiac findings, 511  
clinical features, 511  
electrocardiology, 511  
electrokymography, 515  
roentgenologic examination, 511  
into persistent left superior vena cava, 492, 506  
into right atrium, 495, 507, 515, 522, 527  
into right superior vena cava, 522  
into superior vena cava, 513, 515

**PULSE CURVE arterial, in aortic stenosis, 650**

## R

**RIBS** notching of, 596

**ROENTGENOLOGIC ANATOMY AND PHYSIOLOGY, 64-100**  
coronary arteries, 98  
coronary veins, 98  
left atrium, 75  
left ventricle, 92  
right atrium, 64  
right ventricle, 83

**ROENTGENOLOGIC EXAMINATION, 106**  
apparatus for angiocardiology, 130  
criteria, 107  
intensifying screens, 106  
physical factors, 106  
plain film technique, 106

**ROTATION ANOMALY, 804**

## S

**SEMILUNAR VALVES**  
anatomy, 87, 91  
embryology, 39  
terminology, 92

**SEPTUM PRIMUM**  
defects, 22, 413, 429, 451, 472  
development, 19

**SEPTUM SECUNDUM**  
defects, 413, 429, 451  
development, 19, 21, 34

**SEPTUM SPURIOUS, 33, 34**

**SHUNTS**  
calculations in catheterization, 116, 123  
exercise tolerance tests in, 105, 117

**SINUS VENOSUS**  
anatomy and embryology, 1, 12, 18, 26, 64

defects, 413, 447, 461  
in lower vertebrates, 54, 56  
persistence of vestibule, 33  
and right atrium, 64  
subcardinal, 11  
valve (venous valves), embryology, 26

**SITUS INVERSUS VISCERUM, with corrected transposition of great vessels, 803**

**SOUNDS**  
**auricular**  
in gallop rhythm, 822  
in primary pulmonary hypertension, 822  
in tricuspid stenosis, 734  
**early systolic**  
in aortic stenosis, 650  
in atrial septal defect, 419  
in coarctation of aorta, 589  
in idiopathic dilatation of pulmonary artery, 832, 833  
in primary pulmonary hypertension, 822  
in Taussig-Bing complex, 798  
in ventricular septal defect, 349  
normal, 103  
second, accentuated  
in anomalous drainage of pulmonary veins, 491, 492  
in coarctation of aorta, 589  
in corrected transposition of great vessels, 807  
in mitral atresia, 739  
in mitral incompetence, 760  
in primary pulmonary hypertension, 822  
in tetralogy of Fallot, 252, 253  
in transposition of great vessels, 774, 798  
in ventricular septal defect, 349

**split**  
in abnormal pulmonary venous return, 511  
in atrial septal defect, 419, 420  
in "idiopathic" dilatation of pulmonary artery, 833  
normal, 103  
in pulmonary stenosis, 146  
third  
in mitral incompetence, 760  
in tricuspid stenosis, 733

**SPLEEN** cardiac malformations with developmental disturbances of, 57

**SPLENIC VEIN** embryology, 8

**STENOSIS, see specific sites**

**SUBAORTIC STENOSIS, see Aortic stenosis, valvular and subvalvular**

